

*This book is protected under the Berne Convention. It may not be reproduced by any means in whole or in part without permission. Application with regard to reproduction should be addressed to the Publisher.*











# CONTRIBUTORS

**F CRAWFORD ADAMS M.D. F.R.C.S.**  
 Orthopaedic Surgeon St Mary's Hospital London General Hospital  
 Brighton and St Vincent's Orthopaedic Hospital London

**INJURIES OF BONES AND JOINTS**  
**INJURIES OF THE UPPER LIMB**  
**INJURIES OF THE LOWER LIMB AND OF THE SPINE**

**F P BROCKMAN M.Ch. F.R.C.S.**  
 Orthopaedic Surgeon Westminster Hospital Surgeon to the Royal  
 National Orthopaedic Hospital and St Vincent's Orthopaedic Hospital  
 London Consulting Orthopaedic Surgeon Gerrard Cross Hospital

**DISEASES OF BONES AND JOINTS**

**SIR CORDON CORRIENTAYLOR K.B.E. CH. M.A. M.S. F.R.C.S.**  
 Hon. F.R.C.S.  
 Surgeon Rear Admiral R.N. Late Senior Surgeon Lecturer in Surgery  
 and Surgical Anatomy Middlesex Hospital Surgeon St Paul's  
 Hospital Consulting Surgeon West Herts. Kettering St. Columbus  
 Hotel Bar Victoria Memorial Hospital Welwyn and Teddington  
 Hospital Member of the Council R.C.S. Late Hunterian Professor  
 R.C.S. Examiner in Surgery to the Universities of London Durham  
 Leeds and Belfast and in Anatomy in the Primary F.R.C.S. Examination

**THE GENERAL SURGERY OF THE ABDOMEN AND  
 PERITONEUM**

**R M HANDELD-JONES M.C. M.S. F.R.C.S.**  
 Senior Surgeon St Mary's Hospital Lecturer in Surgery St Mary's  
 Hospital Medical School Member of the Court of Examiners R.C.S.  
 Examiner in Surgery to Universities of London Leeds and Manchester  
 Late Hunterian Professor R.C.S.

**VARIOUS CHAPTERS**

**T HOLMES SETTERS D.M. M.Ch. M.A. F.R.C.S.**  
 Thoracic Surgeon Middlesex Hospital Surgeon London Chest Hospital  
 and Queen Mary's Hospital East End Consulting Thoracic Surgeon  
 to London and Middlesex County Councils Late Hunterian Professor  
 R.C.S.

**THE CHEST**

**WALTER HOWARTH M.A. M.B. B.Ch. F.R.C.S.**  
 Surgeon Ear Nose and Throat Department and Lecturer in Diseases  
 of the Ear Nose and Throat St Thomas's Hospital Consulting Aural  
 Surgeon Haslemere Cottage Hospital Examiner in Laryngology and  
 Otology R.C.S. and the University of London (M.B.) Specialist in  
 Otology and Laryngology War Office Headquarters Medical Board  
 Late Hunterian Professor R.C.S.

**AFFECTIONS OF THE NOSE AND ACCESSORY SINUSES**

**R VAUGHAN HUDSON F.R.C.S.**

Surgeon Middlesex Hospital Consulting Surgeon Connaught Hospital  
Walthamstow and the Royal Infant Orphanage Wanstead Surgeon  
St Saviour's Hospital Examiner in Surgery University of London

**HERNIA****M H F HUBERT M.B. B.S. M.R.C.S. L.R.C.P. D.M.R.T.**

Director of Radiotherapy Department St Mary's Hospital

**RADIOTHERAPY AND RADIO ACTIVE ISOTOPES****G L M McFLEHOTT M.A. M.R.C.S. L.R.C.P.**

Director of Venereal Diseases Department and Lecturer in Venereal  
Diseases St Mary's Hospital Adviser in Venereal Diseases Ministry  
of Health Consultant in Venereology R.A.F.

**VENEREAL DISEASES****SIR WAITER MERCER M.B. Ch.B. (Ed.) F.R.S. (Ed.) F.R.C.S. (Ed.)**

Surgeon The Royal Infirmary Edinburgh Surgeon to Chalmers  
Hospital and Ministry of Pensions Hospital Edinburgh Consultant  
in Orthopaedics Berkshire Education Authority Consulting Surgeon  
in Surgical Tuberculosis South-east Scotland Joint Sanatorium Board  
Hospital Professor of Orthopaedic Surgery University of Edinburgh

**DEFORMITIES****R Y PATON M.A. (St Andrews) B.A. M.B., B.Ch. (Camb.) F.R.C.S.**

Surgeon the Royal National Orthopaedic Hospital and the Princess  
Louise Kensington Hospital for Children Orthopaedic Surgeon Nelson  
Hospital Wimbledon Consulting Surgeon Chiswick General Hospital  
Consulting Orthopaedic Surgeon (L.C.C.)

**INJURIES AND DISEASES OF NERVES****SIR ARTHUR PORRITT K.C.M.G. C.B.E. M.A. M.Ch. F.R.C.S.**

Serjeant-Surgeon to Her Majesty The Queen Surgeon St Mary's  
Hospital and Royal Masonic Hospital Consulting Surgeon Acton  
North Herts and South Beds Hospitals Examiner in Surgery  
Universities of Cambridge and London

**VARIOUS CHAPTERS****J F SIMPSON F.R.C.S.**

Surgeon in-charge Ear Nose and Throat Department St Mary's  
Hospital Aural Surgeon to Wembley Mordenhead and Fleet and  
District Hospitals

**THE EAR****THE PHARYNX AND OESOPHAGUS****THE LARYNX**

**HILIAN TAYLOR OBE** M.S. F.R.C.S. Fellow of University College  
London  
Surgeon to University College Hospital the National Hospital Queen  
Square and the Harrow Hospital Member of the Court of Examiners  
R.C.S. Examiner in Surgery to the Universities of Cambridge London  
and Belfast

# THE DISEASES OF THE ATTENDIN

**LESLIE H. W. WILLIAMS M.D. M.S. F.R.C.S. F.F.C.C.**  
Obstetric Surgeon St Mary's Hospital Surgeon Queen Charlotte  
Hospital and the Samaritan Hospital for Women Examiner  
Obstetrics University of Cambridge of the Conjoint Board and C  
Middletown Board

## DISEASES OF THE SMALL CENTRAL ORGANS

**A. DICKSON WRIGHT M.S. F.R.C.S. D.T.M. & H.**  
Surgeon St Mary's Hospital and Prince of Wales Hospital Tottenham  
Late Assistant Director Surgical Unit St Mary's Hospital Professor  
Clinical Surgery College of Medicine Singapore Surgeon Tan To  
and St Andrew's Hospital Singapore Member of the Court  
Examiners Royal College of Surgeons

## DISEASES OF THE SCALP AND SKULL THE DISEASES OF THE BRAIN AND ITS COVERINGS INTRACRANIAL TUMOURS



# CONTENTS

<b>I INFLAMMATION AND REPAIR</b>	1
Definition Pathology of Redness Swelling and Pain	
Classification of Inflammation and Treatment	2
<b>II INFECTION AND IMMUNITY</b>	17
Definition Immunity Antibodies	
<b>III NON-SPECIFIC INFECTIONS</b>	17
Local Disease and Generalized	
<b>IV SPECIFIC INFECTIONS</b>	22
Bacterial Virus Spore-like Fungus Worm Amoeba and Insects	
<b>V VENEREAL DISEASES</b>	32
Gonorrhoea in the Male the Female and in Young Girls	
Syphilis Chancres Lymphogranuloma Inguinale	
<b>VI TUMOURS AND CYSTS</b>	42
General Definition and Etiology Innocent (Benign) Tumours	
Malignant (Cancerous) Tumours	
Epithelial Tumours Malignant Epithelial Tumours Teratoma	
<b>VII WOUNDS AND BURNS</b>	121
Wound Types General Principles of Treatment Thermal	
Injuries Burns etc Electrical Injuries	
<b>VIII HÆMORRHAGE AND SHOCK</b>	140
Pathology Clinical Features and Treatment	
<b>IX ULCERATION AND GANGRENE</b>	167
Simple Non-specific Ulceration Acute and Chronic Ulcers.	
Skin-grafting Gangrene Threatened Dry and Moist Vascular	
Infective Traumatic and Toxic (Gangrene)	
<b>X GENERAL SURGICAL TECHNIQUE</b>	184
Antiseptic and Aseptic Surgery Theatre Arrangements and	
Technique Ligation Materials In-operative Preparation and	
Post-operative Treatment	
<b>XI CHEMOTHERAPY</b>	194
Definition Sulphonamide Group Penicillin Streptomycin	
and the Newest Antibiotics	



## VII PHYSICAL METHODS IN SURGERY 210

Invention of Deformity and Preservation of Function.  
 Massage. Electrical Methods. X-rays in Diagnosis and  
 Treatment. Radium.

## VIII DISEASES OF THE SKIN 210

Boils. Carbuncles. Impetigo. Tuberculous Affection.  
 Growths and Cyst. Scarcious Cland. The Nail.

## IX INFECTIONS OF THE FINGERS AND HAND 214

Anatomy. Inj. phylaxi. The Distal Segment of the Fingers.  
 Tenosynovitis. Abscess in the Palm. Lymphangitis.

## X THE SURGERY OF THE BLOOD VESSELS 271

Arteries: Injury. Disease. Atheroma. Arteriosclerosis.  
 Aneurysm. Thrombosis and Embolism. Vein. Injury.  
 Phlebitis. Varicose Veins. Growths of the Blood Vessel.

## XI THE DISEASES OF THE LYMPHATIC SYSTEM 30

Injury and Growth of Lymph Vessel. Elephantiasis.  
 Infection of the Lymph Gland. Lymphadenoma. Lympho-  
 sarcoma.

## XII THE FACE, LIPS AND JAWS 318

Face: Development. Congenital Anomalies. Growths. Lips.  
 Ulceration and Growth. Jaws. Injuries. Infections and  
 Growths. Gums. Infection and Growths. Teeth. Infection.  
 Cysts, Odontomes.

## XIII THE MOUTH, PALATE, TONGUE AND SALIVARY GLANDS 34

Development. Stomatitis. Cleft Palate. The Tongue.  
 Inflammation. Ulcers and Growths. Salivary Gland:  
 Injuries. Inflammation. Calculi and Growths.

## XIV THE SURGERY OF THE NECK 371

Congenital Anomalies. Inflammation. Injury. Cysts.  
 Growths. The Thyroid Gland: its Anomalies of Development  
 and Function. Inflammation. Varieties of Goitre. Growths.

## XV THE EAR

Anatomy. Examination. The External Ear: Cerumen.  
 Otitis, Osteoma. Deafness. Diseases of Middle Ear: Acute  
 Otitis Media, Chronic Suppuration, Complications. Mastoid  
 Disease.

## XVI AFFECTIONS OF THE NOSE AND ACCESSORY SINUSES

Nasal Obstruction. Inflammation of the Nasal Sinuses.  
 oids.

## VII THE PHARYNX AND OESOPHAGUS

Examination of the Pharynx and Oesophagus  
 Anomalous Connections of the Pharynx  
 Tonsillitis and Tonsillectomy  
 Hypertrophy of the Tonsils  
 Foreign Bodies in the Pharynx and Oesophagus  
 Stricture of the Oesophagus  
 Cancer of the Oesophagus

## VIII THE LARYNX

Examination of the Larynx  
 Inflammation of the Larynx  
 Laryngeal Stenosis  
 Cancer of the Larynx

167

## IX THE CHEST

Acute and Chronic Inflammation of the Lungs  
 Abscess of the Lung  
 Empyema  
 Tuberculosis of the Lung  
 Cancer of the Lung

181

## X THE BREAST

The Nipple  
 Inflammation of the Breast  
 Cancer of the Breast  
 Mastitis  
 Fibroadenoma  
 Carcinoma of the Breast  
 The Male Breast

193

## XI THE GENERAL SURGERY OF THE ABDOMEN AND PERITONEUM

Perforating and Non-perforating Injuries of the Abdominal Wall  
 Hernia  
 Inflammation of the Peritoneum  
 Cancer of the Peritoneum  
 Tuberculosis of the Peritoneum  
 Ascites  
 Hemorrhage into the Peritoneum  
 Peritonitis

211

## XII HERNIA

Anatomy of Hernia  
 Sites of Hernia Formation  
 Causes of Hernia  
 Contents of Hernia  
 Inguinal Hernia  
 Femoral Hernia  
 Umbilical Hernia  
 Diaphragmatic Hernia  
 Other Special Varieties  
 Treatment

## XIII THE STOMACH AND DUODENUM

Injuries of the Stomach  
 Hypertrophic Stenosis  
 Acute and Chronic Gastritis  
 Dilatation of the Stomach  
 Ulceration of the Stomach  
 Duodenal Ulcers and their Complications

217

## XIV THE SMALL AND LARGE INTESTINE

Inflammation of the Small Intestine  
 Intestinal Anomalies  
 Intestinal Obstruction  
 Diverticulitis  
 Tuberculosis of the Small Intestine  
 Cancer of the Small Intestine

230

## XV INTESTINAL OBSTRUCTION

Mechanical Obstruction  
 Strangulated Hernia  
 Strangulation of Bands  
 Intussusception  
 Volvulus  
 Gall-stone Obstruction  
 Paralytic Obstruction  
 Ischemic Obstruction  
 Chronic Intestinal Obstruction

260

## CHAPTER

PAGE

XXXXI	THE RECTUM AND ANAL CANAL	683
	Injurious Anus Injuries Prolapse Inflammation and Ulceration Structure Ischio-rectal Abscess Fissure Fistula in Ano Haemorrhoid Growth	
XXXXII	THE DISEASES OF THE APPENDIX	706
	Pathology of Appendicitis Acute Appendicitis Symptoms Clinical Varieties and Treatment Chronic Appendicitis Ischal myxoma Peritonitis Carcinoid Tumours	
XXXXIII	THE LIVER AND BILIARY SYSTEM	72
	Injuries Infection and Growth of the Liver Acute and Chronic Cholecystitis Gall-stones Growths	
XXXXIV	THE PANCREAS AND THE SPLEEN	718
	Injuries Acute Pancreatitis Pancreatic Cysts Calculi and Growths Spleen Injury Torsion Infection, Cysts Growths Surgical Splenomegalies	
XXXXV	THE KIDNEY AND URETER	77
	Examination Renal Function Anomalies Injuries Hydronephrosis Pyelitis Pyonephrosis Renal Tuberculous Calculi Cysts, Growths Ureteric Calculi Calculus Anuria Diseases of the Urinary Organ	
XXXXVI	THE BLADDER PROSTATE AND VESICLES	801
	Ectopia Diverticula Incontinence Retention Injuries Cystitis Fistula Calculi Growth Benign Enlargement of Prostate Growths	
XXXXVII	THE PENIS AND URETHRA	828
	Hypospadias Epispadias Phimosis Infection and Injuries Stricture Growths	
XXXXVIII	THE TESTIS AND SPERMATIC CORD	841
	Imperfect Descent Infections Gonococcal, Tuberculous Syphilitic Growths Hydrocele Spermatocele Hematocele Varicocele Diseases of Scrotum	
XXXXIX	DISEASES OF THE FEMALE GENITAL ORGANS	861
	Diseases of the Vulva Caruncle Dysmenorrhoea Sterility Salpingitis Extra uterine Gestation Ovarian Cysts and Tumours Neoplasms of the Uterus	
XL	DISEASES OF THE SCALP AND SKULL	881
	Injuries and Diseases of the Scalp Injuries of the Skull Fractures of the Vault and Base Inflammatory Disease	
XLI	THE BRAIN AND ITS COVERINGS	896
	Head Injuries, their Manifestations and Sequels Meningitis Extradural Abscess Brain Abscess Hydrocephalus Intracranial Tumours	

<b>VII DISEASES OF THE SPINE AND SPINAL CORD</b>	970
Spinal Curvature—Acute and Chronic—Injuries to the Spinal Cord—Cerebral and Spinal Hemorrhage—Cerebral Trauma—Lesions of the Spinal Cord—Diseases of the Cerebral Matter and Meninges—Tumours of the Cerebral Diseases of the Spinal Cord—Rheumatoid Arthritis—Cerebritis	
<b>VIII INJURIES AND DISEASES OF THE NERVES</b>	1000
Injuries—Affections of Individual Nerves—Spinal Nerves—Rheumatoid Nerves of the Lower Extremities—Cranial Nerves—The Sympathetic Nervous System	
<b>IX INJURIES OF BONES AND JOINTS</b>	1070
Fractures—Classification—Reparative Process—Treatment—Spontaneous Delayed Union and Non-union—Wound—Dislocation—Disfranchisement	
<b>X INJURIES OF THE UPPER LIMB</b>	1100
Fractures—Of all Individual Bones of the Upper Limb—Dislocation of all Individual Joints of the Upper Limb	
<b>XI INJURIES OF THE LOWER LIMB AND OF THE SPINE</b>	1073
Fractured Limbs—Fractures of all Individual Bones of Lower Limb—Dislocation of all Individual Joints of Lower Limb—Fractures and Dislocation of the Spine	
<b>XII DISEASES OF BONE</b>	1070
Inflammation—Acute and Chronic—Deficiency Diseases of Bone—Aneurysms—Aneurysms—Paget's Disease—Osteitis—Fibroma—Osteochondritis of Various Bones—Tumours of Bone—Innocent and Malignant—Cyst of Bone	
<b>XIII DISEASES OF JOINTS</b>	1116
Inflammation—Acute and Chronic—Tuberculous Disease of Individual Joints and of the Spine—Arthritis Deformans—Larva Borea	
<b>XIV DEFORMITIES</b>	1170
Deformities of the Neck of the Spine of the Upper and Lower Extremities—Chronic Low Back Pain	
<b>L DISEASES OF THE MUSCLES, TENDON SHEATHS AND BURSÆ</b>	1224
Injuries—Inflammation—Tendosynovitis—Diseases of Bursa	
<b>LI AMPUTATIONS</b>	1230
Various Methods—Technique and Complications	
<b>INDEX</b>	1248



# THE ESSENTIALS OF MODERN SURGERY

## CHAPTER I

### INFLAMMATION AND REPAIR

**I**NFLAMMATION is the protective reaction of a living tissue to injury, irritants or invasion, preserving its structure at a vital expense, but more largely destructive. It constitutes a series of changes designed to limit and eliminate the attacking agent, remove all dead tissues and finally to protect the area as nearly as possible to normal. Repair therefore is an integral part of the inflammatory process.

The causes of inflammation may be classified as (1) bacterial (2) traumatic (3) chemical (4) electrical (5) thermal (6) tumour (7) radiation (8) electrical (9) all forms of electrical current (X rays) (10) liquid and gases and (11) mechanical.

The body responds variously with the potency and violence of the pathological stimulus, but in general it may be said that the more intense the irritant the more rapidly and actively do the tissues react and the result is described as *acute inflammation*. Less noxious stimuli applied more gradually produce a slower response which is known as *chronic inflammation*. In spite of the widely divergent features presented for example by acute staphylococcal osteomyelitis and chronic tuberculous osteitis both share in reality the same fundamental pathological processes though in different proportions. These processes and the changes they produce must now be considered in detail.

### THE INFLAMMATORY REACTION

**Vascular Changes**—These may be studied in the thin web of a frog's foot observed under the microscope after application of an irritant. At first there is a generalised dilatation of arterioles, capillaries and venules and the stream within them flows more rapidly. This is the stage of *active hyperemia* when capillaries not ordinarily in use are taken into service and pulsation is often to be seen in them. Within two hours the circulation becomes slower (*retardation*) the vessels being still widely dilated. Finally *stagnation* or *stasis* occurs and this may or may not end in thrombosis. At this time it will be

noticed that the white corpuscles are drifting out of the central axial current and collecting in the peripheral stream in close contact with the capillary walls. This *margination of the leucocytes* leads to their adherence to the vessel wall and soon a most striking phenomenon can be observed. Polymorphonuclear leucocytes begin to pass through the vessel walls by a process called *diapedesis* which is seen chiefly in capillaries. Large numbers of these white cells collect in the perivascular tissues in which they exhibit amoeboid movement. This migration of leucocytes is followed by that of red cells to a degree which varies greatly in different types of infection being most marked in certain very severe examples.

These vascular changes are brought about by the action of certain

II substances (Krogh and Lewis) of which histamine is the best known and which are set free when tissues are damaged. These substances also exert a chemiotactic effect upon leucocytes thereby encouraging diapedesis.

**The Inflammatory Exudate** It will be realised that changes in the walls of small vessels which allow solid corpuscles to pass must inevitably permit the fluid constituents of the blood to filter through. This *increased permeability* affects the lymphatics as well as the blood vessels. It leads to an outpouring of fluid and accounts for that swelling of the tissues which is so characteristic of all inflamed areas. This exudate varies in composition according to the nature and severity of the stimulus. In slight injury it is thin of low specific gravity and low protein content being rapidly removed by the lymphatics when the injury is severe the exudate closely resembles blood plasma and contains a marked proportion of fibrinogen which is converted into fine fibrils of fibrin by the action of thrombokinase liberated from the damaged tissue cells. The exudate is also rich in the normal antibodies of the blood such as agglutinins, precipitins and bacteriolysins.

**Abscess Formation.**—An acute abscess is frequently the result of invasion by *Staphylococcus aureus* whose presence in the tissues rapidly calls forth the defence mechanism described above. Cells in the immediate vicinity of the cocci are killed and a small nidus of bacteria and dead cells is formed. Soon this is surrounded by a zone of fibrin containing polymorphs and the fluid exudate rich in antibodies. The nearest leucocytes gain contact with the cocci and engulf them in their protoplasm a process known as *phagocytosis*. In a mild infection such as a blind boil the digested bacteria are removed and the signs of inflammation slowly disappear.

Usually however the defence fails to achieve so rapid and complete a victory. Polymorphs of the advance guard are themselves destroyed the cocci continue to multiply and the central area of dead cells is thereby increased in size being added to by death of tissue cells caused by the toxins of the invading bacteria. The leucocytic barrier is now reinforced more polymorphs go into action and eventually the infection is controlled and walled in. Progressive liquefaction of the necrotic debris is brought about chiefly by digestive enzymes set free by disintegrating leucocytes and to a lesser extent by a specific factor secreted by staphylococci which digests protein. The resulting liquid

is called *pus* whilst the lining of the cavity is known as a pyogenic membrane.

Untreated an abscess may continue to spread until the skin or mucous lining of a cavity or tube gives way and the pus is evacuated after which the abscess cavity heals. The object of surgery in these cases is to provide an outlet for the pus as soon as possible.

**End Results of Inflammation.** I. **Resolution** is the restoration of the affected part to its normal condition. It can occur only when the attack is weak and the patient's reaction is high. In it the stages of inflammation are simply reversed. Firstly the blood stream quickens, white cells cease to adhere to the vessel wall, the fluid exudate is absorbed by the lymphatics and the cells either return to the blood vessels or disintegrate and are absorbed. Finally vasodilatation passes off, the vessels regain their tone and all signs of inflammation disappear.

II. **Abscess Formation** which is described above.

III. **Ulceration** in which the changes are similar to those in an abscess except that they occur upon a surface.

IV. **Necrosis and Gangrene.** When an extensive area of tissue is devitalised by severe injury or virulent infection it dies and remains as an inert mass. An inflammatory reaction occurs at the junction of living and dead tissues and the latter are separated from the former. When the dead area is small it is extruded as a *slough* but if a large area of a functioning unit of the body dies we speak of *necrosis* of bone and *gangrene* of soft part.

V. **Repair** is an integral part of an inflammatory process. It is not necessarily the same in every pathological condition. For example the edges of an incised wound may be either accurately drawn together by sutures, insecurely united by blood clot or widely separated and further they may be sterile or infected. Again a considerable mass of tissue may have died and a gaping cavity remain. Although the processes of healing may vary in such widely different conditions nevertheless the fundamental pathological principles are essentially the same.

## HEALING AND REPAIR

The foregoing description has dealt chiefly with those reactions of the circulatory system which are designed to surround and control the invader but we have not yet discussed the mechanism by which the body repairs the damage.

**Tissue Changes.**—If an inflamed area is examined microscopically its surface will be seen to consist of cellular debris, organisms and polymorphs. Immediately around is the zone of dilated vessels and exuded fluid which is separating and bathing the cells of the part. In this oedematous area a great number of large mononuclear cells (histiocytes) can be observed exhibiting amoeboid movement and active phagocytosis. Their origin remains a subject for debate and although in the early stages of inflammation they all appear alike it is probable that they arise from diverse sources and eventually have different



functions to fulfil. Suffice it to say here that they are derived either from the large lymphocytes of the blood wandering cells from tissue spaces fixed connective tissue cells of the part or the reserves in the reticulo-endothelial system. Whatever their origin their primary function is phagocytic and within forty-eight hours they will contain polymorphs in varying stages of disintegration red blood cells and organisms. For this reason Metchnikoff named them "macrophages" in contradistinction to polymorphs the "microphages".

As the acute phase of the inflammation subsides other cells make their appearance chief amongst them being *small lymphocytes*. Others are intermediate in size between them and their larger brothers the large mononuclears namely *plasma cells*. These are oval in shape and have an eccentric nucleus in which the chromatin is arranged in nodules around the periphery—the cart wheel effect. These two cells are associated more commonly with the chronic forms of inflammation so that under such conditions we speak of a small round celled reaction. Eosinophil and basophil leucocytes may also be seen, but they usually denote certain specific types of infection.

We shall frequently speak of *giant cells* in connection with foreign bodies chronic inflammation such as tuberculosis and syphilis and certain new growths. A giant cell is formed by fusion of a number of cells of similar type e.g. large mononuclear endothelioid or tumour cells. They are therefore characteristically multinucleated and the arrangement of their nuclei in each disease is a matter of some slight significance.

**Granulation Tissue**—As the phase of active phagocytosis begins to die down the large mononuclears continue to divide but now show signs of differentiation. In their early stages they are embryonic in character but their offspring start to reproduce cells of a more mature type. Some of these become oval their nuclei assume a spindle shape and long protoplasmic processes are developed. These latter form an interlacing tressis work with those of neighbouring cells and as they grow older adult fibrous tissue cells or collagen fibres are laid down around them. These are *fibroblasts* beginning to lay the foundation of all healing processes viz. *fibrosis*.

While these embryonic cells are preparing to form adult fibrous tissue endothelial cells are growing out from dilated capillaries and forming strands of cells advancing towards the healing surface. At first they appear as parallel uncanalised columns but soon a lumen develops blood corpuscles enter and a new capillary is formed. These unite with their neighbours with the result that a series of vascular arcades is formed with their convexity towards the healing surface. As this formation of *granulation tissue* (i.e. capillary arcades plus fibroblastic support) continues the arcades increase in depth and number until finally the gap is bridged and the healing surfaces are united. Meanwhile in the deeper i.e. older layers deposition of collagen fibre increases the capillary network is reduced to a small number of better developed vessels and eventually firm fibrous tissue alone remains to mark the place where the body has triumphed over the invading forces. Such an area of fibrous tissue is called a *scar*.

**Variation in the Healing Process - I HEALING BY FIRST INTENTION -**

In a clean incised wound as in a surgical operation very few cells are destroyed and infection is absent. Its edges are accurately apposed by sutures, the clot being sealed by a fibrinous exudate. The typical stages of inflammation are so slight as to escape notice. Polymorphs digest the fibrin and a thin zone of granulation tissue paves the way to the formation of fibrous tissue.

**II ORGANISATION OF BLOOD CLOT** - Less perfectly apposed wounds and small cavities will contain a varying amount of blood clot. Here again no organism are present and no pus produced. Clot takes the place of necrotic debris described above. Fibroblasts and polymorphs digest the fibrin, large mononuclears follow to remove all disintegrated matter and the whole is replaced by granulation tissue. Finally the area is permeated by fibrous tissue and healing is complete. This process is known as organisation of a haematoma and is one of great importance in pathology.

**III HEALING AFTER SUPPURATION** - The healing of an abscess has been described in detail.

**IV HEALING beneath a SCAB** - Ulceration or suppuration upon a surface differs from the general picture only in one respect. The granulation tissue forms a raw exposed area which demands protection. This is afforded by coagulation of the exudate which forms a thick secure shield beneath which the tender healing tissues can work without interruption. This scab is shed when delicate surface epithelium has grown in and covered the granulating area.

**V HEALING OF AN ULCER** - In some cases a scab does not form, a raw area remains exposed and pus is discharged freely. Epithelium grows in from the edges and under favourable conditions eventually covers in the whole area. Frequently however the formation of granulation tissue is too exuberant and needs controlling by surface applications of silver nitrate. There is a limit to the size of a raw area which can be epithelialised in this manner. In such cases healing is brought about by skin grafting.

**TYPES OF INFLAMMATION**

Various types of inflammation are described according to the degree of severity and the site of attack. The primary division of inflammation is into acute and chronic. In acute inflammation the changes described above take place rapidly and in maximal degree in response to a sudden noxious irritant. Chronic inflammation may arise as a later stage of the acute or *de novo* in response to a less noxious stimulus applied over a longer period. Both acute and chronic types have their own particular histological response—polymorphonuclear in acute and lymphocytic in chronic.

A *catarrhal* inflammation is one affecting mucous membranes and is essentially mild in degree. It is characterised by an outpouring of mucus from the affected cells. Of such a type is the well named **streaming cold**.

If the process should increase in intensity cellular destruction takes

place and pus is formed. This is acute *suppurative* inflammation. If the virulence of the attack is excessive cellular death may occur and *gangrenous* inflammation results.

Should inflammation occur in a serous cavity e.g. pleura or peritoneum the milder stages are called *serous* inflammation an outpouring of intracavitary serum being the typical feature. This in later or more severe cases tends to clot and the term *fibrinous* is applied.

In some very acute inflammations the cellular destruction is so marked as to cause actual bleeding into the tissues concerned—*hæmorrhagic* inflammations. Such a very acute process occurring in a mucous surface tends to produce the so-called "false-membrane" (e.g. of diphtheria) from a mass of necrotic cells on the surface welded together by fibrin thus the terms *membranous*, *croupous* or *plastic* inflammation.

In discussing inflammation in any particular organ the description *interstitial* or *parenchymatous* is used according to whether the supporting or essential cellular tissue of that organ is chiefly involved.

## ACUTE INFLAMMATION

### CLINICAL PICTURE

**Local Condition.** Since (about A.D. 50) described the four cardinal signs of inflammation as calor, rubor, tumor and dolor (heat, redness, swelling and pain) only one other has been added, namely loss of function.

**Heat** is due to hyperæmia. The increased temperature can be appreciated by the hand and measured by a surface thermometer.

**Redness** is also due to hyperæmia. In the earliest stages of inflammation the colour is bright red fading and returning with equal rapidity on pressure. During the stage of retardation the colour is more dusky, sometimes even bluish and pressure evokes a slower response. Later still when stasis has occurred the purple colour is more obvious and does not fade on pressure. Further the dissolution of red blood corpuscles frees hæmoglobin which adds to the colour and indeed may lead to a lasting brownish red discoloration.

**Swelling** is due partly to vascular congestion and partly to the exudate. Its extent varies considerably according to the tissue affected. In lax distensible structures such as eyelid, dorsum of the hand and scrotum it is very marked in bone it is absent.

**Pain** is the result of pressure of the exudate upon sensory nerve endings. It is therefore due to raised tension. As a cause of pain we shall meet with in many surgical diseases. If the affected structures are rigid and inelastic tension rises rapidly and steeply and pain is severe. Where the swelling is great pain is likely to be slight. Any factor which increases this tension will aggravate the pain for example by allowing an infected hand to hang down. The pain of acute inflammation is described as throbbing since the vasodilatation allows pulsation in

the smaller vessels and each beat raises the tension and so increases the pain.

Pain is not always limited to the inflamed area but may be referred by a sensory nerve either to its peripheral distribution or by its central connection.

Tenderness is a special type of pain produced by pressure and is one of the most important clinical signs in the diagnosis of acute inflammation.

Loss of Function is often due to a reflex immobility of muscles designed to prevent pain but mechanical reasons such as swelling of a joint may account for it. Another important factor is the local toxic damage to the cells of the part caused by the invading organisms.

**Constitutional Involvement.** Inflammation always causes some degree of general constitutional response. This is due to the absorption of toxin from the site of local reaction into the blood stream. In non-bacterial cases this response is slight and transient. In bacterial cases it is always more pronounced though varying considerably in intensity. In very virulent inflammations the toxæmia may be sufficiently potent to cause death.

This general reaction is described clinically as the febrile state. Fever or pyrexia implies a raised body temperature. This is accompanied by an increased pulse rate and very often respiration is also more rapid. The pulse is more full and bounding than in the normal person. Headaches are frequent and a general feeling of malaise makes the patient restless and irritable.

Anorexia (dislike for food) is usually present and thirst is excessive. The skin is hot and dry, the face flushed. The mouth is dry and the tongue covered by a white fur. In the more prolonged acute fevers the gums and lips become coated with masses of dried mucus called *sordes*. This frequently leads to the breath being very foul. Constipation is the rule and the motions when passed are very offensive. The urine is scanty and highly coloured with a high specific gravity and contains excessive quantities of uric acid, urates and quite commonly a trace of albumen.

In the later stages of acute fever the toxæmia leads to emaciation, anaemia (the complexion now becoming pasty and sallow) and general muscular weakness and exhaustion. Vomiting may be a marked feature. In the most acute cases semi-consciousness passes into true delirium, collapse occurs and the patient dies.

Fever may be continuous at a certain level, it may fluctuate but never return to normal (remittent) or occur at definite periodic intervals (intermittent). Some particular diseases have characteristically a sudden excessive pyrexial response, the temperature returning either to normal or to lower levels just as rapidly as it rose originally. Such an exacerbation accompanied by a shivering attack is termed a *rigor*.

The heat regulating mechanism of children is far from stable and high temperatures in young patients have not the same significance as in later life unless continued over a considerable period of time. Fever is the outward clinical manifestation of the body's general response to noxious attack (usually bacterial) and hence again provided it falls

within a reasonable time a high temperature is indicative of a good resistance. When suppuration is present a small amount of pus, if under tension will produce a very marked febrile reaction quite out of proportion to the local condition.

## TREATMENT

In order to avoid unnecessary repetition we shall describe general principles rather than details of treatment which latter will be dealt with in relation to different infections and regions of the body. No reference will be made here to the treatment of open wounds which follows in Chap. VII.

**Local Treatment.**—(a) **PREVENTION**.—Many causes of inflammation are avoidable but this covers so vast a field of preventive medicine that its range can only be indicated here. In industry prevention of injury and prophylaxis of infection are of immense importance as is also that of endemic and epidemic infective diseases.

(b) **REMOVAL OF THE CAUSE**.—This is a relatively simple matter when the cause is evident e.g. a foreign body a buried suture or ligature a carious tooth etc. More active measures may be needed such as excision of an infected focus (an acutely inflamed appendix) of a sinus or fistulous track or curettage of unhealthy tissue.

(c) **GIVE REST TO THE INFLAMED PART**.—The lesson taught by Hilton in *Rest and Pain* so long forgotten has again become the guiding principle of treatment. Wherever possible complete immobilisation should be assured by plaster-of-Paris bandages firm fixation in splints bandaging etc. The function of inflamed internal organs glands gastro-intestinal tract etc. must also be reduced to a minimum. Enforced rest can easily be overdone and the resumption of activity is to be encouraged as soon as the acute stage of inflammation has definitely subsided otherwise loss of function may lead to prolonged incapacity.

(d) **RELIEVE TENSION**.—Tension is due to hyperæmia and accumulation of inflammatory exudate. If under pressure the fluid causes great pain and it is then a source of danger since it may embarrass the circulation and lead to an increased area of necrosis. It is relieved by several means.

1. *Elevation of a limb* assists the venous and lymphatic drainage and diminishes pain. Its importance is not sufficiently realised. The limb should be supported in a special bed rest fitted with an adjustment to vary the angle of elevation. Different types are needed for the upper and lower limbs.

2. *Surgical Measures*.—(a) Incision and drainage of an abscess should be provided as soon as its presence is diagnosed. (b) multiple small incisions are useful in certain types of inflammation e.g. cellulitis, in which tension is high but little actual pus has collected.

3. *Surface Applications*.—(a) Heat either moist or dry is valuable in reducing tension and relieving pain. Its many methods of application are described in Chap. VII. (b) cold in the form of ice bags

## INFLAMMATION AND REPAIR

19

evaporating fumes and a flow of cold water is of limited use, but care must be exercised in its employment for it may do more harm than good by depressing the local circulation.

(c) **INCREASE THE BLOOD SUPPLY**—This is done by inducing hyperemia which is brought about in two ways—*Active Hyperemia* encourages an increase in arterial flow by producing a dilatation by various forms of rubrications, such as radiant heat, infrared rays and hot wave diathermy. *Passive Hyperemia* is venous in type and is best obtained by the use of the pneumatic limb compressor or a sphygmomanometer by which the venous and lymph flow can be impeded without any restraint upon the arterial supply.

(f) **PREVENT MIXED INFECTIONS** gaining access to an open wound (see p. 17.)

**General Treatment**—(a) Rest in bed is essential in all but the most trivial inflammation. Neglect of this principle accounts for a vast loss of man hours work in every class of the community. Refusal to give up work may be admirable in theory but is unworkable in practice.

(b) **DISTURBANCE AND ELIMINATION OF TOXINS**—The organs of excretion must be assisted to get rid of circulating toxins as rapidly as possible. A daily action of the bowel is essential but too active purging should be avoided. Kidney action is increased both by the quantity of fluid introduced into the body and by the use of diuretic drugs. Elimination by the skin is aided by heat and diaphoretics.

(c) **PRESERVATION OF THE WATER AND THE ELECTROLYTE BALANCE**—In many inflammatory diseases there is a great loss of fluid by profuse discharges and it is remarkable how rapidly signs of dehydration appear. The loss must be made good and in addition to plentiful drinks saline should be given rectally, subcutaneously and intravenously. These methods of infusion and transfusion and their indications are described in Chap. VIII.

(d) **DIET** should be reduced to its most nutritious as well as easily assimilable form e.g. milk, meat juices and extracts, chicken and calf's foot jelly, etc.

(e) **RELIEF OF PAIN**—Severe and prolonged pain is most debilitating and wears down the patient's powers of resistance. Its relief is obtained partly by local measures and partly by analgesics or hypnotics (aspirin, bromides, nembutal, morphia, etc.). With this is associated the control of sleeplessness a matter of the greatest importance.

(f) **STIMULATE THE HEART**—In certain conditions and in strong relief this may be done either by drugs or by a carefully controlled resection. Stimulants will be called for if strength is failing, brands of strychnine and digitalis being the most valuable. A moderate degree of rise in temperature is a favourable sign of the body's efficient resistance and only hyperpyrexia (105 F. and over) needs treatment. Tepid sponging of the whole body or even ice packs may be required while aspirin, phenacetin and quinine will temporarily lower the temperature.

(g) **SPECIFIC REMEDIES**—These include antisera, the sulphonamide group of drugs and the antibiotics (Chap. XI).

(4) **RESTORATION OF FUNCTION**—Treatment does not cease with the control and resolution of the inflammation but suitable methods must be applied to restore the affected area to full use and power (Chap. VII)

## CHRONIC INFLAMMATION

The pathological processes underlying all inflammations are essentially the same but in chronic inflammation some changes are more and others less prominent than in the acute condition. There is a wide range of virulence and there are therefore many intermediate stages between the extremes of acute and chronic reactions. In chronic inflammation the stage of active hyperemia is slight but prolonged diapedesis is on a small scale while the fluid exudate contains little protein and fibrin. The greatest difference concerns the tissue response and the cells with which the area is infiltrated, chronic inflammation being characterised by a small round-celled reaction. These cells are probably lymphocytes and occur in large numbers while others are derived from the endothelium of blood vessels, lymph vessels and spaces. Plasma cells are commonly seen and eosinophils are present in certain diseases. The end results vary considerably according to the nature of the inflammation and the part of the body affected. Tuberculosis and syphilis have their own individual reactions but in general it may be said that in most instances chronic inflammation ends in the formation of fibrous tissue.

**Clinical Picture**—A mild degree of pyrexia often noticeable only at certain times of the day (especially evening) is the usual feature but an increase in temperature is frequently absent. Patients are steadily absorbing small doses of toxins and this leads to a state of chronic poisoning of the whole system known as *toxemia*. The patient becomes pale, has no appetite and loses weight rapidly and if relief is not forthcoming literally seems to fade away.

**Local signs** are different to those of acute lesions. Heat and redness are absent but swelling may be marked. Pain is less acute and is not throbbing in character while tenderness is correspondingly diminished. Loss of function is often a prominent feature as for example in a tuberculous joint.

One complication of prolonged inflammation especially if associated with long-continued suppuration is *amyloid disease*. This change affects chiefly the smaller vessels of the kidney, spleen, liver and small intestine in which it leads to extensive pathological degenerations and eventually the death of the patient. Reference should be made to text books of Pathology and Medicine for a full picture of the pathological changes and the clinical picture.

**Treatment.**—**LOCAL** (a) *Remove the Cause* if possible. Such poison factories as the teeth, tonsils, gall bladder and appendix can be removed, antra and chronic abscesses can be drained and foreign bodies or diseased particles of bone extracted.

(b) *Rest the Affected Part*—Whether its function be mechanical or physiological continued activity will often cause prolongation of a

## INFLAMMATION AND REPAIR

11

chronic inflammatory process. The part concerned must be temporarily given a rest from its normal function to allow its cells to concentrate on the process of repair. This applies equally to part of a limb or to an organ. But in that the process is a protracted one, common sense and judgment must be used in preventing disease atrophy. At a certain stage of proceedings there is no doubt that reasonable and controlled activity will assist recuperation.

(c) *Physical Method*—In long standing inflammation heat is of considerable value and is usually employed as dry heat (hot air or radiant heat bath) or can be engendered by massage. Pressures also find a greater field of usefulness in chronic than in acute inflammation and the same applies to passive hyperaemia. (One line of therapy peculiar to chronic inflammation is the use of counter irritants although this again is essentially a means of producing localised hyperaemia (active). The substances in commonest use are tincture of iodine, mustard plasters, cantharides (Spanish fly) and Ling Hydrarg (Scott's dressing). The caustics, actual or diathermy, can also be employed in this connection.

(General) This may be further subdivided into non-specific and specific. Non-specific general treatment follows the same lines as enunciated for acute inflammation above. As chronic inflammation will usually automatically imply a prolonged absorption of small doses of toxin into the general blood stream, the stimulation of the various excretory functions forms a very important part of the treatment. Specific Treatment involves the use of sera and drugs proved to be of therapeutic value in the particular disease concerned.

## SCARS

A scar is a mass of devascularised fibrous tissue which in a superficial wound is covered by a single layer of epithelium. This epithelium has no papilla, no hair follicles, no sebaceous glands, no lymphatics and usually no nerves.

A superficial scar involving skin only may become almost completely obliterated. Scars involving deeper tissues and internal organs never disappear. In their early stages before all the capillary loops have been squeezed out of existence by fibrosis they may be obviously red in comparison to surrounding tissue but when fully established they are dead white and have a glazed appearance. Various pathological conditions can occur in scars.

1 *Weak Scars* usually occur in places subjected to considerable mechanical strain e.g. the neck, amputation stumps, distended abdomen etc. Very often there is an added element of mild sepsis and this may lead to actual ulceration of the scar. Chronic irritation of the cicatrix as for instance in the continued rubbing of an artificial limb is again an important factor in the weakening of scars. Such scars are typically stretched out and broadened thin and easily irritated. Treatment is symptomatic consisting in local support.



and protection local stimulating applications or in the absence of actual infection excision and resection to obtain healing by first intention

**2 Contracted Scars**—Excessive contraction of scars is not uncommon and may occur equally well in superficial structures and in deeper tissues. A new scar contracts to about two-thirds of its original length. In the skin over-contraction is particularly prevalent after extensive burns (Fig 1) and is most marked even sometimes producing severe deformity if occurring on the face neck or flexures



FIG. 1

Severe scarring of the region of the elbow following a burn showing limitation of full extension as a result.

of the limbs. Excessive fibrosis in deeper structures may lead to muscular contractures as in torticollis (*qr*) or to partial obliteration of some part of the intestinal canal or urinary ducts e.g. urethral stricture (*qr*)

Treatment of the cutaneous type of excessive contracture consists in either gradual stretching division or excision. It should be remembered that important structures are liable to become attached to the under surface of such scars and due care is required either in stretching or cutting them. Any bare area caused by division or excision is treated by suitable skin grafts (*qr*)

**3 Adherent Scars**, one form of which is the *depressed scar*, occur when two or more tissue planes one of which at least is mobile are bound together by fibrosis. Such scars occur either superficially (skin adherent to tibia) in muscular planes (quadriceps adherent to femur) or in the viscera (post-operative adhesion of intestine to peritoneum). Depressed scars are usually the result of healing in an old-standing sinus

Adherent scars may lead to considerable deformity in the limbs they may be responsible for false ankylosis of a joint and are usually painful. Treatment consists in gradual stretching by massage and movements or by operative freeing of adhesion.

**4 Painful Scars.**—These are due to involvement of a nerve trunk in the contracting fibrous tissue of the scar. This leads to persistent and severe pains which may be felt not only at the site of pressure but radiating to the distal end of the nerve even when the nerve trunk is severed. It is typically encountered in the terminal nerve trunks of an amputation scar where the terminal neuroma becomes involved in the fibrosis. Injection of alcohol locally may serve to paralyse the nerve but if this is not practicable it must either be freed by operation from the scar tissue or excised.



Fig. 2  
An old trunk self-forming in the scar (see part of Fig. 1 in terminal neuroma).

**5 Pigmented Scars.**—These are usually due to extraneous particles introduced at the time of injury e.g. gunpowder and coal dust. But the scar of a healed chronic ulcer is often brownish red in colour from staining with haematoidin. Syphilitic scars are dead white in colour. Tattooing is deliberate pigmentation. Apart from aesthetic reasons treatment is not required. On the face and hands such scars may demand excision.

Fig. 3  
Marjolin's ulcer. A squamous cell carcinoma which has arisen on an old chronic varicose ulcer.

occur in any situation where incisions thus it is a likely sequela to block dissection of the neck which entails an incision along the sternomastoid muscle. The most widely accepted theory of etiology is that it is a condition of fibromatosis in the walls of the occluded capillaries in the

**6 Hypertrophied Scars.**—A true hyperplasia of scar tissue in its early stages is common particularly in the presence of mild infection. A more serious condition is known as keloid (Fig. 2) when the scar becomes raised above the surface sends extensions into neighbouring tissues especially via stitch holes and is dusky red in colour. This change is liable to occur in any situation where incisions thus it is a likely sequela to block dissection of the neck which entails an incision along the sternomastoid muscle. The most widely accepted theory of etiology is that it is a condition of fibromatosis in the walls of the occluded capillaries in the

original scar tissue. A keloid is often intensely itchy and always disfiguring. Many keloids will improve rapidly with X ray treatment, some will require excision and resuture and in these cases X rays when the sutures are removed will prevent recurrence (p. 232). A certain proportion disappear spontaneously. In plastic surgery especially in situations which require a perfect scar it has become the custom to give a short course of X ray exposures with the object of preventing the formation of keloid scars.

7. **Neoplastic Scars.**—Malignant changes are rare scars particularly affected being those subjected to chronic irritation such as X ray burns. The growth is a true carcinoma, very slow growing and not painful until it spreads to normal tissue. Ulceration is common the condition then being known as *Margolin's disease* (Fig. 3). Treatment consists in early and wide excision followed by skin grafting.

A. F. PORRITT

R. M. HANFIELD-JONES

## CHAPTER II

### INFECTION AND IMMUNITY

#### INFECTION

**I**NFECTION implies the penetration of living bacteria into the tissues of the human body. This invasion may occur either through a break often microscopical in the continuity of the body's surface whether it be of skin or mucous membrane or by direct inoculation into the deeper tissues as happens in the case of bites from animals and insect or of wound by sharp foreign bodies. Surface infection takes place not only by contact of bacteria with the skin but also by inhaling them into the respiratory tract or ingesting them with food or fluids into the alimentary canal. Moreover it is known that bacteria can enter the body through an intact skin or mucous membrane.

Bacteria are low forms of plant life. They are unicellular and multiply by fission (*schizomycetes*) contain no chlorophyll and require for their existence moisture a suitable temperature certain salts combined nitrogen and in some cases oxygen. To avoid the ill-effects of lack of moisture many of them are capable of forming spores which can resist high degrees of desiccation over long periods. The optimum temperature for most bacteria is somewhere in the neighbourhood of body temperature. Their nitrogen supply is derived either from living tissues direct (*parasites*) or from dead organic material (*saprophytes*). Both types are found in human pathology and under certain conditions one can be transformed into the other *facultative parasites*. Those bacteria that require oxygen are known as *aerobic* those that do not *anaerobic*. Again some transmutation of forms is possible thus the existence of *facultative aerobes*. The morphology and characteristics of the many and varied forms of micro-organisms is dealt with to some extent in a later chapter but for a full description textbooks of bacteriology should be consulted.

The Distribution of bacteria is widespread. They exist in large numbers in the air especially that of cities in water and soil. The bacterial content of air varies with many factors around the mountain summits and above mid-ocean it is negligible. In enclosed spaces devoid of air currents particles of dust and bacteria sink to the ground and the air previously heavy laden becomes almost sterile. Many natural water supplies teem with dangerous organisms so that domestic water has to be purified before delivery. The soil especially in heavily manured areas contains at least two organisms very lethal to human beings, namely those of tetanus and gas gangrene. Human skin, mouth,

intestinal tract external ear anterior nares vulva and anterior urethra are all heavily contaminated but very few of these bacteria are capable of producing disease whilst others require specially favourable conditions in which to do so

**Pathogenicity and Virulence**—Bacteria which can produce disease are defined as *pathogenic* and only a small number of this vast family of organisms can be classed as such Furthermore not only must bacteria be pathogenic to man they must also obtain access to tissues in which they can thrive and produce their noxious results For example if tetanus bacilli are swallowed no harm will ensue but if they are placed in a cut in the skin a typical lesion develops conversely little ill-effects follow if cholera bacilli are introduced beneath the skin whereas their presence in the intestine has grievous effects

The severity of an illness depends upon the strength of the attacking organism and the defensive powers of the body Individual bacteria e.g. streptococci may produce a mild local lesion or endanger the patient's life This variability is referred to as the *virulence* of organisms and we speak of them as of high or low virulence Moreover some bacteria normally non-pathogenic are capable of becoming highly so if their environment is suddenly and profoundly altered Conditions lowering the general health and powers of resistance of an individual, such as previous illness exhaustion exposure starvation poor hygienic surroundings haemorrhage or concomitant infection all adversely affect the body's response

Under certain conditions bacteria may be shut off in a part of the body still alive but temporarily inactive In due time they will die out but occasionally they survive and a return to favourable conditions permits a recrudescence of their activity This is known as a *latent infection*

Certain infections are disseminated by people known as *carriers* who although harbouring pathogenic organisms are not affected by them owing either to an acquired immunity from a previous attack (e.g. typhoid) or to natural powers of resistance (e.g. diphtheria)

**Products of Bacterial Activity**—There are many and varied including gases pigments enzymes alcohol acids and alkalis Their importance is bacteriological rather than surgical in that they are used chiefly in the typing of various strains of bacteria Some organisms produce a proteolytic enzyme (*leucocidin*) which digests leucocytes whilst others destroy red blood cells (*haemolysins*) and set free their haemoglobin and reference will continually be made to the gravity of haemolytic streptococcal invasions But the most important chemical result of all bacterial metabolism is the production of toxins

Toxins are non-crystalline non-dialysable substances which have never been isolated in pure form They are always associated with proteins and proteoses and are probably adsorbed upon the surface of protein particles Every toxin is specific, which is to say it produces one disease and that one only They are divided into two groups

1 **Exotoxins** are secreted by bacteria both in the body and in culture media from which latter they can be separated by filtration Their introduction into the body produces the clinical picture of the

disease. The best examples of exotoxins are those of *C. diphtheriae*, *Cl. tetani* and *Cl. botulinum* but an increasing number of bacteria are coming to be recognised as exotoxin producers. They are extremely potent and their minimum lethal dose is far smaller than that of an alkaloid poison but unlike the latter they do not act immediately after injection but only after a certain latent period. Finally one of their most important properties is that of stimulating the body to produce an antitoxin, a substance capable of neutralising their poisonous effects. In fact its parent toxin is specific so antitoxin will counteract only its own disease. Certain animal venoms and vegetable poisons have the same property of developing an antivenom.

Endotoxins are more intimately associated with the bacterial body and little or no diffusible toxin is found in culture media. Our knowledge of endotoxins is scanty.

**The Infective Reaction**—The sequence of events in infection now becomes apparent. At the site of bacterial invasion a primary focus develops and gives rise to a typical inflammatory reaction. Spread to the regional lymph gland follows and if the defence mechanism breaks down bacteria enter the blood stream and infection is disseminated all over the body. Spread to remote parts occurs in another way for example the exotoxins of tetanus spread along peripheral nerves to reach the central nervous system while others circulating in the blood stream produce their effects at a distance for example peripheral nerve palsies in diphtheria. Bacteria are rarely found in the blood in any numbers or for any length of time although mild bacteraemia is probably more common than is usually thought. Their presence together with their toxins in the blood stream may constitute a very dangerous condition known as **septicæmia** (p. 28). Should bacteria or minute particles of infected cellular debris lodge in a radicle of the peripheral circulation a local inflammatory lesion will result—a condition named **pyæmia** (p. 30).

## IMMUNITY

We have seen that our whole environment is laden with potentially pathogenic organisms and yet a relatively small proportion of the population succumb to diseases produced by bacteria. Obviously there must exist a lack of susceptibility to or protection against these ubiquitous micro-organisms and their toxic products. This is called **immunity** which may be either natural or acquired.

**Natural Immunity** is a part of our innate inheritance enabling us to repel bacterial invasion. It varies not only with the species concerned but also with the individual and to a certain extent with the tissue attacked. Thus certain diseases are peculiar to man such as gonorrhoea, syphilis, scarlet fever and typhoid which are unknown among the lower animals. Similarly a certain number of individuals will escape infection in a severe epidemic (e.g. of scarlet fever in a school) although constantly exposed to infection. In addition to certain inherited powers of resistance there are other factors which influence an individual's susceptibility.

Certain conditions are said to predispose to infection such as cold wet and exhaustion either separately or even more effectively when combined. Age is an important factor either extreme particularly infancy being less able to ward off infection. Starvation insanitary conditions lack of sunlight play their part. Severe hæmorrhage certain chronic poisons and long-standing debilitating diseases all tend to a lowering of resistance to infection.

Locally certain tissues seem ill able to defend themselves for example fat but this is probably a question of a poor blood supply. Injury to a part depresses its vitality and favours infection whilst the presence of foreign bodies such as metal fragments pieces of dead bone and surgical ligature materials render tissues more liable to attack. Again powerful antiseptic chemicals when applied to open wounds may do more harm than good by destroying living tissue cells.

**Acquired Immunity** is of an entirely different type and is of two distinct varieties active and passive.

**Active Immunity** develops as the result of a series of vital processes within the patient's tissues whereby certain specific substances are formed and retained in the blood stream. These are referred to as *antibodies* which are able to neutralise or destroy the toxin which has produced them so that a patient cannot contract that particular disease. Active immunity can be acquired in two ways either naturally or by artificial means. The victim of scarlet fever typhoid smallpox and many other less serious infectious fevers rarely suffers from a second attack. During his illness and subsequent convalescence he has built up a supply of antibodies and these afford almost complete protection in the future.

The artificial production of active immunity is based upon the observation that repeated sub-clinical attacks of infection will result in an immunity similar to that conferred by an active attack. There are several methods available: (a) the inoculation of attenuated strains of live bacteria e.g. vaccination against smallpox (b) the injection of prophylactic vaccines such as Almroth Wright's against typhoid and paratyphoid—the well known T.A.B. vaccine Haffkine's against plague and others (c) the injection of poisonous toxins as in the production of therapeutic antisera in horses and (d) the use of specially prepared toxins, called *toxoids* such as toxin-antitoxin mixtures formal toxoid or alum precipitated toxoid which achieve their end without giving severe toxic reactions.

Such acquired immunity takes a little time to develop usually about a week but it persists for a long time varying with the disease—for example in diphtheria it is permanent with T.A.B. vaccine it lasts for about two years in cholera about a year while in some diseases it lasts but a few weeks.

**Passive Immunity** is a temporary protection conferred upon man or animals by introducing into the circulation a supply of antibodies manufactured by a process of active immunisation in a horse or by a human patient while convalescent from disease. The familiar anti-tetanic anti-diphtheritic and anti-gas gangrene sera are examples of the former while antisera for measles whooping-cough and scarlet

fever illustrate the latter. Their effect is immediate but transient in duration.

**Mechanism of Immunity**—We refer to antibodies but we are ignorant of many of the processes concerned in their production. Certain types of antibodies are described.—

1. **Antitoxins** whose action is essentially a neutralising one.
2. **Lysins** which break up not only bacteria but cells of the body e.g. red blood cells.
3. **Agglutinins** which cause bacteria to clump thereby reducing their potency and exposing them to a more intensive attack.
4. **Precipitins** with a similar action.

**Clinical Applications.**—A. **DIAGNOSTIC**—The complement fixation tests for syphilis (Wassermann reaction) gonorrhoea and other diseases are based upon antibody reactions. The agglutination properties of the enteric group of organisms is made use of as a test (Widal) while the intradermal injection of vaccine or toxin has given us tests for scarlet fever (Dick) diphtheria (Schick) for tubercle (Mantoux) and many others.

B. **THERAPEUTIC**—Antitoxic sera are used in the treatment of diphtheria tetanus scarlet fever bacillary dysentery and snake bites. Anti bacterial sera are used to combat pneumococci meningococci and anthrax bacilli.

A **vaccine** is made by suspending living organisms in saline estimating their number per cubic centimetre and diluting to a convenient dosage. The bacteria are then killed either by heat formalin or other anti-septic. Prophylactic vaccines are of the very greatest importance in producing immunity but their value as therapeutic agents in the presence of active disease is almost negligible.

## ANAPHYLAXIS

This curious phenomenon is closely related to although superficially completely at variance with immunity and was discovered accidentally by Richet during researches into certain toxic substances. If a solution containing a foreign protein for example horse-serum is injected into an animal a change occurs whereby the subject is rendered highly sensitive to any further injection of this particular protein. Should a second dose be given fourteen or more days later the animal rapidly becomes gravely ill and may die. Several factors influence both the occurrence of anaphylactic shock and its severity. The second or activating dose need be quite small but the larger it is the more severe will the symptoms be. The route by which it is administered is important. Ingestion by mouth is harmless subcutaneous injection gives a moderate reaction intravenously its effects are very severe and the intrathecal method gives the gravest results of all. The time interval between the two injections is important just as immunity takes some days to develop so does the anaphylactic state indeed they go hand in hand. The hypersensitivity persists for many months and slowly disappears as do the antibodies of an immune serum. F



the nature of the protein does not matter egg albumen vegetable proteins grass pollens etc. all produce the result. The reaction however is specific. Anaphylaxis therefore is a condition of sensitivity produced either naturally or by the injection of a protein.

### ANAPHYLAXIS IN MAN

In human pathology this rarely occurs except in association with the use of antitoxic sera either in prophylaxis or treatment and in the reported cases are concerned with tetanus. If a patient receives an injection of antitetanic serum some months after a previous violent symptom and even death may follow. Acute anaphylactic shock is characterised by mental distress dyspnoea cyanosis collapse. In man death is fortunately a rare event. It can be appreciated how immensely important the subject is in time and how essential it is that every injection should be entered in the patient's case paper. There is one type of individual subject to anaphylaxis without a previous injection viz. the person who is sensitive to horse-protein and suffers from so-called horse asthma.

**Desensitisation.**—At any time but especially in war the indication for an injection of an antitoxin in a patient known to be or suspected of being sensitive may override all other considerations. In such cases the patient is first tested by giving 0.1 c.c. of serum intradermal. If no erythema or urticaria develops within forty minutes the venous injection can be given. If a reaction occurs the patient is desensitised and two methods are available.

1. **NON URGENT CASES.**—A dose of 0.025 c.c. of serum diluted with saline is given subcutaneously and then is doubled every half hour. When 1 c.c. has been reached 0.1 c.c. of serum diluted with saline is given intravenously and again this is doubled every half hour. 25 c.c. of serum has been given in a tedious but safe method.

2. **URGENT CASES, e.g. tetanus.**—5 c.c. of serum are diluted with 50 c.c. of saline and intravenous injections of this mixture are given as follows—first 1 c.c. followed four minutes later by 3 c.c. then four minutes later by 10 c.c. two minutes later by 25 c.c. after which the full dose of undiluted serum may be given. All injections are given slowly and stopped immediately any untoward symptoms occur.

**Serum Sickness.**—An anaphylactoid phenomenon follows the administration of a considerable number of non-sensitised people upon a single injection of antitoxic serum. Although not dangerous this serum sickness is exceedingly alarming to the patient. After about one week to ten days itching and urticaria of the skin suddenly appear and in more severe cases the urticaria may assume the giant form and there may be swellings of internal mucous membranes with dyspnoea hæmorrhages and effusion into joints etc.

**Allergy.**—Some individuals have a natural susceptibility to certain proteins or they may suddenly acquire it. The most familiar examples are foodstuffs oysters crabs and lobsters certain fruits such as strawberries and certain vegetable proteins amongst which the grass proteins are the most common.

which produce asthma are prominent. Allergy is more related to medicine but in different sections of this book reference will be made to this condition.

**Treatment of Anaphylactic States.**—Severe cases are treated by intramuscular injection of 5 to 8 minims of a 1:1000 solution of adrenalin. Atropin  $\frac{1}{16}$  gr subcutaneously and solutions of calcium chloride intravenously are also used.

A. F. PORRITT

R. M. HANDFIELD-JONES.

## CHAPTER III

### NON-SPECIFIC INFECTIONS

**T**HE differentiation between specific and non specific infection is admittedly based upon somewhat slender grounds but it does serve a useful purpose in clinical teaching.

Non specific infections are those produced by many organisms which show no particular predilection for any special tissue and produce different results under varying conditions. The organisms chiefly concerned in human pathology are the staphylococci and streptococci.

Staphylococci are Gram positive aerobic but facultative anaerobic and non motile cocci which divide in any plane to form clusters which are likened to bunches of grapes or groups of small shot. They give rise to a hemolysin, a leucocidin and an exotoxin. They liquefy gelatin on culture and ferment mannito. They are classified according to the colour of their colonies on culture media. *S. aureus* (golden), *S. albus* (white) and *S. citreus* (yellow). The aureus strain is the most pathogenic and citreus is purely saprophytic.

Streptococci are Gram positive aerobic but facultative anaerobic and non motile cocci which grow in chains the length of which varies but remains constant for each strain. Their classification into groups, subgroups and strains is of purely bacteriological interest but one primary classification is of surgical importance. This is based upon the reactions of streptococci when grown upon a blood-agar culture. One group produces colonies surrounded by a clear halo due to clearing of the medium by hemolysis of the red cells, a process called  $\beta$  hemolysis. These are hemolytic streptococci. A second group has colonies surrounded by a zone in which the colour is changed to green (a hemolysis) and these organisms are known as *S. viridans*. A third class produces no change—a non hemolytic streptococcus.

In surgical practice we regard the hemolytic streptococci as being among our most sinister opponents and many of the most severe and fulminating infections are due to them.

The lesions produced by staphylococci and streptococci are many and varied and we shall classify them as localised, diffuse and generalised.

### LOCALISED INFECTION

#### ACUTE ABSCESS

The pathology of suppuration has been described in detail in Chap. I p. 2.

The clinical picture of an acute abscess may be considered under the headings local and general.

1 *Locally* an area showing all the classical signs of inflammation starts to soften. This stage is preceded by an increasingly hard and brawny swelling with marked surrounding oedema. In deep-seated abscesses this condition may be all that can be detected but as pus forms and approaches the surface the presence of fluid in the swelling is indicated by eliciting fluctuation. By this is implied the feeling of a fluid wave when the swelling is compressed by two fingers of one hand and lightly palpated with the index of the other. It should be remembered that this sign of fluctuation is given by some soft solids such as fat and muscle particularly when the latter is palpated across the direction of its fibres. On the other hand fluid may be present in a cavity under such tension or the walls may be so thick that it feels hard and it is impossible to elicit fluctuation.

The pain of an abscess is throbbing in character and varies in intensity according to the site. Two factors are of importance the sensory nerve supply to the part concerned and the degree of tension under which the pus is held. Occasionally an abscess may produce specific signs from pressure on surrounding structures but the classical picture is throbbing pain in an area of inflammation with definite brawny oedema ultimately showing fluctuation.

2 *Generally* the patient is feverish with a moderately high fluctuating temperature. The absorption of toxins particularly in the early stages may be so marked as to affect the heat centres in the brain and produce a rigor or shivering attack. At the same time a typical change will be found in the blood. A leucocytic count well above 12 000 cells per cmm is normally found. The increase chiefly affects the polymorphs.

**Treatment of Acute Abscess.**—This may be most simply summarised as incision and drainage. Once the presence of pus has been diagnosed the correct treatment is to evacuate it. In superficial abscesses the incision should be sufficiently large to ensure adequate drainage and where necessary gentle exploration of the cavity with a finger prevents secondary loculi being left undrained. It should be made if possible at the most dependent part of the abscess to allow satisfactory gravitational drainage and placed in such a direction that muscular movements in the neighbourhood do not tend to close it. If dependent drainage is not possible counter drainage through unaffected tissue must be instituted. Having opened the abscess and explored the cavity all obvious sloughs should be removed and either a rubber tube or occasionally a gauze wick placed in the evacuated space to ensure adequate drainage. The whole area is then covered with a sterile dressing to prevent contamination from the outside with secondary organisms. The dressing often requires to be applied with some pressure as it is usual for an abscess cavity to ooze a considerable amount of blood in the early stage after opening owing to the relief of pressure on the walls when these contain many congested thin walled vessels.

If an abscess is deep-seated or in a particularly dangerous position, e.g. axilla or neck where there are many vital or important structures in the neighbourhood it should be opened by what is known as

*Hilton's method* This consists in a simple skin incision through which is thrust into the abscess cavity a pair of sinus forceps or closed artery forceps. On opening the blades a sufficient aperture can be made to evacuate the pus and insert a drainage tube.

Should the infecting organism be sensitive to penicillin an entirely different method may be tried and in some cases may give excellent results and avoid an incision. The overlying skin is sterilised and medium sized exploring needle is made to enter the abscess the pus is removed by aspiration and a small quantity of penicillin solution (4 to 11 c.c.) injected. This is repeated every twenty-four hours during which injections of penicillin intramuscularly are being given in the usual way (see Chap. VI).

The remaining essential in the treatment of an abscess is rest and this should be obtained by bandaging splints etc. The general treatment of inflammation (p. 9) applies in all details to that of abscess.

### CHRONIC ABSCESS

A chronic abscess is most commonly due to tuberculous infection (cold abscess) and is considered in a later section (p. 41). A certain number are the result of pyogenic organisms in which case there has been either of low virulence in the first place or left behind after treatment either natural or surgical of a pre-existing acute abscess. This is commonly the case in bone infections. Pathologically there is the formation of pus with the minimum of inflammation clinically fluctuation and perhaps slight pain without the signs of inflammation.

In a chronic pyogenic abscess it is unusual to find any but a very few attenuated atypical organisms either in the pus or in the walls of the cavity. In contradistinction to this the wall of a tuberculous abscess cavity is the most usual site in which to discover the offending organism. The treatment of the specific type is considered later (Chap. XLVIII). A chronic pyogenic abscess requires incision removal of slough and granulation tissue and drainage just as does the acute variety.

### SINUS AND FISTULA

Many non-specific chronic abscesses are however clinical entities owing to their persistent connection with a surface either the skin or some internal cavity. Such connections which are really tubular ulcers are either blind at one end or complete via the abscess cavity from one surface to another. The former is termed a sinus, the latter a fistula. Such tracks are lined with granulation tissue and later even with actual epithelium and surrounded by a zone of fibrosis. The persistent non-closure of a sinus or fistula may be due to many causes amongst which may be mentioned (1) inadequate preliminary drainage of an abscess (Fig. 4) (2) foreign bodies infected cellular debris especially bone fragments or catgut ligatures at the bottom of the track (3) continual secondary infection from neighbouring structures as in the case with rectal and urinary fistulae (4) want of sufficient rest to the part (5) epithelialisation of the track and

excessive fibrosis around it (d) specific infection especially by tubercle or syphilis (e) the development of a neoplasm at the affected site (h) general constitutional causes and (i) union between an internal mucous membrane and the skin

The treatment of a sinus or fistula varies according to its position but in general it may be said that where possible e.g. with a foreign body the cause should be dealt with and a residual chronic abscess adequately and efficiently drained. The track itself may be scraped and cauterized or preferably excised complete the resultant wound being allowed to granulate up from the bottom either with or without light gauze packing. Radiant heat and infra red light greatly assist this process. As much rest as possible must be secured and general treatment instituted.

In cases in which such long-continued suppuration persists certain general changes take place in the patient due to the constant absorption of small doses of toxins into the blood stream. The so-called hectic fever is the outward and visible sign of this chronic toxemia. The patient has a constant rise of temperature in the evenings and at this time feels well. As the temperature falls towards morning often to below normal sweating is profuse and exhaustion is felt. Gradually anemia and wasting become evident and the condition if untreated may lead to a fatal issue.

It is in such patients that amyloid disease occurs. Its appearance is an indication for radical treatment as soon as possible. If the suppurating focus is in a limb amputation may be the only means of saving life and elsewhere as radical an excision as possible should be performed.

**BOILS (FURUNCLES) AND CARBUNCLES**—A boil is an acute abscess originating in the infection of a hair follicle or submucous gland usually by the staphylococcus. A carbuncle is a more diffuse infection of the subcutaneous tissues leading to the formation of a series of inter communicating abscesses.



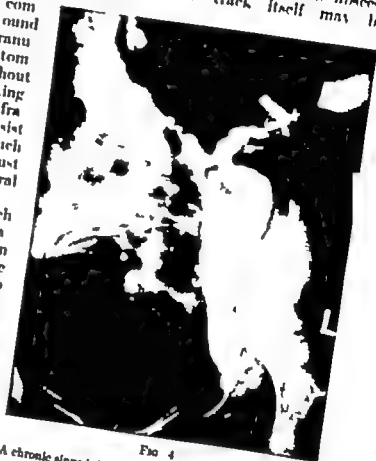

FIG. 4  
A chronic sinus infected with lipiodol to show its extent.

*Hilton's method* This consists in a simple skin incision through which is thrust into the abscess cavity a pair of sinus forceps or closed artery forceps. On opening the blades a sufficient aperture can be made to evacuate the pus and insert a drainage tube.

Should the infecting organism be sensitive to penicillin an entirely different method may be tried and in some cases may give excellent results and avoid an incision. The overlying skin is sterilised and a medium sized exploring needle is made to enter the abscess. All the pus is removed by aspiration and a small quantity of penicillin solution (4 to 6 c.c.) injected. This is repeated every twenty four hours during which injections of penicillin intramuscularly are being given in the usual way (see Chap. XI).

The remaining essential in the treatment of an abscess is rest and this should be obtained by bandaging splints etc. The general treatment of inflammation (p. 9) applies in all details to that of abscess.

### CHRONIC ABSCESS

A chronic abscess is most commonly due to tuberculous infection (cold abscess) and is considered in a later section (p. 41). A certain number are the result of pyogenic organisms in which case these have been either of low virulence in the first place or left behind after the treatment either natural or surgical of a pre-existing acute abscess. This is commonly the case in bone infections. Pathologically there is the formation of pus with the minimum of inflammation clinically fluctuation and perhaps slight pain without the signs of inflammation.

In a chronic pyogenic abscess it is unusual to find any but a very few attenuated atypical organisms either in the pus or in the walls of the cavity. In contradistinction to this the wall of a tuberculous abscess cavity is the most usual site in which to discover the offending organism. The treatment of the specific type is considered later (Chap. XVIII). A chronic pyogenic abscess requires incision removal of slough and granulation tissue and drainage just as does the acute variety.

### SINUS AND FISTULA

Many non specific chronic abscesses are however clinical entities owing to their persistent connection with a surface either the skin or some internal cavity. Such connections which are really tubular ulcers are either blind at one end or complete via the abscess cavity from one surface to another. The former is termed a sinus, the latter a fistula. Such tracks are lined with granulation tissue and later even with actual epithelium and surrounded by a zone of fibrosis. The persistent non-closure of a sinus or fistula may be due to many causes amongst which may be mentioned (1) inadequate preliminary drainage of an abscess (Fig. 4) (2) foreign bodies infected cellular debris especially bone fragments or catgut ligatures at the bottom of the track, (3) continual secondary infection from neighbouring structures as is the case with rectal and urinary fistulae (4) want of sufficient rest to the part (5) epithelialisation of the track and

excessive fibrosis around it (6) specific infection, especially by tubercle or syphilis (7) the development of a neoplasm at the affected site (8) general constitutional causes and (9) union between an internal mucous membrane and the skin

The treatment of a sinus or fistula varies according to its position but in general it may be said that where possible e.g. with a foreign body the cause should be dealt with and a residual chronic abscess adequately and efficiently drained. The track itself may be scraped and cauterised or preferably excised complete the resultant wound being allowed to granulate up from the bottom either with or without light gauze packing. Radiant heat and infra red light greatly assist this process. As much rest as possible must be secured and general treatment instituted.

In cases in which such long-continued suppuration persists certain general changes take place in the patient due to the constant absorption of small doses of toxins into the blood stream. The so-called hectic fever is the outward and visible sign of this chronic toxæmia. The patient has a constant rise of temperature in the evenings and at this time feels well. As the temperature falls towards morning often to below normal, sweating is profuse and exhaustion is felt. Gradually anæmia and wasting become evident and the condition if untreated, may lead to a fatal issue.

It is in such patients that amyloid disease occurs. Its appearance is an indication for radical treatment as soon as possible. If the suppurating focus is in a limb amputation may be the only means of saving life and elsewhere as radical an excision as possible should be performed.

**BOILS (FURUNCLES) AND CARBUNCLES**—A boil is an acute abscess originating in the infection of a hair follicle or submucous gland usually by the staphylococcus. A carbuncle is a more diffuse infection of the subcutaneous tissues leading to the formation of a series of inter communicating abscesses.



FIG. 4

A chronic sinus injected with lipiodol to show its extent.



**F Pelvis.**—Pelvic cellulitis is due either to wounds which penetrate to the loose areolar tissue of this region and are imperfectly drained or to infection which spreads either directly or indirectly from the various pelvic organs. Being a deep-seated inflammation local signs are at first absent but the constitutional reaction is marked. In due course a tender mass will be felt per rectum or per vaginam and ultimately pus may track to the surface (either above Poupart's ligament or into the perineum) or burst into one of the internal organs or peritoneum. Secondary venous thrombosis with subsequent pyæmia is by no means uncommon. Adequate drainage once suppuration has occurred is the essential treatment.

## GENERALISED INFECTION

### SEPTICÆMIA

SEPTICÆMIA is the condition which results when the circulation becomes flooded with bacteria due either to the failure of local natural defensive reactions at the site of infection or to delayed or inadequate treatment. Once in the blood stream the organisms proliferate therein and in a true case of septicæmia can always be found in blood cultures. A minor degree of this state of affairs in which organisms are present but do not multiply in the blood is known as bacteræmia and is rather the expression of an overflow from the local focus of infection than a true blood infection. Clinically the two conditions may often be indistinguishable.

Streptococci especially the hæmolytic types are by far the commonest cause though staphylococci may also be found as well as many of the so-called specific organisms such as *Pneumococcus*, *B coli*, *B pyocyaneus*, *Gonococcus*, *B Welchii*, *B pestis*, *B anthracis* etc.

The actual site of infection may be very obvious as in the case of gangrene of part of a limb or a large area of cellulitis but may on the other hand quite frequently be almost indistinguishable. It is well known that seemingly harmless small wounds, scratches or pricks may give rise to a fatal septicæmia. The wounds from post mortem examinations and septic operations are notable examples.

Clinically septicæmia is usually initiated by a severe rigor which is seldom repeated. The temperature except in the worst cases when it is subnormal rises to a considerable height (104° to 105° F) and remains about this level. The pulse is fast and weak and the heart becomes dilated hæmic murmurs often being present. The skin is dry and hot and may show multiple petechial patches (from hæmolysis) or even an erythematous desquamating rash. The tongue is parched and furred. Thirst is insatiable but the appetite disappears. Diarrhœa is more common than constipation the stools often being streaked with blood and mucus. The urine also contains blood and albumen and is scanty and highly coloured. Leucocytosis is well marked except in the worst cases. Restlessness and sleeplessness soon pass into active delirium and unless treatment is successful coma will ensue and death occur in less than a week.

Post mortem changes are quite distinct. Rigor mortis is late and slight but decomposition and post mortem lividity rapid and marked. The blood is very dark and coagulates slowly. Serous cavities contain small quantities of blood stained fluid and subendothelial petechial hæmorrhages are very typical. The pleura, peritoneum, pericardium and lining of major vessels are very typical. The spleen is enlarged soft and friable and like the liver and kidneys shows definite cloudy swelling. The lungs are congested and oedematous.

**Treatment.**—The local focus should be either excised or thoroughly cleaned and adequately drained. Amputation may be indicated.

Rest in bed is of course essential and ample fresh air a good nourishing diet stimulants (especially alcohol) and soporifics must be provided. To ensure an adequate intake of fluids it should be a routine to give 7 to 8 pints of 10 per cent glucose saline daily either by the intravenous (continuous drip method) or rectal routes (Figs 5 and 6). Penicillin is a specific remedy for many cases of septicæmia as the majority of responsible organisms are susceptible to the drug in some cases sulphadiazine will be equally efficient. In the remainder a specific antitoxin will often be available.

A chronic form of septicæmia is described although this is probably rather a bacteræmia and often due to a less virulent strain of streptococcus (e.g. *S. viridans*). The clinical picture is milder in degree but the ultimate result in the absence of discovery and adequate treatment of the source of infection is equally fatal.

### SAPRÆMIA

Sapræmia is synonymous with toxæmia and implies a condition in which the blood is infiltrated either with poisons actually manufactured by organisms at the site of infection (e.g. tetanus and diphtheria) or by the toxic protein by products produced in the infected focus by the proteolytic action of saprophytic bacteria. The organisms themselves remain localised by natural protective barriers to the site of infection. Blood cultures are therefore negative.

The individual powers of resistance of the patient as well as the virulence of the attacking organism will cause considerable variation in the clinical picture. Naturally the more diffuse forms of inflammation and the infection of large organs or cavities will produce more marked symptoms. It should be remembered however that quite small collections of pus if retained under tension will lead to severe toxæmic reactions.

The clinical picture is practically identical with that of septicæmia although there may be no rigor at the onset. High temperature, rapid pulse, dry skin and tongue, anorexia and thirst, constipation, headache and delirium are the chief manifestations. The general resistance being maintained to the greatest possible extent by such measures as have been described in connection with septicæmia. The administration of copious fluids is of the utmost importance.

## CHAPTER IV

### SPECIFIC INFECTIONS

#### TETANUS

**T**HE *Clostridium tetani* is a rod-shaped bacillus  $5\ \mu$  in length, it is Gram positive, strictly anaerobic and possesses numerous flagella in spite of which it is only feebly motile. It is not easy to cultivate giving a scanty surface growth in which after forty-eight hours the bacilli exhibit their characteristic terminal spores, from which the name "drum stick" is derived.

Tetanus bacilli do not invade the body but being implanted in a wound they multiply *in situ* and develop a powerful exotoxin. This toxin is absorbed by motor end plates in the recesses of the wound and passes up the axis cylinders to the anterior horn cells in the spinal cord. If produced in great quantities it may also be absorbed by the lymphatics and reach the blood stream from which it is taken up by motor end plates all over the body. Once in the cord toxin spreads up the anterior horns until it reaches the vital centres in the medulla. In fatal cases the post mortem findings are practically negative. Degenerative changes may be present in the anterior horn cells and in those of the pons and medulla.

The spores are resistant to heat, desiccation and chemical antiseptics and the organism therefore has the power of living latent for many years. Both spores and bacilli washed free of toxin can be injected without producing any evil result but any factor which damages tissue be it a concomitant infection, injury or necrosis of tissue will provide the necessary pabulum for activation of both spores and bacilli and tetanus develops. This latency is of great surgical importance in that a secondary operation upon a wound or scar in a patient showing no signs of tetanus may precipitate an attack.

The type of wound which favours tetanus is of two kinds either a lacerated wound with much tissue damage or a puncture with little or no drainage. The bacilli are found in large numbers in cultivated soil and in the intestinal canal of horses, so that people coming in contact with arable land and horse excreta are prone to tetanus if they sustain either of the above types of injury. In connection with the latter street accidents in towns must always be regarded with suspicion. In war fighting is so often over highly manured country that the incidence is high and for this reason every wounded man receives a prophylactic injection of specific antitoxin.

The incubation period varies from four to twenty-one days and has an important bearing upon prognosis. The longer the interval between infection and the onset of symptoms the more favourable the outlook.

## CLINICAL TYPES

Several varieties are described —

1 **Acute Tetanus** with a very short incubation period a rapid onset of severe symptoms and a fatal result

2 **Delayed Tetanus** with an unusually long delay in the onset of symptoms which are mild and the prognosis is good

3 **Chronic Tetanus** when an old wound is reopened and symptoms develop

4 **Local Tetanus**, in which only those muscles around the wound are involved. This is due either to a slight production of toxin or to the effect of antitoxin.

5 **Cephalic Tetanus**.—Infection enters a wound of the head and neck and affects cranial nerves. Incubation period is short spasms of the muscles of the head and neck predominate and the prognosis is very grave

6 **Tetanus Neonatorum** is due to infection of the umbilical cord at birth. It is accompanied by jaundice and is inevitably fatal

7 **Operation Tetanus**, in which infection comes from spores embedded in catgut ligatures and sutures

8. "Fourth of July" Tetanus, so named in America where on this date fireworks are in great demand. Bacilli are present in the wads and padding (often made from hoofs or hair of animals). In this country percussion caps for toy pistols have a similar effect

9 **Tetanus "Hydrophobus"** in which symptoms are largely pharyngeal and the clinical picture somewhat resembles that of rabies

## CLINICAL PICTURE

An attack is ushered in with vague indefinite prodromal symptoms. Stiffness of the muscles around the wound with occasional twitchings may be the first warning or the stiffness may be in the posterior muscles of the neck. Soon this is followed by similar signs in the jaw muscles which are affected by violent spasms the masseter with the temporal groups giving the characteristic trismus (*lockjaw*). Muscles of the neck, of the anterior aspects of thorax and abdomen of the back and of the limbs follow in that order. The hands are the last parts to feel the effects of the toxin. The condition is essentially a primary tonic contraction of the affected muscles and the spasms may last from a few minutes to several hours. In severe or progressive cases there may be superimposed a secondary clonic spasm which gives rise to certain well recognised positions: *opisthotonos* when the back is arched off the bed (and the rectus abdominis may be ruptured) *emprostotonos* in which the reverse position is taken up *pleurothotonos* when the body is bent to one side or other typically to that of the original injury

A further characteristic spasm is that of the facial muscles producing the horrible fixed grin, known as *risus sardonicus*. All these contractions are agonisingly painful and their repetition leads to great



cent free oxygen powder (supplied by Laporte & Co, of Luton Beds) and this is gently syringed into every part of the wound the remainder of which is loosely packed with gauze impregnated with the cream

3 All possible stimuli likely to excite spasms should be avoided and for this reason a perfectly quiet darkened room with careful and silent nursing and the minimum of interference is essential. Cole has shown that avertin given per rectum in doses of 1 c.c. per kilogram of body weight controls spasms well. Other drugs used are nembutal, chloral paraldehyde or even morphia.

Recent evidence has shown that tubo-saurine is a most valuable adjunct to treatment. It allows the moving feeding nursing and medical examination of the patient without the need of sedatives.

Mynacesin has also been used with similarly good results.

4 As much nourishment as possible should be given. As a rule only fluids are acceptable and trismus may make it impossible to give it in any other way than rectally. If feasible a Ryle's tube should be passed through the nose into the stomach and left *in situ* for regular feeding.

Attention must be paid to the bladder as retention occurs in a number of patients.

## GAS GANGRENE

Gas gangrene results from a group of organisms and not from any single bacterium as does tetanus. They fall into two classes: those that ferment sugars and others that break down proteins. All belong to the type—*Clostridia*.

The sugar-splitting group (saccharolytic) include *Cl. welchii*, *Cl. septicum* (vibrio septicum of the French) and *Cl. oedematiens* while the proteolytic representative is *Cl. sporogenes*.

*Clostridium welchii* is the most important and is here described as typical of the saccharolytic group. It is a large Gram positive bacillus, short, stumpy and square ended, is non motile and produces spores only under special conditions. It ferments all hexoses and starch and in so doing develops large quantities of gas. A milk medium shows a characteristic change—the so-called 'stormy clot'. It produces a powerful soluble toxin which has a specific effect upon cardiac muscle and against which an antitoxin can be prepared.

*Cl. sporogenes* has no great pathogenicity but is usually associated with *Cl. welchii* whose action it accelerates and accentuates to a marked degree. It is a Gram positive bacillus and is actively motile. It splits sugar to a slight degree but decomposes meat with the production of a foul-smelling gas.

All these organisms are anaerobic and the wounds which favour their development are similar to those in tetanus. Essentially gas gangrene is a disease of muscle; other tissues such as subcutaneous fat and fascia may be affected—gas gangrene cellulitis—but only in muscle does this infection assume its formidable character. Involved

muscles change their colour becoming a dull brick red (Fig. 1) and lose their contractility. Their fibres and bundles are separated from their sheaths being surrounded by a clear space full of gas. In this way infection spreads rapidly up a muscle which is killed partly by the bacterial toxins and partly by deprivation of its blood supply from gaseous distension of its sheath. In such a dead muscle bacilli multiply in large numbers the vessels are thrombosed and the whole area is converted into a dead mass exhibiting gas crepitation. The discharge is not purulent but sanious containing many bacteria and few leucocytes and emits so pungent and characteristic an odour that the diagnosis can be made upon that sign alone.



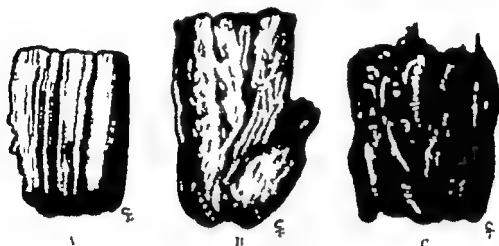

FIG. 3

## Gas gangrene

A, normal muscle; B, "red death"—note the cavitation by bubbles of gas;  
C, "black death."

(*Surgery of Modern Warfare.*)

Gas gangrene varies somewhat in its manifestations. The foregoing description is typical of most infections in which there is a reasonable expectation that energetic treatment will save the patient's life and possibly his limb also. Less commonly in very severe injuries especially when the main vessels of a limb are damaged massive gas gangrene of the whole limb supervenes and the outlook is hopeless. In such cases a gas gangrene septicæmia is likely to usher in a fatal ending and at post mortem bubbles of gas will be found in almost every organ notably the spleen and liver.

**Types of Wound.**—We have shown that wounds prone to gas gangrene are similar to those in tetanus viz. lacerated wounds with much tissue damage and punctures with little or no drainage. The close association of gas gangrene infection with devascularisation of a limb or part should be borne in mind. It has been our experience in peace time that another injury liable to this infection is one in which an extensive flap of skin has been widely raised from the underlying deep fascia with extensive rolling but without much muscle damage. In war military casualties present a high incidence of gas

gangrene and during the bombing of Britain we found a high proportion of bomb wounds containing *C. welchii*. In many of these cases contamination had been by the dust and powder of house debris and not street refuse.

There is yet another type of gas infection which may be termed autogenous gas gangrene. Wounds of the buttock and perineum in which gross or unsuspected damage to the rectum is a complication sometimes develop an acute infection from organisms normally present in the faeces. Similarly in rare cases faecal soiling of the abdominal parietes during operations for intestinal obstruction may have the same unhappy effect.

### CLINICAL PICTURE

The incubation period varies between twenty-four hours and a few days but is usually short. During the first few hours the wound appears to be progressing normally and the patient is recovering from the shock of the accident when with little or no warning an acute cellulitis and a general septicæmia develop. Slight tension on the stitches eversion and pallor of the edges and an absence of any but a slight watery discharge are introductory signs. The parts rapidly become very swollen and gas crepitus can be elicited. When the wound is reopened a foul-smelling serous discharge pours out, the subcutaneous tissues are seen to be dirty grey or black and the muscles are swollen, emphysematous and of a dull glazed brick-red colour which later changes to green and then black. The skin is at first bright red, but then becomes dusky, deep purple and finally black.

In the early stages if gas gangrene is suspected but no crepitus can be appreciated an X-ray photograph may be of great assistance as the bubbles of gas are plainly visible in the films.

Prognosis in the majority of patients is quite hopeless unless active treatment is undertaken at the outset. There are however less acute cases which respond to local treatment and in which the toxæmia is not severe. In these patients temperature is moderately high, there are rigors and vomiting and a single group of muscles will be found affected. The toxæmia in fulminating cases is so great that the temperature is subnormal, the face pale and haggard, the tongue dry, brown and furred and vomiting, delirium and coma usher in the fatal ending.

Gas gangrene more than any other complication of wound infection serves to point the moral that no ancillary methods will make amends for neglect of meticulous primary surgery.

### TREATMENT

**A. Of the Primary Wound.**—The general principles of immediate wound treatment are laid down on pp. 127-130 and a faithful adherence to them will lead to a reduction of clinical gas gangrene to very small proportions.



**B Suspected Gangrene**—If at any time the slightest suspicion of gas infection arises the wound must be reopened and thoroughly inspected in its every extension. Should no gas be found nothing more need be done except to powder every surface and recess with penicillin powder pack lightly with vaselline gauze insert no sutures and immobilise in a divided plaster of Paris.

**C Of an Established Infection** Here we are faced with the problem of conservative surgery or amputation. We can distinguish between four forms or degrees of lesion (a) local infection of the wound and its immediate surroundings (b) infection of a single muscle or group of muscles (c) generalised spreading gas gangrene of the limb and (d) a severe infection complicated by compound fracture or division of the main vessels. Clearly the last two demand immediate amputation as a life-saving measure while the first group are ideal for thorough excision and immobilisation. It is the second class which gives such anxiety and calls for a nicely balanced judgment. Attempts to save the limb may lose a life and some amputations will be performed when excision would have sufficed. If the infected muscle can be wholly removed and all damaged tissue excised conservative treatment is justified the wound being left widely open. It must be followed by the most unremitting attention to every aspect of the patient's condition.

**D Chemotherapy**—The value of penicillin in the treatment of gas gangrene has been proved by a mass of evidence from both military and civilian casualties. (as organisms are shown to be highly sensitive and its importance both as a prophylactic and therapeutic agent has been fully demonstrated. Methods of its use are described in Chap. VI.

The clostridia of gas gangrene are also sensitive to the sulphonamide drugs which may usefully be administered orally in combination with penicillin therapy.

**F Antitoxin**—The prophylactic use of specific serum rests upon less solid foundations than that in tetanus.

In the presence of an established infection large doses of intravenous serum are administered along the same lines as in tetanus but in view of the success of penicillin serum therapy will probably be considered only as a second but necessary line of defence.

In all cases it is necessary to supply ample fluids preferably by the intravenous route. Six pints of fluid should be given every twenty-four hours this amount including 2 pints of protein fluid. Blood itself is of very considerable value in the early stages.

The real hope of success in treating this dire infection lies in early and most meticulous surgery to which must be added all possible adjuvant measures. The success of such treatment is well exemplified by the figures for the campaign in Northern Europe (1944-45) in which only 287 cases were reported with a mortality of 22 per cent. Reports from other fronts and the civilian hospitals dealing with air raid casualties confirmed the success of these methods of treatment.

## TUBERCULOSIS

## ETIOLOGY

Tuberculosis is a chronic infection due to the tubercle bacillus and is responsible for more human deaths than any other disease namely 15 per cent. The organism belongs to the group of mycobacteria which on account of their staining reactions in the Ziehl Neelsen technique are also known as acid fast bacilli.

The bacillus was first discovered by Koch in 1892. It is a slightly curved rod about  $4\mu$  long aerobic non motile and difficult to stain and culture. It is surrounded by a lipid envelope which accounts for 25 per cent of its weight and for its powers of resistance and long life. Four types are recognised: avian, piscine, bovine and human, of which the first and second are non pathogenic to man.

Although both human and bovine bacilli produce similar lesions stain identically and grow under the same conditions they exhibit considerable differences in their virulence and cultural behaviour and especially in their relationship to their human host. On Dorset's egg medium the growth of each is somewhat different and this variation is markedly accentuated by the addition of glycerin to the medium. But their differentiation is more strikingly revealed by two biological tests: one upon rabbits and the other upon calves. If 0.1 cc of a recent culture is injected intravenously into a rabbit the human strain produces scanty and slight lesions whereas bovine bacilli lead to a fatal result within a few weeks. Similarly in calves a subcutaneous injection of human bacilli gives a small local reaction but rapid dissemination all over the body occurs with bovine organisms.

Of greater interest however is their relationship to the human being and statistics reveal a remarkable difference in the site of the lesions and the age of the victim. Bovine tuberculosis is rare after the age of 16 years in any part of the body below this age only the cervical and abdominal lymph glands show a higher incidence of bovine over human infection and only bones and joints are attacked in a reasonably high proportion (26 per cent) by the bovine bacilli. It is evident therefore that human tuberculosis is preponderantly an infection by the human strain of bacillus. Infection occurs in three ways: by inhalation, ingestion in milk and local invasion via a breach in the skin. This last is distinctly rare.

## MORBID ANATOMY

In the usual mode of infection bacilli enter the lymphatic system and so reach the nearest group of lymphatic glands. Here they may be held up or pass on into the venous system and so to the lungs. In a massive or virulent infection those that pass through the lungs will reach the systemic system and so become disseminated to distant parts of the body.

According to Muir the tissue reaction to the presence of the bacilli varies according to whether the patient is being infected for the first time or reinfected after a previous attack. In the first case the

contagious has an insidious onset some considerable time (even several years) after infection

Two clinical types are described —

(a) **Nodular Cutaneous Leprosy** and (b) **Anæsthetic Leprosy**

The **NODULAR** type is that usually seen in Eastern Europe. Bright red shiny spots which later become indurated occur in crops along the course of a cutaneous nerve. The arrival of each crop is heralded by a pyrexial attack. The skin over the nodules is hyperæsthetic and becomes roughened and pigmented later ulcerating or atrophying to leave a round septic surface. The nerves concerned are often palpable. Areas commonly affected are the face forearm and external aspect of the thigh. The lymphatic glands draining these areas may be enlarged.

The **ANÆSTHETIC** type occurs in the Far East and tropics. In this one of the main nerves of a limb (e.g. ulnar median peroneal saphenous) becomes excessively painful and the skin of its area of distribution anæsthetic. Trophic changes follow in due course bones being decalcified muscles wasted and skin smooth yellowish and parchment like. Ulceration and sepsis follow and deformities are horribly unsightly.

The disease is very chronic but prognosis has greatly improved with new treatment. Spontaneous cure has been reported usually after some acute intercurrent disease.

Treatment is by diaminophenylsulphone (dapsone or D.D.S.) which must be continued for one year. During this time there is a considerable field for amputations and plastic surgery in these cases. Wounds heal surprisingly well and well planned operations can do much to avoid the horrible deformities and disfigurements of the untreated patient. Lepers have always been segregated although this is quite unnecessary.

## ANTHRAX

The anthrax bacillus is one of the largest of the species 10 to 18  $\mu$  in length and 1 to 1.5  $\mu$  in breadth. It occurs in chains is non motile (ram positive and only forms spores outside the body. Its usual habitat is the intestinal canal of herbivora. Man is not in most cases particularly sensitive to its attack—the result being usually only a local lesion either on the skin in the lungs or the alimentary tract according to the method of infection. In animals (horses sheep cattle) it produces the so-called *splenic fever*.

**Clinically**—1 **RESPIRATORY TYPE** (Wool-sorters Disease)—The pathological changes in this type are those of a typical pleuro pneumonia the bacilli being found in the sputum.

2 **ALIMENTARY TYPE**—This is characterised by chronic diarrhoea and the passage of blood. Both this and the respiratory type are rapidly fatal.

3 **CUTANEOUS TYPE**—This is the lesion that is usually seen by the surgeon. There is an incubation period of a few hours to a week the latter being more common. A red pimple then becomes evident

on some exposed part (face or hands) which develops into an isolated painless papule. About the third day after its appearance vesicles are formed and the skin around has become dusky and indurated. The vesicles contain blood stained serum (not pus as the name malignant pustule would imply) and soon burst leaving an umbilicated scar with a blackish slough at the bottom. This scabs over and heals spontaneously in about a fortnight. But meanwhile the discharged fluid has infected the surrounding skin and so the process continues. The neighbouring oedema is sometimes so marked as to produce a characteristic white ring around the whole area. Occasionally this oedema spreads rapidly and may prove fatal by involving the larynx. More rarely still a true septicæmia develops which is invariably fatal.

The whole lesion is painless but itching is common. Neighbouring lymph glands however are swollen and tender and teem with bacilli.

**Treatment.**—Selazo's antitoxic serum prepared from the white ass or others produced from horses has given such good results that no local treatment is either necessary or desirable. It should be given in an initial dose of 200 c.c. followed by 50 c.c. daily. By this means the mortality of the skin lesion has been reduced to under 5 per cent. It is now known that anthrax is penicillin sensitive and evidence is accumulating to show that cutaneous lesions react favourably to this drug.

## DIPHTHERIA

DIPHTHERIA is an infectious and notifiable disease due to the Klebs-Loeffler bacillus. This is usually a long slender rod Gram positive non motile and beaded in appearance when stained. This irregularity is due to the presence of metachromatic granules which stain more deeply. Another characteristic feature in a film is the peculiar arrangement of the bacilli giving a pattern akin to Chinese letters. There is an incubation period of two to seven days. Locally the infection usually attacks the pharynx and larynx leading to a colliquative necrosis and the formation of the characteristic membrane. Surgically this is of importance as it may obstruct the respiratory passages and necessitate a tracheotomy. More rarely diphtheria affects the nose, conjunctivæ, external genital passages and open wounds.

As well as the local effect viz. the production of a tough adherent whitish membrane the bacilli manufacture an exotoxin which in the blood stream leads to generalised changes particularly in muscles (including the heart) and nerves. Hence post-diphtheritic paralysis may occur and require suitable treatment (see Chap XLIII). The muscles most frequently affected apart from the heart are the ocular palatal and extensors of forearm and wrist.

It is interesting that babies are immune to diphtheria the highest incidence occurring between the ages of 2 and 5. Some individuals are "carriers" of diphtheria bacilli without themselves being affected. Immunisation of all children should be made compulsory.

Treatment is by the specific antitoxin which is given in doses of

from 10 000 to 50 000 units and may be repeated once or twice as indicated

## GLANDERS

Glanders is a rare disease in man. It is caused by the *B. mallei* and affects chiefly the horse in which it presents both acute and chronic forms. As it is contagious man is secondarily infected via some abrasion of skin or mucosa on exposed parts and the disease is always acute. It is usually initiated by contact with the nasal discharge from an infected horse.

The *B. mallei* in many respects resembles the tubercle bacillus. It is a slender (gram negative) rod difficult to stain except by carbolfuchsin and best cultured on potato when it produces a characteristic yellow growth which later darkens to a chocolate tint.

Clinically there is an incubation period varying from two to three days to as many weeks—usually the former. The first signs are catarrhal inflammation of mucosa of mouth and nose together with the appearance of papular skin nodules. These develop rapidly into a crop of pustules which break down to form a ring of irregular ecchymatous ulcers the floors of which are covered by unhealthy slough and from which comes a foul blood-stained and infective discharge. Pathologically the lesion is an atypical infective granuloma.

Neighbouring glands are enlarged and tender and constitutional symptoms soon make their appearance. Pains in bones from osteo-periostitis are the most frequent symptoms and may be the first signs of the onset of the disease. Actual metastases occur and produce nodules in lungs, liver, spleen and kidneys. Muscular abscesses and venous thrombosis are common.

The mortality is very high, two out of three cases proving fatal.

The chronic form is seen only in the horse. This affects chiefly the lymphatic system giving rise to what are called "farcy pipes" and "farcy buds".

A vaccine termed mallein has been used both for diagnosis and treatment but its side-effects are so marked that it is really dangerous. Diagnosis can be established by injecting some of the suspected material from a skin lesion into the peritoneum of a guinea pig. In positive cases there is within twenty-four hours an acute inflammation of the tunica vaginalis (Strauss reaction) and fluid from this contains masses of bacilli which give a typical growth on potato.

Treatment is purely symptomatic. Excision is the ideal if the disease is recognised early enough, otherwise opening and curetting of the abscesses offers the best hope. This of course is combined with suitable measures to enhance the patient's general resistance.

## PLAGUE

PLAGUE is due to *B. pestis* first discovered in 1894. The disease which is now seen practically only in Asia apart from sporadic cases

is transmitted by one species of rat flea (*Cheops*) and flourishes in conditions of poor sanitation. There is an incubation period of four to five days the onset being accompanied by high temperature, headache and often epistaxis. Lymphatic glands (inguinal and axillary) enlarge in the bubonic type and occasionally suppurate. The skin is covered with petechial spots (plague spots). Four out of five cases die. More severe forms are termed pneumonic and septicemic and are invariably fatal. Buboes may need incision. Inoculation with vaccine (Haffkings) has been reported to do good.

## RABIES

This is a dire disease caused by a filter passing virus introduced into the victim by the bite of a mad dog. Infection has also been known to come from wolves, horses, cats, pigs and even birds. It is most commonly seen to-day in India. The tragedy of the disease lies in the length of its incubation period. What seems and is treated as a trivial injury at the time may lead months later, to a fatal issue. The incubation may be as short as twelve hours, is much more usually six weeks to two months and may be more than a year.

The clinical picture develops insidiously with feelings of malaise, chilliness and probably an aching in the original wound. Giddiness and a subjective feeling of terror follow and then appear the typical clonic rhythmical spasms affecting chiefly the muscles of deglutition and respiration. The fear of initiating a spasm accounts for the refusal to take liquids (hence the synonym 'hydrophobia') and the constant salivation. The temperature rises to great heights, the pulse becomes rapid and irregular, dyspnoea and hiccough supervene, the urine is loaded with albumen and a pre-terminal period of delusions amounting to mania lead within two to four days to a fatal issue. Post mortem examination shows very little, there being an occasional vascular thrombosis in the medulla, sometimes degenerative changes in the ganglion cells of the cranial nerves especially the vagus and usually the presence of the so-called 'Negri bodies' in the hippocampus and cortex.

Treatment is chiefly prophylactic. Hyperimmune serum should be given in any possible case and the suspected wound allowed to bleed freely and cauterised, venous occlusion to the limb being blocked as quickly as possible. Pasteur's vaccine made from an attenuated virus is the great specific and is effective for at least six months. Once the condition has developed treatment is only symptomatic. Massive doses of morphia are indicated and rectal feeding must be instituted.

## GLANDULAR FEVER

Infective Mononucleosis is an acute infection, the origin of which remains in doubt though there are some grounds for regarding it as a virus disease. It is characterised by pyrexia, headache, anorexia, nausea, sore throat which may be sufficiently acute to resemble

Vincent's angina a swelling of the spleen and lymph glands, partic in the neck. The blood picture shows a white cell count be 15 000 and 40 000 in which from 40 to 80 per cent of cell mononuclear lymphocytes. In addition the patient's blood develops an agglutinin to sheep's red blood corpuscles (Paul B test). Liver function is always impaired. These cases usually females present problems in diagnosis but general treatment leads a speedy recovery.

Antibiotics are of no value

## INFECTIONS DUE TO INTESTINAL BACILLI

### *B. COLI*

The *B. coli communis* is a normal inhabitant of the intestinal canal. It is a Gram negative motile organism with three to six flagella. It grows easily and produces gas and thin pus which by itself odourless. It is only when the bacillus descends the lumen of the testino that it becomes pathogenic. This however is very frequent and it is the commonest secondary infection in inflammations of intestinal canal e.g. appendicitis. It is also a frequent etiological agent in such diseases as cholecystitis, pyelitis, (chilorectal) abscess etc.

### *B. PROTEUS*

This is commonly found in the company of *B. coli* and like it is pathogenic outside its natural habitat—the intestinal canal. It is usually present in appendicitis, many infections of the lower urinary tract and abscesses secondary to spread of inflammation from gut. It is responsible for the particularly foul odour of so-called faecal pus.

### *B. TYPHOSUS*

This organism is responsible for typhoid fever. It is a short Gram negative bacillus with anything up to twenty flagella, motile but unlike *B. coli* produces no gas in culture. The chief means of differentiating it from similar organisms depend on the fact that it produces specific agglutinins in the patient's blood—this being the basis of diagnostic Widal reaction.

Infection is usually via polluted water but food, soil and direct contact are other less common sources. The organisms in the typhoid case reach the lymphoid patches of the lower ileum where they set up an inflammation which leads to mucosal ulceration and sometimes to severe intestinal haemorrhage or perforation. The initial clinical picture consists of headache, malaise, epistaxis, increasing pyrexia and the appearance of a characteristic rose-red rash. Another complication of surgical importance is the occurrence of thrombophlebitis either in the pelvic or femoral veins.

Detailed accounts of the disease and its treatment will be found in textbooks of medicine. The organism is particularly susceptible

## SPECIFIC INFECTIONS

choleraephilous. From the surgical viewpoint it should be remembered that the bacilli may be the etiological agent in cholecystitis, arthritis and osteitis.

## DYSENTERY

Bacillary dysentery is due to infection from contaminated water, food etc. by the Shiga and Flexner bacilli. Both these types are Gram negative and non motile. They are found during the disease in the intestinal wall, neighbouring glands and liver. The clinical picture is dominated by the excessive and continual diarrhoea which leads to marked dehydration and may be accompanied by severe haemorrhage.

Ulceration of the intestinal mucosa takes place and the ultimate result of this may bring the case into the sphere of the surgeon by perforation and subsequent peritonitis, stricture formation and secondary intestinal obstruction or a disseminated infection seen in skin and bones.

In tropical countries an acute attack of dysentery may closely simulate acute appendicitis. In rare cases dysentery bacilli may be the principal pathogens in a true appendicitis.

## B. PYOCYANEUS

This is a normal inhabitant of the intestinal canal but not usually present to any great extent. Occasionally its presence can be recognised by the peculiar blue green colour of the pus it produces. When found in sufficient quantity to be easily recognised the prognosis of the case is correspondingly worse. It is a motile flagellate (Gram negative organism). It may be seen every now and again in the discharge from a chronic bone sinus. It is highly susceptible to streptomycin.

## INFECTIONS DUE TO COCCI

### ERYSIPELAS

Erysipelas known many years ago under the more picturesque name of St Anthony's Fire or Roso is an infection of the epidermis or mucosa with a haemolytic streptococcus (*S. erysipelatus*). The acute inflammation so produced is in many respects similar to cellulitis but affects more superficial layers. Combined types are often seen (cellulocutaneous erysipelas) especially in lax tissues such as the eyelid or scrotum. The infecting organism obtains entry by some break in the surface epithelium though this may be so small as to be invisible.

Ninety per cent of cases occur in the face or scalp (facial or idiopathic type) the arms and hands account for most of the remaining 10 per cent. More uncommon but noteworthy sites are the umbilical cord (*E. neonatorum*), operation wounds, scrotum, mucosae of mouth, pharynx and larynx and vagina (puerperal *E.*).

Clinically there is an incubation period varying from twelve hours



to three days before the appearance of the typical rash. This is accompanied by marked general signs of fever due to the absorption of virulent toxins. Vague pains and headache are rapidly followed by rigors, occasional vomiting and a high temperature (103° to 105° F). The pulse is full and over 100, the tongue furred, thirst is complained of and anorexia, constipation, albuminuria and delirium complete a typical picture. The blood shows a marked leucocytosis.

Locally the rash is vivid red in colour and fades on pressure. The advancing edge which is irregular, raised and clearly defined shows all the signs of acute inflammation. Just beyond it the skin lymphatics are crowded with streptococci which induce a characteristic and marked lymphocytic reaction. As the rash spreads which it does fitfully, the centre of the affected area quickly fades but remains shiny. Pain is conspicuous by its absence and pus is never formed.

Occasionally vesicles and bullae are seen and as the infection dies down the skin desquamates, fine scales being shed. These scales and the occasional watery discharge from skin blebs are the only infectious elements in the disease. It is thus really only contagious but for this reason is a notifiable disease. Glands draining the affected area are usually enlarged and may rarely break down and form abscesses.

Spontaneous recovery takes place in two to three weeks but relapses are common. The mortality is about 5 per cent.

**Treatment.**—Patients must be strictly isolated to prevent the infection spreading. Treatment has been revolutionised by penicillin and the sulphonamide drugs which control the disease within a few hours.

The peculiarly beneficial effect of an attack of erysipelas on co-existent chronic infections (e.g. chronic ulceration and eczema, particularly of tuberculous or syphilitic origin) and on certain types of neoplasm has long been noted and led to the treatment of sarcomata by a bacterial emulsion containing *Streptococcus erysipellatus* (Coley's fluid). This is rarely used to-day.

### PNEUMOCOCCUS

This is a Gram positive encapsuled diplococcus usually found outside the cells of the organ or tissue affected and lanceolate in shape. It shows a marked propensity to attack serous membranes and hence apart from being the chief causal agent in lobar pneumonia it can produce pleurisy (empyema), peritonitis, meningitis, pericarditis, arthritis, otitis etc. Any of these infections may be sufficiently severe to lead to a widespread dissemination by the blood stream and a definite septicaemia.

Its pus is typically greenish white in colour and curdy in consistency.

Clinical signs and treatment are considered in descriptions of the various organs concerned (q.v.).

### THE TREPONEMATOSES

The term treponematoses includes all those diseases whose causative organisms are indistinguishable morphologically from *Treponema*.

*pallidum* the spirochete of syphilis. The most important of these is *SYPHILIS* (Chap. V) but the group also includes yaws, bejel and plata as well as those non venereal variants of true syphilis which are endemic in a few localities such as Bosnia in Yugoslavia and circumscribed areas in Southern Rhodesia, Bechuanaland and India where socio-economic conditions are at an exceptionally low level. Similar outbreaks of non venereal syphilis occurred in the seventeenth and eighteenth centuries in rural England and Scotland in certain remote districts where dire poverty and grossly insanitary conditions were the rule. The disease was then known as the Sibbens.

**YAWS** is a contagious disease caused by *Treponema pertenue* which in its early infectious stages occurs chiefly among children. It is widespread throughout the tropics of both hemispheres and like endemic syphilis favours communities who live in crowded insanitary conditions. The average incubation period is about two months. Its primary and secondary stages bear some resemblance to those of syphilis though the secondary skin lesions generally take the form of granulomatous papules with a characteristic raspberry like appearance. The face is frequently affected and plantar lesions are common and consist of painful fissured patches which are common causes of lameness and misery among barefooted children and adolescents. In the later tertiary stages skin and bone are affected in much the same manner as in syphilis but the disease does not attack the cardiovascular and nervous systems, neither is it transmitted prenatally from mother to child. Terramycin particularly has given dramatic results in treatment.

**BEJEL**.—This is a non venereal treponematoses which is widespread among certain Arab communities in Iraq. The early and late skin and bone lesions are similar to those seen in syphilis but as in yaws the cardiovascular and nervous systems are not affected. As far as is known prenatal infection does not occur.

**PINTA** is a non venereal contagious skin disease occurring mainly among children whose causative organism *T. carateum* is indistinguishable from *T. pallidum*. The disease is limited to the New World and probably existed among the Aztecs at the time of the Spanish conquest. Mexico and Colombia have a high prevalence but it also occurs in other parts of South and Central America. The lesions consist of slow growing scaly red papules which on healing fade to a slate-blue colour. Further fading takes place within a year or two leaving large unsightly patches of leucoderma.

The Wassermann and Kahn reactions of the blood become positive in all the treponematoses and each one of these diseases reacts well to treatment with penicillin.

## DISEASES DUE TO FUNGI

### ACTINOMYCOSIS

**Bacteriology**.—This infection is different from any that we have previously described. The causative organisms—*Streptothrix actinomyces*—belong to higher groups of bacteria, a characteristic of which is

face is chiefly affected. An indurated papule develops and slowly breaks down into a typically crusted ulcer. In the discharge from this the characteristic clear ovoid cells with well marked nuclei are found.

Treatment is by intravenous injection of a 1 per cent solution of antimony tartrate.

### MYCETOMA

Madura Foot is an affection due to an organism resembling actino mycosis. It occurs almost exclusively in the tropics in natives who go about barefooted. An indurated granuloma forms which slowly breaks down into a chronic abscess and this ultimately discharges a thin watery pus through multiple sinuses. There is little pain, no glandular involvement and no generalised spread. Iodides have no effect and local treatment is unavailing. The whole foot slowly becomes disorganised and amputation has to be resorted to.

## INFECTIONS DUE TO WORMS

### HYDATID DISEASE

This is the cystic stage in the life history of the *Tænia echinococcus* for which man acts as one of the intermediate hosts. The condition is fully described elsewhere (Chap. VI).

### TRICHINOSIS

Infection occurs by the ingestion of meat usually pork contaminated with the small round worm—*Trichina spiralis*. The worm escapes from the alimentary canal and is carried by the blood stream to various parts of the body. For some unexplained reason the muscles are usually the favoured site particularly those of the shoulder girdle (trapezius and deltoid). Here the worm settles down becoming encapsuled and very often ultimately calcified. The blood stream infection is marked by a feeling of malaise and perhaps slight fever. Within a day or two the affected muscles become tender and swollen. If as is often the case incision is made on the supposition that the condition is an acute infection the muscle will exude a clear serum often containing worms. These can be seen naked-eye in the muscles as small white dots. After the acute stage the disease is symptomless, although patients are prone to occasional attacks of urticaria. Santonin is a specific for the worm in the alimentary tract.

### CYSTICERCOSIS

This is the name given to the intermediate or cystic stage in the life-history of the *T. solium*. This stage usually occurs in the pig (meaty pork) but man is occasionally affected indirectly and very rarely directly. The cysts become surrounded by fibrous tissue and frequently calcify. Any organ may be affected and any clinical signs produced are those due to the presence of the calcified cyst e.g., in the lung eye or brain. Treatment is excision.

## BILHARZIA

This disease is due to a parasite called the *Schistosoma haematobium*—one of the trematode worms. Its life history is as follows. The ova are shed in human faeces or urine. If they reach water in the process their capsule is dissolved and a freely swimming embryo (miracidium) emerges. This has a life of about thirty-six hours and if during that time it is ingested by a particular type of water-snail it lives in its digestive gland and continues to develop into a sporocyst. This in about six weeks becomes filled with the primitive worms (corcoria) characterized by a forked tail and two suckers. These are voided by the snail and can live for thirty-six hours in the surrounding water. If during this period they enter the human stomach in drinking water they lose their tails, burrow through into the portal system radicles and develop into adult worms in about six weeks. The female of the species then swims against the blood stream to either the rectal or vesical mucous membrane (more rarely stomach vulva skin, lungs and intestine are affected) from which the ova are shed so completing the cycle. It is these ova which produce the clinical picture of the disease. They are about 15 mm in length and vary in shape according to their habitat the vesical type having a terminal spine the rectal a lateral one. Their presence in the submucosa is most irritating and leads to the production of masses of soft granulation tissue which project into the rectum or bladder and bleed easily. Hence frequency, tenesmus, haematuria or bleeding per rectum and anaemia are the predominant signs.

Treatment by intravenous antimony tartrate is specific. (Dose gr  $\frac{1}{2}$  increased by gr  $\frac{1}{2}$  daily until gr ii is reached this amount being given every second day until a total of gr xxx has been reached.)

## FILARIASIS

The *Filaria bancrofti* is a very fine round worm some 3 in long which lives in and blocks lymphatic channels especially in the region of the groin. These worms give off countless embryos which make their way to the blood stream from which they are sucked by mosquitoes and so re-injected into another man. The embryos about 0.01 in length migrate at night and hence are known as *F. nocturna*. Its effect and the clinical picture produced are described in full on p 308.

## GUINEA WORM

It is the female of the species (*Dracunculus medinensis*) which is responsible for the clinical picture. The worm reaches the human being by being swallowed in polluted water. It is yellowish white in colour about the thickness of a knitting needle and when fully grown may be as long as 18 in. About a year after ingestion it burrows its way to the surface usually in the feet or legs for the purpose of shedding its eggs. Its arrival at the surface is heralded by the appearance of a painful red swelling which ultimately breaks down.

leaving an ulcer from the centre of which eggs are discharged. General signs of fever, vomiting, urticaria and diarrhoea are usual at this time.

It is only at the ulcerative stage that the worm can be captured. Bathing in very cold water will make it visible, and it is then very slowly withdrawn—a process that may take over a week.

### AMOEBIÆ INFECTIONS

The only one of importance in man is that of the *Entamoeba histolytica*, the cause of amoebic dysentery. The typical lesion in this disease is an ulcerative colitis (see Chap. XXIX). The possible sequelæ of intestinal strictures and obstruction should be noted. An important secondary site of infection is the liver (or more rarely lung and kidney), where the so-called "tropical abscess" develops (see Chap. XXXIII).

Emetine (gr. 1 daily) subcutaneously is specific and most efficacious in the earlier stages.

### INSECT INFECTIONS

CHINGU is the name given to a condition, chiefly affecting the toes and scrotum of children in tropical climes, due to the irritation of the eggs of sand fleas.

A. F. PORRITT

R. M. HANDFIELD-JONES

## CHAPTER V

### VENEREAL DISEASES

#### GONORRHOEA

**G**ONORRHOEA is a contagious disease usually limited to the urinary and genital organs, the causative organism being a specific diplococcus first demonstrated by Neisser in 1879. The gonococcus is almost invariably diplococcal the cocci of each pair being flattened on their adjacent surfaces which never appear to be in contact. Multiplication takes place simultaneously in each pair and a consequent tetrad form is often seen. They are readily ingested by polymorphonuclear leucocytes and are usually found to be intracellular in stained smears. They stain with most basic aniline dyes, are Gram negative and can be cultivated on suitable media.

Transmission of the disease among adults is by venereal means though in female children an infected towel or lavatory seat may sometimes be responsible.

#### GONORRHOEA IN THE MALE

In two to ten days after an infected coitus the patient is aware of an irritation at the end of the penis and a little discomfort on micturition. Inspection shows the meatus to be somewhat inflamed and a little sero purulent discharge can be expressed. In the course of a day or two this discharge becomes thicker and more abundant and as the inflammatory process spreads backward into the posterior urethra local irritation may cause frequency of micturition and painful erections of the penis known as *chordee*.

After about ten days the acute inflammation begins to subside, the pain and discomfort passing off and the discharge though persisting becoming thinner and less abundant. The discharge finally disappears at any time between three and ten weeks or a small drop of mucus may continue to be seen on rising in the morning. As long as there is the slightest visible discharge it is certain that the patient is not cured, and even when this is absent there is always the possibility that gonococcal colonisation is continuing in the submucous tissue of the urethra or in its adnexa.

In order that the nature and possibilities of gonorrhoea in the male be appreciated the anatomy of the genital organs must be borne in mind. Examination of the mucous membrane of the anterior urethra, i.e. that part in front of the anterior layer of the triangular ligament reveals the openings of numerous mucous glands. The larger ones are known as Littre's glands while in the floor of the bulbous portion of the anterior urethra are the openings of the two ducts of Cowper's

glands. The posterior urethra contains a few rudimentary Littre's glands, the verumontanum with its prostatic utricle and on each side of it the openings of the tubular glands of the prostate and of the common ejaculatory ducts leading from the seminal vesicles.

All these structures are liable to invasion by the gonococcus and once it has taken up its abode in such inaccessible situations it may prove difficult to dislodge. It is fortunate that nature plays a predominant part in the treatment of gonorrhoea and provided that free drainage is effected a large number of cases proceed to spontaneous cure without serious complications. The gonococcus in addition to infecting these glands invariably penetrates the unbroken mucous membrane and colonises in the submucous tissue.

**Methods of Diagnosis.**—Urethral discharges are not always gonococcal, urethral calculi *Bacillus coli* infections, chemical prophylactics and contraceptive trichomonas infestation, sugar laden urine, oxalate crystals, instrumentation without strict aseptic precautions and the use of too strong antiseptic irrigations are all capable of setting up a purulent urethritis. In the acute stage of gonorrhoea diagnosis is easy, a thin smear of the discharge being stained by Gram's method when large numbers of Gram negative diplococci lying within the pus cells will be seen. In subacute and chronic cases the pus may be scanty or non-existent and the gonococci few in number and in these cases every part of the urogenital apparatus must be examined. The prostate and vesicles are palpated per rectum and prostatic secretion is expressed and collected on a slide and culture medium for examination. Cowper's glands which are impalpable when normal are sought for between the forefinger in the rectum and the thumb on the perineum. The epididymis and spermatic cord are examined for thickening and finally the urethra is inspected through the urethro-scope. If any doubt remains a complement fixation test should be carried out as a positive result in the absence of recent vaccine treatment is generally indicative of the presence of the gonococcus.

**Treatment** in all stages of the disease is governed by three principles viz (1) free drainage of all infected parts should be encouraged (2) the patient must be prevented from doing anything which will interfere with the natural cure (3) the use of penicillin and sulphonamides.

**PENICILLIN**—It is now established that a very large majority of all gonococcal infections can be clinically and bacteriologically cured by penicillin within a very short time and that most of such few cases as do relapse are cured by retreatment. A total dosage of 300 000 units is usually necessary and good results follow three injections of 100 000 units of crystalline penicillin at four hour intervals.

Procaine penicillin in oil with 2 per cent aluminium mono-stearate is now extensively used, a single injection of 300 000 units giving excellent results in over 90 per cent of uncomplicated cases.

When treating gonorrhoea it must be remembered that penicillin is strongly spirochaetocidal and that in cases of concurrent syphilitic infection still in the incubation period the appearance of the primary sore may be delayed if too large a dose is used. For this reason it is

advisable that the total dosage for early uncomplicated cases should not exceed 300,000 units and that a blood test for syphilis be made three months after treatment to ensure that the signs of the more serious disease have not been masked.

Toxic effects after penicillin are almost non-existent though urticaria very occasionally occurs about a week after treatment. Sulphonamides — If penicillin is not available fair results may be obtained with sulphonamides provided that the strain of gonococci is not sulphonamide resistant. In order to achieve an adequate concentration in the blood stream the dose should be high and medication should preferably be carried out six hourly day and night.

Seven days after the end of treatment provided that there is no discharge and the urine is clear a specimen of the prostatic secretion is obtained by massage per rectum and examined microscopically for pus cells and organisms. If this is normal the patient is examined weekly for four weeks and monthly for a further two months when if there has been no recurrence of discharge and the urine remains clear and free from threads of discharge and the amide drug is used its effects should be apparent after forty-eight hours treatment and if by this time the discharge has not considerably diminished and the urine commenced to clear it should be stopped at once and the cause of the failure investigated.

- Failures are usually due to one of the following reasons —
- 1 Drainage is inadequate
  - 2 The patient's immunity response to the infection is subnormal
  - 3 The sulphonamide drug is not being absorbed in adequate amounts from the intestinal tract or
  - 4 The infecting organism is sulphonamide resistant due to previous inadequate dosage which has accustomed it to the drug or to infection with a drug fast strain of gonococci may be penicillin resistant but this has not yet been established

A combination of the first two reasons will often explain the failure of sulphonamide therapy and penicillin should be given without delay in all such cases.

Minor toxic effects occasionally occur during or shortly after treatment with sulphathiazole or sulphadiazine. These include headache, nausea, giddiness, dyspnoea and skin rashes of an urticarial type. The skin eruptions (Fig. 8) are sometimes severe and nearly always come on eight or nine days after the start of the treatment. They sometimes resemble erythema nodosum and are confined to the skin covering the front of the legs. If the drug has not already been stopped this should be done at once and if the rash persists for more than forty-eight hours a differential white cell count should be carried out. Dangerous toxic effects are rare but among those that have been described are agranulocytosis and dermatitis. Aplastic anaemia and haematuria due to crystallisation of the drug in the renal tubules. An adequate fluid intake will almost certainly ensure against



this is a complication if the kidneys are healthy and the recommended dosage is not exceeded. In view of the possibility of these side-effects these drugs should only be used under medical supervision and facilities for blood counts should constantly be available.

Complications are due to a variety of causes chief among which is delay in commencing treatment. They result from infection often with secondary organisms of the urethral adnexa or of the urogenital system and in metastatic blood borne infections.



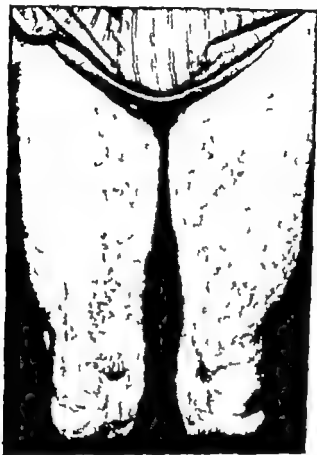

FIG. 8

Rash following sulphapyridine therapy

**A THOSE FROM THE ANTERIOR URETHRA**—1 *Periurethral abscess* results from the infection without free drainage of a Littre's gland which proceeds to suppuration. A very painful swelling, which later becomes fluctuant, appears on the lower surface of the penis. The abscess should be incised when definite fluctuation is felt, the cavity being lightly packed with paraffin and flanne gauze. Great care must be taken not to incise the urethra as if this is done a urinary fistula will undoubtedly follow.

2 *Chronic lithitis* or persistent infection of Littre's glands is diagnosed by palpation of the urethra upon a straight metal bougie when

indurations varying in size from a millet seed to a split pea may be felt in the urethral wall. Treatment will consist in massage of the urethra upon a straight sound being followed by urethral irrigation to wash away the infected matter expressed.

3 Either of *Couper's glands* may be the seat of an abscess which leads to acute pain in the perineum when the compressor muscle contracts at the end of micturition. The abscess may point in the perineum where it should be incised. Chronic infection occasionally occurs in which the enlarged gland can be felt within the compressor urethra muscle between a finger in the rectum and a thumb on the perineum. Bi weekly massage followed by urethral irrigation will aid drainage and assist resolution. In persistent cases however, the gland should be excised.

4 *Stricture of the urethra* is often a late sequel of submucous infection. Its clinical picture and treatment are described on p 836.

B THOSE FROM THE POSTERIOR URETHRA —1 *Hyper-acute posterior urethritis* gives rise to painful frequency, stranguy and often terminal hæmaturia. Treatment consists in rest in bed, frequent hot hip baths and the administration of an alkaline mixture containing tincture of hyoscyamus with potassium citrate.

2 *Acute prostatitis* occasionally occurs and sometimes goes on to suppuration. Retention of urine and acute rectal pain are present and the hot, enlarged and excruciatingly tender prostate can be felt per rectum. The condition is treated by rest in bed, hot enemata and frequent hot baths, the patient being encouraged to micturate while in the bath. If the retention persists the urethra is anaesthetised with 2 per cent novocain and a soft rubber catheter passed. The abscess usually bursts into the urethra and as soon as the acute tenderness has subsided drainage is assisted by gentle massage per rectum.

3 *Chronic prostatitis* is the commonest cause of long-standing infection. It may give rise to no symptoms but many patients complain of vague unpleasant sensations in the perineum and short threads of mucus-pus are present in the morning urine. On rectal examination the gland is found to be enlarged in one or both lobes, is often tender to palpation, and may contain nodules in its substance. The prostatic secretion should be expressed by massage after irrigation of the urethra when the presence of pus cells and organisms will confirm the diagnosis. Chronic prostatitis is frequently kept up by secondary pyogenic infection and gonococci are rarely found in long-standing cases. Local treatment consists in bi weekly massage of the gland to assist drainage followed by immediate irrigation of the urethra to prevent its re-infection. If the urine is free from pus a full sized sound may be passed with advantage before massage to stretch the openings of the prostatic and ejaculatory ducts and so facilitate drainage. Diathermy to the prostate may sometimes assist in clearing up the infection.

4 *Acute veniculitis* is rare. It is characterized by painful blood-stained nocturnal emissions, the enlarged and tender vesicle being felt per rectum. Operative treatment may be necessary if drainage is unsatisfactory.

5 *Chronic vesiculitis* may follow an acute attack or may be chronic from the beginning and is treated by bi-weekly massage of the vesicles per rectum followed by warm urethro-vesical irrigations.

6 *Acute epididymitis* results from the spread of the infection along the vas or its lymphatics. There is usually pain, tenderness and enlargement of the vas in the inguinal canal and later the epididymis swells up and a condition of epididymo-orchitis follows. The pain is severe and there are sometimes marked constitutional disturbances while the urethral discharge often temporarily ceases. Treatment includes rest in bed with a pillow supporting the painful testis. Resolution usually starts within ten days but bilateral cases are apt to be followed by sterility.

7 *Acute cystitis and pyelitis* are very rare complications.

As a general rule penicillin should be given in all complicated cases of gonorrhoea. Much larger doses are usually necessary and should not be less than 800,000 units daily for at least four days. As coliform organisms are frequent secondary invaders a concurrent course of sulphonamides is often necessary.

C EXTRA-URETHRAL CONTACT INFECTIONS—*Gonorrhoeal Ophthalmia* in newly born infants is a well known condition and needs no description here. It is very rarely seen in adults in whom it is usually carried by the fingers to the eye. The first symptom is an acute conjunctivitis which if not promptly treated spreads to the cornea and eventually a pan-ophthalmitis results. Treatment consists in immediate local and parenteral penicillin therapy and protecting the other eye with a Buller's shield. The advice of an ophthalmic surgeon should be sought without delay.

*Gonorrhoeal Proctitis* in males is the result of unnatural sexual relations. It is treated with penicillin and sulphonamides is frequently symptomless and proctoscopy is always necessary for its diagnosis. The rectal mucous membrane is seen to be red and inflamed and beads of pus can be seen exuding from the rectal glands.

*Papillomata* of the glans penis or prepuce are not infrequently present during an attack of gonorrhoea but often occur in the absence of a gonococcal infection especially in patients of uncleanly habits. Consequently the terms venereal or gonorrhoeal warts should never be used. The accompanying balanitis should first be treated with peroxide of hydrogen and when this has been controlled the warty growths can be removed with the electric cautery. Good results also follow painting the warts with a solution of 25 per cent podophyllin resin in spirit.

D METASTATIC COMPLICATIONS—Infection of the blood stream is not uncommon and the organism has been cultivated from the blood in uncomplicated cases of urethritis. The parts most commonly attacked are the joints (knee wrist elbow) bursae (subdeltoid) tendon sheaths (in the hand peroneal) and fascial planes (the plantar ligaments of the sole of the foot). These conditions are characterised by the sudden onset of acute pain in the affected part which often occurs when the patient is in bed at night. Signs of acute inflammation are generally present but suppuration rarely follows. These processes

are described in other sections of this book. The treatment consists in eradicating the primary focus of infection which is usually in the prostate —

**Metastatic iritis** is occasionally seen and is accompanied by some conjunctivitis. Resolution often takes place if the primary focus is treated but the immediate instillation of atropine is essential for the prevention of adhesions. Gonococcal septicaemia and pyæmia are very serious but very rare while endocarditis is still more rare and is almost invariably fatal.

Subacute and chronic metastatic infections are sometimes resistant to penicillin chemotherapy and focal treatment and in these cases artificial fever therapy will frequently achieve a cure. The body temperature is raised either by the intravenous injection of T A B vaccine at two or three day intervals (initial dose 25 millions) or by means of the Kettering hypertherm. This is an insulated air-conditioned cabinet in which the patient is placed and in which the dry bulb temperature and the relative humidity are thermostatically controlled the patient's body temperature being continually ascertained from an external indicator connected with a rectal thermometer. A complete systemic examination must always be carried out before these methods of treatment are embarked upon.

**Tests of Cure**, especially in complicated cases should be rigorous. They should include a thorough examination of the urethral adnexa and the prostatic fluid must in every case be subjected to microscopic and cultural examination. A full sized bougie is passed and the urethra carefully palpated upon it. The complement fixation test may be done but often never becomes positive in penicillin or sulphonamide treated cases. Any recurrence of symptoms the reappearance of threads in the urine or of pus cells and organisms in the prostatic secretion indicate that the disease is not cured.

so-called gonococcal hypor

**Keratoderma Blenorrhagica**.—The

in-gonococcal urethral infections is rarer and though when it occurs it always accompanies a urethritis with metastatic complications evidence of gonococcal infection is sometimes not forthcoming. The condition which is found in men only consists of a vesicular eruption in which the walls of the vesicles become keratinised. The resulting crusts eventually separate leaving a red, moist area of skin. The condition is most often confined to the toes and soles of the feet (Fig 9) though it is very occasionally seen on the legs penis hands and trunk. The presence of the lesion indicates a poor immunity response to the infection and is an indication for fever therapy. No local treatment is necessary except for strict cleanliness of the affected parts.



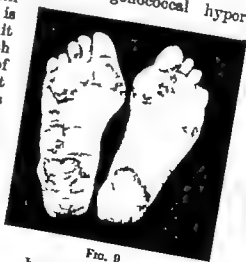

FIG. 9  
Keratoderma blenorrhagica.

**Non gonococcal Urethritis**—About 40 per cent of all cases of urethritis are non gonococcal though often venereal in origin and on this account it is essential that all urethral discharges be subjected to a careful microscopic examination before treatment is commenced. The causes of this condition are legion and may be divided into two main classes chemical and infective. Chemical prophylactics instilled into the urethra contraceptive ointments and pessaries used by the female glycosuria and oxaluria are examples of the former. They are usually rapidly cured by removal of the cause and by an increased fluid intake which will produce a flow of bland non irritating urine. Primary non gonococcal infection of the urethra is commoner than was previously supposed though many of the so-called cases are secondary to a feeding focus in the prostate or vesicles the residuum of long standing post gonococcal secondary infection. Provided however that the history excludes a chemical etiology that there is no previous history of gonorrhoea and that the prostate can be exonerated bacteriological examination of the discharge will sometimes reveal the causative organism though only too often the flora will be so varied that it is impossible to determine which variety is to blame. Coliform organisms staphylococci streptococci of the faecalis type and diphtheroids are usual and occasionally the *Trichomonas vaginalis* a protozoon well known as a cause of vaginitis in women may be present. In cases where coliform organisms predominate in the smear a midstream specimen of the urine should always be cultured as a slight urethral discharge is not infrequently seen in pyelitis or cystitis due to this group. Though pure coliform infections react well to sulphonamides those due to other organisms are often unaffected by any form of chemotherapy but respond to daily irrigation of the urethra with a warm solution of oxyvanide of mercury (1:10,000) which may be followed by an instillation of a freshly prepared 5 per cent solution of protargol the latter being retained in the anterior urethra for five minutes.

Streptomycin (dose 1 gm daily for three days) is occasionally efficacious but many cases of non gonococcal urethritis react well to terramycin (dose 0.25 gm orally four times daily for at least four and preferably six days).

It must be remembered that metastatic manifestations such as arthritis fasciitis and intus are often associated with a non gonococcal urethritis or prostatitis and a diagnosis of gonorrhoeal infection must never be made without bacteriological or serological evidence.

*Trichomonas* infection of the urethra is unaffected by penicillin sulphonamides or by local treatment but responds well to urethro-vesical irrigations with oxyvanide of mercury (1:10,000).

### GONORRHOEA IN THE FEMALE

In women the gonococcus usually attacks both the urethra and the cervix uteri though occasionally the infection may be limited to one of these sites. In the adult gonococcal vaginitis rarely ever occurs. The early symptoms tend to be much the same as in the male.

male there often being no pain on micturition and the patient regards the discharge as an attack of leucorrhoea (the "whites"). Hyperacute forms are known in which the discharge is profuse and the vulva is oedematous and inflamed.

**Diagnosis.**—It is essential to examine the patient in the lithotomy position and to obtain separate specimens of the urethral and cervical secretions for microscopical and cultural examination.

**Treatment.**—Local treatment should be confined to a daily vaginal douche with a weak solution of bicarbonate of soda or permanganate of potash caustic preparations or strong antiseptic solutions during the acute stage being both futile and dangerous.

**(CHEMOTHERAPY.)**—Penicillin gives equally good results in female as in male cases and the gonococci quickly and permanently disappear from the urethral and cervical secretions. (Concurrent sulphonamide treatment is sometimes advisable as many cases are secondarily infected with penicillin resistant organisms.) Often however a resistant infection of the cervix with secondary organisms which may need active and prolonged local treatment persists. This is the result of the inflamed endocervix becoming infected with vaginal organisms which is not affected by penicillin or the sulphonamides and which normally do not have the power of penetrating unbroken mucous membrane. It is good practice to sterilise the vagina by insufflation with tarzol powder if the cervical inflammation does not rapidly clear up. Daily vaginal douche followed by a thorough dry swabbing of the vagina should precede each insufflation as occasionally large enough quantities of arsenic are absorbed as to cause arsenical dermatitis.

**Complications.**—Persistent urethritis will sometimes be found to be due to an infection of Skene's tubules. These are two small blind ducts opening on to the floor of the urethra just within the meatus. They are best treated by injecting into them through a blunt hypodermic needle a few drops of a 5 per cent silver nitrate solution or by obliterating them with the electric cautery.

**BARTHOLES ABSCESS.**—The ducts of Bartholin's glands are often infected and suppurate commonly occurs. Treatment consists in aspiration or incision. This should always be done before commencing treatment with penicillin or sulphonamides. Chronic Bartholinitis is best dealt with by complete excision.

**ACUTE SALPINGITIS** is fully described in Chap XXXIX.

**PROCTITIS** is a common complication the rectum being infected by the vaginal discharge. A proctoscope should always be passed on all suspected cases and a specimen of the pus for bacteriological examination collected from inside the rectum. Large doses of penicillin are equally necessary for the treatment of the female as well as the male complications.

**VULVAL AND VAGINAL PAPILLOMATOSIS.**—This is the same condition as occurs (Fig. 10) on the prepuce or glans penis in the male (p. 60). Good results follow careful painting of the warts with 25 per cent podophyllin resin in spirit but the female patient must always be kept in bed during this treatment. Surgical excision is sometimes necessary.

The metastatic complications are similar to those that occur in men but joint affections seem to be less common in women.



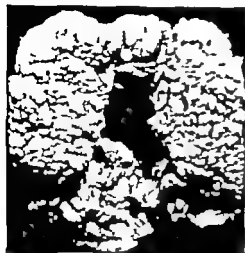

FIG. 10

Papillomatosis of the vulva in a case of chronic gonorrhoea.

**Proof of Cure** is sometimes difficult to establish in women. Monthly microscopical and cultural tests of both the urethral and the cervical secretion must show no gonococci for at least six months, the specimens being taken just after the menstrual period.

A strongly positive complement fixation test at the end of this period suggests but by no means proves that the infection has not been cured.

### VULVO-VAGINITIS IN LITTLE GIRLS

This condition though sometimes caused by other organisms is often the result of gonococcal infection. Epidemics are met with in schools and orphanages where the disease is spread by infected towels, bed linen and non venereal contact. In children living at home it can often be traced to one of the parents.

The infection is in most cases limited to the vulva and vagina, the urethra being occasionally and the cervix rarely attacked. It is notoriously intractable and relapses after apparent cure are common but it does not usually persist after puberty.

Vulval irritation is soon followed by a vaginal discharge which serous at first soon becomes purulent. (Gonococci are sometimes found in the discharge and after a short time a secondary infection appears. It must not be forgotten that thread worms are sometimes indirectly responsible for non-gonococcal vulvo-vaginitis, pyogenic infection being carried to the vulva and vagina by the scratching fingers of the young patient. A search for ova should always be made as soon as possible.

Treatment consists in rest, sitz baths, penicillin and sulphonamides. Local treatment is unnecessary and always undesirable as it is distressing to the young patient and may easily initiate a habit of masturbation. Even in resistant cases it should be confined to simple vaginal irrigation with a very weak antiseptic solution using a soft rubber catheter which may be followed after the first week by the daily insertion of a small glycerin pessary further to encourage drainage. The infection frequently spreads to the rectum and no case should be discharged as cured until the rectal flora have been investigated and proved to be free from gonococci.

Every case must be rigidly isolated and knickers with no perineal opening should be worn day and night to guard against the possibility of infection being conveyed to the eyes.

# SYPHILIS

Syphilis is a specific infectious disease due to inoculation with a specific spirochete (*Treponema pallidum*) which was first demonstrated by Schaudin and Hoffman in 1905. It first appeared in Europe in 1493 and is believed to have been imported from the New World by Columbus sailors on their return to Spain.

*T. pallidum* is a minute and very fine spirally-shaped organism having six to fifteen spirals each curve measuring  $1\ \mu$ . It is actively motile as can be readily seen in fresh preparations under dark ground illumination. It stains indifferently with aniline dyes. Although the treponema has been cultivated outside the body nothing is known of its life history and every attempt at artificial immunisation has failed. The organism multiplies after inoculation into a rabbit's testis when the local tissue response is much the same as in a human being.

**Transmission of the Disease.**—Syphilis is usually acquired during sexual intercourse the treponemata in the infecting party being present either in open genital lesions or as is possibly sometimes the case in the male in the ejaculated semen (Figs 11 12 and 13) sometimes occurs through kissing or using an infected drinking vessel or inoculation may take place through a minute abrasion on the ungloved finger of an examining doctor or nurse. The organisms are considered able to penetrate an unbroken mucous membrane and though probably they are unable to gain entry through sound skin it must be remembered that a completely unbroken nail bed is a rarity and that the commonest site of a digital chancre is at the junction of the finger nail and the skin.

Syphilis is a generalised systemic infection and becomes generalised long before the so-called primary lesion appears. Though many of the invading organisms are held up in the vicinity of the site of inoculation by the regional lymph glands some pass almost at once into the blood stream



FIG. 11  
Two primary chancres, one of the upper lip and the other at the right commissure.



FIG. 1  
A primary chancre of the dorsum of the hand

organisms are held up in the vicinity of the site of inoculation by the regional lymph glands some pass almost at once into the blood stream



and other body fluids. It has been shown that if a rabbit's testis is removed forty-eight hours after inoculation with the organism, a week later its blood is infected to such extent that 0.5 c.c. of it will transmit disease.



FIG. 13  
Digital chancre

In spite of the fact that for clinical purposes the disease is usually divided into three stages, the tissue reaction, an invasion of treponemata is almost substantially the same. The pathological process consists of a local proliferation of mononuclear cells, chiefly lymphocytes and plasma cells, with a later multiplication of fibroblasts and a consequent formation of fibrous tissue, nature's attempt to localize the infection. As a result of this reaction many of the organisms are destroyed, and in most cases partial or complete healing with fibrosis takes place in much the same manner as it does in tubercular lesions. In untreated cases, however, some treponemata almost invariably survive and when the local tissue immunity has worn off they

commence again to multiply and to continue their work of destruction. It is possible but not certain that asymptomatic survival can occur in the testis or vesicles, which could explain how an apparently healthy man, sometimes years after his original infection, can transmit the disease to his wife and beget syphilitic children.

**Immunity.**—Apart from a local tissue immunity, it is certain that a considerable degree of general immunity is conferred by the disease, and it has been said that the only certain proof of the cure of syphilis is the acquisition of a fresh infection. This appears not to be strictly true, and cases of superinfection, though rare, undoubtedly do occur.

## CLINICAL MANIFESTATIONS

**The Primary Lesion.**—In anything from two to six weeks after infection there appears at the site of inoculation a small reddish papule which usually proceeds to induration and ulceration. The lesion may be so inconspicuous as altogether to escape notice. Syphilis has been called the great mimic, and in no lesion is this more apparent than in the primary one. It may simulate an acne pustule, a patch of scabies, or a mechanical abrasion, and patients presenting a chancre of the *frænum preputii* are often under the impression that their condition is traumatic. The absolute necessity of submitting the exudate from every genital ulcer to microscopic examination cannot be too strongly emphasized. In most cases, however, the primary lesion sooner or later takes on the form of the typical *Hunterian chancre*. This consists of a small area of induration in the skin or mucous



contiguous portion of the glans penis or in the female on the opposite labium owing to constant friction against the original chancre.

Provided that infection of the primary sore with secondary organisms is not severe healing will take place within a few weeks even without treatment and if as is often the case there has not been much tissue destruction little if any scarring will remain. Noticeable enlargement of the regional lymph glands is usual though by no means invariable and in females where the primary lesion may be on the cervix the adenitis will be intra-abdominal and not apparent.

**The Secondary Manifestations.** Between two and four months after inoculation the generalised infection which has actually existed from the commencement begins to show itself. Constitutional disturbances such as headache and slight pyrexia are common but by no means invariable and though one patient may complain of being off colour another will state that he feels fit enough. Some slight anaemia is nearly always present and there is usually a slight deficiency of both red cells and haemoglobin in the blood.

**SKIN LESIONS.** It must again be remembered that syphilis is the great mimic and in the skin lesions of this stage it lives up to its reputation. The earliest secondary lesion takes the form of a macular blush that is usually generalised over the whole body. This blush may be so faint that it is not discernible at all on the more exposed parts where it is liable to be masked by sunburn and even elsewhere it may be so faint that it is not visible by yellow artificial light. Sometimes this rash may fade away after a few weeks and there may be an end to the secondary manifestations. Usually however the colour of the macules deepens to reddish brown and a typical raw bacon-coloured rash develops. This may be accompanied or succeeded by a papular eruption. The papules take the form of conical or lenticular raised patches varying in size from that of a pin's head to that of a florin. They are reddish brown in colour and usually develop at the mouth of a sweat gland. A few days after their appearance they tend to become tipped with small scales which when detached leave a shiny surface underneath. In moist situations such as around the anus or vulva the papules tend to be larger raw and scaleless owing to the rapid destruction of the already devitalised epithelium. Treponemata can usually be demonstrated after scarification of these papules. Sometimes in these places the swollen epithelium becomes heaped up and flat wart-like excrescences develop. These are known as *condylomata* and treponemata are always present in their exudate in large numbers. Occasionally they may give rise to a good deal of irritation through their becoming infected with secondary organisms and when situated around the anus they are sometimes mistaken by the patient for piles.

In the undernourished and anemic patient from whom treatment has been withheld there may appear a pustular type of papule which becomes covered by a crusty scab. Tissue destruction proceeds under the crust which may become raised in characteristic concentric whorls. The fully developed lesion resembles a brown lupet shell adhering to the surface of the skin a condition known as *rupia*.

The appendages of the skin are often affected in this stage of the

disease or later and the hair may fall out and the finger and toe nails become brittle and fissured. The alopecia of syphilis is distinguished from baldness due to other causes by its characteristic moth-eaten appearance in marked contrast with the smooth clean-cut patches of alopecia areata.

It should be noted that as a general rule the cutaneous manifestations of syphilis do not give rise to any irritation unless they become infected with secondary organisms. In patients of uncleanly habits this is sometimes the case and the combination of a macular or papular syphilide with scabies is not uncommon.

**MALIGNANT SYPHILIS**—This more condition is characterised by severe ulceration of the secondary cutaneous lesions the papules rapidly becoming pustular and eventually breaking down to form a greenish slough. The patient is gravely ill quickly becomes cachectic and may die sometimes as the result of traditional arsenical treatment which he is too weak to tolerate.

**MUCOUS MEMBRANES**—The mucous membranes of the mouth and throat are usually affected about the same time or rather earlier than is the skin. The first manifestation in the mouth often takes the form of an erythema of the soft palate which stands out in marked contrast to the paler hard palate. Later small shallow ulcers may appear on the tongue buccal mucous membrane fauces tonsils and palate. These ulcers almost immediately owing to their warm moist lemons which ulcerate almost together and to become sequestrous and they are often covered with a mucoid exudate. From their appearance they are popularly known as *swail track ulcers*. Like most other syphilitic lesions this ulceration gives rise to little or no discomfort, and often a very considerable amount of tissue destruction will have taken place before the patient becomes aware of his condition. Mucous patches are also met with on the mucous membrane of the vagina the glans penis and the mucous surface of the prepuce. As in condylomata treponemata are usually present in large numbers in these lesions.

**IRE**—Iritis in varying degrees of severity is not an uncommon manifestation of the disease in the later secondary stage. The patient usually complains of ocular pain and photophobia and occasionally there is some dimness of vision. The condition by itself is not difficult to distinguish from iritis due to other causes but diagnosis is not difficult as other signs of secondary syphilis are almost invariably present.

**LYMPH GLANDS**—These tend to enlarge slightly all over the body. A convenient position in which it may be felt is in the epitrochlear gland of the elbow but enlargement of this gland is no more pathognomonic of the disease than that of any other. A feature of this secondary adenitis is the complete absence of pain and tenderness.

**BOYES**—A slight transient periostitis of the long bones is occasionally present and pain is sometimes felt in the shin bones when in bed at night owing to the increased congestion of the part at that time.

**CENTRAL NERVOUS SYSTEM**—Definite nervous symptoms seldom appear at this stage though there is no doubt that infection of the central nervous system takes place in many cases of secondary syphilis. This fact has been proved by animal inoculation of the cerebro spinal fluid taken from these cases. Neuralgic pains in the head are fairly common and it is possible that these might be due to a mild inflammatory oedema of the brain tissue.

**The Tertiary Manifestations**—There is no hard and fast rule governing the time of appearance of the tertiary manifestations of syphilis. Occasionally they follow close in the wake of the secondary lesions and sometimes they are delayed for years or even decades. The habitat and mode of existence of the treponemata in the interim are not known.

One of the best known and often an early manifestation of tertiary syphilis appears on the skin and is known as the nodular cutaneous syphilide. The lesion consists of a curved line of intradermal nodules dusky red in colour and usually covered with scales or crusts. The curved line tends to meet itself forming a rough circle of a size varying from that of half a crown to a dinner plate. Some patchy superficial ulceration is usually present and in parts of the lesion spontaneous healing is seen to be taking place with the formation of scar tissue. If untreated the condition extends a well advanced lesion taking on either a concentric spiral or an S-shaped formation. The lesion is occasionally confused with lupus vulgaris but the differential diagnosis is comparatively easy as the syphilitic process advances much more rapidly than does the tubercular one.

Syphilis in its tertiary stage is liable to attack any part of the body and whichever organ is chosen the tissue reaction to the specific toxin is essentially the same. This consists in an infiltration of mononuclear cells around the arterioles supplying the part attacked a periarteritis and later an obstructive endarteritis of these vessels resulting in a consequent necrosis of the tissues supplied by them. An increase of fibroblasts in the area results in fibrosis which may partially or even totally wall off the infection. The resulting lesion surrounded by its fibrous capsule is known as a gumma. When this is near the surface the skin or mucous membrane is soon involved and ulceration takes place. The ulcer is usually fairly typical. It is punched out deep and roughly circular its base being occupied by the necrotic material from the centre of the gumma. Later this wash leather slough separates healthy granulations appear underneath and healing takes place. It will be understood now that the nodular cutaneous syphilide is in fact a succession of small superficial gummata some of which are breaking down while others are in the healing stage.

Discrete subcutaneous gummata may occur anywhere and are commonly seen on the leg where after ulceration has taken place they must be distinguished from innocent varicose ulcers. This is usually not difficult as the syphilitic ulcer in addition to its characteristic punched-out appearance is in most cases situated in the region of the knee-joint whereas the varicose ulcer is more likely to appear

In the vicinity of the internal malleolus. Nevertheless in all cases of indolent varicose ulceration a Wassermann reaction should be carried out as the two conditions may exist simultaneously.

Visceral gummata are not common but may occur in any of the abdominal or thoracic viscera. Cerebral gummata are also sometimes met with but usually take their origin in the meninges rather than in the actual brain substance.

It is outside the scope of this section to describe in detail the syphilitic process in every part of the body. Let it be enough to say that any comparatively painless tumour of obscure origin is possibly gummatus and syphilitic infection should always be excluded.

Though discrete gummata are sometimes met with in the bones testes and meninges in the nervous and cardiovascular systems diffuse syphilitic infiltration is the usual process. Here the toxins appear to be fighting in the extended order rather than in the mass formation adopted in the discrete gumma. Consequently necrosis is not so much a feature of this form of the disease and a diffuse tissue destruction is quickly followed by fibrosis.

Syphilis of the heart blood vessels and the central nervous system is dealt with at length in all textbooks of medicine. As has already been mentioned the process is usually one of diffuse syphilitic infiltration in cardiovascular syphilis and the vasa vasorum of the great vessels are often the first structures to be attacked. These tend to become obliterated and the elastic tissue of the tunica media is replaced by fibrous tissue which is unable to withstand the intra arterial pressure. Dilatation takes place and an aneurysm results. In syphilitic valvular disease of the heart incompetence is usually caused by shrinkage due to a replacement of the elastic tissue with unyielding fibrous tissue but occasionally small gummata may form in the substance of the valves.

General paralysis of the insane and tabes dorsalis are both caused by a diffuse syphilitic infiltration of the former disease the cerebral cortex and membranes and in the latter condition the nerve fibres and their spinal roots.

Mention must here be made of Charcot's disease of the joints (Fig 16). This condition is characterised by a rapid painless swelling of the affected joint which is usually one that has been subjected to over-use. Effusion into the joint cavity takes place the articular surfaces of the bones are eroded and considerable grating on movement is felt. In contrast with other forms of arthritis there is extreme mobility. It must be clearly understood that this condition, although almost always a sign of syphilis is not due to infection of the joint itself but to disease of the spinal cord on account of which joint sensation is abolished and the normal protective reactions to undue stresses and strains are unpaired. A



FIG. 16  
Bilateral Charcot's joints.

similar condition is sometimes met with in cases of syringomyelia which affects the joints of the upper extremity.

**Perforating ulcers** on the soles of the feet the so called trophic manifestations of syphilis of the spinal cord take the form of ulcerated callosities which refuse to heal and are sometimes the trouble for which the patient first seeks advice they are probably due to unappreciated trauma consequent on anaesthesia of the skin. The clinical signs of tabes dorsalis are almost invariably present in the above two conditions.

### CONGENITAL SYPHILIS

Children born of syphilitic parents are themselves liable to be infected with the disease the infection taking place by the maternal blood stream through the placenta. This rarely occurs before the fifth month of pregnancy so that abortions during the first four months are practically never due to syphilis. Generally speaking the disease is not often transmitted five years after maternal infection and hardly ever after ten years. Paternal transmission to the fetus without infection of the mother does not occur. At first the mother often aborts before full term giving birth to a diseased and often macerated fetus. With successive pregnancies the fatal infection may tend to become less severe until at length a full time child is born alive. This child may show signs of infection at birth but often appears to be healthy enough and it is usually not until it is three or four weeks old that its infected condition becomes apparent. Frequently this typical sequence is not followed and it is not uncommon for an apparently healthy child to be born between two obviously syphilitic ones.

Loss of weight vomiting and irritability are usually the first signs of the disease and are commonly accompanied by enlargement of the spleen. In many cases there is also an enlargement of the liver due to a pericellular cirrhosis. Often the child's face becomes characteristically putty-coloured and wrinkled and resembles that of a very old man. Before long the skin and mucous lesions of secondary syphilis appear: these are liable to be exceptionally severe and treponemata may be found in them in large numbers. A macular eruption is usually the first lesion noticed which may be accompanied or followed by a papular one. Desquamation of the skin of the fingers and toes is common and is a useful diagnostic feature of the disease. True perianal and vulval condylomata may be present and ulceration of the mucous membranes of the nose mouth and pharynx is common. When the nasal mucous membrane is attacked the constant discharge gives rise to *snuffles*. Later the infection may spread to the nasal bones which may be partially destroyed. As a result the bridge of the nose falls in producing what is perhaps the best known stigma of congenital syphilis the *saddle nose*.

Cracking of the skin or actual ulceration is common at the angles of the mouth and when healing takes place radiating scars or *rhagades* remain.

If the disease in this stage is left untreated the infant will often

die if not of the disease itself from some intercurrent infection. It may however survive in which case it will probably carry stigmata to the end of its life and become liable to all the later manifestations of syphilis which occur in the acquired disease. Occasionally all signs of infection are delayed until later on in life, thus in however the exception and it will usually be found on going into the history with the mother that an account of some of the earlier lesions can be elicited. It must though always be remembered that as in acquired syphilis the early lesions may be so slight as altogether to escape observation.

The later manifestations of congenital syphilis do not usually occur until after the fifth year but as in the acquired disease they occasionally appear much earlier. Though any of the conditions met with in acquired syphilis may be present, there do appear to be certain organs in the young for which the troponema has a special predilection, the bones (Fig 17) joints eyes ears and testes being particularly liable to attack.



FIG 17  
Congenital syphilis. Gummata of frontal bone.

**Bones and Joints.**—Osteochondritis of the epiphyses especially of the long bones and periostitis of the bones of the fingers with a resulting fusiform *dactylitis* are sometimes present in the early stages of the disease. These conditions and periostitis of the long bones can sometimes be detected by X ray in young infants or occasionally even before birth. Later after the child has commenced to walk and sometimes not until puberty, diffuse periostitis of the tibia with a resulting thickening of the anterior surface of the bone produces the well known curvature of the tibiae (*sabre shins*) which is sometimes mistaken for a rachitic manifestation. Long-standing healed osteochondritis at the growing ends of the long bones of arms and legs may occasionally result in marked bony enlargements over the ankles (knock knees) and an increased carrying angle of the elbow joint at the lower epiphyseal line of the humerus. The frontal and parietal bones of the skull are often affected quite early in the disease and considerable thickening may take place in the course of resolution. This thickening which is usually symmetrical forms the bosses known as *Parrot's nodes* giving rise to the natiform or hot-cross bun skull. Occasionally the bone is replaced by a thin parchment-like membrane. *Craniotabes* is comparatively rare and is known as *craniotabes*. *Craniotabes* is comparatively rare and is considered by some authorities to be a manifestation of rickets.



A similar condition certainly does occur in the absence of syphilitic infection

Chronic bilateral synovitis of the knee joints is sometimes present in children and young adults. Considerable effusion occurs and there is no pain. The enlargements are known as *Clutton's joints*. Very occasionally the condition is unilateral.

**Teeth.**—The growth of the milk teeth is often affected adversely but no typical abnormality can be described. The permanent teeth are particularly liable to be modified both in size and shape and are often smaller and more widely spaced than the normal, the first permanent molars tending to be ill developed and domed when they are known as *Moon's teeth*. The classical dental stigmata of congenital syphilis are known as *Hutchinson's teeth*. In this condition the upper central permanent incisors are wedge-shaped, thickened from behind forward and may be notched. This notch is often absent or may be obliterated by wear in later life but the unmistakable stigma consists in a short peg shaped tooth considerably broader at its base than at its cutting edge.

**Eyes.**—The commonest ocular manifestation is *interstitial keratitis*. This usually appears between the ages of six and fifteen though its onset may occasionally be delayed until adult life. The patient first complains of some pain and photophobia and a ground-glass opacity of the cornea develops. Later lenshes of small blood vessels are seen to grow into the opacity and the characteristic salmon patch is produced. Unless vigorous local and general treatment is initiated in the early stages the prognosis is not good and some interference with vision will often remain. The condition though commencing in one eye often becomes bilateral.

**Choroiditis** usually combined with *retinitis* is a common manifestation of congenital syphilis in childhood and adolescence. Diminution of vision is progressive and retinoscopy reveals the characteristic black and white patches of pigment and scar tissue. The condition is rarely diagnosed in its early active stage.

**Ears.**—Otitis is common in syphilitic infants and is usually brought about by a spread along the Eustachian tube of the syphilitic process or of an accompanying pyogenic infection from nasal or pharyngeal lesions. Nerve deafness owing to meningeal involvement also occasionally occurs between puberty and adolescence. The onset is then sudden. It is bilateral and complete deafness quickly results.

**Testes.**—Syphilitic infiltration of the testis may occur at any age though it is usually an early manifestation. It is by far the commonest cause of enlargement of the testis in infancy.

**Cardiovascular Congenital Syphilis** is rarely met with in childhood or adolescence and when it occurs in later life it is often difficult to exclude the possibility of an acquired infection.

**Central Nervous System.**—Juvenile tabes dorsalis and congenital general paralysis are occasionally met with and present much the same signs and symptoms as they do in the adult. The conditions are rarely noticed before puberty but pathological changes in the cerebrospinal fluid are often present in quite young children.

**Third Generation Syphilis.**—It was formerly dogmatically held that syphilis could not be transmitted to the third generation but recent observations seem to have proved that in some cases this may take place. They must however be comparatively rare and the vast majority of congenital syphilitics do not appear to beget syphilitic children. In the investigation of a suspected case the difficulty of proving the absence of an acquired infection in the second generation will be appreciated.

### THE DIAGNOSIS OF SYPHILIS

As has already been pointed out the early manifestations of syphilis may be so slight as to escape the patient's notice. An intra urethral or sub preputial chancre in the male may easily be overlooked and in the female a cervical chancre will rarely give rise to symptoms. The secondary macular eruption may be so faint as to escape detection and unless the patient is examined in strong daylight or by the light of a daylight lamp may be missed by the examining surgeon. In all cases where there is any doubt the diagnosis can always be confirmed by microscopic and serological tests and no diagnosis of syphilis should ever be made without the employment of one or both of them.

**The Primary Lesion.**—Unless strong antiseptics have already been applied by the patient, treponemata may always be readily found in the lesion. The ulcer should be rubbed with dry gauze or gently scarified until slight hæmorrhage takes place as soon as clotting has commenced a little of the serum is transferred to a slide a cover glass is applied and the specimen examined microscopically by the method of dark ground illumination a special condenser and an exceptionally high powered lamp being used. In cases where the lesion is not then be observed in the living state the treponemata can be readily accessible (e.g. a sub-preputial chancre in a phimotic patient) the preputial sac should be washed out with a small quantity of normal saline and the washings examined microscopically. Alternatively one of the enlarged regional lymph glands may be punctured with a hypodermic needle and a drop of the gland fluid drawn up into a syringe the fluid is then examined and the organisms can usually be demonstrated therein. This method of diagnosis should always be tried before subjecting a phimotic patient to the mutilating operation of a dorsal slit up to expose a hidden chancre.

In the case of a suspected cervical lesion, the cervix should first be well cleaned with a dry swab and if bleeding does not readily take place it should be gently scarified. When clotting occurs the serum can be conveyed to a slide by means of a sterile platinum loop.

Treponemata are invariably present in condylomata mucous patches and the larger skin papules and search should be made for them in these lesions if the primary sore has healed before the patient presents himself for examination. In secondarily infected genital lesions care must be taken not to mistake *Spirochæta refringens* for the specific organism this is a short coarse spirochæte which unlike the delicate slow moving treponema travels with great rapidity.

across the microscopic field. Non specific spirochaetes resembling the treponema are often present in mouth lesions which sometimes makes microscopic diagnosis extremely difficult.

**The Wassermann Reaction.**—This test which was introduced in 1900 depends upon the fixation of complement in the serum to be tested under constant known conditions. The test does not become positive until six to eight weeks have elapsed after the original infection. Consequently the early diagnosis of recently acquired syphilis depends upon the finding of the organism in the primary lesions before there has been time for the Wassermann to become positive.

Other serological tests for syphilis are the flocculation tests of Kahn, Meinicke, Price and others. These depend on the principle that when a cholesterolised extract of heart muscle is added to a warmed syphilitic serum flocculation occurs in the mixture. They are useful as confirmatory evidence especially in cases where the Wassermann gives a doubtful result but up to the present in this country none of them has replaced the last named test in general use.

For these tests the blood should be collected from a vein in the bend of the elbow or in an infant using a Wright's capsule by puncture of the skin covering the heel, congestion of the part having been effected by massaging the limb in a downward direction. Great care should be taken that the collecting needle and syringe are free from spirt otherwise some haemolysis may take place before the test is carried out and the result seriously vitiated.

In this country where tropical diseases akin to syphilis do not prevail a strongly positive Wassermann or Kahn reaction can usually be regarded as evidence of syphilitic infection though false positive tests are sometimes met with in patients who have recently suffered from infectious mononucleosis (glandular fever) or malaria. On the other hand a negative reaction may be obtained in a syphilitic and will mean one of three things namely —

- 1 That enough time has not elapsed since infection for the tests to become positive
- 2 That though infection is still present treatment has caused the reaction to become temporarily negative
- 3 Rarely that though the patient is infected and has not been treated his blood for some obscure reason has not developed the antigen on the presence of which a positive reaction depends.

In all cases where a positive blood test supports a diagnosis of late or latent syphilis disease of the cardiovascular and nervous systems must be excluded or confirmed by clinical and radiological examination of the heart and great vessels and by a full examination of the cerebro-spinal fluid. Not until this has been done will it be possible to plan optimum treatment for the particular case.

**Prophylaxis.**—*Treponema pallidum* is an extremely delicate organism and provided that thorough disinfection of the genitalia is carried out within two hours of a venereal exposure the risk of

infection will be diminished. After this time the organism has almost certainly "dug itself in" beyond the reach of the most powerful antiseptics and prophylactic measures taken then far from destroying the infection may have the effect of delaying the appearance of the primary lesion so that the disease will become well-established before it can be diagnosed and treatment commenced.

IMMEDIATE PROPHYLACTIC MEASURES in the male should include —

- 1 Urination
- 2 Thorough washing of the parts with soap and water
- 3 Swabbing of the genitalia especially the mucous surfaces with 1/2000 perchloride of mercury and
- 4 Inunction of the parts with 33 per cent calomel ointment some of which should be squeezed out of a collapsible tube into the urinary meatus and gently massaged into the urethra.

A patient who has run a known venereal risk should be kept under observation for three months blood tests being carried out during and at the end of that period.

The practice of giving an injection of penicillin or of an arsenical drug as a prophylactic measure after a venereal risk cannot be too strongly condemned. If infection has taken place this may have the effect of delaying the appearance of signs for a considerable time and it can never be relied upon to destroy all the infecting organisms.

### THE TREATMENT OF SYPHILIS

Certain guiding principles should be followed by anyone who undertakes the treatment of syphilis. These are that —

- 1 The earlier treatment is commenced the better will be the result.
- 2 Treatment once commenced, should be adequate. Half measures are dangerous and recurrences are common in insufficiently treated cases.
- 3 Post-treatment observation should be prolonged until one is satisfied by the strictest tests that the infection has been eradicated.
- 4 The nature and implications of the treatment should be carefully explained to the patient the danger of premature default either from treatment or surveillance should be pointed out to him and he should be reassured of his safety so long as he carries out orders.

The drugs used in the treatment of syphilis are penicillin the arsenical compounds (which include arsphenamine neoarsphenamine sulpharsphenamine and arsenoxide) oily and watery suspensions of bismuth and its salts and potassium iodide. The last-named drug unlike the others has no treponemocidal action but is said to aid the autolysis of necrotic substances and of newly formed fibrous tissue thus making the organisms more accessible to the other drugs.

Penicillin.—Judging from its dramatic effects on both the early and

late cutaneous manifestations of syphilis and the speed with which spirochaetes disappear from primary chancres, penicillin would appear to be the most powerful spirochaetocidal substance known. The evidence of the last ten years has reinforced this opinion and many hundreds of thousands of patients seem to have been cured with penicillin alone. It is unnecessary to admit patients to hospital for penicillin treatment and many clinics are now treating their cases with from eight to ten daily injections of 600 000 units of procaine penicillin followed by one or more courses of ten weekly injections of bismuth or by further injections of penicillin. The results of treatment are up to the present most encouraging. It is the writer's opinion that the addition of arsenicals and/or bismuth is unnecessary and during the last three years excellent results have been obtained at St Mary's Hospital with penicillin alone.

In cardiovascular syphilis some authorities consider it safer to commence treatment with at least ten injections of bismuth (0.2 g) before starting penicillin treatment.

In syphilis of the central nervous system strenuous treatment is particularly essential and the progress of the disease can often be halted by one or more courses of penicillin.

Penicillin either alone or combined with malarial inoculation is particularly effective in the treatment of dementia paralytica and the death rate from this disease has declined sharply during the six years can probably be attributed to its increasing use.

In early congenital syphilis the procedure is on the same lines with correspondingly reduced dosages of penicillin as in the acquired disease, the blood tests becoming negative in due course. Later lesions usually respond well but the tests are apt to remain positive as in the late stages of the acquired disease.

Though it is difficult at this stage to rule to what extent penicillin can replace the time honoured drugs in the treatment of late acquired or congenital syphilis it is probably correct to say that in every case where the arsenical drugs and bismuth have hitherto been indicated this still more powerful and almost completely non-toxic antibiotic will be equally and in many cases more efficacious though it is too early to be able to recommend an optimum dosage scheme with any degree of certainty.

Procaine penicillin in oil with 2 per cent aluminium monostearate (P.A.M.) is now the most useful preparation for the treatment of syphilis in all its stages. It is stable and with reasonable care easy to administer and has the great advantage of being slowly absorbed from the site of injection so that a prolonged blood penicillin level follows each dose.

Patients suffering from primary or secondary syphilis should be given a minimum of ten daily injections of 600 000 units of P.A.M. followed by a further ten injections given twice weekly. At this stage it is hard to say how much treatment is necessary in the late or later stages of syphilis, but though it certainly should not be less than that recommended for early infections, it may be found to be not much more. In such cases careful post-treatment observation with retreatment if

considered failures or relapses is far more important than the blind continuous so-called "in vacuo" therapy so popular in the past. In initial intensive course of six to twelve million units of penicillin lasting from ten to fourteen days should be followed up with not more than two courses each of ten twice weekly injections of 900,000 units of P.A.M. It seems certain that each one of these injections will be far more therapeutically active than the fullest dose of any arsenical or bismuth preparation and which is perhaps more important that it can do no harm.

It is perhaps as a preventive of congenital syphilis that penicillin has had its greatest success and it is now established that as little as eight to ten days intensive treatment of a syphilitic pregnant woman will almost always ensure that her infant is born free from infection. Enough excellent results follow treatment in the later stages of pregnancy. It is obviously better to treat the mother during the first 6 months before infection of the fetus has taken place. If penicillin is not available or the patient is known to be hypersensitive to the antibiotic syphilis in any stage can be treated with a

combination of the organic arsenical drugs and bismuth. Intravenous arsphenamine is the arsenical of choice for adults and intramuscular sulpharsphenamine for infants and children under 12. (Concurrent intramuscular injections of oily or watery suspensions of bismuth salts are given at the same time as those of the arsenical drug. The initial dose of the arsenical will depend on the age, weight and condition of the patient and in the adult is usually 0.3 gm. If there are no signs of intolerance the dose is increased to 0.6 gm. The average interval between doses should be about seven days but in early infectious cases the first six doses may safely be given every four days in which case 0.45 gm. should not be exceeded. The treatment is conveniently divided into courses not less than 5 gm. of the arsenical and the equivalent of 2 gm. of bismuth metal being given over a period of not more than three months.

A month's rest from treatment should follow each course a blood test being made at the end of this time. It has been usual to give four of such courses to cases of early syphilis and rather more to the late ones.

Arsenoxide (534 mapharside neohalarside) is a less complicated arsenical compound which in the pre-penicillin era found favour with many workers especially in the United States. It is said to be less toxic than the other arsenicals and to be equally efficient when given in one-sixth to one tenth of their dosage.

Follow-up — After completion of treatment an early case must be kept under clinical and serological observation for three years and treatment at once recommenced if signs of relapse appear. It should be noted that in early cases positive blood tests sometimes take six months or more to revert to negative but that the strength of the reaction diminishes progressively during this time. Serological reversal to negative is not to be expected in late cases though the strength of the reaction often diminishes to a fairly low titre. This does not necessarily mean that the progress of the disease has not been

permanently halted by the treatment and in fact this is what usually happens. Post-treatment observation of all late cases should be continued for many years and in those where the cardiovascular or nervous systems have been affected lifelong surveillance is necessary. No case of early or late syphilis should be finally discharged until at least one and preferably two examinations of the cerebrospinal fluid have been made with negative results.

**Adjuvant Treatment.**—This is mainly needed in *interstitial keratitis* when dilatation of the pupil must be the first objective and atropine in the form of 1 per cent ointment or drops should be instilled twice or even thrice daily. The pain of this condition is relieved by frequent hot bathings and photophobia lessened by wearing dark glasses. Interstitial keratitis reacts capriciously to penicillin as it does to all other forms of anti-syphilitic treatment but many acute cases are improved by a course of fever therapy in conjunction with penicillin the temperature being raised by the intravenous injection of T.A.B. vaccine in appropriate dosage. Very good results have also been obtained in the acute stage with 1 per cent cortisone eye drops. These are instilled hourly during the waking hours and improvement of the condition is often dramatic but is sustained only as long as the drops are used. As the average length of an acute attack is about three or four weeks cortisone treatment should be continued for at least this period. Concurrent treatment with penicillin and local atropine is always necessary.

Fever treatment is also indicated in all cases of early optic atrophy due to *tuberculosis* and in nerve deafness of recent occurrence due to syphilis. It is also used in conjunction with penicillin by some workers in the treatment of *dementia paralytica* in which cases the pyrexia is produced by malarial inoculation.

**Intolerance to Treatment**—Side-effects following penicillin are not common and usually take the form of urticarial skin rashes. These can often be controlled with anti-histaminic drugs until treatment is completed but in a few hypersensitive patients the penicillin must be stopped. When only preparations or those containing procaine (e.g. I.A.M.) are used great care must be taken to avoid accidental intravenous injection and it is advisable always to insert the needle separately into the muscle to make certain that a vein has not been entered.

A small proportion of patients react unfavourably to treatment with the arsenical compounds. The reactions may be either immediate or delayed the immediate type usually following an intravenous injection and taking the form of vomiting, rigors, syncope or vasomotor disturbances. These can often be avoided by seeing that the injection is made sufficiently slowly. A severe immediate reaction is always a contraindication to further arsenical treatment. Later reactions include loss of weight, albuminuria, jaundice, dermatitis, purpura and very rarely the serious complication of haemorrhagic encephalitis. Before each injection the conjunctivae should be examined for signs of jaundice and the urine should be tested for the presence of albumin and urobilinogen.

It is important to note that many cases of jaundice occurring during arsenical treatment are caused by the virus of homologous serum jaundice which is transferred from a carrier by means of an imperfectly sterilised syringe. Needles and syringes used for intravenous work should be boiled or better still autoclaved for a minimum of fifteen minutes between patients.

Immediate vasomotor reactions are best treated by warmth, rest and the injection of 1/1000 adrenalin the usual cardiac stimulants being useful in severe cases of syncope. The treatment of delayed toxic manifestations must be directed towards securing the rapid elimination of arsenic from the body and with this end in view a course of injections of British Anti-Lewisite (B.A.L.) should be commenced as soon as possible.

Arsenicals are contraindicated after a severe reaction whether immediate or delayed and when the patient recovers treatment should be continued with penicillin or bismuth only.

Bismuth though contraindicated in renal disease is a very safe drug but like mercury it is apt to cause stomatitis especially when the patient suffers from pyorrhea and if the mouth is found to be septic a visit to the dentist should always be advised.

### THE PROGNOSIS OF SYPHILIS

Since the introduction of the organic arsenical compounds and more lately of penicillin into the treatment of syphilis, the prognosis of the disease has improved beyond measure. It can now be stated with some certainty that an early case of syphilis energetically treated on the lines indicated is unlikely to relapse and that in the great majority of cases the infection is eradicated. In late syphilis the progress of the disease can in most cases be rapidly and effectively halted provided that irreparable damage to the cardiovascular or nervous systems has not already occurred.

**MARRIAGE**—No patient who has been treated for early syphilis should be permitted to marry until blood and cerebrospinal fluid have remained negative for at least two years after the cessation of treatment. Women should always be treated throughout their pregnancies if signs of syphilis are present in their consort or if they have previously received anti-syphilitic treatment even if their blood tests are negative. Treated late syphilitics are most unlikely to infect their spouses even though their blood tests remain positive but where the patient is a woman permission to marry should always be conditional on her agreeing to treatment with a standard course of penicillin during any subsequent pregnancy to insure against the remote possibility of her child becoming infected.

### CHANCROID

**Chancroid, Soft Sore or Ulcus Malleum.**—These names are sometimes loosely applied to any venereal sores which prove to be non-syphilitic but it is more correct to limit them to the fairly typical infectious





It cannot be too strongly emphasised that in this country chaneroid is a relatively uncommon disease and that in all cases a syphilitic infection should be rigorously excluded

## LYMPHOGRANULOMA VENEREUM

(Syn Lymphogranuloma Inguinale : Nicholas Favre Disease)

This condition—the so called climatic bubo—though common in tropical and sub-tropical areas is very rare in Great Britain being but occasionally seen among seafarers and other travellers. The causative agent is a filterable virus which can be artificially cultured in the yolk sac of the chick embryo. The incubation period is from five to twenty days.

The primary lesion is not typical though there is generally a history of a small genital vesicle or ulcer which rapidly healed and the patient usually first seeks advice on account of a comparatively painless enlargement of the inguinal glands. In women the condition sometimes remains undetected for a considerable time as the adenitis occurs in the intra abdominal glands presumably following a primary lesion on the cervix. Stricture of the rectum from a perianadenitis with adhesions may give rise to the first noticeable symptoms.

The adenitis may remain stationary for weeks or even months but as a rule suppuration eventually takes place.

There is a good deal of perianadenitis from the beginning and as this semi-soft enlargement is usually inguinal the mass becomes characteristically grooved by the inguinal folds.

**Diagnosis**—The aspirated gland fluid or pus does not contain spirochaetes or other organisms, and the blood tests for syphilis are negative and remain persistently so. Diagnosis is made by Frei's test. An injection of antigen (0.1 c.c.) prepared from the causative virus grown artificially on allantoic membrane is made intradermally into the forearm a control injection of uninfected egg protein being made into the opposite forearm. A positive reaction which appears within forty-eight hours is indicated by the appearance of a raised inflammatory area at the site of inoculation which persists for several days.

**Treatment**.—The disease responds well to aureomycin or terramycin (dose 4 grm daily for seven days) and in early cases good results have been obtained with sulphathiazole or sulphadiazine (dose 4 grm daily for from six to ten days).

**Granuloma Inguinale** (Syn Granuloma Venereum—ulcerating granuloma of the pudenda).—This tropical venereal disease as the name implies is a granulomatous process of the external genitalia or the surrounding tissues. The causative organism is the Donovan body (*Donovania granulomatis*) probably a protozoon, which has also been cultured on the yolk sac of the chick embryo. After a variable incubation period of from one to twelve weeks a papule or nodule appears on or near to the external genitalia presumably at the site of

inoculation. The gradually increases in size, softens, and ultimately breaks down. The condition has little tendency to heal and slowly spreads, particularly in the moist area between the scrotum and the thigh and up into the abdominal wall causing general destruction. The resulting ulcerative area is velvety and bright red; the edges are rolled and the exuberant granulation tissue bleeds easily. Donovan bodies are seen in tissue sections stained with hyematoxylin and eosin. The disease responds well to streptomycin; excellent results follow injection of 1 gram four times a day for from five to seven days. Good results also have been obtained with aureomycin and terramycin in the same dosage as for lymphogranuloma venereum.

C. I. M. McLELLAN

## CHAPTER VI

### TUMOURS AND CYSTS

#### TUMOURS

**A**S a result of intense and world wide study the nature of true tumour formation is well understood but its real causative factor (or factors) remains unknown. In the present state of our knowledge therefore no exact definition can be formulated. The best available is A mass of cells tissues or organs resembling those normally present in the body but arranged atypically which grow at the expense and independently of the organism without subserving any useful purpose therein. The term tumour is unfortunately used indiscriminately to include any abnormal swelling but its use should be restricted solely to true neoplasms and should not be applied to such processes as simple hypertrophy and inflammatory reactions.

#### ETIOLOGY

Although the essential causative factor is unknown several facts of etiological importance are recognised

1 **Age** incidence varies with different types of tumour but generally speaking the carcinoma ages are between 35 and 65 years the peak being reached in man at 55 and in women at 50. Sarcoma is not so commonly found in young people as was once thought and its age incidence is only slightly behind that of carcinoma. A few rare congenital tumours certain sarcomata and many teratomata are seen in childhood and adolescence.

2 **Sex**.—Malignant disease occurs more frequently in women than in men in the ratio of 3 : 2. This difference is largely accounted for by the high incidence in the breast and generative organs of the female. On the other hand cancer of the tongue buccal cavity pharynx and larynx is rare in women.

3 **Heredity**.—There is no real evidence to show that heredity has any important etiological significance.

4 **Locality**.—No convincing statistical evidence is available to support the theory of cancer houses and cancer districts nor is there the slightest evidence that cancer is either infectious or contagious.

5 **Injury and Irritation**.—The history of a blow is quite frequently found in carcinoma of the breast and in teratoma of the testis and it is possible that the injury may have provided the stimulus to new growth formation.

The clinical and experimental evidence in favour of chronic irritation forms a more formidable contribution. It is established beyond doubt that long-standing chronic irritation does produce malignant disease. A few examples must suffice viz the association of

inoculation. This gradually increases in size, softens and ultimately breaks down. The condition shows little tendency to heal and slowly spread, particularly in the moist area between the scrotum and the thigh and up into the abdominal wall, causing gross tissue destruction. The resulting ulcerative area is velvety and bright red, the edges are rolled and the exuberant granulation tissue bleeds easily. Donovan bodies are seen in tissue section stained with hematoxylin and eosin. The disease responds well to streptomycin, excellent results following injection of 1 gm. four times a day for from five to seven days. Good results also have been obtained with aureomycin and terramycin in the same dosages as for lymphogranuloma venereum.

C. L. M. McFILLIGOTT

## CHAPTER VI TUMOURS AND CYSTS TUMOURS

**A**S a result of intense and world wide study the nature of true tumour formation is well understood but its real causative factor (or factors) remains unknown. In the present state of our knowledge therefore no exact definition can be formulated. The best available is "A mass of cells or organs resembling those normally present in the body but arranged atypically which grow at the expense and independently of the organism without subserving any useful purpose therein." The term tumour is unfortunately used indiscriminately to include any abnormal swelling but its use should be restricted solely to true neoplasms and should not be applied to such processes as simple hypertrophy and inflammatory reactions.

### ETIOLOGY

Although the essential causative factor is unknown several facts of etiological importance are recognised.

1 **Age** incidence varies with different types of tumour but generally speaking the carcinoma ages are between 35 and 65 years the peak being reached in men at 55 and in women at 50. Sarcoma is not so commonly found in young people as was once thought and its age incidence is only slightly behind that of carcinoma. A few rare congenital tumours certain sarcomata and many teratomata are seen in childhood and adolescence.

2 **Sex**.—Malignant disease occurs more frequently in women than in men in the ratio of 3 : 2. This difference is largely accounted for by the high incidence in the breast and generative organs of the female. On the other hand cancer of the tongue buccal cavity pharynx and larynx is rare in women.

3 **Heredity**.—There is no real evidence to show that heredity has any important etiological significance.

4 **Locality**.—No convincing statistical evidence is available to support the theory of cancer houses and cancer districts nor is there the slightest evidence that cancer is either infectious or contagious.

5 **Injury and Irritation**.—The history of a blow is quite frequently found in carcinoma of the breast and in teratoma of the testis and it is possible that the injury may have provided the stimulus to new growth formation.

The clinical and experimental evidence in favour of chronic irritation forms a more formidable contribution. It is established beyond doubt that long-standing chronic irritation does produce malignant disease. A few examples must suffice viz. the association of

gall-stones and carcinoma of the gall bladder scrotal cancer in sweeps surface growths in paraffin workers the kangri cancer of the abdominal wall in the natives of Kashmir who carry their charcoal fires beneath their clothes the cancer arising in old lupus scars and finally the experimental production of cancer by the Imperial Cancer Research workers with tar painting in animals. The relationship between cigarette smoking and cancer of the lung is still hotly disputed.

### THEORIES OF TUMOUR FORMATION

These cannot be adequately dealt with in a textbook of surgery and the reader is referred to works on pathology for a full description. The *extrinsic* theory postulates the existence of a parasite or virus introduced from without which is responsible for the tumour formation but no evidence has ever been brought forward to support this view. There are several *intrinsic* theories among them being (1) the alteration of tissue tension by which the balance normally held between the epithelium and connective tissue of an organ is upset (2) Cohnheim's theory of the persistence of embryonic cells in the body after birth (3) theories of alterations and abnormalities of growth and (4) the theory of heterotype mitosis which implies that tumour cells are similar to reproductive cells in having half as many nuclear chromosomes as normal somatic cells. Lastly Owen's work seems to combine the *extrinsic* and *intrinsic* theories for he has described the existence of an ultra microscopic virus which can be isolated from certain animal growths. This virus cannot however produce any effect unless combined with his specific factor a virus free extract of the tumour cells. When this combination of virus and specific factor is injected into an animal of the same species a malignant new growth develops. This work is not necessarily applicable to the human and further corroboration is needed before it can be accepted. At the present time it must be acknowledged that the question of the origin of cancer has defied solution.

### STRUCTURE AND GROWTH OF TUMOURS

All tumours consist of two parts the supporting connective tissue framework or stroma and the tumour cells proper. The relationship between the two varies considerably in different growths for whereas in epithelial growths they are easily distinguishable in the connective tissue growths the stroma may be indefinable. The cells in innocent growths are typical i.e. they resemble their parent cells so closely that their origin is never in doubt but in malignant tumours the cells are often atypical i.e. they differ from their parent cells and tend to revert to embryonic or immature forms so that it may be difficult to identify the tissues from which they have arisen.

The stroma is derived from the connective tissue of the organ from which the tumour is growing and is the framework that carries the blood vessels and lymphatics which supply the tumour cells with nourishment and remove their products of metabolism. The stroma reaction may be so excessive as to strangle the tumour cells and bring

## TUMOURS AND CYSTS

about a natural cure but on the other hand the tumour may outgrow its stroma so that its central parts may be starved of blood and undergo degenerative changes

### INNOCENCY AND MALIGNANCY

All tumours are divided into two main groups the innocent and the malignant and in the great majority of cases it is possible to say with confidence to which group a tumour belongs although it is sometimes extremely difficult even for a pathologist to place a tumour in its proper class with certainty

**An Innocent or Benign Tumour** increases in size by uniform growth throughout the whole mass i.e. by expansion the surrounding tissues being compressed or pushed aside. It is enveloped in a true capsule of fibrous tissue derived from the tissues of the host by compression and tissue reaction. It is often multiple does not recur after removal and does not produce metastases

**A Malignant Tumour** is almost invariably fatal unless removed or destroyed. It is not however this ultimate result which forms the criterion of malignancy but rather certain definite properties which these tumours possess. These accepted signs are (1) Constant and steady increase in size with varying rapidity in different cases (2) a tendency for the cells to become embryonic in type (3) the tumour extends its borders by an infiltration of the surrounding tissues which are gradually destroyed or enveloped (4) involvement of the skin or mucous membrane leads to ulceration or fungation (5) metastases are formed in the lymph glands and viscera (6) the growth recurs locally after removal unless all its ramifications have been excised and (7) cachexia and anaemia occur as late manifestations

### METHODS OF SPREAD OF MALIGNANT TUMOURS

A malignant growth spreads locally by infiltration and generally throughout the body by dissemination

**Local Infiltration** is the process by which the growth extends its borders and spreads into the surrounding tissues. It is the earliest sign of malignancy because when overactive cells penetrate their limiting or basement membranes and enter the tissues beneath them infiltration has begun and a malignant process has been established. Active growth in malignant tumours occurs chiefly at the periphery and the surrounding tissues are invaded by columns or groups of cells which work their way between muscle bundles and fat lobules into tissue spaces and into lymphatic and blood vessels. These tissues are not displaced and pushed aside but are enveloped and destroyed by the advancing tumour cells (Fig. 18)

**Dissemination** is the process by which the tumour spreads beyond its site of origin and gives rise to secondary deposits or metastases in other tissues and other organs of the body. It is the general rule that these secondary growths correspond in appearance and behaviour to their parent tumours but this is not always so. The metastasis may be more or less actively growing than the primary growth it may completely dominate the clinical picture though as a rule the



primary is larger than any of its secondaries a primary malignant melanoma may contain little pigment whereas its secondary deposits may be jet black. Such examples may be multiplied but usually the metastases breed true to type. Another feature of importance is the site in which the secondary deposits develop. All forms of carcinoma affect the lymph glands which drain the area while growth in the area of the portal circulation tend to metastasise in the liver. Certain tissues appear to offer favourable conditions for the development of secondary deposits of given tumours and they are therefore termed tissues of predilection. The metastases for example of carcinomata of the breast thyroid prostate and kidney show a

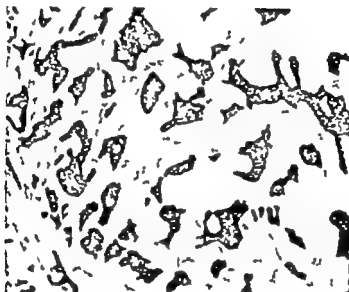

FIG. 14

Section from the growing margin of a carcinoma simplex of the breast. (Groups of carcinoma cells are seen infiltrating fatty tissue. (Kollr.)

particular tendency to settle in bone whereas the brain pancreas, intestine spleen and skeletal muscle are rarely the seat of secondary growths. Another important fact is the time at which secondary growths appear after the recognition of the primary tumour. Different growths in similar organs vary greatly in this respect. Some tumours disseminate so rapidly that within a few weeks the case is hopelessly inoperable while in others the patients remain free of any demonstrable secondary deposit for many months.

Dissemination may occur in one of three ways —

- 1 Permeation
- 2 Embolism
- 3 Transplantation.

PERMEATION is the gradual extension of a tumour by active growth of cells in and along lymphatic vessels (Fig 10). It is seen well beyond the periphery of the growth and constitutes the most advanced limit of extension of the tumour. The lymph vessel is occupied and distended

# TUMOURS AND CYSTS

80

by cancer cells its walls become stretched and later will burst. The presence of these cells within the lymphatic calls forth a perilymphatic

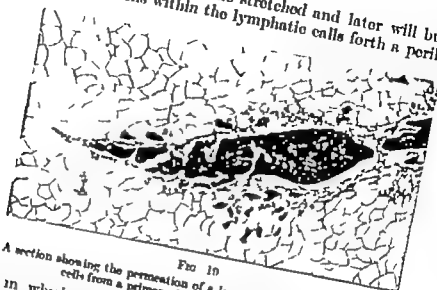

FIG 19

A section showing the permeation of a lymphatic vessel by carcinoma cells from a primary focus in the breast (Kette)  
reaction in which round cells and fibroblasts are laid down until eventually the cancer cells are strangled and killed the lymphatic vessel

FIG 20

Diagram illustrating permeation of a lymphatic vessel from a carcinoma of the breast (seen at left lower edge in green). A solid column of carcinoma cells is seen growing inside an intact lymph vessel to the right. Farther back is seen a perilymphatic round-celled infiltration, and behind this cancer cells have broken through the basement membrane and are infiltrating in fat and breast tissue. From this area also is seen a lymph capillary from the skin in process of permeation. Near the growth the black line represents the final occlusion of the damaged lymphatic by fibrosis.

being converted into a fibrous cord. At the distal end however the column of cells is still advancing by active cell division, and nodules of growth may appear at some distance from the primary tumour having no apparent connection with it (Fig 20) Sampson Handley has

shown that permeation occurs in vessels of medium size in which the force of the current is insufficient to sweep the cells away as emboli. He has also pointed out that although the processes of infiltration and permeation have certain superficial resemblances they are separate and distinct in several important particulars.

Infiltration occurs in tissue interspaces. Is the earliest sign of malignancy is best seen at the macroscopic growing edge and is a slow process. Permeation is limited to lymphatic vessels is of later occurrence is best seen at the microscopic growing edge often several inches from the apparent margin and is a comparatively rapid process. These two methods of spread are interchangeable for permeating cancer cells may burst their way through the walls of the lymphatic vessels and infiltrate the surrounding tissues while an infiltrating group of cells may erode and enter a lymphatic vessel and begin to permeate it.

EMBOLISM may occur in either the venous or the lymphatic circulations small groups of malignant cells gaining admission to the lumen of these vessels by direct invasion of their walls. Such cells are then carried along in the circulation until they are arrested in the first capillary system they encounter e.g. the lungs liver or lymphatic glands. In sarcoma embolism is the most important method of dissemination but in carcinoma it appears to occur late in the disease and although important it is variable in occurrence and in many cases is overshadowed by infiltration and permeation.

TRANSPLANTATION of tumour cells from a parent growth to a new situation is an uncommon phenomenon in human pathology.

Transplantation by contact has occurred from lip to lip from cervix uteri to vaginal wall and in hollow viscera from one wall to another as in cases of papillomata of the bladder.

Transcrotomic implantation refers to serous membranes e.g. the pleura and the peritoneum. If a nodule of growth appears on the parietal layer of a serous membrane small groups of cells may be detached from its surface by the movements of the viscera and may be grafted on to the membrane either in the immediate vicinity or at a distance. A notable example of this process is the "Krukenberg" tumour of the ovary usually bilateral which is secondary to a gastric carcinoma.

Transplantation by inoculation may occur in the course of operation for the removal of malignant growths tumour cells being split in the exposed tissues an early local recurrence resulting.

### CLASSIFICATION OF TUMOURS

There are so many varieties of tumour and so many transitional forms that a classification of real value is a matter of great difficulty and for purposes of description the following arrangement has many advantages —

#### 1. Innocent Connective Tissue Tumours

Fibroma	Chondroma	Myoma
Lipoma	Osteoma	Neuroma
Myxoma	Odontoma	Clioma
Chordoma	Osteoclastoma	

- B Malignant Connective Tissue Tumours  
Sarcoma.
- C Innocent Epithelial Tumours  
Adenoma and Papilloma
- D Malignant Epithelial Tumours  
Carcinoma including Hypernephroma
- E Melanoma
- F Endothelioma including
  - Hæmangioma
  - Lymphangioma
  - Meningioma
- G Teratoma.

## THE INNOCENT CONNECTIVE TISSUE TUMOURS

### FIBROMA

A fibroma is derived from fibrous connective tissue which is a component of most parts of the body but in spite of its wide distribution a true fibroma is of rare occurrence. It is an innocent tumour which compresses the surrounding tissues to form a capsule and when near the surface of the body or of the alimentary canal it tends to project as a pedunculated growth. It is described as being of two varieties hard and soft.

The hard fibroma (Fig 21) is a firm lobulated tumour which on section is seen to be composed of fibrous tissue having a white glistening whorled appearance. It consists of fibrous tissue and fibroblasts arranged in interlacing bundles so that lobules are formed which are separated by a delicate stroma of connective tissue carrying fine capillary vessels. These tumours tend to undergo degenerative changes of a mucoid or calcareous type.

The soft fibroma is more cellular and contains less adult fibrous tissue. Its tissue spaces are wider it is more vascular and there may be edematous fluid in it. It is a much softer tumour and may be mistaken for a lipoma or a sarcoma.

The diagnosis of a true fibroma should never be made until a



FIG. 21  
A hard fibroma of the palm of the hand.

microscopic section has been examined because fibrous tissue is an intrinsic part of every new growth and of so many inflammatory processes. In soft fibromata in particular the appearances may be so difficult that a pathologist may find it impossible to give a definite opinion as to whether the growth is innocent or malignant.

Fibromata may occur in any part of the body but the following are the commonest situations —

1 In the skin *keloid scars* are due to irritation or injury and are sometimes seen in operation wounds (see Fig. 2). They consist of an excessive production of fibrous tissue and are not truly neoplastic but inflammatory in origin (see p. 13).

2 In the nerves *Neurofibroma molluscum fibrosum* or Von Recklinghausen's disease affects the fibrous sheaths of subcutaneous nerves leading to the formation of varying numbers of nodules beneath the skin. The condition may be confined to one nerve and its branches or may be so widespread that the whole body is studded with nodules. The tumours vary in size and consistence and after some time become pedunculated from stretching of the overlying skin.

*Plexiform neuroma* is a similar condition except that it is diffuse and not localised. It commonly affects the nerves of the head and neck and rarely those of the trunk. The nerves are thickened and tortuous and the overlying skin may become hypertrophied and wrinkled.

*Elephantiasis neurotiformis* of Virchow is associated with neuro-fibromatosis of a limb or part of the body in which the skin and subcutaneous tissues are the seat of fibrosis and lymphatic oedema.

In all these conditions sarcoma is likely to supervene in one or more of these tumours which will suddenly take on greatly increased growth.

3 In muscles and fascia (desmoids) especially of the abdominal wall, and in connection with the periosteum fibromata are occasionally seen.

4 In submucous and subserous tissues of the alimentary canal they form pedunculated polypi covered either with mucous membrane or peritoneum.

5 They are described in connection with certain glands e.g. the breast, ovary, prostate and kidney but such conditions are inflammatory in origin or the fibrosis is part of a fibroadenomatous growth.

6 In the alveolar margins in the mouth they occur as the *fibrous epulis* (p. 339).

## LIPOMA

A lipoma is a slowly-growing innocent tumour and consists of fat cells of adult type. The groups of cells are supported by delicate connective tissue in which run a few well-defined blood vessels. They are of two types viz. encapsuled and diffuse.

Encapsulated Lipomata are classified by their situation as follows —

- |                 |               |
|-----------------|---------------|
| 1 Subcutaneous  | 4 Parosteal   |
| 2 Subfascial    | 5 Subsynovial |
| 3 Intermuscular | 6 Subserous   |
| 7 Submucous     |               |

**SUBCUTANEOUS LIPOMATA** vary greatly in size. They form rounded lobulated swellings which have a well-defined border and are very freely movable. They are not fixed to the underlying deep fascia but they are attached to the skin by fibrous trabeculae so that when they are moved dimpling of the skin is produced. They are soft and often give a false impression of fluctuation. These tumours may occur in any part of the body and either grow very slowly or remain the same size for many years. In rare instances rapid growth suddenly occurs and a sarcomatous change should be suspected. Some lipomata have a mixed origin and fibro-lipomata, myxo lipomata and angio-lipomata are described the last-named being seen in infants and young children. The diagnosis is usually easy the mobility lobulation and softness of the swelling serving to differentiate it from a sebaceous cyst or cold abscess.

FIG 22  
A diffuse lipoma of the neck.

**SUBFASCIAL AND INTERMUSCULAR LIPOMATA** occur beneath the deep fascia and among muscle bundles. It is usually impossible to detect the lobulation and during contraction of the muscle they may be rendered so tense as to appear hard and be mistaken for a ganglion, a cold abscess or a sarcoma (Fig 23).

**PAROSTEAL LIPOMATA** are rare arise from the outer surface of the periosteum and are usually mistaken for sarcomata.

**SUBSEROUS LIPOMATA** occur beneath the visceral and parietal layers of the peritoneum and are not infrequently met with in connection with hernial sacs.

**SUBSYNOVIAL LIPOMATA** occur beneath synovial membranes e.g. in the knee-joint.

**SUBMUCOUS LIPOMATA** occur rarely in the gastro-intestinal canal and give rise to one variety of polypus.

**Diffuse Lipomata** occur in the front and back of the neck (Fig 22) over the shoulders and elsewhere in the body. They are more in the nature of a diffuse hypertrophy rather than a true new growth.

They may be multiple and symmetrical and are often met with in men who have lived sedentary lives and drunk to excess.



FIG. 23

A large lipoma arising from the region of the gluteal maxima.

**ADIPOMA DOLOROSA** or Dercum's disease affects women at the menopause and results in deposition of masses of fat in various parts of the body. The condition is a manifestation of hypothyroidism and is associated with severe neuralgic pains.

### MYXOMA

A myxoma is a tumour composed of embryonic connective tissue comparable to that found in the umbilical cord and is one of the rarest of all new growths. Mucoid degeneration occurs in many tumours and a myxomatous appearance results again oedema in a fibroma or in an inflammatory polypus may lead to mistakes in diagnosis.

A true myxoma consists of embryonic connective tissue cells with fine long radiating processes separated widely from each other. The spaces in this meshwork are filled with mucin. Clinically they appear as firm rounded and elastic tumours which contain a glairy fluid. It is probable that a *ganglion* may be of this nature.

### CHORDOMA

A chordoma arises from the remnants of the notochord at the base of the skull or in the sacro-coccygeal area. These tumours are very rare and of doubtful innocence. Microscopically they resemble chondromata but are alveolar in arrangement and more cellular.

### CHONDROMA

A chondroma is an innocent tumour composed of hyaline or fibro-cartilage being of slow growth and having a definite capsule. When of large size it becomes lobulated. On section it is blue-grey in colour, semi-translucent and homogeneous. These tumours are liable to several types of degenerative processes such as calcification ossification myxomatous and sarcomatous changes. Microscopically their structure differs from normal hyaline cartilage only in the variation in size, number and arrangement of the cells.

Chondromata are quite common and arise in connection with (1) long bones, the short bones of the hand and foot, the pelvis and the ribs; (2) normally existing cartilage; and (3) in certain organs which normally contain no cartilage e.g. testis, ovary, kidney etc. These last are examples of teratomata and not pure chondromata. Clinically these tumours are of three types.

**Exochondromata** may be either single or multiple. They arise from the shafts of long bones close to the epiphyseal line and it is probable that they grow from islands of epiphyseal cartilage which

have been separated and displaced from their parent cartilage by such diseases as rickets. This type invariably becomes converted into true bone and is then known as a cancellous osteoma. Another type of enchondroma arises from the shafts of long bones forming large lobulated tumours, which may undergo several changes such as calcification ossification and sarcomatous degeneration. They give symptoms only by pressure on surrounding structures *e.g.* pain from nerve involvement or mechanical interference with movement of a limb.

Enchondromata are frequently multiple and occur in the metacarpals and phalanges of the hand (Fig 24) and occasionally in the feet. They arise in isolated



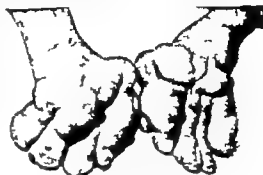

FIG 24

Multiple enchondromata of the hands in an elderly woman.

cartilaginous rests of the original cartilage from which the bone develops and are seen in young adults. They produce a fusiform enlargement of the shaft of the affected bone and if they grow to a large size the shell of bone will give way and the tumour grows into the surrounding structures. Enchondromata never form bone but become calcified and occasionally sarcomatous in which case a spontaneous fracture may be the earliest sign. Diagnosis is made by X rays and treatment consists in local excision of the tumour followed if necessary by bone-grafting.

Cystic Chondromata occur in the bones of the pelvis and the ribs forming lobulated tumours which neither ossify nor calcify but undergo myxomatous degeneration with the formation of cystic spaces and later tend to become sarcomatous especially after an incomplete removal. The treatment of these tumours in the ribs is a resection of that part of the rib which carries the growth those growing in the pelvis are frequently not amenable to operative removal and if such attempts are made usually recur as rapidly growing chondrosarcomata. X ray or radium therapy offers the best chance of success.

### OSTEOMA

Osteomata are benign tumours of bone and are of two distinct types cancellous and ivory.

Cancellous Osteomata are either single or multiple and are the result of ossification of enchondromata. They arise in displaced islets of epiphyseal cartilage and may be associated with rickets. The multiple type often show a familial tendency several members of the same family being affected. They appear about puberty and continue to grow till the parent cartilage disappears. They consist of true cancellous bone with a covering of compact bone and have a cap of hyaline cartilage. An adventitious bursa frequently develops over the surface of the cartilage.



Clinically these tumours appear as hard outgrowths from the bone near an epiphyseal line usually having a narrow pedicle, the soft tissues being freely movable over them. The only symptoms are pain from pressure on nerve trunks and some form of interference with the movement of the neighbouring joint due to the sudden slipping of a tendon across the osteoma accompanied by a slightly sickening sensation.

*Treatment* consists in removal if any symptom is present. The pedicle is chiselled through flush with the surface of the shaft of the bone great care being taken to remove the cartilage entirely lest a recurrence should occur.

**Ivory Osteomata** arise in the membrane bones of the skull forming rounded sessile masses which grow either outwards beneath the scalp or inwards towards the dura. The external ones are sometimes accompanied by pain but the internal are symptomless unless they reach a large size and press upon the subjacent area of brain. These tumours may affect the orbit and displace the eyeball encroach upon the auditory apparatus and cause deafness or fill up one of the nasal air sinuses.

*Treatment* is not called for unless there are definite symptoms in which case the tumour should be removed with a margin of normal bone around it.

Certain *exostoses* which are not truly neoplastic may usefully be mentioned here. Bony outgrowths may occur in certain situations where the bone is subjected to constant pressure or tension for example in the condition known as *riders bone* ossification spreads from the adductor tubercle into the adductor magnus tendon and a traumatic exostosis results. The well known "*os calcis spur*" with ossification extending into the long plantar ligament is another example. The *subungual exostosis* usually occurs in the big toe from the terminal phalanx of which a bony spur projects beneath the nail. The latter becomes broken and distorted and finally the exostosis reaches the surface and is covered with a mass of exuberant granulations. It is inflammatory in origin and gives rise to considerable pain. The treatment consists in removal of the exostosis the nail and all diseased tissue.

**Osteoid Osteomata**—This interesting condition is uncommon. It occurs in long bones causing localised thickening and sclerosis of the shaft. X rays show a small circular area within the dense new bone. In this area is a circular shadow resembling cancellous bone surrounded by a halo of absorption. The lesion causes pain and great local tenderness. Excision effects immediate relief.

## ODONTOMA

Odontomata are tumours arising in connection with the teeth which are developed from a downgrowth of epithelium into the anlage of the jaw. This downgrowth forms the enamel organ and is surrounded by a condensation of mesoblast from which is developed the dental sac dentine and cement substance. The odontomata

## TUMOURS AND CYSTS

arise from errors of development of these various structures and may therefore be of mixed origin. Only two of them are important in human pathology.

The Epithelial Odontome, Fibrocystic Disease of the Jaw or Adamantinoma (Fig 25) arises in the remains of the epithelial origin from which the enamel organ is produced. Being of downgrowth from which the enamel organ is produced. Being of epithelial origin its description may appear out of place among the connective tissue tumours but it occurs in the jaws as a primary growth and it is customary to include it in this category. It affects the lower jaw of young adults in which it forms a considerable size expanding and eroding the bone. Macroscopically it appears as a fibrous tumour containing cysts of varying size and number. Microscopically it consists of branching masses of epithelial cells lying in a dense fibrous stroma the outer cells being columnar the inner ones flattened and numerous cysts containing mucoid fluid are present (Fig 26).

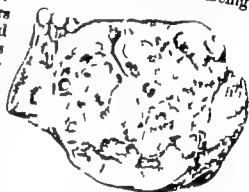

FIG 25

An epithelial odontome or fibrocystic disease of the lower jaw

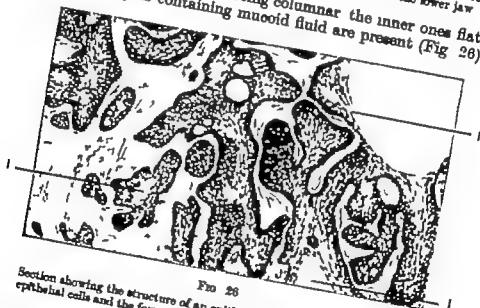

FIG 26

Section showing the structure of an epithelial odontome. The columns of epithelial cells and the formation of cystic spaces are well seen (1). (Katie.)

'treatment is local excision of the growth in its early stages but when it is large the affected part of the jaw must be removed and a graft inserted.

A tumour of similar histology and clinical behaviour has been described in the upper end of the tibia. The Follicular Odontome or Dentigerous Cyst results from the imperfect development of a secondary tooth which remains unerupted. Certain changes occur in the dental follicle which lead to the formation of a cyst. The tooth is usually imperfectly formed

and is attached to the cyst wall in an abnormal position being either inverted or horizontal. The cyst occurs in either sex and in either jaw but more commonly in the maxilla which it expands. It is readily diagnosed because there is a tooth missing in the dental arcade in the region of the swelling (unless the milk tooth persists) there is no history of an extraction and an X ray shows the retained tooth.

Treatment consists in resection of the cyst intact with the contained tooth.

The Composite Odontoma is rare and consists of a hard mass in which enamel dentine and cement are intermingled without any attempt at the formation of a tooth.

The Cementoma is a tumour consisting of cement substance only which arises from ossification in the capsule around the developing tooth germ.

The Radicular Odontoma consists of cement and dentine and develops at the root of a tooth. It gives rise to great pain.

The Compound Follicular Odontoma is a follicular odontoma involving more than one tooth germ and many ill formed denticles are present in the cyst.

The Fibrous Odontoma does not occur in human beings. It is due to fibrosis around the dental sac.

### OSTEOCLASTOMA

These tumours have been known in the past as myelomata or myeloid sarcomata and considerable difference of opinion has existed as to their nature. The multinucleated giant cells in which these



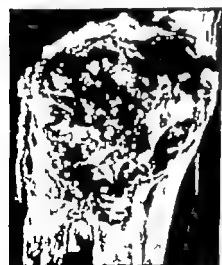

FIG. 27

The upper end of a tibia replaced by an osteoclastoma, the hemorrhagic appearance of which is well seen.

out surface is hæmorrhagic partly yellow and partly dark red in colour and cysts filled with blood clot are commonly seen (Fig 27).

tumours abound have been regarded as derivatives of the myeloplaxes of the red marrow and the tumours were thought to be growths of the marrow and not of the bone itself. It is now accepted however that they are derived from the specialised bone reticulum from which the osteoclasts are developed and are therefore truly primary bone tumours. The term myeloma is misleading and that of myeloid sarcoma doubly so and the more accurate term osteoclastoma is adopted here.

Osteoclastomata are formed in the long bones the sternal end of the clavicle and the jaws. They are especially common in the upper end of the tibia lower end of the femur lower end of the radius upper end of the humerus and in the jaws. The

Microscopically the appearances are characteristic the giant cells being very numerous, varying in size and containing large oval nuclei which are scattered irregularly throughout the plasma. They lie in a stroma of oval or spindle-shaped mononuclear cells and numerous small blood vessels are present (Fig 28)

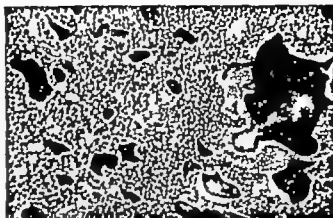

FIG 28

Section of an osteoclastoma of the femur showing the multi nucleated giant cells. (Kettle.)

These tumours begin in the interior of the bone and the cancellous tissue is slowly eroded the bone being thinned and expanded until finally the growth erupts through it and pushes its way into the soft tissues. They are generally regarded as benign tumours although a few cases of metastases are on record.

The Myeloid Epulis is an osteoclastoma which occurs in the jaws and arises from the bone immediately beneath the periosteum (Fig 29). It appears as a reddish soft swelling beneath the mucous membrane of the alveolar margin often in close relationship to one or two teeth (p 330).

Treatment depends on the size of the growth the degree of involvement of the bone and the bone affected. In early cases in which the stability of the bone is not seriously destroyed, local excision of the tumour and of the affected area of bone should suffice. When the growth has destroyed the bone extensively a resection of that part of the bone should be carried out and a graft put in to replace it in the upper extremity. In



FIG 29

Section of a myeloid epulis of the jaw. The giant cells are seen encroaching upon the subepithelial connective tissue. (Kettle.)

This procedure will give excellent results

the lower limb such an operation may be impracticable without leaving an unstable and useless limb in which case an amputation should be performed.

**Multiple Myelomatosis** is a rare disease. Multiple greivish white tumours occur throughout the whole bony system—the ribs, sternum, skull and small bones of the hands and feet being especially affected. Many of these may appear simultaneously or one tumour may be present for some time and later be followed by others throughout the skeleton. The pathology of these tumours is still undecided the typical giant cells of the osteoclastoma are absent and the stroma is far more suggestive of a sarcomatous process. The view obtaining most support at present is that these tumours are plasma-celled sarcomata. They are often accompanied by the presence of Bence-Jones albumose in the urine and by a positive Wassermann reaction but this is not constantly present. In their late stages pyrexial attacks may occur.

### MYOMA

**Myomata** are tumours of muscle and are of two types the leiomyoma of smooth and the rhabdomyoma of striped muscle.

**Leiomyomata** may theoretically occur in any part of the body in which smooth muscle exists but actually they are of great importance only owing to their frequent occurrence in the uterus as *fibroids*. They form rounded and encapsuled tumours which on cross-section are very tough ivory white or pinky white in colour and resemble a fibroma having the same whorled appearance. Microscopically they consist of interlacing bundles of smooth muscle fibres and fibrous tissue the relative amounts of which vary greatly in different tumours.

**Rhabdomyomata** are exceedingly rare and the number of properly authenticated cases is small. They have been described in the œsophagus, kidney, tongue and skeletal muscle. Striated muscle is seen in some teratomata and in teratoblastomata and rhabdomyosarcomata are recognised especially in the kidney.

### NEUROMA

True neuromata are rare. Amputation neuromata (Chap. LI) and neurofibromata (p. 92) are not true new growths of nerve tissue. Certain rare tumours in connection with the sympathetic ganglia, the medulla of the suprarenal gland and the central nervous system are described as ganglioneuromata and neuroblastomata but these are not pure nerve tumours being mixtures of neural tissues of many types.

### GLIOMA

**Gliomata** arise from the supporting tissue of the central nervous system the neuroglia which although it is developed from epiblast has taken on the characters of connective tissue and the gliomata are regarded as tumours of connective-tissue origin yet their occasional resemblance to epithelial tumours sometimes makes diagnosis difficult. They may be found in any part of the central nervous system or its derivatives but the majority occur in the brain.

Four varieties are described. A **Medulloblastoma** occurs in the cerebellum of young children, sometimes obstructing the fourth ventricle and thereby causing hydrocephalus. It resembles a small round-celled sarcoma but its cells are oval and have a pseudo rosette appearance.

**Spongioblastoma multiforme** is a rapid growth of the neurospongium arising in the cerebrum of middle-aged people. It consists of large angular cells with little intercellular substance, multiple cystic degenerative changes being often seen.

**Oligodendroglioma** is a less common lesion in the frontal lobe.

**Astrocytoma** is a lesion of early life derived from mature glial cells and is composed of small glial cells with a rather dense network of fibrils.

These tumours occur only in the brain and spinal cord and their histological characteristics place them in the category of innocent tumours. Nevertheless they are particularly lethal owing to their compression of the brain or involvement of vital centres in the hind brain.

## THE MALIGNANT CONNECTIVE-TISSUE TUMOURS

### SARCOMA

Sarcomata are malignant tumours derived from connective tissue and are characterised by the embryonic nature of the cells, rapidity of their growth, infiltration of surrounding tissues and their widespread

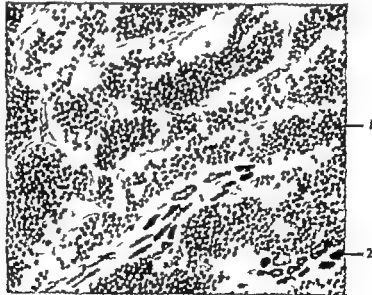

FIG. 30

Section of a small round-celled sarcoma invading muscle.  
(1) Sarcoma cells, (2) muscle fibres. (Kallo.)

dissemination. Their histological picture often presents great difficulties in diagnosis for they bear a marked resemblance to the processes of inflammation and repair.

They are composed of actively growing undifferentiated cells which are scattered diffusely throughout the growth in an intercellular matrix.

and have little supporting stroma. The vitality of the cells is shown by the numerous typical and atypical mitoses present in their nuclei.

The blood vessels of such growths are poorly formed and consist of blood spaces and tubes lined by a single layer of endothelium. These lie in close contact with the cells of the tumour and the fragility of the blood vessels is responsible for the hæmorrhages which so frequently complicate sarcomata and for the early and rapid dissemination by the venous blood stream which accounts for the frequency of pulmonary metastases in these tumours. Spread also occurs by local infiltration and by lymphatic permeation and embolism.

Degenerative changes are very frequent in sarcomata owing to their rapid growth and to the delicacy of the blood vessels. Hæmorrhage into the tumour areas of quiet necrosis and fatty degeneration are all common and myxomatous degeneration is seen in some fibro-sarcomata.

**CLASSIFICATION.**—It is not possible to adopt a purely histogenic classification for the cells are often too undifferentiated for their origin to be recognised. It is customary therefore to group them according to the shape of their cells.

- 1 Round-celled sarcoma—large and small
- 2 Spindle-celled sarcoma—large and small.
- 3 Out celled sarcoma
- 4 Giant celled sarcoma

Other types present such features that their origin cannot be in doubt e.g.

- |                    |                  |
|--------------------|------------------|
| 5 Fibro-sarcoma    | 8 Osteo-sarcoma  |
| 6 Myxo-sarcoma     | 9 Lympho-sarcoma |
| 7 Chondro-sarcoma. | 10 Myo-sarcoma   |

**Small Round-celled Sarcomata** are the most malignant of all tumours. They are composed of small round cells closely resembling



FIG. 31

A large fungating sarcoma of the buttock.

the lymphocytes of the blood being slightly larger and having a more deeply staining nucleus (Fig. 30). These tumours are highly vascular and they usually exhibit degenerative changes e.g., hæmorrhage and necrosis. They disseminate rapidly by the blood stream, metastases appearing in all parts of the body and death occurs within a few weeks or months. These tumours may arise anywhere in the body and there is often nothing to indicate their exact origin though they seem to show some predilection for the fascia covering muscles (Fig. 31).

**Large Round-celled Sarcomata** are composed of larger cells than the preceding variety and their matrix and stroma are more clearly defined. They occur in the skin, the muscles and many

of the viscera and in addition to widespread vascular dissemination they give rise to an enlargement of the neighbouring lymph glands.

**Spindle-celled Sarcomata** are composed of fusiform cells which vary greatly in length and breadth but which possess a single long oval nucleus (Fig 32). These cells are grouped in bundles which

FIG 32

Section of a spindle-celled sarcoma. (Keller.)

form a fine interlacing network and so intimate is their relationship to the blood vessels that they appear to form the walls of blood spaces. These growths form large solid tumours having no well defined margin that they appear to be encapsuled. Hæmorrhage is not a usual complication but they tend to undergo advanced mucoid degeneration. They are formed in all parts of the body while the smaller celled type arising in the connective tissues generally while the larger-celled type is associated with periosteum and smooth muscle.

**Oat-celled Sarcomata** are midway in both appearance and behaviour between the round and the spindle-celled types. They are met with in muscle sheaths, periosteum and connective tissues of viscera.

**Polymorphic and Giant-celled Sarcomata** exhibit a remarkable variation in the size and shape of their cells some of which are multi-nucleated giant cells. They occur in bones and other parts of the body but in their general behaviour they differ little from the spindle-celled variety.

**Fibrosarcomata** are slowly growing infiltrating tumours which give rise to metastases very late. They form spindle-shaped swellings and often become soft from oedema and myxomatous degeneration.

**Myxosarcomata**.—The majority of tumours thus named are in reality examples of myxomatous degeneration in pure sarcomata such a change being common in spindle-celled fibrosarcomata. The true



**myxosarcoma** is very rare highly malignant and forms metastases rapidly

**Chondrosarcomata** are derived from cartilage and are seen in connection with bone or normally existing cartilage. They form large tumours which appear to be simple chondromata and they vary greatly in their degree of malignancy. In some tumours the sarcomatous elements predominate while in others these need to be searched for in the peripheral parts of the tumour. They neither grow rapidly nor disseminate widely or early.

**Osteosarcomata** vary widely in their histological picture (Fig 33) some consisting almost entirely of bone others being nearly devoid of it and their metastases vary similarly in the amount of bone they produce. Dissemination may likewise be either early and extensive or late and slight.

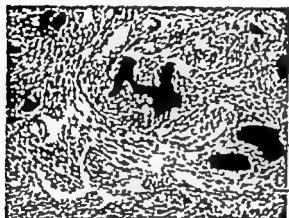

FIG. 33

Section of an **osteosarcoma**. (1) Islands of bone in  
(2) sarcomatous tissue (Ende)

**Lymphosarcomata** bear a certain resemblance to round-celled sarcomata but differ from them in some important respects. They arise in lymphoid tissue most commonly in that of the intestinal canal, mediastinum, tonsil and cervical glands. They form large round firm tumours which have a homogeneous appearance on section. They infiltrate locally and

form metastases only in the neighbouring lymph glands. Microscopically they consist of small round cells with a well marked capillary blood supply and a definite though delicate intercellular fibrous framework which will distinguish them from the round-celled sarcomata. The mediastinal tumours may possibly arise in remains of the thymus.

The intestinal growths spread in the submucous coat and do not ulcerate but invading the adjacent lymph glands form a large tumour. While this remains localised a drastic removal holds out some hope of success. (See also p 313)

**Myosarcomata** are of two types derived from either smooth or striated muscle.

**Leiomyosarcomata** are occasionally met with in the alimentary canal. The cells are arranged in bundles and a longitudinal striation may be seen. They are highly malignant tumours forming metastases both in lymph glands and solid viscera.

**Rhabdomyosarcomata** are rare tumours the essential histological feature of which is the cross-striation and this may be difficult to demonstrate. Striped muscle is sometimes found in a teratoma.

## THE INNOCENT EPITHELIAL TUMOURS

Epithelial cells form the lining membranes to the many surfaces of the body and the many glandular structures derived from them. Whether arranged as a surface covering or as a solid gland the epithelial cells are always in contact with one another and there is no intercellular substance as is present in all connective tissues. These cells are enabled to assume a distinctive arrangement in different parts of the body from the presence of a supporting scaffold of connective tissue which also transmits the blood and lymph vessels. It is evident that a pure epithelial growth cannot occur because in every case the stroma must keep pace with the epithelium but it is the proliferation of the epithelium which is of prime importance in these tumours and for this reason it is simpler and less confusing to refer to them as epithelial tumours.

The innocent epithelial tumours always reproduce though atypically the structure of the parent epithelium. Two types therefore exist, the papilloma growing from surface cells and the adenoma arising in glandular or secreting cells. Papillomata always grow away from the surface the cells being arranged around a central core of vascular connective tissue. Adenomata grow beneath the surface in solid or tubular masses. In the latter group the tubules may dilate to form cysts into which papillomatous processes can grow giving rise to a papillary cyst adenoma.

These two groups conform to certain general principles of behaviour. They progress slowly they neither infiltrate nor disseminate their cells retain a close resemblance to the normal and they possess a well-defined blood supply. Degenerative changes are not usual and are more in the nature of an excess or a perversion of the normal physiological activity of the cells. For example the 'horny degeneration' in a papilloma of the skin is merely an excessive production of keratin and the over activity of an adenoma results in a colloid or mucoid degeneration. In very slowly growing adenomata fatty, myxomatous, hyaline and even calcareous changes may be seen. Papillomata are liable to inflammation and ulceration. Finally both adenoma and papilloma may undergo a carcinomatous change especially the latter which many observers regard as a pre-cancerous condition in certain situations e.g. the urinary bladder and the breast.

### PAPILLOMA

Papillomata of the skin or warts (Fig. 34) are hard tumours with a broad base of attachment to the skin. Their surface is fissured, but the processes are always short. They are frequently multiple often show pigmentation and may form a horn from excessive keratinisation.

Papillomata of a mucous surface present a villous appearance being composed of long delicate processes arising from a central stalk. They are commonly seen in the urinary bladder where they are very soft and bear a striking resemblance to certain forms of seaweed.

Another type occurs in the intestines consisting of single, thick, finger like processes hundreds of which may be present in the condition known as colitis polyposa

Intracystic papillomata are seen in cysts of the ovary breast and thyroid and vary in structure from coarse branching growths to fine delicate villous processes

Microscopically papillomata consist of a core of vascular connective tissue around which is grouped one or more layers of cells of the same



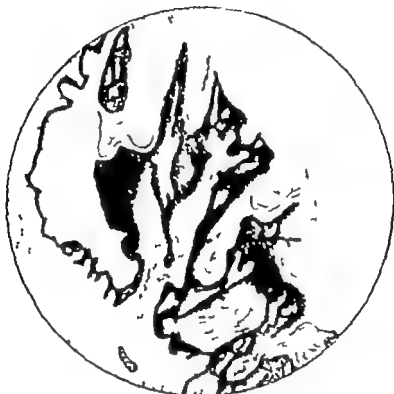

FIG. 31

A papilloma of the skin.

type as the epithelium from which the tumour is growing. Secondary outgrowths of epithelium and stroma from the main stem will give rise to a complex compound papilloma but the essential structure remains unchanged. Many papillomatous processes are not true new growths but are infective in origin e.g. the multiple venereal warts of the external genital organs and molluscum contagiosum

### ADENOMA

Adenomata are encapsuled tumours composed of epithelial cells which in size shape and arrangement closely resemble the normal tissue from which they arise and further show a remarkable tendency to reproduce the function of their parent cells. Since adenomata may occur in any glandular structure in the body they will present a very varied structure. The histological characteristics of the

individual adenomata will be found in the chapters on each region of the body, and only those characteristics common to them all will be described here

The mode of growth of adenomata depends partly on their site of origin and partly on their parent tissue, those arising from the substance of a gland are spheroidal and encapsuled and are known as intraglandular while those growing from a mucous surface are polypoid pear-shaped and pedunculated. Adenomata of solid organs *e.g.* the liver are composed of solid masses of cells arranged in trabeculae or solid alveoli whereas those of tubular glands have an acinous arrangement. This distinction is not absolute and both types may be seen in the same tumour

The power of reproducing the function of the parent tissue is the most important feature of adenomata those of the liver producing bile those of the thyroid colloid and those of the intestinal canal mucin. Since these tumours possess no outlet for the disposal of their secretion their arrangement must become modified by the distension of their acini with retained secretion and in this way cysts will be formed throughout the tumour which is then named a cystadenoma. The cells lining these cysts may either atrophy from pressure or continue active growth into the lumen of the acini thus forming the papillary cystadenomata seen in the breast, thyroid and ovary

The part played by the supporting connective tissue in these tumours has already been explained but in certain situations there is a definitely co-existing growth of the fibrous tissue. Examples of this type of compound growth will be met with in several organs a notable example being the fibro adenoma of the breast. The exact pathological classification of such tumours is not always easy

## THE MALIGNANT EPITHELIAL TUMOURS

### CARCINOMA

Carcinomata are malignant tumours derived from epithelial cells. Their structure is more complicated than that of the sarcomata for their supporting connective tissue stroma and its blood vessels play an important part in their life history

The epithelial cells vary greatly in their arrangement for in some tumours they tend to form glandular alveoli acini and tubules or to assume a papillary form while in others the cells revert to a more embryonic type and a closely packed mass of undifferentiated cells results. Generally speaking the more rapidly a carcinoma grows the more will its cells deviate from normal and the less likely is it to assume any recognisable form

The stroma consists of a fibrous connective tissue with blood vessels and varies widely in different tumours. A carcinoma arising in an organ with a well marked fibrous framework—*e.g.* the breast—is likely to have an abundant stroma whereas the reverse is equally true as is seen in the primary carcinoma of the liver. A far more important factor however in the production of stroma is the rapidity

of the growth of the epithelial cells. When this is very slow the stroma is given time to become abundant and so dense may it be that an area of slowly growing tumour cells is so completely surrounded as virtually to constitute a natural cure e.g. an atrophic scirrhous but when the epithelial growth is vigorous and unrestrained the stroma will be represented only by a network of delicate capillary blood vessels e.g. an encephaloid carcinoma of the breast. In a great many tumours the stroma contains a round-celled infiltration of lymphocytes plasma cells and an occasional eosinophil. This adventitious cell infiltration is to be regarded as the body's attempt at defence against the growth.

The naked-eye appearances, gross structure and microscopical characters are too variable to allow a generalised description and each growth will be set out in detail in regional sections of this book.

Carcinomata may be divided into two main groups (1) those arising in lining or protective membranes and (2) those arising from glandular epithelium.

### CARCINOMA OF LINING OR PROTECTIVE EPITHELIUM

These tumours arise from the skin, mouth, pharynx, œsophagus, bladder, ureter and renal pelvis, vagina and cervix uteri. They grow



FIG. 33

An ulcerating squamous-celled carcinoma of the tongue

from squamous or transitional epithelium and are all classed as squamous-celled carcinomata though their appearance differs according to the complexity or simplicity of their parent epithelium.

Squamous-celled Carcinomata of the skin, lips, mouth and tongue (Fig. 33) are both characteristic and consistent in their appearance. Branching columns of epithelial cells penetrate the underlying tissues. The outer cells of these processes are small, deeply staining and exhibit intracellular protoplasmic bridges from which the name prickle cell is derived; the more central cells are larger, less deeply staining and contain cloddy granules while the most central i.e. the oldest

cells are completely degenerate and are converted into areas of keratin. These are the cell nests or epithelial pearls which are so characteristic a feature of squamous celled carcinoma (Fig 36). The extent of this keratinisation is made use of by some pathologists to grade these tumours according to their relative malignancy. Absence of cell nests is regarded as a sign of rapid growth whereas profuse keratinisation is evidence of low malignancy.

Prickle cells, eleidin granules and cell nests are not seen in many of the growths in the oesophagus, pharynx and antrum of Highmore



FIG 36

Section showing a squamous-celled carcinoma of the tongue. The epithelial processes are seen to be infiltrating the subepithelial connective tissue and many cell nests are present.

in which the cells may be drawn out and compressed into a spindle form. Growths of the bladder, ureter and renal pelvis also do not show prickle cells or cell nests being sometimes known as transitional-celled carcinomata.

Rodent Ulcer or basal-celled carcinoma of the skin consists of a large collection of oval or spindle cells surrounded by an external layer of high columnar cells—the palisade layer (Fig 37). The exact origin of these tumours is still undecided (p 248).

A squamous-celled carcinoma is occasionally seen arising from a columnar or cubical epithelium, e.g. in the gall bladder and body of the uterus. This is an example of metaplasia i.e. a reversion of cells to a less highly differentiated type.



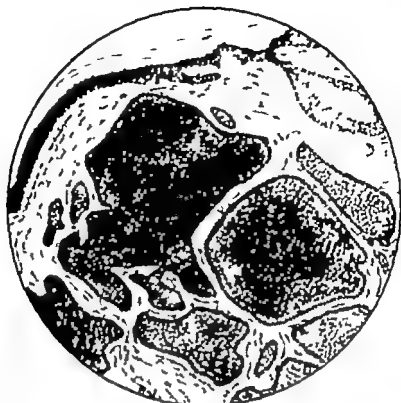

FIG 33  
Section of a cystic ulcer

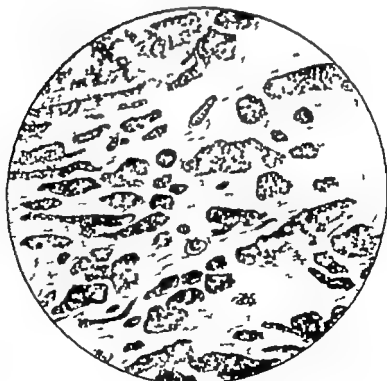

FIG 34  
Section of a carcinoma simplex of the breast

### CARCINOMA OF GLANDULAR EPITHELIUM

These tumours fall into two groups the carcinoma simplex and the glandular carcinoma of more highly differentiated cells.

**Carcinoma Simplex** or spheroidal celled carcinoma consists of masses of densely packed cells which are moulded into polygonal or irregular forms. The cells have a deeply staining granular cytoplasm and a nucleus with well marked chromatin. They may be arranged in long slender processes (as at the limit of infiltration) or in short broad columns or they may be grouped together in solid alveoli. The stroma varies greatly depending on the rapidity of the epithelial growth and the efficiency of the host's reaction (*vide* p. 86). This variation in the stroma justifies the division of these carcinomas into two groups viz. encephaloid and scirrhus the former having little the latter a relative large proportion of fibrous tissue. Carcinoma simplex may arise in many glandular tissues but it can be most perfectly studied in the breast (Fig. 38).

**Glandular Carcinoma** is derived from highly differentiated cells of complex glandular structure. The arrangement of such carcinoma cells depends on their rate of growth and on the type of the parent epithelium. The more slowly growing tumours attempt to reproduce the form and shape of the glands from which they have grown and their cells may even reproduce the function of their parent cells e.g. the presence of mucus-secreting goblet cells in an adenocarcinoma of the rectum. The result is a very varied structure in different types of glandular carcinoma combined with a somewhat confusing nomenclature. Adeno-carcinoma, papillary adeno-carcinoma, adenoma malignum, duct carcinoma and columnar-celled carcinoma are merely expressions of the type of growth concerned, and more than one type is often seen in the same tumour.

The cells may be columnar or cubical they tend to be smaller than normal and their nuclei are larger and more deeply stained. The acini vary in size and shape being lined with one or several layers of cells. Cysts may form and papillary processes project into them.

### HYPERNEPHROMA

**Hypernephromata** form a group of malignant epithelial tumours whose characteristics are so striking as to justify a separate description.

The great majority of them occur in the kidney but there are rare examples in the testis and along the course of the ureter and elsewhere. Their nature has been the subject of much controversy for their resemblance to the zona fasciculata of the adrenal gland has led to many theories of embryonic origin. Grawitz having demonstrated the existence of adrenal rests or misplaced islands of adrenal cells beneath the capsule of the kidney suggested that hypernephromata arose in these rests. Others (Willis and Wilson) have favoured the theory that similar rests of Wolffian body cells are responsible but at the present time it is generally accepted



that this tumour arises from the renal tubules and must be classified as a highly specialised atypical carcinoma of the kidney.

Its macroscopic appearance is so characteristic that a diagnosis may confidently be made in most cases. The tumour usually starts at the upper or the lower pole or occasionally in the middle zone and for a long time the normal structure of one or other pole remains clearly recognisable. The cut surface which shows apparent encapsulation is partly golden yellow in colour and partly mottled with large or small areas of extravasated blood. Well marked striæ of fibrosis appear to divide the tumour into lobules, some of which may be degenerate even to the point of cyst formation. The tumour cells may invade the renal pelvis and the renal vein is often found full of growth (vide Fig. 397 p. 700).

Microscopically a frozen section stained with Sudan III or Sharlach. It shows the cells to be distended with lipoid. In paraffin sections the cells are large and polygonal with clear faintly staining and vacuolated cytoplasm and a well stained nucleus. They may be arranged in a variety of ways. The tumour may consist of solid trabeculae of cells closely related to the blood spaces and capillaries of a tubular or acinous growth or frequently the cells are arranged in a papillomatous manner round a vascular core. The stroma is slight the cells resting on the vascular spaces which may be lined with only one layer of endothelial cells (Fig. 30).

Section of a hypernephroma of the kidney. The pale clear cells are well shown bearing an intimate relationship to the vascular spaces (1). (Krebs.)

in the lungs and long bones. Many examples are recorded of secondaries appearing in bones before the primary growth was clinically demonstrable.

### MELANOMA

The melanomata are characterised by the presence of an iron free sulphur containing pigment named melanin. They arise from the skin and the choroid coat of the eye.

Benign Melanomata of the skin are known as pigmented moles which are small black or brown tumours of the skin with either a thin epithelial covering or a papillomatous surface. They consist of collections of small rounded pigmented cells lying in a dense fibrous stroma. The amount of pigment varies being sparse in some tumours and profuse in others.

## TUMOURS AND CYSTS

113

**Malignant Melanomata** may arise in a pre-existing pigmented mole may follow a blow or wound or start spontaneously in the eye. The amount of pigment in the primary and secondary growth varies greatly, some being grey others jet black and others quite colourless (Fig 40).

Microscopically two types exist. In the first the appearance is that of a spindle-celled sarcoma with little specks of melanin scattered throughout it. This type is the melanotic sarcoma arising in the



FIG. 40  
Two views of a malignant melanoma of the skin showing the jet-black appearance on cross section and the grayish ulcerated exterior

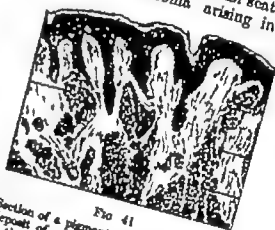

FIG. 41  
Section of a pigmented mole. The heavy deposits of pigment can be seen both in the cells and in the stroma. (Kettle)

chromatophore cells of the connective tissue and disseminating by the blood stream. It is the tumour affecting the eye in which it may grow slowly with but little local spread but it disseminates by the blood stream at an early stage and forms metastases all over the body. The second type consists of pigment-bearing cells arranged in cords strongly suggesting an epithelial tumour. This is the melano-carcinoma derived from the pigmented cells of the rete malpighii of the epidermis (Fig 41).

It arises not only in the skin but also in all squamous-celled mucous membranes e.g. buccal and vaginal. It spreads first in the dermis itself giving a characteristic halo at the periphery and later by invasion of the deeper layers. Its path of dissemination is the lymphatics and regional lymph nodes will be enlarged in addition. Isolated nodules may occur along the line of main lymph channels. There is a widely and tenaciously held view that these tumours carry a terrible prognosis. While they are dangerous they are not as deadly as is believed. A recent survey of a large number of cases showed 6 per cent alive and well at five years.

## ENDOTHELIOMA

The complex nature of the endotheliomata carries them beyond the scope of this book. The position is admirably stated by Kettle in his *Pathology of Tumours*

**Vascular Endotheliomata** (p 302) include —

- 1 **CAPILLARY ANGIOMA** occurring in the skin as a congenital malformation resulting in the familiar "birth mark" or port wine stain
- 2 **CAVERNOUS ANGIOMA** of the liver and subcutaneous tissue also of congenital origin
- 3 **HEMANGIOMA DISSEMINATUM** which occurs in the subcutaneous tissues and infiltrates the underlying muscle. It is a true new growth of vascular endothelium
- 4 **GLOMYNGIOMA** a highly specialised tumour arising in a glomus body of the skin (p 304)

**Lymphatic Endotheliomata** are —

- 1 **SIMPLE LYMPHANGIOMATOSIS** of the skin of the face and neck of congenital origin
- 2 **CYSTIC LYMPHANGIOMATOSIS** as seen in the cystic hygroma of the neck (pp 307 and 341)
- 3 **CAVERNOUS LYMPHANGIOMA** which is the underlying cause of diffuse enlargement of the lips and tongue viz., macrocheilia and macroglossia (pp 323 and 344)

**Endotheliomata of Serous Membranes** are rare the best example being the *meningioma* or *pneumoma* of the dura mater. This consists of cells of endothelial origin which have a whorled arrangement. Hard gritty nodules are formed in them by the deposition of calcium salts.

## TERATOMA

The teratomata differ from all other tumours in that they contain tissues formed from the three primary layers of the developing embryo. They are the result of the cells and of one individual growing within the body of another of the same species.

True teratomata are found in the ovary and testis others being rarely found in the mediastinum, the head and the lower end of the vertebral column where they are known as "sacrocoecal tumours."

**Ovarian Teratomata** usually take the form of dermoid cysts which contain sebaceous material and hair. In the wall of the cyst at one pole there is a solid projection covered by squamous epithelium in which one or more teeth may be implanted. Beneath the surface the microscope reveals a multitude of tissues e.g. bone cartilage muscle nerve glandular tubules and so on forming a heterogeneous mixture without any attempt to produce a recognisable adult structure (Fig 42). Occasionally there is a definite formation such as a thyroid cartilage or lengths of intestine. The ovarian teratoma is less commonly represented by a solid tumour which is invariably malignant the metastatic deposits being of either mixed or single-cell types.

**Testicular Teratomata** are usually solid. Their appearance varies considerably but in the majority the tumour seems to be encapsuled and a fine layer of compressed testicular tissue may be seen stretched

over its surface. In many examples numerous small cysts are scattered throughout the growth while in others there is so much cartilage present that it can be recognised by the naked eye. The testicular dermoid is an exceedingly rare form. The histological findings are



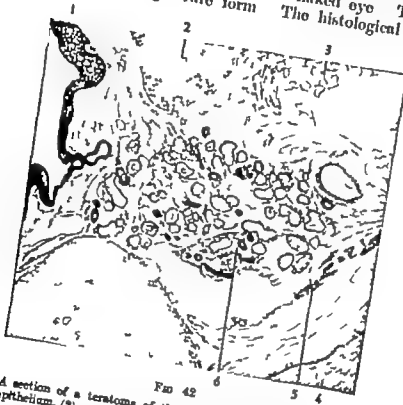

FIG 42  
A section of a teratoma of the ovary showing (1) squamous epithelium, (2) cartilage, (3) fat, (4) osteoid tissue, (5) bundles of smooth muscle fibre (6) glandular tissue. (Koss.)

similar to those of the ovarian tumours tissue of every variety being mixed up together.

Teratomata are always potentially malignant, but they may behave as innocent tumours for many months. The heterogeneous mixture of tissues gives the suggestion of instability in these tumours and hence it is not surprising that carcinoma and sarcoma may arise in teratomatous cells and both may be found in the same tumour. When metastases occur they may reproduce the multiplicity of tissues but more frequently one type of cell predominates and it may be impossible to diagnose the nature of the primary tumour from the histology of the metastases.

**Sacrocoelgeal Teratoma** is a solid tumour arising from the posterio inferior aspects of the sacro iliac region. Its appearance varies from a fully formed Siamese twin to a rounded tumour containing either perfectly formed structures or more likely a heterogeneous mixture of cells of all types. The specimen illustrated (Fig 43) contained a primitive oesophagus stomach and intestine together with a plaque of bone and a quantity of nerve tissue.

**Epignathus** is a similar condition arising from the region of the nasal bones.

**Teratoblastomata** contain representative cells of two primary layers only. They are seen chiefly in the kidney as the mixed tumour of infants.<sup>1</sup> They arise from *rests* of the primitive segments of the body and grow from the region of the hilum of the kidney which is spread out over the tumour as a thin compressed layer. They are greyish in colour, often homogeneous throughout or sometimes mottled with areas of extravasated blood. Microscopically there is a densely cellular structure of small round cells supporting irregular tubules lined with columnar epithelium and both smooth and striated muscle bundles. These tumours are very malignant and rapidly form metastases.



FIG. 43

A sacrocaecal tumour. Mr A. Pennington.

**Chorionic Carcinoma** differs from all other tumours in that it is the product of a highly specialised tissue of another individual and is therefore in the nature of a teratoma, although it is composed of cells derived from one source only. It is an atypical growth of the cells of the trophoblast of the developing ovum and is therefore associated with pregnancy, and in the great majority of cases it follows either an abortion or a hydatidiform mole. The ovary, fallopian tubes and vagina may be affected as well as the uterus. It disseminates by the blood stream and is one of the most rapidly fatal tumours known, though it has been reported as clearing up spontaneously, and after removal of the primary growth secondary deposits are said to have faded away. It gives a strongly positive Aschheim Zondek reaction.

The tumour is a dark red fleshy friable mass. Microscopically there are two distinct types of cell bearing a close resemblance in appearance and behaviour to those of normal chorionic villi. The Langhans cells are polygonal and have a lightly staining cytoplasm and well-defined nucleus, while the syncytium is composed of protoplasm without cell boundaries, stains very deeply and contains numbers of even more deeply staining nuclei. The Langhans cells form closely packed aggregates with the syncytium either around them or scattered irregularly through them. The tumour is devoid of stroma and derives its nutrition direct from the blood of the host.

Chorionic carcinoma has been recorded in teratomata of the testicle, an observation which has had a profound bearing on the nature of the teratomata.

## CYSTS

Cysts are met with in many pathological conditions and the term cyst applied clinically should refer only to those swellings in which there is a collection of fluid in a sac which has a lining membrane. They may be classified as follows —

- A Congenital
  - { Dermoid cysts
  - { Embryonic persistence cysts
- B Acquired
  - { Distension cysts
  - { Cysts of new formation
  - { Degeneration cysts
  - { Traumatic cysts
- C Parasitic.

## CONGENITAL CYSTS

**Dermoid Cysts** are of two varieties viz the sequestration and the tubulo-dermoid. The so-called dermoid cysts of the ovary and testis are products of teratomata.

**SEQUESTRATION DERMoids** are formed by the inclusion of cells of the epiblast beneath the surface at any situation in the body where lines of developing skin meet and join. They may be seen therefore anywhere in the middle line of the body surface in the face along the lines of junction of the maxillary and lateral nasal processes and in the lateral aspects of the neck from the branchial clefts. The more common sites are at the outer margin of the orbit near the outer canthus at the root of the nose in the midline of the submental region and in the anterior triangle of the neck (branchial cyst p 372).

These cysts are attached to the deep structures but the skin moves freely over them. They should be excised.

**TUBULO-DERMoids** arise in connection with embryonic glands and ducts which should normally disappear. They are represented by thyroglossal cysts (p. 372) and those behind the rectum which are derived from the post-anal gut.

**Embryonic Persistence Cysts** arise from specialised embryonic structures which should normally disappear completely or remain only as small vestigial remnants.

In the male cysts arise in the remnants of the Wolffian body and duct, viz the organ of Giralde of the spermatic cord and the vas aberrans of Haller in the epididymis or from the representatives of the Müllerian duct viz the hydatids of Morgagni, or again from the persistence of the central part of the processus vaginalis from which is derived the encysted hydrocele of the cord.

In the female cysts of Wolffian origin are those in the broad ligament in the organ of Rosenmüller from Kobelt's tubules and in Gärtner's duct. A persistent canal of Nuck gives rise to a hydrocele of the round ligament.

## ACQUIRED CYSTS

**Dilation Cysts.**—**DILATION CYSTS** are the result of either trauma or inflammation in pre-existing cavities and should not be included among true cysts.

**Retention Cysts** are due to the retention of the normal secretion of a gland from an obstruction of its duct. Numerous examples will be described in the breast, pancreas, salivary glands, etc.

**Cysts of New Formation.** **IMPLANTATION CYSTS**—sometimes named implantation dermoids—are due to the implantation of squamous epithelial cells in the subcutaneous tissues by penetrating wounds of either sharp or blunt instruments. Their vitality being unimpaired, these cells continue to grow until a cyst is formed lined by squamous epithelium and containing degenerate keratinised debris. They are usually seen in the hand, excellent examples being those in the fingers of seamstresses. Foreign body cysts may be formed around a retained and encapsuled foreign body, being lined with endothelium and having a fibrous capsule.

**Degeneration Cysts.** Cysts may occur in tumours either as the result of hemorrhage or from liquefactive necrosis due to an inadequate blood supply. Certain rapidly growing sarcomata with a pseudo capsule contain large quantities of clear fluid.

**Traumatic Cysts.** Injury in certain parts of the body, e.g., the lumbar and lumbosacral regions of the back and the antero-external part of the thigh is sometimes followed by a large collection of fluid blood between the subcutaneous tissues and the deep fascia. Absorption and resolution do not always follow and if the fluid blood is not removed by aspiration a post-traumatic serous cyst will form. If left sufficiently long the walls of the cavity will become lined by endothelium and the cyst will be extremely difficult to eradicate.

## PARASITIC CYSTS

**Echinococcal (or Hydatid) Cysts** are the most important of this type of cyst in the human body and are the intermediate stage in the life history of the *TRINA ECHINOCCUS*. The disease is much more common in Australia but is occasionally endemic in this country. The adult worm which inhabits the small intestine of the dog or wolf is  $\frac{1}{2}$  in long and is composed of four segments. The head is armed with four suckers and forty hooklets in two rows while the tail segment contains the reproductive organs and is equal in length to the other three together (Fig. 44).

The ovum is roughly one and a half times the size of a human red blood cell, is enclosed in a chitinous envelope and bears three pairs of hooklets. Having been excreted from the dog it gains entrance to the human being by water or green uncooked vegetables such as watercress. In the stomach its envelope is digested and the ovum anchors itself to the gastric mucous membrane and erodes its way

into a radicle of the portal vein whence it is carried to the liver. Here the majority are arrested and settle down to form a hydatid cyst of the liver, but some pass through the liver capillaries and enter the general circulation to be filtered out by a capillary system in any part of the body e.g. in the lungs kidneys or long bones. Fig. 45 shows a large hydatid cyst of the liver.

The hydatid cyst is composed of three layers: an outer or pseudo-cyst being derived from the host by compression of the surrounding tissues; a middle or ecto-cyst and an inner or endo-cyst. The ecto-cyst is a whitinous covering to the epithelial or generative endo-cyst which buds off daughter and granddaughter

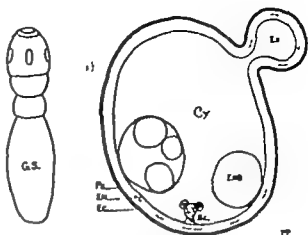

FIG. 44

A diagram representing on the left the *Tænia echinococcus* and on the right the hydatid cyst.

Cy, the exogenous, and End, endogenous cyst; Pa., pseudo-cyst; Ec., the ecto-cyst; En., the endo-cyst; Bc., a brood capsule surmounted in this case by two scolices (G.S., germinal segment).

cysts. In these cysts little fleshy processes develop known as brood capsules from which are developed the scolices. A scolex is the head segment of a future worm, so arranged that its suckers and hooklets face into a central recess or sinus. The contents of the cyst are clear fluid of sp. gr. 1002 to 1004, inorganic salts, a trace of pyrocatechin (a sugar reducing agent), hooklets and scolices.

The cyst may continue to grow to great size or certain complications may follow. The parasite may die in which case the fluid is absorbed, the contents become a pulaceous mass which after a long time will become calcified. The cyst may become infected and an abscess will form, or it may rupture into related serous sacs e.g. the peritoneum, and the daughter cysts will be



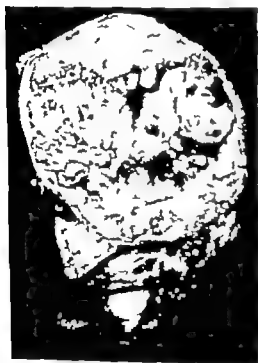

FIG. 45

A large hydatid cyst of the liver containing many daughter cysts.

implanted over their surface or into the duct of a gland as in the case of the pelvis of the kidney.



Diagnosis is made by the Casoni intradermal test a complement fixation test and an eosinophilia in the blood. Aspiration of the fluid contents should never be practised

Treatment is complete removal wherever possible failing which the cyst should be marsupialised to the skin and later opened and irrigated with formalin

Other parasites which cause cysts in the human being are the *Trichina spiralis* and the intermediate stage of *T. solium* (p. 2)

R. M. HANDFIELD-JONES

## CHAPTER VII WOUNDS AND BURNS WOUNDS

**A** WOUND is defined as a forcible solution of continuity in soft tissues. Such an injury may be classified in many ways and there is a tendency to describe wounds of war and peace as if they belonged to entirely different categories. Essentially their pathology, clinical features and treatment are identical and no good purpose can be served by keeping them apart. The following classification covers both types —

*A* Closed or non penetrating

{ Contusion  
Hæmatoma  
Abrasion.

*B* Open or penetrating

{ Incision, stab or puncture  
Laceration  
Simple penetration without exit  
Perforating *æ* with exit  
Disruption or blast

### NON PENETRATING WOUNDS

Closed wounds are those which do not penetrate the whole thickness of the skin.

A **contusion** is produced by applied violence usually with a blunt instrument as a result of which there occurs a rupture of blood vessels and a varying amount of damage to soft tissues beneath the skin. If the resultant hæmorrhage extravasates into the skin and underlying soft parts an **ecchymosis** or **bruise** forms.

Its clinical signs and symptoms are pain, discoloration and swelling. Pain and swelling vary inversely according to the tissue damaged the more lax structures exhibiting little of the former and much of the latter. Thus a contusion of the eyelids and acrotum results in considerable swelling and little pain whereas the opposite holds good in the fingers and scalp. The discoloration is due to the disintegration of red blood cells and liberation of hæmoglobin the nearer the surface the contusion occurs the sooner does the discoloration appear and the more evident it is. The colour is at first a deep purple black, changes to purple blue red, brown green and finally fades away in a yellowish

time within fourteen to twenty-one days. These changes are brought about by the chemical processes through which hæmoglobin passes during its preparation for final absorption. The colours are due to bilirubin, biliverdin, hæmatoidin and hæmosiderin. When the contusion occurs in deeper planes swelling and discoloration may appear at the surface some considerable distance from the initial injury.

A hæmatoma is formed when blood is poured out in greater quantities and especially when its diffusion is prevented by fascial planes and muscle attachments. In the first few days it presents a rounded fluctuating swelling resembling an abscess in certain respects. Unlike an abscess which is at first hard and then softens the hæmatoma soon acquires a boggy and then a hard edge. This is the beginning of the process of organisation (p. 5) which may lead to complete absorption. Not all clots however achieve this happy ending some leave evidence of their presence in the form of a hard fibrous scar while others give rise to serous cysts. These latter occur on the surface of the brain being known there as arachnoid cysts and in the lumbar region upper part of the buttock and the anterolateral aspect of the thigh. Fibrin having been deposited at the periphery and the hæmoglobin having been removed a cyst filled with clear pale yellow serum is formed. In the absence of treatment this cyst rapidly gains an endothelial lining and its removal may prove an extensive and difficult business.

It will be appreciated that extravasated blood is such an excellent culture medium that it is not uncommon for a hæmatoma to become infected in debilitated or toxic patients. Further it should be noted that internal organs such as the brain, liver, spleen, kidneys, lungs and gastro-intestinal tract may suffer contusion and hæmatoma formation in exactly the same way as muscle and subcutaneous tissues.

*Treatment.* An extensive bruise or hæmatoma demands rest and the application of either evaporating lotions or heat. A hot bath will relieve pain and firm pressure limits extravasation while in the later stages massage will promote rapid absorption of the exudate. If a hæmatoma is slow to resolve the fluid blood must be removed by aspiration and the parts firmly bandaged to prevent the formation of a serous cyst. If it should be under such pressure as to cause great pain evacuation of the clot through a small incision with a tenotome will give immediate relief.

An abrasion is produced by friction upon some hard or rough surface and consists merely in the removal of small areas of the epidermis. As a result many superficial nerve endings are exposed and these trivial lesions are unusually painful. Dirt and other foreign matter is often engrafted and surface sepsis is the rule. Careful cleansing and the use of penicillin cream or a mild mercurial ointment is the only treatment needed. An abrasion heals by granulation beneath a scab.

#### CRUSH SYNDROME

A special type of contused wound is that caused by prolonged compression by baulks of timber or masses of masonry. Although this

was recognised before this war the attention of British surgeons was forcibly drawn to it during the bombing of Britain. A man was admitted to St Mary's Hospital having been trapped under a ruined building. A large baulk of timber had pinned down his right thigh and masonry had crushed his right side. He was released after seventeen hours and the skin subjected to pressure appeared almost dead. He was surprisingly little shocked and the skin rapidly recovered but the right leg began to swell until the skin became so tightly stretched that it seemed as if it must burst. Twenty nine hours after admission he developed anuria and speedily died. Such is an example of the crush syndrome. Little is known of its etiology, though it bears many points of resemblance to the results of an incompatible blood transfusion. Recent experimental work at Oxford suggests that the toxic products absorbed from the crushed area exert a specific action upon renal circulation by which all the blood is shunted through the medulla thereby depriving the cortex of its normal circulation. Crushed limbs should be treated by compression above the affected parts with a sphygmomanometer air cuff to delay absorption of toxic products and every effort made to overcome diminishing renal function. Work has been done upon the effect on intravenous alkalis 100 c.c. of 4 per cent sodium bicarbonate and 4 per cent sodium citrate being given in twenty hours. The effect of spinal anaesthesia and of splanchnic nerve block have also been tried, but no satisfactory method of treatment has yet been discovered.

### OPEN WOUNDS

Open wounds are those in which a solution of continuity of skin or mucous membrane leads to disrupted soft tissue below. There are numerous varieties of such wounds but their pathology is basically the same varying only in degree. We describe three stages —

1 **DISRUPTION OF SOFT TISSUES** occurs immediately and its extent in the various anatomical planes depends upon the nature and force of the inflicting agent. Disrupted muscle fibres lose their blood supply, contractility and power to resist infection. Such muscle is obviously a splendid culture medium for anaerobic organisms.

2 **PROTECTIVE INFLAMMATION** —Very quickly the mechanism of inflammation is called into action (p. 1) and the body mobilises its defences. The exudate causes a visible oedema and this may be so great in certain cases and in certain situations (e.g. the thigh) as to endanger the circulation of the limb.

3 **ESTABLISHED INFECTION** —Every penetrating wound, except those inflicted by the surgeon, is potentially infected. The skin is unclean and particles of dirt, debris and clothing are almost certainly carried into the wound. For a period not less than six and not more than twelve hours organisms may be said to be still upon the surface of the damaged tissues and not yet embedded and in action, by which we mean multiplying and producing toxin. After this safe period the wound is definitely infected.

### INCISIONS, STABS AND PUNCTURES

**Incised Wounds** are produced by sharp cutting instruments such as knives surgical scalpels fragments of glass etc. or more rarely by blunt violence upon tightly stretched skin such as the scalp. An incised wound tends to gape (the extent depending upon the elasticity and tension of the injured tissues) its length is greater than its depth its edges are regular and there is only microscopic devitalisation of cells. It bleeds freely and is painful because of the number of sensory nerves cut. It is accompanied by a moderate degree of shock and if the edges are apposed it heals by first intention within a week unless infection supervenes.

In all accidental incised wounds the whole extent of the track must be thoroughly explored to assess the exact amount of damage to important structures such as vessels nerves muscles and tendons. Regeneration after primary suture and in the absence of infection will be good in nerves tendons muscles and bone poor in fat and secreting glands and absent in the central nervous system.

**Stabs and Punctured Wounds** are due to sharp-pointed instruments such as pins needles nails wood splinters bayonets and fish hooks. They have a relatively small orifice and their importance lies in the fact that infection or foreign particles can be carried into the depth of the wound the opening of which is quite inadequate for drainage. Further damage may be done to deep structures which it is difficult to visualise.

In the absence of complications punctured wounds bleed little are not painful except at the moment of infliction and heal rapidly. If they become septic they must be opened and treated accordingly. If a retained foreign body is suspected an antero-posterior and a lateral X ray film should be taken and its position if radio-opaque thus determined. Fish hooks are best removed by pushing the shaft still further in so that the barb comes out through a second puncture wound.

**SNAKE BITES** form a subgroup of punctured wounds. In this country the adder is the only poisonous snake but in tropical parts there are many whose bites prove fatal. A snake's venom is produced in its parotid glands and is led by special ducts to the fangs. Thus the poison is implanted in the very depth of the wound. It is usually an albuminous with a markedly acid reaction and as we have already seen (p. 17) each specific venom produces an anti venom just as bacterial toxins stimulate the formation of antitoxins.

Swelling pain and local discoloration are rapidly accompanied by faintness, weak pulse vomiting dilated pupils and a feeling of terror. In more virulent cases collapse soon follows and death may occur within an hour. Local treatment should be vigorous. A proximal tourniquet is applied immediately the wounds opened up free bleeding encouraged and the tissues irrigated with ammonia or hydrogen peroxide. Brandy and heart stimulants are given meantime. In districts where poisonous snakes abound anti venom is prepared against the bite of all known

species. When administered within an hour of the bite this treatment has reduced the mortality to a low figure.

**BITES AND STINGS** from bees wasps mosquitoes certain flies lice fleas scorpions and spiders are also punctured wounds. Quite apart from the importance of such lesions from the point of view of the transmission of infectious diseases, they have an intrinsic bearing upon surgical treatment. The local reaction is similar to that in snake-bite and may be accompanied by an urticarial eruption. The actual swelling may in certain situations be a danger to life *e.g.*, tongue and larynx while bites within the danger area on the face may lead to cavernous sinus thrombosis and death. Treatment is by removing the sting—if possible—and dressing the wound with an alkaline solution.

### LACERATED WOUNDS

The wounds of war are only too frequently of this type and even in peace time in this machine age lacerations form a considerable percentage of the whole. They are produced by a tearing or bursting force and consequently are irregular in shape. The skin is often less extensively injured than the underlying tissues but is commonly lifted off them over a wide area. The edges are ragged and purple subcutaneous fat deep fascia and muscle are disrupted and swollen and hæmorrhage is often conspicuous by its absence. This is due to tearing of the vessels and consequent retraction of the intima which assists clotting. The mouth of a lacerated wound will often be found filled with clot.

Injury to nerves leads to a temporary local insensibility and a dull ache may be the only complaint. Primary shock is slight in many patients but secondary shock is likely to be severe.

A wound of this type is probably caused by a jagged agent and contamination is inevitable. Furthermore main vessels may be involved in deep wounds and from every point of view the conditions are ideal for the rapid growth of invading organisms.

Lacerated wounds heal by granulation tissue.

### PENETRATING WOUNDS

These wounds have a point of entry but no exit they may be incised, punctured or lacerated. They need special emphasis on account of the entirely unexpected damage they may inflict upon deep structures. Many war wounds are of this type and the path traversed by bullet, shell fragment or bomb splinter can only be guessed at. Such foreign bodies must be localised by X ray methods when possible and their estimated track from entrance to point of lodgment gives a reasonable picture of possible damage to intervening structures. Treatment will be planned accordingly.

### PERFORATING WOUNDS

These wounds have points of both entry and exit. They are due to missiles which still retain a high velocity and have certain advantages

over penetrating wounds there is no retained foreign body and under some conditions they are less dangerous. They are classified as follows:

- 1 Both entry and exit wound small
- 2 Entry small and exit large
- 3 Both large

1 Both entry and exit small. Such wounds are usually caused by high velocity bullets which pass through the body without hitting bone. In rare instances the bone may be cleanly holed and the hole of exit still remain small. The clinical picture depends upon the part of the body involved and the internal structures injured. In the limb the missile may pass through without traversing anything but skin muscle and fascia and such a tunnel wound may need little attention; it may sever main arteries or nerves, damage to which will be revealed by swelling, absence of distal pulsation and loss of function. In the trunk the line between entry and exit gives an indication of which viscera may be involved.

2 Wounds with a small entry and a gaping lacinated exit are almost always due to missiles fired at close range which have hit bone in their path.

3 Wounds with large holes if both entry and exit are caused by big fragments of bomb or shell coming or to a bullet which has already hit something and begun to turn over. A wide extent of tissue including main vessels and nerves is likely to be destroyed and such cases will often not reach the surgeon.

### DISRUPTION WOUNDS

Wounds due to blast attained a prominence in the last war owing to aerial bombing and the under water explosion of depth charges. As we have seen every wound has a certain disruptive element in it but blast injuries are those in which there is no tissue penetration by any tangible foreign body. Two forms have emerged both resulting from an explosive burst at fairly close quarters.

**Blast Injury to the Lungs.** A great quantity of clinico-pathological data was collected during aerial attacks upon this country much of it trivial some of it misleading. Experiments have shown that both upon land and under water injury to the lungs has been absent or diminished if the victim has complete protection of the abdominal wall by a metal shield. The lung is not damaged—as was thought—by violent retrograde movement of air down the trachea into the bronchial tree but by forcible compression communicated to the chest by a violent displacement upwards of the diaphragm. In non fatal cases air vesicles are ruptured and multiple small interstitial hemorrhages occur. A characteristic X-ray is reminiscent of widespread broncho pneumonia results. Patients will complain of a tightness in the chest, dyspnoea and hemoptysis. While its importance as a cause of immediate death cannot be denied, the clinical manifestations in non fatal cases have been somewhat exaggerated (see also p. 488).

**Blast Injury to Soft Tissues**—The findings in such a case cannot be more clearly explained than by the following report of a patient's condition during the concentrated bombing of London in October 1940. Amongst a large number of severe casualties a woman of 24 years was admitted with a large lacerated wound of the left buttock. No point of exit could be discovered but she complained of pain in her left Scarp's triangle. She was marked. Resuscitation and operation as soon as ready being very grave. As the night wore on and as the list of immediate operation cases was being rapidly worked through by four surgical teams progress in the resuscitating room was repeatedly checked other cases were recovering and being sent to the theatre but nothing seemed to make any impression upon this woman. On several occasions it was improved upon the staff how important it was that she should be operated upon but it was not until twenty nine hours had elapsed that she was even relatively fit. Neither at operation nor at post-mortem was a foreign body discovered the tissues having been torn apart by blast the effect of which had reached the front of her thigh. There was extensive hemorrhage but the rectum and all main vessels and nerves had escaped injury. The cause of death was irreversible shock. Similar cases must be familiar to all surgeons who dealt with air raid casualties they are usually fatal from the severe degree of shock from which they are suffering and little can be done to save them.

### GENERAL PRINCIPLES OF WOUND TREATMENT

Every wound, except those inflicted by the surgeon is potentially infected. As we have seen (p. 123) a certain period elapses before invading organisms actually establish themselves become embedded in the tissues and start to multiply and form toxins. How long does it last? and Can we utilise it to prevent infection and convert the wound into a clean surgical one? The answer to these two questions lays the foundations upon which the treatment of all wounds is built up.

This safe period lasts for at least six probably eight hours and in some cases for twelve. It is accepted that up to eight hours from the receipt of injury surgical treatment should succeed in preventing all but superficial sepsis. It will do so only if the following general principles be strictly adhered to.

- 1 Every wound demands operation under full anaesthesia and full aseptic technique. The former should require no comment but the latter so often is honoured more in the breach than the observance. In civil surgery many minor injuries are dealt with in casualty departments of hospitals by an imperfect aseptic ritual in war sepsis is sometimes sacrificed to speed and casualties may be sent direct to the theatre imperfectly prepared and often indeed not fully undressed. There is hardly an emergency which can justify so flagrant a breach of surgical principles.
- 2 Protect the wound and cleanse the skin. The wounded area is



over penetrating wounds there is no retained foreign body and under some conditions they are less dangerous. They are classified as follows:

- 1 Both entry and exit wounds small
- 2 Entry small and exit large
- 3 Both large

1 Both entry and exit small. Such wounds are usually caused by high velocity bullets which pass through the body without hitting bone. In rare instances the bone may be cleanly holed and the hole of exit still remain small. The clinical picture depends upon the part of the body involved and the internal structures injured. In the limbs the missile may pass through without traversing anything but skin, muscle and fascia and such a tunnel wound may need little attention. It may sever main arteries or nerves, damage to which will be revealed by swelling, absence of distal pulsation and loss of function. In the trunk the line between entry and exit gives an indication of which viscera may be involved.

2 Wounds with a small entry and a gaping, lacerated exit are almost always due to missiles fired at close range which have hit bone in their path.

3 Wounds with large holes of both entry and exit are caused by big fragments of bomb or shell casing or to a bullet which has already hit something and begun to turn over. A wide extent of tissue including main vessels and nerves is likely to be destroyed and such cases will often not reach the surgeon.

### DISRUPTION WOUNDS

Wound due to blast attained a prominence in the last war owing to aerial bombing and the under water explosion of depth charges. As we have seen every wound has a certain disruptive element in it but blast injuries are those in which there is no tissue penetration by any tangible foreign body. Two forms have emerged both resulting from an explosive burst at fairly close quarters.

**Blast Injury to the Lungs**—A great quantity of clinico-pathological data was collected during aerial attacks upon this country, much of it trivial some of it misleading. Experiments have shown that both upon land and under water injury to the lungs has been absent or diminished if the victim has complete protection of the abdominal wall by a metal shield. The lung is not damaged—as was thought—by violent retrograde movement of air down the trachea into the bronchial tree but by forcible compression communicated to the chest by a violent displacement upwards of the diaphragm. In non-fatal cases air vesicles are ruptured and multiple small interstitial hæmorrhages occur. A characteristic X-ray is reminiscent of widespread bronchopneumonia results. Patients will complain of a tightness in the chest, dyspnoea and hæmoptysis. Whilst its importance as a cause of immediate death cannot be denied, the clinical manifestations in non-fatal cases have been somewhat exaggerated (see also p. 488).



protected by laying on it (not packing into it) sterile gauze which is maintained in position by hand. The surrounding skin over a wide area is rigorously cleansed with ether soap and warm water. In casualties in whom the skin is engrained with brick and mortar dust a sterile scrubbing brush is useful. The area is then dried, shaved and painted with an antiseptic liquid (alcohol when available liquor antisepticus when not). The field of operation is then towelled up as in a clean operation and the surgeon and his assistant rewash and don sterile gowns and gloves. The gauze is removed from the wound.

3. Excise the wound edges. Using a very fine knife and toothed forceps the edge of both skin and subcutaneous tissue is removed in one piece. It is quite unnecessary to take away more than  $\frac{1}{4}$  in. of these tissues as the blood supply of the skin is so good.

4. Explore and identify every lesion. The wound must be explored in its whole extent and this may frequently entail its extension by one or more suitably placed incisions. Then every lesion must be identified with meticulous care. This is the process of débridement which differs from simple excision in being more searching and thereby more efficient.

5. Remove all seriously damaged tissue. All dead and devitalised tissue especially fat and to a lesser extent muscle and fibrous material is an excellent pabulum for bacteria. All such components of the wound must be cut away until a healthy bleeding surface is revealed. Fragments of bone still attached by shred of fibrous tissue should be left *in situ* only small completely free bone chips need removal. Every particle of foreign substance e.g. glass, wood or metal splinters, pieces of clothing etc. must be removed.

6. Obtain hæmostasis. Buried ligatures are to be avoided as far as possible. Large vessels must be tied but smaller points can be controlled by crushing or cautery. Our object is to leave the wound dry as can be.

7. Suture nerves and extrasyneovial tendons (see Chap. VLI and I).

8. Insufflate every recess and surface with sulphonamide or penicillin powder (see p. 202).

9. Drain the wound except in clean operation cases when the probability of collections of blood and serum can confidently be excluded. Rubber tubes should be avoided except for certain special situations and soft rubber tissue used.

10. Suture the wound if this can be done without tension. The proviso is absolute and admits of no exception. It is better to leave a wound open than to stitch it too tightly. The latter impedes the blood supply and predisposes to infection. This principle also applies to deeper layers e.g. deep fascia, fibrous septa in the limbs etc. in which special incisions may be needed to prevent undue tension at this level. Fig. 46 shows different types of skin suture.

11. Dress the wound. A clean sutured incision requires a simple dry sterilised gauze dressing covered by a layer of wool. The whole is retained by a bandage or strapping firmly and evenly applied.



however for mechanical reasons or because of obvious gross contamination the wound was not closed after the first surgical intervention the following methods may be used—all of which save much time and largely prevent subsequent deformities from contraction of scar tissue

1. **DELAYED PRIMARY SUTURE** carried out within the first week should be employed when the wound has been left open for safety reasons in the first instance but the subsequent progress of the patient shows that danger no longer exists

2. **SECONDARY SUTURE** By the end of a week an open wound should be covered by granulation tissue. Suture can now be carried out even in the presence of mild sepsis provided that retained foreign bodies have not led to the formation of a sinus

Exuberant granulations should be gently removed the skin edges undercut to an extent sufficient to allow their extension and after powdering the area with penicillin the skin is brought together with a few mattress sutures interspersed with more superficial stitches. A small wick of soft rubber tissue in one end of the wound is always a wise precaution and should be retained for forty-eight hours. It must be understood that secondary suture should never be attempted if tension is needed to obtain close apposition of the skin edges

3. **SKIN GRAFTING** Where there has been such loss of tissue that apposition of the skin edges is impossible without tension the granulating area should be skin grafted as soon as possible by one of the methods described on p. 17. Mild sepsis is no bar to successful grafting but in cases of severe infection pinch grafts are likely to give better results than a Thiersch

### CROSS-INFECTION OF WOUNDS

The secondary infection of certain specific lesions with non-specific pyogenic cocci has long been recognised as an unusually serious complication. We are taught for example that a tuberculous abscess must on no account be contaminated by skin cocci lest a permanent sinus or even amyloid disease result. But it is not so generally appreciated that the prevention of secondary infection is of equal importance in every wound. I have drawn attention for many years to the urgent necessity of excluding staphylococci from the drainage incision for a streptococcal tenosynovitis in the flexor sheaths of the hand. The Medical Research Council has done great service in emphasising the urgency of this question in its memorandum upon *Hospital Infection of Wounds*

Cross-infection may result from many factors among which the following are the most important—

1. **Faulty technique in dressing wounds** A dressing requires two persons the actual dresser and his assistant. The former is concerned solely with the removal of old materials toilet of the wound and reapplication of gauze wool and bandages the latter is in charge of the dressing trolley and hands by means of forceps sterile instruments,

lotion bowls dressings etc to his colleague Our hands can never be sterilised and sterile rubber gloves cannot be worn for ward work except in very special circumstances so that all manipulations must be done with forceps The hands must never touch the wound its surrounding skin the inner dressing any tubing or waterproof covering or any sterile bowl lotion or material

Details of the packing and sterilisation of drums and the equipment of a dressing trolley vary greatly in different hospitals They should be so arranged that successive dressings can be done rapidly without imperilling the sterility of any of their components

2 Imperfect sterilisation of ward utensils All bowls kidney dishes -- 1 irrigation vessels are sterilised by boiling in the usual way but it is frequently forgotten that special baths for arms and legs as well as the ordinary ward bath are in equal need of sterilisation Small hand baths can be boiled if a large enough steriliser is available All other baths demand disinfection by scrubbing them with a mixture of domestic cleaning powder and undiluted lysol

Lotions are often supplied in large open neck flasks and are used for a number of patients This is a potent source of cross-infection and is avoided by having half pint bottles with screw caps reserved for each separate dressing Irrigation fluids either for continuous or intermittent treatment are apt to become contaminated this is overcome by using a blood transfusion type of apparatus (p 151)

3 Spread by droplet and contact Many people carry pathogenic organisms in their throats quite unknown to themselves Surgeons nurses students and porters suffering from recognised throat infections must be banished from surgical wards and their throats swabbed after recovery Unrecognised carriers can be rendered impotent as a source of danger if the wearing of masks is made compulsory in surgical wards by everyone concerned in a surgical dressing

Similarly the smallest septic focus upon the hands of anyone engaged in surgical work must be reported at once and the victim sent off duty

4 Dust The morning ritual of ward cleaning is often marked by zeal rather than intelligence After it is finished a full hour should elapse before dressings are commenced During their progress blankets should be moved slowly and quietly and no procedure such as dividing or removing a plaster be allowed in the ward Experiments with various oils for use upon floors are being tried out So far none has shown any merits which would outweigh the disadvantages

## BURNS

A burn is an injury produced by excessive heat applied by flame hot solids steam and hot liquids (the two latter giving scalds ) by chemicals having a corrosive action by certain electrical currents and by over-exposure to sunlight



# WOUNDS AND BURNS

*Dupuytren*  
 1st degree—erythema  
 2nd degree—involvement in epidermis  
 3rd degree—involvement of corium  
 4th degree—subcutaneous tissue  
 5th degree—bone

*American*  
 Degree of Destruction  
 1st degree Partial  
 2nd degree Complete  
 3rd degree Superficial  
 Deep

If these the American is the best in that it recognises three degrees but it is apt to carry confusion because of the unequal but it is the most suitable classification  
 the word degree Perhaps

simple erythema  
 superficial skin burn  
 deep burn (a) Whole skin  
 (b) Whole skin and subcutaneous structures

## PATHOLOGY

**Local.**—The appearance of a burn depends upon the temperature of the causal agent duration of application and depth of penetration. Very great heat applied for a fraction of a second may cause a small shallow burn whereas more than five seconds exposure to a heat of only 85° C is likely to destroy the whole thickness of the skin. Heat acts by coagulating the tissue proteins to a variable depth and damaging others more deeply placed. The reaction of the body to this type of injury is that of the classical process of acute inflammation (p. 1) certain features of which play a dominant part in the clinical picture.

**SIMPLE ERYTHEMA** is due to dilatation of the vessels. A red suffused blush is present in the surface layers of the skin accompanied by a barely perceptible swelling. The colour fades slowly and should have disappeared within a week, the slightly damaged cells scaling or peeling off.

**SUPERFICIAL BURN**—This can affect any part of the true skin i.e. both epidermis and corium but does not reach the subcutaneous fat. It is characterised by the formation of a blister which appears either within a few minutes or after a few hours. Fluid collects in one of three situations namely (1) immediately beneath the stratum lucidum as in the hands and feet (2) in the stratum germinativum—the most common site—and (3) between the epidermis and corium when the papillae are exposed in the floor of the blister. Exudation continues for thirty-six to forty-eight hours and the vessels slowly enlarge. Its roof is composed of cells which have undergone coagulation necrosis and as a result it will be shed after the blister has ruptured. Superficial burns of this type are almost painless but when papillae are exposed in the floor they become exquisitely painful and tender. Provided the corium is not completely destroyed perfect repair will follow new epithelium springing from interpapillary downgrowths.



sweat and sebaceous glands and hair follicles. The time before healing is complete varies with the depth of the burn. When the corium is not exposed epithelial recovery is complete within ten days after partial destruction of the corium from three to four weeks must elapse before cure. The newly formed skin is perfect carrying hairs sweat and sebaceous glands.

A special type of this superficial burn is produced by intense heat applied for a fraction of a second. The lesion is similar to the above except that the surface layers are instantaneously detached and consequently no blister forms.

**DEEP BURN.** It is sometimes difficult if not impossible to assess the exact depth of a burn by simple inspection but destruction of the whole thickness of the skin is accompanied by a peculiar nauseating odour. The description given in the *Emergency Medical Services Memorandum No. 8* is so clear that I quote it in full —

If the injury has been caused by flame the dead area becomes brown or black leathery and insensitive. Occasionally the skin is split exposing subcutaneous fatty tissue and an oily fluid containing melted fat escapes from the fissures the patient being permeated with an unpleasant odour of roasted flesh. Usually the scorched brown epidermis remains firmly adherent if however it can be removed the surface thus exposed is frequently grey and opaque but occasionally the subjacent corium acquires a mummified appearance light brown in colour and semi-transparent and through it the dark blue outlines of thrombosed subcutaneous veins are clearly visible. If the deep injury is produced by scalds the surface is dull white marble like and of slightly swollen appearance. In such lesions of the hands and feet the nails are usually detached. There is no visible exudation of fluid from the surface of deep lesion but in the subjacent surviving tissue hyperæmia and œdema are present.

Later reparative processes begin which lead to a separation of the dead tissue a layer of granulation tissue forms beneath the slough the deeper parts of which become softened and liquefied by leucocytic digestion hastened all too often by the action of bacteria which have invaded the demarcating layer. If secondary infection is prevented spontaneous separation of necrotic material is a slow process and may not be completed for over eight weeks. Since all epithelial elements have been destroyed the granulating surface is entirely dependent for a new covering upon epithelial growth from the periphery. The resulting scar remains thin shiny dry and hairless and subsequent keloid formation is not infrequent.

**General.** The pathological changes in the body as a whole are becoming more clearly understood but active research is engaged in solving still undecided problems. These changes are of the greatest importance since they exercise a profound influence upon treatment. The generalised disturbances produced by a burn necessarily depend upon its extent and depth. It is rare for a patient to survive if more than half the total skin surface is burnt.

**CIRCULATORY FAILURE AND PLASMA LOSS.**—The early changes can be compared to the classical picture of traumatic shock. In and around

the affected area an immense number of small blood vessels are damaged. Capillary dilatation follows and great quantities of plasma are poured out not only upon the burnt surface and into blisters but also into the tissue spaces of the part. It seems that reabsorption by the lymphatics is so reduced that the amount of plasma saved in this way is negligible. The blood therefore is gradually drained of plasma, the volume of which and the total blood volume steadily fall. At first the vital centres and organs are adequately supplied with blood by peripheral vasoconstriction but eventually this compensatory mechanism fails. Reduced blood volume with vasoconstriction is shown by a slowly falling systolic and a rising diastolic blood pressure. Failure of compensation introduces a fall of both readings which may be slow and persistent but is apt to be sudden and severe. As the pressure falls all the vital organs suffer from anoxia and a stage is reached when all hope of recovery is lost.

**CHANGES IN THE BLOOD**—These are of little practical importance being somewhat variable and slight in degree. They may be summarised as increased viscosity of the blood, haemoconcentration (haemoglobin may rise to 120 per cent) a transference of sodium and chlorides from plasma to cells and of potassium from cells to plasma a rise in non protein nitrogen and a lowered  $\text{CO}_2$  combining power.

**TOXÆMIC PHASE**.—In the majority of non fatal cases shock passes off the circulation recovers and general systemic complications are infrequent unless bacterial invasion occurs in the burned area. Rarely however severe constitutional symptoms appear which have many points of resemblance to the crush syndrome. This phase is marked by pyrexia, mental disturbances, oliguria, albuminuria, a fall in plasma protein, a rise in blood urea and occasionally jaundice. Death is likely to follow upon the renal and hepatic damage. The pathology of this condition is not known. It is possibly due to the absorption by the blood of large quantities of antolytic products from the burned area.

**BACTERIAL INFECTION**.—The nature of the injury (in spite of the sterilising effect of heat) the circumstances of its infliction and the problems associated with both first aid and later surgical treatment make bacterial invasion almost inevitable. Fortunately however the presence of organisms does not necessarily have much effect upon either local or general symptoms. Nevertheless secondary infection is to be regarded as a grave complication since septicæmia may easily follow when a large surface provides so extensive an area for absorption. Many organisms are found *S. albus* *S. aureus* *Streptococci* *B. coli* *B. subtilis* *B. proteus* and *B. pyocyaneus*. While the others may delay wound healing hæmolytic streptococci are responsible for the more severe complications.

### CLINICAL PICTURE

Symptoms can be classified under five headings —

- |                   |                      |
|-------------------|----------------------|
| 1 Primary shock   | 3 Acute toxæmia      |
| 2 Secondary shock | 4 Bacterial invasion |
| 5 Healing         |                      |

Of these acute toxæmia is seen in very few people but in spite of improved methods of treatment bacterial invasion remains comparatively frequent

**Primary Shock** is of immediate onset and short duration (under two hours). It is closely akin to the vasovagal syndrome. Patients complain of cold, thirst, nausea but of little pain though the memory of the agony of the actual burning remains. The forehead is cold and clammy, face cyanosed or grey. Pulse rate drops to about 60, blood pressure falls to 8/50 and the capillary hæmoglobin is 115 per cent. This combination of slow pulse, low pressure and hæmoconcentration clearly defines primary from secondary shock and calls urgently for resuscitation therapy.

Two hours after injury this initial shock is passing off and the general condition improves. The pulse rises to 80, blood pressure is up to 10/50 and hæmoglobin is 125 per cent.

**Secondary Shock.** This improvement is transient and within the next hour the patient is becoming restless and anxious. So great is the thirst that it cannot be assuaged, more especially as vomiting occurs at each attempt at swallowing. The face is grey, cold and clammy, pulse rate is mounting from 110 to 120, blood pressure is falling and still further hæmoconcentration follows. If treatment is not available at this stage a fatal issue is inevitable.

Under usual conditions, however, treatment will have prevented any severe degree of secondary shock and the clinical picture is different. Resuscitation has been started in the period of primary shock and the general condition and blood pressure have returned so nearly to normal that local treatment of the burned area is undertaken. During the twenty-four hours that follow careful readings of pulse and blood pressure are recorded hourly and a decline will be observed on two or three occasions. Each fall will be controlled by plasma transfusion and by the end of twenty-four to thirty-six hours the general condition of the patient will be stabilised and in many cases no further complication arises and a smooth if tedious convalescence lies ahead.

**Acute Toxæmia.**—A small number of patients will suffer from toxæmia. After thirty-six to forty-eight hours the temperature rises to 102° or higher, pulse is about 100, blood pressure 100/85 and hæmoglobin 90 per cent. The patient becomes restless and mentally confused and vomiting occurs. The urine output is scanty and blood urea rises sharply even to 200 mg. If recovery ensues jaundice may appear but other toxic manifestations slowly disappear after seventy-two hours.

**Bacterial Invasion** may occur at any time but is apt to be most severe when the sloughs on deep burns are in process of separation. Toxæmia is usually of moderate intensity but its duration of one to four weeks leads to prostration, emaciation and anaemia. In a small number of patients septicæmia occurs and death ensues or a prolonged illness with metastatic collections of pus complicates an already grave condition.

**Period of Healing.**—A time arrives when all sloughs have been shed and all deep areas are covered with healthy granulation tissue. This turning of the corner is so abrupt and dramatic that the

general condition alters within twenty four hours. The patient sleeps profoundly, eats voraciously, puts on weight, regains a normal blood picture and undergoes a complete mental change. Healing goes steadily forward and although periods of sluggishness and stagnation occur epithelialisation is finally completed.

**Overlapping of the Phases**—The above description presents clear cut phases but these overlap so that it is not always quite obvious



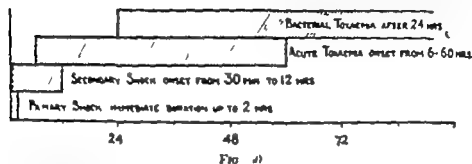

Schematic drawing showing the overlapping of the stages of shock and toxemia.  
(By kind permission of H.M. Post Office Office (Scotland) from the F.M.S. Memorandum No 8.)

what the exact state of affairs is. This is illustrated by the scheme from the F.M.S. Memorandum No 8 (Fig 50)

## TREATMENT

### GENERAL

**A On Reception**—Immediately on arrival a burned patient is put to bed and swathed in blankets while a large radiant-heat cradle is placed over all. No attempt to remove the clothing or to assess the extent of the burn is permissible at this stage. If morphia has not been administered before arrival, an intramuscular injection of  $\frac{1}{4}$  gr is given forthwith. Pulse and blood pressure readings are taken at ten minute intervals to determine the type and degree of shock. Unless the patient's condition obviously demands resuscitation, no further interference is desirable for half an hour at the end of which warmth and morphia are taking effect. At this stage a brief inspection is carried out to define the surface extent of the burn.

**B Stage of Primary Shock** is treated by morphia, heat and rest. During this period our attention is directed towards the prevention of secondary shock if this is possible. No local treatment of any sort is permissible until this has been done.

**C Stage of Secondary Shock**—Prevention and treatment of secondary shock are identical. Our study of pathology has taught us that the volume of the circulating blood and its plasma content must be restored as rapidly as possible. For this reason transfusions of plasma are given whole blood and normal or glucose saline being equally contraindicated the former leading to increased hemoconcentration and the latter to a serious depletion of plasma protein owing to increased capillary permeability.

Suprarenal extracts such as cortin or similar synthetic compounds

are powerful adjuncts to plasma transfusion and oxygen inhalations through a B.L.B. mask are helpful (p. 16.)

**D) After Local Treatment** For twenty four hours repeated falls of blood pressure are apt to occur and regular pulse and pressure readings will be taken every half hour to detect them. Each will be treated by plasma transfusions and during this period two or three will probably be needed or a continuous plasma drip can be set up.

**E) Stage of Toxemia** Since its etiology is obscure the treatment of toxemia is unsatisfactory. There is some evidence that the incidence is less in cases treated by coagulation therapy. Glucose should be given generously by mouth in order to prevent liver damage and cortin combats circulatory failure.

**F) Late Treatment** In the later stages of treatment of a severe burn the value of a good nourishing diet, vitamins and occasionally whole blood transfusion should be stressed.

### Local

Our study of the pathology of burns suggests that our objects in treatment are to

- 1 Cleanse the burned area and its surroundings and to prevent infection
- 2 Cover all exposed sensory nerve endings to reduce pain and shock
- 3 Provide ideal conditions for healing

The last war produced methods both simple and efficient to achieve these ends.

The basis of local treatment is founded on the application of an antiseptic oily dressing, penicillin cream being the prototype. The antibiotic wards off sepsis and the oily base protects exposed nerve endings.

**A) Preparation** There is a certain similarity between a superficial burn and an open wound. Both are potentially infected and just as the latter has a safe period of from eight to twelve hours so a burn can be saved from sepsis if treated within twenty four or at most thirty hours. The prophylactic use of penicillin has contributed greatly to the prevention of sepsis at this stage.

When shock has been controlled the patient is taken to the theatre and given a general anaesthetic, pentothal gas-oxygen-ether being the method of choice. All clothing is carefully removed and the patient transferred to the operating table. Under no circumstances should large areas be exposed at a time but in extensive burns small sections should be dealt with in succession. Every blister is punctured and all detached epithelium removed by gentle swabbing with gauze and normal saline. Rough handling and the use of a scrubbing brush are absolutely forbidden as are all irritating or dehydrating antiseptics.

**B) Penicillin Cream.**—This or its counterpart is applied to the carefully cleansed burnt area on gauze lightly laid on the burn. Over this is then placed a copious layer of cotton wool and where suitable

(i.e., the limbs in particular) the whole is immobilised in a light plaster gutter.

The dressing may need replacing once or twice in the first few days and this should be done with full aseptic technique but it is of interest to note how the surface exudation automatically ceases in two to three days when the dressing can be left undisturbed.

Somewhere between the first and second week it will be found that superficial burns are already well epithelialised and deep burns clean and ready for grafting. The burnt surface treated by these methods remains pliable and retains its function and mobility.

**C Exposure Method**—An alternative local method of particular value in major burns of the trunk and in children (in whom dressings are both difficult to carry out and to maintain) is simple exposure of the burnt area under a warm cradle once initial cleansing has been



FIG. 51

The appearance of an extensive burn of the back after the application of tannic acid

carried out. As has been said surface exudation soon stops and a natural serum coagulum forms which again is plastic and allows of easy movement and turning. Cases treated in this manner are better if isolated in separate cubicle wards.

**D Coagulation.**—The burned area is sprayed with 15 to 20 per cent solution of tannic acid or with 11 per cent tannic acid followed by 10 per cent silver nitrate or with triple dye. Drying is continued for twenty-four hours after which the pellicle has turned black (Fig. 51) is firm and securely adherent to underlying tissues. Eventually the pellicle will separate normally after epithelium has grown in beneath it this process being a perfect example of the classical healing beneath a scab. The pellicle however is rather leathery and tends to restrict natural movements and hence tends to discomfort. Sepsis under it is by no means unknown and actual cases of tannic acid toxæmia have been reported.

**E Established Sepsis.**—If more than thirty-six hours have elapsed since injury before the patient reaches hospital the burned

areas must be considered infected. Such septic burns require different treatment and many methods are available but irrigation in conjunction with a Stannard envelope is most satisfactory for the limb on the trunk head and neck other means must be used.

The Stannard envelope is made of waterproofed silk and is designed in various shapes and sizes for the upper and lower limbs (Fig. 3).



Fig. 3

The envelope method of treating burns. Note the entrance and exit diverticula for air, tubes. (*Surgery of Modern Warfare*.)

Its upper end is sealed to the skin by adhesive strapping and the burned area is completely exposed within it. Irrigation is carried out with 1/20 Milton (electrolytic sodium hypochlorite) at 100° F. for twenty minutes three times a day. After each treatment the contents are drained away and the envelope filled with oxygen and both inlet and outlet tubes securely clamped. Results have been excellent and this method is a valuable addition to burn treatment.

Saline packs are useful for septic burns of the trunk. The damaged area is covered with tulle gras and thick pads of gauze soaked in normal saline. They must never be allowed to become dry either they must be changed every two hours or some method of drip feed installed to maintain their moisture.

**F Saline Baths**—In Burns (extensive major burns are sometimes treated by continual immersion in saline baths. This demands skilful nursing but is comfortable for the patient and stimulates early healing either by epithelialisation or by granulation.

**G Late Skin Grafting**—Superficial burns heal by the reformation of squamous epithelium from the remnants of corium which have survived. Deep burns in due course will present a granulating surface. Skin grafting accelerates healing and assists in the prevention of contraction deformities.

### BURNS IN SPECIAL SITES

**Burns of the Fingers and Hand** present special problems. On the dorsal aspect of the hand the skin is thin subcutaneous fat is absent and tendons joint capsules and bones are highly vulnerable. Con-

tractures will occur unless special attention is directed to position in treatment and re-education afterward.

In no other part of the body are burns of such great importance in relation to function. It is claimed that in non-fatal cases a patient's usefulness in life is dependent entirely upon his hands, no matter how severe the burn were elsewhere. Particular attention therefore must be paid to the avoidance of secondary infection, the control of edema and the prevention of webbing of the finger by the individual dressing of each finger with penicillin cream after which the hand is carefully placed in the position of function (Fig. 7).

An alternative method of irrigation in a Stannius envelope (Fig. 8)

The dangers of coagulation and of circular constriction cutting off the blood supply are considerable and this method should be forbidden in this situation.

Burns of the Face demand special notice because of the likelihood of unsightly scars and contractures affecting the eyelids, lips, ears and nose. Sepsis is apt to give trouble especially if the burn has extended into the hairy scalp. Penicillin cream applied inside a gauze or lint "box" is the simplest method of dealing with these burns and skin grafting should be carried out when necessary as soon as possible.

It is better to anticipate contractures and scarring than to be faced with extensive plastic operations later.

Burns of the Eyeball are treated with liquid paraffin drops as an immediate first aid measure and later attention is directed to the prevention of injury to the cornea and to adhesions between the globe and eyelids.



FIG. 7

The position of function.

### FROST-BITE

Frost bite is actually a localised form of gangrene and may be produced either by direct action of cold leading to vasospasm or to the effects of too rapid thawing when excessive exudation causes obliteration of the vascular supply of the part. The most exposed and most distal parts are naturally those usually affected (nose, ears, fingers and toes) and children and the aged are the worst sufferers. The direct cold type is a dry, painless gangrene affecting a larger area. The part becomes white on the surface than in the deeper tissues. The part becomes white and waxy and shrivels up, then later turns black and is separated and cast off.

In the congestive type there is a great deal of pain and inflammation followed often by vascular thrombosis. Recovery may occur without loss of tissue but superficial ulcers are usual.



*Treatment* is prophylactic being the avoidance of or protection against exposure and the slow and careful thawing of a frost bitten part. If gangrene occurs the part is kept dry until a satisfactory line of separation develops.

### TRENCH FOOT

Trench foot follows prolonged exposure to cold and wet occurring especially in those who have had to stand immobile for long periods. It is exaggerated by tight boots and small or shrunken socks.

The condition is due to peripheral vasoconstriction both direct and reflex in origin. The resultant local ischaemia and anaemia tend to cellular damage in both vessels and nerves. The consequent increased permeability of the smaller vessels leads to oedema and further pressure effects.

Two clinical stages are described—*ischaemic* and *hyperaemic*. In the former the foot is waxy white with mottled patches there is a feeling of weight and numbness and the gait is unsteady. Peripheral pulses are absent and a patchy anaesthesia can be elicited. In the latter return of pulsation the presence of swelling blebs and ecchymoses and paraesthesia and pain are outstanding features.

Treatment is essentially prophylactic by ensuring cleanliness drying of the feet night and morning the application of talcum powder and a change of warm and roomy sock twice daily. The established condition is dealt with by very gentle warming of the limb avoidance of trauma and the strict maintenance of asepsis.

### ELECTRICAL INJURIES

These conditions include lightning stroke electrical burns and injuries from X rays and radium.

If lightning stroke is not immediately fatal its effects are similar to those of severe electrical shock. In lightning shock it often happens that without any external signs on the surface of the body the clothes have been torn off bones broken and viscera ruptured. External markings when present are usually where some piece of metal e.g. a stud was in contact with the skin and are often arborescent in character.

The severity of electrical burns varies not so much with the voltage as with the amperage. Alternating currents are more dangerous than constant and length of contact is an important factor. Some tissues conduct electricity better than others e.g. cerebrospinal fluid blood and the viscera. Pregnant women sleepers and those actively expecting a shock are less susceptible to the effects.

The symptoms are (1) pain which is agonising and generalised and is often accompanied by such sensory changes as blindness deafness and hallucinations. (2) all sense of time is lost and the patient feels as though the body had shrunk. (3) unconsciousness usually follows associated later with some degree of retrograde amnesia. (4) burns which are characterised by their unexpected depth in comparison to

their surface extent by the friability of the vessels in the neighbourhood by their tendency to spread and by their very tardy healing.

Secondary effects include reactionary hemorrhage falling out or blanching of the hair, longitudinal fractures of bone oedema optic atrophy and cataract and both organic and functional changes in the nervous system. The cause of death is a combination of respiratory failure from inhibition of the medullary centres and cardiac failure from ventricular fibrillation.

*Treatment* comprises removal of the patient from the source of the shock immediate and prolonged artificial respiration and general measures as for a serious head injury. Lumbar puncture is said to be particularly efficacious. Opinions vary as to the treatment of the burn some surgeons advising conservative treatment others radical excision and grafting.

### RADIUM AND X RAY BURNS

These result from over-exposure during therapy. It must be realised that to obtain a maximum therapeutic effect the radiologist must produce a mild burn such a full dose being known and referred to as an *erythema dose*. After the redness has died away the skin may become dry hard and itchy and surface desquamation ensue. Hair is lost and the nails become brittle. Some degree of pigmentation may persist and the condition tends to relapse. Such an X ray dermatitis may progress until it assumes the characters of a low-grade squamous-celled carcinoma. Various tissues react differently to X rays the scalp being very resistant while the normally moist areas (axillae groins vulva etc.) are peculiarly sensitive (p. 227).

Longer and more intense exposure to both X rays and radium produces a definite tissue necrosis. These ulcers are very painful and form large sloughs which are slow to separate and slower still to heal.

*Treatment* consists in complete excision if possible otherwise diathermy ultra violet light or short wave therapy may assist in the separation of the slough and the healing of the wound. Grafting should be done as soon as the state of the wound permits.

### CHEMICAL INJURIES

Strong caustics and corrosives particularly acids produce localised necrosis if they come in contact with the skin. The degree of tissue destruction depends on the strength of the solution and the length of application. Such burns are characterised by considerable pain, excessive slough formation and slow healing followed by marked contraction of the scar. Treatment consists in the application of antiseptic dressings and prevention of contraction by splints and skin grafting.

R. V. HANDFIELD-JONES  
A. E. PORRITT

## CHAPTER VIII

### HÆMORRHAGE AND SHOCK

#### HÆMORRHAGE

**T**HE term hæmorrhage implies a loss of blood from the vessels and in that there are three types of blood vessels so hæmorrhage is classified as being arterial venous and capillary. Hæmorrhage is usually due to trauma but it may also be the outcome of certain constitutional diseases either congenital in origin such as hæmophilia or acquired as in purpura leukæmia and scurvy or be secondary to pathological changes occurring in the vessel walls e.g., aneurysm or atheroma.

Any of the three types of hæmorrhage may be further subdivided into external and internal.

External Hæmorrhage may occur from the skin as the result of wounds or from one of the natural orifices of the body. In this respect certain terms are in common use *epistaxis* (blood from the nose) *hæmoptysis* (blood coughed up from the lungs or respiratory passages) *hæmatemesis* (blood vomited up from the stomach) *melæna* (blood passed per rectum) and *hæmaturia* (blood voided in the urine).

The blood in *epistaxis* is bright red as is that of *hæmoptysis* having been recently oxygenated. This recent admixture with air also accounts for its being frothy. The blood in *hæmatemesis* may have been swallowed from the nasopharynx before being vomited. Its colour depends on the time it has been in contact with gastric secretions prolonged action of which produces dark brown clotted fragments—the coffee grounds vomit. In *hæmaturia* the colour depends on the site of the bleeding and its rapidity. In *melæna* the blood has been altered by the intestinal secretions so that the stools are coloured black, but bleeding occurring low in the rectum is bright red.

Internal Hæmorrhage may be of two varieties the subcutaneous which is more or less obvious and the deep or concealed which occurs in the deeper tissues organs or cavities of the body. In both groups there are several terms which must be defined. *Extravasation* of blood implies an escape into the submucous subcutaneous or subserous tissues almost synonymous is the term *ecchymosis* although in this case the blood has usually worked towards the surface from the deeper planes. The end result in both these types is called a *bruise*. If the blood poured out is limited by tissue planes and is in any quantity the resultant collection is known as a *hæmatoma* whilst small multiple extravasations beneath the skin or other lining membrane are termed *petechiæ*.

Concealed hæmorrhage occurring into the pleural cavity is called *hæmothorax*, into the peritoneum *hæmoperitoneum*, into the tunica vaginalis of the testis *hæmatocele*, into a joint *hæmarthrosis*, into the fallopian tubes uterus and vagina, *hæmatosalpinx hæmatometra* and *hæmatocolpos* respectively, and into the spinal cord *hæmatorrhachis* if extradural and *hæmatomyelia* if intramedullary. To bleeding into the substance of the brain the term *apoplexy* is often applied. These conditions are fully described in the chapters concerned.

### THE CLINICAL PICTURE OF HÆMORRHAGE

**Local.**—The signs of external hæmorrhage are obvious and will be referred to in detail in the description of the three main types of bleeding (see p. 157).

In internal hæmorrhage local signs are absent but the history and general symptoms combined with signs of fluid in an internal cavity will assist diagnosis. In this respect it must be noted that the quantity of blood poured out will affect the length of time it remains fluid. In small extravasations as for example into the tunica vaginalis fluctuation may be obtained in the early stages and this combined with an absence of transillumination would strongly suggest a hæmorrhage. Fluid in the pleura and peritoneum may be recognised by certain clinical signs but in general it will be seen that these are simply those of an effusion which can be identified as blood only if the general clinical picture suggests this possibility.

**General.**—Constitutional effects naturally vary with the amount of blood lost and the rapidity with which it is shed. If half the total volume is lost in a very short time the result is fatal, whereas a gradual loss of 80 per cent is still compatible with life. In infants and the aged the effects of hæmorrhage are more marked but in the former recovery is very rapid as a general rule women suffer less severely from considerable loss of blood than men and in pregnancy their powers of recovery are remarkable. The presence of certain accessory factors render the effects of hæmorrhage more serious. In *anæmia* the vital hæmoglobin content is already low, shock which so often accompanies bleeding is responsible for a continued depression of blood pressure which prevents the usual post hæmorrhagic revivalling rise. *Jaundice* due to the presence of bile salts leads to a diminution in the normal clotting power of the blood, while *sepsis*, *septicæmia*, *hæmophilia*, *scurvy* and *purpura* are all examples of diseases in which a small hæmorrhage may have very serious results.

**Massive hæmorrhage** may lead to death in a few minutes from *syncope*. In non fatal cases two factors are responsible for the general symptoms viz. loss of body fluid (dehydration) and loss of hæmoglobin (the oxygen-carrier). Dehydration in the normal course of events is rapidly made good by replacement with tissue lymph but red blood corpuscles are regenerated slowly. *Cerebral anæmia* may result in unconsciousness usually temporary (a fainting attack) but subsequent effort may cause a repetition. The patient is very pale cold

and clammy, the red margins of the lips, the nail beds and the inner lining of the lower eyelids being the tissues to give the earliest and most valuable indication of loss of blood. The pulse is rapid, feeble and irregular and the systolic blood pressure falls rapidly, but should soon start to recover after the bleeding has ceased owing to reflex peripheral vasoconstriction and to the influx of tissue fluids into the blood stream. Respiration is rapid and shallow with long gasping sighs at intervals as the patient strives to obtain more oxygen. This is described as *air hunger* and is accompanied by marked restlessness. Great thirst is complained of as are tinnitus or even deafness, flashes of light or dim vision and severe headache from cerebral anæmia. The temperature is subnormal.

**Natural Arrest of Hæmorrhage** — It is well known that many minor hæmorrhages and not a few major ones will stop spontaneously. The essential factor in bringing this about is the coagulability of the blood. Clot is formed of fibrin which in the early temporary stages of arrest is soft and jelly like and contains many red blood corpuscles. This red clot is formed both within and outside the damaged vessel, i.e., internal and external clots. The fibrin is produced by the action of thrombin on the fibrinogen of the circulating blood and this thrombin is the result of interaction between the calcium salts of the blood with a substance called prothrombin. Whether prothrombin action results from its activation by the thrombokinase freed from damaged cells or from neutralisation of a normally present antithrombin by a substance named thromboplastin is not yet definitely decided.

Subsidiary factors which influence the formation of a clot are retraction of the intima and contraction of the media. The absence of this factor in partial wounds of vessels or in incised as against lacerated wounds accounts for the more prolonged hæmorrhage met with in the former. If hæmorrhage is considerable a fall of blood pressure occurs and anæmia of the medullary cardiac centre leads to diminution in force of the heart beat. This produces a slow blood stream and an increased viscosity whilst finally the compensatory back flow of tissue fluid into the vessels to replace the blood loss brings with it copious supplies of fibrinogen.

The red clot formed by this combination of factors soon becomes infiltrated with platelets and white corpuscles and it is this white clot which is organised by simple plastic inflammation in a similar manner to an inflammatory exudate so producing permanent arrest of hæmorrhage by fibrosis.

### GENERAL TREATMENT

Treatment consists essentially in arrest of the bleeding, but many patients after a severe hæmorrhage are too ill to withstand any surgical measures. The methods of general treatment will therefore be described first.

Complete rest and quiet are the first essentials in every major hæmorrhage. The head should be kept low to ensure that the vital medullary centres get as great a share as possible of what blood there is. This may be achieved by removing all pillows raising the foot of the

bed on blocks and in very severe cases by bandaging the limb firmly from the periphery towards the trunk. Patients must lie as quiet and motionless as possible. Warmth supplied by a radiant heat cradle or by carefully placed hot-water bottles is a great advantage if used with discretion. Overheating defeats its own ends by producing cutaneous vasodilatation leading to loss of urgently needed fluid by sweating. Our real object is to maintain a normal body temperature. Certain drugs are of value. Morphine ensures that rest which is essential to the recovery of vitality and to the arrest of the hæmorrhage by clot formation. To increase the coagulability of the blood calcium lactate may be given either intravenously (gr v of a 10 per cent solution) or rectally (in gr xv doses) and 25 c.c. of horse-serum or 2 c.c. of hæmoplastin given intramuscularly serve the same purpose. The general vasoconstrictors adrenalin (Mv of a 1:1000 solution of adrenalin chloride) or pituitrin (1 c.c.) subcutaneously will help to stop bleeding but as they also raise the blood pressure they may neutralise their own good effects. Stimulants such as strychnine have the same disadvantage but may perforce have to be given in cases of syncope.

The remaining methods of general treatment involve the replacement of either the fluid content of the blood or of blood itself. The latter is obviously the method of choice.

**INFUSION** may be intravenous, rectal (proctodynia) intramuscular or intradermal (hypodermodynia). In intravenous infusion the most rapid method, some relatively superficial vein (the median basilic or cephalic at the elbow, the internal saphenous at the ankle and the superior longitudinal sinus in infants) is selected and if sufficiently obvious is pierced by a medium bore needle subcutaneously. If the vein is impalpable a transverse incision is made over its course and the vessel exposed. It is then tied distally and a glass, plastic or metal cannula inserted proximal to the ligature through an oblique slit in the vein wall (Fig 54). Leakage is prevented by a second ligature tied tightly round the cannula and when the infusion is completed the cannula is withdrawn and the ligature tied. Whether a needle or cannula be used it is important to see that it is full of fluid before insertion to avoid the introduction of air bubbles into the circulation. The danger of air embolism, however, from the injection of small bubbles of air into a peripheral limb vein is probably very slight. The fluid used is usually normal saline (31 of sodium chloride to 1 pint of sterile water) though a 6 per cent solution of gum acacia in saline is thought to have more lasting effects. The fluid should be warmed to 110° F. Two or 3 pints can be given rapidly at first but later an apparatus providing a continuous drip is to be preferred (Fig 55).

Absorption of fluid from the bowel after rectal infusion varies considerably with the individual and with the contents of the bowel. Ten pints of saline or water can be given in twenty-four hours by this route, a continuous-drip apparatus (e.g. Murphy's) being used. Absorption is not so satisfactory when a large quantity is run into the rectum rapidly. It is possible to waterlog the patient and produce pulmonary oedema by giving too much fluid per rectum.

and clammy the red margins of the lips the nail beds and the inner lining of the lower eyelids being the tissues to give the earliest and most valuable indication of loss of blood. The pulse is rapid feeble and irregular and the systolic blood pressure falls rapidly but should soon start to recover after the bleeding has ceased owing to reflex peripheral vasoconstriction and to the influx of tissue fluids into the blood stream. Respiration is rapid and shallow with long gasping sighs at intervals as the patient strives to obtain more oxygen. This is described as *air hunger* and is accompanied by marked restlessness. Great thirst is complained of as are tinnitus or even deafness flashes of light or dim vision and severe headache from cerebral anæmia. The temperature is subnormal.

**Natural Arrest of Hæmorrhage.**—It is well known that many minor hæmorrhages and not a few major ones will stop spontaneously. The essential factor in bringing this about is the coagulability of the blood. Clot is formed of fibrin which in the early temporary stages of arrest is soft and jelly like and contains many red blood corpuscles. This "red clot" is formed both within and outside the damaged vessel i.e., internal and external clots. The fibrin is produced by the action of thrombin on the fibrinogen of the circulating blood, and this thrombin is the result of interaction between the calcium salts of the blood with a substance called prothrombin. Whether prothrombin action results from its activation by the thrombokinase freed from damaged cells or from neutralisation of a normally present antithrombin by a substance named thromboplastin is not yet definitely decided.

Subsidiary factors which influence the formation of a clot are retraction of the intima and contraction of the media. The absence of this factor in partial wounds of vessels or in incised as against lacerated wounds accounts for the more prolonged hæmorrhage met with in the former. If hæmorrhage is considerable a fall of blood pressure occurs and anæmia of the medullary cardiac centre leads to diminution in force of the heart beat. This produces a slow blood stream and an increased viscosity whilst finally the compensatory back flow of tissue fluid into the vessels to replace the blood loss brings with it copious supplies of fibrinogen.

The red clot formed by this combination of factors soon becomes infiltrated with platelets and white corpuscles and it is this "white clot" which is organised by simple plastic inflammation in a similar manner to an inflammatory exudate so producing permanent arrest of hæmorrhage by fibrosis.

### GENERAL TREATMENT

Treatment consists essentially in arrest of the bleeding but many patients after a severe hæmorrhage are too ill to withstand any surgical measures. The methods of general treatment will therefore be described first.

Complete rest and quiet are the first essentials in every major hæmorrhage. The head should be kept low to ensure that the vital medullary centres get as great a share as possible of what blood there is. This may be achieved by removing all pillows, raising the foot of the

bed on blocks and in very severe cases by bandaging the limb firmly from the periphery towards the trunk. Patients must lie as quiet and motionless as possible. Warmth supplied by a radiant heat cradle or by carefully placed hot-water bottles is a great advantage if used with discretion. Overheating defeats its own ends by producing cutaneous vasodilatation leading to loss of urgently needed fluid by sweating. Our real object is to maintain a normal body temperature. Certain drugs are of value. Morphine ensures that rest which is essential to the recovery of vitality and to the arrest of the hæmorrhage by clot formation. To increase the coagulability of the blood calcium lactate may be given either intravenously (gr v of a 10 per cent solution) or rectally (in gr xv doses) and 25 cc of horse-serum or 2 cc of hemoplastin given intramuscularly serve the same purpose. The general vasoconstrictors adrenalin (Mv of a 1:1000 solution of adrenalin chloride) or pituitrin (1 cc) subcutaneously will help to stop bleeding but as they also raise the blood pressure they may neutralise their own good effects. Stimulants such as strychnine have the same disadvantage but may perforce have to be given in cases of syncope.

The remaining methods of general treatment involve the replacement of either the fluid content of the blood or of blood itself. The latter is obviously the method of choice.

**INFUSION** may be intravenous, rectal (proctoclysis), intramuscular or intradermal (hypodermoclysis). In intravenous infusion the most rapid method some relatively superficial vein (the median basilic or cephalic at the elbow, the internal saphenous at the ankle and the superior longitudinal sinus in infants) is selected and if sufficiently obvious is pierced by a medium bore needle subcutaneously. If the vein is impalpable a transverse incision is made over its course and the vessel exposed. It is then tied distally and a glass, plastic or metal cannula inserted proximal to the ligature through an oblique slit in the vein wall (Fig 54). Leakage is prevented by a second ligature tied tightly round the cannula and when the infusion is completed the cannula is withdrawn and the ligature tied. Whether a needle or cannula be used it is important to see that it is full of fluid before insertion to avoid the introduction of air bubbles into the circulation. The danger of air embolism however from the injection of small bubbles of air into a peripheral limb vein is probably very slight. The fluid used is usually normal saline (3i of sodium chloride to 1 pint of sterile water) though a 5 per cent solution of gum acacia in saline is thought to have more lasting effects. The fluid should be warmed to 110 F. Two or 3 pints can be given rapidly at first but later an apparatus providing a continuous drip is to be preferred (Fig 55).

Absorption of fluid from the bowel after rectal infusion varies considerably with the individual and with the contents of the bowel. Ten pints of saline or water can be given in twenty-four hours by this route a continuous-drip apparatus (e.g. Murphy's) being used. Absorption is not so satisfactory when a large quantity is run into the rectum rapidly. It is possible to waterlog the patient and produce pulmonary oedema by giving too much fluid per rectum.



In cases of great urgency and if the operator is single-handed and more particularly in infants a needle may be introduced beneath the skin into the loose connective tissue of the submammary region, buttock, thigh or abdominal wall and connected to a receiver (about 5 ft above the patient) containing normal saline. This will provide a steady if somewhat slow absorption of fluid. Excessive subcutaneous tension

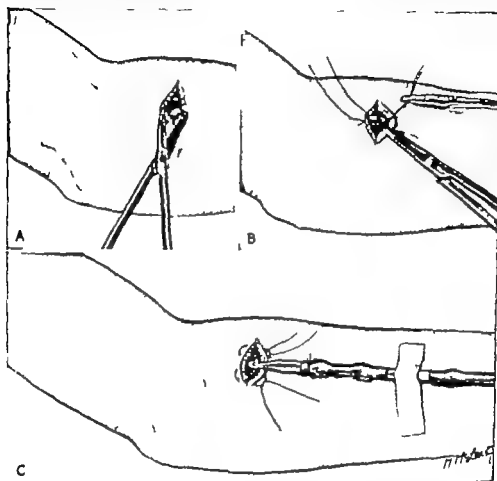

FIG 54

Drawing to show the method of exposing the vein and of tying in the cannula. (Forquharson.)

and a fluid temperature above  $110^{\circ}$  F must be avoided or sloughing will occur at the site of infusion. Absorption is safer and more certain if saline is introduced into large muscles.

### BLOOD TRANSFUSION

The first essential is to find a prospective donor whose blood is safely miscible with that of the patient. Blood contains bodies known as agglutinins and hemolysins and in incompatible bloods the donor's red cells may become agglutinated by these substances in the recipient's serum. This agglutination may be but is not necessarily followed by

FIG. 53

Vasoliter " saline infusion apparatus and method of use. (Ferguson.)

- A. 1000-c.c. flask with delivery apparatus, consisting of dropping tube, 6 ft. of rubber tubing and clip, glass connection and intravenous needle.
- B. The metal cap is removed and the rubber diaphragm cut away. The dropping tube, which has been connected to the rest of the delivery apparatus, is plugged into one of the two holes in the rubber bung, indicated by an arrow. The other hole carries a glass air inlet tube already fixed in position.
- C. The flask is inverted and suspended by the handle, ready for use.

a breaking up of the donor's corpuscles i.e. haemolysis. It is necessary therefore before transfusions to test the donor's corpuscles against the recipient's plasma. The reverse is of small importance because of the very rapid dilution of the donor's plasma once it gets into the recipient's circulation.

Human beings fall into four blood groups. In the past there have been various methods of group nomenclature but to-day the Landsteiner classification finds universal acceptance. The following table gives the reactions of the various groups and their percentage occurrence —

Donor's Cells.	Recipient's Serum.				Percentage Occurrence
	Group AB	Group A.	Group B.	Group O	
Group AB	-	+	+	+	5 per cent.
Group A	-	-	+	+	40
Group B	-	+	-	+	10
Group O	-	-	-	-	45

+ = Agglutination. - = Non agglutination.

It will be seen that a Group AB serum can receive blood from any donor (universal recipients) whilst a Group O donor can give to any other group without agglutination (universal donors). In most cities to-day central blood banks have been established from which blood may be obtained on demand. But even when a known group can be supplied compatibility tests (i.e. cross matching) between donor and recipient should be carried out before transfusion except in most dire emergencies. In such cases a universal donor should be used except for repeated transfusions or in the case of a late pregnancy or the puerperium.

**Group Tests.**—Specific tests of donor against recipient can be carried out by direct or indirect methods. In the indirect technique, the corpuscles of donor and recipient are tested separately by obtaining a drop of blood (from the lobe of the ear or the finger). This is mixed with a drop of fresh stock test sera of Groups A and B bloods the appended table showing the possible results —

	Corpuscles.			
	AB	A.	B.	O
Serum A	+	-	+	-
Serum B	+	+	-	-

+ = Agglutination. - = Non-agglutination.

If the diluted blood is mixed with the stock serum on a glass slide or white tile agglutination can be readily observed by the appearance of fine dark sand in the drop. This usually occurs in a few minutes.

but delayed agglutination up to half an hour or even longer is one cause of false grouping

In the direct method a few cubic centimetres of the recipient's blood are withdrawn from a vein placed in a test tube and allowed to clot. A drop of the resultant serum is then mixed with a drop of the potential donor's blood and agglutination looked for

**Effects of Incompatible Transfusion.**—Administration of a grossly incompatible blood i.e. of a wrong group produces agglutination and lysis of the red cells of the donor's blood. This grave—and easily avoidable—error leads to disaster. In a number of patients death follows within an hour or in the course of a few days. Others survive after a serious illness. The first symptom occurs while the transfusion is in its earliest stages the patient complaining of severe pain in the kidney area of both loins. Should this occur transfusion must immediately be stopped. A rigor difficulty in breathing and circulatory failure follow rapidly and later hæmoglobinuria jaundice urticaria and symptoms due to small emboli in the brain heart muscle and gastro intestinal tract make their appearance. Should the patient survive this initial hæmolytic shock a period of renal failure has to be overcome before convalescence is achieved.

Unpleasant reactions and even tragedies may occur however in cases of correct grouping but in the absence of direct matching of recipient and donor. These complications are practically unknown in single transfusions except late in pregnancy but multiple transfusions for such conditions as severe war wounds always carry this risk. We must understand why these phenomena happen

**Serous A<sub>1</sub> and A<sub>2</sub>.**—Groups AB and A are subdivisible into subgroups A<sub>1</sub>, A<sub>2</sub>, A<sub>1</sub>B and A<sub>2</sub>B with the result that in rare instances specific agglutinins a<sub>1</sub> and a<sub>2</sub> are formed in considerable amount. The importance of these subgroups will be understood when it is realised that the agglutinins thus produced not only affect their opposites in their own groups but are also anti O the universal donor

**FACTORS M, N AND P.**—These inherited factors are of no practical significance in intragroup incompatibility very few cases having so far been recorded

**RHEUS FACTOR.**—Recently the Rhesus factor has been shown to be present in 85 per cent of human bloods. The remaining 15 per cent Rh— contain no antibodies. As a result of repeated transfusions or from a fetus *in utero* these people may develop the corresponding agglutinin. As Whitby points out the detection of the Rh factor requires special technique but for repeated transfusions and for pregnant women Rh— donors must be used. It is probable that this factor is responsible for the great majority of hæmolytic reactions in homologous Landsteiner group transfusions especially after using a Group O donor

**COLD AGGLUTININS** are occasionally the source of great confusion and difficulties both in group testing and treatment. Cold agglutinin is active only at or below 30° C. Whitby reports cases in which a patient is said to be Group AB whereas on direct matching he appears to

be incompatible even with a universal donor. This nuisance can be overcome by testing and transfusing at 37° C.

**Methods of Transfusion.**—Whatever method is used one thing is imperative. The first 20 cc must be injected very slowly and the transfusion abandoned immediately if severe pain in the back is produced. This constitutes the biological test and must never be omitted.

The most common method is that in which the blood taken from the donor is either citrated or defibrinated and infused into the recipient at leisure. Defibrinated blood obtained by continually shaking the blood round a glass rod in the collecting bottle is said to give fewer unpleasant after-effects than citrated blood. In this latter method the donor's blood is run into a bottle containing 150 cc. of sodium citrate solution (2 gm. to 100 cc. of distilled water) to the pint (approximately 568 cc.) of blood. Blood is obtained from the

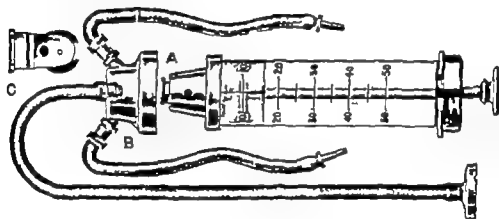

FIG. 50

The Rotanda three-way syringe (Allen & Hanbury.)

A, B and C are the component parts of the nozzle head with its three-channel distribution.

donor by puncturing a vein with a wide bore needle to which is attached a short length of rubber tubing leading into the collecting bottle which is immersed in hot water and gently rotated during the operation. If a vein in the arm is used a sphygmomanometer cuff is placed on the arm above and the pressure regulated to ensure a steady flow of blood.

The blood is introduced into the recipient either (and usually) by the force of gravity, blood passing from a glass bottle through rubber tubing in which is inserted a drip chamber to the needle or cannula or by some type of syringe. The three-way Rotanda syringe (Fig. 50) has been found most serviceable, one lead being connected to a flask of warm saline with which the whole circuit is first filled, another to the blood container and the third to the patient. The blood should be given slowly, at least twenty minutes being taken in giving 1 pint.

In infants the superior longitudinal sinus is usually used as the portal of entry and the amount given is 15 cc per pound weight.

## HÆMORRHAGE AND SHOCK

As an alternative the internal saphenous vein at the ankle is used in children

**Stored Blood**—The great demand for large quantities of blood which occurs when many casualties have to be dealt with in a short time or in any large modern hospital presents a considerable problem to a transfusion service. To meet this blood banks have been formed in which large quantities of citrated blood are stored for immediate use (are is needed in collection sterilisation and group labelling but this method proved a success during the aerial bombardment of cities and allowed the transportation of blood from central stores to distant areas by aeroplane. Reactions are apparently little more frequent than with fresh blood but doubt persists as to how long it is safe to keep blood in store. Except in periods of great pressure blood older than fourteen days should not be used.

**Plasma Transfusion**—For many purposes blood plasma has been found to be an excellent substitute for blood and in certain conditions *e.g.* burns it is superior. It can be stored in its fluid state or dried and subsequently reconstituted. It must however be emphasised that plasma transfusions carry a definite risk peculiar to this method. Delayed hepatitis with jaundice occurs in a number of patients who have had plasma transfusions. It makes its appearance about twelve weeks after the original transfusion and although the percentage affected is not high it has an exceedingly grave prognosis (death occurring in over 90 per cent of patients). Plasma substitutes (*e.g.* dextran) are now also in common use.

**Indications for Blood and Plasma Transfusions**—The great therapeutic value of each is likely to be lessened if they are regarded—as too prevalent belief—as equal and interchangeable in all conditions. Blood is obviously required when blood has been lost or destroyed by disease but its use in cases of non hæmorrhagic shock *e.g.* burns may have a most damaging effect. Plasma has a definite value in severe hæmorrhage but its chief use is in those conditions in which the body is suffering from fluid loss and its resultant hæmoconcentration. The late general treatment of hæmorrhage includes the use of iron tonics sunlight fresh air a plentiful nourishing diet and regulated rest.

## LOCAL TREATMENT

The aim of local treatment is to occlude the bleeding vessel until such time as natural arrest can take place. The following methods are available—

- 1 **Pressure** as a temporary and an emergency measure either at the site of bleeding (particularly applicable to venous hæmorrhage) or over the main vessel of supply at some distance is invaluable when feasible. Pressure can be exerted by the fingers by a pad firmly bandaged on, or by a tourniquet of which there are many types. In general compression should not be continued for periods over an hour in duration.
- 2 **Position**—In bleeding from a limb vessel, elevation will assist

hemostasis the consequent emptying of the veins leading to a reflex arterial vasoconstriction

3 *Heat* may be applied in the form of very hot water (150 F) which causes constriction of the vessels by stimulation of its medial coat or by the cautery used at dull red heat or by diathermy. These methods are applicable to bleeding from a large area particularly if septic or from a cavity.

4 Cold applied either as ice or very cold water acts in a similar manner. It finds its chief application in oozing from the mouth pharynx or even the stomach.

5 *Chemicals*.—Those used locally are divided into two main classes viz styptics and astringents. The former cause direct coagulation the latter a mild type of vasoconstriction. Of the styptics, which are only of value in small wounds, perchloride of iron, alum, silver nitrate, tannic and gallic acids and creosote are in common use. The most popular astringents are turpentine, hamamelis and lead acetate.

Two other agents are worthy of mention. Adrenalin (1:1000) applied locally will stop oozing and small free muscle grafts probably owing to their prothrombin content have a special field of usefulness in minor hæmorrhage from the surface of the brain, the lung, the liver and elsewhere. Fibrin foam and other types of so-called absorbable gauze have similar applications.

6 *Acupressure* is a method of historic interest. A straight rod was inserted beneath the vessel and a figure-of-eight knot was tied over both vessel and rod.

7 *Forceps*.—The artery forceps of Spencer Wells and Kocher may be used to stop hæmorrhage from small vessels by causing adhesion of the intima from crushing the subsequent curling up of the intima and media allowing natural clotting to occur. They are also used universally as a temporary hæmostatic until the bleeding vessel can be ligatured.

8 *Clamps* are simply forceps of special design and are used for big vessels or vascular pedicles (e.g. the renal). They can be used as crushing instruments as a preliminary to ligation or can be left on for forty-eight hours to allow a natural clot to form behind them.

9 *Torsion*.—Small vessels particularly of the skin may be twisted by a pair of forceps. This ruptures the inner coat and allows rapid clotting.

10 *Ligature* is the commonest method of dealing with a hæmorrhage of any magnitude. The materials used are either catgut (prepared from the submucosa of the small intestines of sheep), silk thread, linen thread or silk worm gut. Of these catgut is the most universally used, having the advantage of being ultimately dissolved by the tissues, all other materials persisting as foreign bodies. Silk and thread can be sterilised by boiling. Catgut is prepared in a variety of ways.

It should be remembered that wherever anastomotic circulation is free a vessel, either artery or vein, may bleed from both ends and each will require ligation.

# VARIETIES OF HÆMORRHAGE

Arterial Hæmorrhage may be primary reactionary or secondary and may occur from a divided artery in an open wound subcutaneously or internally. Arterial bleeding occurs in jets synchronous with the heart beat is bright red in colour and often appears at both ends of the cut vessel being more profuse from the proximal side.

PRIMARY HÆMORRHAGE occurs at the time and as a direct result of an injury. Its treatment demands the securing of the bleeding vessel by one of the methods enumerated above. Occasionally the wound may have to be enlarged before the vessel can be found.

REACTIONARY (OR INTERMEDIATE) HÆMORRHAGE occurs within twenty-four hours of an injury and is an expression of the failure of the temporary natural arrest or of faulty ligation at the time of original treatment. It is usually due to a rise in blood pressure coincident with recovery from initial shock and hæmorrhage.

SECONDARY HÆMORRHAGE occurs after the lapse of at least twenty-four hours from the time of injury but more commonly eight to ten days later. It is almost always due to sepsis in the wound the bacterial ferments present under such conditions leading to proteolysis and softening of the temporary clot naturally formed in the damaged vessel. Subsidiary etiological factors are arterial disease high blood pressure and toxæmia.

Secondary hæmorrhage therefore occurs in a septic wound and its arrival is usually heralded by one or more small warning hæmorrhages. If the warning is not taken and adequate preparations made to deal with the subsequent bleeding it may be so copious as to be fatal. The longer the time from the initial injury the more likely is the hæmorrhage to be severe as the largest arteries take the longest time to rupture. Treatment demands digital pressure on the main trunk, a tourniquet or firm plugging as emergency measures. The wound must then be opened up freely the bleeding vessel located and retied at each end as far away from the site of infection as possible and the wound cleaned and drained in an efficient manner. Proximal ligation of the main trunk or even amputation may be necessary in the worst cases.

Venous Hæmorrhage occurs in a steady stream (except when a big vein is lying in contact with a big artery from which pulsation is transmitted or in the case of veins emerging from the thorax and affected by respiratory movements) and the blood is dark blue or even black in colour coming chiefly from the distal end of the divided vessel, unless the vein is varicose.

Venous bleeding from small veins requires little more than pressure by way of treatment. Large veins if only partially injured may be sutured but if completely divided must be ligatured at both ends. Secondary hæmorrhage from large veins is uncommon and is treated on similar lines to that in arteries. Wounds of veins in the neck may lead to air being sucked into the circulation and if this occurs into one of the big veins near the heart an air embolus may result and cause death from interference with the heart's action.



**Capillary Hæmorrhage** consists of a generalised oozing from the raw surface of a wound. The colour of the blood changes gradually from a bluish to a reddish tint as it wells up. It is treated by pressure, heat, cold, styptics etc. as described above.

**Hæmophilia** is a hereditary disease associated with severe and prolonged bleeding from wounds and a tendency to spontaneous hæmorrhage. It was said to be peculiar to males though transmitted through the female but recent observations have revealed an occasional case of female bleeders.

The *etiology* seems to lie in the failure of the platelets which are present in normal numbers to deliver up their thrombokinase and hence there is a delay in the conversion of prothrombin into thrombin and correspondingly delayed clotting time. Obviously in the patient's operations must be avoided except in the gravest emergencies. Any trivial wound may lead to fatal hæmorrhage e.g. cut finger, tooth extraction and circumcision. Hæmorrhages in joints and under mucous surfaces are fairly common. The prognosis is not good over 50 per cent dying before the age of 10 and only 10 per cent reaching adult life.

*Treatment* consists in blood transfusions; intravenous serum, intramuscular hæmoplastin, calcium chloride and the application of ice, adrenalin or whole blood to the wound.

## TRAUMATIC SHOCK

The Second World War provided material under ideal conditions for a vast amount of research into the pathology and treatment of shock. Looking over the stricken field we cannot but feel that this research had much the same effect upon this subject as had some bombardment upon the bricks and mortar of our cities. It destroyed most of the old theories but put few solid concrete facts in their place.

It has seemed to us that much of the confusion has arisen from an inexact and misapplied nomenclature. The term shock is used to cover the state resulting from such diverse etiological factors as grave injury, internal and external hæmorrhage, burns, perforation of abdominal viscera, biliary, intestinal and renal colics, a blow upon the solar plexus and even the receipt of bad news or injury to our moral susceptibilities. It is hardly surprising that chaos has resulted. It seems desirable therefore that in all cases the word shock should be preceded by a definitive adjective to avoid all misconception. Accordingly we are about to describe traumatic shock.

**Its Varieties.**—It has been the accepted custom to divide shock into two types viz. primary and secondary since their etiology and clinical picture differ in many respects. Their differentiation is not always easy and moreover they are apt to merge indefinitely the one into the other. Indeed there is a tendency to-day to abandon altogether the term primary shock. Nevertheless although the distinction is not entirely satisfactory the full clinical picture and treatment of shock cannot be understood unless this classification is retained.

efforts both in diagnosis and treatment are directed toward the prevention or immediate recognition of secondary shock

## SECONDARY SHOCK

### PATHOLOGY

That little is known of the pathology of secondary traumatic shock the multitude of etiological theories goes to prove. Before we inquire



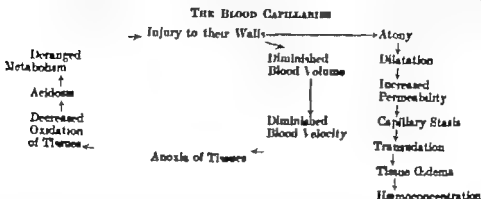

into its possible causation let us examine the bodily changes it entails. Raven has embodied most attractively the sequence of events and the interplay of different factors at work in the above diagram. This is described as the vicious circle of secondary shock and if it is not broken death is inevitable.

We will now pass on to a consideration of the various theories.

1 **Loss of Blood and Fluid.**—In so far as the principal manifestations are so closely linked with changes in the circulatory system, secondary shock has been termed by Blacklock hæmatogenic. This worker followed by many others recently is inclined to regard local loss of blood as the chief etiological factor. Important in initiating shock it undoubtedly is, but it does not explain many of the phenomena seen in these patients. We deplore the tendency evident in recent years to speak of hæmorrhage and shock as identical states.

2 **Presence of a Toxin.**—After the First World War the views of Cannon and Bayliss supported and elaborated by Dale and Laidlaw were widely accepted. They postulated the presence of a toxin derived from the traumatised area circulating in the blood stream. Histamine and similar H substances, as we have shown in Chap. I play a local part in the pathology of acute inflammation, but all recent work has proved beyond doubt that they have no relation to secondary shock.

3 **Nervous Stimulation** has once again been revived as an etiological factor. This theory suggests that nervous impulses from the site of injury bring about a disturbance in the vagosympathetic system. Lörber's experiments seem to demonstrate that the nervous system undoubtedly exerts a powerful influence in the production of shock.

4 **Vasoconstriction and the Adrenal Cortex.**—Excessive adrenal activity has been held to account for the vasoconstriction which is

present in the earlier stages. It is probable that this is an effect rather than a cause of shock in the depressed state of the circulation vasoconstriction protects the vital centres and is therefore a defensive reaction.

The functions of the adrenal cortex have been questioned in another way. The later phases of Addison's disease severe shock and bilateral adrenalectomy all produce a similar condition in the blood there being an increase in the non protein nitrogen and a decrease in sodium and chlorides. Moreover Coller has pointed out that shock is reduced by proper maintenance of the balance between fluid blood chlorides and the sodium potassium ratio. The probable explanation however is that secondary shock calls urgently for cortical hormone and early cases may derive benefit from injections of cortisone.

### CLINICAL PICTURE

The patient lies very still in an apathetic condition. If conscious his mind is clear but listless but as shock deepens unconsciousness and delirium make their appearance. The cheeks and eyes are sunken the nose pinched and the brow creased. The skin is cold and clammy and presents a marked pallor which later merges into an ashen hue. Cyanosis is present and the finger tips nose ears and lips assume a livid tint. The tongue is dry and furred, and great thirst is complained of.

Blood pressure and pulse rate are the most important signs. The former falls steadily as the condition progresses at first being about 100 and then dropping to 50 or lower. Its return to 100 is the surest criterion of the success of resuscitation methods. Pulse rate is more variable as it may be normal or even slow but in general it rises as the pressure falls.

The heart sounds are faint and a *tac tac* or gallop rhythm may be present. The apex beat is neither to be seen nor felt and all peripheral veins are empty and collapsed so that it may be quite impossible to introduce a needle for transfusion. Respiration varies little in the early stages but later deep breathing is interspersed with short rapid respirations. Cheyne-Stokes breathing may be seen and the end is ushered in with irregular gasping movements assisted by forced use of the accessory muscles of respiration. The output of urine is diminished but its specific gravity is not markedly raised. Thirst and vomiting are constant symptoms and incontinence of both sphincters occurs before death.

### TREATMENT

**A. Prevention.**—1. IN SURGICAL OPERATIONS.—Fear and anxiety must be allayed and the patient convincingly assured of a successful outcome. All unnecessarily rigorous preparation should be avoided and a peaceful night's sleep obtained with the aid of a sedative.

Many patients by reason of their disease are suffering from malnutrition *e.g.* in pyloric obstruction or from dehydration. Maintenance of the body's water balance requires about six pints of fluid in twenty-four hours and this amount will need to be increased if vomiting and diarrhoea occur. The electrolyte balance is of equal importance; an upset in the normal amounts and ratios of potassium, sodium and the chlorides must be estimated and corrected by appropriate additions to the intravenous transfusion fluid. Many patients come to operation suffering from secondary anaemia as a result of either haemorrhage or disease; they will require a blood transfusion before operation. In grave emergency when haemorrhage is threatening life (as in repeated haematemesis from a gastric ulcer) we may be forced

to operate when the haemoglobin is as low as 35 per cent, but when possible surgical intervention should be delayed until the reading has reached 70 per cent.

During operation rough handling must be avoided. Of the many great lessons taught by Moynihan the paramount importance of gentleness was the greatest. Exposure of internal structures and haemorrhage are reduced to a minimum and clean cutting always takes the place of tearing. As small a surface area as convenient is displayed and warmth is carefully conserved during operation as well as during transit to and from the theatre. When facilities exist a patient should be moved direct from the table to a

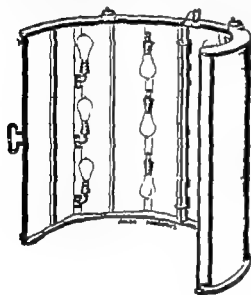

FIG. 57

A large radiant-heat cradle (*Allen & H. Abney*)

warmed bed which is then removed to ward or room. Heat is most conveniently provided by radiant-heat cradles (Fig. 57).

**2 IN INJURED PATIENTS**—In peace an injured person usually reaches hospital so quickly that shock may be successfully prevented. In the bombing of cities casualties also were frequently brought with commendable speed. But generally speaking battle casualties were delayed in transit to surgically equipped hospitals and first-aid measures assumed great importance. Again gentle handling in first dressing and in transport is essential. Haemorrhage is controlled by firm bandaging or tourniquet and the injured part is immobilised. Morphine (gr  $\frac{1}{4}$ ) should be given to allay pain and the time of its administration must be noted on the casualty card. Hot drinks may be given provided no abdominal wound is present.

**B Active Treatment.**—We have shown that unless the vicious circle of shock is broken death must ensue and the earlier this is done the better. We shall describe the measures to be adopted when battle casualties are arriving in considerable numbers but the general

principles apply equally to single patients in times of peace. It may be said that a detailed description of the method of receiving a large number of casualties should no longer be required. We would remind such critics that there remain accidents in the air on railways in mines in large industrial concerns and on the roads which may provide such a sudden influx of seriously injured patients that an unprepared and inexperienced hospital casualty organisation may break under the strain with serious results for gravely injured people. The following description therefore has been allowed to stand exactly as it was written during the aerial attack upon London.

1 THE RECEPTION UNIT—A ground plan of the unit at St Mary's Hospital which functioned without a lurch throughout the bombing

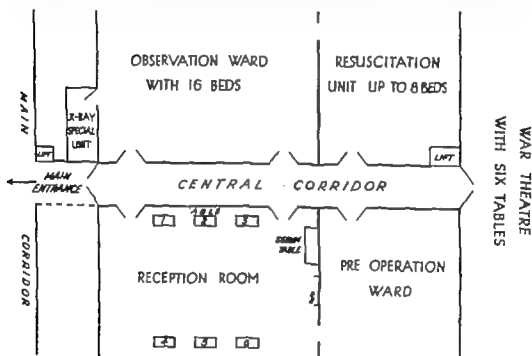

FIG. 58

Ground floor plan of war surgical unit at St Mary's Hospital.

of London is given here (Fig. 58). Casualties are received in the reception room which has six tables, each with a pair of trestles to receive a stretcher. Slung on each pair is an inverted Reestor heat cage (Fig. 59) and at each table sits a reception clerk (in our case one of our almoner staff). A senior medical officer is in control and every patient is carefully examined and the nature and extent of his or her injuries are assessed. Full particulars are entered upon the casualty card, which is also stamped with a coloured star<sup>1</sup> indicating the patient's destination, for it is at this early stage that this vital decision must be taken. Although rest a minimum of handling and preservation of body heat are desirable patients must be thoroughly

<sup>1</sup> Coloured arrows prominently displayed in the corridors guide stretcher bearers to their proper destination.

examined lest a grave internal injury be altogether overlooked. The patient is then sent to either (1) the resuscitation unit (2) the pre-operation room (3) the main surgical wards (4) an observation ward or (5) to the casualty department for minor dressings. It is of great advantage if the whole unit together with the theatre is contained in one compact entity on the same floor as in our plan. If this is

FIG. 50

The Restor electrically heated resuscitation cage. (*Surgery of Modern Warfare*)

there to save lives not fuel) Each bed is made up with a large radiant heat cradle in position and every piece of apparatus ready in its appointed place. The whole unit is ready for action the moment the light switch is turned on at the door. Finally let us remember what the objects of this unit are in the treatment of gravely shocked patients. It is to revive them and restore their circulatory system as soon as possible to such a condition as permits surgical treatment with reasonable prospects of success. The following general principles govern the working of this unit.

**Absolute Rest**—In spite of the intense activity which will prevail absolute quiet is maintained and if bombing and gunfire are still in progress patients ears are plugged with cotton wool. All go about their duties with that speed efficiency and silence which intensive training alone can guarantee. Active treatment must be arranged with as little disturbance of the patient as possible.

**Heat must be Provided**—The room is warm all draughts being eliminated and the bed is warmed. If the patient's general condition permits all clothing is removed and warm, dry night attire substituted. Warmth in bed is provided by radiant heat but if this is not available hot water bottles or a brick wrapped in a blanket will suffice. Care must be taken to avoid overheating for as MacMichael has pointed out this may result in loss of fluid by sweating as well as an anoxæmia of the vital centres due to peripheral vasodilatation.

**Sedatives** are usually needed for restlessness or pain. Morphia in repeated small doses is of great value a full dose should never be given as it further depresses the vital centres. Moreover its routine

impossible then the resuscitation unit must be adjacent to the theatre.

**2 RESUSCITATION UNIT**—The efficacy of this life-saving organisation depends upon team work, the training of which calls for as much intensive practice as does that of first line assault troops. The ideal type of man to be in charge is an experienced medical registrar. Junior medical officers, nurses and students are under his command and each knows exactly what his or her duties are. The room must always be ready for instant use at any time of day or night and its temperature is maintained despite any considerations of fuel economy (the unit is

Each bed is made up with a large radiant heat cradle in position and every piece of apparatus ready in its appointed place. The whole unit is ready for action the moment the light switch is turned on at the door. Finally let us remember what the objects of this unit are in the treatment of gravely shocked patients. It is to revive them and restore their circulatory system as soon as possible to such a condition as permits surgical treatment with reasonable prospects of success. The following general principles govern the working of this unit.

**Absolute Rest**—In spite of the intense activity which will prevail absolute quiet is maintained and if bombing and gunfire are still in progress patients ears are plugged with cotton wool. All go about their duties with that speed efficiency and silence which intensive training alone can guarantee. Active treatment must be arranged with as little disturbance of the patient as possible.

**Heat must be Provided**—The room is warm all draughts being eliminated and the bed is warmed. If the patient's general condition permits all clothing is removed and warm, dry night attire substituted. Warmth in bed is provided by radiant heat but if this is not available hot water bottles or a brick wrapped in a blanket will suffice. Care must be taken to avoid overheating for as MacMichael has pointed out this may result in loss of fluid by sweating as well as an anoxæmia of the vital centres due to peripheral vasodilatation.

**Sedatives** are usually needed for restlessness or pain. Morphia in repeated small doses is of great value a full dose should never be given as it further depresses the vital centres. Moreover its routine

use in the absence of real indications is to be deprecated. In head injuries bromides chloral and paraldehyde are given per rectum and luminal sodium intramuscularly. Coramine is an excellent stimulant and can be given repeatedly on numerous occasions. Verital an isomer of ephedrine is most useful in raising blood pressure. Extracts of adrenal cortex e.g. cortin and oucortone have been used but their value has not yet been determined.

Oxygen is of the greatest importance. It is best administered by means of the B.L.B. mask (Fig 60). Indications for transfusion with blood and plasma and infusions of glucose saline are given earlier in this chapter (p 155). Repeated blood pressure readings are taken the arm air bag being left in position throughout. If the patient is able to drink and vomiting is not persistent hot drinks should be given liberally.

## 3 PRE OPERATIVE WARDS—

When casualties are being received in considerable numbers one of the most important duties of the surgical controller is to label patients in numerical order so that they are taken to the theatre at the proper time without further reference to him. He should not begin to operate until this very essential task is finished. From time to time he will visit the resuscitation unit to see which patients have revived sufficiently for operation. Judging by the number and nature of the cases he will give his orders for the number of tables to be manned and for their staffs to be ready for action. Not until he is satisfied that all these essential preliminaries are in train will he take a table. By reason of his experience and skill he will work faster than his juniors and will quickly make up the time spent in organising the night's work.

In the pre-operative ward patients will be prepared as thoroughly as in less arduous times. It is extremely rare that any casualty needs to be operated upon so urgently that he cannot be undressed and washed. The practice of taking men and women to the theatre still clothed and impregnated with the dust and rubble of shattered houses cannot be too strongly deprecated. Those requiring operation but whose injuries do not demand immediate surgical intervention should be sent to the general surgical wards and only that number which can be dealt with in the first two hours retained in the pre-operative ward. This special ward is designed for those who need urgent surgical attention e.g. abdominal lesions limbs with tourniquets in position etc. The remainder can be prepared more leisurely in less hectic surroundings.

FIG 60  
Administration of oxygen with a B.L.B. mask. (Surgery of Modern Warfare.)



### FAT EMBOLISM

This complication of injury has been regarded as a very rare phenomenon more often associated with fractures than any other type of trauma. Globules of fat enter the blood stream and are usually trapped in the pulmonary capillaries. Occasionally these droplets occur in such profusion that a state resembling pulmonary embolism results and death may occur.

During the period of intensive bombing of this country attempts were made to establish fat embolism as a frequent cause of shock and as of very common occurrence in battle casualties. This view has not gained acceptance and fat embolism remains an interesting but rare pathological condition.

A. E. PORRITT  
R. M. HANDFIELD-JONES.

## CHAPTER IX

### ULCERATION AND GANGRENE

#### ULCERATION

**U**LCERATION is the molecular or cellular death of superficial tissues leading to loss of substance and is due to the action of a traumatic infective or neoplastic agency. An ulcer therefore means the loss of epithelial and the exposure of subepithelial tissues in an area of skin or mucous membrane. The varieties and appearances of ulcers are so numerous and the ulceration is so often merely symptomatic that a complete classification is not feasible here. It is most convenient for the student of general surgery to classify them by their causation.

#### 1 SIMPLE NON-SPECIFIC INFECTIONS (Staphylococcal and Streptococcal)

- (a) Vascular defect *e.g.* varicose ulcer gravitational ulcer
- (b) Trauma or Pressure *e.g.* too tight splinting or plaster bandaging over gouty tophi or retained foreign bodies
- (c) Thermo-Electro-Chemical
- (d) Neuropathic *e.g.* bed-sores perforating and trophic ulcers

#### 2 SPECIFIC INFECTIONS

- (a) Tuberculous—varying types in the skin and all mucous membranes
- (b) Syphilitic—varying types in all stages
- (c) Dugrey's soft sore anthrax actinomycosis and diphtheria.
- (d) Various intestinal infections typhoid dysentery cholera and stercoanal ulceration

#### 3 NEOPLASTIC *i.e.* carcinoma sarcoma and rodent ulcer

These conditions may be termed the *exciting causes* the occurrence and behaviour of an ulcer however will depend largely on certain *predisposing causes*. General debility and wasting from other serious diseases such as diabetes chronic nephritis heart disease or septicæmia not only predispose to ulcer formation but also retard its healing.

The Clinical Appearances should be carefully studied in order that diagnosis may be facilitated.

1 POSITION SHAPE, SIZE AND NUMBER.—The anatomical site is of some importance *e.g.* a varicose ulcer so frequently affects the lower half of the leg while syphilis affects the upper half. Similarly the shape may give an indication of the causative organism. Multiple

ulcers scattered over the body suggest a generalised constitutional disease e.g. syphilis or tubercle while multiple lesions in a small area suggest seeding out or spread by some pyogenic or parasitic factor

2 **METHOD AND RATE OF PROGRESS**—Steadily maintained extension points strongly to new growth rapid onset and quick healing suggest simple non-specific ulceration simultaneous healing and extension is characteristic of some specific lesions and extreme chronicity points to a definite reason for the absence of healing

3 **THE FLOOR** is usually sunken beneath the healthy surface It is raised in fungating growths and in healing ulcers when the granulations are exuberant The type of tissue covering the floor must be noted e.g. red vascular and acute granulation tissue the pale flabby and anæmic granulations of tuberculosis the fibrous avascular floor of syphilitic ulcers and the necrotic debris of the new growth

4 **THE EDGES** reveal much Sharply defined red and vascular edges denote extension rounded smooth grey ones point to chronicity raised everted and necrotic they are diagnostic of a squamous-celled carcinoma the clean cut punched out edge is syphilitic and the thin blue undermined one suggests tuberculosis or other chronic inflammation.

5 **THE SIDES** are of course continuous with the floor but their disposition is important Some ulcers have slowly shelving walls which pass gradually into the floor others have sharply sloping walls which meet at an angle without any real floor Such a "fissured" ulcer is seen in tuberculous disease of the tongue

6 **THE BASE** is that zone of tissue immediately surrounding and underlying the ulcer The presence or absence of induration is of importance

7 **THE DISCHARGE**.—Free pus indicates an active extending ulcer mixed pus and serum in moderate amounts are to be expected during healing Scanty sero- or muco-pus is seen in tuberculosis Healthy granulations bleed readily but the granulations of tuberculosis and syphilis do not Certain diseases produce specific cells or constituents in the discharge which are diagnostic e.g. the golden yellow granules in actinomycosis

8 **RELATIONSHIP TO SURROUNDING STRUCTURES**—Fixation of an ulcer to underlying tissues means either a chronic inflammation of long standing or malignancy

9 **THE LYMPH DRAINAGE ZONE** may be affected in many cases of ulceration The clinical appearance of the enlarged glands may be of diagnostic value

### **SIMPLE NON-SPECIFIC ULCERATION**

The Pathology of this condition is divided into three stages.

A **STAGE OF ACTIVE EXTENSION**—The Spreading Ulcer—The conditions present are exactly similar to those in the wall of an abscess cavity The surface is covered with dirty greyish disintegrating tissue and no granulation tissue is present the edges are well-defined and acutely inflamed the base is thickened and oedematous and pus is being discharged

**B STAGE OF PREPARATION FOR HEALING—The Transitional Ulcer —** The active extension has been arrested and the surface is becoming clean by the shedding of necrotic tissue. No granulation tissue has yet appeared but the surface is now rosy in colour instead of fiery red, and has a glazed appearance as if a thin glistening film had formed over it. The thickening and oedema of the base have disappeared. The rosy film gives place to numerous little red specks which increase in size till they coalesce and finally the whole area is covered with granulation tissue. In acute cases this stage lasts so short a time that it is hardly recognised. Its imperfect development and its persistence constitute a 'chronic ulcer'.

**C STAGE OF REPAIR—The Healing Ulcer—**The condition now present should no longer be called an ulcer for it is simply a healthy granulating wound. Its surface is covered with granulations the edge is actively proliferating and sending in a layer of epithelial cells to cover the surface and the zone immediately beneath the granulations is changed into scar tissue. Healing is complete.

**Clinical Features—1 THE ACUTE ULCER.**—Almost every ulcer has an acute phase at its inception, but the term is applied to those which are characterised by rapid progress and a marked tendency to heal. They often follow slight trauma and are not infrequently multiple. Examples are acute dyspeptic ulcers of the mouth and acute peptic ulcers of the stomach and duodenum. In the mouth and on the skin they are painful and tender but pass rapidly through the three stages to complete recovery within a few days.

**Treatment** consists in removal of the cause and rest to the part, which should be placed in the position most suitable to overcome venous obstruction. Boracic fomentations or linseed poultices will clean up the surface in the first twenty four hours and eusol dressings will help sloughs to separate. After twenty four to thirty-six hours mild antiseptic dressings e.g. perchloride of mercury lotion (1/1000) flavine or acriflavine in paraffin (1/2000) give excellent results. As soon as healing has started flavine or lotio rubra dressings can be combined to advantage with infra red or short-wave therapy once a day.

Under such treatment healing is usually complete within a few days but very occasionally a rapid extension of the ulceration occurs involving and destroying a considerable extent and depth of tissue. This constitutes the condition of *phagedena* now rarely seen and then in connection with venereal infections of the external genitals when the penis may be completely destroyed. Repair is followed by extensive scarring and deformity.

**2 THE CHRONIC ULCER—Causes of Chronicity —**If an ulcer fails to heal, some good cause must be present and should be sought for before treatment is undertaken. These causes are (a) defective circulation in old people leading to venous stasis and congestion especially in the legs (b) venous obstruction, e.g. varicose veins femoral thrombosis etc. (c) lack of proper treatment especially rest e.g. a fissure-in-ano which cannot be put at rest until the external sphincter is anaesthetised, divided or stretched (d) fixation to underlying tissues (bone fascia or muscle) which prevents the efficient development of

healthy granulations and the drawing together of the edges and floor (e) constitutional diseases *e.g.* diabetes anaemia nephritis (f) persistence of the original exciting cause (g) pressure of oedema on the surrounding vessels which leads to a rapid extension of the ulcer (h) artefact *i.e.* the deliberate prevention of healing by the patient, usually if of unsound mind or for the purpose of defrauding employers or insurance companies and eliciting sympathy

### CERTAIN VARIETIES OF CHRONIC ULCER

**Varicose Ulcer** is very common among elderly women of the poorer classes who have suffered from varicose veins for many years, as a result of which the skin is pigmented and thickened from a chronic infective dermatitis (the so-called varicose eczema Fig. 61). The actual ulceration is brought on by dirt rubbing of clothes and neglect. The surface is rough irregular and glistening dirty yellow in colour and a few patches of coarse granulations are present. The edges are firm and well defined, the discharge is seropurulent and profuse and the base is densely indurated and adherent to underlying tissues. If the surface of the tibia is in the base an area of periostitis forms beneath the ulcer and later a diffuse osteoperiostitis may follow. The ulcer is usually seen in the lower half of the leg and on the antero-internal and antero-external aspects. It may spread gradually round the circumference of the leg and by obstructing lymphatics and veins give rise to a condition of pseudo-elephantiasis.



FIG. 61

Varicose ulcers of left leg. scars of healed ulcers on right.

Other so-called varicose ulcers are the result of thrombosis of deep veins which results in swelling of the leg and an opening up of the superficial veins. Yet another type of ulcer of the lower limb is the gravitational ulcer in which no venous obstruction is evident.

**Ecsematous Ulcers** are superficial and have a copious discharge which leads to a spread of the eczema.

**Irritable Ulcers** are seen near the ankle only. They are small have no connection with varicose veins and are exquisitely tender owing to the exposure of living nerve endings.

**Pressure Ulcers** are commonly caused by the careless application of splints and plaster bandages over prominent bony points such as the heel the malleoli of the ankle and the lower end of the radius and ulna. The skin over a rapidly growing innocent growth over the bone in a conical stump and over a gouty tophus may ulcerate. Bed-sores may be purely pressure in type but are usually associated with nerve lesions.

## ULCERATION AND GANGRENE

171

**Neurotrophic Ulcers** are indolent and most difficult to treat. They occur in lesions of the peripheral nerves and of the central nervous system e.g. tabes dorsalis, transverse myelitis, anterior poliomyelitis and syringomyelia. The ulceration is due to pressure on the desensitised and devitalised skin and therefore occurs over the bony points of the sacrum, pelvis and lower extremity. The most serious example of this condition is the bed-sore over the posterior surface of the sacrum and coccyx. The skin gives way and the ulceration progresses till the bone is laid bare and an infective spinal meningitis ends the scene.

**Thermo-electro-chemical Ulcers** are not common as these agents cause burns or gangrene rather than local ulcers. In general they tend to be indolent in spite of a fresh healthy appearance. Diathermy burns in particular take a long time to heal.

**Meleney's Undermining Ulcer** is a rare condition occurring in any wound or in an area of lymphatic glands. It is due to an anaerobic hemolytic streptococcus which assumes an aerobic habit on culture within forty-eight hours.

The characteristics of this type of ulcer are these. After an initial stage of local infection extension occurs slowly but persistently below the skin, which at first shows little gross alteration. Later daughts, ulcers and peripheral anuses make their appearance and infection travels along vessels, nerves and fascial planes. The base is covered with greyish and gelatinous anæmic and shaggy granulations. Clinically there is mild pyrexia and moderate pain.

Treatment consists first in a thorough exposure of all ramifications, pockets and anuses and second in syringing a suspension of zinc peroxide cream into every part of the wound which is then lightly packed with gauze soaked in this chemical product (p. 34).

**TREATMENT**—1. *Prophylactic treatment* If taken in hand properly will prevent almost all chronic ulcers. Pressure ulcers should be avoided by care in the application of splints and plaster bandages by the protection of prominent areas and by careful nursing. Special attention is needed in all very seriously ill patients to preserve the skin over the bony points in the back. The appearance of a bed-sore in a paralysed patient cannot always be avoided but it is rightly regarded in most cases as a serious reflection on the skill of both doctors and nurses. First the skin must be kept clean by washing with soap and water three times a day after which it is carefully dried secondly three minutes are spent in gentle rubbing of the whole area with a stimulating lotion or a mild antiseptic ointment. Thirdly hardening of the skin is developed by the application of spirit lotion or eau-de-Cologne. If there is incontinence of feces or urine the routine must be gone through every time soiling occurs. The patient should lie on a water or air bed no oresses or sores should be allowed in the sheets and crumbs or other foreign bodies in the bed avoided. 2. *Removal of the Cause* may apply equally to prevention and treatment. Jagged teeth, foreign bodies and all sources of infection are to be removed and all predisposing causes treated e.g. varicose veins should be ligated in the neighbourhood of varicose ulcers.

**3 Treatment of the Ulcer itself.** Many ulcers are due to causes which demand specific treatment for example syphilitic ulcers. The treatment of an acute ulcer has been described and is a very simple matter whereas the chronic ulcer may be indolent and very unsatisfactory to treat. The cause of the chronicity should be investigated, and every effort made to remove it.

**Local Applications.**—The ulcer should first be cleaned up all sloughs and debris being removed or encouraged to separate by hot boracic fomentations for forty-eight hours followed by eusol dressings for the next few days. When the wound is clean applications to stimulate the granulation tissue into activity are required. Lotio rubra is applied on several thicknesses of gauze which are kept moist by frequent renewal. scarlet red ointment is a powerful stimulant but it must not be allowed to spread over the skin and is therefore applied on a piece of lint accurately cut to fit into the ulcer the surrounding skin being protected by a mild antiseptic ointment generously applied. Pepper's ointment is another valuable preparation especially so in bed sores. Infra red radiation and short-wave therapy produce healing in apparently hopelessly incurable ulcers even when neuropathic, and are the most powerful therapeutic agents available. They should be given twice daily under skilled supervision. Immobilisation of the affected part and rest in bed will accelerate healing but it is not always possible to keep patients off their feet. Dickson Wright has shown that varicose ulcers can be induced to heal by firm strapping of the foot ankle and leg with elastoplast. This is easier to apply and is sometimes more satisfactory than the old Unna's paste stocking.

Recently the treatment of wounds and acute inflammations by chemotherapy and immobilisation has been directed to more chronic lesions. Indolent ulcers resisting less radical treatment should be insufflated with penicillin or sulphanilamide powder and completely immobilised in plaster of Paris. It can be said in general that the more chronic an infection the less will be the response to chemotherapy.

**Operative Measures.**—Under certain conditions local excision and suture may be the ideal treatment. If an ulcer is easily accessible and has not responded to treatment and if no condition is present to delay healing in the scar excision should be considered. Amputation may become advisable because of the large extent of the ulcer its resistance to treatment its persistent recurrences the presence of pseudo-elephantiasis or the onset of carcinoma. Skin grafting will hasten healing out short a tedious convalescence and prevent subsequent deformity provided that the conditions are suitable. In chronic ulceration the conditions are rarely suitable for the causes of the chronicity are just those which militate against the success of grafting. It will therefore be reserved for those patients in whom the chronicity has been overcome and the surface is in a healthy healing state.

**Skin Grafting** is the process of transplantation of the whole or part of the thickness of the skin from a healthy area to a granulating surface in order to bring about more rapid epithelialisation of the latter and to obtain a more pliable scar which will not contract and produce deformities. The area to be grafted must be clean and healthy

and the infection under control. This is estimated by the number of organisms counted in loops of discharge taken from the surface. The wound should be dressed with normal saline for at least seventy-two hours before grafting. There are four methods of grafting —

1. *Reverdin's Method* is the oldest, and has returned somewhat in favour of recent years. An area of skin is lifted up with the point of

FIG. 62

- A. Large, thick skin graft cut from outer side of child's thigh with simple knife-and-board technique.  
 B. Removing the graft. Its opacity indicates its thick character.  
 C. Thin skin graft cut from inside of right arm, using simple knife-and-board technique.  
 D. Dividing the graft. Note the thinness of the graft.

(*Surgey of Modern Warfare*)

a needle, a pair of fine-pointed forceps, or by a hair and a small is of superficial skin snipped with sharp-pointed scissors. Numerous incisions are cut and planted out on the granulating bed. To-day this method is generally known as punch grafting, which is restricted to surfaces still obviously infected. Its aesthetic result—both at recipient and donor sites—is much inferior to the Thiersch method.

2. *Thiersch's Method* is of great value and is in most common use. Strips of cuticle 3 in. by 2 in. are cut with a razor from the skin of the thigh so as to include the tips of the papillae of the true skin (Fig. 63)



These are laid on the surface to be grafted in such a way that each overlaps its neighbour and the peripheral grafts overlap the skin edge. Care must be taken to prevent the rolling in of the edges and to express every bubble of air from beneath the grafts which are dusted with penicillin powder and maintained in position with a wide meshed gauze impregnated with medicated vaseline (e.g. tulle gras) and are left undisturbed for ten days.

It is important that the graft be pressed evenly and firmly against its bed. When the walls of a cavity are to be covered the graft must be held in place by casts made of paraffin impregnated gauze or dental stent.

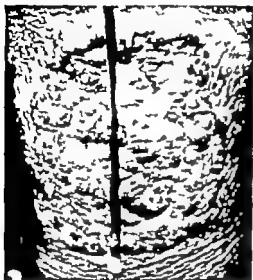

FIG. 63

Marjolin's ulcer. A squamous-celled carcinoma which has arisen on an old chronic varicose ulcer.

3 *Wolfe's Graft* comprises the whole thickness of the skin from which all subcutaneous fat must have been removed. It is sutured to the freshly trimmed skin edge but its vitality cannot be relied upon and many fail to take.

4 *Pedicle Grafting* is of two types. The fixed base pedicle graft is exemplified by the raising of a flap of skin from the abdominal wall with its base undisturbed. Its free edges are sutured to the margins of the raw area to be grafted on the hand or arm, which is held in position by a plaster bandage. The base is divided ten days later by which time the graft has obtained a

blood supply from its new bed. The tubular or movable pedicle graft is produced by a many-stage operation the first of which aims at raising a strip of skin from the deep fascia and suturing its parallel edges together to form a tube of skin containing subcutaneous fat and being attached to normal skin at each end. At the end of a fortnight this pedicle contains a central artery which permits of a flap of skin being raised at one end of the tube and being swung into position some distance away to repair defects of considerable size.

THE COMPLICATIONS arising in and from chronic ulceration have been dealt with except the change to a malignant growth. Marjolin's ulcer (Fig. 63) is the name given to a squamous-celled carcinoma arising in the edge of a chronic ulcer or in a cicatrix. An increase in the induration at any one point in the edge of an ulcer combined with eversion should raise the suspicion of malignancy.

Specific types of ulceration are described in the regional sections of this book.

## GANGRENE

Death of soft tissue in the human body is called sloughing and the dead area a 'slough'. Sloughing of visible pieces of one is termed 'necrosis' and the dead bone is a sequestrum. Gangrene implies the death *en masse* of a functioning unit of the body such as a toe a finger a foot a hand a coil of intestine or a testis.

### THE SIGNS OF GANGRENE

There are (1) loss of pulsation in the arteries of the part (2) failure of the colour to return to the skin after pressure (3) loss of heat the part being dead cold (4) loss of sensation as soon as the nerves are dead (5) loss of function the limb being motionless or the bowel showing no peristalsis and (6) changes in colour depending on the conditions present varying from deep violet mottling to dead white. Before the parts are actually dead there is intense pain in the dying nerves and after gangrene has occurred pain may be referred to the dead part.

### TYPES OF GANGRENE

In Threatened Gangrene the above signs are present in a mild degree and urgent treatment is called for to prevent tissue death occurring.

Dry Gangrene develops in the absence of infection when the final cutting-off of the blood supply has been preceded by a gradually increasing arterial obstruction as the result of which the veins and lymphatics have become adapted to remove the tissue fluids from the limb without the assistance of the normal *vis a tergo*. The affected part becomes shrivelled hard wrinkled and dry the disintegrating blood pigments turn it black and the skin assumes a waxy transparency. The dead tissues are separated from the living by an ulcerating line of demarcation which is produced by active granulation tissue advancing into the dead tissue from the living margins at the expense of which the separation is mainly achieved. Each layer of tissue in a limb is not necessarily separated at the same level, the bone in particular surviving to a more distal point so that the stump after natural separation is likely to be a conical one with the bone protruding beyond the skin. If an extension of the gangrene should occur it is due to a repetition of the original cause at a higher level in the vessels and the area affected will increase not by local spread but by graduated leaps. It is always associated with severe pain produced by the dying nerves.

Moist Gangrene results from the sudden cessation of the arterial blood supply to a part which remains full of blood either because the main veins are also obstructed or because the flow in them cannot be maintained in the absence of the normal *vis a tergo*. Two types of moist gangrene are seen.

A. ASEPTIC MOIST GANGRENE occurs in the absence of infection when the arterial supply is abruptly cut off without any previous gradual obstruction, and when the death and disintegration of a large

*R* Toxic—

Diabetic

Ergot poisoning (see A6)

*F* Neuropathic

## VASCULAR GANGRENE

**Senile Gangrene** is the commonest form of gangrene in civil practice occurring in both sexes after the age of 55 years. It usually affects the toes and feet but is also met with in the hand, nose and ear. The predisposing causes are (1) degeneration of the smaller arteries with or without atheroma in the larger trunks (2) weak heart action and low blood pressure and (3) lowering of the



FIG. 64

Senile dry gangrene of the foot.

local nutrition and general resistance by anæmia nephritis diabetes and other diseases. The blood supply has therefore been slowly but progressively diminished and gangrene when it supervenes is of the dry type. The determining factors are those which result in thrombosis either in the peripheral arteries or in the main trunks. Thrombosis of the large vessels may be due to slight injury or to the deposit of clot on a diseased vascular endothelial lining. Cutting a corn, the rubbing of a toe by a new boot knocking the foot against a chair or table or exposure to cold may be sufficient to precipitate a block of the smaller arteries. The extent of the gangrene obviously depends on the level to which the arterial obstruction extends (Fig. 64).

**Symptoms**—The patient will have complained of painful cramps in the calf after walking short distances of numbness and pins and needles and a sensation of coldness in the legs. The gangrene starts as an area of redness and inflammation which later becomes dry and shrivelled. The dying tissues are always the seat of severe pain.

## ULCERATION AND GANGRENE

170

but in the early stages the general condition is good whereas later exhaustion from the continual pain lack of sleep and toxic absorption lead to fever restlessness wasting and delirium. Finally cardiac renal or pulmonary complications usher in the end. Finally

**Treatment**—Threatened gangrene is treated on general principles. It is essential that the degree of arterial spasm be assessed by either paravertebral block or spinal anaesthesia. If considerable spasm exists then such improvement that the threat of gangrene is removed. An arteriogram should also be performed since many cases of this type are due to a purely localised narrowing of the artery and this can be excised and replaced by an arterial graft. When gangrene is present treatment depends upon the extent of the gangrene. If it is limited to a toe or toes it is probably better to treat it conservatively and allow the dead part to separate spontaneously. Admittedly this takes many weeks and should pain be severe local removal is being practised. The only other alternative is an above knee amputation and in addition there is always the possibility that a similar disaster may occur in the other leg for which reason surgical opinion to-day is veering towards conservatism whenever possible (Fig. 65).



FIG. 65  
Bilateral above knee amputation. Every possible effort should be made to avoid this unhappy event

If however the line of demarcation is as far up as the mid foot or ankle an amputation above the knee is probably inevitable. It is due to endarteritis obliterans produced by syphilis typhoid or other toxic states. The femoral artery is thrombosed and the clot may spread to the aorta in which case gangrene of both legs results.

**Gangrene due to Pressure**.—Large arterial trunks may be pressed upon by tumours e.g. growths or sacculated aneurysms the subclavian artery may be compressed by a cervical rib and gangrene of the finger tips may follow. This type of gangrene is always due to too tight bandaging or splinting. The removal of the cause and its treatment is directed to the removal of the cause. Gangrene due to Thrombosis and Thrombo-angitis Obliterans will be described under those headings on pp 281 and 292. Thrombosis is the final determining factor in all cases of gangrene due to arterial disease in either the smaller or the larger vessels. In thrombo-angitis clotting takes place in both artery and vein but the gangrene is usually dry.

**Embolie Gangrene** is described on p 294. It will occur only in those patients who are debilitated from previous illness or who are already suffering from arterial disease because in healthy people the lodgment of an embolus is exactly analogous to ligature of a vessel and the rapid establishment of the collateral circulation maintains the blood supply of the limb. Gangrene of this type (Fig 60) is moist and septic and a foul-smelling mass results. In the early stages (i.e. up to twelve hours) before the onset of actual gangrene an attempt



FIG. 60

Bilateral gangrene due to embolism in a man of 55 years. The gangrene has reached two-thirds of the way up each leg.

should be made to save the limb by the removal of the clot from the vessel an operation known as embolectomy which has had some encouraging results. After a few hours tissue death will have occurred and an amputation will be required.

**Vasomotor Gangrene.**—**RAYNAUD'S DISEASE** affects neurotic women between the ages of 20 and 40 years and is due to an intermittent spasm of the smaller arterioles. The fingers and toes are most commonly involved and the disease is usually bilateral and often symmetrical. There are three stages viz (1) Local syncope of the fingers or toes which are white numb and cold (2) local asphyxia, the parts being congested and (3) local gangrene of the dry type. The disease may exist for months or years without progressing to the stage of gangrene. Treatment consists in a cervical or lumbar ganglionectomy or local amputation once gangrene has become established.

**ERGOTISM** is unknown in this country at the present time. It produces a dry form of gangrene.

**CARBOLIC ACID** applied externally as a compress used to be a common cause of gangrene of the fingers and for this reason it has been entirely given up as a dressing. Gangrene due to this agent should never be seen now.

# INFECTIVE GANGRENE

Gangrene due to Progenic Infections occurs in boils carbuncles cancrum oris noma vulvæ phagedona and a special type known as spreading gangrene. Boils and carbuncles are described on p 240

CANCERUM ORIS is an acute infective gangrenous stomatitis which affects both children and adults living in insanitary conditions and is fortunately but rarely seen. Such patients are always weakly and ailing and often recovering from one of the infectious fevers especially measles. The infection which is usually a mixture of staphylococcus streptococcus and the spirillum of Vincent's angina gains entrance through a breach in the mucous membrane of the cheek or lip. The mouth is already in a foul state with carious teeth and infected gums and so virulent is the infection and so poor is the resistance of the patient that the gangrene spreads with alarming rapidity (Fig 67) involves the whole thickness of the cheek and exposes the alveolar margin. There is a foul discharge much of which is swallowed and the smell is both nauseous and penetrating. The progress of the infection is marked by rigors and a high temperature and a prognosis is extremely grave.



FIG 67  
Cancerum oris from the notorious German concentration camp, Lidtzen

Treatment is prophylactic that is in attention to the general health and to dental caries. The steady improvement in conditions of living and the admirable work of the infant welfare organisations has practically eliminated this terrible disease. In the early stages energetic treatment with penicillin and sulphadiazine and short-wave therapy may succeed in localising the infection. Later all infected tissue must be excised and the resulting deformities made good by skin grafting or plastic reconstruction.

NOMA VULVÆ is a similar condition affecting the external genitals of young children and in spite of its name can occur in boys. It has also become practically non-existent but in recent years there have been some examples in fever hospitals among children gravely ill with measles.

**PHAGEDENIA** or hospital gangrene was only too common in the pre-antiseptic era. It rarely occurs in this country to-day and the term is used chiefly in connection with the destructive ulceration of the penis which occasionally complicates venereal infection.

**SPREADING GANGRENE** was once synonymous with hospital gangrene but the latter having become extinct it is now used to describe a special type of lesion. It is a complication of wounds of the trunk usually those established for drainage of deep-seated abscesses. In the author's personal experience it has been met with only in empyema wounds and in every case those accompanied by a pleuro-bronchial fistula.

It is described by Frank Melenoy as being caused by a symbiosis of an anaerobic non haemolytic streptococcus with a haemolytic *Staphylococcus aureus*. He has named the process *synergistic gangrene*. At the edge of a previously healthy wound a thin bright red line suddenly appears and the skin margin becomes everted and raised. This zone never more than  $\frac{1}{4}$  in broad has a surround of pale pink hyperemia into which it rapidly and persistently advances. As it progresses the tissues left behind become grey white greatly thickened and indurated. These changes affect the whole depth of both skin and subcutaneous tissues but never go deeper than this. In the absence of treatment the gangrene spreads irresistibly.

Treatment must be immediate and drastic. No matter how extensive it may be the whole area must be excised with a  $\frac{1}{4}$  in. of normal skin. The wound edge is then undercut for another  $\frac{1}{4}$  in. and the recess thus formed and the whole surface is packed with Melenoy's zinc peroxide cream. This must have a high free oxygen content (40 per cent) and can be obtained in this country only from the firm of Messrs Laporte of Luton Bedfordshire.

Gas Gangrene is described on pp 35 to 39

### TRAUMATIC GANGRENE

**Direct Traumatic Gangrene** is the result of an injury which destroys the vessels within the local zone of trauma when the parts distal to the injury are deprived of their nutrition and die. Such death of tissue is seen in severe crushes in which a limb is injured by a heavy weight by the moving parts of machinery or by the wheels of vehicles. The tissues are crushed or pulped and the vessels torn lacerated crushed or thrombosed. Gangrene is not likely to follow in young healthy people but in the old and frail a moist type may set in.

The pressure of splints, plasters and bandages may produce local gangrene as has already been described (p 170) and in the production of a bed-sore direct trauma plays some part.

**Indirect Traumatic Gangrene** is produced by an injury which obstructs the main vessels and the parts which die are at some distance from the vascular lesion. The causes are

- 1 Ligature of a main artery which will cause gangrene only if the parts are already unhealthy from long-standing arterial disease. It is seen only in the lower extremity in which the toes will be the seat of dry gangrene. This type may be prevented in a certain

number of cases by simultaneous ligature of the vein. When gangrene is established the part should be kept dry and aseptic until a well marked line of demarcation is present and then the dead tissue removed by an amputation just above it.

2 Sudden occlusion of both artery and vein will lead to moist gangrene in the majority of people though in the young and healthy the collateral circulation may develop sufficiently rapidly to restore the nutrition of the limb. Gangrene does not occur if there has been an old long-standing arterial obstruction because the collateral circulation is already in full service.

Occlusion of both vessels by external means is seen in a strangulated hernia, torsion of the testis, strangulation of the penis by a ligature round the base or of a finger by a ring which is too tight. The gangrene will be moist or dry according to special circumstances and amputation or resection will be needed.

3 Spontaneous rupture of a vessel may lead to gangrene from compression of the neighbouring main vessels by extravasated blood. This should be prevented by ligature of the ruptured vessel and removal of the clot.

### TOXIC GANGRENE

**Diabetic Gangrene**—Three factors are at work in the production of gangrene in patients with diabetes mellitus: an arterial degeneration especially in the anterior and posterior tibial vessels, a diabetic neuritis and a condition of the blood favourable to the development of sepsis. Gangrene does not occur in young people with diabetes and it is probable that the most potent factor is the arterial change of a senile type. It is important to distinguish between true diabetic gangrene and senile gangrene associated with a toxic glycosuria.

The gangrene starts in any point of sepsis which has followed trivial injury or the cutting of a corn and it spreads rapidly. For this reason care of the feet is an essential part of a diabetic's regime. One of the most important members of a diabetic clinic is a chiropodist and every patient must be taught the great importance of foot hygiene. It is usually moist very foul smelling and leads to extensive sloughing of the skin. There is no clear line of demarcation. Early cases however do occur in which an aseptic moist gangrene can be converted into the dry type. Pain is usually severe owing to the diabetic neuritis and the gangrene may precipitate an attack of coma. The prognosis is always poor and amputation should be performed at the earliest opportunity.

Thermochemical Gangrene has been described on p 171 and Neuropathic Gangrene likewise.

R M HANDFIELD-JONES



## CHAPTER X

### GENERAL SURGICAL TECHNIQUE

**T**HE student entering the surgical wards to-day for the first time finds it difficult to believe that modern surgery is but eighty-odd years old and he can have no conception of the "terror" that was surgery before the introduction of the antiseptic and aseptic era. The world owes to Louis Pasteur the discovery that disease was due to microbic invasion and to Lord Lister the application of that observation to the revolution of surgery and the relief of untold suffering of millions of human beings.

#### ANTISEPTIC SURGERY

This premises the presence of organisms in a wound and seeks to destroy them or to prevent their growth by chemical means. Some of these antiseptics are true germicides but others are capable only of preventing the multiplication of organisms whilst some potent antiseptics are inapplicable to the human being owing to their toxicity. Antiseptic methods of sterilisation are still employed for certain purposes but in operative technique they have been replaced by asepsis.

So radically has chemotherapy (Chap. XI) altered surgical practice that it is pointless to describe the large number of antiseptics previously in common use. The following are still useful under certain special conditions: Carbolic acid, biniodide of mercury, iodine, picric acid, alcohol, dettol (T.A.H. (cetyl triammonium bromide) and other demulcents, eusol, flavine, hydrogen peroxide and lysol. Formalin has a special place in the sterilisation of such surgical material as cannot be boiled, e.g. gum-elastic catheters. Owing to its irritant nature all such instruments must be washed in a sterile solution before use.

#### ASEPSIS

Asepsis aims at preventing the entrance of organisms into wounds and so dispensing with the use of antiseptics, all of which are likely to injure living tissues if they are of any real value in the destruction of the infecting organisms.

Pathogenic organisms are introduced into the human body from without and if everything which is to come in contact with the patient's tissues has been sterilised before use the risk of introducing micro-organisms is reduced to a minimum. The most efficient method of killing bacteria and their spores is the use of heat, either by boiling indestructible instruments or by exposing towels, gowns, dressings, etc. to steam. In large hospitals all sterilisation is done

in one main central high pressure plant in which superheated steam is the active agent. Smaller plants in which the pressure is lower are available and are as efficient, though not so rapid in their action. All operation and dressing material is placed in special drums of which the outer case is double and so perforated and able to slide that the apertures can be made to coincide or close as required. They are loosely packed with dressings and loaded into the steriliser with the openings coinciding to allow full access to the steam. After their removal the outer case is closed and the drums stored for use.

Two essential elements in every operation can never be sterilised except by chemical antiseptics viz the patient's skin and the surgeon's hands but with these exceptions modern surgical technique is based on the principles of asepsis. The technique of individual surgeons must necessarily differ in minor details but the broad outlines of theatre management are uniformly adopted.

### THE OPERATING THEATRE

The theatre in a large hospital is part of a suite of rooms. These include a surgeons' changing room and bathroom one or more rooms for the storage of various requisites and suitably arranged with hot cupboards in which to keep large flasks of sterile saline a room reserved for the induction of anaesthesia and finally the operating theatre itself. This should have three annexes communicating with it by doorless arches one containing the sterilisers (enclosed in draught cupboards) for the instruments bowls and saline solutions a second with hand basins and drum holders where the surgeon and his assistants scrub up and robe and a third fitted with sinks for the reception collection and disposal of all dirty towels dressings used etc.

The theatre should be as small as comfort and efficiency permit. It must be equipped with a heating system capable of maintaining a temperature up to 80° F its floor and walls should be of polished stone glazed with light and power a tube for attachment to the suction apparatus for X ray viewing box let in flush with the wall. If an observation gallery is provided it should run round three sides of the theatre at a height of 7 ft 6 in. above the floor be quite narrow screened breast high and reached by a staircase outside the theatre. The fourth wall should, if possible face north and be occupied completely by a window which should be fitted with adjustable dark blind. The table is made of metal and is adjustable to all positions required in operations. Tables for instruments for swabs and lotions and for the anaesthetist's equipment are constructed of tubular metal framework with glass shelves. Drum holders are of that pattern which allows the lid to be lifted by a foot pedal. Glass shelves for storage of catgut drainage tubes scalpels etc should be in a small recess off and not actually in the theatre.

Artificial lighting by shadowless electric lamps is the best type of illumination and some arrangement of accumulator and lamps must be installed in case of a general breakdown. In addition to fixed lighting mobile adjustable reflection lamps are of great value. In view of the highly

explosive nature of ether vapour and of the many recent serious accidents, it is considered undesirable to have any naked light or electric spark in the theatre.

No visitor should be allowed on the floor which must be reserved for those actually engaged in the operation and for students under instruction. In addition to such sterile clothes as may be necessary all persons employed on the floor should have special footwear (white canvas shoes rubber boots or goshaws) which are never allowed to leave the theatre premises.

It is not always possible to work in such ideal surroundings but the best surgery can still be done in poor conditions if general principles are adhered to. In a private house a large light and airy room can be easily converted. The carpets and curtains must be taken away the walls and floors scrubbed and all furniture removed. The room is then well aired and heated the floor covered with several layers of newspaper and a dust-sheet temporarily nailed in place over them. All that need be provided in the house is an ample supply of boiled water both hot and cold. The surgeon's theatre sister will bring all the bowls ready sterilised as well as the instruments and dressings.

### THE SURGEON AND HIS STAFF

In every case the surgeon should change completely if possible into white duck trousers a white short-sleeved shirt and white canvas shoes or failing this into grey flannel trousers white cricket shirt and white shoes. He then proceeds to scrub his hands and forearms up to the elbows under a spray of hot water with a nail brush, which has been sterilised by boiling. This process must last for at least five minutes during which he pays particular attention to the nails and to every part of the fingers and hand. Any good soap will suffice and the use of ether or other antiseptic soap is quite unnecessary. He is then clad in a sterile gown, mask and cap. The sleeves end in elastic cuffs which should reach easily with full play to the wrists, and the cap and mask cover the head and face so that only the eyes are unveiled. Finally a pair of rubber gloves is drawn on to the hands. All his assistants are similarly prepared. Nurses not taking an active part but acting as *runners* for the sister are clad in sterile gowns with their heads veiled. The anaesthetist should wear a gown cap and mask, but these need not be sterile except for operations above the level of the clavicles.

### STERILISATION OF MATERIALS

**A Instruments** are to-day invariably made of stainless steel. They are boiled in water for at least ten minutes or if they have previously been used for a septic case twenty minutes must be allowed. After boiling they are placed on a sterile towel on the instrument table. Any instrument which drops to the floor during the operation must be reboiled if needed again. After use all instruments are thoroughly scrubbed with a stiff brush special care being given to the serrations of forceps etc. They are then boiled dried and replaced in the cabinet.

**B Rubber Gloves** are more pleasant to wear if dry-sterilised, but this can be done only with special care under low pressure sterilisation as otherwise the rubber perishes. In case of doubt it is safer that they should be boiled.

**C Swabs** are made of butter muslin and are made up in several ways e.g. in small squares of 4 6 or 8 thicknesses and sewn together at the edges or in loosely packed balls. Rolls of gauze and abdominal packs are made of similar material of different shapes and sizes to suit individual requirements. Towels are either white green or red and are made of calico. All abdominal packs should have black tapes attached for identification during operation and small swabs should be put up in packets of six or ten so that they can be easily counted and checked. All these materials are sterilised by high pressure steam sterilisation. Bowls trays and dishes are boiled in a special container.

**D Ligature Materials** are either absorbable or non absorbable. The latter except for skin sutures which can be removed are permanently embedded in the tissues in which they may act as an irritant or as a nidus for the settlement and development of micro-organisms but they all have the great advantage of being bouable. The unabsorbable materials include silk linen thread silkworm gut Japanese synthetic gut fine wire and nylon.

**SILK AND LINEN THREAD** of varying sizes are wound loosely on glass spools and sterilised by high pressure steam heat or by boiling after which they are stored in glass jars in a solution of boric acid or in spirit. The spools should be boiled immediately before use.

**SILKWORM GUT** is issued in three strengths and some manufacturers stain them with distinctive colours the strong violet the medium pink and the fine black. It is sterilised by boiling for at least five minutes immediately before use. A cheaper variety is the synthetic brand which is always coloured green and which is not quite so strong as the natural variety. It is however more pliable and so easier to manage. The very fine black or ophthalmic silkworm gut is the best material for fine work, e.g. in the face or neck. It should invariably be used in preference to horsehair which no longer merits inclusion among suture materials being difficult to sterilise and so elastic that it cannot compare with fine silkworm gut.

**Catgut** is the absorbable ligature and suture material being made from the submucous layer of the sheep's small intestine. It has the disadvantage of being ruined by boiling and yet its very origin demands a most highly efficient method of sterilisation. It is probably true to say that no completely safe method will ever be found, but the preparation of catgut has recently been subjected to very stringent regulations by the Ministry of Health and there are many excellent brands on the market. It is made in a number of thicknesses and by varying methods in preparation is graded as being absorbed by the tissues in ten, twenty or forty days. It is put up for sale in sealed glass tubes which are immersed in spirit for fifteen minutes before use. Kangaroo tendon is rarely used and then for special purposes such as the reapposition of a fractured olecranon process. It is prepared by similar methods to those used for catgut.

#### PREPARATION OF THE PATIENT

Except in emergencies a patient should be admitted two days before operation. This may be criticised as uneconomic and

unnecessary and many patients will complain of the waste of a day in reality these twenty four hours spent in quiet rest and relaxation pay a handsome dividend in safety and freedom from complications

**The Skin.—General**—The skin should be shaved the day before operation plenty of soap and hot water being used For abdominal operations below the umbilicus the whole anterior abdominal wall must be shaved including the pubic region In those above the umbilicus shaving should be carried up to the nipple level The skin is then thoroughly washed dried with a sterile towel swabbed with C.T.A.B. and the whole area now covered with a sterile towel held in place by a bandage Swabbing with C.T.A.B. or surgical spirit is repeated just before the beginning of the operation

**Special**—The above routine serves for all general operations but in certain special cases a more rigorous technique is required especially when the tissues to be operated upon are less well equipped to deal with infection and in which minor degrees of inflammation might have serious after-effects *Bones and joints are in this category and operations upon them should be preceded by a seventy two hour preparation In the limbs it is wise to shave their whole length and the full ritual of washing swabbing and protection is repeated upon each of the three days before operation*

**The Bowels.—General**—These will need attention but except for operations on the colon and rectum drastic purgation is not only needless but actively harmful If the bowel action has been regular and normal an enema on the evening before operation is sufficient should however patients have been constipated before admission an aperient to which they are accustomed is given on the first night and an enema the following evening The routine use of strong purgatives in pre-operative preparation is to be deprecated

**Special**—In operations upon the rectum and colon a different problem has to be faced The structures concerned teem with bacteria and in certain operations (e.g. fissure fistula hemorrhoids) an incision must be made through heavily infected tissues into clean The lower bowel therefore must be made as nearly sterile as possible The procedure is as follows and to make it more clearly understood days are quoted —

Wednesday evening	A moderate aperient e.g. cascara.
Thursday morning	Fruit salts in warm water
evening	Soap and water enema
Friday morning	Rectal and colonic wash-outs
evening	
Saturday 9 A.M.	Operation.

If operation is delayed until after 12 noon a simple enema is given at 8 A.M. In addition the administration of sulphadiazine sterilises the large bowel and has greatly reduced the dangers of operating upon the colon and rectum

**Diet.—General**—Just as the water balance is upset by drastic purgation so starvation interferes with normal metabolic equilibrium Patients need to be fed not starved, before operation Provided the stomach is empty when the anaesthetic commenced no harm can

come to the patient from regular feeding. For all operations therefore except those upon the stomach and colon normal diet will be continued up to the evening before operation. If this is timed for the morning no breakfast is given but if in the afternoon a light breakfast should not be withheld. For three hours preceding transfer to the theatre patients should be encouraged to suck slowly barley sugar.

*Special*.—In gastric cases it is wise to limit the diet to fluids only on the day before operation. If pyloric obstruction is present if the stomach is unduly distended or if a foul-smelling vomit is occurring a tube should be passed and the stomach washed out. This may have to be done either the day before or the morning of operation. It is a distressing procedure and if feasible should be left until anaesthesia is established when the anaesthetist can introduce the tube and get his patient comfortably settled before the surgeon starts.

In rectal and colonic operations diet must also be restricted in order to assist the clearance of the lower bowel. The scheme below gives parallel days to those given above —

Wednesday

Thursday

Friday

Saturday D.A.M.

Normal diet

Soft foods with small residue

Clear fluids

Operation.

**Smoking and Alcohol.**—Although patients may protest both smoking and the use of alcohol should be forbidden for twenty four hours before operation.

**Psychological Considerations.**—To every patient even a doctor an operation is an alarming prospect. Admission to a strange hospital ward or nursing home room a different bed, new faces and the knowledge that in a few hours a frightening ordeal lies ahead hardly conduces to a peaceful happy mind and a relaxed body. Kindly sympathetic understanding of these things is needed. Patients' minds must be put at ease their anxieties and fears relieved and their doubts as to a successful outcome allayed.

In this connection a full night's sleep before operation is so essential that no patient must be left to spend a restless and sleepless night. It is better to give a soporific as a routine *e.g.* medinal (gr x) nembutal (gr iii) luminal (gr i) or a bromide mixture (of p 161).

**Special Methods.**—A diabetic's careful regime must inevitably be broken for several days and it is essential that steps be taken before operation to help the patient in (a) the pre-operative phase (b) the operation and anaesthetic period and (c) the days after operation until the normal regime of feeding has been re-established. Decisions must be taken concerning the use or temporary withdrawal of insulin the administration of glucose rectally orally or intravenously further more the urine must be regularly checked for the presence of sugar.

**Blood Transfusion.**—Certain operations are of a nature or severity which make a subsequent blood transfusion a probability. On the other hand, patients may have an unsuspected anaemia or be suffering from a recognised blood loss. A routine blood count is obviously

unnecessary but an efficient pre-operative examination should include an assessment of such possible blood deficiencies. It may mean difference between life and death to have had a patient blood group before operation.

**Chemotherapy**—In a great many infective conditions chemotherapy will be started in the pre-operative period. In addition sulphadiazine and penicillin may be most usefully employed as prophylactic. By their use an earlier surgical approach to joints, fractures and severe nerves which have previously been involved in sepsis is made safe for a secondary operation such as arthrodesis, re-alignment and plating of fractures and nerve suture.

**Premedication** is a question to be considered from the point of view of anaesthetist, surgeon and patient and not for the convenience of the first-named only, as is sometimes the case. The usual alternatives are (1) atropin (gr.  $\frac{1}{16}$ ) alone or (2) combined with morphia (gr.  $\frac{1}{4}$ ) (3) omnopon (gr.  $\frac{1}{2}$ ) with scopolamin (gr.  $\frac{1}{16}$ ).

### THE OPERATION

The patient having been placed on the table is covered entirely with sterile towels so that only the actual operation area is exposed. As soon as the skin incision is made all bleeding points are picked up with forceps and ligated and the wound edges covered with hot pads which are fixed in place by towel clips. The details of operative technique cannot be discussed here but certain general principles are worthy of emphasis. No operation should be undertaken by a surgeon unless he is capable of meeting with skill and dexterity a complication however unforeseen that may occur. The incision should be long enough to give adequate access. All exposed parts not essential to the particular stage of the operation are to be covered with hot moist packs. Speed is always important but gentle handling is more so and it must never be sacrificed to a flashy rapidity. Clean cutting and gentle separation mark the good surgeon, rough tearing the beginner. Bleeding should be reduced to a minimum and whenever possible vessels picked up in artery forceps before division.

At the completion of the operation the wound is covered with generous layers of gauze and wool, the whole being firmly bandaged in place. If no drainage has been necessary the dressing should be changed on the second day, after which the wound is left undisturbed till the stitches are removed on the eighth or tenth day. If a drainage tube should have been inserted the dressings may become saturated with blood and serous discharge during the first twenty-four hours in which case they should not be removed but more layers of wool, cellulose tissue placed over them and an additional bandage applied. At the end of another twenty-four hours the whole dressing must be removed and from then onwards redressing should be reduced to a minimum compatible with efficient after-treatment. The after-dressings are of great importance and as much care is to be taken of the surgeon's hands and his instruments as at the operation. An undrained wound will give no anxiety but a drained one can be easily





no drug should be given needlessly. Some patients will suffer severe pain stoically without a complaint while others will behave as if a minor ache were a major disaster. It is one of the more important of the student's early lessons to be able to distinguish these two types. As soon as the effects of the anæsthetic and premedication have worn off a hypodermic injection of morphia (gr  $\frac{1}{4}$ ) omnopon (gr  $\frac{1}{4}$ ) heroin (gr  $\frac{1}{4}$ ) or pethidine (100 mg) will be needed and a second dose should be given six to eight hours later. The need for further opiates will depend upon the type and severity of the operation but the ideal is to discontinue these drugs as soon as possible in favour of other less powerful analgesics and sedatives.

**Feeding.**—There will be no desire for food for the first thirty-six to forty-eight hours and no effort should be made to force food upon an unwilling patient who can comfortably exist on small drinks of water at frequent intervals. After this a start is made with soups, jellies, lightly boiled eggs, thin bread and butter, tea or coffee and within one or two more days full diet will again be taken.

**Bowel Action.**—After any anæsthetic regardless of the site of operation there is a tendency to some intestinal distension. In abdominal interventions this may often be marked and a source of discomfort. Such distension will be relieved by the administration of a simple enema. To-day the use of post-operative purging has ceased and a normal movement of the bowel is awaited with the possible and popular assistance of liquid paraffin.

**Abdominal Distension** in minor degrees is not unusual in every abdominal operation. If a source of pain it can be easily dissipated by a simple enema. Distension however is a sign which must be most carefully watched since it may be due to acute dilatation of the stomach or a threatened ileus (q.v.).

**Smoking** should be forbidden for forty-eight hours in straight forward cases. Alcohol should be withheld for a similar period, after which there is no objection to its use and patients accustomed to partake regularly and somewhat liberally may suffer from its absence.

**Confinement to Bed.**—A great deal of needless suffering, weakness and muscular atony are due to keeping a patient too long in bed, and to a rigid restriction of movement in the early days. From the second day every patient is to be encouraged to move about in bed, assist in the bed making and in the rites of bed pan and blanket bath. After an uncomplicated operation it is becoming the custom to allow early ambulation (i.e. on the third day) with a view to reducing the incidence of post-operative venous thrombosis. This cannot apply to certain procedures which leave considerable raw areas to granulate (e.g. fistula in-ano).

**Breathing Exercises and Muscle Drill.**—In recent years in the surgical wards at St Mary's Hospital in addition to treating individuals we have instituted a twice-daily drill for every occupant except those certified each morning by the house surgeon as unfit. A member of the physiotherapeutic department is in charge and all exercises are done in unison and by numbers. The exercises include deep breathing

rhythmical movements of both extremities quadriceps drill etc By these methods pulmonary complications have definitely decreased and that most terrible of all post-operative disasters namely pulmonary embolism should become a thing of the past Suffice it to add that this regime starting under a cloud of suspicion has become popular both with the nursing staff and patients

R M HANDFIELD-JONES

on which the organisms depend for their growth. The sulphonamides are supplied as powders, tablets or solutions and the powder can be incorporated in ointments or creams. As a group they are relatively insoluble in water. They act better in an alkaline medium and this fact together with their tendency to reduce the  $\text{CO}_2$  combining power of the blood (i.e. to produce an acidosis) makes it advisable to prescribe them with some alkaline mixture.

They are absorbed readily from the intestinal tract (with marked exceptions e.g. sulphasuxidine) and appear in maximum concentration in the blood within about three to four hours. In the absence of further dosage this concentration will steadily fall over the next twenty-four hours although traces can usually be found up to three to four days. To maintain a steady blood concentration, therefore dosage must be repeated at intervals of approximately four to six hours and may be continued according to the individual sensitivity of the patient (see complications) and the clinical effect on the disease concerned for a week or ten days. The sulphonamides appear in all tissue fluids and secretions (milk, saliva, cerebrospinal fluid, amniotic fluid etc.) but chiefly in the urine—this being the main route of excretion. They can be administered parenterally but apart from a slight hastening of absorption these routes have no advantages over the oral method—which is the one of choice i.e. they are usually given as tablets by mouth. They can be and are widely used locally for surface application although their absorption from raw surfaces (e.g. wounds and burns) is so much more rapid that care must be taken to avoid such overdosage as gives toxic symptoms. Their action in cavities especially septic cavities is more limited and with one exception (marfanil) they are inactivated by the presence of pus and therefore have no therapeutic value in an abscess. In this respect their action must take second place to penicillin (q.v.) as is also the case in regard to the actual number of bacteria being attacked. With penicillin this is of no concern with the sulphonamides the fewer the bacteria being attacked the greater the bacteriostatic effect so that the sulphonamides can be swamped by a massive intense infection.

As a generalisation it may be said that the sulphonamides exert their action chiefly against two large groups of bacteria—the common cocci (streptococci more than staphylococci pneumococci gonococci and meningococci) and the intestinal flora (the *B. coli* group *B. dysenteriae* enterococci and to a selective extent the gas-forming organisms).

### VARIETIES

It is impossible to give a complete list of these here. For further details recent textbooks of pharmacology and medicine should be consulted. Only those with a more general or particularly surgical application are mentioned below.

1. **Sulphanilamide**, the active principle of the original prontosil still is over the whole therapeutic field (including local uses and its application as a vehicle for penicillin) the most widely used of the sulphonamides. It is relatively one of the more soluble sulphonamides.

and its toxicity is only moderate. It probably finds its chief usefulness in local applications and in prophylaxis both local and general.

2 Sulphapyridine (M & B 803) is amongst the most insoluble of the sulphonamides and is therefore of little use in parenteral therapy. Its efficacy is certainly greater than that of sulphanilamide but so also are its toxic effects. For this reason it has largely been replaced by other members of the group.

3 Sulphathiazole is undoubtedly still amongst the favourites. With a high therapeutic efficiency & relatively good solubility and a low toxicity it has developed a wide field of applications. Its crystals are finer than most of the other members of the group and as it therefore presents a relatively larger surface area it is more rapidly absorbed. It is a more potent bacteriostatic and affects a wider range of organisms than sulphanilamide. It is for instance one of two sulphonamides to affect the gas forming organisms and its therapeutic effects in such widespread infections as gonorrhoea and impetigo are particularly good. It is specifically contraindicated for application to the surface of the brain.

4 Sulphadiazine.—The chief competitor of sulphathiazole in the therapeutic field. It is less soluble but is equally potent and if anything less toxic. Few renal complications have been reported after its use and it is the sulphonamide of choice for local cerebral application. Because of its slower and less complete absorption and because its excretion is also slow it is possible to maintain an effective blood concentration with smaller doses of this drug than probably any other in common use.

5 and 6 Sulphamerazine and Sulphamethazine (S/mesathine).—Their absorption rate is higher than that of sulphadiazine but they are excreted slowly and hence relatively low dosage can produce satisfactory blood concentrations. Sulphamerazine has a potency equal to that of sulphadiazine but its toxicity is also similar. Sulphamethazine on the other hand though only of a potency comparable to sulphapyridine is much less toxic than most of the sulphonamides. It now finds a wide field in intravenous use. Both of these compounds have to some extent displaced the older favourites.

7 *Marianil*, the actual formula of which is 4-amino methylbenzene sulphonamide is not well known in this country but was the chief campaign used by our medical officers to very good effect—especially as a local application. It has two outstanding features apart from a satisfactory non-toxicity. It is acting in the presence of pus (unlike any other sulphonamide) and of being effective against infections due to gas forming organisms.

8 and 9 Sulphaguanidine Sulphasuxidine (Succinylsulphathiazole) and Sulphathalidine.—These three sulphonamides have a specific field of activity against the intestinal flora as they are absorbed to minimal extents only (sulphasuxidine only 1 per cent). They are therefore to all intents and purposes non-toxic and can be given in large doses. The use of sulphaguanidine revolutionised the treatment of bacillary

dysentery during the war. In passing it should be noted that sulphapyridine has equally lethal effects on the dysentery bacilli, but its far greater toxicity precludes its use in the majority of cases. Sulphasuxidine which in contact with the tissues slowly frees sulphathiazole is used both in freeing the gut of pathogenic organisms before and after colon surgery and also as a cream on wounds and burns.

### USES AND DOSAGE

From the above brief descriptions it will be appreciated how difficult is the choice of any particular sulphonamide for any individual case. The use of one drug rather than another will depend on many factors—the infection concerned and its intensity, the patient's susceptibility to the causal organism and to the sulphonamides and his general condition, the surgeon's experience etc. The aim of treatment with these drugs is to establish as soon as possible and to maintain as long as necessary a bacteriostatic blood sulphonamide level which is such that it is sufficient to control bacterial multiplication without endangering the body's natural resistance mechanisms (e.g. the leucocytes) or his normal tissue cells.

The prophylactic use of the sulphonamides has developed greatly in recent years but the field is still capable of vast extension. Locally sulphonamide powders are applied to most suspicious wounds to-day—and to many burns. As a guide it may be said that 10 grm is the maximum safe application to any one raw area and 15 grm to any one patient. Generally much research is still going on into the protective effect of long-continued small dosage. The routine general prophylaxis in the Army was approximately 20 grm over four days, the drug being given in tablet form. The sulphonamides have been used prophylactically in such widely varying conditions as an outbreak of scarlet fever as a protective against gonococcal infection in connection with colon and renal surgery and to ward off possible post-operative chest complications.

The therapeutic uses are of course legion and are dictated simply by the nature of the causal organism and by the competition of the non-toxic penicillin and other antibiotics. In the surgery of the intestinal and renal tracts as they are in no way antagonistic, it is common practice for both penicillin and sulphonamides to be used in severe infections when the causal organism is sensitive to both. Mixtures of the sulphonamides (e.g. sulphatriad) are also frequently prescribed. Again as a generalisation a total dosage of 40 to 50 grm is in most cases as much as can safely be given.

### SENSITIVITY AND RESISTANCE

These are two important factors in sulphonamide therapy. Experience has amply proved that certain patients are abnormally sensitive to any of these drugs and in such their exhibition is definitely dangerous. Toxic symptoms are pronounced and the result can in the worst cases be fatal.

On the other hand patients can possess or develop a resistance to the sulphonamides. This resistance has been classified as —

- (a) **Acquired**, usually due to an initial inadequacy of dosage
- (b) **Relative**, in which by simply increasing what may be called the normal dosage good results are obtained
- (c) **Absolute**, in which the drugs have no effect at all

Some of the reasons put forward for relative and absolute resistance are either too slow absorption or too rapid excretion of the drug giving a blood-sulphonamide level that is ineffectual. Indifferent natural responses, i.e. positive bacteriostasis but little complementary leucocytic reaction, and impaired access of the drug—an impoverished blood supply not taking the drug to the site of infection.

### REACTIONS AND COMPLICATIONS

Seldom is a sulphonamide drug administered in therapeutic dosage without the patient showing some reaction. Admittedly in the majority the signs and symptoms of this are mild and transient. But unfortunately in a definite percentage the complications are serious and may even be fatal.

Amongst the minor symptoms experienced by patients under treatment with sulphonamides are headaches, vertigo, anorexia, nausea, a slight fever, some dyspnoea and tachycardia and almost universally (80 per cent) a distinct pallor (to which is often added a cyanotic tinge) and a subjective feeling of mental depression.

The more serious complications include skin eruptions (erythematous papules, vesiculation and pustules—all of which tend ultimately to desquamate), hæmolytic anaemia and jaundice, hæmaturia and anuria, and rarely optic and peripheral neuritis.

### PENICILLIN

Penicillin is an antibiotic substance produced in culture of the mould *Penicillium notatum*. Its exact constituents are not yet known and it has not yet been successfully synthesised, but as a result of recent research it has been concentrated and purified to over 90 per cent. The penicillin used during the last war a powder coloured yellow by impurities was at best only 50 per cent pure.

Penicillin was discovered by Sir Alexander Fleming of St Mary's Hospital in 1928 when a chance contamination of a staphylococcus culture plate led him to investigate the antibacterial powers of the causative mould. At this time he found that penicillin was not only inhibitory to certain bacteria in varying degree (bacteriostatic) but also in sufficient concentration bactericidal. He also proved that although three times as potent as carbolic acid, penicillin was entirely without detrimental effect on leucocytes. The discovery then lay fallow until Florey, Chain and their team of workers at Oxford developed the possibilities some ten years later and finally in 1941 used penicillin therapeutically on human patients with encouraging results. Owing

to the war production in this country was at that time difficult, but Florey visited America enlisted practical assistance and ensured the delivery of increasingly large quantities of penicillin during the vital war years of 1944-45. The bulk of the early therapeutic work was done in connection with Service patients and the first mass prophylactic employment of penicillin was carried out in the invasion of Normandy and the subsequent campaigns. Now that supplies are readily available in this country it is essential that this invaluable substance should be properly used and that its field of usefulness which though wide has definite limitations should be properly understood. A brief account will therefore be given of its properties action administration and uses. For more complete details recent textbooks dealing exclusively with this subject should be consulted.

### PROPERTIES OF PENICILLIN

Penicillin is produced from a culture of *P. notatum* a great variety of media having been used industrially in the process. The mould requires a good supply of oxygen and grows more luxuriantly when on the surface of a shallow layer of fluid. In the underlying fluid is the crude penicillin which when extracted and concentrated appears as a yellowish powder. This powder is the calcium or sodium salt of penicillin and is acid in reaction. The colour is due to impurities most industrial penicillin still being only approximately 50 per cent pure at the best. The sodium salt being very deliquescent absorbs moisture rapidly and thereby deteriorates quickly. The calcium salt is relatively more stable but in solution there is little to choose between the stability of the two salts.

(i) They are stable in solution only between pH 3 and pH 7 (i.e., approximate neutrality). For this reason the giving of penicillin in glucose-saline solution—which is often definitely acid—should be discontinued. As much as 60 per cent of the potency of penicillin can be lost at room temperature within twenty four hours if this solution is used as a diluent. Penicillin is in fact rapidly destroyed by all acids and alkalis.

(ii) Boiling or excessive heat is also lethal to penicillin. Sterilisation by these means is therefore impracticable. Powders if kept dry will retain their potency for many months if stored at room temperature but solutions (and to a greater extent ointments) are not trustworthy after a week's storage unless kept in a refrigerator when little deterioration seems to take place even over a period of several months.

(iii) Penicillin is very sensitive to the effects of heavy metals alcohols and oxidising agents. Therefore in using it any preliminary skin cleansing must be done with saline or simple soap and water only. It is probably because of this sensitivity that many forms of synthetic rubber exert a rapidly detrimental effect on penicillin potency. Some glassware is similarly noxious.

(iv) Penicillin is freely soluble in water and in solution diffuses rapidly e.g. on an agar plate.

(v) It is destroyed by many bacterial enzymes e.g. those of *B. coli* and this points to the vital necessity of efficient sterilisation of all vehicles used in its administration and to the strict avoidance of contamination in preparation and storage. These enzymes are termed penicillinases.

(vi) Some further points of practical interest in connection with the stability of penicillin are that the deterioration of potency varies considerably according to the vehicle used in industrial preparation of the powders e.g. over a period of six months and storage at room temperature penicillin made up with sulphathiazole or proflavine had steadily retained full potency that with sulphathiazole or proflavine had steadily deteriorated to almost 50 per cent of its original value. Again whilst penicillin decalcine and 1:200 000 adrenalin have little effect on penicillin potency procaine cocaine and novotex produce increasing degrees of deterioration—a point of practical importance in the use of local anaesthetics in administration.

### PHARMACOLOGY

In the body penicillin is rapidly absorbed after parenteral administration, a maximum blood concentration being obtained within fifteen minutes of intramuscular injection. It is equally rapidly excreted by the kidneys although small amounts can be found in sputum, bile and saliva. Taken by mouth it is destroyed by the acid of the stomach introduced rectally the penicillinases of the colon bacteria rapidly negative its effects. There is slight absorption from the buccal mucous membrane fairly rapid absorption from the peritoneum and much slower from other serous cavities (pleura, pericardium, synovia of joints) and cerebrospinal spaces. Conversely parenteral administration allows only slow diffusion into these cavities from the blood stream although there is some evidence that in inflammation of these serous membranes permeability is to some extent increased. Again it should be remembered that where a blood supply is defective penicillin will not be able to exert any effect. Thus it can have no action on sloughs, sequestra or gangrenous tissue in general nor can it permeate into an established abscess cavity. The practical therapeutic importance of these facts is obvious.

### ACTION

The precise method of action is not yet known. Penicillin is selective in its action on bacteria (see table p. 202) some being highly sensitive to a dilution of 1:100 000 000 or more some less so some not at all. This sensitivity varies not only from species to species but actually within any one species. Again an organism at first sensitive to penicillin may develop resistance to it particularly if dosage is inadequate. It is doubtful however if any organism originally completely sensitive ever becomes completely resistant and it is comforting to know that organisms which show increased resistance also suffer a proportionate loss of virulence. The action is essentially antibacterial.



as against antitoxin. At first it was thought therapeutically to be simply bacteriostatic i.e. holding up the multiplication of organisms until such time as the body's local defence mechanism could cope with the infection. Now it is amply realised that in sufficient dosage and concentration it is actually bactericidal. However heavy the infection, penicillin is not inhibited—unlike the sulphonamides. Furthermore it acts in the presence of pus (a property possessed by only one of the sulphonamides—marfanil) and has no deleterious effects on the body's natural leucocytic response on any normal tissue cells or on the processes of repair and healing.

The following table shows the sensitivity of various organisms to penicillin —

Sensitive	Insensitive
<i>Staphylococcus aureus</i> .	<i>B. pestis</i> .
<i>Streptococcus hemolyticus</i>	<i>Enterococcus</i> .
<i>Streptococcus viridans</i> .	<i>B. pyrogenus</i> .
<i>Meningococcus</i> .	<i>B. proteus</i> .
<i>Gonococcus</i> .	<i>B. coli</i> .
<i>Pneumococcus</i> .	<i>B. typhosus</i> .
Clostridia of gas gangrene	<i>B. paratyphosus</i> .
<i>B. diphtheriae</i> <i>B. urethralis</i>	<i>B. dysenteriae</i> .
Diphtheroids. <i>B. septique</i>	<i>V. cholera</i> .
<i>M. catarrhalis</i> . <i>B. dermatitidis</i>	<i>B. tuberculosis</i> .
<i>B. anthracis</i> .	<i>Brucella abortus</i> .
<i>Treponema pallidum</i> .	<i>Brucella melitensis</i> .
Actinomyces.	<i>B. frigidulaster</i>
<i>B. tritoni</i> .	Viruses (most).
Bacteria.	<i>B. pertussis</i> .
<i>B. morax</i> are fold.	Yeasts and moulds.
<i>Leptospira icterohaemorrhagica</i>	Protozoa.

It should be stressed again that this table is neither complete nor absolute. It simply serves as a basis for practical penicillin therapy.

### ADMINISTRATION

Supply — Penicillin is supplied as —

- 1 *Powder* the original industrial concentrate carried in a vehicle which is usually at present one of the sulphonamides—or dried plasma
- 2 *Solution* the powder dissolved in sterile distilled water normal (isotonic) saline etc
- 3 *Ointments or Creams* the powder made up with oils vaseline lanette wax etc.
- 4 *Tablets* for oral therapy
- 5 *Lozenges* for local oral and dental use—powder and gelatine
- 6 *Lamellae* for ophthalmic use

The stability of these various products has been mentioned above. Generally speaking they should in order to retain their potency for the maximum time be kept dry and at low temperatures.

**Dosage.**—The unit of dosage is at the moment quite empirical. It is an arbitrary potency unit—the measure of the capacity of penicillin

to inhibit the growth of a definite strain of staphylococci. As this organism was growing in an Oxford laboratory where the research work was being done it is known as the Oxford Unit. The Oxford unit is therefore the minimal amount of penicillin in 50 ml of medium that will completely inhibit the growth of the Oxford staphylococcus. Because in therapy such large quantities can be and are given another standard measurement has come into everyday use—the megaunit, a million Oxford units.

The standardisation of dosage both in manufacture and in therapy is still far from stable and probably will remain so until pure synthetic penicillin can be made and administered in dosages of so many milligrammes.

But in order to give some idea of the use of this potency unit approximate figures for the penicillin content of the above mentioned supplies may be given. The powder will contain for example 3 000 units of penicillin per gramme of sulphonamide the cream 1 000 units per gramme the tablets anything from 100 000 to 400 000 units each. Again purely as a guide it may be stated that the average daily dose of parenteral penicillin will be in the neighbourhood of 500 000 to 1 000 000 units. Thus of course will vary widely with the nature of the infection and its intensity the condition of the patient the stage of the disease the method of administration etc. The figure is simply given as a rough indication of the dosage in present-day therapy and the use of the unit dosage.

It is impossible to give an overdose of penicillin. A certain maximum blood level is rapidly reached in any individual, after which further increase of dosage simply leads to increased rate of excretion. The questions as to where is the dividing line between a bacterostatic and a bactericidal level whether there is an optimum rather than a maximum blood level whether intermittent or continuous administration produces the better results whether massive solitary doses or a few large doses given at short intervals will effect the same answer as more protracted administration whether it is possible by some means to retard the excretion of penicillin and obviate the high dosage—these and many other questions still await a definite answer. At the present time it is fair to say that the less frequent the doses the larger they must be to produce practical results—and that the less frequent larger doses are far less economical.

**Methods.**—The aim of administration is to get the penicillin into contact with the sensitive bacteria. This can be achieved either —

- (a) *Directly* by local applications in powders sprays ointments etc or by injection of solutions into serous cavities abscesses etc or
- (b) *Indirectly* by the blood stream following intravenous intramuscular or subcutaneous injections of a penicillin solution. Such injections may be (i) intermittent (ii) continuous.

**4 LOCAL.**—1 *Powder* —These are applied by an efficient insufflator or by shaking through sterile gauze ( frosting ) They are used chiefly for treating open wounds. The average amount

required for a moderate-sized wound would be about 2 grm of the vehicle (sulphonamide or dried plasma) containing approximately 10 000 units of penicillin. A weaker powder containing 1 000 units per grm is favoured for burns and certain skin conditions.

2 *Solutions* of a strength of about 500 units per c.c. may be instilled into wounds, sprayed on to skin or throat while a stronger concentration (5 000 units per c.c.) can be injected into the pleural cavity, meningeal spaces, abscesses or joints. The quantity injected will vary according to the size of the cavity and the intensity of the infection—something between 1 and 10 c.c. being an average.

3 *Creams* contain 1 000 units per grm. They are applied by a sterile spreader and used for burns, superficial wounds, skin diseases, etc. Usually two to three applications daily are required.

4 *Pastilles* with a gelatin or agar base and each containing 500 units of penicillin are used in infective conditions of the mouth, teeth, gums and throat. They should be allowed to dissolve slowly and not chewed or sucked. They should each last approximately two hours.

5 *Lamellæ* for use in superficial eye infections. Many ophthalmologists still prefer a solution, powder or ointment as a local application.

#### B SYSTEMIC (Parenteral)

1 *Intermittent Injections*—1 to 2 c.c. of penicillin solution containing an average of 300 000 to 500 000 units (this may be greatly increased of course wherever necessary) are injected twice daily intramuscularly into the buttock, the outer aspect of the thigh or the pectoral region. This method ensures an adequate though fluctuating concentration in the blood. Usually a patient will tolerate a few days of intermittent injections reasonably well but after that in a large percentage relative or actual needle shyness develops. The pain of penicillin injections varies greatly from patient to patient and is dependent on a number of factors e.g. the site of injection, the rate of injection, the quantity of fluid used, the particular brand of penicillin, the skill of the giver, the sharpness of the needle and the general condition of the patient, both physical and mental.

2 *Continuous Intramuscular Drip*—This method which was widely used for wounded at the end of the last war is now as a result of the long acting types of penicillin now available seldom used.

Approximately a pint of fluid—normal saline should be used in preference to either distilled water or glucose saline as the former tends to give pain and the latter to destroy the penicillin—containing 500 000 to 1 000 000 units is given over twenty four hours. This entails a drip rate of 7 to 8 drops per minute.

3 *Intravenous*—Penicillin can be given intravenously (with blood serum or saline) but its impurities contain thrombogens and are likely to produce thrombophlebitis in superficial veins.

If this route is indicated (severity of infection etc.) the best method is to inject the penicillin solution at intervals into the rubber tubing leading from the container to the intravenous needle and deliberately to accelerate the flow of whatever fluid is being administered for half a minute before, during and after

the insertion of the penicillin Using this technique thrombosis rarely occurs

4 *Subcutaneous*—Absorption by this route is slow and irregular and the risk of cellulitis is undoubtedly greater than with injection into more vascular muscle tissue This approach is therefore seldom used Finally mention should be made of two further methods of administration—

C *SLOW RELEASE VEHICLES*—In this type of administration the object is to administer one massive dose of penicillin in a vehicle which will delay its absorption (e.g. some oily base) over a reasonable period. By far the most commonly used of these is *procaine penicillin* (with or without aluminium monostearate) This depot preparation can be given in either aqueous or oily suspension by the use of which a daily dose of 600 000 or 300 000 units respectively will produce a minimum twenty four hours therapeutic blood penicillin level

D *INTERRUPTED COURSES*—Bigger has suggested that two to three courses of relatively intensive therapy should be given at intervals of three to five days in order to pick up stragglers Recent work suggests that a method of this sort is sound in practice

### DURATION OF TREATMENT

The use of the word *course* brings up the question of duration of treatment There is essentially no such thing as a *course* of penicillin therapy The drug is administered for as long as it is required to give clinical results—or until it fails to do so If the aim has been prophylaxis and no untoward symptoms have developed in the interim three to four days are usually sufficient Therapeutically the time of administration will vary with the sensitivity of the causal organism the intensity of the bacterial attack and the adequacy of the dosage wherever possible laboratory control should be used to assess a cure but clinically a general improvement in the patient's condition (fall of pulse rate and temperature ability to sleep absence of pain return of appetite etc.) and an amelioration in the local signs of the infection point to a satisfactory outcome If clinical grounds only are being used to assess cure the administration of penicillin should be continued for three to four days after the disappearance of symptoms and signs Within these limits it will be seen that penicillin administration may extend over periods varying from two or three days to two or three weeks

### REACTIONS, SENSITIVITY AND RESISTANCE

Penicillin is virtually non toxic There are no known contra-indications to its use overdosage is impossible and it can be combined safely and satisfactorily with many other drugs (e.g. the sulphonamides) Such reactions as do occur can usually be ascribed to the impurities in the powder as at present commercially supplied—or occasionally to faulty technique But its widespread (and sometimes rather thoughtless) use over the past few years has proved that there is a very small percentage of people (about two to three per 10 000) genuinely sensitive

to purer forms of penicillin. This allergic response which occurs typically in seven to ten days but may appear in a few hours or after three to four weeks clinically resembles serum sickness, manifested by urticaria and generalised pruritus, pains in and swelling of joints, muscle pain, enlargement of lymph gland, rapid pulse and pyrexia.

Sensitivity is treated by the suspension of penicillin therapy and by the exhibition of one of the antihistaminic drugs *e.g.* benadryl (50 mg t.i.d.) antihistamin phlogon or etc. Sensitivity may disappear spontaneously or if necessary desensitisation may be carried out.

Local reactions include pain, stiffness, thrombophlebitis, fixation, abscesses and a transient urticaria or dermatitis. An irritant effect in serous cavities is not uncommon and in high concentration the nervous system (*e.g.* the theca) is directly affected. Some degree of pyrexia is often seen usually some days after the initial fever due to the infection has abated. This is almost certainly due to pyrogens in the impurities of the powder.

*Failure of penicillin treatment* apart from its use against insensitive bacteria *i.e.* without good laboratory control can usually be ascribed to inadequate or infrequent dosage, to lack of potency in the particular brand being used, or to the focus of infection being inaccessible to the drug owing to defective blood supply to the part concerned. Evidence has accumulated however to show that indiscriminate use of penicillin produces penicillin resistant and penicillinase producing types of organisms particularly staphylococci.

These remarks apply with equal force to the subsequent antibiotics, and there would seem universal agreement that as a group they were being grossly misused. The constant production of a search for yet further antibiotics is in the main stimulated by the waning power of their predecessors.

Despite this undoubted tendency, however, it should be stated that most of the important species of bacteria still remain uniformly susceptible to the drugs to which they were originally sensitive.

As well as the development of resistance, the possibility of increased sensitisation must also be remembered.

## USES

Clinical applications are legion—and are still increasing. It is impossible here to do more than summarise the indications and further details will be found under relevant headings in many other parts of this book. In its early days penicillin was used entirely as a therapeutic agent, as has been mentioned earlier its first large-scale prophylactic use was in the closing stages of the last war. Whereas it seems likely that the majority of therapeutic fields have already been well explored and that advances will come more in the development of technique and methods of administration than in the discovery of any new spheres of activity, there is no doubt that great possibilities still await the result of research into the prophylactic potentialities of penicillin.

*A. Prophylactic.*—In the final stages of the last war penicillin prophylaxis became a routine in all seriously wounded cases. The

relative disappearance of the previously ubiquitous wound sepsis can only be described as phenomenal and this applied not only to the flesh wounds but to wounds containing gas gangrene organisms to compound fractures to thoracic cerebral maxillo facial and to a lesser extent abdominal wounds and to burns. It was felt that penicillin prophylaxis was in large measure responsible for the astonishingly low mortality figure of 5 per cent over 50 000 serious cases operated upon of necessity in forward areas and for the fact that approximately 90 per cent of straightforward flesh wounds could be sutured and were healed within three weeks of being received.

Other fields of prophylaxis are those of venereal disease the post operative complications and mouth and throat infections. Little purpose can be served at present by simple flights of imagination but such lines—which are being followed up—as the inspiration of penicillin impregnated air open up fields of the most far reaching significance.

**B Therapeutic.**—With the proviso always that the causal organism is sensitive and that the treatment is combined with adequate surgical measures the following list admittedly incomplete gives some of the more important pathological conditions in which penicillin therapy is beneficial. Details will be found under appropriate headings —

- 1 *General Infections*—Septicæmia. Pyæmia (Gas Gangrene Tetanus Diphtheria)
- 2 *Local Infections*—Soft Tissue Wounds Burns Local Abscesses Cellulitis Erysipelas Bursitis Tenosynovitis Lymphangitis Phlebitis
- 3 *Nervous System*—Wounds Meningitis Encephalitis Cerebral Abscess Sinus Thrombosis
- 4 *Respiratory System*—Chest Wounds Pneumonia Empyema Bronchiectasis Lung Abscess Pericarditis Endocarditis
- 5 *Alimentary System*—Mouth Infections Gingivitis Pharyngitis Tonsillitis Cholecystitis (Pancreatitis) Cholangitis (Hepatitis)
- 6 *Skeletal System*—Compound Fractures Osteomyelitis Arthritis
- 7 *E. N. T.*—Sinusitis Otitis Mastoiditis Tonsillitis Pharyngitis Sinus thrombosis Laryngitis
- 8 *Eye*—Wounds Blepharitis Conjunctivitis Corneal Ulcers
- 9 *Skin*—Boils Carbuncles Impetigo Ecthyma Sycoosis (Acne Seborrhæic Dermatitis) Lymphangitis
- 10 *Gynaecology*—Salpingitis
- 11 *V. D.*—Gonorrhœa Syphilis
- 12 *Excretory System*—Nephritis (Cystitis) Pyelonephritis (Orchitis)

In many of these conditions the later antibiotics are now used in preference to penicillin (see below)

#### THE POST-PENICILLIN ANTIBIOTICS

Since the full fledged development of penicillin therapy research has proceeded apace and a large number of other antibiotics are now in routine or experimental use. Amongst these are —

- 1 *Streptomycin*.—The use of this substance (derived from the streptomycetes sub-group of the actinomyces) dates from 1944-45. In

pure form it is a white powder (as supplied commercially, yellowish) easily soluble in water easily destroyed by strong alkalis but active in normal tissue fluids and in pus. It is not absorbed from the alimentary tract (but acts locally inside the gut) and is usually given either intramuscularly or intrathecally. It can also be applied locally inhaled and injected into serous cavities.

Streptomycin though lethal to many organisms has found its chief importance in the treatment of various forms of tuberculosis and in bacterial endocarditis. It tends to produce resistance quicker than penicillin and is certainly a potentially more dangerous drug in its tendency to produce permanent vestibular dysfunction and deafness if given in high dosage.

Even its less toxic form (dihydrostreptomycin) can produce these results in an appreciable percentage of patients together with skin rashes, vomiting, pyrexia, eosinophilia and albuminuria. Its application is therefore in the main limited to selected cases of tuberculosis and infections in which the organism has been proved to be penicillin resistant. The average dose is  $\frac{1}{2}$  to 2 gm daily.

2 **Ochloromycetin (Ochloramphenicol)** was discovered in a field in Venezuela from another streptomycete. It is the first antibiotic to be commercially synthesized. It acts on many Gram negative organisms which are penicillin resistant as well as on some Gram positive organisms and spirochetes but it should be remembered that unlike penicillin which is bactericidal it is only bacteriostatic in action. Its chief field of application is against the rickettsial infections. It is quickly absorbed from the alimentary tract but its bitter taste necessitates its administration in capsules. Its toxicity is minimal although granulocytopenia has been reported. Most encouraging results have been reported in the treatment of typhus, typhoid and paratyphoid fevers, brucellosis, psittacosis and virus pneumonia.

3 **The Tetracyclines.**—(a) **Aureomycin (Chlortetracycline)** is derived from one of the streptomycetes and derives its name from being a golden yellow crystalline substance. It has a very wide range of antibacterial action and is practically non-toxic. It is given orally in capsules and is rapidly absorbed from the alimentary tract. The average dose is 1 to 2 gm daily. Its chief use at the moment is in infections where penicillin resistant organisms predominate in pneumonia, nasal sinusitis, venereal disease and urinary and rickettsial infections.

(b) **Terramycin (Oxytetracycline)** has proved itself to be a most powerful antibiotic in the same fields as aureomycin.

(c) **Achromycin (Tetracycline)** is derived from a Texas species of streptomycete. It is more static than the other two preparations and almost without side-effects.

The last two tetracyclines (aureomycin and terramycin) though relatively non-toxic do tend to produce diarrhoea, sore mouth and pruritus and

4 **Erythromycin and Carbomycin.**—These two drugs have a very similar and very wide antimicrobial spectrum but the former is in almost every field the more potent. Carbomycin has been said to be of particular value in amoebiasis.

Erythromycin finds its chief use in the treatment of cases affected by organisms resistant to penicillin and the tetracyclines. It is much less effective than penicillin in gonococcal infections.

5 **Bacitracin, Polymixin, Neomycin.**—The three agents are grouped together because despite their very wide field and potent action they are if used parenterally all nephrotoxic to a degree which makes their use dangerous. They can however all be used to advantage locally—and in combination with penicillin. They are therefore chiefly employed in the treatment of wounds and various skin diseases. All are poorly absorbed from the intestinal tract and so can be used (especially neomycin) as an alternative to the non absorbable sulphonamides in sterilising the bowel preliminary to major colonic surgery.

### CHOICE AND COMBINATIONS OF ANTIBIOTICS

The vast number of antibiotic preparations now available—there are over forty six different kinds of penicillin—makes it increasingly difficult to choose the best agent for any particular case. This applies even where full laboratory facilities are available. In general practice the tendency to use blindly some particular antibiotic or combination of antibiotics is over increasing and the undisputed fact that the incidence of resistant organisms and sensitive patients is doing likewise should underline the necessity for curbing this tendency as much as possible.

It should be remembered that penicillin is still by far the most effective and the least toxic antibiotic—apart from being also the cheapest. The other antibiotics should be reserved for the treatment of specific infections or of penicillin resistant organisms.

The question of combining antibiotics in therapy bristles with difficulty. There is both clinical and experimental evidence that any two antibiotics can be in one case synergistic and in another antagonistic.

The most valuable synergistic pair are penicillin and streptomycin. The choice therefore of an antibiotic for a particular case depends upon a number of factors—its antimicrobial potency its toxicity and side-effects its ease of administration its possible antagonistic effect on other agents and to a lesser extent its cost. This makes the choice often a difficult problem but it should not tend to indiscriminate use of the latest most popular (or popularised) product. The omnipotent non toxic cheap antibiotic has yet to be found and in the meantime penicillin still holds pride of place.

A. F. PORRITT



## CHAPTER VII

### PHYSICAL METHODS IN SURGERY

#### PHYSIOTHERAPY

##### ITS OBJECTS

**T**HE surgeon's art does not come to an end when the last stitch has been introduced and the dressing applied after an operation, or when the displaced ends of a fractured bone are replaced in anatomical alignment. In many surgical diseases the operation—important as it may be—is but the beginning of a course of treatment which is designed to restore the function of the local operation zone and the patient's general bodily activity to normal. Many physical agencies have been brought to the surgeon's aid in his attempt to restore health after removal of diseased tissue or after the repair of damaged parts.

The Prevention of Deformity will be emphasised in many chapters of this book and is an outstanding consideration in the treatment of fractures, nerve injury and lesions of the central nervous system. A few examples only will be given here to impress upon the reader the utmost importance of this aspect of surgical work. When a peripheral motor nerve is injured the muscles supplied by it become paralysed and atrophied while the unopposed group gradually contract and pull the joints on which they act into the position of the full range of their movement unless the limb is adequately splinted to prevent this deformity. Such a condition is very difficult to correct owing to the fibrosis of the contracted muscles and to the inability of the paralysed muscles to regain their function even when the regenerated nerve has reached them yet it is so easily prevented by splinting in such a position that the paralysed muscles are relaxed and their opponents are stretched.

Many injuries e.g. fractures and dislocations and many diseases e.g. infections of joints require immobilisation as the result of which a fear will always exist that stiffness or fixation of joints may occur. Where it is possible the parts must be placed in the position in which their function is at its best in spite of the possible handicap of adhesions. The *position of function* of the hand (Fig 88) is an excellent example and another is the position of election for ankylosis in a joint the exact position in each joint having been carefully worked out to ensure the maximum function of the limb.

After operations *position* is often of the utmost importance. After the radical removal of a carcinoma of the breast the movements of the shoulder are well-nigh perfect in spite of the mutilation of the pectoral group of muscles. If however the arm were kept close to

the body during convalescence a very limited range of movement would result but by placing the arm on a pillow abducted to 75° from the body a full range of movement can be obtained.

The prevention of deformity is nowhere better exemplified than in the treatment of burns in the region of joints. Scar tissue inevitably contracts unless prevented by careful splinting and severe flexion of a joint may follow a burn. In such patients after the initial stage has passed, treatment must include careful splinting in a position of extension until all risk of contraction has been overcome.

**Restoration of Function.**—It is a sad commentary upon our scale of values that it has required a second world war an attack upon the civilian voter to persuade the Government that it is not enough to tend the wounded but that every injured person needs to be restored—as far as possible—to full wage-earning capacity. Again in the past no influence could persuade insurance companies dealing with workmen's compensation that a man after treatment needed a period of graduated work to get him back to full strength for active duty. In connection with infections and injuries of the hand I have been preaching the overwhelming importance of restoration of function for many years. Total war has at last convinced authority that rehabilitation is an essential part of their responsibility. The following description of physical agencies at our disposal will be better appreciated if this final objective is kept in mind. Further let it be understood that our task is easier in every condition if diagnosis has been promptly and correctly made and efficient treatment has been made available at the earliest possible moment.



FIG. 68

The position of function.

### ITS METHODS

The physical agencies used in the rehabilitation of sick and injured people may be classified as follows —

A Massage

B Movements and Exercises { Active  
Passive.

C Heat { Moist  
Dry  
Actual.

D Electrical Methods { Galvanism  
Faradism  
Sinusoidal Current  
Diathermy

E Light

**Massage** has as its objects (1) to stimulate the circulation of an injured or immobilised part by acceleration of the flow of venous blood so increasing the supply of fresh arterial blood (2) to assist in the absorption of inflammatory exudates by again increasing the venous and lymphatic drainage (3) to maintain the tone of the muscles preventing their atrophy and keeping them in training so that they can resume work quickly when the disability has been cured (4) to prevent the formation of adhesions in and around joints, and to help to remove articular effusions (5) when given to the whole body to act as one of the most powerful means of inducing sleep in patients suffering from insomnia due to nervous strain or breakdown and (6) greatly to increase the tone of the internal organs thus assisting in the cure of constipation, etc

Massage has become a complex subject and has been divided into several types. *Effleurage* is a simple stroking movement with the flat of the hand which has been dusted with talcum powder. The stroke from the periphery towards the heart is strong and the return is light. The strokes are at first light and gentle and become increasingly strong and deep. This drives blood and lymph onwards and encourages the entry of new blood which is laden with antibodies. *Pétrissage* consists of a series of kneading movements with the hands starting at the periphery and working upwards to the root of the limb. This is designed to promote the absorption of exudates and to improve the circulation. *Tapotement* denotes the rapid repetition of sharp blows with the ulnar border of the fingers and palm alternatively with each hand. These blows tend to stimulate the vessels of the area and so to increase the blood supply.

**Movements and Exercises.**—**PASSIVE MOVEMENT** is carried out by the masseuse and not by the patient. Joints are moved very gently and the range of movement increased as rapidly as possible. It should start at the earliest moment must produce no pain, and must not interfere with the healing of the diseased or injured part. It is customary to carry out the movements after the muscles and joints concerned have been massaged. It aims at keeping moving parts supple and free from adhesion so that, when active movements are resumed everything works smoothly.

**ACTIVE MOVEMENTS** must replace passive as soon as possible and this entails confidence and mental effort on the part of the patient. Care must be taken to prevent weak muscles from attempting too severe a task, and their work must be carefully graduated. As an example an internal derangement of the knee-joint may require considerable immobilisation with the result that the quadriceps muscle is weak and wasted. In treatment the limb is placed fully extended on a couch and the patient is instructed to tighten the muscles of the thigh later the muscles are able to extend the knee when the limb is supported on the side and finally sufficient strength has been regained for extension to be produced in the normal way.

Such active movements are sufficient for minor maladies and trivial muscular weakness but after a serious nerve injury or following anterior poliomyelitis the muscles demand more complicated and

co-ordinated movements than can be produced by word of command. Exercise by machines has become a recognised feature of re-education and a modern fully-equipped department will have a large number of mechanical contrivances some simple others highly complicated but all designed to exercise a definite group of muscles and to produce a co-ordinated series of movements. In these machines an adjustment of the moving parts is provided so that the effort required can be made increasingly more arduous as the muscles regain their power.

Heat produces a vasodilatation of the surface vessels and this leads to an increased flow of arterial blood to which process the name active hyperemia is given. Heat may be applied in many ways.

**MOIST HEAT**—Hot fomentations are no longer in use. Kaolin or antiphlogistine poultices being better vehicles of heat without the many disadvantages of hot wet dressings.

Hot baths give better results than hot dressings and if the part can be easily immersed this method has some advantages. The temperature should be about 110° F. at which it should be maintained for thirty minutes while the limb is immersed in the bath. Saline baths play a prominent part in the treatment of burns.

Moist heat is used in the treatment of septic wounds and surface sepsis such as boils and carbuncles, for which antiphlogistine poultices are of real value during the first forty-eight hours. If the pus has been given adequate drainage and all tension has been relieved it is never necessary to continue with these dressings for longer than two days. Furthermore since the advent of chemotherapy the necessity for the use of moist heat has practically disappeared. Baths also have an entirely different application which is outside the scope of the surgeon and will be found in textbooks of medicine as for example in the special treatment of rheumatic and arthritic disorders.

**DRY HEAT** is immeasurably superior in every case in which there is no septic wound or surface sepsis and even in these dry heat should be substituted for moist as soon as the sepsis has subsided and the wound is cleanly granulating. It may be obtained from several sources. Radiant heat baths are of many types and sizes some being large enough to include the whole trunk and thighs and others designed for a small area such as the hand (see Figs 57 and 124). These baths are supplied with electric lamps coupled with a number of switches so that the temperature can be regulated. Another source of heat extensively used to-day is from the infra red end of the spectrum. Small portable applicators may be obtained for use in private houses and for small areas while larger installations are available for the treatment of the body as a whole.

These methods of treatment produce their effects on the surface only and in deep-seated lesions it is desirable to obtain heating of the more deeply placed tissues. This is possible by the use of diathermy and short wave therapy (p 215).

Dry heat is used for many purposes in treatment. One of the chief factors in the causation and maintenance of shock is the loss of

body heat and radiant heat baths are the best means of counteracting surgical shock. Operating theatres are kept well heated for this reason and the bed is warmed by radiant heat cradles for the reception of the patient after operation. Many lives were saved during the first Great War by the use of hot resuscitation chambers in the advanced and main dressing stations and casualty clearing stations. resuscitation rooms were prominent features of casualty reception hospitals in bombed cities in the last war. Dry heat is also of great value in the treatment of septic wounds and in a great variety of inflammatory lesions such as fibrositis lumbago rheumatism rheumatoid and osteoarthritis neuralgia and neuritis. Especially important is it in assisting the recovery of movement after injury or infection as for example in the restoration of function in the fingers and hand.

A specialised type of bath embodying many of the virtues of both dry and moist heat is that known as a wax bath in which melted paraffin wax in a special bath is maintained at constant temperature by thermostatic control. It is a most useful method for many conditions both surgical and medical.

**ACTUAL HEAT** by direct contact is used in surgery for many purposes and is applied by means of a cautery. The *actual cautery* denotes

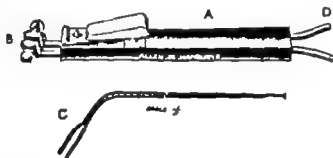

FIG. 60

An electric cautery (Allen & Hanbury.)

A is the insulated handle with its contact key  
B, the clamps to which the cautery points C are fixed; and  
D points for attachment to the electrical supply

the use of iron rods of varying shapes and sizes heated to a dull red heat. It is rarely applied in this form to-day owing to the facility with which cautery points can be heated electrically. As a means of producing counter irritation the actual cautery is utilised to inflict a number of parallel seared lines on the skin over a painful area, e.g., in the back, especially when all other methods have failed and a strong neurasthenic element is present. The *electric cautery* (Fig 60) consists of a platinum wire loop of varying shape and size mounted in an insulated handle and connected to an electric battery or to the main supply via a rheostat. The platinum point can be brought to any degree of heat by regulating the current. It has completely replaced the actual and Paquelin cautery for many purposes. Hemorrhage from mucous surfaces and the depths of wounds may be arrested by sealing the vessels with a dull red heat. Hypertrophied mucous



is concentrated at the point so that the cells are coagulated and killed by the heat. This method is used in the treatment of benign and malignant growths vascular naevi and lupus vulgaris. It has also a real place in the treatment of rodent ulcer, especially after other forms of therapy have failed.

*Electro-desiccation* is produced by a somewhat different type of high frequency current and is used for the destruction of warts true papillomata of the skin painful corns and small naevi.

*Acusection* or surgical cutting is derived from a current of very high frequency capable of producing an arc of intense heat at the electrode. A wire loop or needle is used and all soft tissues are cleanly and instantaneously cut by the moving electrode. This method is used by some surgeons in extensive dissections e.g. the radical removal of the breast. Small blood vessels and lymphatics are sealed by the arc and malignant tissues can be removed by it. It is this type of current which has had such brilliant results in the operation of trans urethral prostatic resection.

**SHORT WAVE THERAPY** introduced by Professor Schliophacke is based on the action of high frequency currents with oscillations of 10 to 100 million cycles per second. Whereas medical diathermy heats the tissues nearest to the electrodes, short wave therapy is said to produce heat in the depths of the tissues which are traversed directly from one electrode to another. It is now being used for acute, subacute and chronic inflammatory diseases such as nasal sinusitis boils and carbuncles certain eye lesions axillary and cervical adenitis certain bone and joint diseases sciatica and lumbago neuritis and neuralgia and for stimulating the more rapid healing of wounds.

**Ultra violet Light** is produced by the passage of current through mercury vapour tubes. It is used for many purposes especially in those deficiency diseases in which absence of sunlight and fresh air play a part. It is also used for its general tonic action and confers increased resistance to infectious ailments. It acts by producing calciferol in the deeper layers of the skin.

### CORRECTION OF DEFORMITY

Should a deformity have occurred or movements of joints be restricted complete function cannot be restored until the former has been corrected and the latter made free. A complete account of such treatment is obviously impossible here but some of the methods can be indicated.

The first essential to success is that each patient must be inspired by an overmastering enthusiasm to get well as quickly as he or she can. The competitive spirit can be a splendid stimulus and for this reason patients with similar lesions should always be treated side by side in full view of each other. Later machines are of value in amusing people as well as treating stiff joints and weak muscles. Often no elaborate or expensive apparatus is required and much ingenuity can be expended in designing simple home-made gadgets. Many patients mechanically minded will suggest their own improvements. Pulleys weights

string etc, form the basis of such machines. Figs 70 71 and 73 show various types of exercises. Figs 72 74 and 75 are examples of special splints designed to overcome stiff and deformed fingers, they



FIG. 70

A digitometer or dummy practice keyboard. An adjustment gives variation in the tension of the springs.

FIG. 71

Home-made exercisers for fingers and thumb.

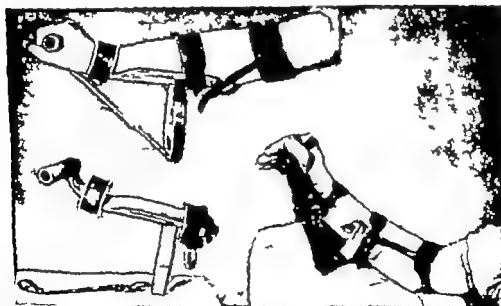

FIG. 73

A simple palmar cock up splint giving "position of function." On right it has been adapted to pulling stiff fingers into flexion at the metacarpo-phalangeal joints. (Kassar.)

serve here merely to illustrate the type of splint which can be adapted to many joints. These appliances are designed to produce their effects by persistent traction obtained by strong elastic bands. This method has many advantages over forcible manipulation.





FIG. 73

Miniature spring suspension apparatus for re-educating finger movements.<sup>1</sup> (From *Rehabilitation and Educational Exercises* by Guthrie-Smith. Baltimore, Tindall & Cox.)

<sup>1</sup> This apparatus was made by a student of the Swedish Institute Miss Mary Troupe.

FIG. 74

A dorsal cock-up splint producing flexion of the fingers, opposition of the thumb and dorsiflexion of the wrist. (Kossov)

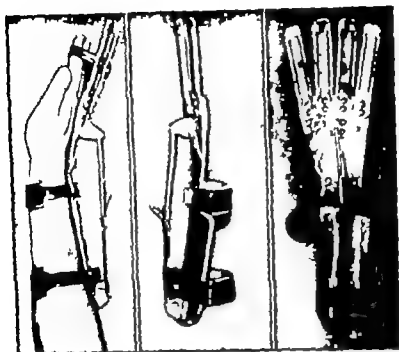

FIG. 75

Splint for obtaining full extension of the fingers and dorsiflexion of the wrist. (Kearse.)

## X-RAYS

X rays are a specialised type of ether waves which have the property of penetrating many substances impenetrable to human sight. The heavy metals and their salts are impervious to X rays and generally speaking the higher the atomic weight the greater the resistance to these rays. It would be out of place to discuss the physics of X-rays and their production but certain details in the technique of radiography must be described.

X rays penetrate the various tissues of the human body to varying degrees. The bony skeleton containing calcium salts is resistant and throws a sharp picture on a photographic film and by a specialised technique indistinct outlines of soft organs such as the kidneys can be obtained. In clinical surgery X rays are employed for two purposes viz diagnosis and treatment.

### X RAYS IN DIAGNOSIS

X rays are utilised in diagnosis by exposing radio-sensitive film, and by the use of specially prepared screens to visualize the rays. Barium platino-cyanide and calcium tungstate have the property of fluorescence when exposed to X rays and this is utilised in the manufacture of the fluorescent screen made by coating a firm piece of cardboard with one of these solutions and mounting it in a frame. Screening is an essential part in the technique of the radiography of

the heart lungs and gastro-intestinal tract the localisation of foreign bodies and the reduction of fractures

X ray films are made in exactly the same way as ordinary photographic film silver salts having the same reaction to both visible light and X rays. The film is enclosed in black paper which is of course penetrated by the X rays. The fluorescence of calcium tungstate is used to increase the definition of the image and to decrease the time of exposure. Intensifying screens are made of fine art cardboard coated with an emulsion of calcium tungstate. The film, which is prepared on both sides is removed from its coverings in the dark room and mounted in a special cassette with an intensifying screen applied to each surface. The cassette when closed is light-tight and its surface presented to the rays consists of a thin sheet of aluminium. The time of exposure is divided by ten by this procedure and thereby instantaneous photography is possible which is of great value in taking radiograms of moving structures e.g. the heart.

Definition of the image can be further improved by the elimination of all secondary radiations and this is achieved by the use of the Potter Bucky diaphragm which embodies a wide strip of canvas to which are applied alternating strips of lead foil and wood. This apparatus is interposed between the patient and the film and the canvas strip is in slow motion during the exposure.

Pictures must be taken of any subject in two planes at right angles to each other usually direct antero posterior and true lateral. If this should not be feasible stereoscopic films are taken. Two separate exposures are made in each case the films and the patient occupy identical positions but the tube is moved 6 cm. between the two exposures. The films are viewed in a special apparatus which enables one picture to be seen by the right eye and the other by the left eye and the component parts of the area in the photographs stand out in their true relationship.

**The Skull.**—In injury or disease of the vault or base (Figs 76 and 77) antero posterior and lateral views are required and if any doubt exists a stereoscopic pair of films may help to dispel it. The air sinuses require a special technique. The head is hyper-extended with the film placed in front just touching the tip of the nose and the front of the chin. This will show all the sinuses except the sphenoidal. Each pair of frontal and ethmoidal sinuses and maxillary antra can be compared side by side. The teeth are photographed on small films in waterproof envelopes which are placed against the buccal surface of the teeth and held in position by the patient.

**The Spinal Column.**—The standard antero-posterior and lateral view technique is applied throughout the whole column with one or two exceptions. To obtain views of the atlas and axis the patient has the mouth propped open with a dental gag and the rays pass through the mouth. Lateral views of the upper six dorsal vertebrae are not very satisfactory owing to the shoulder girdles and a stereoscopic pair of films may be needed. The bones and joints of the arms and legs provide no departure from standard technique. Fractures, dislocations, subluxations and disease of the bone are



FIG. 76

A lateral radiogram of a normal skull showing the pituitary fossa.



FIG. 77

An antero-posterior radiogram of a normal skull showing the nasal sinuses.

well seen but displacements of soft parts such as intra-articular cartilages are not shown

The Thorax is most advantageously examined by the use of the fluorescent screen and by photography. The expert radiologist can obtain much information from screening the range of movement of the diaphragm on each side the nature and regularity of the heart movements the displacement of the heart from its normal position and the movement of each side of the chest can be closely studied. Photographs are taken with intensifying screens and without the Potter Bucky diaphragm so that exposures of one-fifth to one-tenth



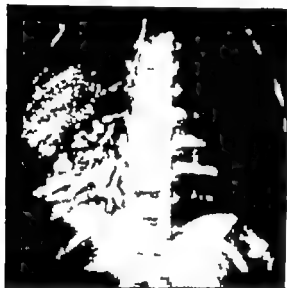

FIG. 78

Photograph of the chest, illustrating the use of lipiodol injection into the bronchial tree to show a moderate degree of bronchiectasis.

of a second are possible. The patient is examined in the erect position or seated on a chair. The tomograph is referred to in Chap. XXIV.

The level of air or fluid in the pleural cavity will be shown while evidence of tuberculous disease or neoplasm of the lungs can be identified. Further detailed examination of the lungs is obtained by the injection of lipiodol into the trachea (Fig. 78). The posterior mediastinum is best seen in photographs taken in the left oblique position. The size of the aortic arch and the presence of tumours or enlarged glands can be demonstrated (see illustrations in Chap. XXIV).

The Gastro-intestinal Tract is not visible unless filled with an opaque solution. Barium sulphate is an insoluble salt and is opaque to X rays. It is put up in several different preparations by various firms. It may be mixed with milk, hot chocolate or Horlicks malted milk and made into a thick creamy consistency. Screening in skilled hands gives more reliable and more extensive information than photography.



FIG. 79

A lateral view of a barium swallow held up in the oesophagus by a carcinomatous stricture.

The *Œsophagus* is examined while the patient is standing erect in the left oblique position the barium meal being watched in its progress down the *œsophagus* (Fig 70). If any doubt exists a small piece of cotton wool is well soaked in the meal and swallowed. Its progress is slower than the liquid and it can be watched more easily and will be held up by slight strictures which would prove no obstacle to liquids. Photographs are taken by the double intensifying screen technique without the diaphragm. The *stomach* is examined by visual screening during its filling with the meal. Peristalsis is watched and compared with normal and the general shape size and position of the organ noticed. Massage with the gloved hand is then carried out to move the barium about so that the curvatures the pyloric antrum the pylorus and the first part of the duodenum can be examined. Photographs will be taken at definite intervals and the time noted at which the stomach is completely free from barium which should normally occur within four hours. Filling defects due to growths and craters of peptic ulcers can be visualised.

*The Duodenum*—The first part of the duodenum is physiologically closely allied to the stomach and can be easily demonstrated and examined by visual screening and photography. The other parts of the duodenum are not easy to investigate as the meal is passed very rapidly into the jejunum. The first part is known radiologically as the duodenal cap being shaped somewhat like a triangular hat or ace of spades.

*The Small Intestine* yields few results of value from barium meal examination. Abnormalities of position may be seen and occasionally the appearance suggests the presence of chronic intestinal obstruction. The meal should have reached the ileocaecal valve in two and a half to three hours and be entirely passed into the colon in six to eight hours.

*The Appendix* can be visualised in many patients but its non-appearance is no evidence of disease. It is examined by screening and palpation during a barium meal after the small intestine has emptied itself into the colon. It should be clearly understood that a diagnosis of appendicitis is never justifiable on X ray evidence alone.

*The Opaque Enema* is used for the investigation of the rectum and large intestine. The patient is to be prepared in every respect as if he were to be operated on for rectal disease. A suspension of barium sulphate in water is slowly injected by an enema syringe or merely by gravity from a douche can. The patient lies on the back with the tube below and the screen above and the passage of the enema is carefully noted. Photographs are taken by the double intensifying screen technique with the Potter Bucky diaphragm and will show filling defects from growths and strictures. If diverticulitis is suspected a final photograph must be taken after the opaque enema has been washed out during the following day. The little pockets of barium in the diverticula will be left behind and give a typical picture (see Chap XXIX).

*The Biliary Tract*.—Gall-stones do not show on a direct X ray photograph except in a small proportion. Recent advances in

technique have made it possible to visualise the gall bladder a process known as cholecystography. Sodium tetra iodophenolphthalein is opaque to X rays is secreted by the liver cells and appears in the bile. It may be administered by the mouth in order to avoid its known toxic side-effects if given intravenously. Recently the introduction of Biligraphin has made the intravenous route not only safe but more efficient.

A normal gall bladder will show a regular pyriform shadow if the cystic duct is obstructed no shadow will appear and if the gall bladder is full of stones a curious honeycombed type of shadow may be seen (see Chap XXXIII).

It must be clearly realised that only positive findings are to be relied upon and that the absence of a shadow is not sufficient evidence of a diseased gall bladder.

**Cholangiography** is the direct injection of opaque fluid into the bile ducts in order to visualise the whole biliary tree. This can be done during operation with perfect safety or by the percutaneous trans-hepatic route which is still fraught with danger. The value of the method is in its demonstration of the site of an obstruction.

**Hepato-splenography**—The intravenous injection of thorium dioxide will demonstrate lesions of liver and spleen in cases of cirrhosis, neoplasms etc. The use of thorotrast however is not yet proved to be free of danger.

**The Urinary Tract.**—The close anatomical relationship of the colon to the kidneys and ureters makes a careful preparation of the patient an essential preliminary to all urinary radiography for the outlines of the kidney can be completely obliterated by gas in the colon. The urinary tract i.e. kidneys ureters and bladder is examined by photographs the patient lying supine with the tube above and the film below. During the exposure the patient is instructed to hold the breath. Double intensifying screens and the Potter Bucky diaphragm are used. A lateral view must also be taken so that the relationship of radio-opaque shadows to the vertebral column can be defined this being of importance in the differential diagnosis of renal and biliary calculi.

**Intravenous Urography** permits the visualisation of both renal pelvis ureters and the bladder with an opaque fluid. Twenty cubic centimetres of uroselectan B are injected into a vein in the antecubital fossa and the dye should make its appearance in the urine within 4 minutes. Photographs are taken at 3 8 12 25 and 40 minutes (Fig 80).

**Instrumental Pyelography** is somewhat more complicated in that a cystoscope must be passed in order to introduce into the ureter a catheter through which a 20 per cent solution of sodium iodide is injected into the renal pelvis. The patient must be fully conscious when the injection is made and the fluid must not be introduced at a pressure higher than 15 mm of mercury lest the kidney be damaged (Fig 81).

Intravenous urography has become the routine method as it is so simple to perform and gives very satisfactory results. The density of the shadow is not great and in stout subjects points of fine detail are not

shown, and the method is not suitable for any patient whose renal function is seriously impaired. Instrumental pyelography results in a much



FIG. 80

The appearances produced during an intravenous urography in a normal patient.



FIG. 81

An instrumental pyelography of the right kidney in the same patient.

A study of these two photographs shows the differences in density and detail produced by the two methods.

denser shadow and is reserved therefore for patients in whom either the intravenous urogram has left a doubt in the minds of the surgeon and radiologist or in whom the intravenous route is contra indicated.

The ureters can be visualized by intravenous and instrumental pyelography and by the passage of an opaque bougie through a cystoscope. These methods are essential in the recognition of a small shadow suspected of being a ureteric calculus.

The bladder is examined by photographs which will reveal the presence of radio-opaque calculi. The bladder itself may be visualized by filling it with 20 per cent sodium iodide solution and photographs should be taken in the antero-posterior, lateral and right and left oblique positions. A cystogram will show the presence of diverticula.

**The Central Nervous System.**—

Intracranial disease can occasionally be diagnosed by special radiographic methods. Ventriculography is a method whereby a needle is introduced into one lateral ventricle, cerebrospinal fluid withdrawn and replaced by sterilised air



FIG. 82

An antero-posterior view illustrating the arrest of lipiodol in the spinal theca by a neoplasm.



Radiograms show any deformation of the ventricular shadows. The pineal gland usually contains areas of calcification and by special technique it can be shown in antero-posterior and lateral pictures. Its shadow should be strictly in the middle line, and its displacement may give an indication of the presence and location of a cerebral tumour.

The Spinal Cord may be investigated and the level of tumour decided by the injection of lipiodol, an oily inert substance containing iodine 1 cc of which is injected into the cisterna magna. Being of a higher specific gravity than cerebrospinal fluid it sinks to the bottom of the dural space in the sacral region of normal persons, whereas it will be held up if this space is narrowed or obliterated by growth or inflammation (Fig 82). If this should occur a second injection made into the lower part of the dural canal in the region of the 12th lumbar vertebra and the patient tilted head downwards. The resulting pictures give the level and the extent of the obstruction.

Foreign Bodies may be localised in several ways. Careful screening should give an indication of their position and photographs taken in two planes exactly at right angles to each other give more certain information. Exact localisation can be done by certain compound methods which need not be described here.

Arteriography—By special technique it is possible to take photographs of the arteries of the upper and lower limbs by injecting uroselectan into the axillary and common femoral arteries. This method is of some value in the assessment of the degree of arterial degeneration in certain diseases in which the circulation of the limb is poor. It is also used in the localisation of brain tumours and aneurysms.

R. M. HANDFIELD-JONES.

## RADIOTHERAPY IN GENERAL SURGERY

When rays from X-ray tubes or radio-active substances are absorbed they give up their energy to electrons in the outer part of atoms (orbital electrons) thus empowering the electron to leave the atom altogether and in this way causing the dissociation of electrically neutral matter into charged atoms, molecules and electrons. Such charged particles are known as ions and the rays are therefore spoken of as ionising radiations.

Ionisation makes dry air a conductor of electricity which can be measured accurately and ionisation instruments such as the Geiger counter are used in the detection and measurement of these radiations. As a result a physical unit of quantity—known as the Roentgen or *r*—has been established whereby the dose given may be expressed in terms of *r* irrespective of the source of the radiation. This makes it easy to compare and repeat treatments with great accuracy.

Orbital electrons are the link between atoms forming a chemical compound and ionising radiations will therefore cause disruption of chemical bonds by interference with these electrons. Such changes

are injurious to living tissues for instance irradiation causes destruction of some cellular enzymes genetic changes in germ cells and retardation or suppression of mitosis. In treatment the penetrative power of ionising radiations exerts its effect below the surface but the different cells of a complex organism do not all react in the same way. Very small doses—as are used in diagnosis—have no ill effect upon any cell whereas excessively high doses may cause severe damage to all tissues indiscriminately. It is between these extremes that we observe in both normal and pathological cells differences in sensitivity to radiation. Such differences make it possible to employ therapeutic irradiation either to suppress the function of unwanted normal cells or to destroy pathological cells and moreover to do this with doses too small to damage other tissues which must unavoidably be irradiated in the process.

In general, cells with a high degree of metabolic or proliferative activity are particularly susceptible to irradiation. The reticulo-endothelial system hair follicles serous salivary glands the gonads are structures with a high radio-sensitivity. Moreover they are affected by doses too small to have any action on other normal tissues. Regeneration will take place provided a sufficient number of active cells survive but this will be impossible if the dose was high enough to destroy all cells capable of recovery.

Higher doses locally applied cause desquamation of both skin and mucous surfaces as well as hyperæmia and erythema by their effect upon smaller blood vessels. Some malignant cells are destroyed only by doses large enough to evoke intense reactions in the skin and mucosa consequently the safe limit of dosage is set at a level where these reactions will heal without significant permanent change (local tolerance dose).

**Clinical Care of Radiation Reactions**—The severity of the skin reaction is minimised by avoiding all forms of irritation such as friction or pressure the use of iodine adhesive plasters or of strong soap. Intertrigo is prevented or treated by daily paintings with gentian violet while at the end of the course dry peeling and erythema are allayed by a powder made up of zinc oxide (two parts) zinc stearate (one part) and starch (one part). Blistering and moist peeling require a tulle-gras dressing dead crusts being gently removed to prevent infection. Regeneration comes from surviving cell islands as well as from the normal skin edge the whole area returning to normal within three weeks. Such reaction with perfect recovery must be distinguished from ulceration which extends to deeper layers and which heals slowly and with scarring. Its occurrence shows that the tolerance dose has been exceeded and we speak of radiation burn or radio-neurosis.

On mucosal surfaces the desquamation presents as a creamy yellow membrane consisting of cell debris and fibrinous exudate. In the mouth throat or gullet this causes dysphagia which may be soothed by glycerine of thymol washes and gargles and penicillin may be needed. The radiation reaction of intestinal mucosa will cause diarrhoea. This may occur either at the early stage of treatment or towards its

close and its severity is an important guide to the sensitivity of the patient and to any necessary adjustment of the dose. It must not therefore be masked by medication without the knowledge and consent of the radiotherapist.

*Constitutional Disturbance*—Therapeutic irradiation of a large portion of the body is liable to cause within a few hours anorexia and some degree of nausea especially if the upper abdomen is included. The seasonal dosage is adjusted to each patient and in addition certain drugs may be helpful e.g. vitamin B<sub>12</sub> 20 mg with acid hydrochlor dil B minus both t.d.s. or cysteamine 200 mg by intravenous injection. Vomiting occurring during or shortly after treatment must not be labelled radiation sickness until all other causes of vomiting have been excluded. The safe limit of total dosage is governed by the effect on the radio-sensitive bone marrow whose reaction is followed closely by repeated blood counts.

*Late Skin Reactions*—Delayed regeneration in the epithelial layer of the skin with fibrosis of the dermis may result from repeated radiation with small doses, spread over a period of years without there ever being an acute reaction. This is known as chronic radio-dermatitis, an occupational hazard in workers in all fields of radio-activity. While the risks have long been recognised and guarded against by those using radium and X rays workers in the new field of radio-isotopes are apparently not so alive to the dangers for this change in the skin is the precursor of malignant change.

### GENERAL TECHNIQUE IN TREATMENT

In the treatment of a patient all the foregoing considerations are taken into account. The aim is to get the right dose to the required place without damage to normal tissues on the way. X rays and the gamma rays of radio-active substances differ only in their penetration as governed by their wave length the pattern of their biological action being identical. With X rays penetrating power depends upon the voltage supplied to the tube and we refer to superficial therapy (80 kv) intermediate (140 kv) deep (200 to 400 kv) and supervoltage (1 000 to 4 000 kv). These differences are shown in Fig 83 (curves B D E (i)). In addition when the source is placed at differing distances from the body the inverse square law will of course govern the dosage.

*Methods of Application*.—1. *External Irradiation*—This may be used for (a) Superficial lesions which call for low voltage X rays or radium loaded platinum capsules mounted in a mould of dental stent. (b) Deep lesions pose the problem of how to get the full dose to the underlying disease without undue damage to the skin. To solve this beams from several different directions are aimed at the target using separate areas of skin for each entry (cross fire beam technique). A similar result is achieved by a continuous back and forth rotation of the patient or of the beam during treatment rays always meeting in the target irrespective of the movement (rotation or moving beam therapy).

Such applications demand expensive machinery and if radium is used amounts of prohibitive cost would be required. As a result it is evident that radio active cobalt ( $\text{Co}^{60}$ ) will largely replace other sources of radiation. It is available in quantity at reasonable cost and its reactivation (its half life is only five years) a simple matter when the necessary facilities are made available.

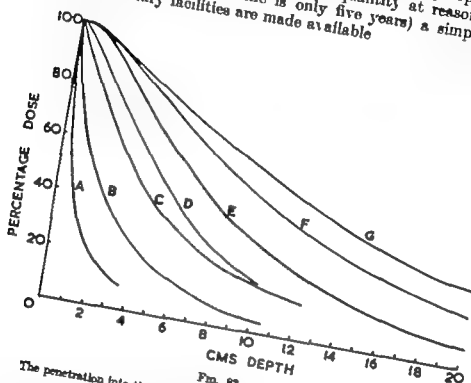

FIG. 83  
The penetration into tissue (percentage depth doses) of X-rays and  $\gamma$  rays under different typical conditions.

- |   |                                      |
|---|--------------------------------------|
| A. Surface radium applicator (radium mould)           | Treating distance (Tr.-d.) = 0.5 cm. |
| B. 60 kv X-rays (superficial X-rays)                  | Tr.-d. = 30 cm.                      |
| C. Tele radium unit (radium bomb)                     | Tr.-d. = 83 cm.                      |
| D. 140 kv X-rays (intermediate X-rays)                | Tr.-d. = 30 cm.                      |
| E. 30 kv X-rays (deep X-rays)                         | Tr.-d. = 80 cm.                      |
| F. 1,000 kv (1 m.e.v.) X-rays (supervoltage "X-rays). | Tr.-d. = 100 cm.                     |
| G. 0.5 m.e.v. X-rays or tele-cobalt unit.             | Tr.-d. = 100 cm.                     |

**2 Intracavitary Irradiation**—This technique may be used when dealing with lesions of hollow viscera or of body cavities. X-rays can, for instance be directed into the mouth or vagina through a hollow tube attached to the machine. Similarly applicators containing radio active material can be placed inside body cavities e.g. mouth nasopharynx antrum bladder oesophagus or uterus. This method is of value only when the lesion is near the surface of the cavity.

**3 Interstitial Irradiation**—This is obtained by the use of radium needles made of platinum. Each contains a hollow space sealed at its filling point with 0.3 or 0.6 mg of radium in every centimetre of its cavity length. Needles are threaded with silk and boiled before introduction beneath the skin or mucous membrane into the part to be radiated. Each is then secured by the silk stitch. They are removed

at such time as the dosage dictates usually between four and seven days (cf Fig 84)

*Substitutes for Radium* —Radon seeds have long been in use. These are small gold containers filled with radio active radon gas whose

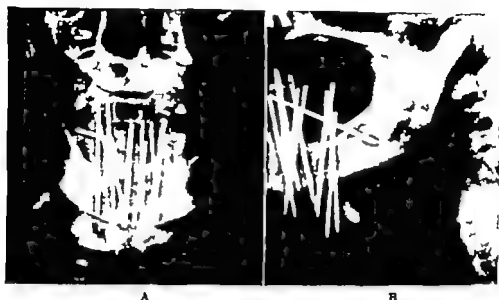

FIG 84

X ray showing radium needles in position during treatment of carcinoma of tongue and floor of mouth

A, Antero-posterior B, Lateral view

half life is but four days and as a result they can be left *in situ* permanently. Flexible radio-active tantalum wire cobalt needles and gold seeds are now coming into use and are likely to prove useful.

### INDICATIONS FOR RADIOTHERAPY IN SURGERY

The following account gives a short and necessarily far from comprehensive description of conditions amenable to irradiation

#### A BENIGN CONDITIONS

1 *Suppression of Gland Activity* —(a) Normal. Ovarian castration is used in certain gynaecological states and in control of advanced breast cancer. Parotid fistula and recurrent parotitis respond well to irradiation. (b) Abnormal. Acromegaly can be relieved by external radiation of the pituitary and Graves disease helped by radio-active iodine.

2 *Inflammations* —Facial and abdominal actinomycosis are assisted by radiation added to full antibiotic treatment. Similarly recurrent axillary boils and carbuncles respond well to X rays. Subacute thyroiditis (de Quervain's disease) and lymphadenoid goitre (Fig 85) or Hashimoto's disease involute quickly and often permanently.



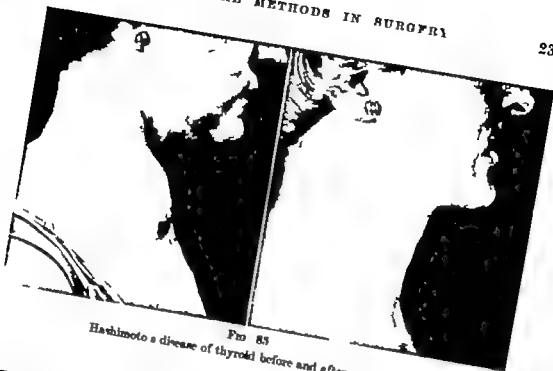

FIG 85  
Hashimoto's disease of thyroid before and after radiation.



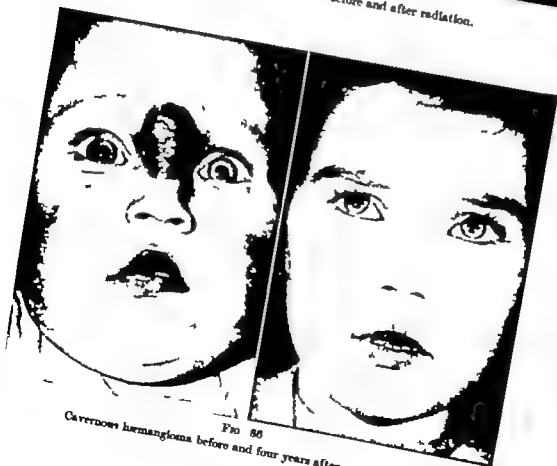

FIG 86  
Cavernous hemangioma before and four years after radiotherapy

Crohn's disease in its more advanced stages may become operable and fecal fistula may heal as a result of irradiation

3 *Arthritic States*—In osteo arthritis of the cervical spine, shoulder knee and temporo mandibular joints relief of pain is sometimes obtained even if the radiological appearances are unchanged. Similarly in spondylitis rhizomelique pain and muscle spasm may be greatly relieved

4 *Hyperplasias*—Keloid scars in their fresh state may be made paler flatter and less irritable and even disappear altogether with



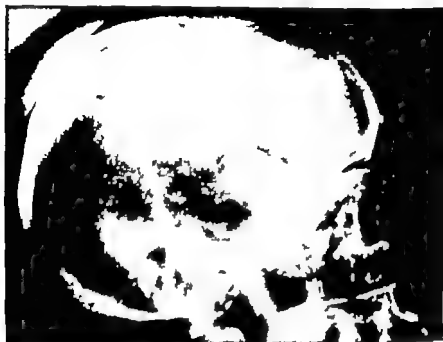

FIG. 8

Great enlargement of pituitary fossa by chromophobe adenoma.

X rays. Keloid formation may be prevented by irradiation immediately the stitches are removed thus avoiding recurrence after removal of a troublesome keloid scar

5 *Benign Tumours*—Haemangiomas of the fleshy cavernous type in children may be eradicated (Fig 86). Pituitary adenomata both chromophobe (Fig 87) and eosinophil can be reduced in size but the response is slow compared with surgical relief and therefore radiation must not be used if blindness is impending (Fig 88). The cystic chromophobe adenoma does not respond at all

## B MALIGNANT CONDITIONS

Irradiation of malignant processes may be used in several ways, either as the sole agent as the partner with surgical operation or as a purely palliative agent when all other treatment is out of the question. It will be described under these three headings

**As the Sole Method of Treatment**—If irradiation is to take the place of operation in a case suitable for radical surgery it must of course show an equal or better result. If it can do so it has the added advantage that it leaves no material deformity or æsthetic disability. Pathological conditions giving the best results are —

- 1 Rodent ulcers (Fig 80)
- 2 Squamous carcinoma of the skin lip tongue mouth and fauces (Figs 90 and 91)

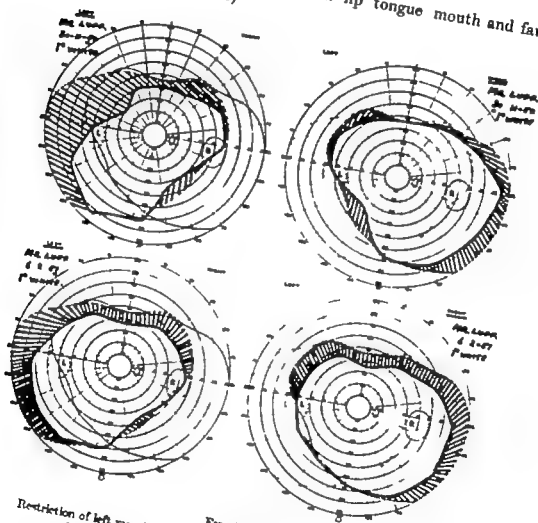

FIG 88  
Restriction of left visual field due to chromophobe adenoma of pituitary  
Top—Before  
Below—Ten weeks after radiation.

- 3 Squamous carcinoma of the vocal cord
- 4 Carcinoma of the cervix uteri
- 5 Carcinoma of the upper pharynx and larynx

These tumours require massive doses approaching the limit of tolerance and the first treatment is decisive as a recurrence will not be suitable for further radiation. The following squamous carcinomata are not usually treated by radiation because of the high sensitivity of surrounding structures those of the lower extremity below the





FIG. 88

Rosent ulcer before and after radiation

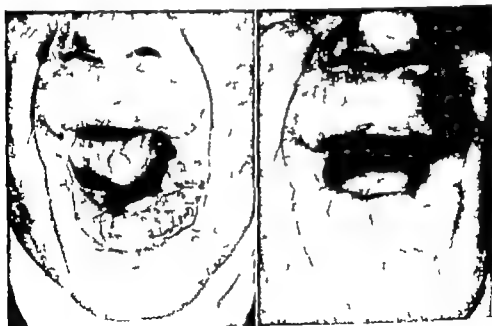

FIG. 89

Carcinoma of lip before and after treatment.



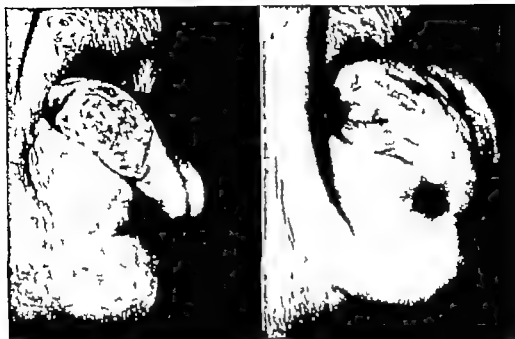

FIG. 81

Carcinoma of tongue before and after radium implants.



FIG. 82

Reticulo-sarcoma before and after treatment with X rays.

knee centre of the back vulva anal canal corpora cavernosa of the penis and the tongue in tertiary syphilis. Similarly carcinoma grossly involving bone or cartilage is best not so treated for fear of subsequent infection and necrosis of these structures.

*Involvement of lymph nodes* is evidence of metastasis and if the patient is to be saved all the nodes in the group must be dealt with whether invaded clinically or not. In some areas e.g. the neck, the extent of tissues to be irradiated is so great that a thorough block dissection is preferable and probably gives better results.

**Combination of Surgery and Radiotherapy**—In this group there



FIG. 53

Secondary breast carcinoma of head and neck of left femur with pathological fracture before and after treatment

are (1) Seminoma testis in which routine irradiation of the iliac and para aortic chain has greatly increased the cure rate over orchidectomy alone. (2) In Wilms' tumor blastoma of the kidney X rays may bring about so great a reduction in the size of the tumour that surgical removal becomes possible. (3) In medullo blastoma after a sub-tentorial exploration has proved the diagnosis correct irradiation has given some lasting good results. (4) Carcinoma of the urinary bladder sometimes gives rise to such profuse hematuria that cystoscopy is impossible. Irradiation will often stop this. In some cases preliminary removal of the surface part of a tumour by cysto-diathermy or open operation allows excellent results to be obtained by radium. X rays may be used as a pre-operative manoeuvre before a total cystectomy. The use of radio active bromine will be discussed later (p. 239). (5) Carcinoma of the maxillary antrum is best treated by combined surgery and radiotherapy. (6) Carcinoma of the breast is known to be susceptible to irradiation which is used both pre-operatively and post-operatively combined with local or radical mastectomy but it cannot be claimed that any standardisation is within sight. Other growths are (7) carcinoma of the thyroid (8) of the parotid (9) of the ovary and (10) sarcomata of soft tissues and bone these being suitable for combined therapy.

**As a Palliative Agent.**—(1) In radiosensitive lesions. The malignant reticulosas such as lymphadenoma, lymphosarcoma, reticulosarcoma

and chronic leukaemia must be regarded as incurable but relatively small doses of X rays suppress the clinical manifestations for months or years. (2) In lesions of limited sensitivity, in advanced cases of many diseases already mentioned a cure is impossible by any method but relief of pain or other distressing symptoms may follow a carefully planned course of radiotherapy as a purely palliative measure. A few such examples will explain the position more clearly —

- (a) Relief of superior vena caval obstruction or bronchial block in carcinoma of the lung
- (b) Relief of dysphagia in carcinoma of pharynx or oesophagus
- (c) Reduction of intracranial tension in carcinoma of bladder
- (d) Relief of pain in bone metastases
- (e) Arrest of bleeding and ulceration in carcinoma of bladder
- (f) Prevention of re-accumulation of malignant effusions after aspiration (see radio active gold p 239)

### RADIO-ISOTOPES IN SURGERY

**Artificially Induced Radio-activity**—Every chemical element is characterised by (1) the weight of its atomic nucleus i.e. its atomic weight or mass number and (2) the number of extra nuclear (valence) electrons i.e. its atomic number which determines its chemical behaviour

Elements having identical atomic numbers and chemical character but different atomic weights are known as isotopes. They occur in nature and can be produced artificially by the bombardment of atoms with nuclear particles in such machines as the cyclotron or the atomic reactor pile. For instance the nucleus of ordinary phosphorus of atomic weight 31 and atomic number 15 (written  $^{31}_{15}\text{P}$ ) can be made to accept one additional neutral particle of unit weight a neutron. This increases the nuclear weight to 32 but has no immediate effect upon the atomic number and chemical character of the new element ( $^{32}_{15}\text{P}$ ). The nucleus of the isotope is unstable and is bound to break down. In this example the nucleus consists in the ejection of an electron a  $\beta$  particle from the nucleus. This radio-activity does not alter the weight of the nucleus but changes its electrical charge. The nucleus is now able to balance electrically one additional extra nuclear valence-electron. This brings their total number up to 16 and changes the chemical character of the atom to that of ordinary sulphur  $^{32}_{16}\text{S}$ .

Such radio-active disintegration and chemical transmutation do not occur simultaneously in all the atoms present but only a fixed percentage of isotope atoms decay in a given time. In the case of  $\text{P}^{32}$  radio-activity has decreased to half its originally observed value after 14.3 days (known as its half life) to one quarter in a further 14.3 days and so on.

As all isotopes behave in this way it is possible to tabulate the half life pattern of radio-activity and transmutation as follows —

TABLE SHOWING PHYSICAL CHARACTERISTICS OF ELEMENTS AND THEIR ISOTOPES

ATOMIC WEIGHT		Radio- isotope	RADIO- ACTIVITY	HALF LIFE	END PRODUCT
Stable					
127	Iodine	131	$\beta, \gamma$	8 1 days	Xenon.
31	Phosphorus	32	$\beta$	14 3 days	sulphur
23	Sodium	24	$\beta, \gamma$	15 hours	Magnesium.
70	Bromine	82	$\beta, \gamma$	36 hours	Krypton.
81					
197	Gold	198	$\beta, \gamma$	2 7 days	Mercury
181	Tantalum	182	$\beta, \gamma$	111 days	Tungsten.
59	Cobalt	60	$\beta, \gamma$	5-5 years	Nickel.
Radium Series			$\alpha, \beta, \gamma$	1622 years	Lead.
Radon Series			$\alpha, \beta, \gamma$	3 8 days	Lead.

**Detection and Measurement**—The unit of measurement of radio-isotopes is the millicurie. It is the amount that shows the same rate of disintegration as 1 mg of radium. The intensity of radiation given off by the quantity of isotopes introduced into the body is so small that highly sensitive instruments are needed for their detection and measurement. The two in use are the Geiger counter an ionisation instrument and the scintillation counter which registers flashes of luminescence given off by a sensitive crystal in the path of ionising radiations. These counters can be devised to see a very restricted field so that they are not disturbed by radiations coming from other parts at which they are not aimed (directional counters). Outside the body only gamma rays will reach the counter from inside the body as the alpha and beta are absorbed by a few millimetres of soft tissues. A needle counter may be made so small that it can be used to explore tissues for corpuscular emissions.

**Clinical Uses.**—Radio-isotopes are used either in diagnosis and investigation or in therapy.

**Investigation and Diagnosis**—Very small amounts are introduced into the body for this purpose conveniently known as tracer doses. There are many substances being tried out but the most used at present are sodium and iodine.

1 As a control of time factors. The injection of radio-active sodium ( $\text{Na}^{24}$ ) permits a record of speed of circulation between two points i.e. the place of injection and the chosen site for reception. Similarly the rate of delivery into tissues following intravenous injection and the rate of clearance from tissues after local injection of sodium chloride can be accurately assessed by counter.

2 Metabolic study. This has been applied to several radio-active isotopes but clinically radio-active iodine ( $\text{I}^{131}$ ) is the most important.

The iodine circle may be explained thus a tracer dose of iodine given as a watery solution of sodium iodide is rapidly absorbed but remains in the blood plasma for a few hours only before some of it is taken up by the thyroid gland the remainder being excreted in the urine. The thyroid makes it into Protein bound Thyroxine (P.B.T) which is discharged into the blood. The thyroxine is broken down in the tissues and part of the liberated iodine returns to the thyroid gland. In hypothyroidism the gland takes up iodine with greater avidity and in this way the cycle is speeded up. The cycle therefore may be used to assess —

- (a) Uptake by the thyroid at standard times
- (b) Urinary excretion at standard times
- (c) Plasma clearance rate
- (d) P.B.T. in plasma.

3 Detection of sites of chemical concentration. After a tracer dose the counter will detect retrosternal goitres or lingual thyroids and in thyroid carcinoma metastases can be recognised. Similarly the injection of fluorescein combined with radio active iodine may enable the clinician to localise a brain tumour in about 80 per cent of cases.

*Its Use in Treatment.*—Isotopes can bring therapeutic doses to diseased areas in one of two ways.

*Mechanical Irradiation.*—Solid isotopes of cobalt and tantalum can be used for external radiation by means of a bomb beam or for interstitial radiation by needle implants. In liquid form radio active gold ( $Au^{198}$ ) in colloidal suspension is used in serous cavities e.g. pleura peritoneum similarly radio bromine contained in a rubber bag can be introduced into the bladder in the treatment of non infiltrating growths of the mucosa.

*Irradiation by Selective Concentration.*—Radio-iodine may be used to produce (1) total destruction of thyroid tissue—this needs a large dose (2) to cure thyrotoxicosis with a much smaller dose and (3) in the treatment of thyroid carcinoma in which the results are somewhat disappointing as less than 20 per cent. take up  $I^{131}$  selectively.

M H E HULBERT

## APPENDIX

### CINE-RADIOGRAPHY

A new method producing a greatly increased intensity of screening illumination with a lower power of radiation has made possible a moving picture film. At present this has been applied to barium meals of oesophagus stomach and duodenum to intravenous pyelograms and cystograms to cholangiography and to the study of defects of the heart and great vessels. The method is in its infancy and intensive research is going on to increase its scope and usefulness.

## CHAPTER VIII

### DISEASES OF THE SKIN

#### INFECTIONS OF THE SKIN

**I**NFECTIONS of the skin are of pyogenic specific or parasitic origin and may be classified as follows —

<i>Pyogenic</i>	<i>Parasitic</i>
Boils	Ringworm
Carbuncles	Scabies
Cellulitis	Tinea Cruris etc etc.
Erysipelas	Favus.
Impetigo Contagiosa	
	<i>Specific</i>
Tuberculous	(a) Bazin's disease
	(b) Ulceration
	(c) Lupus Vulgaris
	(d) Verruca Necrogenica
Syphilitic	(a) Primary
	(b) Secondary
	(c) Tertiary
Gout	
Erythema Nodosum	
Lupus Erythematosus	
Erythema Pernio (Chilblain)	
Molluscum Contagiosum	
Leprosy and other tropical diseases	

#### PYOGENIC INFECTIONS

A Boil or Furuncle is a localised infection of the skin due to staphylococcal invasion of a hair follicle or sebaceous gland, leading to suppuration and local gangrene. Occasionally the inflammation stops short of suppuration and resolution occurs the condition being then known as a blind boil. A fully-developed or ripe boil consists of a central slough (the dead follicle or gland) surrounded by pus and a wall of active granulation tissue.

A boil may occur in any part of the body, but is often in those areas subjected to rub, as the neck in men where the collar rubs.

It is most common on the back and the face. It begins

as a small red thickening which is tender rather than painful and from the centre of which a hair may be seen to protrude. It slowly increases in size becoming conical in shape dusky red in colour painful and extremely tender. At the apex of the swelling a grey white spot appears around which the skin gets thinner until it bursts and pus exudes. Within three to five days the slough separates as a core which is extruded after which the swelling subsides and the cavity granulates rapidly. The surrounding skin needs protection during treatment as satellite boils are likely to appear.

**Treatment**—The blind boil should be left alone as interference may cause suppuration where none would have occurred. Many boils may be aborted and others brought more rapidly to a head by the use of penicillin. The surrounding skin is carefully cleansed swabbed with absolute alcohol painted with mercuriolate and covered with a small square of gauze held in position with elastoplast to avoid the formation of satellite boils. When the slough has separated a small dry dressing will suffice. The practice of applying pure carbolic acid on the pointed end of a match or probe can do nothing but increase the amount of necrosis and should never be employed and a similarly popular practice of squeezing the boil cannot be condemned too strongly as it may be the determining factor in the production of a staphylococcal septicæmia.

**Furunculosis or Recurrent Boils.**—This is an indication of lowered resistance on the part of the patient who should be examined thoroughly to ascertain the cause. Early chronic interstitial nephritis diabetes or other serious organic disease may be present but the common predisposing factor is debility due to overwork nervous exhaustion and lack of a holiday. In some patients however none of these basic conditions are present and tests of immunity resistance opsonic index etc. show a high level of resistance. This type of infection is by a staphylococcus of low virulence often *S. albus* which is characterised by its complete inability to stimulate the body to produce a specific antibody defence. The tendency to recurrence may be most persistent and treatment will often prove difficult as patients are adamant in their refusal to give up their work and go away for a real holiday. The condition is deserving of more serious attention than it usually commands as such dangerous diseases as acute osteomyelitis in children and perinephric abscess and septicæmia in adults are known to have their origins in a simple boil.

**Treatment** consists in the local attention to each boil as it occurs and general therapy to improve the patient's condition. Penicillin will greatly assist the rapid subsidence of each boil but appears to have no influence in preventing recurrence. The combination of sun and salt water cannot be surpassed and if possible the patient should be sent to the seaside. Failing this local infra red and general ultra violet radiation should be employed. A Carbuncle starts as a staphylococcal or rarely as a streptococcal infection of a hair follicle and sebaceous gland or of a sweat gland but whereas in a boil the process remains localised, in a carbuncle it spreads more deeply. When pus ruptures out of a hair follicle it enters



a columnar adiposa along which it follows the path of least resistance in the subcutaneous fat until it reaches the loose connective tissue meshwork beneath the skin. The infection is then able to spread centrifugally and pus tracks up adjacent columnar adipose and so reaches the surface at many points. The central area becomes necrotic and pus and cellular debris ooze from it but as the opening is insufficient for free drainage the infection continues to spread at the periphery beneath the skin and an untreated example will spread over a large surface area. A well-developed carbuncle shows four separate zones (Fig. 94) in the centre is the necrotic area around which is a punctate zone in which beads of pus have reached the surface along the columns of fat surrounding this is a purple zone of subcutaneous pus and lastly an area of inflammatory induration. Carbuncles are commonly seen on the back of the neck they are sometimes associated with diabetes, and for this reason the urine must always be examined. Incorrect diagnosis and imperfect treatment may lead to such an extensive spread of the infection that prolonged illness and death may follow. If the pathology is understood the need for energetic treatment will be readily appreciated.

Perhaps the most consistently dramatic successes of penicillin therapy are seen in the treatment of carbuncles and it is no longer necessary to discuss other methods let one example suffice. An elderly man was seen whose left buttock was the seat of an immense carbuncle. Within twenty four hours of parenteral penicillin his intense pain had ceased at the end of another day the swelling was reduced to one-quarter of its original size and by the tenth day all sloughs had separated and a clean granulating surface remained. The most useful local dressing is penicillin cream and dry gauze.

Should the patient be a diabetic appropriate treatment will be directed to that condition.

**FACIAL CARBUNCLES**—The danger area of the face is bounded by a line drawn from the angle of the mouth to the external orbital process and thence upwards to the hair line. Sepsis of any sort but especially carbuncles in this area is fraught with great danger owing to the possible spread of infection by the angular vein into the cavernous sinus. For this reason facial carbuncles are never incised but intensive penicillin treatment is adopted. Ligature of the angular vein is quite futile moreover it is entirely unnecessary.

Cellulitis and erysipelas have already been described (pp. 26 and 41).

**Impetigo Contagiosa** is of streptococcal or staphylococcal origin and is most commonly seen on the face in children. The cocci gain entrance

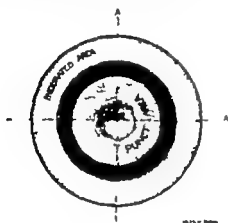

FIG. 94

CARBUNCLE

through an abrasion and form intradermic vesicles filled with a serous exudate which coagulates when the vesicles rupture a yellow crust being formed. The exudation continues at the periphery and the lesion increases in size until contiguous patches meet and coalesce. The infection tends to spread rapidly over the whole face and down on to the neck.

**Treatment**—The crusts must be gently removed by soaking them either in warm sweet oil hydrogen peroxide (3 volumes) or lysol (0.5 per cent) twice daily after which the underlying lesions are covered with aureomycin cream. Great care must be taken to prevent the spread of the infection and in men shaving must be prohibited until the lesions are healed.

### SPECIFIC INFECTIONS

**Gouty Tophi.**—Deposits of sodium biurate are typical manifestations of chronic gout. They may occur in the subcutaneous tissues of the fingers and hand (Fig 95) as well as in joints, bursae and the cartilages of the ear.

**Tuberculous Infections of the Skin.**  
**BAZIN'S DISEASE**, or erythema induratum, affects girls and young women whose circulation is poor. The characteristic nodules appear on the postero-external aspect of the legs but are also rarely met with in the upper limb and on the face. The condition starts as a small nodule beneath the surface of the skin, which gradually becomes thickened and purple in colour. The nodules are firmly fixed in the skin, have ill-defined edges but move freely over the underlying tissues. Their discoloration does not disappear on pressure. Some of the nodules break down exuding a thin serous discharge and later form typical tuberculous ulcers while others become spontaneously absorbed. The lesions are usually bilateral and are much aggravated by cold weather.

**Treatment** is disappointing as relapses are so frequent. Rest in bed and curettage of ulcerated nodules will accelerate convalescence. General treatment will be directed towards the underlying tuberculosis.

**TUBERCULOUS ULCERS** occur as a result of (1) breaking down of a Bazin's nodule; (2) extension from a tuberculous bone joint tendon sheath or bursa; (3) extension from a tuberculous gland; (4) spread of infection at muco-cutaneous junctions; and (5) infection of a skin wound by bacilli from the surface.



FIG. 95

A large gouty tophus of the index finger

*Treatment* usually needs to be directed towards the underlying disease but wherever possible the ulcer should be excised and the wound sutured.

**LUPUS VULGARIS**—The initial lesion is an intradermic nodule varying in size from a pin's head to a small pea. It is soft semi-translucent and brownish yellow in colour and on pressure with a glass slide the typical apple-jelly appearance is seen. A cluster of nodules coalesce to form a lupus patch which spreads by extension at the periphery by the further formation of nodules. The older or central area tends to heal by scar tissue in which new lesions may occur. The infection reaches the skin by lymphatic spread from adjacent mucous membranes or more rarely may be blood borne or implanted from the surface. It attacks both skin and mucous membranes and is usually found on the face around the nose and mouth and on the neck, but it also occurs on the trunk and on the palm of the hand and sole of the foot. It affects children and adults and is a slowly progressive chronic condition which is of little danger to life though locally destructive of tissue. A squamous-celled carcinoma is apt to arise in old lupus scars.

*Treatment* of a single patch consists in excision and suture or grafting if necessary. This is rarely practicable and the best results are obtained from heliotherapy combined with local exposure to X-rays the Finsen quartz lamp or concentrated ultra violet light. The lesions of the mucous membranes must also be treated if a complete and lasting cure is to be achieved. Patients should be kept under observation for many years even after apparent cure.

**VERRUCA NECROGENICA** (Butcher's Wart or Anatomical Tubercle) is due to the direct implantation of tubercle bacilli into the skin and so is usually seen on the fingers hand and forearm. It begins as a papule which extends to form a warty granulating mass on an indurated base, surrounded by a red or purple zone of inflammation.

*Treatment* is excision.

**Syphilitic Lesions** of the skin are met with in all stages of the disease and are described in Chap. V p. 69.

**Erythema Nodosum** is now believed to be a manifestation either of (1) tuberculosis (2) a nodal fever comparable to rheumatic fever (3) an allergic condition or (4) sarcoidosis. The lesions consist of raised indurated nodules oval in shape and of considerable size which are at first red and later purple in colour. They are seen on the legs, often over the subcutaneous surface of the tibia and on the extensor aspect of the feet. The nodules are painful tender and hot and there may be a mild pyrexia. The condition may be mistaken for a deep abscess, cellulitis or even acute osteomyelitis of the tibia but the distribution and clear demarcation of the nodules and the fact that they are often multiple and bilateral should point to the correct diagnosis.

*Treatment* consists in rest and local applications of hot dressings or evaporating lotions.

**Lupus Erythematosus** is characterised by oval or round patches of erythema covered by lamellated scales on the under surface of which are tiny horny plugs which project into the openings of the hair follicles. The lesions tend to heal in the centre leaving a thin

atrophic scar while telangiectases are seen in the active areas. The scaly patches affect chiefly the malar regions of the face and the bridge of the nose producing the so-called butterfly erythema from the shape of the lesion. The disease may cross the mucocutaneous junctions of the lips and nares and attack the nasal and buccal mucous membranes. It affects both sexes between the ages of twenty and fifty years is chronic and difficult to eradicate. It is believed, especially by the continental pathologists to be associated with tuberculosis but the evidence is inconclusive. The patches are slightly tender and give rise to a mild burning sensation. *Treatment* is by application of CO<sub>2</sub> snow and painting with acetone and by oral administration of mepacrine and chloroquin.

**Erythema Pernio** (chilblain) is an erythematous condition of the fingers toes hands and feet due to venous stasis occurring in young people in cold weather. Chilblains appear as raised purple swellings which are tender and irritable and whose surface is often broken by rubbing. They may be largely prevented by the use of thick stockings and gloves and by active exercise. If there is any suspicion of a chilblain starting it may be successfully prevented by the use of this paint night and morning —

Tinct. Iodi  
Pulv. aa. tannici  
Colloclon flex.  
3ft pigmentum

Apply with camel hair brush

3i  
3ii  
ad 3i

Vitamin K and nicotinic acid are useful adjuncts. Sympathectomy has had some striking successes but many cases relapse after the second year.

**Molluscum Contagiosum** is a virus infection in which multiple small rounded nodules occur in the skin. They are raised umbilicated and semi translucent and consist of solid columns of squamous epithelium the central cells of which undergo hyaline degeneration, while others nearer the surface show an atypical keratinisation which leads to the formation of the so-called molluscum bodies. The disease affects the skin of the face neck, hands and scrotum.

*Treatment* consists in scraping or excision.

Leprosy has already been described (p. 41).

Parasitic Diseases of the skin have little interest to the surgeon and they will be found described in textbooks of medicine.

**Indelible Pencil Lesions** of the skin of the fingers are becoming more widely recognised in this country though their incidence is higher in America. A small point of pencil lead containing an aniline dye having been implanted, its slow absorption leads to a chronic progressive necrotic process with either (1) a discharging sinus (2) a small profusely granulating wound or (3) a necrotic ulcer (Fig. 06). *Treatment* consists in radical excision.



FIG. 06

Indelible pencil lesion

## GROWTHS AND CYSTS OF THE SKIN

A **Callosity** is an area of hypertrophy of the skin with marked thickening of the horny layer due to prolonged pressure. It is commonly seen in the palms of the hands of manual workers, the soles of the feet in town dwellers and on the heads, shoulders and backs of certain workmen e.g. Covent Garden Smithfield and other porters of like occupation.

A **Corn** differs from a callosity in having a central hard core which grows downwards causing pressure atrophy of the papillae of the corium. In this way a conical depression is formed around which the cuticle hypertrophies and a hard avascular area projects from the surface. As a result the causative pressure is intensified and a vicious circle leads to a gradual increase in the size of the corn. They are very commonly seen on the toes where they are due to the pressure of ill fitting shoes. Two varieties are described—hard and soft corns.

THE **HARD CORN** is found on the outer surface of the little toe, the inner surface of the big toe and over the extensor surface of the proximal interphalangeal joints of the second, third and fourth toes (especially in conjunction with hammer toes). It forms a small raised conical swelling with a brown depressed centre and is exquisitely tender on pressure unless carefully tended. Infection sometimes spreads in beneath the corn and suppuration occurs with swelling and great pain. This may lead to sloughing and spontaneous cure of the corn but on the other hand the pus may track deeply and infect the subjacent bones or joints.

THE **SOFT CORN** occurs in the moist skin of the web between the toes where the hypertrophied epithellum becomes white and sodden.

*Treatment* consists in removing the source of pressure by obtaining properly fitting shoes. The corn can be kept painless by careful and regular paring away of the projecting hypertrophied skin without producing bleeding. An attempt often unsuccessful to destroy the conical core can be made by painting the area daily with the following—

	R	Ac. salicylic	gr	℥
		Extr. cannabis Indica	gr	xxv
		Collodion flex	ad	℥i
Or	R	Ac. salicylic	gr	xxv
		Ung. resorcin (2 per cent.)	ad	℥i

Soft corns respond most readily to resorcin ointment (2 per cent). It is rarely advisable to excise corns as the scar tends to become thickened and tender but intractable soft corns may be treated in this way. Large hard corns on the outer side of the little toe which cannot be kept painless by paring are most suitably dealt with by amputating the little toe at the metatarso-phalangeal joint.

**Papillomata** occur as two types—(a) warts and (b) true new growths. A **WART** is probably never truly neoplastic but due to a virus infection. One or more may occur on the fingers and hands of young people varying in size from a pin's head to an inch in

diameter and having a rough surface apparently composed of three or four horny centres. Multiple warts are also seen on the penis and vulva as large soft and vascular masses in association with gonorrhoea (p. 63). Many paints and pastes are advised in the treatment of warts but the simplest and most effective method of getting rid of single ones is by the use of carbon dioxide snow or diathermy. Multiple ones are best treated by a gauze dressing soaked in Milton lightly bandaged in position every night. Fourteen to twenty applications will be required, but success is assured.

TRUE PAPILLOMATA are either pedunculated or sessile their surface being either smooth villous or nodular. Some of them are pigmented. The skin around them is normal and the lymphatic glands draining the area are not affected. These tumours may safely be left alone provided the patient consents to regular supervision but if they are subjected to pressure or friction or if they have shown recent signs of active growth they should be excised and thus especially holds true of the pigmented type. Large tumours can be treated by X rays, radium or diathermy or by excision and skin grafting.

Angiomata occur as capillary and cavernous haemangiomata and are described on p. 114.

Dermoid Cysts are congenital in origin and occur only in certain situations corresponding to lines of fusion of embryonic cutaneous surfaces. They are seen commonly in the midline and at the outer angle of the orbits usually being clinically present at birth. They grow slowly and have a loose attachment to the surrounding structures but not to the skin itself. They should be excised.

AN IMPLANTATION DERMOID (Fig. 97) is traumatic in origin a small island of squamous cells being carried into the subcutaneous tissues by some blunt instrument e.g. the blunt end of a needle (into the fingers of seamstresses). The cells continue to grow forming a cyst lined by squamous epithelium and secreting keratin. The fingers, hands and wrists are the areas usually affected. The cyst should be excised.



FIG. 97

An implantation dermoid cyst of the hand.

Squamous-celled Carcinoma of the skin (Fig. 98) may be seen in any part of the body and is frequently associated with prolonged chronic irritation, of which the following examples may be quoted: cancer of the scrotal skin in chimney sweeps cancers in paraffin.

and X ray workers and those developing in long-standing imperfectly healed scars in lupus patches in chronic ulcers and sinuses and in certain syphilitic lesions such as leukoplakia. Clinically the growth may first appear as a raised indurated warty nodule which gradually spreads in the skin and into the underlying tissues (Fig 99). Eventually the surface epithelium breaks down and a typical ulcer results with its raised everted edges and its indurated base. In some cases the growth remains papillomatous in type with but slight surface ulceration whilst others e.g. on the lips develop into a densely fibrous ulcer with little or no overgrowth. The lymph glands ultimately become involved being hard and fixed but there is no marked enlargement unless a heavy secondary infection is present.



FIG 98

Squamous-celled carcinoma of the hand.

Treatment consists in excision of the growth or X ray therapy.

**Rodent Ulcer (Basal-celled Carcinoma)** occurs in both sexes after the age of 40

years and the majority are seen on that part of the face above a line joining the angle of the mouth to the external auditory meatus, particularly upon the lateral surfaces of the nose near the inner canthus of the eye and on the cheek below the lower lid (Figs 100 and 101). It is thought to arise from either the basal layers of the epidermis the sebaceous or sweat glands or the hair follicles and it spreads by infiltration in the skin and into the underlying tissues. It appears first as a small raised hard nodule and many weeks or months may elapse before ulceration occurs. The ulcerating rodent is apt to be mistaken for a squamous-celled carcinoma but its edges are not so markedly everted and they are surrounded by a narrow zone of raised and thickened skin which is infiltrated but not yet ulcerated by the growth. In addition areas of attempted repair may be seen in the centre or in the edge of the ulcerating area. The slow progress of the lesion, its long history and the complete absence of lymph gland involvement distinguish it from the squamous-celled tumour. In its later clinical course a rodent ulcer tends to fall into one of two groups: the superficial and the penetrating. The superficial rodent is of very slow growth, spreads chiefly in the skin and subcutaneous tissues and does not infiltrate the deeper structures. The penetrating type not only destroys the skin but slowly and inevitably erodes the underlying tissues including bone in such a manner that the most terrible deformities result in neglected cases before death occurs from intercurrent disease.



FIG. 100

Squamous-celled carcinoma of the skin of the lower eyelid.

*Treatment*—In spite of its slow growth a rodent tumour should be removed at the earliest opportunity, because eradication of the



FIG. 100

Rodent ulcer just beneath the inner canthus.



FIG. 101

Rodent ulcer on the malar region in front of the ear showing pre-ulcer stage.

penetrating variety is difficult and if incomplete recurrence of the growth is of a more rapid and virulent type. This characteristic led surgeons at the beginning of the modern surgical era to apply to rodent ulcers the label *Noli me tangere*. The recognition of the pre-ulcerative stage is therefore of the utmost importance. The choice between removal by complete excision and treatment by X rays will often depend upon the vulnerability of adjacent structures to the latter. Either is equally satisfactory in early cases. For the inoperable penetrating ulcers X rays and radium should be tried, but both may result in an increase in the rate of growth of the deeper parts of the tumour. Eventually nothing remains except the prevention of sepsis as far as possible.

**Melanoma.**—A BENIGN MELANOMA, or Pigmented Mole is one of the commonest congenital abnormalities of the skin, consisting of a small soft fleshy tumour which is either flat slightly raised or pedunculated brown in colour and occasionally covered with hair.

These tumours usually continue unchanged throughout life but occasionally one may suddenly take on rapid growth and become malignant. The benign melanomata need no treatment unless in an area constantly exposed to pressure or friction (e.g. on the shoulders beneath the strap of the braces) or possibly for cosmetic reasons when they should be excised.



FIG. 102

Large melanoma in the middle of the back. Patient alive and well, married, with two children, twelve years after removal.



**Adenomas of the Sebaceous and Sweat Glands** occur in the scalp as slowly growing firm reddish tumours which may ulcerate. They should be excised. Another cystic adenoma rarely found in the scalp is known as the *epithelioma adenoides cysticum*.

**Rhinophyma** is a hypertrophic condition of the skin of the nose in elderly men due to blocking of the sebaceous ducts. This is followed by a low-grade infection with fibrosis and thickening of the skin. A large bulbous and pendulous mass results (Figs. 106 and 107) covered by purple skin with the typical *peau d'orange* appearance.

**Treatment** consists in carefully removing slices of the hypertrophied skin until the nose has regained its normal shape after which the raw area is rapidly covered over by newly formed epithelium from the cut ends of the ducts.

## VASCULAR AND NEUROPATHIC AFFECTIONS OF THE SKIN

**Erythema ab Igne** is a condition of blotchy pigmentation of the skin in front of the legs due to prolonged exposure to heat and has become more common since the more general use of gas and electric fires. No treatment is possible.

**Trophic Ulcers** occur in the skin owing to malnutrition and defective sensation in lesions of the central nervous system (lower motor neurone type) e.g. *transverse myelitis*, *tuberculous myeloma* and infantile paralysis and in injuries and diseases of the peripheral nerves. They may follow slight trauma e.g. abrasions or bruises as a result of which the surface epithelium is shed and a shallow ulcer with irregular edges and anemic sluggish granulations develops. It usually proves resistant to treatment but stimulating lotions and the infra red lamp should bring about healing provided the ulcer is carefully protected. Zinc peroxide cream (40 per cent free oxygen) or penicillin cream often induces rapid healing.

**Perforating Ulcers** are also of trophic origin occurring most commonly in *tuberculous* on the soles of the feet and on the borders of the great and little toes. The condition usually starts with a hæmorrhagic effusion beneath a callosity under the ball of the big toe. The thickened skin is shed and an indolent ulcer is formed which penetrates into the underlying tissues and finally erodes the metatarsophalangeal joint and bones. A perforating ulcer has a long narrow sinus with no sign of repair white sodden epithelium is heaped up around the opening and there is a slight discharge. The condition is *painless* throughout.

**Treatment** should be directed to the underlying cause. Local scrapings or applications are useless and an amputation may be necessary.

**A Bed sore** is a particular type of trophic ulcer occurring in paralysed or bed ridden patients in areas subjected to continual pressure e.g. the sacral region of the back. An ulcer forms very rapidly and may penetrate to the bone. It is clean punched out,

purple in colour devoid of granulation tissue and continues to progress as long as the pressure continues

*Treatment* is essentially preventive but even the most careful nursing will not always succeed in avoiding it. However the use of air rings air or water beds careful and assiduous inunctions and massage should prevent them. When they do occur all pressure must be removed, absolute asepsis maintained and the cavity treated with penicillin or zinc peroxide creams. Biers suction glasses and the infra red lamp. They are best dressed with firm elastoplast strapping.

## AFFECTIONS OF THE NAILS

The growth and appearance of the nails depends upon their beds being normal and healthy. A nail that becomes separated from its bed will die and be cast off but if the bed is healthy a new nail will grow to perfection. Injuries to the fingers sometimes result in hæmorrhage beneath the nail which is subsequently lost. In these cases the nail should be maintained in position as long as possible in order to protect the bed and prevent pain and deformity of the new nail.

Infections of the nail and nail bed (paronychia) will be dealt with in Chap. XIV.

*Onychogryphosis* is a condition of overgrowth of the nail of the big toe due to chronic infection following lack of care and cleanliness. The nail grows forward, becoming thickened, ridged and curved and eventually comes to resemble a ram's horn.

*Treatment* consists in removal of the nail and complete ablation of the nail bed and root.

*Ingrowing Toe-nail* also occurs commonly in the big toe and is due to two factors pressure from tight shoes stockings and socks and careless cutting of the nail. Toe nails should be cut with a straight and not a curved edge and they should project beyond the margin of the cuticle. Ingrowing toe nails develop because the sharp edge is forced into the cuticle and the resulting ulcer forms abundant granulation tissue which overlaps the nail.

*Treatment* in the early stages consists in trimming the nail, curetting the granulations iodine baths and hot fomentations for forty-eight hours. In the later stages Watson Cheynes operation gives the best results. A wedge of tissue is removed consisting of a strip of nail its underlying nail bed and the contiguous skin fold. The skin flap is sutured alongside the cut edge of the nail and no raw area is left. It is rarely if ever necessary to remove the whole nail (Fig. 108).



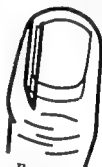

FIG. 108.  
Incisions for the removal of an ingrowing toe-nail.

extends upwards through the muscles of the thenar eminence. It is continued under the annular ligament to reach the anterior surface of the pronator quadratus. At the wrist it is called the radial bursa but actually it is simply one continuous tendon sheath. There is not supposed to be any communication between the two bursae but it is present in so many hands that it may be considered a normal variation. There is also a wide variation in the anatomy of the sheaths e.g. the ulnar and radial bursae may have no connection with the sheaths of the little finger and thumb and the ulnar bursa may consist of two three or four separate tubes beneath the anterior annular ligament. The commonly accepted arrangement is shown superimposed on an X-ray photograph which illustrates their extent (Figs 111 and 112).

The *fascial spaces* of surgical importance are the middle palmar and the thenar spaces. Their extent and relations are as follows (Fig 113) —

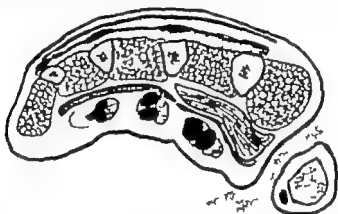

Fig 113

Transverse section of hand showing in the palm middle palmar space in red, thenar space in blue synovial sheaths in green; on the dorsum subaponeurotic space in red subcutaneous space in blue

#### 4 THE MIDDLE PALMAR SPACE

Anteriorly it is covered by skin palmar fascia superficial palmar arch the flexor tendons of the little ring and middle fingers, and a fibrous sheet immediately behind the tendons.

Posteriorly a fibrous sheet separates it from the deep palmar arch and the interosseal muscles.

Ulnar side a fibrous membrane separates it from the hypothenar muscles.

Radial side a strong fibrous septum is attached to the ridge on the shaft of the middle finger and divides it from the space.

Distally it extends to the level of the flexor digitorum profundus but sends three prolongations along the lumbricals.

Proximally it sends a fine process to the pronator quadratus.

Between the thumb and the index finger.

Extends to the level of the flexor digitorum profundus upwards behind the skin deep.

skin deep

It is attached to the ridge on the shaft of the middle finger and divides it from the space.

flexion crease in the little ring and middle fingers.

metacarpal to reach the

thenar

term "whitlow" too often conveys the impression of a trivial infection and no infection in the hand can be considered trivial leading as it may to death or a useless hand. The poor standard of treatment of these infections is due to a lack of exact appreciation of their anatomy and pathology and to this the use of the term "whitlow" has definitely contributed.

### INFECTIONS OF THE DISTAL SEGMENT OF THE FINGERS

**Distal Pulp Infections.**—These usually follow the most trivial injuries such as pricks by a pin needle wood splinter or rose thorn or by needles or spicules of bone in surgical operations and post mortem examinations but in a certain number of cases the infecting organisms gain entrance through the ducts of the sweat glands without injury. The infection is usually staphylococcal in origin and starts in the fat of one of the compartments of the distal segment. Owing to the peculiar anatomy of the closed pocket a rapid rise in tension occurs and if this is not relieved the soft tissues of the finger pulp become necrotic and the infection spreads through all the compartments and further the periosteum is involved and an osteomyelitis of the phalanx results. Delayed treatment may also lead to acute tenosynovitis and fascial space abscesses in the palm. Symptoms arise within a few hours of the injury the patient becoming aware of a soreness or pricking sensation in the end of the finger. This rapidly progresses to a severe throbbing pain which prevents either sleep or rest. In the early stages the site of injury becomes swollen and tender and within twelve to twenty four hours the whole of the distal compartment is tensely swollen and very tender. Later this tenseness gives place to induration and eventually an area of fluctuation appears. The middle and proximal segments and even the dorsum of the hand may become swollen but there is no tenderness in these areas. The temperature is raised to 100 or 101 F and the patient is tired from pain and lack of sleep but there are no signs of constitutional involvement.

The only error in diagnosis is provided by acute lymphangitis but in this condition there is tenderness throughout the swollen area red lines of lymphangitis are seen in the forearm and there is never the same induration in the distal pulp.

**Treatment** consists in early incision. If this is withheld till fluctuation is evident the patient has been compelled to suffer needless pain and to run the risk of necrosis of the phalanx or of the more serious complications such as tenosynovitis or space abscesses in the palm. In the early stages when the swelling and tenderness are localised an incision over the point of maximum tenderness will suffice but it is unusual for the patient to come for advice until the whole distal pulp is involved. The anatomical arrangement of the open pocket is such that a median incision on the flexor surface can leave a scar on the tactile part of the finger. A lateral incision opens the pocket more satisfactorily and if one is made on each lateral surface

through-and-through drainage is obtained. In advanced cases the pocket should be laid open by uniting the lateral incisions by a cut over the tip of the finger (Fig 115) or better still, by Iselin's semi-horseshoe cut (Fig 116). Penicillin and sulphadiazine will hasten resolution and healing.



A



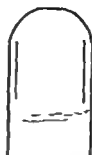

B

FIG 115

Incisions for distal pulp abscess. A, single lateral incision—the dotted lines mark the extent to which the fibrous septa are divided; B two lateral incisions for more advanced cases.



FIG. 116

Iselin's semi-horseshoe incision.

**Paronychia** is a staphylococcal infection around the edge of the nail arising from an infected hangnail. At first there is a red swollen and tender area localised to one side of the cuticle, but many patients allow this to spread until there is a raised red and puffy collar around the nail. There is a general lack of appreciation of the pathology of this condition. The pus is not between the skin and the nail root but between the nail root and the nail bed. If the acute stage is inadequately drained a persistently recurring chronic paronychia results.



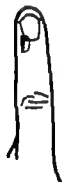

A



B

FIG 117

Incisions for paronychia.

A is for early localised types, and B the more usually employed method.

**Treatment** in the early stages consists in an incision in the skin at the site of the infection to expose the nail root on that side and a small segment is removed (Fig 117 A). When the infection has spread around the nail two parallel cuts are made so that a flap of skin can be dissected off the nail root (Fig 117 B). One blade of a pair of fine-pointed scissors is pushed beneath the nail which is so divided that the nail-root is lifted off its bed and removed, while the exposed nail remains firmly in position on its matrix. A strip of rubber tissue is laid across the infected area and the flap replaced. The drain

is removed in thirty-six hours and the incisions heal rapidly. As the new nail grows a narrow slot of matrix is exposed and in this way the long and tedious convalescence after a complete nail removal is avoided.

## ACUTE SUPPURATIVE TENOSYNOVITIS

The tendon sheaths in the fingers and hand (Figs 111 and 112) become infected in two ways. They may be opened in severe crushes or lacerations and infected by direct implantation or they are secondarily involved in conditions such as distal pulp infections or acute lymphangitis in each of which the organisms are carried to the sheath by the lymphatics. The synovial membrane becomes acutely inflamed and the sheath is distended with pus. If the tension is not relieved by incision the pus ruptures into the fascial spaces of the palm or into the deep planes of the forearm the synovial membrane being destroyed and the vitality of the tendon imperilled. As a result the function of the hand is seriously diminished either by the loss of the tendon or by its adhesion to the sheath. In many cases the infection is streptococcal in origin, and during dressings of the wound it is important to avoid introducing staphylococci as well.

- The symptoms and signs are
- 1 Throbbing pain in the affected area
  - 2 Symmetrical enlargement of the whole finger
  - 3 Exquisite tenderness over the course of the sheath
  - 4 Great pain on full extension of the finger
  - 5 Moderate flexion at all joints

The clinical picture will include the primary infection to which the tenosynovitis is secondary the onset being marked by a spread of the local signs and a marked deterioration in the general condition of the patient. The swelling is not confined to the affected finger but spreads on to the dorsum of the hand and into the proximal segments of the neighbouring fingers and in neglected cases it will also affect the forearm. There is some tenderness over all the swollen area but along the course of the sheath even gentle pressure cannot be tolerated. The finger at rest is held in semi flexion at all joints and if an attempt is made slowly and gently to straighten it the patient submits with some anxiety until full extension is approached and then the pain is so great that no further manipulation is permitted. This picture applies to all five digits but in the thumb and little finger the infection will probably extend into the bursa. In this event the area of exquisite tenderness corresponds to the surface marking of the bursa concerned and the hand becomes greatly swollen especially on the dorsum. A raised temperature rapid pulse rate and rigors indicate the severity of the infection.

*Treatment of the Index Middle and Ring Finger Sheaths*—If an early diagnosis has been made a small transverse incision is placed over the palmar diverticulum of the sheath. Its exact position is shown in Fig 118. In a bloodless field the distended sheath is quickly recognised and a small incision is made into its apex. A very fine rubber or urethra catheter is inserted into the catheter to be under the sheath. A solution of penicillin is now run in until the reflux is clear. The tube can be fixed in position with a fine stitch and the wound

dressed. Penicillin solution is instilled every three hours via the tube. Parenteral and oral chemotherapy is given as well.

Only in patients in whom a delay in making a correct diagnosis has occurred will it be necessary to open the sheath by the older methods (Fig 118).



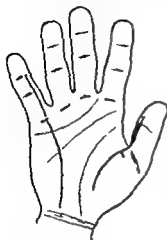

FIG 118

The small transverse incision opens the palmar circulation to the index, middle and ring fingers for irrigation with penicillin solution via a ureteric catheter. Similar incisions are made on the thumb and little finger. Incisions for opening the ulnar and radial bursa are also shown. In neglected cases the ligamentous sheaths will have to be opened in their whole length.

Similar procedures are adopted for the little finger and thumb, but in these a delayed diagnosis leads to the spread of infection throughout the ulnar and radial bursae. Sites of incisions are shown in Fig 118.

If the ulnar bursa is already full of pus an incision will have to be made in the palm. The incision to open the sheath of the flexor longus pollicis must stop one thumb's breadth from the lower border of the anterior annular ligament to avoid damage to the branches of the median nerve which supply the intrinsic muscles of the thenar eminence. Should the long flexor be lost the short flexor remains (Fig 118).

The best position for the fingers after these incisions is semi flexion at all joints, but if the sheath has been opened in its whole length this position may encourage prolapse of the tendons and this must be prevented by keeping the fingers extended for the first seven days.

The functional results of suppurative tenosynovitis are very bad indeed. In late cases no patient recovers full 100 per cent movement. The use of penicillin by the methods here advocated has led to greatly improved results but only if an early diagnosis has been made. Unhappily the antibiotics have given an entirely false sense of security to those imperfectly skilled in their use. It cannot be too strongly stated that an exact diagnosis must be made before antibiotics are used. Their haphazard use has done great harm.

### ABSCESSSES IN THE PALM

The Collar stud Abscess is situated in the distal part of the palm at the base of the fingers. The skin is greatly hypertrophied in this area in all manual workers and in the professional or leisured classes unaccustomed rough work will raise blisters which will be followed by thickening of the skin. If a staphylococcal infection is introduced beneath this thickened skin pus cannot penetrate to the surface with ease and tracks through the digital divisions of the palmar fascia to reach the web between the fingers. A bilocular abscess is thus formed, one loculus lying beneath the skin and the other deep to the palmar fascia (Fig 119). This collar-stud abscess is a minor

infection but becomes important because the pus can so readily involve the fascial spaces in the palm and the tendon sheaths.

*Clinically* there is a painful swelling in the distal part of the palm around a callosity at the base of the adjacent fingers and this spreads

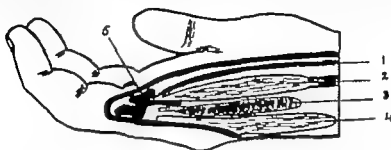

FIG. 110

Section of the hand showing "collar-stud" abscess: (1) palmar fascia; (2) flexor tendons with lumbrical; (3) middle palmar space; (4) interosseous muscle; (5) abscess.

on to the dorsum of the hand. Tenderness is localised to the swollen area in the palm.

*Treatment* consists in a transverse incision over the swelling half way between the skin of the web and the distal palmar crease. After the pus from the superficial pocket has been evacuated careful search is made for the opening into the deeper pocket which is adequately exposed and drained. The danger lies in the belief that the first gush of pus justifies no further exploration and this results in the retention of pus in the deep pocket and its spread into more important structures in the hand.

**Fascial Space Abscesses.**—Infection reaches the middle palmar and the thenar spaces from many sources and in difficult cases its origin may provide the clue upon which the final diagnosis is based. The routes of infection are tabulated below —

Middle Palmar Space	Thenar Space.
1 Pulp infections of little, ring and middle fingers.	1 Pulp infections of index finger and thumb.
2 Little-finger tendon sheath.	2 Index finger tendon sheath.
3 Ring finger tendon sheath.	3 Tendon sheath of thumb.
4 Middle-finger tendon sheath (usually).	4 Middle-finger tendon sheath (occasionally).
5 Lumbrical canals of little ring and middle fingers.	5 Lumbrical canal of index finger.
6 Ulcer burna.	6 Radial burna.
7 Lymphatic spread.	7 Lymphatic spread.
8 Direct puncture.	8 Direct puncture.
9 Late spread from thenar space.	9 Late spread from middle palmar space.
10 Osteomyelitis of little ring and middle metacarpal.	10 Osteomyelitis of metacarpals of index and thumb.

*Symptoms and Signs*—This table shows that space abscesses are secondary to infection elsewhere in the hand and they appear as complications of the primary condition. It is probable that one or



more incisions have already been made and that the local and general conditions have steadily got worse. The diagnosis is not easy as the whole hand is swollen more particularly on the dorsum. The temperature ranges between 100 and 104° F. and the patient is exhausted by pain and lack of sleep. The cardinal signs are (1) The type of swelling and (2) the area of tenderness. In middle palmar space

FIG. 120

Incisions for middle palmar space abscess. Two vertical ones as recommended by Kana et; transverse in distal crease as advised by the author



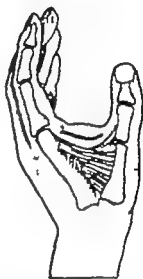

FIG. 121

Incision for thenar space. It should run parallel to and immediately distal to the lower margin of the first dorsal interosseous muscle

abscess the dense palmar fascia prevents any considerable swelling in the palm but nevertheless it is sufficient to convert the normal concavity of the palm into a slight convexity and further the swelling is extremely tense. In thenar-space abscesses the thin fascia yields readily and the ballooning of the thenar eminence is characteristic. There is tenderness over the whole hand but it is severe over the exact area of the surface marking of each space.

*Treatment of the Middle Palmar Space Abscess*—An incision is made in the distal palmar crease and the flexor tendons of the ring finger identified. Behind these is introduced the tips of a pair of artery forceps which on being opened afford drainage to the pus. A wick of rubber tissue completes the operation (Fig. 120).

The *thenar space* is best approached from the dorsum. The incision is shown in Fig. 121. It follows the lower border of the first dorsal interosseous muscle. The lower margin of the adductor transversus pollicis is identified and a blunt pointed pair of forceps is passed around

this muscle. Drainage is established by a wick of rubber tissue. In all these cases general penicillin therapy now forms part of the routine treatment.

### THE SPREAD OF INFECTION INTO THE FOREARM

The forearm becomes involved in lymphangitis and in those septic hands in which treatment has been inadequate or too long delayed

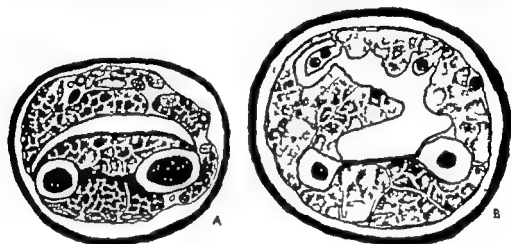

FIG 122

Cross-section of forearm showing forearm space.

A, 3 in. above wrist. B, Mid forearm.

Pus tracks from the hand either by rupturing out of the proximal limits of the ulnar and radial bursae above the wrist or by following the upward prolongation of the middle palmar space. These routes lead to a similar space between the flexor profundus tendons and the pronator quadratus (Fig 122). The lower part of the forearm becomes



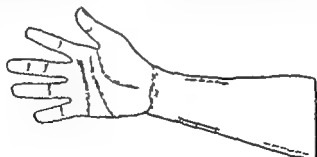

FIG 123

Incisions for deep forearm space. Continuous line shows usual one. Interrupted lines those for advanced cases.

swollen tense and tender. Access to this space is obtained by an incision along the inner surface of the forearm opposite the anterior surface of the ulna. It starts 1 in proximal to the styloid process and extends for 3 in upwards (Fig 123). The attachment of the deep fascia

to the bone is incised and a finger introduced between the tendon and the pronator quadratus. If necessary a similar incision on the radial aspect can be made to provide more free drainage.

### ACUTE LYMPHANGITIS

Acute Lymphangitis is almost invariably streptococcal in origin the organisms being introduced by a trivial prick usually in the distal segment of the finger. The condition is essentially an infection of the lymphatic vessels and in the early stages no extra-lymphatic inflammation occurs and no pus is formed. The lymphatic plexus being infected the process spreads rapidly through the normal lymphatic capillaries enters the lymph vessels of the forearm and finally reaches the epitrochlear and axillary glands. Locally a diffuse red swelling results and within a few hours red lines can be seen running up the forearm. These are the infected lymph vessels to which the process is for a time confined. Later the infection spreads into and outside the lymphatic capillaries and the red lines become wider and finally fuse in a broad red and swollen area. Soon the whole hand is swollen, the skin is red, tense and shiny and small vesicles appear especially upon the dorsum. If the condition does not resolve the brawny swelling spreads up the forearm and arm the vesicles fuse to form large blisters the colour of the skin changes to a dark blotchy purple and abscesses begin to develop locally in various parts of the hand or the tendon sheaths become involved. The more virulent type of lymphangitis leads to a general septicæmia and death within a few hours. Kanavel classifies this condition as follows —

- 1 Acute lymphangitis without local complications. The swelling is localised to the finger and hand there are the red lines in the forearm and the temperature is about  $102^{\circ}$  to  $103^{\circ}$  F. The condition subsides as rapidly as it arose.
- 2 Acute lymphangitis with local complications. In this group a small abscess develops at the site of infection after the lymphangitis has subsided.
- 3 Acute lymphangitis with septicæmia and associated with severe secondary lesions e.g. space abscesses or tenosynovitis.
- 4 Acute fulminating lymphangitis with a virulent septicæmia ending fatally within forty-eight to seventy-two hours.

The clinical picture in the first few hours is of great importance because the original site of infection is frequently the end of the finger and the condition may be mistaken for a distal pulp abscess. The onset in both is similar in that a trivial prick is followed after a few hours by discomfort in the finger-end. In lymphangitis the swelling of the pulp is slight and generalised and it spreads up the finger and on to the dorsum of the hand. This swelling in the distal compartment never becomes so tense as in a pulp abscess and the tenderness is far less severe but is present over all the swollen area. Red lines will be soon in the forearm and the high temperature and possibly rigors suggest the presence of a lesion more serious than a distal pulp abscess.

The differential diagnosis between the two conditions is of paramount importance for the pulp abscess demands early incision and drainage whereas in acute lymphangitis an incision may convert a mild case into a fatal one. They are contrasted in tabular form below.

## DIFFERENTIAL DIAGNOSIS

	Distal Pulp Abscess.	Acute Lymphangitis in Finger-end.
Cause	Slight injury—prick, etc.	Slight injury—prick, etc.
Earliest sign	Tense discomfort with throbbing.	Discomfort no throbbing.
Swelling—		
Early	Tense swelling moderate.	Swelling slight not tense.
Late	Marked; red, tense, and shiny.	Moderate; not tense or shiny.
Spread	Up finger and on to hand.	Up finger and on to hand unexpectably marked.
Tenderness	Over infected pulp only; marked.	Over the whole swollen area moderate only.
Red lines	Absent.	Present.
Constitutional signs	Mild.	Marked.

*Treatment* is local and general. The patient is kept in bed and a Bier's bandage is placed around the arm just below the axilla and may be safely left for six hours and re-applied after one hour's interval. The upper extremity from the tips of the fingers to the upper part of the arm is swathed in a linseed poultice and splinted with large quantities of wool. This is renewed every three hours. It cannot be too strongly emphasised that an incision can do nothing but harm by opening up unaffected lymphatics and allowing infected lymph to enter them by which means the area of absorption is greatly increased. General treatment is directed towards elimination of toxin and the reinforcement of the patient's natural defences. Absolute rest and full nursing attention must be enforced and free diuresis and copious evacuations from the bowels obtained. The patient's strength is maintained by highly nutritious and easily assimilable food.

The cases which progress to severe constitutional involvement become very gravely ill, and some of these patients will die within forty-eight or seventy-two hours without responding to anything that is done for them. Others succeed eventually in overcoming the septicæmia after a long illness in which local complications in the hand and forearm arise and need surgical treatment.

Chemotherapy has revolutionised the treatment of severe streptococcal infections of which acute lymphangitis is one of the most dangerous examples both penicillin and sulphadiazine giving dramatic improvement in most cases. A blood transfusion also is of the utmost value and a suitable donor should be kept on call. One of the gravest problems is the management of the restlessness and delirium which characterise septicæmia. Quiet and sleep must be obtained but

morphia is dangerous in these conditions yet it may be the only drug to take effect. Finally a strict watch must be kept for metastatic collections of pus particularly those in the plural cavities.

### GENERAL TECHNIQUE IN TREATMENT

The incisions and details of treatment have been described in each section but certain general considerations are of importance.

1. **Anæsthetic.**—Gas and oxygen or general anæsthesia is required but in mild localised lesions nitrous oxide alone may suffice. It is never justifiable to use a local ethyl chloride spray.

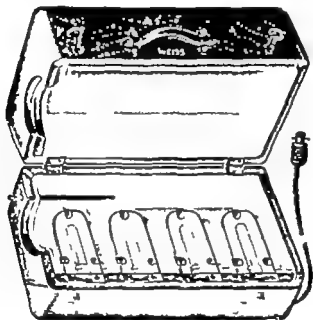

FIG. 124

The author's special radiant-heat box for the treatment of infected fingers. (H. C. C.)

**B A Tourniquet** should always be used preferably the arm compressor of a sphygmomanometer.

**C Incisions** are made to relieve tension and afford drainage. No incision must be made until the operator has decided exactly where the pus is situated. No incision should ever be made on the dorsum of the hand until every other possible site has been eliminated.

**D Drainage Tubes** should be avoided and rubber tissue used.

**E Fomentations** should not be used. Gauze impregnated with penicillin cream is lightly laid in the wound and a copious but very loose dressing of wool applied.

**F Baths of Iodine** (1 dr. of the tincture to 1 pt. of water) at 110° F. are useful in clearing up the infection only in gross infections, but baths and wet dressings should be reduced to a minimum. Baths of warm dry air are even better and a special radiant heat box for the hand will be found of great service (Fig. 124). As soon as the

wound has begun to heal infra red treatment should replace the radiant heat

**G Active Movements** should be begun at once and for this reason dressings should be reduced to a minimum and no tight bandaging allowed. Patients will find that these movements are easier and less painful if performed while the hand is in the wet or dry bath. If such movements are constantly practised no stiffness in the joints will remain.

**H Elevation** of the limb is of the greatest importance to encourage the flow of lymph towards the axilla.

### AMPUTATIONS IN THE HAND

An injured person who has suffered the loss of part of the finger or hand, has every right to expect a comfortable and painless result yet records of insurance companies contain far too many examples of painful amputation stumps as well as of crippled useless fingers which would have been better amputated many months previously. For these unhappy results our profession must bear a heavy responsibility. Before considering different amputations at varying levels in each finger it will be useful to study certain general principles which must be followed if good results are to be obtained.

1 Let every decision be governed by the thought of ultimate function not by appearance or a slavish adherence to the old doctrine of 'save all you can'.

2 The bone end must be covered with good skin without tension. Good skin is defined as being as thick as possible with a lining of subcutaneous fat and having a perfect blood supply.

3 The scar should never be terminal.

4. It should never be on the palmar surface unless absolutely unavoidable.

5 It must always be so placed as to avoid pressure points.

6 Bone section gives better results than disarticulation through interphalangeal joints. If the head of either middle or proximal phalanx be conserved a bulbous stump is left and this is never really comfortable. This does not always apply to the metacarpo-phalangeal joints in which the metacarpal head is of use in the hands of heavy manual workers.

7 Theoretically bone section should not be performed in the presence of sepsis. The use of sulphathiazole—both locally and orally—and of penicillin has largely abolished the risks and complications so that to-day this objection is no longer valid.

8 End bulb neuromata are less frequent than is commonly supposed. They are nevertheless responsible for a considerable amount of disability. They can be prevented by a careful identification of each nerve which is ligated high up and then injected with 5 minims of absolute alcohol above the ligature.

9 While it is desirable to preserve as much as possible and to refrain



FIG 125

Sites of election for bone section in amputations. Saw cuts through white areas leave unsatisfactory stumps. The ring finger corresponds to the middle, and the little to the index finger. As much of the thumb as possible is to be saved.

from amputating without sufficient cause it is better to amputate a finger than to retain a source of pain and an impediment to useful function. If a decision to amputate be taken enough bone must be sacrificed to ensure a good covering. Amputations involving the hand itself require much more careful consideration while the thumb must be preserved. Fig 123 shows the relative importance of bones in this connection.

### AMPUTATIONS OF THE THUMB

Although the old doctrine of "save as much as possible" has been abandoned as a general principle in favour of amputating with a view to achieving the best possible functional result in the thumb it remains of paramount importance. The thumb is practically equal in use and power to the other four fingers taken together and even very short stumps are of great value provided there is any hand left with which the thumb can act in opposition, so that provided the general principles enumerated above are fulfilled, we must save as much of the thumb as possible.

So true is this that in planning an amputation of the thumb we may decide to remove less tissue than appears absolutely necessary with a view to making the stump as nearly as possible perfect by immediate or delayed skin grafting.

No routine formal flap incisions can be described if the principle of saving as much healthy tissue as possible is followed. Such flaps will be made as there is skin available to cover the bone stump without tension. If the subcutaneous tissues are damaged to a greater extent than tendons and bone every effort should be made to protect these living structures by an immediate skin graft. When the level of bone section passes through either phalanx the flexor and extensor tendons must be sutured together over the bare bone surface.

The position of the thumb after amputation is of great importance for should it be allowed to lie alongside the radial border of the index finger and to become stiff in that position, the functional result is deplorable. Similarly should it become stiff in abduction in the plane of the hand without any degree of opposition the function is equally bad. During the first four days after amputation the thumb must be maintained in the "position of function," i.e. in part abduction and part opposition well forward in front of the palm. Thereafter active exercise must be carried out to keep the stump freely movable.

### DISTAL PHALANXES OF ALL FOUR FINGERS

A formal amputation through the distal phalanx divides the bone just distal to the insertion of flexor and extensor tendons. A horse-shoe incision starts and finishes at the level of the base of the phalanx and is placed far back towards the dorsum behind the line of the digital artery passing over the finger tip  $\frac{1}{2}$  in in front of the margin of the nail bed (Fig 128). It is carried to the bone in its whole extent and a palmar flap consisting of the fatty pulp is raised from the anterior periosteum of the phalanx. A cut across the dorsum then unites the ends of the first incision. In placing this great care must be taken to ensure that the whole of the nail bed and root is removed. Unless this is done a fragment of actively growing nail will become a serious inconvenience. The bone is divided and the flap is turned over and sutured in position.

The distal phalanx should not be disarticulated at the distal interphalangeal joint as this leaves a bulbous stump. Apart from this the loss of the distal phalanx cannot be regarded as leaving any residual disability.

Traumatic amputations in this region are referred to on p 127.

## MIDDLE PHALANXES OF ALL FOUR FINGERS

Retention of part of the middle phalanx in all four fingers leaves a useful stump. I am unable to agree with Couch's doctrine that if injury to the index finger forces amputation at a higher level than the distal joint we should immediately sacrifice the whole finger. Should that be true of Canadian labour it is certainly not so in this country.

Whenever possible a long palmar flap is taken by two lateral incisions placed far back towards the dorsum to avoid the digital vessels and joined



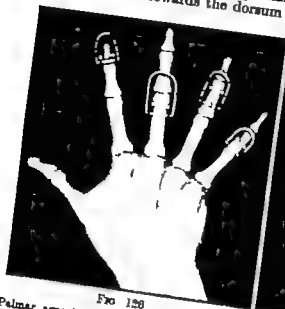

FIG 126

Palmar aspect of left hand. Amputations at different levels. Dotted lines are incisions across the dorsum, arrows point to level of bone section.



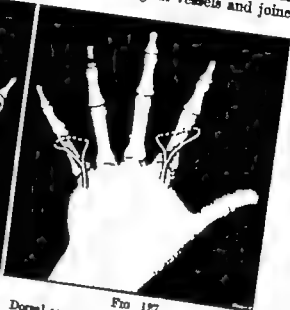

FIG 127

Dorsal aspect of left hand. Asymmetrical incision for disarticulation through metacarpo-phalangeal joints of index and little finger.

by a curved cut over the palmar surface (Fig 126). The proximal ends of this incision are united by a cut across the dorsal aspect. The flexor and extensor tendons must be divided distal to the level of bone section and carefully sutured together over the bare bone end. The palmar flap is then turned over and stitched in position.

Again disarticulation through the proximal interphalangeal joint is not advisable.

## PROXIMAL PHALANXES

**INDEX FINGER.**—Section of the proximal phalanx leaves so short a stump that it is of little use. The man learns to do without his index but forgets the stump is still there. It is constantly stubbing things and becomes a nuisance. Further on the right hand it is a source of embarrassment in shaking hands. For these reasons the finger should be completely removed (see below).

**MIDDLE AND RING FINGERS.**—Every effort should be made to save even a short stump of these two fingers. This is especially important because total removal of either allows the adjacent fingers to swing inwards towards the gap, this being particularly true of the index. It is not always recognised that flexion tends to pull the index, ring and little fingers towards the midline of the palm. When a finger is removed at the metacarpo-phalangeal



joint this deviating factor is given free play. Even a short stump will obviate this liability.

The technique of amputating is similar to that given above a long palmar flap being used.

**LITTLE FINGER.**—Loss of a little finger is a comparatively trivial injury—and although a short stump is not so troublesome as in the index yet there is nothing to be gained by retaining a part of the finger and it should be sacrificed. Retention of a small stump certainly gives a very bad cosmetic result (see below).

### METACARPO-PHALANGEAL JOINTS AND METACARPALS

**INDEX AND LITTLE FINGERS.**—It is said that in the hands of working men retention of the metacarpal head in these two fingers is a source of strength. The stump is most unsightly but powerful and surface area available



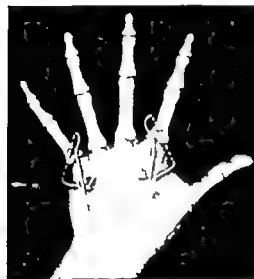

FIG 128

Dorsal aspect of left hand. Incision for removing index and little fingers with at least half of their metacarpals. Arrows show direction and level of bone section.



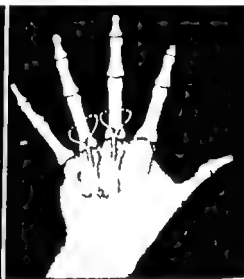

FIG 129

Dorsal aspect of left hand. Incision for removing middle and ring fingers with two-thirds of their metacarpals. Arrows point to level of bone section.

for grip is less impaired than by a more radical amputation. Against this there are to be put certain disadvantages in that the projecting bulbous stump is clumsy apt to get in the way and be constantly stubbed against things. On the whole the disadvantages outweigh the somewhat problematical degree of power retained. It is in the hands only of men engaged in heavy manual labour that a disarticulation at the metacarpo-phalangeal joint is to be performed. As we ascend the movements and when we consider appearance the correct procedure is to remove the head

Disarticulation means of an asymmetrical line tucked up and is carried down to off the phalanx and Amputation the

the metacarpal just incision the adjacent entire length is opened a third of

the metacarpo-phalangeal finer and more delicate can be no doubt that a metacarpal bone joint is performed by using the suture division and suture

an asymmetrical racquet (Fig 127). Our object is so to fashion our flaps that the radial border of the hand after removal of the index slope in with and regularly into the thumb very much as does the normal ulnar border. The incision is carried direct to the bone in its full extent and the soft tissue are dissected cleanly off the phalanx joint capsule and distal two-thirds of the metacarpal. The last named is sawn across in an oblique direction as shown in Fig 128.

Exactly the same principles apply to the little finger after the removal of which we aim at securing an ulnar border of the hand as nearly normal in outline as possible (Fig 128).

MIDDLE AND RING FINGERS.—It has already been explained that disarticulation through the metacarpo-phalangeal joints of these two fingers should never be performed because of the resulting deviation of the adjacent fingers into the gap. If therefore a stump of the proximal phalanx cannot be saved, the metacarpal must be sectioned at the junction between its distal and base.

The incision is a symmetrical racquet the handle of which starts well up over the base of the metacarpal. It follows the middle line of the shaft downwards to the knuckle where the two sides of the racquet diverge far apart through the web and unite on the palmar surface. The bone is sectioned high up near the base (Fig 129).

### AMPUTATIONS INVOLVING THE PALM

Should all four fingers be lost and the palm damaged but the thumb be intact every effort must be made to preserve a sufficiency of the hand against which the thumb can act in opposition with some degree of strength. A normal thumb is of no value if it has no tissue to work against and with therefore we can accept the principle of saving as much as possible in the palm provided enough remains to act in conjunction with the thumb. Furthermore such a stump can be fitted with an appliance mounting a hook, whereby weights may be lifted the thumb providing the sensation appreciate what is being done.

Injuries involving the loss of the greater part of the hand must not be treated by disarticulation through the wrist joint. This leaves a most tightly uncomfortable and functionless stump to which a suitable prosthesis not be fitted. In these cases amputation is performed through the radius ulna, 3 in above the joint level preferably by equal anterior posterior flaps.

R M HANDFIELD-JONES.

## CHAPTER XV

### THE SURGERY OF THE BLOOD VESSELS

**ANATOMY**—An artery has three coats. The internal coat or tunica intima consists of a single layer of endothelial cells supported by fine fibrous tissue and a layer of longitudinal elastic fibres. The middle coat or tunica media is a thick layer of unstriated muscle arranged circularly and reinforced by elastic tissue and some longitudinal muscle fibres. The external coat or tunica externa is a mixture of fibrous and elastic tissue. The vessel walls have their own blood supply—the *vasa vasorum*—their own lymphatic drainage and are richly supplied with sympathetic nerve fibres.

A capillary has no muscle or elastic fibres, and is composed of an endothelial lining inside a fine fibrous sheath.

A vein is thinner walled than an artery, having only two coats, the inner composed of endothelium standing on a firm fibro-elastic layer and the outer consisting of fibrous tissue with a small amount of elastic fibre. Most veins have valves at intervals in their course to prevent back flow, but certain important ones are valveless, e.g. the portal system, the superior and inferior cavae, the common femoral, internal jugular, renal and spermatic veins. In the skull certain special venous channels lie within the reflections of attachment of the dura mater and are known as venous sinuses.

**Collateral Circulation**—When a large vessel is injured or obstructed, the vitality of the part supplied by it depends upon the anastomosis between the branches arising above and below the obstruction. By active vasodilatation and by a rise in blood pressure the anastomotic channels are opened up and eventually enlarged by hypertrophy, thus allowing blood to be carried to the main vessel below the lesion and the supply to the distal parts to be restored. This process is known as the establishment of collateral circulation. Several days are required for its completion, which may be delayed or prevented by disease of or pressure on the vessel walls. It is likely to be established more efficiently if the arterial obstruction has not been of sudden onset and gangrene is less likely to occur under these conditions than in cases of sudden complete rupture or occlusion.

#### INJURIES TO ARTERIES

**Contusions**.—An artery is bruised by a crushing force directly applied to it, but such a contusion is unlikely to occur unless the vessel is running near a bone. A normal vessel suffers little owing to its natural elasticity and lateral mobility, and the bruise speedily heals. If however the artery is atheromatous or otherwise diseased, thrombosis usually occurs and dry gangrene may develop in the parts beyond, or the wall may be so weakened that it will yield slowly and give rise to a traumatic aneurysm.

Rupture without external wound may follow blows or crushes or the vessel may be injured in fractures and dislocations by the displaced bone or during attempts to reduce long-standing dislocations particularly of the shoulder. Such injuries do not occur unless the artery is diseased.

PARTIAL RUPTURE consists in a tear of the intima and media the external coat remaining intact. When the whole circumference of the vessel is affected the elastic fibres of the intima cause it to curl up inside the lumen and thrombosis ensues the vessel becoming occluded. If the tear is limited to one side only a localised thrombus forms and a weak spot may result which leads to the formation of a traumatic aneurysm. In certain instances a dissecting aneurysm may follow this type of injury.

*Symptoms* consist in local tenderness and slight swelling, absence or weakening of pulsation in the artery distal to the injury and coldness and loss of power in the limb. Gangrene is unlikely to follow and in a few weeks the limb returns to normal, unless the vessels are seriously diseased.

COMPLETE RUPTURE affects all three coats and leads to an extensive extravasation of blood. This bleeding may be neither so free nor so immediate as might be expected, owing to the obstruction of the lumen of the artery by the coiling up of the intima and to a fall of blood pressure due to shock. The surrounding tissues are forced apart by the escaping blood and a large cavity is formed, filled with clot and liquid blood. Fibrin forms at the periphery and later fibrosis leads to the formation of a definite capsule to the swelling. The size and shape of this swelling are decided by the anatomical arrangement of the parts concerned and by their resistance. The best examples of this type of injury are rupture of the popliteal artery due to fracture of the lower end of the femur, of the axillary artery in dislocations of the shoulder and of the middle meningeal artery in cranial injuries.

*Symptoms* are general, local and distal. At the time of injury the patient may experience a feeling as if something had snapped in the limb.

(a) General symptoms are those of internal hæmorrhage with shock, due partly to the severity of the accompanying injuries and partly to the loss of blood.

(b) Locally a swelling appears either immediately or after a few hours and steadily increases in size. It is firm, tense and tender and exhibits an expansile pulsation, a thrill and a systolic bruit, all of which disappear later as the layer of fibrin slowly increases in depth. The skin is distended and may be very tightly stretched and extensive bruising appears after a few days. The swelling cannot be reduced by pressure and no such attempt should be made for fear of displacing the clot and precipitating a fresh hæmorrhage. The local condition is described as a "pulsating hæmatoma" (Fig. 130).

(c) The distal symptoms are produced by vascular disturbance and by pressure on surrounding structures. Vascular interference includes cutting off of the arterial supply and pressure of the extravasated blood on the veins. The limb becomes cold, cyanosed

and swollen and no distal pulse can be felt. Pressure on the nerves produces pain tingling and numbness and later there is some loss of power and sensation but these symptoms may be due to actual nerve injury at the time of accident.

**Complications**—(1) Gangrene of the moist type is likely to occur as the pressure of the clot on surrounding tissues makes the opening up of the collateral circulation a difficult matter. (2) Rupture or sloughing of the skin may follow if the distension is very great, and the patient will die of hæmorrhage unless help is at hand. (3) The injury may include rupture of the serous lining to a cavity such as the pleura or peritoneum and the patient may bleed to death internally. (4) Suppuration of the hæmatoma will require urgent surgical treatment lest the skin give way and a secondary hæmorrhage

result. (5) A true traumatic aneurysm will be formed in some cases in which the vitality of the limb has been maintained. The cavity slowly shrinks by fibrosis of its fibrinous wall and eventually endothelium grows in and lines the sac.

**Treatment** consists in operation as soon as possible. The main vessel is controlled by tourniquet digital compression or Crile's clamp and the clot is exposed and shelled out. The damaged artery is identified and the extent of the injury determined. If the tear does not



FIG. 130

Pulsating hæmatoma due to diffusion of a popliteal aneurysm. The whole region rose and fell with each pulse beat.

involve the whole circumference if it is complete but clean cut and without loss of tissue if the walls are healthy and if there is no possibility of sepsis then an arterial suture may be attempted by expert hands. In all other cases ligation of each end of the torn vessel is the correct procedure. proximal ligation of the main trunk must never be practiced as it predisposes to gangrene and secondary hæmorrhage. If gangrene or a severe secondary hæmorrhage occurs, amputation is urgently called for.

Injuries to arteries in the buttocks provide the exception to all these routine procedures. The bleeding cannot here be controlled by pressure so that an incision must rapidly be made into the clotted area two fingers thrust down into the depths of the wound and the actual bleeding points thus compressed. The clot is removed and the parts widely exposed. It may be impossible to ligate the proximal end as the artery may have retracted within the pelvis and if packing fails to arrest the bleeding the internal iliac artery must be tied through an anterior incision.

Penetrating Wounds produce conditions similar to those of subcutaneous rupture except that the external wound is likely to permit unrestrained visible bleeding and to introduce sepsis. The

amount of hemorrhage depends on the nature of the wound and the size of the vessel. If the skin lesion is small and valvular in type little external bleeding will occur. Complete division of an artery allows retraction and curling up of the intima and the bleeding may cease spontaneously. Clean longitudinal cuts bleed but little as the elastic and muscular fibres tend to close the gap but incomplete wounds especially if ragged and lacerated cause profuse and prolonged bleeding because the opening is enlarged by the retraction of the coats. Clean punctures with a needle close immediately and the modern small high velocity conical bullet has caused through and through wounds with little bleeding. Partial injuries produce similar results to the non penetrating type traumatic aneurysms following either from fibrosis of the clot and endothelialisation of the cavity or from the slow yielding of an intact intima through the divided middle and outer coats. Injuries to arteries play an important part in the surgery of gunshot wounds shell fragments causing septic and widely lacerated wounds whereas bullet wounds may be mere aseptic punctures.

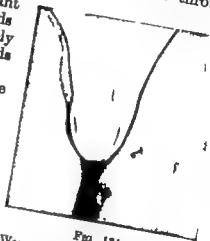

FIG 131  
Wounds in the front of the thigh from Bren gun bullets. An arterio-venous aneurysm resulted

The local symptoms are those of the wound and of external bleeding. Distally the appearance of gangrene depends on the particular artery injured the extent of damage to surrounding structures (particularly the accompanying vein) the state of the arteries the general condition of the patient and the degree of sepsis present. Interesting results were obtained in casualties towards the end of the last war by immediate intubation of the damaged artery to restore continuity with narrow glass or plastic cannulae designed to give sufficient time for the collateral circulation to become established. After a few days the tube was removed and the artery ligated sutured or grafted as local conditions indicated. If gangrene is avoided recovery is usually complete although in a few instances a permanent ischaemia results with coldness weakness and anaesthesia of the limb comparable to Volkmann's ischaemic paralysis of the forearm (Chap L). Such temporarily devascularised limbs should be nursed exposed and slightly dependent. Heat applied to the other leg may assist development of the collateral circulation. If anoxaemia is accompanied by great swelling (e.g. crush syndrome) splitting of the fascia may also assist recovery in certain cases.

**Arteriovenous Wounds.**—The simultaneous wounding of an artery and vein lying in close contact results from penetrating wounds in which the contiguous surfaces of the two vessels are punctured or bruised without much disturbance of the surrounding structures with the result that a communication is established between the two vessels. The majority follow war wounds though some are met with in

civilian practice especially from wounds with sharp fragments of glass. The vessels most commonly affected are the popliteal artery and vein, femoral artery and vein (Fig. 131), internal carotid artery and internal jugular vein, whilst others provide occasional examples e.g. brachial artery and median basilic vein, internal carotid artery and cavernous sinus, facial artery and vein, the posterior tibial vessels and those in the orbit. The communication may occur at the time of injury and little extravasation takes place. No swelling appears and the vascular injury remains unsuspected until the establishment of an arteriovenous aneurysm produces its symptoms of vascular derangement in the parts concerned. These are discussed on p. 286. In other patients the vessel walls are merely contused and no leakage occurs. But the damaged walls of the contiguous vessels slowly begin to soften, then become adherent and finally break down at any time during the first fourteen days after injury. R. M. Vick tells the story of such a military casualty in hospital in Salonica in the First World War. The establishment of a fistulous communication was expected and carefully watched for. At the moment of its occurrence the patient complained of a sudden sharp pain in the thigh and rapidly collapsed presenting a clinical picture indistinguishable from severe internal hæmorrhage.

## DISEASES OF ARTERIES

### ACUTE ARTERITIS

This is of three types: traumatic, infective and embolic.

**Traumatic Arteritis** is a process of plastic repair whereby a contusion or wound of an artery is healed.

**Infective Arteritis** results from involvement of the arterial wall in a septic process surrounding it as in an abscess cavity, the floor or wall of a spreading ulcer (e.g. peptic) or a tuberculous cavity in the lung. The use of an infected ligature in tying a vessel in continuity may also produce the condition. The coats become hyperæmic, oedematous and softened, and these changes in the smaller vessels lead to sealing of the lumen by thrombosis formation, while in the larger arteries the wall is likely to stretch and then give way, a secondary hæmorrhage being the result.

**Embolic Arteritis** occurs from the lodgment of a septic embolus in a small artery. If the clot is virulently infected suppuration occurs and a pyæmic abscess is formed, but if the infection is mild a softening of the arterial tunics leads to a gradual aneurysmal dilatation. This is the commonest cause of a spontaneous aneurysm in young people.

### CHRONIC ARTERITIS

**Atheroma** (localised or nodular arteriosclerosis) is seen in the arch of the aorta, in the thoracic and abdominal aorta around the orifices of the aortic branches and in the larger arteries, particularly in those areas where these pass over bony prominences. Greyish white raised patches appear and slowly increase in size. They are due to a thickening of the intima from an inflammatory lymphocytic infiltration accom-

panied by a deposit in the space between intima and media of necrotic cells undergoing lipid degeneration. Calcareous plaques are formed by calcification of the patches and atheromatous ulcers follow. The condition has little surgical interest except as a cause of aneurysm, thrombosis and embolism (Fig 132).

Diffuse Arteriosclerosis occurs in the smaller arteries and in the main vessels to the limbs. It may be associated with atheroma of



FIG. 132  
Atheroma of the aorta.



FIG. 133  
Mönckeberg's disease.

the aorta. The changes in the intima are of secondary importance the middle and outer tunics being affected by extensive fibrosis which leads to loss of elasticity and narrowing of the lumen. The vessels are thickened, cord like and tortuous. In certain instances the degenerated areas become calcified and the arteries so hard and rigid (the pipestem artery) that when visible they may be seen to move backwards and forwards with each pulsation. A primary calcareous degeneration known as Mönckeberg's disease (Fig 133) is a particular variety of arteriosclerosis which affects the media only leading to extensive calcification. X rays will demonstrate the extent and distribution of these changes.



The causation of these arterial degenerations is not clearly understood. In a mild form they are probably an expression of the reaction to fair wear and tear and are therefore to be expected in elderly people. Heredity undoubtedly plays a part in those cases which are met with in young subjects. Chronic alcoholism, gout, lead poisoning, chronic nephritis, physical and mental overwork, prolonged anxiety and certain

toxic states are all said to be contributory factors. Syphilis may be the cause in some but is certainly absent in many patients.

Arteriosclerosis concerns the surgeon because of its possible association with gangrene and of the influence it may exert upon the suitability of patients to withstand operations. In the progangrenous stage there are coldness, numbness, tinglings and prickings in the extremities while walking produces cramp-like pain in the calves, which passes off after a rest. This

intermittent claudication may be the first complaint. Gangrene usually starts in the big toe and is of the dry and senile type. The treatment of arteriosclerosis comes within the province of the physician but that of gangrene is essentially surgical and has been described in Chap. IX.

**Chronic Syphilitic Arteritis** takes the form of an endarteritis obliterans leading to complete occlusion of the lumen of small arteries and arterioles by thickening of the intima and

externa. It is the dominant change in many of the tertiary lesions, affecting especially the vessels of the brain and kidneys and is the determining factor in the formation of a gumma.

**Chronic Tuberculous Arteritis** is a similar pathological condition and accounts for caseation in tuberculous foci.

### TOXIC ARTERITIS

This is exemplified by diabetes which affects the anterior and posterior tibial arteries and may lead to gangrene. Amyloid disease is a toxic degeneration of the middle tunio of the smaller arteries seen in cases of long-standing mixed infection especially those which



FIG. 131

Gangrene of the hand, resulting from arteritis obliterans in a patient who had previously had both legs amputated for the same condition.

have sinuses discharging on the skin surface. It is particularly well seen in the vessels of the kidney liver spleen and small intestine

### THROMBO-ANGIITIS OBLITERANS

Buerger's Disease is an inflammatory or toxic degeneration which attacks both the arteries and veins of a limb combined with intermittent spasmodic contraction of their walls. The vessels may ultimately become occluded by a clot which in time may be canalised. It is by no means confined to the Jewish race or to the male sex as is so frequently stated. Little is known of its etiology although excessive smoking has been proved to be a factor. As a rule it affects one leg first then the other leg and later also the arms (Fig 134) it may last for years before the onset of gangrene with attacks of numbness and claudication. The treatment is most unsatisfactory as the disease is steadily progressive. One case of the author's illustrates the difficulties the disease first appearing as an acute abdominal emergency from thrombosis of the ileocolic vessels which necessitated an intestinal resection for gangrene of the ileocaecal region. Some years later first one leg and then the other participated in the disease an amputation being performed on one side. Fortunately it is a comparatively rare condition. In the early stages the object is to prevent the occurrence of gangrene. Sympathectomy (i.e. either lumbar or cervical ganglionectomy) holds out some hope of arresting the progress of the disease.

### ANEURYSM

An aneurysm is a sac containing either fluid or clotted blood which communicates with the lumen of an artery. They are termed true aneurysms if the wall is composed of one or more of the arterial tunics and false if they are formed by condensation and fibrosis of the surrounding structures. They are further differentiated into two groups internal when in the thorax or abdomen, and external if in the neck or limbs. Three varieties of aneurysm are described viz spontaneous (or pathological) traumatic and arteriovenous.

### SPONTANEOUS OR PATHOLOGICAL ANEURYSM

The two chief causes are disease of the arterial wall and rise of blood pressure these usually being present together. Syphilitic aortitis atheroma and arteriosclerosis bring about that fibrosis and loss of elasticity which leads to yielding of the arterial wall while other causes of localised weakness are pyæmic bacterial or mycotic emboli. The rise of blood pressure which predisposes to aneurysmal dilatation is not the constant type seen in the elderly but the intermittent variety which accompanies sudden bursts of heavy work or violent exertion especially in those who usually lead sedentary lives. Men are more commonly affected than women in the ratio of 8 : 1 and the people of the northern and colder parts of the world provide the majority of the

victims Syphilis is unquestionably an important predisposing factor and it is probable that in women all pathological aneurysms are syphilitic in origin There are three types

1 A **Fusiform Aneurysm** is a spindle-shaped dilatation of the whole circumference of the vessel wall. All three tunics are present in the walls of the sac the inner and outer coats being thickened and hypertrophied Atheromatous patches may be present on the intima. Spontaneous cure is unlikely to occur because the intact intima and the direct flow of blood militate against the formation of clot. They advance in size slowly produce no urgent symptoms until eventually they reach a great size and press upon all neighbouring structures. Fusiform aneurysms are confined to the aorta and great vessels and being typically internal they are of more interest to the physician than the surgeon. Rupture is unlikely to occur (unless at any time one part of the wall yields to form a sacculated aneurysm)

2 A **Saccular Aneurysm** is formed by the yielding of a localized area of weakened arterial wall and does not therefore involve the whole circumference of the vessel The sac communicates with the lumen of the artery by an opening of varying size in its lateral wall. It is commonly found in the limbs as trauma has usually played some part in its formation The intima and media stop short at the mouth of the sac the wall of which is the external tunic reinforced by a compressed and fibrosed layer derived from the surrounding tissues. The absence of the endothelial lining encourages the deposit of successive layers of blood clot which vary in colour from greyish white at the periphery to reddish brown in the centre This laminated clot not only strengthens the walls but may progress until the sac is completely filled with firm fibrin and a spontaneous cure is achieved. These aneurysms increase in size more rapidly are more liable to end in rupture or diffusion and are more amenable to treatment than the fusiform.

3 A **Dissecting Aneurysm** is seen only in the aorta and its main branches If an atheromatous patch ulcerates and a plaque is shed, blood may be forced between the arterial tunics A cavity is thus formed bounded by the intima and part of the media, internally and the rest of the media and the externa, externally The blood strips up the wall of the artery for considerable distances and either re-enters the lumen through another patch of atheroma or bursts outside the vessel The condition cannot be diagnosed with any certainty before death and no treatment is of any avail (Fig 135)

*Symptoms and Signs*—The aneurysms which come within the ken of the surgeon are the external and the saccular The following description therefore refers to these types Their clinical features may be described as intrinsic and extrinsic

*Intrinsic Signs*.—A smooth rounded tumour which is tense and tender is present in the line of an artery It can be moved from side to side across the long axis of the limb but not longitudinally It presents an expansile pulsation with each beat of the heart, in such a way that the swelling does not merely move forward with each pulsation but expands equally in every direction. When the main

vessel is compressed on the proximal side the swelling becomes smaller and softer and the pulsation ceases. It can be still further diminished in size by local pressure over it. When the pressure is released the swelling rapidly (within two or three beats) resumes its original size, shape, consistence and pulsation. Distal compression of the artery causes the swelling to become more tense and the pulsation stronger. The examining fingers can usually detect a vibratory thrill with each pulsation and the stethoscope reveals a systolic bruit which is conducted both proximally and distally in the line of the vessel. This murmur is usually harsh and loud but may be soft and musical and is more pronounced in the fusiform than in the sacular aneurysm. All these physical signs will be proportionately diminished in relation to the amount of clot present in the sac. A "consolidated" aneurysm

FIG. 133

Diagram showing A, a fusiform aneurysm; B, a sacular aneurysm; and C, a dissecting aneurysm.

The sac in B is formed not by intima but by the thinned external tunic.

presents as a solid tumour attached to the artery having only communicated pulsation.

Extrinsic signs are produced by pressure and by circulatory interference. They will be trivial at first but become progressively worse as the sac increases in size. The distal pulse is diminished and delayed; the parts supplied are cold and numb; and if the swelling compresses the vessels of the collateral circulation gangrene may occur. Pressure on veins gives rise to cyanosis and oedema of the limb; on nerves to pain, altered sensation and muscular weakness; on bones and joints to great pain from erosion which may end in a spontaneous fracture. Soft tissues and cartilage are less extensively atrophied and eroded than bone owing to their greater resilience; this is well exemplified by aneurysm of the descending aorta which wears away the vertebral bodies more deeply than the intervertebral discs.

*Differential Diagnosis*—Aneurysms have to be distinguished from

other pulsating swellings. One of the things the student finds misleading is the transmitted pulsation of a normal artery to the examining hand by an intervening structure e.g. an abscess a cyst a solid tumour or even a normal organ. A similar difficulty arises when a normal artery is pushed forward by a pathological swelling behind it. The abdominal aorta in thin nervous women is frequently regarded by the inexperienced as an aneurysm but in each instance the pulsation is not expansile and none of the classical signs of aneurysm are present. True expansile pulsation is seen in some bone sarcomata, naevi and goitres but these swellings do not lie in the line of an artery or diminish in size when the artery is compressed and other methods of examination will eliminate an aneurysm. Finally peripheral pain, such as sciatica may be due to an aneurysm at a distance and such

FIG 136

Direction of popliteal aneurysm shown in Fig. 130. White guide is anterior to artery; immediately above is the aneurysmal sac which has leaked.

pain must never be attributed to trivial causes until the patient has been thoroughly examined for evidence of serious trouble.

**End Results and Complications.**—1 A saccular aneurysm may undergo spontaneous cure by the clotting of its contents and fibrosis of the sac being then known as a consolidated aneurysm. This happy result is accelerated by the blocking of the opening with a clot or by the sac itself pressing upon the proximal artery and so reducing the flow of blood. It can never occur in the fusiform variety.

3 **Diffusion and Rupture.**—Diffusion means that the escaped blood has no access to the surface and so extravasates into the cellular tissues (Fig 136). Rupture implies that the blood flows externally or into a mucous tube or serous cavity. When an internal aneurysm gives way blood enters the pericardium pleura mediastinum peritoneum oesophagus or trachea. The signs and symptoms are pain in the heart and collapse death resulting usually within a few minutes or at most, a few hours. If the trachea or oesophagus have been eroded there will be profuse bleeding from the mouth.

Rupture may be slow or sudden. When a slow leakage occurs the swelling gradually increases in size and is no longer clearly defined pulsation diminishes in force the signs of circulatory disturbance in

the distal part of the limb become more advanced and gangrene may set in. Sudden rupture is accompanied by acute pain in the region of the aneurysm and the whole area becomes greatly swollen and tense and gangrene rapidly supervenes.

3 Suppuration may follow ligation of the artery leakage rupture of the aneurysm or a septic embolus. The tumour shows all the signs of local inflammation and if no treatment is given the skin breaks down and pus blood clot and fresh arterial blood are ejected. The patient dies either immediately or after a short interval unless treatment is speedily undertaken.

4 The Heart is dilated and hypertrophied in all cases and a hæmic bruit—systolic in time—is audible at the apex.

5 Gangrene may be due to (a) pressure on the main venous trunks and is then moist in type or on the arteries of the collateral circulation when it is of the dry variety. (b) plugging of the vessel below with detached pieces of fibrin. (c) diffusion or rupture.

6 Finally death may occur from cerebral embolism or from pressure on vital structures in the neck and chest.

**Treatment.**—General Treatment is to be regarded as preliminary or accessory to operation except when this is impracticable. It is directed towards reduction of the blood pressure and increase of the clotting power of the blood. Complete rest must be insisted upon and all sources of mental anxiety removed. The bowels should be freely opened daily and potassium iodide (gr xv t.d.s.) and calcium lactate (gr v t.d.s.) given by mouth. Diet should be light and fluid intake restricted to one pint a day.

**Operative Treatment.**—In the past many ingenious methods were suggested and tried with limited success. In purely historical interest these included (a) Proximal ligatures of Hunter and Anel (b) distal ligatures of Brasdor and Wardrop (c) Matas endaneurysmorrhaphy (d) complete excision (e) introduction of foreign bodies e.g. coiled spring wire.

Modern treatment is excision with replacement by arterial graft. This method has been perfected by Eastcott and Rob who have applied it with success even to large aortic aneurysms.

### ARTERIOVENOUS ANEURYSMS

These have been defined above (p 277). Two main types occur the aneurysmal varix and the varicose aneurysm.

The Aneurysmal Varix is a direct communication between artery and vein without an intervening sac. The veins are incapable of withstanding the arterial pressure and become dilated, tortuous and varicose both above and below the opening. The branches in the vicinity are so distended as to render the operative approach to the main vessels a formidable procedure. The plexus of dilated veins forms a pulsating swelling exhibiting a thrill on palpation which is continuous but accentuated with each heart beat. The stethoscope distinguishes a loud murmur which also varies with the heart beat the noise being likened to the angry buzzing of bees in a paper bag or to

the hum of machinery. A systolic bruit is conducted distally in the artery and a diastolic bruit can be traced proximally in the vein for a considerable distance. The former will be heard also at the cardiac apex and after some weeks the heart begins to dilate and hypertrophy. Although the process is slow it is persistent and in time X-rays will show a greatly enlarged heart. The symptoms are dull aching pain in and swelling of the limb which lead to a reduction in working capacity by about 35 per cent.

*Treatment*—Although the local conditions can be controlled by elastic support in many patients operation should be advised in every case in order to prevent dilatation of the heart. The vessels are exposed, the communication between them cut through and the walls of each

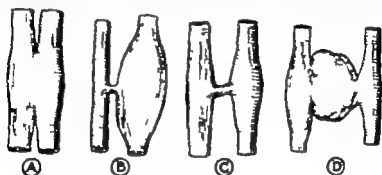

FIG 137

Varieties of arteriovenous fistulae

(A) Direct communication between artery and vein. (B) Aneurysmal varix. The vein is dilated evenly. (C) Arteriovenous fistula united by a small fibrous canal. (D) Varicose aneurysm.

carefully sutured. If this is impracticable the artery and vein should be tied above and below the opening (the so-called quadruple ligature).

The Varicose Aneurysm differs from the varix by reason of the existence of a sac between the vessels through which blood passes from the artery to the vein. The sac is of the false aneurysmal type, the walls being composed of fibrous tissue. The results and clinical features except for the presence of the pulsating sac are similar to those of the varix but whereas this latter may be present for years without serious inconvenience to the patient the varicose aneurysm enlarges rapidly and ends in diffusion or rupture. Operation should be undertaken in every case, the ideal procedure being to expose and excise the sac the vessels being separately closed by lateral suture. This is rarely possible and the damaged area of both artery and vein should be resected. Fig 137 shows diagrammatically the difference between the types.

**Congenital Arteriovenous Aneurysms** are developmental defects in the vascular system of the limbs whereby multiple communications exist between the arterial and venous sides. These cases are more frequently recognised than in the past and fall into two different age groups.

The *infantile* cases occur in infants. The affected limb is red increased in length and girth while the temperature is raised several degrees. The lower limb is more often affected than the upper. Such cases progress in one of two ways either the swelling increases so rapidly that the skin gives way and sepsis and hemorrhage lead to a fatal result or the disturbance appears to become somewhat stabilised and such patients may grow to adult life.

The *adult* cases are not recognised until the third decade or even later the defect usually affecting the upper limb. No redness of the skin and little rise of local temperature are found in these patients but the limb is increased in girth and length and subcutaneous vessels are prominent. Frequently the signs first affect the structures supplied either by the radial or ulnar arteries. Ligature of the artery leads to temporary improvement but within a few weeks the opposite side of the hand enlarges.

More and more proximal ligatures usually have a similar result. Indeed the treatment of this serious condition is a matter of great difficulty and presents problems not yet solved. Cirroid aneurysm and aneurysm by anastomosis are described in the section on Angiomata (p. 303).

#### ANEURYSMS OF INDIVIDUAL ARTERIES

**Aneurysm of the Thoracic Aorta** is essentially a medical condition and comes within the scope of the surgeon only as a diagnostic problem (Fig. 138). The signs and symptoms depend on the position of the sac and the structures involved by erosion or pressure. The clinical picture is admirably set forth in Conybeare's *Textbook of Medicine*.

**Aneurysm of the Innominate Artery** is rare fusiform and usually associated with a similar condition of the aortic arch. It presents as a pulsating swelling behind the right sternomastoid muscle and may push the right sternoclavicular joint forward. Symptoms are due to pressure and are (1) local pain if the sternum or clavicle is being eroded (2) referred pain in the distribution of the brachial plexus (3) muscular weakness in the right arm (4) swelling and oedema of the right arm and right side of the neck, which swelling may involve the left side if the sac is pressing on the left innominate vein (5) dyspnoea and (6) dysphagia. The signs will be (a) diminution in the right carotid and right radial pulses (b) contraction or dilatation of the right pupil due respectively to paralysis or stimulation of the sympathetic (c) sweating and flushing of the right side of the face (d) local signs of the tumour—an area of dullness pulsation, bruit etc. and (e) a characteristic shadow shown by radiography.

*Treatment* consists in resection with graft replacement or if this proves impossible in partial distal ligature at a distance (Wardrop's operation). If untreated innominate aneurysms rupture either on the surface or into the mediastinum trachea or oesophagus.

**Aneurysm of the Common Carotid Artery** is rare but among women it is the commonest of all even so it is more frequent in males than



females and on the right than on the left side. The dilatation is near either the bifurcation or on the right side its origin. The intrinsic signs and symptoms of all aneurysms are present and the pressure symptoms are pain, cough, dyspnoea and those due to interference with the cerebral blood supply.

*Diagnosis* from other aneurysms at the root of the neck may be difficult especially as dilatation of the aortic arch and of the innominate artery may be accompanied by dilatation of their branches. Careful



FIG. 128

An enormous aneurysm of the arch of the aorta, which has penetrated the chest wall.

analysis of the symptoms and signs and radiography should lead to an exact diagnosis. Pressure on the left recurrent laryngeal nerve is undoubted evidence of an aortic aneurysm. Pressure on the right recurrent nerve points to an aneurysm of the right subclavian or of the innominate. Diminution of the radial pulse alone means a subclavian sac; of the superficial temporal artery alone a common carotid sac; of both temporal and radial on the right side an innominate aneurysm. Tracheal tug is said to be found in aortic lesions only. None of these signs is infallible however as the sac of any one vessel may be large enough to press on others near at hand.

*Treatment* of those near the bifurcation is excision with replacement. Aneurysms of the External Carotid and of the extracranial part of the Internal Carotid arteries are rare except as extensions from a dilatation of the common carotid artery near the bifurcation. The swelling is between the angle of the jaw and the thyroid cartilage and the hypoglossal nerve, pharynx and larynx may be pressed upon. The internal carotid aneurysm may project into the pharynx where



either cannot be put at rest (e.g. the gastro-intestinal tract) or do not require it. Wounds of the extremities especially those of war, have been shown by Trueta and confirmed by all those who have dealt with air raid and battle casualties to progress more favourably when encased in plaster of Paris (see below).

13 General treatment involves attention to the patient's diet, bowel and bladder. In traumatic surgery pain will not be a prominent feature if the closed plaster technique has been adopted but after many surgical operations it may be severe and call for the administration of opiates for some days.

Finally every patient sustaining a potentially infected wound must be given a prophylactic injection of antitetanic serum (p. 34) as well as full doses of penicillin every four hours.

### MODIFICATION IN TECHNIQUE FOR INFECTED WOUNDS

We have seen that after eight twelve or at most eighteen hours a wound is inevitably infected and its "débridement" as detailed above is no longer the method of choice. In fact such a procedure would do more harm than good. In these cases wounds must be enlarged to ensure free drainage, relieve tension and remove foreign bodies and all obviously dead tissue (Figs. 47 and 48).

**Closed Plaster Method.**—The wound—after adequate surgical treatment—is lightly packed with vaseline gauze. Although the original Winnett-Orr technique of applying plaster directly to the skin is followed by many surgeons there is grave danger in such a procedure and it is our practice to protect the limb with a thin layer of vaseline gauze in the whole extent to be covered. Plaster is then applied so as to immobilise the joints above and below the wound and to maintain them in the position of maximum function. When the plaster has firmly set the limb is elevated to 45 degrees to assist venous and lymphatic return. We believe that this small detail of technique is of great importance and one which does not receive the attention it deserves. The plaster is left on for three or four weeks.

It is essential that the indications for the removal of the plaster be thoroughly understood. They are (1) presence of pain and swelling, (2) looseness of the plaster from muscular wasting, (3) a sudden sharp rise of temperature maintained for more than twelve hours, (4) secondary hæmorrhage, (5) evidence of gas gangrene and (6) smell. The last is inevitable but can be controlled for a time and to a certain extent by the use of deodorising bags.

**Carrel Dakin Treatment.**—Continuous irrigation of wounds by *carrel* has been eclipsed by the closed plaster method. Nevertheless it has a place in the treatment of heavily infected wounds with a tendency to deep pocketing and it is a perfect preparation for skin grafting or secondary suture in the final stages.

**Late Closure.**—Provided effective chemotherapy is available there are to-day few wounds which cannot be closed by primary suture. If

It is seen as a swelling beneath the mucous membrane somewhat resembling a peritonillar abscess. Failure to differentiate the two is likely to be followed by the most disastrous consequences.

*Treatment*—This is by excision and grafting.

**Aneurysms of Intracranial Vessels** occur in the internal carotids the basilar arteries and any of their main branches. They are either congenital or due to syphilitic arteritis or the lodgment of emboli and the majority are symptomless until they rupture the patient then dying suddenly of apoplexy. Occasionally they cause pain, signs of pressure on localised areas of the brain and general signs of increased intracranial tension, i.e. headache and vomiting. Some patients are conscious of a pulsation inside their skulls or of a whizzing bruit. Certain carotid aneurysms give the cavernous sinus syndrome due to pressure upon IV V and VI cranial nerves. Diagnosis and accurate localisation is made by arteriography (p. 226). The internal carotid on the affected side should be ligatured though the results are far from encouraging.

**Aneurysm of the Subclavian Artery**—The first part is affected only on the right side and then in conjunction with an innominate aneurysm. The third part is sometimes affected in men from carrying heavy weights on their shoulders and is therefore more common on the right side. Women are rarely affected. The dilatation tends to spread to the second part and the sac is frequently loculated secondary sacs passing among the many recesses formed by the bones and muscles in this crowded region. The first symptom in many patients is pain in the hand, whilst later there will be muscular weakness and wasting anaesthesia and oedema of the arm. The sac may compress the lung and pleura and cause hiccough from pressure on the phrenic nerve. A deep-seated swelling will be found in the supraclavicular triangle.

*Treatment* is by excision and grafting.

**Aneurysm of the Axillary Artery** is usually traumatic in origin—penetrating wounds, fractures and dislocations or their reduction being the predisposing causes. The condition is seen in men only and the right side is usually affected. A very large sac forms rapidly and the clavicle and ribs may be eroded. Symptoms are pain, oedema and loss of power in the upper extremity. Rupture may occur on the surface or into the pleural cavity.

*Treatment* is excision and grafting.

**Aneurysms of the Brachial, Radial, Ulnar and other arteries in the arm** are traumatic and should be excised.

**Aneurysm of the Abdominal Aorta** affects either that part from which the coeliac axis arises or the lower part near the bifurcation. A swelling in the middle line is present accompanied by pain from erosion of the vertebrae oedema of the legs due to pressure on the inferior vena cava and some gastro intestinal disturbance. An X ray film will readily distinguish the true aneurysm from those conditions which transmit the pulsation of a normal aorta. A number of good results have followed excision and grafting. This operation may need to be done under hypothermia. Aneurysms are occasionally seen in the renal, splenic, hepatic and mesenteric arteries.

**Iliac or Inguinal Aneurysms** arise in the common and external iliac arteries or in the common femoral trunk. Owing to the density of the fascia of the thigh they tend to spread upwards towards the iliac fossa enlarging to great size eroding the ilium, and even reaching the loin. Eventually they burst either diffusely on the surface or into the peritoneal cavity. They are recognised by the typical pulsating swelling and pain and oedema in the leg. The iliac sacs may be



FIG. 139

An irregular fusiform aneurysm of the popliteal artery



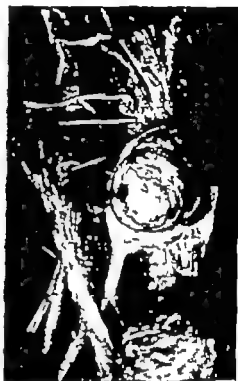

FIG. 140

A sacular aneurysm of the popliteal artery completely thrombosed.

sufficiently deep-seated at first to escape notice and the pain down the front of the thigh may be diagnosed as rheumatism or neuritis.

*Treatment*—Excision is ideal

**Aneurysms of the Gluteal and Sciatic Arteries** present pulsating swellings in the buttock and give rise to sciatica from pressure on the great sciatic nerve. Diagnosis is difficult because of the depth of the swelling while a pulsating sarcoma of the bones of the pelvis may present a similar picture. Treatment consists in a transperitoneal ligature of the internal iliac artery any attempt to secure the vessel from the buttock being certain to fail as the sac encroaches on the sacro-sciatic notch and may then enter the pelvis.

**Aneurysm of the Superficial Femoral Artery** is traumatic in origin and appears either at the apex of Scarpa's triangle or in Hunter's canal and causes little disturbance to the limb.

*Treatment* is excision and grafting

**Aneurysm of the Popliteal Artery** (Figs. 139 and 140) is the commonest of all aneurysms in the limbs. It may follow injury, arterial degeneration or the lodgment of an embolus at the bifurcation. It is almost always seen in men and may be bilateral. The early symptoms are pain and stiffness in the knee, hence the diagnosis is likely to be chronic rheumatism or osteo-arthritis. The knee is held semi flexed and a pulsating swelling occupies the popliteal space. If the sac extends forwards the bones and joint capsule are eroded and severe pain and derangement of the joint results. If it spreads backwards the leg is swollen, weak and painful and gangrene is likely to supervene because both the veins and the vessels of the collateral circulation are compressed. There should be no difficulty in diagnosis if the leg is efficiently examined.

*Treatment*—Some cases will not be suitable for excision and these should be treated by the classical Hunterian ligature in the canal.

Aneurysms below the knee are invariably traumatic and are easily cured by excision.

#### PULSATING EXOPHTHALMOS

This condition is so frequently due to aneurysmal conditions that it is most conveniently described here. The causes are (1) a cavernous angioma behind the eye, (2) aneurysms of the ophthalmic or internal carotid artery (intracranial part), (3) a circoid aneurysm, (4) cavernous sinus thrombosis, (5) an aneurysmal varix between the internal carotid artery and the cavernous sinus, and (6) a pulsating sarcoma of the orbit. It is frequently traumatic in origin and follows a fractured base of the skull which has damaged the region of the cavernous sinus. The eye is displaced forward, the conjunctival and retinal vessels are congested, and the whole globe appears oedematous. Corneal ulcers form, movements of the globe are restricted and vision is impaired. The patient complains of great pain and a feeling of tension in the orbit and is conscious of a rushing sound. The stethoscope detects a continuous bruit loud and musical comparable to the bee-in-the-paper-bag murmur of arteriovenous aneurysms. Compression of the common carotid artery produces a marked mitigation of symptoms and ligature of the internal carotid artery should be performed.

#### THROMBOSIS AND EMBOLISM

##### THROMBOSIS

Thrombosis is intravascular clotting of the blood which may take place in the chambers of the heart, the arteries, capillaries and veins, particularly the last named. Predisposing causes are (a) damage to the endothelium by injury, inflammation or degeneration, (b) increased coagulability of the blood due to infection or toxæmia, and (c) slowing or arrest of the blood stream. The clot may be of two kinds. A *White Thrombus* is the result of slow deposition of successive layers of fibrin and leucocytes, the best example being the whitish grey laminated clot in a sacular aneurysm. Rapid coagulation in a

stagnant blood stream produces a *Red Thrombus* in which all the constituents of the blood are included (Fig 141) This is found in a thrombosed varicose vein (Fig 142) and in a vessel after ligation. White clot is firmly adherent to the wall of the vessel but red clot is usually quite loose

*Results of Thrombosis in a Vein* A Local.—(a) If the clot is sterile it may gradually become organised into connective tissue and



FIG 141

Red thrombus from the common iliac vein and its main branches, from a patient who died suddenly of a pulmonary embolus.



FIG 142

Thrombosed varicose veins.

the vein converted into a fibrous cord. Secondly the clot may be attached to one side of the vessel only and gradual shrinkage towards its fixed point lead to re-establishment of the blood flow in the vein. Thirdly organisation may stop short of fibrosis owing to canalisation of the clot by dilatation of the small vascular channels within it, so that in this way also the lumen is reconstructed. Lastly a small clot fixed to one side of the vessel may become calcified to form the *phlebolith* which is so commonly seen in X ray films of the pelvis where it may be mistaken for a ureteric calculus

(b) If the clot is infected no organisation occurs but softening and suppuration lead to abscess formation at first in the vein and later outside it (see *Phlebitis* p 207)

*B At a Distance*—(a) The distal area drained by the thrombosed vein becomes congested and swollen, unless the affected vessel is small and the collateral circulation good. Blocking of the main vein of a

limb leads to great swelling of the whole limb which is white and pits deeply on pressure. The oedema persists for many weeks and may never clear up completely. Thrombosis of the inferior vena cava if it does not prove fatal results in an enormous dilatation of the collateral circulation, hugely dilated veins being seen beneath the skin running from the groin to the axilla. (b) On the proximal side the thrombus may remain stationary and gradually extend upwards by further deposition of clot so reaching and involving larger trunks or may shed pieces which are swept away in the blood stream as emboli.

**Arterial Thrombosis** is not common (Fig 143). It is followed by an opening up of the collateral circulation, and gangrene is not likely to follow as the obstruction is of gradual onset.

### EMBOLISM

FIG. 143  
A septic thrombus in the aorta.

**Embolism** is the name given to the condition in which a solid or semi-solid foreign substance is swept along in the blood stream finally to become impacted in a vessel which is no longer large enough to let it pass on. As the veins of the systemic circulation steadily increase in size on their way to the heart emboli obviously can never lodge in them. They are therefore found only in arteries and in the portal venous system. An embolus may consist of (1) a sterile clot derived from a thrombus (2) an infected clot from a septic focus (3) fibrinous vegetations from the cardiac valves or atheromatous plaques (4) clusters of malignant cells in carcinoma or sarcoma (5) globules of fat (6) bubbles of air and (7) parasites as in hydatid or filarial diseases.

**Results of Embolism.**—As soon as the embolus comes to rest fibrin is deposited on it and the obstruction of the vessel rapidly becomes complete. The results depend on the size and situation of the vessel blocked the importance and delicacy of the tissues supplied the size of the embolus and whether it is sterile or infected. The effects are as follows —

1 **TRANSIENT ANÆMIA**—If the vessel is small the capillary anastomosis free and the structures supplied unimportant a transient anæmia occurs without any appreciable symptoms. If the tissues supplied are very delicate and unable to withstand temporary loss of nutrition, function may be lost even if the cells themselves do not





are overwhelmed with instructions to lie still and not move about in bed. Retention in bed should be restricted to the minimum and patients encouraged to move about in bed as soon as and as much as their local or general condition permits. In our surgical wards at St Mary's Hospital a masseuse attends twice daily and conducts exercise sessions in which all patients must join except those certified as being too ill. Deep breathing exercises movements of fingers and toes arms and legs quadriceps drill etc are practised by numbers. At its inception this was received with suspicion and some hostility by all concerned as an innovation of doubtful propriety. To-day its value is established and its most ardent supporters are the sisters of our wards and nurses trained therein. The occurrence of pulmonary embolism to-day would call for serious inquiry. Pressure on the calf and groins should be avoided and whenever possible splints should be so counter balanced by pulleys and weights as to allow movements of the patient without interference with the immobilisation of a fracture. Lastly massage of the lower limbs and the abdomen should be started as soon as possible after operation. Once the presence of thrombosis in the calf has been recognised and the clinical picture suggests the extension of thrombosis the propriety of ligaturing the common femoral vein should be considered. Trendelenburg's operation of embolectomy is removal of the clot from the pulmonary artery never really practicable need hardly be considered to-day. The use of anticoagulants is described below (p 298).

2 IN THE BRAIN the middle cerebral artery is blocked and complete hemiplegia results but although some permanent impairment of function persists the degree of recovery is often surprisingly good. An aneurysm may form later at the site of impaction of the embolus. 3 Embolism of the CENTRAL ARTERY OF THE RETINA produces sudden complete permanent blindness in spite of the fact that the retinal cells appear to retain their vitality.

4 IN THE LIVER emboli are usually septic and come from some part of the area drained by the portal system. The condition of Pylephlebitis is described on p 727. 5 EMBOLISM of the MESENTERIC VESSELS leads to one form of acute intestinal obstruction (p 682).

6 IN THE LIMBS the embolus usually lodges at the bifurcation of the main vessels e.g. at the termination of the popliteal artery. The symptoms are sudden agonising pain below the site of impaction tenderness at this point and coldness numbness loss of power and loss of distal pulse in the limb. If the patient is seen within twelve hours of the impaction of the embolus the artery should be exposed opened longitudinally and the clot removed. The vessel wall is sutured with vaselised silk with the utmost care. The results of this operation of peripheral embolectomy are distinctly encouraging. If this operation is not done gangrene will follow in almost every case though recovery is not impossible. I have now removed one saddle shaped clot from the bifurcation of the aorta one clot from each common iliac artery in the same patient and a clot from five common femoral vessels. In all except the second case gangrene was averted.

Success largely depends upon the time factor not a moment must be wasted in transferring a patient to an operating theatre. The best results will be seen in those patients who are operated upon within four hours.

7 In the SPLEEN and KIDNEY embolism causes pain swelling and a slight rise of temperature. In the kidney there will be a slight transient hæmaturia.

## INJURIES AND DISEASES OF THE VEINS

### INJURIES OF VEINS

Subcutaneous Rupture of a vein is commonly seen in association with fractures dislocations and severe contusions while varicose veins may rupture subcutaneously from quite trivial blows. Although the vein walls do not curl up and retract in the same manner as the intima of an artery the blood pressure is so much lower that the extravasated blood quickly compresses the vein and arrests the bleeding. When a large vein is injured there will be some local swelling and cedema of the limb but the swelling does not pulse and the distal pulse is not weakened.

*Treatment* consists in firm bandaging and in the case of a large vein elevation of the limb for a week.

Wounds of Veins are very common as the result of penetrating injuries and of surgical operations. Small veins readily collapse and bleed little but hæmorrhage may be profuse from the larger veins, especially if they are diseased or if they are injured where passing through a layer of fascia which prevents them from collapsing. Venous hæmorrhage is a continuous steady welling up of dark blood which is easily controlled by light pressure. Wounds of the lateral wall of a vein should be closed by a lateral ligature a vaselined thread suture or a muscle graft. The ligature of the main vein of a limb may be unavoidable but it should never be done unless absolutely necessary as it will probably lead to severe cedema.

**Air Embolism.**—Injuries of large veins, particularly those near the thorax may give rise to air embolism owing to air being sucked into the vein with each inspiration. If a sufficient amount of air reaches the heart death may follow from cardiac failure. When the condition occurs during an operation a hissing noise is heard and the patient becomes pale and collapsed with a weak running pulse and widely dilated pupils. The heart action is irregular and auscultation reveals hissing and gurgling noises. If the patient survives no ill-effects remain. This condition is very rare and can always be avoided by proper care in operating large veins being identified and clamped before division. If a large vein is opened the bleeding must be stopped by pressure and the wound filled with saline. Each end is then found and ligatured. If air embolism has occurred the patient's head must be lowered, injections of camphor ephedrin and digitalin given and, if the heart's action is failing the peritoneum should be opened and cardiac massage performed or the right ventricle may be aspirated.

## DISEASES OF VEINS

**Phlebitis**, or inflammation of a vein is invariably accompanied by thrombosis and so many of the clinical signs and symptoms are referable to the latter that thrombo-phlebitis is a more exact term. Two forms are described

**SIMPLE PHLEBITIS** is a localised inflammation of the vein wall, resulting from (1) injury (2) a low-grade infection (3) spread from an inflammatory focus outside the vein or (4) a toxic complication of typhoid fever, gout or rheumatism. A red thrombus is deposited on the inflamed walls, obliterates the lumen and spreads for a short distance up and down the vein, but it is unlikely to become infected and the danger of small pieces of clot being detached and forming emboli is slight. It is commonly seen in varicose veins after mild trauma and in patients who have been seriously ill and confined to bed without being able to move about. It is therefore a complication of pregnancy and of operations on the abdomen and pelvis. The changes in the vein consist in a thickening of its walls and a reddening of the endothelium, to which the thrombus in this case becomes closely adherent. Organisation and possibly subsequent canalisation of the clot are the end results.

**Symptoms**—Phlebitis of superficial veins is most common in the internal saphenous vein and its radicles particularly if these are varicose. There is a sudden onset of pain in the vein, the temperature rises to 100° or 101° F and the patient feels unwell. The affected length of vein becomes swollen and tender and can be felt as a hard cord with localised knobs corresponding to the valves or varicose pouches. The overlying skin is dusky red, hot and oedematous. Owing to the abundance of collateral anastomoses there is no interference with the blood return from the distal area. These attacks are usually followed by organisation and fibrosis. A spontaneous cure of a varicose vein being thus achieved.

Phlebitis of deep veins usually affects the main trunks of the limbs—the ilio femoral, popliteal and axillary. The onset is also sudden there is the same localised pain in the affected vein and fever is present but the local signs are slight whereas the distal swelling is likely to be very marked. The signs of deep phlebitis are in fact chiefly those of the accompanying thrombosis. This condition is well exemplified by the puerperal white leg in which the lower extremity becomes swollen, white and oedematous (phlegmasia alba dolens). Deep phlebitis may end in fibrosis of the vein, but more often the thrombus becomes canalised and the circulation is restored.

**Treatment**—The danger of embolism dictates a safety first policy. The results of the injection treatment of varicose veins suggests that a superficial patch of thrombosis need not be taken so seriously as in the past. The limb should be kept at rest, painted with glycerin and belladonna and bandaged over a generous layer of cotton wool. Ten ounces of 0.5 per cent. solution of sodium citrate in normal saline injected intravenously helps to relieve the pain and localise the thrombosis. As soon as the redness, heat and tenderness have subsided

the area should be strapped with elastoplast and the patient allowed up. Deep phlebitis does need to be treated with great care patient must be kept in bed at least a month and massage infra red therapy started at the end of the sixth week to reduce swelling and restore the circulation. Many months may elapse before the limb regains its normal size and shape.

**Prevention of Thrombosis.**—HEPARIN is a natural anticoagulant found in many tissues especially the liver and lungs. Although it cannot remove clot already formed it does prevent any addition to it. It is prepared as a solution for intravenous use and the exact quantity required has to be carefully checked in each patient so that the clotting time is increased to about fifteen minutes. An average dose is about 10 units an hour in normal saline and if this is continued for any length of time—as it must be—the cost becomes a very serious disadvantage.

DICOUMARIN has the same use as heparin. It is administered by mouth but it has the disadvantage of giving a cumulative effect which may lead to an undesirable prolongation of its anticoagulant results. So grave is this danger that this drug should NEVER be given except in a hospital fully equipped to carry out all the necessary repeated laboratory investigations.

Recently TROMEXAN has been introduced. It is used in the same way as dicoumarin but has not the same cumulative dangers.

Some of the most promising fields for the use of heparin are —

1. Conservative vascular surgery. Operations upon blood vessels e.g. embolectomy repair of arteries and veins repair of arteriovenous aneurysm often fail because clot is deposited upon the intima traumatised by the operation.
2. War surgery. Under ideal conditions it may be possible to save limbs from gangrene by restoring the continuity of the main vessels.
3. Post-operative thrombosis. As we have seen on p. 293 after any operation may be followed by intravascular clotting and it is hardly practicable to give heparin as a routine. But if immediately after the lodgment of a small embolus heparin is administered it is possible that further embolism may be prevented.
4. Constant drip saline and blood infusions may be kept flowing for many days without clot forming in the cannula.

Harold Dew suggests that a pre-thrombotic phase exists which may be recognised by testing the coagulation times. Routine tests may identify such cases in whom prompt heparinisation would prevent thrombosis.

**INFECTIVE PHLEBITIS** is the more serious but less common type. The preliminary changes are the same as in the simple variety but the clot is infected and slowly breaks down to form dirty greyish pus as the thrombus spreads more extensively both up and down the vein. The inflammation affects the tissues round the vein and an infective periphlebitis follows. Finally an abscess forms primarily inside the vein but later spreading outside it. Small pieces of disintegrating

clot are likely to be detached and septic emboli thrown off into the blood stream

*Symptoms*—The picture of simple phlebitis rapidly changes with the advent of infection. The patient becomes gravely ill with rigors and a high temperature of  $103^{\circ}$  to  $105^{\circ}$  F the local condition becomes more extensive and less circumscribed and diffuse suppuration occurs

*Treatment*—The pus must be evacuated by suitable incisions and if there is an extensive area of periphlebitis this must be laid open and drained. If septic emboli are being set free the vein should be ligated on the proximal side, e.g. lateral sinus thrombosis (p. 409) but this can only be done if a single venous trunk is affected. If several veins in a limb are affected, and if treatment does not put an end to the shower of emboli, amputation will have to be considered as a life-saving measure. Chemotherapy is of course essential

### VARICOSE VEINS

A Varicose Vein is one which has become permanently dilated lengthened and tortuous. This condition may affect the whole length of a vein or only small isolated patches and although theoretically any vein is liable to varicosity yet in practice only the veins of the thigh and leg the spermatic cord, the anal rectal region and the lower end of the oesophagus are involved. Varicoceles are described on p. 858 and hæmorrhoids on p. 695. The oesophageal varices occur only in cirrhosis of the liver. The following description applies to varicose veins of the legs

*Etiology*—Varicose veins are rarely seen before the age of 15 years, but afterwards they are very common in both sexes and at all ages. Women are affected more than men because of the frequency of the condition in pregnancy. The exact causation is unknown, but there are many contributory factors

1 Congenital defects e.g. weakness of the vein wall absence or incompetence of valves or over-development of the cribriform fascia in the region of the saphenous opening. The theory of congenital predisposition is upheld by the varix which appears in youth affects many members of the same family and often the same part of the same vein in that family

2 Prolonged standing Waitresses are particularly liable to the condition

3 Obstruction to the vein. Tight elastic bands e.g. garters in men and the lower end of knickers in women produce persistent distension of the veins so also may the pregnant uterus and other abdominal or pelvic tumours

4 Obstruction to the deep vein leads to a compensatory dilatation of the superficial veins e.g. in the white leg of the puerperium and in typhoid thrombosis

5 Arteriovenous aneurysms cause varicosity of the veins

6 Rupture of the valves may occur in athletes and accounts for the frequency of varicose veins in an unexpected group of people

7 The internal saphenous vein contains a long column of blood flowing against gravity. As soon as the valves cease to function properly a vicious circle is formed and the varicosity rapidly increases in size and extent.

*Pathology*—A varicose vein is thickened, tortuous and brittle. When cut across it remains cylindrical and does not collapse. The thickening is irregular and patchy and weak spots are left through which thin walled pouches project forming little varices on the main varicose vein. One such secondary varix may occur at the upper end of the internal saphenous vein near the saphenous opening and if it reaches an appreciable size it is called a saphenous varix. Microscopically the vein has lost most of its muscle fibres which are replaced by fibrous tissue.



FIG. 144

Bilateral varicose vein, very prominent in the thigh

*Symptoms* of uncomplicated varicose veins are dull aching pains in the leg below the knee with or without swelling at the ankle. The enlarged veins can be seen beneath the skin (Fig. 144) their extent, prominence and tortuosity varying widely in different patients. In long-standing cases there may be such thickening of the skin and subcutaneous tissues that the veins are not obvious but can easily be felt as grooves or gutters. A venous thrill can always be felt in a saphenous varix and for some distance below it. Trendelenburg's test is of some importance. When the patient lies down and the limb is elevated the veins empty. The internal saphenous vein near the opening is then firmly compressed and the patient asked to stand up when blood will slowly fill the veins from below upwards. When the pressure

is released a sudden rush of blood from above to fill the veins below is clear evidence that the valves are faulty.

*Treatment*—A Palliative Treatment consists in the removal of any cause of obstruction, the application of a crepe velpeau bandage, or of an accurately fitted elastic stocking. These stockings are expensive, they need to be renewed twice a year and patients find them hot and irksome. No patient should be refused injection unless the general condition renders it inadvisable or there is ground for belief that it will not prove of much value.

*B By Injection.*—The obliteration of the lumen of the vein by the injection of irritant drugs is now the established method of treatment, with or without ligature. The only contraindications are the occlusion of the deep veins by previous thrombo-phlebitis and such indifferent general health as to make injection inexpedient or unsafe. Many substances have been used, but the following are established as being the most efficacious. Sodium salicylate in 20, 30 and 40 per cent solutions; sodium morrhuate in 5 and 10 per cent solutions; guaiac and urethane; and lithium salicylate (30 per cent). Sodium salicylate

has the disadvantage of being painful, but all give excellent results. The patient lies on a couch (there being no need whatsoever for him or her to be standing up) and if the veins are NOT prominent a band is placed round the leg. A very fine hypodermic needle (No 18 or 20) is inserted into the vein. The beginner will be well advised to withdraw a little blood into the syringe to satisfy himself that the needle is in the lumen of the vein. The band is removed, the vein emptied of blood and the injection made. The length of vein affected by each injection varies considerably but a reaction of 2 to 8 in. may be expected. No estimate of the number of treatments required should be given until the result of the first has been seen. If any solution leaks into the subcutaneous tissues pain is felt and sloughing may follow. After the injection a small pad of sterile gauze is firmly bandaged or strapped into position and worn for six hours. There is no need for patients to lie up but on the contrary they should be encouraged to continue their daily occupation at once. The effects of the injection are as follows within six hours the injected vein becomes painful and tender in a varying length, and on the following morning it is thickened and the overlying skin may be red and hot. The pain redness heat and tenderness wear off in a few days but the thickening remains for six to eight weeks during which time the thrombus is organising until finally nothing remains but a fibrous cord. It is important that patients should be forewarned of this sequence of events lest they imagine the treatment has taken an unexpected course or has failed.



FIG. 145  
Severe degree of varicose veins with area of pigmentation.

**C Operative.**—If a saphenous varix is present if the vein is greatly dilated in the thigh if a thrill on coughing can be felt in the varices below the knee and if Trendelenburg's test is positive the internal saphenous vein must be ligated. It is exposed at its junction with the common femoral vein and  $\frac{1}{2}$  in. of it removed between two ligatures. It is essential that the proximal catgut strand should be placed as near to the main vein as safety permits, and that the three tributaries of the superficial vein be tied also. In most patients other communications exist between superficial and deep veins. Whenever there are recognised they also should be tied off. In a small number of patients the external saphenous vein will be



dilated and a similar ligature operation will be needed at its junction with the popliteal vein

*Complications* — *A* Pigmentation of the skin is seen in men of long standing. It is due to deposition of blood pigment (Fig 145)

*B* Varicose eczema is preceded by pigmentation and is due to stasis of blood in the skin combined with the chronic irritation of dirt or clothing. It may readily pass into—

*C* Varicose ulcer described on p 170

*D* Thrombo-phlebitis is very common in varicose veins after a fall or minor injury

*E* Haemorrhage results from spontaneous rupture, in ulceration. Profuse bleeding occurs from both ends of the vein. It shows no signs of ceasing as the thickened vein does not collapse. It may prove fatal if the patient is intoxicated and no help is at hand. It can be controlled by simple pressure over the bleeding point by elevation of the leg

*F* Recurrence. Experience has shown that the anastomoses between the superficial and deep venous systems in the lower extremities are more extensive than was generally believed. For these reasons a method of treatment can be expected to guarantee permanent

### TUMOURS OF THE BLOOD VESSELS

The tumours arising from the blood vessels are known as Haemangiomas and are of four varieties

*Capillary Haemangioma* (or Telangiectasis) is usually a coralliform growth of tubular capillary vessels containing blood. They are of unequal size and have a very delicate endothelial lining supported by a fine fibrous stroma. They constitute the different types of birth marks or (navi) which are seen chiefly in the neck, face, hands. The 'spider naevus' occurs on the face as a bright red point of capillaries from which spread fine red radiating lines. 'strawberry' and 'port-wine stain' naevi may reach large size and affect a considerable area of skin. The tumour is not above the surface and is a deep purple or violet colour. They are sometimes associated with other tumours of the skin, such as the pigmented hairy mole and the cavernous angioma. They are found in mucous membranes and in viscera

*Treatment*—Some naevi are readily destroyed by the application of CO<sub>2</sub> snow the galvanic cautery electrolysis or radium. Those which are best left alone as their destruction may lead to scarring which is even more disfiguring than the original naevus. Occasional excision and skin grafting may be required

*Cavernous Haemangioma* occurs either as a congenital malformation in the subcutaneous tissue (Fig 146) or as an acquired growth in an internal organ e.g. the liver. Its walls are thicker than those of a capillary naevus. Large blood spaces are formed in it and altogether a more fleshy tumour. In the subcutaneous tissue it forms a soft vascular swelling blue in colour (Fig 147) which can be reduced in size by pressing the blood out of it with

returns to its normal size when the compression is removed. Occasionally its surface becomes infected and it forms a rapidly growing fungating tumour (Fig 148) In the liver it usually remains undiscovered except in the post-mortem room.



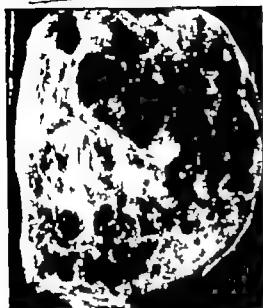

FIG. 146

Large hemangioma from the subcutaneous tissues of the thigh.

FIG. 147

Hemangioma on the back of a small child.

*Treatment* is excision cauterisation or injection with a sclerosing solution.

Plaxiform Angioma is one in which the main bulk of the tumour is composed of arteries. There are two varieties

1 THE CIRSOID ANEURYSM is most commonly encountered in the temporal region of the scalp. It may follow injury develop from a pre-existing cavernous haemangioma or arise spontaneously. Large tortuous pulsating arterial channels can be seen beneath the skin. It is soft compressible and the component vessels are easily felt. There will be a thrill and a systolic bruit while the patient complains of a loud continuous rushing or roaring sound.

*Treatment* is far from satisfactory. The ideal procedure would be total excision combined with ligature of all the vessels that feed the tumour but this is usually impracticable. Bilateral ligature of the external carotid arteries may have to be tried.

2 THE ANEURYSM BY ANASTOMOSIS consists of much smaller arteries together with veins and capillaries. It occurs in the scalp, neck and upper extremity and one form is found in the interior of bones in which it may closely mimic a pulsating sarcoma.

*Treatment* is by excision, electrolysis or radium.



FIG. 148

An infected hemangioma.

**Glomangioma.**—This rare tumour arises from a normal glomus (Fig 149) which is a direct communication between arteriole and venule occurring in the subcutaneous tissues principally in the terminal segments of fingers and toes. Its function is in the nature of a "shunt" or short circuit and is concerned with regulation of temperature.

This tumour is composed of a plexiform mass of vessels surrounded

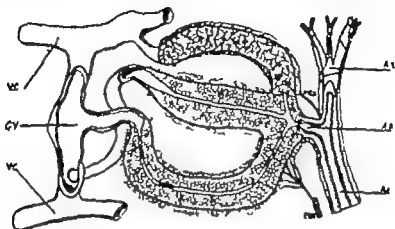

FIG 149

Normal glomus: A1, arterioles to capillaries; A2, glomus artery; A3, small artery to skin; V.C., collecting veins; G.V., glomus vein; M.N., myelinated nerves; N.M.N., non-myelinated nerves. (After Macleod.)

by a well-defined capsule. They are lined by a single layer of endothelial cells and their walls consist of a thick coat of glomus cells and smooth muscle. Numerous nerve fibres both myelinated and non-myelinated can be seen.

Clinically they are quite small (from 3 mm. to 3 cm.) of a blue or purple colour and at first sight suggest a blood blister. Some of them can be emptied by pressure. Subungual tumours are likely to betray their presence by a faint tinge of cyanosis showing through the nail. Pain and exquisite tenderness are the outstanding symptoms.

Treatment consists in excision.

R. M. HANDFIELD-JONES

## CHAPTER XVI

### THE DISEASES OF THE LYMPHATIC SYSTEM

#### THE LYMPHATIC VESSELS

#### INJURIES TO THE THORACIC DUCT

**T**HE thoracic duct opens into the junction of the left subclavian and internal jugular veins or into either of them just distal to their union. The duct usually divides into several small channels before reaching its termination so that a wound close to the veins is more likely to involve one of the terminal branches than the main duct itself. Injuries to the duct in the neck occur during operations in the supraclavicular triangle as a result of gunshot and stab wounds and rarely as a complication of a fracture of the clavicle. If the wound is recognised during the operation, a little spurt of chyle will be seen with each expiration but usually it remains unsuspected until the subsequent dressings are found saturated with chyle or until a fluctuant swelling appears beneath the healing skin incision. The divided duct should be ligated if possible failing which the wound must be packed with gauze even if the main duct is ligated little anxiety need be felt as the intrathoracic anastomoses with other lymph channels will ensure adequate drainage.

The thoracic duct may be injured in the thorax by a fracture of the spine penetrating wounds or by crushing accidents and the chyle may flow into the pleural cavity (chylo thorax). In the abdomen the receptaculum chyli may be injured by crushes or penetrating wounds or may rupture spontaneously from over-distension if the duct is obstructed by the pressure of growths or masses of glands in the mediastinum. In such cases chyle collects in the peritoneal cavity (chylous ascites) and may appear in the urine (chyluria).

The right lymphatic duct may be injured in the right supraclavicular triangle but little trouble results and if a fistula does form it heals rapidly. Extensive removal of glands from any area may be followed by a flow of lymph which delays the healing of the wound until in about four weeks time new lymphatic vessels are formed.

#### LYMPHANGITIS

Acute Lymphangitis is most commonly seen as the result of infections of the fingers or the foot. It is fully described on p 266.

Chronic Lymphangitis may follow the imperfect resolution of an

tissues become swollen from solid oedema, which does not pit on pressure. Later a diffuse hyperplasia occurs the skin being greatly thickened and coarse. Warty outgrowths and lymph vesicles appear on the surface and a profuse lymphorrhoea may result from rupture of the latter. The leathery skin is liable to fissuring ulceration and recurrent attacks of lymphangitis. There are two types of elephantiasis.

**The Filarial Type.**—Elephantiasis Arabum is seen in Barbados, the West Indies, China, Japan, Malay States, India, and South America, and is due to obstruction of the lymphatics of the inguinal region by the worm *Filaria sanguinis hominis*.

The infection is transmitted by a mosquito (*Culex fatigans*) in which the intermediate stage of the life-history of the worm is passed. The female worm settles in the inguinal lymphatics and gives rise to countless embryos which either block the lymph vessels or enter the blood stream, in which they may be seen under the microscope during the day (*F. diurna*) or the night (*F. nocturna*). A patient thus infected will pass on these embryos to the mosquito which bites him and in this way the cycle is complete. The overgrowth of the skin may be enormous, the scrotum especially being so affected that it may rest on the ground when the man is seated on a chair (Fig. 150).



FIG. 150

Elephantiasis involving the scrotum and lower extremities of a native of India.

The Non filarial Type includes all those cases of skin hypertrophy which follow any of the above-mentioned causes of lymphatic obstruction. There is also a type which is indistinguishable from the filarial except that the parasites are not present and no cause can be found, although there are grounds for believing that some may be due to a low grade streptococcal infection. The author has had eleven cases of this type, all in women, six of whom lived in seaport towns in the South of England and in whom the legs were affected to varying degrees (Fig. 151).

**Treatment is most unsatisfactory.** If the lymph vessels containing the parent worms can be identified they should be excised. If the disease is limited to the scrotum this should be amputated. Sampson Handley's method of making strands of silk act as artificial lymphatics (lymphangioplasty) has had some success in cases of brawny arm, but none in the lower extremity. Kondoleon's operation consists in the excision of elliptical portions of skin, subcutaneous tissue and

## THE LYMPHATIC GLANDS

### ACUTE LYMPHADENITIS

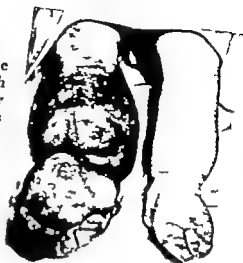

FIG. 151

Non-filarial elephantiasis.

Acute inflammation of a lymphatic gland is due to its infection with pyogenic organisms carried to it by the lymph vessels from a septic focus within its drainage zone. Staphylococci and streptococci are the usual invaders and as they gain entrance from the outside the primary focus is in the skin, subcutaneous tissues or mucous membranes of the upper air passages and mouth. Such a focus can usually be identified but at times this may not be possible either because it has already subsided or because it is too small. The lesions which give rise to acute lymphadenitis are not very serious as a rule for the grave deep-seated and spreading infections such as gangrene and cellulitis do not affect the glands. If the primary focus clears up rapidly and the patient's general resistance is good resolution will occur without suppuration, but the tendency is for the glands to soften and break down. The inflammation will then spread to the periglandular tissues and the glands become matted together and in some unusually virulent infections periglandular suppuration may occur leading to a diffuse spreading cellulitis. It has been noticed that lymph glands may swell up and suppurate after an injury which has not produced any abrasion or entry for sepsis to account for the adenitis. It is assumed that organisms may lie latent in the gland and be stimulated into activity by injury.

*Symptoms* vary with the severity of the infection. The primary focus may or may not be identifiable. The intervening lymph vessels may be the seat of a typical lymphangitis or the glandular swelling may be independent of either. The glands rapidly become enlarged, painful and tender and if they are superficial the skin over them is red hot and oedematous and the surrounding tissues will be infiltrated. Many of these infections subside without suppuration but in others the swelling becomes soft in the centre and an abscess forms. The local pain tenderness and infiltration increase and the patient becomes progressively ill with a raised temperature and severe malaise.

*Treatment*—The primary focus must be sought for and suitably treated. Local treatment includes antiphlogistine poultices, radiant heat baths and short-wave therapy and when suppuration occurs an incision must be made and drainage obtained. The organism will be cultured for penicillin and sulphonamide sensitivity and chemotherapy instituted in suitable cases.

Acute Cervical Adenitis follows sepsis in the

pharynx and teeth when the upper deep cervical group will be affected it also results from sepsis of the scalp (e.g. pediculosis) the face (e.g. impetigo) and the lips when the superficial cervical group is inflamed. Incisions should follow the skin creases and cut across the fibres of the platysma muscle.

A specific variety known as glandular fever or infective mononucleosis may give rise to difficulties in diagnosis (p. 45).

**Acute Axillary Adenitis** may complicate infections of the fingers and hand lymphangitis in the forearm boils in the axilla and breast abscesses. The infection may be superficial but more frequently is deeply situated in the axilla and if pus ruptures out of a gland it will spread widely beneath the pectoral fascia and may reach the clavicle. Incisions should be placed midway between the axillary folds and extend from above downwards the abscess being opened and drained by Hilton's method.

**Acute Inguinal Adenitis** is less common than the foregoing. It results from infection in the lower extremity penis scrotum vulva, perineum, buttocks anal canal and the lower part of the abdominal wall. A vertical incision is not only the safer method but also has the added advantage that when the patient is sitting up it will gape, better drainage being thereby assured.

In all these abscesses aspiration of the pus with injection of 4 c.c. of penicillin solution may be tried before incision.

### CHRONIC LYMPHADENITIS

**Chronic Simple Lymphadenitis** is more common than is generally supposed for many chronic enlargements of lymph glands are diagnosed clinically as tuberculous while showing no evidence of tuberculosis histologically. This condition is commonly seen in the neck following chronic sepsis in the scalp of children and infections of the tonsils adenoids and teeth in people of all ages. The chronic adenitis may be due to an incomplete resolution of an acute attack, but is often the initial lesion. The affected glands are moderately enlarged, rounded, firm but not hard, only slightly tender and painful, and not adherent to each other or to surrounding structures. Suppuration is unlikely to occur and when it does the infection is primarily tuberculous. Hard shotty glands in the groin are palpable in all men and many women, and are said to be due to slight injuries, strains and muscular action whereby lymph vessels are ruptured and small resultant hæmorrhages reach the glands.

*Treatment* entails the removal of the primary cause and attention to the general health. If enlargement persists for three months after the cause has been treated the glands should be removed.

**Chronic Syphilitic Lymphadenitis** occurs in all stages of the disease.

1 The primary sore is accompanied by an enlargement of the glands draining the area, and the reaction is usually more severe in extragenital than in genital chancres. This is particularly true of chancres of the finger and lip in which large masses of fleshy glands may arise in the axilla or neck.

2 The secondary stage is marked by a transient slight enlargement of all the glands in the body notably those in the posterior triangles of the neck and in front of the elbow

3 Gummatous affections of the lymph glands are very rare

**Chronic Tuberculous Lymphadenitis** occurs commonly in children and young adults 80 per cent of all cases being before the age of sixteen years It is associated with poor hygienic conditions (lack of air and sunlight) and inadequate feeding It is probable that the glands are prepared for the planting of the tubercle bacilli by having previously been the seat of a simple lymphadenitis The bacilli gain entrance through the upper and lower air passages the mouth and gastro-intestinal tract and very rarely through the skin The glands affected therefore are the cervical, mediastinal and mesenteric The portal of entry is often a chronic septic focus in the tonsils adenoids or teeth but the bacilli may penetrate normal mucous membranes The inguinal and axillary glands are not commonly affected though the latter may be involved in a spread of infection from the neck The pathological changes in the glands differ in no way from those described as occurring generally in tuberculosis (Chap IV)

The first stage of the disease consists in a soft fleshy enlargement of the gland which may reach several times its usual size but which is otherwise normal in appearance and consistence It is freely movable since the inflammation is as yet confined to the gland parenchyma and there is no periadenitis This stage is characterised microscopically by a proliferation of the lymphoid corpuscles the presence of typical tuberculous giant cell systems and an increase in the fibrous tissue of the gland and of its capsule Early recognition and treatment will succeed in clearing up a number of cases in this stage but the majority will proceed to periadenitis and caseation Caseation starts as minute yellow points of necrosis in the giant cell systems and these gradually enlarge and finally coalesce so that the gland is converted into a caseous mass inside a thickened fibrous capsule outside which periglandular inflammation spreads into surrounding tissues (Fig 152) The glands become matted together and firmly adherent to other structures e.g. in the neck, the internal jugular vein and sternomastoid muscle The ultimate fate of a caseated lymph gland may be

- 1 To remain unaltered for many months
- 2 To undergo spontaneous cure by a slow process of fluid absorption fibrosis and shrinkage until only a small hard nodule remains Such glands frequently become calcified especially in the mesentery
- 3 To form a cold abscess by liquefaction of the caseous contents
- 4 To suppurate owing to a secondary pyogenic infection

*Suppuration* therefore may be due either to liquefaction or to pyogenic infection. In each case pus forms in several foci the spread and coalescence of which lead to the formation of a single cavity Periadenitis becomes more marked than before and several adherent suppurating glands may break down to form a large multifollicular





to be avoided. Curved incisions following the skin creases below the jaw and above the clavicle give the best results (Fig 153). Peradenitis may make the operation difficult and particular care must be taken to avoid the inframandibular branch of the facial nerve the spinal accessory vagus hypoglossal and sympathetic nerves. The common facial and external jugular veins will usually need to be tied and if there appears to be serious danger of tearing the internal jugular vein it should be divided between ligatures both above and below the glands and the intervening portion removed *en bloc*. These operations should never be undertaken lightly as the glandular involvement invariably proves more extensive than is apparent from the clinical examination and further the possibility of a collar-stud extension must never be forgotten in every superficial abscess.



FIG 153  
Incisions for the removal of tuberculous glands in the neck.

Tuberculous axillary glands may be seen as the result of extension from the neck, the breast, a rib or the upper extremity. Complete extirpation of the affected glands is the most satisfactory treatment. Tuberculous glands in the mesentery are described elsewhere (Chap XXVI).

### RETICULOSIS

The term *reticulosis* in its strictest interpretation covers every pathological condition in which cells of the reticulo-endothelial system proliferate in response to some form of stimulus. It would therefore be applicable to every form of inflammation.

Reticulosis however has come to have a more limited application to certain pathological states in which reticulo-endothelial proliferation is associated with a number of fairly well-defined clinical conditions. Although refinements of microscopical classification have led to many named varieties we are here concerned only with Hodgkin's disease, lymphosarcoma, reticulo-celled sarcoma, giant follicular reticulosis and Boeck's sarcoid.

### LYMPHADENOMA

Hodgkin's Disease is a relatively rare condition which affects the lymph glands and the lymphoid tissue throughout the body. It occurs more frequently in men than women and usually first appears in the second or third decade of life though no age is exempt. The cause is unknown, and considerable doubt exists as to its exact nature—either an obscure neoplasm of lymphoid tissue of the type of a malignant lymphoma or a chronic granulomatous inflammation possibly due to a virus infection. Its histological structure suggests the latter while its clinical behaviour supports the former view. The disease begins in one group of glands later spreads to the lymph glands all over the body and attacks the spleen (Fig 154) liver bone marrow and Peyer's patches in the intestine. The groups primarily affected are those in

the neck (Fig 155) groins mesentery and mediastinum and the disease may remain apparently localised for many months—or even years—before spreading widely but in some patients the general involvement occurs rapidly and death may follow within eighteen months of the onset. In rare instances the testis and the female breast have been involved.



FIG 154

Patient showing lymphadenoma of right cervical glands, right breast and spleen. Ascites is present.

The glands themselves become enlarged and on cross-section are homogeneous having lost all differentiation between cortex and medulla (Fig 156). One type presents an increase of fibrous stroma and in this the glands are hard and the disease is slow. Another type has little or no fibrosis and the glands are soft and the progress rapid. The glands may show small grey or white spots and the spleen often contains well-defined nodules of the same variety (hard-bake spleen). The histological picture is characterised by a relative decrease in the number of lymphocytes an increase in endothelial cells, a well marked eosinophilia and the presence of small well-defined multinucleated giant cells containing four to eight nuclei (Dorothy Reid cells).

*Clinically* the group of enlarged glands is very characteristic. The swelling is large and soft, and even to the naked eye the individual glands appear separate. The glands vary in consistency though they never become hard, and always remain discrete and freely movable on each other and on surrounding structures. The skin never becomes adherent and suppuration is unknown. Sooner or later the glands in the axillae groins abdomen and chest are involved and the spleen and liver become palpably enlarged. Mediastinal involvement may lead to venous engorgement and cyanosis in the neck dyspnoea and stridor while ascites may follow enlargement of the abdominal glands. In the later stages especially of the more acute type recurrent attacks of fever occur with painful swelling of the glands. Death follows from cachexia or from mediastinal pressure.

*Treatment* consists in the exhibition of arsenic and of intensive X ray therapy. In the early stages while the enlargement is limited to one lymphatic field a radical removal of all glands in that area is considered justifiable. Such operative intervention is said to make X ray treatment more efficacious and so improve the prognosis. As time goes on treatment becomes less and less useful and fails to prevent a fatal issue nevertheless X rays should be pushed to the ultimate limit of tolerance, as remarkable improvements do sometimes occur and many years of useful life may be preserved.



FIG. 153  
A large mass of lymphadenomatous glands.



FIG. 156  
Lymphadenomatous glands from the neck.



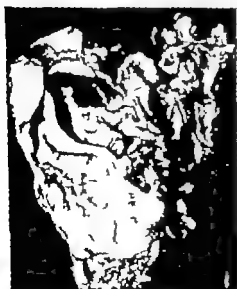

FIG. 157  
Mediastinal lymphosarcoma surrounding and compressing the heart.



FIG. 158  
Secondary carcinomatous glands in the neck with superadded pyogenic infection forming a large abscess.

## LYMPHOSARCOMA

This is a type of round-celled sarcoma arising in lymphoid tissue having certain histological and clinical characters which warrant its description as a separate entity (Fig 157). It occurs in either sex and at any age but especially in younger people and is most frequently seen in the ileocaecal region (arising probably in a Peyer's patch) the mediastinum (in the remains of the thymus) the tonsil and the cervical glands. It begins in one gland or area of lymphoid tissue rapidly spreads by the lymph vessels to neighbouring lymph glands and, bursting through the gland capsule infiltrates the surrounding tissues. The ileocaecal growth spreads in the submucous coat and forms a large mass with the adherent lymph glands. In the mediastinum lymphosarcoma grows rapidly to great size invading the lungs and heart and spreading to the abdominal glands.

Lymphosarcoma forms a large, rounded hard tumour with an irregular surface, and on cross-section presents a whitish homogeneous appearance speckled with areas of hæmorrhage and necrosis. Microscopically it bears a close resemblance to the small round-celled sarcoma the proliferating cell being the small lymphocyte but it possesses a much more abundant framework of delicate intercellular fibrils. Clinically the symptoms depend on the site of the growth, being produced by pressure on surrounding structures. Ulceration will occur if the growth is superficial (e.g. in the tonsils and cervical glands) and a fungating mass will result. The progress of the disease is usually very rapid, and towards the end generalised blood stream metastases occur. Death results from toxæmia, cachexia or cardiac and respiratory failure.

## RETICULO-CELLED SARCOMA

In this disease there are certain minor differences which distinguish it from the foregoing. It affects men more than women and is not so frequently seen in young people. The distribution is similar to that in lymphosarcoma but it starts more commonly in the lymph glands of the neck and axilla and it appears to have an affinity for the testis. Its general macroscopic appearance is indistinguishable from that in lymphosarcoma but microscopically the dominant cell resembles the large lymphocyte.

## GIANT FOLLICULAR RETICULOSIS

There is a small number of cases clinically identical with lymphosarcoma which have such well-defined pathological characteristics that they are classified separately. The proliferation is chiefly confined to the follicles of the reticulo-endothelial system and as a result these stand out prominently if lymph glands or the spleen be cut across.

The prognosis in these three conditions is almost inevitably hopeless. Regressions may occur but eventually death closes the scene.

*Treatment*—In the early stages when the disease appears clinically to be localised to one group of lymph glands complete removal should

## THE DISEASES OF THE LYMPHATIC SYSTEM 3

be advised. Intensive X ray treatment will follow. I have lost an old friend who had had a mass of glands in the neck removed three years and two months before death. During this time he developed an enlarged testis which was removed and it was only six weeks before the end that he abandoned his work as a waiter in the Great Western Royal Hotel.

Recently a new method has been on trial which is being applied to all the reticuloses. Although by no means devoid of danger the administration of nitrogen mustard hydrochloride (2-chloro-ethyl methylamine hydrochloride) has had most striking immediate results. It is given intravenously in doses of 0.1 mg per kilo of body weight once daily for four days. The glandular swellings subside rapidly but the eventual prognosis does not seem to be improved.

### BOECK'S SARCOID

The problem of the exact pathological status of this condition defies decision. It is placed amongst the reticuloses though many pathologists and clinicians believe it to be an atypical manifestation of tuberculosis. The reticulo-endothelial system the lungs and the heads of the phalanges of the fingers may all be affected. At the present time there can be no doubt that the diagnosis of Boeck's sarcoid is made too readily and too often in patients who present a puzzling clinical picture.

### METASTASES IN LYMPH GLANDS

Carcinomatous involvement of the lymphatic glands is common to every type of carcinoma in all parts of the body. The cells invading the lymph glands are similar in all respects to those of the primary growth from which they have come. The gland tissue is replaced by tumour cells which soon spread outside the gland capsule and invade glands in the same group and other neighbouring structures. Necrosis or superadded pyogenic infection will lead to the formation of an extensive abscess the drainage of which results in a fungating and ulcerating growth on the surface. Fig 158 shows such an abscess in the neck.

R. M. HANDFIELD-JONES

## CHAPTER XVII

### THE FACE, LIPS AND JAWS

#### THE FACE

**D**EVELOPMENT—Some simple explanation of facial development is necessary for a thorough understanding of the formation of hare-lip, cleft palate and other abnormalities. At about the fifth week of foetal life the primitive cerebral vesicle extends forward to bend over the anterior end of the notochord. This medial prolongation is known as the frontonasal process. At the same time the stomodaeum (primitive buccal cavity) is encroached on laterally by two pairs of processes the maxillary above and the mandibular below thus giving it the typical quinquiradial appearance. The mandibular processes develop more rapidly and unite across the midline about the sixth week to form the lower jaw. The formation of the upper jaw is more complex and takes longer not being completed until a month after this. The frontonasal process develops on each side of a median groove, an internal and external nasal process. Between these two occurs a pouch which ultimately becomes the anterior nares, and between the external nasal and the maxillary process runs the naso-orbital fissure in which appears the primitive ocular vesicle. The upper lip is formed by the fused internal nasal (or globular) and maxillary process on either side together uniting across the midline. It will be noted therefore that the external nasal process does not take part in the formation of the free margin of the upper lip but by its junction above this level with the united globular and maxillary processes leads to an infolding of the naso-orbital fissure which remains in adult life as the nasal duct running from orbital to nasal cavities. The external nasal process itself forms the external part of the anterior nares. At the same time as these external changes are taking place both the internal nasal and the maxillary processes are sending in deeper subsidiary processes, the former resulting in the rudimentary premaxilla and the latter the hard palate behind and the incisor processes in front. The incisor processes meet in the midline to complete the upper jaw and bear the incisor teeth at the same time excluding the premaxilla from the alveolar margin, these small bones occupying a triangular area immediately posterior to the junction of incisor processes and anterior to the united palatal processes forming the hard palate. The limit of this triangular area is marked in the adult palate by the position of the anterior palatine canal. The reader is referred to Figs. 173 and 174 on p. 345.

#### CONGENITAL DEFORMITIES

Hare-lip is a congenital cleft in the upper lip due to failure of fusion between the internal nasal process and superficially the maxillary and deeply the external nasal processes. The term itself is a misnomer

as the hare lip is a Y-shaped cleft median at the lip margin and dividing above to reach each nostril. Hare lip may be either *simple* or *complicated* (alveolar) either the superficial soft parts alone being involved or the alveolus also split in which latter case the fissure extends back into a cleft palate. Hare lip is further classified as *complete* or *incomplete*. In the former the cleft reaches into the corresponding nostril. Again it may be *unilateral* or *bilateral* or very rarely truly *median*. The unilateral and complete cases are much commoner than the bilateral and incomplete. The frequency of occurrence is approximately unilateral complete 50 per cent, unilateral incomplete 33 per cent, bilateral complete 10 per cent, bilateral incomplete 5 per cent. In the unilateral cases the left side is involved twice as often as the right. The bilateral cases are usually alveolar in type and the failure of development in the incisor outgrowth from the maxillary processes anteriorly. This protruding portion of bone and skin is often called the *os incisivum* and in most cases carries the central incisor deciduous teeth the lateral incisors being on the medial limits of the imperfectly developed maxillary processes.

A flattened nose with splayed nostrils is typical of all cases of hare-lip and the deformity is associated with other evidence of maldevelopment e.g. a bifida talipes syndactylia etc. The minor degrees of hare lip are important only in so far as they are disfiguring. The more severe forms especially if combined with cleft palate lead to difficulty in suckling and later in speech (Fig 159).



FIG 159

A baby with complete unilateral hare lip and cleft palate

Treatment is by operation and this should be carried out as soon as the baby's general condition and state of nutrition permit. Weight is a valuable guide but should not be the sole indication as to time for operation. The more the alveolar (and palatal) involvement associated with the hare-lip the earlier should operation on the latter be undertaken, as the closure of the bony defect behind. In general a partial natural narrowing of the lip should be carried out somewhere between the sixth and twelfth week of life. Many methods are used varying with the type and degree of deformity and the preference of the surgeon. The essential points in all may be briefly summarised. The split lip is dissected up from the maxilla on its under surface through an incision at the reflection of the mucous membrane from lip to gum. This is particularly necessary on the outer side of the cleft and the more the flattening of the



corresponding nostril the higher should this dissection be carried. The edges of the cleft are pared, and if necessary a small piece of skin removed from the floor of the flattened nostril. The two raw sides of the cleft are then united either directly (Rose's method) (Fig. 160) or by means of suitably fashioned flaps (Mirault's method) (Fig. 161). Two or three tension sutures from mucosa on one side through and back through mucosa on the other side are inserted. Buried sutures are best avoided. The red margins of the lip are then carefully approximated, and finally skin and mucous membrane sewn up with interrupted sutures of very fine silkworm gut. A simple collodion or mastisol dressing or Whitehead's varnish may be used. Logan's tension bow is of great service in preventing any pull on the suture line. After treatment should include application of padded splints to the baby's arms to prevent interference with the operation site,

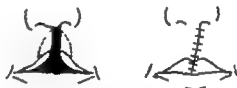

FIG. 160

Diagram illustrating Rose's operation for unilateral hare-lip.



FIG. 161

Diagram illustrating Mirault's operation for unilateral hare-lip.

and most careful feeding with a spoon or preferably a nasal tube. Sutures should be removed about the fourth day but the tension bow retained for a week.

In bilateral cases the treatment of the soft parts is on similar lines but the presence of the os incisivum requires further attention. The skin over this, pared down to a wedge shape can usually be used in remodelling the lip. It is the treated cases of bilateral hare-lip which so often present that most disfiguring tight, flattened upper lip with inverted red margin. For such cases Gillies' cupid's bow operation offers great improvement, but should not be attempted before the age of 10.

**Macrostoma and Microstoma.**—These terms are applied to the conditions resulting from either lack of normal or excessive fusion of the maxillary and mandibular processes in the formation of the cheek, resulting in either an abnormally wide or small oral aperture. Macrostoma is frequently associated with the presence of accessory auricles microstoma with faulty development of the alveolar processes,

especially of the mandible. Macrostoma is treated by paring the outer portions of the cleft and suturing mucosa and skin microstoma by slitting the small orifice laterally and uniting skin to mucosa.

**Facial Clefts, etc.**—(a) A FACIAL CLEFT is due to persistence of the naso-orbital fissure and therefore replaces the nasal duct as a groove running from the outer side of the nostril to the inner canthus of the eye. It is a rare deformity and may be incomplete involving skin only or complete when bone is also affected.

(b) A MANDIBULAR CLEFT is even more uncommon and is the result of non fusion of the mandibular processes in the midline. In its simple form with soft tissues only affected it therefore produces a median lower hare lip. In its complicated form there may be actual absence of bone and even an accompanying bifid tongue.

### INFECTIONS

Certain skin infections e.g. boils and carbuncles erysipelas lupus impetigo syphilis and acne have special significance when occurring on the face. These subjects will be found fully discussed in Chap. III V and XIII.

### GROWTHS AND CYSTS

The following growths may be found on the face benign—papilloma hæmangioma lymphangioma and melanoma malignant—melanoma rodent ulcer and squamous-celled carcinoma. Of the cysts sebaceous and dermoid are those of most frequent occurrence.

Papilloma may occur anywhere on the face and has the usual warty characteristics. Irritation from for example shaving may lead to a malignant metamorphosis and if there is any chance of this happening excision should be advised.

**Hæmangioma.**—Both capillary and cavernous naevi are frequently found on the face and vary in size from a pin's head to a complete involvement of one side. The smaller variety are frequently multiple. The lay names of birth mark and port-wine stain are particularly applied to facial naevi. In the smaller types excision should be carried out where possible if increase in size is noted or disfigurement is considerable. Otherwise for the capillary variety carbon-dioxide snow application is usually satisfactory whilst the cavernous type which if anything favours the eyebrow and eyelid regions may be treated with electrolysis cauterisation or the injection of some sclerosing solution.

Massive and extensive hæmangiomas can be adequately treated only by excision and carefully planned skin grafting.

**Lymphangiomas** are not very common, occur usually in an area just anterior to the external auditory meatus and are of the cavernous and cystic type. They are not large as a rule and should if possible be dissected out.

**Melanomata.**—The pigmented mole is of frequent occurrence on the face. The pigment melanin is found in the deeper layers of the

cutis vera and is partly intracellular and partly extracellular. It is typical of those growths that portions of them are completely un-



FIG. 16.

A malignant melanoma of the cheek.

pigmented. Benign forms exist quite happily throughout life on the face and are in fact often cherished possessions ( beauty spots ). But of their potential malignancy there is no doubt (Fig. 162) and very small irritative factors often in fact unnoticed, are responsible for a change in their character. The onset of malignancy is suggested by a more rapid growth, ulceration and bleeding and by spread in the dermis giving the "melanotic halo". Spread is by the lymphatics. It seems impossible to convince students that these are not always intensely malignant tumours.

Recent survey shows 40 per cent alive and well after five years.

Hence although wholesale removal of all facial moles is not advocated any changes occurring in a simple melanoma should demand excision.

**Rodent Ulcer**—The face is the most common site of the rodent ulcer and the area it chiefly attacks is a triangular one roughly bounded on each side by the outer end of the eyebrow and by the ala nasi probably 90 per cent of rodent ulcers occurring within this area. Its features are described in detail elsewhere (p. 249). Where size and extent of deeper involvement make it possible there is no doubt that excision is the best treatment. Failing this X-ray therapy is preferable to the use of radium (whether by interstitial needles or surface application of plaques) and carbon-dioxide snow and caustics should not be used.



FIG. 163

An unusually large slowly growing warty carcinoma of the face.

**Squamous-celled Carcinoma** is of relatively frequent occurrence on the face. Starting either in a wart or less commonly in a persistent crack or fissured ulcer it slowly develops into the characteristic malignant ulcer. Rarely it forms a huge warty mass (Fig. 163). Glandular spread is late. Treatment is by radium or X-ray therapy.

**Sebaceous Cysts** are frequently found on the face. Their large central pore fixity to skin globular shape painlessness and soft pultaceous feel make them easy to diagnose. Practically all the complications that may accompany sebaceous cysts (inflammation suppuration calcification podunculation rupture and the formation of horns adenomata and carcinoma) are also well exemplified in the face. The only satisfactory treatment is removal with subsequent careful suturing. A certain proportion can be successfully removed from the buccal aspect of the cheek, hence avoiding an external scar. Inflamed or suppurating cysts should be incised and curetted but not excised.



FIG 164

Macrocheilia from a congenital haemangioma. A similar condition is seen in the tongue as a result of a congenital lymphangioma.

**Dermoid Cysts** are again of relatively frequent occurrence and can occur in any of the developmental junction lines of the face e.g. in the midline at the nasion or in the middle of the chin at the outer canthus of the eye in the line of the nasal duct from the inner canthus to external nares or in the line from external auditory meatus to angle of mouth. Typically deep to the skin, fixed to deeper structures often to bone relatively mobile soft and painless they are usually easily diagnosed.

If they occur in or perist until, adolescence they should be carefully dissected out.

## THE LIPS

### CONGENITAL DEFECTS

**Macrocheilia**, or hypertrophy of the lip is of two types congenital and acquired. The congenital variety is either a lymphangioectasis or a cavernous haemangioma (Fig 164) and the typical swollen, firm thick everted lip is further characterised by numerous small lymph vesicles. It is more commonly seen in the lower lip and is treated if the degree of disfigurement merits it by a wedge shaped resection of a complete portion of the lip.

The acquired variety is due to inflammatory causes and may be acute or chronic. The former occurs when acute septic conditions of the skin of, or near the lip are present e.g. boils and subsides to normal once the causal lesion has been adequately treated. Not so the chronic variety which is persistent and progressive and may be due to the fibrosis of either tuberculous or syphilitic infections. The

tuberculous type is usually seen in children or young adults affects chiefly the upper lip and is due to a chronic lymphangitis. The lip is swollen with a firm brawny oedema, and often presents multiple fissures and cracks. It is to this type that the term 'strumous lip' is applied. Syphilitic macrocheilia occurs in the tertiary stage of the disease and is typically confined to the lower lip. The hypertrophy is due to a diffuse fibrosis. Treatment of both these latter varieties is that of the causal disease.

### ULCERS

Ulcers of the lips may be simple herpetic, syphilitic, tuberculous or malignant.

(a) Simple Ulcers (cracked or chapped lips) are usually due to exposure particularly in those who are suffering from a 'cold'. Such patients frequently have other evidence of poor circulation, e.g. chilblains. The ulcers mainly on the lower lip take the form of superficial and very painful fissures which are kept open by the continual movements of the lips in talking and eating. They tend to heal spontaneously and are best treated by a simple emollient such as zinc ointment or lanoline. Stubborn and very painful fissures should be touched with the silver nitrate stick.

(b) Herpetic Ulcers occur on both lips but as a rule are unilateral. A series of submucous vesicles appear usually in a patient with some catarrhal condition of the respiratory tract and these are surrounded by small painful inflamed areas. The vesicles soon become purulent, burst, dry up and heal rapidly within a week or ten days from their onset. The surface application of absolute alcohol, surgical spirit or some astringent lotion may relieve pain and hasten resolution.

(c) Syphilitic Ulcers are of four types—congenital (really tertiary in character), primary, secondary and tertiary. The congenital ulcers take the form of deep fissures and cracks occurring particularly at the angles of the mouth. Secondary infection leads to further extension and when healing ultimately takes place radiating scars extending out into the cheek (*rhagades*) provide a very characteristic feature in the congenital syphilitic facies.

The primary ulcer (chancre) is acquired by contact infection with a secondary syphilitic or some object (e.g. glasses, cups, pipe etc.) used by him. It is rather more frequently seen on the upper lip than on the lower. It is a flat ulcer without the typical induration of the genital chancre, tends to involve neighbouring skin more than mucosa, and is accompanied by a more intense infiltration of surrounding tissues and a more marked glandular (submaxillary) enlargement than is seen elsewhere. (Fig. 11 on p. 35).

The secondary ulcers on the other hand, affect mucous membrane almost entirely and are therefore more in evidence on the inner aspects of the lips particularly near the angles of the mouth. The typical shallow elongated 'snail track' ulcers are seen with their surrounding mucous tubercles. They are surprisingly painful.

The tertiary ulcer is essentially a broken-down gumma and has the characteristic serpiginous edge punched-out deep crater and sloughing floor. Gland involvement is minimal.

The treatment of all types is that of the general disease.

(d) **Tuberculous Ulcers** are of two types—the fissures already described which by their secondary infection lead to the strumous lip of children and the lupus ulcer a progressively spreading and destructive superficial ulcer preceded by a crop of pale tubercles.

(e) **Malignant Ulcers** form one variety of squamous-celled carcinoma of the lip. The thickened rolled everted edge indurated base and unhealthy ragged floor are characteristic. They are more commonly found in the lower lip.

Rodent ulcers may occur chiefly on the upper lip.

### GROWTHS AND CYSTS

Benign growths of the lip include papilloma and hæmangioma. malignant growths rodent ulcers and carcinoma. The mucous retention cyst is that most commonly found.

(a) **Papillomata** favour the lower lip particularly the neighbourhood of the angle of the mouth. Seeding from one lip to another is frequently seen. They appear as the usual warty cauliflower excrescence and the absence of basal induration, superficial ulceration and glandular involvement differentiates them from the papilliferous type of carcinoma. In view of the fact that they grow and multiply and that ultimately some assume malignant characteristics they should be excised locally.

(b) **Hæmangiomata** are seen in both their capillary and cavernous forms and show no particular preference for one lip. If small they should be excised completely, otherwise they are best treated by diathermy, electrolysis or the injection either of boiling water or some sclerosing fluid.

(c) **Rodent Ulcer** is not common on the lips and when found is usually on the upper. Starting as a hard nodule it gradually breaks down to form the chronic non healing ulcer which resembles carcinoma except that it lacks the characteristic peripheral induration and accompanying glandular involvement. Such ulcers react well to radiotherapy (p 233).

(d) **Squamous-celled Carcinoma** of the lip is of relatively common occurrence. It is practically limited to males 95 per cent of cases occurring in men. These patients are usually elderly and it is said that many of them have a syphilitic taint. The close relation of continual trauma—e.g. the clay pipe smoker—to the incidence of this growth is well proved. It occurs more frequently on the lower lip and near the corner of the mouth (Fig 105).

The growth is a typical squamous-celled carcinoma with well marked cell nests. It may be morphologically either papilliferous ulcerative or infiltrative. The papilliferous type may start as an apparently simple wart or may assume malignant characteristics—

induration ulceration and secondary glandular involvement—from the first. This type soon fungates and so becomes secondarily infected. The ulcerative variety starts with induration in an already existing fissure. The infiltrative type shows no superficial ulceration but a generalised thickening and hardening of a part of the substance of the lip. It is not common.

All malignant growths of the lip are characterised by their relatively slow rate of advancement. Glandular involvement is late, after about a year and not marked until the primary growth is very advanced. The glands affected are the submaxillary and submental with extension to the upper deep cervical in the later stages.



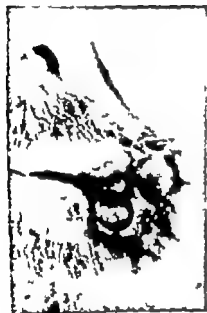

FIG. 162

A squamous-celled carcinoma of the lip at the angle of the mouth.

Secondary infection leads to matting of the groups of glands and ultimately in the worst cases these break down, fungate on the surface and may lead to the patient's death from exhaustion due to pain and toxæmia secondary to widespread sepsis or hæmorrhage. Generalised metastases are exceptional.

*Treatment*—Any indurated area in the lip be it warty or ulcerated, should be regarded with suspicion and a biopsy performed.

If operable the primary growth should be treated by excision a wide wedge of the lip being removed.

These growths react well to radiotherapy (p. 233).

The lymph drainage field is not treated until demonstrably involved, when a block dissection must be performed.

(c) *Mucous Cysts* of the lips occur on the inner aspect more commonly of the lower lip. They are retention cysts of the small mucous glands and are due to fibrosis of the opening of the duct probably the result of trauma during biting the lips. They present as small tense smooth swellings, spherical in shape and typically contain a thick mucoid fluid.

*Treatment* is excision.

noes and accessory air sinuses. Thus there is always considerable risk of sepsis with secondary bone necrosis. In the absence of this complication union is rapid and treatment is conservative and symptomatic. If depressions in the neighbourhood of the zygoma are likely to be disfiguring they should be elevated either by the use of a blunt hook through a small incision or in complicated cases by open operation.

The Mandible is also usually fractured by direct violence but indirect violence, i.e. a force applied to one part or side of the lower jaw producing a fracture in another part of the opposite side, accounts for a definite percentage. Pathological fractures due to underlying bone disease are relatively common.

The mandible can be fractured at the following sites —

(a) BODY—This is usually due to direct violence and occurs through the weakest part of the bone at the level of the canine fossa, just anterior to the mental foramen. Unless bilateral when the separate middle fragment is drawn markedly downwards and backwards displacement is not usually very great. The outer fragment tends to be pulled upwards and slightly backwards. Owing to the firm attachment of the buccal mucous membrane to the alveolar periosteum practically all these fractures are compound.

(b) ANGLE—In this another direct-violence fracture the line of cleavage passes up obliquely from the junction of body and ascending ramus to the alveolar margin either in front of or behind the last molar tooth. If complete they are again usually compound. Displacement is minimal.

(c) ASCENDING RAMUS—Usually the result of direct violence not compound and, owing to the mass of muscle on both internal and external aspects shows practically no displacement.

(d) NECK or CONDYLE—More usually is due to indirect violence not compound, although the temporo-mandibular joint may be involved and shows a typical deformity. The small upper fragment is drawn forwards and slightly inwards by the action of the external pterygoid muscle, the remainder of the jaw being displaced to the side of the injury.

(e) CORONOID PROCESS—Fractured either by direct violence or muscular traction is pulled upwards by the temporal muscle.

Diagnosis of mandibular fractures is usually simple. The history of injury with subsequent pain swelling discoloration and loss of function (opening and closing the mouth) make a characteristic picture. Crepitus is easily elicited in the common fracture of the body and irregularity in the line of the teeth with displacement of the fragments of the jaw clinches the diagnosis. The pain at first is considerable and is probably due mainly to tension of the traumatic effusion beneath the closely attached alveolar mucosa rather than to involvement of the inferior dental nerve and its branches.

Treatment should be instituted as early as possible and should in no way deviate from that of fractures elsewhere i.e. it



induration ulceration and secondary glandular involvement—from the first. This type soon fungates and so becomes secondarily infected. The ulcerative variety starts with induration in an already existing fissure. The infiltrative type shows no superficial ulceration but a generalised thickening and hardening of a part of the substance of the lip. It is not common.

All malignant growths of the lip are characterised by their relatively slow rate of advancement. Glandular involvement is late after about a year and not marked until the primary growth is very advanced. The glands affected are the submaxillary and submental, with extension to the upper deep cervical in the later stages.



FIG. 163

A squamous-celled carcinoma of the lip at the angle of the mouth.

Secondary infection leads to matting of the groups of glands and ultimately in the worst cases these break down, fungate on the surface and may lead to the patient's death from exhaustion due to pain and toxæmia secondary to widespread sepsis or hæmorrhage. Generalised metastases are exceptional.

*Treatment*—Any indurated area in the lip be it warty or ulcerated, should be regarded with suspicion and a biopsy performed.

If operable the primary growth should be treated by excision a wide wedge of the lip being removed.

These growths react well to radiotherapy (p. 233).

The lymph drainage field is not treated until demonstrably involved, when a block dissection must be performed.

(c) *Mucous Cysts* of the lips occur on the inner aspect more commonly of the lower lip. They are retention cysts of the small mucous glands and are due to fibrosis of the opening of the duct probably the result of trauma e.g. biting the lips. They present as small tense, smooth swellings, globular in shape and typically painless. They contain a thick glairy mucoid fluid.

*Treatment* is excision.

## THE JAWS

### FRACTURES

The *Maxilla* is usually fractured by direct violence and this is often accompanied by damage to nasal malar and lachrymal bones. The majority of these fractures are compound as even in the absence of overlying skin injury they open into various cavities of the mouth,

nose and accessory air sinuses. Thus there is always considerable risk of sepsis with secondary bone necrosis. In the absence of this complication union is rapid and treatment is conservative and symptomatic. If depressions in the neighbourhood of the zygoma are likely to be disfiguring they should be elevated either by the use of a blunt hook through a small incision or in complicated cases by open operation.

The Mandible is also usually fractured by direct violence but indirect violence *i.e.* a force applied to one part or side of the lower jaw producing a fracture in another part of the opposite side accounts for a definite percentage. Pathological fractures due to underlying bone disease are relatively common.

The mandible can be fractured at the following sites —

(a) BODY — This is usually due to direct violence and occurs through the weakest part of the bone at the level of the canine fossa just anterior to the mental foramen. Unless bilateral when the separate middle fragment is drawn markedly downwards and backwards displacement is not usually very great. The outer fragment tends to be pulled upwards and slightly backwards. Owing to the firm attachment of the buccal mucous membrane to the alveolar periosteum practically all these fractures are compound.

(b) ANGLE — In this another direct-violence fracture the line of cleavage passes up obliquely from the junction of body and ascending ramus to the alveolar margin either in front of or behind the last molar tooth. If complete they are again usually compound. Displacement is minimal.

(c) ASCENDING RAMUS — Usually the result of direct violence not compound and owing to the mass of muscle on both internal and external aspects shows practically no displacement.

(d) NECK OF CONDYLE — More usually is due to indirect violence not compound although the temporo mandibular joint may be involved and shows a typical deformity. The small upper fragment is drawn forwards and slightly inwards by the action of the external pterygoid muscle the remainder of the jaw being displaced to the side of the injury.

(e) CORONOID PROCESS — Fractured either by direct violence or muscular traction is pulled upwards by the temporal muscle.

Diagnosis of mandibular fractures is usually simple. The history of injury with subsequent pain swelling discoloration and loss of function (opening and closing the mouth) make a characteristic picture. Crepitus is easily elicited in the common fracture of the body and irregularity in the line of the teeth with displacement of the fragments of the jaw clinches the diagnosis. The pain at first is considerable and is probably due mainly to tension of the traumatic effusion beneath the closely attached alveolar mucosa rather than to involvement of the inferior dental nerve and its branches.

Treatment should be instituted as early as possible and should in no way deviate from that of fractures elsewhere.

should consist in reduction adequate immobilisation and maintenance of function of surrounding parts. But it cannot be too emphatically stressed that the advice and co-operation of a dental surgeon should be enlisted from the first in any except the simplest cases.

As a general rule loose teeth and those involved in the fracture line should be removed. Their presence is always an open invitation to sepsis. The one exception to this is in the case of the last molar, which may afford the only means of fixing the posterior fragment in fractures extending up to the alveolus from the angle.

Reduction if necessary should be carried out under full anaesthesia. Immobilisation may be obtained by the following methods—

(a) *Bandages*.—The four tail bandage which aligns up the point of the chin the ends being tied two over the vertex and two just above the external occipital protuberance is still the commonest method and all that is needed in simple fractures without much displacement. It has the great disadvantage of dragging the anterior fragment backwards i.e. increasing the deformity. The Barrel bandage which goes under the chin well back and is attached above to a circular band round the forehead and occiput is definitely preferable the pull here being upwards and forwards.

(b) *Splints*.—Specially fitted splints of celluloid leather rubber or even light plaster of Paris can be moulded to the external aspect of the mandible and attached by cords rubber bands or bandages to the vertex.

(c) *Dental Splints*.—These can be made either of dental wire, vulcanite or malleable metal. They are fitted over all the lower teeth holding them firmly together and may if necessary be fixed by bars between the lips to some external form of splintage. They are used in cases where displacement is not too great and where reduction can be easily maintained.

(d) *Interdental Splints*, especially in any bad fracture are preferable to the above. They are made either from malleable metal or wire the principle being to lock the fragments of the lower jaw using the available teeth of both as supports. In the methods where wire is employed the eyelet scheme which is standard in America is probably the best.

(e) *Bone Pins*.

Immobilisation should be maintained for at least three weeks and longer in difficult cases. In uncomplicated fractures union is relatively firm in three weeks. During this period maintenance of function is achieved by breathing exercises and the sucking movements necessary in taking food which must of necessity when the jaws are fixed be of a fluid nature. It is usually taken through a tube inserted either through a gap in the teeth or behind the last molar tooth. At the same time use of the antibiotics will prevent the advent of serious sepsis.

Delayed union non union and mal union are all relatively frequent in mandibular fractures. Cases of non union should after sepsis has been adequately dealt with be treated by surgical measures of which bone grafting using either a rib or preferably the iliac crest is better than any metallic fixation.

### INFECTIONS AND NECROSIS

Infection of the jaws and subsequent necrosis may result from any of the undermentioned causes —

#### 1 Osteomyelitis

(a) General blood-stream infection.

(b) Local infection

- |  |   |                      |
|--|---|----------------------|
| 2 Compound fractures                               | { | i Tooth infection    |
| 3 Post-exanthematous                               |   | ii Tooth extraction  |
| 4 Mercury arsenic antimony or phosphorus poisoning |   | iii Mouth infection. |
| 5 Syphilis   |   |                      |
| 6 Tuberculosis                                     |   |                      |
| 7 Actinomycosis                                    |   |                      |
| 8 Radium burns                                     |   |                      |
| 9 Neoplasms  |   |                      |

Certain of these require further consideration, but a few general facts have a bearing on all types and the clinical picture of the group as well as the principles of treatment are common to all. Infection and necrosis are definitely more common in the lower jaw. Two possible causes are advanced to account for this fact. First its blood supply (mainly by the bone-enclosed inferior dental artery) is not so good as that of the upper jaw and secondly its position prevents it having the natural advantages of gravity drainage possessed by the maxilla. As a compensation for these drawbacks however the lower jaw ultimately heals much better than the upper with the formation of strong new bone. The upper jaw seldom regenerates beyond the stage of firm fibrous tissue.

The first signs of jaw infection are usually vague pain in the teeth and a disinclination to close the jaws tight. Pain soon becomes more intense and is accompanied by marked swelling of the jaws face and neck. The temperature rises rapidly often with rigors and the pulse rate follows it. There is inability to open the mouth either because of the degree of swelling or from reflex spasm. Rapidly abscesses form and discharge through multiple sinuses either into the mouth or to the exterior. The breath is typically most offensive the teeth become loose and excessive salivation is a constant source of worry to the unfortunate victim. The acute stage—if not sufficiently severe to kill the patient as it occasionally is—passes off leaving the many discharging sinuses and behind them sequestra are slowly formed. From these factories of sepsis poison is also

absorbed to the blood stream and hence toxæmia, chronic dyspepsia septic pneumonia and amyloid disease are all frequently seen

*Treatment* in the early stages consists in suitable chemotherapy and mouth washes. Later incision sequestrectomy when indicated by X rays and irrigation of resultant cavities with mild antiseptics form the usual line of treatment together with attempts to sustain and build up the patient's general health and resistance.

**Osteomyelitis.**—(a) The general blood-stream infection is usually due to spread from a staphylococcal focus elsewhere, is typically very acute and often involves completely one or both sides of the mandible. A most interesting form of the condition is seen in newborn infants. It has even been reported as occurring *in utero*.

(b) Local infection is most commonly derived from dental sepsis resulting in the formation of an alveolar abscess (p 338). Infection may also be introduced locally following dental extractions either from the use of (bacteriologically) dirty instruments or from surrounding sepsis in mouth and gums. One of the worst offenders in this latter respect is the impacted or unerupted third molar (wisdom tooth) whose socket is often infected even previous to extraction. Such advanced septic conditions of the mouth as cancrum oris (q v p 181) can easily spread to the jaws and produce a necrosis of bone.

**Compound Fractures** always result in some degree of bone necrosis, in uncomplicated types only molecular but in comminuted cases or in the presence of gross dental or buccal sepsis it is likely to be extensive.

**Post-exanthematous**—Necrosis of the jaw usually the mandible is one of the less common sequelæ of the specific fevers but cases have been reported following measles chicken pox smallpox scarlet fever and typhoid. The condition is a secondary osteomyelitis predisposed to by the patient's lowered general resistance.

**Chemical Poisons.**—Mercury arsenic and antimony are to-day seldom given in doses sufficiently large to produce a necrosis although before the advent of penicillin in the treatment of syphilis one still relatively frequently found patients who seemed to have some particular idiosyncrasy to these drugs—especially arsenic—and as a result of their use developed a very acute stomatitis which in the presence of dental sepsis sometimes led to secondary infection of the jaw.

**Phosphorus** necrosis is not seen to-day but pathological specimens resulting from fatal phosphorus poisoning are still on view in museums. This change has been brought about by the replacement of yellow phosphorus in the manufacture of matches by amorphous phosphorus.

**Syphilis.**—Tertiary syphilis usually in the form of a diffuse gummatous osteitis is prone to attack the maxilla particularly its palatal portion and the consequent necrosis leads to one variety of perforated palate.

**Tuberculosis**, in the form of lupus may spread either from skin or mucous membrane to the jaws more particularly the upper. Again the bony palate is the favourite site of attack.

**Actinomycosis**.—The streptothrix of actinomycosis (or ray fungus) attacks the jaw region more frequently than any other part of the body. It gains entrance through either the root of a carious tooth or some abrasion of the alveolar mucous membrane leading to a chronic osteomyelitis with necrosis. The mandible is much more frequently affected than the maxilla. Clinically the widespread induration and superficial discoloration, the multiple sinuses and the typical sulphur-granule seropurulent discharge all go to form a characteristic picture. This and the more detailed morphology of the streptothrix are described fully elsewhere (*vide p. 49*). In the jaw the differential diagnosis from sarcoma may sometimes be very difficult.

**Treatment**.—Cervico-facial actinomycosis responds favourably to X-ray therapy combined with penicillin which together should achieve a complete cure.

**Radium**.—Radiotherapy in cases of carcinoma of tongue, cheek, or lip will unless the neighbouring bone be carefully shielded by lead give rise to a very chronic and intractable necrosis of the jaws. This is accompanied by constant and severe pain and nothing can be done except await the formation of the inevitable sequestra. Unfortunately this process is often much delayed and two years or more may elapse between the use of radiotherapy and that of possible sequestrectomy.

**Growths**.—Malignant growths of the jaw if left untreated, ultimately break down, probably due to the relatively poor blood supply and ulcerate to the surface when secondary infection from mouth and teeth may lead to a very extensive necrosis of bone. This is especially true of the mandible.



### LEONTIASIS OSSEA

This disease is limited to the facial and cranial bones. Those chiefly affected are the maxilla, nasal bones and mandibles. The etiology is unknown. Attempts to establish a causal relationship to rickets, syphilis and tuberculosis have all failed. But the pathology of the condition—a "creeping periostitis" leading to approximately symmetrical hyperostosis—is

FIG. 100  
Leontiasis ossea.

very suggestive of a chronic low grade infection as being the underlying cause. The fact that many of the cases appear to start in the neighbourhood of the ethmoid may point to the nasal cavity as the source of infection.

The disease occurs usually in young adults and is progressive. The



FIG. 167

X ray appearance of osteitis fibrosa of mandible.

massive outgrowths of bone on the face (Fig 166) lead to a most hideous appearance and ultimately produce pressure symptoms in various localities, as evidenced by nasal obstruction, lachrymation, exophthalmos, neuralgic pains and finally coma from cranial extension. The exostoses consist of soft spongy bone. These can be removed surgically in the milder cases but this, unfortunately, only affords temporary relief. No cure is possible.

**Osteitis Fibrosa** is not uncommon in the lower jaw and in its clinical picture closely resembles an epithelial odontoma (p 341) but its X ray appearances are characteristic (Fig 167). Treatment is local removal in the early stages but later complete excision of that part of the jaw will be necessary with subsequent replacement by bone grafting.

### GROWTHS OF THE JAWS

Both benign and malignant neoplasms are of relatively frequent occurrence in the jaws. Amongst the former are osteomata, chondromata, lipomata, odontomata, fibromata and osteoclastomata whilst malignant growths include sarcomata, carcinomata and Ewing's tumour.

**Benign.—OSTEOMATA**—Both the ivory and cancellous forms are found. Some pathologists include the hyperostosis of leontiasis ossea amongst the latter although these occur in their more characteristic form usually in the neighbourhood of the symphysis menti. The ivory type of osteoma either grows from the maxilla into the antrum of Highmore or from the neck or condyle of the mandible. Any of these growths, in particular the last group, may give pressure symptoms on major nerves or produce obvious deformity.

*Treatment* is surgical removal.

**CHONDROMATA** are rare, occurring chiefly in the mandible either at the symphysis or the region of the condyle. If giving symptoms or if disfiguring they should be removed.

**LIPOMATA** are also uncommon. They occur subperiosteally in relation to the alveolar margin of the mandible and are frequently not correctly diagnosed until after removal.

**ODONTOMATA** are tumours derived essentially either from the primary or secondary tooth germs. They are fully described on p 341.

FIBROMATA form one type of 'epulis' and are further discussed on p 330

**OSTEOCLASTOMATA**—These tumours were formerly classed as myelomata. Two types of osteoclastoma are found almost exclusively in the mandible one occurring in the gums the other in the jaw bone proper. Further consideration of clinical signs, pathology and treatment will be found on p 1100

**Malignant.**—**SARCOMATA** occur chiefly in the upper jaw and may originate in the maxillary antrum the nasopharynx or the sphenomaxillary fossa. They are more commonly found in younger people and even in children. The pathological types vary—spindle-celled and round-celled predominating. A very undifferentiated growth corresponding to Ewing's tumour has been reported. The so-called recurrent epulis is usually a fibrosarcoma and favours the mandible. Secondary sarcomata are rare.

**CARCINOMATA** again more frequently attack the maxilla than the mandible. In the case of the latter the growth is usually an extension from the tongue floor of mouth lips or gums. A certain proportion of maxillary carcinomata appear to start in the ethmoidal air cells but the majority originate in or near the maxillary antrum. Various cellular types may be found the commonest being cubical-celled, the growth being an adenocarcinoma. Occasionally these cells undergo metaplasia with the result that a squamous-celled carcinoma is found. More rarely proliferative papilliferous types occur and even primary basal-celled carcinomata (rodent ulcers) have been described. Despite their marked local effect these growths metastasise comparatively late in the disease and then usually to the submaxillary lymphatic group first.

Secondary carcinomatous deposits are infrequently found in the jaws but primary growths of breast, prostate kidney and thyroid sometimes metastasise to these bones—usually the mandible.

*The Clinical Picture and Treatment* of all types of malignant neoplasm of the jaws may be considered together—as exact diagnosis in primary growths is usually only possible pathologically. In the upper jaw growths there is typically a preliminary clinical stage when the actual growth itself is not obvious but produces facial pain either of a neuralgic type from involvement of branches of the Vth cranial nerve or boring in character and worse at night from internal expansion of bone. With this pain there may be a purulent discharge from the nose occasional epistaxis or polypi presenting at the anterior nares. One of the first complaints may be loose teeth. Later an obvious bulging of the cheek can be observed, and as the growth spreads exophthalmos appears from pressure on the floor of the orbit, downward bulging of the hard palate may be visible and obstruction of the nasal duct leads to epiphora. The affected side of the face will be dull on oral transillumination and an X ray examination may show an opacity in the antrum or a characteristic shadow in the facial bones. All the signs and symptoms are more exaggerated when the growth originates in the maxillary antrum than when it spreads into the antrum from neighbouring regions. Ultimately



fungation and ulceration occur with the accompanying possibility of massive hemorrhage and the growth appears on the surface either through the skin of the cheek or the mucosa of mouth or nasopharynx. It is usually only in this final stage that glandular involvement becomes obvious.

In the lower jaw malignant growths are clinically of two types—*intra-ossous* (the sarcomata and secondary growths) and *superficial ulcerative* (the carcinomata spreading from surrounding soft parts). In the latter the characteristic malignant ulcer with its rolled everted, indurated edge and irregular bleeding unhealthy floor is easily recognised. Starting in the alveolar periosteum, it soon invades and destroys the underlying bone leading to a foul, sanious purulent discharge in which spicules of bone are frequently found. Until the later stages pain is not marked.



FIG 168

Result following excision of ramus of mandible with subsequent grafting

In contradistinction to this the *intra-ossous* type gives the boring pain of pathological bone expansion and as in the upper jaw looseness of the teeth may be complained of. Ultimately an obvious swelling occurs with breakdown of the growth either to the exterior or to the mouth.

*Treatment* of malignant growths of the jaw consists in excision when possible followed by radium or X ray therapy and for inoperable cases in these latter methods

alone together with the administration of suitable drugs to allviate pain.

Complete excision of the upper jaw is to-day very rarely deemed necessary. A growth which demands such radical treatment is essentially inoperable and should be dealt with by radiotherapy. In operable cases *Moures method* (lateral rhinotomy) or some modification or extension of it is the one usually adopted. This involves an incision from the inner end of the eyebrow on the affected side passing down alongside the nose turning round the ala and going through the midline of the upper lip. This flap is turned back and the soft tissues separated from the underlying bones which are then removed to the extent required either to eradicate the growth or fully expose it in the antrum. It is obvious that for growths involving the floor of the antrum or palate this method is not applicable. It has the great advantage of leaving little residual deformity.

Complete excision of one half of the mandible causes considerably more residual deformity and whenever possible the ascending ramus is preserved. This allows subsequent bone grafting which gives surprisingly good functional and cosmetic results (Fig 168).

In both these operations hemorrhage is unexpected. Suturing should be done by interrupted stitches partly taken to obtain accurate approximation of the red mar-  
Drainage is always necessary as is

slight.  
being  
lips  
with

tive attent

sepsis and the use of intratracheal anæsthetic to allow the pharynx to be plugged during operation

**Maxillary Antrum.**—Apart from the involvement of the maxillary sinus in growths of the upper jaw as described above a more detailed consideration of diseases affecting this cavity will be found in Chap XXI

## TEMPORO-MANDIBULAR JOINT

### DERANGEMENTS

**Dislocation.**—The temporo mandibular joint is a diarthrosis having two complete synovial cavities separated by a fibrocartilaginous disc. Dislocation of this joint is not common and when it occurs is practically always forward. The very rare backward and upward dislocations the former accompanied by fracture of the tympanic plate and the latter by fracture of the middle cranial fossa require no further description. In the typical forward dislocation the mandibular condyle rides forward over the eminentia articularis to lie in the zygomatic fossa and the intra-articular cartilage owing to the attachment to it of the external pterygoid muscle is also carried anteriorly. Dislocation may be unilateral or bilateral and is caused either by trauma (e.g. blows on the chin with the mouth open excessive pressure from dental gags or during operations inside the mouth) or by the exaggeration of such actions as laughing yawning or even biting.

The condition is easily recognised. The mouth cannot be shut—a permanent gap of about an inch remaining between upper and lower teeth. In unilateral dislocation the point of the jaw is pushed across to the unaffected side. There is an easily palpable abnormal depression in front of the ear. Jaw movements are very limited speech and deglutition are interfered with and salivation is excessive.

Reduction is usually easily effected by pressing the lower molars downwards and backwards with the well-guarded thumb inside the mouth. After reduction a four tail bandage such as is used for mandibular fractures should be worn for a week. There is little tendency to recurrence.

**Subluxation.**—Subluxation of the joint—also called clicking or “locking” of the jaw—is due to a looseness of the intra articular cartilage. This cartilage is dome-shaped to increase the height of the condyle of the mandible and to its anterior border is attached the tendon of the external pterygoid muscle. If the cartilage is at all loose the pull of this muscle drags it forward so that it becomes pinched between the condyle and the eminentia articularis when the mouth is opened. The cartilage itself is rarely torn, but its catching in this position may lead to locking of the joint or in more chronic cases to an audible and palpable clicking. Pain is in the early stages experienced locally and in the pinna to which it is referred via the stretched auriculotemporal nerve. The joint can usually be easily freed by lateral movements of the jaw but in the frequent recurrent cases and in those in which the clicking interferes with talking and eating excision of the cartilage must be considered.

Very rarely subluxation may result from the locking of loose bodies in the joint—usually the accompaniment of *osteo-arthritis*

**Trismus** is a general term descriptive of the condition of inability to open the mouth. This may be due to a variety of causes which can be briefly summarised as follows—

1 **ANKYLOSIS OF THE TEMPORO-MANDIBULAR JOINT**—This may be either fibrous or osseous and results from arthritis due to such organisms as *staphylococci* *streptococci* *gonococci* *pneumococci* *typhoid* and *tubercle bacilli*. In an established case treatment consists in forming a false joint either by excision of the head or of a portion of the neck, followed by the insertion of a muscle graft from the internal pterygoid or masseter. In such operations the danger of injury to the parotid gland facial nerve and middle ear must be remembered.

2 **EXCESSIVE BONE FORMATION** in the neighbourhood of the joint. This may be due to the callus of fractures articular proliferation following dislocation osteophytes of *osteo-arthritis* or osseous neoplasms particularly of the maxilla.

3 **MUSCULAR SPASM** in such conditions as tetanus hysteria or reflex irritation from acute arthritis of the temporo-mandibular joint carious teeth and impacted wisdom teeth.

4 **EXTERNAL SCARING** in the neighbourhood of the joint resulting from bad burns lupus operations *cancerum oris* and the application of radium. *Myositis ossificans* of the masseter muscle may be included under this heading. Treatment in this type of case may rarely be possible by complete excision of the causative scar. More usually an arthroplasty is required the accepted method being that of Esamarch in which a wedge of the ascending ramus in the region of the angle is excised the apex of the wedge pointing towards the alveolus and a muscle graft inserted into the gap. Occasionally the whole ascending ramus has been excised.

5 **NEIGHBOURING ACUTE INFLAMMATIONS** (e.g. parotitis, both mumps and pyogenic Ludwig's angina lymphadenitis alveolar abscess, tonsillitis and stomatitis). The chronic fibrosis of actinomycosis may also be a cause.

II **NEIGHBOURING NEOPLASMS**—more particularly those of the parotid and maxilla.

### INFECTIIONS

**Acute.**—1 **SYNOVITIS**—This is typically an accompaniment of rheumatic fever and its treatment as such is symptomatic. Other infective fevers, e.g. scarlet fever rarely give an acute synovitis of this joint with a tense serous effusion and trismus.

2 **ARTHRITIS**—This is found as a complication of gonorrhoea, a non-suppurative type which requires only local conservative treatment, and in pyemia. In these latter cases the local signs of inflammation are well marked and the general reaction is usually correspondingly severe. Pus in the joint demands incision and drainage. Very frequently this results in an *ankylosis* and subsequent excision of the condyle may be necessary. A suppurative arthritis may also result

from direct extension of pus from the parotid or more rarely in children from the middle ear

**Chronic.**—1 **SYNOVITIS**—This is most commonly the outcome of repeatedly recurring subluxation

2 **ARTHRITIS**—(a) **Osteo-arthritis** is relatively frequent in this joint and is usually symmetrical. The mandibular condyle becomes flattened enlarged and eburnated and both the articular and intra articular cartilage tend to disappear. Pain crepitus loss of movement and deformity make up the clinical picture. In the typical bilateral cases the chin becomes pushed forward in unilateral cases to the unaffected side. Loose bodies may be formed and lead to locking of the joint. Treatment by physiotherapeutic and medicinal methods may give temporary relief but in severe cases excision of the condyle should be seriously considered.

(b) **Tuberculous arthritis** is quite well recognised in this joint both synovia and bone being attacked. The clinical resemblance to osteo-arthritis makes differential diagnosis very difficult unless other features of the case point to a specific etiology. As immobilisation of this joint is virtually impossible earlier operation than is usual in other examples of joint tuberculosis should be undertaken to prevent sinus formation with its inevitable secondary infection.

## GUMS

### HYPERTROPHY

This is a condition of fibrous overgrowth of the gums usually seen in young children. It is practically always associated with the eruption of carious teeth, and the patient is usually a weedy underdeveloped infant often mentally deficient. The gum hypertrophy is very irregular the changes frequently being restricted to one side. Mastication is interfered with salivation is excessive an external swelling may be obvious and bleeding is common. The condition is very chronic and treatment may have to be repeated many times. This consists in paring off the excess gum preferably by diathermy and extracting obviously carious teeth. In resistant cases a small slice of underlying alveolar bone should also be removed.

### INFECTION OF THE GUMS

**Spongy Gums.**—This term which is in itself descriptive of the oedematous easily bleeding possibly ulcerated state of the gums seen in this condition should be restricted to those cases in which despite the secondary infection which inevitably occurs around the roots of the teeth the underlying etiology is either a fault in general nutrition (e.g. scurvy and rickets) or a local chemical irritation (e.g. overdosage of mercury or phosphorus poisoning). The treatment is essentially that of the underlying cause combined with the local use of astringent and antiseptic mouth washes.

**Gingivitis.**—Bacterial infection of the gums may be specific or non-specific. Of the former mention may be made of tuberculous

and syphilitic types both of which arise by extension from the mucosa of mouth or tongue and of Vincent's spirillum infection. The non specific form is more commonly called *pyorrhoea* or Riggs disease. All types of gingivitis are primarily due to lack of oral cleanliness. This in due course leads to a deposition of tartar on the gums around the crowns of the teeth and in this tartar bacteria find a most suitable nidus for development. Another very common accompaniment is the habit of mouth breathing which by drying up the buccal mucosa, prevents the natural salivary currents from cleansing teeth and gums.

The commonest causal organism in *pyorrhoea* is the streptococcus, which gains entrance either via the coating of tartar between the gums and the crowns of the teeth the infection slowly spreading through the periodontal membrane to the periosteum of the alveolus, or through a carious tooth via the pulp cavity to the root leading to a periapical infection a change which can be accurately recognised by X ray examination. The condition affects adults and is very chronic the resultant absorption of toxins being responsible for many generalised infective conditions of the body. The gums are discoloured, congested and bluish they bleed easily are oedematous and tender and ultimately ulcerate. This leads to the formation of mucosal pockets in which suppuration takes place and from which pus can be squeezed. Later fibrosis occurs and the gums are retracted from the teeth which become exposed and frequently fall out. The breath is typically offensive.

The advent of penicillin has revolutionised the treatment of this condition. Clinically every patient can be apparently cured within three days but bacteriologically the continued presence of causal organisms suggests the probability of recurrence. Penicillin is exhibited in the form of gelatin pastilles, each containing 500 to 1000 units. One dissolving in the bucco-gingival sulcus should last for approximately two hours and eight are used during the day. The subsequent use of penicillin tooth powder may obviate likely recurrences.

Once the acute phase has passed dental surgery is still required and scaling, extractions or gingivectomy should be carried out.

If the infection passes through a carious tooth to the apex of its fang a small localised abscess cavity is formed in the substance of the alveolus. Such an *alveolar abscess* by pressure on surrounding bone leads to osseous absorption and unless the pus has free outlet through the infected tooth socket the abscess will slowly track through the jaw and present externally. This pointing usually occurs on the outer side of the jaw the bone on this side of the alveolus being thinner. In this way a gumboll is formed. More rarely an abscess may break through the palate or into the maxillary antrum. The condition is accompanied by severe pain of a throbbing character and the general reaction with high temperature is marked. The face in the neighbourhood of the abscess is swollen the affected tooth or teeth are loose and tender a certain degree of trismus is usual and the glands draining the area are enlarged and painful.

Treatment may be efficiently achieved in cases simply by extracting the offending tooth but more often of the gum and

drainage of the cavity are required. Antiseptic mouth washes should be used freely after either treatment. Even so some residual infection is not uncommon and a chronic bone cavity discharging small sequestra via an external sinus is formed. This requires more radical exposure and the establishment of efficient drainage.

### GROWTHS OF THE GUMS

Growths of the gums may be either innocent or malignant. The former are relatively common the latter as primary growths rare.

**Innocent Growths**—**PAPILLOMA**—This is a small wart like growth springing from the gums near the teeth. The molar region of the lower jaw is that most frequently affected.

*Treatment* consists in local excision.

**EPULIS**—Two types of epulis are described the fibrous and the myeloid. The former is by far the commoner.

*The Fibrous Epulis* is a fibroma springing in most cases from the periosteum of the alveolus. It is slow-growing and presents clinically as a smooth often lobulated swelling on the outer aspects of the gums usually of the lower jaw. Increase in size often takes place inwards between the teeth which may become completely hidden by the growth. This hypertrophic form is sometimes called a polypus of the gum. The association with dental caries is very constant but the growth itself is painless and the only symptoms are those due to its size which may be sufficient to interfere with mastication. Treatment consists in local removal together with the extraction of contiguous teeth if these are infected. Recurrence is not uncommon in which case a small V-shaped piece of alveolus should be removed in conjunction with the growth.

*The Myeloid Epulis* is a giant-celled tumour of the alveolar margin involving the gums. It is similar pathologically to the endosteal osteoclastoma of the jaw (p. 99) but its characteristic position makes it a clinical entity. It grows rapidly and either expands the alveolar bone giving the typical egg-shell crackling feel when the outer plate of bone is sufficiently thinned or presents on the gum margin as a soft dark red swelling which after a time tends to ulcerate.

*Treatment* involves opening the growth cavity scraping and painting the walls with carbolic or zinc chloride. As recurrence is common, this treatment should be followed by suitable radiation therapy. Many surgeons prefer as a primary measure to excise a portion of the alveolus with the tumour.

**Malignant Growths**—Squamous celled carcinomata round or spindle-celled sarcomata and melanomata have been reported as originating in the gums but except as extensions from neighbouring parts malignant growths are rare. Excision where possible or failing this irradiation is the treatment of choice.

### TEETH

**Development**.—The teeth are ectodermal in origin being derived from downgrowths of the buccal epithelium into the mesoderm of the

alveoli Man has two complete dentitions The deciduous or milk teeth erupt at the following approximate dates central incisors 6 months lateral incisors 11 months first molars 12 to 15 months canines 18 months to 2 years second molars 2 years This dentition is replaced in girls earlier than in boys by the permanent teeth which erupt as follows first molars 6 years central incisors, 7 to 8 years lateral incisors 7 to 8 years first premolars 9 to 10 years second premolars 10 to 11 years canines 10 to 12 years second molars 12 years and third molars 18 to 22 years

### INFECTIONS

Dental Infection has to some extent been discussed in the consideration of pyorrhea (p. 337) The causal organism is usually the streptococcus and this gains entry to the tooth via a carious surface on the crown Infection spreads through the pulp cavity giving necrosis, this process being responsible for toothache Relief of pressure in the pulp cavity occurs via the apical foramen at the root and the subsequent course of events depends upon the virulence of the attacking organisms If this is marked bone infection is rapid and an alveolar abscess is formed (p. 338) In milder cases a small periapical bone necrosis occurs with a resultant chronic abscess cavity These can be recognised radiologically and their importance as a source of generalised chronic systemic toxæmia cannot be overstressed

Clinically following the initial acute toothache the affected tooth remains tender on pressure and this with or without accompanying pyorrhœa of the gums points to periapical infection, a diagnosis which can usually be confirmed by X rays Treatment consists in extraction of the affected tooth but a warning should be given against doing this in a wholesale manner So much toxin may be freed thereby as to render the patient acutely ill.

Dental Cyst.—Dental cysts are discussed under the heading of teeth infections because of their invariable association with dental caries, but it would seem that they are not as was previously thought simply a chronic abscess cavity but rather a unicocular type of epithelial odontome in which the irritation of chronic sepsis has initiated changes in the remains of the enamel organ Their relation to a dead tooth or root is constant They are usually quite small and often unrecognised until their presence makes extraction difficult They are more common in the upper jaw and in general dental cysts of the maxilla are larger than those of the mandible The region of the upper molars and bicuspids is that most frequently affected. When recognisable clinically they produce a painless expansion of the jaw equal in all directions and ultimately when the overlying bone becomes thin enough, giving a characteristic egg-shell cracking Expansion may proceed even further than this so that a smooth fluctuant swelling is found in the jaw around which a sharply defined bony edge is easily palpable The cysts contain a brownish mucoid fluid, cholesterol crystals and epithelial debris Very occasionally definite pus may be found. The X ray appearance showing the well marked





A sub-group of this type is the "compound follicular odontoma," in which several dental sacs of contiguous teeth are involved in the pathological change but the multilocular cyst which results may contain many more teeth than would be accounted for by those which had failed to erupt. As many as forty of these denticles have been reported.



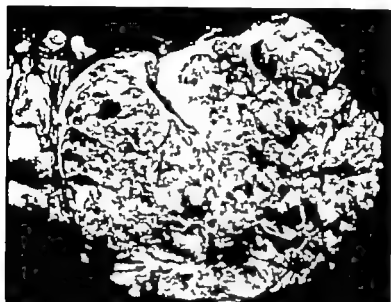

FIG. 170

A specimen illustrating the appearance in cross-section of an epithelial odontoma.

**Composite Odontome**—In this type the whole tooth germ is disorganised and masses of dentine enamel and cement substance are found mixed indiscriminately there being in contradistinction to the dentigerous cyst no tooth recognisable as such. The composite odontome is found in both jaws slightly more frequently in the upper. It may grow to considerable size but is always easy to remove having very little apparent connection with surrounding bone.



FIG. 171

A drawing of a dentigerous cyst from a specimen in the museum of the Royal College of Surgeons.

**Radicular Odontome**, as its name implies, is formed in connection with one fang of a particular tooth. It occurs in old people is usually quite small and is characterised histologically by an absence of enamel.

**Fibrous Odontome**—This is an uncommon type, secondary changes in the wall of the dental sac producing layers of thick fibrous tissue in the midst of which in a relatively small cavity lies the unerupted tooth. It is frequently associated with rickets.

**Cementoma** is also rare and is most simply described as a calcified fibrous odontome.

The treatment of all these growths involves opening the pathological dental sac scraping out the contents, breaking down all septa and clearing the walls. The resultant cavity is flattened as far as possible carbollized and if feasible covered with a mucosal flap. If recurrence takes place a local excision of the affected portion of the jaw is indicated.



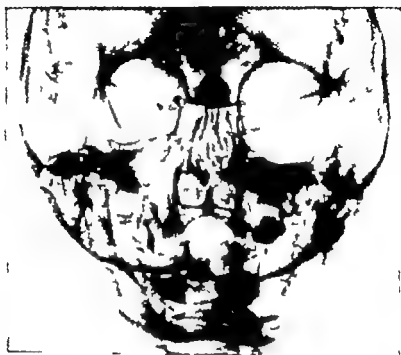

FIG 17.

An X-ray of the face showing a tooth contained in a dentigerous cyst of the upper jaw. It will be noticed that the crown is facing in the wrong direction.

### WISDOM TEETH

The importance of the third molar lies in the frequency with which it gives rise to trouble. Both the time and the method of its eruption are most irregular and very often either before or after eruption it becomes carious. If late in erupting it lies wedged behind the second molar and its extraction may be extremely difficult. It is frequently considered advisable to remove the second molar and thus allow the wisdom tooth room to erupt rather than attempt a difficult extraction of this latter tooth itself. The question of dealing with wisdom teeth is one in which the advice and assistance of a skilled dental surgeon should always be sought.

### EXTRACTION

This subject again belongs essentially to the realm of the dental surgeon, but in view of the emergencies that arise in ordinary surgical practice every student should familiarise himself with the different types of dental forceps their use and that of the dental elevator. The

latter which is used more particularly for the lower molar teeth and for stumps must be used with care as in inexperienced hands it can do much damage not only to gums but to the jaw itself and even the maxillary antrum. In any extraction a firm grip of the affected tooth should be taken with the particular forceps by insinuating the points between the tooth and the gums. The tooth should then be loosened by gently rocking inwards and outwards and finally extracted towards the labial aspect of the jaw the outer alveolar table being thinner and therefore less resistant.

Order and method are very important in multiple extractions. In general it can be stated that lower teeth should be extracted before upper back teeth before front and stumps before whole teeth. A system such as this keeps the field free of troublesome hæmorrhage as long as possible. It is obviously necessary to remember the number of fangs possessed by each particular tooth in order that stumps may not be left behind.

Nasal gas is probably the best general anæsthetic to use for dental extractions. Chloroform should never be given with the patient in a sitting position. Local anæsthetics and blocking of the inferior dental nerve are extensively used.

Hæmorrhage from tooth sockets is usually slight and is arrested naturally or by pressure in a few moments. In cases where bleeding is prolonged e.g. in hæmophilia, scurvy, purpura etc., or after particularly difficult extractions where considerable lacerations of the gums has occurred a warm astringent mouth wash should first be tried. If this fails recourse must be had to plugging the socket with adrenalin gauze and giving hæmoplastin.

A. E. PORRITT  
R. M. HANDFIELD-JONES

## CHAPTER XVIII

### THE MOUTH, PALATE, TONGUE AND SALIVARY GLANDS

**D**EVELOPMENT—The mouth is developed from the primitive stomodeum a depression of the ventral epiblast and is therefore lined by squamous epithelium. The tongue makes its appearance as a small median elevation (the tuberculum impar) in the floor of the mouth, which is soon joined at each side by lateral growths from the mandibular arches. This develops into the buccal part of the tongue consisting of its anterior two-thirds. The posterior or pharyngeal portion arises from the third branchial arches.

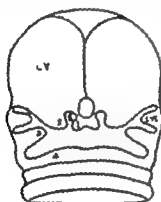

FIG 173

Diagram showing the embryological structures taking part in the development of the palate.

1 The globular process; 2, The lateral nasal process; 3, The maxillary process; 4 The mandibular bar; 5, The nasal pit. C.V. is the cerebral vesicle.

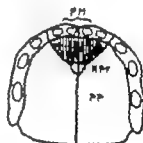

FIG 174

Drawing showing the component parts of the hard palate.

P.M. is the premaxilla, and the shaded area represents that part of the palate derived from it. P.P. is the palatine plate; N.I.P. is the nasal pit.

The development of the palate is a complex procedure. The fronto-nasal process appears as a median bud in the roof of the stomodeum. This bud is further differentiated into a median nasal and two lateral nasal processes. The latter have no further significance here but from the median nasal process are developed the nasal septum the premaxilla and the philtrum or middle third of the upper lip. The premaxilla is derived from the anterior end of the median nasal process from which two protuberances jut forwards and downwards. These two globular processes later fuse together and form the anterior part of the hard palate and the central part of the alveolar margin of the upper jaw bearing all four incisor teeth. While these changes have been taking place the maxillary process is budding inwards and forwards from the upper border of the mandibular bar on each side. From the buccal aspect of each maxillary process the palatine plates grow in towards the middle line fusing first with the premaxillary section

of the palate and then joining with each other and with the lower or free edge of the nasal septum. This fusion takes place from before backwards and for this reason it is easy to explain why a partial cleft palate is more common than a complete lack of fusion (Figs 173 and 174)

**Surgical Anatomy**—The buccal mucous membrane lines the inner aspect of the cheeks and lips the alveolar margins of both jaws and the palate. It is continuous with the skin at the red margins of the lip and with the mucous membrane of the pharynx posteriorly. It covers the floor of the mouth from which it passes to the under surface of the tongue and thence to the dorsum.

The tongue is composed of an oral and a pharyngeal portion separated from each other by an inverted V-shaped groove which is marked on the dorsal surface by the circumvallate papillae. Its anterior two-thirds is intrabuccal and its dorsal surface is covered by a rough thickened mucous membrane which is studded with both filiform and fungiform papillae,

while its under surface has a thin smooth and glistening lining through which can be seen the ranine veins. The front half of the buccal portion is free and has considerable mobility. The posterior part is attached by muscles and reflections of the mucous membrane to the lower jaw and by a median longitudinal fold the frenum, to the floor of the mouth.

The substance of the tongue consists of interlacing muscles which are either intrinsic or extrinsic. The latter provide attachment to the hyoid bone, mandible and styloid process. The tongue is divided into equal halves by a median fibrous septum which prevents any exchange of vascular or lymphatic circulation except at the tip. The presence of this septum is indicated on the dorsal surface by a longitudinal groove which ends in the apex of the inverted V a point which is believed to represent the foramen caecum, i.e., the site of origin of the thyroid anlage. The muscles are supplied by the hypoglossal nerve. Sensation is recorded by the glosso-pharyngeal nerve in the posterior third and the lingual in the anterior two-thirds, while taste is appreciated through the medium of

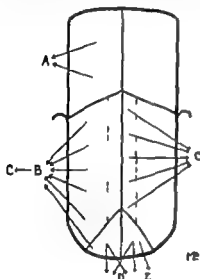

FIG. 173

Diagram representing the lymphatic drainage of the tongue

A is the posterior third; B represents the submaxillary lymphatic group; C is the deep cervical group; D represents the submental group, and E an occasional lymph vessel draining to the lower deep cervical group.

the chorda tympani and the glosso-pharyngeal nerves. The arterial blood is carried to the tongue chiefly by the lingual arteries.

The lymphatic drainage of the tongue has immense surgical importance and is arranged as follows: (1) the apical vessels drain into the submental glands of both sides the efferents of which pass to the deep cervical group, and an occasional vessel may go direct to one of the lower glands in the deep group. (2) the lateral set drain that side of the tongue into the submaxillary lymph glands and thence to the deep cervical glands. (3) the central set drain direct to the lower deep group. (4) the posterior set pass through the superior constrictor muscle to the upper deep cervical glands. There is a certain amount of overlapping as Fig 175 shows.

The floor of the mouth is covered with thin smooth mucous membrane

and is thrown into folds namely the frenum and the submaxillary ridges, the latter formed by Wharton's ducts, the openings of which are situated on prominent little papillae. Many mucous glands are situated in this area in addition to the sublingual salivary gland. One group in the frenum was described by Blandin and Nuhn and another by Boohdalek.

*Examination of the Buccal Cavity* should always be done by artificial light with a spatula. A most useful combination of the two is available a smooth wooden spatula sliding into a holder on which is mounted a small lamp activated by an ever ready battery in the handle. It is often an advantage to place a piece of gauze or lint over the tip of the tongue so that it can be manipulated without discomfort. All ulcers and tumours must be carefully palpated with the ungloved finger.

## THE MOUTH

### STOMATITIS

Stomatitis is an inflammation of the mucous membrane of the mouth. It can be secondary to many infective processes in structures in close proximity to the mouth, but in this section stomatitis of primary origin only will be described.

Catarrhal Stomatitis is associated with the infectious fevers gastro-intestinal disturbances abdominal operations and excessive smoking. The as carious teeth ill fitting dentures and local irritants such mucous membrane becomes red and swollen.

*Treatment* seeks to eliminate any evident cause and local measures include hot mouth washes and painting with glycerin and borax. A very pleasing mouth wash is made up of

Glycerini Ac Carbolic  
Tinct Lavandulae Co  
Potassii Chloratis  
Aquam

℥xx  
℥x  
gr xv  
ad ̄i

Aphthous Stomatitis occurs in children in whom small vesicles appear in the mucous membrane. These coalesce and break down to form small grey ulcers. They heal spontaneously if the general health is good.

Thrush is due to a parasitic fungus *oidium albicans* and attacks undernourished children. The lesions resemble the aphthous ulcers, but the child is more seriously ill and diarrhoea is probably present.

*Treatment* is directed towards improvement in the general health and local mouth washes and paints will assist in keeping the mouth clean.

Vincent's Angina may give rise to widespread ulcerative stomatitis (see Chap VII p 181).

Gangrenous Stomatitis.—Cancrum Oris is associated with the infectious fevers especially measles. It is described in Chap IX, p 181.

Ludwig's Angina may start as an acute infective stomatitis in the floor of the mouth. It spreads rapidly to the submental region where

of the palate and then joining with each other and with the lower or free edge of the nasal septum. This fusion takes place from before backwards and for this reason it is easy to explain why a partial cleft palate is more common than a complete lack of fusion (Figs. 173 and 174)

**Surgical Anatomy**—The buccal mucous membrane lines the inner aspect of the cheeks and lips the alveolar margins of both jaws and the palate. It is continuous with the skin at the red margins of the lip and with the mucous membrane of the pharynx posteriorly. It covers the floor of the mouth from which it passes to the under surface of the tongue and thence to the dorsum.

The tongue is composed of an oral and a pharyngeal portion, separated from each other by an inverted V-shaped groove which is marked on the dorsal surface by the circumvallate papillae. Its anterior two-thirds is intrabuccal and its dorsal surface is covered by a rough, thickened mucous membrane which is studded with both filiform and fungiform papillae

while its under surface has a thin, smooth and glistening lining through which can be seen the ranine veins. The front half of the buccal portion is free and has considerable mobility. The posterior part is attached by muscles and reflections of the mucous membrane to the lower jaw and by a median longitudinal fold the frenum, to the floor of the mouth.

The substance of the tongue consists of interlacing muscles, which are either intrinsic or extrinsic. The latter provide attachment to the hyoid bone, mandible and styloid process. The tongue is divided into equal halves by a median fibrous septum which prevents any exchange of vascular or lymphatic circulation except at the tip. The presence of this septum is indicated on the dorsal surface by a longitudinal groove which ends in the apex of the inverted V a point which is believed to represent the foramen caecum i.e. the site of origin of the thyroid anlage. The muscles are supplied by the hypoglossal nerve. Sensation is recorded by the glossopharyngeal nerve in the posterior third and the lingual in the anterior two-thirds, while taste is appreciated through the medium of

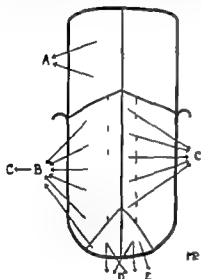

FIG 173

Diagram representing the lymphatic drainage of the tongue.

A is the posterior third; B represents the submaxillary lymphatic group; C is the deep cervical group; D represents the submental group and E an occasional lymph vessel draining to the lower deep cervical group.

the chorda tympani and the glossopharyngeal nerves. The arterial blood is carried to the tongue chiefly by the lingual arteries.

The lymphatic drainage of the tongue has immense surgical importance and is arranged as follows: (1) the apical vessels drain into the submental glands of both sides, the efferents of which pass to the deep cervical group, and an occasional vessel may go direct to one of the lower glands in the deep group. (2) the lateral set drain that side of the tongue into the submaxillary lymph glands and thence to the deep cervical glands. (3) the central set drain direct to the lower deep group. (4) the posterior set pass through the superior constrictor muscle to the upper deep cervical glands. There is a certain amount of overlapping as Fig 175 shows.

The floor of the mouth is covered with thin smooth mucous membrane

and is thrown into folds namely the frenum and the submaxillary ridges the latter formed by Wharton's ducts, the openings of which are situated on the prominent little papillae. Many mucous glands are situated in this area in addition to the sublingual salivary gland. One group in the frenum was described by Blandin and Nuhn and another by Bochdalek.

*Examination of the Buccal Cavity* should always be done by artificial light with a spatula. A most useful combination of the two is available, a smooth wooden spatula sliding into a holder on which is mounted a small lamp, activated by an ever ready battery in the handle. It is often an advantage to place a piece of gauze or lint over the tip of the tongue so that it can be manipulated without discomfort. All ulcers and tumours must be carefully palpated with the ungloved finger.

## THE MOUTH STOMATITIS

Stomatitis is an inflammation of the mucous membrane of the mouth. It can be secondary to many infective processes in structures in close proximity to the mouth, but in this section stomatitis of primary origin only will be described.

Catarrhal Stomatitis is associated with the infectious fevers gastro-intestinal disturbances abdominal operations and excessive smoking such as carious teeth, ill fitting dentures and swollen. The mucous membrane becomes red and inflamed.

*Treatment* seeks to eliminate any evident cause and local measures include hot mouth washes and painting with glycerin and borax. A very pleasing mouth wash is made up of

Glycerini Ac Carbolic  
Tinct. Lavandulae Co  
Potassii Chloratis  
Aquam

Mxx  
Mx  
ad gr xv  
℥i

Aphthous Stomatitis occurs in children in whom small vesicles appear in the mucous membrane. These coalesce and break down to form small grey ulcers. They heal spontaneously if the general health is good.

Thrush is due to a parasitic fungus *oidium albicans* and attacks undernourished children. The lesions resemble the aphthous ulcers, but the child is more seriously ill and diarrhoea is probably present.

*Treatment* is directed towards improvement in the general health and local mouth washes and paints will assist in keeping the mouth clean.

Vincent's Angina may give rise to widespread ulcerative stomatitis (see Chap XII p 181).

Gangrenous Stomatitis.—Cancrum Oris is associated with the infectious fevers especially measles. It is described in Chap IX, p 181.

Ludwig's Angina may start as an acute infective stomatitis in the floor of the mouth. It spreads rapidly to the submental region where



the gravity of the condition overshadows the buccal symptoms. It is therefore described in Chap. XIX p. 377.

**Mercurial and Syphilitic Stomatitis** have or should have ceased to occur owing to early diagnosis and improved methods of treatment.

**Leukoplakia**, although more commonly seen on the tongue affects the buccal mucous membrane. Its pathology and clinical appearance are identical with those on the tongue (p. 350).

**Lichen Planus** rarely occurs in the mouth. It closely simulates leukoplakia. The patches are often symmetrically bilateral near the pillars of the fauces.

**THE FLOOR OF THE MOUTH**—A sublingual abscess is the infrequent result of infection in the sublingual salivary gland or of minor injuries to the mucous membrane. It forms a painful tender and fluctuant swelling in the floor of the mouth and the oedema may spread via the frenum into the under surface of the tongue. It must be incised and drained.

A squamous-celled carcinoma in this region is a well-defined lesion. It is so closely associated with carcinoma of the tongue that its description will be postponed until later (see p. 364).

## THE PALATE

### CLEFT PALATE

The development of the palate has been described above (p. 245). In order to achieve a perfect palate the premaxilla must unite with the alveolar margins of the maxilla, the palatal plates must meet and join in the middle line except in front where they unite on each side with the palatal portion of the premaxilla, and finally the nasal septum must join the upper surface of the palate. This process of fusion begins in front and extends backwards so that the two halves of the uvula are the last to join together.

### VARIETIES OF CLEFT

Veau has described four types. Type I affects the uvula and soft palate. In Type II the cleft spreads into the hard palate but does not extend further forward than the nasopalatine foramen. Type III is a complete unilateral cleft of palate and alveolar margin and is associated with a single hare-lip. Type IV shows a complete bilateral cleft with a double hare-lip (Fig. 176).

In a unilateral complete cleft the division is in the middle line behind but in front swings to one side between the premaxilla and palatal plates. In bilateral cases the cleft is Y-shaped with the result that the premaxilla is detached from the alveolar margin and is suspended from the nasal septum above being rotated forwards and upwards in such a way as to make it appear to be attached to the nose.

The relation between a cleft palate and the nasal septum varies. In Veau's Type II the latter may be attached to either side or be free. In Type III it is usually fixed to that side of the palate opposite to the

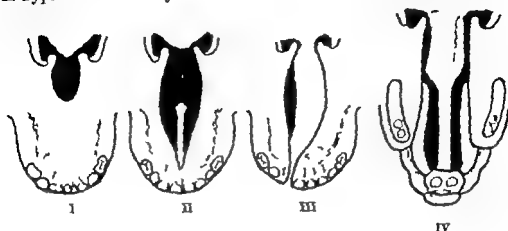

FIG 176

Veau's four types of cleft palate.

alveolar cleft (Fig 176). The width of the gap is greater in Types I and II in which there is an appreciable deficiency in the lateral elements of the palate. In all cases there is a marked increase in height of the palatal arch.

#### EFFECTS UPON FUNCTION

These are severe and comprise difficulties with (1) nutrition, (2) speech and (3) dentition, while the double cleft presents a hideous deformity. Nutrition is affected because the cleft not only makes sucking weak or impossible but also allows regurgitation through the nose. This difficulty can usually be partly overcome by the use of special teats or by spoon feeding. Speech is seriously interfered with since the explosive consonants B, D, G, T and P cannot be produced properly and a characteristic cleft palate voice results. Dentition is disturbed in complete clefts and badly planned operations can damage the dental area of the upper jaw. Finally the free communication between nose and mouth renders these children liable to minor inflammatory lesions in either cavity and the growth of the face is retarded.

#### ROLE OF THE PALATE IN SPEECH AND SWALLOWING

These two functions demand a roof to the mouth and a freely moving diaphragm or sphincter to shut off when necessary the nasopharynx from the mouth, nose and lower pharynx. An artificial roof to the mouth can be supplied by a dental surgeon but nothing can compensate for the loss of an efficient palatal musculature.

The soft palate is comprised of the following muscles —

1. Levator Palati which acting as a single unit with its fellow of the opposite side through an intermediate tendon lifts the palate upwards and backwards.

- 2 Tensor Palati of each side gives rise to a tendon which passing round the hamular process of the internal pterygoid plate is inserted into the palatal aponeurosis. Acting together they tense the palate and oppose the levator.
- 3 Palatoglossus which forms an incomplete sphincter and draws the palate away from the postero-superior wall of the pharynx. It therefore opposes the nasopharyngeal sphincter.
- 4 Azygos Uvula is attached to the uvula.

Acting in conjunction with these muscles is the superior constrictor the upper fibres of which form a nasopharyngeal sphincter which is reinforced laterally by the palato-pharyngeus and salpingo-pharyngeus muscles. The uppermost fibres of the superior constrictor muscle during contraction raise a ridge of mucous membrane on the posterior pharyngeal wall named Passavant's cushion. Wardill and Whillis describe a similar cushion upon the upper surface of the palate at the point of insertion of levator palati.

It will now be realised that the nose is completely shut off from the mouth and pharynx during speech and swallowing by a complicated but beautifully co-ordinated muscular mechanism. Passavant's and the palatal cushions are apposed closely and the nasopharyngeal sphincter completes the closure which in normal people is both air and water tight.

### TREATMENT

The surgery of cleft palate has undergone radical changes in the past twenty two years and we owe much to Veau, Axhausen, Gilhes, Kilner, Wardill, Denis Browne and Oldfield. To the last named I am indebted for his help and permission to use several of his drawings.

Operation must be performed before the child has commenced to speak and fortunately this is usually delayed in cleft palate children. The ideal age is between the eighteenth and twenty fourth months. It need be denied to few if any patients. It should be delayed in the presence of (1) carious teeth (2) grossly infected tonsils, (3) hæmolytic streptococci or diphtheria bacilli on culture from a swab (4) active otitis media (5) active respiratory tract infection and (6) hæmoglobin below 70 per cent (Oldfield).

**Modified Axhausen Operation**—1 **PARING THE CLEFT EDGES**.—The edge of the soft palate is transfixed by a small scalpel and excised in its whole length. Over the hard palate the knife cuts along the junction of nasal and buccal mucous membrane and goes down to the bone.

2 **ELEVATION OF NASAL MUCOSAL FLAPS**—(A) From the hard palate. The mucosa is first separated from the inner border of the palate with a blunt dental elevator and this requires great care. When this step is completed the flap is raised from the floor and side of the nasal cavity with a larger elevator. This freeing is carried from the anterior extremity of the cleft back to the junction of hard and soft palate. A small fibrous band on each side is attached to the posterior nasal spine and blends with the palatal aponeurosis. It must be divided to complete the mobilisation of the nasal flaps.

(B) In the soft palate The mucosa is carefully separated from the underlying layer of muscles. In unilateral clefts the inner flap is taken from the nasal septum while in bilateral cases an incision must be made in the free margin of the septum and the mucosa on each side turned up (Fig 177)

3 MOBILIZATION OF PALATAL FLAPS—A lateral incision is made



Blunt dissection in this space from either side further frees the soft palate. Finally the lateral half of the palatal aponeurosis is divided from its attachment to the posterior border of the hard palate.

5 SUTURING OF FLAPS—(4) In the nasal mucosa fine catgut

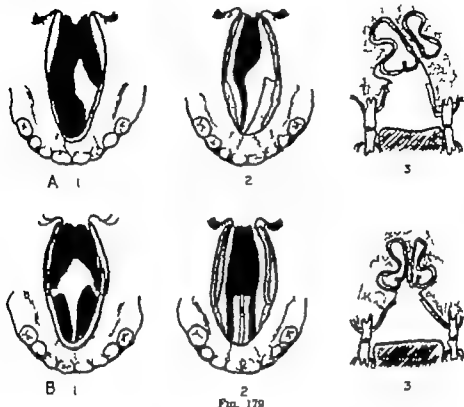

FIG. 179

Illustrating suture of nasal mucosa in A a unilateral and B a bilateral cleft.

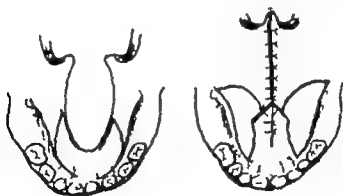

FIG. 180

Wardill's V Y operation.

stitches are inserted in such a way that the edges are inverted upwards into the nasal cavity (Figs 178 A and 179). This suturing is carried along the whole length of the cleft from front to back. (B) The muscles of the soft palate are approximated by three stitches which must not include either nasal or buccal mucosa (Fig 178 B). (C) Over the soft

palate the buccal mucosa is brought together by a series of fine silk worm gut sutures introduced on an atraumatic needle. That over the hard palate is stronger and will tolerate somewhat stouter gut (Fig 178 c).

**Wardill's V-Y Operation**—When the cleft is wide there is sometimes a shortening of the palate so that after repair the uvula and soft palate do not reach far enough back. In such cases Wardill's operation is performed the essential principles of which are seen in Fig 180. It will be accompanied by Wardill's pharyngoplasty.

**Methods of Narrowing the Nasopharyngeal Isthmus.**—1 **WARDILL'S PHARYNGOPLASTY**—A transverse incision is made at the level of the transverse arch of the atlas into the posterior pharyngeal wall passing through the mucosa and superficial fibres of the superior constrictor. This muscle is separated from the underlying buccopharyngeal fascia and the wound then sown up vertically. The result is to narrow the nasopharyngeal isthmus and raise an exaggerated Passavant's cushion.

2 **DEVIS BROWNE'S PHARYNGOPLASTY**—A purse string is passed from one lateral relaxation incision behind the pharyngeal wall at the level of Passavant's cushion. It emerges at the opposite palatal incision and is then passed through the soft palate and tied firmly. In this way a ring suture encircles the nasopharyngeal isthmus and narrows it. This stitch undoubtedly relieves tension upon the repair sutures in the palate but it is unlikely that it persists for a sufficient length of time to fulfil its primary purpose.

These procedures are not essential in every case but are especially useful in short palates and in all patients in whom incompetence of the nasopharyngeal sphincter is to be expected.

**Special Techniques for Residual or Recurrent Clefts.**—These are based upon the amount of tissue available and the degree of scarring. They entail methods of lengthening the palate and mobilising flaps. Amongst them may be mentioned the Gillies Fry operation, Moore head's M and Dorrance's U incisions together with certain procedures in which flaps are swung from the cheek to cover a palatal defect.

**After-treatment.**—An intravenous drip of glucose-saline or blood is given during the first twelve hours. Soft foods are allowed by mouth after forty-eight hours. However the most important part of after-care is speech training and that should be in the hands of an expert.

**ULCERATION OF THE PALATE.**—(1) Simple ulcers occur in association with stomatitis. (2) Secondary syphilis is responsible for snail track ulcers, while in tertiary syphilis a gumma in the midline is not uncommon though much more rare to-day than formerly. It is prone to spread to the underlying bone which becomes necrotic and perforation of the palate follows. (3) Lupus spreads into the mouth from the face or nose but a tuberculous cold abscess is rare in this situation. (4) Malignant ulcers are squamous-celled carcinomata.

**ABSCESS OF THE PALATE** is either traumatic in origin or due to spread from the alveolar margin (gumboil). A painful, tender and fluctuant swelling appears and may require a small incision.

**PERFORATION OF THE PALATE** is almost confined to tertiary syphilis, though rarely it may be due to trauma malignant neoplasms or lupus.

**TUMOURS OF THE PALATE**—A simple papilloma is sometimes seen. An adenoma occurs as a small smooth or lobulated swelling arising in the

mucous glands of the mucous membrane and being similar in many respects to the salivary gland tumour. It is removed quite simply.

Malignant growths are primary or secondary the latter spreading to the palate from the tongue tonsils alveolar margins or antrum of Highmore. The primary is a squamous-celled carcinoma which displays the characteristic appearance of malignant ulcers. It should be removed as early as possible by diathermy. The ectopic salivary gland tumour may also be malignant in this site.

**ELONGATION OF THE UVULA** is usually seen in chronic pharyngitis, a hypertrophy of the mucous membrane taking place. In the early stages gargles and paints should effect a cure but later there is a troublesome cough. If very long and definitely causing symptoms, the uvula should be cocaineised and snipped off with scissors.

## THE TONGUE

### CONGENITAL DEFECTS

**Absence of the tongue** has been reported but is very rare as is also **bifid tongue**. **Hemiatrophy** is usually the result of paralysis of the hypoglossal nerve and not a defect in development.

**Partial Ankyloglossia**, or **Tongue Tie**, is a condition in which the frenum is short and the movements of the tongue are restricted. This is not a true pathological entity and purely an old wives tale that it can interfere with speech. The sole justification for cutting the tongue tie is so marked a fixation that sucking is impossible. In such cases the tongue is raised between the fingers and the frenum is snipped with blunt scissors near its attachment to the floor of the mouth.

**Complete Ankyloglossia** is almost identical with absence of the tongue except in the acquired varieties in which it is due to extensive infiltration by inflammatory or neoplastic processes.

**Tongue Swallowing** is the opposite of tongue-tie. Not only is the frenum unduly lax but the tongue itself is relatively long. A few fatal results from asphyxia have been recorded.

**Macroglossia**.—Enlargement of the tongue may be classified as follows —

- |                    |                         |
|--------------------|-------------------------|
| 1 Lymphangiomatous | 4 Syphilitic            |
| 2 Muscular         | 5 In endocrine disease. |
| 3 Inflammatory     | 6 In mental disease.    |

**CONGENITAL MACROGLOSSIA** is due to a condition of cavernous lymphangioma throughout the tongue but is not necessarily obvious at birth. The process starts in one part of the tongue but spreads until the whole organ is affected. The tongue is symmetrically enlarged, the papillae are hypertrophied and clear vesicles appear on the surface. If untreated, it will become too large for the mouth and protrude through the lips being grooved and ulcerated by the pressure of the teeth.

*Treatment* consists in a V-shaped resection with suture.

MUSCULAR MACROGLOSSIA may occur very rarely in normal people but is usually seen in congenital idiots cretins or associated with various forms of gigantism. It is present in acquired hypothyroidism (myxedema) and in some forms of mental disease.

Treatment is directed towards the cause, but a wedge resection may be necessary to overcome protrusion and ulceration.

Inflammatory causes are those leading to recurrent attacks of acute glossitis. Syphilitic macroglossia is a very rare manifestation of the disease to-day.

### INJURIES

The tongue may be severely bitten as the result of a fall or a blow on the chin or during the convulsions of epilepsy tetanus or strychnine poisoning. A foreign body such as a pipe stem or fish bone may penetrate its substance. The dangers are immediate hæmorrhage, which can be very severe, and a remote acute glossitis with or without abscess formation. The hæmorrhage can be temporarily controlled by hooking the tongue forward with the index finger. Small wounds with moderate bleeding are cleansed and sutured but a really severe hæmorrhage may demand ligation of the lingual or external carotid artery.

The tongue may also be injured by the stings of insects (e.g., a wasp) or by being burned or scalded. This may occur in small children who put their mouths to the spout of a boiling kettle. These injuries lead to acute glossitis.

### THE INFLAMMATORY DISEASES OF THE TONGUE

Acute Superficial Glossitis is an inflammation of the mucous membrane and is merely part of an acute stomatitis (p. 247).

Acute Parenchymatous Glossitis affects men more than women and follows penetrating wounds, stings of insects infectious fevers or a severe stomatitis. The infecting organisms are either staphylococci or streptococci and the condition especially in the latter type of infection, is always grave. The swelling which may be either unilateral or bilateral, comes on rapidly and may progress to such an extent that the tongue is indented and ulcerated by the teeth. It is very painful tender and indurated the breath is foul-smelling the submaxillary lymph glands are enlarged and there is a general febrile reaction.

Treatment—Any obvious cause will receive attention and a brisk aperient be given. Large hot dressings are applied to the neck and face frequent hot mouth washes should be used and in the intervals ice may be sucked. Penicillin or sulphadiazine should be given in full doses. If the swelling continues to increase in spite of treatment an incision is made in the dorsum on each side of the middle line. Relief is instantaneous and hæmorrhage is slight. Pain in the tongue or in the nerve distribution of the auriculo temporal may be so severe that morphia will be indicated.

Complications—A localised abscess may form in the depth of the muscles usually after the more severe inflammation has begun to



subside. A tense and tender but rarely fluctuant swelling is present and will call for incision and drainage. In the fulminating streptococcal cases gangrene of part or all of the tongue may follow.

**Chronic Superficial Glossitis** comprises a number of conditions, the most important of which are grouped under the heading of **Leukoplakia**. This is not confined to the tongue but affects any part of the buccal mucous membrane in which it may be seen while the tongue remains free. It is rarely met with in women but affects men after the age of 45 years in the great majority of whom (over 90 per cent) there is a history of syphilis. There are however other predisposing factors among which are chronic sepsis in the mouth, dental caries, excessive smoking, the drinking of raw spirits, the eating of highly-spiced foods, chronic dyspepsia and possibly gout.



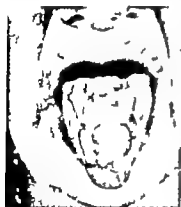

FIG. 181  
Leukoplakia.

**Naked eye Appearance.**—Stage 1. Red hyperæmic patches appear as a result of swelling of the papillæ. They are flat, smooth and very slightly raised and need careful inspection in a good light before they can be critically defined.

Stage 2. Hypertrophy and keratinisation of the patches, some of which have coalesced to form round, oval or polygonal plaques, now follow. The plaques are white, raised and firm though not indurated. The term *leukoplakia* has been applied to this appearance (Fig. 181).

Stage 3. Interference with the blood supply beneath the white plaques by syphilitic endarteritis leads to shedding of the hypertrophied papillæ. A smooth, flat, red and glazed patch results. *Psoriasis lingue* and the *red glazed tongue* are terms applied to this condition.

Although the white plaque usually dominates the picture all three stages may be seen in different parts of the same tongue.

**Microscopic Detail.**—The underlying process is a chronic inflammatory reaction in the deeper layers of the mucous membrane and submucous tissues exhibiting a small round-celled infiltration and endarteritis in the small arterioles.

**Complications.**—**Fissures** are almost an essential feature in all long-standing cases of leukoplakia. The elevation of the keratinised plaques leads to the formation of clefts between them and small particles of food and clumps of bacteria are apt to be retained. The subsequent irritation and infection cause linear ulceration or cracks, which do not yield easily to treatment. This condition may justly be termed the threshold of lingual cancer for chronic ulceration and continued irritation coexist with an unstable state of the epithelium. It is claimed that one in every four sufferers from leukoplakia develops carcinoma of the tongue.

**Symptoms** are dryness of the mouth, constant discomfort, pain in taking irritant foods or fluids and impairment of taste. The pain is increased when the tongue is fissured and cracked.

**Treatment**—Leukoplakia is a most intractable disease and often progresses in spite of treatment

1 **Local**.—Every source of infection and irritation must be removed. The patient is referred to his dentist who must remain unsatisfied until every trace of dental sepsis is eradicated. Smoking must be forbidden absolutely and alcohol is likewise prohibited. The diet is carefully restricted to avoid any possible source of irritation and wherever feasible the teeth should be brushed after every meal. Local applications are both useless and dangerous and nothing stronger than a chromic acid paint (4 gr to the ounce) should be used.

An unremitting watch must be kept on every patient so that the least change suggestive of carcinoma can be quickly recognised

2 **Anti-syphilitic**.—In the presence of a positive Wassermann test or in a patient who has a history of syphilis specific treatment in the form of potassium iodide intramuscular bismuth and penicillin should be given. Little improvement can be expected but further spread may be arrested

3 **Operative**.—Cracks and fissures are so pregnant with danger that they should be removed by the diathermy loop. Extensive leukoplakia justifies Butlin's operation of removing the mucous membrane from the dorsal surface of the anterior two-thirds of the tongue. Radium and the new technique of local X rays are giving encouraging results but seem liable to be followed by recurrences

**THE SMOKE'S PATCH** is a small red denuded area near the front of the tongue similar to leukoplakia but showing little tendency to spread.

**GEOGRAPHICAL TONGUE** is a rare condition seen in ill nourished children. It is characterised by irregular patches, mapping out the tongue

**GLOSSODYNIA EXFOLIATIVA** is another rare affection in which severe lingual neuralgia is associated with few local signs save a thinning of the mucous membrane

**BLACK TONGUE (Hairy Tongue Atrophies)**.—An overgrowth of the filiform papillae on the dorsum in front of the circumvallate ridge gives rise to this strange appearance as if the tongue were covered with wet black hair. There are no symptoms and mechanical scraping is all that is needed

**LINGUAL SYPHILIS**.—Lesions occur in all stages. A primary chancre is seen near the tip and is accompanied by an extensive involvement of the lymphatic glands. In the secondary stage mucous patches and small track ulcers coexist with similar patches on the fauces and palate. Chronic superficial glossitis and a localised gumma characterise the late tertiary period. A gumma forms a swelling of the dorsum, which later becomes soft and fluctuant. Finally the typical ulcer appears (see pp. 70 and 308)

**LINGUAL TUBERCULOSIS** manifests itself in several forms, all of which are rare and none exist except as a complication of pulmonary or laryngeal infection. A solid tuberculoma occasionally forms beneath the mucous membrane papillomata and fissures are described, but the only comparatively common lesion is the ulcer described on the following page

## ULCERS OF THE TONGUE

Ulcers of the tongue are of common occurrence and provide frequent difficulties in diagnosis. They may be classified as (1)

Dyspeptic (2) Traumatic or Dental (3) Tuberculous (4) Syphilitic and (5) Neoplastic

**Dyspeptic Ulcers** arise on the dorsum of the tongue as well as in the reflections of the mucous membrane between the lips and the alveolar margins of both jaws. They are associated with attacks of dyspepsia, and probably slight trauma also plays a part in their origin. They appear as very small circular, acute ulcers which are bright red, slightly oedematous and exquisitely tender. They last for thirty-six to forty-eight hours and their disappearance can be hastened if they are touched with a crystal of alum.

**Traumatic or Dental Ulcers.**—Jagged edges of carious teeth are not the only source of the most frequent one of traumatic ulcers. They are more extensive than the dyspeptic type but their edges are so oedematous that the actual breach of surface appears to be very small until they are separated. There is a zone of inflammatory redness and induration around the ulcer crater and they are very painful and tender. Treatment consists in removal of the cause and attention to the general cleanliness of the mouth.

**Tuberculous Ulcers** are rare and invariably associated with pulmonary and laryngeal tuberculosis. They usually take the form of a fissured ulcer and their extent can be appreciated only by separating their edges. They are lined with pale grey tuberculous granulation tissue and are very painful and tender. If carefully viewed through a magnifying glass each ulcer will be seen to be surrounded by a ring of minute sentinel tubercles. Local treatment has little effect, and general constitutional treatment should be insisted upon without delay. It is true of a certain number of patients that the lingual ulcer has called attention to a hitherto unsuspected pulmonary infection.

**Syphilitic Ulcers** result from the breaking down of gummata and the subsequent separation of the wash leather slough. They appear on the dorsum as deep punched-out ulcers with little pain or tenderness but leukoplakia will probably be present in other parts of the tongue.

*Treatment* is that appropriate to tertiary syphilis.

**Neoplastic Ulcers** show all the typical characteristics of the ulcerating squamous-celled carcinoma. The differential diagnosis is assisted by careful reference to the table on p. 359.

## CYSTS IN THE TONGUE

**Dermoid Cysts** occur in the midline of the tongue either deep in its substance or in the floor of the mouth. They may arise in connection with the thyroglossal duct or as sequestration dermoids due to the inclusion of cells of the epiblast during fusion of the skin in the middle line. They should be dissected out through an incision in the skin of the submental region.

Other cystic conditions include mucous retention cysts, some forms of ranula and the multiple cysts seen in congenital lymphangioma.



## NEW GROWTHS OF THE TONGUE

**Benign Growths.**—Papilloma (Fig 182) is by no means uncommon, shows no predilection for either sex or any age and may occur in any part of the tongue. It appears as a warty growth which may be

surmounted by a thickened white epithelium—the leukoplakia papilloma. It is not to be confused with the pseudopapilloma due to hypertrophy in response to chronic inflammation. The growth should be removed by diathermy.

Several other rare and unimportant innocent tumours are seen (1) hæmangioma, which occurs in children as a very vascular red area, some-

times of considerable extent (2) submucous lipoma and fibroma are seen beneath the smooth mucous membrane on the under surface of the tongue (3) the very rare rhabdomyoma and (4) the lymphangioma already referred to (p 354).

The *Lingual Thyroid Tumour* is a rare phenomenon, which is to be seen in the middle line of the tongue on the dorsum near the foramen cæcum. A firm soft red and rounded tumour is covered by mucous membrane which rarely becomes sufficiently large to embarrass speech, swallowing or respiration. It should never be removed unless causing symptoms and then only if there is no doubt that normal thyroid tissue is present in its proper place.

**Malignant Tumours** are carcinoma and sarcoma.

## LINGUAL CARCINOMA

**Etiology.**—Cancer of the tongue is at the same time one of the most frequent and most fatal forms of malignant disease in the male. It is possible that with the greater participation of women in smoking and cocktail drinking the incidence in their sex will increase but at present it is rare although there have been eight cases in St Mary's Hospital in the past nine years. Chronic superficial glossitis is an acknowledged pre-cancerous condition, and other etiological factors include causes of irritation and sepsis in the mouth and persistent trauma such as is supplied by the sharp jagged edge of a carious tooth. The buccal part of the tongue is more frequently affected than the pharyngeal area, and usually the growth starts on the edge and overlaps on to the dorsum.

**Naked Eye Appearance** is that of a squamous-celled carcinomatous ulcer (see diagnostic table p 359). Rarely it affects other guises such as a flat warty growth, a malignant papilloma, or an indurated area around a fissure between two leukoplakia plaques, but however it first appears the typical surface ulceration will soon become evident (Fig 183).



FIG. 182.

A papilloma of the tongue.

*Microscopic Detail* is likewise characteristic the epithelial down growth the formation of cell nests and the surrounding round-celled infiltration being present (Fig 36 p. 100)

*Method of Spread*—At first the growth will be confined to the intrinsic muscles and during this period the movements of the tongue will remain unimpaired but after a time the extrinsic muscles are invaded and movement on the affected side will be limited. The growth can spread in many directions forwards to the floor of the mouth backwards to the fauces and pharynx laterally to the gums and alveolar margin and downwards into the neck. In an inverted V-shaped area at the tip carcinoma will invade the submental



FIG. 183  
Carcinoma of the tongue.

glands of both sides Growths on the lateral area of the anterior two-thirds spread to the submaxillary glands of the same side while the less frequent cancers near the midline drain direct into the upper and middle deep cervical glands of the same side and to a lesser extent to the opposite side also Eventually all growths involve the deep cervical glands whether the malignant cells have passed through intermediate glands on their way or not The glands become enlarged, very hard and adherent to each other and to the internal jugular vein. As the primary ulcer is invariably infected with secondary pyogenic cocci, the lymph glands tend later to become infected and break down, and, if not treated, pus will erupt through the skin, leaving necrotic ulcers in the neck.

Distant metastases are rare but the local conditions are so terrible that death comes as a merciful release This is unlikely to be delayed beyond eighteen months after the disease is first recognized and is due to either septic bronchopneumonia hæmorrhage cachexia as a result of starvation, or exhaustion from pain and toxæmia

*Clinical Picture*.—In the early stages, a small area of induration with commencing ulceration will be seen. There is little if any pain no limitation of movement of the tongue no enlargement of glands and no impairment of the general health The patient complains of a

curious feeling of stiffness in the affected area, and of a little pain on taking irritating food and when smoking

In the intermediate stages, the floor is large and necrotic (Fig. the breath foetid and there is profuse salivation. Movement is restricted in the affected side so that when the tongue is protruded it is towards that side, because of this limitation of movement the speech is blurred and difficult to understand. Pain is becoming a prominent feature both in the tongue itself and in the referred area of the cranial nerve especially in the distribution of the auriculo-temporal branch, that is to the ear, the temporomandibular joint and the temple.



FIG. 184

Carcinoma of the tongue.

Enlarged lymphatic glands will present in the primary drainage area.

In the later stages, the tongue becomes fixed to the floor of the mouth and a large septic ulcerating growth is present. Eating and swallowing are painful, that the patient hardly takes any food. Saliva trickles steadily from the mouth and a small haemorrhage comes from the growth at the slightest touch. The lymph glands are greatly enlarged and may be breaking down. Pain is severe and the whole constitutes one of the saddest pictures in malignant disease.

**Differential Diagnosis.**—The characteristic table (p. 359) serves to the differential diagnosis in the

of the malignant ulcer. The submucous nodule before ulceration should give rise to no difficulty because of its induration. It should never be allowed to enter into this question. If there is slightest uncertainty in the practitioner's mind a piece of tissue should be removed for microscopy.

**Treatment.**—At the present time it is not easy to give an authoritative statement on the treatment of lingual carcinoma. Radium has not yet gained universal acceptance among surgeons as the method of choice and many still advocate radical removal of the tongue relegating radium to a subsidiary position for inoperable growths. We however are convinced that radium has rather more to offer than surgery in the treatment of the primary lesion. Radium therapy should have a negligible operative mortality. It is not a mutilating procedure and the function afterwards is good. The radium technique will be briefly outlined as well as some of the accepted operative methods.

**Preliminary Treatment (all methods).**—Intensive treatment must be directed to the eradication of every cause of buccal sepsis. The teeth must pass a dental surgeon's examination or be removed. Constant repeated antiseptic mouth washes are used during the day and it is wise to insist upon the patient being in bed in a nursing home for at least four days before operation.

**Radium Therapy to the Tumour**—For growths in the anterior two-thirds of the tongue radium needles (0.5, 1 or 2 mg) are inserted into its substance beneath the tumour as shown in Fig. 185. They are stitched in position and the silk sutures are brought out of the mouth and fixed to the face by strapping. The dose must vary with the size of the growth but an average exposure will be about 1750 mg. hours and owing to the small number of needles that can be usefully employed, they will have to be left in position for from seven to ten days. Patients suffer considerable discomfort but severe pain should be absent. Diet will have to be limited to fluids for the first four days and soft semi-solids afterwards. A careful watch is kept each day to estimate the reaction. It is wise to have a general anaesthetic for the insertion of the needles but they can be removed under pentothal. (See also p. 230.)

Growths in the posterior or pharyngeal part of the tongue are preferably treated by radium or cobalt bomb because it is exceedingly difficult to gain an adequate enough view or access to be certain that the needles have been inserted in such a way that they are irradiating the whole growth.

**Treatment of the Glands** is an absolutely essential part of the technique. It should be postponed for fourteen days after the insertion of the needles and must *never* be carried out *before* the irradiation of the primary tumour.

**A Glands not palpable** No treatment should be advised but the patient should be seen once in every month.

**B Glands palpable but operable** A complete block dissection of one or possibly both sides of the neck (though not upon the same occasion) followed by prophylactic X ray exposures constitutes the best treatment available.

**C Glands palpable and inoperable** Cade advises the combination of interstitial needling and external irradiation.

**Operative Treatment.**—1 Growths near the tip. The anterior half of the tongue is removed by dividing it with the diathermy needle and either at the same time or preferably after ten days the submaxillary and submental glands of both sides of the neck are completely dissected away. Prophylactic X ray therapy to the deep cervical glands follows.

2 Growths of the anterior two thirds on or near to the edge. The tongue is split down the middle line and the anterior two-thirds of the affected side removed diathermy again being used. The unaffected side can be sewn round to the stump on the affected side. Ten days later a block dissection of the cervical glands of the same side follows. This amounts to a modification of the original Whitehead's operation and is always to be preferred to Kocher's extrabuccal removal.

3 Growths near the middle line. The whole of the anterior two-thirds of the tongue must be removed and the glands on both sides of the neck are dealt with either at the time or ten days later.

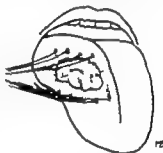

FIG. 185

Diagram illustrating the method of implanting radium needles in the tongue.



4 For posterior growths Syme's operation with or without splitting of the lower jaw through the symphysis gives access to the root of the tongue and the attachments of its muscles to the hyoid bone. The whole tongue is removed.

**Inoperable Growths** should invariably be treated with radium. The prognosis is inevitably hopeless but an effort must be made to clear up the growth in the mouth with the object of saving the patient from some of the worst of his pain and sepsis.

**SARCOMA** is a rare disease of the tongue occurring either in children or adults. It may be a round-celled fibrosarcoma but rare cases of



FIG 186

A sarcoma of the tongue.

rhabdomyosarcoma have been recorded. It may form a large swelling protruding from the surface (Fig 186) or give rise to a generalised enlargement of the tongue.

*Treatment* is by radium therapy or cobalt bomb.

**LINGUAL CANCEROPHOBIA.**—So many patients come for advice, who present a perfectly normal tongue for examination that a few words of advice may prove helpful. The majority are women, who are haunted by the fear of cancer and, having discovered their circumvallate papillae for the first time imagine these to be a tumour. Others have found cracks and fissures so infinitesimal that the professional eye cannot detect them whilst others complain of neuralgic pain. If the underlying phobia is recognised the patient can usually be readily convinced of her safety when the comparative immunity of her sex to cancer of the tongue is put to her but a great deal of harm can be done if the phobia passes unsuspected and palliative treatment ordered for the patient is then more than ever convinced that she has cancer and that the doctor is afraid to tell her or that he has failed to recognise its presence.

**CARCINOMA OF THE FLOOR OF THE MOUTH** is so closely allied to lingual carcinoma that it is best described here. It takes the typical form of the squamous-celled ulcer which spreads into the frenum and

so reaches the tongue. It does not appear to have so high a mortality rate as cancer of the tongue but it is important to recognise it before it has invaded that organ or infiltrated the periosteum of the lower jaw.

*Treatment* consists in removal of the anterior third of the tongue the floor of the mouth and the alveolar margin of the mandible corresponding to the eight central teeth. The glands of the submaxillary and submental regions are removed at the same operation. The use of radium in these cases is contraindicated as it is difficult to protect the lower jaw from necrosis. The operation is followed by X ray therapy to the deep cervical glands on both sides of the neck.

## THE SALIVARY GLANDS

*Surgical Anatomy*—The Parotid Gland fills in all the spare space between the mastoid process and the ramus of the lower jaw. It rests on the styloid process and posterior belly of the digastric muscle. It is limited above by the zygoma and the external auditory meatus and in front it spreads out over the masseter muscle. It is enclosed in a capsule derived from the deep cervical fascia and so firm is the anterior layer of this capsule that swelling of the gland is rendered difficult.

The parotid gland is intimately related to the facial nerve, which runs through its substance in which it divides into its many branches. The deeper part is in contact with the IXth, Xth, XIth and XIIth cranial nerves and the termination of the external carotid artery.

Stenson's duct leaves the anterior margin of the gland runs over the masseter to gain its anterior edge round which it dips to pierce the buccinator muscle and so open on the mucous membrane of the mouth opposite the second molar tooth of the upper jaw. It lies one finger's breadth below the zygoma and can be palpated when the masseter is made tense.

The Submaxillary Gland lies under cover of the body of the lower jaw in its posterior half. It has two parts a large superficial portion lying beneath the deep fascia and a small deep lobe under the mylohyoid muscle. Wharton's duct passes forwards from this deep portion to enter the floor of the mouth and opens on the summit of a papilla on one side of the frenum of the tongue. The submaxillary gland is intimately associated with lymphatic glands which lie in the hollow between its two parts.

The Sublingual Gland lies beneath the mucous membrane of the floor of the mouth on either side of the frenum. Several ducts of Rivini open into the mucous membrane of the floor of the mouth.

*Methods of Examination*.—In addition to surface palpation bimanual examination with one finger in the mouth is of great help especially for the submaxillary gland. In cases of doubt a sialogram taken after injection with uroselectan gives valuable information (Fig. 187).



FIG. 187

Right-sided parotid "sialogram."

Injuries of the Salivary Glands are not uncommon but as they usually heal without complications they provide little surgical interest, except in the case of the parotid gland which cannot be removed owing to the number and the importance of the structures which traverse it.

**FISTULA OF THE PAROTID GLAND** is usually due not to a wound but to suppuration in the gland around a calculus or in association with an ascending parotitis. An incision for drainage having been made, a sinus persists after the wound has otherwise healed and clear saliva is discharged particularly at meals. This type of fistula usually heals spontaneously though very slowly. It is wise to accelerate healing by cauterisation with a diathermy needle. In intractable cases secretion must be suppressed by either division of the auriculo-temporal nerve or deep X ray therapy.

**FISTULA OF STENSON'S DUCT** is a far more difficult problem, but is fortunately a rare occurrence. It is almost always traumatic in origin, the duct being cleanly severed and after a time its buccal end becomes shrunken and atrophic. The best treatment is immediate end-to-end suture over a few strands of silkworm gut which protrude into the mouth. But this is not often possible because the salivary injury is not recognised till later. When the fistula lies in front of the masseter the duct should be freely opened into the mouth by incising the buccal mucous membrane widely. The saliva flows without hindrance into the mouth and the cutaneous opening should heal.

If the fistula is on the surface of the masseter near the gland, the problem is one of great difficulty. Plastic operations are to be attempted gradual reconstruction of the distal part of the duct with a small rubber tube being later followed by closure of the fistula. If all methods fail the secretion can be finally inhibited by avulsion of the auriculo temporal nerve or by X ray therapy.

#### **Inflammation of the Salivary Glands—THE PAROTID GLAND—**

**A. Epidemic Parotitis** or Mumps is an acute infectious fever and its description will be found in textbooks of medicine.

**B. Simple Parotitis** is a subacute catarrhal inflammation of one or both glands as a result of cold injury or the presence of a calculus. The gland swells up is painful and tender. There is a mild pyrexia and slight constitutional disturbance and within a few days the condition has subsided.

**C. Acute Suppurative Parotitis** is more serious. The organisms reach the gland either by ascending Stenson's duct from the mouth, by direct spread from the jaw or other neighbouring structure or by the blood stream in typhoid scarlet fever and pyæmic diseases. It is still occasionally seen (but far less so than in the past) as a complication of abdominal operations as a result of extreme dryness of the mouth, lack of oral feeding and inattention to buccal hygiene.

The gland enlarges rapidly and becomes very painful and tender. The skin is red and oedematous. Owing to the density of the capsule, fluctuation as a clinical sign is very late in appearance. All movements of the jaw are painful, constitutional disturbances are marked and the patient is seriously ill. If outlet is not given to the pus, it

will track in several directions all of them dangerous for example toward the external auditory meatus the pharynx the base of the skull, the deep muscles of the neck and even possibly down to the mediastinum

*Treatment*—It is obvious therefore that it is most unwise to wait for fluctuation before making an incision. The pus must be given thorough drainage and all loculi must be broken down by digital manipulation. Adequate dosage of penicillin will in many cases avoid the need for surgery.

**THE SUBMAXILLARY AND SUBLINGUAL GLANDS** may likewise be the seat of acute inflammation but less frequently than the parotid. The infection may be secondary to oral sepsis or to the presence of salivary calculi. If chemotherapy fails to produce rapid resolution early incision is advisable lest oedema of the glottis or Ludwig's angina appear as dangerous complications.

**Von Minkulicz's Disease** is a rare condition in which all the salivary and the lachrymal glands take part in a slow painless and symmetrical enlargement. The etiology is unknown except that in a very few patients there has been a definite association with lymphatic leukaemia.

**Salivary Calculi** form most commonly in the submaxillary gland or its duct and somewhat rarely in the parotid gland and its duct. They are composed of calcium phosphate and carbonate deposited on a nucleus of mucus and epithelial debris. They show some tendency to occur in members of the same family.

**STONES IN THE DUCTS** do not cause complete obstruction as a general rule so that saliva can leak past them except at times of great activity namely at meals. The symptoms are attacks of pain along the duct especially during the taking of food, and a rapid swelling of the gland as soon as the meal is commenced. This swelling slowly subsides in the interval between meals and some patients learn to hasten this subsidence by pressure upon the gland. On examination, the mouth of the duct will be seen to be red and oedematous, the calculus can be felt between the fingers or by a probe passed up the duct and it is rarely necessary to have an X ray photograph.

*Treatment* consists in removal of the stone by making a small incision over it in the duct through the mucous membrane of the mouth.

**STONES IN THE GLAND SUBSTANCE**—Stones form in the submaxillary gland more frequently than is usually thought and their clinical picture does not include the somewhat dramatic swelling at each meal time. They give rise to a dull aching pain at first and then later recurrent attacks of subacute or chronic sialo-adenitis occur. Slowly the gland becomes enlarged, thickened and painful and is so fibrous that it may be impossible to say confidently that the stone can be felt an X ray photograph being needed to confirm its presence (Fig 184).

*Treatment* consists in removal of the submaxillary gland. If stones are allowed to remain either in the ducts or in the glands for any length of time there is always the danger of an acute ascending infection from the mouth. This will cause an acute sialo-adenitis with

or without pus formation and for this reason all salivary calculi should be removed as soon as possible.

**A Ranula** is a cystic swelling in the floor of the mouth to one side of the frenum. Its exact origin is undecided but it has no connection with the salivary glands since its contents are devoid of salivary ferments. It arises probably as a retention cyst in the glands of Blandin and Nuhn or in that of Boeckdalek or it may possibly be an error in development of the mucous membrane of the floor of the mouth. It forms a soft fluctuating smooth round swelling which may be so large as to displace the tongue upwards and to one side. Its characteristic blue colour serves to distinguish it from a dermoid cyst.

**Treatment**—The wall is so thin that it is not possible to excise the cyst intact. The mucous membrane over it is incised and the projecting



FIG. 159

A, a patient with chronic sialoadenitis of the left submaxillary gland due to a calculus shown in an X ray B.

walls of the cyst are removed with scissors flush with the level of the floor of the mouth. The remainder of the cyst wall is destroyed by diathermy and the cavity allowed to granulate from the bottom.

**Growths of the Salivary Glands.**—Benign growths are limited to the so-called mixed parotid tumour unfortunately named in that it is neither pathologically mixed nor anatomically confined to the parotid gland.

**THE SALIVARY GLAND ADENOMA** as it should more correctly be called is quite common in both sexes. It does not usually appear before the age of 25 years and is of exceedingly slow growth. Although most frequently seen in the parotid it may arise in the other salivary glands and in the lachrymal glands whilst ectopic tumours may occur beneath any part of the buccal mucous membrane where mucous glands exist.

The tumour has a smooth lobulated surface is white or gray in colour firm and elastic in consistence and on cross-section bears a

resemblance to the fibro adenoma of the breast (Fig 189) Mucoid degeneration may cause many small cystic spaces or the whole swelling may be converted into one large cyst. This latter type is usually met with in that part of the parotid gland lying deeply behind the ramus of the mandible

*Microscopically* the tumour has the character of a true adenoma of mucin-secreting epithellum. The areas of mucoid degeneration present certain staining reactions which bear a superficial resemblance to cartilage and this accounted for the theory of their 'mixed' origin.

*Clinically*—After many years of very slow growth they may suddenly take on rapid growth suggestive of a malignant change. They present no symptoms and cause no disability save a somewhat unsightly swelling



FIG 189

Salivary gland tumour

A, before removal; B, after removal, showing cut surface.

*Treatment*—The adenoma should always be removed in spite of its slow growth and apparent benignity. Although the tumour has a definite capsule it is fairly firmly adherent to the gland tissue and careful dissection is needed. It is essential that the whole adenoma be removed and no part of the capsule left behind but it is equally important that injury to the facial nerve be avoided. If any doubt exists concerning the completeness of the removal it is wise to leave one needle of radium in the cavity for five days in this way a recurrence can be definitely prevented.

Ectopic tumours are most commonly seen on the palate beneath the mucous membrane of which they project as round firm masses of small size being of slow growth. Very occasionally such ectopic tumours take on rapid growth and without becoming malignant grow into and largely destroy the upper jaw. All such tumours should be removed in an early stage. They are seen also in the tonsil

MALIGNANT GROWTHS are exceedingly rare. The majority arise as a malignant change in a previously existing adenoma and the others as spontaneous growths. The signs of malignancy in the parotid are the hardness of the swelling, pain and the involvement of the facial nerve. It is most unlikely that any treatment will be possible except X ray or radium therapy. Complete extirpation may be attempted.

The salivary glands especially the submaxillary are liable to invasion by other malignant processes such as carcinoma of the tongue and the floor of the mouth.

R. M. HANDFIELD-JONES.

## CHAPTER XIX

### THE SURGERY OF THE NECK

**A** **ANATOMY**—The reader is referred to textbooks for the detailed anatomy of the neck and only certain relationships of surgical significance are described here. The cervical fascia envelops the neck and sending two fibrous sheets across it forms three compartments. The enveloping or superficial layer is attached behind to the ligamentum nuchæ splits to enclose the trapezius, joins again to roof in the posterior triangle and splits to enclose the sternomastoid muscle. At the anterior margin of this muscle the fascia spreads across the middle line to meet the other sternomastoid and so forms the fascial space of Burns. The prevertebral layer passes in front of the spinal column and its muscles, and the pretracheal layer extends across the neck in front of the carotid trachea and thyroid gland giving off subsidiary lamellæ to form the carotid sheaths. The anterior compartment is therefore purely muscular leads to the bones of the shoulder girdle and has no connection with the chest. The middle compartment contains the pharynx, larynx, trachea, thyroid gland and carotid sheaths and communicates with the superior mediastinum. The posterior compartment contains the spine, vertebral muscles and nerves. It forms the posterior wall of the superior and posterior mediastina. The significance of these fascial paths of connection with the chest lies in the possibility of the spread of infection from the neck.

The development of the neck presents certain important features. In the third week of intra uterine life pairs of branchial arches are formed in the post-oral area with clefts between them. They consist of mesoblast and are covered with epithelium on either side. Fusion with each other and across the midline with those of the opposite side occurs quickly. If this fusion is imperfectly completed various anomalies are seen in the neck. The component parts of the head and neck which arise in the various arches and clefts are —

- 1 From the 1st arch the mandible, the processus gracilis of the malleus the mandibular division of the Vth nerve and the muscles of mastication.
- 2 From the 1st cleft the Eustachian tube tympanic cavity external auditory meatus and the Glaserian fissure
- 3 From the 2nd arch the styloid process stylohyoid ligament, lesser cornu of the hyoid bone VIIth nerve and the muscles it supplies.
- 4 From the 3rd arch the body and great cornu of the hyoid bone IXth nerve and its muscles
- 5 From the 4th arch the remaining structures of the neck.
- 6 The 2nd 3rd and 4th clefts are obliterated but the 2nd is represented by the fossa of Rosenmuller and the 3rd by the pyriform fossa of the larynx.



## ANOMALIES OF DEVELOPMENT

## BRANCHIAL FISTULA

These fistulae or sinuses, also known as lateral fistulae of the neck or persistent cervical sinuses are due to imperfect closure of the branchial clefts. Only rarely are they true fistulae opening into the pyriform fossa or nasopharynx being usually sinuses opening on the skin along the anterior border of the sternomastoid muscles near the clavicle and passing upwards inwards and backwards for a limited distance. They are lined with columnar epithelium and secrete a scanty glairy mucoid fluid. They are usually present at birth and are sometimes associated with other anomalies such as accessory auricles and facial clefts. The majority will require no treatment but if the discharge is a source of worry they should be dissected out. If the fistula is complete the pharyngeal end must be invaginated.

## BRANCHIAL CYSTS

During the process of closure of the clefts small islands of cleft membrane (either 2nd or 3rd cleft) may be cut off and left in the developing mesoblast. These cell inclusions may be derived from the external cleft membrane (the future skin) or the internal membrane (the future lining of the pharynx and larynx). If later they should grow they form branchial cysts which have thin walls and are lined either by squamous or columnar epithelium. The contents of the former are thick semi-solid sebaceous matter rich in fat and cholesterolin crystals and of the latter a glairy mucoid fluid. They may retain an attachment to the wall of the pharynx by a thin fibrous cord which passes between the internal and external carotid arteries.

Clinically they become obvious between the tenth and twenty first year and are often preceded by an injury which presumably galvanises the cell inclusion into active growth. They are commoner in males and on the left side of the neck. Those derived from the 3rd cleft lie between the anterior border of the sternomastoid muscle and the lateral ala of the thyroid cartilage and reach the greater cornu of the hyoid bone. The rare 2nd cleft cyst is higher up in relation to the mastoid process and the jaw. These cysts are never really tense and fluctuation is readily detected, but one of their chief characteristics is that they vary in size from time to time. They have no fixed attachment in the neck and lose their marked mobility only when they become infected. The correct treatment is removal, as they may become the seat of a branchial carcinoma.

## THYROGLOSSAL CYSTS

The thyroglossal duct (p 383) is a solid column of cells stretching from the foramen caecum of the tongue through the geniohyoglossal muscles to the hyoid bone anterior to which it passes in front of the larynx to reach the thyroid isthmus. This tract should

disappear completely but may persist in two situations viz. the tongue and the neck.

In the tongue a nodule of thyroid tissue may be present near the foramen cæcum forming a dark red mass beneath the mucous membrane. It is discovered usually during routine examination of the mouth and throat for some buccal or pharyngeal disease. This nodule may be the only thyroid tissue present and must not be removed until the presence of a normally placed gland is confirmed.

In the neck, thyroglossal cysts (Fig 190) are seen in the midline either just above or more commonly below the hyoid bone. The cyst is lined with embryonic thyroid tissue and contains a colloid substance. It appears in children of both sexes about the age of five and presents a fluctuant, rounded, smooth swelling over which the skin moves freely. It may be firmly fixed to the hyoid bone and if so will move on swallowing. Those above the bone in the muscles of the tongue will move more obviously upwards and backwards when the tongue is protruded. If opened or allowed to burst, a median cervical sinus is formed.



FIG 190  
A thyroglossal cyst.

Treatment consists in complete removal, and the operation is apt to be tedious and difficult, the percentage of recurrences being high. If the cyst is attached to the hyoid bone then no effort should be made to dissect it free but the body of the bone excised with the cyst.

#### CERVICAL RIB

A supernumerary rib arises usually from the 7th cervical vertebra and very rarely from the 6th. This cervical rib may be little more than an exaggeration of the costal element of a transverse process; it may be a short fine rib projecting hardly beyond the scalene muscles; it may pass downwards and forwards being connected with the first rib by either a short fibrous cord or true bony fusion; and lastly it may have a true costal cartilage uniting it with the sternum. The latter two varieties emerge between the scalenus anticus and medius muscles, the former of which usually gains an attachment to the abnormal rib. The brachial plexus and the subclavian vessels pass over it (Fig 191).

Cervical ribs are frequently bilateral; when unilateral they are more common on the left side but symptoms are more often present on the right. Women are more frequently affected than men. Symptoms are absent in many patients, the rib being discovered in a routine examination, but in any event they do not appear until the age of 18 years. This is explained by the gradual descent of the shoulder girdle upon the thoracic cage which occurs during adolescence. Sargent found that symptoms were usually more severe upon the side of the smaller rib owing to the more intense compression by the narrow taut fibrous cord.

*Symptoms* are grouped as sensory motor and vasomotor. They are aggravated by carrying heavy weights certain types of work, wearing heavy clothes and certain games e.g. golf and are relieved by rest and elevation of the arm.

*A Sensory* Patients frequently complain of tingling in the hands and fingers particularly in the tips of the latter. These symptoms may be unilateral a point of considerable importance in diagnosis. They are referred to either the ulnar or radial side rather than to the whole hand. Pain is felt in the forearm hand or fingers radiating in a downward direction. It is sharp and lancinating and may be brought

on by a sudden rotation of the head or a forceful downward pull of the shoulder. On the other hand it may be dull, aching or burning in character occurring late in the day when the patient is tired.

General sensibility is impaired and there may be actual anesthesia. This does not always coincide with median or ulnar distribution or in deed with a typical root supply.

*B Motor* There is an increasing loss of power in the hand with inability to perform fine movements. The muscles affected may be either

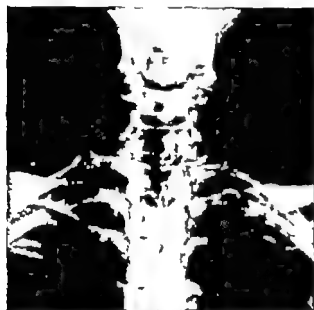

FIG. 101

A well-marked right cervical rib, short rudimentary one on the left side.

those supplied by the median or ulnar nerve. They show wasting to a variable extent—sometimes to a marked degree.

*C Vasomotor* These are due to pressure on the sympathetic fibres in the lower roots of the plexus rather than to direct compression of the nerves themselves. The affected forearm and hand are cold and assume a dusky hue and there are mild trophic changes in the finger tips. A diminution in the volume of the radial pulse is sometimes noted and this may be accentuated by inspiratory movements of the chest and relieved by raising the arm above the head. These signs are accentuated by strongly depressing the shoulder or by lateral flexion of the neck towards the opposite side. Gangrene of one or more fingers has been described. Occasionally the subclavian artery may be seen pulsating above the clavicle.

*Diagnosis*—Similar symptoms are often seen in patients with syringomyelia and progressive muscular atrophy. A careful clinical investigation should arrive at a correct diagnosis which is confirmed by X rays. Most abnormal ribs can be demonstrated in the films.

*Treatment*—When a cervical rib is causing no symptoms treatment is not indicated. Young people in whom there are slight symptoms benefit greatly from exercises designed to increase the tone and power of trapezius and levator scapulae muscles. The resulting bracing up of the shoulder girdle relieves the strain upon the nerve as it crosses over the abnormal rib.

In cases with severe symptoms the rib must be removed or the fibrous band divided.

### THE SCALENE SYNDROME

A clinical picture suggestive of cervical rib is not infrequently seen in patients who present a normal X ray appearance and in whom an abnormal band is not found. Symptoms are rarely so severe as with a true cervical rib and they appear usually at a later age often about 40 years. Tingling pain down the arm is sometimes marked especially after active exercise and such routine daily occupations as needlework, knitting, car driving, etc., may be curtailed. This syndrome is due to one of two conditions. The majority of these patients have a short contracted scalenus anticus muscle (and possibly medius) which elevates the first rib sufficiently to cause mild pressure upon the nerve. The remainder suffer from an abnormality of the brachial plexus and not of the ribs. In a post-fixed plexus a normal first rib bears a relation to the lower cord comparable to that of a normal cord to a cervical rib consequently pressure is exerted by the rib upon the nerve.

*Treatment*—Many of these patients are relieved if the insertion of the scalene muscle is completely erased from the first rib which is thus allowed to fall to a lower level. Others will require removal of a major part of the first rib to relieve pressure upon the nerve.

### THE COSTO-CERVICAL SYNDROME

Also known as the syndrome of the thoracic inlet this condition produces a clinical picture of some complexity which is in many respects similar to that of the scalene syndrome. It may occur in many diseases such as Pancoast's tumour, progressive muscular atrophy and other spinal cord lesions, prolapsed disc in the cervical spine, etc. Treatment must be directed to the cause.

It must not be mistaken for the carpal tunnel syndrome (p. 962).

### TORTICOLLIS

Wry neck is characterised by lateral inclination of the head towards one shoulder accompanied by torsion of the neck and deviation of the face towards the opposite side. It may be either congenital, acquired, spasmodic or hysterical.

*Congenital Torticollis*.—It is generally held that during a difficult labour temporary acute obstruction of the veins in the sternomastoid muscle of one side occurs and this may be rendered permanent by intravascular clotting. This latter and the resultant effusion is apparent in infancy as the so-called sternomastoid tumour. The swelling eventually disappears its place being taken by fibrous tissue which

later contracts. The mechanism therefore is comparable to that which produces ischaemic contracture of the forearm. During difficult labour especially a breech presentation one sternomastoid muscle may be torn and a haematoma forms with similar sequelae to those described above. It can hardly be said therefore to be truly congenital and it is doubtful if any case can be traced to a developmental defect.

**Clinical Features**—In the first few weeks of life an elongated swelling is seen in the lower half of the affected sternomastoid muscle. This is tender and the child cries when the muscle is stretched or palpated. Both swelling and tenderness disappear slowly but towards the end of the first year the muscle is seen to be unduly tense owing to the fibrous tissue in its substance. As this contracts still further the head is drawn down so that the ear on the affected side is pulled towards the sternoclavicular joint while the face is rotated to the opposite side. If treatment is not instituted early a gradual atrophy of the face on the affected side develops. All soft parts on this side shorten, while the bones of the cervical and upper thoracic spine acquire a fixed sciotic deformity.



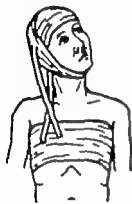

FIG. 102

Torticollis, showing method of application of bandage after operation.

The condition is easily diagnosed. In many cases there is a history of difficult birth followed by a tender swelling in the neck. Later the typical deformity of the sternomastoid is obvious.

**Treatment**—In mild cases the deformity may be prevented if treatment is given at an early stage. It is not wise to manipulate and stretch the tender muscle but as soon as the child is strong enough the tumour should be excised. In very slight cases manipulation and exercises are sufficient.

If the child is not seen until after the age of 2 years an open operation is necessary. The contracted part of the muscle is divided  $\frac{1}{2}$  in above the clavicle and the cervical fascia may need similar treatment. The head is placed in an over-corrected position and retained there by bandage or plaster (Fig. 102).

During the six months following operation active and passive exercises must be carried out to prevent any recurrence of the deformity.

**Acquired Torticollis** is due either to rheumatic fibrositis following exposure to colds or draughts (the common stiff neck) or to reflex causes such as inflammatory lesions of adjacent lymph glands or spinal caries of the cervical vertebrae. It is always essential that these causes should be eliminated before treatment is considered.

**Spasmodic Torticollis**.—This type occurs in adults and is a very obvious and distressing condition. The  $\frac{1}{2}$  on one side acting in conjunction with other produce violent jerking movements and forcibly pulled control can be exerted. The patient is usually a male, and to a certain extent typical. The sternomastoid and trapezius rotators on the neck which is suddenly At first some movements are quite such as to pull the head to one side.

This condition is undoubtedly of organic origin the lesion being either of the peripheral nerves or more probably of the midbrain. Roger and Pourtal found that five of their patients had lesions of either the pyramidal tract or the extrapyramidal system.

*Treatment*—Sedative drugs and re-educative exercises may afford some relief while fixation of the head in a plaster jacket may help. In severe cases operation should be advised this consists in resection of the spinal accessory nerve of one side and of the posterior primary divisions of the first three cervical nerves on the other. This has given great relief in a certain number of patients.

*Hysterical Torticollis*.—Habit spasms and certain jerking movements of the head are sometimes seen in hysterical young women. A careful analysis of these movements will show that they rarely conform exactly or consistently with those of spasmodic wry neck. Treatment is directed to the underlying neurosis.

### INFLAMMATORY CONDITIONS IN THE NECK

*CELLULITIS OF THE NECK (Ludwig's Angina)*.—This is either a streptococcal infection having origin in some focus in the teeth, tongue floor of the mouth jaw tonsils larynx or pharynx or it may be a complication of an acute infectious fever e.g. scarlet fever or diphtheria. The infection first passes to the submental or submaxillary lymphatic glands and then spreads in the tissue planes below the jaw. It is characterised by a brawny oedema in which pus forms slowly and in small amounts. If unchecked, infection spreads throughout the neck with grave symptoms of constitutional involvement. Eventually extension occurs into the mediastinum, leading to mediastinitis pericarditis and empyema. Other complications which may usher in a fatal ending are septic venous thrombosis pyæmia meningitis and oedema of the glottis.

*The Clinical Picture* in the early stages shows a dusky red swelling beneath the jaw with brawny oedema. Although pus forms it will rarely give fluctuation and pointing does not occur. The patient is in great pain and the swollen area is exquisitely tender. There are high fever rapid pulse and rigors. Oedema of the glottis is an ever present danger which may at any time become urgent and demand a tracheotomy.

*Treatment*.—The original focus should be identified and dealt with. The local condition may be treated at first by hot dressings short-wave therapy sulphadiazine and penicillin but if the swelling is increasing one or more incisions must be made. No inhalation anaesthetic is safe and pentothal should be used and even that must not be started until a tracheotomy set is sterilised and at hand. Several small incisions are better than one large one they must go through the deep fascia and pus be sought for. Even if no pus is found they allow a profuse drainage of infected blood-stained serum. In severe cases the general condition of septicæmia is grave and demands active treatment.

(Bolls, carbuncles and other infective processes will be found under their specific headings in other chapters.)

## INJURIES

**Cut-throat.**—Cut throat may be suicidal or homicidal. Owing to the medico-legal aspect exact observations of each case must be recorded. In attempting suicide by this method the victim throws back his head and in so doing renders the air passages more prominent and tenses the sternomastoid muscles behind which the carotid vessels obtain some protection. A right-handed man begins the cut on the left side, draws the knife straight across the midline and tends to finish the cut in an upward direction on the right side. Unless he is very determined the cut becomes shallower as it progresses. A left-handed suicide produces his injuries in the reverse direction. In a homicidal case the extent and nature of the injury depends on the relative position of assailant and victim and on the hand used. Most attacks are made from behind and the cut is usually shallower at its commencement and deeper at the end or it is of equal depth throughout. The wound is more severe than in suicidal cases and the carotid vessels are more likely to be severed. In some cases the knife has reached the vertebral column and even entered the intervertebral disc. In superficial cuts all important structures may escape injury and only the anterior and external jugular veins be opened. If the platysma is divided the wound retracts and hæmorrhage may be profuse though easily controlled. In deeper injuries a rapidly fatal hæmorrhage ensues from a severed carotid vessel.

The factor which has most influence on treatment and prognosis is involvement of the air passages. If they escape the problem is simply that of general wound treatment. If they are affected the condition becomes grave owing to the danger to respiration.

*The Symptoms and Treatment depend on the site of injury.*

**A Above the Hyoid Bone.**—In this rare injury the extrinsic muscles of the tongue may be divided, the floor of the mouth opened, and the lingual and facial arteries and the hypoglossal nerve severed. The dangers are either immediate in that the damaged and possibly paralysed tongue may fall back and block the entrance to the larynx, or remote when the opening in the floor of the mouth makes infection of the wound certain.

**B Through the Thyrohyoid Membrane.**—This is the common site of injury. The membrane is divided, the pharynx opened and the epiglottis injured. The lingual, facial and superior thyroid arteries and the hypoglossal nerve are likely to be cut. Respiration will be unaffected unless either the injured epiglottis or loose folds of mucous membrane obstruct the larynx, or blood trickles down into the trachea. Speech and swallowing are painful and difficult and saliva will leak into the neck, rendering severe sepsis a probable sequela.

**C At the Level of the Larynx.**—Wounds in this situation are seldom severe as the density of the cartilage prevents the knife entering deeply. The vocal cords may be affected and bleeding from the superior pole of the thyroid profuse. Speech is difficult and painful, and blood may enter the trachea.





The subcutaneous lesions may be restricted to hæmorrhage beneath the cervical fascia but be sufficient to cause urgent dyspnoea and dysphagia. In the more severe injuries the laryngeal cartilages and trachea may be bruised or torn leading to immediate or delayed suffocation and in all such injuries the danger of œdema of the glottis cannot be dismissed for forty-eight hours. Fracture of the cartilages, when calcified occurs but rarely and then in old people. The treatment of all subcutaneous injuries in the neck is expectant a tracheotomy being performed at any time within the first few days if required.

### CYSTS IN THE NECK

These may be classified as follows —

A In the Middle Line of Neck	Developmental Salivary	Dermoid Thyroglossal cyst Sublingual ranula. Adenoma of thyroid isthmus. Subhyoid bursitis. Branchial cyst. Submaxillary retention cyst. Lymphatic cyst. Cystic hygroma. Chronic abscess in glands. Cystic growth in glands.
B In the Side of Neck		
	Lymphatic	Aneurysm Venous cyst Serous cyst. Cystic adenoma. Echinococcal.
	Vascular	
	Thyroid Parasitic Neoplastic Aerocele Pneumocele	
C Anywhere in Neck		
	Sebaceous cysts	

**Dermoid Cyst.**—Sequestration dermoids are sometimes seen in the midline of the neck between the hyoid bone and the jaw. They are lined with squamous epithelium and contain soft pultaceous matter. They are seen in children are of small size and are not attached to the skin or deep structures but may project between the mylohyoid muscles and form a swelling in the floor of the mouth. They can be removed with ease.

**Sublingual Ranula.**—This will rarely push its way between the mylohyoid muscles and appear in the neck. A bilobed swelling is seen with a narrow channel between the buccal and the submental portions. They have all the characteristics of the ordinary ranula (p. 368) and should be dissected out.

**Lymphatic Cysts (Hydrocele of the Neck).**—These are unilocular cysts of moderate size occurring in the lower part of the neck and in the axilla. They are congenital in origin and are seen in children under the age of 10 years as soft lobulated usually translucent flabby cysts which are liable to undergo recurrent attacks of mild inflammation, causing them to become more tense and a little painful. In the

quiescent periods they give rise to no symptoms but nevertheless should be removed

**Cystic Hygroma.**—Much confusion has existed in the past owing to the vague nomenclature of lymphatic swellings in the neck and the term cystic hygroma is used by some authors to cover all lymphatic cysts. It is better to limit it to a rare condition which is seen in infants in whom there is an overgrowth of lymphatic tissue resulting in a large swelling in the neck which is riddled with small cysts. This may stretch from one mastoid process to the other below the jaw and down to the clavicles axillae and mediastinum. Attempts to remove them usually fail owing to their ramifications but injection of the cysts with sodium morrhuate may succeed in causing a reduction of the swelling.

**Cystic Swellings of the Lymphatic Glands.**—These include acute and chronic abscess and the cystic degeneration of new growths. They are discussed in Chap. XVI.

**Subhyoid Bursa.**—A small bursa occupies the postero-inferior aspect of the hyoid bone lying between it and the thyrohyoid membrane. When enlarged it may be mistaken for a thyroglossal cyst. It is firmly fixed to the hyoid moves on swallowing and its long axis is transverse. If it is unightly or painful it should be removed.

**Aerocoeles.**—These are diverticula from the larynx or trachea and are not true cysts. They are resonant and reducible and are popularly supposed to be common amongst trumpeters and the Mohammedan muzzins.

**Pneumatocoeles.**—These are herniae of the apex of the lung into the supraclavicular tri-



FIG 163  
A carotid body tumour. The common carotid artery is seen dissected and dividing into its two terminal branches.

## MALIGNANT DISEASE IN THE NECK

In addition to growths of the ordinary structures in the neck there are two rare varieties to be described branchial carcinoma and tumours of the carotid body.

**Branchial Carcinoma** (Branchiogenetic Carcinoma) is a very rare condition seen in elderly men. It is a squamous celled growth arising in a branchial-cleft cell inclusion or in a pre-existing branchial cyst. It forms a hard rapidly growing mass between the sternomastoid muscle and the hyoid bone becomes fixed to surrounding structures and then infiltrates diffusely in the upper part of the neck. It is more compact and smooth than a fused mass of secondary malignant glands and there may be the history of a pre-existing cyst which has suddenly taken on rapid and solid growth.

It causes some pain but is otherwise symptomless and metastasises quite late. Attempts at removal are usually unsuccessful and radium or deep X ray therapy should be tried.

**Carotid Body Tumours** are endotheliomata of two varieties. One is a slowly growing vascular tumour described as a pethelioma and the other is a more malignant and very hard growth named the potato tumour. They envelop the carotid arteries, the internal jugular vein, the vagus and sympathetic nerves but in spite of this they give no symptoms. The diagnosis is usually impossible except by microscopy. Treatment is excision which may have to include important vessels and nerves (Fig 103). The dangers of cerebral anæmia are so real after this operation that it is better to try the effect of radium or deep X ray therapy first.

## THE THYROID GLAND

**Anatomy**—The thyroid gland consists of two lateral lobes and an isthmus. The lobes are conical with their bases downwards and measure about two inches in length extending from the lower part of the ala of the thyroid cartilage above to the fifth ring of the trachea below. They are moulded to the larynx and trachea on their postero-internal surfaces, while superficially they are smooth and rounded. The isthmus unites the lateral lobes across the front of the trachea at the level of the second and third rings. The whole gland is enveloped in a fibrous sheath derived from the pre-tracheal layer of the deep cervical fascia, which is attached above to the thyroid cartilage. It is covered by the sternohyoid, sternothyroid and anterior belly of the omohyoid muscles. The thick, rounded, posterior border rests on the pharynx or œsophagus and the recurrent laryngeal nerve, and laterally overlaps the carotid sheath. The pyramidal lobe is not always present, being a narrow strip of thyroid tissue arising from the isthmus just to the left of the midline running upwards along the trachea and thyroid cartilage. It may end in a fibrous cord attached to the hyoid bone—the suspensory ligament of the thyroid gland.

The superior thyroid artery is a branch of the external carotid and, running downwards, meets the apex of the lateral lobe, where it divides into two branches: an external branch passing down the lateral surface to anastomose with branches of the inferior thyroid artery, and an internal branch along the inner border which reaches the upper surface of the isthmus to anastomose with its fellow from the opposite side. The inferior thyroid artery is a branch of the thyroid axis trunk from the first part of the subclavian. It reaches the posterior aspect of the lower pole of the gland, dividing into several branches which enter it along its postero-lateral border. Among these branches the recurrent laryngeal nerve ascends to the larynx. The thyroidea ima artery is an inconstant vessel which arises from the aortic arch or from the innominate artery, reaches the inferior aspect of the isthmus. The inferior and middle thyroid veins collect blood from the lower poles, the left joining the left innominate vein and the right entering one or other innominate vein or the junction between the two. The nerves are derived from the sympathetic plexuses which accompany the arteries, and the lymphatics enter the pre-tracheal and inferior deep cervical glands.

The thyroid gland develops from a median and two lateral buds. The median one arises from the fused ventral ends of the second branchial clefts and grows downward in front of the larynx. It forms the isthmus and the

major part of the lateral lobes. The lateral buds are developed from the fourth clefts and form thin caps to the median growth thus completing the lateral lobes. The track of the developing median bud stretches from the foramen caecum at the back of the tongue down to the isthmus thus constituting the thyroglossal duct.

**Method of Examination.**—The patient should be placed in a semi reclining position with the neck partly flexed and so supported that the muscles are completely relaxed. Difficult cases should be examined from behind so that the thyroid can be pressed back against the transverse processes by the examining fingers. Thyroid swellings are recognised by their upward movement on swallowing and as some patients find it difficult to swallow at will they should be given some water to drink if any doubt exists. A few other swellings move on deglutition but are so rare that they may be disregarded. The extent and consistence of any swelling are noted and any prolongation into the mediastinum can be mapped out by percussion and by X rays, which latter will show the tracheal displacement and possibly a shadow of the swelling. The rate volume and regularity of the pulse and the condition of the heart muscle are next investigated. The outstretched fingers are examined for tremors the eyes for the signs associated with exophthalmic goitre and finally the basal metabolic rate is estimated. The metabolism of the body may be expressed in terms of heat output and under conditions of muscular rest and fasting the figure is constant. This constant is known as the basal metabolic rate (hereinafter termed the B.M.R.) which may be defined as the number of calories produced per square metre of body surface per hour under standard conditions. Clinically this is estimated indirectly by the amount of oxygen absorbed and carbon dioxide produced in a given time. It is known that the B.M.R. is affected by changes in thyroid activity. It is plotted from a normal constant of zero plus figures denoting hyperthyroidism and minus figures the reverse. A variation of from  $-10$  to  $+10$  is regarded as being within normal limits.

**Anomalies in Form.**—The pyramidal lobe is a persistence of the lower end of the thyroglossal duct while thyroglossal cysts and sinuses arise in the upper end of the duct. In very rare instances the only thyroid tissue present will be found as a swelling at the back of the tongue (p 380). Accessory or ectopic thyroid bodies may be found laterally in the deeper areas of the neck. They are developed from the lateral buds part of which may fail to fuse with the main thyroid mass. Such ectopic thyroid tissue may become palpably enlarged in which case a neoplastic change should be suspected.

**Anomalies in Function.**—The absence or deficiency of thyroid secretion in children leads to a form of dwarfism named cretinism. Growth is stunted, body fat is increased particularly over the shoulders the face is pale flabby and expressionless mental development is backward and the children are unclean in habits. If it is recognised before 2 years of age thyroid medication will permit the development of an almost normal child but the later the diagnosis is made the less marked is the improvement and the worse the end result. Hypothyroidism in adults is produced by the removal of the thyroid gland or by its destruction from disease. The condition is called myxodema in which there is an imperfect removal of mucin from the body which becomes fat and heavy. The face is white and waxy the expression dull and vacant the skin dry and the hair falls out. The

tongue is enlarged and sore and the voice altered. There is a slow pulse, a subnormal temperature and a dulling of all mental faculties. Sexual power and desire are lost. The administration of thyroid extract restores these patients to normal in a wonderfully short time.

Hyperthyroidism is a condition exemplified by exophthalmic goitre and toxic adenoma, under which headings it will be discussed.

### ACUTE THYROIDITIS

This is a very rare disease. Joll reports two cases in over 2,000 goitre admissions and only two patients of this type have been seen in St Mary's Hospital during the last twenty years. There is some evidence to suggest that a goitrous gland is more susceptible to infection than a normal one. Acute thyroiditis may follow acute infections of the mouth, fauces, pharynx and neck, acute infectious fevers or result from embolism in pyæmia. In almost every example organisms are either blood or lymph borne. Two types are seen, suppurative and non-suppurative.

Suppurative Thyroiditis starts abruptly with pain and throbbing, either the whole gland or one lobe becoming swollen and tender. High fever and rigors follow and are rapidly succeeded by difficulty in swallowing, breathing and talking. It is an exceedingly dangerous disease owing to the risk of spread to the mediastinum. Treatment consists in energetic chemotherapy and free incisions which must provide adequate drainage.

Non-suppurative Thyroiditis has a more gradual onset. Its symptoms are less severe and after a few days (usually seven to ten) resolution occurs and the gland returns to normal.

### SUBACUTE THYROIDITIS

This condition described by de Quervain is rare and unless its existence is recognised will give great difficulties in diagnosis. It may start with a pyrexia of unknown origin, or masquerade as a pharyngitis, but without any pain on swallowing. There is one very significant sign—all movements of the cervical spine are normal but an attempt to extend the neck produces pain. The condition may involve the whole thyroid gland or more rarely a localised area. There is a polymorphonuclear count of between 40,000 and 20,000 and a secondary anaemia. Swelling is relatively slight but the area is exquisitely tender.

*Treatment* is by X rays (p. 230).

### CHRONIC THYROIDITIS

Chronic pyogenic, tuberculous and syphilitic diseases are exceedingly rare and merit no description here.

**Reidel's Disease**—Ligneous thyroiditis or woody thyroid is uncommon, but is more frequently recognised as its clinical picture and pathological appearance are more widely understood. It is characterised by a dense sclerosis which destroys the gland substance; moreover it shows a marked tendency to spread outside the capsule and involve neighbouring structures such as the carotid sheath, infra-

hyoid muscles trachea and œsophagus. Further it so invades the tissue planes that normal structures become impossible to define exactly. The disease usually starts in the lower pole either upon its surface destroying the gland by strangulation, or within its substance replacing the vesicles by infiltration. It may spread to the whole gland or one lobe may remain unaffected.

Nothing is known of the causation or nature of the disease beyond the fact that it is inflammatory in type and definitely not neoplastic. *Clinical Picture*—The sexes are affected almost equally during the years of active adult life. Pain and dyspnoea are the chief symptoms the latter being severe and out of all proportion to the size of the swelling. Dysphagia and interference with the voice are commonly met with. The swelling is not of great size unless the disease has arisen in a previously goitrous gland its surface is smooth and regular and the regional lymph glands are not involved. The striking feature is its stony hardness in which it excels even a scirrhus carcinoma. In spite of extensive destruction of gland tissue signs of hypothyroidism are not seen.

*Treatment* is directed solely to relief of pressure upon the trachea and œsophagus (Joll). An operation directed to this end is fraught with both difficulty and danger but it is the only procedure we have to offer. Radiotherapy can do no good.

*Lymphadenoid Goitre or Hashimoto's Disease*.—Although many authorities regard this as an early stage of Riedel's disease there are strong grounds for the belief that it is a clinical entity. It consists in a diffuse infiltration of the gland with lymphocytes in women over 45 years of age. The gland becomes uniformly enlarged and, although fibrosis occurs later there is never the same degree of hardness as in ligneous thyroiditis. Most of these patients eventually show signs of myxoedema.

*Treatment*—If a correct diagnosis is made surgical treatment is contraindicated. When myxoedema threatens appropriate thyroid medication will be required.

### PHYSIOLOGICAL HYPERPLASIA OF PUBERTY

A slight increase in size of the thyroid occurs temporarily at puberty each menstrual period and during pregnancy. A more obvious and persistent enlargement is commonly found in girls about the age of puberty. It is noticed first at the age of about 14 years and continues for periods varying from eighteen months to three years. A similar condition occurs rarely in boys. The swelling is regular and homogeneous and consists in a true hyperplasia of normal thyroid tissue. It is due to an attempt by the thyroid to make good a deficiency in secretion of one or more members of the endocrine group which fail to respond to the increased demand that puberty makes upon them. The swelling is symptomless and slowly disappears leaving no trace of thyroid disease. No treatment is needed the only important anatomical feature being to reassure the parents that the condition is temporary.

## SIMPLE GOITRE

Joll classifies simple goitre thus —

- |                  |  |
|------------------|--|
| 1 Parenchymatous | } Diffuse or symmetrical.                            |
| 2 Colloid        |  |
| 3 Nodular        | { (a) Diffuse or multiple<br>(b) Localised or single |

**Etiology**—Simple goitre is either endemic or sporadic. Nothing is known of the cause of sporadic cases, which occur under conditions quite antagonistic to the development of endemic goitre. The etiology of the latter is imperfectly understood and we are ignorant of any specific factors leading to the variation in type. It is instructive to consider some of the facts and theories which command serious attention.

1 **DISTRIBUTION**—Endemic goitre occurs in many parts of the world. The goitrous areas in Great Britain are the south west counties of England Hereford Warwickshire Gloucestershire Derbyshire Cheshire and Nottingham parts of Wales and a small area of Scotland. In Europe the whole Alpine range from Savoy to Austria, the plains of Northern Italy and the Pyrenees. In America the mountain districts of the Pacific seaboard and the plains around the Great Lakes in the Himalayas in Egypt and in New Zealand.

2 **IODINE DEFICIENCY**—The thyroid gland is associated with iodine metabolism and in many districts the prevalence of goitre corresponds to an iodine deficiency in soil water and food. The successful use of iodine as a prophylactic agent in the prevention of goitre is a strong argument in favour of this theory. Excellent results have followed the experiment in America of adding a trace of iodine twice monthly to the communal water supply and also in Switzerland where widespread propaganda urges the inhabitants of the mountain valleys to use iodised salt tea and chocolate.

3 **WATER CONTAMINATION**—MacCarrison has proved conclusively that goitre can be produced by giving animals or humans water from known goitrous springs. He has shown that if such water is filtered, no ill-effects are experienced, but that a solution of the scrapings from the filter candles does produce goitre. Further he quotes a military school in the Punjab in which the incidence of goitre was between 60 and 80 per cent until in 1918 a new water supply was installed, after which the rate dropped to 2.2 per cent within three years. Instructive as this work is, it does not prove that water pollution is an active etiological factor in goitre production throughout the world.

4 **INFECTION**—There is no evidence to uphold theories that a specific living organism is responsible.

5 **HEREDITY** undoubtedly plays a part. Many goitrous districts are composed of isolated communities in whom intermarriage is unavoidably prevalent. Endemic goitre has a high incidence in children of goitrous parents and if this inbreeding is continued from one generation to another goitre becomes an established characteristic in the children.

6 **OTHER CONTRIBUTORY FACTORS** are a diet having an excess of

protein and calcium unhygienic condition of living and possibly lack of sunlight. Finally MacCarrison suggests that goitre may be due not only to a deficiency of iodine and other substances but also to an inability of the tissues to utilise them when present in normal amounts.

It cannot be said that any one theory so far satisfies critical analysis.

### PARENCHYMATOUS GOITRE

**Etiology**—Joll defines this type of goitre as one due to an increase in the epithelial elements without any appreciable colloid accumulation. It is found in areas of high endemicity *e.g.*, the mountain valleys of Switzerland where iodine deficiency and water pollution are prevalent. It is uncommon in this country. It occurs in children and adolescents of both sexes and may be present as a congenital lesion. It is not usually seen after the age of 20 years because by that time it is likely to have become a colloid or nodular goitre.

**Pathology**—The change affects the whole thyroid though one lobe may be larger than the other. The gland is enlarged to moderate size and is firm and vascular. Its surface is slightly lobulated. Essentially the pathological process is an overgrowth of epithelial elements the vesicles being small and irregular. The colloid and iodine content of the gland is reduced.

**Symptoms**—At first there is a symptomless swelling readily identified as affecting the whole thyroid gland. It has a smooth lobulated surface is solid elastic and homogeneous. Later compression of the trachea causes dyspnoea and stridor and in the later stages signs of dysphagia and myxoedema may occur.

**Treatment** is needed only to relieve pressure and for cosmetic reasons. A bilateral partial thyroidectomy should be performed.

### COLLOID GOITRE

**Etiology**—Diffuse colloid goitre occurs in areas of low endemicity *e.g.* England and Wales and the region of the Great Lakes of America. It is seen in both sexes commonly between puberty and 30 years though in some parts it may occur at an earlier age.

**Pathology**—The whole gland is affected being enlarged often to a considerable size (Fig 194). Its surface shows marked lobulation. On



FIG 194

An elderly woman with a huge colloid goitre.



section it shows a honey-combed appearance (Fig 105) and sticky colloid oozes from it. Microscopically there are seen greatly distended vesicles lined by flattened cells and full of colloid. The iodine content is much in excess of normal though actually it is less in proportion to the size of the goitre.

FIG 105

Colloid goitre showing general appearance and cross-section.

Many transitional types between this and nodular goitre will be seen, the cut surface showing increasing degrees of lobulation, until the gland seems to be filled with numerous encapsulated swellings.

**Symptoms**—Retrosternal prolongations are common in this type of goitre which also tends to spread behind the trachea and encircle it. Compression of the trachea with dyspnoea is therefore earlier in its appearance than in the parenchymatous form. Later many of these patients exhibit

signs of a moderate degree of thyrotoxicosis.

**Treatment** is directed to relief of pressure, improvement of the patient's appearance and prevention of thyrotoxicosis by partial thyroidectomy.

### NODULAR GOITRE

**Generalised Type**—Although histologically incorrect the term multiple adenomatous goitre, graphically described the appearance of this, the commonest of all endemic goitres. It occurs in all areas in patients of both sexes from the age of 30 onwards whilst in long established goitrous localities it may be seen in young subjects.

**Pathology**—This goitre often grows to great size and as its name implies has a markedly lobulated surface with large veins coursing over it. Unlike other varieties it is frequently asymmetrical although changes are present throughout the gland. Its cut surface presents a picture of multiple adenomata surrounded by fibrous septa. These masses may be more or less uniform in size but more probably vary greatly. The adenomata are pale pink in colour and show the characteristic semi-translucent appearance due to colloid. Degenerative changes will be seen in older lesions, hæmorrhage and cyst formation being common. Microscopical appearances vary widely from greatly distended vesicles with flattened epithelium to solid colloid free adenomatous structures. Some of the vesicles exhibit epithelial hyperplasia to such an extent that the picture may closely resemble that found in primary thyrotoxicosis.

The clinical picture and treatment are similar to those of colloid goitre.

**Localised Type.**—Great controversy still ranges around the exact pathological status of the single localised encapsuled swelling appearing in an otherwise normal thyroid gland. Joll includes them amongst the nodular goitres. Such tumours do occur without any change naked-eye or microscopic in the rest of the gland. For this reason I prefer to classify them as true neoplasms and they will be described later (p. 305).

## THYROTOXICOSIS

### PRIMARY THYROTOXICOSIS

Exophthalmic goitre or Graves disease is a condition in which thyrotoxic symptoms are due to changes affecting a previously normal gland. It is believed that this disease does not originate in the thyroid gland but typical changes are produced in it which lead to a characteristic clinical picture. It is generally held that the toxic substance circulating in the blood is a perverted thyroid secretion but Joll believed that in addition there must be also an element of hyperthyroidism, i.e. an excess of thyroxine in circulation. We remain in ignorance of the basic causes of this disease but certain facts and theories repay consideration.

**Etiology**—1 Generally speaking this disease is uncommon in most endemic goitre districts but this is not true of this country. Here the incidence of the two conditions is high in goitrous districts, although Graves disease is distributed widely throughout the whole country.

2 Women are more frequently affected than men in the ratio of 10 : 1 but after the age of 50 this falls to 6 : 1. Nulliparous women are more susceptible than their parous sisters.

3 The highest age incidence is between 25 and 45 years; a number of cases occur in girls between puberty and 24 years; after 45 years there is a sharp fall.

4 **Causation.** *A* Heredity as far as we know plays no part in this disease. *B* As some of the symptoms can be produced by stimulation of the sympathetic nervous system, it has been suggested that an imbalance between the two sides of this system may be the underlying cause but the theory is untenable. *C* Other workers seek to incriminate both adrenal and thymus glands, but in neither case can the argument be upheld. The thymus is considerably enlarged in about 21 per cent of cases of Graves disease but the exact nature of



FIG 196

A specimen showing the appearance of the thyroid in exophthalmic goitre with an enlarged persistent thymus.

this association is unknown (Fig 196) *D* Focal sepsis especially in the fauces and pharynx and acute infectious fevers such as influenza can undoubtedly lead to exophthalmic goitre. The former is exemplified by a patient suffering from acute streptococcal tonsillitis who developed a severe attack of thyrotoxicosis with a high B.M.R. and who rapidly recovered after tonsillectomy. *E* Psychological factors anxiety worry sexual maladjustments and emotional disturbances appear in the histories of so many patients that this association cannot be merely coincidental. Joll regards this aspect as being overrated and observes that most patients will give a story of psychic trauma. I feel that the evidence though circumstantial is too strong to ignore. In some patients at least it is certainly the strongest etiological factor.

*Pathology*—Iodine medication and radiotherapy produce marked changes in the thyroid gland in Graves disease and the following description is of the untreated gland.

1 *Naked-eye appearance* The degree of thyroid enlargement varies greatly but it is never so pronounced as in simple goitre indeed it may be quite trivial. It is necessary to emphasise however that there is always some enlargement. It is paler smoother more solid and compact than normal and there is a marked increase in vascularity out of all proportion to its size. On section the surface is uniform in colour and consistence being pale pink of solid appearance and showing no suggestion of colloid (Fig 196).

2 *Microscopically* the acini are irregular and the epithelium undergoes marked hyperplasia. The cells are several layers deep and many are columnar in type. The vesicles become full of cells and little or no colloid can be seen while in some sections the acini are completely solid.

It is right to add that the histology of primary thyrotoxicosis varies considerably and the above description though typical does not cover the whole ground. In some cases little or no epithelial hyperplasia can be found and colloid appears to be normal in amount.

Iodine medication and X rays both produce greatly increased fibrosis and the former leads to a definite increase of colloid in the gland.

*Symptoms*—Graves disease is rather more chronic than is frequently taught. Dunhill has pointed out how large a percentage of his patients came to him with a history of five to ten years. Untreated it tends to pass through a cycle of changes of exacerbation and improvement and at one time an attempt was made by Plummer to utilise the periodicity as an indication of prognosis and of the most favourable time for operation. The behaviour of patients is too capricious for any such classification. A few of a rapid fulminating type and die within a few weeks. On the other hand, very few patients recover spontaneously.

Symptoms may be

A Pressure

C Ophthalmic

B Toxic { No  
Carr  
A

" General {

**A PRESSURE SYMPTOMS** are unusual because the thyroid rarely enlarges to any size. In some cases there may be dyspnoea (Fig 197).

**B TOXIC SYMPTOMS**—(1) **Nervous** These patients are in a highly nervous excitable state reduced to a fever of apprehension by the approach of a stranger or of a doctor to examine them. In the early stages they find that work previously easy cannot be faced and small difficulties cheerfully surmounted before now become impossible. The slightest strain upsets them and they are subject to waves of cutaneous vasodilatation, in which a red flush spreads from the face to neck and chest. Sweating is often profuse and the moist clammy palm of these patients is typical. Later the degree of nervous instability increases and they suffer from alternate fits of great excitability and depression. In the more severe cases either acute mania or melancholia precedes a fatal issue.

**2 Cardiac** One of the earliest symptoms is a feeling of palpitation with a rapid pulse rate due to toxic myocardial degeneration. As time goes on the heart dilates and auricular fibrillation occurs. Many patients are diagnosed as having valvular disease or paroxysmal tachycardia without any thought being given to an underlying thyrotoxicosis. An important lesson emerges viz in every case of disordered action of the heart which presents no previous history of illness likely to affect the heart and having no clearly defined cause the possibility of thyrotoxicosis must always be considered.

**3 Alimentary** Vomiting and diarrhoea are usually seen only in the later stages or in fulminating cases. Glycosuria is also a late symptom. They should be regarded as indications that treatment is urgently needed if the patient is to be saved.

**C OPHTHALMIC**—Protrusion of the eyes from which the disease takes one of its names is an early and characteristic feature (Fig 199). It is frequently the reason for which a patient seeks advice.

**D GENERAL**—(1) **Loss of weight** is universal and its arrest and subsequent gain is the most important indication of response to treatment. (2) **Women** usually suffer from a disturbance of menstruation, varying from complete amenorrhoea to irregular periods. (3) **The B.M.R.** is always raised and affords a guide to the degree of toxicity. Its importance must not be exaggerated and should be considered only in association with weight and response to medical treatment in assessing prognosis and the need for surgical intervention.

**Signs**—**A THYROID ENLARGEMENT**—The slight or moderate enlargement affects the whole gland but not necessarily equally. It is smooth firm and regular. In the later stages or after iodine medication the gland becomes much harder.

**B MUSCULAR TREMOR** is constantly found. It is demonstrated



FIG. 197  
An unusually large swelling in exophthalmic goitre causing dyspnoea.

by asking patients to hold out their hands with fingers separated. A fine tremor of the tongue can also be elicited in many cases.

*C* **TACHYCARDIA** is present in every patient even in the early stages. When taken in conjunction with loss or gain in weight it forms a most valuable gauge of the degree of toxicity. Owing to its susceptibility to emotional influences so prominent a feature of the disease the pulse rate during sleep is more reliable than at other times. It may rise to 180 beats per minute in severe types, 120 to 140 in cases of moderate severity and 100 in mild forms. During auricular fibrillation much irregularity in the pulse may be expected.

*D* **EXOPHTHALMOS** is by no means constant. It may be absent throughout or occur either early or late, be slight or marked and affords no guide to the severity of the toxæmia; further it may affect one eye only. Its cause is unknown, although there are numerous theories concerning it. There is some evidence that there is an increase in volume of the orbital contents, as Nafziger's operation of orbital decompression affords some relief.

*Exophthalmos* is important for two reasons. First when severe it may threaten the integrity of the eye because of corneal ulceration and panophthalmitis. Secondly it may be permanent if operation upon the thyroid is delayed too long.

*E* **OCULAR SIGNS**—1 Von Graefe's sign is demonstrated by instructing the patient to keep

A very typical appearance in exophthalmic goitre, the long thin neck, the moderate enlargement of the gland and the staring eyes.

FIG. 193

the head still and look up. She is then asked to look down to the floor when the upper lid is seen to lag behind the eyeball and come down in a series of little jerks instead of moving smoothly and simultaneously with the globe.

2 *Noebius sign* is the inability of the eyes to converge on near accommodation.

3 *Stellwag's sign* consists in widening of the palpebral fissure with imperfect closure of the lids.

4 *Dalrymple's sign* is a rather fixed stare due to retraction of the upper lid even when exophthalmos is absent.

5 *Joffroy's sign* is the absence of wrinkling of the forehead when the patient looks up. This is not constant.

*Diagnosis*—Radio-active iodine is taken up much more rapidly in this disease than by normal glands. Its recognition by the Geiger counter therefore will assist in diagnosis (p. 230).

*Treatment* falls into three groups

*A MEDICAL*.—*Rest* in bed is an essential preliminary to other forms of treatment. It leads to a fall in pulse rate and B.M.R. and to an increase in weight. The time thus spent depends entirely upon the progress of each individual.

*Iodine Medication*.—Iodine is administered in the form of Lugol's mixture which is a 5 per cent solution of iodine in a 10 per cent aqueous dilution of potassium iodide. It is given in 5-minim doses three times a day and the dose increased daily up to 10 minims thrice daily. Its effect is rapid and striking: the pulse rate falls, the general condition improves and the B.M.R. drops. Its maximum effect is reached between the tenth and twenty-first day. Its continued use beyond the fourth week leads to an increase in the size of the vesicles which become packed tight with colloid and the gland is much harder as a result. Such misuse may produce a return of symptoms more severe than before. Iodine is therefore IN NO SENSE CURATIVE and there is an ideal time for its use. A second course at a later date is not usually so effective.

Of recent years treatment with thiouracil has been given an extensive trial. The results have shown considerable variation from different observers. In early and mild cases there are grounds for the belief that the thyrotoxicosis may be improved or even completely arrested but in the more advanced stages thiouracil is of doubtful value. Moreover it is not without the danger of producing untoward effects upon the white blood corpuscles.

*B RADIOLOGICAL*.—Improvement follows X ray therapy in many cases but it is not curative except in a few patients and relapses are to be expected. It has definite indications as will be seen later.

*C SUBGICAL*.—Subtotal thyroidectomy in which seven-eighths of the gland is removed is the method of choice.

In preparation the patient is kept in bed on a light diet with plenty of fluids. In moderate cases the operation is fixed for the twelfth day following the beginning of iodine treatment which is continued for ten days after operation. In the severe cases the iodine is withheld until such time as the patient has improved to a point at which it can confidently be expected to achieve its maximum effect and bring the patient within the limits of operative safety. Anaesthesia may be avertin and gas-oxygen-ether, local infiltration of the skin together with cervical plexus block or by simple straightforward inhalation. Technique is directed towards adequate access, gentleness of handling and removal of seven-eighths of the gland, the parts left being the posterior area of the capsule and a thin slice of each lateral lobe. This ensures an adequate residue of thyroid tissue, preserves the parathyroids and prevents injury to either recurrent laryngeal nerve. Great care is taken in accurate suturing of both platysma and skin, the wound being drained for twenty-four hours.

*Application of Alternative Methods*.—Every patient must be judged

upon the individual clinical picture. In few other diseases is the decision as to when to operate and the pre-operative preparation so important. In every case a routine examination will search for focal sepsis or intercurrent disease and appropriate therapy be directed to each. It is advantageous to discuss treatment by dividing patients into three groups.

1 *Mild group* These patients have mild symptoms, a pulse rate not above 100, a B.M.R. not exceeding +25 and no great loss of weight. They should be put to bed and any underlying psychological cause sought for and treated. X ray therapy is of value but iodine must not be given. If marked improvement is not evident within six to eight weeks operation should be advised.

2 *Moderate group* into which the majority fall is the ideal surgical one and no time should be lost in preparing for operation.

3 *Severe group* Patients are too ill for operation and every effort must be made to prepare them for it as quickly as possible. Auricular fibrillation is an indication for rather than against surgery. In these cases Joll advises that 1 drachm of tincture of digitalis should be given daily until compensation is restored, he substitutes strophanthin intramuscularly if digitalis causes vomiting. Other workers prefer quinidine. Some severe cases fail to respond to weeks of medical treatment. They should be dealt with by a series of arterial ligatures, first one and then the other superior thyroid artery being tied under local anaesthesia in bed and rarely one or both inferior vessels may need to be tied also. Full doses of Lugol's iodine will be started as soon as improvement warrants operation.

Results have improved remarkably since 1918, before which time the mortality was high. Dunhill and Joll have shown how few cases need be despaired of but they would be the last to deny how grave is the anxiety associated with the care of severely ill thyrotoxic patients. Thanks to their surgical work and teaching and to the introduction of iodine medication prognosis is now favourable in almost all cases. The result of successful treatment is the return to normal health, the last symptom to disappear frequently being exophthalmos, which may be present for several years or indeed for ever.

### SECONDARY THYROTOXICOSIS

Dunhill and others regard thyrotoxicosis as one disease with a wide range of variations in severity and manifestations. Joll though in general agreement prefers to retain the classification of "primary" and "secondary" thyrotoxicosis.

The name by which the secondary type is known usually in this country is Plummer's toxic adenoma, based upon the observation that such patients frequently had one large adenoma, in fact almost every case is suffering from the multiple adenomatosis of a nodular goitre.

Secondary thyrotoxicosis is best defined as a condition in which thyrotoxic symptoms are engrafted upon a long-standing goitre. It usually follows the nodular type of simple goitre and one variety results from excess medication with iodine.

The clinical picture is in many ways similar to that of the primary

variety. Most of the symptoms and signs are milder in the secondary type but myocardial changes may be much more marked.

Treatment consists in a partial thyroidectomy and in some cases only one lobe needs attention.

## NEW GROWTHS

### ADENOMA

It has been shown that the existence of a true adenoma is denied by many observers who regard it merely as an example of the localised variety of nodular goitre. Such isolated adenomata do occur however in an otherwise normal gland and it seems right to classify them among the new growths.

It occurs at any age after puberty being most common between 25 and 45 years. It forms a localised round, smooth encapsuled swelling. Two pathological types are described foetal and cystic.

The foetal adenoma is solid and more compact and firm than normal thyroid tissue, consisting of tubular acini with no lumen and no colloid. The cystic adenoma is soft and the acini irregular in shape and size some fusing with their neighbours to form minute cysts which by a process of coalescence produce large cysts visible to the eye. Their cut surface shows pale solid areas with cysts containing glairy fluid discoloured by altered blood (Fig. 199). If untreated, adenomata may undergo certain modifications: they may become (1) the site of an intracystic hæmorrhage (2) infected (3) calcified or (4) malignant.

*Clinically* they produce a localised swelling in the neck either in the isthmus or lateral lobes. Those arising in the lower pole may grow down into the superior mediastinum in which case the swelling above the clavicle may be somewhat diffuse. Pressure symptoms are absent in most cases. A single adenoma in the neck displaces the trachea but does not cause dyspnoea. Bilateral growths however may compress the trachea between them and eventually cause difficulty in breathing. When they are situated in the superior mediastinum there is no room for tracheal displacement and dyspnoea is an early symptom. Sudden hæmorrhage into a cyst will usually produce urgent and alarming shortness of breath. Rarely a calcified adenoma may press on a recurrent laryngeal nerve and cause hoarseness of the voice. In the majority of patients the adenoma attracts attention only by the disfigurement of the neck.

*Treatment* is removal. Small adenomata can be enucleated, whilst others are more satisfactorily dealt with by resection-enucleation in which a small area of gland tissue is removed with the tumour.



FIG. 199

An adenoma of the upper pole of the thyroid gland.



So-called toxic adenoma is referred to under secondary thyrotoxicosis

### CARCINOMA

This may arise spontaneously in a normal thyroid gland in pre-existing parenchymatous and colloid goitres or in an adenoma. It is either the polygonal-celled carcinoma simplex type or an adenocarcinoma with acini containing pseudo-colloid. These growths are among the rarer types of carcinoma are more common in men and occur late in life. They spread throughout the gland tissue infiltrate the capsule and become fixed to surrounding structures of which the recurrent laryngeal nerves are early affected. In metastasising which they do extensively and quickly a marked predilection is shown for bone in which pulsating tumours are produced. There is a particular type of thyroid growth the thyro adenoma malignum in which the primary nodule cannot be detected and yet widespread bony metastases occur in which the tissue appears microscopically to be and can function as normal thyroid. A specialised but very rare type of carcinoma occurs in young people, usually males, during adolescence. It does not appear to be highly malignant but repeated local recurrence is usual unless the whole gland is removed.

If the carcinoma starts in a pre-existing goitre there is a sudden increase in its size. On the other hand there may be enlargement of a previously normal gland. The swelling is very hard irregular and nodular and rigidly fixed to surrounding structures. Hoarseness comes on when the recurrent nerves are affected and stridor and dyspnoea result from tracheal compression. Later the growth ulcerates through the trachea and a profuse blood-stained sputum appears. As the growth spreads along the trachea respiratory obstruction becomes most distressing and is marked by violent attacks of coughing. Pain is a variable symptom. Death occurs from suffocation broncho-pneumonia or secondary hæmorrhage.

Both primary growth and the metastases can be detected by the Geiger counter after the ingestion of radio-active iodine.

*Treatment* by radical thyroidectomy is rarely possible owing to the extent of the growth when first seen. Threatened suffocation may demand a tracheotomy but this inevitably means the beginning of the end from broncho-pneumonia. Many conflicting opinions are heard concerning radiotherapy. X rays appear to be useless, but some improvement can be expected from the implantation of radium or radon seeds and by the administration of radio-active iodine. The last of which so much was expected, is proving disappointing.

### OPERATIONS UPON THE THYROID GLAND

**Partial Thyroidectomy**—The patient is placed upon the operating table with a small rubber pillow beneath the shoulders so that the neck is fully extended. Many surgeons follow Dunhill's technique in infiltrating with 1/100 000 adrenalin the skin and subcutaneous tissues within an area bounded by the clavicles below the thyroid cartilage above and well back beyond the anterior border of sternomastoid muscles on either side. This not only

reduces hæmorrhage but greatly facilitates raising of the skin flaps and saves time

A slightly curved incision is made in a skin crease two finger breadths above the clavicles. The line of this incision should be cross-marked with gentian violet to assure accurate apposition later. The cut is deepened through the platysma and the upper skin flap reflected as far as the upper margin of the thyroid cartilage. The lower flap is raised sufficiently to display the suprasternal notch and upper border of each clavicle.

The superficial layer of the deep cervical fascia is incised in the midline from the upper border of the thyroid cartilage to the suprasternal notch. The infrahyoid muscles of each side are separated and the dissection carried down to the thyroid gland. It is an essential step at this point to define the exact line of cleavage into which the right index finger is slipped. By gentle digital dissection these muscles are separated from the gland and a retractor is inserted to hold them firmly aside. It is rarely necessary to divide them. It is immaterial which side is dealt with first. Careful dissection by a Kocher's dissector defines the middle thyroid vein which is underrun with an aneurysm needle tied in two places and divided. The next step is the freeing of the upper pole. The finger is swept gently upwards its tip travelling along the posterior margin of this pole which is thus mobilised. The anteromedial border is now dissected free from the thyroid ala when the vascular pedicle containing the superior thyroid artery and vein is readily defined. These vessels are firmly ligated and divided. Further dissection carries the mobilisation of the upper pole down towards the isthmus.

The surgeon now turns his attention to the lateral lobe and lower pole. His technique must now be planned to leave sufficient thyroid tissue for the body's needs. This is done by leaving undisturbed a thin slice of the posterior aspect of this part of the gland on each side. By so doing three important objects are achieved (1) preservation of thyroid function, (2) protection of the recurrent laryngeal nerve and (3) non interference with the parathyroid glands. A row of artery forceps is placed along the lateral margin at such a level as will leave the required thickness of gland behind. These forceps bite into the gland, which is then divided anterior to them. This process is repeated until the dissection reaches the trachea when the main bulk of one side of the gland will be freely mobilised but still attached to the isthmus. All vessels are now ligated with care being taken to obtain hæmostasis in the cut thyroid surface. Dry gauze swabs are gently packed into the cavity and the retractor removed.

An exactly similar procedure is now carried out on the other side. Eventually the main mass of the gland on each side is free except for its attachment to the isthmus. This is now freed from the trachea and the removal is at an end. The second side is now packed with dry gauze while the first is carefully inspected after removal of the swabs. It should be quite dry. Finally the opposite side is again examined.

The space must be drained for thirty-six hours. Dunhill does so by bringing a wick of rubber tissue out at each end of the incision, while other surgeons make a small stab in the skin of the suprasternal notch and introduce a small split tube. The deep cervical fascia is now sutured and finally the wound is closed. First the platysma is meticulously stitched and the skin approximated with the finest silk-worm-gut.

**Removal of Localised Swellings.**—The approach is identical as for more radical measures. An encapsuled adenoma may be removed by one of two methods either by enucleating it cleanly from its bed or by a resection enucleation, taking a thin slice of thyroid tissue with it.

## CHAPTER XX

### THE EAR

**S**URGICAL ANATOMY —The single auricular cartilage forms the framework of the pinna and of the outer third of the external auditory meatus which is about one third of an inch in length. The osseous portion of the meatus is twice as long and terminates in a ridge which has a groove on its free border for the attachment of the tympanic membrane. In the upper part of the ridge there is a shallow gap the notch of Rivinus the edge of which gives attachment to Shrapnell's membrane. To straighten the meatus for examination or syringing the auricle should be drawn backwards and upwards. In early life the annulus tympanicus is near the surface and there is no osseous meatus until later when the annulus extends outwards. Consequently in small children the tympanic membrane can often be seen by merely drawing the auricle backwards. The skin of the cartilaginous meatus contains hairs and pilosebaceous glands, also ceruminous glands which are modified sweat glands.

The tympanic membrane lies at an angle of 55 degrees with the horizontal plane. Its outermost part is above and behind and its innermost below and in front. The recess so formed between the floor of the meatus and membrane facilitates the retention of debris. The middle layer of the membrane is fibrous but this is absent in that portion which occupies the notch of Rivinus and forms the *membrana flaccida* or Shrapnell's membrane. The long process or *manubrium* of the *malleus* lies in the tympanic membrane and passes upwards and forwards but above its short process the malleus is not so attached.

As the membrane acts as an inspection portal through which pathological changes in the middle ear may be diagnosed, it is necessary to be familiar with the landmarks as seen through a speculum. These are the manubrium, with the cone of light spreading downwards and forwards from its tip at the umbo to the margin the short process of the malleus with the malleolar folds diverging from it and Shrapnell's membrane above these. If the membrane is thin the long process of the incus may be seen through it, posterior to the manubrium (Fig. 200).

The middle ear cleft is normally a continuous airspace extending from the pharyngeal orifice of the Eustachian tube to the hindermost air cell in the mastoid process.

The proximal portion of the middle ear cleft is formed by the Eustachian tube which is about one and a half inches long and runs in an upward, outward and backward direction from the nasopharynx. The lumen of the inner two thirds is slit-like. The cartilage is deficient inferolaterally and replaced by membrane an arrangement which allows the walls normally in contact to be parted by muscle action as in swallowing. The outer third of the Eustachian tube morphologically an anterior prolongation of the tympanic cavity is osseous.

The portion of the middle ear cleft deep to the tympanic membrane is the tympanic cavity. Although the membrane forms the greater part of the outer wall of the cavity there is above this an overhanging portion of

the squamous part of the temporal bone which bridges the notch of Rivinus. This upper part of the cavity lying deep to the bone is the attic or epitympanum and contains the head of the malleus and the body of the incus. The attic to a great extent cut off from the main cavity communicates posteriorly with the mastoid antrum via the *aditus ad antrum*. The horizontal semicircular canal forms a slight prominence on the inner and lower walls of the aditus. The facial nerve in the aqueductus Fallopii on the inner wall of the tympanic cavity above the oval window turns downwards and outwards to the stylomastoid foramen. It is therefore below and in front of the mastoid antrum and is here liable to injury during mastoidectomy. In the infant the mastoid process has not developed, so that the antrum lies higher above rather than behind the tympanic cavity and the facial nerve escapes from the stylomastoid foramen beneath the skin unprotected by the mastoid process where an incautious incision carried down to bone may divide it.

The distal portion of the middle ear cleft consists of the mastoid antrum and any air cells which may extend from this. The external appearance of the mastoid process gives little indication of its internal structure. The depth of the antrum position of the sigmoid sinus or the level of the floor of the middle cranial fossa. The suprasternal triangle formed by the posterior root of the zygoma above the upper and posterior segment of the osseous meatus below and by a vertical line from the most posterior point of the osseous meatus behind is a fairly constant guide to the level of the antrum.

The internal structure of the mastoid process shows considerable variation in the degree to which the air cells are developed. When the air cells are fully developed, as in about 40 per cent of skulls the mastoid is termed pneumatic. In 20 per cent the bone marrow spaces have not been pneumatized and to this type the term diploetic is applied. The remainder are partly pneumatic and diploetic or are composed of ivory hard bone the latter forming the sclerotic type in which the marrow spaces have been replaced by compact bone. In the pneumatic type cells may be found extending into the posterior root of the zygoma into the petrous bone beneath the labyrinth and into other situations such as in the floor of the tympanic cavity in relation to the jugular bulb and around the bony Eustachian tube.

Though hereditary factors exercise some control over the process of pneumatization it is probable that inflammatory changes occurring in early life interfere with it.

The extent to which the sigmoid portion of the lateral sinus cuts into the inner surface of the mastoid process and approaches the posterior wall of the osseous meatus is also very variable and depends upon the degree of pneumatization. It may lie as much as an inch behind the meatus while at other times it lies so close behind that the exposure of the antrum is extremely difficult and this has to be approached by working backwards from the attic. The middle fossa may be low and overhang the outer side of the antrum and this anatomical formation is commonly associated with a forward lying sinus thus limiting the field of operation still further.

The deep cervical fascia is attached to the mastoid process, so that if pus perforates the inner plate of the mastoid process it may track deeply along the posterior belly of the digastric or down the neck (Bezold's mastoiditis).

**Examination of the Ear.—I. Otoscopy.**—The symptoms of which complaint may be made are deafness, tinnitus, pain, vertigo and discharge but before any further investigation of these is made the ear should be inspected and wax pus or debris removed for until this is done any other

examination is futile but the nature of the discharge should be noted. The fluid used for syringing should be comfortably warm lest vertigo be induced.

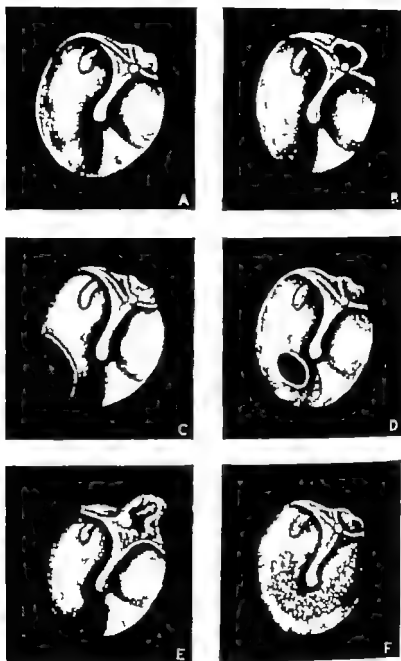

FIG. 200

The various appearances of the tympanic membrane as seen through an aural speculum. A, normal; B and E, attic perforations; C, a marginal and D a central perforation and F calcareous thickening of the membrane.

The meatus is dried with cotton wool held in angular forceps or on a wire carrier and then inspected. Unusual and misleading appearances are frequently due to failure to cleanse the meatus. A warmed speculum of appropriate size is inserted into the meatus which is straightened by drawing

the auricle upwards and backwards. The condition of the meatus the colour of the membrane the presence of the light reflex the inclination of the malleus the prominence of its short process and of the anterior and posterior folds the presence of perforations patches of calcification or of pulsation in any parts are points to be noted. Swelling of the meatus may prevent a satisfactory view from being obtained. A magnified image is obtained by using Siegle's speculum which also enables the air pressure in the meatus to be varied. Thus mobility of the membrane and ossicles may be tested and the position of an otherwise invisible perforation be detected (Fig 200). If in the presence of a perforation compression of air in the Siegle's speculum produces nystagmus a fistula of the external semicircular canal may be present but cannot be diagnosed with absolute certainty.

**II. Testing the Hearing.**—**QUALITATIVE TESTS**—These are used to determine whether diminished hearing is due to (1) causes lying in the auditory canal or middle ear (conductive deafness) or (2) causes in the labyrinth auditory nerve or its central connections (perceptive deafness). The following classical tests depend upon the conduction of sound vibrations through the skull bones to the cochlea (bone conduction) being unimpaired in affections of the middle ear and auditory meatus but reduced or destroyed in affections of the auditory end organ and its connections. They are conveniently carried out with a 256 C.P.S. or 512 C.P.S. tuning fork.

1 *Weber's Test*—If the base of the fork is applied to the middle of the forehead in a case of monaural deafness it is heard better in the deafened ear if the deafness is conductive in type but better in the normal ear if perceptive deafness is present.

2 *Rinne's Test*—If a fork is heard for a longer time or more loudly by air conduction when the prongs are held close to the auditory meatus than by bone conduction when its base is placed on the mastoid process of the same ear the test is positive. This occurs normally and in perceptive deafness though both air and bone conduction are reduced in the latter. Rinne's test is negative in conductive deafness where bone conduction exceeds air conduction.

When testing an ear completely deafened by a perceptive type of deafness a false negative result will be produced owing to the sound being conveyed to the opposite cochlea (normal) by bone conduction. Application of the Weber test will usually detect this seeming anomaly.

3 *Schwabach's Test*—The base of a tuning fork is applied to the mastoid process and if the duration of hearing is shortened (diminished bone conduction) as compared with that of the examiner the deafness is of the perceptive type. If the duration is prolonged then the deafness is of the conductive type.

Absolute bone conduction of the patient and examiner can be compared by performing this test with the auditory meatus closed so as to exclude sounds which might otherwise mask the sound of the fork. No pathological condition produces an increase of bone conduction beyond the absolute degree thus determined although it may appear to be relatively increased with the meatus open.

**QUANTITATIVE TESTS**—1 *Testing with the Voice*—Because the voice is the most important sound to be appreciated in ordinary life it forms a ready standard for testing provided care is taken to maintain it at a constant level in a quiet room. The distance at which the whispered and conversational voice can be heard is used as a rough measurement of auditory acuity.

2 *Indiometry*—The audiometer is a valve oscillator which produces through a headphone pure tones of which the frequency and intensity can



## DISEASES OF THE EXTERNAL EAR

### CONGENITAL MALFORMATIONS

These are seen as abnormalities in the size and shape or even absence of the auricle necessary auricles or atresia of the canal. Sometimes these call for plastic reconstruction but there is often an associated defect in the middle and inner ears. Protheses usually give better cosmetic results than major reconstructions. If infected the not uncommon congenital sinus situated in front of the crus helix requires excision.

### INJURIES AND FOREIGN BODIES

A blow on the auricle can result in an effusion of blood between the cartilage and perichondrium producing a purple swelling *hematoma auris*. This necessitates immediate aspiration and compression with a moulded splint. Untreated the clot organises and a cauliflower ear results. Infection of the hematoma leads to perichondritis with liquefaction of the cartilage and subsequent collapse and shrinkage of the auricle. Perichondritis is extremely painful and may follow operations on the ear. In suturing wounds of the auricle stitches should not be put through the cartilage but should include only the skin.

Compression of the air in the canal as by the blast of an explosion or box on the ear can rupture the tympanic membrane. In the former case the tear is usually linear but it may enlarge to become oval or circular. In many cases of bomb blast the edges of the tear are found to be everted whilst in others almost the whole membrane is avulsed.

Injuries to the external auditory canal may be caused by foreign bodies or attempts at their removal. A foreign body of itself often causes little damage and may be left alone temporarily unless it is touching the tympanic membrane when severe pain will be produced. On the other hand a smooth round object *e.g.* a bead is more likely to slip farther in than to be held firmly if removal with forceps is attempted.

The canal should be examined with a speculum and if a chink is present between the foreign body and the canal wall a hook may be passed through and the foreign body drawn out or better still it can often be washed out if a jet of warm water is directed into the chink from a powerful syringe. When no space allows these manoeuvres the ear must be turned forward and the foreign body extracted through an incision in the posterior wall of the canal.

The irritation of an aural discharge sometimes explains why a child introduces a foreign body. The foreign body may then obstruct drainage and cause severe symptoms.

The tympanic membrane is torn in fractures of the base of the skull involving its attachments. The bleeding or blood clot following rupture of the membrane is an indication that under no circumstances



should the ear be syringed. Treatment is directed solely to the prevention of infection and should be limited to dry toilet and the insufflation of a powder composed of 2000 units of penicillin per gramme of lactose. When no infection occurs the healing is usually good. Rupture of the membrane seems to protect the cochlea to some degree from permanent perceptible deafness. Thus in cases of blast deafness where the membrane shows only petechial hæmorrhages but no rupture the prognosis for the return of hearing may not be good.

### IMPACTION OF CERUMEN

Wax normally dries and falls out of the ear movements of the jaw assist in its expulsion whilst excessive hair hampers it. Wax may collect in the canal to form a plug which gives rise to deafness, tinnitus and even to a reflex cough.

The plug should be removed by syringing with warm water using either a metal or Higginson type syringe the latter fitted with a Eustachian catheter to its nozzle. If the plug is too hard and fixed to be removed thus, a ring probe gently used may loosen it. Alternatively it may be softened by instilling a strong solution of bicarbonate of soda several times for a day or two before another attempt. The introduction of water or a finger into the ear as whilst washing may precipitate sudden deafness by impacting the plug against the membrane.

### EXTERNAL OTITIS

The external ear being a cutaneous structure in the main commonly suffers from the varied skin conditions loosely termed eczema and dermatitis. Thus the troublesome clinical condition of external otitis may be associated with many causes some of which are local whilst others reflect a generalised disturbance.

1 **Circumscribed External Otitis or Furunculosis.**—Furunculosis is common in the external auditory meatus and is due to an infection of a pilosebaceous gland by staphylococci. Boils frequently appear in crops and bilaterally. They may be associated with others elsewhere but more often this is not the case. Rarely it may be the first indication of diabetes. Pain is severe on account of the unyielding texture of the tissues and the ear is tender on manipulation. The swelling of the meatus may cause obstructive deafness. If the boil is situated on the posterior wall, swelling behind the ear will simulate pericostitis of the mastoid process but the groove behind the auricle is obliterated by a furuncle in this position. Diagnosis is occasionally extremely difficult and a radiograph of the mastoid process may prove helpful. A fistula from an infected mastoid opening on the posterior meatal wall simulates a furuncle but involves the bony portion in which a furuncle is never situated. In rare cases the pus from a furuncle may reach the tympanum through the notch of Rivinus and cause otitis media. Hot applications and gentle cleansing may be all that is required but, as the organisms are unusually sensitive to penicillin systemic therapy with this antibiotic offers the most dependable method of treatment.

Incision is rarely required though the intense pain may demand morphia

2 Diffuse External Otitis.—This troublesome condition may be associated with several different causes. Frequently there is an underlying allergic or psychosomatic factor producing an eczema which becomes secondarily infected by staphylococci and other organisms. Sometimes the condition is dependent upon the presence of a seborrhoeic dermatitis of the scalp. Some cases of external otitis are the result of scratching the ear with a dirty finger nail or may be secondary to a discharge from the middle ear. In hot and humid climates otitis externa may assume almost epidemic proportions. When a membrane resembling damp blotting paper covered with black or yellow spots is seen in the meatus associated with itching and discharge otomycosis should be suspected. This is caused by *Aspergillus niger* or *A. flavus*. The spores of these fungi are probably secondary invaders upon a chronic dermatitis of the canal. In its chronic form persistent fissures are seen at the entrance of the meatus and sometimes a residual stenosis of the canal. Geniculate herpes is an acute and painful condition in which there are vesicles in the meatus and concha. It is often associated with a facial nerve paralysis and other neurological disturbances being due to a neurotrophic virus infection.

Treatment.—Successful treatment of external otitis depends upon the recognition and if possible the removal of the underlying cause together with scrupulous and regular cleansing of the ear after irrigation with a dilute solution of liquor picis carb. after which calamine lotion may be applied and allowed to dry. Local application of penicillin is often disappointing and where allergy is a factor reactions to this and to other antibiotics applied locally are not uncommon. The astringent and coagulant action of a solution of aluminium acetate (8 per cent) in the form of drops or better as a moist pack controls many cases. The scalp must be frequently shampooed when it is seborrhoeic. Recently hydrocortisone ointment has proved successful in eczematous cases.

### OSTEOMA OF THE MEATUS

This may take the form of either an exostosis or a diffuse hyperostosis. Exostoses are frequently multiple sessile and symmetrical in both ears. Virchow attributed their origin to some abnormality of development in the annulus tympanicus. Frequent bathing has been suggested but not substantiated as a possible cause. Exostoses may cause obstructive deafness and only then should they be removed. If pedunculated they can be easily removed through the meatus with a mallet and chisel. If sessile great care must be taken to avoid damage to the tympanic membrane. An electric burr used via the endaural approach (p. 417) being the method of choice. When associated with a chronic discharge from the tympanum they are a source of danger as they obstruct drainage. In this case a mastoid operation is indicated to remove them and at the same time to cure the discharge from the middle ear.

## DISEASES OF THE MIDDLE EAR

## ACUTE SUPPURATIVE OTITIS MEDIA

For practical purposes all acute inflammations of the middle ear cleft start at the pharyngeal end of the Eustachian tube. As the infection can spread very rapidly via the lymphatics of its lining it is prudent to regard the cleft as being infected throughout in every case in spite of the clinical phases which suggest localised sites of infection within it.

The clinical phases of acute otitis media are those of Eustachian salpingitis in the first place, then tympanitis and finally mastoiditis.

The inflammatory process may be halted at any stage and may remain non-suppurative.

Often acute otitis media is preceded merely by an ordinary sore throat or nasal catarrh, but a common cause is an attack of influenza. The exanthemas are an important cause. The wide straight Eustachian tube of infants favours its occurrence, while in children the presence of adenoids is a common predisposing factor. It is liable to be a complication of operations on the nose and throat. The hæmolytic streptococcus, staphylococcus and pneumococcus are the organisms usually responsible. Pneumococcus Type III is associated with a characteristically insidious and therefore dangerous type of infection.

*Clinical Picture*—In the early stages hyperæmic swelling of the mucosa of the Eustachian tube leads to its obstruction and causes a sense of fullness in the ear which is accompanied by frequent cracklings. Next the tympanic membrane shows a flush and a network of dilated vessels especially around the periphery and the handle of the malleus. At the same time an increasing deafness and a pulsating tinnitus are present. Soon pain becoming severe and usually worse at night and often radiating over the side of the head occurs as an exudation is poured into the tympanic cavity. This fluid is first serous but quickly becomes purulent causing the tympanic membrane which is now uniformly red to bulge so that all landmarks are obscured. There may be some tenderness over the mastoid process. If the membrane is not incised a yellow spot appears marking the point where rupture will take place. As pus is discharged into the meatus the pain is immediately relieved. All this may occur within a few hours from the onset of the first symptom. Persistence of pain and mastoid tenderness after the onset of otorrhœa or the subsequent return of pain is suspicious of the retention of pus in the mastoid. An increase of the mastoid tenderness and the appearance of œdema over the mastoid and of course the formation of a subperiosteal abscess confirm the presence of mastoiditis. Occasionally the swelling of such an abscess is over the root of the zygoma. At the onset of infection there is usually a rise in temperature most pronounced in children—in whom it may reach 103° to 104° F. The symptoms are usually more intense in the well pneumatised type of mastoid than in the others. The latter may show only an epitympanic inflammation. In influenza there may be hæmorrhagic blebs on the drumhead and adjoining deep meatus.

In scarlet fever and measles the otalgia may be relatively slight but nevertheless accompanied by considerable destruction of the tympanic membrane (otitis media necrotica). In infants in whom the membrane is thick, it may be bulging and whitish grey and not red as in older patients. A relatively quiescent otitis media in infants may be associated with severe gastro-intestinal symptoms and demands urgent drainage.

*Treatment*—As almost all the organisms likely to be met with are sensitive to penicillin its use constitutes the main line of treatment. Sulphonamides, chloramphenicol and other antibiotics which can be given by mouth are sometimes more convenient in the case of children. Systemic disinfection should be started as soon as possible and the blood concentration of the drug maintained at its therapeutic level beyond the subsidence of all clinical symptoms. If the membrane is bulging and painful it should be incised through its most prominent part. This is accomplished by a sharp myringotomy and the vertical incision should be carried down to the inferior margin. Usually short general anaesthesia is required for children but may not be needed in co-operative adults. After incision a gauze wick in the meatus will assist drainage and the ear should be covered with a dressing. The wick should be renewed frequently. Dry mopping or irrigation of the ear with a dilute solution of boric acid or mercury several times a day are alternative methods. In the majority of cases resolution follows with healing of the perforation and restoration of hearing. Politzerisation is sometimes necessary to restore this fully. In a few cases intratympanic adhesions especially around the labyrinthine windows may cause permanent deafness.

If in spite of adequate systemic disinfection the febrile symptoms persist and the discharge continues undiminished and especially if there is mastoid tenderness a mastoidectomy should be performed without waiting for any swelling over the process.

In some cases the symptoms may disappear with antibiotic treatment except for some residual deafness (masked mastoiditis) reappear later perhaps with the revelation of a dangerous intracranial complication. This possibility calls for great acuity in the observation of such cases and it is safer to resort to surgery when in doubt. Criterion of healing is not only a dry ear but a return to normal hearing.

### CHRONIC SUPPURATIVE OTITIS MEDIA

Chronic suppuration of the middle ear may be the sequela of acute otitis media the result either of inadequate treatment or of the presence of some reinfecting focus lying outside the eustachian tube (i.e. infected antrum). Others however appear to arise in the chronic form without any definite history of a previous acute otitis media. Such appear to be frequently associated with a poorly pneumatized type of mastoid and with the presence of a cholesteatoma. In the former the perforation is non marginal and regarded as a safe type whereas in the latter the perforation is marginal often in Shrapnell's membrane or in the posterosuperior quadrant of the pars

tensa and is rightly regarded as a dangerous condition. Deafness and discharge are the only symptoms until complications arise which may explain why many patients neglect to seek advice for years. Apart from its significant positions the perforation may be large or small, circular, oval or kidney shaped. Sometimes granulations bathed in pus may be seen protruding through it. Polyps occasionally large enough to fill and project from the meatus spring from the inner tympanic wall or from an ossicle. Owing to their attachment to carious bone they often recur after removal and their avulsion can be dangerous in that it may open a pathway for infection to the meninges.

A low grade infection of the epitympanum and antrum is thought to result in proliferation of their lining epithelium (cholesteatoma) with the exfoliation of successive layers to form a foul-smelling compact mass permeated with cholesterol crystals and pus. This is a cholesteatoma which is capable of reaching a large size and eroding the bone deeply. The mastoid may be filled with it and infection conveyed direct to the meninges. Sometimes a small collection in the attic causing only a conductive deafness insidiously perforates the tympanic membrane usually at its margin at a later date.

*Treatment*—In cases of non marginal perforation with a mucoid or mucopurulent discharge the ear should be kept clean by syringing, drying and then insufflating boric acid powder with iodine to 2 per cent which will usually render such an ear dry and sometimes allow the perforation to heal.

Granulations not thought to be associated with a cholesteatoma should be destroyed with solid silver nitrate fused on a probe.

The secondary invaders *B. proteus* and *B. pyocyaneus* are apt to cause difficulty and being insensitive to penicillin may require insufflation of a powder containing chloramphenicol or terramycin in lactose to eliminate them.

Marginal perforations accompanied by a foul discharge and cholesteatomata are indications for the radical mastoid operation or some modification of it designed to conserve the hearing as much as possible.

### THE COMPLICATIONS OF SUPPURATIVE OTITIS MEDIA

These are numerous and usually serious. They follow both the acute and chronic forms of middle ear suppuration and more than one complication may be present at the same time.

Infection may spread directly through the mastoid cortex via an osteitis or along the pathway eroded by a cholesteatoma. Other routes include such preformed bony channels as compose the labyrinth and even fracture lines. Retrograde thrombophlebitis is another method by which infection reaches sites, sometimes at a distance from the suppurating middle ear.

### SUBPERIOSTEAL ABSCESS

Pus may escape from the mastoid on the extracranial or intracranial surface of the temporal bone. The commonest collection to be formed is the post-auricular subperiosteal abscess but a zygomatic abscess is

not infrequent. The dangerous intracranial ones are fortunately less common and are in fact extradural. The perisinus abscess in the groove for the sigmoid sinus is an example. Another is that on the floor of the middle fossa following perforation of the tegmen. The latter may reach a large size and cause focal symptoms by compressing the adjacent cerebral cortex.

### LABYRINTHITIS

This is characterised by attacks of vertigo. Nystagmus is present towards the irritated labyrinth. The inflammation may be either serous or purulent. In the former recovery is to be expected if the cause is treated usually a cholesteatoma eroding the horizontal semicircular canal. Purulent labyrinthitis destroys the labyrinth and predisposes to meningitis by spread of infection through the internal auditory canal. Antibiotic therapy has replaced the extensive operations to drain the labyrinth used in the past.

### PETROSITIS

A mastoiditis involving the air cells in the petrous bone and the consequent irritation of the dura mater overlying it are responsible for the radenigo's triad. This is constituted by (1) mastoiditis (2) deep temporal or retro-orbital pain (3) paralysis of the VIIth cranial nerve. The coalescence of the infected cells forms an intrapetrous abscess which may rupture into the subarachnoid space. The abscess in the petrous bone may be visualised by X ray examination and demands drainage.

### SIGMOID SINUS THROMBOSIS

Contact of diseased bone or pus in the sinus groove (perisinus abscess) with the dural wall of the sinus causes phlebitis. This is followed by the deposition of a mural clot which later occludes the sinus. As long as this clot remains uninfected no symptoms occur and if the mastoid infection is overcome it recanalises. If the mastoiditis is uncontrolled the clot will become infected and soften so that septicæmia and pyæmia result. When chronic mastoiditis gives rise to this complication it is usually associated with a cholesteatoma. In acute mastoiditis a retrograde thrombophlebitis of the small venous tributaries in the bone may reach the sigmoid sinus. In these circumstances the wall of the sinus appears normal on exposure although it may contain an infected thrombus.

The thrombus in the sigmoid sometimes extends downwards into and beyond the jugular bulb and backwards towards the torcula herophili. Primary thrombosis of the jugular bulb may occur either from its proximity to the tympanic cavity or from intravenous extension rather than from mastoiditis.

Mastoid disease accompanied by a swinging temperature and especially by rigors is usually indicative of sinus thrombosis. Between the rigors the patient feels surprisingly well. Blood culture is sometimes positive particularly if taken during a rigor. A high

polymorphonuclear leucocytosis is frequent. When the clot is occluding the vessel optic neuritis may sometimes be observed. Pressure of the cerebrospinal fluid rises when the jugular vein of the healthy side is compressed but on compressing that on the affected side no rise is obtained if the clot has blocked the sinus.

The entrance of septic particles into the circulation will cause pyæmia abscesses forming especially in the lungs joints serous cavities and buttocks and the patient is likely to die of septicæmia.

Recognition or even suspicion of the condition calls for a mastoid operation to expose the sinus. This together with systemic disinfection by penicillin may justify observation for a day provided there is no obvious suppuration within the sinus. If the latter condition exists or the rigors continue the clot must be evacuated through an incision in the sinus and bleeding obtained from either end. To achieve this it may be necessary to remove a considerable amount of bone. The bleeding is stopped by packing gauze strips, moistened with an antibiotic solution between the skull and the sinus. If no bleeding is obtained from the lower end or if pyæmia still persists the common facial vein should be ligated and the jugular divided low in the neck, its upper end being brought to the surface to act as a drainage tube. The packing used to obliterate the sinus should be removed gradually day by day.

The extension of an aseptic thrombus into the longitudinal sinus will produce the condition of *otic hydrocephalus*. This is characterised by a high intracranial pressure without localising signs and without signs of suppuration. It responds to daily lumbar puncture in two to six weeks if the focus of infection in the mastoid has been dealt with.

### OTOGENIC MENINGITIS

Inflammation of the dura mater (pachymeningitis) results from that membrane's contact with infected bone or an extradural abscess. At first there may be a non purulent reaction to this in the neighbouring subarachnoid space: this is termed a localised serous leptomeningitis. Later it may become generalised so that the cerebrospinal fluid pressure is raised and a slight excess of cells and protein is present though the fluid remains clear. In more virulent infections organisms pass through the dura mater to multiply in the cerebrospinal fluid with the production of a purulent leptomeningitis. Forms intermediate in severity occur in which the cerebrospinal fluid is opalescent (when the cells are above 150 per mm) but is still free of living organisms. Infection can also reach the cerebrospinal fluid as a result of organisms escaping from the veins and crossing the subarachnoid space or from the large venous sinuses when these have undergone thrombophlebitis. The infected labyrinth also provides a pathway of infection to the subarachnoid space.

Headache vomiting rise of temperature and rapid pulse in the presence of otitis media either acute or chronic should raise the suspicion of meningitis. Confirmatory signs are those of Kernig and Brudzinski. The former is difficulty in extending the leg in the sitting

position because of pain the latter is reflex flexion of the lower limbs which are drawn towards the pelvis in response to passive flexion forward of the head upon the neck. Neck rigidity and head retraction are late signs.

Lumbar puncture should be performed if it is reasonably certain that there is no abscess in the brain in which case withdrawal of even small quantities is highly dangerous causing either sudden death or rupture of the abscess. Glucose may be absent or diminished protein is enormously increased but the most important points in both diagnosis and prognosis concern the cell count and the chloride content. A cell count above 5 per c mm is indicative of a commencing leptomeningitis. In septic leptomeningitis polymorphonuclear cells predominate an excess of lymphocytes suggests a chronic protective reaction as in brain abscess or tuberculous meningitis. The concentration of chlorides in the cerebrospinal fluid is normally above that in the blood (720 mg per 100 ml) but in meningitis the barrier breaks down and the concentrations tend to approximate. A fall of chlorides in the fluid to 680 mg per 100 ml that is 0.68 per cent is a bad prognostic sign. Bacteriological examinations should be made both of the aural discharge and the cerebrospinal fluid.

Treatment consists in the systemic administration of the sulphamides and penicillin concurrently the former passes into the cerebrospinal fluid while the latter establishes control of the primary focus in the mastoid. Mastoidectomy may even be avoided in some cases of acute mastoiditis. In order to short-circuit the blood brain barrier of the choroid plexus to penicillin 10 ml of a solution of this antibiotic in the strength of 1000 units per ml are injected daily into the spinal theca. In addition it may be necessary to introduce this solution into the lateral ventricles through a burr hole in the skull. However the newer antibiotics when selected according to their bacteriological power upon the organisms found in the cerebrospinal fluid and their ability to pass through the choroid plexus have simplified treatment.

#### OTOGENIC INTRACRANIAL ABSCESS

Most intracranial abscesses arise as a complication of chronic suppurative otitis media associated with cholesteatoma. The usual situations are the temporal lobe and cerebellum in the proportion of 2 to 1. Abscesses of otitic origin in other parts of the brain such as the occipital lobe are rare.

If infection spreads slowly through the tegmen of the middle ear or antrum the meningeal spaces are sealed off the cerebral tissue becomes inflamed and finally an abscess is formed. In this case it may have a stalk connecting it with the primary focus in the ear. Such a track is not always present however and the abscess is separated from the tegmen by a layer of macroscopically intact brain tissue. In this type suppuration results from breaking down of infected clot in a thrombosed vein. Such a chronic abscess develops a thick protective wall and may become so encysted that it can be easily enucleated. The early stage of a brain abscess is an encephalitis but sometimes



this may not proceed to pus formation and may resolve. On the other hand it may be so severe as to be fatal before producing an abscess or meningitis. The patient is febrile and has signs suggestive of an abscess but the cerebrospinal fluid is clear. If this condition of otogenic encephalitis is not recognised and the dura is incised the swollen brain bulges through the opening but no abscess is discovered.

An abscess in the temporal lobe may rupture into the lateral ventricle but this accident is sometimes prevented by the obliteration of the descending horn by pressure of the abscess. Lumbar puncture, however, may cause such a rupture. A cerebellar abscess is likely to compress the brain stem and so cause distension of the ventricles, thus producing an internal hydrocephalus above the tentorium and increasing still further the symptoms of compression. Pressure below the tentorium causes herniation of the brain stem into the foramen magnum. This makes lumbar puncture in cerebellar abscess very dangerous owing to the risk of respiratory failure from sudden alteration in pressure.

**Cerebral Abscess.**—General symptoms are headache vomiting and slow cerebration. Usually the temperature is subnormal and the pulse slow because the effects of compression outweigh those of septic absorption but this is not necessarily the case and both temperature and pulse may be raised in the early stages. Optic neuritis is frequent, especially in subtentorial lesions but it has no localising value. Lumbar puncture should be avoided for the reasons stated but if a small quantity of cerebrospinal fluid is examined it will be found to have a normal chloride and glucose content with a low or slightly raised cell count due to a localised meningitis. If the abscess is leaking into the ventricle or meningeal space the fluid will be turbid.

There may be no localising symptoms but in temporal lobe abscess pressure upwards upon the pyramidal tract may cause a contralateral weakness of the facial muscles. Pressure exerted more directly inwards may cause a contralateral hemiplegia in which the lower limb is most affected the fibres to the leg being most exposed to pressure (Fig. 201). A fixed dilated pupil on the same side from pressure upon the oculomotor nerve is also a common sign in this condition. In right-handed persons abscess in the left temporal lobe might produce aphasia, but this is not common. It should be tested by asking the patient to name a number of common objects such as pen pencil or watch and it may be necessary to use several things as otherwise a mild degree of aphasia might escape detection.

**Cerebellar Abscess.**—In this area there may be no localising signs the reasons for this are explained in Fig. 202. If present signs are due to a homolateral loss of postural tone shown by ataxy of the arm and leg on the same side as the lesion. There is often nystagmus, but this may be of labyrinthine origin. In this latter the quick movement is to the opposite side and is transient whereas in a cerebellar abscess there is a coarser nystagmus to the same side and it is maintained, but a cerebellar and labyrinthine lesion may coexist. In cerebellar abscesses the patient may lie on one side in flexion with the eyes deviating towards the sound side or the head may be tilted with the chin

pointing to the sound side and the occiput turned towards the side of the lesion

*Treatment*—There should be no hurry to operate as long as an

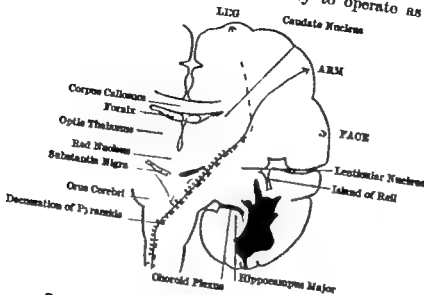

FIG 201

Cerebral abscess (in black) showing directions of spread and structures likely to be compressed.

abscess is only suspected since non suppurative encephalitis may subside but immediately the presence of an abscess has been established it must be aspirated without delay the patient being in danger of sudden death from respiratory failure. In cases associated with chronic otitis media the first step is a radical operation with removal of the tegmen tympani and antrum to expose freely the middle fossa the bone internal to the sigmoid sinus being also removed to give access to the posterior fossa (Trautman's triangle). In this way a track through the dura mater leading to the temporal lobe or cerebellum will often be found and through this the abscess may be tapped with a wide bore aspirating needle.

If the abscess cannot be reached in this way it must be approached through a separate incision and a burr hole through the skull. Abscesses associated with acute mastoiditis frequently have no visible stalk to follow being due to a septic venous thrombosis and are therefore best drained through burr holes away from the mastoid as a result the mastoiditis may resolve with antibiotics and without operation.

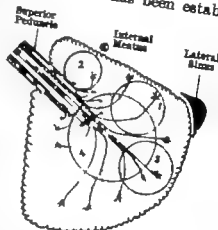

FIG 202

Sites of cerebellar abscess.

Those in circles 1 and 3 will give no localising signs those within 2 press upon the peduncle; and those within 4 involve the dentate nucleus, thereby producing symptoms.

Repeated aspiration of the abscess and instillation of a suitable antibiotic into the cavity is the method of choice. The addition of an opaque medium to the instillation gives radiographic evidence of the shrinkage of the abscess cavity.

### PARALYSIS OF THE FACIAL NERVE

A complete or partial paralysis of the facial nerve is seen as a toxic or inflammatory effect from an acute infection in the tympanic cavity or as the result of an erosion of the nerve's bony canal by a cholesteatoma. In acute otitis media operation is not indicated by the paralysis *per se* but when the latter is due to a cholesteatoma, mastoidectomy is required.

When accidental severance or crushing of the nerve occurs during mastoidectomy the nerve must be laid bare immediately and the divided ends approximated. In late cases the neuroma at the central end must be excised, the distal end freshened and a nerve graft used to bridge the gap. When the divided ends cannot be identified in the mastoid a facio hypoglossal anastomosis in the neck is indicated. The facial musculature must respond to the galvanic test if these operations are to be of any use.

### NON-SUPPURATIVE OTITIS MEDIA

Usually this condition results from an infection of the middle ear which has not progressed to suppuration though sometimes it is a sequela of suppuration. Hypertrophic changes in the lining of the Eustachian tube result in its obstruction, with or without an effusion. Conductive deafness is the main symptom. In long-standing cases hypertrophy gives way to atrophy and adhesive processes.

*Treatment*—The tubal obstruction is treated by an appropriate method of inflation as previously described (p. 402). If present, the serous fluid often shows as a horizontal line across the tympanic membrane or as bubbles and should be evacuated by myringotomy which may need to be repeated. Any predisposing cause such as infected tonsils and adenoids or sinusitis must be treated. In some cases there is no obvious preceding infection and the fluid is sterile. This condition is termed secretory otitis media. A somewhat similar condition barotraumatic otitis media is produced during a change from low to high atmospheric pressures, as in a descent in non-pressurised aircraft. When the intratympanic pressure is reduced below that of the surrounding atmosphere beyond a critical degree the Eustachian tube becomes locked. In addition to the deafness and effusion, severe pain and inflammation of the tympanic membrane result. The treatment is that of the effusion, together with prophylaxis against secondary septic infection. The latter is important as a head cold is a frequent predisposing cause.

In cases of non-suppurative otitis media where a chronic adhesive process has occurred inflation of the Eustachian tube is of no value.

### TUBERCULOSIS OF THE EAR

With few exceptions this uncommon disease is secondary to tuberculosis of the lungs where it results from infected excretions entering the Eustachian tube. The progress of the disease is insidious and painless at first resembling a mild non-suppurative otitis media. Later the edematous tympanic membrane perforates often at multiple sites with the production of a thin otorrhoea in which tubercle bacilli may be detected. The tuberculous infection may advance into the surrounding bone so as to cause facial palsy necrosis and sequestration in the mastoid. Treatment consists in the administration of streptomycin systemically and locally and if necessary an operation on the mastoid to remove sequestered bone.

### SYPHILIS OF THE EAR

The commonest aural manifestation in the acquired disease is a meningoneurolabyrinthitis in the secondary stage. One ear only may be affected the onset of the deafness tinnitus and vertigo is often sudden and severe. It may also occur in the tertiary stage and is then sometimes accompanied by a gummatous change in the surrounding bone which obliterates the labyrinthine spaces and invades the middle ear such is termed an otolabyrinthitis and leads to a painless foul otorrhoea which soon becomes secondarily infected. The whole mastoid may be involved and present varying degrees of sequestration.

Otolabyrinthitis also occurs in the late form of congenital syphilis. In the early congenital cases the lesion is a meningoneurolabyrinthitis. Congenital cases are always bilateral and deaf mutism results from the early form but aural manifestations are to be seen in less than 10 per cent of all congenital syphilitics.

*Treatment*—Treatment of the otorrhoea including operations on the mastoid will make no progress until the underlying syphilis is recognised and efficiently treated even then there is no hope of relieving the deafness.

### MALIGNANT DISEASE OF THE EAR

Rodent ulcers and squamous-cell carcinomata are found on the pinna while the latter also occur in the deep meatus with involvement of the tympanic cavity and it is often difficult to say whether these have originated in the middle ear or the meatus. There is often a long history of pre-existing chronic suppuration in the middle ear but this is not necessarily so. If in addition to deafness and discharge pain and bleeding supervene or if there is rapid recurrence after removal of polyp or granulations suspicion of malignant disease should be aroused and a biopsy performed. As these tumours tend to extend forward into the parotid region around the temporo-mandibular joint swelling and pain on chewing are characteristic though late symptoms. Invasion of the meatus may lead to a mistaken diagnosis of eczema or furunculosis. The disease spreads mainly through the temporal bone

and in the parotid region and penetrates the dura only late in its course but the facial nerve is certain to be paralysed sooner or later. Irradiation or surgery alone gives disappointing results when the middle ear is involved and the best treatment is wide excision of the auricle, external meatus and mastoid area of the temporal bone combined with planned pre-operative and post-operative irradiation.

Most of the cases previously described as haemangio-endotheliomata are probably tumours derived from the glomus body connected with the autonomic system and situated on the dome of the jugular bulb. The glomus jugulare tumour is locally malignant growing slowly to invade the tympanic cavity through its floor and presenting as a polypus which bleeds profusely if touched. In late cases the base of the skull may be eroded and extensive nerve palsies are found. Irradiation is preferred to surgery which is made difficult by the extreme vascularity of the tumour.

### OTOSCLEROSIS

A not uncommon cause of conductive deafness is otosclerosis. In this there are no gross changes in the tympanic membrane and there is no improvement in hearing after inflation of the Eustachian tube which is found to be patent. Otosclerosis occurs usually in young adults. The underlying pathological process is an absorption of bone in the capsule of the labyrinth followed by the deposition of new spongy bone which in its turn becomes compact. Discrete deposits may be found in various parts of the labyrinthine capsule but the region of the oval window is the commonest situation. As a result of this the foot piece of the stapes becomes fixed by ankylosis in the oval window to produce deafness. Tinnitus is often associated. The pathogenesis is unknown but the disease is aggravated by pregnancy, parturition and lactation and as there is a hereditary element in its incidence the question of marriage in sufferers from this disease requires serious consideration. Providing the cochlea has not been involved useful and lasting hearing may be obtained in about 65 per cent. of the patients by the operation of fenestration (see p. 418) which consists in making an opening into the perilymphatic space of the horizontal semicircular canal which is then sealed by a mobile flap derived from the posterior wall and roof of the auditory canal and hinged on the tympanic membrane. The formation of a new fenestra when the foot piece of the stapes is immobile makes possible the transmission of a pressure (sound) wave in the cochlear fluids. The operation is an alternative to a hearing aid and must be assessed as such when advice is given.

### MENIERE'S DISEASE

The classical symptoms of this disease are attacks of vertigo associated with deafness of the perceptive type and tinnitus the deafness usually being unremitting. The underlying pathology is distension of the endolymphatic system of the inner ear (endolymphatic hydrops). Cases show great variation in severity some being controlled

by medical treatment consisting of a salt-free diet a restricted fluid intake and sedatives. Severe unilateral cases require destruction of the labyrinth to stop the vertigo either by injection of alcohol trans-tympanically into the oval window or by opening the external semicircular canal as in the fenestration operation and then extracting all the contained membranous canal.

### THE SURGERY OF THE TEMPORAL BONE

With the exception of operations upon the osseous external auditory meatus the mastoid antrum is the first objective and various operative procedures then extend from this point. The approach to the antrum may be either through a postaural or endaural incision.

*The Postaural Incision*—This is a curved incision parallel to and just behind the postauricular sulcus. After elevation of the soft parts the antrum is entered through the suprameatal triangle. This incision is preferred for operations in cases where the bone is highly pneumatized as shown by radiography because it gives easy access backwards. It is therefore usually the choice in acute mastoiditis lateral sinus thrombosis and brain abscess.

*The Endaural Incision*—Many minor variations of this exist but typically it starts just in front of the crus helix and extends inwards along the roof of the external auditory meatus where the auricular cartilage is deficient and then turns down in the posterior wall of the meatus just at the junction of its cartilaginous and osseous portions. The antrum is approached through the posterosuperior wall of the bony meatus just external to the attachment of the tympanic membrane.

### THE MASTOID OPERATIONS

1 *The Simple or Schwartz Operation for Acute Mastoiditis*—The antrum and all the mastoid cells possible are opened up the opening of the aditus into the antrum should be visible but the tympanic cavity is left undisturbed. At the end of the operation there is left between the antrum and the attic a "bridge" of bone forming the outer wall of the aditus. Systemic disinfection permits the stitching up of the postauricular incision except for a small drain in the lower end, whilst the lips of the endaural incision may be allowed to fall together.

2 *The Radical Operation for Chronic Suppuration of the Middle Ear*—This aims to throw the tympanic cavity including attic aditus and antrum with any mastoid cells present into a single cavity. With acellular bones and in the absence of intracranial complications an endaural incision is ordinarily used. The Schwartz operation is extended by cutting away the outer attic wall and the bridge whilst the posterior meatal wall is lowered. The horizontal semicircular canal is then exposed as a dense white bony prominence. Malleus and incus, if present are removed with remnants of the tympanic membrane. The cavity is scrupulously cleaned of all diseased mucous membrane using magnifying spectacles. Irrigation and suction during the toilet. A portion of the conchal cartilage is often removed so as to make a large opening into the cavity whilst flaps cut from the skin of the posterior wall and roof of the auditory canal are used to help line the operative bony cavity. Sometimes a Thiersch graft from the thigh is used to line the remainder of the cavity not covered by the flaps. The cavity and the canal are packed lightly and the posterior incision, if used sutured.

An antibiotic powder is insufflated on the packing as it is placed in position. With systemic disinfection it is usually not necessary to replace the packing before a week.

3 *Modified Radical Operations*—These are designed to conserve hearing when possible and are chiefly applied to cases of cholesteatoma limited to the attic and antrum. The operation is usually performed endaurally with the incision modified to allow the formation of a skin flap from the postero-superior portion of the external auditory canal hinged on a partially mobilised tympanic membrane. The bone covering the antrum and outer attic wall is removed and the posterior meatal wall lowered. The incus is extracted, the cholesteatoma cleared and the head of the malleus amputated after which the tympanomeatal flap is placed against the inner wall of the attic and antrum so that the attic-antral cavity is marsupialised into the meatus (attico-antrostomy). This operation may be further reduced if after removing most of the outer attic wall and lowering the posterior meatal wall it is decided to leave the ossicles *in situ* together with a rim of bone which supports the tympanic membrane. When the flap is replaced it then covers the exposed ossicles.

4 *The Penetration Operation for Otosclerosis*—An endaural incision with the formation of a tympanomeatal flap is used and the operation proceeds as in attico-antrostomy. The malleus head and incus are removed to facilitate access to the bony prominence of the horizontal semicircular canal. Under the operating microscope and continuous irrigation the prominence is thinned down with a diamond headed burr until a transparent shell the cupola remains covering the endolymphatic canal. The cupola is removed with a special knife. The tympanomeatal flap is used to cover this new formed window into the bony semicircular canal.

5 *Labyrinthectomy for Ménière's Disease*—This follows the same procedure as in the fenestration operation except that as much as possible of the membranous canal is deliberately extracted.

6 *Repair of the Facial Nerve*—After a simple mastoidectomy has been performed the nerve is most easily identified outside the skull as it leaves the stylomastoid foramen from which point the canal may be unroofed upwards to where it turns forwards just below the aditus.

J. F. SIMMONS

## CHAPTER XXI

### AFFECTIONS OF THE NOSE AND ACCESSORY SINUSES

**SURGICAL ANATOMY**—The nasal cavity situated between the base of the skull and the roof of the mouth is divided by a median septum into two more or less symmetrical halves called the nasal fossae. These communicate with the pharynx by the posterior nares or choanae. The nasal fossae are further subdivided into meatuses (Figs. 203 and 204) into which open the various ostia of the accessory sinuses. The nasal fossae are roughly triangular in shape the apex of the triangle being the narrow roof formed by the cribriform plate of the ethmoid while the floor is made up of the palatal processes of the maxillae and the horizontal processes of the palate bones. The septum is made up of the quadrilateral cartilage in front, which articulates with the perpendicular plate of the ethmoid and the vomer behind. The posterior edge of the vomer divides the choanae.

The lateral wall of each nasal fossa is a complicated structure. There are three overhanging scroll like laminae of bone called turbinates or conchae running anteroposteriorly one above the other which divide the outer wall into a corresponding number of grooves or meatuses. The turbinates do not quite reach the front of the lateral wall, so that there is a smooth area in front of them, the upper part of which is called the agger nasi.

The inferior turbinate or maxillo-turbinate is an independent bone covered by a thick mucosa with ciliated epithelium and large venous spaces in the submucous tissue. It overhangs the inferior meatus into the anterior end of which the lachrymal duct opens.

The middle turbinate is a folded-over portion of the ethmoid and covers the middle meatus. The mucosa is rather tightly bound down to the underlying bone which is sometimes expanded by the presence of an ethmoidal cell in its anterior end.

The middle meatus is a most important and complex region and into it open the ostia of the anterior group of sinuses.

The fronto-nasal duct from the frontal sinus opens into the upper part of a semilunar groove the prominent lips of which are formed by the bulging of underlying ethmoidal cells. High up on the posterior lip of the semilunar groove is a rounded projection called the bulla ethmoidalis, on the surface of which some of the ethmoidal cells open. Below this is a sharp crescentic lamella called the uncinat process. At the posterior edge of the semilunar groove is the opening of the maxillary antrum. This sometimes has an accessory opening still farther back.

The superior turbinate also a projection from the lateral mass of the ethmoid is much smaller than the middle or inferior turbinates. Behind and above its posterior end is a space called the spheno-ethmoidal recess into which open the posterior ethmoidal cells and the sphenoidal sinuses. The recess lies in the angle between the ethmoid and the anterior surface of the body of the sphenoid. It is rather narrow since the most posterior



ethmoidal cell is as it were plastered on to the outer part of the anterior face of the sphenoidal sinus.

The nasal mucous membrane is usually divided into two portions, the *pars respiratoria* and the *pars olfactoria* according to the different function which each fulfils. The olfactory portion which lines the upper third of the outer wall of the nose and nasal septum, has a thick greyish yellow felted

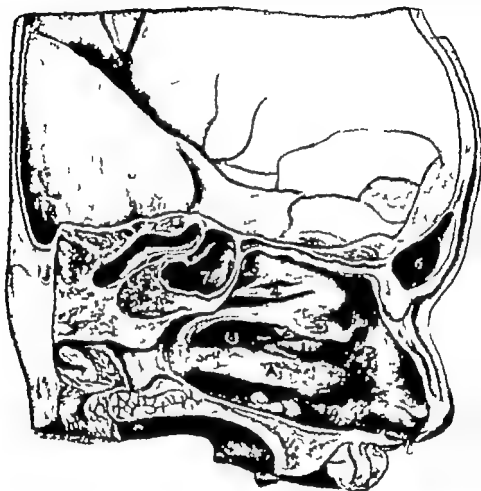

FIG. 403

A drawing showing the outer wall of the left nasal fossa.

A, the inferior turbinate; 1 the uncinate process; B, the bulla ethmoidalis, with the opening of the antrum immediately below and behind (a rod protrudes from it); 2, the middle turbinate; 4 the superior turbinate; 5, the spheno-ethmoidal recess; 6, the frontal sinus; 7 the sphenoidal sinus; 8, the middle meatus.

appearance and contains bipolar perceptive olfactory cells, the peripheral processes of which pass to the surface of the neuro-epithelium and end in olfactory hairs. The central processes become grouped into about twenty bundles called the olfactory nerves, and these pass through the cribriform plate, pierce the meninges and so enter the olfactory bulb of the brain.

The respiratory portion which lines the lower two-thirds of the nasal cavity and is continued through the ostia into the paranasal sinuses, is

covered by a columnar ciliated epithelium. The mucosa varies in thickness in different parts, and has a rich blood supply in the submucous tissue which shows in certain places definite cavernous plexuses. These are most marked over the inferior turbinate.

The blood supply of the nose is mainly derived from the sphenopalatine artery (a branch of the internal maxillary) and the anterior and posterior ethmoidal arteries from the ophthalmic. The descending palatine and the pterygopalatine arteries (branches of the internal maxillary) also contribute a little.

The venous system drains backwards into the sphenopalatine vein forwards into the anterior facial vein and upwards into the ethmoidal

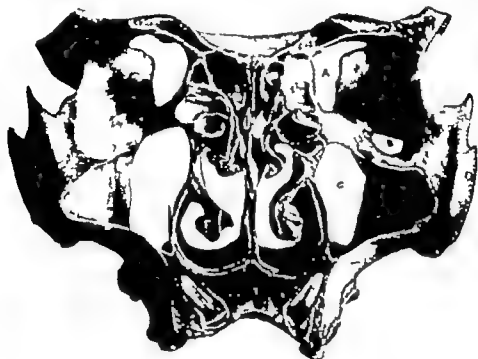

FIG. 204

A section through the bones of the face looking backwards. The orbits, antra and nasal fossae are shown.

D, E and F are the superior, middle and inferior turbinates respectively.

veins. These latter communicate with the ophthalmic vein, the veins of the dura and the sagittal sinus.

The nerve supply is chiefly derived from the ophthalmic and maxillary divisions of the trigeminal. The back part of the cavity is supplied by the posterior superior and posterior inferior nasal nerves, the nasopalatine nerve and the anterior palatine nerves which come from the sphenopalatine nerve and ganglion. The anterior part of the cavity is supplied by the anterior ethmoidal nerve from the ophthalmic division.

The lymphatics from the anterior part of the nasal cavity drain into the facial and submaxillary group of lymph nodes. There is a free anastomosis between the intranasal anterior lymphatics and those of the skin over the external nose. The lymphatics from the posterior part of the cavity drain backwards to the lateral wall of the nasopharynx and then to the deep

cervical glands. Some lymphatics drain into the nodes of the retro-pharyngeal space, and these appear also to be the destination of the main lymphatics from the paranasal sinuses.

## THE NOSE

### NASAL OBSTRUCTION

This is such an important factor in the predisposition to and the production of inflammatory conditions of the nose and accessory sinuses that it may be well to consider the chief causes of nasal obstruction that are met with before discussing the inflammatory conditions themselves.

Cavities lined with mucous membrane are predisposed to inflammation when their drainage and ventilation is obstructed. When any obstruction which may have been present is removed the inflammation in a large number of cases undergoes resolution. Obstructions may occur either on the medial wall or on the lateral wall of the nasal cavity and may be anterior or posterior. They may also be behind the nasal cavity itself in the nasopharynx. The situation of the obstruction is of considerable clinical significance.

Obstruction in the inferior meatus is mainly due to horizontal crests or spurs low down on the septum. These may diminish the air way through the inferior meatus and by causing turgescence lead to hypertrophy of the inferior turbinate, which then adds further to the obstruction. It is usually the anterior septal obstruction which, by creating a partial vacuum behind it leads to turgescence of the turbinate. Apart from septal obstructions hypertrophy of the inferior turbinate from other causes such as sinus suppuration or adenoids may give rise to an almost complete blockage of the inferior meatus. The drainage from the accessory sinuses is not interfered with by this type of obstruction.

Obstruction in the middle meatus is a more serious affair. High deflections of the septum, for instance may press on the middle turbinate and so lead to retention of secretions in and diminish the ventilation of the anterior group of sinuses.

In addition to high deflection of the septum there are several conditions involving the outer wall which may cause obstruction in the middle meatus. Amongst these anatomical abnormalities may be mentioned accessory cells in the middle turbinate overgrowth of the middle turbinate an accessory cell in the uncinate process, or an enlarged bulla ethmoidalis (Fig 205). Pathological conditions such as nasal polypi and other manifestations of ethmoidal disease are potent sources of nasal obstruction. When the olfactory sulcus is obstructed by septal deviation (or anomalies of the outer nasal wall) the drainage of secretions from and the ventilation of the posterior ethmoidal cells and sphenoidal sinus are impaired as these drain into that part of the superior meatus called the spheno-ethmoidal recess. The hyperplastic changes in the mucosa which may be brought about predispose these sinuses to infection and inflammation. The importance

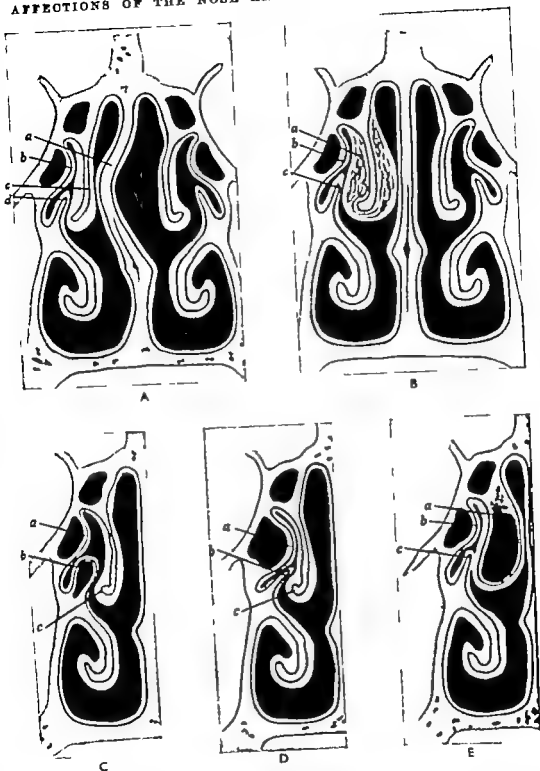

FIG. 203

Various types of nasal obstruction.

A, (a) high deviation of the septum; (b) bulla ethmoidalis; (c) middle turbinate; (d) uncinate process. B, (a) overgrowth of the middle turbinate; (b) bulla ethmoidalis; (c) uncinate process. C, accessory cell in the uncinate process; and D enlarged bulla ethmoidalis (a) the bulla; (b) uncinate process; (c) middle turbinate. E, (a) large accessory cell in middle turbinate (b) the bulla; (c) uncinate process.

of obstructive lesions in the nose as a factor in the production of disease should not be underestimated as not only may they cause severe local troubles such as sinusitis but by interfering with the ventilation of the Eustachian tube *predispose to middle-ear infections*, whilst general development of the chest may be seriously affected as well as other more remote manifestations

### DEVIATIONS OF THE SEPTUM

Malformations and deviations of the septum may be developmental or traumatic in origin. When traumatic the deflection is usually confined to the cartilaginous part but when developmental all the parts of the septum may be involved. The type and situation of the deviation is not of so much significance as the degree of obstruction which is caused and this is not always easy to estimate by rhinoscopy. A simple C-shaped convexity may show a concavity on the opposite side, but there may also be a compensatory convexity farther back. *Crests spurs and high deviations in the region of the perpendicular plate of the ethmoid cannot always be accurately defined*, and it is very common to find at an operation a spur far back on the vomer which is touching the outer wall. Very few people have a perfectly straight septum and it is only in cases in which the obstruction is severe enough to give rise to symptoms that treatment is called for. The chief indications are interference with the function of the inferior turbinates and the prevention of ventilation of and drainage from the accessory sinuses.

*Treatment*—Every degree of septal deflection however limited, or however complicated, can be dealt with by the operation of sub-mucous resection. This may be carried out under either local or general anaesthesia. The anterior end of the septal cartilage is dislocated into one nostril and an incision is made over this through which the mucosa and mucoperichondrium are raised from the cartilage. This is the most difficult step of the operation and subsequent success depends on its proper performance. Great patience is often required, and the surgeon should not be content or anxious to proceed until he is satisfied that the elevator can be gradually pushed back along the cartilaginous and bony septum following its twists and turns and raising the mucoperiosteum from it. This will not be a matter of great difficulty if the elevator is in the right plane and if the side and not the tip of the instrument is used to aid the stripping process. The elevation should be carried upwards towards the cribriform plate and down to the floor of the nose whilst it should go backwards almost to the posterior part of the vomer. The mucoperichondrial elevation of the other side should then be started by working round the exposed anterior edge of the septal cartilage and great care should be taken not to make any perforation in the mucosa of the opposite side. When the elevation has been satisfactorily accomplished for both sides of the septum, a long bladed speculum is inserted astride the cartilage and the mucoperichondrial flaps are thus held away from it. All the deflected portions of the septum cartilaginous and bony can be

removed with a Ballenger's swivel knife and appropriate punch forceps. When this has been achieved the mucoperichondrial flaps will come together and hang straight in the middle line giving a free and equal air way on either side. It is advisable to use a light pack in each nostril to keep the flaps in position and to prevent a hæmatoma from forming between the flaps. The packing may consist of a rubber finger-stall filled with gauze but a better procedure is to use strips of gauze rung out of a cream of bismuth subgallate in liquid paraffin and build these up on either side of the septum. The packing may be removed in twenty four hours but it is safe to retain it for forty-eight hours. There has been some revival in recent years of the idea of replacing the broken up fragments of the cartilage between the septal flaps with a view of strengthening the partition but I should regard this as a retrograde procedure and one that is fraught with several disadvantages.

### HÆMATOMA OF THE SEPTUM

This rarely follows operation and is usually the result of injury. The extravasation of blood causes a smooth rounded swelling on both sides of the septum and so gives rise to obstruction in each nostril. Inspection will show a soft red swelling blocking the entrance to each nostril, and its relation to the septum is revealed by the probe.

*Treatment* consists in the first instance in refraining from interference as in many of the cases the clot is gradually absorbed. If this does not take place an incision should be made far forward and the clot turned out. A small gauze drain should be inserted to keep the incision open and a light pack on either side to prevent the hæmatoma re-forming.

### ABSCESS OF THE SEPTUM

This usually occurs when a hæmatoma has become infected and may take place under an apparently intact mucosa. Symptoms of pain fever and tenderness usually differentiate it from simple hæmatoma. The abscess should be incised and drained efficiently. Sometimes the abscess may be very troublesome as it may re-form and require further incision. Persistence of the abscess may impair the cartilaginous structure of the septum.

### PERFORATION OF THE SEPTUM

This may occur as the result of a simple perforating ulcer or from syphilis or lupus. It is often met with in chronic acid workers. Occasionally a traumatic perforation may follow operation on the septum. Perforating ulcer affects the anterior part of the septum near the anterior nares and is usually the result of irritation from dust settling on some slight projection in this region. A small crust is formed which is rubbed or picked off by the patient but another soon forms. Gradually a small sharply defined ulcer forms under the scab and, as this becomes deeper it gradually erodes the cartilage and then the mucosa on the other side until a clean-cut perforation is produced. The patient may be quite unconscious of this or may experience a slight whistling noise on inspiration.

Perforations due to lupus also involve the anterior cartilaginous part of the septum. They are not usually clean-cut and show characteristic lupus nodules at the edges and in neighbouring parts of the mucosa.

Perforations due to syphilis usually involve the bony part of the septum as well as extending forward into the cartilage. They are often irregular in shape and if they extend high up may be associated with external deformity due to a sinking in of the nasal bridge.

Small perforations may be closed by one of the usual surgical plastic devices but are often best left alone. In some cases a whistling sound may be noticed on inspiration whilst in others crusting of mucus on the posterior edge of the perforation may give rise to excoriations and troublesome epistaxis.

### EPISTAXIS

Bleeding from the nose is a symptom of a large number of different conditions. In children it is a common sign of adenoids. It may occur in acute specific fevers such as measles, scarlet fever, diphtheria or typhoid whilst it is also found in many blood diseases such as hæmophilia, arteriosclerosis, anæmias, etc. It may be due to injury or to the presence of a simple or a malignant growth. Nearly all spontaneous hæmorrhage from the nose arises from vessels on the anterior part of the septum just inside the vestibule. This area is known as Little's or Kiesselbach's area. When any excoriation of the mucosa over the plexus of vessels in this region occurs, bleeding is apt to ensue. This can usually be controlled by a small gauze plug. In some cases the bleeding is very troublesome and intramuscular injections of hæmoplastin or the local application of snake venom may be helpful additions to the plugging. The most satisfactory method of stopping bleeding from this region is by cauterising the bleeding area with the galvano-cautery. This seals up the vessels effectively. When the bleeding comes from other parts of the mucosa chief reliance must be placed upon packing and, in some cases, a post-nasal plug may be required. This is however seldom necessary and should never be left in for more than twelve hours at a time, owing to possible ill-effects on the ears and sinuses. I have known cases of hæmorrhage that persisted in spite of all treatment stop most dramatically when the patient was transfused.

Profuse bleeding may occur from a hæmangioma of the septum, and is likely to persist until the tumour is removed and its point of attachment cauterised. Severe unilateral bleeding in elderly people should arouse suspicion of a malignant tumour if a possible septal origin can be excluded.

### INJURIES TO THE NOSE

Injuries to the nose are of common occurrence and may be caused by a fall or by a direct blow. Fracture or dislocation may occur and this is often associated with damage to and deviation of the septum.

Bleeding is often profuse and the internal and external swelling may mask the extent of the actual injury for some time. In very recent cases it may be possible to restore the contour but in cases of several weeks' duration it will be advisable to refracture the bones so as to mobilise them before they can be moulded into the correct position. An external splint of stout tissue held in position by strapping will keep the bones in proper position. It will often be necessary to put the septum straight by means of a submucous resection.

### FOREIGN BODIES IN THE NOSE

In the large majority of cases these are voluntarily introduced by the patient usually a child. Buttons, beads, beans and peas are among those that are commonly met with. If the history is a definite one there is usually no difficulty in extraction but a general anaesthetic should always be employed in children. A bent hook passed beyond the foreign body is the best instrument to employ. The foreign body usually lodges in the middle meatus, but occasionally quite large foreign bodies are found impacted in the inferior meatus. Often there is no definite history but a unilateral purulent discharge in a child should at once arouse suspicion. Those cases in which the object has been in situ for a long time are not by any means easy to deal with owing to the swelling of the mucosa but after cocaineisation and general anaesthesia the foreign body is usually located by the use of a probe.

### THE NASAL MANIFESTATIONS OF ALLERGY

In former years the disorders that come under this heading were classed as nasal neuroses. They comprise so-called vasomotor rhinitis, hay fever and asthma.

#### VASOMOTOR RHINITIS

Paroxysmal rhinorrhoea or allergic coryza is a comparatively common affection and is most often seen in young women and in those whose work lies in dusty surroundings. Tobacco workers, millers, vulcanite polishers etc. are often affected, but the moulds in ordinary house dust and the fumes of petrol and other things which are met with in daily life are marked etiological factors. In some of those people who have an exaggerated susceptibility to foreign substances and physical agents which are harmless to normal individuals (a condition called allergy) emanations from animals, face powders containingorris root and various foodstuffs such as eggs and tomatoes are predisposing factors. The symptoms consist in sudden attacks of sneezing with a profuse watery discharge from the nostrils accompanied by marked nasal obstruction. The rhinorrhoea may last a few minutes or may persist for several hours, the patient becoming exhausted by the incessant sneezing. Examination of the nose reveals a pale boggy mucous membrane with great swelling of the inferior turbinates. The mucoid discharge contains many eosinophile cells.

Treatment should consist in an endeavour to find the determining factor and if a specific irritant is found from the history or from



reaction to skin tests with various allergens desensitisation may give satisfactory results. The local treatment of the nose is not very satisfactory, although empirical cauterisation of the tubercle of the septum or of the inferior turbinates is successful in some hands. Zinc ionisation is very disappointing whilst submucous injection of a suitable sclerosing fluid such as quinine and urea or sodium morrhuate into the inferior turbinates is rather variable in its effects. In cases in which a calcium deficiency is suspected tablets of calcium and parathyroid have proved effective. On the basis that the symptoms of allergy may be due to histamine a number of synthetic antihistamine drugs have been introduced which have proved of great value in the symptomatic treatment of allergy. Antihistan, phenergan, pyribenzamine and antistin are the most effective. They are also local anaesthetics and depress the nervous system causing drowsiness and giddiness but these side-effects can be combated by the administration of amphetamine sulphate.

Treatment with ACTH and cortisone has recently achieved considerable success particularly in the younger age group.

### HAY FEVER

Hay fever is closely allied to vasomotor rhinitis, but the exciting agent is the pollen of certain grasses or flowers. The grasses which are most commonly responsible are timothy and cocksfoot and the hay fever season lasts only while these grasses are in flower. The symptoms are very similar to those of vasomotor rhinitis with in addition, intense itching of the nose and conjunctiva, lachrymation and photophobia.

If the patient can be shown to be sensitive to any specific pollen an extract of this will usually effect a cure whilst prophylactic inoculation before the season begins may confer some degree of immunity. The pollen extract of timothy grass probably gives protection against other grasses. Innumerable solutions have been advised as nasal sprays or douches, of which ephedrine is a usual constituent. In some cases a saturated solution of quinine sulphate is of use whilst in others oily solutions of 0.5 per cent. menthol or 0.1 per cent. formaldehyde may be effective. The introduction of the antihistamine group of drugs has completely changed the outlook of the hay fever patient who now often prefers to use these drugs each season rather than undertake the prolonged method of desensitisation.

### ASTHMA

About 45 per cent. of all asthmatic patients show allergic reactions. The exciting substances are of great variety and include animal emanations, house dust and cosmetic powders, whilst milk and eggs are among the more common foods which cause it. The most usual cause of asthma of nasal origin is hyperplastic rhinoiditis accompanied by nasal polypus and sinus infections may be secondary to this. It may be necessary to deal surgically with gross abnormalities of the nose or with infected anuses but the result as regards the asthma is

### HEADACHE OF NASAL ORIGIN

It is probably true that sinus disease and intranasal pressure are the cause of more headaches than any other factor and must always be considered when any attempt is made to diagnose obscure headache. Investigation of nasal headache will involve not only the consideration of abnormal conditions in the nasal cavities and paranasal sinuses but also the affections of the adjacent nerve structures.

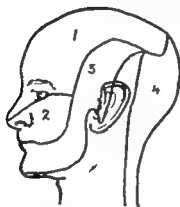

FIG. 206

Nerve supply of face and scalp.  
(After St. John.)

1, 2 and 3 are the divisions of 5th nerve, and 4 represents the occipital nerve.



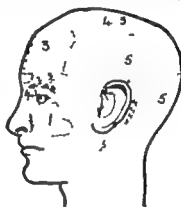

FIG. 207

Areas of referred pain in nasal sinusitis. (After St. John.)

1 acute maxillary; 2, acute frontal; 3, chronic frontal; 4 chronic ethmoidal; and 5, chronic sphenoidal sinusitis.

In sinusitis there may be no pain whatever but its presence in and about the nose may be due to acute inflammation to chronic inflammation to pressure contacts in the nasal cavities due to abnormal anatomical conditions or to nasal new growths. The character and degree of headache depend largely on whether the disease is capable of producing some form of pressure. This is commonly present when the mucosa in a sinus is so swollen that abnormal contacts are produced or if owing to a blocked ostium the products of inflammation are pent up in the sinus. The negative pressure or so-called vacuum headache if it exists at all is difficult to prove but many believe with Sinder that it can cause intense pain in the frontal sinus region.

In acute sinusitis there is usually a constant pain that is more or less localised in the region of the sinus and a neuralgic type which is periodic and occurs in the distribution of that branch of the trigeminal nerve that serves the affected sinus. In chronic sinusitis the headache is more indefinite and not so well localised.

Fig. 206 shows the surface areas supplied by the three divisions of the trigeminal and also that supplied by the occipital nerves whilst Fig. 207 shows the areas to which pain is usually referred when the various sinuses are affected.

Intranasal pressure is often the cause of headache and is commonly due to high deviation of the septum and abnormal contact between the mucosa of the septum and that of the middle turbinate, or to such degree of pressure on the turbinate that the ostia of the anterior group of sinuses may be partially occluded and their drainage and ventilation thereby impeded. Nearly all headaches from intranasal pressure depend upon irritation of the sensory nerve endings in the mucosa by some pressure and the effect that such irritation produces on the sphenopalatine ganglion or the anterior ethmoidal nerves.

## INFLAMMATORY DISEASES OF THE NOSE

### ACUTE RHINITIS

A cold in the head is a very common condition, but its etiology is still uncertain and a satisfactory method of treatment has yet to be found. No specific organism is responsible but the typical symptoms are as definite and distinct as in many of the acute infectious diseases in which the specific organism has been isolated.

A fit of sneezing accompanied by a feeling of fullness or irritation in the nose is soon followed by a serous discharge which increases rapidly. The nose then becomes blocked, with loss of smell and headache due to extension of the inflammation to the mucosa of the accessory sinuses and with deafness due to extension to the mucosa of the Eustachian tube whilst general symptoms of malaise and chilliness sometimes accompanied by a rise in temperature, are often present. After a few days the discharge rapidly subsides but the inflammatory process may spread to the pharynx, larynx, or Eustachian tube.

If treatment is thought to be necessary it should begin by giving a very hot bath at bedtime followed by 10 gr of Dover's powder or  $\frac{1}{2}$  gr of omnopon whilst codeine  $\frac{1}{2}$  gr and papaverine  $\frac{1}{2}$  gr in a powder one taken in the morning one in the afternoon and three at night are often very effective. Local applications of menthol or camphor in liquid paraffin or insufflations of penicillin powder will relieve the congestion and obstruction whilst tablets containing quinine belladonna and morphine may help to diminish the unpleasant symptoms. In the majority of cases the affection will run its course uninfluenced by treatment.

### CHRONIC HYPERTROPHIC RHINITIS

This is caused by those conditions which give rise to a chronic hyperæmia of the mucosa and a passive engorgement of the submucous venous spaces. It may result from repeated attacks of acute rhinitis and is frequently met with in patients suffering from sinus suppuration or in those who are constantly exposed to a dusty atmosphere or work amidst irritating fumes. In cases of marked deviation of the septum the inferior turbinate on the concave side often undergoes hypertrophy but this is compensatory and is not of necessity pathological. The

most common symptom is nasal obstruction. This varies with the state of the weather being worse in damp weather and in hot atmospheres. It is often worse at night the side of the nose that is resting on the pillow being the more obstructed. This alternates if the patient turns over on to the other side. This intermittent stenosis is often a characteristic feature of the condition.

On account of the nasal obstruction mouth breathing is developed, with consequent secondary inflammation in the pharynx and nasopharynx, and the accumulation of sticky secretions that are difficult to dislodge. This often extends to the Eustachian tubes producing a feeling of fullness in the ears and deafness.

Examination of the nose shows the mucosa over the inferior turbinate to be engorged and hypertrophied. Often the anterior end only is affected or there may be a fringe-like overgrowth along the lower border. In some cases examination with the post-nasal mirror reveals a mulberry like swelling of the posterior end.

The degree of hypertrophy cannot be estimated until the mucosa has been shrunk by the application of a pledget of wool wrung out in a 10 per cent solution of cocaine. This removes the swelling due to vascular engorgement and leaves the thickening due to true hypertrophy unaffected. Treatment is determined by the amount of hypertrophy the severity of the symptoms and the underlying pathological conditions which may be found. Mild cases may be relieved by the use of 5 per cent argyrol drops or a watery spray of chlorotone (0.5 per cent) sodium bicarbonate (0.5 per cent) glycerin (10 per cent) in normal saline (to 100 per cent) but if the degree of hypertrophy is at all severe reduction in the size of the turbinate is essential. This may be carried out with the galvano-cautery the red hot wire being plunged through the mucosa and submucous tissue until the bone is reached. If this is done in several places the resulting scar tissue anchors the mucosa to the bone without undue sacrifice of the ciliated epithelium.

Submucous injections of sclerosing fluid, such as a 5 per cent quinine-urea solution or a 30 per cent solution of carbolic acid in paraffin are also used to effect a similar result by producing scarring in the vascular tissue of the submucosa and the adherence of the mucosa to the underlying bone. If these measures fail, removal of the redundant tissue should be carried out with scissors and forceps or snare. Too much tissue should not be removed, and under no circumstances should the whole turbinate be sacrificed.

### ATROPHIC RHINITIS

Atrophic rhinitis (ozena) is a chronic inflammatory disease characterised by discharge crusting and fetor with abnormal patency of the nasal passages and atrophy of the nasal mucosa and underlying soft tissues with essential absorption of the bony inferior turbinate. The etiology of this disease is unknown, although many theories have been put forward to account for it. Many investigators have tried to isolate a specific bacillus and at one time the *Bacillus fetidus* of Perez was thought to be responsible but this has not been proved.

The most likely explanation is that put forward by Grünwald and others that it is due to undiagnosed sinus suppuration or purulent rhinitis in children from untreated adenoids. In support of this latter view it may be mentioned that twenty five years ago cases of atrophic rhinitis were very commonly seen at hospitals but since children's tonsils and adenoids have been more efficiently treated atrophic rhinitis is a comparative rarity. Some regard it as a deficiency disease and claim cures by treatment with fat-soluble vitamins.

The pathological changes consist in a progressive atrophy of the mucosa and of the underlying turbinate bone with a destruction of the ciliated epithelium and its replacement by squamous or cubical epithelium. There is no ulceration but the thick viscid secretion which is exuded has no cells to move it on and dries to form crusts which decompose and give off the peculiar sickly stench that is so characteristic of the disease.

When the nose is examined the nasal cavities are seen to be unusually roomy and filled with greenish crusts. These may also be seen in the nasopharynx. When the crusts have been removed the atrophy of the inferior turbinate and sometimes of the middle turbinate also allows structures on the outer wall, such as the bulla ethmoidalis and uncinate process to be seen. The posterior pharyngeal wall and, often the Eustachian cushion come into view. The only conditions that are likely to cause any difficulty in diagnosis are tertiary syphilis and suppuration in the accessory sinuses. The absence of ulceration should exclude the former and the presence of atrophy the latter. The prognosis as regards the cure of atrophic rhinitis is bad, but it is always possible by suitable treatment to prevent the crusting and thus keep the main symptoms of faecal and nasal obstruction in abeyance.

The treatment mainly consists in cleanliness and in preventing the secretion from drying into crusts. After the crusts have been removed by forceps and by syringing the nostrils should be packed with long strips of gauze soaked in a solution of 5 per cent ichthyol in glycerin, 2 per cent protargol or crude cod liver oil. This should be changed each day and the patients can be taught to do it themselves. Once a week the mucosa should be painted by the surgeon with a solution of 1:1000 formalin. If the treatment is carried out conscientiously the tendency to crust formation will begin to disappear in a few weeks and the mucosa will assume a more healthy appearance though it is doubtful whether the ciliated epithelium is ever regenerated. At this stage the question of diminishing the abnormal patency of the nasal cavities by surgical means should be considered. There are several methods of effecting this: those most usually adopted are the dislocation of the naso-antral wall inwards as suggested by Lautenschläger and the submucous insertion of cartilage grafts on the floor of the nose and along the septum.

#### NASAL POLYPI

Nasal polypi are usually pedunculated tumours of hyperplastic tissue which commonly spring from the middle turbinate the uncinate

process or the ethmoidal cells, though they may arise in the maxillary frontal or sphenoidal sinuses. They are no longer regarded as new growths and are purely inflammatory formations due to long-standing rhinitis or catarrhal sinusitis or to the combined effects of chronic inflammation and allergy. Microscopical examination shows them to consist of a loose fibrous stroma of which the meshes are filled with serous fluid. The surface is covered with ciliated columnar epithelium. They are often associated with a chronic osteitis or caries of the underlying bone. There is another possible origin for the polypi and many observers consider that those which occur in vasomotor rhinitis hay fever bronchial asthma and some cases of non-suppurative hyperplastic sinusitis are primarily of allergic origin.

Polypi almost invariably spring from some part of the lateral nasal wall and may be either pedunculated or sessile. Sometimes the pressure of the oedematous masses distends the nasal cavity and causes an obvious broadening of the external nose.

*Symptoms*—The symptoms are often complex on account of the nasal obstruction and the associated inflammation of the nose and sinuses which usually coexist. The leading symptom is generally nasal obstruction but its onset may be so gradual as to pass unnoticed by the patient. Headache watery discharge from the nose and loss of smell are often complained of. Sometimes there is a sensation as of a foreign body and occasionally the patient notices the polypus projecting in the nostril. Examination reveals the characteristic smooth glossy bluish grey swelling which is freely movable and which the use of a probe will show to be attached to the region of the middle turbinate.

When the post-nasal mirror reveals a polypus lying in the post nasal space and blocking the choana this is called a choanal polypus and springs from the mucosa of the maxillary antrum its pedicle coming through the ostium of the antrum.

*Treatment*—This should consist in the thorough removal of the polypi along with the bone to which they are attached. It will usually be advisable to deal surgically with any accompanying infection of the accessory sinuses more particularly the ethmoidal labyrinth. Large single polypi which are often seen in elderly people may be removed under local anaesthesia with the cold wire snare whilst polypi of allergic origin often respond to small doses of radium. A choanal polypus will necessitate opening the antrum to remove the pedicle of the polypus.

## THE ACCESSORY SINUSES

These are a group of air-containing cavities which communicate with the nose by small openings or ostia. There is reason to suppose that they are residual olfactory organs which have during evolution been largely shut off from the nasal cavities. They play a considerable part in the production of serious disease of the face and head owing to their tendency to infection, whilst from their proximity to the brain and its coverings they are not infrequently the primary source

of intracranial disease. Similarly their close relation to the eye may result in orbital cellulitis or abscess whilst involvement of the optic nerve may give rise to impairment of vision. Mental disease may be due to inflammatory disease in the posterior group of sinuses.

Purulent secretion from infected accessory sinuses may be responsible for inflammatory conditions in other parts of the respiratory tract while the swallowing of septic material from the sinuses may set up various digestive disorders and gastric disturbances.

### ACUTE SINUSITIS

Acute inflammation of the mucosa lining the sinuses is due in the majority of cases to the extension of infection from the nasal cavities. The inflammatory processes may be simply catarrhal or may pass through the mucopurulent stage into acute suppuration in one or more of the sinuses. This however is more often the result of frequent attacks of acute inflammation than of a single attack. The resolution of inflammation depends on many factors any one of which may affect adversely the return of the tissue to normal. When this inflammation takes place in closed cavities the drainage from which may be interfered with in many ways additional factors have to be taken into account. The only general one which need be considered is the nature and virulence of the infecting organism. Influenza is by far the most frequent cause of acute inflammation but any of the acute infectious disorders particularly scarlet fever may be responsible. In the great majority of instances the infection is streptococcal but the pneumococcus or micrococcus catarrhalis is occasionally found in pure culture. When the infection is a mild one and drainage is not interfered with the local symptoms of sinus involvement may be merged into those of the acute rhinitis which caused it and so escape detection but if the infecting organism is of a virulent type the symptoms may be extremely severe the pain intense, and intracranial complications be set up.

Of the special factors which must be taken into account, those that are of chief importance are conditions which prevent proper aeration of and drainage from the sinuses. Any form of nasal obstruction whether it be a deflected septum hypertrophied turbinates or nasal polypi may induce an undue congestion and oedema of the mucosa in some parts of the middle meatus whereby the nasal opening of the frontal sinus is markedly obstructed or the drainage from the ethmoidal cells or maxillary antrum interfered with. Similar conditions affecting the superior meatus may prejudice recovery in inflammation of the posterior ethmoidal cells or sphenoidal sinus.

Catarrhal inflammation of the mucous membrane of the sinuses is common in any illness that is accompanied by acute rhinitis, but retention of the discharge, giving the clinical signs and symptoms of sinusitis is relatively uncommon. If acute inflammation with retention occurs the temperature is raised and general febrile symptoms with malaise are present. When the frontal sinus and fronto-ethmoidal cells are involved there is tenderness on pressure in the supraorbital

region and the inner canthus more particularly at the inner angle of the orbit against the floor of the frontal sinus. The pain has often a very definite periodic character beginning in the morning reaching its zenith at midday and gradually passing off entirely during the afternoon only to reappear the next morning.

When the antrum is affected the pain and tenderness are more localised to the nasal bone and malar region but are very often frontal. If the posterior ethmoidal cells and sphenoidal air sinus are involved the pain is referred to the occipital region.

These symptoms increase in severity if left untreated, until the pressure in the sinus forces the contents through the natural opening and the pain is relieved by a gush of mucus muco-pus or blood-stained pus from the nose. If relief is not obtained in this way an abscess forms which bursts through the bony wall of the sinus with the formation of an orbital or extradural abscess whilst extension through neighbouring lymph or venous channels may set up a meningitis or cavernous sinus thrombosis.

In all acute inflammatory conditions in which extension occurs from the nasal cavity all the sinuses of the anterior group are usually infected, and the maxillary antrum is probably always involved no matter what other sinus is affected. The inflammation in the antrum may settle down quickly leaving the other sinuses to clear up later or the other sinuses may clear up and leave the antrum still affected.

The maxillary antrum may be infected from another source namely from the roots of the teeth usually the second premolar and the first and second molars which project into the antral cavity and are separated from it only by a very thin plate of bone. In cases in which the antrum is infected from an apical abscess or from faulty extraction this cavity alone may be involved.

Examination of the nose by anterior rhinoscopy will show intense congestion of the mucosa and in some cases swelling of the inferior turbinate so that the upper part of the cavity cannot be seen until the swollen tissues have been shrunk by means of a 5 per cent. solution of cocaine. It is important to see the middle meatus of the nose to ascertain whether there is any discharge beneath it that may be coming from the anterior group of sinuses. This may be absent particularly in frontal sinus cases but the middle turbinate itself will often be seen to be swollen. The olfactory sulcus should be examined for the presence of discharge and in all cases posterior rhinoscopy should if possible be undertaken.

*Treatment*—The main object of treatment is to diminish the congestion of the nasal mucous membrane more particularly in the region of the ostia, so as to facilitate the discharge of inflammatory products from the sinuses. To achieve this result there are many things which can be done both by the surgeon and by the patient. The most valuable procedure on the part of the surgeon is the placing of pledgets of cotton wool wrung out in a 10 per cent solution of cocaine and 1 1000 adrenalin in the middle meatus and high up towards the sphenoidal recess. After these have been in position for half an hour



considerable contraction and ischæmia of the mucosa will be found to have occurred in the region of the hiatus semilunaris and the under surface of the middle turbinate and also in the posterosuperior region of the nose. This relief of pressure by the middle turbinate on the hiatus semilunaris will tend to promote a flow of mucus from any of the anterior group of sinuses which may be affected. The introduction of cotton tipped probes dipped in cocaine solution will produce further ischæmia, and rapid improvement may be expected to occur after these applications. In every patient the infecting organisms are susceptible to penicillin which should be given in full doses for at least ten days.

The employment of an electric light head bath at a temperature rising to 170° F and falling to 100° F for half an hour is often useful. Short-wave diathermy for twenty minutes each day is also helpful.

Additional measures for promoting discharge can be used by the patient. Amongst these are hot saline douches and mentholised steam inhalations at frequent intervals. These tend to stimulate the ciliary action of the epithelium and promote the flow of inflammatory products from the sinuses.

Although the large majority of cases respond satisfactorily to these measures there remain a few in whom discharge does not come away freely more particularly when the maxillary antrum is involved. In these a timely puncture of the antrum through the naso-antral wall and gentle lavage may be sufficient to turn the scale and obviate the necessity for surgical interference. This procedure is often largely employed but is rarely necessary if efficient decongestive treatment is carried out. Resistant cases have been reported as cured after several irrigations with penicillin even when the organism was a staphylococcus resistant to other therapy. The strength of the solution used is 250 units per c.c.

If however expectant treatment should fail or the symptoms become aggravated some surgical treatment may be inevitable but this should be as limited in extent as is compatible with the evacuation of the retained discharge. As regards the antrum, a small intranasal opening may be made under the inferior turbinate and this is usually all that is necessary whilst for the frontal sinus and ethmoidal cells the dislocation of the middle turbinate or resection of its anterior end with the opening of the bulla ethmoidalis and the passage of a sound into the frontal sinus will usually suffice. If an abscess should present externally in the region of the inner canthus simple incision and the insertion of a tube will be found to be sufficient any further operation on the affected cells or sinuses being delayed until the acute symptoms have subsided.

### CHRONIC SINUSITIS

Chronic inflammation of the accessory sinuses may arise as a result of an acute inflammation which has failed to undergo resolution, or from repeated attacks of acute inflammation. In the antrum a chronic condition may be established owing to infection from a septic tooth without any previous acute attacks.

In a good many cases the presence of chronic sinus suppuration is not suspected and is often discovered only in the search for a possible source of local or other sepsis. Such local symptoms as bad breath, bad smell, intermittent bad taste associated with nasal or post-nasal discharge, nasal obstruction, deafness, pain and headache will call for a careful examination of the accessory sinuses.

### CHRONIC SUPPURATION IN THE ANTERIOR GROUP

It is often difficult to determine which sinus or sinuses of this group is affected, as all of them have their openings in the middle meatus of the nose and any discharge from them will appear in some part of this cleft. It is often only by a process of exclusion that the diagnosis can be established. As the maxillary antrum is very often affected, and as it is easily accessible it is usual to try to exclude this cavity first.

Examination of the nose after shrinking the swollen mucosa with cocaine may reveal pus in the middle meatus rather far back. If this is wiped or sucked away and the patient is asked to put his head down between his knees with the affected side uppermost so as to place the normal ostium in a good position for drainage further nasal examination may show that pus has reappeared in the cleft. This sign (Fraenkels) is a useful indication of the probability of pus in the antrum. Posterior rhinoscopy may show a streak of pus coming from the middle meatus over the posterior end of the inferior turbinate. We may next proceed to the transillumination test. A small lamp placed in the mouth of a normal patient in a dark room should illuminate the cheek bones, give a bright crescentic infraorbital tache and a red reflex through the pupils. If the antrum is affected a dark shadow may replace the infraorbital tache and the luminous glow of the pupil be absent. Fluid in the cavity does not always affect the test but a thickened mucosa diminishes the translucency. The evidence afforded by transillumination may in itself be misleading and it should be considered as only a supplementary test. If it gives a positive result it may be confirmatory or arouse enough suspicion to justify an exploratory puncture. If negative it may point to other cavities as the source of the pus.

X-ray examination in a suitable postero-anterior position which should be standardised may show a blurred outline of the antrum or a definite fluid level on one side but the only really accurate test is puncture of the antrum and aspiration or washing out of pus from the cavity (Fig. 208).

The puncture is best effected under the inferior turbinate through the naso-antral wall. After previous cocaineisation a straight or slightly curved trochar and cannula may be used. After aspirating the pus with the syringe some normal saline solution should be injected into the antrum and if the fluid from the nose is received into a basin it will be seen to contain flocculent pus.

If the diagnosis of antral suppuration is established by these means attention should then be directed to the possibility of the frontal sinus and anterior ethmoidal cells being also involved.

Examination of the nose may show a streak of pus far forward in the middle meatus just under the anterior end of the turbinate. If this is mopped away it may reappear in five to ten minutes without the position of the head being altered.

Transillumination is of little help owing to the varying thickness of the anterior wall but X ray examination will give most useful information both with regard to the possibility of thickening of the mucosa or of the existence of a fluid level (Fig 208). In some cases it may be possible to pass a suitably curved cannula up the fronto-nasal duct and into the sinus but often anatomical peculiarities make this impossible. If it can be achieved gentle suction may reveal the presence



FIG. 208

Two X-ray prints showing A, the right antrum filled with fluid, and B, the right frontal sinus, in which a fluid level is well defined.

of pus. The anterior ethmoidal cells are often involved in suppuration of the frontal sinuses or maxillary antrum, but they may be affected alone. There are two main types the hyperplastic type with polypus formation and a profuse watery discharge and the purulent type with a granular appearance of the mucosa and excessive crust formation owing to the drying of the purulent discharge. After careful removal of secretions the insertion of a long bladed Killian speculum under the middle turbinate and the forcing of the turbinate away from the uncinate process may enable the bulla to be seen and the site of the infection revealed.

#### CHRONIC INFLAMMATION IN THE POSTERIOR GROUP OF SINUSES

This will show itself on anterior rhinoscopy by the presence of discharge in the olfactory sulcus or on posterior rhinoscopy by discharge seen on the back of the septum on the lateral nasal wall near the Eustachian tube on the upper surface of the posterior end of the

middle turbinate or adhering to the roof of the nasopharynx. X ray examination in the vertilo-mental position may show blurring of the posterior cells and sphenoid. Puncture of the sphenoid and posterior cells may be carried out after the middle turbinate has been forcibly pressed aside by the blades of a long speculum.

*Treatment*—The treatment of chronic inflammation in the accessory sinuses depends upon (1) the establishment of free drainage and aeration (2) the removal of the cause if possible and (3) increasing the patient's resistance. Chronic sinusitis with pronounced obstructive lesions necessitates the removal of the obstructive lesions whether they be of septal turbinal or other origin so that the treatment will be essentially operative. The method of displacement introduced by Proetz for diagnosis and treatment has been used extensively and is considered by many rhinologists to be of considerable value. As a means of treatment displacement acts by the shrinkage of the mucosa by the introduction of ephedrine in 3 per cent solution.

**Maxillary Antrum.**—The establishment of drainage is achieved by making a large opening through the naso-antral wall under the inferior turbinate. This may be done either under local or general anaesthesia. Subsequent irrigation through the opening may be necessary. It will generally bring about a cure of the condition. In some cases in which the antrum has been infected from a tooth socket or from a piece of root pushed up into it the approach through the canine fossa under the upper lip (Caldwell Luc operation) is advisable. This enables the cavity to be inspected, any foreign body removed, or polypoid mucous membrane to be dealt with. A counter-opening through the naso-antral wall into the nose provides permanent drainage. The use of penicillin has been advocated as in the case of acute infections but though the cultures become sterile the discharge continues and at operation the mucosa is found to be thickened with chronic inflammatory changes.

**Frontal Sinus.**—When nasal obstruction is a marked feature on the affected side relief of this together with the removal of the anterior end of the middle turbinate will relieve pressure on the infundibulum and the passage of a solid metal sound will overcome obstruction at the fronto nasal opening. It is not always easy or even possible to pass a sound into the sinus and in such cases some abnormality of anatomical configuration is in all probability the reason. In these cases it will be necessary to remove the obstructing ethmoidal cells with a curette or biting forceps so as to allow a sound to pass into the sinus (Fig. 200). A large number of cases will be cured by this procedure but it should be remembered that in many the anterior ethmoidal cells are simultaneously involved and these must be removed if ascending infection of the frontal sinus is to be avoided. The majority of cases are cured by these intranasal methods but in some the headache tenderness discharge and eye symptoms persist. Under these circumstances an external operation is advisable. The one that gives the most satisfactory results is Howarth's operation. This procedure consists in removing the floor of the frontal sinus along with the whole ethmoidal labyrinth, making a new fronto-nasal duct by the removal of the nasal

process of the frontal bone and the ascending process of the superior maxilla, and then lining this new fronto-nasal duct with a skin graft.

**Ethmoid Labyrinth.**—A large variety of operations has been devised for dealing with chronic inflammation in this region. In all cases some form of intranasal operation should be tried before resorting to the external approach. Partial or complete excision of the middle turbinate with removal of polypi and exenteration of the anterior ethmoidal cells is usually required but occasionally the opening of the bulla ethmoidalis and the anterior cells under the middle turbinate will



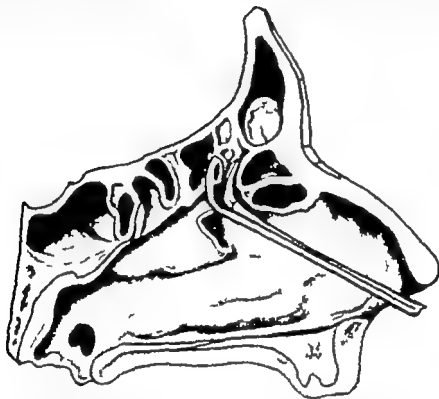

FIG 209

A drawing illustrating the disposition of cells round the fronto-nasal duct with the fronto-ethmoidal cells mounting up into the floor of the frontal sinus. Rangier forceps are shown nibbling these cells away.

suffice. Complete exenteration of the whole lateral mass of the ethmoid by some such operation as Mosher's gives good results in advanced cases. An external approach may be necessary when there is an external fistula or an orbital abscess or when intranasal operation has failed.

The Sphenoidal Sinus may be approached intranasally after removal of the middle turbinate or it may be dealt with by making a sub-mucous resection of the septum and following the septum backwards and upwards until the anterior face of the sphenoid comes into view. This transeptal operation gives excellent results. The transantral approach is also useful in some cases. If an external operation on the ethmoid labyrinth is being performed it is easy to extend the removal

backwards to include the posterior ethmoidal cells and the anterior wall of the sphenoid.

**MUCOCELE** is rather an unusual phenomenon that is occasionally found in relation to the sinuses. It is characterised by a slowly increasing swelling that usually presents externally and gives the impression of a new growth rather than of an inflammatory swelling. It is most frequently seen in the region of the inner canthus and arises from the ethmoid or frontal sinus. When of large size the swelling may displace the eye outwards and downwards. The contents of the mucocele are usually a thick glairy tenacious fluid often containing cholesterol crystals. The origin of mucocele is doubtful; it may be due to a low-grade inflammatory condition which has resulted in partial closure of the ostium or occasionally to an injury in the region of the ostium causing partial blockage. Another view is that it is due to the development of cysts in the mucosa either by the cystic dilatation of a gland or the cystic degeneration of a polypus. As the cyst-like swelling increases in size considerable erosion and absorption of neighbouring bony structures may take place so that in advanced cases the ethmoid labyrinth may be converted into one large cavity continuous with the frontal sinus and a large area of the dura exposed.

*Treatment* consists in surgical approach by the external route and the establishment of a large track between the mucocele and the nasal cavity.

### COMPLICATIONS OF SINUS DISEASE

These may be orbital, ocular, intracranial or general. Orbital cellulitis and abscess are not uncommonly seen in children as a result of ethmoidal disease the infection passing through the os planum into the orbit. It is seen more rarely in adults and demands an external incision. Optic neuritis and retrobulbar neuritis may be due to disease of the ethmoid and sphenoid whilst occasionally loss of vision may be due to septic absorption from infected sinuses. Extradural and cerebral abscess, meningitis and cavernous sinus thrombosis may be caused by direct extension of suppuration from the frontal sinus or ethmoidal labyrinth or indirectly by communicating veins whilst osteomyelitis of the frontal bones from infection of the diploe or of the superior maxilla is a dreaded sequela. This may arise spontaneously but far less often than as a result of operation so that it is imperative that no operation except antrostomy and incision of a subcutaneous abscess of sinus origin should be carried out during the acute stage of a sinusitis.

### SINUS INVOLVEMENT IN CHILDREN

Sinus infection in children is often overlooked, but it is undoubtedly more common than was formerly allowed. Routine examination of children who have infected tonsils and adenoids reveals the fact that a great many have infected maxillary antra. The large majority clear up satisfactorily when the tonsils and adenoids are removed but in some puncture of the antrum or the establishment of a small intranasal opening may be necessary.

## NEW GROWTHS

Growths of the nose may be either simple or malignant. Of the simple ones papilloma arising from the mucous membrane is very rare but warty growths are not uncommonly seen on the skin lining the vestibule. Haemangioma arises usually from the septum and is often responsible for violent bleeding. It may also grow from the ethmoid labyrinth. In this situation it tends to recur locally if not thoroughly removed. Chondroma is a rare manifestation but may originate in the septum whilst osteoma is sometimes seen on the lateral wall, and in some cases in the sinuses themselves.

Malignant neoplasms are unfortunately fairly common. They usually start in some portion of the ethmoid labyrinth and spread downwards into the antrum upwards into the frontal sinus or inwards into the nasal cavity. In many cases they may involve a considerable area before their presence is suspected, but unilateral bleeding in elderly people is often significant of their presence.

Treatment is best carried out firstly by an operation of access in which an incision is made under the upper lip the mask of the face being lifted off the underlying bone structures. The tumour thus exposed may be removed by diathermy and it is remarkable what extensive growths can be charred away between two electrodes and removed piecemeal. Often one has to go up to the dura and back to the nasopharynx. In dealing with antral tumours the extension is often backwards to the pterygomaxillary fossa and if this portion cannot be entirely removed by electrosurgery it is advisable to pack a dozen radium needles of 1 mg each into the cavity for four days.

The operation of lateral rhinotomy (Moure) which used to be employed as a method of approach for these growths has been largely given up in favour of the procedure outlined above.

Malignant growths of the sinuses do not appear to be of a severe degree of virulence so that a high percentage of cures may be looked for.

## ADENOIDS

Hyperplasia of the lymphoid tissue which is normally situated on the roof of the nasopharynx (the pharyngeal or Luschka's tonsil) is commonly called adenoids. It is however difficult to determine at what stage the amount of this lymphoid tissue ceases to be physiological and has to be regarded as pathological. This hyperplasia frequently follows one of the acute specific fevers, but undoubtedly occurs apart from infection and may perhaps be regarded as an exaggerated response of the defensive mechanism of the body in the process of acquiring immunity. The underlying cause is however very obscure. Some observers think it is due to improper feeding (excess of sugar and starchy foods) whilst others regard it as due to an essential vitamin deficiency or predisposed to by a general lack of nutrition.

Adenoid vegetations are met with in early life, being most commonly seen between the ages of four and fourteen but they occur in infants and may also be found in adults.

Adenoids are usually situated on the vault of the nasopharynx and may project downwards over the back of the septum thus partially blocking the choanae or they may extend down the posterior pharyngeal wall and be seen without the aid of a post-nasal mirror below the soft palate. In some cases there are extensions round the mouth of the Eustachian tube.

Adenoids are composed of masses of lymphoid tissue usually disposed in vertical ridges. They are not encapsuled in any way which accounts for their varying shape and situation.

The *symptoms* vary with the degree of hyperplasia. In advanced and long-standing cases the picture of chronic nasal obstruction is produced. There is mouth breathing by day and snoring at night. The nares become pinched, the palate high and arched the jaw underhung and the mouth always open. Mentality is dulled the expression is vacant and the so-called adenoid facies is produced.

Many cases are seen long before such marked changes occur and come under observation on account of ear troubles nasal symptoms or general reflex disturbances.

Those with ear symptoms are brought complaining of deafness which is usually due to Eustachian tube obstruction or aural discharge. The deafness often varies with the weather and is usually worse with a cold. The tympanic membranes are retracted, and occasionally there is a perforation through which a sticky muco-pus exudes.

The nasal symptoms that are complained of are snoring at night mouth breathing during the day recurrent attacks of cold in the head a tendency to choking or snuffling whilst eating and a constant mucoid nasal discharge.

The general symptoms that are most usually noticed are listlessness inability to concentrate and general apathy and dullness. These are often associated with restless sleep night terrors and nocturnal enuresis whilst the physical development is poor and the chest flat and retracted owing to imperfect expansion of the lungs.

*Diagnosis*—The diagnosis is seldom in doubt and is often made from the symptoms but examination with the post-nasal mirror will reveal the adenoid mass and show its extent. Children tolerate examination with the mirror very well indeed and it should seldom be necessary to make a digital palpation of the nasopharynx.

*Treatment*—The fact that adenoids are present does not of necessity mean that they should be removed and when they are not causing any symptoms they should be left alone as otherwise the defensive mechanism of the patient may be upset. Proper breathing exercises and the instillation of 2 per cent argyrol drops will often suffice for mild cases but when the symptoms are marked no time should be lost in removing the growths.

When operation is decided on it is best done under general anaesthesia with the child lying on its back and the head extended. The mouth is opened with a Doyen's or Sydenham's gag and some form of guarded curette is usually employed. This is introduced behind the soft palate and pushed firmly backwards against the vault of the nasopharynx and then drawn downwards with a sweeping movement.



along the posterior pharyngeal wall a certain amount of pressure being maintained at the same time. The main mass of adenoids that lie centrally and are caught in the hooks attached to the curette come away in one piece. Small outlying masses may be removed with a ring knife or Löwenberg's forceps.

Some surgeons prefer to use a La Force adenotome for the operation but this instrument is not suited to cases in which there is any depression in the nasopharyngeal wall due to an abnormally projecting vertebral body.

After the operation the child should be turned on its face and the bleeding stops in a few moments. Rest in bed is essential for a few days if aural or other complications are to be avoided.

WALTER HOWARTH

## CHAPTER XXII

### THE PHARYNX AND ŒSOPHAGUS

**SURGICAL ANATOMY**—It is convenient to divide the pharynx into —

- 1 The nasopharynx which lies above the level of the soft palate and is regarded clinically as a part of the nasal cavity
- 2 The oropharynx extending from the anterior pillar of the fauces to the level of the tip of the epiglottis.
- 3 The laryngopharynx which starts at the tip of the epiglottis and extends to the beginning of the Œsophagus at the lower border of the cricoid cartilage. It has the larynx as its front wall.

The oropharynx and laryngopharynx have muscular fibrous and mucous coats. The muscular coat is composed of the inferior middle and superior constrictors with slips from the stylopharyngeus and palatopharyngeus. These flat muscles are inserted posteriorly into a median raphe attached above to the basilar process of the occipital bone. The inferior constrictor overlaps the middle which in turn overlaps the superior. The lower fibres of the inferior constrictor arising from the cricoid are almost horizontal and are continuous with the muscular coat of the Œsophagus, while the upper fibres arising from the thyroid cartilage ascend obliquely over the lower part of the middle constrictor towards the median raphe. The lower portion which forms the Œsophageal sphincter is sometimes described as the cricopharyngeus. It is in the interval between the lower horizontal and upper oblique portions Zenker's triangle that a pharyngeal pouch herniates through the wall of the pharynx.

The pharyngeal aponeurosis or fibrous coat is dense where the muscular coat is absent; i.e. in the intervals between the origins of the constrictor muscles.

The mucous coat containing mucous glands and lymphoid follicles, is continuous with that of the upper air and food passages.

The isthmus of the fauces by which the mouth opens backwards into the pharynx is bounded above by the soft palate and laterally by the anterior and posterior faucial pillars formed by the palatoglossus and palatopharyngeus. Between these pillars which represent parts of the second and third branchial arches lie the tonsils. The supratonsillar fossa immediately above the tonsil represents the second pharyngeal pouch from which the tonsil is developed. The tonsils may lie largely submerged under the pharyngeal mucosa, when they are termed buried whilst less often they have an almost pedunculated appearance.

**The Lymphatic Tissue of the Pharynx**—The entrance of the oropharynx is surrounded by a collection of superficial lymphoid tissue known as Waldeyer's ring. This is composed of the lymphoid tissue on the back of the tongue below the palatine or faucial tonsils on either side whilst above lies the adenoid or nasopharyngeal tonsil and some follicles on the posterior lip of the mouth of the Eustachian tube. There is a further connecting band of lymphoid tissue often enlarged behind the posterior pillar of the fauces and other outlying follicles occur in the posterior wall of the oropharynx.

The lymphatic drainage of the ring is wide in the neck via submaxillary jugulodigastric (tonsillar) and retropharyngeal glands but it finally reaches the inferior group of the deep cervical glands.

At the lower border of the cricoid cartilage opposite the 6th cervical vertebra the pharynx becomes continuous with the œsophagus which extends for 9 or 10 in down to the 10th or 11th dorsal vertebra. The abdominal portion is about 1 in in length. The distance from the teeth to the cardiac orifice is about 16 in (40 cm) but often rather more. The œsophagus is narrow (1) at its upper opening (2) where it is crossed by the aorta and the left bronchus, and (3) at its passage through the diaphragm. It is at these situations that foreign bodies are apt to lodge and malignant disease to develop.

*Examination of the Pharynx and Œsophagus*—A reflecting mirror or headlight and a tongue depressor are necessary to examine the oropharynx. The condition of the palate, teeth, gums, tongue and floor of the mouth should be noticed at the same time and also the movements of the soft palate. To expose the tonsils and detect pus concealed in the crypts, a second tongue depressor of small size held in the other hand is useful. The nasopharynx should be surveyed with a small mirror. To examine the laryngopharynx the use of a laryngeal mirror is essential (see p. 468). The lowest part of the laryngopharynx often termed the "postericud region," can only be visualised by endoscopy.

The cardinal symptom of œsophageal disorders is dysphagia usually of gradual onset. Unless the cause is revealed by examination of the mouth and pharynx which may show some obvious ulceration and paralysis the œsophagoscope should always be employed after preliminary radiography. The presence of an aneurysm compressing the œsophagus should always be excluded by physical examination and radiography before passing the œsophagoscope, a procedure which must always be performed with the greatest care.

Blind bouginage should never be practised. Bougies should be used only for dilatation and then under open vision through the œsophagoscope.

### FOREIGN BODIES IN THE PHARYNX

Large foreign bodies in the laryngopharynx such as a tooth plate, a bone or a coin may lodge behind the larynx in the region of the cricoid and cause only pain and dysphagia until removed, but a large piece of meat impacted over the entrance to the larynx will cause sudden asphyxia. Unless a foreign body causing asphyxia is hooked out with the finger or laryngotomy is performed at once the accident is immediately fatal. Consequently such specimens are common in museums. There is in the museum of the Middlesex Hospital a specimen which displays a billiard ball impacted at the entrance to the larynx.

Small foreign bodies, especially pins and fish bones may stick in the fauces, the back of the tongue, the pyriform fossa or the tonsils. Pain aggravated by swallowing is the chief symptom but is not a reliable guide as the patient may refer unpleasant sensations to a point at some distance from the actual situation of the foreign body.

The whole pharynx including the nasopharynx and the larynx should therefore be searched thoroughly after spraying with a weak solution of cocaine before concluding that no foreign body is present. This is often the case as the disagreeable sensation caused by a slight

abrasion persists after the foreign body has passed onwards. Great care however is required not to overlook a fish bone which is difficult to see and may be imbedded with only a small part projecting. Slight hemorrhage or a small hematoma sometimes gives a clue. It is important to remove such foreign bodies as soon as possible as an acute inflammation of the pharynx may be caused. If the wall of the pharynx is perforated surgical emphysema may result and still worse cellulitis of the neck and mediastinitis or a parapharyngeal abscess which may cause hemorrhage from the great vessels. Endoscopic removal is usually preferred for foreign bodies in the laryngopharynx but those situated above the postcricoid portion may sometimes be removed by Mackenzie's angular laryngeal forceps guided by a mirror.

### FOREIGN BODIES IN THE OESOPHAGUS

A variety of foreign bodies impacted in the oesophagus is recorded in adults the common ones are tooth plates or bones (Fig. 210) and in children coins (especially halfpennies) or safety pins. Sometimes pieces of meat or fruit stones which normally would pass easily become impacted above a stricture so that the onset of dysphagia in cancer of the oesophagus is sometimes sudden.



FIG. 210  
A specimen showing a "merry thought" impacted in the oesophagus.

The majority of foreign bodies stick in the upper third of the oesophagus and a coin is nearly always seen by X rays opposite the top of the sternum lying in the coronal plane (Fig. 211). If the coin is lying vertically edge on in the antero-posterior plane it is probably in the trachea. A foreign body occasionally remains for long periods in the oesophagus without producing severe dysphagia or doing much harm but it is likely at some time to produce ulceration followed by mediastinitis perforation of the trachea or of a large vessel. Foreign bodies should therefore be removed without unnecessary delay but not as a rule without localization by X rays and no attempt should be made without suitable instruments.

The diagnosis is usually obvious from the history and X ray examination but some objects such as fish bones are non-opaque. Pledgets of cotton wool soaked with barium paste when swallowed often stick to a non-opaque object and thus mark its position.

In removing the foreign body by the oesophagoscope care is to be observed that the beak of the instrument does not glide past an object

The lymphatic drainage of the ring is wide in the neck via submaxillary jugulodigastric (tonsillar) and retropharyngeal glands but it finally reaches the inferior group of the deep cervical glands.

At the lower border of the cricoid cartilage opposite the 6th cervical vertebra the pharynx becomes continuous with the œsophagus which extends for 9 or 10 in. down to the 10th or 11th dorsal vertebra. The abdominal portion is about 1 in. in length. The distance from the teeth to the cardiac orifice is about 16 in. (40 cm.) but often rather more. The œsophagus is narrow (1) at its upper opening (2) where it is crossed by the aorta and the left bronchus and (3) at its passage through the diaphragm. It is at these situations that foreign bodies are apt to lodge and malignant disease to develop.

*Examination of the Pharynx and Œsophagus*—A reflecting mirror or headlight and a tongue depressor are necessary to examine the oropharynx. The condition of the palate teeth gums tongue and floor of the mouth should be noticed at the same time and also the movements of the soft palate. To expose the tonsils and detect pus concealed in the crypts a second tongue depressor of small size held in the other hand is useful. The nasopharynx should be surveyed with a small mirror. To examine the laryngopharynx the use of a laryngeal mirror is essential (see p. 408). The lowest part of the laryngopharynx often termed the "post-cricoid region," can only be visualised by endoscopy.

The cardinal symptom of œsophageal disorders is dysphagia usually of gradual onset. Unless the cause is revealed by examination of the mouth and pharynx which may show some obvious ulceration and paralysis the œsophagoscope should always be employed after preliminary radiography. The presence of an aneurysm compressing the œsophagus should always be excluded by physical examination and radiography before passing the œsophagoscope a procedure which must always be performed with the greatest care.

Blind bouginage should never be practised. Bougies should be used only for dilatation and then under open vision through the œsophagoscope.

### FOREIGN BODIES IN THE PHARYNX

Large foreign bodies in the laryngopharynx, such as a tooth plate a bone or a coin may lodge behind the larynx in the region of the cricoid and cause only pain and dysphagia until removed but a large piece of meat impacted over the entrance to the larynx will cause sudden asphyxia. Unless a foreign body causing asphyxia is hooked out with the finger or laryngotomy is performed at once the accident is immediately fatal. Consequently such specimens are common in museums. There is in the museum of the Middlesex Hospital a specimen which displays a billiard ball impacted at the entrance to the larynx.

Small foreign bodies especially pins and fish bones may stick in the fauces the back of the tongue the pyriform fossa or the tonsilla. Pain aggravated by swallowing is the chief symptom but is not a reliable guide as the patient may refer unpleasant sensations to a point at some distance from the actual situation of the foreign body.

The whole pharynx including the nasopharynx and the larynx should therefore be searched thoroughly after spraying with a weak solution of cocaine before concluding that no foreign body is present. This is often the case as the disagreeable sensation caused by a slight

abrasion persists after the foreign body has passed onwards. Great care however is required not to overlook a fish bone which is difficult to see and may be imbedded with only a small part projecting. Slight hæmorrhage or a small hæmatoma sometimes gives a clue. It is important to remove such foreign bodies as soon as possible as an acute inflammation of the pharynx may be caused. If the wall of the pharynx is perforated surgical emphysema may result and still worse cellulitis of the neck and mediastinitis or a parapharyngeal abscess which may cause hæmorrhage from the great vessels. Endoscopic removal is usually preferred for foreign bodies in the laryngopharynx but those situated above the postericoid portion may sometimes be removed by Mackenzie's angular laryngeal forceps guided by a mirror.

### FOREIGN BODIES IN THE OESOPHAGUS

A variety of foreign bodies impacted in the oesophagus is recorded in adults the common ones are tooth plates or bones (Fig 210) and in children coins (especially halfpennies) or safety pins. Sometimes pieces of meat or fruit stones which normally would pass easily become impacted above a stricture so that the onset of dysphagia in cancer of the oesophagus is sometimes sudden.



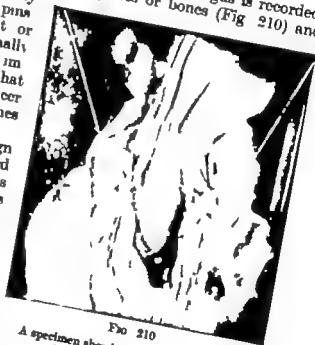

FIG 210  
A specimen showing a "merry thought" impacted in the oesophagus.

The majority of foreign bodies stick in the upper third of the oesophagus and a coin is nearly always seen by X rays opposite the top of the sternum lying in the coronal plane (Fig 211). If the coin is lying vertically edge on in the antero-posterior plane it is probably in the trachea. A foreign body occasionally remains for long periods in the oesophagus without producing severe dysphagia or doing much harm but it is likely at some time to produce ulceration followed by mediastinitis perforation of the trachea or of a large vessel. Foreign bodies should therefore be removed without unnecessary delay but not as a rule without localization by X rays and no attempt should be made without suitable instruments.

The diagnosis is usually obvious from the history and X ray examination but some objects such as fish bones are non-opaque. Pledgets of cotton wool soaked with barium paste when swallowed often stick to a non-opaque object and thus mark its position.

In removing the foreign body by the oesophagoscope care is to be observed that the beak of the instrument does not glide past an object

The lymphatic drainage of the ring is wide in the neck via submaxillary jugulodigastric (tonsillar) and retropharyngeal glands but it finally reaches the inferior group of the deep cervical glands.

At the lower border of the cricoid cartilage opposite the 6th cervical vertebra the pharynx becomes continuous with the œsophagus which extends for 9 or 10 in. down to the 10th or 11th dorsal vertebra. The abdominal portion is about 1 in. in length. The distance from the teeth to the cardiac orifice is about 16 in. (40 cm.) but often rather more. The œsophagus is narrow (1) at its upper opening (2) where it is crossed by the aorta and the left bronchus and (3) at its passage through the diaphragm. It is at these situations that foreign bodies are apt to lodge and malignant disease to develop.

*Examination of the Pharynx and Œsophagus*—A reflecting mirror or headlight and a tongue depressor are necessary to examine the oropharynx. The condition of the palate teeth gums tongue and floor of the mouth should be noticed at the same time and also the movements of the soft palate. To expose the tonsils and detect pus concealed in the crypts a second tongue depressor of small size held in the other hand is useful. The nasopharynx should be surveyed with a small mirror. To examine the laryngopharynx the use of a laryngeal mirror is essential (see p. 468). The lowest part of the laryngopharynx often termed the postcricoid region, can only be visualised by endoscopy.

The cardinal symptom of œsophageal disorders is dysphagia usually of gradual onset. Unless the cause is revealed by examination of the mouth and pharynx which may show some obvious ulceration and paralysis, the œsophagoscope should always be employed after preliminary radiography. The presence of an aneurysm compressing the œsophagus should always be excluded by physical examination and radiography before passing the œsophagoscope a procedure which must always be performed with the greatest care.

Blind bouginage should never be practised. Bougies should be used only for dilatation and then under open vision through the œsophagoscope.

### FOREIGN BODIES IN THE PHARYNX

Large foreign bodies in the laryngopharynx such as a tooth plate a bone or a coin, may lodge behind the larynx in the region of the cricoid and cause only pain and dysphagia until removed but a large piece of meat impacted over the entrance to the larynx will cause sudden asphyxia. Unless a foreign body causing asphyxia is hooked out with the finger or laryngotomy is performed at once the accident is immediately fatal. Consequently such specimens are common in museums. There is in the museum of the Middlesex Hospital a specimen which displays a billiard ball impacted at the entrance to the larynx.

Small foreign bodies, especially pins and fish bones may stick in the fauces the back of the tongue the pyriform fossa or the tonsils. Pain aggravated by swallowing is the chief symptom but is not a reliable guide as the patient may refer unpleasant sensations to a point at some distance from the actual situation of the foreign body.

The whole pharynx including the nasopharynx and the larynx, should therefore be searched thoroughly after spraying with a weak solution of cocaine before concluding that no foreign body is present. This is often the case as the disagreeable sensation caused by a slight

abrasion persists after the foreign body has passed onwards. Great care however is required not to overlook a fish bone which is difficult to see and may be imbedded with only a small part projecting. Slight hæmorrhage or a small hæmatoma sometimes gives a clue. It is important to remove such foreign bodies as soon as possible as an acute inflammation of the pharynx may be caused. If the wall of the pharynx is perforated surgical emphysema may result and still worse cellulitis of the neck and mediastinitis or a parapharyngeal abscess which may cause hæmorrhage from the great vessels. Endoscopic removal is usually preferred for foreign bodies in the laryngopharynx but those situated above the posterioroid portion may sometimes be removed by Mackenzie's angular laryngeal forceps guided by a mirror.

### FOREIGN BODIES IN THE OESOPHAGUS

A variety of foreign bodies impacted in the oesophagus is recorded. In adults the common ones are tooth plates or bones (Fig. 210) and in children coins (especially halfpennies) or safety pins. Sometimes pieces of meat or fruit stones, which normally would pass easily become impacted above a stricture so that the onset of dysphagia in cancer of the oesophagus is sometimes sudden.



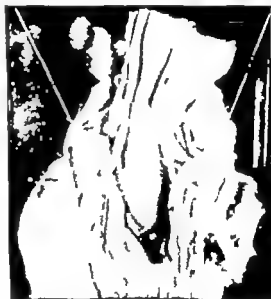

FIG. 210

A specimen showing a "merry thought" impacted in the oesophagus.

The majority of foreign bodies stick in the upper third of the oesophagus and a coin is nearly always seen by X rays opposite the top of the sternum lying in the coronal plane (Fig. 211). If the coin is lying vertically edge on in the antero-posterior plane it is probably in the trachea. A foreign body occasionally remains for long periods in the oesophagus without producing severe dysphagia or doing much harm but it is likely at some time to produce ulceration followed by mediastinitis perforation of the trachea or of a large vessel. Foreign bodies should therefore be removed without unnecessary delay but not as a rule without localisation by X rays, and no attempt should be made without suitable instruments.

The diagnosis is usually obvious from the history and X ray examination, but some objects such as fish bones are non-opaque. Pledgets of cotton wool soaked with barium paste when swallowed often stick to a non-opaque object and thus mark its position.

In removing the foreign body by the oesophagoscope care is to be observed that the beak of the instrument does not glide past an object



lying high up in the laryngopharynx or gullet. A small tube may also easily pass an object concealed in the folds of mucous membrane which would be opened out by a larger tube. Metallic objects may be so changed in appearance that they are not easily recognised or may be embedded in an inflammatory mass.

A foreign body such as a rabbit bone lying across the lumen should be seized by the tip and not near the middle so that it swings into the long axis of the gullet.



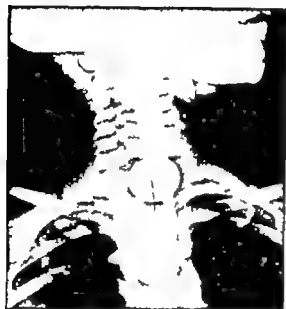

FIG 211

An X ray photograph of a halfpenny in the common situation in the oesophagus, i.e., opposite the top of the sternum.

The same applies to a tooth plate but if this is large it is sometimes necessary to divide it with endoscopic shears as it is an object very likely to lacerate the wall of the oesophagus. Special instruments have been designed for closing safety pins lying open with the point upwards but the best method is to protect the point with the end of the oesophagoscope and grasp the pin by the clasp. External oesophagotomy is very rarely necessary to extract a foreign body.

Perforation during oesophagoscopy usually results from attempting to push past the cricopharyngeus when it is in spasm. Occasionally the wall of the gullet may

be torn as the advancing edge of the oesophagoscope nips it against an osteophytic projection from a vertebral body. A tear is quickly followed by surgical emphysema in the base of the neck, subternal pain and backache. If antibiotics do not give relief quickly or the emphysema increases a cervical or if necessary a transthoracic exposure to repair the tear and drain the fascial spaces must be performed.

## DISEASES OF THE PHARYNX

### ACUTE PHARYNGITIS

Simple catarrhal pharyngitis is part of an ordinary coryza or of one of the infectious fevers or may accompany an attack of acute tonsillitis. The mucous membrane shows varying degrees of inflammatory swelling and congestion. There is usually an accompanying lymphadenitis. Streptococcal infection of the pharynx sometimes called acute septic pharyngitis presents far more acute and serious symptoms. The mucous membrane of the pharynx becomes swollen, purple and glazed while there is great enlargement of the uvula. In

severe cases sloughing of the tonsils and gangrene of the uvula follow. The oedema may spread down to the aryepiglottic folds and cause dyspnoea. It may extend to the neck and cause a diffuse brawny swelling (*Ludwig's Angina*) especially if the infection has its origin in dental sepsis. The patient is always gravely ill and may be delirious with a swinging temperature showing remissions accompanied by sweating. The breath is foetid and dysphagia is severe. The pulse is bounding and rapid but soon becomes feeble and the patient may succumb rapidly from exhaustion, or later from mediastinitis or pleurisy. The urine should always be examined for albumin and sugar and care is to be taken in making the diagnosis that the condition of the pharynx is not masking an attack of scarlet fever or diphtheria.

*Treatment*—Systemic penicillin is the remedy most often effective though occasionally organisms other than the streptococcus haemolyticus are found when another antibiotic may be indicated. Hot applications to the neck and spraying the pharynx with a weak adrenalin solution can be recommended as local treatment to reduce the oedema.

In *Ludwig's Angina* incisions in the neck may be required but they seldom reach a collection of pus. Tracheostomy is occasionally required for the relief of dyspnoea.

Streptococcal infection may produce a membranous pharyngitis indistinguishable from diphtheria and occasionally the appearance of Vincent's angina is membranous rather than ulcerative.

In *Agranulocytic Anaemia* a severe tonsillitis and pharyngitis going on to gangrene and sloughing are usually rapidly fatal. Blood examination shows a leucopenia with a relative lymphocytosis. Injections of pentnucleotide and liver extract to produce granulocytopenia are recommended. Blood transfusion is only temporarily effective. Vitamin B<sub>2</sub> (pyridoxine) 100 mg daily by injection is said to help.

The *Leukæmias* may produce a similar condition in the pharynx. Therefore bacteriological investigation should never be omitted in cases of severe pharyngitis and a blood count is often essential to establish a correct diagnosis.

*Vincent's Angina* is usually seen as an ulcer with a membranous exudate limited to the tonsil often secondary to a gingivitis round the teeth. Severe cases may be met with in debilitated subjects living in insanitary and crowded conditions when the ulceration may spread to involve the buccal surface of the cheek and pharynx. In the 1914-18 war many such cases were seen and termed trench mouth. Occasionally a cellulitis may spread down the neck to the mediastinum. The infection is caused by a symbiosis between the Gram negative fusiform bacillus of Vincent and a large spirillum which is also Gram negative.

The ulcer on the tonsil is irregular with sharply cut edges the floor being covered with a yellow membranous slough. It must be differentiated from that due to syphilis and from a somewhat similar type of shallow ulceration due to avitaminosis (B complex) which can often be relieved by nicotinic acid 150 mg daily.

*Treatment*—Penicillin is the method of choice but cure can be effected by injection of arsenic and bismuth. As soon as the infection is under control attention must be turned to the periodontal disease.

## GLANDULAR FEVER

### (Infective Mononucleosis)

Possibly due to a virus this disease presents as an acute and pyrexial inflammation of the cervical glands in children and young adults. In its anginous form a tonsillitis sometimes ulcerative and even membranous is present. However the adenitis is often disproportionate to the inflammation seen. Mononuclear cells in the blood may rise to 40 to 90 per cent of the total of white cells which is also raised. The diagnostic reaction of Paul and Bunnell depends upon the patient's serum agglutinating the red corpuscles of sheep. The condition may last several weeks. There is no specific treatment but the prognosis is good.

## DIPHTHERIA

The exotoxin of the Klebs-Loeffler bacillus causes local necrosis of the pharyngeal mucosa and false membrane formation which strips with difficulty. The grey or white membrane may appear first on the tonsil later spreading to the fauces and into the larynx. The temperature is not as high as in streptococcal infections. Cardiac failure, laryngeal obstruction, toxic nephritis and neuritis are possible complications. Treatment is by antitoxic serum supplemented by penicillin and absolute rest. Laryngeal obstruction demands tracheostomy.

## ACUTE TONSILLITIS

Acute tonsillitis is classified as follicular or parenchymatous according to the appearance of the inflamed tonsil. Acute inflammation is particularly liable to occur in the remnants left by imperfect removal, and in tonsils which are the site of chronic inflammation. In the follicular form the crypts become filled with desquamated epithelium, fibrin, pus cells and organisms forming white or grey dots on the tonsil. In the parenchymatous form the whole tonsil and the adjacent pharynx become swollen and infiltrated and an abscess may form in the substance of the tonsil.

The disease usually occurs in children and young adults. In children it may precede an attack of acute rheumatism so that removal of the tonsils slightly diminishes the frequency of primary attacks but the operation probably has no influence in preventing recurrences nor does it affect the incidence of endocarditis.

The specific fevers especially scarlet fever often begin with an acute attack of tonsillitis. The commonest causal organism is the streptococcus pyogenes but varieties of pneumococci and staphylococci are also found either pure or in mixed culture. In the epidemic streptococcal form the contagion may be carried by milk. The initial symptoms are malaise and anorexia, sometimes with a chill or even a definite rigor. The temperature rises to 102 or 104 F with corresponding increase in the rate of the pulse which is full and bounding. There is pain in the throat radiating to the ears and increasing difficulty in swallowing.

with much salivation. The illness usually lasts from four to eight days. It may be distinguished from diphtheria and Vincent's angina by bacteriological examination. Parenchymatous tonsillitis may indicate the onset of scarlet fever before the appearance of the rash. Mild cases must be distinguished from secondary syphilis.

The anginous type of glandular fever resembles severe tonsillitis. The cervical glands enlarge but there is both a relative and absolute lymphocytosis and the spleen may be enlarged.

**Treatment**—The systemic administration of penicillin provides the most effective means of treatment but salicylic acid and codeine are also required to relieve the pain. The former being most effective in the form of a suspension in mucilage. Pain may also be relieved by a paint containing 2 per cent of  $\beta$ -eucaine in glycerin. Gargles are useless and increase the pain but a compress to the neck, either hot or cold often gives relief. Junket, ice-cream, custard and thick soups are foods easily swallowed. If the disease is recurrent after eliminating such causes as dental sepsis or external sources of infection the tonsils should be removed but not until after an interval of two or more weeks and then under cover of penicillin therapy.

### QUINSY

The formation of a peritonsillar abscess or quinsy (Fig. 212) is usually unilateral and presents as a tense swelling on one side of the soft palate which bulges downwards and forwards the uvula becoming oedematous and pushed to one side. The abscess which lies outside the tonsil itself should be opened with sinus forceps introduced through a stab incision by a guarded knife at the most prominent point of the faucial swelling.

Much less commonly a quinsy presents behind the lower half of the tonsil. In this case there is some danger that the pus may track along the carotid sheath if the opening for drainage is not placed suitably. In such cases it may not be possible to reach the pus without removing the tonsil. This provides very free drainage and healing is rapid and simple. This method of immediate tonsillectomy has been advocated for all quinsies but is not acceptable to all surgeons. A rare but grave complication of quinsy is hemorrhage from erosion



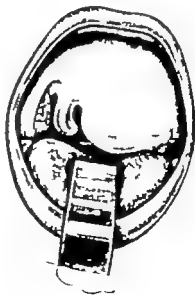

FIG. 212  
A peritonsillar abscess.

of one of the large vessels in the immediate neighbourhood. A non-ulcerating malignant neoplasm has not infrequently been misdiagnosed as a quinsy in older patients.

### RETROPHARYNGEAL ABSCESS

This is caused by suppuration in the glands of Henle situated between the posterior pharyngeal wall and the prevertebral aponeurosis. It usually occurs in children often as a complication of one of the infectious fevers. On rare occasions the pus tracks down from the mastoid process. The child suffers from dysphagia and dyspnoea due to the tongue falling back against the swelling which is not usually in the middle line but lies behind and below one tonsil. Palpation as well as inspection is important in diagnosis. If unrelieved the abscess may burst and flood the larynx and trachea with pus or track down into the posterior mediastinum. The child should be held on its side with the head down and the face turned rather downwards. The abscess may then be opened without an anæsthetic by a guarded knife or sinus forceps.

A chronic form of retropharyngeal abscess arises from tuberculous caries of the cervical spine producing the same symptoms of which the earliest may be nasal obstruction. To avoid septic infection such an abscess should be opened through an incision behind the sternomastoid. The anterior border of the muscle is exposed the carotid sheath with its contents is drawn forward and the position of the transverse processes defined before the abscess is opened. Large acute abscesses are always better opened by this route than by the internal

### CHRONIC PHARYNGITIS

This shows itself by a congestion of the mucous membrane over the soft palate fauces and uvula, which may be elongated. In the so called granular pharyngitis patches of hypertrophic lymphoid tissue occur on the posterior pharyngeal wall and behind the posterior faucial pillars. The symptoms are dryness tickling and cough. Local causes include preceding attacks of acute pharyngitis chronic tonsillitis nasal obstruction or the discharge from an accessory sinus of the nose. Excessive smoking the abuse of alcohol and dusty occupations are important factors. General conditions such as gout diabetes arteriosclerosis and cardiac disease also play a part. The condition frequently occurs in patients in whom the tonsils have been removed. Pathological conditions in the nose should be corrected and a simple alkaline nasal douche should be used regularly. Chronically infected tonsils require removal. An oily spray containing menthol to the pharynx and astringent lozenges are comforting. Particular care should be given to general hygiene including adequate rest and elimination. Hypertrophic lymphoid nodules in the pharyngeal mucosa are reduced by the galvanic cautery with good effect.

An atrophic form occurs in association with atrophic rhinitis and often involves the larynx. It is characterised by crust formation and extreme dryness of the throat.

A further and important form of pharyngitis is seen as a chronic inflammation and fissuring of the lower part of the pharynx (post cricoid region) and of the mouth of the oesophagus in connection with the *Syndrome of Patterson and Brown-Kelly* (*syn* Plummer Vinson syndrome). The cardinal features of this syndrome are a dysphagia and a microcytic hypochromic anæmia in middle-aged women. In addition there is usually a bald tongue fissuring of the angles of the mouth and spoon shaped nails (koilonychia). The administration of iron in large doses is indicated and the dilatation of a stricture if present. Continuous observation is essential as the condition is precancerous.

### CHRONIC TONSILLITIS

Enlargement or hypertrophy of the tonsils is sometimes regarded as synonymous with chronic inflammation but in fact size is no criterion of this. In many small children some hypertrophy of the tonsils appears to be a physiological necessity rather than a pathological reaction. In adults especially chronically infected tonsils may be small, flat and largely concealed by the pillars of the fauces. Pus can often be expressed from a crypt especially the crypta magna. In some cases a chronic abscess may form in the substance of the tonsil usually in a deep situation near the capsule. A deep crimson band of congestion along the anterior faucial pillar is suggestive of chronic infection of the tonsil and may be of significance when searching for a site of focal sepsis.

Collections of epithelial scales are frequently seen forming cheesy plugs in the crypts less often retention cysts of varying sizes are encountered. The latter do not necessarily imply a state of active infection.

A bad taste in the mouth and foul breath are other symptoms of chronic tonsillitis and there is often a reflex cough. Indigestion fatigue and a general state of ill health are accompaniments of which the patient may complain.

*Treatment*—Paints containing iodine or resorcin may be tried in adults and blocked crypts slit up with a small knife or the electric cauter. Penicillin lozenges are not always effective and often give rise to a glossitis. Unless there is some general contra-indication it is better to remove the tonsils especially if there is a history of recurrent acute tonsillitis quinsy or any pronounced cervical adenitis. In small children moderate hypertrophy or a single attack of tonsillitis is not sufficient reason for removal of the tonsils.

The removal of tonsillar lymphoid tissue at an early age may lead to local recurrence and to a compensatory hypertrophy elsewhere in the lymphogenic mucosa about the pharynx especially in the posterior wall of the oropharynx. The principal criteria for tonsilectomy are recurrent attacks of acute tonsillitis quinsy and the enlargement of the tonsillar glands situated below the angle of the mandible.

*The Removal of Tonsils*—In children up to about the age of 15 years tonsils may be satisfactorily removed by the guillotine and it is also possible in many adults. This operation requires an experienced operator and

trained team if a perfect removal is to be obtained consistently. To-day removal by dissection is generally preferred as it allows safe premedication and control of hæmorrhage occurring during the operation. When there is a history of quinsy the line of cleavage round the capsule may be difficult to define and may render the guillotine operation impossible.

Whichever method is employed it must entail the removal of the whole tonsil. In exceptional cases even when tonsillectomy has been complete lymphoid tissue reproduced from the base of the tongue may provide a target for the uninformed critic.

In children ethyl chloride anaesthesia is sufficient for the guillotine operation. The dissection method requires a general anaesthetic usually delivered through an intratracheal tube. Whatever the method used it should allow the cough reflex to be regained quickly after the cessation of the operation so as to minimise the possibility of the inhalation of blood. Local anaesthesia by novocaine injection into the fauces round each tonsil is not often employed in this country.

The commonest complications of tonsillectomy are hæmorrhage and the aspiration of blood. The correct position of the patient, the use of an electric sucker together with swabbing to clear the operative field and nasopharynx are routine measures to prevent blood being inhaled but the endotracheal tube cuffed or surrounded by a pack in the lower pharynx, is the greatest safeguard.

The artery most likely to bleed is the tonsillar branch of the facial which enters the posterior surface of the tonsil at about its middle. The descending palatine artery at the superior pole and the tonsillar branch of the lingual at the lower pole may also bleed. If these vessels do not retract and so stop bleeding they should be picked up and under-run with a ligature of unhardened catgut. Bleeding may also occur from a button-holed vein which cannot contract. The resultant persistent oozing may necessitate the obliteration of the tonsillar fossa by deep mattress sutures passed through the pillars. Primary hæmorrhage is either one which has been present during the operation and has continued and increased or one that has started within a few hours of the operation (reactionary).

Secondary hæmorrhage occurring some days usually six to eight after the operation is due to the separation of a slough or the softening of the clot in a vessel as the result of infection.

Non-operative methods of treatment include the removal of the clot from the tonsillar fossa and then packs soaked in adrenalin (1:1000) pressed into the fossa. If however the bleeding is not quickly controlled it is safer to ligature the bleeding vessel than to wait. When the volume of the pulse is poor and the rate is above 120 in adults and 160 in children any further hesitation to operate is inadvisable if active bleeding is still occurring. Blood transfusion is not often required. Morphine if used at all—especially in children—must be used with the greatest care in case the bleeding is masked.

Post-operative pain is much reduced if the faucial mucosa is carefully preserved. A suspension of aspirin in mucilage swallowed slowly before meals lessens the pain when eating. In adults systemic penicillin kept up for five days has reduced post-operative infection and so post-operative pain.

### KERATOSIS

Small white adherent excrescences are sometimes seen scattered over the tonsils. These stalk-shaped projections are formed by an abnormal proliferation of highly keratinised epithelial cells. They

occur not only on the faucial tonsils but also on the lingual tonsil and on the other parts of Waldeyer's ring. Unless this distribution is observed the appearance can easily be mistaken for follicular tonsillitis but there are no symptoms beyond slight discomfort or roughness in the throat. The patient is usually a young female. The exact etiology is not known.

No treatment is of any avail but the condition disappears spontaneously.

### THRUSH

White ulcers due to *oidium albicans* occur in the mouth and pharynx of infants and children but occasionally in adults who are seriously debilitated. They may be mistaken for a diphtheritic membrane.

*Treatment*—The application of a 1 per cent gentian violet solution is effective.

### HERPES OF THE PHARYNX

This occurs as herpes simplex or as a part of a zosteroticus syndrome when it is strictly unilateral and associated with cranial nerve palsies. A fatal pemphigus may first show itself as bullæ in the pharynx.

### TUBERCULOSIS OF THE PHARYNX

Tuberculous deposits without ulceration are found in about 4 per cent of all tonsils removed from children. These are unaccompanied by clinical signs of tuberculosis. Tuberculous ulceration in the pharynx is almost always secondary to pulmonary tuberculosis. It occurs much less frequently than laryngeal tuberculosis and usually heralds a rapidly fatal termination. Miliary tubercles become deposited in the mucous membrane and produce patches of ulceration. A single discrete tuberculous ulcer may result from the contact of infected sputum. This form of ulceration is very painful and causes much dysphagia. Applications of orthoform powder or cocaine may be necessary to allow the patient to eat. General treatment is similar to that of laryngeal tuberculosis (p. 474).

Lupus causes a more chronic form of ulceration, which may heal in one place while it spreads in another with the formation of the characteristic apple-jelly nodules. The contraction of the thin scar tissue causes much deformity of the soft palate and fauces. Sometimes the posterior wall of the pharynx only is affected. General treatment with calciferol 50 000 units t.d.s. (synthetic vitamin D) and streptomycin has provided a great advance in therapy, virtually displacing all others. Occasionally local therapy with the Kromayer light lamp or electro-coagulation is used in addition.

### SYPHILIS OF THE PHARYNX

The tonsil is said to be the commonest site of extragenital chancre. It appears as an indolent ulcer with marked enlargement of the glands at the angle of the jaw but the general inflammation of the



tonal may conceal the classical characters of the chancre. The unilateral situation distinguishes it from tonsillitis but if the possibility of the correct diagnosis is forgotten it may be mistaken for carcinoma Vincent's angina or a gumma. Examination of a scraping for the treponema pallidum is positive and later the appearance of a secondary rash will settle the diagnosis.

**Secondary Syphilis** shows itself by symmetrical crescents of erythema on the anterior pillars and velum palati. The tonsils are often enlarged at the same time. Mucous patches appear in any part of the pharynx. They are round or oval slightly raised and surrounded by a narrow inflammatory areola. The surface is covered by a thin opalescent membrane (snail track). They produce a sore throat and dysphagia and adenitis. The characteristic raw ham rash may be present on the body.

**Tertiary Syphilis** produces severe effects in the pharynx. A diffuse or circumscribed gumma may break down and produce a superficial serpiginous ulcer which is characteristic or deep ulceration with sharply cut edges and a yellow slough covering the base. This latter causes great destruction and healing is followed by gross scarring and deformity especially on the posterior pharyngeal wall and soft palate which may be perforated or become a mass of cicatricial tissue. Adhesion of the palate to the posterior pharyngeal wall may narrow or entirely obliterate the opening between the oropharynx and nasopharynx.

Dysphagia is the chief symptom but perforation of the palate produces also regurgitation through the nose and a nasal voice, while adhesions cause partial or complete nasal obstruction, sometimes with deafness. General treatment is of great importance but plastic operations for the restoration of a passage between the oropharynx and nasopharynx or attempts at dilatation give discouraging results.

### NERVOUS AFFECTIONS OF THE PHARYNX

In **globus hystericus** there is no visible change. The sensation of a lump rising in the throat is probably due to spasmodic contraction of the constrictor muscles.

**Nystagmus** of the pharynx may be due to disease of the central nervous system such as tabes dorsalis or to some local cause of reflex irritation. The soft palate moves up and down as often as sixty times a minute sometimes with a clicking sound. The vocal cords also are sometimes implicated. The lesion is said to be in the olive.

**Paralysis** of the pharynx may be caused by lesions in the central nervous system as in chronic bulbar paralysis vascular disease especially thrombosis of the posterior inferior cerebellar artery syringomyelia, disseminated sclerosis tabes and the bulbar form of acute poliomyelitis. Syphilitic meningitis and tumours in the cerebellopontine angle are other intracranial causes.

Outside the skull tumours extending from nasopharynx and from the neck may involve the nerves at their exit from the skull.

Paralysis may also be peripheral in origin from the toxins of

diphtheria and influenza or is sometimes an early symptom of myasthenia gravis.

If the paralysis is bilateral the soft palate hangs downwards and forwards and reflex movements cannot be elicited. The voice is nasal and there is nasal regurgitation of fluids on swallowing.

When the paralysis is unilateral the palate is drawn like a curtain towards the sound side while the paralysed half is lower and less arched.

If the constrictors are affected there is increasing difficulty in swallowing especially fluids. It should always be noticed at the same time whether there is paralysis of the vocal cords and tongue. The tongue deviates to the paralysed side on protrusion and fibrillation may be observed on the paralysed half.

### PHARYNGEAL POUCH

This arises as a small pouch in the posterior median line of the hypopharynx. It emerges between the oblique and transverse portions of the inferior constrictor muscle. Failure of co-ordinated relaxation of the transverse portion of the inferior constrictor (cricopharyngeus) during deglutition results in a herniation of the mucosa above it. It enlarges and sags downwards and becomes the direct continuation of the pharynx, the oesophageal opening lying concealed in front. As more and more food enters it the pressure on the back of the oesophagus increases and with it the dysphagia. The pouch may eventually sag down into the posterior mediastinum where radiography will display a characteristic retort-shaped shadow (Fig 214).

The majority of the patients are elderly men whose symptoms are long-standing dysphagia and regurgitation of undigested food. Sometimes a swelling which can be emptied by pressure appears in the neck after eating. Cough is caused by the overflow of liquids from the pouch and the patients become slowly emaciated. Occasionally malignant disease supervenes at the orifice.

*Treatment*—Relief may be obtained by washing out the decomposing food with a funnel and tube but removal of the pouch gives good

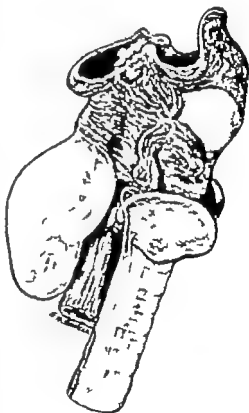

FIG. 214

A diverticulum or pouch of the pharynx.

results. This is performed in one stage under cover of prophylactic disinfection by penicillin. An oblique incision is made in the left side of the neck. The carotid sheath



FIG. 214

A semilateral view of a pharyngeal pouch shown by radiography

is retracted and the neck of the pouch which consists of thickened mucous membrane and connective tissue is displayed by rotating the larynx forwards after division of the middle thyroid veins and superior thyroid artery so as to expose the back of the pharynx. The pouch is drawn up but before its neck is divided the fibres of the oricopharyngeus are carefully incised by a vertical incision down to the mucosa. This is to prevent recurrence. After division of the neck the resultant opening is closed and Zenker's triangle obliterated by sutures. The patient is usually tube-fed for the next four to five days.

An endoscopic method of dividing the party wall between the lumen of the pharynx and

oesophagus and that of the pouch with diathermy is giving good results.

## TUMOURS OF THE OROPHARYNX AND LARYNGOPHARYNX

(Neoplasms of the nasopharynx are considered with those of the nose.)

### 1 THE OROPHARYNX

The tonsils, fauces, posterior oropharyngeal wall and back of tongue are the commonest sites of origin of tumours within the oropharynx. However, neoplasms from the nasopharynx, laryngopharynx and buccal cavity may encroach upon it.

(a) **Benign Tumours** are rare except for papillomata though any variety may occur. Papillomata are usually filiform, pedunculated and may be multiple. The margins of the soft palate and uvula, fauces and tonsil are the common sites. Cavernous and circoid hæmangiomas are encountered. If they require treatment the choice lies between electro-coagulation and sclerosing injections. Retention cysts are mostly seen in the tonsil and vallecula, the former contains inspissated pus or debris and the latter usually mucus. Simple incision is all that is required. Benign salivary gland tumours may arise in any part of the oropharynx but most often in the palate. These should always be shelled out as malignant change is likely to supervene.

(b) **Malignant Tumours**—(i) *Sarcoma*—Any form of this may occur but it is usually seen as lymphosarcoma and reticulosarcoma. It

usually causes enlargement of one tonsil and may be mistaken for a quinsy or simple tonsillar hypertrophy especially when the appropriate lymph nodes are enlarged. The bulky swelling however is painless, smooth and elastic. At first there is no ulceration. Diagnosis depends upon a biopsy. Treatment is by irradiation which includes the whole field of lymphatic drainage from the clavicle to the base of the skull.

(ii) *Carcinoma*—This is nearly always of the squamous type and attacks the fauces, soft palate, tonsil and pharyngeal wall. All grades of differentiation are seen. The lower part of the anterior pillar is said to be the commonest site of origin. From there induration and ulceration soon spread on to the tonsil and side of tongue to reach the buccal surface of the mandible. The glands at the angle of the jaw become enlarged early though not invariably. Discomfort and salivation are later associated with pain radiating to the ear. Dysphagia and hæmorrhage sometimes fatal follow. Treatment by irradiation with X rays or teluradium to the primary focus and any palpable glands is the method of choice though in the early stages diathermy excision of the primary focus is not difficult.

Secondary glands uncontrolled by irradiation can be removed by block dissection of the neck. When the tumour has become attached to the mandible the affected half of the bone including the condyle can sometimes be removed together with the tumour and lymphatic glands in an extended block dissection of the neck (monoblock dissection).

Lympho-epithelioma is regarded as a type of squamous carcinoma in which the epithelial cells and lymphocytes are intimately connected the latter filling up the spaces in the epithelial synctium. This tumour arises in the lymphatic structures of the pharynx and is highly sensitive to irradiation.

(iii) *Malignant Salivary Gland Tumours*—These often pursue a relatively slow course and metastasise late though this is not invariable. Removal is the best treatment as the tumours are not very radio sensitive.

## 2 THE LARYNGOPHARYNX

(a) *Benign Tumours*, as in the oropharynx are rare. Papillomata occur in the epilaryngeal region occasionally hæmangiomas are found in any part and may involve the larynx.

(b) *Malignant Tumours* are more common almost all being squamous-celled carcinomata. These growths are of the most sinister character and lead to great suffering.

Though many are situated on the external aspect of the larynx to comprise the extrinsic cancers of the larynx they are in fact growths of the food passages and have a very different symptomatology and natural history from those situated inside the larynx.

Cancers of the laryngopharynx may be grouped as follows —

- (i) Superior or epilaryngeal group situated around the margins of the larynx includes those on the suprahoid portion of the epiglottis, the aryepiglottic fold and arytenoid. Vallecular neoplasms may involve these structures by extension.

- (ii) Sinus pyriformis group—This is the commonest group and predominates in males
- (iii) Inferior or oesophageal group situated between the upper border of the cricoid cartilage above and the oesophageal opening below. In the posteroid space either the anterior (cricoid) or posterior (vertebral) wall may be the site of origin usually the former and a lateral or a downward spread into the oesophagus may occur. It is the second in incidence 90 per cent occurring in women

Cancer of the upper oesophagus causes symptoms similar to this group and can involve the laryngopharynx by upward extension

- (iv) Posterolateral group situated on the semicylindrical posterolateral segment of the laryngopharynx is unrelated to the larynx and sinus pyriformis. It extends from above the upper border of the cricoid to the level of the tip of the epiglottis and this group is the rarest

**Clinical Features of the Laryngopharyngeal Cancer**—The early symptoms are frequently so slight as to be disregarded and the ominous appearance of a cervical glandular metastasis may be the presenting feature. A pricking feeling or the sensation of something sticking in the throat may be the only indication of a sizeable neoplasm especially if situated in the pyriform fossa. The spitting up of blood may be a presenting sign.

Later pain radiating to the ear and jaw aggravated by swallowing ensues. Earache may be the sole symptom for months. A muffled quality of the voice characterises the superior group of tumours as these project into the pharynx over the larynx. Real hoarseness indicates encroachment on the glottis by direct extension or a paralysis of the recurrent laryngeal nerves as often occurs in the inferior group.

Dysphagia is a result of narrowing of the pharyngeal lumen and is usually the presenting symptom of the inferior group. Symptoms will also vary with the character of the growth which may be either infiltrating and ulcerative or proliferative and fungating.

Spread in the submucosal lymphatics up and down the pharynx often seen as discrete and widely separated nodules, renders assessment of the extent of the neoplasm difficult. Glandular involvement is sometimes early and often bilateral.

Progress of the disease is accompanied by an increase of pain, salivation and dysphagia and the development of a fixed mass of glands in the neck. Spread to the larynx adds dyspnoea and stridor to the wretched patient.

In women a particular clinical type of cancer appears in the mucosa on the back of the cricoid. This is often preceded by long history of dysphagia (Patterson and Brown Kelly syndrome).

**Diagnosis**—The use of the laryngoscope is essential and if the nature of the disease is suspected the diagnosis is usually easy. Confirmation is by biopsy. A barium swallow and soft tissue radiography assist in estimating the lower limit of the tumour if this is not visible on endoscopy.

In the inferior group only the upper edge of the neoplasm may be visible in the mirror or perhaps only an area of congestion on the back of the larynx above the growth. In men a pool of mucus at the entrance may be the only physical sign of a growth starting in the pyriform fossa below.

*Treatment*—The final outcome of any form of treatment of cancer of the laryngopharynx is exceedingly poor. The results seldom exceed 15 per cent for a five-year cure.

Radium therapy is always indicated if the carcinoma is an anaplastic one or if the growth is a lympho-epithelioma or sarcoma. Bilateral cervical metastases is also an indication. Surgery is preferred if necessary followed by irradiation, in the absence of the aforementioned contraindications.

Involvement of the larynx as in the *sinus pyriformis* and inferior groups necessitates its removal together with a part or whole segment of the pharynx (pharyngolaryngectomy).

Only rarely can the affected portion of the laryngopharynx be removed via a lateral transthyroid pharyngectomy so as to allow the larynx to remain.

Unilateral lymphatic gland metastases require removal at the same time as the pharyngeal operation by a monoblock dissection.

## DISEASES OF THE OESOPHAGUS

### CONGENITAL SHORTENING OF THE OESOPHAGUS

Some cases of dysphagia especially in children but also in older patients are explained by congenital shortening of the oesophagus which ends at the level of the 7th dorsal vertebra. The stomach is thus partly thoracic and there may be an associated diaphragmatic hernia (p. 612). There may be a stricture from chronic inflammatory changes at the junction of the short oesophagus and the thoracic stomach. The normal function of the cardia being in abeyance regurgitation of gastric juice into the oesophagus produces peptic ulceration a cause of severe pain. It has been suggested that the shortening of the oesophagus is due to insufficiency of sphincteric control at the hiatus which allows regurgitation of gastric juice and so causes peptic ulceration. This in turn produces spasm of the longitudinal fibres and so shortening of the oesophagus.

More probably it results from the stomach failing to descend from the thorax with the diaphragm. The stricture should be treated by dilatation under endoscopic vision. Postural treatment is also of help in preventing regurgitation of gastric juice. Persistent ulceration will demand a transpleural resection and anastomosis.

### ACQUIRICAL STENOSIS OF THE OESOPHAGUS

This is rarely the result of disease but it may follow ulceration caused by syphilis or scarlet fever and sometimes other fevers. It more commonly is due to swallowing corrosive fluids, whether by accident or with suicidal intent. Such strictures caused accidentally

are comparatively common in America and Eastern Europe. The stricture is apt to form where the fluid may be held in contact with the lining of the œsophagus : e. g. at the narrowing caused by the crossing of the left bronchus. The healing of the ulceration may however produce multiple strictures. If the stricture is impermeable jejunostomy is an urgent necessity. It will be possible later to excise the stricture by the left transpleural approach and bring the stomach up and anastomose it to the œsophageal stump. If the stricture is permeable it may be very gradually dilated by bougies passed through the œsophagoscope. Another method is to perform gastrostomy and give the patient a silk thread to swallow. The end of the thread is found in the stomach with the aid of a cystoscope and brought out through the gastrostomy. Graduated metal olives are threaded on the silk in groups of three on an endless chain which passed through the mouth down the gullet through the stricture out of the gastrostomy and after cleansing back into the mouth again. This treatment is prolonged but is capable of yielding satisfactory results. Early preventive treatment is the insertion of some soft indwelling tube before the eighth day as a railway line.

### DIVERTICULUM OF THE ŒSOPHAGUS

Traction diverticulum is usually situated near the bifurcation of the trachea where the left bronchus crosses the œsophagus and is caused by enlarged tracheobronchial glands becoming adherent to the wall of the œsophagus. The traction is caused by movements of respiration and deglutition.

Pulsion diverticulum is still more rare. Epiphrenic diverticulum occurs in the lower part of the œsophagus on the left side and is formed by a hernia of the mucous membrane through the longitudinal muscle fibres.

These conditions do not usually call for any treatment but excision of the diverticulum has been successful in a few cases.

### ŒSOPHAGECTASIA

This condition of the œsophagus is described also as achalasia or cardiospasm. The œsophagus is dilated and hypertrophied and is obstructed at the lower end (Fig. 215). The patients are usually but not invariably women and the disease progresses slowly for many years. The obstruction at the lower end is functional rather than mechanical. There is increasing dysphagia with emaciation and the dilated gullet contains undigested but decomposing food and liquids. There is occasional regurgitation. The œsophagus becomes lengthened and the dilatation affects chiefly the lower end so that instead of being spindle-shaped it usually becomes sigmoid. The mucous lining is inflamed and ulcerated with patches of leukoplakia and polypoid hyperplasia. Eventually carcinoma may supervene. There does not appear to be any localised hypertrophy of the circular fibres at the lower end of the œsophagus. Auerbach's plexus has been found to be

degenerated probably the result of the condition. Inco-ordination causing failure to relax rather than spasm (achalasia) has been suggested as the causal mechanism.

In addition phrenospasm on the view that the obstruction is at the diaphragm and not at the cardia and congenital malformation have been suggested as etiological factors but are improbable.

Radiographic examination after the administration of a barium meal shows enormous dilatation of the oesophagus, terminating in a funnel-shaped extremity passing to the left towards the cardia (Figs 216 and 217). The weight of the fluid may cause the lower part of the dilated gullet to sink below the level of the diaphragmatic opening.

On examination with the oesophagoscope a large quantity of turbid fluid is encountered and should be removed by suction. The oesophagoscope can



FIG. 15

A drawing illustrating oesophagectasia. The increase in length and the sigmoid bend are well seen.



FIG. 216

The X-ray appearance of an early stage of oesophagectasia.



FIG. 217

The X ray appearance of an advanced stage of oesophagectasia.



be passed into the cardia without difficulty. Relief can be given by washing out the œsophagus regularly with a funnel and tube. The usual treatment is repeated dilatation of the cardia orifice by means of a bougie containing mercury and this can be done regularly by the patient. Endoscopic dilatation with a hydrostatic bag frequently gives prolonged relief. Heller's operation is recommended for cases not responding to the above treatment. In this the muscular fibres at the lower end of the œsophagus are divided without encroaching on the mucous membrane on the same principle as in Ramstedt's operation on the pylorus (p. 624).



FIG. 218

The œsophagus from a case of œsophagectasia. A squamous-celled carcinoma has arisen in the dilated œsophagus.

### MALIGNANT DISEASES OF THE ŒSOPHAGUS

The most common cause of œsophageal obstruction is malignant disease. A squamous-celled carcinoma is the usual form (Fig. 218) but occasionally the lower end of the gullet is invaded by a carcinoma of the stomach or a spheroidal-celled carcinoma may develop in a nest of gastric mucosa in the lower œsophagus.

Sarcomatous forms are rare. Squamous carcinomata may appear in ulcerative, scirrhous or proliferative and fungating forms. Nearly a third of the cases have spread beyond the confines of the œsophagus when first seen the metastasis in the lymphatic glands being the commonest extension.

Direct spread to the pleura, trachea or left bronchus may occur. Hoarseness due to recurrent laryngeal nerve involvement is not uncommon when the upper third of the œsophagus is involved. Perforation of the aorta is rare.

The majority of patients are males and the middle and lower thirds of the gullet are the usual sites. In the upper third it is less common but in that situation it usually occurs in females.

In the absence of pronounced dysphagia, and if the thyroid gland has been invaded from behind primary carcinoma of the gland may be mistakenly diagnosed.

Painless dysphagia accompanied by rapid wasting is the only early symptom. The disease occasionally runs its course without causing dysphagia, ulceration of the growth maintaining the gullet patent.

A mass of glands at the root of the neck may be the first indication or there may be dyspepsia or cough or symptoms arising from the invasion of surrounding structures. Rarely a sudden complete oesophageal obstruction is the first symptom.

Examination by X ray before a screen may show slowing of the opaque fluid at the level of the aorta or obstruction at the cardia with filling of the oesophagus above or the passage through a stricture. An X ray photograph will usually demonstrate the situation and degree of stenosis. The length may be estimated by inverting the patient so that the fluid indicates the lower extremity of the stricture.



FIG. 219

Carcinoma of oesophagus at level of the aortic arch, as revealed by a barium swallow



FIG. 220

Carcinoma of the oesophagus at the cardiac end, as revealed by a barium swallow

There is little or no dilatation above a malignant stricture (Figs 219 and 220).

The diagnosis should be confirmed by oesophagoscopy and a portion of growth may be removed for microscopic examination. Bronchoscopy is also required to exclude involvement of the trachea and left bronchus.

*Treatment*—Whenever possible surgical removal of the growth should be undertaken. When the cervical oesophagus is affected a complete segment may be removed and the resultant gap bridged by a skin flap turned in from the neck so as to form a gutter which is closed later. If these high growths are invading the larynx this must be removed at the same time.

Growths of the thoracic oesophagus are approached by a left thoracotomy. If the growth is found to be operable the left cupola of the diaphragm is incised and the stomach completely mobilised. The oesophagus is freed and the dissection carried well above the

growth the gullet is divided at this level and also severed from the stomach which is brought up into the thorax and sutured to the upper end of the œsophagus.

Inoperable growths often respond well to X ray therapy for a time. Indeed impassable malignant strictures may yield so that normal feeding is restored for weeks or months. Eventually a gastrostomy will become necessary.

J F SIMPSON

## CHAPTER XXIII

### THE LARYNX

**SURGICAL ANATOMY**—The principal cartilages of the larynx are the thyroid and cricoid, which can be palpated on external examination of the neck. The notch in the upper border of the thyroid cartilage is easily felt even in a fat short neck and is often visible in males, so forming an unfailing landmark. The body of the hyoid bone lies above it but the great cornu on either side is more easily felt than the body. Palpation of the thyroid cartilage with the forefinger in the notch and the thumb and second finger on each wing gives a fair idea of the size of the larynx, which is smaller and softer in women than in men. It is also higher in women and partially concealed by the chin. Lateral movement on the pharynx and front of the spine normally produces a distinct click.

An interval occupied by the cricothyroid membrane separates the lower border of the thyroid from the ring of the cricoid cartilage which in adults is opposite the 6th cervical vertebra and rather higher in children. A lymphatic gland called after Poirier lies on the front of the cricothyroid membrane. Below the cricoid the cricotracheal membrane connects it to the trachea of which there are about seven or eight rings in the neck but its length in the neck depends on extension of the head whereby the trachea can be pulled up out of the thorax for an inch or more. The thyroid isthmus lies in front of the 3rd and 4th tracheal rings but it may cover a larger area. The whole length of the trachea which reaches to the 4th dorsal vertebra is about  $4\frac{1}{2}$  in. in the adult.

In ordinary quiet breathing the larynx scarcely moves but in laryngeal obstruction it is drawn forcibly down towards the thorax at each inspiration, this movement being accompanied by stridor. In tracheal stenosis the movement of the larynx is less and the stridor accompanies both inspiration and expiration.

Inspection with the laryngoscope should include many structures besides the vocal cords which bound the glottis. On the base of the tongue are the circumvallate papillae and the foramen cecum, the lymphoid follicles forming the lingual tonsils and the central and two lateral glosso-epiglottic folds. These connect the epiglottis with the base of the tongue and enclose the right and left vallicula on either side. The epiglottis slightly yellow from the underlying elastic fibrocartilage projects up behind the base of the tongue but it may curve backwards and overhang the entrance to the larynx. On either side the free border merges with the aryepiglottic folds which pass obliquely downwards and backwards to the tips of the arytenoids and enclose the cartilages of Wrisberg. The arytenoid cartilages articulate below with the cricoid cartilage on which they rotate so that the glottis opens and shuts. Their apices project upwards and backwards and support the cartilages of Santorini which are sometimes very prominent. The ventricular bands or false vocal cords are folds of mucous membrane lying above the true cords but farther apart so that normally the glottis is visible. Below and outside the ventricular bands are the ventricles of the larynx, the

openings of which lie between the true and false cords. The upward extension of the ventricle constitutes the sacculus. The vocal cords are formed by the upper free edge of the cricothyroid membrane (conus elasticus). A layer of dense fibrous tissue below the thin mucous membrane gives a white appearance to the cords. The subglottic region is narrow immediately below the cords but widens so that the upper rings of the trachea are often visible in the mirror as occasionally is its bifurcation.

The *laryngopharynx* lies behind the larynx and extends down to the lower border of the cricoid cartilage where it joins the œsophagus. Laterally the laryngopharynx shows a narrow gutter bounded internally by the aryepiglottic fold and externally by the thyroid ala leading down to the foramen pyriformis. This gutter is widened on phonation and it should be observed whether the pyriform sinus is being properly drained or whether the entrance is occupied by a pool of mucus or mucopus.

*Methods of Examination.*—Examination with the laryngeal mirror shows an image reversed in the anteroposterior direction and because the patient faces the examiner right hand structures are seen in the mirror on the examiner's left (Fig. 221).



FIG. 221

The larynx in normal quiet breathing as seen by laryngoscopy

The larger the mirror that can be used conveniently the better the view. The reflecting surface is warmed over a spirit lamp to prevent a cloud of moisture condensing on the glass the back of the mirror being rested on the cheek or the dorsum of the hand to avoid the risk of burning the palate of the patient. This is of particular importance if cocaine has been applied to abolish the pharyngeal reflex. The patient must raise the head open the mouth wide and protrude the tongue fully without holding the breath. The tongue is held with a tongue cloth between the thumb and second finger the first finger being used to raise the upper lip. The

laryngoscope is usually held in the right hand but it is wise to practice holding it in the left hand so that forceps can be used with the right hand while the patient holds his own tongue. The mirror is made to follow the curve of the tongue and then applied firmly to the soft palate and uvula. Using the soft palate as the fulcrum the various parts are brought into view by tipping the mirror. Steady pressure without touching other structures does not excite the pharyngeal reflex but if the pharynx is very irritable a little 5 per cent cocaine may be applied to the palate. This is rarely necessary if the examination is not made too soon after a meal.

If only the posterior part of the larynx is brought into view the patient must say "eh" which raises the epiglottis and improves the view. If the anterior part of the larynx is still not visible a high note "ee" must be sounded whereby the epiglottis is raised to the utmost and the anterior commissure is seen. This phonation will show whether the cords adduct normally to the middle line. To test abduction the cords should first be made to adduct then on drawing a breath the cords abduct to the full extent and if either or both are fixed the position is noted. The most careful manipulation is unpleasant to the patient and it is better to make several short examinations with intervals for rest than to keep the mirror in position too long at one time (Fig. 222).

Direct examination of the larynx with a tube spatula is essential for laryngoscopy in small children and is now generally used for intralaryngeal operations though these can often be performed by the indirect method.

with a mirror. The best model is that of Chevalier Jackson which is illuminated by a small lamp at the distal end or Negus' modification in which one bulb is inserted into each side of the tube. This system focuses a beam at a point just distal to the end of the tube. The patient lies on the back with shoulders raised and head supported by an assistant. Alternatively a specially moulded block designed to straighten the cervico-dorsal convexity of the spine and extend the occipito-atlantal joint can replace the assistant. Such a support made in several sizes prevents the usual fault of over extension of the head and neck. A general anaesthetic may be used but is not necessary unless the patient is intolerant and an injection of scopolamine

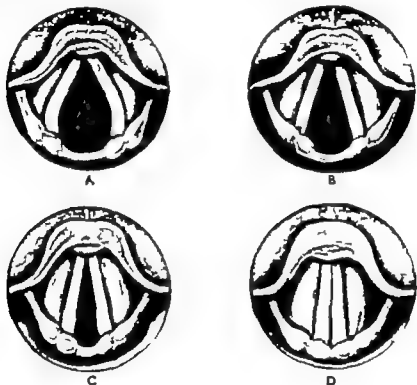

FIG. 222

Laryngoscopic views of the normal larynx in (A) deep inspiration, (B) quiet breathing, (C) death and (D) phonation.

(Ballenger.)

or hyoscine one hour beforehand is usually sufficient. In either case 5 per cent cocaine must be applied to the back of the tongue, the epiglottis, the lower pharynx and larynx to abolish spasm and reflexes. This and an injection of pentothal are an efficient combination. An effective method of cocainisation is to place a swab on a long carrier into each pyriform fossa and hold it firmly there for thirty seconds against the superior laryngeal nerve as it perforates the thyrohyoid membrane. The area of distribution is soon rendered anaesthetic. Cocaine should not be used in children but a general anaesthetic is permissible. The injection of relaxants must only be used when facilities for inflating the lungs are at hand.

The laryngoscope or tube spatula held in the left hand is introduced until the epiglottis comes into view. The beak must not be allowed to go too far into the deep pharynx otherwise all landmarks are lost but it is passed just over the epiglottis and then tilted so as to push the epiglottis

forwards and expose the larynx. The right hand is thus left free to remove a small tumour or a piece of tissue for microscopic examination.

For examination of the trachea or bronchus a longer tube passed through the glottis is necessary.

The passage of the bronchoscope is facilitated if a laryngeal spatula of the Jackson type is first introduced to show the glottis. The bronchoscope is then passed through this and onwards between the cords as they open during inspiration. The spatula is then removed.

Occasionally, in the case of real dyspnoea the instrument may have to be pushed carefully through the glottis. Secretion should be cleared by a suction tube and the bronchoscope advanced under direct vision only. Before attempting to pass the instrument into either main bronchus the carina must be identified keeping in mind that the right bronchus is the continuation of the trachea, and that the left is endoscopically a lateral branch. To enter either main bronchus the head of the patient must be moved a little towards the opposite side.

To avoid subglottic oedema from pressure on the larynx it is necessary in swinging the bronchoscope to one side to keep the fulcrum at the thoracic aperture and not at the level of the larynx and in children to avoid using too large a bronchoscope. By passing the instrument down the main bronchus the openings of the secondary bronchi can be identified. On the right the orifice of the upper lobe bronchus can be recognised but its lumen can be examined only through a retrograde bronchoscopic telescope an instrument fashioned on the principle of the cystoscope and introduced through the bronchoscope.

### CONGENITAL DEFORMITIES OF THE LARYNX

These are uncommon but include a *laryngocoele* which is an enlargement of the laryngeal sacculæ and is sometimes cystic in the anterior commissure and the condition of the glottis causing *congenital laryngeal stridor*. In the last there is an infolding of the edges of the epiglottis and approximation of the aryepiglottic folds so that a slit like aperture exists. The margins of this vibrate to give an inspiratory stridor which usually disappears in the second year as the epiglottis unfolds. A shortening of the lower jaw is usually associated with the condition.

### FOREIGN BODIES IN THE LARYNX

A large foreign body impacted in the larynx is likely to cause sudden death from asphyxia but if the opportunity is offered an immediate laryngotomy or tracheostomy would be indicated (Fig 223).

Small foreign bodies, such as a pin or popcorn type of cereal product, cause sudden pain cough and loss of voice. Even in this case spasm of the vocal cords may have an immediately fatal effect. However most small bodies when inhaled pass quickly into the trachea or bronchi. Sometimes one may lodge in the vallecula or pyriform fossa without serious symptoms for long periods but inflammatory oedema and abscess of the larynx may follow.

*Treatment*—Tracheostomy may be necessary to relieve dyspnoea before removal is undertaken by direct laryngoscopy with straight

forceps. The need may arise during an attempt at removal so that the necessary instruments should be ready. The foreign body must be firmly grasped in the forceps before any attempt is made to withdraw it, otherwise it may slip and fall down into the trachea or a bronchus. The larynx may be injured in large open wounds of the neck by small penetrating wounds as caused by bullets (see p. 378) or as the result of contusions with fracture of the cartilages usually the thyroid.

**Oedema.** Extravasation of blood or surgical emphysema may cause urgent dyspnoea and demand tracheostomy under local anaesthesia. Cessation of feeding by the mouth is essential. The inhalation of steam by sucking the spout of a boiling kettle causing laryngeal oedema is occasionally met with in children.



FIG. 223

Block of food impacted in the larynx causing sudden death.

### INFECTIONS OF THE LARYNX

**ACUTE LARYNGITIS.**—Acute inflammation of the larynx commonly follows a head cold, influenza or the specific fevers and is often associated with bronchitis and tracheitis. The vocal cords become swollen and injected; in severe cases their movements may be impaired and there is transient hoarseness or even complete loss of voice. Occasionally submucous hæmorrhages occur which may either absorb or later organise into small fibrous tumours. The best treatment is rest of the voice and an inhalation of steam containing *fractional* CO<sub>2</sub>. In children it may cause severe attacks of dyspnoea at night (croup or laryngitis stridulosa) and has then to be distinguished from diphtheritic or membranous laryngitis and from the spasm of laryngismus stridulus which occurs in rickets. In this last condition the voice and breathing are normal between the attacks of dyspnoea which may be accompanied by tetany (carpopedal spasm).

A severe form of acute laryngitis is caused by infection with the *Streptococcus pyogenes* from the teeth, mouth or pharynx. The onset is often sudden with fever, the mucous membranes becoming much swollen. The epiglottis and loose tissue of the aryepiglottic folds swell rapidly and dyspnoea is more liable to be caused at this level than by swelling of the cords so that the term *oedema of the glottis* is misleading. Any collection of pus such as a quinsy must be opened and if the



breathing is seriously embarrassed tracheostomy performed before the patient becomes exhausted by dyspnoea and general intoxication either of which may be fatal. Antibiotics should be given in full doses.

This type of septic laryngitis which may also be associated with typhoid smallpox diphtheria erysipelas or pneumonia may lead to perichondritis. The cricoid is the cartilage most liable to be affected but the thyroid and arytenoids do not always escape. The inflammation may go on to suppuration causing necrosis and exfoliation of the cartilages and the formation of sinuses with much deformity and stenosis of the larynx. Pus should be evacuated by incision as soon as it becomes localised and fragments of cartilage removed but the vocal cords are liable to become fixed by ankylosis of the crico-arytenoid joints and tracheostomy is almost inevitable.

Chronic perichondritis with similar results is secondary to syphilis tuberculosis or malignant disease especially the last, and is sometimes seen in the form of radionecrosis following excessive radiation. permanent tracheostomy is required.

Membranous laryngitis which occurs in children is usually diphtheritic occasionally streptococcal and rarely due to caustics. The membrane is usually present also in the pharynx but the diagnosis of diphtheria may be difficult if it exists only in the larynx from which it spreads down the trachea. Examination by the direct method is required in this case to establish the diagnosis. If diphtheria is suspected treatment by antitoxin should be given in addition to penicillin.

Increasing dyspnoea is an indication for tracheostomy which should not be delayed until the condition of the patient usually a child is grave.

**CHRONIC LARYNGITIS**—This results from repeated attacks of acute inflammation but important predisposing causes are mouth breathing from nasal obstruction chronic nasal sinusitis and paradental infection. Other factors are abuse of the voice combined with faulty production direct irritation sometimes occupational but commonly from excessive smoking some general disorders amongst which is gout.

Alteration in the voice may be slight but it is usually hoarse and the singing voice may be lost. There is excessive secretion from the larynx and cough. In severe cases with pronounced local changes the diagnosis may have to be made from tuberculosis syphilis and malignant disease. Hyperemia and hyperplasia are rarely unilateral as in the early stages of these diseases. In a localised form the changes may occur at the junction of the anterior and middle thirds of the cords as singer's nodules. These are seen chiefly in female singers and school teachers and are best treated by lessons in voice production so that abnormal strains on the cords by forcing the voice are eliminated. In resistant cases they may be destroyed endoscopically by fulguration.

Atrophic laryngitis in which the larynx is lined with foul green crusts is almost invariably associated with atrophic rhinitis (ozena) but it may occur independently and even spread down the trachea.

Pachydermia of the larynx is a hypertrophic condition of both the epithelium and sub-epithelial tissues mainly affecting the posterior

half of the cords and interarytenoid region. In some cases the outgrowth on one side commonly fits into a corresponding depression on the summit of the opposite one so that the cords can almost meet in spite of these excrescences. Gout is often associated with the pachydermia.

Leucoplakia seen as a white patch on the cords may take the form of a hyperkeratosis of the superficial layers which must be regarded as precancerous and so kept under regular observation.

### TUBERCULOSIS OF THE LARYNX

This is so rarely primary that it should always be regarded as a complication of phthisis. Occasionally the laryngeal symptoms may be the first manifestation but later an X ray examination and the presence of tubercle bacilli in the sputum will reveal the presence of the primary lesion in the lung.

In most cases the larynx becomes infected from the sputum through either slight abrasions or possibly the unbroken mucous membrane but a persistent laryngeal catarrh is frequently the forerunner of a definite deposit of tubercle.

The bacilli thus reach the lymphatics where the disease starts and whence it spreads in the larynx. There is therefore a predilection for it to attack the neighbourhood of the posterior commissure the part most richly supplied with lymphatics. In some cases the path of infection from the lung to the larynx may be by the lymphatics and not by the sputum.

In the last twenty years the disease has diminished in frequency both absolutely and in relation to pulmonary tuberculosis by about one half. This is shown both from clinical records of early cases and by post-mortem observation on cases of phthisis. It occurs now in about 2 per cent of early and about 30 per cent of advanced cases. The age incidence corresponds to that of phthisis but senile tuberculosis of the larynx is not uncommon and may be mistaken for malignant disease. The tongue remains the commonest site for tuberculosis in the mouth and throat.

In early cases the interarytenoid fold is most commonly attacked in the form of a deposit which may be raised into a peak by the compression of the arytenoids during phonation or of an irregular indolent ulcer. The posterior laryngeal wall immediately above and behind the vocal process of the arytenoid is also a frequent site for the deposit of early tubercle. Such a lesion may be unilateral or more advanced on one side. The central and posterior thirds of the vocal cords are the next most frequent sites. The cord becomes pink losing its lustre and tension and an indolent shallow ulcer appears. A more extensive stage of this ulceration produces a mouse nibbled appearance of the vocal cords. These are the three areas commonly affected early. Much more rarely the epiglottis the arypiglottic folds and the ventricular bands may be the primary site in the larynx the incidence being about equal among these areas. The cases thus tend to fall into an intrinsic and an extrinsic group. At the stage in which the disease

is confined to the interior of the larynx which is favourable for treatment there may be no local symptoms or only a husky voice. In the more advanced stages the extrinsic parts of the larynx show a pale translucent swelling of the mucous membrane. The surface over the arytenoids and the aryepiglottic folds becomes pyriform on one or both sides. The swelling of the epiglottis is described as turban-shaped and it may hide the interior of the larynx from view. Finally deep ulceration may cause destruction of the epiglottis and perichondritis of the arytenoid cartilages or rarely of the thyroid or cricoid.

This perichondritis is occasionally localised to the neighbourhood of a crico arytenoid joint, which becomes ankylosed with fixation of the corresponding vocal cord.

In the later stages pain and difficulty in swallowing are the most serious symptoms accompanied by cough and expectoration. The voice becomes weak and husky but functional loss of voice is rather a symptom of phthisis and occurs without local changes in the larynx. Dyspnoea is rare but subglottic oedema extensive supraglottic swelling or perichondritis occasionally call for tracheotomy.

The diagnosis has to be made from syphilis, cancer and occasionally from pachydermia. Rarely aspergillosis causes an ulceration around the glottis indistinguishable in appearance from tuberculosis.

In early cases the prognosis now is less unfavourable than in the last century when the disease was almost invariably fatal. Recovery is now possible in over 30 per cent of cases but the outlook depends largely on the condition of the lungs. Advanced cases are still almost hopeless.

*Treatment*—The treatment of the pulmonary lesion together with the maintenance of complete silence to rest the larynx is essential and this can be followed only in a sanatorium. Recently streptomycin given parenterally together with sodium salt of para-amino-salicylic acid by mouth has produced good results as far as the laryngeal lesion is concerned but the effect on the pulmonary lesion is disappointing especially where there is cavitation. The older methods of local treatment including applications of the electric cauter and amputation of the epiglottis will probably fall into further disuse. In advanced cases a linctus of morphia or heroin is necessary for the cough and lozenges or insufflations of orthoform or anaesthesin to relieve painful ulcerations. Alcohol injections of the superior laryngeal nerve will alleviate dysphagia but tube feeding may be necessary.

### SYPHILIS OF THE LARYNX

*Primary sores* are reported to have been observed on the edge of the epiglottis and even on the left false cord, but in such unusual situations the disease is not likely to be recognised before the appearance of secondary manifestations.

*Secondary syphilis* commonly shows itself in the larynx as an erythema. The vocal cords have a mottled appearance. Mucous patches on the epiglottis, aryepiglottic folds or vocal cords are less common appear later and are evanescent. They may be followed by

superficial ulceration which is a rare and a late manifestation of the secondary stage. The only local treatment required is an inhalation of benzoin vapour.

In the *tertiary stage* laryngeal syphilis may have very serious effects. (1) A diffuse gummatous infiltration may affect the epiglottis, the arytenoid eminences or the false cords. The colour is deep red or purple with sometimes a yellow spot which indicates an area of softening. A circumscribed gumma appearing as a definite tumour in the same situations is rare and multiple nodular gummata rarer still. (2) The commonest manifestation of tertiary syphilis is deep ulceration supervening on a gumma. The ulcer takes the form of a crater with sharp punched out edges and a congested areola. The base is grey and sloughy. (3) Gummatous perichondritis attacks the thyroid cartilage chiefly causing much swelling inside the larynx and narrowing of the glottis with dyspnoea. Any of the other cartilages may be attacked with the formation and exfoliation of a sequestrum. (4) The larynx may be much distorted by scars and adhesions after healing. The epiglottis may be destroyed and the vocal cords united by cicatricial webs. There may be subglottic stenosis or stenosis of the trachea and the crico-arytenoid joints may become ankylosed.

The *symptoms* correspond to the various pathological conditions. There may be only hoarseness but the voice is strong and rauous. Ulceration of the extrinsic regions causes pain and dysphagia, stenosis, dyspnoea and stridor worse at night.

*Diagnosis* may have to be made from tuberculosis and malignant disease. Tertiary syphilis affecting a vocal cord may be indistinguishable in appearance from a carcinoma.

Examination of the chest and sputum, the Wassermann test and sometimes removal of a piece for microscopic examination are necessary.

*General treatment* is essential and penicillin has now replaced the older methods of treatment. Tracheostomy may be necessary to relieve dyspnoea from increasing stenosis of the glottis but the need may sometimes be averted by prompt anti-syphilitic treatment if the patient is kept in bed. The stenosis does not respond well to dilatation and the tracheostomy cannula may have to be worn permanently if anti-syphilitic treatment does not prove effective.

### PARALYSIS OF THE LARYNX

The intrinsic muscles of the larynx are all supplied by the recurrent laryngeal nerve except the cricothyroid muscle which is innervated by the external branch of the superior laryngeal nerve.

The intrinsic laryngeal muscles act as (a) adductors (b) tensors and (c) abductors of the vocal cords.

The positions of the vocal cords may be summarised as follows —

- 1 The position of extreme abduction as in deep inspiration (Fig 222 A)
- 2 The position of moderate abduction as in quiet respiration (Fig 222 B)
- 3 The median position (midline) as in phonation (Fig 222 D)

- 4 The paramedian position in which the cords lie slightly outside the midline (Fig 224) This is assumed in a strong whisper or in paralysis of the recurrent laryngeal nerve
- 5 The cadaveric position in which the cords lie slackly in a position between that of moderate abduction and the paramedian position (Fig 222 c) This is assumed when *all* the muscles of the larynx including the cricothyroid are paralysed and occurs after death

**Recurrent Laryngeal Nerve Paralysis.**—Although the recurrent laryngeal nerves supply both the abductors and adductors, pressure or progressive lesions of the trunk or bulbar centre of the nerve are



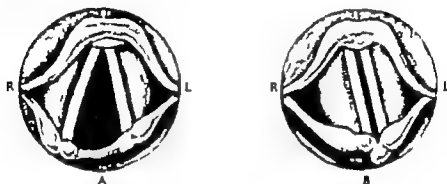

FIG 224

Complete paralysis of the left recurrent nerve. Position of the vocal cords on (A) inspiration and (B) phonation.

said to produce first a paralysis of the abductors which is later followed by that of the adductors (Semon's law)

Negus suggests this may be explained by the greater resistance of the phylogenetically older sphincteric (adductor) mechanism over the more recent and therefore more vulnerable dilator (abductor) one

However it may be that this greater susceptibility of the nerve fibres supplying the abductor muscles is only an apparent one owing to the effect of a still functioning cricothyroid muscle exerting an adducting action Later position and fixation are determined by fibrotic contraction in the cord and around the crico-arytenoid joint.

**BILATERAL PARALYSIS**—This is much less common than unilateral paralysis Causes in the brain stem include tabes, syringobulbia and bulbar paralysis Chronic bulbar paralysis however is more likely to affect the tongue and hyoid muscles

Malignant disease in the thyroid gland laryngopharynx, upper œsophagus and lymphatic glands may involve the recurrent or vagus trunks bilaterally

Peripheral and toxic causes are scarlet fever influenza diphtheria, pneumonia and lead poisoning Some cases are presumably due to a toxin, possibly of virus origin acting centrally and such may form the group of idiopathic paralyses Fortunately these are usually unilateral

It occurs as a rare sequela to operations on the thyroid gland either immediately or after an interval of several weeks.

The chief symptom of bilateral paralysis is dyspnoea worse on exertion due to the cords being sucked towards the midline during inspiration so that stridor occurs (Fig. 225 A).

If the onset of the paralysis is gradual the dyspnoea is less. On expiration the cords are blown apart (Fig. 225 B) and the voice may not be greatly affected.

Treatment is required to relieve dyspnoea. When the condition is due to some fatal disease e.g. a neoplasm a palliative tracheostomy suffices. The use of a flap valve in the tube allows the patient to speak. When the condition affects an active patient as after thyroidectomy

FIG. 225.

Bilateral abductor paralysis. Position of the vocal cords on (A) inspiration and (B) forced expiration.

the operation of extralaryngeal arytenoidectomy (Woodman's operation) will relieve the dyspnoea by enlarging the glottis and still retain a rough but useful voice. In this operation the thyroid ala is retracted and the arytenoid cartilage is extracted by submucous dissection. A suture passing through the posterior end of the cord and round the inferior corner of the thyroid cartilage fixes the cord in a moderate degree of abduction. A tracheostomy is required for at least a week after operation.

**UNILATERAL PARALYSIS**—This is much more frequent than the bilateral type and is more often seen on the left side as the intra-thoracic course of the left nerve presents additional hazards.

The causes are similar to the bilateral type but in addition carcinoma of the bronchus and oesophagus and their metastases are common causes of left recurrent nerve paralysis. An aneurysm of the arch of the aorta will cause paralysis by stretching the left nerve. The right nerve may be affected by tuberculous lesions of the right dome of the pleura and more rarely by subclavian and innominate aneurysms. The paralysed cord assumes a paramedial position and is at a lower level than the normal one. The arytenoid cartilage may sometimes tilt forwards and the aryepiglottic fold with the contained cartilage of Wrisberg fall inwards; the resulting arytenoid mound may be mistaken for an inflammatory or neoplastic swelling. On phonation the healthy cord crosses the midline to approximate the

paralysed one. There will be hoarseness until the active cord has made the compensatory action efficient. If the paralysis is gradual hoarseness may not occur.

No treatment is necessary for unilateral paralysis *per se*. The idiopathic type of paralysis sometimes recovers spontaneously.

**Associated Paralysis**—Combined recurrent and superior laryngeal paralysis results in the cords lying in the cadaveric position and may be accompanied by anaesthesia of the larynx above the vocal cords. It may be necessary to prevent food entering the larynx by employing a feeding tube.

A number of associated paralyses are described in which the last four cranial nerves are concerned. A variety of syndromes are described of which the best known is that of Hughlings Jackson. In this there is associated paralysis of the larynx, palate, tongue and sternomastoid and trapezius muscles indicating the presence of an intracranial lesion or one near the point of exit from the cranium of the vagus, spinal accessory and hypoglossal nerves.

It is more important to classify these syndromes according to the level of the causative lesion than to know their names.

An important situation is at the level of the jugular foramen where the ninth, tenth, eleventh, twelfth and sympathetic may all be involved. The last is shown by narrowing of the pupil and enophthalmos (Horner's syndrome).

The cortical centres act bilaterally so that laryngeal paralysis unless functional is not produced by unilateral cortical lesions.

**Functional Laryngeal Paralysis**.—This is usually seen in young women and sometimes accompanies or follows an attack of acute laryngitis. Both the cords fail to adduct properly on phonation and there is also a lack of tension which makes the cord edges concave. They usually fail to meet or if they do they immediately fly apart. Although unable to phonate the patient can cough naturally.

*General treatment* is more important than local. The aid of the psychiatrist is usually required to rectify the underlying psychological disturbance. Lessons in voice production and proper breathing may be necessary.

## TUMOURS OF THE LARYNX

**Innocent Tumours** of the larynx are comparatively rare. The most common are papilloma and fibroma. Many benign tumours termed a fibroma or a simple polypus are in fact organised inflammatory lesions and not true neoplasms. Such are usually attached to the free margin of the anterior or middle third of the vocal cord and sometimes undergo cystic or hæmorrhagic changes. Prolapse of the swollen mucosa of the laryngeal ventricle may stimulate a tumour. Lipoma, angioma, chondroma, adenoma and myxoma are very rare.

**PAPILLOMA** (Fig. 226) is usually single but in children may be multiple. The growths are then situated on the cords and ventricular bands and sometimes extend below the cords and even to the trachea but not upwards beyond the epiglottis. The growth is warty and varies in colour from white to pink or red and is usually but not invariably

**pedunculated** A single growth may attain large size in an adult. **Hoarseness** is the only symptom unless the tumour is large or multiple when dyspnoea and stridor may result. A true **FIBROMA** is always single and often pedunculated. It is generally attached to the upper surface of the middle or anterior third of the vocal cord and may become quite large.

**ANGIOMA** occurs on the cords and also on any part of the mucosa in the neighbourhood. It is an occasional cause of hæmoptysis.

Innocent growths are best removed with laryngeal forceps by the direct method using an endoscopic tube. In children dyspnoea may call for tracheostomy after which papillomatous tumours sometimes disappear spontaneously. Chondroma of the cricoid or lipoma may also call for this before removal by laryngofissure. Angioma may be treated by the electric cautery to check hæmorrhage but will require for its removal laryngofissure or very rarely lateral pharyngotomy depending on the situation. Irradiation by X rays is sometimes used for the treatment of multiple papillomata but care must be taken to avoid the danger of cartilaginous radio-necrosis especially in children.

**Malignant Tumours** of the larynx are relatively uncommon as they account for only about 2 per cent of the total incidence of cancer. They are ten times more common in men than in women and are occasionally seen in quite young people. They are occasionally an etiological factor. They are

Squamous-celled carcinoma is far more common than any other variety but the basal-celled type occurs in 2 per cent of cases while papillary carcinoma and adenocarcinoma are still less common. Sarcoma and hæmangio-endothelioma are also rarely encountered. Metastatic deposits are extremely unusual but hypernephroma has been observed in the larynx. Laryngeal tumours only occasionally cause metastatic growths in other organs.

Laryngeal carcinoma arises from the vocal cords, the ventricular bands, within the ventricle and in the subglottic space. It grows on the anterior or middle portions of the vocal cord and spreads slowly along its length. The cervical glands are involved late as the cords possess few lymphatic vessels.



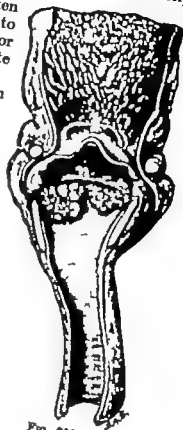

FIG. 226  
Papilloma of the larynx in a child.



FIG. 227  
Laryngoscopic appearance of an intrinsic carcinoma of the larynx.

Most commonly it begins on the vocal cord and spreads slowly along its length. The cervical glands are involved late as the cords possess few lymphatic vessels.



**Clinical features**—The only symptom of a vocal-cord cancer in its early stage is hoarseness. There is no pain cough or dyspnoea until the later stages when the growth spreads across to the opposite cord at or often below the anterior commissure. In a still later stage the voice is reduced to a harsh whisper and the growth by extending outside the larynx may produce perichondritis with dysphagia and salivation.



FIG 228

Specimen showing an intrinsic carcinoma of the larynx.

In subglottic cancer hoarseness is not necessarily the earliest symptom but the patient complains more of symptoms of laryngeal catarrh and the disease may progress insidiously in this way until stridor develops. It is particularly apt to spread through the cricothyroid membrane and to invade the gland of Poirier. It occasionally produces paresis of one vocal cord of obscure origin. At first carcinoma of

the ventricle is seen just as a stiff and swollen ventricular band.

The diagnosis has to be made from simple tumours, chronic laryngitis and especially from tuberculosis and syphilis. Fixation of the cord is an important sign in favour of malignant disease but it is wise to remember that the cord remains mobile in the early stages and that fixation indicates that infiltration has begun. The patient should be examined for signs of pulmonary tuberculosis by radiography and testing the sputum and for syphilis by the history and by blood tests. A chronic fibrotic form of tuberculosis often simulates carcinoma. It is always necessary to remove a portion of growth with forceps for microscopic examination to make certain of the diagnosis. Hyperkeratosis must be eliminated.

**Treatment**—In the early stages the growth may be excised by laryngofissure or occasionally if it is confined to the anterior part of both cords by removing the front of the thyroid cartilage with the underlying growth. Many authorities however regard radiotherapy as the method of choice especially in early cases. In advanced cases a total laryngectomy will be indicated.

Carcinoma arising from the junctional areas between larynx and laryngopharynx such as the epiglottis and aryepiglottic fold may sometimes be removed locally but radiotherapy gives better results. Inoperable cancer of the larynx may demand palliation by tracheostomy.



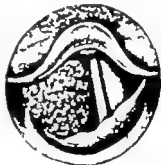

FIG 229

Laryngoscopic appearance of an extrinsic carcinoma of the larynx.

## OPERATIONS ON THE LARYNX AND PHARYNX

**LARYNGOSTOMY**—A temporary opening for respiration is made through the cricothyroid membrane in cases of sudden and urgent laryngeal obstruction. Either tracheostomy or the peroral introduction of an intratracheal tube has entirely replaced laryngotomy as a method of administering an anesthetic in operations on the upper air passages.

**TRACHEOSTOMY**—Such indications as injuries, tumours, inflammatory stenoses from syphilis and diphtheria have already been outlined. It is also indicated as a preliminary to the operation of lateral pharyngotomy and laryngofissure to facilitate administration of the anesthetic. In practice however this distinction is not the manipulation of the larynx and exclude blood from the lower air passages.

An opening into the trachea above the isthmus of the thyroid gland which covers the third and fourth rings is called a high tracheostomy and one below is a low tracheostomy. In practice however this distinction is not now maintained because the thyroid isthmus should always be divided if possible and a median tracheostomy is indicated. For a child with diphtheria out the isthmus may cover the opening and prevent the tube from being reinserted before the patient is asphyxiated. In adults local anæsthesia by however a high tracheostomy is indicated, while the opening for malignant disease should be placed as low as possible. For a child with diphtheria infiltrating with 2 per cent novocain with 1 10 000 adrenalin should always be employed especially if there is stridor. In children chloroform slowly administered is safe but the anæsthesia must be light so that there is no sudden increase of dyspnoea or cyanosis.

The patient lies on the back with a support under the shoulders so that the neck is extended, but if stridor is present it is to be remembered that the neck cannot be fully extended without increasing the dyspnoea. The extension draws the trachea up from the thorax and projects it forwards. The point of the chin and the suprasternal notch are to be kept carefully in the middle line. The skin, platysma and superficial fascia are divided by a vertical median incision from the lower border of the cricoid cartilage downwards. The anterior jugular veins running either side of the midline should be identified and drawn aside with retractors. The two layers of the superficial division of the deep cervical fascia are then divided, and the pretracheal muscles identified and retracted. The trachea is exposed by blunt dissection and the isthmus of the thyroid gland drawn down or divided between clamps. The trachea is then steadied with a hook if the patient is a child, and incised in the middle line. The edges are held apart with a dilator and the warmed tube introduced. If the patient is an adult it is better to cut an opening in the front of the trachea to fit the tube for in this way pressure necrosis of the tracheal cartilages is avoided. The insertion of the tube produces a bout of coughing which may be prevented by instilling a few drops of 2 per cent cocaine with a hypodermic syringe between two rings before the trachea is opened if there is no urgency and no risk of blood entering the trachea. In the low operation the inferior thyroid plexus of veins must be avoided.

Points of special importance are to keep strictly in the middle line throughout. If the trachea be drawn to one side it may be missed and a wound inflicted in the œsophagus the common carotid artery or the vertebral column. The pretracheal fascia must be well cleared so that the tube is not inserted between it and the trachea. The opening must be in the front and not to one side of the trachea or the tube will not be comfortably in it.

The cricoid cartilage must not be injured in children or subglottic laryngeal stenosis will result.

For most purposes Jackson's or Durham's tracheostomy tubes the latter with a lobster tailed inner tube and pilot screw best (Fig. 230). The outer tube should always be inserted with a pilot which should be kept at hand in case the former slips and needs to be reinserted. To insert the tube the

pilot should be held at right angles to the neck, and as the tube is inserted it is rotated towards the middle line and raised.

In diphtheria the tube should be removed as soon as possible after the emergency has passed. The inner tube may be taken out for cleaning as often as desired.

When a patient sits up and brings the head forward the trachea slips down and away from the surface so that a greater length of tube is required and the shield may need adjustment to fit comfortably against the skin. If the tube has to be reinserted, the head of the patient must be extended to bring the trachea forward and out of the thorax otherwise it may be impossible to find the opening. When a tube is to be removed and not replaced it is advisable to do this in the morning rather than in the evening because dyspnoea is always greater at night.

**LARYNGOFISSURE AND CORDOTOMY**—The removal of a tumour usually malignant, is almost the only indication for laryngofissure but it is occasionally performed for relief of rare forms of laryngeal stenosis.

Under local anaesthesia a preliminary tracheostomy is performed. The thyroid cartilage is divided in the middle line and the cricothyroid membrane opened. The inner perichondrium of the cartilage is raised by blunt dissection and the whole length of the vocal cord removed.

When the neoplasm occupies the anterior commissure the operation may be modified by dividing the thyroid cartilage on either side of the middle line and removing the anterior portions of both cords with the overlying piece of cartilage. The larynx heals without any stenosis sufficient to cause symptoms and the patient preserves a useful voice.

**TOTAL LARYNGECTOMY**—In cases of carcinoma too advanced for removal by the above operations total excision of the larynx is required. A large flap of skin, the base of which is at the level of the hyoid bone is turned

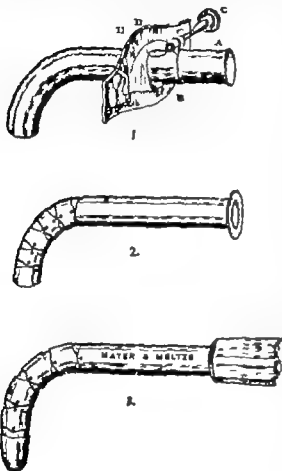

FIG. 230

Durham's tracheostomy tube, showing its component parts. (*Moynier & Phelps.*)

1. Outer tube. 2. Inner tube. 3. Pilot.

upwards. The larynx is freed from its external connections and the pharynx is opened. The pharyngeal mucous membrane is divided round the entrance to the larynx and dissected out of each pyriform fossa. The epiglottis should always be removed with the larynx. Where the growth has involved the region of the stalk of the epiglottis the hyoid bone should be removed with the larynx, owing to the likelihood of neoplastic involvement of the tissues in the pre-epiglottic space which is bounded in front by the thyrohyoid ligament behind by the attachment of the epiglottis and above by the hyo-epiglottic membrane. A feeding tube is inserted via the nose and the pharynx closed with catgut sutures and stitched to the base of the tongue. The tracheal stump is sutured to the rim of a central stab incision in the skin above the suprasternal notch. The wound is closed with ample lateral drainage.

**LATERAL PHARYNGOTOMY**—The local excision of suitable tumours on the epiglottis the aryepiglottic folds and the postericoid region requires two distinct steps. First an anatomical dissection to expose the tumour and second its removal with a margin of at least half an inch of surrounding tissue. Access to the pharynx is provided by removing the ala of the thyroid cartilage and the great cornu of the hyoid bone. The tumour is excised and the cut margins of the pharynx are sutured to the skin. Perfect drainage is thus obtained. The pharyngostome must be closed by a plastic operation later. The principal risks in these operations arise from streptococcal infection from the pharynx and from sloughing. These are minimised by dental extractions at least ten days prior to operation and by the use of penicillin both before and after operation.

**PHARYNGOLARYNGECTOMY**—Where both the pharynx and larynx are involved by a cancer removal of the larynx together with a complete segment of the pharynx is necessary. This is usually required with the inferior group of tumours of the laryngopharynx. Sometimes as in pyriform fossa cancer a strip of pharyngeal mucosa of the contralateral side connecting the oesopharynx to the oesophagus may be retained. A midline vertical incision joining upper and lower parallel horizontal ones is used. The resulting defect in the pharynx is closed at a later plastic operation. Recently the U-shaped incision as for total laryngectomy has been used. A Thiersch graft wrapped round a portex tube inserted into the oesopharynx above and into the oesophagus below is covered by the skin flap. This makes an epithelialised tunnel to replace the pharynx and greatly reduces the stay in hospital as no secondary plastic operation is required.

**Tube Feeding**—This demands a fluid diet of high caloric value together with an adequate vitamin content. The following is used at St Mary's Hospital—

- 30 oz. water
- 9 oz. full-cream dried milk powder
- 4 oz. sugar or glucose
- 2 oz. dried egg powder

The mixture may be warmed to blood heat but never boiled and given in eight 5 oz. feeds. The addition of an equal quantity of milk makes it easier to pour through a tube of small calibre. It should be supplemented by—

- 200 mg ascorbic acid.
- 30 gr ferri ammon. cit
- One tablet Benerva Co
- Five drops of radiostoleum

**Post-laryngectomy speech**—Controlled belching taught by a speech therapist will produce useful speech in many patients.

J F SIMPSON

## CHAPTER XXIV

### THE CHEST

**PHYSIO MECHANICS**—The thorax may be regarded as a cone whose walls—the ribs, sternum and spine—are semi rigid and whose base—the diaphragm—is soft and mobile. Respiratory movements are carried out from the spine by the movement of the ribs forwards, outwards and upwards on inspiration. The upper part of the chest moves mainly upwards but greater movement is achieved at the base of the lungs where the lateral rib expansion and the powerful downward action of the diaphragm enormously increase the volume of the thorax. The diaphragmatic sheet is domed upwards into the chest leaving deep costophrenic sinuses postero-laterally. On inspiration the muscular contraction depresses the dome and exerts pressure on the abdominal contents. Inspiration is

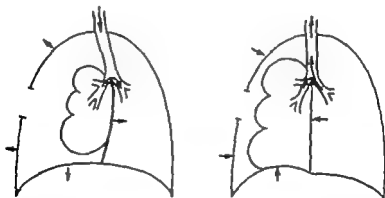

FIG. 231

Open pneumothorax. Arrows indicate movement of chest and mediastinum on inspiration (*left*), on expiration (*right*). Note that the lung moves paradoxically

an active process enlarging all diameters while ordinary expiration is a passive relaxation reducing the total volume of the chest.

The thoracic contents consist of the two lungs each with its separate pleural sac separated by the mediastinum. Each lung is held out to the chest wall by the subatmospheric pressure or suction of the pleural cavity. This works against the lung's elastic tendency to retract towards the root. This tension on each side is normally balanced against the mediastinum which though mobile remains central. Any upset of this balance displaces the mediastinum with adverse clinical effects. The mediastinum can be pushed over by the presence of air (pneumothorax) effusion (hydrothorax) pus (pyothorax) or blood (hæmothorax). If this pressure effect varies as in open pneumothorax the mediastinum will move backwards and forwards—mediastinal flutter—with severe perturbation of the respiratory and circulatory functions. The mediastinum can also be pulled out of position by active collapse of lung (atelectasis) or by fibrosis due to disease.

Owing to the soft retractile nature of the lung considerable pressure effects can be sustained without producing symptoms, so long as they develop slowly. Sudden pressure leads to more dramatic results.

*Deformities*—Abnormalities of the thoracic cage are common but rarely important clinically. Bifid or fused ribs are common at the anterior ends of the upper four. A 'funnel' chest due to absence of the lowest part of the sternum consists of the costal cartilages buckling in on the midline. If severe the heart may be displaced to the left. 'Pigeon' chest with marked protuberance of the lower sternal region has the lower costal cartilages angled forwards. Apart from the appearance there is rarely any need for surgery. Some cases of funnel chest can be treated by mobilising the depressed area and using traction to keep it elevated.

*Scoliosis* due to congenital deformity of the spine (maldevelopment of one-half of a vertebra) is severe but there are numerous other causes e.g., posture and inflammation of pleura and lung which vary considerably in degree.

### INJURIES

The relatively large volume of the thorax makes it inevitable that a high proportion of major injuries to the body will involve the chest and its contents, but as the shoulder girdle and arms in the upper part and the abdomen in the lower are in such close contact it is common to find injuries to the thorax complicated or associated with other forms of damage.

Injuries as a whole may be divided into two groups —

- 1 Non penetrating or crush injuries
- 2 Penetrating wounds such as are commonly seen in gunshot or shell fragment lesions

#### NON PENETRATING OR CRUSH INJURIES

The severity of the damage to the chest and its contents depends on —

- (a) The force of the injury
- (b) The direction of lines of force
- (c) The age of the patient since in young children the ribs are more supple and have more give in them than in the case of the brittle ribs of an aged person

The extremes of injury may be instanced by the fracture of a rib as the result of a sharp blow from a kick on the chest and at the other extreme a crush of the body between buffers or falling from a great height or a crash in an aeroplane accident.

In the case of a fractured rib there may be only local contusion with a hæmatoma round the fractured ends of the broken bone though if a spike of bone is driven inwards it may puncture the lung and produce a pneumothorax. More gross or heavy forms of injury may result in severe damage to the lungs and structures within the mediastinum and may be accompanied by rupture of the liver spleen or stomach.

*Diagnosis*—In any case of chest injury the three main conditions to be looked for are (a) shock (b) hæmorrhage and (c) escape of air from lung into the pleura (pneumothorax) or subcutaneous tissues (surgical emphysema).

The varying degrees of shock should improve under appropriate treatment. Hæmorrhage on the other hand may reach large proportions particularly when the intercostal and internal mammary arteries are ruptured, assuming that no greater vessel has been torn. The bleeding into the pleural sac may be steady and prolonged, reaching several pints in volume and should always be suspected when shock does not readily improve. Signs of a pleural effusion and the presence of blood can be confirmed with the aspirating needle and at the same time if the lung or air tubes are damaged there will be blood-stained sputum.

Another important factor is the presence of air within the pleural cavity producing a pneumothorax due to admission of air from outside or to rupture of lung surface with escape of air into the pleura. This leak increases considerably with each effort at coughing but if the pneumothorax is not of large size the lung simply collapses without giving rise to any adverse effects.

A pneumothorax however which increases in volume will ultimately displace the mediastinum towards the opposite side and not only compress the lung but interfere seriously with the circulatory system.



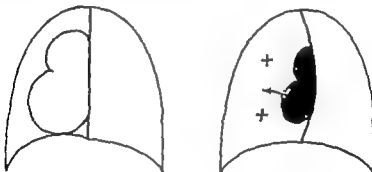

FIG. 232

Pneumothorax. *Left*—closed pneumothorax. *Right*—tension pneumothorax caused by tear or lesion in lung with consequent displacement of mediastinum.

This form of tension or pressure pneumothorax if not recognised may be rapidly fatal but its relief is simple so long as the condition is detected at an early stage (Fig. 232).

The important diagnostic feature is the displacement of the heart apex beat and the angulation of the trachea if palpated in the supra-sternal notch. If tension pneumothorax with or without fluid is suspected it is simple to relieve the condition by the introduction of an aspirating needle when a hiss of air may be recorded even if the pressures are not properly measured on a pneumothorax apparatus.

**Surgical Emphysema.**—Surgical emphysema implies the escape of air from the lung or more usually from the pleural cavity into the subcutaneous tissues. It spreads rapidly from the site of broken bone up towards the base of the neck where it may distend the tissues to an alarming degree and spread up the face even closing both the eyelids. Less commonly it extends downwards on to the abdomen and produces a grotesque enlargement of the scrotum. The condition though it

appears alarming is not of any grave significance and if the enlarged pockets of air become too marked, puncture of the skin with a narrow tenotomy knife or needle will relieve some of the pressure though since the air is contained within the loculi of the subcutaneous tissue full removal of the subcutaneous air is not obtained. The condition subsides quickly and spontaneously once the leak in the lung surface has healed. Diagnostically its presence is important and it is a confusing feature since the queer characteristic crackling sensation of the subcutaneous air interferes with the ordinary clinical examination of the chest and obscures signs that might otherwise be detected.

**Mediastinal Emphysema.**—Mediastinal emphysema is a more dangerous condition and implies escape of air from a rupture in the trachea or oesophagus into the mediastinal tissues where its pressure on the great vessels and venous supply to the heart may be harmful. If the signs of pressure are severe a small incision in the suprasternal notch is made and a finger or blunt instrument is inserted downwards to allow escape of air.

**Hæmatoma.**—Hæmatoma of lung tissue associated with expectoration of blood-stained sputum is common if the lung is damaged or torn. Lacerations in pulmonary tissue however tend to heal quite readily though they leave a radiological shadow which takes several weeks to disappear and the opacities as seen on radiological examination are scattered and not necessarily uniform in appearance.

**Treatment.**—The first indication in treatment for every type of injury is to relieve pain and shock by the administration of morphia and by accompanying measures such as warmth intravenous blood or plasma. Oxygen should be given where possible though the restless movements of the patient may make this difficult until morphia has had time to act. If there is associated hæmorrhage and this is suspected to be continuing then the difficult decision of urgent operation will have to be considered, but experience has shown that by the time the patient has reached the hospital or appropriate place for treatment the hæmorrhage will have slowed down and usually does not require major surgical intervention. In any case a blood transfusion of several pints can be given to replace lost blood and to counteract shock.

Special considerations concerning chest injuries are the shortness of breath and cyanosis with distress that accompany an injury. This shortness of breath may be due to the pain of the chest wall injury the patient with rapid shallow breaths ventilating the lung but poorly but it may well be due to some internal injury which is producing tension pneumothorax or pressure from contained pleural blood. In this case the aspirating needle should be inserted into the chest and the pressure of the air or fluid recorded. As much air or fluid as is required to bring the pressure down to an atmospheric level should be removed, and in the absence of a special recording pneumothorax apparatus it is reasonable to leave a hypodermic needle *in situ* a procedure that can be done by thrusting the needle obliquely through a slice of cork, and lightly strapping this to the chest usually to the anterior surface in the second space below the clavicle. If a continuous leak or drain is not



required aspiration will have to be repeated as often as there is any evidence of increasing pressure (Fig 233)

If the injury is of such nature that ribs are widely fractured and a segment of ribs or even sternum is loose a serious condition referred to as stove in chest obtains. The isolated segment of chest-wall moves paradoxically with considerable embarrassment of respiration but this phenomenon is usually associated with atelectasis of some degree in the underlying lung and the harmful movement of this section of chest wall will have to be controlled by firm strapping or attempts at fixation.

The treatment of fractured rib as is often described is not correct because firm strapping of the area though it reduces pain and obtains

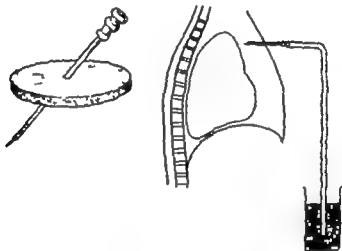

FIG 233

*Tension pneumothorax. A needle thrust through a cork passed into the pleural cavity. On the right principle of a simple water-sealed drain is shown.*

some degree of immobility of the fragments, results in loss of lung function and requires very strenuous efforts from physiotherapy to restore movement and function. The more appropriate treatment is by local physiotherapy such as heat or by procaine injection into the site of fracture to encourage early and complete respiratory movement. In other words the patient with a fractured rib should be promptly referred to the breathing exercise physiotherapist who will encourage the fullest expansion and produce early restoration of function. Separated fragments invariably unite without any other means of fixation.

**Blast Injuries.**—Blast injuries seen during the last war from exploding bombs and underwater explosions appear to be due to a wave of immense pressure the effects of which vary with the proximity of the victim to the blast. The bony parts of the chest protect its contents to some extent so that the resultant lung hemorrhages are most marked in the lung adjacent to the interspaces in the vicinity of the heart and in the costophrenic sinuses.

Shock, dyspnoea, cyanosis and distress are present in degrees varying with the severity of the injuries but the most important precaution to be taken is against the administration of narcotics at a time when a

large amount of lung tissue has been put out of action. This precaution must be insisted upon for unless rapidly fatal the condition will gradually resolve spontaneously and the mottling seen in the radiogram will disappear in about a fortnight. The type of injury seen after aeroplane crashes is not dissimilar and its severity produces hæmatomata and effusions throughout the lung associated with severe generalised disturbance which if not fatal takes rather longer to resolve. The administration of oxygen warmth morphia and careful intravenous therapy have all to be considered in the early stages.

### PENETRATING WOUNDS

Penetrating wounds of the thorax have been familiar to surgeons since the days of the arrow sword and lance to the present war time conditions where the injuries are more commonly due to bullets shell

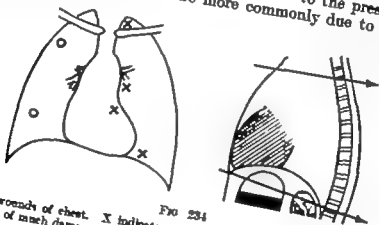

FIG. 234

Penetrating wounds of chest. X indicates where serious damage may be done; O where the likelihood of much damage is slight. In the lateral aspect arrows indicate where serious damage may be encountered.

fragments of all sizes and other missiles. Of all the fatalities on the field of battle it will be found that chest wounds are present in probably a third or more but only a very small proportion of those wounded in the chest are available for treatment. A high death rate is to be expected in view of the likelihood of damage to the heart or great vessels in the thorax and to the association of injury with other parts of the body. The type of injury that comes for treatment varies from a relatively simple bullet wound in the outer part of the chest in the middle third to the massive laceration produced by bomb or shell fragments where structures closer to the mediastinum or in the upper or lower part of the chest are involved. The clean drilling of a bullet is naturally less damaging than the spinning laceration of a jagged missile and the least fatal site is in the mid third of the chest rather than in the upper part where the structures in the base of the neck may be involved or in the lower part where the abdominal contents may also be injured (Fig. 234).

The division of penetrating injuries into open and closed is important. A closed injury in which the missile track has been sealed off by clot and retraction of tissues creates a condition similar to that in non penetrating wounds. When the wound is open, on the other

hand air can enter and leave the pleural cavity and a sucking wound presents. Tension within the pleural cavity may be rapidly added to the distress of an ordinary pneumothorax and if a wide open wound persists in the presence of internal injury a mortality of 90 per cent is to be anticipated. Consequently the first stage in treatment of any penetrating wound of the chest is to ensure that the external opening is closed and the entry of air into the pleural cavity prevented.

**Closed Wounds.**—Closed wounds as has been said, resemble the simpler forms of non penetrating injury and where the bullet has passed through the chest without exploding against rib or spine there is a cleanly drilled hole in the lung and the small escape of air produces a pneumothorax of minimal extent. If however the larger lung vessels or chest-wall vessels are torn particularly when a rib is fractured a hemothorax is inevitable but it is unusual for infection to follow in such cases. The missile may be retained and the position is usually determined by its striking the far side of the chest-wall and rebounding for a short distance into lung. The ribs, the vertebral column and even the mediastinum behave as solid structures for the rebound.

**Treatment.**—Treatment consists in a routine measure of warmth, morphia and oxygen. Transfusions are often necessary and the use of chemotherapy as a protection against infection is adopted as a routine. Radiological examination may demonstrate presence of the wound track through lung in addition to any associated fluid or air within the pleural cavity and it will also reveal fracture or otherwise of rib which has some importance since exploded or fractured bone is likely to be more damaging to the chest contents than where the intercostal space has been cleanly drilled. It is not practicable to excise a wound track which has completely traversed the chest but where there is a grossly contaminated superficial wound excision must be carried down as far as the pleura other layers must be carefully sutured but the skin only loosely closed and penicillin dusted into and over the wound.

**Lacerated and Sucking Wounds.**—As has been indicated where there is an open or sucking pneumothorax shock and distress are always severe and require urgent and immediate measures for their relief. The jagged torn edges of the wound are covered by a frothy mass of blood. The patient is cyanosed and distressed, making ineffectual efforts to cough, with bloody mucus in the mouth and bronchi. The general measures of shock treatment are adopted and the first step that has to be taken is closure of the sucking wound. There is usually partial closure with torn muscle fragments and clot but as an immediate measure a firm dressing should be applied to prevent further ingress of air to the pleural cavity.

The importance of obtaining an airtight closure is obvious, and vaseline gauze oilskin and adhesive are all possible measures of preventing admission of air. Rapid improvement will follow the shutting of the open pneumothorax and its conversion into a closed one and when the shock symptoms have abated more formal attempts at treatment can be carried out. A lacerated wound is excised in all its layers down to the pleura and fragments of indriven bone clothing or missile removed, but a formal thoracotomy and exploration of the pleural

cavity need only be undertaken where there are continued signs of hæmorrhage or obvious damage to the lung.

During the recent war it was found that modified expectant treatment as described rather than extensive and early formal treatment produced more satisfactory and certainly safer results. During the process of cleaning up the pleural cavity can be sucked dry of blood and the chest wall layers closed again so as to make the original opening quite airtight. If any drainage of the pleural cavity is employed it must be of the water-seal closed drainage type but it is indeed wiser to avoid any form of drainage and to depend on repeated and intermittent aspirations to remove blood and fluid from the pleural cavity. When the pleural cavity is aspirated penicillin (250 000 to 500 000 units) is injected at the end of each procedure. Infection may supervene at a later stage of interpleural injury and will be treated along the lines of infection of the pleural cavity i.e. by aspirating early and draining only when the infection has become localised to a limited area of the pleural cavity.

**Hæmothorax.**—Bleeding into the pleural cavity is an accompaniment of injury and presents an important feature in that it appears to remain liquid within the pleural cavity and therefore can be aspirated with comparative ease.

The reason for this liquid blood is not any peculiar failure to clot but the result of an early and rapid defibrination from the violent action and movements of the heart and lungs consequent upon the injury. Any surgeon who has opened the chest in the presence of fluid will have noted the frothing appearance of blood and fluid in the bottom of the wound. In other words blood as it passes from the vessels into the pleural cavity clots and is then rapidly defibrinated and remains liquid.

Another important feature is that blood itself acts as an irritant to the pleural membrane and produces a secondary effusion. This effusion has a fibrin content which in time can approximate that of the blood and the result is that after a period of ten days or more a secondary clotting may occur. This is strictly not clotting of blood but of exuded fibrin. It can also occur if the liquid blood mass is secondarily infected, though in many cases the action of enzymes in the infecting agent may keep the contents liquid.

The most common origins for blood in a hæmothorax are the vessels of the chest wall the intercostal and internal mammary arteries and veins. Blood may also come from lung tissue though the wound tends to close spontaneously unless the vessel torn is a large one and similarly blood may come from structures within the mediastinum including the heart though in such a case death is common. The volume of blood in a hæmothorax varies from a few ounces up to as much as 4 to 5 pints before there is any necessary displacement of the mediastinum and subsequent distress. The initial volume of blood is added to by the irritating serous exudate that rapidly follows and by the second or third day there is some increase of pressure within the pleural cavity. The signs and symptoms of a hæmothorax are those of a pleural effusion associated with loss of blood and there is usually a small degree of

fever accompanied by an increased pulse rate. Shortness of breath and respiratory distress will only be noted in the case of larger effusions.

*Treatment*—The ideal treatment is early and complete aspiration of the contained blood. The risk of re-starting bleeding from chest wall vessels is remote and practically unknown after the first twelve or twenty four hours. The first aspiration should be undertaken within twenty four or forty-eight hours of the injury when all the available liquid should be removed without permitting the introduction of any air. The importance of avoiding air replacement is to prevent a bubble rising to the apex of the chest and allowing the lung to fall downwards. It is the apical pleural space that is most difficult to obliterate. The initial aspiration which may take anything up to half an hour to perform is followed by the introduction of penicillin into the pleural cavity and if on clinical or radiological examination there is any reaccumulation of fluid aspiration should be repeated. It has the double advantage of removing the blood before there is any secondary deposit of fibrin, and at the same time encouraging re-expansion of lung. Even if early infection should occur aspiration is repeated, and on each occasion the fluid withdrawn is examined bacteriologically until it becomes so thick that it can no longer pass through an aspirating needle.

Early open drainage in such a case is a most dangerous and undesirable procedure. Drainage of an infected hemothorax can only be undertaken when the condition is completely localised.

If a hemothorax cannot be treated in the early stages the secondary fibrinous exudate will have produced a space with relatively thick walls and again aspiration should be continued as far as possible but if there is still a residual mass of secondary clot or thick wall to the pleural cavity the question of performing the operation of decortication can be considered. This is not undertaken until at least six or eight weeks after the original injury and consists in making a deliberate opening into the pleural cavity and then stripping away the whole thick lining from the chest wall and peeling it off the lung surface which can then re-expand. The importance of penicillin and breathing exercises during treatment of hemothorax cannot be overestimated. If extensive decortication is required it is customary to use one or two small intercostal drainage tubes for suction on the displaced lung to encourage its re-expansion and prevent its falling away from the chest wall.

### INJURIES TO THE DIAPHRAGM

Injuries to the diaphragmatic sheet in the course of chest injuries are important in two aspects: first because of a possible rupture of the diaphragm itself with subsequent herniation of abdominal contents, particularly on the left side in the chest and second because of the possibility of associated damage during the tearing of the diaphragm. For example a bullet wound, passing close to the nipple line but escaping the heart may easily puncture the fundus of the stomach and constitute a severe abdominal thoracic injury. In a closed crush injury rupture of the right side of the diaphragm may be associated with injury to the liver or even kidney. It is unfortunate that a

great many presumed isolated chest injuries have been treated conservatively whereas they have also involved the abdominal cavity and irrevocably injured the abdominal contents. In all such suspected cases of penetrating injuries the chest and abdomen must be explored to determine the integrity of the abdominal contents and at the same time the rent in the diaphragm can be repaired by suturing with silk or thread stitches.

The crush type of injury is the one most frequently associated with unexpected and late herniation and many cases of diaphragmatic hernia. If their history is closely investigated, give the story of some previous crush injury which had produced the necessary tear in the diaphragm though this had not been suspected at the time.

### INJURY TO THE HEART

The majority of penetrating heart injuries are fatal as a result of hæmorrhage and disturbance of heart function. The heart may be ruptured in the case of crush injuries particularly if it is violently compressed between the sternum and vertebral column.

In penetrating injuries the pericardial sac plays an important part since if it is more or less intact the blood pouring out from the heart will collect within this sac which is not able to expand to any great extent in consequence the enclosed pericardial blood exerts pressure on the heart and impedes its action. This is referred to as *cardiac tamponade*. If however the pericardium is freely torn the blood will escape into the pleural cavity and the effect will simply be that of hæmorrhage without any added local mechanical disadvantage. The effect of intrapericardial pressure is to arrest the diastolic phase of the heart so that the arterial pressure falls and in consequence the pulse rate quickens to a marked extent. At the same time the failure of the heart chambers to fill will lead to a damming back of the venous side of the heart with a raising of the venous pressure. The rise in venous pressure is not usually obvious in acute tamponade but becomes much more evident when the accumulation of fluid within the pericardium is slow. The result of the pressure on the heart obscures the heart sounds and makes it a relatively silent organ at the same time as the pericardial sac is distended. This latter can be diagnosed by percussion but more particularly by fluoroscopy when the cardiac outline instead of pulsating freely is stationary.

*Treatment*—If the condition is promptly recognised it is possible to treat it and even to save the patient's life. Indeed in some countries (Southern States of U.S.A.) where the use of knives and stabbing is of common occurrence surgical teams are well aware of this condition which if recognised calls for immediate exploration of the pericardium.

The operation consists in exposure of the pericardium after resection of one or more costal cartilages on the left side of the sternum followed by incision of the pericardium which frees a quantity of blood under pressure. If the heart wound is small one or two sutures may be sufficient to control bleeding though if the laceration is extensive it will be difficult to obtain an effective repair.

If the injury is caused by a foreign body the missile may be lying against the heart walls or great vessels or may even be lying within the chambers of the heart. In both positions there are of danger to the future existence of the patient and in the hands of properly experienced and trained surgeons they can be removed.

### SUPPURATIVE PLEURISY OR EMPYEMA

Infection of the pleural cavity is one of the most important conditions in the chest and before the introduction of chemotherapy the occurrence of empyema was at a high rate following pneumonic infections of the lung. The picture has however changed considerably since pulmonary infection has been more extensively controlled by penicillin and other chemotherapeutic agents.

Pleural infection occurs at all ages and is usually associated with lung infections. The two most commonly found organisms are pneumococci and streptococci, though staphylococci, *B. Friedländeri* and *B. coli* as well as other organisms are occasionally encountered.

**Source of Infection**—1 **Pulmonary Conditions**.—Pneumonia particularly that caused by the pneumococcus is still a common cause of empyema and the organism reaches the cavity by direct spread from the subpleural space or by rupture of a microscopic abscess. In the days before chemotherapy pneumococcal pleural infections following lobar pneumonia arose after the crisis had occurred and were referred to as *metapneumonic* infections while streptococcal infections which occurred at the same time as the broncho pneumonia condition in the lung was active were known as *synpneumonic*. However the whole picture of pneumonia has altered and these terms are really no longer valid, but there are undoubtedly many lung infections which still proceed to infect the pleura though usually in a much less virulent form than in bygone days. Direct rupture of an abscess of lung or from a bronchiectatic lesion within the lung can also involve the pleura and if occurring suddenly can produce an empyema of extreme abruptness and virulence. Involvement of the visceral pleura by growth may allow organisms from the lung to be liberated.

2 **Non pulmonary Causes**.—It is doubtful if an empyema ever arises as a result of blood borne or direct infection though the infection of a pleural effusion or hæmothorax following injury is readily recognised. A lymphatic spread of infection from below the diaphragm may occur in the course of a subphrenic abscess or amoebic abscess of the liver and also take place in œsophageal carcinoma.

**Pathology**—Two stages of pleural infection are to be recognised, and these should be kept clearly in mind in view of the difference of treatment though one stage merges gradually into the other. As soon as an infection occurs the pleura reacts by pouring out a clear serous exudate containing a certain amount of fibrin. Bacteria multiply in this fluid which after two or three days will become turbid in character and show the appearance of thin pus. At this stage the whole pleural sac is potentially involved, and the term *diffuse suppurative pleurisy* should be used for this aspect of the infection. In the course of a few

more days the turbid fluid becomes thicker as cellular elements predominate within the fluid and pure pus is then recognised. Fibrin is being produced and a certain amount of fibrinous flakes or deposit appears within the pleural cavity. Organisms are freely present and culture of the pus will show their character but if chemotherapy has been employed it is quite common to find the shadowy dead outlines of bacteria and to obtain a sterile culture. The fibrin tends to become deposited on the visceral and parietal pleura and the thickening of this latter coat can be recognised by the aspirating needle when it is inserted into the chest. At the end of a week or ten days the pus becomes so thick that it does not readily pass through a small sized aspirating needle which may easily become blocked by flakes of fibrin. At this stage the pleural infection is starting to become well shut off so that a *localised pleural abscess* is formed this is what should truly be called an empyema. If not cured at this stage the walls will progressively thicken from the deposition of layers of fibrin and the enclosed pus will become dense and even inspissated.

Later organization of the fibrin into fibrous tissue will prevent the lung from re-expanding and will contract the chest-wall giving rise to loss of movement and even to deformity.

Pneumococcal infections tend to produce masses of fibrin at a relatively early stage whereas streptococcal infections are likely to localise more slowly.

**Signs and Symptoms**—The persistence of fever or toxæmia after a pneumonic condition has appeared to settle is always suggestive of the possibility of pleural infection. Irritation of the pleura may produce severe pleural pain and signs of dullness at the base with loss of breath sounds are common. It should be recalled however that in children it is extremely difficult on clinical examination to detect the presence of an empyema since the breath sounds are frequently not diminished, and are only converted into those of bronchial character. When the volume of the effusion is great there may be actual displacement of the mediastinum. Radiological examination should be made in the early stages and the uniform basal opacity curved up towards the axilla will be observed (Fig. 233). Constitutional signs of retained toxic products are present if the condition has not been controlled by chemotherapy or other treatment and a leucocytosis can also be anticipated if chemotherapy has not been used.

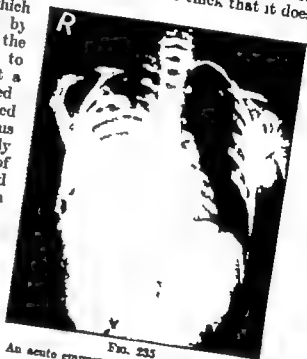

FIG. 233  
An acute empyema on the right side before drainage.



Once a suspicion of empyema has been raised the only real conclusive proof is the aspiration of pus and thus *diagnostic aspiration* is a procedure that has to be undertaken early and with the utmost caution early to provide prompt diagnosis cautiously so that the needle does not puncture infected lung and release organisms into a pleura that might not have been infected. As a rule the first aspiration is only undertaken when the condition has passed from the diffuse suppurative phase into that of a localised abscess and here the thickened pleura can easily be felt on the passage of the needle.

*Treatment*—Treatment is divided into two aspects—the treatment of the acute diffuse stage and the treatment of localised pleural abscess. In both cases it will aim at two effects—

- 1 The removal of toxic products
- 2 The obliteration of the infected pleural space and the full re-expansion of lung. It should be stressed that aspiration is a form of drainage which is intermittent and imperfect but has in this instance the supreme advantage of preventing the admission of air and being a much more simple procedure than any surgical drainage operation.

**SUPPURATIVE PLEURISY**—Treatment commences with diagnostic aspiration which as has been said reveals the type and the quality of

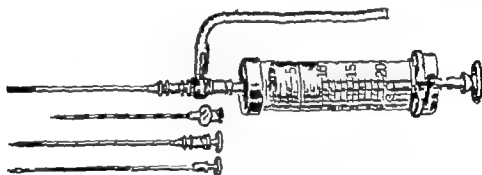

FIG. 236

Aspirating syringe with needle and two-way tap.

the pleural fluid. Bacteriological examination would determine the character of the infecting agent and also its response to chemotherapeutic drugs. If the pus is thin or only slightly turbid then aspiration must be repeated. The first formal aspiration must be complete and no air must be admitted through the needles. A well fitting syringe, a two-way tap and an appropriate supply of needles are necessary. The skin is anaesthetised with dilute procaine solution and the proposed track also infiltrated down to pleura. The needle with syringe is then inserted and the thickness of the pleura can probably be detected by experienced hands. The pleural fluid is then aspirated completely even though the procedure may take twenty minutes to half an hour and when all possible fluid has been removed penicillin (250 0000 to 500 000 units) is injected. Aspiration should be repeated as often as the fluid or pus reaccumulates, or until it is no longer possible to withdraw the pus through

the needle. Wider needles may be used but sooner or later they will become blocked by fragments of fibrin and loose tissue lying within the fluid, and at this stage if the pus is thick the condition will be approximately that of a localised abscess and aspiration will no longer be of full value.

**LOCALISED PLEURAL ABSCESS**—When true localisation has occurred, as is shown by the thickness of the pus, the presence of fibrin and thickening pleural walls, the question of formal surgical opening of the space can be considered.

If the fluid is infected it is important to provide *adequate drainage* and this can be achieved only by resecting 2 to 3 in. of rib, evacuating the contents of the empyema and inserting a wide-bore drainage tube. Should drainage have been performed too early, i.e. before the localisation is complete, then the drainage must be attached to a closed water sealed system, though this has the disadvantage of immobilising the patient to some extent. If previous bacteriological examinations have shown that the contents of the pleura are sterile a slightly more difficult problem arises. It is unsafe to leave a persistent pleural cavity even though sterile. The space must be obliterated, and this can be achieved either by opening the empyema and evacuating the contents and then proceeding still more energetically with breathing exercises or in selected cases by excising the whole empyema cavity. This *pleurectomy* which is an elaboration of the decortication operation requires a thoracotomy incision over the empyema and after the parietal layer has been separated the dissection is carried round the margins of the sac and on to the lung where the visceral thickened pleura is peeled off the lung surface. Suction drainage is used after the operation to encourage the expansion, and breathing exercises are energetically pursued. This form of operation is not usually undertaken till two to three months have elapsed since the start of treatment and when the cavity shows no sign of diminishing on account of the extreme thickness of its walls.

**Drainage and Tube Control.**—Certain elementary principles must be remembered in the drainage of any empyema and though these are quite simple they are frequently overlooked. The drainage tube must be placed at the most dependent part of the cavity and the tube draining the contents must be of adequate size or bore and not too narrow. Moreover the drainage must be maintained until there is complete obliteration of the pleural cavity itself. The site chosen for operation can be determined either by the aspirating needle or by injecting a few cubic centimetres of radio-opaque oil into the empyema cavity and then taking lateral and antero-posterior radiographs. The operation is performed under local anaesthesia preferably with the patient in a sitting position since this avoids any danger of spill of pus into a bronchial fistula leading into the lung. A short length of rib is carefully resected and the thickened pleura over the cavity is excised and the contents are carefully and fully removed. Inspection of the interior of the cavity is also desirable and this can be effected with a small malleable lamp and when the surgeon is satisfied that there are no undrained pockets a wide-bore tube is inserted so that the



in addition to general postural treatment to prevent any deformity must be persisted with several times each day ten minutes during each hour is not too much. They are not exercises to be performed only in the presence of a physiotherapist they are to be carried out energetically by the patient every waking hour and to be carried on with increasing intensity until full function of the lung has been regained. There are many minor points in the treatment of empyema which are important but the fundamentals are the maintenance of the tube its correct position in relation to the interior of the cavity and fixed firmly against the patient's chest-wall so that it is comfortable and not causing pain with a covering of a light non restricting correct dressing and effective breathing exercises.

*Complications* —During the course of any diffuse suppurative pleurisy certain complications may arise. Some of these are of a toxic nature and include pericarditis, rarely peritonitis and meningitis or cerebral abscess. Other complications are mechanical in character and include rupture of the abscess contents into a bronchus producing a broncho-pleural fistula, rupture through the external wall into the subcutaneous tissues producing empyema necessitatis in which a fluctuating swelling presents over the chest wall sometimes at a considerable distance from the actual empyema itself. After drainage has been established hæmorrhage may result from pressure of the tube against lung or from actual ulceration of the track through the chest-wall when an intercostal vessel may be involved. Pain and neuritis may also occur as a result of pressure on an intercostal nerve and can be treated by injection with procaine or alcohol. At one time irrigation of the pleural cavity was popular but there are certain dangers in this procedure if a bronchial pleural fistula has not been rigidly excluded since the irrigating fluid can easily flood the lungs and might even drown the patient. Antibiotics and antiseptics can be used to improve the bacteriological flora of the empyema cavity which is inevitably contaminated from without as drainage persists. In fact there is a considerable advantage in closed aspiration methods so long as the need for obliteration of the cavity is not lost sight of.

### CHRONIC EMPYEMA

Chronic empyema is usually the result of inadequate or imperfect treatment of the acute phase of pleural infection but it can also be due to some underlying and unrecognised lung disease such as tuberculosis, actinomycosis or carcinoma. It can be classified under several headings —

- 1 Chronic undrained empyema
- 2 Chronic empyema with an external sinus
- 3 Chronic empyema cavity with a bronchopleural fistula.

A chronic undrained empyema is by no means rare. Gross thickening of the pleura more marked on the parietal side than on the visceral prevents to some extent the absorption of toxins. The symptoms vary considerably but in general the patient feels ill, has a low-grade temperature, chronic cough, discomfort in the chest and loss of appetite.

In many cases signs of chronic toxæmia such as loss of weight sweating and clubbing of the fingers are frequent. In most patients there is retraction of the chest-wall and this may be severe in young patients being associated with scoliosis and other thoracic deformities.

A chronic empyema with an external sinus is usually the result of maltreatment of the acute stage. Drainage has been performed but tube management has been imperfect so that a small discharging sinus, inadequate for proper evacuation of the empyema cavity contents, results. The commonest cause used to be daily changing of the tube for sterilisation purposes succeeded by the failure to return the tube to

its original position. In consequence a smaller tube was used and this process by repetition resulted finally in a pin point sinus. The amount of discharge from such a cavity varies. If drained at the most dependent position there will not be a large amount of pus, but if the drainage opening is too high there will be a continual spill-over from the pocket below the opening. The external sinus may sometimes close and then reopen, if there is any recrudescence of infection. Occasionally the persistence of such a chronic empyema is due to the retention of a foreign body and drainage tube swabs and pieces of necrotic bone have all been responsible. This type of empyema is investigated simply by injection of radio-opaque oil so that the internal dimensions



FIG. 230

The X ray appearance of a chronic empyema with external sinus after injection with lipiodol.

can be studied (Fig. 230). This is then followed by making a further opening for drainage usually along the position of the residual sinus: a pleural biopsy can also be made and a wide bore drainage tube inserted.

**Chronic Empyema with Bronchial Fistula.**—Sometimes an empyema cavity may discharge itself without external drainage by rupturing into a bronchus the contents being coughed up. A persistent cough associated with a considerable amount of purulent sputum occurs as the contents of the empyema are discharged into the bronchus across the lung. Bronchiectasis and secondary lung changes are common and the condition is easily confused with long standing bronchiectasis or lung abscess. The necessity of draining such a collection to save the lung from further damage is obvious.

**Investigation and Treatment.**—The first essential is a proper investigation of the chronic empyema to obtain some idea of its situation and size. Radiography will help and give a broad idea of the

position and this may even be simplified by the visualisation of the fluid level. In a closed case the aspirating needle will pass through a very thickened wall and thick or even inspissated material will be obtained through the needle. The bacteriology can then be determined and at the same time radio-opaque oil can be injected into the cavity and further radiographs taken for localisation of the most dependent point. The next step is to obtain adequate drainage which is done by a formal rib resection operation with inspection of the interior of the cavity and with routine biopsy of the full thickness of the parietal pleural wall. Efficient drainage is then maintained and it will be found that where no underlying cause is responsible steady and progressive healing of the cavity will follow so long as intensive breathing exercises are used. It may take weeks or months for a chronic cavity to close but as long as there is some improvement with ordinary drainage physiotherapy can be persisted with and will ultimately produce complete healing in the large majority of patients. If for any domestic or economic reasons there are some difficulties with tube control or dressing *e.g.*, a poor patient living at a long distance from a hospital it is possible that a U-shaped skin flap can be devised at the time of the rib resection and this flap then be turned into the wound so that an epithelialised track through the chest-wall is obtained. This will afford adequate drainage without requiring a tube.

Should drainage methods fail there are two forms of treatment that can be adopted. One is to mobilise the pleura or the chest wall over the empyema surface and allow the parietal layers to fall in on to the lung. The other is to remove the thick pleural layers off the lung and to allow the previously compressed lung to re-expand. This requires a free exposure of the empyema and the success of this decortication depends on the presence of a plane of cleavage between lung and pleura. The elaboration of decortication into a formal excision of the whole empyema cavity has proved successful. The pleuro-plastic operations on the chest wall which have had the names of Estlander, Schede and other surgeons attached to them have largely fallen into disrepute and rightly so since their performance admits a definite loss of lung function and some inevitable deformity. The aim should always be to re-expand lung where possible and in the decortication or pleurectomy type of operation removal of the visceral layer from off the lung and the parietal layer from the inside of the chest wall allows for freer movement and possible re-expansion of the lung with obliteration of the space.

Chronic empyema is a grave and crippling condition the cure of which will inevitably take a period of months and which should be largely reduced by proper attention to the acute stages of the disease. A surprising degree of carelessness and inattention to first principles has been responsible for many of the chronic empyemata that come within the purview of the thoracic surgeon.

### PULMONARY SUPPURATION

Under the heading of pulmonary suppuration are a number of important conditions which may be related or co-existent. These

In many cases signs of chronic toxæmia such as loss of weight, sweating and clubbing of the fingers are frequent. In most patients there is retraction of the chest-wall and this may be severe in young patients being associated with scoliosis and other thoracic deformities.

A chronic empyema with an external sinus is usually the result of maltreatment of the acute stage. Drainage has been performed, but tube management has been imperfect so that a small discharging sinus, inadequate for proper evacuation of the empyema cavity contents, results. The commonest cause used to be daily changing of the tube for sterilisation purposes succeeded by the failure to return the tube to

its original position. In consequence a smaller tube was used and this process by repetition resulted finally in a pin point sinus. The amount of discharge from such a cavity varies. If drained at the most dependent position there will not be a large amount of pus, but if the drainage opening is too high there will be a continual spill-over from the pocket below the opening. The external sinus may sometimes close and then reopen if there is any recrudescence of infection. Occasionally the persistence of such a chronic empyema is due to the retention of a foreign body and drainage tube swabs and pieces of necrotic bone have all been responsible. This type of empyema is investigated simply by injection of radio-opaque oil so that the internal dimensions



FIG 239

The X-ray appearance of a chronic empyema with external sinus after injection with lipiodol.

can be studied (Fig 239). This is then followed by making a further opening for drainage usually along the position of the residual sinus. A pleural biopsy can also be made and a wide bore drainage tube inserted.

**Chronic Empyema with Bronchial Fistula.**—Sometimes an empyema cavity may discharge itself without external drainage by rupturing into a bronchus, the contents being coughed up. A persistent cough associated with a considerable amount of purulent sputum occurs as the contents of the empyema are discharged into the bronchus across the lung. Bronchiectasis and secondary lung changes are common, and the condition is easily confused with long standing bronchiectasis or lung abscess. The necessity of draining such a collection to save the lung from further damage is obvious.

**Investigation and Treatment.**—The first essential is a proper investigation of the chronic empyema to obtain some idea of its situation and size. Radiography will help and give a broad idea of the

position and this may even be amplified by the visualisation of the fluid level. In a closed case the aspirating needle will pass through a very thickened wall and thick or even inspissated material will be obtained through the needle. The bacteriology can then be determined and at the same time radio-opaque oil can be injected into the cavity and further radiographs taken for localisation of the most dependent point. The next step is to obtain adequate drainage which is done by a formal rib resection operation with inspection of the interior of the cavity and with routine biopsy of the full thickness of the parietal pleural wall. Efficient drainage is then maintained and it will be found that where no underlying cause is responsible steady and progressive healing of the cavity will follow so long as intensive breathing exercises are used. It may take weeks or months for a chronic cavity to close but as long as there is some improvement with ordinary drainage physiotherapy can be persisted with and will ultimately produce complete healing in the large majority of patients. If for any domestic or economic reasons there are some difficulties with tube control or dressing e.g. a poor patient living at a long distance from a hospital, it is possible that a U shaped skin flap can be devised at the time of the rib resection and this flap then be turned into the wound, so that an epithelialised track through the chest-wall is obtained. This will afford adequate drainage without requiring a tube.

Should drainage methods fail there are two forms of treatment that can be adopted. One is to mobilise the pleura or the chest wall over the empyema surface and allow the parietal layers to fall in on to the lung. The other is to remove the thick pleural layers off the lung and to allow the previously compressed lung to re-expand. This requires a free exposure of the empyema and the success of this 'decortication' depends on the presence of a plane of cleavage between lung and pleura. The elaboration of decortication into a formal excision of the whole empyema cavity has proved successful. The pleuro-plastic operations on the chest wall which have had the names of Estlander, Schede and other surgeons attached to them have largely fallen into disrepute and rightly so since their performance admits a definite loss of lung function and some inevitable deformity. The aim should always be to re-expand lung where possible and in the decortication or pleurectomy type of operation removal of the visceral layer from off the lung and the parietal layer from the inside of the chest wall allows for freer movement and possible re-expansion of the lung with obliteration of the space.

Chronic empyema is a grave and crippling condition the cure of which will inevitably take a period of months and which should be largely reduced by proper attention to the acute stages of the disease. A surprising degree of carelessness and inattention to first principles has been responsible for many of the chronic empyemata that come within the purview of the thoracic surgeon.

### PULMONARY SUPPURATION

Under the heading of pulmonary suppuration are a number of important conditions which may be related or co-existent. These



include suppurative pneumonitis lung abscess gangrene of lung and bronchiectasis and all are characterised by toxæmia and cough with purulent sputum

### SUPPURATIVE PNEUMONITIS

This term can be used to cover a severe infection of lung or pneumonitis in which persistent suppuration occurs in the lung parenchyma. Fever and toxæmia are always present and may be severe also cough which produces a quantity of pus varying from an ounce or so up to a pint in twenty four hours. The condition is not a clear-cut clinical entity but usually responds to intensive antibiotic therapy and resolves slowly leaving fibrotic and bronchiectatic changes.

### LUNG ABSCESS

A localized suppurative lesion in the lung associated with local gangrene and surrounded by a zone of inflammation (pneumonitis) and fibrosis is referred to as a pulmonary abscess. The condition is secondary to some mechanical or infective agent.

*Varieties*—1 *Obstructive*.—This is the most common form and results from obstruction of a segmental or sublobar bronchus by infected material. Atelectasis follows, and the severity of the infection produces a necrotic centre in a zone of pneumonitis. Persistence of the suppuration with obstruction of the draining bronchus leads to rapid distension of the spherical abscess.

The infected material is often derived from the teeth and gums, tonsils and nasal sinuses and may follow the inhalation of any vomitus or infected mucus during or after operation. Foreign bodies can also be responsible metal toys and food particles such as meat bone pea nuts or vegetable seeds being common examples.

2 *Pneumonic*.—Considering the frequency of pulmonary infection the rarity of a clinically recognisable lung abscess is surprising. Strictly a tuberculous cavity might be included in this category but the term abscess is confined to more acute conditions. Multiple small abscesses may develop in pneumococcal and streptococcal pneumonia but a large single abscess is uncommon.

Staphylococcal pneumonia can beget enormous distension abscesses which resemble cysts and which in children may be associated with tension pneumothorax. In spite of a turbulent course these cases resolve satisfactorily. Infection of lung with *B. Friedländeri* may be associated with abscess formation and in this type the pneumonic element dominates the abscess in contradistinction to the obstructive form where the break-down is more important.

3 *Embolic*.—In septicæmia blood borne foci of infection may be deposited in the lungs. Multiple abscess formation occurs and these abscesses distend with alarming rapidity. Subphrenic infections, subacute infective endocarditis and osteomyelitis are examples of the source of infection and some examples of staphylococcal abscess and actinomycosis are included under this heading. The course of multiple abscesses is progressive and in many cases fatal from the sepsis.

in other parts of the body as well as the lungs. Chemotherapy affords the only hope of cure in severe cases.

**Infection of a lung infarct producing an abscess is a rare occurrence**  
**4 Carcinoma of Lung**—Two forms of abscess are encountered in pulmonary carcinoma. The first occurs from central breaking down of the growth as the result of degeneration and the walls of the cavity are irregular and uneven in thickness. This contrasts with the other form of abscess in which the cavity is central and the walls are uniform. The second form is an obstructive abscess occurring distal to the growth which has traversed and almost completely obstructed the bronchus.

**5 Infected Cysts**—A pulmonary or a hydatid cyst gives rise to a condition indistinguishable from an abscess when infection has reached the cavity from a bronchus.

**6 Direct Spread**—Subphrenic or perinephric abscess and amebic abscess of liver rupturing through the diaphragm into the lower lobe and oesophageal ulceration and growths are examples of infection which may produce an abscess in the lung. The pus is usually coughed up after rupture into a bronchus.

**7 Injuries**—Penetrating wounds may carry infection into the lung but abscess formation is rare unless foreign matter (piece of clothing bullet shell fragment) is retained in the lung tissue. The development of this abscess may not take place round the foreign body for some years after the original injury.

**Pathology**—The acute necrosis that precedes the actual abscess formation leads to destruction of tissue with the production of a slough which lies in the abscess cavity. The walls of the abscess consist of compressed and consolidated lung tissue and the lining shows all the characters of a pyogenic membrane. The draining bronchus is oedematous and obstructed, precluding the evacuation of the contents and the degree of obstruction determines the fate of the abscess. If the contents can drain away resolution is possible but usually the abscess distends progressively over a period of weeks until ulceration into a bronchus allows the abscess contents to drain.

Retention of secretions and persistence of infection account for the toxæmia and fever that are the principal features of the condition. Anaerobic organisms and sloughing tissue are responsible for the foul smell. The bacteriological picture is confused and pure cultures of a specific organism are only found in the case of staphylococcal and *B. Friedländeri* infection.

The situation of an obstructive abscess is important and nearly every example is confined to the posterior segment of the upper lobe or to the apex of the lower lobe. These are the only segmental bronchi that are dependent with the patient reclining or lying down. The presence of an abscess in any other region should be regarded as being possibly due to some other pathological factor e.g. a growth. The abscess as it distends lies close to the pleural surface and produces adhesions so that there are only 1 or 2 mm of lung tissue between the pleura and the lung cavity (Fig 240).

**Course**—An acute abscess may be coughed up during the first two or three weeks and rapid healing follows. This is common in children

but in adults a chronic abscess is more usual. In this event the signs and symptoms persist with varying severity until the abscess ruptures into a bronchus and is coughed up. The walls become fibrous and rigid, but if the contents are drained the compressed lung re-expands and obliterates the space. Normal healing by fibrosis usually follows but epithelialisation is possible in chronic cases and in this event a ring like radiological shadow persists representing a thin walled cavity which may become reinfected at a later date. Bronchiectatic changes are associated with long standing forms.

*Signs and Symptoms*—The onset is characterised by a sudden illness often associated with a rigor and high fever and the signs of pulmonary inflammation. There may be a definite history of an inhaled foreign body or of an operation but in recent years, possibly connected with the advent of chemotherapy many abscesses have a mild and insidious onset. Cough accompanied by sputum which rapidly becomes offensive is an early and only too easily recognised feature. The sputum is purulent yellow or black in colour and may be blood stained. The quantity varies, sometimes being minimal although the factor persists but attaining a volume of several ounces even a pint, if there is free drainage from the abscess. The signs are equivocal and practically never those of a pulmonary cavity. Dullness, diminished breath sounds and some râles are the most common findings, and localised tenderness over the abscess can be determined.



FIG 240

Long abscess. Long abscess with a fluid level in the anterior segment of the upper lobe. Lateral view gives the localisation.

Clubbing of the fingers and toes may develop rapidly and with the generalised toxæmia anaemia is severe.

*Radiological Examination*—In the early stages a pulmonary abscess appears as a rounded or triangular shadow in the translucent lung field. This shadow is situated with its base towards the periphery of the lung either in the posterior segment of the upper lobe or at the apex of the lower lobe. Both these areas are hidden by the shadow of the scapula and their detection is therefore a little more difficult. As soon as there is any rupture of the abscess the fluid level becomes apparent with a small clear zone of air above the more solid fluid in the rounded abscess itself. Well-defined shadowing lies in the periphery of this rounded area and represents the pneumonitis and fibrosis associated with the condition. It is essential in all cases to have lateral radiographs for it is only really in the lateral position that true localisation of the abscess can be obtained (Fig 240).

**Investigation**—After the radiological examination a careful attempt to study the bacteriology should be carried out but even though a large rounded shadow appears any attempt to aspirate the pus from within the lung is strictly contraindicated. Should an aspirating needle pass through a non adherent pleural layer the production of a total and very virulent form of empyema is most probable.

**Treatment—General Condition.**—Particular attention must be paid to the general condition in view of the severity of the toxæmia. The associated anæmia must also be combated either by drugs or by transfusions of blood.

**Postural Drainage.**—If an abscess has ruptured into a bronchus drainage can be encouraged by placing the patient in such a position that the draining bronchus is dependent. In the majority of abscesses this is achieved by placing the patient on the face with the head slightly downwards and the affected side a little higher than normal. In this way the base of the abscess at the posterior part of the upper lobe or at the apex of the lower lobe will be uppermost and drainage though not necessarily fully adequate will be encouraged.

**Drugs.**—Many drugs have been used in the treatment of lung abscess. More recently however the introduction of antibiotics has altered the picture considerably and modern treatment of lung abscess is largely dependent on their use. Penicillin is the most important but it should be realised that it will not be effective in ordinary routine small doses and must be used in massive and prolonged doses to obtain a beneficial result. The dose now used is 2 000 000 units per day for a period of four to six weeks.

If an organism sensitive to streptomycin is found this drug 1 gram per day can be used. Adequate chemotherapy has so altered the treatment that lung abscess can now be regarded as a medical rather than surgical condition. The effect of penicillin is to reduce the inflammatory changes round the abscess and thus to relieve the swelling in the bronchi and so encourage drainage and at the same time the contents appear to be liquefied and evacuated through the draining bronchus or bronchi. It is not uncommon to find that a thin ring-shaped outline is left at the end of treatment. This represents a thin walled and possibly epithelialised cavity which gives rise to no symptoms unless a recurrence of infection follows.

**Bronchoscopy**—Bronchoscopy is a useful measure not so much in treatment as to ensure that there is no obvious obstruction to the draining bronchi which may persist with the inflammatory changes. Bronchoscopy can confirm the presence of a foreign body or the existence of a growth.

**Surgical Measures.**—Formerly collapse therapy in the form of artificial pneumothorax, phrenic avulsion and even thoracoplasty were regarded as possible measures for treating a lung abscess by compression and attempted obliteration. These are methods fraught with considerable dangers and have no real place in treatment.

**Drainage of lung abscess (pneumonotomy)** was the standard treatment for a chronic lung abscess which had shown no attempt at resolution after several weeks expectant treatment. Drainage was carried out directly over the abscess where not more than 2 or 3 mm of lung would have to be traversed and this could be accomplished in one stage if the pleural layers were firmly adherent. If however and this was often the case the pleural layers were only held together by thin or filmy adhesions, the operation was performed in two stages. The first involved a resection of a length of

rib packing the space with a swab soaked in iodine to promote firm adhesion and subsequent closure of wound. After an interval of two weeks this was reopened and the surface of the lung cut into with diathermy until cavity was freely laid open. The complications of pneumonotomy formidable hæmorrhage from lung and cerebral abscess being among most common.

**Excision.**—Excision of a segment or lobe containing a lung abscess in acute stages is contra-indicated but a localised excision of the residuum virtually healed abscess and associated bronchiectatic areas is frequently carried out if there has been any recurrence of the infection in the same or site. These procedures consist in sharp febrile attacks accompanied by a cough and purulent probably offensive sputum. There is some radiological increase of shadowing in that area and once the condition has subsided under penicillin therapy the question of a segmental or lobe excision has to be considered.

The whole treatment of lung abscess and indeed of lung suppuration has altered considerably during the past two or three years, and what was an alarming and difficult problem has now become simplified, though there are still many anxious moments in the acute stage and complications are not completely avoided. The use of blood transfusions, of aerosol penicillin inhalation and other ancillary aids should not be overlooked if circumstances demand.

### BRONCHIECTASIS

By definition bronchiectasis denotes dilatation of the bronchi with or without superadded infection. Radiologically if a bronchus is dilated it is bronchiectatic but the definition of chronic bronchiectasis requires the presence of cough and sputum, in other words infection.

The present conception of bronchiectasis is largely based on the existence or presence of atelectasis as a preceding factor. If atelectasis occurs and persists the previously ventilated zone of lung is converted into an airless mass of small elastic fibres and almost complete absence of alveoli or aerating tissue. This elastic mass exerts traction on surrounding structures pulling the mediastinum towards itself elevates the diaphragm, contracting the chest wall downwards and produces compensatory emphysema of the adjacent lung. Within this contracted mass the bronchi are shortened and as a result more stumpy but this is not necessarily to be confused with bronchiectasis itself. In a stagnant or atelectatic area infection is likely to occur and to persist; some weakening of the peribronchial structures follows. Softened bronchi are liable to become stretched and to dilate. The amount of dilatation that is possible will depend upon the structure and resistance of the actual bronchial wall. In the case of large bronchi in which the firm elastic and cartilaginous structure makes them resistant to tubes the dilatation will be minimal and of a uniform character producing so-called cylindrical bronchiectasis. In smaller sized bronchi the dilatation will be more marked and a saccular or glove-finger-like enlargement is found. In a terminal bronchus, where the tube is only thinly protected considerable enlargement is possible thereby producing a cystic or grape-like appearance.

The clinical picture of bronchiectasis will be determined by the amount of infection that occurs in the distended and stagnant air tubes. Many cases of apparently advanced bronchiectasis are known to be comparatively dry but in others a persistent and prolonged infection produces considerable quantities of purulent sputum each day. The agent or object causing bronchial obstruction may be obvious as in the case of a foreign body but more usually glandular pressure is a less obvious cause. If then there is added some intercurrent infection or bronchitis leading to mucous secretion an obstructing plug is formed. If this plug completely occludes a lobar bronchus the rapid absorption of air will drag the mucus downwards into the finer air tubes rather like a horse's tail where the obstruction will again be confirmed. This explains why even though a sudden atelectasis or massive collapse occurs there is often no visible obstruction at the actual opening of the lobar bronchus. Glandular enlargement in children is common as a result of whooping-cough or primary tuberculous complex.

In addition to the possibility of obstruction of a bronchus by glandular pressure and by over-sticky or viscid mucus the question of infected particles inhaled from the upper air passages particularly the nasal sinuses has to be borne in mind. It is felt that in many cases of diffuse and patchy bronchiectasis infection from the nasal sinuses is a potent source both of obstructing material and of later infection.

The disease is most commonly found in the lower lobes and is frequently unilateral suggesting that a glandular obstruction may have been the predisposing cause. The condition can occur in very early life but surgical interest is centred on the disease when it appears in children and in young adults. Its occurrence in more elderly patients can also be noted and many cases of alleged chronic bronchitis are on closer investigation found to be due to bronchiectatic changes in the lung. Similarly in tuberculosis or any other pulmonary disease a certain amount of secondary bronchiectasis is almost always found, but it is not with these forms that we are principally concerned.

**Signs and Symptoms**—Cough and the production of mucopurulent sputum are the most characteristic features of the disease and the sputum varies from a trace up to some ounces. In the classic advanced case it will separate out into three layers an upper frothy layer a clear intervening layer and a thick sediment or deposit at the bottom. In such cases if the sputum is in any quantity the condition is almost certainly advanced and there will be marked foster. The volume of sputum that is coughed out each day should be carefully measured. Even so this cannot be regarded as an index of the total amount of pus secreted by the bronchiectatic areas each day since a large amount is invariably swallowed. This particularly applies to children who do not ordinarily expectorate until they have reached the age of 6 or 7 years. In them the cough is characterised by a wet or bubbly sound and if the character and volume of sputum is to be assessed a gastric lavage should be performed first thing in the morning. The majority of sufferers from clinical bronchiectasis are very liable to coughs and colds and may be described as distinctly catarrhal—sniffly in the nose with a continual chesty type of cough. Catarrhal

children with wet noses and wet coughs have also uneasy and unsteady bowels catarrhal indeed from nose to anus. Any cold caught by one of these patients invariably descends to the chest giving rise to increased cough and expectoration. Pneumonic attacks are also common and in many cases the history is characterised by the occurrence of several onslaughts of pneumonia, always in the same area. These represent retentions of secretions with some surrounding and additional pneumonitis rather than a true or classical lobar pneumonia. Hemoptysis is common and occurs in a large proportion of cases. Clubbing of the fingers does occur but is not specially prevalent in early cases.

The clinical signs are variable usually with some dullness over the affected base and loss of air entry and diminished air sounds. The characteristic feature is the persistence of leathery loud râles which alter on coughing but rarely disappear. Above all in children toxæmia and disability cannot be lost sight of. Such children with frequent colds and coughs are impeded in their ordinary schooling little better indeed than chronic invalids. In advanced cases with much involvement of the bronchial tree the secondary changes and fibrosis interfere with respiratory function and chronic disability with shortness of breath and cyanosis is noticeable.

**Bronchography**—Investigation of a suspected case of bronchiectasis is almost entirely dependent upon bronchography in which a radio-opaque oil is introduced into the bronchial tree so that a complete outline or pattern of the suspected areas is formed. The antero-posterior and in particular the lateral radiographs allow for an accurate determination of the air tubes involved and the general extent of the disease. This is essential before any surgery is contemplated.

Before bronchography is undertaken all pus and purulent material must be emptied from the air tubes by postural drainage. This involves placing the patient in a position in which dependent drainage is most possible and when the bases of the lungs are affected this implies a head-down position. Once the bronchi are clear the opaque oil (lipiodol neohydrol, dionosil) is introduced very slowly into the trachea over the back of the tongue through a catheter introduced between the vocal cords or by needle puncture through the crico-thyroid membrane. Then by posturing the patient the oil is allowed to trickle slowly down in order to map out the interior of the air tubes (Fig. 241). With the patient in a sitting posture the lower lobes are easily filled but when the middle lobe has to be outlined the patient must be inclined well forward, and in the case of the upper lobe so placed that the head is slightly downwards, the oil flowing upwards. It is customary to do one side at a time for if both sides are filled at the same sitting confusion in the lateral radiographs is inevitable since both sides will be overlapping. When every lobe of the lung has been outlined it is possible to determine the exact location and nature of the bronchiectatic changes. At the completion of the bronchogram it is important by suitable changes of posture to make the patient cough so that all available oil is expelled from the lungs to avoid leaving persistent radiological shadows. The operation is always performed under local anaesthesia, except in the case of babies or young children who are not co-operative and in whom a general anaesthetic will be required. Considerable skill is required to obtain good pictures.

**Bronchoscopy**—Bronchoscopy is a valuable method of investigation to be carried on in most cases, because unexpected foreign bodies may be detected and growths ulceration or other degree of inflammation visualised and the extent of damage determined.

**Complications—Empyema**—This is a common complication of bronchiectasis due to rupture of a bronchiectatic abscess or of transgression of the infection across the pleural cavity. The empyema is often localised and may be fetid. After correct drainage the symptoms of the bronchiectasis frequently subside and in some cases it is difficult to determine if an empyema has been the primary cause of the bronchiectasis as a result of a bronchopleural fistula or whether the empyema is secondary to a pre-existing bronchiectasis.

**Cerebral**—A brain abscess or meningitis may occur at any time. This infection, which reaches the brain by direct embolism through the systemic



FIG. 241

Bronchogram of advanced degree of bronchiectasis.

A, antero-posterior and B, lateral views.

circulation from the lungs produces a lesion which until recently was found to be fatal. Modern improvements in technique involving the use of chemotherapy and cerebral surgery have been able to save a number of the patients so affected. When the cerebral state has been cured the bronchiectatic lesion must be eradicated to prevent a recurrence.

**Treatment**—Treatment can be divided into *general* and *local*.

**General Treatment**—This includes the usual measures for the elimination of toxæmia—good diet and good economic conditions and above all the exclusion of septic foci where possible. The most important of these are the nasopharyngeal sinuses and tonsils, and here radical elimination of all sepsis is difficult so long as the patient is coughing up infective material from the lungs. In other words it is a vicious circle: the sepsis in the nose and throat may be inhaled into the lung and maintain infection; the sepsis from the lung particularly if postural drainage is used, will maintain the trouble in the sinuses. It is customary to try and remove the worst aspects of the sinus infection before considering any other treatment. Climate may



also play some part in the general health and it is noticeable that relatively dry and warm climates will favour the catarrhal type of subject, though where the bronchiectasis has probably been due primarily to gland obstruction little benefit will be noticed. The use of such drugs as creosote has a temporary beneficial effect but expectorants as a whole are rarely needed, since the cough is easily productive. Inhalation therapy particularly with penicillin in aerosol form certainly has a helpful action in removing some of the bacteria from the pus but this is not a form of treatment that can be persisted in indefinitely since if all the sensitive organisms are removed from the pus it may be found that coliform and other insensitive organisms are left behind.

**Local Conservative Treatment.**—Apart from the general measures local treatment of the lesion after it has been accurately localised is *postural drainage* to enable the pus to follow the action of gravity rather than have to be coughed out of the lung (Fig. 242)



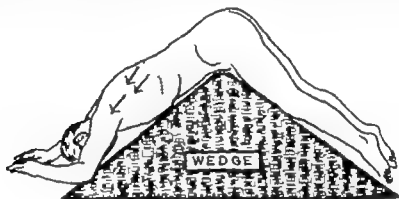

FIG. 242

Postural drainage of lower lobe bronchi.

Since bronchiectasis usually affects the base of the lung the correct postural position for drainage is with the patient head and face downwards. This can be achieved by inverting the body over a wedge whose centre should be at least 18 or 20 in. high. The body and head lying down one side of the incline the thighs and legs the other. If this form of treatment is carried out conscientiously for two to three hours a day even the most severe cases may gain considerable relief. It acts as a continuous drainage even though on occasions there may be much less cough than formerly. With intelligent patients it is sometimes possible to encourage them to sleep in this position and thus have six to eight hours of postural drainage without interference of their daily activities. If the bronchiectasis is situated towards the apex the erect posture is suitable and if it involves the middle lobes or lingula process of left lung then the patient lying flat on the back would be the correct drainage position but these factors must be carefully studied after the bronchograms have been examined.

**Operative Treatment.**—As a therapeutic measure bronchoscopy cannot be regarded as effective. The same applies to collapse therapy which at one time was thought to be of some value.

**Excision.**—Excision of the diseased segment or whole lung is the one measure that affords effective relief. After a number of years of endeavour during which the mortality was unfortunately high it has become possible to perform lobectomy safely and with as low mortality as any major operation and with results that can be regarded as extremely gratifying.

Mortality should certainly not be higher than 2 or 3 per cent and the recovery rate should lie between 80 to 90 per cent.

The effectiveness of the operation depends largely on the amount of lung tissue that has to be removed. Ideally the removal of one lobe is an eminently satisfactory procedure but if more than one lobe has to be excised the results are less good. Recently bilateral excision has been undertaken with increasing frequency the only problem being to determine how much lung can safely be removed from each side. Life is possible with one upper lobe on each side only but for satisfactory activities removal of more than two lower lobes should be regarded as an operation to be performed only if the symptoms urgently demand excision. In some cases it is also justifiable to do a palliative resection of a grossly damaged area of lung with the knowledge that the surgeon is leaving behind less seriously involved areas which could not, by virtue of their situation, be excised. In these cases the state of a patient coughing up a considerable volume of offensive sputum and suffering from a severe incapacity may be greatly improved. There is no contraindication to removal of the whole of one lung for bronchiectasis if all the lobes are involved this is not an infrequent finding in certain cases of cystic bronchiectasis of long standing.

*Assessment and Preparation for Operation*—Bilateral bronchograms in which every lobe and segment has been outlined are essential prerequisites. Following these a prolonged period of postural drainage and active breathing exercises should be carried out and the general condition improved to its utmost. There is no place for operation without adequate preparation. All systems of the body will have to be examined carefully and particular attention must be given to the upper respiratory tract to exclude the grosser forms of infection.

The modern operation of lobectomy or segmental resection has altered extensively from the original form of surgery in which the lung root including the vessels, was enveloped by a snare or tourniquet which controlled the vessels while the lung was being roughly amputated, after which the projecting stump was secured by sutures and oversewn. There were obvious dangers to this type of surgery which has now given place to a deliberate and accurate dissection of each element of the lung root after it has been properly identified and freed.

In the course of a lower lobectomy the lower lobe bronchus is identified and divided close to the upper lobe branch the pulmonary artery and its branches leading into the lobe are then dissected out and secured with thread ligatures next the pulmonary vein or its branches are secured and tied in the same manner and the lung apart from some adhesion in the depths of the fissure which is always poorly defined, will be free. In the case of the lower lobe the pulmonary ligament should be divided as a preliminary and at the highest part of this ligament the pulmonary vein itself will be found. The operation has no particular difficulties if the lung is not adherent but often as a result of previous inflammatory changes a vast number of pleural adhesions are present the division of which causes some degree of shock and a certain amount of hemorrhage. Furthermore in some cases the fusion of two lobes together and the absence of a well-defined anatomical fissure raises difficulties but lung tissue can be cut across and the raw surface secured and covered over by light suturing. A closed water-seal drain is inserted at the bottom of the pleural cavity and suction applied to remove effusion and air. The tube is removed only when the residual lobe has completely filled the interior of the chest.

The problem of anaesthesia has been partly solved by the introduction of blocking the bronchus or posturing the patient so that movement of the

mediastinum and drainage of secretions are not harmful during the course of operation. Since these matters have been partly solved the whole aspect of intrathoracic pulmonary surgery has been greatly improved. The average operation may take an hour and a quarter to an hour and a half in fairly straightforward cases but where there are massive adhesions the procedure may be extended to nearly double that time and a considerable degree of shock encountered. For this reason routine blood transfusions are used at operation and all available methods for resuscitation are at hand.

After the removal of a lobe the residual lung tissue in that side of the chest has to expand, or rather to over-expand so as to fill in the whole of the dead space. There may be some slight retraction of the diaphragm and mediastinum to the side of operation but the essential aim towards efficient recovery is that the remaining lung should re-expand and be fully active so that the two sides of the chest are balanced and move practically equally. For this reason intensive breathing exercises are most important since any patient will from pain and disinclination naturally tend to restrain full breathing in the post-operative phase. In a satisfactory case the residual lung tissue will fill up the empty space possibly within twenty four to forty eight hours. In others, re-expansion is slower and must be encouraged by breathing exercises and watched radiographically.

*The Complications of Operation*—The principal complication that follows lobectomy for bronchiectasis is atelectasis or collapse of the residual lung tissue. This happens in a high proportion of cases, possibly between one-third and one half and is due to inability of that lobe to expel accumulated secretion. In consequence the lobe becomes airless and tends to fall down into the bottom of the chest. If the obstruction can be removed by postural drainage and active physiotherapy the lung will aerate but frequently it is necessary to pass a bronchoscope and aspirate the mucous secretion that has collected after which the lung will start to re-expand. Loss of movement of the chest is the most certain sign that such a condition has occurred, particularly if it is associated with shortness of breath.

The other main complication is bronchopleural fistula resulting from failure of the bronchial stump to heal primarily. If a small leak has taken place (and this is usually accompanied by a minor degree of infection) there is a spread of bronchial contents into a dead space and almost certainly some infection of the pleura. This can usually be controlled by aspiration and chemotherapy but if a localized empyema develops drainage will be needed. In the early days of lobectomy routine drainage to anticipate infection was always practised but to-day only a small proportion of straightforward cases become infected. Normally a patient is out of bed two to three days after operation and should be ready to return home within two to three weeks the chest being completely filled by re-expanded lung.

When a segment of lung has to be removed the operation is often much more difficult since the segmental bronchus has to be secured from the depths of the lung tissue and an artificial fissure of lung made by deliberate dissection. This entails a good deal of bleeding and leakage of air from the raw lung surfaces, and as a result these cases will inevitably have to be drained for twenty four to forty-eight hours so as to remove any blood and to prevent the formation of a tension pneumothorax. The treatment of bronchiectasis by lobectomy is probably one of the most satisfactory performances in surgery and it owes much to associated conservative measures of treatment and chemotherapy.

## GROWTHS OF THE LUNG

Benign Tumours in the Lung are comparatively rare though the so-called *adenoma* of the bronchus is a well recognised entity. It arises from the mucous glands in the bronchial wall structure and extends both inside and outside the bronchus. It may remain small for a number of years and be completely symptomless but if projecting into the bronchus it may give rise to obstruction of that tube with resultant atelectasis or produce hæmorrhage which can be severe and frequent.

Some of these tumours can be removed by piecemeal excision through the bronchoscope but in view of their anatomical position a complete cure is hardly likely. The only satisfactory form of treatment is excision of the tumour. If it is situated in a lobar bronchus a lobectomy will suffice but if unfortunately it is located in the main stem bronchus a pneumonectomy may be the only remedy. Unhappily most of these tumours tend to be central rather than peripheral and require at least a lobectomy for their removal. The essential reason for surgery is that these tumours are progressive they produce collapse with secondary infection and bronchiectasis and in a proportion of cases they certainly undergo malignant change. Indeed many authorities regard these tumours as being malignant and records of metastases have been noted. In a few selected cases it may be possible to incise the bronchus and remove the tumour locally and then reconstitute the tube but this is only possible if no secondary changes have occurred in the lung beyond the mass.

Other benign tumours of lung have been recorded, but are really pathological curiosities. Chondroma hamartoma lipoma angioma neurofibroma, have all been listed and they may be diagnosed as a result of their mechanical pressure on the bronchus.

**Malignant Disease of the Lung** has increased greatly during the past few years. Some of this increase is undoubtedly due to better diagnostic facilities and the awareness of the frequency of the disease. But there has also been an absolute increase so that this form of cancer now ranks only just below that of the breast in its frequency and is already more common than carcinoma of the stomach.

Men are affected eight to ten times as often as women and the usual middle-age cancer group is that most commonly affected, but it has to be recognised that this disease can often occur in people of 20 and 30. It is regrettable that delays in diagnosis often result from members of the medical profession being unaware that this disease can occur in young and apparently fit people, and from the descriptions of cancer of the lung in most textbooks being those of advanced and hopelessly inoperable cases.

One etiological factor that has been established is the high incidence of cancer in cobalt mines (Schnoberg cancer) in which the workers are exposed to radio-active chrome. Other factors that occur in modern life have been held responsible. Cigarette smoking has recently been regarded as a predisposing factor and pollution of the atmosphere is another circumstance that cannot be ignored.

*Pathology*—A convenient classification of the different forms of pulmonary cancer can be given as follows—

1 The *squamous* type which occurs largely in big bronchi and gives rise by its extension across the lumen to obstructive symptoms such as collapse and bronchiectasis and even lung abscess. These forms can be recognised through the bronchoscope.

2 The *oatcell* type of cancer in which the shape of the cell suggests the name. This form tends to be a submucous diffuse involvement slowly obstructing the air tubes but producing in the early stages masses of enlarged regional glands and in consequence is not often suitable for surgical treatment.

3 *Adeno-carcinoma*, which tends to be a peripheral and circumscribed type of tumour in the lung field often causing no symptoms at all for a very long period. From the surgical point of view these tumours can be easily excised.

There are numerous variations between these grades and the course of the growths may be extremely slow. Symptoms will depend upon the structures involved and if the growth is extending in a silent area of lung it may have a life history that extends from eighteen months to two or even three years.

*Signs and Symptoms*—The features of malignant growths depend on the structures which they impinge upon or involve. A growth occurring within a bronchus may obstruct it giving rise to atelectasis, possibly with later infection or even lung abscess. It may press on a bronchus from outside and may induce more gradual forms of obstruction. If the pleura is involved pain is an early feature and an effusion may develop. This on aspiration may be found to be blood stained. If the *mediastinum* is involved the vagus or phrenic nerves can be affected and the heart and pericardium invaded causing cardiac irregularities. Involvement of the chest wall is not common, the growth tending to spread along the pleural planes rather than to invade the chest wall and appear as a subcutaneous mass.

The earliest symptom is *cough*. It is often confused with a post-influenzal one or with a smoker's cough which has become a little more troublesome as a result of a cold. If studied carefully it will be found that the intervals between an ordinary coughing habit become shorter and shorter. *Sputum* will depend upon the actual lung pathology. If there is any inflammation present purulent sputum may be ejected, which certainly will be the case if an abscess or bronchiectatic change has occurred. More usually a scanty mucoid sputum due to irritation is the result and the cough is essentially of an irritating non-productive

early sign, but one which unfortunately usually means that the growth is inoperable. Similarly if there is obstruction of the superior vena cava glandular enlargement can be suspected. The *phrenic nerves* may be involved as they lie on the pericardium, causing an elevation and paralysis on one side of the diaphragm a feature that will only be detected on radiography. Disturbance of the upper sympathetic chain may give rise to Horner's syndrome and this is usually associated with an atypical condition which is connected with considerable pain. This Pancoast tumour is really a carcinoma wedged in the apex of the lung and since it cannot expand silently early involvement of the brachial plexus and ribs is common.

Shortness of breath depends mainly on the speed with which lung tissue is put out of action. A gradual *atelectasis* is not likely to be associated with much disability but a sudden collapse of lung frequently produces shortness of breath and distress. A slight degree of pyrexia may be due to retention of secretions particularly if an inflammatory change in the lung is concerned. Loss of weight lassitude and other features of cachexia are not those of an early cancer and one of the commonest misleading features is when a patient taken into hospital may steadily put on weight and improve in general condition even though he has a quite advanced form of growth.

Cardiac irregularities in a patient of middle age should always be investigated with the likelihood of a growth extending along the pulmonary veins and involving the atrium. Clubbing of the fingers is sometimes associated, and a more exaggerated form pseudo-hypertrophic pulmonary osteo-arthritis is found in a proportion of cases the remarkable feature of this occurrence being that it is cured when the growth is removed.

Metastases from cancer of the lung can be divided into two groups, regional and distant. The regional glands are situated round the hilum and lung root and then involvement may be regarded as part of the initial clinical picture but distant metastases have a very diverse form. Deposits may be found in the axillary or supraclavicular glands but growths in bone in skin and in the suprarenal glands occur frequently. Cerebral deposits are also responsible for changes which give neurological signs only in the late stages. An altered mentality or slight variation in temperament should arouse suspicion.

*Diagnosis*—The clinical examination is important but the basis of all diagnosis in this condition is radiography when a completely unexpected opacity may be detected. The findings will depend on two factors—

1. The actual growth itself
2. Secondary changes in lung such as collapse abscess formation and so on.

A peripheral tumour may be small and rounded, looking exactly like a benign and encapsulated tumour. More advanced forms of growth fill the whole chest and fluid may add its opacity to that of the original condition. If an abscess is observed it can be of two types—

1. An obstructive abscess due to pressure of the growth on a bronchus.

- 2 To an actual breaking down of growth which gives a more irregular edge and a cavity wall or irregular thickness. In many cases there is some difficulty in differentiating an early growth from tuberculous or chronic inflammatory changes and here the progress of the case for the course of two or three weeks may alone give the correct answer in the absence of more positive signs.

**Bronchoscopy**—Inspection of the bronchial tree is essential in all cases of suspected carcinoma and indeed on rare occasions a growth not observed on X ray can be detected. More usually however the tumour may be seen if it is situated in the large bronchi and a fragment



FIG. 243

Carcinoma of lung. Abscess cavity due to breaking down of a growth in the apex of the lower lobe. Treated by pneumonectomy.

removed for biopsy. If any abnormality is found careful inspection should be made of the mobility of the bronchus, of any distortion or pressure signs that might indicate glands or similar structures that are pressing upon and deforming the air tubes.

**Bronchography**—Bronchography has a limited place in the diagnosis of bronchial carcinoma and should never be done as a prelude to bronchoscopy which is much more informative except in peripheral forms of growth (Fig 243).

**Sputum Examination.**—Examination of the sputum for malignant cells is a highly specialised investigation which may produce successful results in the right hands. The sputum is examined by the wet-stain method of Dudgeon or by special analytical methods for actual malignant cells that may have been expectorated.

*Treatment*—Following complete investigation and the establishment of the diagnosis of malignant disease only one course of treatment is possible—radical excision. This involves pneumonectomy with a block dissection of all the hilar glands which should be removed with the whole lung (Fig. 244). In special circumstances a more limited excision can be done in the form of a lobectomy but this cannot be guaranteed to give such good long term results. The use of radiotherapy has some symptomatic value but practically none as regards any curative effect. The question of operability depends on the age and general state of the patient and the situation of the growth. A young man with a small growth situated in the middle of the lung field is the ideal case for



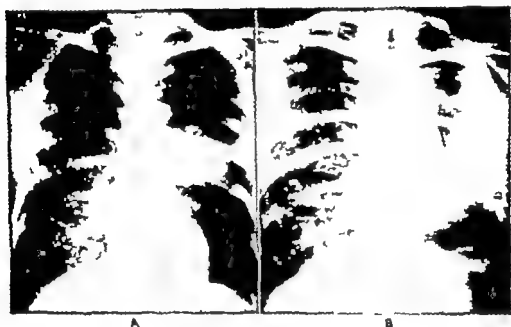

FIG. 44

Appearance of carcinoma of the lung. A, before B, after dissection pneumonectomy

surgery. The impossible case is one in which the mediastinum is involved and in which the patient's general condition will not support the loss of one lung. Between these lie the majority of cases which have to be selected for surgery.

Only about 15 to 20 per cent. of all cases of carcinoma of the lung can ever be considered as operable though this figure has been improving during the last few years owing to earlier diagnosis and greater awareness of the danger.

In about 40 per cent. of all the patients submitted to surgery the condition will be found to be inoperable or not suitable for radical removal. In other words the chest wall or mediastinum may be involved, or there may be glands which though even removed will leave some microscopical tissue behind.

*Operation*.—The operation of pneumonectomy is performed by opening the chest with a long posterolateral incision. The lung is then freed from adhesions and the pleura stripped away if at all.



Over the mediastinum a free dissection is made to include the glands, and the individual structures at the hilum are carefully dissected out and secured. These include the main bronchus which must be amputated close to the bifurcation and large pulmonary artery and two large pulmonary veins in addition to numerous minor vessels which are of less importance. The bronchus is secured by interrupted sutures and covered either by a pleural or intercostal muscle graft that has been cut at the time of the opening incision. The pericardium can be excised to increase the extent of the operation and the vessels ligated intrapericardially.

Specialised anaesthesia, blood transfusions and oxygen are administered during the procedure and after operation the two latter can be continued. The effect of the operation is not usually very disturbing constitutionally except in ill-conditioned patients, and the immediate recovery rate from operation is high, but the possibility of complications such as heart failure, infection of the dead space or broncho-pleural fistula give rise to a mortality rate that is approximately 8 or 12 per cent. In favourable cases the patient is out of bed within the first two or three days, is ambulant at the end of a week and is fit to leave hospital in three weeks.

The dead space left in the hemithorax after removal of the lung obliterates slowly by the mediastinum and chest-wall and diaphragm tending to retract into the space which is also filled by layers of deposited fibrin from the effusion that inevitably collects. In the course of six months the whole space may have become almost obliterated, and it is only necessary in cases of infection to perform any kind of thoracoplastic operation to reduce this space. The traction on the mediastinum is considerable but is tolerated adequately. About 40 to 50 per cent. of cases treated by pneumonectomy die at the end of two years from recurrence but they usually do so comfortably. Those who survive the two-year period have a reasonable expectation of life. The fairly fit patient who has undergone pneumonectomy should be able to resume his normal occupation so long as this does not involve any heavy exertions.

**Endothelioma of the Pleura.**—Endothelioma of the pleura is a rare condition which produces effusions frequently blood-stained, and is easily confused with a diffuse pulmonary cancerous spread across the membrane.

**Sarcoma of the Lung.**—Sarcoma of the lung is a relatively rare condition usually rapidly progressive which filling the whole of one side of the chest presses upon the heart and mediastinum and causes death.

**Secondary Deposits of Malignant Disease in the Lung.**—Secondary deposits of malignant disease in the lung have on occasions been removed accidentally or deliberately. There is a possible case to be made out for removal of an isolated single secondary though quite clearly the chance of secondaries in other parts of the body will have to be considered.

Deposits from hypernephroma producing hæmoptysis have been removed with subsequent relief for some period.

## THE CHEST

## MEDIASTINAL TUMOURS

**Thyroid.**—The extension of thyroid tissue below the upper thoracic inlet is common but in most cases it is not of marked significance though it may give rise to symptoms of difficulty in swallowing or in breathing due to displacement of œsophagus and trachea. The plunging goitre is an example of this and at operation this form can usually safely be removed through the ordinary collar incision. The types of goitre that come within the realm of the thoracic surgeon are those that are firmly impacted below the suprasternal notch with marked displacement of the trachea. They may have an attenuated attachment with the main mass of the thyroid gland and can even occur as small rounded shadows below the level of the arch of the aorta and posterior to the œsophagus. If it is not possible to remove these tumours through the neck, the sternum can be split down for a short part of its length and the divided pieces strongly retracted. This exposes the upper mediastinum and enables the tumour to be delivered.

**Thymus.**—Enlargement of the thymus persisting into adult life and tumours of that organ are sometimes associated with signs and symptoms of myasthenia gravis. To put it in another way myasthenia gravis is often accompanied by an unusual enlargement of the thymus gland or even of a benign tumour. In such event the upper mediastinum is explored and the thymus is removed. Considerable improvement or even cure of the condition may be achieved. In the area of the thymus the proximity of the two pleural sacs and the pericardium will indicate the necessity for care. Should a pneumothorax occur on one or both sides the anaesthetist will have to control the situation until the wound is closed.

Malignant tumours of the thymus are not amenable to surgery but respond readily to deep X ray therapy. Unfortunately early recurrence is usual.

**Teratoma.**—These tumours are congenital in origin arising in the upper part of the anterior mediastinum. They may present as simple cysts containing sebaceous material others also benign are semi-solid and contain ectodermal elements but there are malignant forms which are rapidly fatal.

As these tumours grow they spread from the midline into one of the lung fields and though covered by mediastinal pleura may become adherent to lung. Centrally by virtue of their origin they are firmly attached to mediastinal structures but as a result of expansion and pressure a cyst may rupture into a bronchus producing hæmorrhage and the expectoration of sebaceous material and possibly hairs. The signs and symptoms depend on the situation of the tumour which if pressing on a bronchus or trachea will produce cough and even without this, their size filling almost the whole of one side of the chest wall causes shortness of breath. Infection of a cyst which ruptures is common.

Radiological investigation shows a rounded shadow spreading from the anterior mediastinum into the lung fields. Calcification of the walls

is common and bone or teeth may be seen. There is often transmitted pulsation which can be confused with an aneurysm or other cystic tumours.

*Treatment*—Excision of these tumours should be carried out as soon as they are diagnosed since the procedure is more simple when the tumour is small and not adherent. Malignant teratoma respond well temporarily to radiotherapy. With a large cyst excision may not be practicable and the relief of pressure sometimes can be obtained by marsupialisation, bringing the open cyst walls to the skin surface and producing a permanent sinus. The lining can then be treated by caustics.

*Cysts of the Foregut*.—Cysts lined with ciliated epithelium arising close to the trachea—paratracheal cysts—probably originate from the primitive foregut and present as small rounded masses close to the bifurcation of the trachea. They contain mucus or chocolate-coloured fluid due to altered blood.

Enterogenous or oesophageal cysts arise in close connection with the gullet and may contain elements of gastric and even pancreatic tissue. Pharyngeal diverticula are also occasionally found the most common type being in the region of the inferior constrictor muscle.

*Lymphadenopathy*—Lymphatic gland enlargement due to Hodgkin's disease, lymphosarcoma or any of the reticulosus group are commonly seen in the mediastinum where they produce rounded X ray shadows and, if enlarged, pressure signs.

Lymphadenoma commonly occurs in the upper mediastinum and is associated with the general signs of Hodgkin's disease though the condition may be localised to the chest for some time.

Lymphosarcoma is a more rapidly growing and diffuse mass in the upper mediastinum involving the superior vena cava and producing respiratory distress. Both these conditions respond to radiotherapy lymphosarcoma being more sensitive but also being more ready to recur. Nitrogen mustard can be injected intravenously and procures some reduction in size of these tumours.

*Neurofibroma*.—Benign tumours arising from the intercostal nerves close to the intervertebral foramina are the most common rounded tumours seen in the chest. They may arise from the nerve sheath, from the sympathetic chain or from a posterior root ganglion. When they originate within the foramen part of the tumour may lie within the spinal cord and give pressure signs there—"dumb-bell tumour". These tumours are symptomless unless they produce pressure changes on the ribs or surrounding tissue by their size. Radiologically these rounded masses lie in the paravertebral gutter and may be discovered accidentally as a result of routine X ray examination. They should be removed surgically with their capsule as a proportion have been shown to undergo malignant change. If left untreated they progressively increase in size.

Pleural cysts containing clear fluid, lipomata and other simple tumours are occasionally encountered. These are usually removed because of uncertainty in diagnosis.

## THE CHEST

## PULMONARY TUBERCULOSIS

The steadily increasing co-operation of physician and surgeon in the treatment of certain types of pulmonary tuberculosis necessitates a short description of the operations used and their indications. It is not intended to discuss the etiology, pathology, diagnosis or treatment of pulmonary tuberculosis in general. These will be found in the textbooks on medicine.

All treatment in pulmonary tuberculosis is directed towards the maintenance of rest of the active lesions so that they will develop the healing phase and become surrounded by fibrous tissue and encapsulation. Rest is the basis of the measures included under the general heading of sanatorium regime and treatment. But even when the disease process has been arrested or become quiescent certain complications in the actual lung tissue may require some additional method of treatment. The aim of most surgical measures is to relax the lung so that it can contract down and reduce its size. This is in essence a splinting used in bone and joint forms of tuberculosis. During the past two years considerable changes in the approach to tuberculosis have resulted from the introduction of chemotherapy which involves the use of streptomycin, para-aminosalicylic acid (P.A.S.) and isonicotinic acid hydrazide (I.N.A.H.). These drugs have a definite action on the tuberculous process and tend to alter our conception of treatment to some extent but not to the exclusion of basic principles.

**Pathology**—There are certain aspects of the pathological changes in pulmonary tuberculosis with which surgery is intimately concerned. The first of these is the fibrous retraction or contraction of the healing tissue after the active process has become quiescent. This fibrosis is very powerful and a lesion at an apex for example will give rise to flattening of the chest and pull on the mediastinum with angulation of the trachea and displacement of the heart.

The second important factor is the formation of cavities. Put in a simple way the cavity is primarily the result of a process of ulceration in the terminal bronchi or alveolar tissue. Several areas of caseation break down liquefy and form small ulcerated cavities. These coalesce and produce a single irregular ragged cavity of varying size. There is also in addition a good deal of endobronchitis or narrowing of the bronchi whereby air tends to become trapped within the ulcerated area without free egress. As a result this steady increase of air within the cavity leads to its distension to the spherical form which we recognise as a round cavity in the X ray picture.

It is with this fibrosis and cavitation that surgery is intimately concerned. If disease is active the place of surgery is limited since there is a risk of further exacerbation but when the disease has become arrested fibrosis and cavitation can be dealt with by surgery.

In addition to the symptoms caused by the presence of cavities there is the continued risk that if they persist, further extension of disease is probable. Therefore wherever possible cavities should be closed or obliterated and fibrotic retraction should be reduced. If

cavities are successfully closed a patient who is expectorating tubercle bacilli may become a closed case and lose all the symptoms attributable to the disease and so become arrested or quiescent.

**PRINCIPLES OF TREATMENT**—Relaxation of lung may be obtained by two main methods viz by admission of air into the closed pleural cavity or by reducing the size of the thorax itself.

In the first instance air is admitted into the pleural cavity and as the pneumothorax is produced the lung retracts centrally and allows the cavities in its substance to become smaller and finally close. This artificial pneumothorax is an extremely valuable form of treatment but the absence of pleural adhesions is essential to its success.

The second main principle reduction in size of the thorax itself is obtained either by removal of ribs (thoracoplasty) or paralysis of the diaphragm by crushing or division of the phrenic nerve.

Excision of a diseased area usually including a cavity has become increasingly popular in the past few years. A segment a lobe or the whole lung can be removed according to circumstances. In this country excision is reserved for patients in whom collapse therapy has failed or would be unsuitable.

Selection of the appropriate measures demands the closest co-operation between physician and surgeon in all stages of the patient's actual illness convalescence recovery and future. One procedure may tide him over one particular phase at another stage different perhaps more permanent measures may be required to obtain a more efficient degree of rest and relaxation.

The types of operation will now be enumerated and their spheres of usefulness briefly indicated.

**Artificial Pneumothorax.**—When air is introduced into the pleural cavity the elastic lung retracts from the chest wall, and if no adhesions are present the diseased area will contract while the process of healing proceeds (selective collapse).

Air however tends to be quickly absorbed from the pleura one filling is not adequate and once the pneumothorax has been established refills have to be given at intervals of one two or three weeks, and to be continued for a period of three to five years if ultimate healing is to be obtained.

The operation of refilling is simple air is injected through a special needle and control of the amount of air introduced into the pleural cavity is checked by manometric measurements, which are recorded on each occasion. The operation has the advantage of being flexible in character and can be abandoned quickly should any untoward event arise. The main complication is effusion into the pleural cavity. This may be transitory but it may result in fusion of the pleural layers and obliteration of the pneumothorax space and even of the production of a tuberculous empyema which is a serious complication. It is certainly the most simple procedure available but it has to be selected with as much care as the more major operations.

**Thoracoscopy and Division of Adhesions.**—In many cases of artificial pneumothorax collapse of the lung cannot be complete on account of adhesions between the lung and the chest-wall. If these adhesions are long and thin they can be divided with an electric cautery visualised through a telescope but if there are many or massive adhesions the chance of freeing the lung from the inside of the chest wall is small. The operation consists in introducing

an endoscope (a light and telescope) and an electrocautery which is required to arrest any bleeding in the actual adhesion itself and occasionally to arrest more vigorous hæmorrhage from an intercostal vessel or even a mediastinal one. Considerable judgment and experience are required to know how much can safely be done without producing a sharp pleural reaction, effusion and even an empyema. Most cases of pneumothorax require this operation to make the collapse of the lung effective and to obtain retraction of the diseased area.

**Extrapleural Operations.—DIAPHRAGMATIC PARALYSIS.**—If a phrenic nerve is divided or crushed paralysis of that side of the diaphragm will result, and the dome of the diaphragm will ascend into the chest and reduce the size of the thorax. The effects of the elevation is most marked on the middle and lower parts of the lung and less towards the apex. In consequence the lesions in the lower parts of the lung are more suitable for this form of operation than those higher placed.

The operation consists in exposing the phrenic nerve in the base of the neck just above the clavicle where it is crossing the scalenus anticus muscle. The usual practice is to crush the nerve which paralyzes it for a period of four to six months. The operation is only partly effective by itself but if used in conjunction with other procedures, notably pneumoperitoneum it may be of considerable value. It should be regarded as a temporary supplementary operation, and it has the merit of being one which runs no risk of producing any pleural reaction.

**PNEUMOPERITONEUM.**—Injection of air into the peritoneal cavity follows the same principles as pneumothorax with regular refills the effect of the air within the abdominal cavity being to force the diaphragm up into the chest. If this is combined with phrenic paralysis a considerable elevation of the dome of the diaphragm may be achieved. It is useful if other measures are not suitable and also if a damping-down of the tuberculous process is required before a more permanent measure of collapse is contemplated.

**EXTRAPLEURAL PNEUMOLYSIS.**—If the two pleural layers are firmly adherent it is possible to free them from the deep surface of the ribs by blunt dissection in the plane of the endothoracic fascia. This is often seen at post-mortem when the lungs are being torn from the thoracic cage and a bare area is left by both layers of pleura being stripped away. Surgically the operation is carried out by the removal of a short length of rib and then pushing away the adherent pleural layers under the ribs and carrying out this blunt dissection over the apex and across the mediastinum down to the roots of the lung. The whole apex of the lung is freed as far down as the 4th rib in front and the 9th or 10th rib behind producing a large dead space and considerable collapse of lung. This collapse however is not maintained by itself as the lung tends to re-expand, and the pneumolysis has to be maintained by using—

- 1 Refills of air—*extrapleural pneumothorax*—on the same lines as in artificial pneumothorax but using a much greater degree of pressure.
- 2 By introduction of some inert substance such as a polythene pack, (a polythene bag filled with strips of the same material) or using plastic balls made of lucite or some similar inert substance.

The effect of the blunt dissection and the extensive raw space is to produce a copious serous and bloody exudate which has to be aspirated. Then refills can be continued or the operation can be considered as concluded if "plombage" filling has been used. The extrapleural procedures have a certain sphere of utility when more permanent types of operation, such as thoracoplasty are not considered suitable.

**Thoracoplasty**—If the ribs are removed from the chest-wall the underlying lung will retract and remain collapsed. The usual form of thoracoplasty is directed at collapse of the apex of the lung and involves removal of the upper six or seven ribs, with an apicolysis or complete freeing of the apex of lung after the ribs have been removed. In this way a concentric collapse is achieved and the operation can be designed to cover the area of disease in the individual patient.

The standard operation consists in removing the ribs in two or three stages. At the first stage the upper two ribs and the back ends of the 3rd and possibly 4th are excised and an extensive apicolysis performed. Two to three weeks later a second operation is carried out, and the anterior ends



FIG. 243

Right-sided pulmonary tuberculosis of the upper lobe.

A, before; B, after partial thoracoplasty

of the 3rd and 4th ribs with additional lengths of the 5th 6th and 7th are removed. This latter procedure can be carried out in two stages if necessary. The incision, which is made posteriorly between the spine and vertebral border of the scapula, involves division of all the muscles holding the scapula to the chest-wall. At the completion of the second stage the scapula usually falls in against the dead space that has been formed and helps to obliterate it. The advantages are that it is a permanent operation, tailor made to the individual case, and assurance can safely be given that practically no deformity will follow a well treated case (Fig. 245). Many modifications are used and recorded, but the principle in all is the same: i.e. resection of ribs and apicolysis to obtain a concentric relaxation. The mortality of the operation is below 5 per cent and the results are satisfactory in that about four fifths of the patients obtain an excellent result.

**Cavernostomy**—A very large cavity apparently impossible to treat by any collapse therapy may be drained either by the insertion of a small tube and suction drainage or by a formal cavernostomy in which the cavity is laid widely open and allowed to granulate. The operation has a limited field, but the application of streptomycin to the interior of the cavity itself has led to some excellent results.

**Excision of Lung.**—Until recently it was considered bad practice to attempt excision of tuberculous lung owing to the dangers of exacerbation of disease but during the past few years this risk has been found slight and many cavities and solid foci of disease have been submitted to segmental removal lobectomy or even pneumonectomy. With the use of chemotherapy and modern surgical technique success can be obtained in a high proportion of cases. The technique of the operations does not differ from that described under bronchiectasis though particular care has to be taken over the closure of the bronchus to avoid the risk of a fistula and later infection of the pleural cavity. When the excision is extensive a simultaneous or subsequent

FIG. 216

Tuberculous empyema with the underlying lung heavily diseased. Treated by excision of the whole pleura and lung in pleuro-pneumectomy

thoracoplasty will be required to obliterate dead space and to prevent over-stretching of residual lung

**Selection of Cases.**—As will have been gathered from the variety of operations that are used, a selection of the appropriate treatment for the particular patient is not a simple matter and indeed in few instances is the position quite straightforward. The ideal case for collapse therapy is a small cavity at one apex surrounded by a slight amount of disease with nothing on the opposite side. It is often necessary to try one form of collapse therapy at one time and then to follow it later with a more permanent form, and in many cases to undertake bilateral treatment such as pneumothorax on one side with a thoracoplasty on the other. The tuberculous process is an ever changing picture and the operations must be selected and chosen according to the phase and activity of the patient's disease.

**Tuberculous Pleural Effusions.**—The most simple involvement of the tuberculous pleura is a dry pleurisy recognised clinically as a rub without the formation of much fluid more frequently however as a pleural effusion following a primary complex or occurring as a secondary process, usually in



the course of artificial pneumothorax treatment. These conditions require little active treatment unless there is a large accumulation of fluid which interferes with lung function. It can then be aspirated.

The more difficult types of effusion are those which after becoming turbid as a result of cellular exudate and probably the presence of tubercle bacilli, turn into frank pus. At this stage it is almost certain that there will be tuberculous granulation tissue in the pleural membrane. When this occurs fibrin is laid down from the effusion and this cicatrises over the lung surface and chest-wall and forms a rigid constricting membrane. Treatment should therefore aim at early expansion of lung before it has become too bound down. This can be achieved in the early stages by frequent and complete aspirations and trying to effect the re-expansion of the diseased area and obliterate this extensive tuberculous area. At the completion of each aspiration the introduction of streptomycin probably helps in arresting the local disease. Should, however, aspiration fail to re-expand the lung a chronic dead space will be left and sooner or later the abscess will rupture into lung causing a bronchopleural fistula with flooding of the lung with tuberculous pus, or it may track outwards through the chest-wall to form a subcutaneous cold abscess and later multiple fistulae. In this case two alternatives are open. One is to perform an extensive thoracoplasty and allow the chest wall to fall in against the lung. The second is a more drastic procedure requiring the removal of the lung and pleura intact—a pleuropneumonectomy. The severity of these operations is indisputable but chronic purulent tuberculous empyema is a condition fraught with many dangers.

## SURGERY OF THE HEART

The rapid development of cardiac surgery has brought a number of conditions within the scope of practical surgical application. These include surgery of the pericardium, surgery of certain forms of congenital heart disease and the surgery of cardiac valvular disease.

### PERICARDIUM

Transient pericardial effusions rarely cause much embarrassment, but if a chronic effusion develops as in the case of a tuberculous pericarditis pressure is exerted around the heart which cannot relax adequately and thus loses the power of its beat. The syndrome of pressure on the heart produced in this way is referred to as *cardiac tamponade*. The three main features of chronic tamponade are a weak and rapid pulse, raising of the venous pressure which can be detected by engorgement of the jugular veins in the neck, and a quiet or silent heart in which the sounds are reduced and diminished, and on fluoroscopy the heart shadow appears as a silent immobile shadow. In the later stages of tamponade the raised venous pressure leads to enlargement of the liver with consequent ascites and oedema of the legs. If the compression on the heart is produced by fluid, aspiration is indicated. The site for aspiration should be between the costal margin and the xiphisternum, working upwards outside the peritoneum and through the thin sheet of the diaphragm into the outer surface of the pericardium. The anterior sites for puncture of the pericardium are undesirable and invariably involve damage to the pleura and

should not be used unless the other route is impracticable. Rheumatic effusions practically never produce the signs of tamponade, the most common cause for which is tuberculous infection which later proceeds to calcification and to the syndrome of constrictive pericarditis.

*Constrictive Pericarditis*—In constrictive pericarditis the condition of tamponade is more clearly defined, and the most obvious features are ascites and an enlarged liver. On occasions there is a long history but sometimes there is only a short clinical history which is at variance with the presence of advanced calcification in the pericardium. The only effective treatment is surgical excision of the constricting pericardium which can be approached through the left chest. Both layers of pericardium must be removed from as wide areas of the ventricles as practicable. Liberation of the whole heart at one operation is not possible and not necessary so long as the diastolic phase of the heart action is improved. Decortication should only be carried out when it is certain that the tuberculous process has become arrested. The results of the operation are usually satisfactory though there is a considerable mortality in the more severe and advanced cases.

### PATENT DUCTUS ARTERIOSUS

Persistence of the ductus arteriosus into post natal life produces a fistula between the systemic and pulmonary circulations which is recognised by the characteristic Gibson murmur heard over the left second interspace. The dangers of the condition lie in the fact that infective endocarditis is common in these patients and that to overcome the loss of blood through the fistula the left heart enlarges and may even fail. Moreover the sufferers from this trouble are invariably chronic invalids, partly from the knowledge of their disease and from the restrictions placed on them. The expectancy of life is heavily curtailed and few patients reach middle age. Surgical treatment consists in ligating or dividing the patent ductus and thereby obliterating the fistula and leading to a normal circulation. The operation is performed by opening the left chest and incising the mediastinal pleura over the site of the ductus which is found just above the recurrent laryngeal nerve. With very careful dissection the ductus is encircled and secured by tightly tied non absorbable ligatures or divided between special clamps prior to suture of the cut ends. The results of this operation are highly satisfactory and the mortality only 1 or 2 per cent.

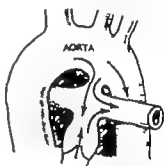

FIG. 247

Patent ductus arteriosus, illustrating the shunt from the systemic toward the pulmonary circulation.

### COARCTATION OF THE AORTA

This condition consists in stenosis or stricture of the aorta at the level of the ductus arteriosus and the obstruction to the circulation

results in an extremely low blood pressure to all parts of the body below that level recognised by absence of the femoral artery pulse. Above the coarctation signs of hypertension are found, with headache and giddiness developing when the condition becomes marked. In the later stages heart failure results. The circulation to the lower part of the body is helped by the development of enormous collateral channels along the intercostal and posterior scapular vessels which may be palpable.

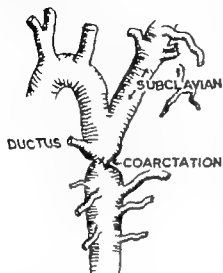

FIG. 48

Coarctation of aorta at typical site showing the immense collateral circulation.

The state is often symptomless in young life but there comes a definite disability generally about the age of 25 to 30 when arteriosclerotic changes develop and the signs of hypertension become obvious. Surgical treatment consists in excision of the stricture with an end-to-end junction of the aorta. The operation is one of some severity and is not without risk, but it does restore the circulation to the lower limbs and relieves the patients of their symptoms as well as reducing the hypertension and its dangers. The operation is probably not practicable

above the middle thirties and should be carried out at the youngest possible age where the tissues are flexible and where the large collateral vessels are not present and do not show signs of brittleness. If untreated most patients will die before middle age.

### PULMONARY STENOSIS

The tetralogy of Fallot is the most common example of pulmonary stenosis whereby blood is prevented from entering the lungs and becoming adequately oxygenated. If life is to continue the compensatory mechanism of allowing an outflow from the right ventricle into the aorta occurs through a deficiency in the upper part of the inter-ventricular septum. Cyanosis and shortness of breath are the two most prominent features of the condition the cyanosis being partly due to the lack of oxygenation and partly because venous blood from the right ventricle is entering directly into the aorta. Polycythemia is another feature and the red cell count may be raised up to 7 or even 10 million cells with the haemoglobin up to 160 to 200 per cent. Clubbing of the fingers and toes is marked, but above all the disability of the patient is the striking feature small children being unable to walk more than a very limited distance without becoming extremely short of breath and then squatting to try and recover.

The assessment of these patients is difficult since there are a number of variations in the cardiac abnormalities some of which would not be suitable for surgery. The surgical treatment consists in

making an anastomosis between a systemic vessel and a pulmonary artery so that part of the systemic circulation which is already blue may be deflected into the lung fields and fully oxygenated. The operation which bears Blalock's name aims at an anastomosis between a subclavian artery into a right or left pulmonary artery and the blood is thus deflected into the lungs and oxygenated. To all intents an artificial ductus arteriosus is constructed and the fistula allows a greater sphere of activity to the patient even though it is obvious that the operation though relieving does not cure the cardiac condition. The operation requires a high degree of technical skill and in experienced

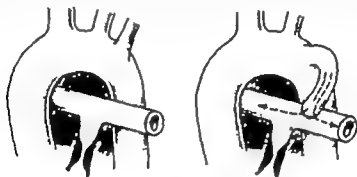

FIG. 49

Principle of the anastomotic or indirect operation (Blalock). The subclavian artery is joined to the side of the pulmonary artery

hands has a mortality of 10 or 12 per cent. The results, however, are extremely gratifying in the amount of activity that is allowed to these patients who are otherwise doomed to a complete disability and an early death.

An alternative to the anastomotic type of treatment is a direct attack or approach on the valve or stenosis which is carried out by incising the anterior wall of the right ventricle and introducing a valvotome or punch to widen the opening and allow for a greater flow of blood into the lungs.

### MITRAL STENOSIS

During the past few years certain cases of mitral stenosis have been treated surgically, the standard operation being a widening or splitting of the stenotic opening which is approached with the finger through the left atrial appendix.

The clinical signs of mitral stenosis are described in medical textbooks though there are some features which surgical experience has emphasised. The condition is always the sequel of rheumatic fever and, though some degree of stenosis may develop rapidly, it is of no clinical significance for a number of years that is until the opening has narrowed to such an extent that it does not allow an adequate amount of blood to enter the left ventricle. The systemic output is reduced, the aorta is small and the patient's physique and nutrition poor. Behind the stenosis there is a steady build up of pressure in the left atrium and this is referred back through the

pulmonary veins into the capillary bed and thence to the pulmonary arteries and finally the right ventricle. The pressure in the pulmonary circuit is raised considerably as time goes on.

The selection of patients for surgery depends on a number of factors of which a long interval from the last signs of rheumatic activity is the most important. The patient's age should be between 20 and 50 the mitral valve alone should be involved and there should be signs of pulmonary hypertension. The ideal criteria are rarely present and surgery can be undertaken safely in patients with moderately enlarged hearts auricular fibrillation and attacks of pulmonary oedema. The principal symptoms will be increasing disability with shortness of breath the patient usually a woman is unable to do her own shopping or to climb stairs and has to sleep at night with several pillows.

Careful medical assessment and treatment of any signs of heart failure are essential before operation is considered, and in some cases detailed investigation such as cardiac catheterisation will be required.

**Mitral Valvotomy** — The normal loose cusps of the mitral valve which are prevented from being blown too far back into the atrium by the papillary muscles and chordae tendineae constitute a perfect non return valve. There is a central blood channel either side of which is a supporting channel where the attachments of the chordae are most marked. The rheumatic process appears to affect the edges of the cusps which become fused to leave a narrowed opening in the site of the blood channel.

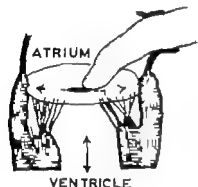

FIG. 230

Principle of the operation of valvotomy for mitral stenosis.

The chordae may also be involved and scarred. Scarring may also involve the valve leaf as a whole and calcification is common, but in simple cases the edges are stuck together either side of the blood channel—the line of the commissures—and can be split open with firm pressure from the finger. In scarred advanced cases the valve is drawn into a fibrotic cone with a small fish mouth opening little effective can be done in this instance.

**Operation** — Through a wide antero-lateral or postero-lateral thoracotomy the left chest is opened and the pericardium incised close to the phrenic nerve. The large left atrial appendix is exposed and this is held with a light clamp while its tip is cut off. The index finger of the right hand is inserted through this incision and the stenotic opening felt with the finger tip which is then pressed antero-laterally and postero-medially with considerable force to rupture the commissures or lines of valve fusion. If finger pressure fails a sharp instrument attached to the finger may succeed in making a wide opening or reconstituting the valve. The opening in the atrium is secured by simple sutures and the pericardium loosely closed. The heart supports the interference well though it is in occasional ectopic beats and irregular rhythm.

The main danger of the operation is hæmorrhage from a tear in the atrial wall but this is a rare occurrence and more complications occur from dislodged atrial thrombi which can sometimes produce cerebral embolism. The mortality of this operation is well under 7 per cent and a dramatic improvement is obtained in a high proportion of cases. There is little evidence to date that a stenosis recurs unless there is further rheumatic activity.

Other valvular lesions have been treated but are not well established as a regular part of surgery. Aortic stenosis in which the valve is dilated or incised by a long fine instrument introduced through the left ventricle has possibilities particularly if the stenosis is of rheumatic origin. Mitral regurgitation can be treated by using a pedicled strip of pericardium and passing it over the gap in the valve in the form of a sling though here the results are variable as they are also with similar operations in aortic regurgitation.

T HOLMES SELLORS

## CHAPTER XXV

### THE BREAST

**A****NATOMY**—The breast lies in the subcutaneous tissues covering the chest-wall. In its fully developed virgin state it is roughly hemispherical and extends from the 2nd to the 6th rib and from the edge of the sternum to the mid-axillary line. It has a well-defined prolongation along the lower margin of the pectoralis major muscle, the axillary tail which extends into the lower part of the axilla. It lies mainly on the pectoralis major muscle but overlaps on to the serratus magnus and abdominal external oblique muscles. It is ensheathed by the superficial fascia which splits to enclose it and from the laminae thus formed fibrous processes spread into the gland to support its lobes. From the anterior lamina particularly in the upper half fibrous strands extend to the skin and are known as the suspensory ligaments of Cooper. Just below and internal to the centre of the gland is the nipple placed in the middle of a circular area of pigmented rugose skin—the areola, the surface of which is studded with numerous small projections due to specialised sebaceous glands, the follicles of Montgomery. The summit of the nipple is perforated by the orifices of the lactiferous ducts. The breast is composed of from fifteen to twenty lobes each of which is pyramidal with its apex at the nipple. Each is complete in itself and consists of lobules of secreting tubules, and is drained by one main duct viz. the lactiferous duct, which on approaching the surface dilates to form an ampulla and then narrows again to reach the nipple. After lactation the breast loses its firm compact structure and becomes more fleshy more bulky and more pendulous. After the menopause its tubules atrophy and it becomes shrunken.

The blood supply is derived from the external mammary branch of the axillary the internal mammary artery and branches from the intercostal arteries of those spaces over which it lies. The venous return is to the axillary and internal mammary veins.

The lymphatic drainage may be divided into four groups —

- (a) A central subareolar plexus, the efferents of which pass to the pectoral group of axillary glands.
- (b) The outer and lower quadrant drains into the central axillary glands, some channels passing direct others going to the pectoral group first.
- (c) The upper and outer quadrant drains into the axillary glands via the pectoral group while some lymphatic vessels pass direct through the costocoracoid membrane.
- (d) The inner quadrant efferents penetrate the intercostal spaces to enter glands along the internal mammary vessels.

The development of the breast is from a small circular thickening in the epidermis of the chest-wall during the second month of intra-uterine life. From the deep surface of this area solid columns of cells make their way into the subjacent tissue, and then produce lateral offshoots. The main

columns are the future lactiferous ducts, and from the lateral offshoots are formed the lobules and acini. The surface cells of the thickened area develop into the nipple and areola. The breast remains in this rudimentary state until puberty when great activity occurs and the secreting tissue is fully developed.

### ANOMALIES IN DEVELOPMENT

These may be classified as —

Anomalies in number—Deficiency : *e* *amasia*.  
Excess : *e* *polymastia*.

Anomalies in situation.

Anomalies in function

Anomalies in size

There may be complete absence of one or both breasts known as *amasia* or an absence as well of nipple and areola, a condition termed *athelia*. *Polymastia* means the presence of additional breasts on the anterior surface of the body along a line drawn between the midpoint of the clavicle and the pubic spine a state of affairs normally seen in certain animals. *Polythelia* is a similar condition in which nipples without breasts are found. In addition supernumerary breasts are recorded in many parts of the body *e.g.* the labium majus and the outer surface of the thigh. Anomalies of function include absence of secretion in women after delivery and that rare condition in which the male breast has secreted milk.

Anomalies in size are illustrated by *hypertrophy* infrequently seen in young women. It is usually bilateral and the breasts grow to great size, causing embarrassment not only by their dimensions but by giving rise to pain dyspnoea and palpitations. It may occur as an unrestrained overgrowth during pregnancy but is most common in young non pregnant women. The change is mainly a hyperplasia of the fibrous tissue and not of the glandular elements. Treatment is some form of plastic operation or complete amputation.

*Gynecomastia* is the term applied to the development of the breast in the male in whom at puberty an abortive attempt to form a breast normally takes place. This is represented by a slight enlargement beneath the areola and some throbbing and tenderness. This stage may give rise to parental anxiety but the activity soon ceases and the swelling subsides. In rare cases growth continues and a small virgin breast is formed on one or both sides. It may be thought difficult to justify an operation but it is better to remove the breast than that the boy should be the subject of so definitely embarrassing an anomaly.

### CLINICAL EXAMINATION OF THE BREAST

The breast is first examined by inspection, for which purpose the patient should be sitting up in bed or in a chair so that both breasts are available for comparison. Swelling shrinkage or deformity of the breast is apparent as also are abnormalities of the nipple or areola and invasion and fixation of the skin. These signs may sometimes be made more apparent if the patient raises her arms above her head.



For palpation the patient is placed flat on the back in bed and the observer sits beside her on the affected side. The physical characteristics of any tumour are investigated by palpation with the flat of the hand and between the fingers and thumb. Its mobility is determined with regard to the breast tissue, the skin and the underlying deep fascia. If the swelling is surrounded by the fingers and thumb of the left hand and moved about by the right index finger then if it is attached to any part of the breast tissue a pull will be communicated to each finger in turn as the tumour moves. If however it is free and unattached to the breast it will move so freely as to communicate no pull on the surrounding fingers. Surface fixation may be demonstrated by attempting to lift the skin or to make it slide across the tumour. In testing for fixation to the deep fascia, the underlying muscle must first be put into action and the tumour tested for mobility along the long axis of its fibres. The pectoralis major is rendered taut by the patient placing the hand on the iliac crest and pressing strongly against it. The serratus magnus is put in action by instructing the patient to touch the back of the head which movement is resisted by the observer. The axillary contents are then examined and the number, size, position, consistence and fixation of any enlarged glands noted. And finally before any opinion can be given the spine, supraclavicular triangles, opposite breast and axilla, abdomen and chest must be examined for the presence of secondary growths.

## DISEASES OF THE NIPPLE AND AREOLA

### RETRACTION OF THE NIPPLE

This may be congenital in that the adult prominence is not developed, and the position of the nipple is marked by a pit in the centre of the areola (inversion of the nipple). This may lead to difficulties in suckling and predispose to infection. Acquired retraction is a classical sign of carcinoma of the breast but can occur in any condition leading to scarring within the breast such as a breast abscess.

### SIMPLE ECZEMA

This is typical of eczema as seen in other parts of the body and is caused by the *Staphylococcus aureus*. It occurs at any age after puberty and is often associated with lactation. It yields readily to treatment and is of importance only if it complicates lactation, in which it may act as the starting point of an acute mastitis. Apart from this it makes suckling a matter of doubtful propriety as the milk is heavily infected and any applications to the eczema will further contaminate the milk.

Treatment consists in applications of penicillin cream and exposure to the infra red lamp. Before suckling the areola must be carefully cleansed and a nipple shield used. In severe lesions the child should be weaned. In those cases occurring apart from lactation mild mercurial ointments will readily effect a cure. Cracks and fissures

follow injury during suckling due to failure to harden the nipple during the last month of pregnancy. If this is done and retraction corrected the nipple should be able to withstand the pressure of the infant's alveolar margins. Proper hygiene both before and after delivery should ensure the complete absence of cracks and fissures and so do away with the chief etiological factor of breast infections.

### PAGET'S DISEASE

This is a chronic persistent eczematous condition which does not yield to treatment and which is associated with a carcinoma of the breast. It occurs in elderly women, rarely before 50 years and is always unilateral. It has been described in men.

**Naked-eye Appearance**—A small area on the nipple or areola is affected by a papular eruption which soon breaks down and spreads over the whole areola and later the surrounding skin. In time the process being a slow one the nipple and areola are destroyed and are replaced by a condition resembling simple eczema. The colour is a particularly vivid scarlet on a granular surface with little points of pus oozing from it. The edge of the skin is thin purple and well defined. Some cases have crusts over the whole or part of the area, and the typical appearance is seen only on removing these (Fig 251).



FIG. 251  
Paget's disease of the nipple

**Microscopic Detail**—There is a proliferation of the epithelium with desquamation of the surface layers and a dense round-celled infiltration of the corium with increased vascularity. In the surface epithelium certain cells undergo swelling and vacuolation forming Paget bodies (Fig 252). The ducts may be dilated and their lining membrane shows some proliferation (kettle).

**The Nature of the Condition**—In the original description it was accepted that carcinoma developed at some period as a result of the chronic inflammatory lesion in the skin. Sampson Handley however held that the carcinoma exists previously in the breast and is the cause of the eczema. He has shown that a small atrophic scirrhus may cause sufficient lymphatic obstruction to bring about a water logging of the skin a shedding of the surface epithelium and the production of the typical appearance. It may be years before the growth is clinically recognisable and it is not always in that part of the breast immediately subjacent to the areola. His theory is accepted to-day and treatment is based upon it.

**Treatment**—In the face of an eczema of short duration and without a palpable tumour doubt may exist as to the nature of the

condition. In such cases the usual treatment for simple eczema should be adopted but if no improvement has occurred within one month the diagnosis of Paget's disease is established. If no tumour is palpable a resection of the breast disc with an elliptical area of skin is sufficient, but if the growth can be felt the radical operation should be performed.

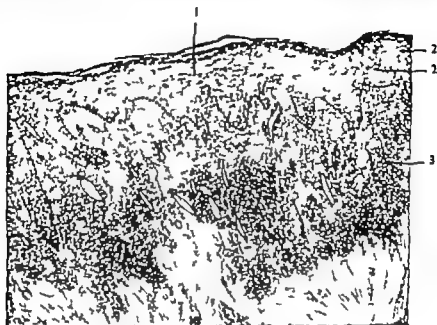

FIG. 232

Microscopic appearance of Paget's disease.

1 is the hypertrophied epithelium showing 2, Paget's bodies, and 3, the subepithelial zone of round-celled infiltration and congestion. (Kells)

### DISCHARGE FROM THE NIPPLE

A serous discharge from the ducts may be present in duct papilloma, duct carcinoma, and rarely in chronic mastitis. No abnormal condition may be palpable though careful examination may prove that the discharge is produced by pressure over one isolated segment of the breast and always from the same orifice. A persistent discharge is always to be regarded as of great importance as suggesting a probable duct papilloma and treated accordingly.

A blood-stained discharge is not necessarily a sign of a malignant process but the same importance will attach to it as to a simple serous discharge.

## DISEASES OF THE BREAST

### ACUTE MASTITIS

**Mastitis Neonatorum** is a condition seen occasionally in infants after birth when one or both breasts become slightly swollen and tender only rarely will suppuration ensue in which case an incision will be needed. Apart from this no treatment is required.

**Mastitis of Puberty** is not an inflammatory process. At puberty the secreting part of the breast is developed, and its growth to normal young virgin size is rapid. When this occurs simultaneously on both sides the condition is rightly regarded as normal, but not infrequently the development of one breast precedes the other. As some tenderness and throbbing will be present the girl may be brought for advice. A simple explanation of the facts suffices. In boys a transient abortive effort at breast growth may also require similar sympathetic explanation.

**Acute Mastitis in the Adult.** *Etiology*—The great majority occur during lactation the remainder being due to spread from surface infection suppurating hæmato-

mata or to pyæmia. During lactation there are certain predisposing factors such as retracted or soft nipples which may give rise to cracks and fissures and when these have occurred only the most meticulous cleanliness will prevent infection spreading into the breast. The infection, which is usually staphylococcal, travels either along the lymphatics in the interstitial planes or rarely along the ducts. Three stages in the process may be recognised.

**A Milk Engorgement** is a condition best exemplified by the cessation of suckling as when the child is weaned or kept from one breast for some local reason. The whole gland is then swollen, firm and tender and throbbing pain may become severe. It occurs also as the first stage of breast infections and affects either the whole organ or certain lobules only. The infection causes an inflammatory reaction around the ducts and also a swelling of their lining membranes. The flow of milk from these ducts is obstructed and milk engorgement occurs in the lobules drained by them. A sector-shaped area of induration appears which is throbbing and tender. The use of the breast is possible but distinctly painful. There will be slight malaise and the temperature will be about 99° to 100° F.

**B Acute Non-suppurative Mastitis.**—If the condition of milk engorgement is not relieved the infection will progress deeper into the lobule and the acini, filled with stagnant milk, afford an admirable culture medium for the infecting organisms. The affected area becomes more indurated more definitely localised and the pain throbbing and

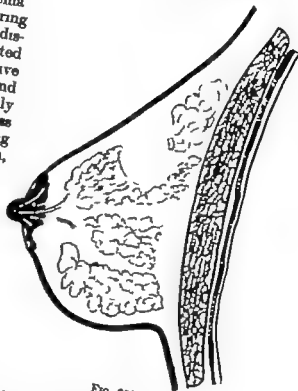

FIG 233

Diagram illustrating the three types of breast abscesses. The breast is seen in section lying upon the pectoralis major muscle and chest-wall. Nipple and areola in red, fat in yellow breast acini in grey. Abscesses in green, subareolar intramammary and retro-mammary.



intervals swathed in hot dressings and firmly supported. The patient should be kept in bed and adequately but not severely purged.

With the onset of acute mastitis the same treatment is continued and systemic penicillin therapy instituted. The desirability of weaning the child becomes more urgent and a careful watch is kept for signs of suppuration. When pus forms a radial incision must be made and the pus evacuated. Aspiration and penicillin replacement have proved disappointing. Retromammary abscesses are drained by a curved incision below the breast in the line of the skin reflection on to the chest-wall.

### CHRONIC MASTITIS OR FIBRO-ADENOSIS OF THE BREAST

*Etiology*—Chronic mastitis of inflammatory origin is known to follow the incomplete resolution of an acute mastitis. Clinically it is indistinguishable from chronic interstitial mastitis but the history of previous infection and a small round-celled infiltration define the latter sharply from the former. The term chronic mastitis is commonly restricted to the non-inflammatory condition and must necessarily be a misnomer. For this reason Hedley Atkins has suggested the term fibro adenosis.

Its etiology is imperfectly understood. Infection has no part in its causation and it is probable that it is the result of a disturbance of those endocrine factors which control the activity of the mammary epithelium. From puberty to menopause the female breast is in varying stages of activity. Apart from pregnancy the breast epithelium undergoes proliferation and regression during each menstrual cycle. At the menopause widespread atrophic changes occur. Functional activity is known to be influenced by both ovarian hormones oestrin and lutem, which are under the control of the anterior pituitary hormones. These latter may also possibly exercise direct control upon the breast epithelium. Repeated injections of oestrin will produce chronic mastitis in experimental animals. It seems probable therefore that some error in hormonal control plays a leading part in the causation of this disease. It does however occur in men and in both sexes it is known to follow direct injury to the breast. The variety of the microscopic appearances suggest that many influences are at work and at present the etiology remains obscure. It occurs most commonly during the years immediately preceding the menopause but is not infrequent in young women following injury. The incidence is slightly higher in women who have borne children and miscarriage seems to be a predisposing factor.

*Naked-eye Appearance*.—A cross-section shows a thickened area of breast tissue, dull ivory white in colour with or without cysts. When present these vary in size and number; sometimes one large cyst dominates the picture while in others multiple small cysts are scattered throughout the tissue. They are filled with a brownish fluid and when exposed have a blue colour giving rise to the name blue domed cysts (Fig 255).

*The Microscopic Appearance* is very complex. The condition so well defined clinically includes widely differing cellular changes

Essentially there is a proliferation of interstitial connective tissue leading to interference with the acini and their ducts some of which may become occluded causing the acini to distend behind them and form cysts. The epithelium reacts in different ways. In some cases the acini are so compressed that they undergo atrophy and slit-like spaces lined with a flattened epithelium are seen lying in a dense mass of fibrous tissue. In others the epithelium proliferates filling up and distending the acini. In many specimens these two processes of atrophy and hyperplasia occur side by side.

*Relationship to Carcinoma*—Considerable conflict of opinion exists concerning the precancerous status of chronic mastitis. Some observers deny the existence of any etiological association which has undoubtedly been exaggerated in the past. Nevertheless it is wise to regard chronic mastitis as a possible if infrequent precancerous condition.

*Clinical Features*—In young women a history of injury often during some game will be obtained. In all the earliest and only symptom is pain. At first it may be merely discomfort but later a dull, aching pain becomes constant. Its severity varies widely in different patients. It may be felt in one segment only or referred to the whole breast and occasionally shoots up into the axilla and down the arm. It is worse just before and during the menstrual period and is aggravated by severe work or exercise entailing prolonged use of the pectoralis major muscle. If the patient notices a lump in the breast it is because her attention has been directed to it by the pre-existing pain.

The findings on palpation depend on the degree of cyst formation. Chronic interstitial mastitis without cysts produces one or more indurated lumps in one or both breasts. The mass can hardly be felt

with the flat of the hand but when it is picked up between finger and thumb a coarse or knotty feeling can be appreciated as if a ball of inextricably tangled thick string were being palpated beneath the skin. The presence of cysts of small size makes the nodular feeling more pronounced and a single large cyst forms a definite tumour surrounded by typical mastitic tissue. More rarely the condition may be limited to one or more contiguous lobes when a sector-shaped wedge of induration results. This is described as chronic lobar mastitis. In all cases the indurated areas are tender.

*Diagnosis*—The non-cystic mastitis can never be mistaken for anything else once its typical feeling has been learnt, the occasional case of tubercular mastitis providing the only difficulty. But the cystic type may readily be confused with carcinoma and less frequently with fibro-adenoma. The diagnosis of a cyst can be quickly verified by aspiration (see p 551).

*Treatment*—The possibly precancerous character of chronic mastitis



FIG. 35

Chronic mastitis with multiple cysts.

has some bearing upon treatment. In young women an indurated area must be watched very closely. Unless the tender thickened area completely resolves within three months or if there is the slightest increase in size an excision of the indurated area must be advised. In older women in whom no cysts can be felt and no doubt exists as to the diagnosis treatment is symptomatic. The use of synthetic oestrogens is advised in some quarters. Their use however is not without danger as they have been proved in laboratory animals to possess carcinogenic powers. In mild cases the breasts must be properly supported by a really well-designed brassiere and never allowed to hang down. If no improvement takes place if the pain is said to be intolerable if cysts are present if any doubt as to the diagnosis exists and if the patient is consumed with the fear of cancer (which is often the case) then an operation should be performed. If the area is strictly localised a local excision of the lump may suffice but if as is often the case the condition affects the whole of the breast the breast disc should be removed.

### CHRONIC NON TUBERCULAR ABSCESS

This condition is occasionally seen as the result of a low-grade infection in a hæmatoma in a previously existing retention cyst or in connection with an imperfectly resolved acute mastitis which did not form an acute abscess at the time. It forms a slowly increasing swelling which is painful and tender. The breast is enlarged and pushed forward and there is an indurated area occupying a large part of the organ. The thickness of its wall may make fluctuation difficult to obtain, and this may be so misleading as to suggest a rapidly growing carcinoma. The entire abscess with its walls should be dissected away if possible otherwise it is opened and drained.

### TUBERCULOUS MASTITIS

*Etiology*—Tuberculous infection of the breast is rare. It occurs between the ages of 20 and 35 is unilateral and in over 60 per cent of cases is secondary to a known infection elsewhere e.g. the cervical or axillary glands or lungs. It may reach the breast by the blood stream the lymphatics or by direct spread. It has been reported as having spread from the nipple but has never been known to occur in men.

*Pathology*—At the beginning the disease is limited to one or two lobules the acini being surrounded by tuberculous granulation tissue. More fibrosis is seen in the breast than is common in tuberculous lesions elsewhere. The process slowly spreads caseation occurs in the centre and later multiple abscesses are formed with walls of typical tuberculous tissue surrounded by dense fibrosis. Eventually a small shrunken breast results with several sinuses.

*Symptoms*—Dull, aching pain first calls attention to the breast of a patient who has usually had a history of tuberculosis elsewhere. The clinical signs fall into three stages. First there are areas of induration impossible to distinguish from those of chronic mastitis. Secondly the fibrosis has increased to such an extent that the tumour is very hard the nipple retracted and the skin fixed while enlarged.



axillary glands may be felt. The mimicry of carcinoma is complete. In the third stage caseation and possible sinus formation reveal the true nature of the condition. In most cases the diagnosis is difficult if care is taken to obtain a proper history, nevertheless provides many mistakes.

*Treatment*—Streptomycin will give good results but it must be combined with calciferol to achieve a lasting cure. This regime consists in giving 1 mg. of the former for fourteen days and 1 mg. of the latter daily for six weeks (but not longer).

### SYPHILIS OF THE BREAST

This is very rare. A primary chancre of the nipple and areola may be seen and condylomata occur on the lower part of a pendulous breast close to the line of reflection of mammary skin on to the chest wall. Gummata are occasionally met with, forming dense areas of induration which become fixed to the skin and later break through to form a typical gummatous ulcer.

### ACTINOMYCOOSIS OF THE BREAST

This is also very rare. It may reach the breast by direct implantation by spread from the pleura or by a blood-stream infection. It produces one or more areas of induration and is indistinguishable from chronic mastitis until it breaks down and involves the skin, when the typical yellow granules in the discharge reveal the nature of the condition.

### FAT NECROSIS

This interesting condition is not so rare as is generally supposed. It is invariably the result of injury which is usually in the nature of a direct blow but which less commonly is indirectly communicated to the breast by violent contractions of the pectoralis major muscle. It still less frequently it follows subcutaneous saline infusions into the chest-wall. As a result of trauma fat is released from its enclosing membrane and is set free in the interstitial tissues, where it is acted upon by enzymes and converted into fatty acid salts. A round-celled foreign body reaction is called forth and a palpable tumour is formed. Clinically fat necrosis of the breast presents itself in two ways.

*Acute Form.*—This is well illustrated by a young woman, 25 years of age, of the leisured classes who during the war suddenly started to dig furiously for victory in heavy soil. After an eight hour dig she was awakened in the early hours of the following morning by severe pain in the left breast. Within twenty-four hours so severe was the pain and tenderness that a breast abscess was diagnosed. The first seen swelling in the upper quadrant was so tender that adequate examination was possible but no other sign of inflammation was present.

Local heat and intensive short-wave therapy led to complete resolution within ten days.

*Chronic Form* is much more common than the acute. A hard nodule is formed by the fibrous tissue reaction so that it is frequently mistaken

for carcinoma If rapid improvement does not follow short wave therapy the swelling should be excised

543

## THE BREAST

### CYSTS OF THE BREAST

*Etiology*—Cysts are commonly found in the breast in association with many of its diseases The following classification is the simplest —

- 1 Those connected with the main ducts Galactoceles simple retention cyst
- 2 Those connected with the small ducts and acini Cysts of chronic mastitis
- 3 Those connected with benign new growths Duct papilloma fibro-adenoma cystadenoma.
- 4 Those connected with malignant new growths Degeneration cysts
- 5 Lymphatic cysts Cystic lymphangiomata
- 6 Blood cysts Serous cyst following hæmatoma.
- 7 Parasitic cysts Echinococcal.

Galactocoele is a retention cyst occurring during lactation and containing milk. The cause of the obstruction is unknown but scarring from injury or from fissures may account for some of the cases The cyst is situated beneath the areola and neighbouring skin and rarely exceeds 3 in. in diameter It may persist after lactation has ceased and then the contents vary from milk to a thick, matted cheesy material. It may increase in size during suckling and exude a milky discharge from the nipple on pressure No treatment is indicated during lactation unless the cyst becomes very large Repeated aspiration will cure many while others will require complete removal through a radial incision.

Simple Retention Cysts are similar to galactoceles except that they do not occur during lactation. They contain clear fluid and are often accompanied by a slight induration in the corresponding lobe of the breast They are very rare and if any doubt exists as to the presence of a duct papilloma they should be excised and examined microscopically Obvious simple cysts may be aspirated

Cysts arising from other causes will be described under the appropriate disease

### GROWTHS OF THE BREAST

The new growths of the breast may be classified thus —

Benign	Epithelial	Connective Tissue	Mixed
	(Duct papilloma.		
Malignant	(Pure adenoma	Fibroma	Fibro-adenoma.
	Carcinoma	Lipoma.	Cystadenoma.
		Sarcoma	Teratoblastoma

### DUCT PAPILLOMATA

These are small pedunculated growths (Fig. 236) arising in the larger lactiferous ducts and may be multiple They are covered with columnar or cubical epithelium and give rise to a serous discharge

from the nipple without pain or thickening in the breast. The discharge may be blood-stained at times. In some cases it will cease altogether after which a small tumour can be felt in the affected lobe owing to cyst formation occurring in the obstructed duct. On examination it will be seen that the discharge always comes from the same orifice and pressure over one localized area will produce it. Papillomata show a tendency to become malignant and for this reason, and because they may be multiple, no local removal should be considered. The breast disc is removed with the nipple and areola.



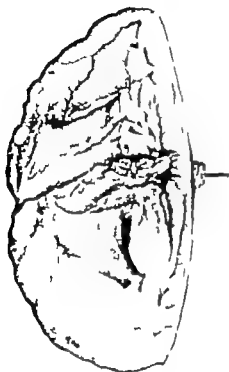

FIG. 236

Duct papilloma of the breast.

### PURE ADENOMA

This is a rare tumour seen in girls and young women, forming a soft, smooth rounded swelling in the breast. It is encapsuled and consists of normal looking breast tissue except that the tubules have no lobular arrangement and there are no ducts. It may grow to a large size and is better removed.

The benign connective tissue tumours are all described as occurring in the breast but are more or less

pathological curiosities. A fibroma may occur within the breast or as a pedunculated tumour from beneath the skin of the areola. A lipoma may be found in the breast either as a localized or diffuse type.

### FIBRO-ADENOMATA

These are the commonest benign tumours in the breast. Two varieties are described, hard and soft.

**Hard Fibro-adenoma.**—This the common type occurs in women between 20 and 35 years of age, the majority being between 20 and 30 years. It is an encapsuled and lobulated tumour with a smooth surface having a small vascular pedicle and being separated from surrounding breast tissue by loose areolar tissue. Microscopically two types are described, pericanalicular and intracanalicular. The pericanalicular shows a dense overgrowth of connective tissue around the acini which are compressed and appear as small tubules with flattened epithelium lying in a mass of fibrous tissue. In the intracanalicular type the fibrous tissue hyperplasia affects the acini which are distorted and drawn out into narrow cleft like spaces (Fig. 257). Both types are frequently seen in the same microscopic section and neither have any connection with the soft fibro-adenoma.

Clinically it forms a tumour which is painless and which the patient notices accidentally when washing. It is firm but elastic and has a smooth lobulated surface. It is so freely movable that it constantly slips away from the examining finger and this movement is independent of the breast tissue. They may be multiple in the one breast or present in both. Fibro-adenomata should be removed as they are always a source of anxiety and both sarcoma and carcinoma (usually the former) have been known to arise in them.

Soft Fibro-adenoma is a rare growth. It is soft rapidly growing

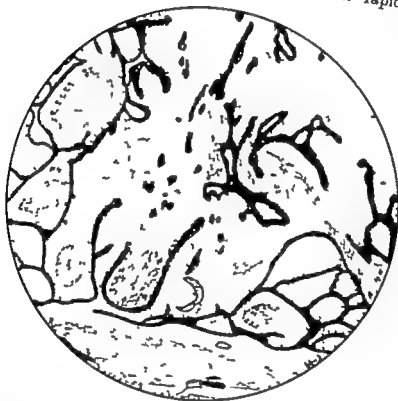

FIG. 257

Microscopical appearance of a hard fibro-adenoma of the breast.

and its cells are of an embryonic type. It consists of large acini lined by tall columnar cells lying in a fibrous tissue matrix which is unusually cellular. So rapidly do they grow that they may break through the skin by pressure atrophy and fungate on to the surface (Fig. 258). In the past this tumour has been given many names e.g. the serocystic sarcoma of Brodie. It is however unquestionably benign. The diagnosis from cystadenoma, encephaloid carcinoma and sarcoma may be extremely difficult. In every case the breast should be removed.

**Cystadenoma.**—It has become customary in recent years to describe this tumour as belonging to a special group though it is doubtful if this can be upheld histologically. It is distinguished by its tendency to form large cysts filled by rapidly growing intracystic papillomata





The Encephaloid Carcinoma is a soft grey homogeneous growth said to resemble brain tissue. It has large vessels running over and through it.

*Microscopic Detail*—The amount of fibrous tissue varies greatly as has already been described. The growth is of the carcinoma simplex type the cells forming a closely packed mass without any attempt at differentiation. The shape of the cells is governed by pressure and they take on irregular polygonal forms. Sometimes they show some indication of a regular arrangement and papillary alveolar and adenocarcinomatous forms are described. The rapidity of the growth can be judged by the amount of fibrous tissue and the number of mitotic figures present (*vide* Fig 38 p 110).

*Method of Spread*—Carcinoma of the breast spreads by (1) infiltration (2) permeation (3) embolism and (4) transcoelomic implantation. These are fully described on p 88.

Carcinoma of the breast spreads by these methods to —

- 1 Regional lymph glands in the axilla those along the internal mammary vein and above the clavicle
- 2 Skin and opposite breast
- 3 Bones especially ribs sternum dorsal and lumbar vertebrae and humerus
- 4 Lungs and mediastinal glands
- 5 Liver and
- 6 Any part of pleura and peritoneum by transcoelomic implantation



FIG 261

Section of a breast showing retraction of the nipple, the typical appearance of the cross-section of this type of growth and the invasion of the axillary lymph glands.

**Scirrhus Carcinoma.—Clinical Features —**

In over 95 per cent of cases the patient first notices a lump in her breast. This discovery is made quite accidentally during washing. There has been no pain to call attention to the breast. In a few cases sudden and rapid

increase in size is the first noticeable symptom while in others it is a small ulcer or a peculiar dimpling of the skin.

The picture of a moderately advanced growth will be described first and the early signs and late complications discussed later. On inspection it is seen that the affected breast is —

- (A) Smaller than the other
- (B) Raised to a higher level than the other and
- (C) The nipple is retracted (Fig 261)

These signs are due to contraction of the new fibrous tissue of the growth infiltrating the ligaments of Cooper.

(D) The tumour may be visible

(E) The skin may be dimpled puckered or retracted.

On palpation of the breast a tumour will be felt which has the following characteristics —

- 1 It is either regularly spherical or flattened from back to front.
- 2 It is very hard comparable to a stone
- 3 Its surface is irregular rough and craggy
- 4 Its edge is indefinable as it fades imperceptibly into normal tissue and it is impossible to say where one starts and the other ends
- 5 It is fixed to the skin and underlying deep fascia
- 6 It is accompanied by enlarged glands in the axilla



FIG. 262

An infra photograph illustrating the early carcinoma with a tumour without any other signs. It can be seen only as a slightly more brilliantly lighted area above and medial to the left nipple.



FIG. 263

Carcinoma of the breast showing *peau d'orange*.

**Early Signs**—The above description has been accepted as the typical textbook description of a carcinoma of the breast. It is however characteristic of a moderately advanced type in which the hope of lasting cure is small. *Carcinoma of the breast can be and should be, diagnosed when no sign exists except the presence of a lump* when the breast is not yet distorted and displaced, when no fixation and no enlargement of glands has occurred (Fig 262). The physical characteristics of the lump viz its hardness its rough craggy surface and its indefinable edge should provide a diagnosis. If any doubt exists the tumour should be explored.

**Late Signs**—A. The skin may be affected in several ways. *Peau d'orange* or "pigskin" (Fig 263) is produced by blocking of the lymphatics draining the skin by cancer cells or by fibrosis. In this way the affected area of skin becomes swollen except where the hair





## DIFFERENTIAL DIAGNOSIS OF SWELLINGS IN THE BREAST

	✓ FIBRO-ADENOMA.	✓ CYSTIC MASTITIS.	✓ CARCINOMA (Early).	CARCINOMA (Moderately Advanced).	SOFT FIBRO-ADENOMA; CYSTADENOMA.	✓ ENCEPHALOID CARCINOMA; SARCOMA.
Symptoms	Lump noticed by chance.	Pain.	Lump noticed by chance.	Lump.	Lump.	Lump.
Size of Breast	Normal.	Normal or a little enlarged.	Normal.	Shrunken.	Enlarged.	Enlarged.
Position of Breast	Normal.	Normal.	Normal.	Elevated.	Pushed forward.	Pushed forward.
Nipple	Normal.	Normal.	Normal.	Retracted.	Pushed forward.	Pushed forward.
Skin	Normal.	Normal.	Normal.	Protruded, dimpled <i>pass &amp; orange.</i>	Thinned. Gives way Fungating mass not attached to skin edge.	Early pits & orange. Thinned and gives way. Fungating mass attached to skin edge.
Consistency	Solid, firm, elastic.	Solid, elastic.	Stony hard.	Stony hard.	Soft. Oystic in parts.	Soft. Very vascular.
Surface	Smooth always. Lobulated often.	Cyst smooth;ropy knobby covering.	Irregular Craggy	Irregular Craggy	Smooth. Lobulated.	Smooth. Lobulated.
Edges	Clearly defined.	Fairly defined.	Indefinable.	Indefinable.	Well defined.	Fairly defined.
Fluctuation	NIL	To breast tissue.	To breast tissue.	To breast tissue, skin, deep fascia.	NIL.	To everything.
Glands	Not enlarged.	Not enlarged; occasionally large, soft, tender	Not enlarged.	Enlarged.	Not enlarged.	Great enlargement in encephaloid. None or moderate in sarcoma.

2 Exploration of the small doubtful tumour The early cases with no signs except the lump in the breast may cause uncertainty. In these cases no words can condemn sufficiently strongly the attitude of wait and see. Such a policy may result in a curable growth being allowed to become incurable (though not necessarily inoperable). The growth must be explored and permission obtained for the performance of the radical operation if found necessary. Under general anaesthesia the tumour is either cut into *in situ* or removed completely and out open outside the body. The naked-eye appearances are pathognomonic. If they prove carcinoma a small swab soaked in pure carbolic acid is placed in the wound and the skin sewn up over it. Towels, gloves and instruments are changed and the radical operation is performed.

3 The radical operation The principles governing this operation are based on the study of lymphatic permeation. It is described on page 556.

4 Palliative removal In old women a slowly growing carcinoma may reach some size before they seek advice. At first sight its size and the evidently imminent ulceration of the skin lead to an opinion that it is inoperable. On closer examination no glands can be detected, and the degree of fixation to the pectoral fascia is not advanced. In such cases it is certainly justifiable to advise a local removal of the breast without attempting the radical operation. The danger discomfort and pain of an ulcerating growth are thereby obviated and it is surprising how good are the results.

5 After treatment In every case prophylactic X ray treatment should be advised. Although it may not be absolutely necessary in the early case nevertheless it should be adopted as the routine procedure.

6 The position of radium A great deal of research work has been done in connection with breast cancer. The results are not encouraging so far as final prognosis is concerned. Early growths are destroyed as successfully as in the tongue but the five-year results are not as good as those following radical removal which still remains the treatment of choice.

7 The Edinburgh method Owing to close co-operation between the surgeons of the Edinburgh Royal Infirmary and the director of X ray treatment a large number of patients have been treated by a simple removal of the breast also followed by intensive therapy. The results claimed are excellent.

Atrophic Scirrhus—This type of mammary cancer provides the best example of the human body's attempt to destroy a malignant process and achieve a natural cure. The cancer cells are of such low vitality and divide so slowly that an extensive fibrous reaction surrounds them. Patients may live for many years with such a growth and die from intercurrent disease or after several years and for no accountable reason, widespread dissemination may occur. Such an example is in the St Mary's Hospital museum the primary growth (Fig 260) being a tiny atrophic scirrhus in a shrunken breast which after many years gave metastases in almost every bone in the

body. These growths may form so small a tumour that the patient remains unaware of their presence until puckering of the skin or ulceration draws attention to them. Some remain in this condition, while in others fibrosis spreads throughout the breast which becomes shrunken to such an extent that it resembles the male breast. Sampson Handley advises removal of the breast disc in every case, for as he says no one can foretell when an atrophic scirrhous may blossom forth into active dissemination.

**Encephaloid Carcinoma.**—In these growths the intense activity of the cells allows no time for a defensive fibrosis to be laid down. A very rapidly growing soft homogeneous mass resembling the grey matter of the brain is formed. It consists of a pure polygonal-celled carcinoma simplex with no attempt at alveolar arrangement. It is fortunately a rare condition occurring in younger women before the age of 45 years in whom a rapid enlargement of the breast is noticed. None of the typical signs of scirrhous is present. The skin early develops *peau d'orange* and is quickly broken through a fungating mass being formed which differs widely from the ulcerating scirrhous (Fig. 266).



FIG. 266

A fungating encephaloid carcinoma.

Glands in the axilla are enlarged to great size and the growth disseminates early and widely to all parts of the body leading to a fatal issue within a few months. It is doubtful if any attempt at operative treatment is justifiable. Heavy radiotherapy may check the speed of growth but does not alter the inevitable result.

**Acute Inflammatory Carcinoma.**—This rare type is similar to the encephaloid, but it is even more rapidly growing and so great is its vascularity that the breast becomes red hot and throbbing. It is usually but not invariably seen in lactating breasts. It may be mistaken for a breast abscess so sudden is its onset, so rapid its growth and so suggestive are the signs of inflammation. These cases are inevitably fatal and no treatment is of any avail.

**Peripheral Carcinoma.**—Carcinomata of varying degrees of activity particularly at the atrophic scirrhous end of the series sometimes arise in the terminal parts of the alveoli at the periphery of the breast. As these may lie outside the apparent gross limits of the breast, the condition is not always recognised as mammary. It is for this reason that this group is specifically mentioned. Growths of the axillary tail are comparatively common, the crease where the skin of the breast is reflected on to the chest wall may provide examples of these peripheral growths and Handley has recorded cases exactly in the midline of the sternum between the breasts. They are all polygonal-celled tumours.

of the atrophic scirrhus type. With regard to prognosis they are nearer to the main lymphatic fields and dissemination is apt to occur earlier than in the case of a central mammary cancer of equal growth rate. They usually attract attention as little ulcers or by puckering of the skin, and the underlying tumour may be very small. It is imperative that these points should be understood as such clinical signs may be passed over as of little importance because they are not apparently connected with the breast.

**Columnar-celled Carcinoma.**—This tumour probably arises from the ducts and is therefore termed a duct carcinoma. It is believed to arise from the malignant degeneration of a benign duct papilloma. Microscopically dilated duct spaces will be seen filled with cellular debris and containing one or more papillary growths the surrounding breast tissue being invaded by a columnar-celled cancer. Other forms of this growth produce an adenocarcinoma with well formed acini but even in them all the infiltrating cells tend to revert to the simple polygonal form. Clinically the duct carcinoma gives a discharge from the nipple which is probably blood-stained, and a small nodule may be felt in the breast near the nipple. They are of slow growth and although the skin may be affected early they disseminate late. The treatment is the same as for the polygonal-celled growths.

### SARCOMA OF THE BREAST

Mammary sarcoma is very rare the incidence being well under 1 per cent of all breast tumours. It occurs usually before the menopause and sometimes in young girls. There is some evidence to suggest that it follows a blow and it is known to arise in a hard fibroadenoma. It may be a highly malignant round-celled type or a less malignant spindle-celled growth. It is a rapidly growing tumour without pain and without any shrinkage of the breast or retraction of the nipple. It grows to a large size filling the whole breast, and finally the skin gives way a fungating mass being formed. The axillary glands are sometimes normal but occasionally they are enlarged even before secondary infection is brought about by invasion of the skin. The tumour is very vascular and severe even fatal hemorrhages occur after fungation. Generalised dissemination occurs rather later than would be expected in a case of sarcoma. If seen early a radical operation should be performed as for scirrhus carcinoma.

Teratoblastoma of the breast is a pathological curiosity and is of no clinical importance.

### THE MALE BREAST

The male breast is very rarely the seat of pathological processes, but it may be the subject of any of the diseases which attack the female.

### CHRONIC MASTITIS

Reference has already been made to the so-called mastitis of puberty in which the boy is brought for advice because of a swelling in one

breast. This attempt to develop a breast is more common than is generally supposed.

In later life true chronic mastitis may occur in the male and in every respect is similar to that seen in the female

*Treatment is removal*

### CARCINOMA

This is very occasionally met with in the male. It may be either a scirrhous carcinoma simplex or a columnar carcinoma. The former is a small hard tumour below the nipple or areola and has all the clinical appearances of the corresponding tumour in the female. The latter is somewhat more common, growing as it does from the rudimentary ducts attached to the nipple. It presents as a swelling from the surface and pushes the nipple and areola forward. Ulceration occurs in the later stages. In men these growths become evident in the early stages but the prognosis is usually poor.

*Treatment consists in radical removal.*

### OPERATIONS ON THE BREAST

**Operation for Localised Swellings.**—These will include fibro-adenomata, indurated patches of mastitis and cysts of varying types. Two methods of approach are available.

1 A radial incision is made over the prominence of the swelling in a line radiating from the nipple to the periphery. The dissection is carried down through the fat and breast tissue until the swelling can be isolated and removed. Bleeding points are secured and ligated, deeper tissues brought together with catgut and the skin closed with fine silkworm gut. A small wick of soft rubber tissue drains the wound for twenty four hours.

2 However perfect the above scar may be it is visible and mars an object of æsthetic beauty. Swellings in the lower and outer quadrants may be approached in such a way that no obvious scar can be seen. The breast is elevated and a curved incision made in the skin crease which marks the reflection of the integument from chest to breast. The dissection is carried upwards and inwards between gland and pectoralis major the swelling being approached from behind. The space is drained for twenty four hours by soft rubber tissue and the skin closed with fine silkworm gut.

**Local Removal of the Breast Disc.**—An elliptical incision is made to include the nipple and areola. Its upper limb extends almost to the insertion of pectoralis major and follows the lower border of this muscle while the lower limb ends at the costal margin at the tip of the 8th costal cartilage. The width of skin at nipple level depends upon the size of the breast enough should be taken to ensure easy co-aptation of the skin flaps without tension and also without leaving redundant skin, which would be unsightly. The flaps are undercut and retracted and the breast dissected away from the pectoral fascia until finally the whole gland including its axillary tail is free. The wound is closed with drainage.

Under special circumstances when it is indubitably safe to preserve the nipple and areola a long curved incision in the lower and outer skin crease enables the surgeon to dissect the breast away from the skin, divide the main lactiferous ducts beneath the nipple and free the gland from the underlying fascia. Although the æsthetic result is better than full excision, this method is not without its risks, since the vitality of the skin may be imperilled by so widespread an undercutting procedure.

**Radical Mastectomy**—The general principles governing this operation are based upon the study of lymphatic permeation. While a small area of skin needs removal, a wide sheet of deep fascia must be dissected away as this is the main plane of lymphatic spread. For this reason skin flaps must be raised to expose the necessary operation area beneath. This is bounded by the clavicle above the opposite edge of the sternum medially the anterior border of latissimus dorsi laterally and the first fibrous intersection of the rectus sheath below.

The tissues to be removed are —

- (a) An area of skin between 4 to 8 in. in diameter according to the size of the growth which is at its centre. This area must include nipple and areola.
- (b) The whole breast.
- (c) The sternal part of the pectoralis major muscle.
- (d) The whole of the pectoralis minor muscle.
- (e) The fascia over the serrations of origin of serratus magnus and external oblique and the anterior sheath of the rectus abdominis muscle as far as its first intersection.
- (f) The whole of the fibro-fatty lymphatic contents of the axilla.

The most commonly practised incision is some variation of that generally known as the Halsted method which is a long limbed ellipse. Clayton-Greene's incision however gives a greatly superior exposure and allows easier co-adaptation of the flaps even after wide areas of skin have been removed. It deserves to be better known even in this country. His composite incision may be analysed as follows —

A circular cut is made having the tumour in its centre and including the nipple and areola. Its diameter is between 4 to 6 in. according to the size of the growth. From this radiate four separate incisions: (1) upwards on the pectoralis major keeping well up to avoid the axilla and turning over the tip of the shoulder; (2) medially over the sternum; (3) downwards and inwards over the rectus sheath and (4) directly backwards well past the anterior border of latissimus dorsi. This is but the general plan, it will be clearly understood that minor adjustments will have to be made for growths in different situations. It is wise that these incisions should be marked out by a scratch made by needle point before the first cut is made.

The first step is to reflect the inner and upper flap to expose pectoralis major. Next the axillary flap is turned down thus exposing the whole axillary region and defining the anterior border of latissimus dorsi. The lower border of pectoralis major having been identified high up near its insertion, the division between its sternal and clavicular heads is carefully displayed and the former divided close to the humerus. The muscle is now lifted clear of the chest wall by finger dissection and the division between the two heads carried back to the edge of the sternum. Pectoralis minor is now identified and its tendon of insertion into the coracoid process divided near to this bone. The axillary sheath is thus displayed in its entire length and the vein is to be cleanly dissected. This entails the recognition and division of all downward and forward running branches of the axillary artery and their accompanying veins. These are all taken between forceps and divided as close to the vein as safety permits. The one structure to be preserved with great care and dissected free in its course down to the latissimus dorsi is the middle or long subscapular nerve. The whole of the fibro-fatty lymphatic contents of the axilla can now be swept downwards and medially. This extensive area of dissection is covered with hot saline packs and the

remaining incisions completed thus enabling the operator to reflect the lower flaps. The fascia is carefully dissected off the digitations of origin of serratus magnus and external oblique and lastly the anterior rectus sheath as far as its first intersection is removed. The sternal head of pectoralis major and the pectoralis minor are now detached from the chest-wall, when the whole mass will be found to be free. Numerous perforating arteries must be secured and ligated. It will be seen that an extensive area of the chest-wall has been cleanly bared, the axillary sheath stripped and the contents of the axilla completely removed. The skin flaps are brought together and the wound drained for forty-eight hours.

There is one important detail of technique in the after treatment and this concerns the position in which the arm is to be nursed. In most patients function is not limited in spite of the severity of muscle destruction and full movements should be confidently expected. If adhesions should form there should still be little loss of movement provided the arm has been kept in the proper position. This is exactly similar to the position of election for ankylosis of the shoulder joint, namely abduction to  $75^{\circ}$   $15'$  in front of the plane of the body and midway between internal and external rotation. This can be achieved quite comfortably by pillows at the patient's side.

The question of pre-operative radiation is under discussion. Stanford Cade reports from his own personal experience an improvement in the overall results from X ray irradiation before mastectomy. Growths and mitosis are known to be temporarily arrested by irradiation and if the radical removal is timed to coincide with this phase there should be less likelihood of local recurrences within the operative field. All that can be said at the present time is that many surgeons are carefully testing out this method, but in assessing results in the treatment of cancer much time must elapse.

R M HANDFIELD-JONES



## CHAPTER XXVI

### THE GENERAL SURGERY OF THE ABDOMEN AND PERITONEUM

**SURGICAL ANATOMY**—The anatomy of the abdominal wall, its muscles, nerve supply and general arrangement are described in Chap. XXVII under the heading of hernia. The abdominal viscera are described in their respective chapters and the anatomy of the peritoneum is dealt with later in this chapter.

#### ABDOMINAL INJURIES

Although it is true that the commonest cause of abdominal injury is premeditated violence in quarrels between either nations or individuals, it must not be forgotten that it may be due to accident to people engaged in purely peaceful pursuits.

#### NON PENETRATING INJURIES

The abdominal parietes may suffer along with the subjacent organs, and ecchymoses and effusions of blood may be found in any of the anatomical layers superficial to the peritoneum. When visceral lesions are present actual rupture of the abdominal muscles is rare whereas the blow that ruptures the powerful abdominal muscles is often too spent to injure the intestinal tract. It is convenient to describe non penetrating injuries as affecting (1) the abdominal wall (2) the hollow viscera and (3) the solid organs.

#### INJURIES OF THE ABDOMINAL WALL

These deserve special consideration by reason of the difficulties which beset the diagnosis from concomitant damage to the subjacent abdominal organs. The lesions produced by subcutaneous injury which demand special notice include rupture of the rectus abdominis muscle possibly with damage to the deep epigastric artery and, more serious still those contusions in which the peritoneum is torn as well as the superjacent musculo-aponurotic structures and a traumatic hernia is present under the intact skin.

#### INJURIES OF THE HOLLOW VISCERA

The potentialities of a belly blow in respect of damage to the alimentary canal are not negligible and the various lesions resulting can be classified as contusions and ruptures. Statistics show that the

flexor tendons of the thumb and index finger and occasionally of the middle finger

Posteriorly are the fascia covering the adductor transversus pollicis muscle. Ulnar side the fibrous septum come between it and the middle palmar space

Radial side It extends to the metacarpal of the thumb

Distally it reaches the level of the radial end of the middle flexion crease with an extension along the index lumbrical canal

Proximally it reaches the level of the carpo-metacarpal joint. The spaces are separated from each other by the firm septum already alluded to but at its proximal extremity this septum becomes so thin that pus can track from one space to the other although anatomically there is no communication between them. Their extent is shown in Fig 114

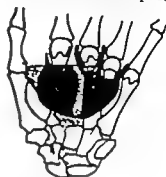

FIG. 114

Diagram showing the extent of the middle palmar and the thenar spaces. The extent along the lumbrical canals will be noted.

The lymphatics of the hand are divided into a deep and a superficial group. The deep group run with the veins and are of less surgical importance than the superficial. The skin and subcutaneous tissues of the palmar surface of the palm, fingers and thumb are supplied with a dense network of lymphatic capillaries. The dorsal aspect of the distal and middle compartments of the fingers also have this dense plexus but the dorsum of the hand and proximal segments of the fingers are less well drained. At the wrist this capillary plexus is resolved into a series of lymph vessels which pass up the forearm and arm. In the middle of the forearm between twenty four and thirty can be demonstrated running parallel to each other. The majority pass direct to the axilla but those which drain the little and ring fingers usually enter the epitrochlear gland in front of the internal condyle of the humerus.

## THE PROPHYLACTIC TREATMENT OF HAND INFECTIONS

Injuries to the fingers and hand are frequent in industrial workers but permanent disability is due to the infection which follows and not to the injury as the following figures show —

- 1 Seventy five per cent of disabilities following hand injuries are due to infection
- 2 Seventy five per cent of severe deformities of the hand are due to infection.
- 3 Between 7 and 9 per cent of all cases with a total incapacity claim are due to hand infections
- 4 Sixty five per cent of all hand injuries which are awarded compensation are due to infection following trivial trauma

These figures prove that the importance of prophylactic treatment cannot be over-estimated for apart from permanent incapacity the number of working hours wasted by those in whom a complete cure is obtained represents a serious financial loss to both employer and employee. It is more important to-day than ever before since the antibiotics will—*if given early enough*—cause a great reduction in

disabled hands. It is only in the great hospital centres this is being achieved. The serious significance of trivial injury is emphasised by these statistics. Methods of prevention therefore fall into two groups, viz. the abolition as far as possible of all causes of minor injury and the prompt sterilisation of such injuries as do occur. The first is the concern of the masters and men but also provides a problem for the medical worker in the field of industrial medicine. The treatment of the minor scratch, cut or prick is a simple matter. The facilities that are provided by industrial firms for first aid treatment will depend on the size and efficiency of the works and these will not be fully utilised unless the men are taught to present themselves for all injuries however slight. The medical profession faces its own peculiar dangers in post-mortem rooms and operating theatres. The steps to be taken in all these cases are as follows: (1) cessation of work (2) encouragement of bleeding (3) cleansing of the wound (4) sterile dressing (5) immobilisation of the arm and (6) prophylactic chemotherapy.

1 **Cessation of Work** may appear unnecessary in slight injury but the loss of part of a day's work is preferable to the weeks spent in recovering from an infection of the hand.

2 **Encouragement of Bleeding**—The immediate concern of the subject of the injury and of the onlookers is to stop the bleeding. This instinct must not be followed. Bleeding—especially the slow welling up from the depths of a wound—will wash out infecting organisms more adequately than anything else. If the bleeding has stopped the wound should be encouraged to bleed by holding it under a stream of hot water or by bandaging the arm so that venous congestion is obtained and the bleeding allowed to continue for two minutes.

3 **Cleansing of the Wound**.—If the hand is clean at the time of injury it should be thoroughly washed but if it is very dirty as it must necessarily be in the case of many manual occupations, more harm than good is done by washing.

4 **A Sterile Dressing** is applied and great care is taken to ensure that the bandage is not so tight as to impede the flow of blood.

5 **Immobilisation of the Arm** in a sling till bedtime and a long night's rest complete this prophylactic technique. If the least swelling, throbbing or pain occur at the site of injury a surgical opinion should be obtained without delay.

6 **Prophylactic Chemotherapy**.—The use of parenteral penicillin in the earliest stages of all hand infections has revolutionised the whole problem of the septic finger and hand.

#### NOMENCLATURE OF INFECTIONS IN THE HAND

The term *whitlow* will be entirely discarded because it has been used to cover a number of conditions of varying complexity and severity without reference to their anatomical site or pathological significance. A subcuticular whitlow is merely a purulent blister on any part of the hand; a subcutaneous whitlow is an infection in the subcutaneous tissues of the hand; a *thecal whitlow* is an acute tenosynovitis and a *subperiosteal whitlow* is an osteomyelitis of the phalanx. The

small bowel is preponderantly liable to trauma the jejunum being hurt far more frequently than the ileum the duodenum taking third place in vulnerability

**Contusion of the Intestinal Wall** may be single or multiple and, although spontaneous healing may result in mild cases more serious damage may determine subsequent perforation from the separation of a gangrenous patch the development of mucosal ulcers or the late advent of cicatricial stenosis. The first mentioned complications are seen between the fourth and the fifteenth days and their possible occurrence must be kept in mind

**Rupture of the Intestine** may be complete or incomplete. In the latter one or more of the intestinal coats is torn but the lumen of the gut does not communicate with the peritoneal cavity. The inner tunica are more frequently damaged than the outer any subsequent necrosis or rupture of the thin remaining layer will lead to peritonitis. In complete rupture the opening in the bowel wall may be no larger than a pinhead but on the other hand the gut may be completely divided.

The rupture may be caused by a compression or a crushing injury by a bursting or a tearing force. In *compression* injuries the lesion is either small and rounded or elongated in which latter case the tear runs transversely round the bowel and may constitute a complete section of the gut. The edges of the rupture are contused and crushed but temporary protection against the escape of intestinal contents is frequently afforded by the prolapse and eversion of the mucous membrane and by the contraction of the circular muscle fibres to which Jobert de Lamballe first drew attention. The duration of this defensive mechanism varies between nine and thirty-six hours in many patients however the escape of intestinal contents is immediate and this is especially true of the large bowel.

The uppermost portion of the jejunum is that most frequently ruptured in these non penetrating injuries the great majority occurring in the first second and third coils where they cross the lumbar vertebrae. At the other extremity of the small intestine the two terminal coils of the ileum come into contact with the sacral promontory and the right sacro-iliac synchondrosis and rupture of the ileum, though less frequently encountered than the jejunal tears is found to increase in proportion to the proximity of the coil to the ileocaecal junction.

Rupture by *bursting* is rare. Complete transverse severance of the bowel is never seen in this injury the wound usually has its long axis parallel to that of the intestine and is found on the antemesenteric border. Rupture by *tearing* is still more rare and is always across the long axis of the gut so that total or subtotal tears are the rule.

**Symptoms and Signs** arranged in order of their frequency are — abdominal pain and tenderness rigidity vomiting rising pulse shock bruising of the abdominal wall and dulness in one or both flanks. The protective mechanism referred to above may be so perfect for the first few hours that there will be in effect no symptoms in many patients there will be a concomitant bruising and tenderness of the abdominal wall. It is these two factors which make the diagnosis of non penetrating injuries of the intestine so difficult in many patients

*Diagnosis*—Zachary Cope emphasised the extreme importance of excluding injury to the spinal cord chest and kidney and then urged that rupture of the intestine should be suspected (1) when the pain persists for more than six hours after injury especially if accompanied by bilious vomiting a gradually rising pulse persistent local rigidity which tends to spread and deep local tenderness and (2) when abdominal pain is absent or slight but the pulse rate rises steadily and the patient is restless or listless Grant Masile first drew attention to the great value of radiography in diagnosis in the early hours after injury Free gas in the peritoneum can be seen by this means

*Prognosis* depends on the time that is allowed to elapse before treatment is undertaken Siegel states that of those patients operated upon in the first four hours the mortality is only 15 per cent those who underwent laparotomy between the fifth and eighth hour had a death rate of 44 per cent and after the twelfth hour no less than 70 per cent succumbed

*Treatment*—Perhaps the most cogent reason for laparotomy is doubt in the mind of the medical attendant It is far better to look and find nothing than to waste valuable time in speculation until definite evidence of peritonitis has appeared. The intestinal injury is sought for and the wound closed simple suture may suffice or resection and anastomosis may be needed in total section of the bowel. Care must be taken to ensure that a second lesion does not coexist. The treatment of the peritoneum varies with the amount of the soiling if the effused contents are strictly limited dry sponging only should be employed and the belly wall may be closed without drainage if the escaping contents are widely spread, gross infective material should be wiped up the fluid aspirated by suction and drainage employed The local and oral employment of penicillin and sulphadiazine is to be encouraged

### INJURIES OF SOLID VISCERA

Non penetrating injuries of the solid viscera present the picture of internal hæmorrhage which has been described fully in Chap VIII.

Tears of the Liver are most often the consequence of blows on the right hypochondrium or the lower part of the right side of the thorax they may be produced also by contrecoup in the case of falls from a height The degree of damage varies from a central rupture or subcapsular hæmatoma to severe disruption and even complete separation of a portion of the liver which may be loose in the peritoneal cavity It is affirmed that the right lobe is damaged six times as frequently as the left and that the convexity of the organ is torn twice as often as the concave surface The liver takes first place among the solid abdominal viscera in its liability to injury

*Clinical Picture*.—In the grave form of injury shock is severe there is tenderness over the liver area, diffuse rigidity of the abdomen and diminished amplitude of respiratory excursion The signs of cataclysmic internal hæmorrhage will dominate the picture

In less grave cases there may be only slight shock and localised tenderness over the hepatic area the pulse will be slow and signs of mild jaundice develop subsequently. There may be the complaint of pain in the subscapular region when the convexity of the liver is torn or in the epigastrium when the tear is in the concave surface. Rectal examination may demonstrate that the pouch of Douglas is becoming progressively fuller (Leclerc).

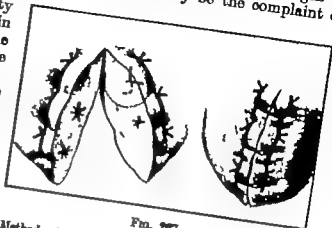

FIG. 267

Method of repair of the liver after rupture. Note the technique for preventing the coaptation sutures cutting out. (After Grey Turner)

**Prognosis and Treatment.**—The minor degrees of injury recover spontaneously the more severe demand instant surgery. It is said that between 60 and 80 per cent of patients sufficiently injured to require immediate operation recover. Grey Turner issues the warning that the hepatic hæmorrhage is partly controlled by contraction of the abdominal muscles and that as soon as this is relaxed under anaesthesia bleeding may become torrential. A preliminary drip-transfusion of blood should be started at once and allowed to continue throughout the operation. A midline incision is rapidly made and the bleeding controlled by compression of the structures in the free edge of the gastro-hepatic omentum. Finally the bleeding is arrested by packing the laceration with gauze impregnated with paraffin and flavine or by means of absorbent gauze (oxidised cellulose) by lining the rent with omentum and filling this omental cavity with gauze. On the other hand the edges of the laceration may be approximated by means of mattress sutures of needle or by a chain of interlocking sutures as shown in Fig. 267.

Rupture of the extrahepatic bile ducts is uncommon and symptoms are due to intra-peritoneal extravasation of bile. The treatment consists in drainage of the extravasated bile possibly drainage of the gall bladder may be possible if the duct itself may be possible in



FIG. 268

A spleen showing multiple radiating tears.

superadded Suture or drainage of the early cases

**Rupture of the Spleen.**—Damage to the spleen may occur at any age of life even in a newborn babe dropped on the floor in precipitate labour and is not uncommon in children. The organ has been injured by violence of every degree but the spontaneous rupture of a

normal spleen has never quite satisfied critical inquiry. The proclivity of the abnormal spleen to spontaneous rupture is of course, well known, and to the enlarged spleen of malaria attaches a special liability to this dramatic complication (Fig 268).

The *clinical signs* are those of grave intra abdominal hæmorrhage, which may be catastrophic in its severity and suddenness and shoulder pain especially in the left side when the patient lies down or tries to sit up. Rigidity is not always present and is more common in children than in adults. There are also cases of prolonged slight hæmorrhage, in which the bleeding goes on slowly into the peritoneal cavity. There is a further group in which a latent period has lasted for more than forty-eight hours and been followed by the abrupt onset of a most severe hæmorrhage.

*Treatment* consists in immediate operation: probably the most certain and safe method of arresting hæmorrhage consists in splenectomy.

Injuries to the **Pancreas** are very rare but are also of interest from the possibility of the subsequent development of a pseudo pancreatic cyst or a pancreatic fistula.

### PENETRATING WOUNDS OF THE ABDOMEN

The diagnosis of intestinal injury due to a penetrating wound of the abdomen is not beset with the same difficulty that obtains in deciding whether the bowel has been damaged by contusions or non penetrating violence and the indications for treatment are more clear. Whatever the traumatic agency the general principles are alike. A penetrating wound of the abdomen probably means a penetrating wound of bowel or solid viscera be that as it may every case demands the earliest surgical interference (Fig 269).

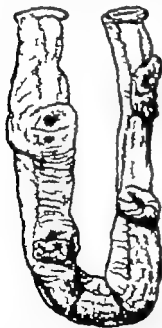

FIG 269

Multiple gunshot wounds of the small intestine. Note the protrusion of the mucous membrane.

*Symptoms and Signs*—An escape of fecal material or flatus from a wound involving the abdominal parietes or even a part of the body remote from the coccyx is self-evident proof of an intestinal lesion. An abundant and persistent discharge of blood from wounds in the back, flank or belly wall an ebb which flows faster and with greater force when the patient coughs or makes an effort, will suggest some deep visceral injury. No comment is needed upon those cases where a portion of the abdominal contents projects from a wound and still more significant will be the diagnosis if the patient is shocked and blanched passes blood from the rectum or has a hæmatæmia.

The situation of the wound may not at first suggest an involvement of the peritoneal cavity or its contents. The wound of entry may be

for example in the thorax buttock or thigh injuries fraught with the gravest danger

In addition to obvious evidence the following signs and symptoms assist in the diagnosis Rigidity pain and tenderness vomiting a rising pulse rate and an expression of profound anxiety are all suggestive No one sign or symptom individually is diagnostic but when they are



FIG. 270  
Exteriorization of hepatic flexure of the colon for gunshot wound

present in combination the clinical picture becomes clear An X ray examination will give valuable information as to the direction of the missile and may furnish useful suggestions as to the best mode of approach in a particular case

Radiological evidence of the presence of gas between the liver and diaphragm in penetrating wounds of the abdomen should not be considered as certain evidence of intestinal perforation since air may be taken into the coelomic cavity by the missile and the bowel escape scatheless. A most helpful diagnostic manoeuvre is the auscultation of the abdomen which depends on the fact that peristalsis ceases if the bowel is severely damaged There are fallacies about this test since the whole of the involuntary muscle of the intestinal tract will not



necessarily be paralysed if there is a small wound in one segment of its length. In the Italian campaign Rob found that peristalsis was absent in nearly 94 per cent of penetrating wounds of a hollow viscus while in 71 cases with no lesion of a hollow viscus peristalsis was present in 70.

**Wounds of the Small Intestine.**—In war these constitute 23 to 30 per cent of all abdominal injuries and the mortality varies with the character of the associated injuries and the method of treatment required for the intestinal injury—suture or resection. The mortality in cases demanding resection is double that where suture suffices. Where resection is required, end-to-end anastomosis is the method of election.

**Treatment.**—It may truly be said that 'in the abdomen there are no insignificant wounds. Every wound must be explored, excised and disinfected. Experience has taught that early operation improves the result immensely but that the treatment of the intestinal lesions should be as conservative as possible. Wherever possible the gut should be repaired by suture and intestinal resections reserved for such injuries as must inevitably lead to leakage, gangrene of bowel and peritonitis unless dealt with radically.

**Wounds of the Large Intestine.**—These constituted 25 to 30 per cent of all the abdominal injuries of war and the mortality varied from 10 per cent in small solitary wounds to 70 per cent in large or multiple wounds associated with other injuries.

The methods of treatment available are —

- (i) Sutures with or without drainage
- (ii) Suture associated with proximal colostomy
- (iii) Exteriorisation
- (iv) Resection

(i) *Suture alone* should be reserved for minor wounds especially of the right colon and for the experienced operator.

(ii) *Suture and colostomy* is used particularly for wounds of the lower pelvic colon and rectum.

(iii) *Exteriorisation* has been the greatest single contributory factor to the improved results in colon injury. The damaged bowel is best brought to the surface through a separate stab incision. Any excision is preferably performed extraperitoneally forty-eight hours later. A spur should be formed whenever possible.

(iv) *Resection*—Despite its severity resection may be preferable to exteriorisation of wounds of the caecum too severe to be dealt with by sutures. Few recover from the horrors of a right-sided anastomosis resulting from an abdominal wound. Drainage and the use of sulphadiazine and terramycin is of value in wounds of the colon.

**Penetrating Wounds of the Stomach** are not very common (5 to 7 per cent of abdominal injuries) and are usually associated with severe abdominal bleeding which may come from the vessels of the stomach wall or along its curvatures. Wounds of the stomach are of infinite variety depending on the size, shape and velocity of the missile, the direction of its flight, the state of the stomach in respect of repletion or emptiness etc. Occasionally the wound is small and there is no attempt at eversion of the mucosa, but some lacerations are

lengthy wide and gaping and the organ has been turned inside out. The mortality varies with the associated injuries from 25 to 50 per cent. Penetrating Wounds of the Liver constitute about 10 per cent of all abdominal injuries. The dimensions of the missile play a considerable rôle in determining the type of hepatic lesion which is almost protean in character varying from a perforation possibly with cracks

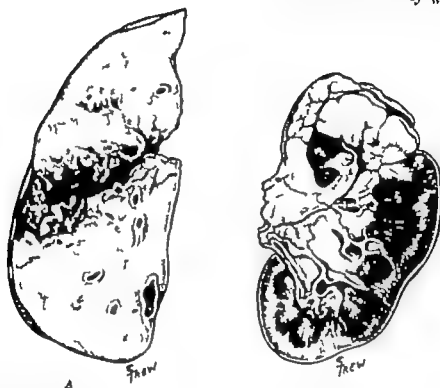

FIG. 471

- A. Through-and-through missile wound of the liver showing the ragged track.  
B. Gunshot wound of the kidney bullet had passed through the upper pole of the kidney cutting off its blood-supply so that it presented the appearance of an old white infarct.

and fissures radiating therefrom or a superficial score to a ragged wound or a crateriform cavity. The liver is damaged in almost every abdomino thoracic wound on the right side and may be badly shattered in such injuries as the stove in chest. The whole organ may be disrupted even by a bullet wound and large fragments may be found loose in the peritoneal cavity.

In many cases of liver injury there are few arresting clinical signs and such patients are often wisely left alone. It is significant that out of all the abdominal wounds of the war which recovered without operation the majority lay in the liver area. The danger of bleeding depends mainly upon whether large veins have been breached for if these have escaped hemorrhage ceases spontaneously. There is usually little oozing of bile unless main ducts are severed. Early jaundice

has no serious portent but late icterus has a grave significance and indicates serious infection

The methods of dealing with penetrating lesions of the liver are akin to those detailed under non penetrating injuries. The use of a sulphadiazine suspension in gelatine and saline is worthy of consideration—an adequate concentration is assured at the site of possible infection during the first forty-eight hours and oxidised cellulose proves of considerable value

**Penetrating Wounds of the Spleen.**—In considerably more than half the cases of splenic injury there will be no damage to the other abdominal viscera. The symptoms are those of internal hæmorrhage, the amount of which mainly depends upon whether the splenic vessels are injured. The pulp is said to cease bleeding within ten hours but this time may be prolonged to forty-eight hours

**Treatment.**—Although Sir Cuthbert Wallace in 1918 had advised that the spleen should not be excised unless it were badly disrupted, or the main vessels torn the surgeons in the 1939-45 war demonstrated a marked proclivity to perform splenectomy and in the case of thoraco-abdominal wounds showed a preference for the trans-diaphragmatic approach, which was in fact associated with a lower mortality than the abdominal route. Where a conservative attitude towards the injured spleen is adopted, it must be remembered that interference with the blood clot may restart bleeding and necessitate ablation

Rupture of the urinary bladder, the kidney and the pancreas will be found described in the chapters dealing with these structures.

**Recent Advances.**—The last world conflict added to our knowledge of abdominal injury. In the total warfare of to-day when most of the injuries on the home front are the result of collapse of buildings or the impact of baulks of timber, masses of stone or fragments hurled with explosive force against old and young woman and babe, warrior and cripple, operations for injuries of the belly due to enemy action were remarkably infrequent. The tale of abdominal operations amongst casualties in ships is also a small one. It might have been thought that many of those killed in air bombardments of cities perished from abdominal lesions, such a surmise found no confirmation on post mortem investigation of fatal casualties. The recovery rate of abdominal casualties on the home front and in the field steadily improved through the years of the last World War until a recovery rate of over 70 per cent was attained despite the fact that the cases were not selected for surgical interference after painstaking scrutiny. Operators have indeed vied with each other in their efforts to bring the resources of surgery within the reach of every wounded abdominal case who was not already obviously beyond all mortal aid. This great attainment despite the fact that many abdominal injuries were complicated by other lesions, even a fracture of the femur, a broken pelvis, or a wound of head or chest affords heartening proof that British surgery has not stood still since 1918

**Blast.**—The effects of blast attracted little attention in the first Great War although Sir Leonard Hill affirmed that the air in the pul

monary alveoli might be compressed by blast acting upon the abdomen. Clinical and operative experience lends no support to the view that primary blast effects upon the abdomen do not constitute a preponderant cause of fatality in the field or in air attacks on cities and this is confirmed by post-mortem findings in fatal casualties.

FIG 27.

Blast injury of the small intestine showing the infiltration of the bowel tunics with blood, etc

In experimental work Zuokerman found that the abdomen was indubitably less vulnerable than the thorax of the hollow viscera, the colon was more liable to show changes than the small gut. Both in experimental work and in human pathology perhaps the most characteristic blast effects are retroperitoneal hematoma hemorrhages between the leaves of the mesentery and subserous and submucous hemorrhages of varying extent in the bowel wall (Fig 272). The spleen may be torn in persons exposed to blast the liver has been bruised or torn or its right lateral surface may be diversified by lines corresponding to the ribs.

For an account of the physics of blast in water (immersion blast), reference must be made to the work of Surgeon-Commander Rex Williams R.N. and to the writings of Sir Cecil Wakeley and his

colleagues Their work also showed the vulnerability of the lungs as compared with the abdomen thereby confirming the work of Zuckerman Protection of the abdomen in animals subjected to experimental immersion blast rendered the pulmonary lesions less severe than in those animals that were either unprotected or had received chest protection It seems clear therefore that while pulmonary blast injuries may be due to the direct impact of the pressure wave on the thorax the upthrust to the diaphragm through the abdomen may be equally perhaps more dangerous

The colon appears to be implicated with a frequency at least equal to and possibly greater than the small intestine The air-containing abdominal viscera are almost exclusively those damaged by immersion blast although a case of hæmoperitoneum from a torn liver has been recorded Gill and Hay stress the proclivity of the intestine situated in the lower part of the abdomen to suffer damage but the cæcum is indubitably the part most frequently involved

The lesions in the gut wall vary from submucous and subserous hæmorrhages tearing of the bowel tunics to complete rupture of the intestine which may be a single laceration or multiple in character

In cases not associated with primary perforation the outer bowel coats may be torn leaving only the mucosa on the other hand intramural hæmatomata, perhaps associated with damage to the blood vessels in mesentery or mesocolon may jeopardise the blood supply and produce a localised necrosis of the bowel leading to secondary perforation a serious and grave menace to survival The bowel lesions are generally associated with retroperitoneal hæmorrhages and with mesenteric and other subserous hæmatomata

All degrees of severity are encountered clinically from those where shock is so great that death rapidly follows to the mildest type associated with abdominal pain and tenderness Those most gravely injured are rarely rescued from the water and have doubtless sustained rupture of abdominal viscera and severe internal hæmorrhage probably there are concomitant injuries to the lungs and even to the brain

The operative recovery from the condition is only about 50 per cent Secondary perforation which may occur even ten days after the "incident" is calamitous indeed

### SURGICAL AFFECTIONS OF THE ABDOMINAL WALL

**Inflammatory Diseases.**—Tuberculous abscess may be met with in connection with tuberculosis of the lower ribs or costal cartilages or even of the os innominatum A primary chancre has been seen on the abdominal wall above the pubis but until the advent of the recent war had been a very rare lesion gummata are likewise rare Actinomycosis is encountered characteristically in the right iliac fossa and is marked by a board like infiltration of the abdominal wall and the presence of sinuses and fistulae

**Hæmatoma of the Abdominal Wall** is almost always due to the rupture of the rectus abdominis muscle or of one of the larger vessels

intimately associated with its blood supply. The tear may be partial or complete and most frequently involves the infra-umbilical portion of the muscle (Fig 273). The cause is rarely a direct injury but more often due to some sudden muscular action, such as coughing. The onset however may be quite insidious and in such cases the condition may be a complication of an acute infective or debilitating disease thus adding to the anxieties of a case e.g. of typhoid fever or influenza. The fecund woman appears more prone to this catastrophe than is her barren sister the condition is usually met with in the elderly.

The rectus muscle may also be ruptured during the spasms of tetanus or strychnine poisoning but such are only pathological curiosities.

*Treatment* consists in suture of the torn muscle and its sheath.

**New Growths of the Abdominal Wall.**—The skin of the abdominal wall is naturally liable to the same lesions that may be found elsewhere. A squamous-celled carcinoma of the anterior abdominal wall is common in Kashmir (the well known *langri* cancer) and a similar condition is met with in tar workers and those who have been exposed to X rays. A rodent ulcer is only rarely encountered as is a fibrosarcoma (Fig 274).

**The Desmoid Tumour** (recurrent fibroid of Paget, cellular fibroma) is an uncommon tumour of the sheath of the rectus abdominis muscle affecting women more often than men. The neoplasm is almost always single occurs below the level of the umbilicus in 75 per cent of cases and never takes origin exactly in the middle line. It arises in the musculo-aponeurotic structure of the abdominal wall and when small is completely embedded in the muscle substance more often it implicates the fascial envelopes, especially the posterior layer of the rectus sheath. Growth is slow at any rate in the early stages tending to take place along the plane of least resistance that is in the direction of the muscle fibres. At first therefore, the tumour is oval and flattened and later becomes bossed or lobulated (Fig 275).

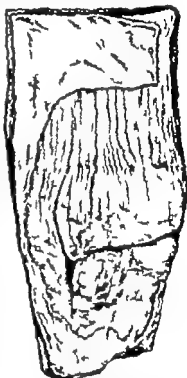

FIG. 275

A rupture of left rectus abdominis muscle below umbilicus

These growths are fairly cellular fibromata and there is complete absence of a capsule. The peculiar histological features are the inclusion of striped muscle fibres and the sequence of regressive changes which these undergo resulting in the formation of plasmodial masses resembling foreign body giant cells. Mixture of changes may lead to a rapid increase in size but these tumours never become malignant yet are very liable to recur.

Clinically the growth is painless: the skin moves freely over

it and if the muscles of the belly wall are relaxed the tumour can be manipulated so as to demonstrate its independence of the intra abdominal contents. If the patient is requested to contract the muscles of his anterior abdominal wall the tumour becomes completely immobilised (Bouchacourt's sign)



FIG. 274

A fibrosarcoma of the abdominal wall both surface appearance and cross-section are shown.

Wall serve as a point of some diagnostic importance and the reversal of the normal blood flow has even greater significance. The venous blood normally courses from above downwards in the lower two-thirds of the abdominal wall when clinical examination demonstrates that the flow of blood is from below upwards obstruction to or thrombosis in the inferior vena cava is almost certain the blood endeavours to reach the heart along the dilated superficial venous collaterals to the superior vena cava

In cases of compression of the inferior vena cava by ascites ovarian cysts and other abdominal swellings the veins of the abdominal wall become prominent only at a late stage the coexistence of ascites and the early development of dilated superficial veins is an indication of malignant disease. In patients in whom there is no great abdominal distension and no suggestion of an ascending thrombosis from the veins of the lower extremities but in whom there is early varicosity of the veins of the abdominal wall, it may be presumed that the inferior vena cava is being obstructed by some malignant change in an adjacent structure

*Treatment*—Early and the most ruthless extirpation is the only effective form of treatment

*Osteogenesis in Laparotomy Scars* is by no means infrequent. The scars especially liable to this change are situated in the middle line involving the linea alba, and more commonly above than below the umbilicus. Patients complain of a slight pain in the wound together with some stiffness or thickening of it

#### Dilated Veins of the Abdominal



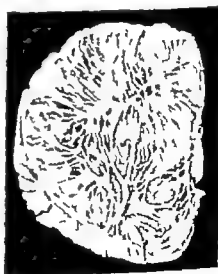

FIG. 275

A dermoid tumour

# SURGICAL AFFECTIONS OF THE UMBILICUS

Discoloration of the skin around the umbilicus (Cullen's sign) occurs in certain diseases e.g. ruptured ectopic gestation acute pancreatitis

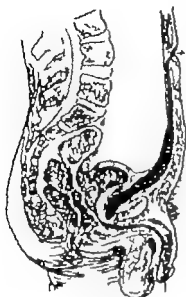

FIG. 276

A drawing illustrating the tracking of pus from the pelvis upwards in front of the peritoneum to point at the umbilicus.



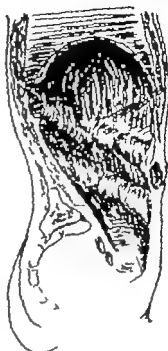

FIG. 277

An abscess from the posterior abdominal wall tracking for ward to point at the umbilicus.

eto The caput medusæ is a varicose condition of the veins around the umbilicus but is a most infrequent phenomenon its presence constitutes an arresting advertisement of those habits which have determined cirrhosis of the liver Acanthosis nigricans may be seen at the umbilicus as well as in the axilla mouth neck around the external genitalia and under the breasts. It usually indicates an associated intra abdominal malignancy as a rule gastric or uterine carcinoma Extraperitoneal and retroperitoneal abscesses may point at the umbilicus (Figs 276 and 277)

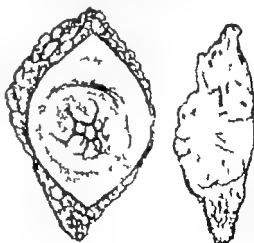

FIG. 278

An endometrioma of the umbilicus.

**Congenital Malformations** include a congenital umbilical hernia i.e. exomphalos (p 651) and certain malformations of the omphalo-mesenteric duct and the urachus which may give rise to a sinus a fistula or a solid tumour The last is



sometimes seen as a bright red cherry like structure filling up the umbilical depression and thus has been given the name of an umbilical polyp or the mucous adenoma of the umbilicus.



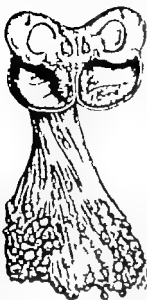

FIG 270

A dermoid cyst of the great omentum.

abdomen. This pain at first not very severe becomes more marked and is felt in the right side of the abdomen from the costal arch to the iliac fossa. vomiting may or may not occur. The diagnosis of a mild appendicitis readily suggests itself but as a rule surgical aid is not generally summoned until about the fourth day by which time a doughy mass may sometimes be felt.

*Treatment* consists in excision of the twisted portion of the omentum.

**Growths of the Omentum.**—Primary growths of the omentum are very rare. A sarcoma has been encountered originating in connection with the inner lining of the lesser sac of the peritoneum. a malignant hæmangioma is also described. Secondary growths of the omentum are of course extremely common and may be associated with primary tumours in any part of the abdomen.

**Cysts of the Omentum** are very infrequent and may be classified as (a) lymphatic (b) enterogenous (c) urogenital (d) dermoid (Fig 270) and (e) hydatid.

### SURGICAL AFFECTIONS OF THE MESENTERY

**Mesenteric Vascular Occlusion** (Fig 280) may be either arterial, venous or combined. the arterial is of two types but embolism is far more frequently encountered than thrombosis which is usually secondary to embolism. The superior mesenteric territory is more often involved than is the inferior mesenteric. The venous thrombosis is almost always of a secondary character and may be due to portal

obstruction or to peripheral splanchnic sepsis. Fatal pyæmia has on occasion been averted in the latter case by courageous ligation of the superior mesenteric vein as reported by Julian Taylor.

*Clinical Picture.*—Whatever the nature of the vascular occlusion the symptoms are identical and conform to one of two clinical types the first is characterised by a rather more lengthy history and there may have been several attacks of minor severity before the onset of the catastrophe whereas the second variety consists of but one single acute attack.

A The so-called chronic type exhibits mild symptoms of mesenteric arteriosclerosis for a variable period before the ultimate fulminating infarction. There is a history of paroxysms of colic possibly accompanied by the passage of sanious stools while in the intervals between there may be constipation. This prodromal period may last for months or even years before the final arterial occlusion occurs.

FIG. 290

Coils of small intestine illustrating the appearance seen in mesenteric vascular occlusion.

B Acute fulminating mesenteric occlusion. The onset is most dramatic the anguish considerable the shock profound and the vomiting severe. The pain is experienced all over the abdomen at first intermittent rather than continuous but later during its greatest intensity the patient draws up the knees and raising the hands in supplication calls out in his agony. Hæmatemesis is stated to occur in 25 to 30 per cent of cases but the writer has not encountered this phenomenon.

Complete intestinal obstruction of the paralytic type is not present until gangrene of the bowel supervenes and several evacuations usually take place. Bloody diarrhoea occurs in the early stages the blood being either bright red or dark and tarry.

Before the onset of peritonitis there is no rigidity but there is often localised tenderness. Distension appears early is usually general and on occasion may be extreme. The temperature is subnormal the pulse-rate is rapid from the start and steadily increases. The vomiting is profuse and in the later stages typical of paralytic obstruction the vomitus flowing out of the angle of the mouth in great quantity without the slightest apparent effort on the part of the patient.

*Treatment* consists in resection of the affected coils provided too great a length is not infarcted. The use of heparin or dicoumarol is well worth trial as a primary or additional measure.

The Mesenteric Lymph Glands.—*Tuberculous Mesenterica* tuberculous

infection of the mesenteric lymph glands is more frequently met with in children than in adults and the infection indubitably takes place from the imbibition of tuberculous milk, the organism being often of bovine type. Throughout Great Britain and especially in London there has been a marked reduction in the incidence of tuberculous mesenteric glands during the past twenty five years.

The tubercle bacillus can apparently make its way through an intact intestinal mucosa, and the bowel itself may not exhibit any lesion. If ulceration of the small intestine is present the appropriate glands will, of course be implicated as well.



FIG 291

A lymphosarcoma of the mesentery of the small intestine.

In the early stage of hyperplasia tuberculous mesenteric lymphadenitis may be associated with attacks of pain, pyrexia, constipation or diarrhoea. There may be loss of weight and of appetite and appendicitis may be simulated. The pathological changes which characterise glandular tuberculosis generally may occur in the mesentery. Caseation and abscess formation may develop. Peritoneal adhesions may impede the normal functioning of the bowel and may even engender

an attack of acute intestinal obstruction. The mesentery plays a most frequent and important rôle in the pathology of obstruction, the *fons et origo* of which is often tuberculous of its contained lymph glands.

Tuberculosis of the mesenteric glands rarely coexists with any other tuberculous manifestation and Gauvain could recall no case of abdominal gland infection among thousands of patients suffering from bone and joint tuberculosis.

**Treatment.**—Surgery is reserved for the complications only and dissection of the enlarged glands is to be deprecated. General constitutional treatment should be advised.

Tumours of the Mesentery include lymphosarcoma (Fig 291) fibrosarcoma and myxofibroma or cystic sarcoma. All are rare.

Cysts of the Mesentery have been classified by Russell Howard and Perry as (1) chylous or serous cysts (2) blood cysts (3) hydatid cysts and (4) teratomatous cysts. They also are rare and their treatment is excision.

Retroperitoneal Tumours are of more interest to the pathologist than to the surgeon. The majority are malignant and almost every type of sarcoma has been described.

Retroperitoneal Cysts are classified by Handfield-Jones as follows (1) cysts of urogenital origin (2) cysts of mesocolic origin (3) those arising in cell inclusions (4) lymphatic cysts (5) blood cysts (6) parasitic cysts and (7) those of developmental origin in fully formed organs.

Cysts of urogenital origin are thin walled, unilocular and have no visible blood vessels in their walls. The exact diagnosis is made only at operation or after removal and microscopic examination.

GORDON GORDON TAYLOR.

## THE PERITONEUM

*Surgical Anatomy*—The student is referred to textbooks of anatomy for a full description of the intricate details of the general arrangement and relations of the peritoneum, and only those essentials which have a direct bearing on surgical problems will be discussed here. The peritoneum is a serous membrane which lines the abdominal cavity providing smooth surfaces to ensure free and unrestrained movement between the viscera; further it is endowed with the most marvellous capacity for controlling and overcoming infection, and upon its health and integrity depends the well being of its owner.

It covers some parts of the intestinal tract completely thereby forming a pedicle which allows a wide range of movement: the mesentery supports the small intestine, the mesocolon (transverse or sigmoid) the free parts of the large intestine while the stomach is slung in the folds of the gastrohepatic omentum. Certain solid viscera, viz. the liver and spleen are almost entirely covered with peritoneum others only partly so. The greater part of the duodenum, the ascending and descending colon are clothed only on their anterior surfaces as are the kidneys and the pancreas. These organs are described as being "retroperitoneal." The peritoneal cavity is something of a misnomer since the cavity is but a potential one under normal conditions.

Two main divisions of this cavity are described, the *greater* and *lesser sacs*. The latter lies behind the liver, gastrohepatic omentum and stomach and communicates with the former by a small opening in the suprapyloric region named the "foramen of Winslow." The greater sac can be subdivided (arbitrarily not actually) into two main compartments one lying above the transverse mesocolon and colon and the other below. Fig. 282 makes this clear as also that subdivisions of the subcolic area are permissible for purely clinical purposes, between the mesocolon and the mesentery and again below the mesentery down to and including the pelvis. When an

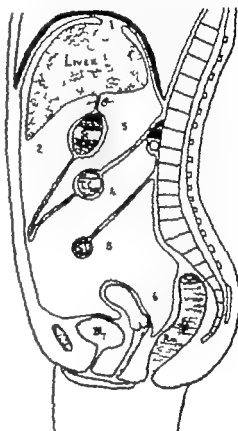

FIG. 282

Diagram illustrating some of the peritoneal compartments.

1 is the bare area of the liver; 2, the anterior subhepatic compartment; 3, the lesser sac, the arrow indicating the foramen of Winslow; 4 the space between the transverse mesocolon and mesentery; 5, the space below the mesentery continuous with 6, pouch of Douglas.

individual is lying supine and horizontal, the promontory of the sacrum and the 5th lumbar vertebra project forward so far that a "watershed" is formed and in this position fluid will flow either upwards toward the liver or downward to the pelvis, according to its relation to this watershed. Fig 283 shows the influence of position whereby all fluids from any part of the peritoneum tend to flow towards the pelvis the least dangerous position for the collection of inflammatory exudates

Above the shelf formed by the transverse mesocolon, colon and great omentum the peritoneal relations are of considerable complexity and several subhepatic and subphrenic spaces are described. These have special reference to subphrenic abscesses and are set out in full in the section relating to them (p 584)

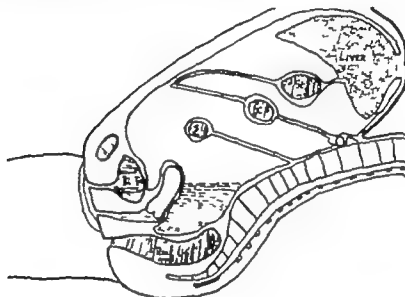

FIG. 283

Diagram illustrating the downward flow of fluid to collect in the pouch of Douglas.

The Great Omentum is a special fold of peritoneum derived from the two layers which clothe the stomach. These pass downwards from the greater curvature and then turn back to unite with the layers in which is fixed the transverse colon. In this way a four layered apron of peritoneum hangs down in front of the small intestine and colon. In its lower part all the layers are fused together and a thin, highly vascular membrane is formed. The great omentum is endowed with wonderful powers of defence and has been described—most aptly—as the scavenger of the abdomen. It seems to be drawn irresistibly to any trouble in the peritoneal cavity and having reached the scene of action, it itself rounds an inflamed area and envelopes it with protective adhesion.

B

Inflammation of the peritoneum, chronic, local or generalised, invasion, which reaches the p

peritonitis  
t. invaria  
r from t

to or

✱

canal the urinary system or the female genital organs and only rarely by penetrating wounds (except in time of war) or via the blood or lymph streams

Acute localised peritonitis is the inevitable concomitant of most infective intra-abdominal diseases but the prompt removal of its cause leads to rapid resolution of the infection. The peritoneum possesses the most marvellous powers of defence and recuperation provided it is relieved of continued irritation and reinfection. Acute diffuse or generalised peritonitis has a high mortality even when recognised and treated in its early stages and if neglected must certainly be fatal. The importance therefore, of early diagnosis and prompt treatment of acute abdominal emergencies cannot be overestimated. The marked decrease in the incidence of peritonitis is an indication of a greatly improved standard of diagnosis.

Chronic peritonitis is usually tuberculous though it may result from organisms whose manifestations are more commonly acute viz. gonococcus pneumococcus etc. Chronic local or plastic peritonitis produces adhesions and may be regarded as a protective phenomenon.

### ACUTE PERITONITIS

**Etiology**—Acute inflammation of the peritoneum is almost invariably due to invasion of bacteria, the causes of which can be conveniently grouped as follows—

- 1 Acute infections e.g. appendicitis diverticulitis cholecystitis salpingitis
- 2 Acute perforations, e.g. of peptic stercoral and typhoid ulcers
- 3 Injuries of any hollow viscus—penetrating wounds rupture without external wound (e.g. jejunum)
- 4 Injury of any solid viscus e.g. liver spleen ectopic gestation in which the intraperitoneal hematoma may become secondarily infected
- 5 Ascending infections of the female genital tract e.g., gonococcal, pneumococcal and streptococcal infections (particularly puerperal sepsis)
- 6 Torsion strangulation and gangrene of solid and hollow viscera e.g. strangulated hernia, torsion of ovarian cyst etc.
- 7 Blood-stream infections e.g. pneumococcal peritonitis during pneumonia.
- 8 Irritation by sterile fluids such as bile pancreatic juice and urine

**Bacteriology**—The bacteria which usually inhabit the intestinal canal must play a predominant part in peritonitis. Under normal conditions they are almost non pathogenic but in the presence of inflammation perforation or strangulation of part of the intestinal tract they take on a greatly increased virulence. This infection is almost invariably a mixed one and the following organisms may be found (1) aerobes, *B. coli*, *B. pyocyaneus*, *B. proteus* and the pyogenic cocci and (2) anaerobes such as *B. welchii*.

**Pathology**—The pathological changes vary considerably according to the severity of the infection and reaction of the patient. The onset may be abrupt in origin as in the perforations of peptic or stercoral

ulcers or gradual in the case of inflammatory lesions such as appendicitis in this latter and similar conditions a localised peritonitis occurs gradually on the surface of the inflamed viscus

The peritoneum becomes hyperæmic and inflamed losing its shiny lustrous appearance and gaining a rough granular surface. A fluid exudate is poured out at first clear and serous it later becomes seropurulent and then finally purulent. It contains fibrin, which is often deposited in large flakes and which assists in localising the infected area by causing coils of intestine the great omentum and possibly the abdominal wall to become stuck together in this way forming a protective barrier beyond which the peritoneal cavity is normal. This defence mechanism is constantly demonstrated in acute appendicitis the inflamed and possibly gangrenous appendix lies in an abscess cavity the walls of which are formed by the terminal ileum cæcum great omentum and possibly the deep surface of Poupart's ligament

The subsequent course of such an acute localised peritonitis depends upon the efficacy of prompt treatment the virulence of the infecting organism and the powers of resistance of the patient. Thus if the inflamed viscus (e.g. the appendix) is removed within the first thirty-six hours the inflammatory reaction will subside the fibrin will be absorbed and the peritoneum return to normal with few if any adhesions. resolution may be said to have occurred. Under less favourable conditions suppuration may take place within the area shut off by fibrinous adhesions and a localised intraperitoneal abscess forms. Finally if a very virulent infection should attack a seriously ill patient in whom the defence mechanism has broken down, pus spreads rapidly among the coils of intestine and a generalised spreading peritonitis is established

*Effect upon the Intestine*—Normal peristaltic action in the intestinal tract must necessarily tend to delay or even prevent the formation of soft adhesions which localise the lesion further it must encourage the spread of the infection by massaging the infected exudate further afield. Nature combats these handicaps by placing the affected segments of bowel at rest by suppressing peristaltic action. Helpful as this is yet it has certain grave disadvantages in that the bowel distends and its contents become stagnant. In this way the virulence of the intestinal flora is greatly increased and their passage through the gut wall into the peritoneal exudate encouraged. In the neglected or more severe cases of general peritonitis this cessation of bowel movement becomes an established paralytic ileus (p. 581) and the patient's life is gravely endangered

*Toxic Absorption*.—The immense mortality rate of untreated acute peritonitis cannot be solely due to local conditions. An attempt has been made to explain it by the absorption of *B. welchii* toxin from the intestine and the peritoneal exudate (Maybury and Williams) but although this bacillus is often present in large numbers this theory does not gain acceptance to-day and the administration of the anti-toxin of *B. welchii* is no longer considered helpful. It is probable that the toxæmia is in the nature of an absorption of proteoses and amino acids from the paralysed coils of intestine

## ACUTE LOCALISED PERITONITIS

Acute peritonitis starts as a localised lesion in all abdominal emergencies except those in which widespread flooding of the cavity occurs as for example in perforations of peptic and stercoral ulcers or in multiple penetrating wounds of the intestine. Apart from these conditions generalised peritonitis follows mistakes in diagnosis delayed ill judged or otherwise ineffective treatment or a diminished resistance on the part of the patient. It is useful therefore to consider first the clinical picture of localised peritonitis before passing to a description of the more dangerous spreading or generalised disease.

*Symptoms*—These are indistinguishable from those of the causative condition, and it is misleading to describe any specific symptoms for local peritonitis. If acute appendicitis is taken as an example the characteristic origin and development of the pain, the initial vomiting or nausea and the constipation are present without the peritoneal coat having been involved but whereas the symptoms alter little when localised peritonitis sets in the signs change in a definite manner.

*Signs*—The rise in temperature and pulse rate together with the abdominal tenderness which result from the causative lesion tend to increase with the onset of peritonitis and a new and very important sign makes its appearance viz. *rigidity*. Although voluntary guarding of the abdominal muscles may be present in the early stages of many intraperitoneal inflammations true rigidity never occurs until the peritoneal coat is involved. At first localised areas of muscle become rigid and immobile while in spreading infections the whole abdominal wall may become board like in its fixity. The differentiation between true and false rigidity is one of the most important clinical lessons the student must master.

Two tenderness tests are of value in doubtful cases both of which Zachary Cope has emphasised. First the production of pain in the affected region by deep pressure over an unaffected zone this being seen in acute appendicitis when pressure over the left iliac fossa produces pain in the right side. Secondly tenderness on rebound which is the production of pain not so much by pressure but by the release of that pressure.

Auscultation may be useful revealing normal sounds over the unaffected parts and diminished or absent peristaltic sounds in the zone of peritonitis. Palpation probably reveals nothing since the rigidity prevents deep examination but at any time a definite tumour mass may be felt. In patients suffering from acute appendicitis a circumscribed swelling is usually to be palpated after sixty to seventy two hours.

*Diagnosis* is that of the causative disease.

*Prognosis*—Prompt diagnosis and treatment should lead to resolution and recovery in all patients. Delay will often mean the formation of a local intraperitoneal abscess and if the patient is unable to localise the infection an acute general peritonitis will follow.

*Treatment*—In the early stages the cause of the peritonitis must be removed promptly and efficiently and in cases of acute localised



peritonitis we do not allow any exception from this rule. Any delay may condemn the patient—quite unjustifiably—to the danger of general peritonitis. Gonococcal infections in the pelvis are not included for we regard them as a diffuse pelvic peritonitis (see below).

### ACUTE DIFFUSE OR GENERALISED PERITONITIS

The origin, etiology and pathology have been discussed above but it is instructive to consider certain variations in the general picture. The onset is variable, being dramatically sudden in perforations of the hollow viscera and in acute pancreatitis and gradually progressive in appendicitis, cholecystitis and infections of the pelvic organs. The course likewise differs, widespread flooding of the cavity and very virulent infections leading quickly to a fatal issue. The more gradual lesions may persist for several weeks before resolution or death occurs.

*Symptoms—A Early*—This stage will be introduced by the symptoms of the causative disease which merge into those of peritonitis. Pain may be of sudden or gradual onset and at first may be localised but slowly spreads till the whole abdomen is affected. It is of a dull constant aching character which increases in severity as the infection advances. Vomiting occurs at the beginning of the attack and becomes a prominent feature of the later stages.

*B Late*—Pain increases in severity, vomiting becomes profuse and constipation is absolute. Even when death approaches the mind remains clear.

*Signs—A Early*—The tongue is furred, breathing shallow and temperature and pulse rate raised. The abdomen is flat or retracted and does not move with respiration. It is tender and very rigid. Auscultation reveals marked diminution or absence of peristaltic sounds.

*B Late*—The patient lies half propped up in bed with the hips and knees flexed to relax tension on the abdominal muscles. The face has the earthy pallor of toxæmia, it seems to sink inwards to a remarkable degree, there is a cold clammy sweat on the forehead and nose and the eyes are withdrawn into the orbits. The expression is one of great anxiety but the mind remains clear and alert. Such is the *facies Hippocratica*, so typical of severe toxæmia. The pulse rate has risen to 150 or more but the temperature has fallen to 98° F or even below normal. The retracted abdomen has been replaced by the distension of paralytic ileus but the muscles are still rigid and generalised tenderness persists. There is absolute constipation and faeculent vomit flows effortlessly from the mouth. There may be retention of urine which is highly coloured and contains albumen. Auscultation meets with silence and percussion may reveal shifting dullness in the flanks.

The prognosis is always grave and with every hour that passes the prospect becomes more hopeless. Early diagnosis of the cause and its prompt treatment will save many patients but any delay will meet with disaster.

*Differential Diagnosis*—The picture of an established case of generalised peritonitis cannot be mistaken but in the early—and

important—stage much difficulty may be experienced. The morbid processes likely to cause confusion are as follows —

1 Thoracic Pleurisy and pneumonia often give symptoms and signs referred to the upper abdomen and coronary thrombosis may suggest a perforated peptic ulcer or an acute cholecystitis. A careful attention to the history and mode of onset together with a routine examination of the chest should exclude these diseases.

2 Abdominal colic be it intestinal biliary or renal. The former can cause great confusion, but the others are recognised by the nature, extent and distribution of their pain and tenderness.

3 Intestinal obstruction may lead to peritonitis but in the early stages is characterised by pain complete absence of tenderness and rigidity and by greatly exaggerated sounds on auscultation. The combination of the history with the negative findings should always prevent any mistake.

4 Intraperitoneal hæmorrhage: especially when due to trauma, may be most confusing at first because the violence may have bruised the abdominal muscles sufficiently to cause rigidity and tenderness. The general picture of internal bleeding however soon becomes unmistakable.

5 Renal disease. Pyelitis may prove misleading but the rapidity of onset with so high a temperature ( $104^{\circ}$  to  $105^{\circ}$  F) and rigors should prevent error. Uremia sometimes manifests itself as a slowly appearing ileus but the absence of tenderness and rigidity should be conclusive.

6 Spinal cord and column. Tabes dorsalis can be misleading when abdominal crises are present and an examination of the pupils and the nervous system alone can prevent mistakes. Spinal caries with a psoas abscess may also give symptoms entirely limited to the abdomen.

7 Torsion of an ovarian cyst subserous fibroid or aberrant spleen is among the more rare conditions which may need to be distinguished.

In effect the differential diagnosis is that of all acute abdominal disease and it cannot be too constantly or forcibly impressed upon students that in every case of an abdominal emergency the chest, urine and nervous system must invariably be examined.

*Treatment*—This consists in the removal or suppression of the cause peritoneal toilet and drainage.

*Removal of the Cause.*—Attention is directed to the particular viscus involved and this receives appropriate treatment. The lesion cannot always be removed but it must be closed or sealed off from further communication with the peritoneal cavity for example, a gangrenous appendix will be removed whereas a perforated ulcer will be sealed by suture. Such treatment may be regarded as prophylactic because if done soon enough it will prevent the occurrence of general peritonitis.

*Peritoneal Toilet.*—The inflammatory exudate should be removed as completely as possible consistent with gentleness of handling and absence of exposure of unaffected areas. Very gentle swabbing and better still, aspiration will extract all the fluid if care and patience are exercised. The area is then liberally dusted with microcrystalline sulphadiazine.

**Drainage**—This is a very vexed question and no explanation will meet with general acceptance so diverse are the views held by different surgeons. It is better to follow certain general principles. In the first place it is completely impossible to drain the general peritoneal cavity for within thirty-six hours the tube is surrounded with coils of intestine and omentum and sealed off by adhesions. In the second place the peritoneum is unique among human tissues in its wonderful powers of defence. If the original lesion has been removed or closed and the irritant exudate extracted the peritoneum is quite able to look after itself without any external assistance. It is only when the cause has not been removed or if certain infective conditions are left behind that drainage becomes necessary. These conditions are (a) local abscess (b) retention of cause e.g. cases of gangrenous appendicitis or cholecystitis in which there has been no attempt to disturb the localising adhesions and a tube has been inserted without further exploration (c) inefficient suture of intestine leading to the fear of a faecal fistula e.g. when the caecal wall is so friable that it will not retain stitches after appendicectomy (d) certain special lesions such as acute pancreatitis which demand drainage for five to six weeks and (e) all operations in which there is unavoidable oozing of blood.

When a drainage tube has been used it should be kept *in situ* for not more than five days and then removed. There is no point in shortening it daily and if it should be extruded spontaneously no effort must be made to reinsert it or a smaller one.

*After-treatment* is directed to the prevention or cure of paralytic ileus (p. 581) and to the elimination of toxins. The patient is propped up with pillows and a continuous intravenous drip saline or dextran is started immediately on return from the theatre. In severe cases it will be wise as a routine to insert a catheter via the nose and aspirate the stomach contents at half hourly intervals. Provided the surgeon is satisfied that the cause has been removed and that all pockets of pus have been drained the problem is simply that of the ileus. Chemotherapy of course will be instituted immediately.

*Treatment of the Late Cases* is practically hopeless but the cause should be sought for and removed by laparotomy unless the patient is moribund. The peritoneum is carefully cleansed and closed with drainage.

### SPECIALISED TYPES OF ACUTE PERITONITIS

**Pneumococcal Peritonitis** is practically confined to young female children under the age of 12 years. It occurs in two forms either as a *secondary blood-stream infection* during lobar pneumonia or middle-ear disease or as an *ascending infection* from the vulva via the vagina, uterus and Fallopian tubes. This latter type is an example of the so-called primary peritonitis of children. It is usually acute and generalised but it occasionally produces a subacute local lesion.

**Symptoms**—If the abdominal condition is secondary to pneumonia the child is already gravely ill and the pain and vomiting appear as yet further dread complications. In the primary type the onset is gradual in a previously well and happy child. Vague abdominal pain ushers in the

attack with nausea loss of appetite and possibly diarrhoea. The patient becomes ill, very fretful and peevish and within a few days a typical general peritonitis has developed without any suggestion as to its cause.

The signs differ in no way from those given above but the progress is not so rapid. The abdomen is tender and rigid and the child is obviously gravely ill thin and miserable. In the localised form the signs are concentrated over a definite tender swelling in the lower abdomen. A vaginal discharge is present in nearly every case and the pneumococcus can be isolated from it.

**Treatment**—If the pneumococcal origin has been proved, it is wise to employ expectant treatment because although the prognosis is always grave the results are better than after laparotomy. Full doses of penicillin and sulphadiazine together with blood transfusions hold out the best hope of cure. If the nature of the peritonitis is in doubt an exploration must be done and if the thick greenish and odourless pus is recognized as pneumococcal the wound is closed without drainage. In every case a swab will be taken for investigation. In the localised abscess also the pus should be evacuated and the wound closed without drainage. general treatment and chemotherapy being relied upon to complete the cure.

**Gonococcal Peritonitis** is also confined to the female sex but in this case it is usually in women during their period of sexual activity. It does rarely occur in young children as a complication of infective vulvovaginitis.

In women it is invariably the result of coitus with an infected male. The infection tends to remain localised to the pelvic peritoneum and is rarely so acute as in the preceding varieties. It spreads to the peritoneum from the Fallopian tubes and there has generally been a history of vaginal discharge and vulval soreness.

**Symptoms**—Some days after coitus the woman complains of nausea and vomiting and then of lower abdominal pain immediately above Poupart's ligament on each side. There is constipation and vaginal discharge with soreness and discomfort of the vulva and frequent painful micturition. On examination there is no abdominal rigidity but tenderness is noticeable above both inguinal ligaments and especially in the vaginal fornices. The temperature is moderately raised (101 to 102° F) and the patient often imagines she has caught a chill.

In the less common cases there may be general tenderness and rigidity indicating that the infection has become a diffuse one.

**Diagnosis**—The presence of a discharge the localisation of pain to the pelvis and the general condition should suffice to raise the suspicion of gonococcal peritonitis. It is not always possible however to differentiate the varied causes of pelvic peritonitis and a pelvic appendicitis may lead to great difficulty. If real doubt exists it is better to perform an exploratory laparotomy than to overlook a peritonitis of intestinal origin.

**Treatment**—If the diagnosis has been made with confidence operation is definitely contraindicated. Treatment of the genital infection by penicillin and later with vaginal pessaries and douches and careful nursing will usually lead to a resolution of the infection.

**CHRONIC PELVIC PERITONITIS** of gonococcal origin follows either imperfect resolution of an acute attack or arises spontaneously. There can be few more tragic diseases than this, often transmitted to an innocent girl at marriage. It leads to dense adhesions in the pelvis, chronic pelvic pain with severe dysmenorrhoea and the danger of intestinal obstruction. Within a short time a happy healthy girl has been converted into a fretful and disillusioned chronic invalid. The treatment of these patients presents a grave problem. Every effort must be made to clear up the local conditions but in many cases nothing short of the removal of both tubes and uterus will lead to a restoration to some measure of health and happiness.

**Streptococcal Peritonitis** merits special mention owing to its grave prognosis and its association with puerperal infections. It may be seen also as a manifestation of streptococcal septicæmia and it may dominate the picture in an uncomplicated peritonitis of intestinal origin e.g. acute appendicitis. In these cases especially in the early stages the effusion is of a dirty blood-stained serous nature such a finding during a laparotomy should point to the need for prophylactic measures against paralytic ileus so common in this type of infection.

There is nothing specific in the way of treatment beyond that already laid down but when secondary to puerperal sepsis the genital lesion must receive energetic attention. Penicillin and sulphadiazine should be given in large doses by which means an improvement in prognosis may confidently be expected.

### LOCAL INTRAPERITONEAL ABSCESS

Collections of pus may occur in any part of the peritoneal cavity and can be divided into those above the transverse colon and omentum (grouped together as subphrenic abscesses) and those below them these usually localising either in the pelvis or in one or other iliac fossa.

#### Subphrenic Abscess.

*Anatomy*—Bernard's classification with slight modifications still holds the field and depends on the anatomical arrangement of the potential spaces beneath the diaphragm and liver. These are right and left anterior right and left posterior intraperitoneal spaces and the extraperitoneal bare area on the superior surface of the liver.

The *right anterior space* lies to the right of the falciform ligament and has both a subdiaphragmatic and a subhepatic division. It contains the gall bladder, pylorus and the first part of the duodenum.

The *right posterior space* communicates freely with the above. It lies below the diaphragm behind the right lobe of the liver round the inferior margin of which it spreads forwards and joins the anterior compartment.

The *left anterior space* lies to the left of the falciform ligament and in front of the gastrohepatic omentum the anterior surface of the stomach and the great omentum.

The *left posterior space* is the lower sac of the peritoneum which therefore cannot communicate with any of the other spaces except through the foramen of Winslow.

**Etiology**—Any of the many causes of peritonitis may eventually lead to the formation of a subphrenic abscess. Commonly it follows perforated peptic ulcers, appendicitis, cholecystitis, ruptures of the liver and spleen and occasionally the spontaneous extension of an empyema through the diaphragm.

**Symptoms**—**Group I.**—Post-operative subphrenic abscess may follow any acute inflammatory lesion within the peritoneum. Either from ineffectual localisation by the patient's lack of removal of the cause or imperfect surgical technique an infective or irritant focus is left undrained beneath the diaphragm. The clinical story in such a patient relates to the original illness, the operation and a period of from four to seven days during which a steady improvement takes place both the local conditions and the pulse and temperature settling down. Then this progress is stayed and an insidious deterioration sets in. Pulse and temperature rise, there is upper abdominal pain and the patient shows signs of toxæmia.

**Group II.**—Spontaneous subphrenic abscess results from perforations of peptic ulcers which leak slowly and become sealed with omental plugs or such acute conditions as appendicitis in which the infection is carried to the subphrenic region by the lymphatics or the retro-peritoneal tissues. In these cases there will be an interval of ten or more days before the onset of the abdominal pain and signs of a mild toxæmia.

**Signs**—If the pus is below the liver in front a swelling is apparent below the costal margin and in the epigastrium of the affected side and the diagnosis presents no difficulty; this is far from true when the pus lies above the liver deeply buried beneath the diaphragm. Nevertheless a careful analysis of the clinical signs should lead to a correct diagnosis. The liver is displaced downwards and the diaphragm upwards, therefore producing a considerable increase in the dullness on that side. A small circular area of gas resonance may be found in this dullness. Above the diaphragm is a small sympathetic pleural effusion and above this a zone of compressed lung above which again will be a typical strip of increased vocal resonance and egophony. In addition, there may be an appreciable bulging of the lower costal area on the affected side and both chest and abdomen move poorly with respiration. A leucocytosis of over 20 000 will point to a collection of pus.

**Diagnosis** should rest between pus above or below the diaphragm. This disease is so much less frequently seen in this era of improved diagnosis that its possible presence may be overlooked but the very obscurity of the clinical picture should suffice to raise the suspicion of subphrenic pus. Percussion and auscultation of the successive zones enumerated above will not always clinch the diagnosis but X-ray screening will invariably do so. The elevation of the dome of the diaphragm which is motionless, the absence of any considerable quantity of fluid in the pleura and the upward but not lateral displacement of the heart all point to a subdiaphragmatic lesion.

**Prognosis** is always grave as this relatively uncommon disease points to a breakdown either of the patient's resistance or of surgical technique.

*Treatment*—(1) **Prophylactic.** Early diagnosis and prompt treatment of abdominal disease has already led to a virtual disappearance of this condition. (2) **Active.** The approach for drainage depends on the situation of the pus. The anterior subhepatic collections form visible swellings below the costal margin and thus drainage is a very simple matter. The incision is made through the oblique muscles just outside the rectus sheath an inch below and parallel to the costal margin.

The subdiaphragmatic abscesses must be drained from behind without traversing the pleural cavity. The 11th or 12th rib is resected through an incision outwards from the edge of the erector spinae. The diaphragm is incised low down below the limit of the pleura. The finger enters the perinephric fat and works its way upwards following the abdominal surface of the diaphragm. The abscess is thus opened without traversing either the pleura or the unaffected peritoneum.

The transpleural route should be employed only when other routes are impossible as its mortality rate is unduly high.

**Pelvic Abscess.**—These are far more common in women than in men owing to the liability of the female genital organs to infection. Thus in women the causes are salpingo-oophoritis puerperal and abortifol sepsis (including the penetrating wounds of the vaginal fornix in criminal cases) torsions and strangulations of ovarian cysts or pedunculated fibroids and finally secondary infection of the hæmatoma following an ectopic gestation. Common to both sexes appendicitis and diverticulitis are frequent causes, while infected peritoneal exudates from any area may flow downwards and give rise to an abscess in the pouch of Douglas.

*Clinically* therefore these conditions may be post-operative or spontaneous there being little difference between them except for the operation. There will be a history of the causative disease followed by operation or a period of apparent resolution. Then there is a falling off in the improvement and the patient begins to complain of low abdominal pain, vomiting frequency and possibly difficulty of micturition and pain or difficulty when the bowel acts or an aperient is given. Examination reveals tenderness above the pubes and one or both Poupert's ligaments whilst vaginal or rectal examination encounters the bulging tumour which is tender.

*Treatment*—There is no necessity for early operative interference provided the pulse rate and the general condition remain satisfactory for these abscesses frequently burst into the rectum. A careful watch is kept. hot rectal and vaginal douches and short wave diathermy are given. As soon as the rectal wall is getting thin an opening should be made into it through a speculum and a small drainage tube introduced. Similarly but more rarely these abscesses point towards the posterior vaginal fornix and may be drained by a posterior colpotomy.

**Iliac Abscesses** in the right and left iliac fossæ result from appendicitis in the former case and diverticulitis in the latter. Nothing special need be said about them except that their prevention requires early diagnosis and treatment and should they form, simple incision and drainage with or without removal of the cause will be called for the details of which will be found under the heading of the respective diseases.

## CHRONIC PERITONITIS

Simple Chronic Peritonitis is rare apart from tuberculosis but certain forms are described which are apparently not due to the Koch's bacillus.

An aseptic chronic variety is reported though it is exceedingly rare. It is believed to occur in connection with the retention of a sterile foreign body within the peritoneum especially after operations. Eventually after a period of ill health the patient succeeds in extruding the foreign body either via the rectum or the abdominal wall.

Chronic generalised peritonitis is a very rare condition. A thick gelatinous membrane is formed over the small intestine which leads to dense adhesions. Symptoms of mild chronic intestinal obstruction occur with a state of chronic invalidism. No treatment is indicated unless obstruction supervenes, when the task confronting the surgeon may well prove insuperable.

Chronic localised peritonitis is also rare apart from tuberculosis. Plastic adhesions may form around any variety of intestinal disease but this does not constitute a primary chronic peritonitis. It is quite evident from the published descriptions that the majority of these cases are in fact examples of the chronic type of regional ileitis (Crohn's disease) which have not been recognised as such by the authors.

## TUBERCULOUS PERITONITIS

Tuberculous peritonitis may occur in either sex at any age but the first fifteen years of life provide the majority of cases while after puberty most of the patients are young females. The infection may reach the peritoneum in several ways: (a) via the intestinal canal, the bacilli having been ingested with infected milk; (b) by direct spread from any focus in the neighbourhood, such as genito-urinary infections, spinal caries, psoas abscess etc.; (c) by extension to the pelvic peritoneum from the Fallopian tubes in young women; or (d) it may be a blood or lymph borne infection from the lungs, cervical or mediastinal glands or from any other tuberculous lesion in the body.

Acute Miliary Tuberculous Peritonitis is hardly of surgical interest, and is dealt with in textbooks of medicine. It is always part of a terminal infection and no treatment is of any avail.

Chronic Tuberculous Peritonitis is unhappily a very common manifestation of the disease especially among children and young girls. It may take several forms namely: (1) ascitic (2) encysted or loculated (3) adhesive and (4) purulent.

**The Ascitic Type.**—The peritoneum is thickened and studded with tubercles and adhesions are present between coils of intestine while the great omentum is thickened and rolled up so that it forms a transverse band across the abdomen just above the umbilicus. There is a profuse clear straw-coloured effusion, which contains tubercle bacilli. There may be active lesions of tuberculosis in other parts of the body.

**Symptoms.**—The child is ill, thin and fretful but although there may be some abdominal discomfort the symptoms are usually slight. The effusion is slow in onset and the picture is one of a progressive loss of health and vitality.





The **Purulent Type** is very rare and is secondary to tuberculous salpingitis in young adolescent females. True tuberculous pus is found in the pelvis and the condition is an acute one. The girl complains of low abdominal pain rapidly wastes and becomes seriously ill. Treatment in these lesions is always surgical, with the removal of the diseased tube and ovary.

**General Prognosis** varies with the type the ascitic and encysted forms holding out high hopes of recovery under the full régime of sanatorium treatment. In the adhesive type the outlook is grave and the mortality high.

**General Diagnosis** should never be really difficult. The encysted forms are frequently regarded as ovarian cysts but in the generalised types the age and appearance of the patient and the clinical signs are such as should raise the suspicion of tuberculous peritonitis before any other disease.

**GUMMATOUS PERITONITIS** is a rare manifestation of tertiary syphilis and still more rarely it may be seen as a congenital lesion. The peritoneum is thickened and there is ascites. The treatment follows general antisyphilitic lines.

R. M. HANDFIELD-JONES

### ABDOMINAL INCISIONS

Certain general principles should be borne in mind in opening the peritoneum through the anterior abdominal wall. The incision should be large enough to give full exposure of the field concerned and so planned as to be capable of extension if required. The access provided should be as direct as possible. Permanent injury to the abdominal wall comes chiefly from damage to its nerve supply. In general incision through aponeurosis or fibrous layers with retraction or splitting of muscles does less harm than cutting across muscle fibres but if this latter is necessary to give good exposure little harm results providing subsequent suture is accurate.

Skin edges should always be protected by sterile towels before the peritoneum is opened. Opening is done by lifting the peritoneum in dissecting or artery forceps, inserting two fingers and cutting up and down with knife or scissors. The abdominal wall should be carefully closed by layers—the peritoneum by a continuous catgut or silk stitch on a round bodied needle and the musculo-aponeurotic layers by a continuous silk worm gut according to the operation being performed. In any fat or weak abdominal wall it is wise to reinforce the skin sutures with tension sutures passing from the cutaneous surface a little distance from the incision on one side through the musculo-aponeurotic layer of that side and out through similar layers to a corresponding position on the opposite side.

Abdominal incisions fall into three main groups —

#### 1. VERTICAL INCISIONS

1. **Paramedian.**—Parallel to and about an inch lateral to the midline through the anterior sheath of the rectus which muscle is retracted laterally to expose the posterior rectus sheath. This latter is opened together with the peritoneum.
2. **Midline.**—Such incisions have the advantages of giving a rapid approach and of being relatively bloodless—but this latter factor produces

a tendency to bad healing. This drawback is particularly noticeable above the umbilicus where the recti tend naturally to diverge. Below the umbilicus it is the favourite gynecological incision.

**3 Pararectal.**—Incisions parallel to the outer border of the rectus have the disadvantage of jeopardising the nerves entering the sheath. The classical example is the *Battle* incision used chiefly for access to the appendix especially when some pelvic exploration is also likely. It is made 1 in. internal to the *linea semilunaris* and is 3 to 4 in. long with its centre on the line joining anterior superior spine to umbilicus. The anterior rectus sheath is incised, the muscle retracted inwards and the posterior sheath and peritoneum opened between the 11th and 12th dorsal nerves.

**4 Muscle Split.**—Incision over the middle of the rectus sheath the anterior layer of which is incised the muscle split in the direction of its fibres and the posterior layer of the sheath exposed and opened with the peritoneum in the same line.

## B OBLIQUE INCISIONS

**1 Kocher's Subcostal Incision** for exposure of the gall bladder and bile ducts, extends from the tip of the xiphisternum parallel to and 1 in. below the costal margin to a point laterally in the anterior axillary line. The rectus (sheath and muscle) is cut across between the 7th and 8th intercostal nerves, the latter being in some danger if the incision is prolonged too far laterally. Although said to be conducive to subsequent incisional hernia this in practice is not found to be the case. On the left side it may also be employed for access to the spleen and splenic flexure of the colon.

**2 Oblique Kidney Incision.**—Extending from the point posteriorly where the 12th rib and the lateral border of the erector spinae meet following forward an inch above the *linea costae* to a point anteriorly opposite the anterior superior spine. For further details see *Kidney Operations* (p. 707).

**3 McBurney or Gridiron Incision.**—A common means of access to the appendix. *McBurney's Point* is at the junction of the outer third and inner two-thirds of a line joining anterior superior spine to umbilicus and *McBurney's incision* is at right-angles to this line at this point the incision being 3 in. long two-thirds of it above the line and one third below. The aponeurosis of the external oblique is incised in the same direction and to a slightly greater extent than the skin the internal oblique and transversalis muscles are then split at right-angles to the skin incision (i.e. in the direction of their fibres) and held apart by retractors while the underlying peritoneum is opened. Suture of the muscular layers is unnecessary the external oblique aponeurosis being united by a continuous suture.

**4 Battle's Incision.**—This is placed just medial to the *linea semilunaris* crossing at right-angles the line joining the umbilicus and anterior superior spine. The rectus is retracted inwards and the peritoneum opened.

## C TRANSVERSE INCISIONS

Where necessary the rectus can be cut across horizontally without any loss of ultimate function or risk of herniation provided accurate suturing of its sheath is carried out during closure of the abdomen. The result is simply an added (surgical) *linea transversa*. Similarly the obliques can be cut across as in the kidney exposure in gaining access to the spleen or colon flexures or in forming a colostomy opening. Again subsequent accurate suturing is essential.

## CHAPTER XXVII

### HERNIA

#### SURGICAL ANATOMY

**D**EFINITION — According to one authority the word *hernia* is derived from the Greek *Ernos* meaning a bud or sprout a perfect description of the appearance of a hernial sac. The Oxford Dictionary however gives a Latin derivation and translates it as a rupture. The definition given is A tumour formed by the displacement and resulting protrusion of part of an organ through an aperture natural or accidental in the walls of its containing cavity.

This definition is very exact but it implies a knowledge that the cavity possesses first a lining membrane and second a wall so designed that it will resist the varying changes of pressure with it. It is such disturbances of pressure within the peritoneal cavity which force a portion of its contents into either a preformed sac (natural or congenital) or an acquired one (accidental).

The clinical picture diagnosis and treatment of all forms of peritoneal hernia are so consistently interwoven with a knowledge of the anatomy and mechanics of the abdominal musculature that a brief account of these must be given —

#### THE WALLS OF THE ABDOMINAL CAVITY

These are bony and muscular. The osseous components consist of two portions first a central strut formed by the last dorsal lumbar and sacral vertebrae together with the 12th rib and pelvic girdle which give origin to the majority of the abdominal muscles and secondly the 6th to 11th ribs which form a movable lattice framework giving insertion to most of these muscles. This central strut and the pelvic girdle therefore form a rigid basis upon which the movable thorax with its inserted muscles can exert their pull.

The peritoneal cavity can be regarded as having five normal boundaries (Fig 244) viz superior inferior posterior lateral and anterior.

The Superior Wall is formed by the diaphragm the two crura of which take part in forming the posterior abdominal wall.

The Inferior Wall consists of the pelvic floor which is hammock shaped, being composed not only of the levatores ani but of fibromuscular tissues of great strength. This floor is liable to be weakened by abnormalities in or damage to those structures which penetrate it viz. the rectum in both sexes and the vagina in the female.

The Posterior Wall stretching from the 12th rib above to the 2nd sacral vertebra below gains great strength from the central osseous strut which is covered in the upper part by the crura of the diaphragm. On either side lie the psoas-muscles beyond which the posterior wall



the anterior layer is thin except at its upper border where it becomes thickened to form the arcuate ligament. The firm intermediate sheet reinforced by the posterior lamella gives rise to the transversalis muscle thereby enabling it to interdigitate with the diaphragm. The internal oblique using this sheet as a basis interdigitates with the intercostal

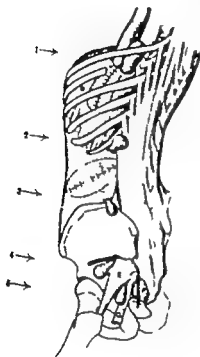

FIG 285

Hernia of the lateral boundary of the peritoneal cavity (numbered from above downwards).

- 1 central; 2, subcostal; 3, supra-cristal; 4, above the pyri-formis; and 5, below the pyri-formis.  
A, oesophagus; B, diaphragm;  
C, transversalis; D, sacro-spiralis; E, pyriformis; F, cox-cygnus; G, sciatic nerve; H, gluteal artery

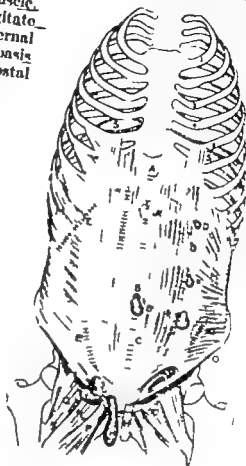

FIG 286

The ventral abdominal wall and its associated herniae

- A epigastric hernia; B umbilical hernia through the linea alba; C sub-umbilical incisional hernia; D hernia through the linea semilunaris; E hernia through the rectus muscle of which falls upon the rectus muscle; F hernia through a colostomy opening; G hernia through a colostomy opening; H, indirect inguinal hernia; I, direct inguinal hernia; J, femoral hernia; K, obturator hernia; L, external oblique; M, internal oblique; N, inguinal ligament; O, adductor longus; P, pectineus; Q, the line of the diaphragm.

Note how the diaphragmatic line is reached by the external oblique and rectus muscles.

The external oblique has a free posterior margin but its inferior border forms the inguinal (Poupart's) ligament. This passes from the anterior superior iliac spine to the pubic spine, and is then continued backwards and outwards to form the lacunar (Gimbernat's) ligament.

The ileopectineal line to The transversalis and

internal oblique muscles arise not only from the iliac crest but also from the outer half of the inguinal ligament. Then by means of the conjoint tendon they gain a weak attachment to the inner half of this ligament and a firm insertion into the symphysis pubis and the iliopectineal line medial to and blending with Cooper's ligament. It is obvious that in contraction the main pull of these muscles is upon the linea alba, linea semilunaris, inner half of the inguinal ligament and the lumbar vertebra. This pull is on a curved plane transversely and falls first upon the linea semilunaris and thence to the linea alba. At and above the umbilicus tendinous intersections of the rectus help to bind these two lines together and thereby resist the transverse pull. Below the umbilicus the pyramidalis muscle aids the recti to prevent their divergence.

*The Value of the Interdigitations*—The construction of the abdominal wall ensures that movements of the abdomen are intimately connected with those of the thorax. It is impossible to raise pressure in one cavity without altering it in the other. The diaphragm gives a degree of independence to the two cavities in quiet but not in forcible movements such as coughing and straining in which the whole thorax and abdomen are acting against the resistance of the pelvic girdle and floor.

The diaphragm and transversalis muscles can be considered as an entity which effects a squeezing action upon the abdominal contents. During their action there will be a tendency for the lower thorax to cave in but the lower six ribs resist this collapse and this is further opposed by the internal oblique interdigitating with the intercostals and so acting as a tensor between thorax and pelvis. This bracing action is reinforced by the interdigitation of the external oblique and serratus magnus and of the rectus abdominis with the pectoralis major. In this way the thorax is firmly held and the maximum squeezing force brought to bear on the abdominal contents.

In the erect and sitting postures this force is expended upon the iliac fossa and pelvic cavity. As this latter is filled with various organs including the ileum a cushioning effect occurs with the result that the main brunt of this squeezing force is thrown against the para-oesophageal gutters and in consequence against the inner half of both inguinal ligaments at a site where both inguinal and femoral canals are placed. When the knees are drawn well up on to the abdomen this region is protected and forcible straining will then fall upon the pouch of Douglas in the male and the posterior vaginal fornix in the female. Provided the pelvic floor is intact this pressure causes venous congestion and eversion of the anal canal in both sexes.

### ANATOMY OF THE HERNIAL SAC

With the exception of a sudden giving way of a recent surgical wound, all herniæ are preceded by a diverticulum of peritoneum called the sac. In insidious yieldings of surgical scars a false sac may be formed from the peritoneal edges at the margin of the rupture.

*The Aperture* is defined as the margin of the opening through which the sac has passed. At this point therefore the latter becomes con-

tinuous with the general peritoneal cavity and in consequence this part of the sac is known as its *neck*. The narrower the aperture and the more rigid its margins the more dangerous is the hernia as strangulation of the contents is likely to occur.

Congenital apertures occur at the umbilicus inguinal canals and diaphragm, and it is probable that persistence of the sac has prevented adequate closure of the aperture. Acquired apertures result from violence or necessitous surgery in war wounds an example is provided by injuries to the diaphragm while in civil surgery non union of tissues in surgical incisions especially at the site of drainage tubes is a common cause of acquired hernia.

*Contents of the Sac*—With the sole exception of the pancreas no abdominal organ is exempt from the possibility of entering a hernial sac. The commonest structure to migrate is the omentum and next a portion of ileum. According to the variety of hernia—the cæcum transverse colon, pelvic colon and bladder follow in order of frequency. As the sac increases in size so do the volume and character of its contents and it is not uncommon to see omentum and both small and large intestine presenting in the same sac.

#### CAUSATION OF HERNIA

The exact causation remains a matter of dispute some authorities maintaining that all hernia are congenital a bud of peritoneum not being withdrawn or obliterated but remaining *in situ*, providing a potential space for further changes (Fig. 287). It cannot be disputed, however that some hernia are acquired even at those sites which are considered to be most frequent for congenital sacs.

The existence of a sac does not necessarily imply the presence of contents. The rupture first comes down as a result of sudden or persistent increase in intracoeleomic pressure the commonest of which is straining against resistance during normal or abnormal work or during the performance of a normal function in face of difficulty particularly defecation and micturition.

*Congenital Hernia*.—In addition to those occurring in the inguinal and umbilical regions some authorities consider all femoral hernia to be congenital. Many undoubtedly are but others appear to be acquired. Developmental defects in the diaphragm provide other sites for congenital lesions which are less infrequent than is generally supposed.

Exaggeration of natural folds in the peritoneum of the posterior abdominal wall, particularly in relation to the superior mesenteric artery and vein, is a well recognised cause of intraperitoneal hernia.

*Acquired Hernia* is of three types—spontaneous, traumatic and infective.

*Spontaneous hernia* is due to traction pulsion or a combination of the two. The majority are obviously due to pulsion. Traction hernia are commonly due to extraperitoneal lipomata. Fat has the remarkable property of oozing through small apertures and pulling neighbouring structures with it and small lipomata often initiate the process of sac formation. Similarly the great omentum creeps through the neck of a small sac, widening and enlarging it.



Traumatic hernia is seen in surgical incisions and is due either to the whole of the incision giving way or to one or more portions of it failing to unite

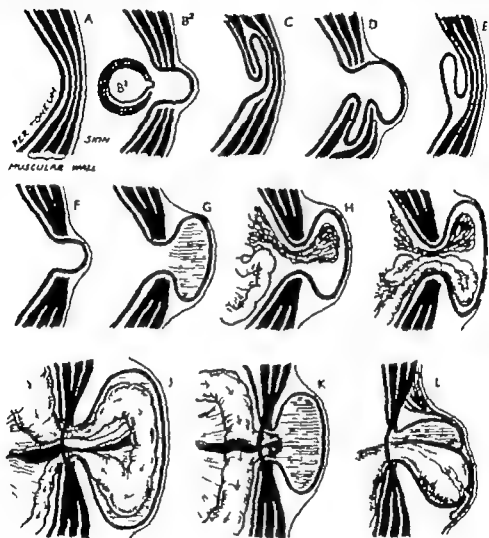

FIG. 287

The processes involved in hernial sac formation.

The diagrams illustrate the varieties of hernial sac, the changes which occur in their contents, and the manner in which sepsis may produce incisional hernia.

A, normal relation of peritoneum to the layers of the abdominal wall. B, the sac is a bud of the lining membrane. B² common type of hernia and its aperture. C interstitial hernia. D hernia with a diverticulum which is interstitial. E, intra-peritoneal hernia. F the sac may be empty. G fluid—hydrocele of a hernial sac. Is peritonitis possible? H omentum only—epiplocele or omentocoele. I, omentum and intestine. Omentocoele and enterocoele. Note that the omentum lies in front and superficial to the intestine. J a loop of intestine is strangulated. Note the changes in the intestine and the vessels, and the fluid present in the sac. K portion of the lumen is involved. Richter's hernia. L, hernia en glissée. Note the sac is above and in front.

Inflammation is a rare cause of hernia except in its association with surgical incisions. An abscess of the abdominal wall occasionally so

destroys the tissues that an aperture is formed through which herniation may occur—

**Medico-legal Aspect**—An employee can obtain compensation when it is proved that his work was the cause of his hernia. It is sometimes difficult to prove or disprove that an occupation was the cause or even a provocative agent of the hernia. In investigating such cases a most detailed history of the occurrence must be taken. In practice the workman is almost always given the benefit of any doubt—

### COMPLICATIONS OF HERNIA—

The complications to which any hernia is subject are—

- 1 Irreducibility
- 2 Hydrocele of sac
- 3 Torsion of omentum
- 5 Incarceration
- 4 Strangulation
- 6 Infection.

**Irreducibility** is due to many causes. A plug of omentum may become impacted in a narrow neck and consequently oedematous. It is then too large and rigid to retrace its steps. Adhesions may form either between the sac and its contents or between the contents themselves. A truss by ill placed pressure may cause constriction of the neck of the sac. Other causes are excessive deposition of fat in the omentum, focal impaction and strangulation—

**Hydrocele of the Sac.**—If the neck is unduly narrow and omentum plugs it but does not penetrate far into the sac a fluid exudate from the oedematous omentum may cause a hydrocele of the sac (Fig 287 a). **Torsion of the Omentum** may also occur the signs and symptoms of which are indistinguishable from strangulation.

**Strangulation** occurs when the contents passing through the neck are of such volume that the vessels supplying them are compressed. This may happen upon the first occasion in which abdominal contents are propelled into the sac. In older patients it is usually due to additional contents being thrust into the sac by unusual violence of effort such as lifting heavy weights, coughing, sneezing and straining at stool.

The *pathology* of strangulation is fully discussed in Chap XXX on page 670 in connection with acute intestinal obstruction. Similarly the signs, symptoms, diagnosis and treatment of strangulated hernia are described in the same section of this book.

**Incarceration** is more commonly seen in a left inguinal hernia occupied by a portion of the sigmoid colon. There is no interruption with the blood supply but fecal material becomes stagnant within it and fluid is absorbed. As more feces enter their bulk is so great that not only does the rupture become irreducible but chronic intestinal obstruction from fecal impaction is likely to follow.

**Infection of the Sac** is an unusual phenomenon. It is seen when the appendix lying within the sac becomes acutely inflamed. Other causes are Richter's hernia and Meckel's diverticulitis within a sac (the so-called Littre's hernia).

### EXAMINATION OF THE PATIENT

The examination falls into two parts, local and general, the former to determine the type of hernia present, the latter to assess the general constitutional condition of the patient and to collect data upon which

an opinion as to treatment may be based. First however a careful history will have been taken.

*Symptoms*—A patient with an external hernia without complications will complain of pain and swelling. Pain is most marked upon the first occurrence of the hernia and becomes progressively less as time goes on as the contents descend more frequently and as the neck becomes sufficiently stretched to tolerate the passage of contents into the sac. Swelling is persistent or intermittent, if the latter it may be absent while the patient is at rest and appear only upon standing or straining.

Internal hernia is unlikely to give symptoms until complications set in.

*Local Examination*—*A Of the Hernia.*—The patient should first be lying upon a couch. Each hernial aperture is inspected and palpated, particular attention being directed to the suspected site.

If reducible the contents of the sac will disappear within the abdomen either spontaneously on lying down or by manipulation. Omentum is silent when reduced but the intestine gurgles and squeals palpably and sometimes audibly in a very characteristic way. If the patient is asked to cough or strain thereby raising the intra-abdominal pressure, the swelling reappears. It is then surrounded by the fingers of one hand and the patient again asked to cough when an expansile impulse tends to separate the examining fingers and to push them a little farther from the abdominal wall. As the force expends itself the fingers resume their original position. This is the well-known sign—the expansile impulse on coughing.

If a hernia is partially reducible it is usually the intestine which returns either completely or in part the omentum remaining within the sac.

Attention is turned to the aperture and to the muscles in the immediate neighbourhood.

*B The Abdominal Musculature.*—The patient is now asked to stand erect facing the surgeon who is seated. This part of the examination must be conducted with the patient first in relaxation and then in activity. The routine consists in observing and examining each potential hernial site, general build of the trunk, degree of physical fitness, obesity and posture. Each set of muscles is actively contracted in turn, and in this way each group of structures will be thrown into relief or in the presence of much fat their outlines should be palpable. This examination should proceed in the following order—*linea alba* rectus abdominis muscles *linea semilunaris* inguinal canals femoral regions, lateral and posterior abdominal walls. This technique throws the hernia if present into bold relief. It also gives correct information as to the contents of the scrotum and the presence or absence of varicose veins.

*General examination* is directed towards the assessment of the patient's chances of deriving benefit from an operation. Diagnosis has already been achieved what advice is the surgeon to give? Attention is directed first to the cardiovascular system with regard to the state of the heart and blood pressure to the respiratory system to exclude all conditions causing a persistent cough to the alimentary system with regard to constipation distension and hæmorrhoids to the urinary system to recognise any form of chronic urinary obstruction, such as

phimosis enlargement of the prostate or urethral stricture Lastly it is necessary to exclude any infective conditions in the vicinity of the hernia which might lead to sepsis occurring in the operation wound

### GENERAL PRINCIPLES OF TREATMENT

The possibilities in treatment may be summarised as follows —  
 Reducible hernia—(a) truss or belt and pad (b) injection (c) operation.

Irreducible hernia which is not strangulated—operation  
 Irreducible hernia which is strangulated—(a) taxis and if this fails (b) operation

As a general statement it may be said that all patients with an irreducible hernia are in danger of intestinal obstruction Secondly even if the risk is high before the onset of strangulation it is better to operate than to wait until that risk has been made desperate by the presence of intestinal obstruction Thirdly with the exception of certain cases of umbilical hernia in children, no rupture can be considered as permanently cured by the wearing of a properly fitting appliance Fourthly as a patient ages the more does his abdominal wall stretch and his intra abdominal pressure increase Fifthly pulmonary intestinal or urinary complications make the wearing of a truss less satisfactory and the occurrence of strangulation more likely

**Truss.**—A truss can be fitted only to a reducible hernia Its essentials are that it should be of reasonable price hard wearing comfortable relatively waterproof and control completely the hernial aperture so that contents cannot enter the sac A great many excellent trusses are on the market and because one type does not suit a patient it does not necessarily follow that another will be unable to do so In certain patients it is wise to combine the truss with an abdominal belt the use of which is necessary in median paramedian and lumbar herniae A bilateral truss should always be ordered if there is a weakness of the opposite side and this should be a routine in patients doing heavy work since a unilateral truss may encourage a hernia of the opposite side in heavy manual labourers

A truss having been ordered the surgeon must satisfy himself that it is a perfect fit not only at rest but in the presence of active movements Each patient must be instructed to wear the truss upon all occasions, except for sleep at night and in elderly people a light truss even then is advisable A special rubber-covered truss can be obtained for bathing

**Injection Treatment.**—The injection of sclerosing fluids has been abandoned.

**Taxis** consists in manual reduction of an obstructed or strangulated hernia Its dangers are obvious, viz rupture of the bowel at the apex or neck reduction *en masse* i.e. of the whole sac and its unreduced contents (Fig 288) and interstitial reduction It is folly therefore to attempt this procedure without proper preparation for immediate operation should the effort fail If it is successfully accomplished the patient should be kept in bed under careful observation for three days

**Surgical Treatment.**—The methods available are (1) *herniotomy* i.e. removal of the sac (2) *herniorrhaphy* i.e. removal of the sac and suture of the aperture (3) *hernioplasty* in which autogenous living suture material (*fascia lata*) is used to repair the aperture



FIG. 284

Dissection of the abdominal wall looked at from the peritoneal aspect. The rod lies in the internal ring. The sac which has been reduced *en masse* lies in the retroperitoneal tissues immediately below it

The results of operation are less satisfactory than they should be a high percentage of recurrences following imperfect surgery. It should be remembered that a hernia occurs because either a natural valve has become incompetent (cf. indirect inguinal hernia) or a tendinous structure has given way (as in direct inguinal hernia) further it is not possible for a surgeon to recreate an efficient muscular valve. The general principles therefore underlying all operations upon hernia will be the provision of as rigid a support as possible in place of the deficient valve or damaged aponeurosis. Where there is no loss of tissue and apposition without tension is possible silk suture should suffice. If apposition cannot be obtained without tension the gap must be filled in with autogenous material such as *fascia lata* strips or whole thickness

tensioned skin grafts. The alternative is unabsorbable material such as tantalum gauze nylon or one of the acrylic resins.

In babies a simple *herniotomy* is usually satisfactory the internal oblique and transversalis muscles recovering their normal sphincter action. In a small number of adult patients in whom there is no fault in their abdominal musculature similar methods may suffice but for the majority *herniorrhaphy* or *hernioplasty* will be necessary to obtain sound repairs. No matter what age the patient adequate preparation to avoid post-operative complications and to facilitate sound healing will amply repay both patient and surgeon.

### INGUINAL HERNIA

**Surgical Anatomy**—The formation of the inguinal canal is intimately associated with the descent of the testicle. This process is described on page 842. As the testicle passes through the layers of the abdominal wall a valvular or *semisphincteric* arrangement is produced by the characteristic arching of the conjoint tendon (Fig. 280)

The relations of the inguinal canal are —

*Anterior Wall* aponeurosis of external oblique origin of internal oblique in the outer half of the canal

*Posterior Wall* transversalis fascia insertion of conjoint tendon in inner half of canal

*Floor* in the gutter formed by the inguinal and lacunar ligaments

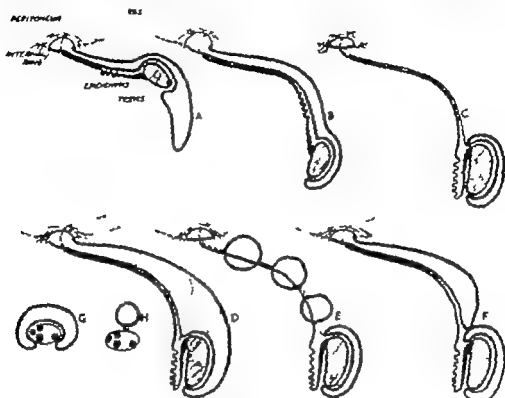

FIG. 250

The relation of the peritoneum to the descent of the testis. The potential sites of hernia and hydrocele formation.

A, the preceding peritoneum during testicular descent. B, patent processus vaginalis. C, complete or normal closure with the epididymis applied to the testis. D, potential sites of hernial sac formation. E, potential sites of hydrocele formation. F, common type of infantile hernia. G, a cross-section of the cord is a congenital sac. Note the sac nearly surrounds the cord. In the female the round ligament constantly shows this same relationship. H, the relation of the acquired sac to the cord.

### INDIRECT INGUINAL HERNIA

The sac lies within the normal coverings of the spermatic cord and invariably lies in front of it (Fig 200). In the female the round ligament takes the place of the cord. A congenital sac may be either complete in which both processus and tunica vaginalis remain patent in their whole length or incomplete when the processus is patent but the tunica has been properly shut off. The neck is situated at the internal abdominal ring and has the deep or inferior epigastric artery as a constant posterior relation. Small sacs do not always emerge from the external abdominal ring and this type of hernia is sometimes known as a bubonocoele.

Many authorities maintain that all indirect inguinal hernia are



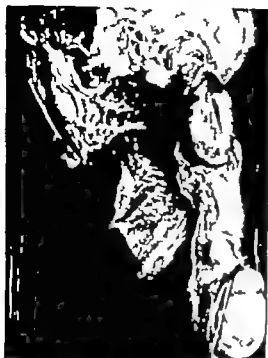

FIG 200

Part of the abdominal wall showing the inguinal canal, the femoral vessels and the spermatic cord. The sac of an inguinal hernia is seen projecting from the external ring lying in front of the spermatic cord.

Such a hernia will disappear in recumbency and reappear upon standing coughing and straining. Large hernia come through the external ring and descend into the scrotum (Fig 201). In this stage they are occasionally confused with a hydrocele but this mistake should never be made. The upper part of the swelling should be surrounded by the fingers of the hand at the entrance to the scrotum. If the thumb in front meets the fingers behind with only skin and spermatic cord interposed the condition cannot be a hernia descending from the abdomen.

Uncomplicated inguinal hernia give few if any symptoms. In the earliest stages patients may complain of pain but later merely discomfort and a certain degree of mental apprehension as to future possibilities. A strangulated hernia suddenly becomes the seat of acute pain and tenderness and the general symptoms and signs of acute intestinal obstruction supervene.

congenital in origin abdominal contents entering a preformed sac no matter at what age the rupture first appears. This is probably true of the great majority and may possibly be so of them all. Others hold that a sudden protrusion of a sac can occur as a result of an abrupt rise of abdominal pressure combined with poor muscular protection. This type of hernia is common in both sexes more so in the male is frequently bilateral, but when unilateral is slightly more common on the right side. It is seen at any age but the majority first appear in childhood and young adult life.

*Clinical Signs*—The signs and symptoms are those of hernia in general. When small, it will be confined to the inguinal canal and not protrude beyond the external ring.



FIG 201

Large indirect inguinal hernia filling right side of scrotum and causing retraction of penis.

## DIRECT INGUINAL HERNIA

This is a rupture through the posterior wall of the inguinal canal being preceded by a rent in the transversalis fascia. The sac emerges between the inguinal ligament below and the arching fibres of the conjoint tendon which it displaces upwards. As seen from the peritoneal aspect the sac protrudes from the lower part of Hesselbach's triangle. It appears above the spermatic cord and displaces it downwards.

In this hernia the neck is usually wider than the fundus and is therefore rather a bulging of the peritoneum than a true hernia. It carries with it extraperitoneal structures of which the bladder is likely to be a medial relation only when it is large can the sac be really described as having abdominal contents. In rare cases a sac with a very narrow neck is seen.

*Clinical Signs*.—This hernia usually occurs abruptly and with considerable pain. It is truly acquired and occurs most commonly in middle-aged stout plethoric working men after some sudden muscular strain. Rarely it is seen in young people who have a long back and correspondingly long abdominal wall, good but thin muscles and a congenital widening of the space between the lower margin of the conjoint tendon and the inguinal ligament. It is not uncommonly bilateral. It will be recognised as a diffuse rounded bulge over the inner half of one inguinal ligament. When large it will project forward and although unusual a direct sac can descend into the scrotum lying in front of the testicle and cord.

It may be confused with an indirect inguinal hernia in old long standing cases of which the internal and external rings have become superimposed by the drag of a large rupture. In such cases the relationship of the deep epigastric artery gives the diagnostic clue in direct hernia this vessel is lateral to the neck whereas in indirect ruptures it lies medially.

Not infrequently an indirect and a direct hernia are present in the same patient—the so-called saddle bag hernia.

## INTERSTITIAL INGUINAL HERNIA

In this rare form of hernia the sac lies between the various layers of the abdominal wall. Three varieties are described—

- 1 Extraperitoneal hernia in which the sac lies between the skin and external oblique aponeurosis
- 2 Interparietal in which the hernia passes upwards and outwards between the external and internal oblique muscles and
- 3 Intraperitoneal or properitoneal between the peritoneum and transversalis fascia

The last variety is misleading and dangerous since there is no external swelling to betray its presence and strangulation within it is likely to pass unrecognised. In the other two varieties an external swelling is visible and palpable. In all three imperfect descent of the testis is usually coexistent.





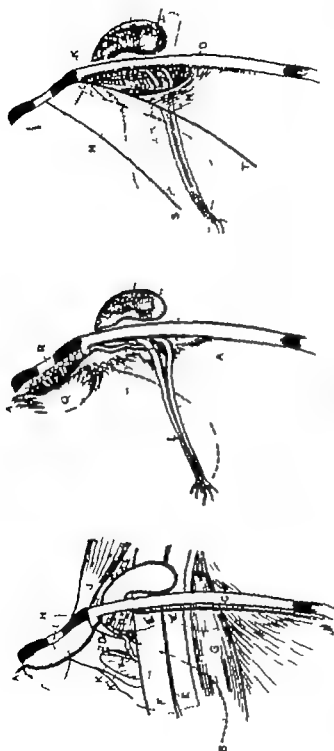

FIG. 202

The anatomy of a femoral hernia.

The view taken in a diagrammatic explanation of the viewpoint of a surgeon approaching a femoral hernial sac on the right side, the surgeon standing opposite the anterior superior spine and looking down upon the structures he is exposing in an operation through the supra-inguinal route.

A, peritoneum.  
B, iliopectineal line.  
C, inguinal ligament.  
D, lacunar ligament.  
E, femoral artery.  
F, femoral vein.  
G, psoas and iliacus.

H, pubic spine.  
I, symphysis.  
J, adductor longus.  
K, obturator artery.  
K', abnormal obturator artery.  
L, epigastric vein and artery.  
M, trans. and conjoint tendon.

V, internal oblique.  
O, trans. fascia.  
P, pectineus.  
Q, bladder.  
R, peritoneal fat.  
S, line of linea alba.  
T, linea semilunaris.

# HERNIA EN GLISSADE

This curious type of rupture most commonly occurs in the inguinal canal but is occasionally seen in femoral hernia. The organs usually involved are the caecum and appendix on the right the sigmoid colon on the left and the bladder on either side. But these do not enter into the sac in the ordinary way but lie behind it appearing to slide down the canal with the peritoneum reflected off their anterior surfaces to form the neck and posterior wall of the sac. As a result the condition clinically appears to be an ordinary indirect inguinal hernia but in fact the sac is empty and the contents extraperitoneal. This type of hernia is rarely recognised before operation. It occurs in middle-aged people is usually irreducible but rarely strangulated. In any form of strangulation the surgeon should open not the fundus but the anterior wall of the sac close to the neck. This is of paramount importance in this type of hernia. If the fundus is incised the caecum colon or bladder may be accidentally opened.

## FEMORAL HERNIA

*Surgical Anatomy*—This hernia occurs in the gutter between the medial margin of the psoas and the pectineus muscle. It emerges by passing beneath the inner part of the inguinal ligament (Fig 292). The sac traverses the femoral canal and therefore has the following relations. On its medial aspect is the lateral border of the pubic spine and iliopectineal line to which is attached the lacunar (Gimbernat's) ligament the edge of which is directed upwards and outwards being obliquely situated rather like a semilunar valve. Lateral to the sac is the soft but large femoral vein lying within the vascular sheath. In its passage the sac lies upon the pectineus fascia and eventually meets the septum crurale (fascia propria of Cooper). In spite of statements to the contrary it does not customarily emerge through the cribriform fascia but turns laterally between the superficial layer of the deep fascia and the tendon of adductor longus thereby coming to lie superficially to the former. Any increase in size therefore tends to direct the sac upwards and outwards in the direction of the anterior superior spine (Fig 293). In the thigh the fundus is lying quite superficially and is crossed anteriorly by the superficial circumflex iliac and superficial epigastric arteries. The neck occupies the crural ring where the space available is very



FIG. 293  
A left femoral hernia.

restricted consequently the neck always remains small and the danger of strangulation by the sharp unyielding edge of the lacunar ligament is ever present. In this situation the neck is in intimate relation to that branch of deep epigastric artery which anastomoses with the obturator. This anastomotic vessel occasionally takes the place of the main trunk being known as the abnormal obturator artery. When present it is in some danger during operation for relief of strangulated hernia.

Femoral hernia is not so common as the inguinal but nevertheless

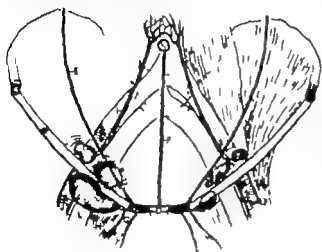

FIG. 294

The surface markings of the inguinal regions together with the areas which can be palpated in a patient.

On the right the hernial orifices are shown and on the left the directions that the hernial sacs tend to take. The dense black areas or lines are palpable.

A, anterior superior spine; B, inguinal ligament; C, pubic spine; D, symphysis; E, linea asilunaris; F, linea alba; G, adductor longus tendon; H, pectineus; J, femoral artery; K, umbilicus; L, femoral vein.

The epigastric artery (1) arises from the femoral artery which is situated at the mid point between the symphysis pubis and the anterior superior spine. The internal ring, therefore must be lateral to this and lies at the mid point of the inguinal ligament. In the angle between the deep epigastric artery and the linea asilunaris lies the direct hernia above the inguinal ligament; the femoral hernia lies in the angle between the adductor longus tendon and the inguinal ligament and is, therefore below the latter.

the sac in this way a tumour is produced even when the sac is empty. Such herniae therefore will be irreducible and there can be no impulse on coughing.

In larger herniae omentum and intestine enter the sac. Reduction will be obtained by applying pressure first in a downward backward and inward direction and then upwards and inwards.

Treatment is always operative for two reasons: first the difficulty of fitting any truss with comfort and second, the grave danger of strangulation.

is a frequent cause of disability. It affects women more often than men and is frequent bilaterally.

#### Clinical Signs

These herniae rarely reach a large size and usually remain quite small. Patients may complain of pain and are probably aware of the presence of a swelling. Owing to the narrowness of the neck and the rigidity of its walls most femoral sacs have no abdominal contents in spite of which a definite tumour can be palpated. During its passage through the femoral canal to its superficial position in the thigh the fundus pushes in front of it a quantity of extraperitoneal and superficial fat. These tissues are compressed and becoming partly fibrosed adhere to the apex of

## DIFFERENTIAL DIAGNOSIS OF INGUINAL AND FEMORAL HERNIÆ

The commonest clinical fault is a failure to distinguish between these two herniæ. This mistake should not be made if the patients are examined properly. The method may be summarised thus —

First define the anterior superior iliac spine and the pubic spine then palpate in its whole length the inguinal ligament remembering that it is convex downwards. Keeping the fingers of one hand in firm contact with it define its exact relationship to the NECK of the sac. Disregard the fundus and concentrate all your attention upon the neck and the inguinal ligament (Fig. 294).

In inguinal hernia the neck will be above the ligament and in femoral hernia it will be below.

## RICHTER'S HERNIA

This special type of rupture is described here as the great majority are seen in femoral herniæ. This dangerous condition consists in the impaction of a part of the antemesenteric zone of a coil of small intestine within the narrow neck of a hernial sac (Fig. 295).

The effect upon the trapped area of intestinal wall is identical with the condition obtaining in a strangulated coil except that only a small part of the gut wall will become gangrenous. It will be understood that no symptoms will occur until impaction has taken place and that every Richter's hernia therefore is strangulated.

*Clinical Signs*—As the lumen of the bowel is not wholly involved a full picture of acute intestinal obstruction is not always seen. Vomiting is sometimes profuse and diarrhoea is not uncommon pain however is persistent and accompanied by attacks of severe intestinal colic. The small size of the sac and its occurrence in fat patients may make the diagnosis difficult.

*Treatment* is immediate operation.

## INCISIONAL HERNIA

The causes of incisional hernia are (a) misplaced incision (b) insecure suturing (c) destruction of nerve supply to abdominal muscles (d) hæmatoma formation, (e) sepsis and (f) ill-chosen size and location of and prolonged retention of drainage tubes (Fig. 296). Increase in intra-abdominal pressure due to cough intestinal distension or a combination of these must throw a great strain upon any incision. A drainage tube necessarily tends to increase the risk of herniation further the less valvular in form the incision is the more likely is hernia formation.



FIG. 295

A Richter's hernia of the small intestine in a femoral hernia. The line of constriction is well shown and it will be seen that it does not embrace the whole of the gut-wall.

In fat patients accurate apposition of fascia to fascia without interposition of fatty nodules is difficult and in consequence union is probable. The abdominal wall is roughly convex and the strain of a bursting force will be borne by those structures at the of the convexity that is upon the muscle layer subjacent to the fascia. Should the fascia give way it is usual for the muscles to laterally and for the peritoneum to protrude or rupture thus permitting an escape of abdominal contents. Suprafascial hematomata there are unlikely to cause hernia formation unless infected and then if infection spreads beneath the fascia. Subfascial hematomata the other hand predispose to cutting out of sutures and separating the fascial edges with consequent herniation immediately an increase of intra abdominal pressure occurs.

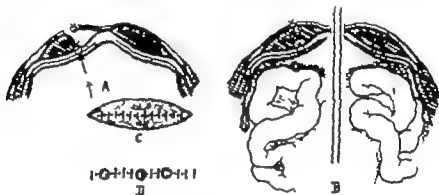

FIG 200

## Incisional hernia

A, with abdominal distension the sutures of the anterior layer of the rectus sheath may give way. B, with pus in any quantity the exit is smaller than the pool, as a consequence of which an hour-glass collection is formed; the upper half consisting of pus held up beneath the anterior abdominal wall. Digestion of the sutures may occur. C, incisional hernia extending through the whole wound. D multiple or single openings in the incision due to localised weakening.

In the presence of sepsis the proteolytic action of the pus digests tissues in the neighbourhood of the wound converting these into granulation tissue and as a result the wound is liable to stretch or burst during convalescence.

When a drainage tube is inserted into a localised peritoneal abscess it passes from a dependent pool of pus to the surface via a narrow neck in the abdominal parietes. This collection of pus is soon roofed in by an adhesive mass of omentum and small intestine above which a small loculus is apt to form (Fig 200 B). This second submural pocket may spread along the under surface of the incision and digest a wide area of surrounding tissues as well as those structures in the immediate vicinity of the tube itself. Should this tube be too large or remain *situ* too long the adjacent tissues are converted into a fibrous tract; directly the tube is removed omentum will plug the orifice and as its custom creep through the opening thus forming the beginning of an incisional hernia.

Destruction of nerves of the abdominal wall leads to paralysis and wasting of the segments affected. This is particularly prone to occur in an approach to the gall bladder in which the 8th 9th and even the 10th intercostal nerves may be injured by an incorrectly placed or too extensive Kocher's type of incision. This would lead to a transectal hernia from destruction of the nerve supply to the right rectus muscle above the umbilicus. A similar paresis may occur below the umbilicus from incisions made in the line of the linea semilunaris where an inexperienced surgeon may divide nerves passing to the rectus muscle.

An incisional hernia may occur throughout the whole length of an incision or through one or more small orifices in an otherwise intact scar (Fig 208 C and D). It may be immediate or remote when the former it is termed a ruptured abdominal wound. When remote it occurs as a gradual yielding weeks months or years later. In the early stages a hernia through the whole length of the incision beneath an intact skin mimics a divarication while through a single small opening it behaves as a spontaneous hernia of the acquired type such as a para umbilical hernia. The subsequent size of the hernia presupposes the size of the orifice i.e. the neck. Repair therefore is usually less difficult than the size of the hernia presupposes. Treatment depends to some extent upon the site but generally speaking the technique is based upon Mayo's operation for para umbilical hernia.

## UMBILICAL HERNIA

Congenital Umbilical Hernia or exomphalos is a developmental defect in the formation of the anterior abdominal wall occurring in newborn babies (Chap. XVI).

Infantile Umbilical Hernia is one of the commonest conditions seen in the surgical out-patients of a children's hospital. It occurs during the first months of life and is due to a gradual yielding of the umbilical cicatrix. The hernia is covered by normal skin and is quite soft except when the child cries or strains when it becomes larger and more tense. It is easily reducible and should be retained in place by a soft pneumatic rubber pad and belt operation may be required later.

Para umbilical Hernia is sometimes incorrectly described as an acquired umbilical hernia. Its orifice however is immediately above the true umbilical ring but as it increases in size it projects downwards and forwards and so involves the skin of the umbilical cicatrix. It occurs frequently in fat middle-aged women in whom it may grow to great size. It will contain omentum in the early stages in due course coils of small intestine and at a later stage transverse colon.

## OTHER HERNIAE OF THE ABDOMINAL WALL

Epigastric Hernia is the term applied to herniation through the linea alba above the umbilicus. It may be false or true. A false epigastric hernia is a protrusion of a nodule of extraperitoneal fat through a small aperture in the linea alba without any abnormality

of the underlying peritoneum. It is by no means uncommon particularly in men. It becomes tense on exertion is painful and tender and when the patient lies down becomes softer and is found to have a pedicle to which the mushroom head is attached. At the base of this pedicle on careful palpation an annular opening in the linea alba can be felt.

As this false hernia increases in size a diverticulum of peritoneum may be dragged after it a true epigastric hernia has then appeared. The majority remain of small size but occasionally a large hernia may develop and strangulate. Owing to the dragging pain the small sac or lipoma should be removed and the gap closed.

**Divarication of the Recti.**—This is apparently due to absence of the linea alba so that there is a space between the medial margins of the recti muscles. More commonly it is seen above the umbilicus but may extend as far as the pubis in which case it will be accompanied by exomphalos or an infantile umbilical hernia. In its most severe form other congenital defects such as imperfectly descended testes, ectopia vesicæ or congenital heart disease are likely to be present.

Although this is obviously a congenital lesion, a similar acquired condition is seen in both sexes especially women who are either very obese or unduly thin and multiparous. On putting the recti into contraction the peritoneum between their medial margins bulges forward as an oval-shaped swelling. Sometimes the condition is so marked that the whole of the abdominal contents with the exception of those in the retroperitoneum, lie within the sac.

Many incisional herniæ both above and below the umbilicus will behave in the same way as a divarication. In most patients a plastic operation will be called for to repair the defect.

**Hernia through the Linea Semilunaris** is an uncommon condition seen in young spare men engaged in arduous occupations. Characteristically there are several small nodules in the linea semilunaris opposite the entrance of the vascular bundles—they are segmental, therefore in distribution and consist mainly of extraperitoneal fat and rarely give rise to a swelling of any size. Large herniæ however occasionally do develop and cause pain or complications. They are analogous to false epigastric hernia.

**Lumbar Hernia.**—The common variety is that following a nephrectomy incision. The divided muscles fail to unite securely and their edges retract towards the last rib and iliac crest respectively. The resulting gap is consequently a wide one. The swelling is moderately large and bulges outwards on exertion.

Occasionally a spontaneous hernia arises in Petit's triangle through the false lumbar ligament. The aperture is bounded by the iliac crest below medially by the latissimus dorsi and laterally by the free edge of the external oblique. A subcostal hernia is also said to occur appearing immediately below the last rib and between the latissimus and external oblique. Both these herniæ are rare and are due to stretching and eventual rupture of the transversalis muscle at its origin from the false lumbar ligament.

# HERNIA THROUGH THE PELVIC WALLS

**Sciatic Hernia** is formed by the yielding of the fascia covering the sciatic notch. The sac follows either (1) the gluteal vessels and emerges above the pyriformis or (2) the sciatic nerve and appears below this muscle. Whatever their course these herniae come to lie beneath the gluteus maximus muscle. It is an extremely rare condition but when present usually gives rise to acute intestinal obstruction the nature of which is discovered only at operation. It may however give rise to attacks of apparent sciatica and in exceptional cases may attain so great a size as to form a visible swelling in the buttock.

**Obturator Hernia** is another rare lesion. The sac emerges below and medial to the obturator vessels and nerve by passing through the inner margin of the obturator foramen. It comes to lie beneath the pectineus muscle which separates it from the femoral artery and vein (Fig 297). This hernia can be suspected only when there are intermittent attacks of pain referred along the course of the obturator nerve to the knee joint. Usually it makes itself evident by a sudden attack of intestinal obstruction and its exact nature is discovered at operation.

**Perineal Hernia** is unlikely to occur except in association with prolapse. The pelvic floor is very strong it consists of the levatores ani reinforced by dense fibromuscular tissue containing a quantity of unstriated muscle. Damage to the pelvic floor the commonest cause of which is childbirth usually manifests itself in the form of uterine prolapse in varying degrees of severity. A true perineal hernia has been described and is said to occur through the pouch of Douglas and emerge between the anus and perineal body. A case is recorded in which the hernia reached as far as the knees. It should be borne in mind that in marked prolapse of the rectum in the male and of the uterus in the female a sac with a potential hernia will descend in the region of the pouch of Douglas together with the prolapsed viscera.

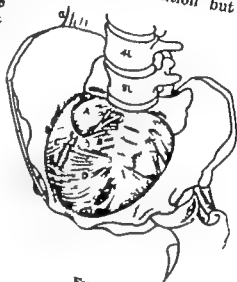

FIG 297  
The pelvic musculature and associated hernial sites. The pelvis cavity as seen from within, showing the relations of the hernia which may occur below the pelvic brim.

The true perineal hernia passes between the two levator ani muscles. The obturator hernia is above and in front of the levator ani attachments and therefore belongs to the ventral wall; the hernia between the obturator internus and the attachment of the levator ani and above and below the pyriformis muscle are herniae of the lateral abdominal wall.

Notice how the sacrum forms a part of the posterior abdominal wall.  
A pyriformis; B coccygeus; C, obturator internus; D levator ani; E, ileo-pectineal line; F inguinal ligament; G quadratus; H white line; I, anus; J internal urethra.



## DIAPHRAGMATIC HERNIA

Diaphragmatic hernia is of great interest and owing to improvement in diagnostic methods is found to exist more frequently than was previously supposed. It consists in the herniation of abdominal contents into the chest through an aperture in the left leaf of the diaphragm. It may be either congenital or acquired in origin.

Congenital diaphragmatic hernia may be classified into two main groups according to the length of the œsophagus. In some cases this latter structure is congenitally short and as a result surgical inter-

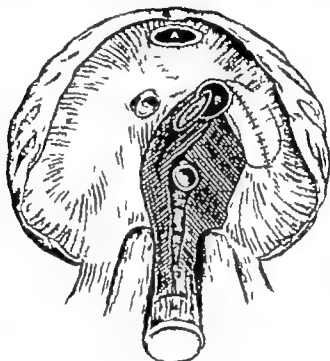

FIG. 208

Hernia through the superior boundary. Diaphragmatic hernia—seen from below (*intra-abdominal*).

A, retrosternal.

B, para-œsophageal.

ference is rendered extremely difficult whereas in others the œsophagus is of normal length and operative treatment is likely to be successful.

The congenital hernia are of five main types: (1) that due to absence of both crura giving rise to the condition called diaphragma transversa, the organs passing into the posterior mediastinum; (2) that in which the left crus only is missing, the costovertebral hernia; (3) that situated at the œsophageal opening which is congenitally widened so that a potential one lies anterolateral to it, the para-œsophageal hernia, this condition is commonly associated with a short œsophagus; (4) that occurring at the junction of superior and anterior abdominal walls, the retrosternal type; and (5) that due to absence of the left tendon of the diaphragm and described as a hernia through the left dome (Fig. 209).

Acquired diaphragmatic hernia is due to actual rupture of a part of the left leaf either by violent exertion or by a penetrating wound traversing the pleuro peritoneal cavities

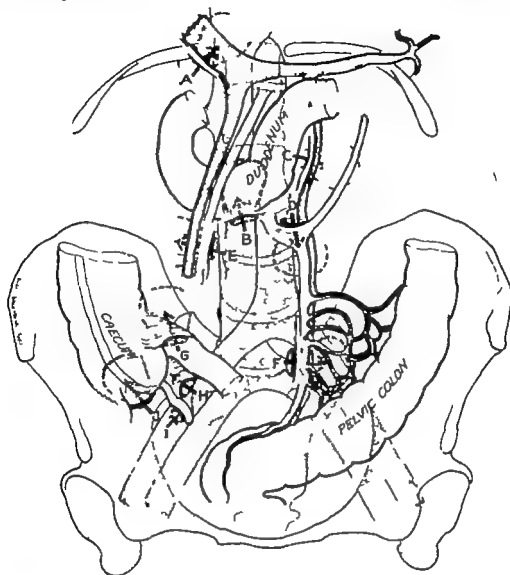

FIG 290

Retroperitoneal hernia. The potential sites of hernia formation and the structures related to the neck of the sac.

A, hernia into the foramen of Winslow (portal vein). Paraduodenal hernia; B retroduodenal hernia; C, behind the inferior mesenteric vein; D behind the left colic artery; E, behind the mesentery of the small intestine (superior mesenteric artery and vein). F intersigmoid (left iliac artery and vein and sigmoid branches). G ante-ileal; H retro-ileal I retro-appendicular; J retrocecal. (G-J may be grouped together as paracecal.)

Neither congenital nor acquired hernia are preceded by a sac of peritoneum and the extent of abdominal contents entering the thorax depends upon the size of the aperture and the duration of the condition. The stomach in whole or in part is an invariable content but almost all

the abdominal contents have been found in hernia with a large aperture. In left-sided hernia the heart is displaced towards the right and the lung upwards. On the right the liver or kidney may present in the thorax and the heart is displaced to the left.

**Clinical Signs**—Many patients have no symptoms and they remain unaware of their abnormality. The others complain either of a vague, atypical dyspepsia or dysphagia with perplexing symptoms and signs referred to the chest or violent pain and collapse should strangulation occur.

**Treatment**—Unless a congenitally short oesophagus is present the contents should be reduced and repair of the diaphragmatic aperture performed.

In the newborn the repair of a diaphragmatic hernia may be a life-saving procedure.

### RETROPERITONEAL HERNIA

This type of rupture is uncommon being either congenital or acquired. The latter is the more frequent and is due to rupture or insecure suturing of the mesentery in operations such as gastro-jejunostomy or resection of portion of the large or small intestine.

The congenital hernia is of three main types: paraduodenal, paracæcal and intersigmoid, each being due to the exaggeration of normal peritoneal folds (Fig. 290).

**Paraduodenal** are of four varieties—

1. **Retroduodenal** the commonest is associated with a mobile third part of the duodenum. The sac passes behind it in an upward and outward direction towards the liver whilst its mouth looks towards the left iliac fossa.
2. **Behind the inferior mesenteric vein**. The mouth of the sac looks towards the right kidney and its contents pass behind the vein towards the spleen.
3. **Behind the superior mesenteric artery and vein**. The sac passes towards the right kidney and its mouth points to the left.
4. **Behind the left colic artery**. The sac goes towards the left iliac fossa and its mouth points towards the liver.

**Paracæcal** are four in number their names describing their exact position viz: retrocæcal, retro-appendicular, ante-ileal and retro-ileal.

**Intersigmoid**.—The contents pass behind the sigmoid branch of the inferior mesenteric artery and the pelvic colon into the left iliac fossa. The mouth therefore looks towards the right and is guarded by the iliac vessels behind and sigmoid arteries in front.

**Clinical signs** of all these hernia are those of acute intestinal obstruction and diagnosis is made only at operation.

RUPERT VAUGHAN HUDSON  
R. M. HANDFIELD-JONES

## HERNIA OPERATIONS

**A For Inguinal Hernia.**—As described in the text these are of three classes: Herniotomy, herniorrhaphy and hernioplasty.

1 *Herniotomy*.—This simple operation is the essential basis of all other methods and involves the removal of the sac and the closing of its neck at the level of the general peritoneum. A 4-in. oblique incision is made from the pubic spine outwards over the inguinal canal parallel to and 1 to 2 in. above the inguinal (Poupart's) ligament. In the subcutaneous tissue will be found the superficial external pudic and superficial epigastric arteries which must be ligated. The external oblique aponeurosis is exposed and opened in the line of its fibres (and of the skin incision) from the external abdominal ring upwards and outwards for 3 to 4 in. thus exposing the inguinal canal and its contents. The fibres of the cremaster muscle are gently separated and the structures of the cord identified with as little disturbance as possible. The sac is found lying with these—the cord in the oblique congenital hernia being posterior. The pearly white clear-cut margins of the sac lying amongst the connective tissue of the cord usually makes identification easy. Once found it is carefully dissected out (either by gauze or blunt dissecting forceps) right down to its neck at the internal abdominal ring. The sac is opened and any contents reduced which may mean dealing with some adhesions. A transfixion suture is then inserted through the neck and tied, and the sac cut off. (The sutured neck of the sac can be sewn up deep to the conjoined tendon, and if necessary a few interrupted catgut sutures are used to unite the split cremaster.) The external oblique aponeurosis is closed with a continuous suture and the skin with either a continuous or interrupted stitches.

2 *Herniorrhaphy*.—The classical example of this method is the Bassini operation. The sac is removed and the neck sutured as for herniotomy. Interrupted catgut or silk stitches are then inserted to unite the lower border of the conjoined tendon to the inguinal ligament (Poupart's) the cord being drawn out so that it lies superficial to this new fibro-muscular layer and the external oblique aponeurosis closed as before. There are many varieties of this operation—that in which the cord is left posterior (deep) to the sutured conjoined tendon and inguinal ligament being known as Halsted's operation. This variation of the original Bassini operation is that generally practised to-day.

3 *Hernioplasty*.—This implies the filling in of the weak area at the posterior wall of the inguinal canal with some tissue or material—in contradistinction to herniorrhaphy in which the superior and inferior borders of the space are pulled together by suture. Usually the filling in is done with strips of fascia (obtained either from the fascia lata of the thigh or the external oblique aponeurosis) interwoven without tension between the inguinal ligament and the conjoined tendon either behind or in front of the cord. The original of this type was known as Gallie's operation. In place of fascia, flannel or silk may be used and even a narrow mesh wire grid.

**B For Strangulated Inguinal Hernia.**—The incision is over the maximal swelling of the irreducible hernia and the various layers are carefully incised until the tense sac is exposed. After carefully towelling off the area the sac is opened and the fluid (frequently blood-stained) is mopped up. Exploration of the neck is then carried out and the constricting band either gently stretched with the finger or incised in an upward and outward direction (to avoid the deep epigastric artery) with one or more nicks. The sac is then opened and its contents gently withdrawn from the peritoneal cavity and examined as regards their viability. Dubious omentum is

removed, dubious intestine is wrapped in a hot pack for some minutes after which its contractility, its colour and its vascular supply should give the answer to the question as to whether it can be safely returned to the abdomen or whether an entero-anastomosis after resection is necessary. In cases where the patient's general condition is critical the loop can be anchored *in situ* and drained. Except in this latter case the operation then proceeds (if the patient's condition permits) as before with removal of the sac and some form of repair.

**C For Femoral Hernia.**—The operation now almost universally employed is that of Lothiesen, which is an inguinal approach to the femoral canal. The incision and early stages are as for a Bassini until the inguinal canal is exposed. The lower flap of the incision is then dissected down subcutaneously until the swelling of the femoral hernia is exposed. In the usual mass of surrounding fat the sac is identified, opened and the contents either reduced or in the case of excessive omentum removed. The sac is then invaginated through the femoral ring into the inguinal canal and removed down to its neck as for an inguinal hernia. The repair is carried out by the insertion of two or three interrupted catgut sutures uniting the conjoint tendon to Cooper's ligament (pectineal fascia)—remembering that the immediate external relation of the femoral canal is the femoral vein.

An alternative approach is through a vertical incision over the sac of equal length above and below the inguinal ligament which is divided. The exposure is excellent and no weakness is said to follow the re-suture of the ligament.

In strangulated femoral hernia the inner end of the incision turns down vertically over the maximum convexity of the tense sac. When this latter is opened constriction is relieved either by gentle digital dilation of the femoral ring or by nicking Gimbernat's (lacunar) ligament in an upwards and inwards direction. Here the possibility of an abnormal obturator artery must be borne in mind. Once the constriction is removed the procedure is on the same lines as for inguinal hernia.

**D For Umbilical Hernia.**—Some variety of Mayo's operation is nowadays adopted. An extensive elliptical incision is made transversely across the abdomen with the umbilicus and hernia in the centre. The skin and subcutaneous tissue are then dissected up to the neck of the sac which is carefully opened. The contents are usually omentum and this is frequently adherent to the sides of the sac especially of the neck. Adhesions are freed and redundant omentum excised and removed with the mass of subcutaneous fat and skin. A circular hole thus remains in the linea alba leading into the peritoneal cavity. Lateral incisions are made on either side of this aperture 1 to 2 in. long thus converting it into an ellipse. The upper and lower sheets of this are then overlapped, peritoneum and posterior rectus sheath being picked up together. An attempt should then be made to approximate the recti to the midline and the skin is closed by deep interrupted silk-worm gut sutures. In very fat patients a small drain in either corner of the wound for forty-eight hours is a wise precaution.

In children—the infantile umbilical hernia—there is much to be said in favour of preserving the umbilicus where possible for psychological reasons.

A. E. PORRITT

## CHAPTER XXVIII THE STOMACH AND DUODENUM

**A**NATOMY—The Stomach lies in the upper and left part of the abdominal cavity below the liver and diaphragm. It is completely invested with peritoneum being slung at its upper margin by the gastrohepatic omentum to the liver. Its lower surface has attached to it the great omentum and so to all intents is free. Its proximal end is firmly fixed by its continuity with the oesophagus, and its distal end is within 2½ to 3 in. of the fixed second part of the duodenum. It is apparent therefore that the stomach possesses a wide range of movement. In life the shape and position vary greatly according to posture, respiration, stage of digestion and distension or disease of neighbouring viscera. The shape as pictured in textbooks of anatomy is that of the dead stomach but X rays have demonstrated the changes which occur during digestion. The stomach has an anterior and a posterior surface an upper and a lower border or curvature an expanded left-hand extremity called the fundus and a narrow tubular right end where it joins the duodenum, viz., the pylorus.

The anterior surface is in relation to the under surface of the left lobe of the liver the left half of the diaphragm and the anterior abdominal wall. The posterior surface forms the anterior wall of the lesser sac of the peritoneum and through it is in relation with the diaphragm the spleen, the pancreas the left suprarenal capsule the upper pole of the left kidney, the transverse colon and mesocolon. The superior border or lesser curvature extends in a gradual curve from the right-hand margin of the oesophagus to reach the duodenum. Along its length is the attachment of the gastro-hepatic omentum, by which it is along in the upper abdomen. In its folds runs the coronary artery a branch of the coeliac axis which reaches the oesophageal opening in the diaphragm and then turns down along the lesser curvature sometimes as one vessel and at other times as two parallel branches and anastomoses with the gastric branch of the hepatic artery. Towards the pylorus there is a notch in the lesser curvature named the incisura angularis which marks the division of the body of the stomach from the pyloric antrum. The greater curvature arises from the left-hand end of the oesophagus arches upwards and to the left to keep contact with the left dome of the diaphragm and so forms the great out-de-sac of the stomach, named the fundus. It then runs downwards forwards and to the right and finally curves upwards again to reach the pylorus. It is the free border of the stomach and takes part in the greatest excursions of movement in distension of the organ. It has attached to its fundal part the gastro-splenic omentum, and to the remainder the great or gastrosplenic vessels. The oesophagus opens into the stomach by the cardiac orifice which lies at the upper end of the lesser curvature and well behind and below the upper limit of the fundus. The pyloric opening leads to the duodenum is guarded by the pyloric sphincter and is marked on its peritoneal surface by the pyloric vein. The incisura angularis marks the point at which the stomach is arbitrarily divided into cardiac and pyloric portions. The former includes

the fundus and body of the stomach while the latter is the small narrow and cylindrical end proximal to the sphincter.

The blood supply is from the coeliac axis artery. The coronary artery and the gastric branch of the hepatic supply the lesser curvature. The right gastro-epiploic is a branch of the gastroduodenal artery which comes from the hepatic, while the left gastro-epiploic is a branch of the splenic artery. These two arteries traverse the greater curvature and supply both the stomach and great omentum. The fundus is supplied by the vasa brevia branches of the splenic artery. The veins follow their respective arteries, and all end in the portal vein.

The lymph drainage is best described by dividing the stomach into three areas by prolonging the left margin of the oesophagus downwards to meet the greater curvature (Fig. 300). This gives a fundal area and a main

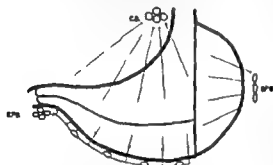

FIG. 300

Diagram showing the lymphatic drainage of the stomach.

C.G., the coeliac glands; S.P.G., glands in the hilum of the spleen; S.P.G., subpyloric glands.

gastric area which is again divided into an upper and a lower zone by drawing a line parallel to the greater curvature in such a way that the cardiac area is divided into an upper two-thirds and a lower one-third and the pyloric area into equal upper and lower zones. The fundal area is drained by vessels going to the glands in the hilum of the spleen. The vessels of the upper cardiac zone drain direct into the main glands around the ocellar axis artery while those of the lower zone run at right angles to the greater

curvature where they enter main trunks running in the omental attachment to end in the glands in the subpyloric region and along the pyloric end of the greater curvature. The efferents of all these glands end in the coeliac group.

The nerves are the right and left vagus and sympathetic branches from the solar plexus. The left vagus supplies the anterior surface and the right the posterior.

The Duodenum is the first and most fixed part of the small intestine stretching from the pylorus to the duodenojejunal junction at the left side of the body of the second lumbar vertebra. It is C-shaped and into its concavity which opens to the left, is fitted the head of the pancreas.

The first part is 2 in. long and is invested completely with peritoneum in its first inch and on its anterior surface only in its second inch. In front is the under surface of the right lobe of the liver above the attachment of the lesser omentum, and behind a small recess of the lesser sac, the common bile duct, the portal vein and the gastroduodenal artery. To its right is the gall bladder in contact with which it turns downwards to become the second part.

The second part is 4 in. long and stretches from the gall bladder to the right side of the third lumbar vertebra. Behind, it is in contact with the hilum of the right kidney and the right renal vein, the commencement of the right ureter and the termination of the common bile duct. Anteriorly it is crossed by the attachment of the transverse mesocolon, and so lies partly above and partly below the colic shelf. On its inner aspect lies the head of the pancreas.

The third part is 3½ in. long and passes horizontally across the midline

to reach the left side of the 3rd lumbar vertebra. It passes in front of the right ureter the inferior vena cava and the aorta. Its anterior surface is covered with peritoneum and is crossed by the root of the mesentery and by the superior mesenteric artery and vein.

The fourth part is 1½ in. long and runs upwards to the side of the 2nd lumbar vertebra, where it turns abruptly forwards to become the duodenojejunal flexure.

The blood supply is from the superior pancreaticoduodenal branch of the gastroduodenal artery and from the inferior pancreaticoduodenal branch of the superior mesenteric artery. The veins pass to the portal vein and the lymphatics drain into the pyloric and pancreaticoduodenal glands the efferents of which end either in the coeliac or superior mesenteric group of juxta-aortic glands.

Four duodenal fossae of the peritoneum are described as existing around the duodenojejunal flexure and are said to be one of the causes of internal herniae. They are named superior inferior paraduodenal and retroduodenal fossae.

#### METHODS OF EXAMINATION

**A Clinical.**—An exact case history will be sufficient to allow a correct diagnosis in many cases of gastroduodenal disease and in few parts of the body are care and skill in this direction so profitable. A physical examination of the abdomen yields little information unless areas of tenderness or a tumour be present.

**B Test Meals.**—The fractional test meal is done with an Einhorn's tube the gastric contents are removed a meal of oatmeal gruel given and then 15 c.c. withdrawn every quarter of an hour. In this way a determination can be made of the amounts of mineral chlorides total acidity and free hydrochloric acid and of the presence of starch sugar blood pus or bile.

For diagnostic purposes test meals are far less reliable than barium meal radiography but in early cases of malignant disease for example the combination of the two methods may be of service.

**C Barium Meal Radiography.**—In the hands of a skilled radiologist the examination of the stomach and duodenum by the barium meal technique will yield over 90 per cent of correct diagnoses. Screening will always give more information than photographs, and it should be understood that the exposure of a series of films does not constitute an efficient radiographic examination. The various findings will be described under the appropriate disease (Fig. 301).



FIG. 301

An X-ray of a barium meal showing a lower curvature ulcer



*D Gastroscopy*—Although this method of examination must always have a limited field of usefulness it is likely to lead to an earlier diagnosis of carcinoma than is possible by other means

### CONGENITAL ANOMALIES

These are very rare consisting of stenosis in the body of the stomach at the pylorus or in the duodenum at the ampulla of Vater. The stomach may be misplaced e.g. in the thorax in a congenital diaphragmatic hernia. These conditions are pathological curiosities only

### INJURIES

Injuries of the stomach and duodenum are not common and may be classified as (1) contusions (2) rupture which is spontaneous or traumatic and (3) penetrating wounds

*Contusions of the Stomach* are produced by crushing or "run over" accidents in which no grave symptoms are present but there is epigastric pain and vomiting of blood or blood-stained mucus. Provided no other injury coexists a short rest is sufficient treatment

*Rupture of the Stomach*.—The spontaneous variety which is very rare follows over-distension with food, acute dilatation or severe vomiting. The rupture is high up on the lesser curvature near the œsophagus and the result is fatal. Traumatic rupture is rare because the stomach is so well guarded by the costal margin, and its injury without any accompanying abdominal lesion is rarer still. It may result from a violent blow in the epigastrium from crushes "run over" accidents the careless passage of œsophageal bougies or from over-distension with air gas or fluid during lavage. Cases are reported of intratracheal catheters being passed into the œsophagus by mistake and then attached to a mechanical anæsthetic apparatus with resultant rupture of the stomach. The area affected is usually the anterior surface near the greater curvature and if the accident occurs when the stomach is full peritoneal soiling may be extensive

*Penetrating Wounds of the Stomach* are caused by stabs from sharp instruments knives daggers bayonets etc. or by rifle bullets or shell splinters. A few cases are recorded of perforation from within in people who swallow swords. In the majority of cases other organs are injured as well

*Symptoms and Signs*—These will depend on the size of the tear the degree of gastric distension the amount of food contained at the time and the co-existence of other visceral injury. In all cases some leakage into the peritoneum will occur with some bleeding into the stomach. Peritonitis of varying severity and extent and hæmatemesis are to be expected. In some cases so fine a perforation has occurred in an empty stomach that the rent has been closed by omental adhesions or a small localised perigastric abscess may have formed, but usually the condition is more serious. At first there is a stage of acute onset with marked shock an initial attack of vomiting increasing abdominal

pain and later the vomiting becomes re-established and severe. The vomit usually contains blood and this will be the only symptom pointing directly to the stomach. The condition may be complicated by rupture of other hollow viscera or of a solid viscus resulting in intraperitoneal bleeding. Indeed no typical picture can be given as the factors producing the clinical condition vary so widely.

*Treatment*—Every wound which penetrates the abdominal wall must be explored no matter how trivial the symptoms appear and in all crushes and run over accidents a doubtful diagnosis should be synonymous with an exploratory laparotomy. The wound in the stomach is sutured in two layers with catgut and the operator then turns his attention to the elimination of any other injury. After the usual peritoneal toilet the abdominal incision is closed with or without drainage as each individual case demands.

Rupture of the Duodenum is rare except at the duodenojejunal flexure where injuries are not uncommon. These are described under Rupture of Hollow Viscera (p. 559). When rupture of the duodenum does occur it may be partial or complete intraperitoneal or retroperitoneal. It may be damaged in penetrating wounds in conjunction with other visceral organs. The symptoms and treatment follow the lines of those of gastric injuries.

#### FOREIGN BODIES IN THE STOMACH AND DUODENUM

The swallowing of foreign bodies is largely confined to children hysterical young women and insane adults. At one stage in their early life children are always putting things in their mouth and they may swallow a variety of small toys beads and nuts and bolts from their cots or pens. The hysterical girl is the type that eats her own hair and produces the hair ball. Insane adults swallow the most surprising miscellany of objects many of which are too large to be ingested with equanimity by the sane e.g. forks, knives and spoons. The author has operated on one female lunatic on three occasions to remove a full sized dinner fork from her stomach and on four occasions on another who swallows large sewing needles in pairs on a single loop of thread.

*Hair Balls* are produced by hair collecting in the stomach where being formed into a firm mass, it may become moulded to the shape of the organ with a projection upwards into the oesophagus and another forward into the pylorus. They are seen in neurotic women who nibble at the ends of their own hair. There is a specimen in the St Mary's Hospital Museum of two hair balls removed by Clayton Greene in 1912. A recent communication in the *Lancet* reported that this same patient had been operated on for the seventh time for hair balls (Fig. 302).

*Symptoms* depend on the type of foreign body present. A great many will pass through the pylorus after which they will probably succeed in traversing the length of the intestinal tract and be passed per rectum. In those that fail to pass the pylorus slight epigastric pain and nausea may be the first sign that anything is amiss unless the fact that a foreign body has been swallowed is known. In these

cases no symptoms occur for several days until ulceration of the mucous membrane occurs

*Treatment*—If the patient is seen shortly after the swallowing a radiograph is taken. If the size and shape make it certain that there is no hope of the foreign body passing an operation is performed as soon

as possible, but if the contours suggest that it will pass the pylorus soft milky foods e.g., porridge bread and milk, should be given and a second film taken in twenty four hours. In those cases in which no progress is made not more than seven days should be allowed to elapse before the foreign body is extracted and the stomach sewn up with a double row of sutures. Hair balls will remain unsuspected for many months or years until a mild dyspepsia calls attention to the abdomen.

Foreign bodies in the duodenum are very rarely seen clinically as those which succeed in passing the pylorus are not likely to get held up in the duodenum. Long needles however may fail to negotiate the

curve of the duodenum and penetrate its walls. In children kirby grips find passage equally difficult



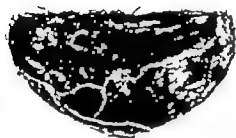

FIG 303

Two hair balls removed from the stomach of a female patient.

### GASTRIC AND DUODENAL FISTULÆ

These fistulæ may be either external in which the opening is on to the skin of the abdomen or internal when the communication is with another hollow viscus. Modern methods of diagnosis and treatment have made these conditions extremely rare.

**External Gastric Fistulæ** are now seen only as pathological curiosities except those formed deliberately (e.g. gastrostomy) in cases of œsophageal obstruction. The most famous example is that of Alexis St Martin whose fistula resulted from a bullet wound. An untreated carcinoma of the stomach might invade and break through the abdominal wall.

**Internal Gastric Fistulæ** may follow injury but are usually due to disease. The communication is with the duodenum jejunum colon or gall bladder and the disease may be primarily in the stomach or in those other viscera. Ulcer and carcinoma of the stomach may invade the intestine carcinoma of the colon may erode the stomach and chronic ulcerative cholecystitis with gall-stones may lead to a

communication being formed between the gall bladder and the pyloric end of the stomach. The symptoms of a gastroduodenal fistula are persistent diarrhoea occurring shortly after a meal, the stools containing undigested food and less commonly the vomiting of faecal material. These will be superimposed on the symptoms of the causative disease. The diagnosis will rarely be in doubt. A fistula between the gall bladder and the stomach may lead to the vomiting of a calculus. The treatment is directed towards the cause and may entail resections of a portion of both the stomach and the colon. The operation of gastro-enterostomy provides the classic example of a deliberately produced internal gastric fistula.

**External Duodenal Fistulae** occasionally follow injury particularly operative procedures. Operations on the biliary system (e.g. trans duodenal or retroduodenal choledochotomy) will rarely be followed by a fistula but those on the right kidney provide the majority. The second part of the duodenum lies over the right renal hilum and its vessels and is peculiarly liable to injury by careless manipulation or in the application of clamps to the renal pedicle particularly if severe bleeding is occurring at the time. A fistula may follow a renal operation after an interval as a result of sepsis in the renal space without efficient drainage. An abscess may form and erode the duodenum and if the wound reopens then a duodenal fistula will result. Similarly leakage from the duodenal stump after partial gastrectomy may lead to a fistula. Many of these fistulae will heal spontaneously, after a time but if they fail to do so an operation for their closure must be attempted although it will prove a hazardous undertaking.

**Internal Duodenal Fistulae** occur only with the gall bladder as a result of chronic ulcerative cholecystitis with gall-stones. These latter will eventually be passed into the duodenum and be evacuated per rectum provided they are not sufficiently large to become impacted in the lower part of the ileum. The symptoms are those of the causative condition and modern methods should render this type of fistula a matter of historical interest only. After the stone has passed the symptoms will probably subside and it may be considered safer to leave the patient without attempting any operation.

## THE STOMACH

### INFANTILE HYPERTROPHIC STENOSIS OF THE PYLORUS

**Etiology**—This condition occurs in infants during the first six weeks of life being more common in first born males who are usually breast fed and among the more prosperous members of the community. The cause is imperfectly understood, and it is possible that there are two types one in which there is a true overgrowth of the pyloric muscle and another in which the change in the pylorus may be due to (1) incorrect feeding leading to pyloric spasm, which eventually produces an actual hypertrophy, (2) hyperadrenalia, both intra uterine and after birth, (3) mass reflex action initiated

by phimosis or (4) some defect in the neuromuscular control of the sphincter

*Pathology*—The sphincter muscle is greatly hypertrophied without any fibrosis as a result of which the pylorus is converted into an enlarged firm cylinder about 1 in in diameter and glistening white in colour. The muscular hypertrophy stops abruptly at the pyloro-duodenal junction but extends proximally into the stomach walls for a varying extent. The mucous membrane is thrown into folds and this further obstructs the lumen. The stomach is dilated and hypertrophied but the duodenum is normal and into it the thickened pylorus projects with a groove around it in a manner suggestive of the cervix uteri in the vagina (Fig. 303)

*Symptoms and Signs*—The first symptoms appear at any time between the second and sixth week. Until then the baby has been

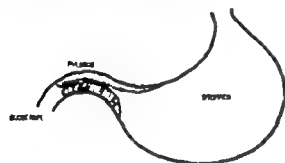

FIG. 303

A diagrammatic sketch of infantile pyloric stenosis.

healthy with no unusual features in connection with appetite, feeding, weight and general condition except that it may have been given foods excessive in amount. The symptoms are vomiting, wasting and constipation. The vomiting rapidly becomes persistent and is projectile in type; the vomit containing neither bile nor blood. The loss of weight is very rapid and constipation

is absolute. An examination of the abdomen will reveal visible peristalsis, perhaps a localized epigastric distension and a palpable tumour.

*Treatment*—A trial should always be given at the outset to gastric lavage and careful feeding. In such patients an antispasmodic—*cumydin*—may also be used with advantage. It is said that cases which recover with such treatment are spasmodic and not true hypertrophy. Nevertheless many babies with typical symptoms have been saved in this way. Small feeds given often at regular intervals are combined with careful lavage before each feed which is introduced through the catheter before its withdrawal. If this fails to arrest the vomiting and if the child continues to lose weight no time should be lost in advising operation. The important point is that the decision to operate should not be left until the infant is too emaciated to survive the laparotomy.

The *Ramstedt Operation* is the only one practised to-day. It should be done under local anaesthesia and consists in dividing the thickened pylorus along its anterosuperior surface down to the mucous membrane which will pour through the wound. Care must be taken to divide the fibres in the part which projects into the duodenum and to avoid injuring the mucosa of the duodenum or stomach. The final separation of the muscle fibres should be by blunt dissection with the

handle of the scalpel. No attempt is made to cover in the poultice the mucosa and the abdomen is closed. Gentleness and speed are highly important, and the mortality will depend on the surgeon's skill in the state of the child before operation and meticulous attention to post-operative feeding and nursing.

### ACUTE DILATATION OF THE STOMACH

**Etiology**—This is a definite clinical entity and its importance must be appreciated by every practitioner. It may occur as a fatal ending to chronic dilatation or other gastric disease but is of the gravest significance as a post-operative complication because it is rapidly fatal if not recognized. Many theories have been brought forward to account for it none convincing. In his recent Hunterian lecture Starr ascribes the condition to a disturbance of the electrolytic circulation of the gut which produces certain adynamic states. Proximal ileus is identical with acute gastric dilatation the imbalance being mainly associated with disproportionate potassium and chloride loss.

**Pathology**—The stomach is enormously dilated filling the whole abdomen. The distension never stops at the pylorus and in many cases the duodenum and upper part of the jejunum will participate.

**Symptoms**—These are vomiting and abdominal distension. The ordinary post-anesthetic vomiting having subsided within the first twenty-four hours any further attack should be regarded with suspicion. It may be indicative of several complications all of which are serious. In acute dilatation large quantities of greenish watery fluid are repeatedly vomited the amount of the fluid being one of the most striking features. The distension is definite from the beginning and later becomes enormous. There is one feature of paramount importance in this distension in that of the intestine either colic or enteric the epigastric triangle bounded by the costal margins and the transverse colon is never seriously encroached upon. In gastric dilatation it is in this triangle that the distension first appears and always remains most obvious the transition from the flat chest-wall to the distended abdomen being markedly abrupt. The patient's general condition rapidly deteriorates from dehydration due to the profuse vomits. The pulse becomes thin, thready and rapid and collapse soon sets in death occurring within twenty-four hours. In some cases the dilatation is subacute and the vomiting less frequent and less profuse the distension less marked and the general condition better maintained but they will pass into the acute type unless treated.

**Treatment** consists first in the relief of the distension and shock and secondly in redressing the electrolytic imbalance. A Ryle's tube will be passed and the stomach emptied. An intravenous infusion of dextran is set up at once and the alkalosis is then dissipated by the introduction of potassium and chloride. This is done by adding a solution of potassium chloride 1 per cent and ammonium chloride 0.89 per cent to the infusion fluid. This should be stopped when the translucency of the gastric juice has been restored. As soon as this

has been achieved oral administration can be started. In the early stages if the slightest doubt exists a Ryle's tube is passed into the stomach preferably through the nose. The contents are completely removed by suction and warm sodium bicarbonate solution is run in. This process of siphonage and washing is continued until the washings are clear. The tube is left *in situ* and the stomach emptied every half hour.

### CHRONIC DILATATION OF THE STOMACH

This is not a clinical entity but merely a symptom of gastric and other disease and comes under two headings viz obstructive and atonic. The obstructive type can be further subdivided into intrinsic and extrinsic —

- |             |   |   |
|-------------|---|---|
| 1 Intrinsic | { | <ul style="list-style-type: none"> <li>(a) Chronic ulcer of stomach and duodenum</li> <li>(b) Pyloric stenosis infantile and acquired</li> <li>(c) Gastric polypus blocking the pylorus.</li> <li>(d) Fibrous stricture of the pylorus</li> <li>(e) Gastropexia</li> <li>(f) Chronic duodenal ulcers</li> <li>(g) Malignant disease of the stomach</li> </ul> |
| 2 Extrinsic | { | <ul style="list-style-type: none"> <li>(a) Malignant disease of liver gall bladder pancreas colon and kidney</li> <li>(b) Perigastric adhesions</li> <li>(c) Mobile right kidney</li> <li>(d) Pancreatic cysts</li> <li>(e) Aneurysms</li> </ul>  |

The clinical features are considered under the sections dealing with the disease in question.

### GASTRIC TETANY

Tetany is due to parathyroid deficiency but it does occur in other conditions one of which is pyloric obstruction. Occasionally in these cases the typical spasms will be seen affecting chiefly the upper extremities. The hand goes into the position of *main d'accoucheur* and muscular twitchings occur all over the body. The stomach should be washed out and the cause of the pyloric stenosis dealt with.

### THE INFLAMMATORY DISEASES OF THE STOMACH

These may be classified as follows —

- |   |   |   |
|---|---|---|
| Acute gastritis                                 | { | <ul style="list-style-type: none"> <li>Catarrhal</li> <li>Phlegmonous</li> <li>Suppurative</li> </ul> |
| Chronic gastritis                               |   |   |
| Linitis plastica or fibromatosis of the stomach |   |   |
| Tuberculous and syphilitic disease              |   |   |

Acute and chronic gastritis are described in textbooks of medicine

and tuberculous and syphilitic disease are so rare that no description of them is needed here

**Leinitis Plastica or Fibromatosis of the Stomach.**—This rare condition also called leather bottle stomach consists of a widespread fibrosis in the submucous coat of the stomach which may be wholly or partly affected. As a result the walls may be an inch or more in thickness the cavity diminished and elasticity lost. Undoubtedly most cases are due to carcinoma but there are some in which no growth can be found and which are due to infection from a chronic ulcer or to a toxic condition not identified. The disease is insidious in onset with vague epigastric discomfort and vomiting. A palpable tumour is to be felt and a diagnosis should be made by X ray.

*Treatment* is gastrectomy

### CARCINOMA OF THE STOMACH

**Etiology**—Carcinoma of the stomach is the commonest of all cancers in men accounting for about 22.5 per cent of the total, and is the third commonest in women being exceeded only by those of the uterus and breast. It affects men slightly more frequently than women, occurring between the ages of 35 and 70 years although cases are on record before 20. Its causation is unknown, but its relationship to chronic gastric ulcer is discussed on page 640.

**Pathology**—Naked-eye appearance. Four types are seen —

- 1 The submucous scirrhous type
- 2 The fungating cauliflower growth
- 3 The ulcer which is either (a) the ulcerating carcinoma or (b) the ulcer-carcinoma
- 4 Leather bottle stomach

**The Submucous Growth** is seen either at the pylorus or on the lesser curvature as a thick ivory white mass in and beneath the mucous membrane. At the pylorus it will spread round the canal and obstruct the orifice. It may cause the pylorus to project into the duodenum but the infiltration stops short at that point and never affects the duodenal wall. From the main mass the growth spreads along the submucous plane gradually becoming thinner until it can no longer be distinguished. Superficially it is ulcerated and infected. In this group the amount of fibrosis varies some cases causing pyloric obstruction with little tumour formation while others give rise to a large cellular growth.

**The Fungating Cauliflower Growth** appears as a large soft growth projecting into the lumen of the stomach and infiltrating the stomach wall to a comparatively small extent (Fig 304). It may grow to a very large size before giving symptoms. It is seen usually in the body of the stomach.

**The Ulcerating Carcinoma** consists of an excavating ulcer with hard everted edges infiltrating the muscle and peritoneum (Fig 305). The carcinoma arising in a chronic ulcer has the usual appearance of that ulcer and the growth arises at one side usually towards the pylorus.



The Leather-bottle Stomach, when due to carcinoma is widely and diffusely infiltrated with a scirrhous type of growth which spreads throughout the organ in the sub-mucous layer. The stomach becomes contracted and very thickened.



FIG. 301

A large fungating growth of the stomach.

cells spread to neighbouring viscera e.g. pancreas liver spleen and colon. Lymphatic embolism and permeation lead to involvement of the oesophagus and subpyloric glands and later of those in the portal fissure. In rare cases the growth spreads up along the thoracic duct and an enlarged gland appears in the left supraclavicular triangle. Venous embolism leads to deposits in the liver. The growth is apt to spread diffusely on the peritoneum and structures in the pelvis may be involved by little fragments of growth dropping off the stomach and becoming engrafted. Bilateral Krukenberg tumours of the ovaries are the most notable examples of this process. It is worthy of special notice that infiltration always stops short of the duodenum.

*Symptoms*—It is impossible to present a composite picture of the clinical findings in carcinoma of the stomach because patients arrive for advice with such a variety of symptoms. The picture will depend

*Microscopic Detail*—These growths are either an adenocarcinoma of the columnar-celled type or a carcinoma simplex. The adenocarcinomata mimic very closely the normal gastric mucosa. The amount of fibrosis varies considerably some being rapidly growing cellular tumours and others densely scirrhous. Some undergo mucoid degeneration and are known as colloid carcinomata. Oesophageal growths may spread into the cardiac end of the stomach and are squamous-celled tumours.

*Methods of Spread*—Local infiltration occurs in the sub-mucous muscular and peritoneal coats. When the peritoneum is invaded adhesions form and along these adhesious tumour



FIG. 303

An ulcerating carcinoma of the stomach.

upon the type of growth and its position in the stomach. In the later stages all the symptoms may be present but at least in the early stages it is convenient to classify patients into certain groups. These must not be considered as complete entities but as affording an indication of the manner in which these patients first seek advice.

**Group I—The Dyspeptic Group.**—The onset is vague and indefinite in a patient of 40 years and over who has previously been free of indigestion. At first some epigastric discomfort is combined with a failing appetite and after some time the discomfort will become real pain which tends to show no typical time relation to food, and further is not relieved by food. Later anæmia and wasting become marked features. A palpable tumour is of very late appearance. In those cases in which the carcinoma has resulted from a chronic ulcer the typical ulcer history will have been present for a long time.

**Group II—The General Malaise Group** consists of those patients who come first for advice complaining of loss of weight, loss of energy and being so easily tired. They may deny any indigestion or dismiss it as trivial but they will probably admit that their appetite is not as good as it had previously been. They will be found to be anæmic.

**Group III—The Pyloric Stenosis Group** is well illustrated by a case of the author's, a lady of 60 years in perfect health who went to stay with friends in the country. One afternoon without warning she felt sick and a copious vomit resulted. This was repeated at regular intervals for a few days when a barium meal revealed a pyloric stenosis.

**Group IV—The Silent Group** comprises a few cases who seek advice for other conditions and in whom there is nothing to point to the stomach, the growth being discovered in a routine examination.

**Group V—The Rare Group** in which the symptoms are those of oesophageal obstruction, the growth being immediately in the region of the cardiac orifice.

Other special symptoms usually late in occurrence are bleeding, ascites and jaundice. Bleeding may be profuse but is rarely so; it may be a slow leak which shows in the vomit as darkish material designated the coffee-ground vomit but usually it can be recognised only as occult blood in the stools. Ascites and jaundice are evidence of liver and peritoneal involvement.

In general the picture is characterised by the vague and indefinite onset and some patients continue to have an indeterminate story until the growth is inoperable. It must be appreciated that a palpable tumour usually means an inoperable growth. The lesson to be learnt is that every patient of 40 years and over who begins to complain of vague indigestion, loss of appetite and of energy and who has a mild degree of secondary anæmia is in need of a thorough investigation. It is at this stage that a carcinoma is not only operable but curable. The following findings may emerge from a routine overhaul: (a) a test meal may reveal diminution or absence of hydrochloric acid; (b) occult blood occurs in the stools; (c) blood and fragments of growth in the vomit; (d) a blood count reveals a well marked secondary anæmia; (e) a barium meal radiograph shows a filling defect, poor motility and delayed emptying time; and (f) gastroscopy permits

actual visualisation of the growth. Of these the X ray examination is of the greatest importance but increased experience of gastroscopy will lead to an earlier diagnosis than is possible at present.

*Prognosis*—These growths do not necessarily progress quickly but their indefiniteness makes diagnosis difficult. Early diagnosis gives a high proportion of cures. The growths at the pylorus have yielded best results in the past but the advent of transpleural gastrectomy may lead to a great improvement in prognosis of growths at the cardiac end.

*Treatment*—Growths of the pyloric region can be completely

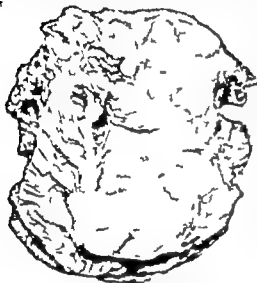

FIG 306

Sarcoma of stomach

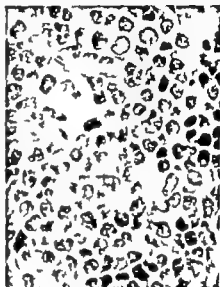

FIG 307

Microscopic section showing round-celled sarcoma.

removed by a partial gastrectomy of the Polya Balfour type. Growths of the body and fundus are sometimes amenable to transthoracic gastrectomy, but those involving the oesophageal opening often prove inoperable. Growths obstructing the pylorus which are inoperable will benefit temporarily from a gastro-enterostomy.

OTHER GROWTHS OF THE STOMACH are very rare. Round-celled sarcoma is seen in young people (Figs 306 and 307) myosarcoma and lymphosarcoma in the middle aged and examples of adenomata, fibromata, submucous lipomata and myomata are reported.

### PEPTIC ULCERS

Peptic ulceration is defined as ulceration of any part of the gastrointestinal tract the mucous membrane of which is in contact with gastric secretions. Under this heading therefore will be described—

- 1 The etiology and pathology of peptic ulceration in general
- 2 Gastric ulcers and their complications
- 3 Duodenal ulcers and their complications
- 4 Gastrojejunal or anastomotic ulcers
- 5 Jejunal ulcers

## ETIOLOGY OF PEPTIC ULCERATION

In spite of a vast amount of research the causation of peptic ulcers remains an unsolved problem. Certain facts are known, and some clinical and pathological observations yield suggestions of contributory factors. The known facts include —

(a) Ulcers occur in those parts of the gastro-intestinal canal bathed in gastric juice *s.e.* the stomach the first part of the duodenum and the jejunum after gastrojejunostomy

(b) The chronic progressive ulcer occurs chiefly in that part of the stomach known as the gastric canal or pathway and in the duodenum. After gastrojejunostomy the anastomosis and part of the jejunum near at hand become physiologically part of the gastric pathway (see under Pathology p. 632)

(c) Typical ulcers have been produced in the small intestine by diverting the bile and pancreatic juices to a lower segment of the intestine (Mayo Clinic)

(d) Normal gastric and duodenal mucous membrane is proof against autodigestion (*s.e.* by their own secretions)

(e) Peptic ulcers are due to autodigestion of localised areas which have lost their normal protection

(f) Hyperchlorhydria alone is unable to cause ulcer for many years of known acid excess remain ulcer free while only 23 per cent. ulcer cases have hyperchlorhydria. It does however undoubtedly retard healing

(g) The hypertonic stomach is one which empties too rapidly and produces its secretions in excess. This type is known to predispose to duodenal ulcer and as it is common in men this may explain the greater incidence of duodenal ulcer in men

The factors which may be contributory are

(h) Focal sepsis in the teeth tonsils nasal sinuses appendix or gall bladder may all coexist with ulcer. Rosenow's experimental work suggests an etiological relationship between ulcer and infection

(i) Alcohol in all forms and cigarette smoking particularly of the cheap Virginian brands may have some causative significance. They undoubtedly delay healing

(j) Pyloric spasm or stenosis is also suggested as contributory

(k) Blocking of the arterioles of the stomach wall has been produced experimentally and ulcers have resulted. This provides a most attractive theory that an embolus may block a vessel and cause devitalisation of an area of gastric mucosa which loses its protection and becomes digested. But these ulcers are all acute and heal very rapidly and all attempts to prevent their healing fail.

(l) A psychological background is present in many cases especially duodenal and the association of worry and overwork is a potent factor in etiology

It is evident that the determining factor must be the cause of the local devitalisation of mucous membrane which allows autodigestion to occur. It is this problem which has defied solution. Many causes are suggested *e.g.* sepsis thrombosis and embolism of the gastric

vessels anemia high blood pressure hypothalamic dysfunction or a toxin of unknown origin and finally an unidentified virus is believed to be a possible factor

### THE PATHOLOGY OF PEPTIC ULCERATION

Three types are described —

- 1 The acute erosion
- 2 The acute ulcer and
- 3 The chronic progressive or indurated ulcer

1 The Acute Erosion is found in any part of the stomach. It may be multiple or single and is so small that it is hardly recognisable in life even when the stomach is widely opened. At post mortem the stomach wall may have to be held up to a strong light before the erosion is seen. When visible it appears as a small area in which there is digestion of mucous membrane but muscle is not attacked. There is complete absence of any swelling oedema or induration around it.

2 The Acute Ulcer also occurs in any part of the stomach and may be single or multiple. It rarely exceeds half an inch in diameter is oval in shape and has a cleanly punched-out edge. The muscle coat is invariably affected in those specimens seen after death or operative removal. There is a slight hemorrhagic effusion into the mucous membrane surrounding the ulcer with some oedema but no induration. It is said that acute ulcers perforate but this is uncommon. In such cases the ulcer cavity is funnel-shaped with a broad base on the mucosal surface and a small perforation through the peritoneum. As most specimens are post-mortem ones it is not easy to give an account of their living pathology. They heal readily with little or no scarring. Erosions and acute ulcers are more commonly diagnosed in women but there are grounds for the belief that a large number of people have small acute ulcers which form and heal in so short a time that they are not recognised clinically.

3 The Chronic Progressive or Indurated Ulcer occurs chiefly in the gastric canal or pathway. The musculature of the stomach is so arranged that a tube can be formed along the lesser curvature allowing fluids to pass when the stomach is empty direct from oesophagus to duodenum. The fundus and cardia form a digestive chamber while the gastric canal transmits the products of digestion to the duodenum. The chronic ulcer therefore is found on the lesser curvature on the gastric walls adjacent to it in the pyloric antrum and the duodenum as far down as the ampulla of Vater. After a gastrojejunostomy the anastomosis and the segment of jejunum concerned come to be included in the gastric pathway.

The term chronic is somewhat misleading in that it applies only to the time factor and the after-effects of the ulceration. The process is not a chronic one in the sense that a tuberculous or syphilitic lesion is chronic for at each recurrence the ulceration is definitely acute but every attack leaves behind it a heritage of fibrosis and induration.

From the clinical aspect the term will suffice but it is better to bring it into line with pathological truth by adopting the name 'chronic progressive or chronic indurated, ulcer'

Its appearance is typical, as shown in the accompanying section (Fig 308). The ulcer is oval in shape with its long axis at right angles to the lesser curvature. The proximal (oesophageal) rim is overhanging and undermined, and the distal (pyloric) edge is a gradual slope up from the floor. Almost every ulcer shows evidence of healing occurring simultaneously with ulceration the former taking place along the



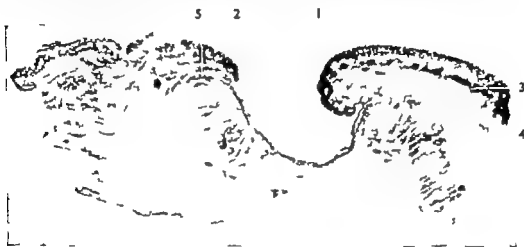

FIG 308

A low power photomicrograph of a chronic progressive peptic ulcer

1 the overhanging proximal edge; 2, the sloping distal edge; 3, the muscularis mucosae; 4, the muscle coat; and 5 the point at which muscularis mucosae and muscle coat unite.

sloping distal edge and the latter progressing under the overhanging proximal rim. Four histological characteristics of a chronic progressive ulcer are described. They are —

- (a) Complete destruction of the muscle coat in the centre of the ulcer
- (b) Dense fibrosis in the base
- (c) Fusion of the muscularis mucosae with the muscular coat at the margin of the ulcer and
- (d) Presence of endarteritis obliterans in the vessels around

The old teaching that the chronic ulcer was 'terraced' was based on post-mortem specimens and is occasionally seen in the early stage of an acute exacerbation of the ulceration apart from this terracing does not occur

The complications of peptic ulceration are accounted for by its healing progression and induration. The periods of remission of symptoms correspond to the healing of the ulcer. Penetration, perforation and hæmorrhage result from progression and stenosis and hour-glass stomach from fibrosis.

### THE UNCOMPLICATED GASTRIC ULCER

These ulcers are slightly more common in men than women the chronic progressive ulcers being definitely so in the proportion of 45 : 1. But the acute ulcers being more common in women the difference nearly balances the incidence in the sexes.

**Acute Erosions and Acute Ulcers** are commonly seen in young women of the chlorotic type but they attack both sexes at any age particularly between 20 and 45 years. They heal so rapidly that it is probable they occur in a great number of people without being diagnosed giving short lived attacks of epigastric disturbance popularly termed indigestion. Usually they are recognised because of hæmatemesis which may be severe but rarely fatal. Occasionally an acute perforation may occur.

Their treatment is medical.

### CHRONIC PROGRESSIVE GASTRIC ULCER

This is seen more commonly in men between the ages of 30 and 55 years but it is not confined within these limits e.g. the author has recently operated on a boy of 18 and on three men of 71, 72 and 75 respectively. The age incidence in women is somewhat earlier. They occur in the pyloric antrum on the lesser curvature and on the posterior wall in that order of frequency.

**Symptoms**—The clinical picture is so characteristic that a high proportion can be diagnosed on the history alone. It consists of periodic attacks of pain after food. The intervals between the attacks may last as long as a year during which the patient is perfectly well and unconscious of any gastric trouble. As time goes on the intervals tend to get shorter and the attacks last longer. This periodicity is of the utmost importance in the diagnosis of peptic ulceration and is due to the healing of the ulcer in the intervals of activity. Each attack lasts about three to five weeks. During the attacks the chief symptom is pain, which in each individual patient bears a constant relation to food. It varies between half an hour to two hours after a meal and is dependent on the position of the ulcer the nearer the ulcer is to the pylorus the longer the delay in onset. The severity of the pain varies considerably and is not constant in the same individual. It is described as being in the epigastrium on one or other side of the midline and may be referred to the back in the region of the inferior angle of either scapula. Vomiting is not a common symptom, but when present has the effect of relieving the pain immediately. Constipation is usually present and a definite loss of weight accompanies each attack. Patients quickly learn that certain foods increase the pain and confine themselves to fish, milk and eggs without ever having seen a doctor. Haemorrhage in the form of a recognisable hæmatemesis is not a symptom but rather a complication of gastric ulceration although small quantities of occult blood in the stools will be found in all cases. After a prolonged history most ulcers lose their intervals of remission and this implies that they have

become adherent to an adjacent viscus or rarely have undergone a carcinomatous change

*Treatment*—The treatment of the uncomplicated gastric ulcer is medical. Efficient medical treatment entails rest in bed for four to six weeks and aims at the following objectives—

- 1 Avoidance of stimulation of gastric secretion
- 2 Neutralisation of such acid as is secreted.
- 3 Prevention of pyloric spasm
- 4 Protection of the healing mucous membrane from trauma
- 5 Provision of sufficient nutrition.

Full details will be found in textbooks of medicine

The indications for operation are the failure of adequate medical treatment and the presence of any complication (see below)

The surgical treatment of gastric ulcer has undergone many changes in the past thirty years. The poor results following gastro-enterostomy have led to more radical measures and at the present time it is generally agreed that a partial gastrectomy holds out the best promise of lasting cure. The position of vagotomy is not so clear, some surgeons believing the division of both vagus nerves to be an important additional factor in securing good results. Others feel that it is better reserved for complicated cases (p. 645)

### THE COMPLICATIONS OF GASTRIC ULCERATION

These are in order of their frequency (1) perigastric adhesions (2) penetration, (3) perforation, (4) hæmorrhage (5) pyloric stenosis (6) hour-glass stomach, and (7) malignant change

*Perigastric Adhesions* are seen sooner or later in all chronic progressive ulcers and are due to a localised peritonitis. They are the first stage in the process that will end in penetration.

*Penetration*.—The ulcer having become adherent to the pancreas liver anterior abdominal wall or other adjacent structure into which the ulceration finally spreads leads to impairment of the motility mobility and function of the stomach and makes any chance of healing remote. Pyloric and lesser curve ulcers frequently penetrate the pancreas which then forms the floor. The symptoms are those of a gastric ulcer which has lost its periods of remission the typical dyspepsia becoming continuous.

*Acute Perforation*.—When the ulceration is very acute the peritoneum is eroded before any localising peritonitis can occur. The size of the perforation varies from a pinhole to 1 in. in diameter but rarely exceeds  $\frac{1}{2}$  in. (Fig. 300). There is some induration around the opening and a considerable area of the stomach wall surrounding it is oedematous and inflamed. The vast majority will be found on the anterior surface of the pyloric region but an occasional example will be seen on the lesser curvature or on the posterior wall. Two simultaneous perforations have been recorded but are very rare. Perforation occurs in both sexes and at any age.



*Symptoms*—The previous history will usually be typical of periodic attacks of ulcer pain but if the ulcer is an acute one there will be a very short history and some patients will deny any previous indigestion. The clinical picture is divided into three stages—

1 PERITONEAL IRRITATION OR PERITONISM—There is a sudden onset of agonising pain in the epigastrium spreading rapidly over the upper half of the abdomen and later affecting the lower half possibly more markedly on one side than on the other. There is an initial attack of vomiting. Within a few minutes the patient becomes collapsed the face is white and drawn the forehead covered with a



FIG. 300

An acute perforated gastric ulcer

cold clammy sweat and the temperature falls below normal. The pulse rate remains steady or more probably becomes slow but never gets rapid in this stage. Usually patients lie quite still on their backs or sides, but occasionally will be found sitting up with bent knees and hips and their arms clasped across the abdomen. It is characteristic that they answer questions rather resentfully and many use the same words.

Oh! can't you do something to take away this pain! On examination the abdominal muscles are absolutely rigid, the abdominal wall does not move with respiration and there

is generalised tenderness which is most marked in the epigastrium. Breathing is in short sharp snatches.

2 THE STAGE OF APPARENT RECOVERY—After a period of two to four hours the pain becomes less severe and the physical signs less obvious. In some cases the pain and all the signs disappear and the patient may be asleep when the doctor arrives to see him. This stage is likely to prove most misleading and its existence must never be forgotten. The previous history and that of the sudden acute attack with collapse should suffice to arouse suspicion and a careful examination will reveal some localised tenderness on deep palpation, and by this time the pulse rate is rising.

3 PERITONITIS—The pain returns and slowly increases in its intensity. The patient's general condition deteriorates quickly the face is shrunken, drawn and pale and the pulse rate and temperature are rising steadily. Examination reveals tenderness and rigidity particularly above the umbilicus and later paralytic ileus sets in and abdominal distension and persistent vomiting become marked features of the case.

*Prognosis*—The recovery rate depends on the time which is allowed to elapse between perforation and suture on the size of the perforation

and the degree of soiling of the peritoneum. Not only does the mortality depend on these factors but so does the smoothness of the convalescence. The aim of the medical attendant is to arrange for operative treatment at the earliest opportunity.

*Treatment*—This consists in a midline or right paramedian incision above the umbilicus, the identification of the ulcer, its closure by two rows of Lambert's sutures and the careful cleansing of the peritoneal cavity. The necessity for drainage depends entirely upon the degree of peritoneal soiling and not on the time since perforation. If the opening is large and the stomach full at the time extensive soiling occurs at once but a pinhole opening may need no drainage after twelve hours. In the presence of grave soiling a tube is placed in Douglas pouch through a stab incision above the pubes and possibly a drain to the ulcer area. An occasional ulcer will be encountered whose walls are so indurated and so surrounded by oedema that closure is impossible. It will be treated by putting a tube down to the opening and either stitching omentum over or packing gauze around it to localise the leakage. A gastrojejunostomy should never be performed, unless the closure of the perforation has occluded the pylorus and this occurs in less than 0.5 per cent of cases.

A great many ulcers heal after perforation but it must be recognised that operation is only a preliminary—however essential—to medical treatment. The permanent cures would be increased in number if this were more generally carried out.

*Subacute Perforation.*—The leaking ulcer is one in which the perforation is small, and only a small quantity of gastric contents escapes. The symptoms are less severe than in the acute cases and they clear up within a few hours. In this case the ulcer has become sealed off by a plug of omentum or by adhesions and there are no further symptoms but after some hours further leakage and another attack of pain may occur. There is no general peritoneal involvement and the signs are limited to the epigastrium. In some cases a local abscess may follow. If the condition recurs the abdomen should be opened and the ulcer closed.

*Hæmorrhage.*—Hæmorrhage from a gastric ulcer may be either —

- 1 Very slight requiring special tests for its detection
- 2 Moderate with small recurrent amounts insufficient to demand treatment for the actual bleeding or
- 3 Severe being either rapidly fatal or presenting a condition of grave emergency

The first type is present in most active ulcers and has no special significance, the second indicates that treatment is urgently needed for the ulcer rather than for the hæmorrhage and in the third group the severity of the bleeding outweighs all other considerations. Severe hæmatemesis occurs in many conditions other than ulcer e.g. in certain grave anæmias, in cirrhosis of the liver and in toxic and septic states. As a complication of peptic ulceration it is seen in two different types of patient, the anæmic young woman with one or many acute erosions or ulcers and the patient usually male with a chronic progressive

*Symptoms*—The previous history will usually be typical of periodic attacks of ulcer pain but if the ulcer is an acute one there will be a very short history and some patients will deny any previous indigestion. The clinical picture is divided into three stages —

1 **PERITONEAL IRRITATION OR PERITONISM**—There is a sudden onset of agonising pain in the epigastrium spreading rapidly over the upper half of the abdomen and later affecting the lower half possibly more markedly on one side than on the other. There is an initial attack of vomiting. Within a few minutes the patient becomes collapsed the face is white and drawn the forehead covered with a



FIG 309

An acute perforated gastric ulcer

cold clammy sweat and the temperature falls below normal. The pulse rate remains steady or more probably becomes slow but never gets rapid in this stage. Usually patients lie quite still on their backs or sides but occasionally will be found sitting up with bent knees and hips and their arms clasped across the abdomen. It is characteristic that they answer questions rather resentfully and many use the same words.

Oh! can't you do something to take away this pain! On examination the abdominal muscles are absolutely rigid the abdominal wall does not move with respiration and there

is generalised tenderness which is most marked in the epigastrium. Breathing is in short sharp snatches.

2 **THE STAGE OF APPARENT RECOVERY**—After a period of two to four hours the pain becomes less severe and the physical signs less obvious. In some cases the pain and all the signs disappear and the patient may be asleep when the doctor arrives to see him. This stage is likely to prove most misleading and its existence must never be forgotten. The previous history and that of the sudden acute attack with collapse should suffice to arouse suspicion and a careful examination will reveal some localised tenderness on deep palpation, and by this time the pulse rate is rising.

3 **PERITONITIS**—The pain returns and slowly increases in its intensity. The patient's general condition deteriorates quickly the face is shrunken drawn and pale and the pulse rate and temperature are rising steadily. Examination reveals tenderness and rigidity particularly above the umbilicus and later paralytic ileus sets in and abdominal distension and persistent vomiting become marked features of the case.

*Prognosis*—The recovery rate depends on the time which is allowed to elapse between perforation and suture on the size of the perforation

and the degree of soiling of the peritoneum. Not only does the mortality depend on these factors but so does the smoothness of the convalescence. The aim of the medical attendant is to arrange for operative treatment at the earliest opportunity.

*Treatment*—This consists in a midline or right paramedian incision above the umbilicus, the identification of the ulcer, its closure by two rows of Lambert's sutures and the careful cleansing of the peritoneal cavity. The necessity for drainage depends entirely upon the degree of peritoneal soiling, and not on the time since perforation. If the opening is large and the stomach full at the time extensive soiling occurs at once but a pinhole opening may need no drainage after twelve hours. In the presence of grave soiling a tube is placed in Douglas pouch through a stab incision above the pubes and possibly a drain to the ulcer area. An occasional ulcer will be encountered whose walls are so indurated and so surrounded by oedema that closure is impossible. It will be treated by putting a tube down to the opening and either stitching omentum over or packing gauze around it to localise the leakage. A gastrojejunostomy should never be performed unless the closure of the perforation has occluded the pylorus and this occurs in less than 0.5 per cent of cases.

A great many ulcers heal after perforation, but it must be recognised that operation is only a preliminary—however essential—to medical treatment. The permanent cures would be increased in number if this were more generally carried out.

*Subacute Perforation*.—The leaking ulcer is one in which the perforation is small, and only a small quantity of gastric contents escapes. The symptoms are less severe than in the acute cases and they clear up within a few hours. In this case the ulcer has become sealed off by a plug of omentum or by adhesions and there are no further symptoms but after some hours further leakage and another attack of pain may occur. There is no general peritoneal involvement and the signs are limited to the epigastrium. In some cases a local abscess may follow. If the condition recurs the abdomen should be opened and the ulcer closed.

*Hæmorrhage*.—Hæmorrhage from a gastric ulcer may be either —

- 1 Very slight requiring special tests for its detection
- 2 Moderate with small recurrent amounts insufficient to demand treatment for the actual bleeding or
- 3 Severe being either rapidly fatal or presenting a condition of grave emergency

The first type is present in most active ulcers and has no special significance. The second indicates that treatment is urgently needed for the ulcer rather than for the hæmorrhage and in the third group the severity of the bleeding outweighs all other considerations. Severe hæmatemesis occurs in many conditions other than ulcer e.g. in certain grave anæmias, in cirrhosis of the liver and in toxic and septic states. As a complication of peptic ulceration it is seen in two different types of patient: the anæmic young woman with one or many acute erosions or ulcers and the patient usually male with a chronic progressive

ulcer In these people the ulceration exposes a vessel thin and softens its wall so that a small aneurysm forms and finally bursts (Fig 310) If the vessel affected is the splenic artery or another of comparable size a fatal result is a matter of minutes only but in the smaller arteries and veins bleeding continues until the fall of blood pressure allows a clot to form and seal the opening A further hæmorrhage may occur when the blood pressure rises to normal again and this second hæmorrhage may prove fatal

*Symptoms* are a severe hæmatemesis and collapse



FIG 310

A chronic progressive and penetrating ulcer showing the pancreas in its base together with the splenic artery which has been eroded and has ruptured.

*Treatment* is either expectant or operative in either case our outlook has changed in the past five years When due to acute erosion in young women bleeding is rarely fatal and is permanently cured by medical treatment but in chronic ulcer it is an indication that operation will be required in the near future

**IMMEDIATE TREATMENT** consists in absolute rest in bed preferably in a darkened room The foot of the bed is raised on blocks, a radiant heat cradle is placed over the patient and a hypodermic injection of morphia ( $\frac{1}{4}$  gr) and atropine ( $\frac{1}{16}$  gr) given No feeding by mouth is allowed for twenty four hours but small pieces of ice may be sucked Blood transfusion in these patients is still a matter of controversy but it can do nothing but good if given by the constant

drip method A rapid full volume transfusion is absolutely contraindicated

**SUBSEQUENT TREATMENT**—Until recently a severely restricted fluid diet was considered essential Meulengracht's technique however has entirely revolutionised treatment He advises giving an abundant diet of puree or sieved foods of great variety and high caloric value which is started within twenty four hours and continued for at least a fortnight Witt's modification to suit the people of this country has received almost universal support

**OPERATIVE TREATMENT**—Immediate operation recommended by Finsterer of Vienna is not generally accepted in this country Operation must follow for every chronic ulcer after successful medical care has tided a patient over the emergency it can then be performed at leisure and without undue anxiety Should a second hæmorrhage occur during treatment a surgeon must be called without delay

Experience has shown that a partial gastrectomy after severe hæmorrhage with a hæmoglobin count as low as 35 to 40 per cent is

not so hazardous as might be imagined. The decision to operate being made a constant drip blood transfusion is started immediately and continued throughout the operation and for twenty four hours afterwards. The results of any less radical procedure are not satisfactory.

**Pyloric Stenosis**—This may be due to peptic ulcer or carcinoma. When associated with ulcer it is due to cicatricial contracture following healing and only rarely to spasm due to an active recurrence in an already partly contracted pylorus. The stomach becomes hypertrophied and dilated to enormous size.

The symptoms are those of an old long-standing ulcer with or without recent dyspepsia, vomiting of large quantities of partially digested and evil-smelling food, rapid loss of weight and con-



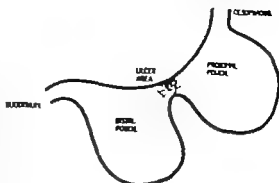

FIG 311

A diagrammatic sketch of an hour-glass stomach.

stipation. The distended stomach can easily be mapped out by percussion; visible peristalsis will probably be present and an X ray photograph shows an enormous stomach and a prolonged delay in emptying.

**Treatment**—If the ulcer has completely healed a posterior gastro-jejunostomy will achieve a permanent cure but if active ulceration is present or if there is any suggestion of a carcinomatous change a partial gastrectomy should be performed.

**Hour-glass Stomach**—The fibrosis in this case is in the body of the stomach and results in the formation of two pouches with a narrow connecting passage (Fig 311). Over 80 per cent occur in women and follow a saddle-shaped ulcer of the lesser curvature which spreads down on both surfaces. When these patients come for advice the ulceration is soundly healed in a certain number.

The symptoms are those of the old ulcer and vomiting but the signs are obscure. The X ray photograph however is conclusive (Fig 312).



FIG 312

An X-ray of a barium meal showing an hour-glass stomach. The proximal and distal pouches are well shown as is a very large lesser curvature ulcer.

There are several operations recommended viz —

- 1 Gastrogastrostomy, which is an anastomosis between the pouches
- Gastrojejunostomy into the proximal pouch
- 3 Gastrojejunostomy into both pouches
- 4 Sleeve-resection
- 5 Partial gastrectomy

The ideal treatment is a partial gastrectomy. If the ulcer is undoubtedly healed a gastrogastrostomy with a wide stoma will suffice.

**Carcinomatous Change in a Gastric Ulcer**—A radical change has come over pathological and surgical opinion on this subject since 1920 up to which time it was accepted that carcinoma commonly arose in chronic progressive ulcers. A great deal of work notably by English pathologists has shown that this view is exaggerated nevertheless a very large number of ulcers are now being removed by partial gastrectomy and examined histologically and it is firmly established that carcinoma does arise in a chronic gastric ulcer though not so frequently as was previously believed. In England 5 per cent. is sometimes stated as a reasonable figure in truth 0.5 per cent. is probably nearer the mark.

### THE UNCOMPLICATED DUODENAL ULCER

The etiology and pathology of peptic ulceration in general has already been discussed but duodenal ulcers present a few minor differences which will be described here. Both acute and chronic ulcers are found.

**Acute Duodenal Ulcer**—The frequency with which these occur is impossible to estimate. They rarely lead to a fatal result and never call for operative treatment so that there is little material for examination. Such post mortem statistics as are available suggest that the acute ulcer is less common than that in the stomach but there is reason to believe that the truth lies in the opposite direction. It has been customary to dismiss as hyperchlorhydria those cases in which symptoms are suggestive of but less severe than chronic progressive duodenal ulceration and it is precisely this type of patient who probably has an acute ulcer incapable of exact diagnosis. Acute duodenal ulcers are multiple in 50 per cent of cases and coexist with acute gastric ulcers in 25 per cent. They are met with most commonly in men between 20 and 35 years of age but may occur in quite young children. There is considerable clinical evidence that acute sepsis and duodenal ulcers have an etiological relationship and their occurrence as a complication of burns is an example of this. In appearance the acute duodenal ulcer is exactly similar to that in the stomach.

**Symptoms** differ from the typical picture of the chronic duodenal ulcer only in the duration of the attacks and of the intervals of freedom and this difference is so small that it is not always possible on clinical grounds to be sure that an ulcer is still definitely acute.

They occur in young men at times of hard mental work without physical exercise or in men working at high pressure under considerable nervous or emotional stress. A day's relaxation playing golf may cut short an attack and a week's holiday may effect a permanent cure. The pain lasts but a day or two is relieved by food, alkalis and rest and is followed by a short interval of freedom. If these attacks should be allowed to continue the ulcer inevitably becomes chronic.

### CHRONIC PROGRESSIVE DUODENAL ULCER

These are more common than chronic gastric ulcers more frequent in men (8/1) between the ages of 20 and 45 years. They affect all classes of the community but more especially the educated professional class whose work is both arduous and responsible. The first part of the duodenum is the site of 95 per cent the remainder being in that section of the second part proximal to the ampulla of Vater. The majority occur in the anterior wall and are rarely multiple except in the case of contact ulcers (about 10 per cent) one of which has probably been the cause of the other on the opposite wall. The appearance is very similar to that of the chronic gastric ulcers and the histology is identical. Fibrosis is always present but tends to be less extensive.

*Symptoms*—The uncomplicated chronic duodenal ulcer gives so typical a picture that in the great majority a diagnosis can be confidently made on clinical grounds alone. When seen for the first time most patients give a long history beginning with a story of acute ulceration: i.e. short attacks during a period of overwork or strain. After six months or a year the chronic condition is established and the attacks last for three or four weeks and the free intervals for any period up to or even exceeding one year. This periodicity is even more exact and more characteristic than in the chronic gastric ulcer. Some patients notice that the attacks recur in certain seasons of the year and attribute them to sudden changes in temperature.

During the attack pain is the chief and often the only symptom. It varies from being severe to a dull burning ache or to a curious feeling of discomfort combined with depression. It is felt in the epigastrium, sometimes on the right side and may be referred to the back or to the right iliac fossa. It is described as coming on either three hours after a meal or some time before the next and is often designated 'hunger pain'. Owing to the shorter intervals between lunch and tea and between tea and dinner the pain may be felt chiefly before luncheon and some hours after dinner and it is characteristic that patients are wakened up by it about 2 A.M. The pain is immediately removed by food, and many patients quickly learn to have a glass of milk and biscuits beside them on going to sleep and to have something in the middle of the morning. Vomiting is seldom seen unless there is obstruction. The appetite is not diminished but rather is it increased and for this reason there is no loss of weight. Constipation may be present and many patients complain of an unpleasant taste in the mouth. During the free intervals there is complete absence of all



symptoms and patients comment on their fitness. Haemorrhage in the form of occult blood in the stools is present in every duodenal ulcer but a large haemorrhage appearing as a haematemesis or as a large melena stool is not common and should be regarded as a complication and not as a symptom.

*Examination*—Palpation will reveal localised tenderness over the position of the first part of the duodenum and there may be sectional rigidity of the upper right rectus muscle. The fractional test meal shows increase in free HCl and total acidity in over 75 per cent of cases, and is of more useful diagnostic significance than in gastric ulcer. A barium meal will usually clinch the diagnosis a persistent deformity of the duodenal cap being direct evidence.

*Treatment*—Medical treatment results in a rapid and permanent cure of the acute ulcers, and while the chronic ulcer remains free of complications it will hold out a fair prospect of cure but relapses are more frequent than in gastric ulcer. The indications for operation are—

- 1 Relapse after efficient medical treatment
- 2 Any complication
- 3 If the patient has had a history of three years and over

Operative treatment includes two alternatives either a posterior gastrojejunostomy or some form of partial gastrectomy. The results of the former are so poor and fraught with so many serious after effects that few surgeons practise it to-day. A partial gastrectomy would appear to be a very drastic procedure for a duodenal lesion but it must be remembered that any operation is probably useless unless it removes such a portion of the acid-secreting mucous membrane as will permanently relieve the patient of any risk of hyperchlorhydria. It cannot be denied that the treatment of duodenal ulcer is still giving rise to doubt and anxiety among those physicians and surgeons who think deeply of the underlying problems (see p. 634). Suffice it to say that at the time of writing no operation should be advised until there is sound evidence that the ulcer is no longer an uncomplicated one.

### THE COMPLICATIONS OF DUODENAL ULCER

These are—

- 1 Penetration
- 2 Perforation
- 3 Haemorrhage
- 4 Duodenopyloric stenosis

Penetration occurs less frequently than in gastric ulcer but ulcers on the posterior and inferior walls of the first part and on the internal wall of the second part erode the pancreas. Neglected ulcers of the anterior and superior walls may penetrate the liver. In such cases the characteristic intervals of freedom disappear from the history and hunger pain becomes permanently established. Simple gastrojejunostomy will fail to cure this condition and more radical treatment is needed. It is fortunate that more accurate diagnosis and earlier

operation have reduced the incidence of this complication very considerably (Fig 313)

**Perforation.**—The duodenal ulcers which perforate are always chronic ones in a stage of acute recrudescence and they are situated on the anterior surface close to the pylorus. The clinical picture is almost identical with that of the perforated gastric ulcer the same stages of peritoniam, apparent recovery and peritonitis being present. The previous history of indigestion will be different and the tenderness and rigidity more strictly limited to the right side of the abdomen. Treatment consists in immediate laparotomy identification and suture of the ulcer a proper peritoneal toilet and closure of the wound with or without drainage as each individual case demands. A gastrojejunostomy should not be performed.



FIG. 313

An unusually large duodenal ulcer penetrating the pancreas.

**Hæmorrhage.**—Bleeding is usually a late complication. It is true that some patients maintain that they have had no previous symptoms although they will probably have had a vague discomfort to which they have paid no attention but as a general rule there is a typical long-standing history. Bleeding varies from a slight ooze which can be detected only by tests for occult blood in the stools to a profuse hæmorrhage endangering life. The large amounts are usually passed on into the bowel and appear as mælena but occasionally there will be a hæmatemesis. The following case illustrates the clinical picture.

A senior official in a big office having charge of rooms on three floors of the building was accustomed to run up the stairs three times each morning as a form of exercise. One morning he reached the top stair on the first occasion out of breath and feeling shaky on the second occasion he could only walk and arrived at the top feeling faint and on the third occasion he sank into a chair on the first floor exhausted. He returned to his home where a few hours later he passed a stool containing a profuse amount of blood.

Bleeding in a duodenal ulcer is of the most serious significance large arteries in contact with the thin walled duodenum being easily accessible to the ulcer. The immediate emergency is met by the same treatment as for hæmorrhage from a gastric ulcer i.e. absolute rest and medical measures. Duodenal bleeding is an indication that an operation for the ulcer has become a matter of some urgency. The patient's general condition and resistance should be improved as quickly as possible to render him fit to withstand operation. A partial gastrectomy should be performed. If a second hæmorrhage should occur an immediate operation and a blood transfusion are carried out.

**Duodenopyloric Stenosis.**—The fibrosis following an ulcer of the duodenum is usually so closely adjacent to the pylorus that pyloric stenosis follows but in some cases the contraction is purely duodenal. The symptoms and X-ray findings are similar to those cases following gastric ulcer. The treatment is a simple gastrojejunostomy.

### GASTROJEJUNAL AND JEJUNAL ULCERS

**Rhology**—Gastrojejunostomy for peptic ulceration of the stomach and duodenum is sometimes followed by ulceration on the line of the anastomosis or in the jejunum within 2 in. of that line. It is never seen if the operation has been performed for carcinoma of the stomach and occurs only rarely in the suture line of a partial gastrectomy. It was said to occur in 2 per cent. of all cases but at the present time that figure is unquestionably too high. It is more common in men, presumably because duodenal ulcer is predominantly a male disease. The etiological factors underlying peptic ulceration in general are at work in these conditions but the operation introduces additional factors which may be of significance. Unabsorbable suture material was often found at secondary operations and was thought to cause irritation of the mucous membrane. Walton has suggested that it is easy to fail to obtain coaptation of the mucous membrane at the angle of the anastomosis which is last sutured and thus leaves a gap in the mucosa which is accessible to attack by the gastric juices.

**Pathology**—Gastrojejunal or anastomotic ulcer involves a varying extent of the junction and is about  $\frac{1}{2}$  to  $\frac{1}{4}$  in wide. It is deeply excavated and its histology is typical of peptic ulceration. The induration of the base is most marked and spreads into the transverse mesocolon as a result of which the transverse colon is drawn down towards the anastomosis. If ulceration continues a fistula may be formed between the stomach and colon. Jejunal ulcers are identical in naked-eye and microscopic appearances with the gastric and duodenal ones. They are usually close to the anastomosis and in the efferent loop.

**Symptoms and Signs**—A period of six months to two years usually elapses after operation. The picture suggests in some features duodenal and in others gastric ulceration. The pain comes on two or three hours after food. Vomiting is claimed by Walton to be a frequent and characteristic symptom but this is denied by others. If present it relieves the pain. The position of the pain is typical, being low down near the umbilicus beneath the left rectus muscle and is referred downwards and outwards to the left iliac fossa.

On examination there will be marked tenderness just above and to the left of the umbilicus, that sector of the left rectus muscle may be rigid and a tumour palpable. A barium meal will show that the stomach empties rapidly and in skilled hands the ulcer may be demonstrated.

**Treatment**—This is essentially operative medical treatment being reserved for those patients whose general condition does not permit of an extensive operation. The procedure will entail a resection of

the anastomosis and a partial gastrectomy. If a gastrocolic fistula is present the colon must be dissected free and sutured.

**Complications**—These ulcers may penetrate into the colon or perforate acutely into the peritoneal cavity. The symptoms of the perforation are typical, but the tenderness and rigidity are below the shelf of the transverse mesocolon, and so leave the upper segments of the recti muscles less affected than in perforation of gastric and duodenal ulcers. Treatment consists in exposure and suture of the opening. The symptoms of a gastrocolic fistula are described on page 622.

Anastomotic ulcers upon the suture line after partial gastrectomy are situated at the upper (i.e. lesser curvature) angle and usually penetrate the liver. They cause severe and intractable pain high up in the epigastrium with deep tenderness beneath the left costal margin. Treatment consists in resection of the anastomosis and complete removal of the ulcerated area. This often entails resection of some inches of jejunum with subsequent end-to-end anastomosis and of a further sleeve of the stomach. The operation is completed by a new union of the jejunum and stomach. In very rare instances the ulcer penetrates the left cupola of the diaphragm as a result these patients complain of severe neuralgia in the course of the 6th and 7th intercostal nerves.

A few of these cases are of an intractable type and a second recurrence has been reported. The operation of vagotomy i.e. the division of both vagus nerves has had a certain vogue in this type of patient as well as in other peptic ulcers which resist the usual procedures. Indeed posterior gastrojejunostomy combined with vagotomy is being tried by certain surgeons. It is too early as yet to assess results.

### OTHER DISEASES OF THE DUODENUM

**Duodenal Diverticula** are very rare affecting either the second part around the ampulla or the third part. They are usually symptomless but may give rise either to vague dyspeptic symptoms or to pressure on neighbouring structures e.g. the common bile duct. They are diagnosed only by X rays (Fig. 314) and their treatment consists in removal, which may prove a difficult and hazardous operation.

**Chronic Duodenal Ulcus**.—Wilkie drew the attention of British surgeons to a small group of cases in which the duodenum is greatly distended and in which attacks of vague epigastric discomfort and vomiting formed the clinical picture. In this country it is still regarded as uncommon but the *Lancet* has commented on the apparently high incidence in France. The author has personal knowledge of fifteen cases in each of which the findings closely correspond to Wilkie's description. The case history of one patient illustrates the clinical picture.

A lady of 45 years highly intelligent and far removed from the abdominal neurotic had suffered for many years with periodic attacks of epigastric discomfort and persistent vomiting lasting for ten to fourteen days. She was perfectly well during the intervals but during the attacks she was definitely



to a well padded wooden cross. A subcutaneous saline drip should be instituted. Anaesthesia is obtained by local infiltration of the abdominal wall, preferably reinforced with gas oxygen and minimal ether. As little of the anterior abdominal wall as possible should be exposed. Warmth is essential. The incision is midline (or right paramedian) extending downwards from just below the xiphisternum for 2 to 3 in. towards the umbilicus. A finger hooks up the hypertrophied pylorus which is incised longitudinally through the serous coat only over the extent of the hypertrophied (whitish) muscle. Distally this ends abruptly and an incision carried too far down the duodenum will open the lumen—not a serious contretemps if recognised (by squeezing air through from the stomach). A more common fault is not to extend the incision far enough proximally where the hypertrophied muscle usually extends for some distance up towards the cardiac end. The exposed muscle fibres are then split by the insertion of small blunt forceps until the mucosa pouts through the opening along the whole length of the incision. The stomach is dropped back and the abdomen closed in layers. In careful post-operative routine feeding lies the ultimate success of the operation.

2. For Perforated Gastric Ulcer—The abdomen is opened by a 4 to 5 in. incision either in the midline or right paramedian. Any excess fluid in the peritoneum is sucked out and the perforation identified either by vision or palpation (to expose a posterior perforation the lesser sac must be opened). The portion of the stomach which has perforated is drawn up into the incision and the hole closed either by a purse-string suture (if the surrounding induration permits) or by interrupted or a continuous seromuscular suture. This line should be reinforced by sewing omentum over it—a method which in large chronic ulcers may be the only feasible means of closure.

Drop the stomach back and cleanse the peritoneal cavity as far as and as quickly as possible. If extravasation of stomach contents has been excessive or in old-standing cases with large perforations a suprapubic drain should be inserted. The abdomen is closed in layers.

3. Gastrostomy—The making of a valvular opening into the stomach for feeding purposes in cases of oesophageal obstruction.

The commonly used method is that of Senn. The abdomen is opened through a left rectus muscle-split incision, a portion of anterior stomach wall well up towards the cardia is drawn up into the wound, and a small incision made into the gastric lumen, sufficient to allow the introduction of an 18 English gastric tube (or 10 English soft rubber catheter). This is sewn to the stomach wall, some 2 in. of tube protruding into the lumen. A purse-string suture is inserted  $\frac{1}{2}$  in. from the tube which is pulled tight at the same time as the tube and gastric wall are pushed down into the stomach. A second purse-string suture is similarly introduced and sometimes a third. The effect is aptly described as the 'inverted ink pot' method. Two catgut sutures are then inserted to draw the anterior stomach wall up to the peritoneum and the abdominal wall closed in layers around the tube. An alternative method is that of Witzel in which the tube having been sewn into the stomach lumen is laid obliquely along the anterior surface and the serous coat united over it by interrupted or a continuous suture for a distance of about 3 in. Another fold is then similarly drawn over the first and the stomach sewn to the anterior parietal peritoneum as before.

4. Gastro-enterostomy—This operation of short-circuiting the stomach contents into the jejunum has met with less and less favour during recent years. It is chiefly indicated when gastric obstruction provides the predominant clinical features or when the patient for some reason is not fit to stand the major and more satisfactory operation of gastrectomy.

The anastomosis can be either in front of or behind the transverse colon—the posterior route being preferred. Adhesions between posterior stomach wall and pancreas following penetration of a posterior ulcer may render the anterior route essential. In posterior gastrojejunostomy the abdomen is opened by a right supra umbilical paramedian incision, the omentum and transverse colon withdrawn and turned upwards through a non vascular portion of the transverse mesocolon (i.e. inside the middle colic arterial arcade) an aperture is made into the lesser sac and a portion of posterior stomach wall drawn through it. A clamp is applied to this portion of stomach so as to enclose about 4 in. of the wall in an approximately vertical direction. The duodenojejunal flexure is then identified and a portion of jejunum some 3 to 4 in. from this point is enclosed in a second clamp. The two clamps are then laid side by side towelled off and a seromuscular continuous suture inserted to unite the clamped portions of stomach and jejunum. The lumen of both is then opened for a length of approximately 3 in. and a through-and-through suture unites the mucosal surfaces first on the posterior surface and then on the anterior. The clamps are then loosened any bleeding points undersewn, and the suture line covered by bringing the original seromuscular suture back to its starting point on the anterior surface. The clamps are withdrawn, the edges of the hole in the transverse mesocolon attached to the posterior surface of the stomach just beyond the site of the new stoma—to prevent herniation of the anastomosis and small intestine into the lesser sac—and the abdomen closed in layers.

In the *anterior* method similar steps are followed in the actual anastomosis which however is carried out between the anterior surface of the stomach and a loop of jejunum some 12 to 15 in. long brought round in front of the omentum and transverse colon. This operation must be completed by performing an anastomosis between the afferent and efferent loops of the jejunum.

**5 Gastrectomy**—For peptic ulceration and for most gastric carcinomata a partial gastrectomy is performed some two-thirds of the distal portion of the stomach being removed. For high growths a total gastrectomy may be required with subsequent anastomosis of oesophagus to jejunum.

The methods of performing partial gastrectomy are legion but to-day some variation of the so-called *Polya* method is usually adopted. The abdomen is opened by a long right paramedian incision extending to below the umbilicus. The greater curvature of the stomach is cleared of the gastroduodenal omentum from the first part of the duodenum to well up towards the cardia by clamping and ligaturing the various branches of the gastropiploic and gastroduodenal vessels. The lesser curvature is then similarly dealt with and the stomach divided between clamps, preferably on the distal side of the pylorus. The duodenal stump is then carefully closed by invagination and superimposed seromuscular stitches reinforced if necessary by a covering of omentum.

The covered stomach is then turned over towards the left and the clearing of the lesser and greater curvatures continued to the level at which it is decided section will ultimately be carried out. A length of jejunum is then brought up either anterior to the transverse colon and omentum (or through the transverse mesocolon) and attached by a continuous seromuscular stitch to the posterior stomach wall. The proximal end of the stomach is then clamped off and the remainder removed. The clamp on the proximal end is then removed and an incision made in the contiguous portion of jejunum approximately 3 in. in length. A through-and-through suture then unites the jejunum to the lower (greater curvature) portion of the divided stomach first on the posterior and then on the anterior surfaces.

The portion of stomach above (on the lesser curvature side of) the stoma so formed is sewn up separately with a through-and-through stitch and the whole suture line covered by the returning seromuscular stitch from the lesser to the greater curvature. The fixation of the jejunal loop to the stomach beyond the limits of the stoma, i.e. on the lesser curvature side prevents subsequent kinking when the stomach and intestines are dropped back into the abdominal cavity. The parietes are closed in layers.

6 **Transpleural Gastrectomy**—So difficult is the anastomosis of jejunum to œsophageal stump after abdominal total gastrectomy that carcinoma of the cardiac end is now being approached from above. The 9th left rib is removed and the left pleural cavity opened. An incision is made in the left cupola of the diaphragm from the œsophageal opening outwards. The stomach is freed and removed. The pyloric end is closed and a loop of jejunum brought up and sutured to the œsophagus.

7 **Vagotomy**—The vagus nerves may be approached either from below or above the former being the more usual method. The nerves are identified at the cardiac orifice and divided. In most patients each nerve may consist of more than one trunk at this level and care must be taken to ensure that all branches are severed.

A. E. PORRITT



## CHAPTER XXIX

### THE SMALL AND LARGE INTESTINE

**T**HE surgical anatomy of the stomach and duodenum is described in Chap XXVIII and of the rectum in Chap XXXI. This section deals with the small intestine, caecum and colon.

*Development*—From the embryonic midgut is derived that part of the intestinal canal between the ampulla of Vater and the splenic flexure of the colon, the remaining segment of the large intestine arising from the hindgut. During foetal life the development of the complex intestinal canal from a single loop with its median mesentery takes place in the amniotic sac. As its growth proceeds the intestine is withdrawn into the abdomen and by a process of rotation the normal position of the small and large intestine is obtained. Certain rare malformations in the abdomen are due to this rotation having failed to occur completely. The fœtum in foetal life is connected to the yolk-sac by the vitelline or omphalomesenteric duct which should eventually disappear. Its persistence gives rise to the many variations of Meckel's diverticulum.

*Surgical Anatomy*—The small intestine extends from the duodenojejunal junction to the ileocecal valve and varies between 22 and 24 ft. in length. Its coils are suspended by the mesentery and are freely movable. The large intestine begins with the mobile caecum to which is attached the appendix and then has alternately fixed and mobile sections. The ascending and descending colon lie behind the peritoneum of the posterior abdominal wall, while the transverse and sigmoid colon have each a well marked mesocolon. The large bowel is easily distinguished from the small gut by its sacculations, appendices epiploicae and three longitudinal muscle bundles. The jejunum and the ileum have certain differences which should make their differentiation reasonably easy. In the former the mesenteric arteries have only one arcade of anastomosis and the fat does not reach the border of the intestine so that peritoneal windows may be seen, whereas in the latter there are three, four or even five vascular arcades and the mesenteric fat not only reaches but encroaches on the border of the bowel.

*Vascular Supply and Lymphatic Drainage*—The superior mesenteric artery, being the artery of the midgut, supplies the whole small intestine from the ampulla of Vater onwards, the caecum, appendix and colon as far as the neighbourhood of the splenic flexure. The jejunum and ileum are supplied by the vasa intestinae tenuia, the ileocolic artery dividing into ileocolic, appendicular and right colic branches gives blood to the last 6 in. of the ileum, caecum, appendix and ascending colon as far as the hepatic flexure, whilst the middle colic artery supplies the transverse colon and splenic flexure. Corresponding veins drain blood into the main superior mesenteric vein. The inferior mesenteric artery, the vessel of the hindgut, supplies the remainder of the colon through its left colic, sigmoid and superior haemorrhoidal branches, the venous blood returning to the inferior mesenteric vein. The lymphatic drainage of the small intestine is by the lacteal vessels into the receptaculum chyli via the glands of the mesentery.

The arrangement of glands draining the colon is always constant. Along the concavity or mesocolic border are the paracolic glands both small and numerous grouped around the main branches of the two mesenteric vessels are sets of intermediate colic glands and finally at the origin of the main vessels from the aorta is placed the main or central colic group of glands.

**Methods of Examination.**—The clinical examination of the abdomen combined with the accurate taking of case histories is of the utmost importance and no investigation is complete until a rectal and in the female a vaginal, examination has been made. The feces are examined for the presence of blood obvious and occult pus mucus blood bile pigments, organisms and parasites.

Barium meals, barium enemata and radiographic examinations yield important results and finally the sigmoid colon can be inspected visually by means of the sigmoidoscope.

### CONGENITAL ANOMALIES

**Absence and Atresia.**—Absence of any part of the intestinal canal is confined to the condition known as Imperforate Anus (Chap XXXI p 685). Congenital narrowing may occur at the pylorus in the duodenum small and large intestine either in the form of septa or short lengths of narrowed and indistensible bowel.

**Duplication.**—Parallel duplication is occasionally seen in the small bowel, the additional segment running within the mesentery and opening at one or both ends into the normal bowel. It may give rise to emergency conditions due to obstruction, hæmorrhage or perforation of an ulcer arising in an ectopic island of gastric mucosa.



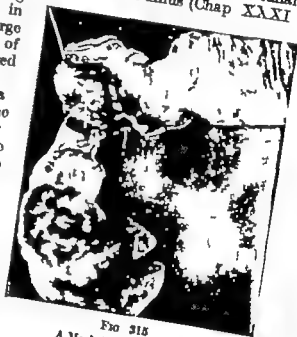

FIG 315

A Meckel's diverticulum.

**Errors in Rotation** in varying degrees are not uncommon, being exemplified by lack of descent of the cæcum which lies in close contact with the liver and the wholly left-sided colon the ascending lying parallel to and closely applied to the descending.

**Exomphalos.**—Very rarely newborn babes are found to have an incomplete fusion of the abdominal wall in the neighbourhood of the umbilicus at the site of which is seen a circular gap to the edges of which is attached a thin transparent membrane leading to the umbilical cord. A bell-shaped sac is thus formed in which can be seen coils of intestine not yet withdrawn into the abdominal cavity.

The treatment is immediate removal of the sac and closure of the gap in the abdominal wall.

**Meckel's Diverticulum.**—The persistence of the omphalo-mesenteric duct may lead to a variety of congenital anomalies the commonest of

which is known as Meckel's diverticulum. This consists of a blind tubular process arising from the antimesenteric border of the ileum about 39 in. from the ileocecal valve in the adult (Fig. 315). It has no mesentery and its blood supply is derived from the gut wall. It is usually about 2 or 3 in. long and its apex may or may not be attached to the umbilicus by a fibrous cord.

If the duct persists in its whole length a fistula will open on the abdominal wall at the umbilicus. This however is exceedingly rare.

The presence of Meckel's diverticulum is not necessarily of any clinical significance but it may be the seat of acute inflammation. It may form the apex of an enteric intussusception or may be directly or indirectly the cause of acute intestinal obstruction. Should it occupy the sac of a hernia the special name of Littre's hernia is applied to it.

**Congenital Idiopathic Dilatation of the Colon (Hirschsprung's Disease).**—This rare condition occurs in children, more frequently in boys than girls. Its cause is not precisely known but it is now believed to be due to spasm of muscles at the recto sigmoid junction resulting from an imperfect functioning of the sympathetic nervous system. As the accompanying X ray photograph (Fig. 316) shows, the colon, particularly the sigmoid

FIG. 316

An X ray of a barium enema showing the enormously dilated colon in Hirschsprung's disease.

and descending colon, is enormously distended and the power of voluntary defaecation is lost. Aperients have no effect and the gut can be emptied only by enemata and in the more advanced examples even they may fail to achieve any result. The abdomen becomes greatly distended but remains soft and the passage of a flatus tube allows large quantities of foul-smelling gas to escape with temporary subsidence of the distension. The majority of children die before the age of 12 years from toxæmia or peritonitis but a certain number grow up into adult life with comparatively little deterioration in general health.

Treatment of recent years has been more and more directed to the radical resection of the affected segment of the colon.

#### ERRORS IN FUNCTION

Fæcal Impaction occurs too frequently as a result of prolonged unrelieved constipation and will eventually culminate in so complete

a block that acute intestinal obstruction will follow. A large mass of faeces collects in the sigmoid colon and upper part of the rectum and as fluid is absorbed it becomes more solid and hard. The patient usually a middle-aged woman complains of colicky pain, distension, nausea and constipation for many days. There is a constant desire to go to stool. An attempt is accompanied by great pain and the passage of a small quantity of liquid evil-smelling faeces. Examination reveals a hard mass low down in the left side of the abdomen and a finger in the rectum proves the faecal nature of the tumour. It is surprising that the condition is not infrequently seen after operations while a patient is still in bed.

*Treatment* consists in the injection of hot glycerin or olive oil enemata, followed an hour later by a large simple enema. If this fails to produce a result the mass must be broken up into small pieces by the finger or a spoon under general anaesthesia.

A similar condition may occur in the caecum, but obstruction is not so likely to occur and the soft putty like mass can usually be made to pass on by the use of high colonic lavage combined with oft repeated small doses of Epsom salts.

*Intestinal Stasis*.—Hurst has recently suggested that too much unwarranted importance is attached to chronic constipation and the supposed ill-effects which may arise from it. This is infinitely more true of intestinal stasis. Thirty years ago this was a fashionable complaint and many diseases even chronic mastitis of the female breast, were said to be due to toxæmia derived from the putrefaction of stagnant faecal material. Peritoneal bands and adhesions were described and named (e.g. Lane's first and last kinks) and extensive operations for removing the whole or part of the colon practised. At the present time intestinal stasis is not regarded as a clinical entity and it should be clearly understood that the treatment of constipation is purely medical and that resection of the colon short-circuiting procedures or the division of adhesions is no longer considered justifiable.

*Visceroptosis (Glénard's Disease)*.—It has been shown that the human thorax and abdomen are susceptible of arrangement in several normal types in one of which the costal margin is unduly long the epigastric angle unusually acute and the space between the iliac crest and the last rib very narrow. This type predisposes to general visceroptosis. Pregnancy, prolonged illness, sedentary occupation and lack of muscular exercise all play their part in the slackening of the peritoneal mesenteries and ligaments and the gradual sagging of all or certain viscera. Such ptosis is compatible with normal health and does not necessarily produce symptoms but it may tend to constipation and slight abdominal discomfort. In patients with a neurasthenic background these mild symptoms may become a fixed obsession of the presence of malignant disease and the danger exists that a diagnosis of peptic ulceration, cholecystitis, renal disease or intestinal carcinoma may be made. Still more frequently chronic appendicitis is suggested as the cause and the absence of improvement after appendicectomy leads to an aggravation of the neurosis.

*Treatment*—This condition is a medical and psychological problem. Many operations for suspension or plication of the mesentery, the mesocolon or the bowel itself have enjoyed a brief popularity only to fall into disfavour and it must be recognised that surgery has no part in this condition. The use of abdominal belts is also open to criticism. The object of treatment is to strengthen the abdominal muscles by massage exercises and faradic stimulation, so that they can support the abdominal contents unaided. A belt merely increases the muscular atony and should be ordered only for those patients in whom active restoration treatment is contraindicated.

## INFLAMMATORY DISEASES OF THE INTESTINES

### ENTERITIS

Inflammation of the mucous membrane of the small intestine occurs in both children and adults from either irritation, food poisoning or bacterial invasion. It is therefore of medical interest except in so far as it follows strangulation of the intestine or the improper use of drainage tubes as a result of which a faecal fistula may develop. The symptoms of enteritis are discomfort or griping pain in the abdomen and diarrhoea.

*Treatment* consists in removal of the irritant factor by thorough purgation followed by a bland diet, sedative drugs such as blamuth and opium and the appropriate antibiotic.

### COLITIS

Colitis also comes under the care of the physician rather than the surgeon but in some of its more severe manifestations surgery is invoked to enable medical treatment to be given to better advantage. There are two varieties, namely the mucous or mucomembranous and the ulcerative.

Mucomembranous Colitis is characterised by constipation and the passage of mucus in the stools. There is no real evidence of a true inflammatory process in the mucous membrane of the colon as there is in the ulcerative form. It affects women rather than men and particularly those of good social and financial position, in whom there is a marked neurotic element. The symptoms are mild abdominal pain, obstinate constipation and the passage of mucus which will appear either as a shapeless lump or in a long strip suggestive in appearance of a tapeworm and in some severe cases an almost complete cast of the colon may be voided.

*Treatment* is medical.

Ulcerative Colitis is a much more serious condition. Although no causal organism has been isolated, the pathology suggests a relationship with that group of organisms concerned with bacillary dysentery. Ulcers form in the mucous membrane and may coalesce so that large areas of the bowel are denuded of their lining membrane but the muscle is unaffected and perforation does not occur (Fig. 317).

**Symptoms**—After a gradual onset diarrhoea appears as the most prominent symptom and is characterised by the passage of blood mucus and pus. In the severe cases there is a mild pyrexia and the patient may pass as many as twelve motions a day. The loss of blood may be such that a secondary anaemia results. The disease is most intractable and is subject to remissions and exacerbations.

**Diagnosis** is confirmed by the bright red ulcerated mucous membrane as seen through the sigmoidoscope. Carcinoma and specific forms of colitis such as amoebic and bacillary dysentery must be excluded before treatment is commenced.

**Treatment**—In early stages this is purely medical. Later there are two surgical procedures available either a terminal ileostomy or a total colectomy. The latter is the treatment of choice in very severe fulminating cases in which A.C.H. sometimes produces a dramatic improvement and gives so severe an operation a reasonable chance of success.

### DYSENTERY

**Amoebic Dysentery** is due to the *Entamoeba histolytica* which affects the colon only stopping abruptly at the ileocaecal valve. Its clinical picture, diagnosis and treatment should be studied in textbooks of medicine. Its surgical manifestations are local in the bowel itself including perforation in very acute cases, tumour formation and fibrous stricture as a late sequela and metastatic in the liver where an amoebic or solitary abscess may form (p. 730).

**Bacillary Dysentery** includes several types due to either Shiga's bacillus or one of the five strains of Flexner's bacillus. Its surgical manifestations are not common but a non-suppurative arthritis particularly in the knee is a well recognised complication.



FIG. 31  
Ulcerative colitis.

### TYPHOID

Enteric fever includes typhoid and paratyphoid A and B infections of which the first is by far the most serious. Both sexes and all ages are liable to the disease but the years between 10 and 35 are most commonly attacked. It is conveyed by contaminated food water and milk supplies or by certain solids watercress having recently gained a sinister reputation.

**Pathology**—The *B. typhosus* chiefly attacks the ileum and the Peyer's patches bear the brunt of the infection (Fig. 31A). These go

*Treatment*—This condition is a medical and psychological problem. Many operations for suspension or plication of the mesentery the mesocolon or the bowel itself have enjoyed a brief popularity only to fall into disfavour and it must be recognised that surgery has no part in this condition. The use of abdominal belts is also open to criticism. The object of treatment is to strengthen the abdominal muscles by massage exercises and faradic stimulation so that they can support the abdominal contents unaided. A belt merely increases the muscular atony and should be ordered only for those patients in whom active restoration treatment is contraindicated.

## INFLAMMATORY DISEASES OF THE INTESTINES

### ENTERITIS

Inflammation of the mucous membrane of the small intestine occurs in both children and adults from either irritation food poisoning or bacterial invasion. It is therefore of medical interest except in so far as it follows strangulation of the intestine or the improper use of drainage tubes as a result of which a faecal fistula may develop. The symptoms of enteritis are discomfort or griping pain in the abdomen and diarrhoea.

*Treatment* consists in removal of the irritant factor by thorough purgation followed by a bland diet sedative drugs such as bismuth and opium and the appropriate antibiotic.

### COLITIS

Colitis also comes under the care of the physician rather than the surgeon but in some of its more severe manifestations surgery is invoked to enable medical treatment to be given to better advantage. There are two varieties namely the mucous or mucomembranous and the ulcerative.

**Mucomembranous Colitis** is characterised by constipation and the passage of mucus in the stools. There is no real evidence of a true inflammatory process in the mucous membrane of the colon as there is in the ulcerative form. It affects women rather than men and particularly those of good social and financial position in whom there is a marked neurotic element. The symptoms are mild abdominal pain obstinate constipation and the passage of mucus which will appear either as a shapeless lump or in a long strip suggestive in appearance of a tapeworm, and in some severe cases an almost complete cast of the colon may be voided.

*Treatment* is medical.

**Ulcerative Colitis** is a much more serious condition. Although no causal organism has been isolated the pathology suggests a relationship with that group of organisms concerned with bacillary dysentery. Ulcers form in the mucous membrane and may coalesce so that large areas of the bowel are denuded of their lining membrane but the muscle is unaffected and perforation does not occur (Fig 31").

*Symptoms*—After a gradual onset diarrhoea appears as the most prominent symptom and is characterised by the passage of blood, mucus and pus. In the severe cases there is a mild pyrexia, and the patient may pass as many as twelve motions a day. The loss of blood may be such that a secondary anaemia results. The disease is most intractable and is subject to remissions and exacerbations.

*Diagnosis* is confirmed by the bright red ulcerated mucous membrane as seen through the sigmoidoscope. Carcinoma and specific forms of colitis such as amoebic and bacillary dysentery must be excluded before treatment is commenced.

*Treatment*—In early stages this is purely medical. Later there are two surgical procedures available either a terminal ileostomy or a total colectomy. The latter is the treatment of choice in very severe fulminating cases in which A.C.T.H. sometimes produces a dramatic improvement and gives so severe an operation a reasonable chance of success.

### DYSENTERY

Amoebic Dysentery is due to the *Entamoeba histolytica* which affects the colon only stopping abruptly at the ileocaecal valve. Its clinical picture, diagnosis and treatment should be studied in textbooks of medicine. Its surgical manifestations are local in the bowel itself including perforation in very acute cases, tumour formation and fibrous stricture as a late sequela and metastatic in the liver where an amoebic or solitary abscess may form (p. 730).

Bacillary Dysentery includes several types due to either Shiga's bacillus or one of the five strains of Flexner's bacillus. Its surgical manifestations are not common, but a non-suppurative arthritis particularly in the knee is a well recognised complication.



FIG. 317  
Ulcerative colitis.

### TYPHOID

Enteric fever includes typhoid and paratyphoid A and B infections of which the first is by far the most serious. Both sexes and all ages are liable to the disease but the years between 10 and 35 are most commonly attacked. It is conveyed by contaminated food, water and milk supplies or by certain solids watercress having recently gained a sinister reputation.

*Pathology*—The *B. typhosus* chiefly attacks the ileum and the Peyer's patches bear the brunt of the infection (Fig. 318). These go



*Treatment.*—This condition is a medical and psychological problem. Many operations for suspension or plication of the mesentery the mesocolon or the bowel itself have enjoyed a brief popularity only to fall into disfavour and it must be recognised that surgery has no part in this condition. The use of abdominal belts is also open to criticism. The object of treatment is to strengthen the abdominal muscles by massage exercises and faradio stimulation so that they can support the abdominal contents unaided. A belt merely increases the muscular atony and should be ordered only for those patients in whom active restoration treatment is contraindicated.

## INFLAMMATORY DISEASES OF THE INTESTINES

### ENTERITIS

Inflammation of the mucous membrane of the small intestine occurs in both children and adults from either irritation food poisoning or bacterial invasion. It is therefore of medical interest except in so far as it follows strangulation of the intestine or the improper use of drainage tubes as a result of which a faecal fistula may develop. The symptoms of enteritis are discomfort or gripping pain in the abdomen and diarrhoea.

*Treatment* consists in removal of the irritant factor by thorough purgation followed by a bland diet sedative drugs such as bismuth and opium and the appropriate antibiotic.

### COLITIS

Colitis also comes under the care of the physician rather than the surgeon, but in some of its more severe manifestations surgery is invoked to enable medical treatment to be given to better advantage. There are two varieties namely the mucous or mucomembranous and the ulcerative.

*Mucomembranous Colitis* is characterised by constipation and the passage of mucus in the stools. There is no real evidence of a true inflammatory process in the mucous membrane of the colon as there is in the ulcerative form. It affects women rather than men and particularly those of good social and financial position in whom there is a marked neurotic element. The symptoms are mild abdominal pain, obstinate constipation and the passage of mucus which will appear either as a shapeless lump or in a long strip suggestive in appearance of a tapeworm, and in some severe cases an almost complete cast of the colon may be voided.

*Treatment* is medical.

*Ulcerative Colitis* is a much more serious condition. Although no causal organism has been isolated the pathology suggests a relationship with that group of organisms concerned with bacillary dysentery. Ulcers form in the mucous membrane and may coalesce so that large areas of the bowel are denuded of their lining membrane but the muscle is unaffected and perforation does not occur (Fig 317).

1 Tuberculous Ulceration affects both ileum and colon. The ulcers are frequently multiple and are most numerous in the ileo-caecal region. They result from the ingestion of tubercle bacilli either in swallowed sputum or infected foodstuffs especially milk. They exhibit the usual characteristics of the chronic tuberculous ulcer with thin pale undermined edges. Starting in a Peyer's patch or lymphoid follicle they spread round the circumference



FIG 319

Tuberculous ulceration of ileum. Circumferential spread of ulceration is well shown.



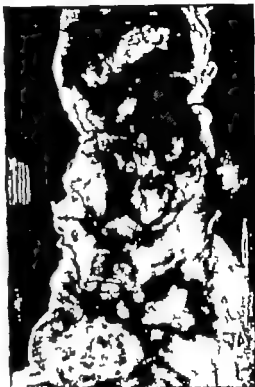

FIG 320

Tuberculous ulceration of the colon.

of the bowel by following the lymphatic vessels. They are thus placed at right angles to the long axis of the bowel (compare typhoid) and the fibrosis which follows their repair tends to form a fibrous stricture so that at a later date symptoms of chronic intestinal obstruction may be expected (Figs 319 and 320).

**Symptoms**—The clinical picture is indefinite unless the ulceration is extensive when diarrhoea with loose watery stools occurs without the presence of blood or mucus.

**Treatment** is purely medical until complications arise.

**Complications**—Perforation with localised abscess formation which may be either cold or secondarily infected with bowel organisms may be seen or obstruction from a fibrous stricture or from matting together of contiguous coils may occur and a faecal fistula would follow the spontaneous rupture of a cold abscess through the abdominal wall. These complications are fortunately rare.

through a series of changes namely inflammation sloughing ulceration granulation and repair. When the sloughs separate severe hæmorrhage or perforation may occur. The ulcers are elliptical having their long diameter in the long axis of the intestine. The paratyphoid infections differ only in that they affect the ascending colon as well as the ileum.

*Diagnosis* is made by blood culture and by the Widal agglutination test.

The symptoms and treatment should be studied in textbooks of medicine.

*Surgical Complications* — 1. **HÆMORRHAGE** of a severe nature may occur though infrequently during the third week, and may be so copious as to necessitate a transfusion.

2. **PERFORATION** also occurs during the third week and is usually seen in the more severe cases though it may affect patients during a recrudescence. The symptoms are a sudden onset of abdominal pain, shock, occasionally a rigor and tenderness and rigidity especially in the right iliac fossa.

These two complications occur at the time of the separation of the sloughs.

*Treatment* is immediate laparotomy and suture.

3. **PHLEBITIS** of the femoral vein with thrombosis is the most frequent complication but does not occur until the patient has safely arrived at the early stage of convalescence. It may result in a permanently swollen leg with an impaired venous circulation.

4. **TYPHOID OSTITIS** is not uncommon. It is described in Chap XLVII.

5. **ACUTE SUPPURATIVE PAROTITIS** acute non suppurative orchitis and otitis media are all rare sequelæ.



FIG 318

Typhoid ulceration of the ileum showing how the infection affects chiefly the Peyer's patches.

## TUBERCULOUS INFECTION OF THE INTESTINE

Although it is easy to describe the tuberculous affections in the abdomen separately the clinical picture cannot be arranged so neatly in separate entities for the intestinal lymphatic and peritoneal lesions tend to coexist in varying degrees. The intestinal manifestations do sometimes, however occur without marked involvement either of the peritoneum or the lymph glands.

1 **Tuberculous Ulceration** affects both ileum and colon. The ulcers are frequently multiple and are most numerous in the ileo-caecal region. They result from the ingestion of tubercle bacilli either in swallowed sputum or infected foodstuffs especially milk. They exhibit the usual characteristics of the chronic tuberculous ulcer with thin pale undermined edges. Starting in a Peyer's patch or lymphoid follicle they spread round the circumference



FIG 319

Tuberculous ulceration of ileum. Circumferential spread of ulceration is well shown.



FIG 320

Tuberculous ulceration of the colon.

of the bowel by following the lymphatic vessels. They are thus placed at right angles to the long axis of the bowel (compare typhoid) and the fibrosis which follows their repair tends to form a fibrous stricture so that at a later date symptoms of chronic intestinal obstruction may be expected (Figs 319 and 320).

**Symptoms**—The clinical picture is indefinite unless the ulceration is extensive when diarrhoea with loose watery stools occurs without the presence of blood or mucus.

**Treatment** is purely medical until complications arise.

**Complications**—Perforation with localised abscess formation which may be either cold or secondarily infected with bowel organisms may be seen, or obstruction from a fibrous stricture or from matting together of contiguous coils may occur and a faecal fistula would follow the spontaneous rupture of a cold abscess through the abdominal wall. These complications are fortunately rare.

*Treatment* is directed towards the eradication of the infected area if possible or to the relief of the obstruction by a short circuit if adhesions render resection impracticable



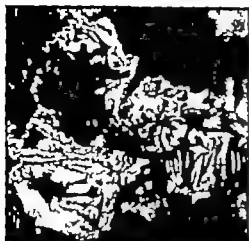

FIG. 321

Ileocecal tuberculosis. The infection will be seen to be more advanced in the caecum than in the ileum.

ulcers and eventually chronic obstruction follows the healing fibrosis

*Symptoms*—(a) In the introductory stage there is a vague, indefinite history of right-sided pain, indigestion, loss of weight and nausea. Some tenderness may be elicited in the right iliac fossa and almost inevitably the diagnosis of chronic appendicitis is made. (b) In the intermediate stage diarrhoea with blood and mucus in the stools alternates with constipation, and on examination a tumour can be felt. The diagnosis of carcinoma of the caecum is certain unless a mild pyrexia and other signs of tuberculosis are present and inspire a bacteriological examination of the faeces. (c) The final stage is one of an established chronic obstruction which is showing signs of becoming acute



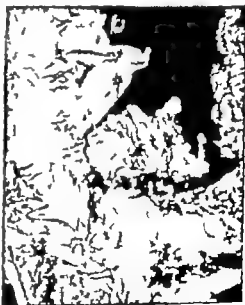

FIG. 322

Regional ileitis in which the inflammatory thickening is chiefly in the terminal ileum.

### REGIONAL ILEITIS

Crohn's disease is an inflammatory condition of the ileum and is now a well-established entity and a large number of cases is on record. It may occur at any time between puberty and old age but the majority of patients are under 40 years. Although originally described as a disease of the terminal

Ileum it is also seen in the upper reaches of the small intestine and in the colon and has been known to spread to the rectum

The bowel is thickened and inflamed in a section between 11 and 6 ft long the mucous membrane is swollen and ulcerated and small localised abscesses may be present in the submucous and muscular coats (Fig 322) It is character

istic of this disease for an abscess to form at the margin of the gut within the leaves of the mesentery in a recent case this had subsequently perforated into the other lumb of a loop of intestine thus forming an entero-entero anastomosis. The pathology of this condition remains unknown

It varies considerably in severity and presents itself clinically in two forms one closely resembling acute appendicitis and the other producing symptoms of chronic intestinal obstruction.

Treatment is resection of the affected segment of intestine or a short circuit



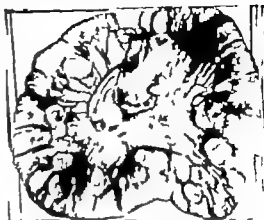

FIG. 323

A coil of ileum with multiple congenital diverticula.

### DIVERTICULITIS

Congenital diverticula are found in the duodenum jejunum ileum (Fig 323) and colon Meckel's diverticulum has been described

(p 651) while the others rarely give symptoms Acquired diverticulosis of the colon is by no means uncommon and may affect the whole large intestine but the sacs are always more numerous in (and sometimes confined to) the sigmoid colon. The term diverticulitis is applied to the clinical condition arising from inflammation in the little sacs and is seen chiefly in the sigmoid

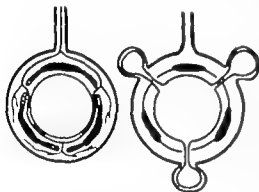

FIG. 324

A diagram of transverse sections of the colon showing the anatomical sites of weakness in the muscle wall and the relation of the diverticular sacs to them.

Diverticulitis occurs more commonly in men who are over 40 years of age fat and habitually constipated. Refer

ence to Fig 324 will show that at two (possibly three) places in a cross-section of the bowel wall there exists a normally weak spot where the blood vessels penetrate the muscular coat. Chronic constipation leads to a rise in intracolonic pressure which is greatly increased during the strain of defecation and at these times little sacs of mucous membrane may be forced through these weak spots frequently finding

their way into the appendices epiploicae. In this way a double (or rarely a treble) row of sacs may be found in a length of the colon. They are devoid of muscle fibres in their walls so that while fecal material can enter them it cannot easily find its way back into the colon. Impaction of faeces may lead to inflammation, and clinically these patients will seek advice either with symptoms of an acute abdominal emergency or for chronic left-sided pain (Fig. 325).

**Acute Diverticulitis** closely resembles acute appendicitis in the left iliac fossa instead of in the right. The nature of the inflammation, its course and complications are similar to appendicitis in almost every respect. A fat constipated, middle-aged patient complains of abdominal pain centred around the umbilicus and may be sick. Later the pain moves to the left iliac fossa where there will be tenderness and after a time rigidity. Again just as the appendix may be lying in the pelvis so may the affected diverticulum be low down in the sigmoid colon near the rectosigmoid junction in which case the symptoms are those of pelvic peritonitis.

**Treatment**—In the pre-abscess stage energetic treatment with sulpha drugs and antibiotics may bring about resolution.

Later treatment is confined to drainage of the abscess. Convalescence is apt to be retarded by recurrence of pain and pyrexia and in such cases a temporary colostomy should be performed.

**Chronic Diverticulitis** is produced by a chronic inflammatory process in a row of diverticula, so that a fibrous reaction is laid down in the wall of a section of bowel which is then thickened and narrowed. These patients will present a vague history of several months duration of slight discomfort with a tendency to attacks of

diarrhoea in which mucus but not blood is passed. This is allied to a gradually increasing constipation which sooner or later must arouse the suspicion of the existence of a carcinoma of the colon. A bimanual examination reveals a hard and tender swelling in the region of the sigmoid colon, and only a barium enema radiographic investigation can establish a true diagnosis (Figs. 326 and 327). In the early stages of diverticulitis before the classical pocketing of barium the affected colon may show a saw tooth pattern.

**Treatment**—In its early stages no operation is needed, but the condition should be treated on the same lines as mucous colitis. A close watch is kept on the patient and if signs of chronic obstruction arise or if the radiographic findings suggest an increase in the size of the infected area or a decrease in its mobility a resection should be performed if adhesions permit. The operative risks in such cases will be greatly diminished if a preliminary colostomy is performed and the bowel drained for six to eight weeks and by the use of sulphamidine.

It is admitted that the treatment of diverticulitis is far from satisfactory and is causing much anxiety. In many patients extension

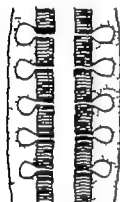

FIG. 325

A diagram of a longitudinal section of the colon with multiple diverticula.

of the inflammatory area in the pelvis into the os innominatum and even into the thigh is reported in spite of a well functioning colostomy. Surgical opinion is veering towards radical resection at an early stage.

**COMPLICATIONS OF DIVERTICULITIS**—1 **Acute Perforation.**—The author has recently seen a lady who was undergoing treatment in a clinic to reduce her weight. While seated on the lavatory seat and straining she was suddenly seized with such violent abdominal pain that she fainted. Later a pelvic peritonitis developed and led to the formation of a large pelvic abscess. A diverticulum had given way suddenly as the direct result of violent straining.



FIG. 326

A barium enema showing the presence of many diverticula in the sigmoid.

*Treatment* consists in drainage and repair of the perforation should this be possible. It is probably wise to perform a colostomy in these cases.

## 2 **Fistula Formation**—

Chronic diverticulitis with mild attacks of perisigmoiditis may lead to adhesions to neighbouring structures the most important of which is the bladder. A slowly progressive penetrating ulceration continues until the bladder is opened and a vesico-colic fistula results (Chap. XXXVI). Irritability of the bladder combined with the passage of bubbles of gas in the urine may be the first indication of the diverticulitis.

*Treatment* is difficult but exceedingly important. The slightest suspicion of bladder involvement demands operation because it is easier to relieve the patient before the fistula has



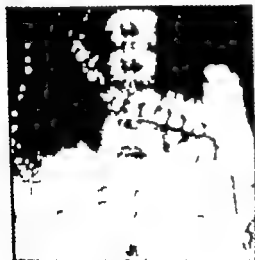

FIG. 327

An X-ray illustrating the persistence of the barium in the little pockets after an evacuation of the lower bowel.

become established. In such cases the bladder must be carefully dissected free and the damaged colon removed if possible failing which a colostomy is performed to prevent further inflammation and to allow subsidence of that already present. Six months later radiography may



reveal so marked an improvement that a resection of the colon may be planned followed by closure of the colostomy.

If a fistula is present the infection of the urinary tract is of paramount importance and all further contaminations of the bladder must be prevented by diverting the faeces by means of a colostomy. At a later date it may be possible to free and repair the bladder.

### FÆCAL FISTULA

A purposely designed colostomy and appendicostomy are examples of intestinal fistulae but they are not included in the clinical definition of a faecal fistula which term implies that the fistulous communication is the result of a congenital defect, disease or injury. These various causes may be classified as follows —

- 1 Congenital fistulae seen at the umbilicus as the result of a persistent omphalo-mesenteric duct.
- 2 Traumatic (a) penetrating wounds in military or civilian practice (b) operative factors including the ill judged retention of drainage tubes and the bursting open of an abdominal incision as the result of sepsis with the involvement of a coil of intestine.
- 3 Necrosis of the bowel wall following acute gangrenous appendicitis, acute perforative diverticulitis, an unrecognised strangulation of a coil of intestine or the presence of foreign bodies such as retained swabs, etc.
- 4 Specific causes such as tuberculosis, actinomycosis and carcinoma.
- 5 The non recognition of a distal obstruction during operation for appendicostomy or intestinal resection and anastomosis.

The fistula has either a long track leading to a deeply placed coil of intestine or no track at all in those cases in which the bowel is directly adherent to the wound. A true faecal fistula can be readily differentiated from an abscess discharging faecal-smelling brown pus by the oral administration of a cachet of methylene blue which will appear on the dressing in the case of a true fistula.

*Treatment* — Fistulae will heal spontaneously provided that there is (1) no distal obstruction, (2) no specific infection of the track and (3) no adherence of the mucous membrane to the skin. Treatment is therefore directed to these factors but in some persistent examples operative closure will be required and will consist in either an extra peritoneal repair or a formal resection of the adherent coil.

### STRICTURE OF THE INTESTINE

Stricture of the intestine is not of common occurrence except for the malignant variety. The following types are found —

- 1 Congenital which have already been described on page 651.
- 2 Infective. Tuberculosis in the small bowel and syphilis and dysentery in the colon may lead to such extensive scarring that a fibrous stricture results.

- 3 Traumatic The constriction line in a strangulated hernia is sometimes so damaged that its repair by oversewing is needed. The resulting scar tissue may contract sufficiently to cause a narrowing of the gut. Faulty technique in intestinal anastomosis may be followed by a stricture at the suture line. Impacted foreign bodies or gall-stones may produce a linear circumferential ulcer the healing of which may lead to stenosis.
- 4 Neoplastic which are discussed below.

A stricture of the small intestine will give rise to the gradual onset of chronic intestinal obstruction whereas in the colon the picture is likely to be more acute.

*Treatment* consists in resection and anastomosis or a short-circuiting operation.

### NEW GROWTHS OF THE INTESTINE

**The Small Intestine.**—*Benign* growths are very rare. The connective tissue tumours are fibroma, myoma, lipoma, fibromyoma, fibrolipoma and angioma. The adenoma is the only epithelial tumour. They all tend to become pedunculated either into the lumen or on the peritoneal surface. The former are likely to act as the apex of an intussusception but apart from this they are unlikely to give symptoms.

*Malignant* growths are also rare except



FIG. 328

Multiple adenomatous polyp of the colon.



FIG. 329

Multiple primary carcinomata of the colon.

that lymphosarcoma is by no means infrequent in the ileocaecal angle. Carcinoma in the form of the *sclirhus stricture* is occasionally seen in the jejunum. Carcinoid tumours are also seen and here they seem to be more definitely malignant than those in the appendix.

**The Large Intestine.**—*Benign* tumours are rare and are similar to those in the small bowel. Multiple adenomatous polypi (Fig 328) are quite common in the lower part of the colon but must not be confused with the polypi of irritative or inflammatory origin. They give rise to pain, diarrhoea, the passage of blood and mucus and secondary anaemia. If the symptoms are sufficiently severe and uncontrolled by irrigation a partial or total resection of the colon must be considered. They are of importance in that they may be the starting points of multiple primary carcinomata of the colon (Fig 329).

### CARCINOMA OF THE COLON

The large intestine is one of the more common situations of cancer affecting both sexes equally.



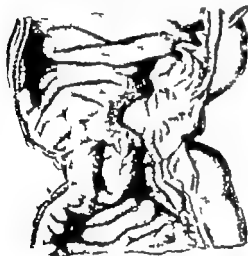

FIG 330

The sclirhus ring carcinoma of the colon.



FIG 331

Large ulcerating and fungating carcinoma of the caecum.

**Naked-eye Appearance**—1 The *Sclirhus Ring Stricture* may occur in any part of the colon except the caecum and is the commonest variety. The growth spreads in the sub mucous coat around the circumference of the bowel. In its external appearance the colon shows little abnormality except that at one point it seems to have had a thick piece of string tied tightly round it but when it is cut longitudinally a narrow growth is seen encroaching on the lumen (Fig 330). Its base is rarely more than one and a half inches broad and there is little evidence of spread either above or below the growth. The gut above bears all the signs of chronic intestinal obstruction, i.e. distension, hypertrophy and colitis with stercoecal ulceration.

2 The Ulcer is relatively uncommon It has raised and rolled



FIG 332

Fungating carcinoma of transverse colon.



FIG 333

Colloid carcinoma of ileocecal region.

edges it penetrates deeply and spreads to the lymphatic glands more quickly than the other varieties

3 The Fungating Growth is typically seen in the caecum (Fig 331) and ascending colon but may occur in any part of the large gut It has a broad base and grows luxuriantly into the lumen of the bowel It does not cause obstruction and for this reason is likely to escape notice until late (Fig 332)

*Microscopic Appearance and Method of Spread*—These growths are columnar celled usually of the adenocarcinomatous type and tend to undergo colloid degeneration (Figs 333 and 334)

They are not highly malignant as they involve the main group of lymph glands late In spite of this their prognosis especially in the right half of the colon is poor as they are advanced before their presence is revealed. Growths in the sigmoid colon however give more favourable results They tend to invade neighbouring structures and to form fistulous connections e.g. a growth of the transverse colon may spread into the stomach that of the lower sigmoid into the bladder and

FIG 334

A drawing of a microscopic section showing a colloid carcinoma of the large intestine. (Koss.)



**Examination**—Radiography combined with a barium enema (Fig 335) will give evidence of the presence of the annular stricture and sigmoidoscopy will demonstrate growths of the sigmoid colon. It is necessary however to issue this word of warning. The barium enema technique does not, indeed cannot reveal the existence of all the growths in the colon and many proved carcinomata have nevertheless yielded a normal radiographic picture. The conclusion to be drawn is that a negative X ray finding must not be allowed to prejudice the diagnosis when the clinical signs are suggestive.

**Treatment**—*A* The growth is discovered before acute intestinal obstruction has set in. The abdomen is opened in the middle line and if the growth is operable the appropriate type of resection and anastomosis is carried out at once (see below). This may be accompanied by a caecostomy to relieve the suture line of any strain from distension but this is a matter of individual choice. The hazards of radical surgery in the colon have been greatly reduced by sulphasuxidine given for four days before operation.

If the growth is inoperable a short circuit should be performed to avoid the subsequent development of obstruction. This will not be possible in those growths low down in the sigmoid colon for which a colostomy will be required.

*B* Acute obstruction is present and the site of the growth unknown. An immediate operation must be arranged, and a median sub-umbilical incision having been made the site and operability of the growth must be investigated. If it is operable the colostomy most suitable for drainage and for the requirements of the subsequent resection is performed but if inoperable a permanent colostomy or short-circuit operation will be indicated.

The procedure known as blind caecostomy in which the caecum is drained without exploring the abdomen, must be reserved for those patients whose condition is very grave as a result of late diagnosis and who would probably not survive any extensive intraperitoneal manipulations. It should be regarded only as a life-saving measure in these grave emergencies and is not to be considered as a routine procedure.

R. M. HANDFIELD-JONES

## OPERATIONS ON THE INTESTINE

In either large or small intestine resections there are certain principles which should be observed as applying to both.

- 1 The actual resection and anastomosis should be performed outside a well towelled-off general peritoneal cavity and skin incision. This may mean in the case of the colon a certain amount of preliminary mobilization of the parts concerned. Vertical incisions to the outer sides of the ascending or descending colon through the posterior peritoneum will achieve adequate mobilisation of most of the fixed colon.
- 2 In the presence of anything more than a minimal degree of obstruction any resection and anastomosis should be accompanied by proximal drainage (i.e., enterostomy or colostomy). This applies in particular to the large gut

where until recently (and the advent of sulphasuxidine) a primary anastomosis after resection was seldom considered justifiable even in the absence of obstruction.

3 Occlusive clamps, to avoid unnecessary soiling during the actual anastomosis, should be applied both above and below the length of gut selected for resection

4 Mesentery or mesocolon should where necessary be divided and vessels ligatured before the gut is resected

5 Careful study of the blood supply of the gut at the points of section is necessary—and in end to-end anastomosis the line of section of the gut should be slightly oblique—sloping back from the mesenteric border to the free border

6 There should be no tension on the line of anastomosis.

7 The following methods of anastomosis are available after resection —

(a) End to-end.

(b) Side-to-side

(c) End to-side

In a typical resection the parts affected having been mobilised sufficiently to bring them outside the peritoneal cavity occlusive clamps are applied after the gut to be resected has been milked back to them the mesentery is then freed from the gut by either cutting it parallel to the gut or by excising a triangular area from the gut towards the base of the mesentery. Vessels are ligated. The gut is then doubly clamped at either end of the portion to be resected and cut (preferably with diathermy) between the clamps. If end to-end anastomosis is intended clamps must be spring clamps if side to-side crushing clamps and the ends of the bowel ligatured at the site of crushing. In this latter case a purse-string suture is then inserted just beyond the ligature which is then inverted and the purse-string closed after which the two blind ends are laid side by side and anastomosed by the usual seromuscular and through-and-through sutures after opening. The end to-end anastomosis can be performed either using clamps or tension sutures, similar seromuscular and through-and-through sutures being used.

Particular care must be taken at the mesenteric border (the so-called dangerous angle) and an occasional lock stitch prevents over narrowing of the lumen. Finally the gap in the mesentery or mesocolon is closed by a few interrupted catgut stitches and the gut returned to the abdomen, which is closed in layers.

## CHAPTER XXX

### INTESTINAL OBSTRUCTION

**I**NTESTINAL obstruction is a condition in which the normal onward passage of intestinal contents is prevented either by a mechanical or a paralytic cause and is to be distinguished from constipation, in which faecal evacuation is merely delayed by a sluggish intestinal musculature. The classification of the causes of intestinal obstruction can never be a simple matter but it is highly desirable that the mechanical causes should be kept entirely separate from those in which the bowel muscle is paralysed because the clinical picture and the treatment are so different.

#### MECHANICAL OBSTRUCTION

This type of obstruction which comprises the majority of cases manifests itself clinically in three varieties viz acute, chronic and chronic obstruction which is becoming acute. These must be described separately.

#### ACUTE INTESTINAL OBSTRUCTION

*Causes*—Acute obstruction is due either to pressure upon the intestine from without to a pathological or developmental process causing contraction of its wall or to the blockage of its lumen by some solid substance inside it. If the obstruction is due to impaction within the lumen or to stenosis of the gut-wall or if a peritoneal band passes across the intestine in one place only a mechanical block will be established but if the band passes across the bowel in two places or if a loop of gut is caught by any means e.g. the opening of a hernial sac the blood vessels of the mesentery of the loop are obstructed also and strangulation will occur. The causes of acute obstruction therefore are classified as follows —

##### *Obstruction with Strangulation (82 per cent.)*

- |                                       |                                   |
|---------------------------------------|-----------------------------------|
| 1. In external hernia (45 per cent.)  | (c) Appendix                      |
| 2. In internal hernia (2.5 per cent.) | (d) Great omentum.                |
| 3. By bands (11.4 per cent.)          | 4. Intussusception (15 per cent.) |
| (a) Peritoneal adhesion               | 5. Volvulus (2.6 per cent.)       |
| (b) Meckel's diverticulum             |                                   |

Mesenteric vascular occlusion is not included here as is usually done but is described under Paralytic Obstruction (p. 682)



*Obstruction without Strangulation (38 per cent)*

- |   |  |
|---|--|
| 6 Adhesions (7.4 per cent)                | 8 Impaction of gall-stones (0.7 per cent)    |
| 7 Congenital malformations (0.6 per cent) | 9 Impaction of foreign bodies (0.3 per cent) |
| (a) Atresia of small gut                  | 10 Growths of intestine.                     |
| (b) Atresia of large gut                  | 11 Diverticulitis                            |
| (c) Imperforate anus.                     | 12 Fibrous stricture                         |
|   | 13 Pressure from without                     |

**Pathology—A Without Strangulation.**—The intestine above the obstruction becomes progressively distended with gas and fluid while the gut below is empty and in spasm being white and firmly contracted.

FIG. 336

A loop of ileum which had become gangrenous in a strangulated femoral hernia. The constriction line can be well seen. The proximal part of the intestine (on the left) is markedly distended.

The degree of distension depends upon the site of the obstruction and the time which has elapsed since its onset. Generally speaking it is most marked in large intestine obstruction, and becomes less prominent as the site of the lesion rises in the intestinal tract. The greatest distension occurring in volvulus of the sigmoid colon, the least in a high jejunal obstruction. The gut-wall becomes very thin and at first is pale then red and cyanotic but only in neglected cases will it be so damaged as to permit the passage of organisms into the peritoneal cavity.

**B With Strangulation.**—The intestine above and below the strangulated gut are in the same condition as in simple obstruction, but the loop itself will show the effects of vascular compression (Figs. 336 and 337). In the first few hours the pressure is sufficient to occlude the veins only so that the loop becomes distended, swollen, oedematous and deep blue in colour owing to *venous congestion*. Blood and mucus escape into the lumen, and a blood-stained effusion is secreted by the peritoneal coat. As the tension in the loop rises a time will come when the arterial pressure is overcome and *gangrene* of the loop inevitably follows. The gut now becomes black the peritoneum loses its shiny lustrous appearance organisms pass out into the blood-stained exudate and local or general peritonitis rapidly supervenes. It is important to realize that these changes will be more advanced in both time and severity along the line of compression of the intestine by band, hernial orifice or other cause.

**GENERAL SYMPTOMS**—The general condition of the patient is so

These are only rarely causes of acute obstruction without a previous history of chronic obstruction.

typical that minor adjustments and additions only will be needed in the description of the various causal diseases

Pain is the first symptom. It is severe abrupt in onset and is centred around the umbilicus or less commonly generally over the abdomen. After the first few hours, colicky gripping pains due to violent peristalsis are added to the constant dull aching ache. In untreated patients the picture changes as peritonitis sets in the colicky pain disappears and the dull ache diminishing. In strangulation of an external hernia pain will also be felt in the region of the hernial swelling.

Vomiting occurs at once and consists of one or more attacks in the first half hour. It then ceases for a time until the true persistent vomiting of obstruction is established. The interval depends on the site of the obstruction and the vomiting and the distension may be said to be inversely proportional to one another. In high jejunal obstruction distension is slight and the vomiting quickly sets in while in a low colon lesion the distension may be enormous but the vomiting does not come on for forty-eight or more hours. At first the vomit consists of stomach contents, then

green bile is the chief constituent and later it becomes brown and more and more offensive. In the early stages it is projectile in type but later large quantities of so-called "fecal vomit" seem to pour out of the mouth without any apparent movement of the patient.

**Absolute Constipation.**—Within half an hour of onset there may be an action of the bowel after which neither faeces nor flatus are passed either voluntarily or in response to enemata (see below). Thirst soon becomes an urgent symptom, patients ceaselessly demanding more and more to drink.

**GENERAL SIGNS**—1 Shock is present in all cases with strangulation

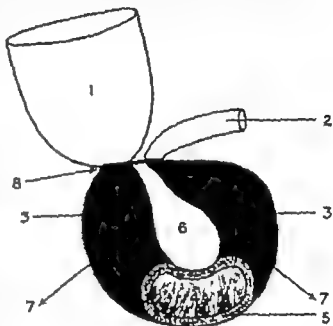

FIG. 337

Diagram illustrating the pathology of "closed loop" strangulation.

1. Proximal coil grossly distended and thin.
2. Distal coil contracted and in spasm.
3. The closed loop.
4. Lumen filled with blood and mucus.
5. Wall thickened by venous congestion, edema, and interstitial hemorrhage.
6. Mesentery of closed loop, congested and edematous.
7. Blood stained serum being poured out into hernial sac or general peritoneal cavity.
8. Arrow points to constricting band or ring of hernial orifice.

but is absent or slight in others. The patient wears an anxious expression the face is pale and bathed in a cold sweat the pulse is thin and weak and the temperature is subnormal. The pulse rate slowly returns to normal and gradually becomes quicker but the temperature will not rise above normal until peritonitis has set in.

2 Distension has already been referred to. It is important to differentiate between that formed by the large gut and that by the small as this may have an important bearing on treatment. It is quite impossible to do so in many patients and there is no infallible test but colon distension fills up the flanks and the epigastrium, leaving an impression of a flat soft central plateau in the abdomen whereas small gut distension balloons the centre and does not encroach to the same extent on the flanks and epigastrium.

3 Reaction to Enemata.—Blind reliance on enema tests cannot be too strongly deplored. An enema given soon after onset may produce both flatus and a faecal result. A second enema given half to one hour later will produce no result and will need to be syphoned back. Herein lies the true worth of the enema test but it must be realised that one enema may prove misleading.

4 Other Abdominal Signs.—In many cases there will be none but in intussusception external herniae and some growths the tumour can be felt either through the abdominal wall or per rectum and in intussusception blood and mucus will be found in the rectum.

5 Absence of Other Abdominal Signs.—Tenderness and rigidity are absent until the onset of peritonitis by which time the prognosis is very bad. The abdomen moves with respiration the anterior abdominal wall is soft flaccid and only in very rare cases is there localised tenderness. The absence of these two signs is of the greatest importance. Visible peristalsis is sometimes described as a sign of acute obstruction that is a grave mistake and a most dangerous doctrine. It is true that even normal peristalsis may be seen in very thin old people but it is essentially a sign of chronic obstruction which is threatening to become acute and in which the bowel is hypertrophied as well as distended. We wish to emphasise that it is the absence of these signs which form so strongly positive a link in the chain of early diagnosis.

6 Late Signs.—Peritonitis brings its own signs but one result of the vomiting is a rapid dehydration of the body. The Hippocratic countenance is only too typically present with its pallor its shrunken features its hollow orbits and sunken eyes.

These signs are somewhat altered in a strangulated external hernia in which pain is felt in the swelling which becomes tense and tender otherwise the picture is similar.

GENERAL DIAGNOSIS.—The high mortality in acute obstruction has always been a matter of grave concern and much anxious research has been directed to this subject but the absolute essentials for success are early diagnosis and prompt operation. The clinical picture detailed above should suffice to satisfy the practitioner of the presence of obstruction. He should also attempt to define the site and the nature of the lesion. A careful history is taken all hernial orifices examined.



may be wide flat thin sheets or single rounded cords the latter being more likely to cause acute obstruction than the former. These bands stretch usually from the mesentery to some other abdominal structure or to the parietes.

(b) Meckel's diverticulum may be attached to the umbilicus by a fibrous cord, or its end may have been free but have become secondarily attached by inflammation to the mesentery a coil of intestine or the posterior abdominal wall. In any of these conditions the diverticulum may act as a band, under which a coil of small intestine may become strangulated.



FIG 338

A hole in the mesentery of the small intestine through which coils of intestine have prolapsed. An example of a strangulated internal hernia.

(c) The appendix, or the great omentum, may become attached in a similar manner and likewise act as a band.

Bands of whatever nature act in one of two ways either a short tense band compresses a loop of intestine which has slipped beneath it, or a long lax band forms a noose through which the loop slides.

*Symptoms*—This type of acute obstruction usually affects the small intestine in the lower reaches of the ileum. The onset

is abrupt the pain severe the shock marked the distension moderate and persistent vomiting is established within a few hours.

*Treatment*—The abdomen having been opened below the umbilicus free fluid, either clear or blood-stained is immediately apparent and the site of the obstruction is quickly found by gently following the most distended loop. The band is carefully examined, and when proved to be a thickened peritoneal adhesion (and not a coil of intestine) it is divided. The appendix or Meckel's diverticulum if acting as the band should be removed unless the general condition prohibits anything but essentials. The strangulated coil is carefully examined and, if its vitality is assured, the compression groove is closely scrutinised for it may show early gangrene ulceration or perforation long before the loop is affected. Any weakness at this line can be remedied by oversewing. If the viability of the loop is in doubt the wisest procedure is to wrap it up in hot, moist packs for three minutes after which its colour and pulsation will have returned and peristalsis may be elicited. When the gut is obviously gangrenous a resection with end-to-end anastomosis is performed. The amount to be removed depends on the degree of distension in the proximal coils. The gut below the dead loop is divided as near to the compression line as is convenient, but the proximal gut must not be cut across until a reasonably healthy coil has been discovered. Before the abdomen is closed a careful search must be made to exclude the presence of a second band.

*After-treatment* is important. Gastro and upper intestinal suction is maintained and the electrolyte balance maintained by intravenous therapy. No aperients or enemata are required.

### INTUSSUSCEPTION

This remarkable condition entails the invagination of one part of the intestine into that immediately below it followed by a progressive advance of the invaginated portion so that more and more intestine is drawn up within the outer layer.

It will readily be understood that in the affected segment three layers of intestine are involved. The part which first becomes invaginated is known as the *apex* and this remains constantly in the lead of the advancing invagination. The three layers are the *entering layer* which turns over at the apex to become the *returning layer* and this in turn joins the outer or *ensheathing layer*. The invaginated portion viz., the entering and returning layers is also referred to as the *intussusceptum*, and the sheath as the *intussusciens*. As the invagination proceeds onwards its increase in length is always at the expense of the outer *ensheathing layer*. Clearly the intestine cannot take part in this process without dragging with it its mesentery which comes to lie between the entering and the returning layers. The point at which it enters is known as the *neck*. As more and more gut becomes drawn in the congestion at the neck increases till finally the veins of the mesentery are compressed. The intussusceptum is therefore closely analogous to the loop of a strangulated hernia with the one exception that it is not a closed loop but points forward into the distal intestine (Fig 330). The venous congestion leads to swelling and cedema of the intussusceptum most marked at the apex as a result of which blood and mucus are poured out into the distal intestine. Later the peritoneum is involved and a local plastic peritonitis fixes together the entering and returning layers and the intussusception is now irreducible. If the condition remains unrelieved the intussusceptum finally becomes gangrenous and cases are recorded in which it sloughed away and was passed per rectum.

The *Causes of Intussusception* include any source of irritation or a tumour in the lumen or in the wall of the intestine which stimulate over violent peristaltic waves in an effort to expel the trouble. In practice the acute intussusception in infants is almost always due to swollen Peyer's patches and the chronic variety to either benign or malignant tumours (Figs 340 and 341).

The *Types of Intussusception* are classified as follows —

1. Enteric (10 to 15 per cent)
2. Enterocolic (75 to 80 per cent)  $\left\{ \begin{array}{l} \text{ileocecal.} \\ \text{ileocolic} \end{array} \right.$
3. Colic (5 to 10 per cent).



FIG. 330

A diagram showing the component parts of an intussusception.

- S, the sheath;  
R, the returning layer  
E, the entering layer  
A, the apex;  
N, the neck  
M, the mesentery

The **ENTERIC** type affects the small gut only. It occurs in children under 10 years of age in whom it is always due to an obvious cause such as a polyp, a Meckel's diverticulum or a tuberculoma, and in adults who have a malignant tumour of the intestine.

The **COLIC** type affects adults only and is due to a malignant tumour of the colon.

The **ILEOCECAL** type is commonest of all. In it the ileocecal valve is the apex and the ileum is invaginated into the colon. In infants the mesentery is so long that the intussusception may go right through the colon and present at the anal orifice. In the ileocolic variety the invagination begins as a pure enteric intussusception about 6 in. from the ileocecal valve. Soon the ileal apex passes through the valve and the colon is then involved (Figs 342 and 343).

**Acute Intussusception** occurs in infants under 2 years of age more commonly in boys than girls and usually chooses the fittest and fattest. It is most commonly

associated with weaning. The child having thrived on its mother's milk does not settle down quickly and comfortably to artificial feeds. A mild attack of enteritis follows with relaxed and foul-smelling motions. This leads to engorgement and swelling of the Peyer's patches in the terminal ileum which act as the stimulus to violent peristalsis.

**Symptoms**—The baby is seized with an attack of abdominal pain of a colicky nature which lasts about a minute. These attacks recur at regular intervals of a few minutes. During the attack the child curls itself up and screams loudly while its face becomes very pale. In the intervals the colour returns but the child lies unusually quiet. The bowels



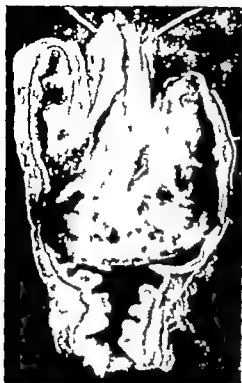

FIG. 340

A lymphosarcoma of the ileum causing an intussusception.



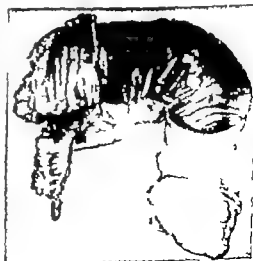

FIG. 341

Multiple papillomata causing an intussusception.

will be emptied during the first few spasms and later blood and mucus may be passed. Vomiting is not a feature of this condition.

*Signs* —The abdomen is soft and the tumour should be palpable as a soft sausage-shaped swelling which rapidly hardens as the spasm of pain comes on. It is slightly curved having the concavity facing towards the umbilicus. The right iliac fossa gives the impression of being curiously empty. If any difficulty is experienced a finger should be introduced into the rectum when a bimanual examination can hardly fail to discover the tumour and in addition, the finger will be covered with blood and mucus. The diagnosis should never be in doubt though Henoch's purpura may give difficulty in rare cases.

*Treatment* —Immediate laparotomy is called for. The abdomen is opened through a right paramedian incision and two fingers are introduced and seek for the apex. Gentle pressure from below causes the invagination to slide backwards, and in some cases it runs back so quickly that the finger fails to keep in contact with it. Reduction is complete except for the apex and the tumour is now withdrawn from the abdomen and surrounded with hot moist packs and gently and progressively compressed from the distal aspect. Under no circumstances whatever may the entering layer be pulled on. Within a minute or two the reduction is complete but care must be taken to ensure that the last dimple is reduced.

If the intussusception is irreducible and its walls gangrenous the whole area must be resected, but the results are very bad. If the sheath is not gangrenous it is opened vertically and the intussusceptum is cut off at the neck, the cut margins being united by a circular stitch (Jesse's operation). Fortunately very few cases are irreducible for in them the mortality rate is high.

Contrary to all expectation recurrence after reduction is exceedingly rare.

Chronic Intussusception is a rare condition in adults over 60 years of age being usually due to carcinoma of the colon. The story is that of chronic obstruction and may last for several weeks. Blood and mucus appear in the stools constipation is present and mild colicky pains occur. The condition is readily diagnosed by a barium enema and the treatment is directed to its cause. Multiple and retrograde intussusceptions are described but occur only as a terminal manifestation at the approach of death.

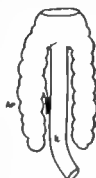

FIG. 342

A diagram illustrating an ileocolic intussusception.

LOV, the ileocecal valve; IL, the ileum; and Ap, the appendix.

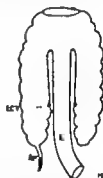

FIG. 343

A diagram illustrating an ileocolic intussusception. The references are the same as those in Fig. 342.



## VOLVULUS

A volvulus is produced by the twisting of a coil of intestine on the axis of its own mesentery so that not only is the lumen obstructed at each end but the vessels are compressed. It occurs in the sigmoid colon, the cæcum and the small intestine.

**Volvulus of the Sigmoid Colon** is unlikely to occur in a normal sigmoid colon and mesosigmoid. The freely movable sigmoid loop is fixed at each end above at its origin from the descending colon and below at the rectosigmoid junction. These fixed attachments are normally some distance apart but perisigmoiditis leads to the formation of thickened bands in the mesocolon. The contraction of these bands draws the fixed ends of the loop into close contact. A narrow pedicle is thus formed, allowing facile rotation of the loop. An overloaded sigmoid colon will hang down into the pelvis and some irregular movement may cause it to turn over. The lumen at each end becomes obstructed, gas rapidly forms and in a short time untwisting is not possible. The analogy of the closed loop pathology is here perfect (see general pathology above) as both the gut and its vascular supply are obstructed and the results are similar in all respects.

**Symptoms**—Volvulus of the sigmoid colon occurs in both sexes after the age of 45 years. There is a sudden attack of abdominal pain with an initial single vomit. The symptoms are not so severe as in other forms of strangulation but the distension rapidly becomes enormous, the huge sigmoid loop filling the entire abdominal cavity and causing both respiratory and cardiac embarrassment. Its extent must be seen to be believed and it provides a sure guide to early diagnosis.

**Treatment** consists in immediate operation under spinal anaesthesia. A large paramedian incision exposes the distended loop. An attempt is made to pass a flatus tube from below while the surgeon endeavours to guide its nozzle into the loop. This is rarely successful and must not be tried if the distension is very great. The rotation must be untwisted, but this will not be possible in many cases until the gas has been let out through a small puncture in the gut. If nothing else is done the volvulus is likely to recur and the sigmoid loop should be fixed. The only satisfactory method is to do a colectomy which has the advantage of draining the loop. At a later date an extraperitoneal closure gives permanent fixation with a restored lumen.

**Volvulus of the Cæcum** occurs only when the mesocolon of the ascending colon persists. The twist of the cæcum produces a picture of acute obstruction but the exact diagnosis is unlikely to be made until operation.

**Treatment** consists in laparotomy and untwisting the cæcal rotation.

**Volvulus of the Small Intestine** is very rare but very severe. The picture is that of a small gut obstruction and the abdomen must be opened at the earliest opportunity.

# GALL-STONE OBSTRUCTION

Gall-stones large enough to become impacted in the intestine enter the duodenum or the hepatic flexure of the colon as the result of an ulcerating cholecystitis. The colon usually transmits the stone without impaction but in the small gut the stone is held up at its narrowest part 39 in. from the ileocaecal valve (Fig 344). Elderly women are most commonly affected and they have suffered from recurrent attacks of gall-stones and cholecystitis (but not of colic or jaundice) during the preceding few years. The impaction produces an attack of acute abdominal pain, but shock and distension are not marked. Vomiting is a prominent symptom. It may be possible on rare occasions to feel the stone in the left iliac fossa. No difficulty will be experienced at operation the stone being gently pushed upwards into a healthy coil of gut and removed.

A similar clinical picture is given by other foreign bodies such as enteroliths and those swallowed but these are very rare.

## CHRONIC INTESTINAL OBSTRUCTION

Chronic obstruction is due to a slowly increasing narrowing of the intestinal canal so that the passage of its contents is rendered more difficult. It is usually met with in the colon. Its causes may be classified as follows —

- |   |  |                                  |
|---|--|----------------------------------|
| <b>A Extrinsic—</b>                       |  | 4 Carcinoma of colon and rectum. |
| 1 Adhesions                               |  | 5 Chronic diverticulitis         |
| 2 Pressure from without as by tumours etc |  | 6 Chronic intussusception.       |
|   |  | 7 Chronic volvulus               |
| <b>B Intrinsic—</b>                       |  | 8 Ileocaecal tuberculosis        |
|   |  | 9 Ileocaecal actinomycosis       |
| 3 Strictures                              | <div style="display: inline-block; vertical-align: middle;"> <div style="display: inline-block; vertical-align: middle;">Inflammatory</div> <div style="display: inline-block; vertical-align: middle;">Traumatic</div> <div style="display: inline-block; vertical-align: middle;">Neoplastic.</div> </div> | 10 Faecal impaction.             |
|   |  | 11 Hirschsprung's disease        |
|   |  | 12 Chronic regional ileitis      |



FIG 344

A large gall-stone firmly impacted in the intestine causing acute intestinal obstruction



# PARALYTIC ILEUS

This may be the result of the following conditions —

- 1 Inflammatory as a complication of local or general peritonitis
- 2 Toxic as in uræmia and lead poisoning
- 3 Neuropathic when the spinal cord and the peripheral nerves are diseased or compressed
- 4 Traumatic after rough handling of intestine or pulling on the mesentery during operations

The inflammatory type of ileus usually occurs after operation for some abdominal lesion accompanied by spreading peritonitis. The more rapid and more virulent infections are characterised by a dirty offensive sero purulent effusion into the peritoneal cavity with few protective adhesions. These are the conditions which favour the onset of ileus. Thick yellow pus however offensive in smell is not of such dangerous significance. This type of paralysis is in the nature of a protective reflex much as is muscular rigidity in diseases of joints. Active peristalsis must spread inflammatory exudates whereas immobility of the intestine tends to localise the peritonitis.

*Symptoms*—After operation, the post-anæsthetic vomiting having subsided, a period of twenty four to thirty-six hours follows in which the patient's progress seems as favourable as could be expected. At the end of this period the improvement is not maintained the abdomen becomes more distended and the patient has occasional attacks of vomiting. There is some slight pain temperature and pulse rate are slowly rising and bowel sounds are reduced or absent. Such is the picture of a threatened paralytic ileus. If treatment fails the distension increases and the vomiting continues the pulse becomes weaker and more rapid and later the temperature falls below normal. Profuse effortless vomiting of the feculent type follows a profound toxæmia develops and death rapidly ensues.

*Treatment*—*A Prophylactic*.—Experience rapidly teaches a surgeon to recognise the type of abdominal emergency which is likely to develop ileus. He must also be satisfied that the peritoneum has been efficiently drained and that no pockets of pus remain untapped. Sulpha drugs and the antibiotics may be of great assistance but on the other hand may not.

*B Therapeutic*.—As soon as there is a definite threat of ileus active steps must be taken to support the patient's strength until the infection has been mastered and intestinal tone restored. No attempt is to be made to produce evacuation of the bowel by aperients given by mouth or by enemata. Two grave conditions demand attention first marked dehydration, which is a feature of this disease and second the toxæmia from the highly poisonous contents of the small intestine. A Ryle's duodenal tube or a Miller Abbott modification is passed via the external nares and swallowed by the patient until its nozzle is in the duodenum. Through it the toxic intestinal contents are constantly aspirated by an automatic suction device. At the same time a constant intravenous drip is set up. The fluid used will depend

upon the analysis of gastro-intestinal electrolytes and will be varied from time to time as circumstances demand. This procedure has greatly improved the prognosis and replaced older and less satisfactory methods. Both intestinal drainage and intravenous drip may be continued for four or five days after which intestinal peristalsis returns and an evacuation will occur probably without any other assistance beyond a copious enema.

Toxic ileus may occur as a terminal manifestation in many toxic states but is of outstanding importance when associated with an unsuspected failure of renal function. Many patients are referred to a surgeon as cases of acute intestinal obstruction who in reality are suffering from uræmic ileus. This syndrome deserves more attention than it receives and must always be borne in mind whenever cases of obstruction without obvious cause are seen. It is well illustrated by the following case history. An elderly man was brought in at the end of an out-patient session by his own doctor who had diagnosed acute intestinal obstruction consequent upon a carcinoma of the ascending colon which could be easily palpated. This swelling was in fact a hydronephrosis of the right kidney and the obstruction was a toxic ileus of uræmic origin the underlying cause being an unrecognised senile hyperplasia of the prostate. Correct diagnosis was made upon the patient's general condition the cystic nature of his tumour and complete silence on abdominal auscultation.

### MESENTERIC VASOCULAR OCCLUSION

Embolism and thrombosis of the superior mesenteric vessels are seen in middle-aged men and women. They may result from endocarditis pyæmia or atheroma or from venous thrombosis in association with portal cirrhosis and peripheral infection. The embolus may come from the left auricular appendage in cases of mitral stenosis with fibrillation but it must be acknowledged that many of the patients show no detectable etiological factor. The picture is said to resemble acute intestinal obstruction but this is not really so. One or more sections of the bowel usually occur and a quantity of blood may be voided moreover there is marked localised tenderness with a vaguely palpable swelling. The general condition is always very bad. The length of bowel involved depends on the site of the vascular lesion varying from a few inches of ileum to the whole small intestine and ascending colon.

*Treatment*—Recent observations have shown that operative results with resection of damaged bowel are very poor further unexpected recoveries have ensued in patients given up as hopeless operation risks. As a result modern surgical opinion is veering towards expectant—a non-operative—treatment.

R. M. HANDFIELD-JONES

## CHAPTER XXVI THE RECTUM AND ANAL CANAL

**ANATOMY**—The Anal Canal is developed from an invagination of the perineal skin and is lined with squamous or transitional epithelium. It is between  $\frac{1}{2}$  and  $1\frac{1}{4}$  in. long. It is surrounded by and closely related to the muscles which control defecation. These are the external and internal sphincters and the levatores ani. The EXTERNAL SPHINCTER has been described by Milligan and Morgan as being composed of three separate parts viz., subcutaneous, superficial and deep (Fig 340).

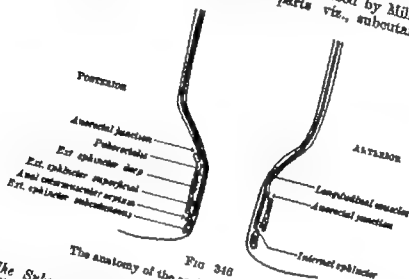

FIG 340  
The anatomy of the anal canal as seen in section.

- 1 The Subcutaneous Segment is an annular bundle of muscle fibres surrounding the lower part of the canal. It lies immediately beneath the skin and can be both seen and felt guarding the anal entrance. By its action the anal skin is thrown into several puckered folds. It is not attached to the coccyx but surrounds the anus the fibres of each side decussating with each other both in front and behind. Its nerve supply is from the inferior hemorrhoidal nerve derived from third and fourth sacral trunks. This muscle lies on the same plane as the internal sphincter from which it is separated by a well marked ring of fibrous tissue—the anal intermuscular segment. It can be easily palpated.
- 2 The Superficial Segment lies above and outside the former. It consists of the deep part of this muscle. It surrounds the lower end of the third of the internal sphincter from which it is separated by a well marked prolongation of the longitudinal fibres of the rectum. It is attached to the coccyx and ano-coccygeal raphe encircling the lower end of the internal central point of the perineum. It is supplied by the 4th and 5th sacral nerves.

3 *The Deep Segment* is closely associated with the puborectalis fasciculus of the levator ani. Indeed its upper border is often inseparable from the latter. It invests the longitudinal coat and the upper third of the internal sphincter. It decussates behind but is attached in front to the ascending ramus of the ischium. Its nerve supply is from IIIrd and IVth sacral.

THE LEVATOR ANI also consists of three parts, ileococcygeal, pubococcygeal and puborectalis, of which the last is the only one of interest here. It arises from the pubis and triangular ligament and encircles the anal canal without gaining attachment to the coccyx. It blends with the upper border of the deep fasciculus of the external sphincter and marks the junction of anal and rectal canals.

THE INTERNAL SPHINCTER is formed by a slight thickening of circular muscle coat and surrounds the whole of the anal canal down to the subcutaneous part of the external sphincter. It does not exist as a narrow annular band or ring as is frequently described.

The Rectum is developed from the postanal gut and is 5½ in. long stretching from the top of the anal canal to a point opposite the 3rd sacral segment. At its upper limit where it joins the pelvic colon, the bowel loses its mesentery the three longitudinal muscle bundles spread out to clothe the whole circumference of the bowel, and the superior hemorrhoidal artery divides into its two branches. The peritoneal relations of the rectum are of great importance. In its upper third the anterior and lateral walls are clothed by peritoneum, in the middle third the anterior surface only is covered and in its lower third the rectum lies altogether below it.

The mucous membrane is of columnar epithelium containing mucus secreting goblet cells. From the anorectal junction twelve to fourteen longitudinal processes stretch a short way upwards in the rectal mucous membrane these are known as the columns of Morgagni between which are the crypts of Morgagni. In the upper two-thirds of the rectum are two posterior and one anterior well-defined folds called the valves of Houston.

The rectum is supplied by the superior hemorrhoidal branch of the inferior mesenteric artery by the middle and inferior hemorrhoidal vessels from the internal pudic artery and by the middle sacral artery. The venous return is from the hemorrhoidal plexus by the superior hemorrhoidal veins which enter the portal circulation, and by the middle and inferior hemorrhoidal veins which deliver blood into the general systemic circulation. This is one of the most important anastomoses between the systemic and portal circulations. The lymphatics from the rectum pass exclusively upwards to the glands in the hollow of the sacrum to those along the inferior mesenteric artery and to the aortic glands. Those of the anal canal pass to the inguinal regions of both sides.

*Methods of Examination* may be visual, digital and instrumental. It cannot be too strongly stressed that every symptom of rectal disease however trivial, and every apparently minor ailment of the anal region may be an early sign of carcinoma of the rectum and no treatment must be undertaken till a thorough examination of the rectum has been made. The use of a rubber finger-stall and of a proctoscope should be within the scope of every practitioner.

Visual and digital examinations may be performed in the left lateral the lithotomy or the knee-elbow positions. A variation of the last is preferable as it is less embarrassing to the patient, who stands beside a couch and bending well over leans comfortably on elbows and forearms. The buttocks are widely separated and the presence of pruritus ani, prolapsed piles thrombosed external piles fissures and the external opening of fistula-in-ano will be readily detected. The gloved finger well lubricated

with jelly is gently inserted a little time being occupied in overcoming the spasm of the sphincter. The subcutaneous part of the external sphincter is easily felt and above it the finger appreciates the anal intermuscular septum. Higher still no difficulty is experienced in recognising the anorectal junction (Fig 346). Note will be taken of any abnormality within, and on withdrawal the presence of blood or mucus will be observed.

Instrumental examination should be preceded by an enema to clear out the bowel. The knee-elbow position is adopted because the viscera then gravitate towards the diaphragm and when the instrument is introduced air passes in and distends the rectum. A strong head lamp is essential and either a Kelly's proctoscope or a short sigmoidoscope is passed into the bowel.

### CONGENITAL ANOMALIES

**Imperforate Anus.**—1 *Persistence of Cloacal Membrane.*—The anal canal and the rectum are normally developed, but the intervening membrane remains unabsorbed.

Meconium causes it to bulge through the anus and present as a bluish swelling. The sphincters are normally developed and removal of the membrane affects an instant and permanent cure.

2 *Absence of Anal Canal.*—The rectum is properly formed but the anal ingrowth is absent and consequently the sphincters are not present (Fig 347).

3 *Absence of Rectum.*—The colon ends as a blind sac within the peritoneum, and the anal canal may or may not be properly formed.



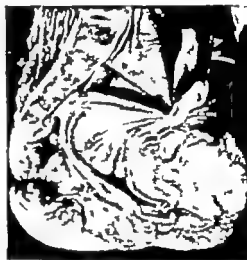

FIG 347

A section through the pelvis of a female infant which shows complete absence of the anal canal and large bowel ending in a blind cul-de-sac at the level of the posterior fornix of the vagina.

Should these anomalies pass unnoticed at birth the non appearance of meconium will quickly draw attention to them and the infant will suffer from intestinal obstruction. The persistence of the cloacal membrane is a trivial matter but the other conditions depend for their treatment on the presence or absence of the sphincters. If these are absent no attempt should be made to bring the bowel to an opening in the perineum for incontinence must result and a colostomy is to be preferred. If the anal canal with its sphincters is present every effort must be made to restore the continuity of the bowel but it may be safer to do a colostomy first and delay the plastic operation until the child is old enough to withstand operation more easily.

**Recto-urogenital Fistula.**—In certain developmental anomalies the rectum does not end in a blind cul-de-sac but has a fistulous communication with some part of the urinary system, in the male at any point between the bladder and the penile urethra and with



the bladder or vagina in the female. In the male the fistula must cause a urinary infection and a colostomy should be done. In the female a fistula into the vagina can safely be left provided the opening is sufficient to allow proper evacuation without obstruction. On the approach of puberty the question of plastic operation or colostomy will need to be considered.

### INJURIES

The rectum may be injured in a variety of ways (1) in obstetrics when the perineum is torn during delivery or the parts are injured by forceps (2) by falls on spiked objects (3) by the unskilled use of the sigmoidoscope or rectal tubes (4) during operations on the male urethra and prostate and (5) by a variety of instruments used by criminals or lunatics.

The *symptoms* are primarily shock, pain and hæmorrhage and later those due to consequent infection of the pelvic and ischio-rectal cellular tissues or of the peritoneal cavity.

*Treatment* is directed to an immediate recognition of the extent of the damage. An anæsthetic must be given and the rectum carefully examined. Minor tears require nothing but local cleaning and rest in bed with a careful watch for any inflammatory complication. Severe tears will need suturing and tears into the peritoneal cavity call for laparotomy, suture and a temporary colostomy till the rent has healed. In all penetrating wounds of the rectum anti-gas gangrene serum, sulphadiazine and terramycin should be given.

The rectum may also be injured by foreign bodies which have been swallowed, e.g. tooth plates, small bones or pieces of shell or claws of shellfish or again, by those formed in the body such as gall-stones or enteroliths. Sharp foreign bodies are usually driven into a crypt of Morgagni during defæcation and turn over so that they lie horizontally across the lumen at the anorectal junction. The symptoms are typical. During defæcation sudden intolerable pain is experienced in the anal canal, and in spite of complete rest it continues without cessation. Immediate relief follows the removal of the foreign body but careful watch must be kept for five days lest ischio-rectal inflammation or a fissure-in ano result.

### PROLAPSE OF THE RECTUM

Prolapse of the rectum may be complete or incomplete. Incomplete prolapse is the commoner and consists in the protrusion of a cuff of mucous membrane beyond the anal margin. In complete prolapse the whole thickness of the rectal wall protrudes and two degrees are described. In the first the peritoneum is unaffected while in the second the lowest part of the pouch of Douglas is drawn down between the prolapsed layers.

Prolapse in children is a common occurrence. The underlying weakness of the muscles is always an indication of a debilitated condition following illness or malnutrition. Accessory factors are those which cause undue straining such as diarrhoea, constipation, thread

worms rectal polypi, whooping-cough chronic bronchitis phthisis or vesical calculi

Prolapse in adults is common in women as a sequel to the weakening of the pelvic muscles during childbirth. In men it is a symptom of local disease e.g. hæmorrhoids rectal polypi carcinoma of the rectum or enlarged prostate

The *diagnosis* is made by defining the continuity of the prolapsed mucous membrane with the anal skin. The protruding apex of an intussusception or a prolapsed rectal polyp alone can cause confusion.

*Treatment* should be directed towards the cause. Simple local treatment is certain to fail unless the predisposing factor has been removed. Small children should be made to pass their motions lying on their side after which the prolapse is replaced and the buttocks firmly strapped together. In women whose rectal prolapse is merely a part of a general weakening of the pelvic floor perineorrhaphy and colporrhaphy will cure the rectal condition. In other cases partial prolapse and minor degrees of complete prolapse may be cured by four linear cauterisations of the mucous membrane in its long axis. More severe cases are treated by injection of sodium morrhuate or a solution of quinine into the ischio-rectal fossæ and into the hollow of the sacrum. Cases with a very patulous anus are treated by a plastic operation upon the external sphincter behind the bowel. Finally very advanced examples will require resection of the extruded bowel.

### INFLAMMATORY DISEASES OF THE RECTUM

Proctitis is due to the same causes as colitis and the two conditions may coexist. Catarrhal proctitis is due either to downward spread of a mucous colitis irritation caused by thread worms or bilharzia chronic constipation injury from scybalous masses foreign bodies or hæmorrhoids. It is invariably present in conjunction with carcinoma of the rectum. Dysenteric proctitis is secondary to either amœbic or bacillary dysentery in the colon. Gonococcal proctitis occurs in women owing to the spread of infection from the vulva and in men from sexual perversions. Syphilitic and tuberculous proctitis are ulcerative in type (see below).

The *symptoms* are pain in the perineum and in the pelvis sometimes referred down the thighs tenesmus and mucoid diarrhoea with pruritus or excoriation of the anal skin.

*Treatment* is directed toward the cause. Local treatment consists in rest in bed, hot hip baths twice daily and irrigation of the rectum with a warm solution of 1 : 10 000 silver nitrate or of sulphapyridine. Very mild aperients such as liquid paraffin, are to be used.

### FISSURE-IN ANO

Fissure-in Ano is a narrow elongated ulcer at the mucocutaneous junction lying within the sphere of action of the subcutaneous segment of the external sphincter muscle resulting from the tearing of the mucous membrane by a hard fragment of faeces or by a foreign body. It is

the bladder or vagina in the female. In the male the fistula must cause a urinary infection and a colostomy should be done. In the female, a fistula into the vagina can safely be left, provided the opening is sufficient to allow proper evacuation without obstruction. On the approach of puberty the question of plastic operation or colostomy will need to be considered.

### INJURIES

The rectum may be injured in a variety of ways: (1) in obstetrics when the perineum is torn during delivery or the parts are injured by forceps; (2) by falls on spiked objects; (3) by the unskilled use of the sigmoidoscope or rectal tubes; (4) during operations on the male urethra and prostate; and (5) by a variety of instruments used by criminals or lunatics.

The symptoms are primarily shock, pain and hæmorrhage and later those due to consequent infection of the pelvic and ischio-rectal cellular tissues or of the peritoneal cavity.

Treatment is directed to an immediate recognition of the extent of the damage. An anæsthetic must be given and the rectum carefully examined. Minor tears require nothing but local cleaning and rest in bed with a careful watch for any inflammatory complication. Severe tears will need suturing and tears into the peritoneal cavity call for laparotomy, suture and a temporary colostomy till the rent has healed. In all penetrating wounds of the rectum anti-gas gangrene serum, sulphadiazine and terramycin should be given.

The rectum may also be injured by foreign bodies which have been swallowed, e.g. tooth plates, small bones or pieces of shell or claws of shellfish or, again, by those formed in the body such as gall-stones or enteroliths. Sharp foreign bodies are usually driven into a crypt of Morgagni during defæcation and turn over so that they lie horizontally across the lumen at the anorectal junction. The symptoms are typical. During defæcation sudden intolerable pain is experienced in the anal canal, and in spite of complete rest it continues without cessation. Immediate relief follows the removal of the foreign body but careful watch must be kept for five days lest ischio-rectal inflammation or a fissure-in ano result.

### PROLAPSE OF THE RECTUM

Prolapse of the rectum may be complete or incomplete. Incomplete prolapse is the commoner and consists in the protrusion of a cuff of mucous membrane beyond the anal margin. In complete prolapse the whole thickness of the rectal wall protrudes and two degrees are described. In the first the peritoneum is unaffected while in the second the lowest part of the pouch of Douglas is drawn down between the prolapsed layers.

Prolapse in children is a common occurrence. The underlying weakness of the muscles is always an indication of a debilitated condition following illness or malnutrition. Accessory factors are those which cause undue straining such as diarrhoea, constipation, thread

worms rectal polypi whooping-cough, chronic bronchitis phumosis or vesical calculi

Prolapse in adults is common in women as a sequel to the weakening of the pelvic muscles during childbirth. In men it is a symptom of local disease e.g. hæmorrhoids rectal polypi carcinoma of the rectum or enlarged prostate

The diagnosis is made by defining the continuity of the prolapsed mucous membrane with the anal skin. The protruding apex of an intussusception or a prolapsed rectal polyp alone can cause confusion

Treatment should be directed towards the cause. Simple local treatment is certain to fail unless the predisposing factor has been removed. Small children should be made to pass their motions lying on their side after which the prolapse is replaced and the buttocks firmly strapped together. In women whose rectal prolapse is merely a part of a general weakening of the pelvic floor perineorrhaphy and colporrhaphy will cure the rectal condition. In other cases partial prolapse and minor degrees of complete prolapse may be cured by four linear cauterisations of the mucous membrane in its long axis. More severe cases are treated by injection of sodium morrhuate or a solution of quinine into the ischio-rectal fossæ and into the hollow of the sacrum. Cases with a very patulous anus are treated by a plastic operation upon the external sphincter behind the bowel. Finally very advanced examples will require resection of the extruded bowel

### INFLAMMATORY DISEASES OF THE RECTUM

Proctitis is due to the same causes as colitis and the two conditions may coexist. Catarrhal proctitis is due either to downward spread of a mucous colitis irritation caused by thread worms or bilharzia chronic constipation, injury from scybulous masses foreign bodies or hæmorrhoids. It is invariably present in conjunction with carcinoma of the rectum. Dysenteric proctitis is secondary to either amœbic or bacillary dysentery in the colon. Gonococcal proctitis occurs in women owing to the spread of infection from the vulva and in men from sexual perversions. Syphilitic and tuberculous proctitis are ulcerative in type (see below)

The symptoms are pain in the perineum and in the pelvis some times referred down the thighs tenesmus and mucoid diarrhoea with pruritus or excoriation of the anal skin. Local treatment consists in rest in bed, hot hip baths twice daily and irrigation of the rectum with a warm solution of 1 10 000 silver nitrate or of sulphapyridine. Very mild aperients such as liquid paraffin, are to be used

### FISSURE-IN ANO

Fissure-in Ano is a narrow elongated ulcer at the mucocutaneous junction lying within the sphere of action of the subcutaneous segment of the external sphincter muscle resulting from the tearing of the mucous membrane by a hard fragment of fæces or by a foreign body. It is

the bladder or vagina in the female. In the male the fistula must cause a urinary infection and a colostomy should be done. In the female a fistula into the vagina can safely be left, provided the opening is sufficient to allow proper evacuation without obstruction. On the approach of puberty the question of plastic operation or colostomy will need to be considered.

### INJURIES

The rectum may be injured in a variety of ways (1) in obstetrics when the perineum is torn during delivery or the parts are injured by forceps (2) by falls on spiked objects (3) by the unskilled use of the sigmoidoscope or rectal tubes (4) during operations on the male urethra and prostate and (5) by a variety of instruments used by criminals or lunatics.

The *symptoms* are primarily shock, pain and hæmorrhage and later those due to consequent infection of the pelvic and ischio-rectal cellular tissues or of the peritoneal cavity.

*Treatment* is directed to an immediate recognition of the extent of the damage. An anæsthetic must be given and the rectum carefully examined. Minor tears require nothing but local cleaning and rest in bed with a careful watch for any inflammatory complication. Severe tears will need suturing and tears into the peritoneal cavity call for laparotomy suture and a temporary colostomy till the rent has healed. In all penetrating wounds of the rectum anti-gas gangrene serum sulphadiazine and terramycin should be given.

The rectum may also be injured by foreign bodies which have been swallowed, e.g. tooth plates, small bones or pieces of shell or claws of shellfish or again, by those formed in the body such as gall-stones or enteroliths. Sharp foreign bodies are usually driven into a crypt of Morgagni during defæcation and turn over so that they lie horizontally across the lumen at the anorectal junction. The symptoms are typical. During defæcation sudden intolerable pain is experienced in the anal canal, and in spite of complete rest it continues without cessation. Immediate relief follows the removal of the foreign body but careful watch must be kept for five days lest ischio-rectal inflammation or a fissure-in-ano result.

### PROLAPSE OF THE RECTUM

Prolapse of the rectum may be complete or incomplete. Incomplete prolapse is the commoner and consists in the protrusion of a cuff of mucous membrane beyond the anal margin. In complete prolapse the whole thickness of the rectal wall protrudes and two degrees are described. In the first the peritoneum is unaffected, while in the second the lowest part of the pouch of Douglas is drawn down between the prolapsed layers.

Prolapse in children is a common occurrence. The underlying weakness of the muscles is always an indication of a debilitated condition following illness or malnutrition. Accessory factors are those which cause undue straining such as diarrhoea, constipation, thread

worms rectal polypi whooping-cough, chronic bronchitis phimosis or vesical calculi.

Prolapse in adults is common in women as a sequel to the weakening of the pelvic muscles during childbirth. In men it is a symptom of local disease e.g., hæmorrhoids rectal polypi carcinoma of the rectum or enlarged prostate.

The *diagnosis* is made by defining the continuity of the prolapsed mucous membrane with the anal skin. The protruding apex of an intussusception or a prolapsed rectal polyp alone can cause confusion.

*Treatment* should be directed towards the cause. Simple local treatment is certain to fail unless the predisposing factor has been removed. Small children should be made to pass their motions lying on their side after which the prolapse is replaced and the buttocks firmly strapped together. In women whose rectal prolapse is merely a part of a general weakening of the pelvic floor perineorrhaphy and colporrhaphy will cure the rectal condition. In other cases partial prolapse and minor degrees of complete prolapse may be cured by four linear cauterisations of the mucous membrane in its long axis. More severe cases are treated by injection of sodium morrhuate or a solution of quinine into the ischio-rectal fossæ and into the hollow of the sacrum. Cases with a very patulous anus are treated by a plastic operation upon the external sphincter behind the bowel. Finally very advanced examples will require resection of the extruded bowel.

### INFLAMMATORY DISEASES OF THE RECTUM

*Proctitis* is due to the same causes as colitis and the two conditions may coexist. Catarrhal proctitis is due either to downward spread of a mucous colitis irritation caused by thread worms or bilharzia chronic constipation, injury from scybulous masses foreign bodies or hæmorrhoids. It is invariably present in conjunction with carcinoma of the rectum. Dysenteric proctitis is secondary to either amœbic or bacillary dysentery in the colon. Gonococcal proctitis occurs in women owing to the spread of infection from the vulva and in men from sexual perversions. Syphilitic and tuberculous proctitis are ulcerative in type (see below).

The *symptoms* are pain in the perineum and in the pelvis, sometimes referred down the thighs tenesmus and mucoid diarrhoea with pruritus or excoriation of the anal skin.

*Treatment* is directed toward the cause. Local treatment consists in rest in bed hot hip baths twice daily and irrigation of the rectum with a warm solution of 1 : 10 000 silver nitrate or of sulphapyridine. Very mild aperients such as liquid paraffin, are to be used.

### FISSURE-IN ANO

Fissure-in Ano is a narrow elongated ulcer at the mucocutaneous junction lying within the sphere of action of the subcutaneous segment of the external sphincter muscle resulting from the tearing of the mucous membrane by a hard fragment of faeces or by a foreign body. It is

the bladder or vagina in the female. In the male the fistula must cause a urinary infection and a colostomy should be done. In the female a fistula into the vagina can safely be left provided the opening is sufficient to allow proper evacuation without obstruction. On the approach of puberty the question of plastic operation or colostomy will need to be considered.

### INJURIES

The rectum may be injured in a variety of ways (1) in obstetrics when the perineum is torn during delivery or the parts are injured by forceps (2) by falls on spiked objects (3) by the unskilled use of the sigmoidoscope or rectal tubes (4) during operations on the male urethra and prostate and (5) by a variety of instruments used by criminals or lunatics.

The *symptoms* are primarily shock, pain and hæmorrhage, and later those due to consequent infection of the pelvic and ischio-rectal cellular tissues or of the peritoneal cavity.

*Treatment* is directed to an immediate recognition of the extent of the damage. An anæsthetic must be given and the rectum carefully examined. Minor tears require nothing but local cleaning and rest in bed, with a careful watch for any inflammatory complication. Severe tears will need suturing and tears into the peritoneal cavity call for laparotomy suture and a temporary colostomy till the rent has healed. In all penetrating wounds of the rectum anti-gas gangrene serum, sulphadiazine and terramycin should be given.

The rectum may also be injured by foreign bodies which have been swallowed e.g. tooth plates, small bones or pieces of shell or claws of shellfish or again by those formed in the body such as gall-stones or enteroliths. Sharp foreign bodies are usually driven into a crypt of Morgagni during defæcation and turn over so that they lie horizontally across the lumen at the anorectal junction. The symptoms are typical. During defæcation sudden intolerable pain is experienced in the anal canal, and in spite of complete rest it continues without cessation. Immediate relief follows the removal of the foreign body but careful watch must be kept for five days lest ischio-rectal inflammation or a fissure-in-ano result.

### PROLAPSE OF THE RECTUM

Prolapse of the rectum may be complete or incomplete. Incomplete prolapse is the commoner and consists in the protrusion of a cuff of mucous membrane beyond the anal margin. In complete prolapse the whole thickness of the rectal wall protrudes and two degrees are described. In the first the peritoneum is unaffected while in the second the lowest part of the pouch of Douglas is drawn down between the prolapsed layers.

Prolapse in children is a common occurrence. The underlying weakness of the muscles is always an indication of a debilitated condition following illness or malnutrition. Accessory factors are those which cause undue straining, such as diarrhoea, constipation, thread

worms rectal polypi whooping-cough chronic bronchitis phimosis or vesical calculi

Prolapse in adults is common in women as a sequel to the weakening of the pelvic muscles during childbirth. In men it is a symptom of local disease e.g. hæmorrhoids rectal polypi carcinoma of the rectum or enlarged prostate

The *diagnosis* is made by defining the continuity of the prolapsed mucous membrane with the anal skin. The protruding apex of an intussusception or a prolapsed rectal polyp alone can cause confusion.

*Treatment* should be directed towards the cause. Simple local treatment is certain to fail unless the predisposing factor has been removed. Small children should be made to pass their motions lying on their side after which the prolapse is replaced and the buttocks firmly strapped together. In women whose rectal prolapse is merely a part of a general weakening of the pelvic floor perineorrhaphy and colporrhaphy will cure the rectal condition. In other cases partial prolapse and minor degrees of complete prolapse may be cured by four linear cauterisations of the mucous membrane in its long axis. More severe cases are treated by injection of sodium morrhuate or a solution of quinine into the ischio-rectal fossæ and into the hollow of the sacrum. Cases with a very patulous anus are treated by a plastic operation upon the external sphincter behind the bowel. Finally very advanced examples will require resection of the extruded bowel.

### INFLAMMATORY DISEASES OF THE RECTUM

Proctitis is due to the same causes as colitis and the two conditions may coexist. Catarrhal proctitis is due either to downward spread of a mucous colitis irritation caused by thread worms or bilharzia chronic constipation, injury from scybalous masses foreign bodies or hæmorrhoids. It is invariably present in conjunction with carcinoma of the rectum. Dysenteric proctitis is secondary to either amœbic or bacillary dysentery in the colon. Gonococcal proctitis occurs in women owing to the spread of infection from the vulva and in men from sexual perversions. Syphilitic and tuberculous proctitis are ulcerative in type (see below).

The *symptoms* are pain in the perineum and in the pelvis, sometimes referred down the thighs tenesmus and mucoid diarrhoea with pruritus or excoriation of the anal skin.

*Treatment* is directed toward the cause. Local treatment consists in rest in bed hot hip baths twice daily and irrigation of the rectum with a warm solution of 1 10 000 silver nitrate or of sulphapyridine. Very mild aperients such as liquid paraffin, are to be used.

### FISSURE-IN ANO

Fissure-in Ano is a narrow elongated ulcer at the mucocutaneous junction lying within the sphere of action of the subcutaneous segment of the external sphincter muscle resulting from the tearing of the mucous membrane by a hard fragment of fæces or by a foreign body. It is



the bladder or vagina in the female. In the male the fistula must cause a urinary infection and a colostomy should be done. In the female a fistula into the vagina can safely be left, provided the opening is sufficient to allow proper evacuation without obstruction. On the approach of puberty the question of plastic operation or colostomy will need to be considered.

### INJURIES

The rectum may be injured in a variety of ways (1) in obstetrics when the perineum is torn during delivery or the parts are injured by forceps (2) by falls on spiked objects (3) by the unskilled use of the sigmoidoscope or rectal tubes (4) during operations on the male urethra and prostate and (5) by a variety of instruments used by criminals or lunatics.

The symptoms are primarily shock, pain and hæmorrhage and later those due to consequent infection of the pelvic and ischio-rectal cellular tissues or of the peritoneal cavity.

Treatment is directed to an immediate recognition of the extent of the damage. An anæsthetic must be given and the rectum carefully examined. Minor tears require nothing but local cleaning and rest in bed with a careful watch for any inflammatory complication. Severe tears will need suturing and tears into the peritoneal cavity call for laparotomy suture and a temporary colostomy till the rent has healed. In all penetrating wounds of the rectum anti-gas gangrene serum, sulphadiazine and terramycin should be given.

The rectum may also be injured by foreign bodies which have been swallowed e.g. tooth plates, small bones or pieces of shell or claws of shellfish, or again by those formed in the body such as gall-stones or enteroliths. Sharp foreign bodies are usually driven into a crypt of Morgagni during defæcation and turn over so that they lie horizontally across the lumen at the anorectal junction. The symptoms are typical. During defæcation sudden intolerable pain is experienced in the anal canal and in spite of complete rest it continues without cessation. Immediate relief follows the removal of the foreign body but careful watch must be kept for five days lest ischio-rectal inflammation or a fissure-in ano result.

### PROLAPSE OF THE RECTUM

Prolapse of the rectum may be complete or incomplete. Incomplete prolapse is the commoner and consists in the protrusion of a cuff of mucous membrane beyond the anal margin. In complete prolapse the whole thickness of the rectal wall protrudes and two degrees are described. In the first the peritoneum is unaffected, while in the second the lowest part of the pouch of Douglas is drawn down between the prolapsed layers.

Prolapse in children is a common occurrence. The underlying weakness of the muscles is always an indication of a debilitated condition following illness or malnutrition. Accessory factors are those which cause undue straining such as diarrhoea, constipation, thread

worms rectal polyp, whooping-cough chronic bronchitis phimosi or vesical calculi

Prolapse in adults is common in women as a sequel to the weakening of the pelvic muscles during childbirth. In men it is a symptom of local disease e.g. hæmorrhoids rectal polyp carcinoma of the rectum or enlarged prostate

The *diagnosis* is made by defining the continuity of the prolapsed mucous membrane with the anal skin. The protruding apex of an intussusception or a prolapsed rectal polyp alone can cause confusion.

*Treatment* should be directed towards the cause. Simple local treatment is certain to fail unless the predisposing factor has been removed. Small children should be made to pass their motions lying on their side after which the prolapse is replaced and the buttocks firmly strapped together. In women whose rectal prolapse is merely a part of a general weakening of the pelvic floor perineorrhaphy and colporrhaphy will cure the rectal condition. In other cases partial prolapse and minor degrees of complete prolapse may be cured by four linear cauterisations of the mucous membrane in its long axis. More severe cases are treated by injection of sodium morrhuate or a solution of quinine into the ischio-rectal fossæ and into the hollow of the sacrum. Cases with a very patulous anus are treated by a plastic operation upon the external sphincter behind the bowel. Finally very advanced examples will require resection of the extruded bowel.

### INFLAMMATORY DISEASES OF THE RECTUM

Proctitis is due to the same causes as colitis and the two conditions may coexist. Catarrhal proctitis is due either to downward spread of a mucous colitis irritation caused by thread worms or bilharzia chronic constipation injury from scybalous masses foreign bodies or hæmorrhoids. It is invariably present in conjunction with carcinoma of the rectum. Dysenteric proctitis is secondary to either amœbic or bacillary dysentery in the colon. Gonococcal proctitis occurs in women owing to the spread of infection from the vulva and in men from sexual perversions. Syphilitic and tuberculous proctitis are ulcerative in type (see below).

The *symptoms* are pain in the perineum and in the pelvis sometimes referred down the thighs tenesmus and mucoid diarrhoea with pruritus or excoriation of the anal skin.

*Treatment* is directed toward the cause. Local treatment consists in rest in bed, hot hip baths twice daily and irrigation of the rectum with a warm solution of 1 : 10 000 silver nitrate or of sulphapyridine. Very mild aperients, such as liquid paraffin are to be used.

### FISSURE-IN ANO

Fissure-in Ano is a narrow elongated ulcer at the mucocutaneous junction lying within the sphere of action of the subcutaneous segment of the external sphincter muscle resulting from the tearing of the mucous membrane by a hard fragment of faeces or by a foreign body. It is

narrowly triangular in shape its apex reaching Hilton's line its lower limit the true skin at the anal margin while its long axis is at right angles to the fibres of the external sphincter. It usually lies in the middle line of the posterior surface of the anal canal or a little to its right or left. Usually superficial, it may expose the fibres of the external sphincter in its base.

It cannot be seen until the margins of the anal opening are separated when it appears as a purple-coloured ulcer with thin edges and a few weakly granulations. Its lower limit is often overlapped by a small fold of torn-down skin known as a 'sentinel pile'. It is exquisitely tender and examination is difficult.

*Symptoms*—Severe pain is experienced when the bowel is emptied, and continues for five to fifteen minutes in early cases but may last for two hours in long-standing ones. A little blood and mucus may be noticed.

*Treatment* is palliative and operative. Palliative treatment should be reserved for small recent fissures which have not exposed the fibres of the external sphincter. Constipation must be overcome so that a regular soft stool is voided daily. Fat stool, wool is used instead of paper and the parts are afterwards washed with soap and water dried and anointed with a mild mercurial ointment.

Treatment by injection has become the standard method and rarely fails to bring about healing. Gabriel claims that recurrences are probable afterwards but this has not been our experience. Ten cubic centimetres of procaine are injected in such a way that the tissues immediately subjacent to the fissure are infiltrated and then the posterior third of the circumference of the subcutaneous external sphincter is injected.

Operative treatment consists in removing the sentinel pile excising the fissure and dividing the fibres of the muscle at right angles to its long axis so that it is temporarily thrown out of action and the ulcer thus enabled to heal. The sphincter may also be paralysed by stretching but this should never be done except by the expert as incontinence has been known to follow overstretching. The healing process is accelerated by the use of infra red radiation after operation.

## ULCERATION OF THE RECTUM

1 *Dysenteric Ulcers*.—In dysentery the mucous membrane becomes congested and cedematous and numerous small ulcers form. These rapidly coalesce to produce a large ulcer with a sinuous margin and smooth floor. The condition may lead to perirectal suppuration and ischio-rectal abscess and later to stricture.

2 *Tuberculous Ulcers* are found usually in the crypts of Morgagni in sufferers from other forms of tuberculosis especially in the lungs. The ulcer itself is typical having pale undermined edges and greyish weakly granulations but in the rectum it is surrounded by a ring of unusually firm satellite tubercles which give an induration rarely met with in other tuberculous lesions. Ischio-rectal abscess and fistula are very common sequelae.

**3 Syphilitic Ulcers** are not so frequent as was previously believed and as is still taught by French pathologists. The primary chancre is occasionally seen at or just within the anal orifice in both sexes. It is a painless indurated ulcer accompanied by painless hard and discrete glands in the inguinal regions. Condylomata are a common secondary manifestation. Gummatous ulcers are seen at the anal margin, where they present the typical punched-out appearance. In the anal canal and lower end of the rectum a massive induration can occur with one or more gummatous ulcers. This type tends to stricture formation later.

*Symptoms*—Rectal ulceration occurs after 35 years of age in women more frequently than men. The symptoms depend more on the situation of the ulcer than on its cause for all varieties produce a nearly identical picture. The higher the ulcer the less is the discomfort. Those near the sphincter give severe pain, tenesmus, diarrhoea and a rapid deterioration of the general health.

The patient will first notice that immediately on getting out of bed in the morning there is an urgent desire to empty the bowel but a disappointingly small stool of thin, watery mucus is passed without much relief. Tenesmus continues and only after several attempts will a satisfactory faecal stool be evacuated, and comparative comfort assured for the rest of the day. Later on, as the ulcer extends there will be a constant dull aching pain with tenesmus persisting throughout the day. The constitutional effects are serious the patient being mentally distressed as well as physically weak.

*Treatment*—The underlying cause of the ulceration must be energetically treated. Specific treatment if applicable will do more good than local measures which latter are directed chiefly to the relief of symptoms. The patient must be put to bed and the action of the bowel regulated so that a soft well formed stool is passed daily. Irrigation with warm boracic lotion, or with a 1 : 10 000 silver nitrate solution, brings considerable temporary relief. Single ulcers may be scraped or excised after stretching the sphincters but in severe cases a colostomy is required to keep the rectum clean before the ulcer will heal.

A careful watch must be kept for such complications as ischio-rectal abscess, fistula or stricture.

### STRICTURE OF THE RECTUM

Stricture of the rectum is due to cicatricial contraction which may result from any of the following causes—

**I Congenital**.—These defects have been dealt with (p 685). Congenital narrowing at the level of the cloacal membrane may pass unnoticed until late in life when chronic constipation and difficult defecation cause patients to seek advice. Examination reveals a narrow ring within the anal canal, the margin of which may show one or more fissures.

**II Inflammatory**—Rectal ulceration due to dysentery, tuberculosis, gonorrhoea or syphilis may lead to stricture.

3 **Traumatic.**—Penetrating wounds and operations for prolapse or hæmorrhoids (e.g., Whitehead's) are sometimes followed by contraction of the scar. Those following radium treatment come in this category.

#### 4 **Neoplastic.**

5 **Pelvic rectal cellulitis and abscess** resulting from puerperal sepsis may lead to a horse-shoe arrangement of indurated tissue around the bowel.

The stricture is either annular or tubular. carcinoma gives a fibrous ring-constriction while dysentery is followed by tubular thickening over a considerable length of rectal wall. It is more common in women than men and occurs mostly between the ages of twenty five to forty five years. The bowel above the stricture is distended and hypertrophied and the mucous membrane is in a state of chronic inflammation with small stercoral ulcers. The state of the gut below depends on the site of the obstruction. When the stricture is high up the rectum is thin walled, atrophic and ballooned, with internal hæmorrhoids prominent whereas low strictures cause weakening of the sphincters with incontinence and prolapse of mucous membrane.

**Symptoms.**—There will be a history of the causative disease. High strictures give the picture of chronic intestinal obstruction, i.e., gradually increasing constipation with alternating attacks of "spurious diarrhoea," the passage of blood and mucus but an absence of pain. In the low stricture pain is severe, control is lost and blood and mucus escape apart from defæcation, prolapse of the mucous membrane and internal piles being present. If scybalous masses collect above the stricture frequent attacks of diarrhoea occur without affording any relief while later the obstruction may become complete and the symptoms and signs of acute intestinal obstruction appear.

The stricture is easily located by the finger or the proctoscope and its nature is determined by its appearance and its history.

**Treatment.**—If the causative disease is still active appropriate measures must be directed to it and if the stricture is due to carcinoma radical removal must be advised.

The treatment of the fibrous stricture is not satisfactory. Gradual dilatation with gum-elastic bougies should be tried first. If the stricture yields bougies must be passed and retained in position for five minutes daily for a fortnight and then an alternate day month

## PERIRECTAL AND PERIANAL ABSCESSSES

Abscesses around the rectum and anal margin are of common occurrence in adult life males being affected more frequently than females. The infecting organisms tend to be of low virulence and the pus spreads along the paths of least resistance to reach either skin or mucous membrane so that sinuses or fistulae are likely to follow. The common infecting organisms are *Bacillus coli*, staphylococci and streptococci, usually in mixed culture and in a certain number of cases tubercle bacilli will also be identified. Very rarely gas forming organisms are responsible for a fatal form of perirectal infection.

Perianal Abscess differs in no way from a simple boil and only assumes importance owing to its tendency to burrow and so lead to a superficial sinus or an ischio-rectal abscess. It follows infection of a hair follicle sebaceous gland or thrombosed external pile, an abrasion from riding a horse or a bicycle or from rowing may be a predisposing factor.

These abscesses occur at or near the anal margin and give rise to pain and irritation which are made worse by sitting and walking. They appear as small red shiny and fluctuating swellings which are very tender. As defaecation is painful the patient is constipated.

*Treatment*—Early incision is needed to prevent sinus formation and burrowing into the ischio-rectal fossa. A T-shaped incision is made and the edges trimmed away, pus evacuated, necrotic debris scraped out and the cavity lightly packed with paraffin and flanne gauze. The patient must be kept in bed until healing is well advanced and the period is sensibly shortened by infra red radiation.

Submucous Abscess forms beneath the mucous membrane of the lower part of the rectum, and follows trauma by a foreign body or hard fecal mass or an ulcerating internal pile or polypus. Pus forms on one side wall of the rectum and does not spread round the bowel but tracks downwards towards the external sphincter where it will burst through, leading to an internal sinus.

The patient complains of dull throbbing pain inside the bowel which is greatly aggravated during defaecation but which is relieved when the abscess bursts. It is immediately recognised by a digital examination as a soft fluctuating and tender swelling projecting into the lumen of the bowel.

*Treatment*—The sphincter must be dilated under general or low sacral anaesthesia and the mucous membrane incised in the whole length of the abscess cavity which is lightly packed with paraffin and flanne gauze. The patient must be kept in bed for at least a week and the bowel should not be allowed to act for four days.

## ISCHIORECTAL ABSCESS

The ischio-rectal fossae lie on either side of the rectum and communicate with each other behind but are separated in front by the genital canal in each sex. The boundaries of the fossae are (1) above and internal—the levator ani muscles (2) below and internal—the external sphincter muscles (3) external—the obturator internus muscle (4) below—the skin of the

anal region (5) above—the function of the levator ani and obturator internus muscles. At the apex of the fossa in front a small cul-de-sac rests on the triangular ligament (Fig 348).

An **Ischio-rectal Abscess** can be a complication of every type of rectal inflammation and ulceration but the usual form is the result of minor septic conditions in and around the anal canal, e.g. infection of crypts of Morgagni fissures perianal abscesses and hæmorrhoids. Organisms are carried to the fossa by the lymphatics and infection soon spreads throughout it owing to the poor resistance of the fat. If the abscess is not opened pus tracks behind the rectum and invades

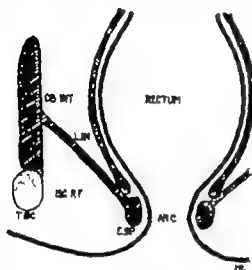

FIG 348

Diagram showing the relations of the ischio-rectal fossa. Reference to the text will make the diagram perfectly clear.

tender swelling appears in the ischio-rectal region and a rectal examination reveals a tender fluctuating mass which does not bulge into the bowel. All symptoms disappear when the abscess bursts, but as the opening is usually small they return as the pus collects again. Retention of urine is a common complication.

**Treatment**—The danger of a fistula forming is so great that the abscess must be opened with the least possible delay. A crucial incision is made and the right-angled corners are snipped away. A finger is introduced to break down all loculations and a strip of rubber tissue introduced. The patient must be kept in bed till healing is well advanced. The cavity is insufflated with sulphanilamide powder and lightly packed daily with paraffin and flavine gauze and irradiated with the infra-red lamp. The skin must not be allowed to heal until the granulation tissue from the healing cavity is flush with the surface. Parenteral penicillin should be given if the organisms are sensitive which is unlikely.

**Pelvic-rectal Abscess** lies above the levator ani in the connective tissues continuous with those of the pelvic cellular tissue planes. It is not usually the result of rectal disease but follows infections of

the opposite fossa, giving rise to the horse-shoe abscess. Pus also burrows towards the rectum and finding its weakest point—the gap between the internal and external sphincters—bursts through into the bowel. In this way a fistulous track is established as soon as the skin is incised or eroded. Certain of these abscesses are tuberculous and are slower and more insidious in their onset and progress.

**Symptoms** are of acute onset. Pain which at first is a dull ache becomes severe and throbbing and is greatly increased by sitting, walking and defæcation. So painful and tender do the parts become that the patient cannot find relief in any position. A red hot and

the bladder and of the female genital organs (e.g. puerperal pelvic cellulitis). Appendix abscesses and diverticulitis may also lead to pelvicorectal abscesses.

The *symptoms* are those of the causative disease and of the pelvic cellulitis. The actual abscess is usually discovered during a rectal examination in these very worrying cases or when it bursts into the rectum. In late cases the pus may track and present above Poupart's ligament.

*Treatment* depends upon the cause. The abscess should be opened either through the rectal wall or in women, through the posterior fornix of the vagina. In spite of the gravity of the illness it is wise to wait for a localised collection to form before operating.

### SINUS AND FISTULA-IN ANO

The imperfect drainage of perianal and perirectal abscesses will lead to the formation of tracks lined by pyogenic granulation tissue. Healing is prevented by the constant muscular movement in this region and, if the track communicates with the bowel, a permanent source of reinfection is established. The term *fistula* denotes a track opening at one end on the skin and at the other on the mucous membrane. Those tracks which open at one end only are *sinuses* and the old term of blind fistulae will be discarded.

An *External Sinus* follows a perianal or ischiorectal abscess which has been opened on the surface and which has failed to heal. A small opening can be seen and pus may be expressed from it. It is by no means common.

An *Internal Sinus* follows a submucous abscess and is still less common. It can be identified as a narrow elongated area of induration in the rectal wall with an opening at its lower margin from which pus can be seen oozing.

*Fistula-in Ano* is more common than it should be. It results from ischiorectal or pelvicorectal suppuration. The opening into the bowel may have occurred before the patient seeks advice and the skin incision into a supposed simple ischiorectal abscess merely completes the fistula which may only be discovered later when the wound refuses to heal. The etiology is precisely similar to that of perirectal inflammation and men are much more frequently affected than women. The possibility of the infection being tuberculous must always be borne in mind.

The track may take a direct line from the bowel to the skin, or it may be tortuous or even branched. A well recognised example of the complicated variety is the *horse shoe fistula* in which the track passes round the rectum behind from one fossa to the other the external opening being on the opposite side to that into the rectum. Three types of fistula are described. (A) the submuscular or subcutaneous fistula runs from skin to anal mucosa and is below the level of the external sphincter. (B) the intermuscular fistula is the commonest of all, the track reaching the rectum between the internal and external sphincters. (C) the supramuscular—the rarest and most serious—



enters the rectum high up above the levator ani and through which the track passes (Fig. 340)

The symptoms are discomfort due to the leakage of pus and fecal stained mucus, and intermittent attacks of pain and tenesmus, when pus collects under tension

Treatment consists in a complete opening up of the track in the whole of its extent together with any ramifications. When it is a simple direct tunnel a malleable probe-pointed director is passed up it and made to project into the rectum, the point then being brought out of the anal orifice. The director is carefully arranged so that it passes exactly at right angles to the long axis of the fibres of the

external sphincter, and the track is laid completely open. The walls are curetted with a sharp spoon, or if very indurated are excised, and the wound is packed with paraffin and flanne gauze and compelled to heal from the bottom.

Horse-shoe fistulae are more difficult to deal with, but the same general principles apply. The external sphincter is divided at the point where the track passes over it to enter the rectum. It should be divided only in one place, and never under any circumstances in more than two

The supramuscular fistula which traverses the levator ani, cannot be treated in a similar manner because incontinence inevitably follows the division of both sphincters and part of the levator ani. A two-stage

operation is performed the upper part of the track above the levator ani being exposed from above the opening in the bowel identified carefully closed and protected by a fascial graft. At a later date the track below the levator is laid open if it has not healed spontaneously. The prognosis in these cases is much better than of old.

In all cases healing can be obtained and recurrences prevented only by the most rigorous after treatment in which the dressings are painful and tedious and may easily be done inefficiently. Every day and after each motion the wound is cleansed and packed with gauze soaked in paraffin and flanne or red lotion. The bowel must be confined for four days after operation when a soft formed stool must be arranged for by suitable aperients. Patients must be kept in bed until healing is complete. This may be greatly accelerated by the use of the infra red lamp.

Complete excision with suture can be used in simple direct fistulae and in many cases of tuberculous infection.

**Fistulae into other Organs.**—Communication between the rectum

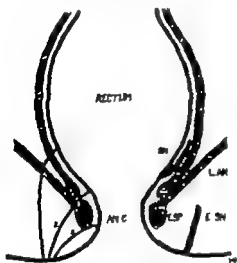

FIG. 340

Diagram illustrating on the right side an internal and an external sinus (I.S.N. and E.S.N.); on the left side the three types of fistula-in-ano, indicated by the figures 1, 2, 3.

and bladder vagina male urethra Fallopian tubes and appendix may follow infection or malignant new growth of these structures

*Treatment* is directed towards the cause and a colostomy may have to be considered

### HAEMORRHOIDS

**Internal Piles.**—The lower end of the rectum is one of the chief sites of venous anastomosis between the portal and systemic circulations. The superior hæmorrhoidal veins which are devoid of valves pass into the portal system, whereas the middle and inferior hæmorrhoidal veins join the systemic circulation. This anastomosis under certain conditions becomes the seat of varicose dilatation in this way establishing the condition known as internal hæmorrhoids or piles.

Each internal pile therefore consists of a nodule of varicose veins and one of the terminal branches of the superior hæmorrhoidal artery which are surrounded by a sparse amount of connective tissue and covered by rectal mucous membrane. One internal pile or more may be present but in well-established cases three major piles will always be found, one situated anteriorly and the other two postero laterally. Internal piles cannot be felt with any certainty on digital examination but are seen through the proctoscope as purple projections from the lower rectal wall, which grow steadily larger and more engorged for the first few moments after the speculum is introduced.

Internal piles are seen in both sexes between the ages of twenty and sixty five years and are due to many causes which may be classed in four groups

1 Idiopathic hæmorrhoids occur in people with no local or general disease and are due to a familial predisposition, as are other forms of varicose veins

2 Constipation is the commonest cause owing to the pressure of inspissated faecal masses on the valveless veins

3 Straining due to enlarged prostate urethral stricture etc

4 Back pressure in the veins e.g. (a) in the rectal wall by carcinoma of the rectum inflammatory and ulcerative diseases and strictures (b) in the portal vein from cirrhosis of the liver heart disease and splenomegaly (c) in pelvic congestion from the gravid uterus uterine and ovarian tumours and diverticulitis

The complications to which internal piles are liable are thrombosis phlebitis periphlebitis ulceration and strangulation.

*Symptoms*—These are hæmorrhage mucous discharge prolapse and pain.

Piles of the First Degree do not come outside the sphincters but will cause the appearance of a few drops of fresh blood with the passage of each motion. There are no other symptoms and if the motions are kept soft and regular there may even be little or no bleeding

Piles of the Second Degree come down with each act of defecation, but return spontaneously or can be easily replaced by the patient. In this stage the piles are well formed polypoid tumours with a broad base and bleeding becomes a prominent symptom. When the piles

have come out their bases are gripped by the external sphincter and intense venous congestion results. As long as they remain out venous blood steadily oozes from them but the bleeding ceases as soon as they are returned into the rectum. If the surface is ulcerated, bright arterial bleeding may be detected and this tends to continue for a time after the piles have been replaced, in which case blood collects and will be passed later either alone or with a faecal motion. The hæmorrhage in second degree piles is often sufficient to cause a marked degree of secondary anaemia. Moderate pain or discomfort is present and some mucus will be passed.

Piles of the Third Degree are combined with a lax sphincter and a state of chronic partial prolapse is found. As a result of constant irritation and infection the mucous membrane covering the piles is converted into transitional or squamous epithelium. Bleeding is trivial or non-existent but the mucous discharge is profuse and leads to irritation and pruritus ani. Pain both locally and in the back is pronounced and patients suffer considerable mental distress and will spend much time daily in a futile effort to replace the prolapsed piles.

*Treatment*—No treatment should be considered until it has been proved that the piles are idiopathic and are not due to any local or general disease. It cannot be emphasised too strongly that internal hæmorrhoids are frequently not a disease but merely a symptom of other pathological lesions. *There can be no excuse for the treatment of hæmorrhoids while an operable carcinoma of the rectum passes unnoticed.*

*General Treatment*—If the cause can be effectively treated the piles will disappear in due course. In pregnancy piles give trouble in the earlier and the later months but no treatment should be advised unless they are causing secondary anaemia, in cirrhosis of the liver and in other causes of portal obstruction local treatment may be undertaken if the piles are causing real distress but the patient must be told that the relief is temporary and that recurrence is to be expected within six months.

Constipation will need attention in every case. The weakest dose of a mild aperient which effects a result should be aimed at good examples being liquid paraffin, phenolphthalein, senna or one of the preparations of biliary and intestinal extracts such as eulaxase or taxol. A careful regulation of the diet will also tend towards a satisfactory result.

*Local Treatment—A Palliative.*—Mild first degree piles may need no attention beyond regulation of the bowels and the use of suppositories or ointments containing an astringent such as witch hazel.

*B Injection.*—Other piles of the first and second degrees should be treated by injection. This method has great advantages being reliable and safe in careful hands needing no anaesthetic and producing little or no pain. Further it can be done in the consulting room with no loss of time from work for the patient. A special syringe with a long narrow barrel, a grooved speculum and a good headlamp are

# THE RECTUM AND ANAL CANAL

697

required. The sclerosing fluid is injected into the base of the pile and not into its most prominent part and great care must be taken to ensure that the needle is introduced into the rectal mucous membrane and not into the anal skin. The following preparations are suitable for the purpose —

R	Ac carbolic	3i
	Zinc chlor	gr 1
	OL olive	3v

5 to 8 minims into each pile

R	Sodii bicarbonat	or	3i
	Ac salicyl		3i
	Glycerini		3i
	Ac carbolic		3ij

5 to 8 minims into each pile

At the first treatment it is wise to inject one pile only and to observe the reaction. On subsequent occasions two may be safely injected unless the patient has had a marked reaction to the first injection. The contraindications to injection are thrombosis ulceration and strangulation. The method must never be used for external piles.

**C Operative.**—Operation is needed in those cases which are not suitable for injection. Piles of the third degree are associated with a patulous sphincter and should be operated upon. The method generally practised in this country is that of ligature and excision. The three main piles are removed with the redundant folds of anal skin no attempt being made to remove any lesser pile lest a fibrous stricture follow.

**Complications** are strangulation thrombosis and ulceration

1 **Strangulation.** A patient who has hitherto been able to replace the prolapsed piles after each motion, finds that the mass cannot be pushed back. The use of lubricants and the prone position fail to bring about reduction and the feeling of congestion and discomfort rapidly passes into severe pain, from which no relief is obtainable. Examination reveals a violet mass of intensely congested and swollen piles firmly gripped above by the sphincter and projecting beyond the anal margin. Gangrene may follow in some cases.

**Treatment.**—The patient must be put to bed, the end of which is raised on blocks and hot compresses applied to the prolapsed mass. An injection of morphia and atropine is given. Within four hours an attempt is made to replace the piles. In a small number of cases this can be done without an anæsthetic but the pain tenderness and spasm are so great that a general anæsthetic is usually necessary. The prolapsed mass is replaced and the sphincter stretched. The patient is kept in bed till all swelling has subsided after which removal of the piles should be advised.

2 **Thrombosis.** An internal pile can become inflamed as the result of phlebitis and periphlebitis. Patients complain of pain tenesmus a mucous discharge and some oedema of the anal margin. The condition

lasts a few days and is usually followed by a general improvement, as the affected pile will shrink up as the thrombus organises.

3 Ulceration.—Strangulated and thrombosed piles may become ulcerated when pain and tenesmus are more prolonged than in simple thrombosis. Patients should be kept in bed the bowels carefully regulated and suitable suppositories or ointment applied locally. An excellent ointment consists of

R	Ung ac tannici	} ss 3i
	Ung stramonii	
	Ung belladonnae	

**External Piles.**—A TRUE EXTERNAL PILE consists of a varicose perianal vein contained in a redundant fold of skin. This may be present independently of or coexist with internal piles. It gives rise to no symptoms until it becomes 'thrombosed,' when the vein ruptures as the result of some severe strain and a clot forms in the fold of skin. This thrombosed external pile presents at the anal margin as a tense spherical, dark blue swelling which is so exquisitely painful and tender that the patient can find no relief.

*Treatment* is incision under a local anaesthetic the clot being shelled out. *Healing* is rapid.

A FALSE EXTERNAL PILE consists of a redundant fold of skin without any venous component. Several of these tags may be present, and give no symptoms except a little local irritation.

**Pruritus Ani.**—Pruritus ani is a condition of itching of the skin surrounding the anus and in women is confluent with pruritus vulvae. The itching may become so intense that the patient's life is made an almost intolerable burden and the general health suffers from constant irritation and sleeplessness. It is always worse at night and in hot weather but in later stages is constantly present. Although it may be an indication of general disease e.g. gout or diabetes it is usually a symptom of rectal disease and no case must be diagnosed as idiopathic until a complete examination has proved the rectum normal. In children intense itching may be caused by thread worms. It has become a well recognised side effect of those sulpha drugs and antibiotics which sterilise the colon. It may be partly controlled by medication with vitamin B complex.

In early stages the skin is dry wrinkled and powdery white in colour but in many cases patients have scratched themselves so vigorously that oedema and surface ulceration are present. Treatment is directed to the cause and if none is found the condition is likely to be very intractable. X ray therapy often achieves a cure and the following ointment is of value —

R	Menthol	gr xv
	Plumbi acet.	gr v
	Calomel	gr iii
	Paraff melle	ad 3i

Gabriel advises extensive subcutaneous injections of procaine all round the anal region especially posteriorly and in some cases removal of wide areas of perianal skin.

## NEW GROWTHS OF THE RECTUM

The growths of the rectum are —

Benign—

Epithelial—adenoma

Connective tissue—fibroma lipoma hæmangioma.

Foreign body reaction— paraffin granuloma

Malignant—

Carcinoma and sarcoma

Carcinoma of the anal margin

**Adenoma.**—The benign tumours of which adenoma is by far the most common, are frequently referred to as rectal polypi and this



FIG. 330

Microscopic drawing of an adenomatous polyp. The high columnar epithelium with goblet cells is well shown.

term includes any of these growths which have a pedicle and are covered with epithelium (Fig. 350)

The adenoma occurs at any age but is especially frequent in children under twelve. It is composed of glandular acini lined with columnar epithelium and its surface is either smooth, fissured or deeply furrowed. As it increases in size its pedicle becomes longer and narrower until although its point of attachment is several inches up the rectal wall the tumour may project through the anal opening. Viewed through a speculum it appears as a soft red mass projecting into the lumen of the rectum.

Multiple adenomata are sometimes seen in the form of soft reddish growths with a fissured warty surface either scattered diffusely over the rectal mucous membrane or covering large confluent areas. They are called diffuse papillomatous adenomata. It is probable that such a condition be regarded as precancerous.

Some hypertrophic adenomatous conditions in the rectal mucosa are not truly neoplastic but are due to chronic irritation or infection, an example of which is that caused by rectal bilharzia.

*Symptoms*—The simple pedunculated adenoma may give no symptoms for some time but ultimately there is a sense of discomfort or irritation, tenesmus, hæmorrhage and prolapse. In the multiple type the symptoms are more severe and hæmorrhage will cause a profound secondary anaemia, while pruritus will result from mucous discharge.



FIG. 251

An ulcerating carcinoma of the rectum.

*Treatment*—The single pedunculated polyp should be removed by placing a ligature round the base of its pedicle and dividing it with curved scissors. Broad based papillomatous growths are excised with the diathermy knife while diffuse multiple adenomata may possibly require removal of the rectum in exceptionally severe cases.

*Fibroma*, arising in the sub-mucous coat and pushing the mucous membrane in front of it as it enlarges may give rise to a rare form of rectal polyp. None of

the other benign connective tissue tumours warrant description.

*Paraffin Granuloma*.—A small but well authenticated number of tumours of the rectum are being reported from St Mark's and many other hospitals of a rectal swelling palpated on digital examination being mistaken for carcinoma. It presents as a firm often hard, tumour in the submucosa over which the mucous membrane is either normal or ulcerated. Some cases seek advice for rectal discomfort, slight bleeding and mucous discharge others are discovered in a rectal examination. They are believed to be due to lubricating material on fingers, proctoscopes or sigmoidoscopes being absorbed through slight local trauma. Caution is needed in diagnosing carcinoma of the rectum in a tumour so obviously giving such atypical signs. In such cases a biopsy may save a patient from a needless resection of the rectum.

#### CARCINOMA

Cancer of the rectum occurs in both sexes, males being affected slightly more commonly than females. It is usually seen after the age

of 40 years but it appears to be on the increase in young people. There have been recently three cases between the ages of 16 and 20 in St Mary's Hospital within eighteen months.

**Pathology**—**Naked-eye appearance** Carcinoma of the rectum assumes three varieties (1) The scirrhous type in which the growth is of low malignancy and the fibrous reaction well developed. The tumour cells tend to spread round the circumference of the gut and a stricture results. Superficial ulceration occurs but does not penetrate deeply. (2) The ulcerating type in which cellular activity is greater and deep ulceration occurs with heaping up of the edges in a manner comparable to that of a squamous-celled carcinoma of the tongue (Fig 351). No stricture occurs but the growth spreads outside the rectal wall at an early stage. (3) The fungating type in which a polypoid mass projects into the lumen, superficial ulceration and deep invasion both being present (Fig 352).

Microscopically the growth is composed of columnar epithelium and is usually arranged in an alveolar and adenomatous manner. Colloid degeneration is common.

The growth spreads by continuity in the rectal wall and to adjacent structures in the pelvis by lymphatics to the glands in the hollow of the sacrum to those along the superior hæmorrhoidal artery and to the aortic glands and finally by the portal vein to the liver. Low rectal growths will invade the anal skin and spread by lymphatics to the inguinal glands. The late results of direct spread will include fistulae into the bladder and vagina, and involvement of the peritoneum in the pelvis.

**Symptoms**—The onset is insidious and the patient may be unaware of serious trouble until the growth is extensive. The symptoms depend to a great extent on the type of growth.

1 The appearance of and the gradual persistent increase in constipation will be the predominant feature of the scirrhous growths together with alternating attacks of spurious diarrhoea. There will be some abdominal discomfort with flatulence and slight distension. Some patients pay so little attention to these symptoms regarding them as an inevitable sign of age that an attack of acute intestinal obstruction first brings the gravity of the situation home to them.

2 Tenesmus is present in all growths of the lower part of the rectum but is less marked if the upper half is affected. It is particularly prominent with ulcerating and fungating growths.

3 Hæmorrhage will occur in all growths but in many cases it is

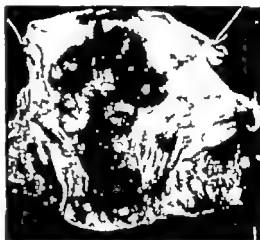

FIG. 352

A fungating carcinoma of the rectum, which may be seen to have grown downwards into the anal canal.



trivial and late in appearance. The passage of large quantities of mucus is present in both ulcerative and fungating tumours.

4 Pain is not a prominent feature. Vague discomfort will be experienced by many patients but only in the malignant ulcers of the lower part of the rectum will pain be pronounced. In later cases when the growth has infiltrated surrounding structures in the pelvis pain from nerve involvement may be very severe and it may be for sciatica that the patient first seeks advice.

5 Haemorrhoids are so common a concomitant of rectal carcinoma that their presence should serve immediately to direct attention to the possibility of a malignant growth.

These symptoms occur in varying degrees of intensity in all cases, and it must be borne in mind that sooner or later in every case infection occurs and proctitis and periproctitis add their quota to the picture. Rectal carcinoma has no specific syndrome but presents a story of chronic intestinal obstruction, of rectal ulceration, or of a combination of the two. In any case the history should not fail to lead to an immediate and exhaustive examination of the rectum and colon.

*Examination*—A digital examination will either reveal stenosis of the bowel, or palpate the hard edges of an ulcer or a fungating polypoid mass with an indurated base. If nothing abnormal is found, a sigmoidoscopy and barium enema examination should be performed.

*Diagnosis*—The obstructive group will need to be distinguished from the many causes of chronic intestinal obstruction, while those with pain, tenesmus and passage of blood and mucus must be differentiated from diseases which produce rectal ulceration.

*Treatment*—Whereas it will be evident in certain cases from a digital examination that the growth is inoperable it is not possible to decide that the tumour is suitable for removal on a rectal examination alone. It is not until the abdomen has been opened that the surgeon can examine the growth from above and explore the abdominal contents for secondary deposits. Enlarged lymph glands in the hollow of the sacrum are not a contraindication to operation but fixation of the growth to the sacrum prostate or bladder invasion of the peritoneum or of the pelvic floor involvement of the lumbar lymphatic glands or of the liver render any radical operation unjustifiable.

Operable growths are dealt with by excision of the rectum, the methods of performing which are described on page 704.

The treatment of inoperable growths is a matter of controversy. If there is a definite stenosis a colostomy must be performed to avoid the possibility of obstruction becoming acute but in those growths without stenosis the value of the colostomy is open to question and many surgeons advise strongly against it. It does however prevent the passage of faeces over the growth and allows the inflammation of the bowel above and around the tumour to subside. As a result, some patients show a marked improvement in their general health, due to the lessening of toxæmia and the relief from pain. Each case must be judged strictly on its merits and the deciding factor will be the relative comfort of the patient with or without the colostomy. Radium therapy in some patients gives considerable relief even if only temporarily.

*The Management of a Colostomy*—Dread of the physical discomfort and the mental distress induced by a colostomy is frequently expressed—not only by patients but by their medical attendants—in the words "It is better to be dead than to have an artificial opening." Ignorance alone can inspire such an opinion for a properly trained and managed colostomy needs attention in the morning only and places no restraint on the patient's activities.

Education begins on the 12th day after operation when the bowel is firmly fixed and the skin incision healed. In the morning the colon should be completely emptied and washed out. A soft rubber catheter is passed well up into the colon and a pint of warm water is slowly run in. Within a minute a profuse action occurs and about

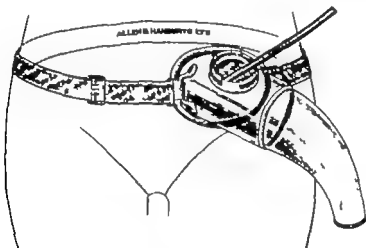

FIG. 353

The colostomy horn shown is set with the rubber catheter entering the upper segment of the bowel for irrigation. (Allen & Hanbury.)

twenty minutes later a second smaller one follows. These are passed into a bowl or directly into the lavatory by means of the St Thomas's Hospital colostomy horn (Fig. 353) which is strapped in position by a belt around the waist. The opening is then gently cleaned, dried and powdered, and as soon as the patient gets up a special belt, e.g. the Agordian belt, is worn in which no cup and no perineal straps are required. An occasional accident will occur at first, but within six weeks the bowel should be trained to perfect behaviour. Attention to diet will be important and individual patients will learn by experience what foodstuffs and fluids must be avoided. Colostomy patients are compelled to spend between thirty and forty minutes each morning in attention to their bowel action, but apart from this they should be in no way handicapped or distressed.

Sarcoma is a very rare growth in the rectum, being seen in children or in adults past 40 years of age. It is a tumour of the submucous tissue and grows inwards towards the lumen, thus producing single or multiple rounded swellings. Red soft masses will be seen through the proctoscope and invasion of the muscle coats occurs. Metastasis is widespread and early.

The *symptoms* are pain discharge of blood and mucus and tenesmus. *Treatment* is rarely practicable

**Carcinoma of the Anal Margin** is a squamous-celled carcinoma, which takes the form either of a warty tumour or of a typical ulcer. The growth is usually slow and enlargement of the inguinal group of lymph glands will be the first sign of metastasis. The appearance of the growth is so typical that it is unlikely to cause difficulty in diagnosis tuberculous and syphilitic lesions being possible alternatives.

*Treatment* is by excision and as this will usually need to include the sphincters a colostomy is a necessary preliminary. The inguinal glands should also be removed. Deep X-ray therapy should be employed for inoperable cases

R. M. HANDFIELD-JONES.

### OPERATIONS ON RECTUM AND ANUS

**A For Fissure-in-Ano.**—Patient in lithotomy position. After gentle dilatation of the anus so exposing the full extent of the fissure this is incised throughout its length and the indurated edges and base removed complete either with a knife or by curetting with a sharp spoon. If a "sentinel pile" is present this is also removed

**B For Fistula.**—Patient in lithotomy position. After anal dilatation the extent of the fistula is investigated with a probe-pointed director down which a knife is run to lay the track wide open. In complete fistula this may involve cutting the external sphincter. This should be done at one place only and at right-angles to the direction of the fibres. Under no circumstances should both sphincters be cut. Where the inner end of the fistula opens above or passes above the internal sphincter the track is exposed from above and the opening in the rectal wall closed (p. 604)

**C For Hemorrhoids.**—(i) *External*—An incision is made directly over the thrombosed vein and the clot is turned out

(ii) *Internal*—Patient in lithotomy position. The anus is gently dilated and each hemorrhoid (there are usually three major protrusions often with satellite piles on either side) is drawn down by a pair of Kocher's forceps and a V shaped incision made with scissors on the outer (skin) aspect of the mass. From this point by blunt or gauze dissection the pile is gradually freed until its base can be clamped transversely with another pair of Kocher's forceps. The redundant mucous membrane and skin distal to these forceps is then cut away and, with the clamp still *in situ*, a transfixion suture of strong catgut or silk passed through the base which is then doubly tied as the forceps are released. The ends of these ligatures are frequently left long—protruding through the anus.

**D For Carcinoma Recti.**—A variety of operations are available and in use for this condition—the method employed in any particular case depending on the type of growth its level in the bowel, its operability (i.e. fixation to surrounding structures and presence of secondaries—local or hepatic) and the patient's general condition. The essential object of the operation is to remove the growth with its immediate lymphatic drainage—as in other malignant neoplasms. As a preliminary in all cases a laparotomy will confirm clinical findings demonstrate the presence or otherwise of local secondary deposits (which do not necessarily vitiate operation) and allow exploration of the liver for possible hepatic metastases.

1 For inoperable cases a left iliac colostomy is performed where obstructive symptoms are predominant and in an attempt to rid the actual

growth of the constant irritation and infection resulting from the passage of feces. With this may be combined a purely palliative removal of the growth from a perineal approach to prevent the pain, bleeding and mucous discharge of an ulcerating or fungating carcinoma.

2 For operable growths the following methods are available —

(a) *Abdomino-perineal Resection*—A laparotomy is first performed and the pelvic colon divided distal to the first major branch of the sigmoid artery. The proximal portion of the pelvic colon is brought out through a separate incision to form a permanent colostomy. (This may be done as a separate operation.) The distal portion and mesocolon are then dissected down to the sacral promontory. the pelvic floor is opened and the dissected colon mesocolon and connective tissue with glands tucked down into the space above the levatores ani. Care must be taken not to injure the left ureter. The pelvic floor is then reconstructed and the peritoneum closed. The patient is gently turned over into the left lateral position the anus sewn up and through a racket-shaped incision (the handle of which allows removal of the coccyx) the anal canal and lower rectum dissected up until cutting of the levatores ani allows delivery of the previously freed pelvic colon. The resulting space is packed with gauze and the wound partially closed over this.

(b) *Perineal*.—With the patient in the lithotomy or left lateral position, the operation is carried out as in the second stage of the abdomino perineal resection until the pelvic floor is reached. The peritoneum is opened and the colon drawn down as far as possible cut across and the proximal end carefully closed with invaginating sutures. This stump can be covered with peritoneum as the pelvic floor is reconstructed. The resultant cavity is packed and closed as before.

This operation is used for growths low in the anorectal canal in patients whose general condition would not stand the more radical procedure. It is unsatisfactory in that it does not allow full removal of the area of lymphatic drainage nor an examination of the liver.

(c) *Combined Synchronous Perineo-abdominal Resection*—In this operation two surgeons work concurrently with the patient in a combined lithotomy Trendelenburg position. Junction is effected at the level of the pelvic floor and the whole length of freed gut from anus (protected by a surrounding rubber glove) to upper third of pelvic colon drawn up into the abdomen and brought out through a separate incision in the left iliac fossa. Not until the pelvic floor has been reconstructed the abdomen closed and the perineal wound packed is the dissected length of gut removed outside the abdominal wall—thus making the procedure practically aseptic. The combined method though still productive of considerable shock affords a great saving in time.

(d) *Anastomatic Methods*—There is no doubt that such methods provide the ideal solution for these cases—many of which would rather perish from their growths than face life with an abdominal artificial anus. The anastomosis can be effected either through the abdomen or through a posterior perineal incision with removal of the coccyx. In the latter case no peritoneal covering is available for the intestinal suture lines and some degree of infection and leakage is almost inevitable. A later tendency to stricture has also to be carefully watched for. The great drawback to all such methods is that they seldom afford an opportunity for really radical surgical removal of the growth and its lymphatic drainage areas. In certain carefully chosen growths—usually early and freely mobile without obviously palpable local metastases—they have given very satisfactory results.

A. E. PORRITT

## CHAPTER XXII

### THE DISEASES OF THE APPENDIX

**SURGICAL ANATOMY**—The vermiform process or appendix is a narrow tube opening at one end into the caecum and being closed at the other. Its length varies from 2 to 20 cm. the average being 9 cm. Its thickness in the normal state from 3 to 7 mm. The natural contents are mucus and the small quantity of liquid faeces that enters it from the caecum. The wall of the organ is similar to that of the colon, being composed of like elements. The *serous coat* is usually complete except at the attachment of the meso-appendix but the normal peritoneal relations vary greatly and any part or whole of the organ may be extra-peritoneally. The *muscular coat* has an outer layer of longitudinal fibres, continuation of the assembled taenia coli and an inner circular one these together forming a complete investment except in some appendices, in which muscular defects leave serous and mucous coats in contact. The *submucous coat* is thick and consists of an uninterrupted layer of lymphoid tissue disposed in nodules which throw the mucous layer into irregular folds. The *mucous lining* resembles that of the colon being a mucus secreting columnar epithelium. At the caecal orifice there is sometimes a semilunar fold that has the appearance of a valve guarding the opening.

**Peritoneum, Blood Supply and Lymph Drainage**—The meso-appendix is a small triangular fold passing from nearly the whole length of the organ to the postero-inferior aspect of the caecum and to the lowest part of the left leaf of the mesentery. In its free border runs the appendicular artery accompanied by the vein passing behind the ileum as it runs from the ileocaecal artery to reach the meso-appendix. Passing from the front of the meso-appendix to the caecum is the inconstant inferior ileocolic fold, forming when present the anterior wall of the internal ileocolic fossa, a small pyramidal cavity bounded by the ileum above and open to the left. This fold is sometimes named the "bloodless fold of Treves," inappropriately since it usually bleeds when cut. The *lymph drainage* of the appendix passes by channels accompanying the blood vessels to the ileocaecal glands that drain the lower end of the ileum and the caecum. Sometimes the appendicular lymphatics are interrupted by lymph nodes in the base of the meso-appendix. From the ileocaecal glands the efferents pass upwards to the lymphatic plexus near the head of the pancreas, where there is an intercommunication between the channels from the appendix, duodenum, biliary apparatus and pancreas.

**Anatomical Variations**—There are many variations in site and disposition of the appendix as also in the conformation of the adjacent caecum. Thus its orifice may be so close to the ileocaecal valve that its base is in contact with the ileum as it turns upwards in approaching its termination, there may be a small pouch of caecum between the appendix and the valve or the appendix may form an axially placed prolongation arising on a conical base from the mid point of the caecal apex. The length of the appendix may be several times that of the base of the meso-appendix in which case the

organ is apt to be bent or coiled such normal flexures being at times responsible for obstruction to the lumen or constituting factors in the precipitation of inflammatory disease

*Its position* may be such that it points upwards and to the right behind the cecum upwards and to the left behind or less commonly in front of the lower ileum downwards and to the right in the iliac fossa or downwards and to the left so that it lies wholly or partly in the pelvis. This pelvic position is of clinical importance the organ may pass over the pelvic brim from an iliac cecum or lie wholly in the pelvic cavity if the cecum is there also. The position of the appendix naturally depends upon the many anatomical variations of the cecum and on the extent of the developmental rotation of the gut around the superior mesenteric artery. Thus it is not unusual for the cecum and the appendix to lie in contact with the under surface of the liver or in any site between this position and the pouch of Douglas. The cecum may be congenitally large or distended by disease so that the base of the appendix is carried downwards unless it is fixed in an extraperitoneal situation in the iliac fossa when the cecum becomes folded backwards on itself. All the above positions should be borne in mind when disease of the organ is in question, and it is important to remember that about one-fifth of all appendices are pelvic in position.

Finally the appendix may occupy a small peritoneal pouch retrocecal or ileocecal, the inconspicuous entrance to which may necessitate a little dissection before its display is possible.

*Surface Marking*—From the foregoing considerations it is obvious that no surface marking can indicate the position of the appendix in any but too vague a way for surgical approach nevertheless its origin in the cecum in many cases underlies MacBurney's point i.e. the junction of the middle and lateral thirds of the right spino-umbilical line.

*Function of the Appendix*—Like the colon the appendix absorbs water from its contents and though the quantity is inconsiderable no other function is known in man. In disease the water-absorbing function is nevertheless important, because it often results in solidification of the contents with partial or complete obstruction of its lumen. Contraction of the appendix may be seen in radiographic examinations but where obstruction of the lumen exists, peristalsis may be incompetent to expel the contents into the cecum when continued dehydration results in the formation of small scybalous masses named stercoliths (Fig. 334). Foreign bodies do not easily enter the appendix unless small or having a motility of their own thus the only ones found at all commonly are small shot seasonally in the game-eating classes and usually passed spontaneously and threadworms which the appendix harbours with the rest of the colon in afflicted persons.



FIG. 334

X-ray showing a large appendicular stercolith, lying free in the peritoneal cavity after the rupture of a gangrenous appendix.

## APPENDICITIS

By appendicitis is meant an acute or chronic inflammation of the organ

## ETIOLOGY

**A Racial.**—Inflammation of the appendix seems to be a disease of modern western civilization and is found especially in peoples whose nutritional habit is the large consumption of cooked protein food but of relatively little cellulose. Even in such races there are groups where the incidence of the disease is low of which the recognised examples are the inmates of institutions providing for reasons of economy low protein dietary and greater preponderance of cellulose-containing foods. Thus prisoners lunatics orphans and others cared for by Poor Law and some charitable authorities have been instanced as rarely suffering from it. The example of lunatics is noteworthy in connection with the fondness of many of them for swallowing indigestible objects because small ingested foreign bodies were at one time thought easily to enter the appendix and so to produce disease. It must be remembered that the refinements of diagnosis in appendicitis are at the present time so efficient that it may be recognised in all its grades from slight congestion to gangrene and that whereas serious appendicitis is diagnosed straight away the minor examples that focus the attention of the private practitioner and constitute the greater proportion of the incidence among his patients are less likely to be brought to the notice of the medical attendant in institutional than in private practice. This is certainly the fact among the mentally afflicted because they can often give no account of their troubles and the diagnosis must be made on physical signs alone. Nevertheless there seems to be little doubt that in Eastern Europe and Asia, where among the country folk the dietaries contain minimal animal protein or none appendicitis is uncommon but when the same people give up their natural frugality with emigration or increasing domestic prosperity the incidence rises to that prevailing among their new associates. A possible explanation of these facts is that the rich cooked food of western civilisation fails to stimulate the colon to its healthy motor activities the appendix thus failing to discharge its contents which when solidified become a possible cause of obstruction to its lumen. Appendicular obstruction is nevertheless only one cause of inflammation and is probably not the sole determining

extremely common disease until the onset of old age. It is said that the end of adolescence coincides with the peak of the incidence.

*C Sex*.—Unlike constipation, which we are accustomed to assign to a like etiology, appendicitis is about twice as common in men as in women.

All these generalisations are interesting facts but none of them should be uppermost in the practitioner's mind when attempting diagnosis in an acute abdominal condition.

### PATHOLOGY

Acute appendicitis is due to the entrance of micro-organisms into the wall, the principal germs being the colon bacillus and the streptococcus in any of its breeds. Anaerobes are met with also and may be responsible for the offensive smell of pus from appendicular abscesses but they are often saprophytic secondary growths in the exudate rather than pathogenic organisms. Thus a patient in whose abdomen there exists a large abscess containing unpleasantly offensive pus may suffer a relatively slight toxæmia. Organisms may arrive in the appendicular wall by the two routes of direct spread from the contents or from the blood stream. Evidence of the existence of hæmatogenous infections is mostly clinical and rarely confirmed by culture being found for example in the sequence of appendicitis following quickly in the trail of upper respiratory infections so that when influenzal attacks are epidemic so also it may be said is acute appendicitis. Such respiratory infections appear primarily in the lymphoid tissues of the pharynx and when appendicular metastasis occurs the lymphoid nodules of the submucosa are the sites selected. There are also the much rarer cases in which similarly inflamed appendices occur as incidents in declared septicæmia. *Infection of the appendix from its contents* also affects the lymphoid tissue though its primary cause is in a large number of cases of an obstructive nature such as any of the following: (a) there may be a stercolith in the lumen which prevents evacuation of mucus or much more rarely a foreign body; (b) there may be a sharp bend in the appendix due to the conformation of the peritoneal folds and if the distal part becomes distended such a bend may become an impassable kink with resulting complete obstruction. With stagnation of the contents and increasing distension of the organ the contained mucus becomes highly infected and the starting point of inflammation; (c) earlier attacks of inflammation may have produced scarring constricting the lumen.

In typical examples these two modes of infection result in distinct morbid appearances. In blood-stream infections the whole length of the appendix is commonly swollen or if part only the affected portion fades into the normal without sharp dividing lines. The wall is thickened by œdema and exudate is seen on the surface; the organ is turgid and no longer flexible or contractile yet the mucosa may be little affected in an early case and the contents neither increased nor greatly altered in character. As the disease progresses the mucosa may become as



intensely inflamed as the other coats so that the condition of the appendix now becomes indistinguishable from one due to the other type of infection i.e. that coming from the lumen. Such acute blood borne infections vary in gravity from the mild to the intensely toxic and are often streptococcal. As a sub-group of this variety are those uncommon cases in which a streptococcal septicæmia settles down in the appendix the appendicitis then having much the same relation to the generalised infection as has a pyæmia or what is called a fixation abscess. Hamatogenous infection of the appendix may proceed from inflammation to gangrene necrosis appearing first in the mucosa after the contents have become severely infected but until this happens the liability to perforation is slight. Nevertheless peritonitis is common in the absence of perforation, which is not surprising since an inflammation of the substance of the wall may reach the peritoneum before affecting the mucosa. In the blood borne group there should probably be included those septicæmic cases where there is an associated phlebitis spreading from the appendicular vein to the ileocolic and possibly even to the superior mesenteric vein.

Appendicitis due to infection from the contents is often but not necessarily the result of obstruction to normal evacuation which indeed if not the activating cause may prove a potent factor in determining the evolution of the disease. In a typical obstructive case there is a kink proximal to which if the obstruction is away from the base the appendix is normal at the onset and only later affected by spread of inflammation in the wall. The mucosa rapidly becomes congested then hæmorrhagic and at length gangrenous. The organ distends and its wall becomes secondarily infected so that at one stage the mucosa may be on the verge of gangrene but the muscular and serous coats are hardly affected. With the progress of the disease all the coats are inevitably inflamed and unless subsidence occurs gangrene of the wall initiates perforation with escape of highly infected contents. Such a perforation may occur anywhere but is most typically seen at a point where pressure of a stercolith has precipitated infective gangrene of the mucosa. It is a curiosity of morbid anatomy that the tip of the appendix habitually escapes until a late stage though it might have been expected that distension would early cut off the blood supply to the distal extremity. The consequences of perforation are noticed in relation to the effects on the peritoneum (see below) nevertheless a common site for perforation is the attachment of the meso-appendix in which an abscess then develops often causing localised thrombosis of the appendicular venules. In obstructive appendicitis when such changes occur but stop short of perforation and then subside scarring of the appendix will result the consequences of which will be described among the effects of chronic appendicitis.

#### THE EFFECTS OF APPENDICITIS ON THE PERITONEUM

Inflammation of the appendix affecting the serous coat causes local peritonitis having the usual characters of fibrinous exudate and fluid

**effusion** The character and progress of the peritonitis depend upon the nature of the organism and the route by which infection reaches the serous membrane. Thus sometimes there is little fibrin and consequently little localisation of the inflammation by adhesive peritonitis such infections being often streptococcal in origin. Though many are of the severest and most dangerous types others are mild infections which patients are easily able to overcome. At other times there may be a fibrinous exudate that completely seals the infected area and again many of these are trivial while others are of the greatest severity. In the former cases the sealing process rapidly brings an end to the spread of the disease and with the subsidence of the appendicular infection the patient effects a speedy natural cure. In the latter it may be that the localisation of the disease by fibrin results in the walling-off of an *abscess* which once formed may behave in several ways. Thus it may be completely absorbed it may grow to an enormous size as a localised abscess the remainder of the peritoneum being unaffected or it may rupture either into the peritoneal cavity into a hollow viscus or on to the surface in the peritoneal rupture reinfection of the cavity with a new and diffuse peritonitis results. Between the two extremes of watertight sealing and complete failure to localise there are numerous cases of partial sealing in which the degree of adhesive peritonitis is insufficient to prevent diffusion and in which as a consequence a partially localised abscess occupies the centre of a diffusing peritonitis. These cases may end either in final complete localisation followed by absorption and recovery or in progressive diffuse peritonitis with all its attendant horrors. It follows from what has been said that if a distended inflamed appendix bursts when adhesions to its serous surface are already well formed a localised abscess is the likely consequence but that with rupture of such an appendix into a peritoneal cavity so far unaffected or the seat of a serous effusion the results of the entrance of grossly infected appendicular contents are likely to be perilous. Herein lies the danger of obstructive appendicitis as has been clearly pointed out by Sir David Wilkie and if as is easily possible the symptoms of the disease when confined to the appendix itself are undervalued in their importance the explosion of the highly infected contents into the peritoneal cavity may change the clinical appearances from those of a trivial disorder into the indications of sheer disaster. The general effects on the peritoneum and its contained organs receive reference in the chapter on Peritonitis (p. 577).

The structures that by adhesion may prevent the spread of peritonitis are naturally the other abdominal contents of which the omentum small intestine cæcum and ascending colon mesentery and pelvic organs are all common examples. When the appendix lies behind the cæcum or ascending colon the extraperitoneal fat forms the posterior wall of an abscess the colon the anterior. Where an abscess has been permitted to undergo spontaneous absorption there is usually death of some of the omental, epiploic or extra-peritoneal fat which then presents the white appearance of necrotic and saponified fat.

## CHRONIC APPENDICITIS

By this term is meant the clinical state resulting from effects either of recurring mild acute or subacute attacks or of dysfunction owing to the disposition peritoneal relations or conformation of the appendix associated possibly with depression of the motor activities of the colon. Nevertheless a true chronic progressive inflammation of the appendix is occasionally seen in which the appendix is thickened firm fibrous and of an ivory colour sometimes by its appearance even suggesting the possibility that the infection may be by the tubercle bacillus a supposition very rarely borne out by bacterial or histological investigation. In the milder degrees of chronic appendicitis first referred to there are the effects of kinks in producing appendicular pain and what must be called reflex effects on certain sections of the alimentary canal. With grosser change there may be thick fibrous strictures and even complete replacement by fibrous tissue so that the appendix becomes a thin firm white strand. There is also the effect of sloughing of the mucosa with resulting obliteration of the lumen in one place so that the distal part of the organ becomes distended with mucus. If the appendicular wall is weak either from previous localised destruction of the muscle or from a congenital defect and mucus be secreted under pressure, the mucosa may herniate to form a diverticulum or a mucous cyst or alternatively may burst with the eruption of mucus into the peritoneal cavity. Mucous cysts form round themselves by irritation thick fibrous walls whereas mucus bursting into the peritoneal cavity may cause irritative chronic peritonitis in which globules of mucus are surrounded by fibrous tissue and to which the name of *pseudomyxoma peritonei* has been applied.

## ACUTE APPENDICITIS

## CLINICAL PICTURE

The symptoms and signs of acute appendicitis may be grouped according to their pathological origins and for their interpretation may be conveniently assessed as due to the following primary factors (1) The direct effects of acute inflammation of the appendix itself, (2) the effects on other parts of the alimentary canal (3) the effects on neighbouring structures directly involved by local spread (4) the effects on the peritoneum and (5) septicæmic effects.

A The Direct Effects of acute appendicular inflammation are pain, associated abdominal rigidity and deep tenderness fever and coated tongue.

1 Pain often and typically begins as a generalised upper abdominal or umbilical (i.e. central) one. It is frequently of no great severity at the onset but may increase greatly with the passage of a few hours. During the course of a few to twenty four hours it changes its site settling down in that place where the inflamed appendix lies thus

often in the right iliac fossa. The surgeon does not often see the patient before this transference of pain but where he is so fortunate he will usually find that while there may be slight epigastric tenderness there is usually tenderness over the inflamed appendix before the pain is unequivocally centred there. The early tenderness that is directly due to inflammation of the appendix is *deep* is commonly unassociated with any noteworthy degree of cutaneous hyperæsthesia and is situated over the organ. Thus if the appendix lies between the umbilicus and the anterior superior spine there also is the tenderness. With a high lying appendix the tenderness is above the umbilical level in the right hypochondrium, or if lowly placed it may be appreciated just above the inguinal ligament or the right pubic bone according to whether the appendix is lying in the false or true pelvis. The pain may be entirely pelvic and tenderness may then be difficult to discover by abdominal palpation though there is usually some rigidity of the lower right rectus muscle. Rectal or vaginal examination may be necessary to assess the degree of inflammation and position of the appendix. Wherever it may be if the inflammation is of any severity and sufficient time has elapsed for its evolution there is local rigidity of the abdominal wall of an intensity corresponding to that of the pain, a rigidity which increases in degree and extent with the onset of peritonitis. The pain of acute appendicitis is probably associated with distension or turgidity of the organ, and consequently with traction on its mesentery and the parietal peritoneum. It may be constant and increasing from the early hours or it may be colicky in character with intermissions later becoming constant should the attack fail to subside. It is a common event for such pain after increasing for some hours or even days to become rapidly better so that the patient thinks that recovery is at hand when in fact gangrene has supervened with death of the peritoneal coat and rupture of the appendix. Rupture entails peritonitis but in many cases as noted in the section on pathology this long precedes rupture especially in the cases of blood borne infection. Disappearance of the pain unaccompanied by improvement in the patient's general condition or associated with further deterioration is a serious event indicating the onset of gangrene and imminent if not actual rupture. Appendicitis pain varies in intensity and type not only with the severity of the infection but also with its anatomical, hæmatogenous or obstructive origin. In the early stages of the last variety pain may be slight and colicky and may thus fail to excite the attention which its origin demands in view of the fact that the obstructed appendix is more prone to rupture than the clear one. Herein lies its danger for the early symptoms of appendicular obstruction with inflammation may be slight and no more severe than the patient has accustomed himself (and unluckily perhaps his doctor) to neglect for a few days on previous occasions when in fact the attacks have been appendicular in origin. Yet rupture at once changes the situation so that the patient rapidly becomes gravely ill from peritonitis as the result of which the pain returns but now assumes the characters and distribution typical of peritoneal involvement. In this short account of the pain of appendicitis the

writer has made no attempt to assess the claims of the various theories of origin and nature of visceral pain but has merely described the well known clinical manifestations of the diseased appendix

2 *Fever*—In mild cases the temperature may rise to 99 F or perhaps not at all with moderate severity it rises to 99.4 or more, and in the infrequent examples of extremely severe infection from the onset it may rise to 102° or 103 F such early pyrexia being a serious sign and commoner in hæmatogenous cases than others. With the rise of temperature the pulse has an increased frequency according to the intensity of the infection but in the absence of peritonitis it is not often more frequent than 80 per minute nor is it of poor volume

3 *The Tongue* in the early hours of acute appendicitis is a valuable clue to the nature of the disease. When we are attempting to distinguish between the early appendicitis and a mild gastro-intestinal upset a tongue just dry and coated with a film of fur so thin and transparent that the natural pink of the tongue may be seen through it provides a diagnostic sign of great importance. It is so slight as hardly to be noticeable unless a knowledge of its value has quickened the practitioner's attention. As the disease progresses the tongue becomes drier and more thickly coated and these later changes will be described with the effects of the progress of the disease

*B The Effects on other Parts of the Alimentary Canal.*—These may be called reflex and are as follows —

1 *Nausea and Vomiting*—As with any other abdominal catastrophe, vomiting (or nausea) is the rule at the onset. It is often a single vomit and in any case is unlikely to be persistent unless due to one or other of the causes named under headings C and D. It is frequently absent in patients in whom the disease is mild and also in those who are suffering from an exacerbation of acute inflammation in an already diseased organ

2 *Colicky Pain* of intestinal origin is often seen and may be difficult to distinguish from appendicular pain which is itself undergoing recurring exacerbation and remission. Such colicky pain is frequently seen in pelvic appendicitis

3 *Constipation* is usual when the attack is well established, but earlier there are often one or more actions of the bowel. It is not so complete as to prevent the passage of gas in the absence of more serious complications. It is easily overcome by the injudicious exhibition of aperients

4 *Diarrhoea* sometimes occurs early with a few actions, but when persistent it is due to one of the causes noted in groups C and D. Diarrhoea of the reflex type produces normal or fluid stools without either blood or mucus

*C Effects on Neighbouring Structures by Direct Involvement.*—

1 *The Urinary System.*—Pelvic appendicitis causes pain and frequency of micturition as soon as the bladder wall is involved in the inflammation. There may be a few red blood cells and pus cells in the urine but visible pus or blood points to an unfortunate delay in establishing the diagnosis of appendicitis. The right ureter is occasionally involved with similar symptoms

■ *The Small Intestine*—Escape of toxic contents from a pelvic appendix may result in dysfunction of the small bowel. Colicky pains are common in neglected patients and partial obstruction may be due to kinking of the ileum should its coils become involved in the formation of an abscess wall. Between the onset of the colicky pain and the development of obstruction abdominal distension appears and with it vomiting of an irritative character. If the obstruction is not relieved the vomiting takes on a regurgitant nature.

3 *The Large Intestine*—When the colon is affected the usual effect is diarrhoea with the passage of mucus and if the rectum is involved there is tenesmus with the passage of large quantities of mucus and often of blood. An associated difficulty in getting rid of faeces is due to the simultaneous involvement of the small intestine and this combination of mucous tenesmus with intestinal obstruction has been named by Sampson Handley 'ileus duplex'.

4 *The Female Pelvic Organs* may possibly show signs of involvement by the presence of leucorrhoea or menorrhagia.

5 The right ilioas psoas and obturator internus muscles may go into spasm. As a result the right hip may be flexed or there is pain on or resistance to hyperextension and rotation of the joint.

D *Effects on the Peritoneum*.—The majority of cases of acute appendicitis show evidence of the existence of peritonitis of some grade which may be local, diffuse or spreading. The signs of its presence are pain, rigidity and tenderness. Where peritonitis is strictly localised to the serous coat the pain, tenderness and rigidity are hardly greater in extent than when there is no peritonitis at all, but when this is spreading these three signs affect a larger area of the abdomen, corresponding to the extent of the spread. They are not necessarily seen together in equal intensity and each merits a short individual reference.

*Pain* is severest in the early stages of peritonitis while it is spreading to neighbouring parts of the cavity. It remains intense until the infection has become widespread or until localisation into a well-walled abscess has occurred. In the former event with the advent of severe toxæmia and other effects of general peritonitis all pain may disappear but when it does so the patient is moribund.

*Tenderness* in peritonitis is essentially deep and not a superficial hyperæsthesia except where the peritoneum of the anterior wall is directly involved when there appears an intense hyperæsthesia corresponding in extent to the area of involved parietal peritoneum. This is often seen where an inflamed appendix is in contact with the anterior peritoneum and the commonest example is when it lies low down in the iliac fossa and far out where the shallowness of the abdominal cavity results in contact with both anterior and posterior walls. Hyperæsthesia may be present in a mild degree with a deeply lying appendix but it is then overshadowed by the deep tenderness and is not therefore of diagnostic importance.

*Rigidity* is the consequence of peritonitis and when this is strictly limited to the appendix rigidity is likewise localised. With diffusion

the rigidity rapidly increases both in intensity and extent. It is often, though by no means always accompanied by immobility of the belly wall and also by localised distension of the abdomen due to local arrest of intestinal movement.

The foregoing signs of appendicitis with peritonitis are of the first importance as they give the examiner information as to the exact site of the appendix in all but late cases as well as the extent of the peritonitis. As regards their value in estimating the position of the appendix important exceptions are those fulminating cases in which the disease appears to begin with perforation and go on at once to diffuse generalised peritonitis a variety that may be impossible to distinguish from perforation of a peptic ulcer.

*Other Clinical Effects*—The temperature rises to 102° F and does not fall until the patient recovers or his condition deteriorates seriously. The pulse rate quickens with the onset of peritonitis and loses volume. In estimating the degree of the affection the pulse is probably the most important guide a poorly sustained small pulse with a frequency of over 120 being of serious import. The tongue becomes dry and thickly coated and in general peritonitis its centre is brown and the edges red and glazed. The face betrays pain and moderate toxæmia at first, but later the typical Hippocratic facies is seen.

Vomiting at some time is the rule. Thus where the attack is initiated by temporary vomiting with the onset of peritonitis this symptom returns. At first irritative in character it later becomes regurgitant and is then an indication of a grave prognosis. Local abdominal distension has been noted. General and marked distension indicates the existence of partial or complete intestinal paralysis and is of the gravest significance. Diarrhoea occurring in appendicitis with peritonitis is a sign of some gravity and an indication that operative relief is urgently needed.

*Local peritonitis and abscess formation* Peritonitis may be confined to the region of the appendix from the beginning and may proceed to the formation of an intraperitoneal abscess which appears as a tender swelling. From the preceding account of the pathology it follows that a more diffuse area of peritonitis with an area of tenderness several inches square may resolve into a much smaller localised abscess though it must never be assumed that such a subsidence may be surely anticipated. There are certain clinical phenomena that accompany this localisation of a more diffuse peritonitis which are noteworthy. The pain is apt to diminish, the tongue becomes clean and moist and the temperature rises. At the same time the more diffuse tenderness and rigidity of the abdomen, which make it difficult to be certain of the presence of a swelling give place to an easily felt localised mass.

*E Septicæmic Phenomena.*—Septicæmia may occur as a feature of most infections but in abdominal inflammation and especially in appendicitis it tends to assume one well known form viz infective phlebitis of the radicle or the trunk of the superior mesenteric vein, leading perhaps to pylophlebitis and multiple abscess of the liver. Some examples of appendicitis seem to be septicæmic from the

beginning the infection tending to spread along the veins. Clinically such cases have high fever and frequent pulse and as soon as the phlebotic process starts a rigor occurs. Tenderness spreads upwards from the appendix and even before it reaches the liver this organ may have become enlarged. The picture of appendicitis with infective thrombosis is thus a very clear one. It should be particularly noted that in appendicitis rigors are so rare that their occurrence is almost certainly diagnostic of infective phlebitis.

### CLINICAL VARIETIES OF ACUTE APPENDICITIS

There are a number of common clinical types of appendicitis made up of the various features described. As regards general severity and progress the following groups may be seen —

1 Appendicitis with little or no peritonitis followed by subsidence.  
2 Appendicitis with early diffusing peritonitis and later abscess formation.

3 Appendicitis with diffusing peritonitis and partial localisation only. Such are likely to progress to general peritonitis.

4 Appendicitis with general peritonitis.

5 Cases of catastrophic violence of onset in which the early stages are so rapid in evolution that they can hardly be said to be recognisable the disease appearing to start with perforation. Such cases may be difficult to distinguish from perforation of a peptic ulcer.

6 Pelvic appendicitis presents a slightly different picture. Pain may be absent from the right iliac fossa and is to be expected above the pubes or even in the left iliac fossa from the spread of infection from the pelvis upwards into the abdomen along the pelvic mesocolon. The tenderness is low down above the pubes and immediately above one or both inguinal ligaments and is more prominent on rectal or vaginal examination. Upper abdominal pain and vomiting are likely to be persistent owing to the affection of the loops of ileum in the pelvis. Later there will be colicky pain due to obstruction. Still later all tenderness except the rectal may disappear the patient then presenting the appearance of intestinal obstruction of unknown origin. Careful attention to the history and a thorough pelvic examination should provide the correct diagnosis. In women neglected pelvic appendicitis may cause serious disease of the tubes and ovaries.

7 Retrocaecal appendicitis. An appendix lying behind the caecum is commonly kinked and thus likely to become obstructed. Preliminary warnings in the form of pain likened to stitch are usual, and with the onset of inflammation, if the appendix is extraperitoneal, not only is tenderness sometimes difficult to discover but actual abscesses may be overlooked owing to their deep situation.

8 Chronic appendix abscess. An appendix abscess may become chronic the early phase failing to receive adequate attention. In such patients a tumour develops in the right iliac fossa and a neoplasm of the caecum or ascending colon is suspected and a radiological examination may be required to settle the diagnosis.



## DIFFERENTIAL DIAGNOSIS

Other Gastro-intestinal Diseases cause some confusion, as for example enteritis. The condition of the tongue has been referred to. The localisation and extent of the tenderness are suggestive being more diffuse in enteritis. Pelvic examination must never be omitted. It is especially important to remember that in children the signs may be so slight as to deceive the inexperienced observer. Enteric fever may present difficulty in its early stages.

**Peritonitis Arising from Disease of other Organs.**—Perforation of all hollow viscera present more severe clinical pictures and should not be a source of confusion except in the unusual cases of appendicitis of fulminating onset described above. A consideration of the symptoms usually enables a correct diagnosis to be made and it should be remembered that a perforated appendix causes a more rapid intoxication with deterioration of the pulse than does the early stage of the perforated peptic ulcer. If the appendix is high in position beneath the liver it may be confused with the gall bladder as the site of inflammation and here the past history and the nature of the onset of the present illness together with the more persistent vomiting of cholecystitis will be helpful.

Acute salpingitis provides great difficulty especially in cases of pelvic appendicitis. The history the presence of a vaginal discharge the higher temperature the later involvement of the tongue painful and frequent micturition and the findings on vaginal examination should serve to distinguish between the two conditions.

**Peritonitis of Hæmatogenous Origin** is seen in streptococcal septicæmia and gonococcal infections may be either ascending from the female genital organs or be carried by the blood stream. Pneumococcal peritonitis is the affection with which we are most often concerned and it is described in Chap. XXVI. It can never be differentiated from appendicitis with absolute certainty and the diagnosis of pneumococcal peritonitis has too frequently led to the death of the patient from an unrecognised appendicitis. All patients therefore in whom pneumococcal peritonitis is suspected must be regarded as possible subjects of acute appendicitis and treated as such.

**Intraperitoneal Hæmorrhage** from any cause but especially when due to a ruptured ectopic gestation or a Graafian follicle may give rise to some doubt. A careful assessment of the symptoms and the clinical signs should suffice to make the diagnosis clear.

**Other Swellings in the Right Iliac Fossa.**—The distinction between chronic appendix abscess, carcinoma ilæocolic tuberculosis and regional ileitis can usually be made by a barium meal examination.

**Diseases of the Right Kidney** provide the greatest difficulties in the diagnosis of appendicitis. In urinary infection with or without stone the temperature is higher and there will be one or more rigors. The full diagnostic problem is discussed in the section on pyelitis (p. 760) suffice it to say here that in every case in which the pain starts in the side a renal lesion should be suspected in preference to an appendicular one.

**Pneumonia.**—The variety of pneumonia which is confused with acute appendicitis is that which produces severe right-sided abdominal pain and rigidity without appreciable signs in the chest. The diagnosis may be extremely difficult the quickened respiration rate the laboured working of the alæ nasi and high placed areas of hyperæsthesia not seen in appendicitis should draw attention to the chest.

### PROGNOSIS OF ACUTE APPENDICITIS

It is probably true that the large majority of patients suffering from acute appendicitis recover but that the disease is highly dangerous to life needs no emphasis. In the absence of serious peritonitis the late effects are adhesions and scarring affecting the whole or part of the organ both of which may lead to kinking the possible consequences of which have been described. It is rare that the appendix is destroyed by the inflammation and it may be said, therefore that a single attack predisposes to others and that with every succeeding attack this predisposition is accentuated.

Where there is peritonitis recovery occurs either by subsidence or with the formation of an abscess which is later drained or absorbed. Recovery from diffusing peritonitis is certainly not the rule without operative intervention and it is in these early cases of spreading peritonitis that early diagnosis and immediate operation have changed the outlook from one of gloom to the prospect of almost certain recovery. Again the absorption of abscesses cannot be anticipated with certainty because there are many possible untoward happenings in the process. Of these the most important is the production of a small intestine obstruction due to pelvic abscess the prognosis of which is always grave.

### TREATMENT OF ACUTE APPENDICITIS

As a general statement the treatment of disease of this apparently useless but undoubtedly dangerous organ is its removal by operation. Hence it may appear surprising that the management of the various grades and stages of this extremely common disorder is not yet standardised and that in certain events the relative merits of expectant and operative treatment are still hotly discussed.

For all Early Cases it is universally agreed that immediate appendicectomy is the correct treatment unless operation implies a high risk on account of other considerations such as disease of the lungs or heart diabetes old age or obesity.

**Appendicitis with Spreading Peritonitis without Localisation.**—Again appendicectomy is the universal practice to remove the appendix in these patients it is the presence of such complications as invalidate any operative intervention. It is necessary to stress the overwhelming importance of applying these principles to children without delay.

**Cases with Peritonitis showing Signs of Localisation.**—It is around these patients that discussion still rages. It is certain that a large number will proceed to complete localisation with or without abscess formation further amongst those in whom an abscess forms a proportion continue to spontaneous recovery by the absorption of the

abscess. It is therefore suggested by some surgeons that this process of natural cure should be given free scope and not interfered with by operation which carries with it the danger of spreading infection to unaffected parts of the peritoneum. They therefore advocate delay with the removal of the appendix at a later date.

Thus in the practice of those who adopt this expectant method the first forty-eight hours of the attack are somewhat arbitrarily taken as the safe period for immediate appendicectomy when they agree that operation should be performed. After the elapse of forty-eight hours they are of opinion that localisation should be awaited. To form a judgment as to the success of this natural localisation the patient must be watched minutely the most important observation being the pulse. If the pulse is increasing in frequency from hour to hour then delay is proved to be useless and operation is undertaken. If the pulse is steady and there is no real deterioration in the general condition all food by the mouth is withheld no opiate is given and a continuous intravenous drip glucose saline is administered. Morphia or similar drug is absolutely forbidden lest its action should mask the effects of a progressive peritonitis at a time when operative relief might be successful. This rule must be as strictly observed as that which enjoins the withholding of morphia from patients suffering from an acute abdominal lesion which has as yet been undiagnosed.

The advocates of delay mention three months as a suitable period to elapse between the subsidence of the abscess and the removal of the appendix. This may frequently prove a safe procedure, but unfortunately there are many difficulties and not a few accidents. The abscess may fail to absorb and produce recurrent pyrexial attacks or in the female pelvis it may cause intractable suppuration of the adnexa necessitating their eventual complete removal and finally it may lead to intestinal obstruction. Further recurrence of the appendicitis may be seen during the prescribed three months and the difficulty of removing the three-month-old inflamed appendix is greatly underrated and may result in the stirring up of the infection with suppuration of the wound. If the expectant treatment proves a failure then it cannot be denied that it is the delaying method which is directly responsible for the deterioration of the patient and further that the life and health of such a patient have been jeopardised by the treatment adopted. Finally it is generally conceded that expectant treatment can only be carried out with safety under the eye of a surgeon or of his assistant so that it is impracticable in a large proportion of a surgeon's practice.

The alternative procedure is to operate on every case without delay provided the patient is fit for it. In the writer's opinion (with which the editors are entirely in agreement) the advantages of the expectant treatment cannot be proved to outweigh its manifest disadvantages. Further the drawbacks to immediate operation are not apparent to him for the following reasons. 1. It is said that in an abscess it may be impossible or injudicious to remove the appendix the cause of the suppuration. In practice this is quite uncommon and in any case this is what happens if a long-delayed abscess needs to be opened.

2 It is said that infection may be disseminated by opening an abscess into the general peritoneal cavity. This might be true but is extremely uncommon. It is obvious that a direct approach to the abscess by a suitable incision is less likely to disseminate infection than a more circuitous one for example a midline incision for an abscess in the iliac fossa. Undoubtedly some suppuration occurs in the abdominal wall, but this is rarely serious and is common to both methods.

Before deciding to operate the surgeon will of course satisfy himself that the patient is fit for it. Where there is severe toxæmia with marked dehydration or the patient is collapsed as a consequence of a recent perforation, resuscitation methods for a few hours are desirable. These include the use of a radiant-heat cradle and the infusion of glucose saline into a vein.

**Operative Treatment.**—The aim of the surgeon should be to remove the appendix and, except in the very long-delayed case this is always possible for a surgeon of requisite experience. No special anæsthetic is indicated.

The incision should provide the shortest route to the inflamed appendix and should be of no more than adequate length. Several kinds are available and in his choice the surgeon should be guided by the position of the appendix in individual patients for which reason his clinical examination should be conducted with this aim in view. The recognised incisions are (1) an oblique muscle-splitting approach often inexplicably named the *grid iron incision*, suitable for all uncomplicated cases in which the appendix is in the iliac fossa near McBurney's point (2) the right semilunar incision usually known as *Battle's* suitable for all appendices especially those in the pelvis and (3) the midline incision which should be reserved for abscesses definitely palpable above the pubes in the middle line. If these methods are observed the cæcum need not be freely delivered on to the abdominal wall, and the ileum will be seen but not handled.

It is unfashionable to stress the value of drainage but it is of the greatest service when obtained through a properly placed lateral incision whereas an incorrectly planned or a median incision gives the reverse results. Another advantage of these lateral incisions pointed out by Gordon Taylor is that they are rarely the cause of the late peritoneal bands in which the midline incisions so frequently result.

**The Conduct of the Operation**—If the incision is suitably placed the appendix or the abscess will be easily found. The abscess is opened by gentle manipulation with the finger or the sucker tube. All free fluid and all the contents of the abscess cavity are aspirated with the sucker thus avoiding all the trauma caused by mopping. The appendix is mobilised by dividing the vessels in the meso-appendix and its base is then crushed and ligatured. The appendix is removed and its stump cauterised and buried by an invaginating stitch. When it is very swollen and fixed tightly by its mesentery and by inflammatory adhesions it is often advisable to divide the base first and the meso-appendix afterwards for by this means the danger of rupture is avoided.

**Treatment of Abscesses.**—The decision as to the propriety of removing the appendix from an abscess cavity is one which must be settled in each individual patient. With thick walls and an old-standing



3 *Faecal Fistula*—When a suppurative peritonitis or abscess has developed before operation whether appendicectomy is carried out or not there may be a profuse stinking discharge from the wound sometimes difficult to distinguish from faeces. Such a discharge presages a faecal fistula from the caecum or appendix which is usually temporary and undergoes spontaneous closure. Rarely they persist and need operative repair after the suppuration has subsided.

4 *Ileus*—This dread complication has been fully discussed in Chap. XXX in the section on Paralytic Obstruction of the Intestine.

5 *Inferior Ileocolic Phlebitis* has already been described.

6 *Spreading Gangrene of the Abdominal wall*—This very rare complication is not confined to operations for appendicitis. It is described on page 182.

## CHRONIC APPENDICITIS

*Clinical Picture.*—Recurring attacks of abdominal pain may be due to subacute appendicitis in which case each attack is a miniature bout of mild acute appendicitis and differs from the description given above in no essential feature. Similar attacks may be due to recurring appendicular obstruction without inflammation in which the pains are commonly felt only in the right iliac fossa as sharp pricking pains of short duration. A chronic unending pain of wider distribution is not usually due to this cause and is more commonly a sign of constipation without appendicular obstruction. A valuable feature in the clinical history of true appendicular obstruction is the presence of free intervals with no discomfort although the underlying constipation is perpetual.

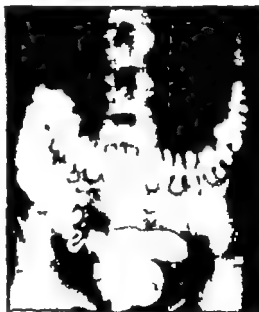

FIG. 335

A barium meal examination demonstrating a long appendix with several filling defects suggesting the presence of stercoliths.

Associated with this type of trouble there may be in the majority of sufferers digestive difficulty described as indigestion. It consists of pain immediately after food usually without vomiting.

*Diagnosis* is not easy because such affections as old tuberculous glands may give almost identical symptoms. Idiopathic right-sided hydronephrosis is also a pitfall; indeed chronic appendicitis should never be diagnosed until the right kidney has been proved to be normal. Skiagraphic examination of the appendix with an opaque enema and meal is sometimes valuable (Fig. 335).

abscess removal is often out of the question but apart from these the surgeon of experience can nearly always remove the appendix which is the cause of the suppuration. In every case where perforation has occurred the bed of the appendix must be carefully inspected in case a stercolith may have escaped from its cavity and be lying free in the peritoneum (Fig. 354).

**Drainage.**—In the presence of localised pus or free offensive fluid, the site of the appendix or the parietes may need to be drained, the walls being loosely closed around the drain. The desirability of lateral drainage has already been emphasised. After removal of the appendix from an abscess cavity there is often some bleeding which must be checked completely before the wound is closed.

**After-care and Progress.**—In general the less interference the better for the patient but rectal saline is not disturbing and does not prevent the rest and sleep that are the most urgent needs in the early hours of recovery. Small doses of morphia will usually be necessary but should be discontinued as soon as possible as this drug causes nausea and vomiting. Intravenous infusions are needed only in the presence of severe toxæmia in peritonitis or for those suffering from persistent vomiting. Tube drainage in the peritoneal cavity should not be left in longer than four days and two days is the average period during which it carries on useful functions. Patients so treated make quick recoveries but there are certain post-operative complications which need mention.

**Chemotherapy in Acute Appendicitis.**—When this article was written in the year 1937 the therapy of antibiotic drugs was already established, but the efficiency now within its range existed only in the then in substantial dreams of active and progressive minds. Since that date abdominal surgery has made parallel advances some dependent on chemotherapy others not. Yet as regards the main subject of this article acute appendicitis, the writer deems no changes necessary other than those that may be called for by its original imperfection. In acute appendicitis the most generally used antibiotic is penicillin and it is probably given at the present time in a large proportion of cases where peritonitis is present or threatened. When the causative organisms are penicillin sensitive good results may be expected in limiting severity or spread of infection. Yet it cannot be said that either the expectant or the operative treatments at the present time are in any way different from those in practice when this article was written. No surgeon would now withhold an operation for acute appendicitis that he would have considered necessary fifteen years ago nor would he now consider any form of chemotherapy an efficient substitute.

**Complications.**—1 *Pneumonia* massive pulmonary collapse and pulmonary embolism account unhappily for a proportion of deaths following acute appendicitis.

2 *Residual Abscesses*—Where there is unlocalised peritonitis and after removal of the appendix pus may form in more remote parts of the peritoneum and a residual abscess is thus established. Such collections either disappear spontaneously burst into the bowel or need drainage by operation. The clinical course and treatment of such conditions have been fully described in Chap. XXVI.

3 *Faecal Fistula*—When a suppurative peritonitis or abscess has developed before operation whether appendicectomy is carried out or not there may be a profuse stinking discharge from the wound sometimes difficult to distinguish from faeces. Such a discharge presages a faecal fistula from the caecum or appendix which is usually temporary and undergoes spontaneous closure. Rarely they persist and need operative repair after the suppuration has subsided.

4 *Ileus*—This dread complication has been fully discussed in Chap. XXX in the section on Paralytic Obstruction of the Intestine.

5 *Infective Neocolic Phlebitis* has already been described.

6 *Spreading Gangrene of the Abdominal wall*—This very rare complication is not confined to operations for appendicitis. It is described on page 182.

## CHRONIC APPENDICITIS

*Clinical Picture*—Recurring attacks of abdominal pain may be due to subacute appendicitis in which case each attack is a miniature bout of mild acute appendicitis and differs from the description given above in no essential feature. Similar attacks may be due to recurring appendicular obstruction without inflammation in which the pains are commonly felt only in the right iliac fossa as sharp pricking pains of short duration. A chronic unending pain of wider distribution is not usually due to this cause and is more commonly a sign of constipation without appendicular obstruction. A valuable feature in the clinical history of true appendicular obstruction is the presence of free intervals with no discomfort although the underlying constipation is perpetual.

Associated with this type of trouble there may be in the majority of sufferers digestive difficulty described as indigestion. It consists of pain immediately after food usually without vomiting.

*Diagnosis* is not easy because such affections as old tuberculous glands may give almost identical symptoms. Idiopathic right-sided hydronephrosis is also a pitfall. Indeed chronic appendicitis should never be diagnosed until the right kidney has been proved to be normal. Sklagrahic examination of the appendix with an opaque enema and meal is sometimes valuable (Fig. 353).



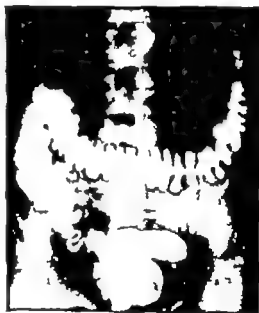

FIG. 353

A barium meal examination demonstrating a long appendix with several links and filling defects suggesting the presence of stercoliths.



*Treatment* of chronic appendicitis is the removal of the organ and if the diagnosis has been correctly made the result is most gratifying

### MUCOCELE AND PSEUDOMYXOMA PERITONEI

Mucocele and pseudomyxoma peritonei are rare forms of chronic appendicitis the pathology of which has been described in the section with which this chapter opened. The clinical history is that of recurring attacks of right-sided abdominal pain, after many of which a progressively increasing abdominal distension makes its appearance. This is due in the case of the mucocele to the presence of a mucus-containing cyst with a thick wall and of great capacity. The cyst is filled with mucus by the ruptured appendix or appendicular diverticulum communication with the cæcum having been closed by previous inflammatory attacks affecting the base of the organ. In the case of the pseudomyxoma the mucus escapes into the general peritoneal cavity where the widespread mucous masses lead to diffuse inflammatory reactions causing chronic peritonitis. In either case removal of the offending appendix cures the disease and it should be noted that it is possible for even an experienced surgeon to open the abdomen and mistake the appearances for a tuberculous peritonitis or a diffuse colloid carcinomatous involvement of the peritoneum.

### ACTINOMYCOSIS OF THE APPENDIX

The appendix is affected more commonly by this streptothrix than any other part of the human body with the exception of the buccal cavity. It seems to be a complication of acute appendicitis and has the characters of the disease as seen elsewhere a spreading patchily suppurating indurative inflammation that involves every tissue that it meets, respecting none. It spreads into the tissues of the right iliac fossa and leads to multiple intestinal fistulae.

Clinically it is seen in the form of sinuses appearing or often persisting unexpectedly after appendicectomy. The sinuses lead into an indurated mass affecting all the structures in the vicinity. It is best treated by opening abscesses when they appear by the exhibition of large doses of potassium iodide (up to gr. clv daily) and by nursing the patient in the open air by night as well as by day. About 50 per cent of patients recover.

### TUMOURS OF THE APPENDIX

The least uncommon tumour of the appendix is the rare carcinoid or argentaffin tumour. It is most commonly found in the appendix as a small yellow growth in the mucosa. It behaves as a slowly growing carcinoma and tends to produce eventually secondary growths in the regional lymph glands. Such tumours are also seen in the small intestine. In this situation they form a well recognised variety of neoplasm causing intestinal obstruction and it is thus among tumours of the small intestine that they may be profitably considered.

JULIAN TAYLOR.

## CHAPTER XXXIII

### THE LIVER AND BILIARY SYSTEM

**A**NATOMY—The Liver occupies the dome of the diaphragm and is to a large extent under cover of the lower ribs and costal cartilages on the right side, the ensiform cartilage, and the 6th 7th and 8th costal cartilages on the left side. It is reddish brown in colour firm but friable and has a smooth surface. It weighs between 40 and 60 oz and in adults is equal to one-fortieth of the total body weight. It has superior anterior right lateral, posterior and inferior surfaces.

The anterior superior and right lateral surfaces are in contact with the diaphragm. The superior and anterior surfaces are divided into right and left lobes by the falciform ligament.

The inferior surface looks downwards backwards and to the left is divided into right left and quadrate lobes and has the portal fissure near its junction with the posterior surface. The left lobe lies to the left of the round ligament and is in relation to the stomach. The quadrate lobe lies between the round ligament and the gall bladder and is in relation to the first part of the duodenum and pylorus. The gall bladder occupies the cystic fossa of the right lobe which is also related to the hepatic flexure of the colon, the right kidney and the second part of the duodenum. The portal fissure contains the hepatic artery the hepatic ducts the portal vein lymphatics and nerves of the hepatic sympathetic plexus.

The posterior surface presents a concavity which lodges the convexity of the 10th and 11th dorsal vertebral bodies. The left lobe shows an impression for the oesophagus between which and the groove for the inferior vena cava is the Spiegelian lobe. This is covered by the peritoneum of the lesser sac, and is in relation to the aorta. To the right of the inferior vena cava is a depression for the right suprarenal capsule.

The hepatic artery is a branch of the coeliac axis and divides into a right and left branch in the portal fissure to supply the two lobes. The portal vein, formed by the union of the splenic and mesenteric veins also enters the portal fissure and divides into two main branches. The hepatic veins enter the inferior vena cava. The lymphatics enter the glands in the portal fissure and their radicles run to the glands around the coeliac axis artery or to the receptaculum chyli direct.

The right and left hepatic ducts drain the two lobes of the liver and in the portal fissure unite to form the common hepatic duct. One inch below the liver this joins the cystic duct to form the common bile duct.

The Gall-bladder is a pear-shaped sac lying in the cystic fossa on the inferior surface of the liver and projecting slightly beyond the anterior border at the level of the 9th right costal cartilage. It is attached to the liver by loose areolar tissue the rest of its surface being covered by peritoneum. Its neck narrows to enter the cystic duct which unites with the hepatic duct to form the common bile duct. At its junction with the duct the neck forms a pouch named Hartmann's pouch in which stones may become impacted. The relations of the gall bladder are above and in front, the liver to the left the pylorus below the beginning of the transverse colon and the first part of the duodenum and to the right the hepatic flexure. It is supplied by the cystic artery which is a branch of the hepatic

The Common Bile Duct is formed by the union of the hepatic and cystic ducts. It runs in the right free margin of the gastrohepatic omentum in front of the foramen of Winslow with the hepatic artery on its left and the portal vein behind and to the left. It passes behind the first part of the duodenum, and then runs along the inner margin of the second part in a groove in the pancreatic lobules, to unite with the pancreatic duct when it forms a small dilatation called the Ampulla of Vater. The ampulla has an opening into the duodenum which is surrounded by the sphincter of Oddi. The length of the component parts of the biliary duct system are as follows: common hepatic, 1 to 1½ in; cystic 1½ in; common bile duct, 3½ in.

## THE LIVER

### ANOMALIES OF FORM AND POSITION

The liver may have a tongue-shaped extension of the right lobe downwards towards the right iliac fossa known as Reidel's lobe. It is occasionally seen in connection with an enlarged gall bladder containing stones but it may be present in the absence of any pathological condition.

Displacement of the liver—hepatoptosis—is sometimes seen as a part of generalised visceroptosis.

### INJURIES OF THE LIVER

**Penetrating Wounds** are caused by bullets, shell splinters, bayonets and knives. The immediate danger is hemorrhage and later infection. If the portal vein is injured the hemorrhage is usually fatal. In accordance with the fundamental principles of wound treatment EVERY wound of this type MUST be enlarged and explored, the tear in the liver sutured and the peritoneal cavity drained.

**Subcutaneous Ruptures** are due to falls from a height, crushing accidents, direct blows and sudden acute flexion of the trunk. A liver which is enlarged from disease will rupture more easily than a normal one. The right lobe is injured six times more often than the left and the majority of tears are on the superior and anterior surfaces. The dominant feature is intraperitoneal hemorrhage and its severity may be grouped thus: (a) severe bleeding without localising signs; (b) a similar type but with pain, tenderness and rigidity of the right upper quadrant of the abdomen; (c) mild bleeding without typical evidence of internal hemorrhage and having localising signs in the upper abdomen followed a few days later by enlargement of the liver and mild jaundice. In the first two groups the patient presents the classical picture of intraperitoneal bleeding (see pp. 146 and 580).

**Treatment** consists in an immediate laparotomy through a midline incision above the umbilicus. The tear in the liver is sutured with mattress sutures of thick catgut introduced on a special liver needle. Gauze packing may also be used to secure haemostasis. In cases of severe bleeding this may be effected soon as the abdomen is opened by compressing the hepatic and portal vein between

## INFECTIONS OF THE LIVER

Infecting organisms may reach the liver by (1) the portal vein (2) the hepatic artery (3) the bile ducts (4) the lymphatics and (5) direct spread. The following conditions are found —

- |          |                                      |
|----------|--------------------------------------|
| Acute    | (a) Acute suppurative pyelophlebitis |
|          | (b) Acute suppurative cholangitis    |
|          | (c) Subacute cholangitis             |
|          | (d) Catarrhal cholangitis            |
| Specific | (a) Gas gangrene                     |
|          | (b) Tubercle                         |
|          | (c) Syphilis                         |
|          | (d) Actinomycosis                    |
|          | (e) Amebic dysentery                 |

## ACUTE SUPPURATIVE PYLEPHLEBITIS

This condition known as portal pyæmia has become very rare. It may occur in infective conditions in any part of the gastro-intestinal tract drained by the radicles of the portal vein. Acute appendicitis in the past accounted for most of the cases but sepsis in the rectum still leads to an occasional example of portal pyæmia and rarely a septic umbilical cicatrix in infants is the cause. In systemic pyæmia the infection is carried by the hepatic artery and produces a similar pathological and clinical picture. The liver is enlarged and studded with multiple small abscesses each arising around the end of a portal capillary. Later adjacent abscesses may fuse to form one of some size. In portal pyæmia the organisms are *Bacillus coli* and streptococci and in general pyæmia usually staphylococci and streptococci.

*Clinically* it is noticed that after an operation for appendicitis, hæmorrhoids or other gastro-intestinal sepsis the patient's progress is slow and not altogether satisfactory. After a few days the general condition begins to deteriorate and the temperature which has never settled, begins to rise steadily. There is rapid loss of weight, pain in the liver area and sooner or later rigors. The severity and duration of the condition varies greatly. Fulminating cases will be dead in seventy-two hours while others may linger on for weeks.

*Treatment* is of little or no avail. In suitable cases large doses of penicillin may save these patients in the future. The real treatment is prophylactic i.e. earlier diagnosis of the causal acute abdominal condition and a more wise preparation for and choice of rectal operations. Julian Taylor has recently advised ligature of the superior mesenteric vein a courageous effort to overcome an otherwise fatal catastrophe.

## ACUTE SUPPURATIVE CHOLANGITIS

This disease is caused by infection reaching the liver either by the lymphatics from an infected gall bladder or by the biliary ducts as in an obstruction to the common bile duct by stones. The liver is enlarged and riddled with multiple small abscesses arising round the radicles of the biliary capillaries. The ducts themselves are dilated, thickened and filled with thick purulent bile. The clinical picture

consists in high fever rigors enlargement of the liver and jaundice a fatal issue being a matter of days

*Treatment* is of no avail when the condition is established, but should be prevented by more certain diagnosis earlier surgical intervention and possibly by penicillin and other suitable antibiotics.

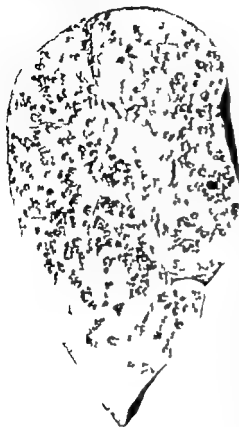

FIG. 306

Gas gangrene of the liver

### SUBACUTE CHOLANGITIS

This is localised to the bile ducts and their capillaries a less acute variety of the former condition in that the infection does not spread into the liver and no abscesses are found. Gall-stones may remain in the common bile duct for long periods giving rise to periodic attacks of colic and in the intervals causing either no obstruction or only a partial one. The bile is infected, but as long as it can enter the duodenum no signs of infection are evident, although a mild degree of jaundice may persist. When however the stone impacts complete biliary obstruction results with a rapid increase in the virulence of the infection. Owing to the huge surface area of the biliary ducts there is a great absorption of toxic bile in a short period. The attack of colic is accompanied therefore by an

abrupt rise of temperature to 104° or 105° F. and later an increase takes place in the depth of the jaundice. As soon as the stone disimpacts biliary drainage is re-established and the temperature falls almost as abruptly as it rose. So steep is this rise and fall that the name *steepie chart* is well merited. The stones must be removed and the bile ducts drained, lest an acute suppurative cholangitis supervene.

*Charcot's Intermittent Fever* is a condition similar to the above but without jaundice. As a result these patients often cause much difficulty in diagnosis. The exact pathology is obscure but symptoms often disappear after cholecystectomy.

### CATARRHAL CHOLANGITIS

Catarrhal jaundice is a medical condition which has a surgical interest only in so far as it presents a problem in diagnosis. Many of these cases are due to a virus infection. Such patients have a marked distaste for food and lose weight rapidly. Recovery is characterised by an appetite which the housekeeper finds almost impossible to satisfy.

## GAS GANGRENE

Gas gangrene of the liver is seen occasionally in cases where this organism causes infections in the portal area. The liver is riddled with small abscesses containing gas and the condition is rapidly fatal (Fig 356).

## TUBERCULOSIS

This is rare and may take the form of miliary tubercle, a caseous abscess or perihepatitis in tuberculous peritonitis. The liver may be enlarged and if there is a mass in the portal fissure there will be jaundice. If an exploratory laparotomy is decided upon in an obscure case it may be possible to evacuate an abscess cavity.

## SYPHILIS

Gummata may be seen in both congenital and acquired syphilis. They are either single or more commonly multiple and attack the rounded superior and anterior surfaces and the region of the portal fissure. They have an area of perihepatitis over them or a zone of fibrosis around them. The liver is slightly enlarged and nodular thickening may be felt. There is pain and the liver is tender. ascites is present only if the portal vein is obstructed, and jaundice is rare.

The treatment is that of tertiary syphilis.

Perihepatitis, hepatitis and syphilitic cirrhosis are described in textbooks of medicine.

## ACTINOMYCOSIS OF THE LIVER

The liver is the fourth commonest organ in the human body to be attacked. The infection reaches it either by venous or more rarely lymphatic spread from the ileocecal region or occasionally by direct spread from the lungs through the diaphragm. Abscesses may be single or multiple and present the typical honeycomb appearance (Fig 357). The disease is described in Chap IV.

## AMEBIC ABSCESS

Liver abscess is a well recognised complication of amebic dysentery and is seen in the tropics, the Near East and South East Europe. It has been called a tropical or a solitary abscess but as it is not confined to the tropics and as it is multiple in



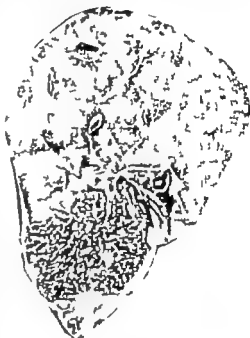

FIG 357

Actinomycosis of the liver showing the typical honeycomb appearance.

40 per cent of cases it seems wise and more pathologically correct to use the term *amoebic abscess*.

The infection reaches the liver by the portal vein, the amoebae migrating from the colon. It is rarely seen in patients in whom the diagnosis of dysentery was made at once and who were efficiently treated with emetine. It may occur in cases of mild diarrhoea in which the diagnosis of dysentery has never been discounted. The liver can be affected at any time after the original bowel infection, and as long an interval as two years may elapse.



FIG. 238  
Amoebic abscess of the liver

The abscess is single in 60 per cent. of cases and usually affects the upper and posterior area of the right lobe. Suppuration is preceded by a gradual inflammatory softening of the liver tissue and if this is near the surface an area of perihepatitis results. The wall of the abscess is devoid of any fibroblasts and consists of disintegrating liver cells with a leucocytic reaction (Fig. 358). The pus is sterile but amoebae can be recovered from scrapings of the abscess wall. It increases slowly until a large size is reached and as this enlargement is usually upwards the diaphragm is displaced upwards and finally becomes adherent. In this way the abscess may erode the diaphragm, enter the lung and be evacuated via a bronchus. The pus is either pale grey-green from admixture with bile or anchovy sauce colour from the presence of blood.

**Symptoms and Signs**—The onset is insidious and obscure and a large abscess may develop before it is diagnosed. So successful is surgical treatment in the early stages that it is imperative that the early clinical picture be clearly understood. There is first a complaint of too easily induced fatigue, loss of weight and slight but persistent aching deep beneath the lower ribs on the right side usually in the posterior scapular line. This pain may be referred to the right acromioclavicular joint. There is an earthy sallowness of the skin. The subjective signs are few in this stage. A history of exposure to infection and of mild attacks of diarrhoea should always instigate a search for amoebae or cysts in the faeces. Later the pain becomes more severe from perihepatitis and the liver is tender on deep palpation or heavy percussion and on lateral flexion and extension of the trunk. The temperature is raised to 100° and 101° F., and night sweats occur. An examination of the blood reveals a polymorphonuclear leucocytosis with an eosinophilia. There may be a tendency to diarrhoea and the signs of compression of the base of the right lung with a pleural effusion.

should lead to a searching examination in every patient who has had or might conceivably have had dysentery. A ray photograph shows fixation of the right cupola of the diaphragm at a raised level.

*Treatment*—The stage before suppuration and the small abscess are cured by emetine whereas in the large single abscess the mortality is 20 per cent and in the multiple ones the outlook is hopeless. In every case a full emetine course is given viz. one grain of emetine sulphate intramuscularly for twelve successive days this must be combined with aureomycin. In the early stages this kills off the amoebae and the lesion cicatrises up or if an operation is needed later the patient's general condition will have been greatly improved. If operation is decided on the abscess is approached from the side by resecting part of the 9th rib in the mid-axillary line and by going across the pleural cavity which will be obliterated by adhesions. The abscess is opened the pus evacuated and the cavity irrigated with a solution containing ten grains of quinine hydrochloride. The liver is then sutured and a small drain left down to the suture line for two days. The abscess cavity must never be drained unless secondarily infected. In some cases aspiration through a cannula and irrigation with quinine have proved successful. During convalescence three grains daily of emetine bismuth iodide should be given from the tenth to the twenty-second day in gelatin capsules. The addition of aureomycin has reduced the recurrence rate and led to an improved prognosis but has not replaced standard methods.

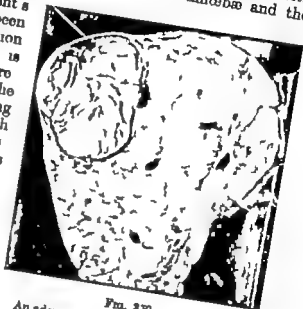

FIG. 350  
An adenoma of the liver or "hepatoma."

### GROWTHS OF THE LIVER

These may be classified as follows —

A Primary

Benign

Adenoma

Angioma

Malignant

Carcinoma

Sarcoma

Carcinoma

Sarcoma.

Teratoma.

B Secondary

**Primary Growths** are very rare. The adenoma or hepatoma (Fig. 350) is an encapsulated tumour growing either from the liver cells or from the bile capillaries. They will rarely be operable although Grey Turner did a brilliantly successful removal in a boy. Angioma is common and may grow to considerable size but it gives no



40 per cent of cases, it seems wise and more pathologically correct to use the term *amoebic abscess*.

The infection reaches the liver by the portal vein the amoebae migrating from the colon. It is rarely seen in patients in whom the diagnosis of dysentery was made at once and who were efficiently treated with emetine. It may occur in cases of mild diarrhoea in which the diagnosis of dysentery has never been discussed. The liver can be affected at any time after the original bowel infection, and as long an interval as two years may elapse.



FIG 338  
Amoebic abscess of the liver

The abscess is single in 60 per cent of cases and usually affects the upper and posterior area of the right lobe. Suppuration is preceded by a gradual inflammatory softening of the liver tissue and if this is near the surface an area of perihepatitis results. The wall of the abscess is devoid of any fibrous and consists of disintegrating liver cells with a leucocytic reaction (Fig 359). The pus is sterile but amoebae can be recovered from scrapings of the abscess wall. It increases slowly until a large size is reached and as this enlargement is usually upwards the diaphragm is displaced upwards and finally becomes adherent. In this way the abscess may erode the diaphragm, enter the lung and be evacuated via a bronchus. The pus is either pale grey-green from admixture with bile or anchovy sauce colour from the presence of blood.

**Symptoms and Signs**—The onset is insidious and obscure and a large abscess may develop before it is diagnosed. So successful is medicinal treatment in the early stages that it is imperative that the early clinical picture be clearly understood. There is first a complaint of too easily induced fatigue, loss of weight and slight but persistent aching deep beneath the lower ribs on the right side usually in the posterior scapular line. This pain may be referred to the right acromioclavicular joint. There is an earthy sallowness of the skin. The subjective signs are few in this stage. A history of exposure to infection and of mild attacks of diarrhoea should always instigate a search for amoebae or cysts in the faeces. Later the pain becomes more severe from perihepatitis and the liver is tender on deep palpation or heavy percussion and on lateral flexion and extension of the trunk. The temperature is raised to 100 and 101 F and night sweats occur. An examination of the blood reveals a polymorphonuclear leucocytosis with an eosinophilia. There may be a tendency to diarrhoea and the signs of compression of the base of the right lung with a pleural effusion.

should lead to a searching examination in every patient who has had or might conceivably have had dysentery. X-ray photographs show fixation of the right cupola of the diaphragm at a raised level.

*Treatment*—The stage before suppuration and the small abscess are cured by emetine whereas in the large single abscess the mortality is 20 per cent and in the multiple ones the outlook is hopeless. In every case a full emetine course is given viz one grain of emetine sulphate intramuscularly for twelve successive days this must be combined with aureomycin. In the early stages this kills off the amœbæ and the lesion cicatrises up or if an operation is needed later the patient's general condition will have been greatly improved. If operation is decided on the abscess is approached from the side by resecting part of the 9th rib in the mid-axillary line and by going across the pleural cavity which will be obliterated by adhesions. The abscess is opened the pus evacuated and the cavity irrigated with a solution containing ten grains of quinine hydrochloride. The liver is then sutured and a small drain left down to the suture line for two days. The abscess cavity must never be drained unless secondarily infected. In some cases aspiration through a cannula and irrigation with quinine have proved successful. During convalescence three grains daily of emetine bismuth iodide should be given from the tenth to the twenty-second day in gelatin capsules. The addition of aureomycin has reduced the recurrence rate and led to an improved prognosis but has not replaced standard methods.



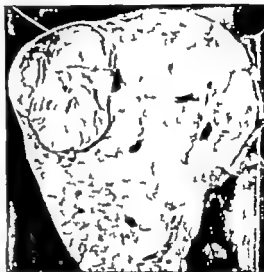

FIG 330

An adenoma of the liver or "hepatoma."

### GROWTHS OF THE LIVER

These may be classified as follows —

	<i>Benign</i>	<i>Malignant</i>
A Primary	{ Adenoma Angioma	{ Carcinoma. Sarcoma
B Secondary		{ Carcinoma Sarcoma. Teratoma

Primary Growths are very rare. The adenoma or hepatoma (Fig 330) is an encapsuled tumour growing either from the liver cells or from the bile capillaries. They will rarely be operable although Grey Turner did a brilliantly successful removal in a boy. Angioma is common and may grow to considerable size but it gives no

symptoms and requires no treatment. The primary liver cell carcinoma is rare and of several types one arising in the regeneration nodules seen in cirrhosis. Sarcomata occur as large pinkish white soft tumours. They produce enlargement of the liver and soon prove fatal.



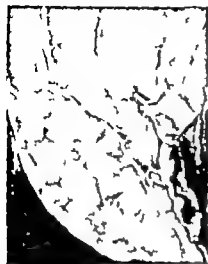

FIG. 300

Secondary carcinoma of the liver

Secondary Growths are common in every form of malignant neoplasm particularly carcinoma of the stomach, gall bladder, intestines, rectum, uterus and breast and also sarcoma of all types particularly melanotic. Secondary nodules of carcinoma occurring on the surface are sometimes umbilicated and may be palpable. All give rise to a rapid enlargement of the liver with jaundice and ascites (Figs 300 and 301).

### CYSTS OF THE LIVER

Hydatid disease is discussed in Chap

VI and here only the local clinical features will be dealt with. The liver is more frequently attacked than all other regions taken together between 57 and 63 per cent of cysts being hepatic (Fig 362). There may be one or more cysts which can occupy any part of the liver the upper part of the right lobe being the commonest site. The clinical picture varies according to their size and the complications to which they may be subject. A single hydatid will grow to large size without symptoms causing merely dragging pain from its weight or evidence of pressure on surrounding structures. If it becomes infected the clinical picture is that of a liver abscess and if it bursts into the peritoneal cavity an acute abdominal disaster with great pain and vomiting has occurred. A slight leakage is suggested by attacks of urticaria. It may rupture into a neighbouring coil of intestine and a spontaneous cure result.



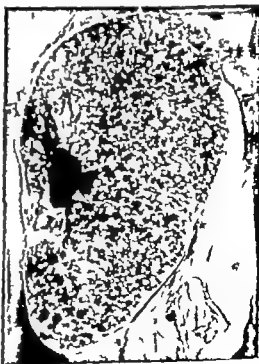

FIG. 301

Secondary melanotic sarcoma of the liver

*Treatment* consists in the removal of the cyst when possible and failing this it is exposed the fluid withdrawn and replaced by 1 per cent formalin. The wound is then carefully packed off and the germinal lining removed whole or piecemeal.

Very rarely a single cyst of developmental origin may be found growing from the lower surface near the anterior border. It may be mistaken for a mucocele of the gall bladder a hydatid or mesenteric cyst. Congenital polycystic disease is occasionally associated with the similar condition in the kidneys.

### THE SURGICAL TREATMENT OF CIRRHOTIC ASCITES

The Talma Morrison operation of omentopexy was first successfully performed by Rutherford Morrison in 1895. The obstructed portal circulation can be relieved if an efficient collateral anastomosis is established between the portal and systemic venous circulations. Omentopexy consists in suturing part of the great omentum into the abdominal wall. This operation never gave sufficiently satisfactory results to become an accepted procedure. Recently direct venous anastomoses have been successfully performed. At first the left renal vein (after nephrectomy) and the splenic vein were united with stimulating results. To-day an anastomosis between the portal vein and the inferior vena cava is being practised. However careful the choice of case may be and in spite of encouraging improvement in some patients this brilliant technical procedure is not the real answer to an exceedingly difficult problem.



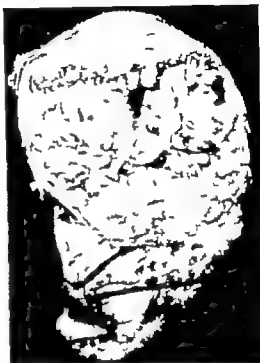

FIG. 362

Hydatid cyst of the liver

### THE GALL-BLADDER AND BILE DUCTS

*Methods of Investigation.*—A. *Clinical.*—An enlarged gall bladder produces a pear-shaped swelling the long axis of which is directed downwards and inwards from the tip of the 8th right costal cartilage towards the umbilicus or to a point a little below it. It moves with the liver on respiration and may be moved from side to side unless adherent from infection. The swelling is dull on percussion and this note is continuous with the liver dullness above while there is resonance on either side of it. A diseased gall bladder which is not enlarged will be tender on deep palpation, and this may be made more apparent by Murphy's test. This is done with the patient sitting up while the examiner's fingers press deeply around the costal margin. Inspiratory movements are suddenly checked as the tender gall bladder

comes into contact with the fingers and the patient experiences a sharp jab of pain. This test may also be done in the semi prone position, when the sign may be elicited in a similar manner.

**B Radiography**—X ray photography reveals but a small proportion of gall stones (Figs 363 and 364) and a shadow of the gall bladder is difficult to obtain. Barium meal examinations may suggest gall bladder disease from deformities of the pyloroduodenal shadow.

**C Cholecystography**—In 1924 Graham introduced a drug which was excreted only in the bile and was opaque to X rays. Further researches led to the adoption of sodium tetraiodophenolphthalein a drug with slight toxicity but with a satisfactory density in radiography. It is given by the mouth.



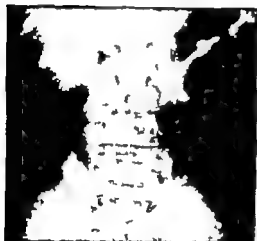

FIG. 363

Three gall-stones in the gall-bladder of a boy aged 7 years. They will be seen in a straight line in contact with the shadow of the last rib. Their faint outline is characteristic.

FIG. 364

Multiple gall-stones in an adult. It is rare for the shadows to be so distinct.

The technique of oral administration varies in different hands. The following has been proved to give satisfactory results. At 7 P.M. the patient is given a meal rich in carbohydrates but lacking in fats and with it swallows the keratin-coated capsule containing 4 to 5 grm. of the drug. The following morning at 9 A.M. a photograph is taken, after which a meal rich in fats is given and a second photograph taken at 2 P.M. Success depends upon absorption of the drug from the intestinal canal, and this may be hindered either by precipitation of an insoluble compound by the acid of the gastric juice or the too rapid elimination by diarrhoea or vomiting.

The drug being secreted by the liver reaches the gall bladder where the bile is concentrated. The shadow observed therefore is of the gall bladder only and in health is oval or pyriform in shape and homogeneous in density. If occlusion of the ducts prevents bile entering the gall bladder or if this is tightly packed with many calculi then no shadow will be visible. In gall bladders with a few stones the shadow presents a mottled appearance and lastly tumours or adhesions may cause deformities in the shape of the shadow. If the gall-bladder fills, but fails to empty in normal time chronic cholecystitis may be inferred. While this method marks a great advance in biliary diagnosis it must be understood that a negative result i.e. absence of shadow does not necessarily prove disease. Positive results are alone reliable (Figs 365 and 366).

Intravenous cholecystography has now become safe with the introduction of a new drug biligraphin. This has the added advantage of outlining the bile ducts as well as the gall bladder.

**D Cholangiography** is the direct filling of the bile ducts with an opaque solution has obvious advantages especially in the localisation of an obstruction causing jaundice. It can be done during operation with the common bile duct exposed or without operation by percutaneous trans-hepatic injection through a long fine needle entering a distended hepatic



FIG. 365

The appearance of a normal gall-bladder as seen in a cholecystogram.



FIG. 366

The mottled appearance produced by gall-stones in a cholecystogram.

duct. This latter procedure cannot yet be considered safe owing to the danger of leakage and subsequent bile peritonitis.

**E The Lyon Duodenal Catheterization Test.**—A copious flow of bile can be produced by introducing a 25 per cent solution of magnesium sulphate into the duodenum through an Esmarch tube. The bile can then be withdrawn for examination. In health it should be sterile, contain no cholesterol crystals and a very small amount of mucin. In disease there may be infection with coliform organisms or streptococci, an excess of mucin and cholesterol crystals.

In conclusion, let it be fully understood that by careful clinical observation a correct diagnosis of gall bladder disease may be made in 65 to 70 per cent of all cases and that simple radiography will raise the percentage to 75. It is only in the remaining 25 per cent that the auxiliary tests should be done. It is not only unnecessary but quite unjustifiable to submit every patient with gall bladder disease to the full routine of cholecystography and duodenal catheterisation.

#### ANOMALIES OF THE GALL-BLADDER AND THE CYSTIC DUCT

The gall bladder itself is rarely the subject of anatomical variation, but the cystic duct and artery provide a number of anomalies which

may be a real danger in operating unless constantly kept in mind. The duct may vary in length and in the level at which it enters the common duct and may even pass behind it and enter its left side. The cystic artery can arise from the hepatic artery either of its branches or the gastroduodenal trunk and it may have almost any relation to the cystic duct and gall bladder. So many are these variations that no cholecystectomy clamps should be applied until the exact limits of the cystic duct and the common bile duct have been defined and the latter protected.

### INJURIES TO THE BILIARY SYSTEM

These are rare except in company with other intra-abdominal injuries or in penetrating wounds. In such cases the major injuries overshadow those of the bile ducts but in those rare cases of uncomplicated injury some days or weeks may elapse before a cyst containing bile makes its appearance in the subcostal region. In all cases suture of the tear is required and if the common bile duct is divided it should be ligated and a cholecystgastrostomy performed.

The common duct is sometimes injured during operations in this region and either a persistent biliary fistula or jaundice of gradually increasing intensity occurs. If the gall bladder is present a cholecyst gastrostomy is performed but if it is absent the problem is one of great difficulty. The proximal end is identified and anastomosed to the duodenum using a flap from the latter and a small rubber tube at times it is possible to effect a side-to-side anastomosis between the greatly distended duct and the pyloric end of the stomach.

### ACUTE CHOLECYSTITIS

*Etiology*—The lines of communication along which infection may reach the gall bladder are the general systemic circulation, the portal circulation, lymph stream and biliary ducts. Rosenow has proved experimentally that streptococci isolated from cases of acute cholecystitis in man produce a similar condition in animals if injected intravenously and the evidence of many workers upholds the blood stream theory of infection. In typhoid fever organisms are absorbed by the portal radicles taken to the liver in large numbers and excreted in the bile but acute cholecystitis in the acute stage of typhoid is very rare and the condition cannot be obtained by infecting organisms into the lumen of the gall bladder. For these reasons it seems unlikely that either the portal circulation or the bile ducts are frequent routes of infection. Lymphatic spread accounts for a certain number of cases.

The causative organisms are usually streptococci which can be isolated from the wall of the gall bladder and from the lymphatic glands which drain it. Organisms of the coli group including the typhoid bacillus, are frequently found in the bile, but are probably a secondary infection and not causative.

Cholecystitis occurs at any age but is rare in childhood and becomes increasingly more frequent as the years advance. The majority

of cases occur between 40 and 60 years of age, the frequency is greater in women, particularly multiparæ than men (7 1), and the fat over



*Anna Lukessey*

FIG. 367

Acute cholecystitis. An enlarged thick-walled gall-bladder containing mixed stones. The intensely inflamed mucous membrane exhibits many patches of gangrene.

indulgent and lazy are the more prone. The etiological relationship between this condition and gall-stones is fully discussed later (p 743)



*Pathology*—Infection starts primarily in the muscle coat and spreads to the mucous membrane. According to the severity and extent of the infection certain varieties are described viz catarrhal, suppurative and gangrenous.

*Acute Catarrhal Cholecystitis* may occur as an independent infection or may accompany catarrhal jaundice. The mucous membrane is red and oedematous and there is some swelling in the submucosa. It usually subsides without complications but may lead to some permanent narrowing of the cystic duct thereby predisposing to chronic cholecystitis.

*Acute Suppurative Cholecystitis* is almost always a complication of gall stones the result of a calculus blocking the cystic duct or becoming impacted in Hartmann's pouch. Often the stone is single and large and the gall bladder is the seat of chronic cholecystitis. As a result of the obstruction the organisms take on a greatly increased virulence and the gall bladder becomes acutely inflamed. The whole thickness of its wall is oedematous red and swollen and adhesions form around it. Pus collects in the lumen and unless the stone becomes disimpacted or is removed the condition will pass into the next stage.

*Acute Gangrenous Cholecystitis* is an advanced stage of the foregoing. The increasing tension within the gall bladder and the virulence of the infection will lead to thrombosis of the vessels, and gangrene sets in either in patches or of the whole gall bladder (Fig 367). The first area to suffer is usually the neck around an impacted stone. Eventually the gall bladder may rupture and infected bile either bursts through the surrounding adhesions and leads to general peritonitis or if the adhesions hold firm an abscess cavity will form locally containing pus, one or more stones and a slough, which represents all that remains of the gall bladder. In all these severe infections the cystic duct will be obliterated and if the gall bladder is not removed or destroyed a mucous fistula will result.

*Empyema* of the gall bladder is a condition in which a stone has become impacted in the cystic duct or Hartmann's pouch, and the virulence of the infection although too low to produce the gravely acute lesions is severe enough to cause a purulent inflammation of the mucous membrane. As a result the gall bladder slowly distends, some omentum becomes adherent and a large tender swelling results.

*Mucocele* results from a similar condition of stone impaction, but in a sterile gall bladder. As no bile can enter and bile pigments are rapidly absorbed by its wall which secretes large quantities of mucus, the gall bladder distends and appears as a large pale thin walled swelling.

*Symptoms and Signs*—An attack of acute cholecystitis may be the first sign of hepatico-biliary disease, but more commonly there is a history of indigestion typical of chronic cholecystitis. Again in many patients the condition results from stone impaction and the story of colic will immediately precede it. The specific symptoms of acute cholecystitis are pain, vomiting, constipation and fever.

1 Pain is the first symptom and is felt in the right upper quadrant of the abdomen. It is persistent and colicky and grows in intensity until the tension is relieved either by subsidence of the inflammation rupture of the gall bladder or operation. The localisation of the pain is at times atypical owing to visceroptosis when the enlarged and tender gall bladder may reach the right iliac fossa.

2 Vomiting Shortly after the onset of the pain there is an initial attack of vomiting and this tends to become more persistent than in most abdominal disorders.

3 Constipation is obstinate and is due to paralysis of the hepatic flexure of the colon, which is in contact with the inflamed gall bladder. In cases of medium intensity the mistake is frequently made of diagnosing acute intestinal obstruction, with failure to recognise the underlying cholecystitis.

4 Fever will vary in degree according to the virulence of the infection. During the attack in gangrenous cases the temperature may reach 104° F. but in empyema it may be only 101° F.

On examination there is only one cardinal sign, *i.e.* local tenderness. Rigidity is not present in mild attacks and does not appear in severe attacks until the peritoneum is involved. A mass may become palpable below the costal margin, consisting either of the gall bladder itself or of the organ and adherent omentum. The pulse rate is raised and there is a marked leucocytosis. The analogy between acute cholecystitis and acute appendicitis is often very close the history and the location of the tenderness being the main differences.

*Treatment—A Expectant.*—A patient suffering from acute cholecystitis is often a poor subject for both anaesthesia and operation. She will be bronchitic and her heart muscle fatty and flabby. In such patients the risk of operation is such that an expectant attitude is adopted and the results are sufficiently encouraging to influence many surgeons to adopt this method as the routine treatment. The patient is confined to bed kept on a fluid diet and large hot dressings are applied to the abdomen. Morphine in doses of  $\frac{1}{2}$  gr. is given every six hours and a careful watch kept on the pulse and temperature. Appropriate treatment is directed to the relief of pulmonary and cardiac embarrassment.

The success of penicillin therapy has now been established. In spite of the impossibility of bacteriological sensitivity controls, acute cholecystitis clears up when large doses of penicillin are administered.

*B Operative.*—If the general condition is so good that there are no real contraindications to operation, the method of choice is cholecystectomy. The patient is well rid of an organ which can never fully recover and which must always remain a source of danger. In the cases of acute gangrenous cholecystitis which have not been operated on in the early stages an abscess cavity will form. Its walls are the omentum and neighbouring structures and its contents are one or more gall-stones and a quantity of pus. Little or no trace of the gall bladder walls may be found. Removal of the stones and drainage will suffice. Cholecystostomy and drainage should never be performed, as the gall bladder does not recover and further if the cystic duct is occluded a mucous fistula will persist on the abdominal wall.

## CHRONIC CHOLECYSTITIS

*Pathology*—Chronic cholecystitis may follow attacks of acute cholecystitis or may be primarily a chronic process. In the milder form the mucous membrane is red slightly thickened and shaggy being speckled with little white spots. This has been aptly described as the strawberry gall bladder, the white spots being deposits of cholesterol in the mucous membrane (Fig 368). Later the walls become thickened and shrunken, the sclerosis affecting all coats. Stones which are usually present will be tightly gripped and ulceration may occur around them. Such chronic inflamed gall bladders may at any time become acutely infected.



FIG. 368

A "strawberry" gall-bladder

*Symptoms*—This condition is described as affecting women of the "fair fat and forty" type. It is certainly more common in women in the ratio of 7 : 1 and is particularly seen in fat middle-aged women who have borne children. The syndrome is known as the flatulent

or gall-stone dyspepsia, and the symptoms are due to the chronic cholecystitis rather than to stones. Patients complain of discomfort in the epigastrium and a most distressing flatulence. The discomfort bears no fixed relationship to the taking of food sometimes occurring immediately after a meal at other times just before the next. This indefinite time relation is the most important feature in the history serving to distinguish this condition from peptic ulcer of the stomach or duodenum. The flatulence causes an uneasy feeling of distension loud and embarrassing internal gurglings and external eructations. Many patients will complain that they cannot eat foods rich in cholesterol, such as eggs butter and fat. There may be deep tenderness in the right side of the epigastrium.

*Treatment*—Chronic cholecystitis is the precursor of many serious conditions amongst them carcinoma of the gall bladder. For this reason the gall bladder should always be removed.

## GALL-STONES

*Etiology*—The chemical composition of gall stones varies being either pure cholesterol pure bilirubin calcium or most commonly a mixture of the two. They may be single or multiple the latter sometimes running into many hundreds of small pigment

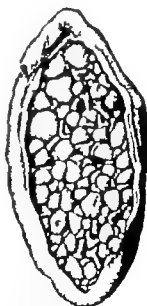

FIG. 369

A gall-bladder containing multiple faceted stones.

stones. The larger stones especially in a contracted gall bladder bear well marked facets (Fig 369)

The factors involved in the production of gall-stones are infection and disorders of metabolism. The infection may be in the gall bladder the liver or both. As a result three things may happen (1) the bile contains a high percentage of proteins and calcium and numerous centres for simultaneous crystallisation occur (2) the bile acids are so diminished that cholesterol is precipitated and (3) fibrosis of the gall bladder wall leads to an imperfect absorption of cholesterol. The disorders of metabolism are chiefly those concerning the fate of cholesterol. Hypercholesterinaemia (i.e. an excess in the blood) may be produced by disease in response to physiological demand (as in pregnancy) and by the ingestion of too much cholesterol containing food e.g. eggs butter and fats. Such excess in the blood may lead to an excess in the bile and pure cholesterol stones may be formed moreover such stones may occur in the absence of infection. The deposition of pure pigment stones is an example of another type of metabolic disorder. It sometimes occurs in certain blood diseases e.g. acholuric jaundice.

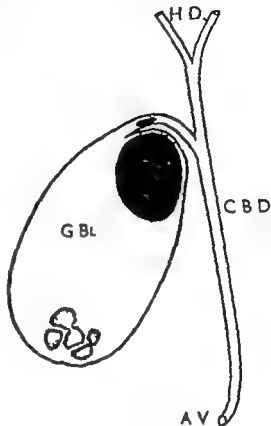

FIG. 370

Diagram showing the various positions of stones in the biliary tract.

G.B., gall-bladder; H.D., hepatic ducts; C.B.D., common bile duct; A.V. ampulla of Vater; Blue silent stones; Red, stone in Hartmann's pouch and in cystic duct; Green, stone in common bile duct

The exact interrelationship and interaction of these processes is not yet fully appreciated but it is evident that stagnation of the bile can no longer be considered an etiological factor nor is the presence of a foreign body nucleus needed. Infection undoubtedly plays an important rôle for stones and cholecystitis coexist in over 75 per cent of cases. The close relationship of pregnancy to gall-stones is due not to stasis caused by the enlarged uterus but to the frequency of *Bacillus coli* infections during this period and to the hypercholesterinaemia which accompanies it.

Stones may occur at any age the author has recently removed them from a boy of 9 years and a girl of 8 years but the commonest period is between 40 and 55 years and in women of the fat and blonde type who have borne children.

*Clinical Picture*—The symptoms of gall-stones depend upon their position in the biliary tract and their attempts to migrate. A stone in the gall bladder will present a completely different picture to one in the common bile duct and it cannot be too insistently emphasised that no single composite description of the symptoms is possible. In like manner the treatment is different, and for these reasons gall-stones will be described under separate headings as follows—

A Those in the gall bladder

B Those attempting to leave the gall bladder

C Those in the common bile duct (Fig. 370)

**Stones in the Gall bladder—Symptoms**—1 The Silent Stone. Stones may lie quiescent and symptomless in the gall bladder and be discovered during operations for other conditions or during a post-mortem examination.

2 Gall-stone Dyspepsia. In these cases the flatulent dyspepsia is due to chronic cholecystitis the symptoms of which have been described above (p. 740).

*Treatment*—If the gall bladder is only slightly affected by chronic cholecystitis and if it appears likely that it will resume normal function then it should be opened at the fundus the stones removed and drainage established. In all other cases the gall bladder should be removed. In every case a careful search must be made in the hepatic and common bile ducts to make certain that they contain no stones. Although it is desirable to save the gall bladder whenever possible it must be admitted that it is rarely justifiable to leave it.

**Stones Attempting to Leave the Gall bladder**—The results may be tabulated thus

A They may enter the cystic duct	1	Pass through.	{ Acute cholecystitis. Empyema. Mucocoele
	2.	Impact	
	3	Fall back.	
B They may enter Hartmann's pouch	1	Impact	{ Acute cholecystitis. Empyema. Mucocoele
	2	Fall back	

A small stone may succeed in passing through the cystic duct at the first attempt and will then probably pass down the common bile duct and enter the duodenum. A large stone will block the opening of the cystic duct or more likely become impacted in Hartmann's pouch. Clinically therefore there are three types—

1 The stone which passes through the cystic duct. This may have been preceded by a history of flatulent dyspepsia and the patient is suddenly seized with violent pain in the right upper quadrant of the abdomen. Often she describes its maximum intensity as extending from the tip of the 9th costal cartilage upwards and inwards to the midline near the xiphisternum and it is frequently referred through to the back in the region of the inferior angle of the right scapula. The pain is a true colic and usually of the severest

intensity the victim becoming ashen gray cold clammy and sweating. As the attack continues the face becomes lined and drawn and the pulse small weak and rapid. In the intervals between the more acute spasms there will be tenderness but no rigidity. So great is the pain however that the patient will hardly tolerate examination but will beg for something to relieve the agony. At the beginning of the attack there is vomiting and this may be repeated. Eventually the stone enters the common bile duct (see below).

2 The impacted stone which later falls back free into the gall bladder. In these cases the picture is indistinguishable from the cystic duct colic but its termination is brought about by disimpaction of the stone. This usually occurs suddenly often after an attack of vomiting. A feeling of soreness remains for several days.

3 The permanently impacted stone. The attack of colic, having reached its maximum intensity decreases in severity and may disappear completely for a few hours to be followed by a second attack of less severity until the pain finally subsides. The future of the gall bladder depends upon the presence or absence of infection. If there is no infection the gall bladder becomes distended with mucus—mucocoele of the gall bladder—and a few days later the organ can be felt as a pear-shaped swelling in the abdomen. If the gall bladder is infected, the picture of acute cholecystitis becomes engrafted on the colic or if the virulence of the infection is low an empyema of the gall bladder results (Fig 371).



FIG. 371

A gall bladder opened to show a stone impacted in Hartmann's pouch, with very thickened walls and an intensely inflamed mucous membrane. An example of acute upon chronic cholecystitis.

*Treatment*—Stones which succeed in passing into the common bile duct will usually enter the duodenum. A small number will be held up in the duct and need appropriate treatment. Every stone which impacts temporarily or permanently requires operative extraction the gall bladder being removed.

**Stones in the Common Bile Duct.**—*A* Those that pass through at the first attempt. These stones cause severe colic. Some patients describe the area of maximum intensity as stretching from the xiphisternum downwards and slightly outwards to a point two-fingers breadth below the transpyloric plane. So severe is the pain that patients have died from the shock and exhaustion it produced. The attack ends abruptly as the stone enters the duodenum. Vomiting may be a prominent feature and afterwards there may be a tinge of jaundice but it is transient.

*B* Those that become impacted. These cases are characterised by recurrent attacks of colic at varying intervals accompanied by high fever at the onset and jaundice afterwards. The temperature which is due to subacute cholangitis (p 724) rises abruptly within the first

is pushed forward in an exaggerated curve thus bringing the structures in the free margin of the gastrohepatic omentum nearer to the surface. This bridge is used as a routine by many surgeons but in many cases it is unnecessary and is not without some heritage of pain and stiffness in the back. In difficult cases it should certainly be employed. If the table has no such attachment a sand bag or air bag will suffice.

A choice of three incisions lies before the surgeon, namely a midline supra-umbilical a paramedian through the right rectus sheath and Kocher's incision (p 591). The peritoneal cavity being opened the gall-bladder is identified by passing the hand beneath the liver and keeping contact with its inferior surface. A pair of Allis's forceps is applied to the fundus in order to steady the gall bladder while hot saline packs are introduced to shield and displace the stomach hepatic flexure of the colon and omentum. Facility safety and success depend upon a perfect exposure and, unless the structures of the cystic pedicle and common bile duct are fully visualised, the patient is in danger. With gentle but adequate retraction this area is fully displayed. Traction upon the gall bladder fundus makes recognition of Hartmann's pouch a simple matter and upon it a second Allis's forceps is placed. Gentle traction upon it displays the peritoneal reflexion from pouch to cystic duct. This crescentic fold is incised close to the pouch with curved scissors. Blunt dissection brings both cystic duct and artery into view the peritoneum being cut in short segments as the dissection proceeds. At this stage the cystic duct and common bile duct should be clearly defined. The crucial part of the operation has been reached and clamps must never be applied until the surgeon is absolutely sure that he has identified without a shadow of doubt both cystic and common bile ducts. Two pairs of cholecystectomy forceps are now applied to the cystic duct well clear of the common duct. The former is divided and another pair of forceps placed upon the cystic artery which is cut between them. This is the ideal procedure, but it may be easier and equally safe to include both duct and artery in the same clamp.

By gentle traction upon the distal clamps the peritoneal reflexion from liver to gall bladder is displayed and divided by scalpel whereupon the gall bladder can be freed from its loose attachments to the liver by gentle dissection with a gauze swab. The cystic duct and artery are now securely ligated and this area carefully inspected for any minor bleeding points. These will be picked up and tied. The bare area of the cystic fossa is covered by approximating its peritoneal edges with three to five mattress sutures. A small drainage tube is placed down to the cystic stump and the abdomen closed.

**Cholecystostomy**—Approach to and Identification of the gall bladder is as described above. The fundus is held by two Allis's forceps and packs placed around it to protect the peritoneum. The gall bladder is emptied by means of a Potain's aspirator and then opened at its fundus. Stones are removed by scoop and forceps, after which a rubber tube of medium bore is introduced and fixed by a catgut suture to the cut edge. A purse string suture invaginates the cut margin so that no raw area is visible. The abdomen is closed.

**Choledochotomy** or Removal of Stones from the Common Bile Duct.—Preliminary stages are as for cholecystectomy. The operation area being displayed, neighbouring viscera packed off and held aside the free edge of the gastrohepatic omentum is identified. It contains the portal vein behind common bile duct in front and to the right and the hepatic artery in front and to the left. Its recognition may not be easy but by a careful display and identification of each landmark the surgeon should be confident

of its exact position. If any doubt exists it is wise to explore with a needle and syringe to obtain bile before an incision is made. This will prevent an opening into the portal vein. It must be admitted that as a result of disease, previous operation or abnormal anatomy this operation may present great difficulties. Only by proceeding carefully step by step will safety be assured.

The common bile duct having been identified two guide sutures of fine catgut are introduced into its margins thus enabling the surgeon to steady and render taut the duct. An incision is now made in its long axis. Stones are milked up from below or down from above and removed. Careful palpation having failed to demonstrate any other stone the patency of the ampulla is tested by passing a sound down into the duodenum. A small rubber tube is inserted into the duct and passed upward for  $1\frac{1}{2}$  in. It is fixed by a suture of ten day 0000 catgut.

**Trans- or Retro-duodenal Approach.**—When a stone is so firmly impacted in the ampulla that it cannot be moved, it must be approached either by incising the anterior duodenal wall or by mobilising the second part of the duodenum and turning it to the left when the duct can be opened from behind. There can be no doubt that the former route is the safer.

**Cholecystogastrostomy.**—In cases of obstruction to the common bile duct which cannot be radically treated relief of jaundice is an important matter because of the intolerable itching by which it is often accompanied. This may be effected by anastomosing the fundus of the gall bladder to the anterior surface of the pyloric antrum. This should always be preferred to an anastomosis between the gall bladder and the jejunum.

R. M. HARDFIELD-JONES.



## CHAPTER XXIV

### THE PANCREAS AND THE SPLEEN

#### THE PANCREAS

**A****ATOMY**—The pancreas is a gland of double function (it produces external and internal secretions) lying behind the peritoneum in front of the aorta vena cava and renal vessels. It consists of a head a neck a body and a tail.

The head lies in the concavity of the duodenum. Above it is the pylorus and behind are the right renal vessels, the inferior vena cava and the common bile duct. In front it is covered by the beginning of the transverse mesocolon.

The neck arises from the anterior surface of the head towards its left edge and passes upwards and to the left to join the body. Behind it in a groove between it and the head runs the superior mesenteric vein to join the splenic vein and so form the portal vein.

The body passes across the middle line at the level of the transpyloric plane to reach the tail at the beginning of the lienorenal fold. It is triangular on cross-section having posterior anterosuperior and antero-inferior surfaces. The posterior surface has behind it the aorta, left renal vessels hilum of the left kidney and splenic vein. The anterosuperior is covered with the peritoneum of the lesser sac and is in relationship with the posterior wall of the stomach. The antero-inferior is covered with the peritoneum of the greater sac and has coils of small intestine in relation to it. Along the anterior border runs the attachment of the transverse mesocolon. The tail lies in the lienorenal fold and reaches the hilum of the spleen.

The pancreatic duct starts in the tail and runs through the whole length of the gland to open into the second part of the duodenum either separately or having previously joined with the common bile duct just proximal to the ampulla of Vater. One or more accessory ducts may be present opening into the duodenum above the ampulla.

The blood supply is from the superior pancreaticoduodenal branch of the gastroduodenal, the inferior pancreaticoduodenal branch of the superior mesenteric and branches of the splenic artery. The veins join the splenic vein.

*Methods of Examination*—Clinical examination is difficult owing to the depth of the pancreas within the abdomen, and laboratory tests for detecting its insufficiency are hardly satisfactory. The faeces in pancreatic deficiency are laden with fats and fatty acids (steatorrhoea) and there is an increase in the amount of undigested muscle fibre (azotorrhoea). Diarrhoea is a constant symptom. The best laboratory test is the diastase reaction in the urine which normally contains 10 to 30 units of diastase and in disease may contain 200 units.

**INJURIES** are very rare occurring in conjunction with other severe abdominal accidents and are usually fatal. Mild injuries may be the cause of pseudopneumocyst.

## ACUTE PANCREATITIS

The old classification into hæmorrhagic gangrenous and suppurative is unsound as all three processes are present in severe cases. The clinical picture and the pathological findings depend on the virulence of the process and the following classification is more satisfactory —

(1) Fulminating (2) acute (3) subacute and (4) catarrhal

*Etiology*—This is one of the most serious of all the abdominal emergencies and is not common. The author although having the unique experience of operating on two cases in one evening at St Mary's Hospital has had only eighteen examples in the past thirty years of these ten were men and eight women, and in all of them there were present gall-stones of the small multiple variety. Gall bladder disease with or without stones is present in all cases.

*Pathology*—Pancreatitis can be produced experimentally by injecting bile into the pancreatic duct. Normal bile produces chronic pancreatitis while infected bile causes the typical lesions of acute inflammation. It is suggested that if a small stone is impacted in the sphincter of Oddi bile from the ampulla is forced back along the pancreatic ducts. On the other hand some observers deny that this is possible. At operation, although hundreds of small stones may be present it is very rare to find one actually blocking the outlet of the ampulla. The question is therefore one of considerable difficulty. Probably some cases are due to a reflux of bile along the pancreatic ducts but in others the infection is carried from the primary focus in the gall bladder to the pancreas by lymphatics. The infecting organism is usually a streptococcus.

The naked-eye changes are produced by the conversion of trypsinogen into trypsin which results in self-digestion of the pancreas and erosion of vessels. At first the pancreas becomes swollen red or purple and infiltrated with small hæmorrhages. Owing to the escape of ferments fat is converted into salts of the fatty acids and areas of fat necrosis occur in the omentum mesentery and peritoneum generally. These are small, firm white areas in the fat beneath the peritoneum which cannot be mistaken for anything else. Later hæmorrhage becomes more widespread in the gland and infection and auto-digestion cause sloughing of the gland substance. There may be free blood in the greater sac and there will certainly be a blood-stained exudate in the lesser sac of the peritoneum.

In the less acute or subacute varieties the hæmorrhage and the sloughing are less marked and a slower suppurative process is seen. As a result a large mass may be formed of the infected pancreas gall bladder omentum and surrounding structures with an abscess cavity in the centre.

*Symptoms and Signs*—In the fulminating variety the pain is so severe the collapse so marked and the patient's distress of mind so great that it is probably the most terrible of all abdominal emergencies. The onset is sudden agonising pain being felt in the epigastrium going through to the costolumbar angle on both sides. There is an initial attack of vomiting which may later become a prominent feature in —



## ACUTE PANCREATITIS

The old classification into hæmorrhagic gangrenous and suppurative is unsound as all three processes are present in severe cases. The clinical picture and the pathological findings depend on the virulence of the process, and the following classification is more satisfactory —

(1) Fulminating (2) acute (3) subacute and (4) catarrhal

*Etiology*—This is one of the most serious of all the abdominal emergencies and is not common. The author although having the unique experience of operating on two cases in one evening at St Mary's Hospital, has had only eighteen examples in the past thirty years. Of these ten were men and eight women and in all of them there were present gall-stones of the small multiple variety. Gall bladder disease with or without stones is present in all cases.

*Pathology*—Pancreatitis can be produced experimentally by injecting bile into the pancreatic duct. Normal bile produces chronic pancreatitis while infected bile causes the typical lesions of acute inflammation. It is suggested that if a small stone is impacted in the sphincter of Oddi bile from the ampulla is forced back along the pancreatic ducts. On the other hand some observers deny that this is possible. At operation although hundreds of small stones may be present it is very rare to find one actually blocking the outlet of the ampulla. The question is therefore one of considerable difficulty. Probably some cases are due to a reflux of bile along the pancreatic ducts but in others the infection is carried from the primary focus in the gall bladder to the pancreas by lymphatics. The infecting organism is usually a streptococcus.

The naked-eye changes are produced by the conversion of trypsinogen into trypsin which results in self-digestion of the pancreas and erosion of vessels. At first the pancreas becomes swollen red or purple and infiltrated with small hæmorrhages. Owing to the escape of ferments fat is converted into salts of the fatty acids and areas of "fat necrosis" occur in the omentum mesentery and peritoneum generally. These are small, firm white areas in the fat beneath the peritoneum which cannot be mistaken for anything else. Later hæmorrhage becomes more widespread in the gland and infection and auto-digestion cause sloughing of the gland substance. There may be free blood in the greater sac and there will certainly be a blood-stained exudate in the lesser sac of the peritoneum.

In the less acute or subacute varieties the hæmorrhage and the sloughing are less marked and a slower suppurative process is seen. As a result a large mass may be formed of the infected pancreas gall bladder omentum and surrounding structures with an abscess cavity in the centre.

*Symptoms and Signs*—In the fulminating variety the pain is so severe the collapse so marked and the patient's distress of mind so great that it is probably the most terrible of all abdominal emergencies. The onset is sudden agonising pain being felt in the epigastrium going through to the costolumbar angle on both sides. There is an initial attack of vomiting which may later become a prominent feature in some

## CHAPTER XXXIV

### THE PANCREAS AND THE SPLEEN

#### THE PANCREAS

**A** *ATOMY*—The pancreas is a gland of double function (it produces external and internal secretions) lying behind the peritoneum in front of the aorta, vena cava and renal vessels. It consists of a head, a neck, a body and a tail.

The head lies in the concavity of the duodenum. Above it is the pylorus, and behind are the right renal vessels, the inferior vena cava and the common bile duct. In front it is covered by the beginning of the transverse mesocolon.

The neck arises from the anterior surface of the head towards its left edge and passes upwards and to the left to join the body. Behind it is a groove between it and the head runs the superior mesenteric vein to join the splenic vein and so form the portal vein.

The body passes across the middle line at the level of the transpyloric plane to reach the tail at the beginning of the lino-renal fold. It is triangular on cross-section having posterior anterosuperior and antero-inferior surfaces. The posterior surface has behind it the aorta, left renal vessels, hilum of the left kidney and splenic vein. The anterosuperior is covered with the peritoneum of the lesser sac and is in relationship with the posterior wall of the stomach. The antero-inferior is covered with the peritoneum of the greater sac and has coils of small intestine in relation to it. Along the anterior border runs the attachment of the transverse mesocolon. The tail lies in the lino-renal fold and reaches the hilum of the spleen.

The pancreatic duct starts in the tail and runs through the whole length of the gland to open into the second part of the duodenum either separately or having previously joined with the common bile duct just proximal to the ampulla of Vater. One or more accessory ducts may be present opening into the duodenum above the ampulla.

The blood supply is from the superior pancreatico-duodenal branch of the gastroduodenal, the inferior pancreatico-duodenal branch of the superior mesenteric and branches of the splenic artery. The veins join the splenic vein.

*Methods of Examination*—Clinical examination is difficult owing to the depth of the pancreas within the abdomen, and laboratory tests for detecting its insufficiency are hardly satisfactory. The faeces in pancreatic deficiency are laden with fats and fatty acids (steatorrhoea) and there is an increase in the amount of undigested muscle fibre (axotorrhoea). Diarrhoea is a constant symptom. The best laboratory test is the diastase reaction in the urine which normally contains 10 to 30 units of diastase and in disease may contain 200 units.

**INJURIES** are very rare occurring in conjunction with other severe abdominal accidents and are usually fatal. Mild injuries may be the cause of pseudopancreatic cysts.

## ACUTE PANCREATITIS

The old classification into hæmorrhagic gangrenous and suppurative is unsound as all three processes are present in severe cases. The clinical picture and the pathological findings depend on the virulence of the process and the following classification is more satisfactory —

(1) Fulminating (2) acute (3) subacute and (4) catarrhal

*Etiology*—This is one of the most serious of all the abdominal emergencies and is not common. The author although having the unique experience of operating on two cases in one evening at St Mary's Hospital has had only eighteen examples in the past thirty years of these ten were men and eight women and in all of them there were present gall-stones of the small multiple variety. Gall bladder disease with or without stones is present in all cases.

*Pathology*—Pancreatitis can be produced experimentally by injecting bile into the pancreatic duct. Normal bile produces chronic pancreatitis while infected bile causes the typical lesions of acute inflammation. It is suggested that if a small stone is impacted in the sphincter of Oddi bile from the ampulla is forced back along the pancreatic ducts. On the other hand, some observers deny that this is possible. At operation although hundreds of small stones may be present it is very rare to find one actually blocking the outlet of the ampulla. The question is therefore one of considerable difficulty. Probably some cases are due to a reflux of bile along the pancreatic ducts but in others the infection is carried from the primary focus in the gall bladder to the pancreas by lymphatics. The infecting organism is usually a streptococcus.

The naked-eye changes are produced by the conversion of trypsinogen into trypsin which results in self-digestion of the pancreas and erosion of vessels. At first the pancreas becomes swollen red or purple and infiltrated with small hæmorrhages. Owing to the escape of ferments fat is converted into salts of the fatty acids and areas of fat necrosis occur in the omentum mesentery and peritoneum generally. These are small, firm, white areas in the fat beneath the peritoneum which cannot be mistaken for anything else. Later hæmorrhage becomes more widespread in the gland and infection and auto-digestion cause sloughing of the gland substance. There may be free blood in the greater sac and there will certainly be a blood-stained exudate in the lesser sac of the peritoneum.

In the less acute or subacute varieties the hæmorrhage and the sloughing are less marked and a slower suppurative process is seen. As a result a large mass may be formed of the infected pancreas gall-bladder omentum and surrounding structures with an abscess cavity in the centre.

*Symptoms and Signs*—In the fulminating variety the pain is so severe the collapse so marked and the patient's distress of mind so great that it is probably the most terrible of all abdominal emergencies. The onset is sudden, agonising pain being felt in the epigastrium going through to the costolumbar angle on both sides. There is an initial attack of vomiting which may later become a prominent feature in some

patients and collapse is profound. There will be absolute constipation. The pulse is thin, running and rapid and the temperature subnormal. Cyanosis is often well marked, due to rigidity of the diaphragm. On examination the upper abdomen is very tender and completely rigid, and there is usually tenderness in the right costolumbar angle.

The acute variety presents a very similar picture except that the pain and collapse are not so severe and the prognosis not so grave. After subsidence of the acute onset pain and tenderness persist but rigidity becomes less marked and abdominal distension takes its place while an indefinite tender swelling becomes palpable deep in the abdomen.

The subacute variety is still less severe. The onset is gradual and collapse is not present. The picture resembles an acute cholecystitis rather than an abrupt abdominal disaster. There is a gradual onset of epigastric pain, becoming severe in a few hours, an initial attack of vomiting, no cyanosis and the temperature is raised to 102° or 103° F. In the early stages there is tenderness and rigidity in the right upper quadrant of the abdomen and later a large ill-defined swelling appears. In some cases this embodies the whole pancreas and can be recognised as such by its shape and position. In others the mass is due to adhesions with all the adjacent structures. In untreated cases operation reveals an abscess with a central slough of the head of the pancreas.

Gastric Pancreatitis is seen as a complication of some of the infectious fevers, e.g., mumps.

**Diagnosis**—After forty-eight hours a discoloration is said to appear in the loin on one or both sides below the last rib and Loewe's adrenalin conjunctival test is positive in acute pancreatitis. Such tests are of academic interest only and if relied upon can lead only to loss of valuable time. In the grave varieties the condition is usually mistaken for a perforated peptic ulcer and in the less severe for acute cholecystitis, which may be coexistent. A reliable test is the estimation of the diastase index in the urine and the serum amylase. Both must be tested during the acute phase of an attack. They fall to normal very quickly.

**Treatment**—If the diagnosis is made correctly no operation should be performed, as the mortality rate is better with expectant treatment. Streptomycin should be given in full dosage.

### CHRONIC PANCREATITIS

This is a medical disease which is sometimes brought to the surgeon for treatment. Chronic infection leads to fibrosis which may be either interlobular when the gland is shrunken and hard but the islands of Langerhans escape or interacinar as seen in diabetes mellitus and haemochromatosis. The primary focus is in the gall bladder or duodenum, and infection is carried to the pancreas by lymphatics. The clinical history is vague and unreliable but the symptoms of the causative factor will be present with steatorrhoea, aetorrhoea and wasting. Jaundice will occur if fibrosis of the head of the pancreas affects the common bile duct or ampulla.

The treatment consists in relief of the cause combined with a cholecystogastrostomy.

## PANCREATIC CYSTS

The pathology of pancreatic cysts is still imperfectly understood. They may be classified as follows —

- |               |   |   |
|---------------|---|---|
| 1 True cysts  | { | (a) Retention cysts<br>(b) Cystadenoma<br>(c) Congenital polycystic disease<br>(d) Hydatid cysts<br>(e) Blood and lymph cysts |
| 2 Pseudocysts | { | (a) Traumatic<br>(b) Inflammatory<br>(c) Neoplastic   |

**True Cysts** are rare. Retention cysts occur as the result of chronic pancreatitis or of any condition causing blockage of the main ducts. Cystadenomata are exceedingly rare and may be multilocular or contain intracystic papillomata. Congenital polycystic disease will sometimes be seen in the pancreas as well as in the kidneys.

**Pseudocysts** are usually collections of fluid in the lesser sac of the peritoneum. They are due to injury whereby the peritoneum covering the upper surface of the pancreas is torn and blood and pancreatic fluid enter the lesser sac. A mild peritonitis seals off the foramen of Winslow and a closed sac results. The injury is of mild severity no grave internal trauma results and within forty-eight hours the patient has recovered. After a few days or weeks a swelling can be palpated in the epigastrium.

The true cysts are lined with epithelium and the pseudocysts with endothelium. They both contain an alkaline brownish and turbid fluid with albumen and usually pancreatic ferments but without bile or urea.

**Symptoms**—The patient is usually a man past 40 years of age and there may be a history of injury or pancreatic disease. The cyst may grow either into the pancreas and seriously disorganise it or away from it and press on adjacent structures. The clinical picture therefore varies considerably. There may be slight epigastric pain, trivial indigestion, a little flatulence and constipation. In other cases with pancreatic deficiency there may be rapid wasting, diarrhoea and a sallow complexion. If the bile duct is pressed on jaundice will develop. All cases present a cystic swelling which is more commonly on the left than the right though it may be centrally situated. It comes to the surface either (1) between the stomach and the liver, (2) between the stomach and transverse colon, (3) below the transverse mesocolon amongst the coils of small intestine, (4) between the layers of the mesocolon pushing the transverse colon forward or (5) by passing outwards into the loin. Diagnosis is never easy as they are rare swellings and many other retroperitoneal cysts occur but it should never be mistaken for a hydronephrosis which can be recognised at once by a pyelogram.

**Treatment** presents many difficulties. Every case should be operated on, but the ideal procedure of excision or enucleation is not always practicable. Failing this the cyst must be drained either by tube



by gauze packing or by marsupializing it to the abdominal wall. Some surgeons prefer to explore the cyst from the front and obtain drainage through the loin. These cases tend to develop a persistent fistula which may become a distressing affliction owing to digestion of the wound by pancreatic ferments.

### PANCREATIC CALCULI

These are very rare, are composed of calcium carbonate and magnesium phosphate and are formed in the pancreatic ducts if these are partially obstructed. They are found very seldom in life and then only as a surprise in an X ray film. Their symptoms are varied and not pathognomonic. Occasionally after a severe attack of colic they may be recovered from the stools.

### GROWTHS OF THE PANCREAS

Adenoma, cystadenoma and sarcoma are described but carcinoma is the only one of importance. Both primary and secondary forms occur but the primary carcinoma of the head of the pancreas is not so common as would appear because some of the cases so described are in reality either growths of the lower part of the common bile duct or chronic pancreatitis. It is a spheroidal-celled carcinoma simplex and is densely scirrhus in type. It gives no symptoms until it presses on or involves the common bile duct. It occurs more often in men than women usually after the age of 50 years. Jaundice is frequently the first symptom and having appeared becomes persistent, varying only by a steady deepening in intensity. According to Courvoisier's law the gall bladder becomes palpable and distended and there is usually little difficulty in differentiating these cases from those in which a stone is impacted in the common duct. Later pressure on the portal vein causes ascites and on the inferior vena cava swelling of the legs. In most cases the prognosis is hopeless and all that can be done is a palliative cholecystgastrostomy to relieve the jaundice. This is always justified, as it prevents the intolerable itching from which many of these patients suffer. Recently successful attempts have been made to resect the head of the pancreas together with part of the stomach and the first, second and part of the third part of the duodenum.

Of recent years a tumour of the cells of the islets of Langerhans has been described under the name of neidio-cytoma. It is usually of small size in the nature of an adenoma but may be carcinomatous. It is associated with severe paroxysmal attacks of hypoglycemia in the presence of which the possibility of this tumour should be considered. Complete relief follows its removal.

### THE SPLEEN

*Anatomy*—The spleen lies in the left hypochondrium beneath the 9th, 10th and 11th ribs. It is surrounded by peritoneum which is reflected from its surface at two places one fold attaching it to the stomach the gastro-splenic omentum and another passing to the left kidney the lienorenal ligament. The outer surface is in contact with the diaphragm while the

visceral surface is related to the stomach the left kidney the splenic flexure of the colon and the tail of the pancreas. The splenic artery is a branch of the coeliac axis the splenic vein joins the mesenteric veins to form the portal vein and the lymphatics enter the glands in the hilum their efferents going to the glands around the coeliac axis artery. The anterior border is sharp and contains one or more definite notches which are preserved in most types of splenic enlargement.

**Function**—The spleen is a member of the hæmopoietic system. It is the factory of white blood cells, the destroyer of worn-out blood cells of all types and of all foreign constituents in the blood. Its presence is not essential to life the other members of the system being capable of taking on its functions. After splenectomy there is a slight temporary secondary anaemia, the yellow bone marrow is largely replaced by red marrow and there is some hyperplasia of the lymphatic tissue in the body.

### ANOMALIES

**Accessory Spleens** are sometimes seen in the gastrosplenic or great omentum in the form of small spherical bodies of splenic tissue. Occasionally the spleen itself is replaced by a bunch of small spleens.

**Movable Spleen** is a condition found occasionally in thin parous women in whom the pedicle is greatly lengthened and the spleen able to move freely within the peritoneal cavity. It may reach to the right iliac fossa and has been found in the sac of an inguinal hernia. If it occurs apart from generalised visceroptosis it is due either to injury or to some splenic disease. It may be symptomless or a vague dragging pain may be felt. A tumour easily recognised as the spleen is felt within the peritoneum. Many cases can be made comfortable with an abdominal belt, but failing this the spleen should be removed. No useful purpose is served by attempting to stitch it up (splenopexy).

**Torsion** may occur in a movable spleen by axial rotation, so that its vessels become thrombosed. The symptoms are comparable to those of a twisted ovarian cyst chiefly pain and vomiting. The spleen should be removed.

**Injuries of the Spleen.**—The symptoms of rupture of the spleen are those of intraperitoneal bleeding and are described in Chap XXVI page 561.

### INFECTION, CYSTS AND GROWTHS

**Abscess** of the spleen may be metastatic infective or traumatic. Metastatic includes those occurring in the infective fevers pyæmia and septicæmia infective in the breaking-down of infarcts in infective endocarditis and traumatic when a hæmatoma in the spleen becomes infected. Lastly abscess may result from the suppurative of a hydatid cyst. It is a rare condition and always a very serious complication of the coexisting disease. It causes a painful and tender enlargement of the spleen with high fever and rigors. The abscess may burst into the peritoneal cavity any adjacent hollow viscus the pleural cavity or through the abdominal wall on to the surface.

The ideal treatment is splenectomy but owing to dense adhesions drainage is usually the only safe procedure.

by gauze packing or by marsupialism. Some surgeons prefer to explore the cyst drainage through the loin. These cases of fistula which may become a distressing affair the wound by pancreatic ferments.

### PANCREATIC CALCULI

These are very rare and are composed of magnesium phosphate and are formed in the are partially obstructed. They are found very only as a surprise in an X ray film. Their are not pathognomonic. Occasionally after a stone may be recovered from the stools.

### GROWTHS OF THE PANCREAS

Adenoma, cystadenoma and sarcoma are described as the only one of importance. Both primary occur but the primary carcinoma of the head is so common as would appear because some of these are in reality either growths of the lower part of the duct or chronic pancreatitis. It is a spheroidal nodule and is densely scirrhous in type. It gives rise to it presses on or involves the common bile duct. It occurs in men than women, usually after the age of 50 years, frequently the first symptom and having appeared it varies only by a steady deepening in intensity. Courvoisier's law the gall bladder becomes palpable and there is usually little difficulty in differentiating these in which a stone is impacted in the common duct on the portal vein causes ascites and on the inferior vena cava of the legs. In most cases the prognosis is hopeless and done is a palliative cholecystogastrostomy to relieve the jaundice always justified as it prevents the intolerable itching from of these patients suffer. Recently successful attempts have been made to resect the head of the pancreas together with part of the stomach and the first, second and part of the third part of the duodenum.

Of recent years a tumour of the cells of the islets of Langerhans has been described under the name of islet-cell tumour. It is of small size in the nature of an adenoma but may be carcinomatous. It is associated with severe paroxysmal attacks of hypoglycaemia the presence of which the possibility of this tumour is considered. Complete relief follows its removal.

### THE SPLEEN

*Anatomy*—The spleen lies in the left hypochondrium beneath the 10th and 11th ribs. It is surrounded by peritoneum which is reflected on its surface at two places one fold attaching it to the stomach the greater omentum, and another passing to the left kidney the lienorenal ligament. The outer surface is in contact with the diaphragm while

visceral surface is related to the stomach the left kidney the splenic flexure of the colon and the tip of the pancreas. The splenic artery is a branch of the coeliac axis the splenic vein joins the mesenteric veins to form the portal vein and the lymphatics enter the glands in the hilum their efferents going to the glands around the coeliac axis artery. The anterior border is sharp and contains one or more definite notches which are preserved in most types of splenic enlargement.

**Function**—The spleen is a member of the hæmopoietic system. It is the factory of white blood cells the destroyer of worn-out blood cells of all types and of all foreign constituents in the blood. Its presence is not essential to life the other members of the system being capable of taking on its functions. After splenectomy there is a slight temporary secondary anemia, the yellow bone marrow is largely replaced by red marrow and there is some hyperplasia of the lymphatic tissue in the body.

### ANOMALIES

**Accessory Spleens** are sometimes seen in the gastrosplenic or great omentum in the form of small spherical bodies of splenic tissue. Occasionally the spleen itself is replaced by a bunch of small spleens.

**Movable Spleen** is a condition found occasionally in thin parous women in whom the pedicle is greatly lengthened and the spleen able to move freely within the peritoneal cavity. It may reach to the right iliac fossa and has been found in the sac of an inguinal hernia. If it occurs apart from generalised visceroptosis it is due either to injury or to some splenic disease. It may be symptomless or a vague dragging pain may be felt. A tumour easily recognised as the spleen is felt within the peritoneum. Many cases can be made comfortable with an abdominal belt but failing this the spleen should be removed. No useful purpose is served by attempting to stitch it up (splenopexy).

**Torsion** may occur in a movable spleen by axial rotation so that its vessels become thrombosed. The symptoms are comparable to those of a twisted ovarian cyst chiefly pain and vomiting. The spleen should be removed.

**Injuries of the Spleen.**—The symptoms of rupture of the spleen are those of intraperitoneal bleeding and are described in Chap. XXVI page 561.

### INFECTION CYSTS AND GROWTHS

**Abscess** of the spleen may be metastatic infarctive or traumatic. Metastatic includes those occurring in the infective fevers pyæmia and septicæmia infarctive in the breaking-down of infarcts in infective endocarditis and traumatic when a hæmatoma in the spleen becomes infected. Lastly abscess may result from the suppuration of a hydatid cyst. It is a rare condition and always a very serious complication of the coexisting disease. It causes a painful and tender enlargement of the spleen with high fever and rigors. The abscess may burst into the peritoneal cavity any adjacent hollow viscus the pleural cavity or through the abdominal wall on to the surface.

The ideal treatment is splenectomy but owing to dense adhesions drainage is usually the only safe procedure.

Tuberculosis of the spleen causes a hard and painful enlargement and is rare apart from the miliary form. Syphilitic gumma is also rare. Cysts are usually hydatid in origin but rare examples are on record of blood, serous and lymphatic cysts.

Primary Growths are rare only angioma and sarcoma occurring, the latter forming a hard nodular and rapidly growing tumour. Secondary deposits are also rare except in connection with malignant lymphomata (Fig 373).



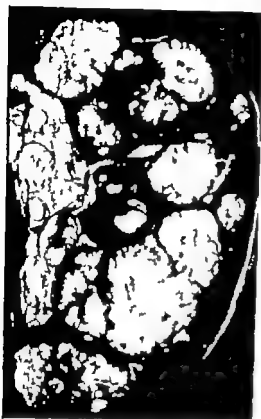

FIG 373

A sp con showing multiple deposits from a case of malignant lymphoma.

### THE SURGICAL SPLENOMEGALIES

1 Splenic Anæmia or Bant's Disease.—In this disease the spleen is the primary seat of the disease and only in the later stages is cirrhosis of the liver added to the picture. There is an introductory stage of insidious onset, characterised by a mild anæmia, lassitude, and possibly a hæmatemesis, then follows the splenomegaly and later a third stage of hepatic cirrhosis to which only the term Bant's disease may be properly applied. The spleen is hard and enlarged to or beyond the umbilicus. It gives rise to dull dragging pain due to its weight. The anæmia is of the secondary type with a low colour

index and a leucopenia. It may be many years before the liver is affected. Hæmatemesis may be severe in some cases or absent in others. Splenectomy results in cure if performed before hepatic involvement occurs and even after this some improvement may be expected.

2 Acholic Jaundice.—This disease may be either familial or acquired and is characterised by a moderate enlargement of the spleen, recurrent attacks of mild jaundice and a mild secondary anæmia. There is no bile in the urine, the stools are normal, and the jaundice is more a dull grey earthy discoloration than the yellow colour of obstructive lemons. In the majority of cases there is an increased fragility of the red blood cells in hypotonic saline. During attacks there is usually mild fever and an increase of the anæmia. Splenectomy cures the anæmia and jaundice but the fragility of the red cells remains. The prognosis is not so good in the acquired type.



veins. Finally the gastrosplenic fold of peritoneum is divided and the spleen is free.

Removal of a ruptured normal spleen or of an ectopic organ is as simple as the above description suggests. Ablation, however of a greatly enlarged spleen may present considerable difficulty not only because of the adhesions already mentioned but from the number size and fragility of the splenic veins which bleed furiously upon the least provocation. In such difficult cases the first step must always be to attempt to separate the spleen from the diaphragm for if this is impossible splenectomy cannot be performed. It is wise in every operation of this nature to have a flask of compatible blood in the theatre ready for immediate transfusion.

R M HANDFIELD-JONES.

## CHAPTER XXXV

### THE KIDNEY AND URETER

**SURGICAL Anatomy of the Kidneys**—The kidneys two in number lie behind the peritoneum on either side of the vertebral column. Each measures 4 in. in length  $2\frac{1}{2}$  in. in breadth and  $1\frac{1}{2}$  in. in thickness. Their position is variable as they move with respiration but they extend from the level of the upper border of the last dorsal vertebra to the middle of the body of the third lumbar vertebra, the left being slightly higher than the right. Their weight is about 5½ oz. Each presents an anterior and a posterior surface and an upper and lower pole. The surfaces are smooth and glistening being covered with the renal capsule. The outer border is convex and the inner concave receiving as it does the renal vessels and the renal pelvis. The upper pole is rather larger and more rounded than the lower. In life the organ is movable and expansile and shows none of the visceral markings described by anatomists.

**Relations**—(1) *Anteriorly* the right kidney is in contact with the right suprarenal gland liver duodenum, hepatic flexure of the colon and peritoneum which separates it from the small intestine. The left kidney is in contact with the left suprarenal gland, spleen stomach pancreas splenic flexure of the colon and peritoneum. (2) *Posteriorly* the relations are similar on the two sides. The inner half rests on the crus of the diaphragm and the psoas magnus muscle and the outer half on the 12th rib diaphragm and the quadratus lumborum muscle. The last dorsal nerve with the ilio-inguinal and ilio-hypogastric branches of the 1st lumbar nerve pass posterior to the kidney. The pleura lies behind the kidneys, the diaphragm intervening. (3) *Superiorly* the suprarenal gland caps each kidney. (4) *Externally* the kidneys lie against the anterior layer of the transversalis aponeurosis, and at its upper margin the right touches the liver and the left reaches the spleen. (5) *Internally* the hilum is a longitudinal fissure with thick rounded lips leading to the renal sinus. It transmits the branches of the renal vein, renal artery and the pelvis in that order from before backwards.

**Perirenal Capsules**—The kidneys are embedded in a cushion of tough fat which is continuous with the subperitoneal fat. The whole is surrounded by a dense fascia—the fascia of Zuckerkandl. This, arising from the transversalis aponeurosis in the loin sends a strong anterior layer in front of the kidney which is continuous with the fascia over the opposite kidney. Its posterior layer passes behind the kidney and is attached to the vertebral bodies. Above it forms a separate compartment for the suprarenal gland below the two layers do not fuse with each other.

**The Renal Pelvis** is the funnel-shaped expansion of the ureter and in the renal sinus it divides into two main sections, from which the calyces spring.

**The Renal Artery** divides into two branches passing one in front and the other behind the pelvis. In this way the kidney is supplied by an



anterior and posterior group of arteries which remain independent. As a result a line of demarcation exists between the two sets of vessels the so-called bloodless line of Hyrtl, parallel to and just behind the outer border. An additional renal artery is present in about 20 per cent. of people. The lymphatic drainage is into the glands lying in front of and between the aorta and the vena cava at the level of the renal arteries.

**Internal Structure.**—The cut surface shows two layers—cortex and medulla. The medulla surrounds the renal sinus and forms the pyramids. The apex of each of these ends by coalescing with several of its neighbours to form a papilla, which projects into a minor calyx. The number of these varies from six to fourteen. The cortex is thinner and of a different pattern and covers the medulla sending columns between the pyramids. Several minor calyces unite to form a short broad major calyx of which there are usually two or rarely three. These unite to form the renal pelvis.

**Surgical Anatomy of the Ureter.**—The ureter passes downwards and slightly inwards on the posterior abdominal wall behind the peritoneum, to which it is so closely attached that if the latter is dissected up the ureter will remain adherent to it. It lies on the psoas muscle is crossed anteriorly by the spermatic or ovarian vessels, while the genito-crural nerve passes behind it. It enters the pelvis by crossing obliquely over the bifurcation of the common iliac artery the right ureter being here crossed by the root of the mesentery and the left by the meso-sigmoid. In the pelvis it passes round the outer wall beneath the peritoneum crossing the obturator vessels and nerve and the obliterated hypogastric artery. In the male it is crossed by the vas deferens and in the female by the base of the broad ligament and the uterine artery. It passes over the lateral fornix of the vagina in close relation to the cervix uteri. It enters the bladder by traversing the wall obliquely. The ureter has three narrowings in its lumen, viz., at the ureteropelvic junction, at the pelvic brim and at its entrance into the bladder. It measures 12 in in length its intramural vesical part being  $\frac{1}{2}$  in long and the two orifices between  $\frac{1}{2}$  and 1 in apart.

**Examination of the Urinary Tract.**—Modern methods have transformed the diagnosis of urinary diseases to an exact science the following sets out the technique of a complete urological investigation.

1. **Inspection.**—The stigmata of failing renal function are easily recognizable. The tongue is dry red and glazed, and later brown and furred. The face has the earthy colour of toxæmia rather than the pallor of anemia. The skin is dry and coarse. The hair is dry lustreless and fragile. The pulse is rapid full and bounding and increased in tension. Patients complain of thirst, headaches loss of appetite and nausea. Locally only very large tumours are apparent in the loin.

2. **Palpation.**—A normal kidney cannot be felt in normal people, unless they are very thin, but if it is enlarged or unduly mobile it is easily examined except in very fat subjects. The patient lies on the back with the thighs flexed, and the surgeon sits by the affected side (for purposes of description, the right side). His left hand is placed behind the patient with the little finger along the iliac crest and the index finger along the lower border of the last rib the finger tips resting against the outer edge of the erector spinae muscle. The right hand is placed on the front of the abdomen along the costal margin with the finger tips reaching the edge of the rectus abdominis muscle. The kidney can thus be examined bimanually. The characteristics of a renal swelling are

(a) It moves on respiration

(b) It can be felt bimanually

- (c) It comes from under the costal arch, fills out the loin and spreads downward to the iliac fossa of the same side and never diagonally toward the umbilicus
- (d) It can be reduced beneath the costal arch and if not very large slips from between the hands in a characteristic way
- (e) Renal ballotement can be obtained by pressing the tumour backwards with the anterior hand
- (f) It may or it may not have a vertical band of resonance across it but it never has a resonant area outside it

Renal swellings have to be distinguished from

- A On the right side An enlarged gall bladder a Reidel's lobe of the liver other liver swellings a mass in the colon, duodenum pylorus pancreas or suprarenal gland
- B On the left side An enlarged spleen a mass in the left lobe of the liver stomach colon, pancreas or suprarenal gland

3 **Renal Pain.**—In kidney disease there are four types of pain

(a) *Local renal pain* is situated deep in the loin is somewhat diffuse and is described by patients as in the back in the abdomen or deep in the side. The centre of the area is the costo-lumbar angle behind (i.e. where the last rib meets the erector spinae) and the tip of the 9th costal cartilage in front. (b) *Referred pain* is felt over the whole or part of the area supplied by the last dorsal nerve and the ilio-inguinal and ilio-hypogastric branches of the 1st lumbar nerve—that is, down the inguinal canal to the scrotum or labium majus over Poupart's ligament to Scarpa's triangle and over the iliac crest to the upper part of the buttock. It is never referred upwards to the shoulder or scapula. (c) *Renal colic* is an agonising pain with periodic exacerbations felt in the kidney area and along the line of the ureter. (d) *Pain in the opposite kidney* is not reflex pain but is produced by tension within the kidney due to its unyielding capsule. When the functional activity of one kidney is impaired additional strain falls upon the other which has to increase its normal work. In time in young people it will hypertrophy to twice its normal size but until then an intense hyperæmia is produced which will lead to increased renal tension. These four types of pain in renal disease will be referred to repeatedly later but will not again be described in full.

*Examination of the Urine.*—The urine is examined for changes in its specific gravity in its twenty-four hour quantity and for any abnormal constituents. In surgical practice the urine will be tested in ALL cases, not only in those in which the disease is urinary in origin. In women only a catheter specimen provides true evidence.

1 **Polyuria**, when continuous, is seen in many conditions in which there is a gradual destruction of renal tissue and in these while the actual quantity is increased the constituents are diminished. In nervous polyuria no change in renal function is found.

2 **Oliguria** is a diminution and **Anuria** a total cessation of the secretion of urine. Thompson Walker classifies anuria as follows: (a) hysterical anuria. (b) anuria due to changes in blood pressure. (c) reflex anuria. (d) infective anuria, the infection being either blood borne or ascending from the bladder. (e) tension anuria due either to obstruction or to its too-sudden relief.

3 **Albuminuria.**—Albumen alone is rarely a sign of surgical renal disease but it may have a marked influence on surgical conditions. If found in a patient before operation a general overhaul is necessary to ascertain

its cause. This may lead to the abandonment of a non urgent operation or to the adoption of special technique in an emergency.

4 **Glycosuria.**—Sugar is present in the urine in certain surgical conditions, e.g. carbuncles, diabetic gangrene, certain intracranial lesions, etc. It will demand consideration in the planning of surgical treatment, including a decision as to the use of insulin.

5 **Hæmaturia** is a common symptom and one of the utmost importance. No time must be lost in tracing it to its source. If bleeding is occurring at the time of examination the cystoscope will show definitely the origin of the hæmorrhage. Otherwise reliance must be placed in pyelograms. The causes of hæmaturia will be discussed under the various diseases, but one condition is most conveniently dealt with here.

*Essential renal hæmaturia* is the name given to a condition in which symptomless bleeding can be traced to one kidney but on exploration the kidney appears normal and microscopy reveals only a slight glomerular nephritis or an angiomatous condition of a papilla. In persistent cases a nephrotomy will probably be required and this is sometimes sufficient to cure the bleeding but in other cases a nephrectomy will have to be considered.

In *hæmoglobinauria* the urine appears to contain blood but on examination hæmoglobin will be found without any blood cells.

6 **Pyuria** is evidence of infection and demands a thorough urinary investigation.

7 **Bacilluria.**—Large numbers of bacteria may be passed in the urine without any sign of infection and without any other abnormal constituent. In over 80 per cent of cases the *B. coli* is the organism present. Treatment is directed toward the cause and to the clearing of the urine lest an inflammatory process be set up.

8 **Pneumaturia** or gas in the urine is due either to an infection of the urinary tract with gas-forming organisms or to a vesico-intestinal fistula. Diagnosis will be established by cystoscopy and radiography of the colon which latter will show the presence of diverticulitis or growth.

**Cystoscopy and Ureteric Catheterisation.**—Examination of the bladder by cystoscopy is the most important method of investigation but it is to be employed by the expert only. Briefly a cystoscope is a metal tube carrying a light at its end and a series of prisms and lenses which allow direct vision of the bladder. By its use pathological lesions of the bladder may be seen and catheters passed up the ureters, from each of which the urine can thus be collected separately.

**X-ray Photography.**—In good negatives the outline of the kidney is plainly visible and its size, shape and position accurately determined. The presence of stones and foreign bodies is made clear. The renal pelvis and its calyceal systems can be visualized in two ways. **Excretion Urography** consists in the intravenous injection of uroselectan which is secreted in such concentration by the kidneys that it is well seen in X-ray films. Exposures are taken 3, 7, 15 and 30 minutes after injection and the first appearance of the shadow its intensity and any deformity in its outline can be recognised. This method has now been brought to a high degree of efficiency. **Retrograde Pyelography** consists in the injection through a ureteric catheter of a 25 per cent. solution of sodium iodide up one ureter. The pelvis is distended by this means and a denser shadow obtained but its use is now restricted to those cases in which intravenous urography fails to give entirely satisfactory evidence (cf Figs 80 and 81 p. 225).

**Estimation of Renal Efficiency.**—Tests for renal efficiency have become so numerous that it is wise to consider what information is demanded of

them. In surgical work these tests are employed to guide prognosis and treatment in two main groups of patients. Firstly if the removal of one kidney is planned it is imperative to discover the efficiency of the other. Secondly in lesions of the lower urinary tract an enlarged prostate for example it is important to know the total efficiency of both kidneys in order that the correct treatment may be determined. In both groups a serious operation is contemplated which will throw a great additional strain on renal function. It is evident therefore that the importance of these tests lies not in their indication of the work done by a kidney or kidneys under normal conditions but in their expression of renal adaptability to sudden strain. By such a criterion should all tests be judged.

The tests are —

- A Tests of retention *i.e.* of substances in the blood.
- B Tests of excretion *i.e.*, of substances normally in the urine or of a foreign drug specifically administered
- C A combination of the two

A **Tests of Retention.**—The urea concentration in the blood is the best of the retention tests. The normal amount varies between 15 and 40 mg of urea in 100 c.c. of blood. Sixty milligrams indicate a negligible retention, but beyond that figure a danger signal has been shown.

B **Tests of Excretion.**—Tests of the urine require that if the function of one kidney only is being tested its urine must be collected separately by ureteric catheter. The concentration of urea in the urine provides an excellent test but is misleading unless properly carried out. The technique is as follows. In the evening of the day before the test the patient is given a light meal at 6.30 P.M. after which no food is allowed until the test is completed. The next morning at 7 A.M. 15 grm. of urea are given by mouth with a draught of water. At 8 A.M. the bladder is emptied and this urine is discarded (because it is the result of the diuretic effect of the urea) and then specimens are collected at 9 and at 10 A.M. and examined for the amount of urea. In this way the kidneys have been subjected to a sudden overload and an indication is given of their capabilities under stress. In normal urine there is about 2 per cent urea but under the conditions of the test healthy people will secrete 4 per cent or even more. A reading under 3 per cent is a danger signal.

Observation of an excretion urography forms a valuable indication of renal function the time of appearance and density of the shadow being deciding factors.

The method of choice lies in the combination of the urea concentration tests in both blood and urine together with excretion urography. But a general clinical examination of the patient must always remain the determining factor in the making of a difficult decision.

### CONGENITAL ANOMALIES OF THE KIDNEY

These may be —

- A In number—either excess or deficiency
- B In shape—either foetal lobulation or fusion variations
- C In position—either abdominal or pelvic
- D In mobility
- E In blood supply

An additional kidney is very rarely seen and most supposed cases are deformities of development of one kidney. Total absence of both

kidneys means the production of a dead monster. Absence of one kidney is rare and a more common anomaly is the presence of an imperfect kidney with maldeveloped vessels and ureter. Such a kidney may be represented by a mere mass of fibrofatty tissue or some renal tissue without glomeruli may be present. The ureter may exist but not be patent or it may be but a small remnant attached to the bladder. A solitary kidney is hypertrophied and may have a double ureter opening into the same side of the bladder. Such examples illustrate the need for a complete urological investigation before planning a nephrectomy.

Fetal lobulation is an arrest of development just short of perfection, the kidney substance and function being normal. Fusion variations imply union between the two kidneys a condition known as horseshoe kidney. The connecting band of renal tissue is usually between the lower poles (Fig. 375) occasionally at the upper poles and rarely at the middle. There are two distinct pelves with ureters crossing in front of the connecting link. The band of tissue passes in front of the aorta and vena cava. The renal function will be normal but the fusion causes some difficulty in the technique of dealing with disease on one side.



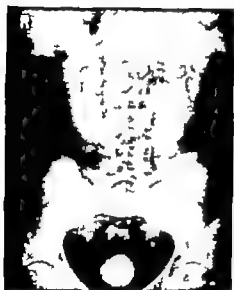

FIG. 375

The convex border of the horseshoe connection between the two kidneys can be seen. A stone is present low down in the right ureter.

Ectopic kidneys to be truly a congenital anomaly must have their vascular supply derived from an unusual origin, otherwise they are merely abnormally mobile. In abdominal misplacements they are probably normal in shape and size but placed too high, too low or too

near the midline. In the pelvic type they are spherical not reniform, and usually lie between the common iliac arteries from one of which arises the renal artery.

Abnormal branches of the renal artery are common, the best known example being that which leaves the main trunk early and passes downwards and outwards to the lower pole. In doing so it may kink the ureter and lead to hydronephrosis.

Coexisting malformations are often seen in the genital tract of both sexes, e.g. imperfect descent or abdominal retention of the testis, anomalies of the uterus and vagina or absence of the ovary and tube on the same side.

### ANOMALIES OF THE URETER

Double ureters are common. They may be separate in their whole length with two openings into the bladder and two separate pelves

they may arise from two distinct pelves and fuse at once or they may unite at any part of their course (Fig 376). Occasionally a ureter of one side will cross the middle line and enter the opposite side of the bladder. It may open extravasically into a seminal vesicle or ejaculatory duct. Errors in canalisation of the original solid tube may lead to congenital strictures or to valve-like folds of mucous membrane which may later produce hydronephrosis.

*Surgical Significance.*—Many of these anomalies pass undetected to the grave but rare as they are they occasionally produce surgical tragedies. So exact are the methods of renal investigation that there can be no acceptable excuse for the removal of a solitary kidney. It has also been said that the abnormally developed kidney is more prone to disease than the normal. No proof of such statement can be produced.



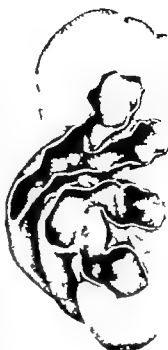

FIG. 376

A kidney having a double pelvis and double ureter. This specimen shows an early degree of hydronephrosis with obliteration of the pyramidal cups.

### MOVABLE KIDNEY OR NEPHROPTOSIS

The kidneys have a normal respiratory movement of 2 in. Beyond this they are abnormally mobile and Glénard has described four grades of mobility

- 1 When the lower pole
- 2 When the greater part
- 3 When the whole
- 4 When the kidney is palpable without respiratory aid. This last degree is also called a *floating kidney*

The kidneys move with respiration in the fascial sac of Zuckerkandl which is open below. The perirenal fat moves with the kidney and such small fibres as do run from the perirenal capsule to the kidney are quite inadequate to maintain the latter in position. nor has the peritoneum any influence. There is thus no anatomical structure which can have a direct action in holding up the kidney. The chief factors are the abdominal musculature the maintenance of normal fat content in the retroperitoneal space and a normal body form.

*Etiology.*—Movable kidney is more common in women (10 to 1) on the right side (15 to 1) and occurs most often between the ages of 25 and 50. It may be congenital in rare instances but is usually acquired. The causes are not known but there are many predisposing

**factors** There are well recognised types of body form each with its varying details of anatomical structure of thorax and abdomen. Among these the typical visceroptotic form combined with an atonic abdominal musculature will allow prolapse of the kidney. Scoliosis child birth a sedentary life rapid wasting from disease and the removal of large tumours all predispose to a dropped kidney. There is no evidence that injury has any etiological significance.

**Pathology**—The kidney is normal in shape and size unless it has become hydronephrotic. The vascular pedicle is lengthened, but as it must retain its attachment to the aorta and vena cava the moving kidney has to travel in the arc of a circle and some axial rotation will occur. In some cases, the ureter may be so securely attached to the peritoneum that kinking occurs and obstruction follows. In no instance does the suprarenal gland follow the kidney in its movements.

**Symptoms**—The extent of the mobility has no bearing on the symptoms, which in the great majority of cases are absent. When present they are renal, gastro-intestinal and nervous. The patient complains of indefinite pain or a sense of dragging in the loin which may be increased by standing exertion or during menstruation. If the ureter becomes kinked severe attacks of pain occur which are known as *Dietl's Crisis*. The pain is sudden in onset very acute colicky in nature and accompanied by nausea or vomiting. The attacks cease as abruptly as they started. The gastro-intestinal symptoms are those of visceroptosis in general and of the underlying neurasthenia. In the nervous disturbances cause and effect are indistinguishable and the knowledge that a kidney is unduly movable is certain to accentuate the symptoms.

**Treatment** is directed towards the removal of any predisposing factor. Exercises to develop the weak muscles or remedy a scoliosis and careful dieting to increase the weight are useful. The first essential is to allay any fears as to the presence of cancer. The diagnosis should never be mentioned but the cause of the underlying neurasthenia must be investigated. Belts are to be avoided completely. Operation should be reserved for those patients in whom a pyelogram shows a definite hydronephrosis. In these cases operation (nephropexy) is necessary to preserve the function of the kidney but apart from this surgery is not justified.

### INJURIES OF THE KIDNEY

**Etiology**—Injuries are uncommon over 90 per cent occurring in men. The right side is affected more frequently than the left. Bilateral injuries are very rare indeed. They are produced by direct violence such as blows or kicks in the loin, by crushing in run-over or compression in buffer accidents and by indirect violence in severe muscular contractions.

**Pathology**—The degrees of damage are —

- 1 Tears of the fatty capsule with a perirenal hematoma
- 2 Subcapsular contusions in which the blood is later absorbed

- 3 Interstitial rupture of the kidney parenchyma with or without tears of the capsule. Such tears radiate from the capsule and are chiefly on the anterior surface
- 4 Such tears may extend into the pelvis with resulting extravasation of blood and urine
- 5 Complete fragmentation of the kidney and
- II Associated tear of the peritoneum which is very rare and more often seen in children.

Spontaneous healing will occur in the first two groups and in some cases in the third, but early surgical intervention will be needed in the others. Infection may follow in all types.

*Symptoms* are shock, pain, the formation of a hæmatoma, hæmaturia and other changes in the urine. Shock is severe but depends more upon the general effects of a major injury than upon the actual renal damage. Pain is both renal and referred whilst there is also associated pain due to local bruising of the abdominal and thoracic walls and possibly to other lesions such as fractured ribs. Renal colic may follow from the passage of clots. Hæmaturia is almost constant but varies greatly in amount. A renal hæmatoma may be felt in the loin within two hours of a serious rupture or it may take several days to become palpable. The tumour so formed will not move on respiration. Later bruising of the skin may be seen at the external abdominal ring and in the scrotum. In some cases the bleeding may be so severe that the symptoms and signs of internal hæmorrhage rapidly appear and death may result. Oliguria follows most severe renal injuries and should there be only one functioning kidney anuria is likely to result. During healing a polyuria succeeds the oliguria.

*Treatment*—Many renal injuries will recover spontaneously while others will die unless operated upon immediately. The shock will demand appropriate treatment at the beginning and after forty-eight hours the degree of injury should be clear. Slight cases should be watched for a few days. All cases of hæmaturia without hæmatoma may be safely treated by rest in bed and careful nursing for fourteen days after the bleeding has ceased. A hæmatoma large enough to be felt should be operated upon because even if the renal injury is slight the danger of infection is too serious to risk.

Severe retroperitoneal hæmorrhage, intraperitoneal bleeding and extravasation of urine demand immediate operation, as the prognosis rapidly becomes hopeless.

Procedure at operation will depend upon the degree of injury and in many cases a nephrectomy will be the only proper course whenever possible the kidney should be saved and tears in its substance, capsule or pelvis sutured.

*Injuries with External Wound.*—Such injuries are rare even in war. They may be due to stabs with swords, bayonets or knives and wounds by bullets or shell fragments. There are usually coexisting injuries of other organs and in large wounds the kidney may completely or partially prolapse. Two factors are of importance viz. the external leakage of urine and the high percentage of infected wounds. The



symptoms are similar to those in the subparietal lesions except that there will be a resultant urinary fistula in some cases. Perirenal collections of urine and blood are unlikely unless the track is narrow and tortuous.

The uninfected wound without urinary leakage will probably heal spontaneously. In general the treatment will be that of the wound itself removal of any foreign body and suture of the torn kidney and pelvis or removal of the organ if irremediably injured. If prolapsed it should be sutured in position before the wound is closed.

### HYDRONEPHROSIS

An incomplete obstruction which is gradual or intermittent to the outflow of urine from one kidney produces a distension of the pelvis and calyces known as a hydronephrosis. Sudden complete blockage causes atrophy of the kidney with little distension.



FIG. 377

A pelvis hydronephrosis due to an aberrant renal artery

**Etiology**—It may be seen at any age being more common in women and on the right side. If the obstruction is confined to one ureter the hydronephrosis is unilateral, but both kidneys are affected when either the prostate or urethra is the seat of obstruction. A partial hydronephrosis results from the blockage of one major calyx (Fig 364 p 787).

**Causes of Unilateral Hydronephrosis** are congenital and acquired. **CONGENITAL LESIONS** are chiefly due to errors of development at the ureteropelvic junction, leading to a stricture or to the formation of a fold of mucous membrane, which acts as a valve. An aberrant renal artery which arises from the main vessel just after its

origin and enters the lower pole of the kidney may kink the ureter and obstruct the outflow of urine (Fig 377).

**THE ACQUIRED VARIETY** has many causes. The lumen of the ureter may be blocked by a stone a growth of the renal pelvis foreign bodies or blood clot. Its wall may be narrowed by a stricture of infective traumatic or neoplastic origin and it may be compressed by tumours from without such as the pregnant uterus and carcinoma of the uterus or rectum. The abnormally movable kidney is an occasional cause of kinking of the ureter. A certain number of well-developed hydronephroses have no apparent cause and it is believed that they are due to a defect in autonomic

neuromuscular control leading to intermittent spasm of the urotero-pelvic junction

**Causes of Bilateral Hydronephrosis** are found in the bladder and urethra and include vesical calculi growths of the bladder benign and malignant enlargements of the prostate stricture of the urethra carcinoma of the penis phimosis and pin hole meatus. Very rarely valvular deformities or stricture of the urethra of developmental origin are responsible.

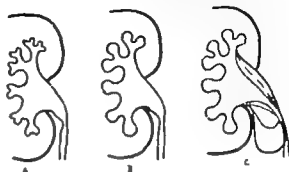

FIG 378

A diagram illustrating the progressive stages in the formation of a hydronephrosis.

A, is the normal appearance, each calyx being cupped; B, shows the obliteration of the cups and in C the dotted lines indicate the progressive bulging of the pelvis itself.

**Pathology**—The earliest change is obliteration of the protrusion of the pyramid into the calyx which instead of being cupped becomes rounded or clubbed; next there is a dilatation of the calyces and later a gradual distension of the pelvis which is first shown by a flattening out of the normal regular curve made by the outer wall of the ureter and the lowest calyx (Fig 378). This stage is called a *pelvic hydronephrosis*. Eventually the renal parenchyma atrophies and the whole kidney distends and becomes lobulated, thus being a *renal hydronephrosis* (Fig 379). In moderate degrees of distension either of these two varieties may predominate.



FIG 379

A drawing illustrating the two types of hydronephrosis the pelvic P and the renal R.

**Symptoms**—There are two clinical types viz. the closed and the open or intermittent. The Closed may have no symptoms or at most a dull aching pain in the loin until a cystic tumour of renal origin can be recognised.

The Intermittent type is the more common. It is important that the condition should be recognised before the renal parenchyma has suffered any damage so that the function of the kidney may be preserved.

In the *pre Tumour Stage* the picture may be confused by a history attributable to the cause of the condition. The only symptom of the hydronephrosis is pain of renal type which comes on in periodic attacks. A physical examination is negative and the urine is normal. Every patient who has renal pain and a normal urine should be

suspected of having an early hydronephrosis and a pyelogram taken (Figs 380-381)



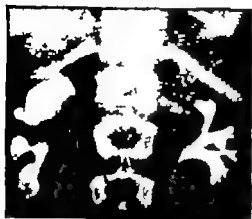

FIG 380

A bilateral ascending pyelogram illustrating a congenital hydronephrosis of the right kidney due to a developmental defect at the retro-pelvic junction.



FIG 381

A pyelogram of left kidney showing a hydronephrosis due to aberrant renal artery. Failure to recognize its presence led to persistence of a B col pyelitis in spite of treatment.

*The Tumour Stage* is characterized by recurrent attacks of pain during which the patient is conscious of the gradual appearance of a tumour in the loin and of a diminished output of urine. The pain ceases and after a time there is a copious polyuria accompanied by subsidence of the tumour. A pyelogram will confirm the diagnosis.

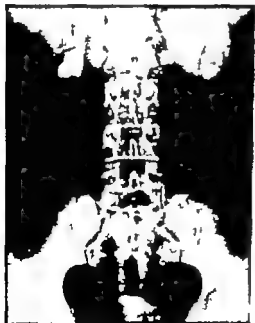

FIG. 382

An intravenous urography showing the appearance of a renal type of hydronephrosis of the left kidney.

*Treatment*—The underlying cause must be dealt with and in the early cases nothing else is required. In later stages plastic operations on the large flabby pelvis should be done to prevent retention of urine within it. A nephrectomy should not be performed unless the kidney is so destroyed that its function has become of no value. Those rare examples of sympathetico renal tonus (Harris) are treated by stripping the renal pedicle thereby severing the sympathetic nerves.

#### PRIMARY RENAL ARTERIAL HYPERTENSION

Recent work has proved that a small number of cases of hyper-

tension are due to damage to one kidney such trauma is usually to the vessels. It is believed that the devitalized renal tissue develops a nephrotoxin which leads to a high blood pressure. A recent case of the author's illustrates this condition. A young man suffering from hydronephrosis was operated upon and an aberrant vessel going to the lower pole divided. All symptoms due to the hydronephrosis disappeared but within a few weeks the blood pressure was found to be over 200.

Although such cases are rare ligation of branches of the renal artery must be abandoned in future and suitable plastic operations substituted. The only treatment for the established condition is nephrectomy.

## ACUTE INFECTIONS OF THE KIDNEY

### ACUTE PYELITIS

**Acute Primary Haematogeneous Renal Infection** is one of the commonest diseases met with in practice and at the same time one misdiagnosed more frequently than most.

**Etiology** — Renal infections are very common in both sexes a fact which should cause little surprise when it is recalled that the kidney is an organ of excretion, and organisms circulating in the blood will pass through the renal tubules. The condition is seen in patients of all ages from infancy upwards. In the first and second decades it is equally distributed between the sexes but after the twentieth year it affects females more than males. The greater liability of the female to constipation and the contiguity of her external genital organs to the anal region suffice to explain this incidence. The right kidney is more often affected than the left but in many patients the infection is bilateral.

The infecting organisms are chiefly aerobic being in order of frequency members of the coli group *Staphylococcus aureus* and *albus*, *Bacillus proteus*, streptococci of various strains, occasionally other intestinal bacteria and very rarely pneumococcus and gonococcus. The paths of invasion are either by the blood stream from the bladder



FIG. 263

A composite picture showing the great distension of the right ureter with a minor degree of pelvic hydronephrosis due to a ureterovaginal fistula.

below or via the lymphatics. The portals of entry are often impossible to define. Constipation, appendicitis, gastro-enteritis, cholecystitis, and in women tears of the hymen, perineum and cervix may provide an opportunity for the absorption of coli organisms. Staphylococcal infections are usually derived from comparatively trivial skin lesions such as boils and carbuncles. The ascending type of infection from the lower urinary tract may give rise to pyelitis on one or both sides but it is unlikely to occur unless there is some obstruction to the ureters or urethra. It is possible though unlikely that the right kidney may be infected by lymphatic spread from the cæcum.

Certain accessory factors play a considerable part in both the onset and duration of renal infections. The danger of an ascending pyelonephritis in cases of enlargement of the prostate and of stricture is well known but an early unilateral hydronephrosis may be unsuspected at the onset of an acute pyelitis and be the cause of an unexpected failure in treatment. Any of the many causes of hydronephrosis may be found at operation. The slight degree of compression of the ureters by the gravid uterus explains the liability of pregnant women to pyelitis.

*Pathology*—Acute infections of the kidney are invariably referred to as acute pyelitis, a term firmly established by long usage. It is however somewhat misleading for the inflammatory reaction is not confined to the pelvis and there is a round-celled infiltration in the renal parenchyma and later minute areas of focal necrosis.

*Symptoms*—There is likely to be an initial stage of weariness and lassitude of which the patient thinks nothing. It will last not more than thirty-six hours. The classical symptoms are (1) pain, (2) vomiting, (3) rigors, (4) pyuria, (5) high fever, (6) frequent and painful micturition, (7) headache.

Pain is renal in type. It is felt deep in the loin and is described as being in the back at the costo-lumbar angle and in the front of the abdomen below the costal margin. It may also be referred to the usual areas: i.e. downwards and forwards into the groin and scrotum or labium majus and over Poupart's ligament into Scarpa's triangle. Vomiting usually occurs as an initial attack with the onset of the pain and is rarely continued beyond the first two hours. Rigors are so constant a feature that they are to be regarded as pathognomonic. Pus is always present in the urine but it must be clearly understood that during the first twenty-four or forty-eight hours the quantity may be so small that it is difficult to demonstrate by chemical tests and a microscopic examination will be needed in most cases.

High fever is characteristic; the temperature rising abruptly to 103 F. in severe cases. Frequent and painful micturition does not appear till the second or third day and is never a really prominent symptom.

Headache is present in every patient in a more or less mild degree but occasionally it becomes so severe as to be the predominant feature. The clinical picture varies considerably according to the severity of the infection and three types are described.



is pain in both loins nausea and drowsiness. The tongue is dry and furred and the abdomen distended. The secretion of urine is diminished or abolished. In the worst cases delirium and coma rapidly usher in a fatal issue while in others after some days of extreme anxiety the flow of urine is re-established and the condition subsides, leaving permanently damaged kidneys.

*Treatment* should be prophylactic and no surgical interference carried out until the renal function has been estimated. Active drainage must be obtained by suprapubic cystotomy done under a local anæsthetic and a constant intravenous drip of 5 per cent solution of sodium sulphate and 10 per cent glucose in normal saline given.

*Catheter Fever or Urethral Obill.*—Sometimes after the passage of a urethral bougie or catheter patients have a rigor and a rise of temperature. The time which elapses after instrumentation and the severity of the attack vary greatly. This condition is due to a temporary recrudescence of a renal infection as a result of urethral interference. Such attacks when first experienced, are an indication for a routine urological investigation. For mild recurrent cases, instrumentation should be followed by the administration of quinine sulphate (gr v) by the mouth.

*Pyonephrosis.*—A distension of the pelvis and kidney with pus may be due to infection of a previously existing hydronephrosis the result of a slowly progressing pyelonephritis or the terminal stage of renal tuberculosis.

*Pathology.*—The infecting organisms are *Bacillus coli*, staphylococci or streptococci. Superimposed on the antecedent condition there is a distension of the kidney and pelvis with pus and the perinephric fat is adherent infiltrated and oedematous. The lining of the cavity is in the later stages a thick walled pyogenic membrane. A partial pyonephrosis may occur when one calyx only is distended and infected.

*Symptoms.*—Pain is constant severe and renal in type. The urine contains pus in varying amounts and in some of the more chronic cases there will be attacks of retention in the affected kidney when the urine will be clear and free from pus. The patient may be aware of a swelling in the loin and this can always be felt on palpation. The general condition is poor and there is a febrile swinging temperature. Cystoscopy will reveal a purulent efflux from the affected ureter unless the pyonephrosis be closed, in which case massage of the loin may produce a discharge of thick creamy pus resembling the appearance of tooth paste from a collapsible tube.

*Treatment.*—Nephrotomy and drainage are the first essentials and if the cause of the obstruction is easily reached it should be dealt with, e.g. the removal of a calculus. In many severe cases a rapid nephrotomy alone is possible and more radical measures are delayed until the general condition has improved. Later nephrectomy may be needed if the kidney fails to recover.

*Parinephritis.*—The sclerosing type of fibrolipomatous parinephritis is seen in a mild degree in every case of renal infection, whatever the cause. The thickened fibrous fat is adherent to the kidney and gives

no symptoms. In some patients notably those with a long-standing calculous pyonephrosis a large tumour is formed.

**Perinephric Abscess—Etiology**—There are two forms primary and secondary. Primary may result from infection of a hematoma following injury to the kidney but is more often seen in connection with trivial skin infection e.g. boils and is invariably staphylococcal. It is more frequent in men on the right side and in the active years of adult life. The infection is carried by the blood stream and deposited in the fat or more probably the glomeruli of the kidney filter off the organisms and a small subcapsular abscess develops. This bursts through the renal capsule and pus enters the perinephric fat.

Secondary abscesses occur as complications of other inflammatory diseases such as appendicitis cholecystitis salpingitis liver abscess and empyema. A chronic tuberculous perinephric abscess may result from disease of the vertebral column ribs or pelvis.

The abscess may be above the kidney in which case the appearance of a swelling will be long delayed. It may be postero-inferior when it presents in the back and loin.

**Symptoms**—In the secondary variety the symptoms merely complicate the previously existing disease.

In the primary form the onset is usually misleadingly vague. There is a history of recurrent boils during which time the patient is a little run down. Then there may be an interval after the last boil and later a distinct decline in the general condition with fever and great weariness. Soon a swinging septic temperature is established with some pain in the back, often thought to be lumbago. Occasionally the onset is abrupt with severe pain and a rigor. The local signs may be absent or trivial and include some deep tenderness over the kidney pain and limitation of movement in the hip joint on the affected side. Later the loin will be filled up with a swelling that bulges in the back but does not spread forward to any extent. It does not move on respiration, nor on palpation. In the suprarenal type there may be no palpable swelling. Pus in the urine is a variable sign, but in the early stages staphylococci will almost always be present.

**Diagnosis** may be unusually difficult. The history and the general condition seem to point so obviously to a perinephric abscess and yet the long delay in the appearance of a swelling may be most misleading. An X-ray photograph may assist in obscure cases by showing a raised or immobile diaphragm on the affected side.

**Prognosis** in primary cases is excellent but in secondary cases depends upon the original condition.

**Treatment**—As this type of perinephric abscess is usually of staphylococcal origin penicillin therapy is instituted as soon as the diagnosis is made or possibly even only suspected. Incision and drainage however are needed as soon as a palpable swelling is present. If a pyonephrosis coexists it must be drained also and any causative lesion will need appropriate treatment. It is wise to withhold operative interference until localising signs are evident. Perinephritis without abscess formation should be treated with penicillin. In these cases incision can do no good and may do harm.



**Carbuncle of the Kidney**—Metastatic staphylococcal infection of the cortex does not always follow the sequence of events described under perinephric abscess. Instead of a small subcapsular abscess a more chronic indurated swelling is formed this spreads slowly and shows little tendency to form pus: In time a considerable area of the kidney is invaded by this chronic indurated lesion to which the name *'carbuncle of the kidney'* has been applied (Fig 384)

The clinical picture is indistinguishable from that of perinephric abscess in its early stages before an external swelling has appeared, but a pyelogram may provide the diagnosis. Many weeks of pyrexial illness are to be expected.

These patients are treated in bed in the open air in a manner similar to cases of tuberculosis. Penicillin and sulphadiazine may bring about a rapid improvement. In resistant cases a nephrectomy may have to be considered if the kidney is extensively destroyed.



FIG. 384

Carbuncle of kidney

## CHRONIC INFECTIONS OF THE KIDNEY

### CHRONIC PYELITIS

Chronic pyelitis once a common condition is rapidly becoming an index of missed diagnosis or imperfect treatment and in time its very existence will be a reproach. So rapidly and completely do urinary infections clear up with the sulpha drugs and antibiotics that any recurrence should be regarded as indicating some accessory factor

in the urinary tract. A full urological investigation must be undertaken, when an unsuspected hydronephrosis etc. may be disclosed. Recurrent infections in women are frequently associated with cervicitis and vaginitis or with even minor degrees of prolapse.

Treatment will be directed to any cause that may be discovered in the above investigations. In a very small number of patients a chronic pyelonephritis may be found which resists all chemotherapy. For them nephrectomy may have to be considered.

### SYPHILIS OF THE KIDNEY

Bilateral subacute parenchymatous nephritis occurs in the secondary stage and is accompanied by a slight albuminuria and oedema of the feet. It is usually transient but a few cases are on record of death from renal failure. Tertiary syphilis gives rise to chronic interstitial nephritis and to gummata which latter are usually mistaken for neoplasms. These manifestations are uncommon.

## BILHARZIOSIS OF THE KIDNEY

This is very rare the kidney being in a state of chronic nephritis and the pelvis inflamed and ulcerated. Ova may be found in the pelvis in the kidney and in the subcapsular cysts

## ACTINOMYCOSIS

This is likewise very rare and in appearance differs in no way from its general characteristics elsewhere

## RENAL FISTULA

The great majority of these fistulae follow operations but three types are described. Perirenal fistulae unconnected with the urinary tract are due to perinephric abscess, appendicitis, empyema or disease of the ribs or spine. Spontaneous renal fistulae are rare but may be seen in neglected cases of pyonephrosis in which the pus tracks towards the skin and finally bursts through. Post-operative fistulae imply either that the ureter is still obstructed, that imperfect drainage has been established or that the infection is tuberculous. Appropriate treatment of the cause should suffice to cure the condition but nephrectomy may be required.

## RENAL TUBERCULOSIS

Renal tuberculosis occurs in an acute miliary form, which is usually rapidly fatal and has no surgical interest and also as a chronic surgical infection. This type is never the primary focus in the body but is secondary to other lesions e.g. in the lungs, the cervical or mediastinal lymph glands or the epididymis.

Tuberculosis is one of the more frequent surgical lesions of the kidney occurring most commonly between the ages of 20 and 40 years and being very rare in infancy and old age. The right side is slightly more frequently affected than the left and women than men. In its early stages it is rarely bilateral, but in untreated cases over 60 per cent of patients die with both kidneys infected.

*Pathology*—The tubercle bacillus reaches the kidney in one of three ways either via the renal artery from a distant focus by the lymphatics around the ureter carrying the infection from the bladder or by direct extension from neighbouring structures e.g. the ribs, spine or bowel. Three stages in the progress of the infection may be described—

1 *Pyramidal Origin*.—The earliest lesion is seen at the base of a pyramid and not at its apex as was previously taught (Fig. 384). Spreading centrifugally it will destroy the pyramidal tissue and soon reach the mucous membrane of the calyx. Erosion of the renal parenchyma continues and is now accompanied by spread along the calyx in the submucous layer. By this means the infection passes into the neighbouring calyces and the pelvis.

2 *Ultero-cavernous Stage*.—Ulceration of the calyx and erosion of the renal parenchyma are proceeding simultaneously. Each calyceal system tends to remain isolated from its neighbours by fibrous tissue

and there may be seen four to seven separate areas of caseation in varying stages of progress spreading slowly through the kidney cortex.

**3 Tuberculous Pyonephrosis.**—Finally when each main centre has reached the capsule complete destruction of the kidney occurs and all that remains is a multilocular cavity containing caseous pus (Fig 386).



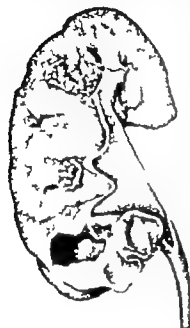

FIG 386

A left kidney with three distinct lesions illustrating the stages of tuberculous infection. In the centre is a small early lesion which demonstrates the position where a surgical tuberculous lesion starts. At the upper pole a moderately advanced lesion is seen, and at the lower pole complete caseation has occurred.

**Involvement of the Ureter.**—The infection having reached the pelvis involvement of the ureter is certain. The disease spreads in the submucous coat, whence ulceration of the mucous membrane follows together with an infiltration and thickening of the whole ureteric wall. This process starting at the ureteropelvic junction travels down the ureter and finally reaches the bladder in which the lesions first appear in the mucous membrane above and external to the orifice over the course of the intramural ureter.

In a few patients the earliest lesion in the genito-urinary system may be in the ureter. Its narrowing in an excretion urography accompanied by the presence of bacilli in the urine is diagnostic.

**Spread from the Bladder.**—As soon as the bladder base is involved the infection is strategically placed to spread in several directions (see p 809). It may reach the lymphatics and begin to ascend the per-ureteric vessels and reach the opposite kidney. It may travel into the prostatic urethra and thence invade by lymph spread or direct involvement the prostate and vesicles. Finally it may ascend the vasa lymph vessels and reach one or both epididymes.

**Symptoms.**—Frequency of micturition is the earliest symptom and is noticed during the day but as the disease progresses it will be present throughout the twenty four hours. In the later stages it becomes most distressing urine being voided every quarter of an hour and finally the bladder becomes so contracted that incontinence is established. Polyuria is a constant and an early symptom and can be shown to be localised to the affected side.

The urine shows certain definite changes. Pus will be found intimately mixed with the urine but on standing it will settle, leaving perfectly clear urine above it. Moreover even on prolonged standing the urine remains clear which it fails to do in any other infection. Tubercle bacilli will always be found if examined for by correct methods. It is useless to rely upon the examination of a specimen containing but a few ounces of urine. A full twenty four hours collection must

be examined. This will not fail to show tubercle bacilli if the centrifuged deposit be examined with care. Blood is a variable constituent in some patients a brisk hæmaturia in the initial symptom and in most cases red blood cells will be found in the deposit. Albumen may come from the affected kidney or from the other side due to a toxic nephritis.



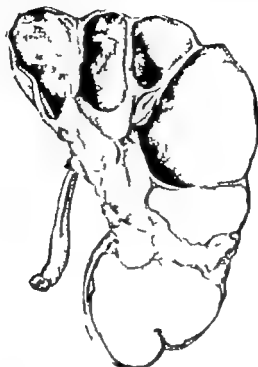

FIG 386

A tuberculous pyonephrosis, the lower half of which retains the caseous material.

Its presence alone is not a sign of tuberculosis but if unaccompanied by any other abnormal constituent it should lead to the examination of a twenty four hours specimen.

Pain is conspicuous by its absence and even when present is frequently in the unaffected kidney as a result of compensatory hypertrophy.

In the urinary system tuberculosis may be termed the great mimic some patients presenting with entirely atypical stones.

*Localisation of the Infection*—In a patient whose urine contains tubercle bacilli two questions have to be answered first is the infection localised to one kidney? second can the other kidney be proved free of infection and also efficient? Intravenous urography (Figs. 387 and 388) will demonstrate the side of the lesion in over 95 per cent of patients and ureteric catheterisation of the opposite side will provide the answer to the second question. Cystoscopy will reveal the extent if any of bladder involvement and the specimen collected from the unaffected ureter will be tested for bacilli and for the percentage of urea. Tuberculous patients do not tolerate instrumentation well and all the information required must be obtained

during one cystoscopy. The changes which occur around the ureteric orifice are well defined and usually go through the following stages



FIG 387

Ultero-cavernous tuberculous of upper pole of left kidney



FIG 388

*An intravenous urography showing complete absence of secretion by the right kidney which can nevertheless easily be seen with mottled areas of calcification throughout it. This is the kidney shown in Fig. 386. The left kidney is seen to have a double pelvis and ureter*

First there is hyperæmia with capillary congestion surrounding the orifice so that the typical appearance of the mucous membrane gives place to a dull red suffused zone with the orifice in the middle of it. Later the thickening of the ureter converts its opening into a round

hole which projects into the bladder lumen and so stands out on an eminence. As the congestion becomes more intense the efflux is sluggish and prolonged. Later still along the line of the intramural ureter small tubercles form which develop into grey ulcers. In the stage of healing the contraction of the ureter leads to the drawing up of the orifice in a funnel-shaped manner.

*Treatment*—A tuberculous kidney must be removed provided no contraindications are present. These are (1) the presence of tuberculous infection in the other kidney (2) active tuberculous lesions elsewhere e.g. in the lungs joints peritoneum and other parts of the genito-urinary tract (the bladder excepted) (3) the absence or inefficiency of the other kidney and (4) serious general illness such as would preclude any operation. The operation should include the removal of the ureter as far as the pelvic brim. The *after-treatment* is as important as the operation. After a course of streptomycin patients should be sent to convalesce in the open air but there is no need to insist upon the full rigour of sanatorium treatment. In six months time they are examined for any evidence of urinary tuberculosis and as long as tubercle bacilli persist in the urine they must continue to live an open-air life. No patient may return to an indoor occupation until three months have elapsed since the urine has been proved free from bacilli. The treatment of those patients who are not suitable for nephrectomy should be a full institutional régime.

## RENAL CALCULI

### GENERAL CONSIDERATIONS OF STONE FORMATION IN THE URINARY TRACT

The principles of stone formation are the same in every part of the urinary tract. As yet there is no completely acceptable explanation of them. Changes in the reaction of the urine though affecting the constitution of a stone have nothing to do with its initial formation. The following facts are known—

- 1 Crystals must be present in the urine owing to supersaturation with one of its normal constituents but this alone is not sufficient for stone formation, as they may be passed as such in large numbers (see Oxaluria, p 780)

- 2 Certain colloids are present in normal urine but it is believed that an abnormal colloid, of an irreversible type is needed to act as a cement substance to weld the crystals together into a stone nucleus.

- 3 A nucleus having formed neither of these two factors need continue for such a nucleus will continue to grow if it remains in contact with constantly changing normal urine.

- 4 Neither an adventitious nucleus nor an infection is necessary for stone formation in the urinary tract.

- 5 Prolonged recumbency during treatment of such diseases as anterior poliomyelitis and

- 6 Alterations in calcium metabolism both favour stone formation.

Reversal of reaction of the urine causes a difference in the constitution of the stone and mixed calculi can occur. For example if a

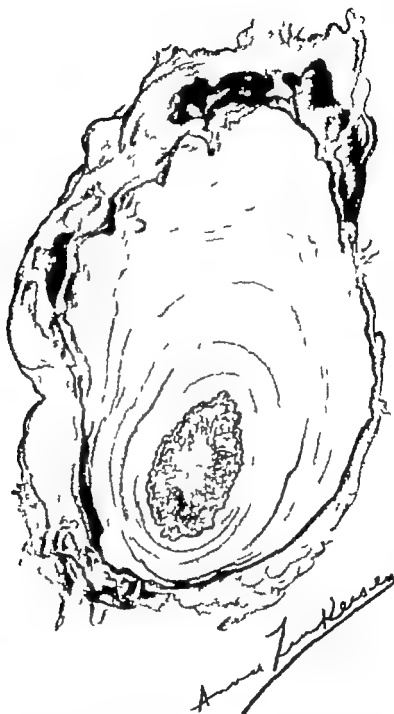

FIG. 380

A mixed stone which has almost completely destroyed the kidney. The centre is composed of calcium oxalate, followed by a zone of indigo, a narrow strip of oxalate, a wide area of uric acid and finally phosphates.

stone of calcium oxalate is developing in an acid urine and a staphylococcal infection occurs making the urine alkaline then oxalate deposition ceases and phosphates are laid down. If the infection is now cured by treatment and the acidity restored further oxalates will be added to the calculus (Fig. 389).

The relative frequency of the different types is impossible to assess as statistics vary so much throughout the world. The stone may be single or multiple round or branched. Irregularities of diet predispose to supersaturation and the heat of tropical climates tends to produce a highly concentrated urine. Both these factors may therefore contribute to stone formation. Heredity plays an important part in cystin lithiasis but is of no import in the other types.

### COMPOSITION

The various substances which may form urinary calculi are (a) Those in an acid urine—uric acid ammonium or sodium urate calcium oxalate cystin xanthin and indigo. (b) Those in an alkaline urine—calcium phosphate magnesium ammonium phosphate and cholesterol. Their physical characteristics are set out on the following page.

Renal Calculi are bilateral in nearly 50 per cent of cases. When unilateral they affect either kidney equally. They are more common in men, and the years between 20 and 50 provide 73 per cent of the total.

The effects on the kidney vary considerably. Some stones cause little or no damage but usually some renal deterioration ensues. Chronic interstitial nephritis is the most insidious complication. hydronephrosis may follow impaction of a stone in the ureter. atrophy results when a stone is tightly gripped in a calyx. when the stones are multiple (Fig. 390) a gradual fibro-fatty replacement of the whole kidney parenchyma may follow and superadded infection increases the renal damage by producing pyelonephritis and pyonephrosis.

**Symptoms**—Position size and mobility of the stone influence the history and three groups can be described. The Silent Stone, which either forms and is embedded in the cortex or is sufficiently large to be tightly gripped in a calyx will cause no symptoms being discovered only in a routine examination or at post-mortem. Generally speaking also the larger the stone the fewer the symptoms. The Mobile Stone, which moves about in a calyx

FIG. 390

Multiple calculi with a renal hydronephrosis and atrophy of the renal parenchyma.







TABLE SHOWING THE PHYSICAL CHARACTERISTICS OF URINARY CALCULI

REACTIONS OF URINE.	Consistence.	Colour.	Outer Surface.	Cut Surface.	Crystals.
Acid.	Hard.	Brown or dirty yellow.	Smooth and regular or smooth and lobulated.	Regular concentric laminae.	Polymorphous.
Acid.	Soft and friable.	White.	Smooth and later dendritic.	Homogeneous.	Amorphous.
Acid.	Very hard.	Dirty grey.	Mulberry or jagged crystals.	Wavy concentric laminae.	(a) Coalschisms (coarse form). (b) Prismatic (about half).
Alkaline.	Soft and friable.	White.	Smooth and dendritic.	Homogeneous.	Calcium oxalate Triple, knife needs and coffin like.
Acid.	Neither hard nor friable.	Honey turning greenish blue.	Smooth and soapy.	Homogeneous radiating fissures.	Flat hexagonal plates.
Acid.	Hard.	Red or clarrimon.	Smooth.	Homogeneous.	Whetstone.
Acid.	Firm.	Blue-black.	Polished.	Homogeneous.	
Alkaline.	Firm.	Honey odoured.	Smooth.	Homogeneous radiating fissures.	Rhomboidal with an angle including



sharp stabs of pain but this test should not be employed. A typical zone of renal hyperæsthesia is frequently found.

3 Examination of the urine reveals abnormal constituents in between 70 and 80 per cent of cases in the form of albumen pus blood, crystals or bacilli. A trace of blood and albumen is common, but pus comes only after a superadded infection. A non-catheter specimen especially in women is valueless whereas a few pus cells or blood corpuscles found in a catheter specimen may be of great importance.

3 X ray examination shows the great majority of stones. Doubtful



FIG. 392

X-ray showing a dendritic calculus filling both pelvis and calyces.

shadows can be identified by intravenous urography or ascending pyelography (Figs 392 and 393)

*Diagnosis*—Any of the surgical diseases of the kidney may cause some difficulty but a complete urinary investigation leads to certain differentiation. The following non renal lesions may cause considerable doubt—cholecystitis gall stones peptic ulceration appendicitis and mesenteric adenitis—but renal and gastro intestinal radiography should solve the difficulty. Subluxation of the sacro-iliac joints osteo-arthritis of the spine and the various types of cerebrospinal syphilis with tabetic crises should be considered in difficult cases.

*Treatment*—(A) *Unilateral Calculi*.—The silent stone can safely be left alone and its rate of growth checked by X rays every six months. In a sterile urine and in the absence of growth it may be left indefinitely.

Stones in the calyces and pelvis should be removed. The absence of infection is no reason for leaving them but its presence makes operation essential. Similarly those stones which give rise to colic by intermittent impaction at the ureteropelvic junction must be removed. The urgency lies in the fact that such stones damage the integrity of the kidney and on this account their removal should not be delayed.

(B) *Bilateral Calculi*.—Cabot describes the treatment under four headings (a) large calculi in both kidneys (b) large calculus in one kidney small one in the other (c) moderate-sized calculi in both

kidneys (d) small calculi on both sides. A patient with large calculi in both kidneys is in less danger than those in group (b). Large bilateral calculi imply that they have formed more or less silently over a long period. The kidneys are damaged but fairly well compensated, and in the absence of infection there is some difficulty in coming to the right decision. The age and general condition of the patient will decide the issue the younger and sounder patient giving the best results. If operation is considered the kidney which shows the better renal function should be dealt with first.

In the case of a large calculus on one side and a small one on the other the latter should be removed at once so that any further damage to that kidney may be prevented and at a later date appropriate measures taken to deal with the other kidney. In the last two groups the patient is unknowingly faced with the very serious complication of calculous anuria, and for this reason the stones should be removed as early as possible the more efficient kidney being dealt with first.

*Pyelotomy* is the operation of choice for all stones in the renal pelvis and for most in the calyces except in the presence of an advanced infection when a tube through the renal cortex is desirable for drainage. Pyelotomy does no injury to the renal cortex and the incision can easily be sutured, healing readily without the danger of a urinary fistula.

After the removal of a stone a bougie must be passed down the ureter to prove that there is no obstruction. Nephrotomy should be confined to those cases in which either a branched stone is too large and irregular to extract through an opening in the pelvis or a stone is more or less shut off in one calyx. In that it damages renal tissue this operation should be used only in especially difficult cases.

Nephrectomy is reserved for those cases of calculous pyonephrosis in which the kidney is practically destroyed. It should not be performed unless the surgeon is certain that no hope of any recovery in the function of the kidney remains. If there is any doubt a nephrotomy with drainage is the proper procedure.

*Complications*—The following complications may be seen infection, obstruction fibrosis and atrophy development of carcinoma and calculous anuria. Infection follows stone in a large proportion of cases and leads to pyelitis pyelonephritis pyonephrosis and later possibly



FIG. 293

An ascending pyelography illustrating a filling defect of the right renal pelvis caused by a non-radio-opaque calculus.

**BENIGN GROWTHS** are rare. The adenoma is a pathological curiosity discovered usually at post-mortem examinations. It is an encapsulated tumour beneath the renal capsule and as it is often seen in kidneys which are affected with chronic interstitial nephritis it may be in the nature of a regeneration nodule. The connective tissue growths are too rare and of too little significance to merit description.

### MALIGNANT GROWTHS

Malignant growths are not common constituting only between 0.8 and 2 per cent of the total cancer admissions to large hospitals.



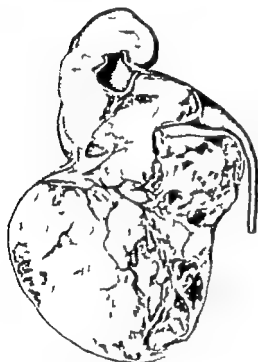

FIG. 397

A Grawitz tumour. The apparent encapsulation of the growth is well seen; the upper pole appears quite normal, but the renal pelvis is full of growth.

The mixed tumours are most frequently seen in children under 10 years of age and the remainder in adults between the ages of 35 and 65 years the maximum number occurring between 45 and 50 years. Men are affected in the proportion of 3:2 and the two kidneys are equally attacked. No predisposing factors are known and although calculi are sometimes coexistent there is little evidence to support them as an etiological factor.

**Pathology**—(A) *Hypernephroma* (Grawitz's Tumour).—This tumour may arise from any part of the renal cortex but usually springs from one or other pole and but rarely from the central area. Despite the size to which it may grow it tends to leave one pole surprisingly free. Its external surface is smooth though lobulated, its colour varies from

yellow to brown or red. In consistence it is firm except over areas of necrosis. The cut surface is absolutely typical. The tumour gives the appearance of firm encapsulation in places but elsewhere outlying nodules are present. It is golden yellow in colour with areas of greyish necrosis and dark patches of hæmorrhage scattered throughout its substance. There is an indefinite division into lobules by strands of bluish semitranslucent fibrous tissue. The renal pelvis may be distorted or invaded (Fig. 397).

Microscopically a frozen section stained with Sudan III and hæmatoxylin shows a brilliant red picture the tumour cells being laden with lipid. In paraffin sections the cells are large polygonal and vacuolated with a pale scanty protoplasm and well-defined nucleus.

They are arranged in columns along the capillaries forming an alveolar type of tumour and in some cases there is a definite papillary grouping. The appearances are strongly reminiscent of the zona fasciculata of the adrenal gland (cf Fig 39 p 112).

It spreads by embolism by direct permeation along the renal vein and by lymphatics to the juxta-aortic glands. Vascular emboli lead to secondary deposits in the lungs. In addition these growths show a selective affinity for the bones and many cases are recorded in which the bony deposit was the first sign of the disease. Infiltration of the perirenal fat may also occur.

Grawitz suggested that these tumours arose from misplaced adrenal cells which had been included in the developing kidney. Such rests are known to occur and the tumour does bear a marked resemblance to the adrenal cortex. Stoerk submitted that their papillary structure precluded their adrenal origin. Wilson and Willis believed they were of Wolffian derivation. The view held to-day is that they are primary growths of the kidney cells of a specialised type.

(B) *Carcinomata* are indistinguishable from the sarcomata and the mixed tumours. They are whitish grey homogeneous growths which spread rapidly through the kidney and grow to moderate size. They vary greatly in their microscopic appearance some mimicking the renal tubules and forming an adenocarcinoma while others consist of a mass of undifferentiated cells—a carcinoma simplex.

(C) *Sarcomata* are the rarest of all renal tumours. Modern pathological diagnosis tends to place most of the so-called sarcomata among the teratoid tumours. They are whitish grey growths which rapidly destroy the kidney and metastasise by the blood stream.

(D) *Teratoblastomata* (Mixed Tumours of Infants Wilms Tumour).—These growths may arise anywhere in the cortex and not necessarily exclusively from the hilum as Bland-Sutton suggested. They grow rapidly to a great size and destroy the kidney. They are grey or ivory white homogeneous in appearance and have little tendency to hæmorrhage necrosis or cyst formation. They spread by vascular embolism and by direct growth along the renal vein (Fig 398). Microscopically



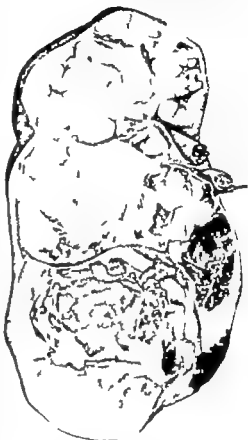

FIG 398

A kidney completely replaced by a teratoblastoma. Both artery and vein are shown full of growth.



they consist of tissue resembling a spindle-celled sarcoma and the other elements may not be easy to find but careful search will always reveal both striated and non-striated muscle fibres and tall columnar epithelial cells arranged in tubules. Cartilage bone and the derivatives of the skin are very rarely found. In the past a great many names have been applied to this tumour but the two given here are both pathologically correct and clinically descriptive whereas all others are misleading.

*Symptoms of all Renal Tumours* are hæmaturia the discovery of a tumour and mild dragging pain. Hæmaturia is present in over 80 per cent of cases being most regularly found in the hypernephromata and least commonly in the teratoblastomata. It is not of

great severity at first but recurs in attacks of greater frequency and quantity. It is often the only symptom, and may appear in the form of worm like clots which are formed in the ureter. A palpable tumour is likely to be of late occurrence particularly when the growth is in the upper pole. In infants it may be the only sign and the tumour may attain great size. Pain is not constant and is usually a dull ache in the loin although referred pain may be present. A sudden exacerbation is usually due to hæmorrhage occurring in the tumour. Too much stress has been laid on the presence of a varicocele as a symptom of renal growth. It is seen in a small percentage of cases and is of no significance except on the right side. Here it may provide an additional piece of evidence but its absence means nothing.



FIG. 309

A bilateral ascending pyelography showing a distorted shadow on the left side due to a Graeco tumour.

*Diagnosis* is made by intravenous urography which will show a deformity in the shadow of one or more calyces. If any doubt exists an ascending pyelography will usually settle the question (Fig. 309). The prognosis is poor—in children the mixed tumour is usually fatal in adults carcinoma has a very high mortality rate and only in the hypernephromata is there any real hope of a lasting cure. The outlook would be improved if EVERY case of hæmaturia however slight was submitted to a full urological investigation at its first occurrence.

*Treatment*—In the absence of secondary deposits and if the opposite kidney is efficient the affected kidney must be removed. The operation may be difficult because of adhesions and enlarged glands.

## GROWTHS OF THE RENAL PELVIS

**Papillomata** are rare. They are more frequent in men than in women and in the right kidney. It is known that workers in the aniline-dye industry are prone to them. They are transitional celled tumours of the villous and pedunculated type. The border line between the benign and malignant papillomata is ill-defined and apparently benign examples have been known to seed out in the ureter bladder or even in an operation wound. They give rise to symptomless hæmaturia and to hydronephrosis if the tumour blocks the ureter. Owing to their doubtful status these tumours must be treated by nephrectomy if the other kidney is efficient.

**An Angioma** is occasionally seen in a calyx at the apex of a pyramid and may be the cause of essential renal hæmaturia (p 700).

**A Carcinoma** is either a malignant papilloma or a squamous celled ulcer. The latter is very rare and may be due to the irritation of a calculus. It produces pain hæmaturia and possibly hydronephrosis and its treatment is nephrectomy.

## THE URETER

The ureter can be felt by abdominal palpation in thin patients and its termination is accessible to a finger in the rectum or vagina. Its efflux may be studied by cystoscopy and its course defined in an X ray film by the passage of an opaque bougie. In this way it can be seen crossing the tips of the 3rd, 4th and 5th lumbar transverse processes passing just internal to the sacro-iliac joint and the sacral spine. It then curves outwards and again inwards behind the shadow of the horizontal ramus of the pubis.

## INJURIES

**Subcutaneous Injuries** are rare and give no immediate symptoms apart from a slight hæmaturia. As the urine slowly leaks through a tumour forms which after several days will become infected. If injury is suspected, intravenous urography will provide the diagnosis and if it is a complication of an open wound the external leakage of urine will quickly reveal damage to the ureter. Treatment consists in exposure and suture of the tear with drainage.

**Surgical Injuries.**—The ureter is liable to injury in many surgical and gynaecological operations e.g. during the removal of carcinoma of the rectum or uterus, ovarian cysts, cervical fibroids etc. and it may be crushed during difficult forceps deliveries. It may be divided cleanly lacerated or included in a ligature or again its blood supply may be cut off and sloughing of the wall occur later with fistula formation. If recognised at the time suture over a ureteric catheter will give admirable results. One of the commonest late sequelæ is the *uretero-vaginal fistula* a source of the greatest discomfort and distress to the patient. These and similar lesions should be treated by the

implantation of the ureter into the bladder or falling this into the rectosigmoid junction. Other fistulas are known but are rare and they will heal spontaneously provided that there is no obstruction to the ureter.

**CYSTS OF THE URETER** are rare. They are seen in the intramural part and cause a prolapse of the ureteric orifice into the bladder. The condition is either congenital (Fig. 400) or due to inflammatory cicatrization. The symptoms are those of hydronephrosis or renal infection and occasionally a calculus will form in the cyst.

*Treatment* aims at the removal of any cause and slitting the orifice so as to leave a wide opening.

### URETERIC CALCULI

A primary ureteric stone forming around a ligature or other foreign body is extremely rare, the vast majority reaching the ureter from the renal pelvis. It might be imagined that the fact that a stone has entered the ureter would be a guarantee of its passing through to the bladder without difficulty, but the ureter narrows at the pelvic brim and at its entrance to the bladder and at either of these points a stone may be arrested (Figs. 375 and 400).

*Symptoms* are pain and some changes in the urine. The pain varies in type and severity. The contractions of the ureter give colic which is maximal at a point over the position of the stone.

There may be pain in the kidney area and referred pain in typical zones. Some patients do not complain of severe colic but have persistent aching pain accompanied by a feeling of great tiredness. When the stone reaches the intramural portion of the ureter frequency of micturition, strangury and penile irritation will be added to the picture. The changes in the urine are those already described in the section on Renal Calculi (p. 779).

The sequence of events in the passage of a ureteric stone depends upon its fate: either it passes through to the bladder at the first attempt in which case the attack of colic terminates abruptly as soon as the stone falls free into the bladder or it is held up temporarily or permanently with intermittent attacks of colic. The intervals vary between hours and many weeks and in the latter patients there is a danger of hydronephrosis.



FIG. 400

An intravenous urography showing on the right side a congenital ureterocele. On the left side a stone may be seen in a similar cystic dilatation of the lower end of the ureter.

*Diagnosis* is made by X rays which will not only demonstrate the stone but will permit of its exact localisation by orientation with the transverse processes of the lumbar vertebrae and the various bony points of the pelvis and sacrum. In this way the progress made after each attack can be verified. Intravenous urography will demonstrate the early signs of hydronephrosis. Cystoscopy will show pointing of the orifice and possibly also bullous oedema when the stone is in the intramural ureter.

The differential diagnosis rests between renal and other forms of colic: *i.e.* biliary and intestinal. The type and distribution of the pain, the urinary symptoms and the X ray pictures will solve any difficulty.

*Treatment*—The patient will assuredly be seen during an attack of colic. This is controlled by a hypodermic injection of morphia ( $\frac{1}{4}$  gr) and atropine ( $\frac{1}{100}$  gr) the patient being put to bed and kept warm with hot-water bottles. If the stone is small and is going to pass in one attack, this treatment will suffice and it will be voided within a few hours.

**Stones not Passing at the First Attempt.**—The general principles are that (1) a stone making definite progress after each attack may be left to pass provided it is not taking too long and (2) every stone making no advance must be removed as soon as possible. A patient with a stone impacted in the ureter is in danger not only of a slow deterioration of kidney function from back pressure but also of a sudden calculous anuria. The management of these patients is clear after the first attack the stone is localised by radiography and after the second attack its progress is noted. If the stone has not appeared after two months an intravenous urograph is taken and if there is the least evidence of early hydronephrosis operation must be considered. Many of the stones however can be induced to pass by an injection of one of the acetylcholine group of drugs *e.g.* trasentan.

*Palliative Treatment*—During the attack the morphia and atropine injection is given and six hours later the following medicine administered by mouth and repeated every four hours until the pain has ceased—

Tinct opii	Mxv
Tinct bellad.	Mviii
Tinct hyosci	3ss
Syrupus aurantii	3ss
Aquam	ad 3i

During the intervals patients should be placed on a carefully regulated medical régime and at least 6 pints of bland fluids must be taken daily.

*Operative Measures*—Cabot reports that of the stones which become impacted 15 per cent do so in the upper part of the ureter and 75 per cent in the pelvic portion. The high ones are removed by the same approach as renal stones while those in the pelvis can be reached through either a midline or a lateral muscle-splitting incision with extraperitoneal dissection by the side of the bladder. Those in the intramural ureter can sometimes be coaxed down by various means.

such as passing two or three catheters up past the stone and injecting sterile paraffin when the stone may become engaged in the catheters and withdrawn with them. Stones firmly impacted in the orifice should be removed by suprapubic cystotomy though the expert cystoscopist may feel justified in dividing the rim of the opening with a diathermy electrode

### CALCULOUS ANURIA

This condition the possibility of which adds a heavy burden of anxiety to those in charge of a patient with a ureteric calculus consists in a sudden failure of secretion of urine. It may be due to the following combination of circumstances —

- 1 Simultaneous blocking of both ureters by stones
- 2 The blocking of one ureter the other kidney being absent either congenitally after operation or having been destroyed by disease
- 3 The blocking of one ureter the other kidney being diseased either grossly or by the early stages of chronic interstitial nephritis

The occurrence of anuria will be more readily understood when it is realised that during an attack of ureteric colic due to stone the function of that kidney is temporarily suppressed. This is proved by intravenous urography during an attack when serial films show that no dye is being secreted on the side of the calculus. The opposite kidney therefore is abruptly subjected to an overload and if diseased may be unable to respond.

*Symptoms* are pain and the cessation of the secretion of urine. There may have been previous attacks of pain or the anuria may be ushered in with pain suggestive of a ureteric stone. But it is often slight and indeed examples are on record when there has been no pain at all. The disease falls into two stages —

(A) *Stage of Tolerance*.—From the start of the anuria there is a period lasting from six to twelve days in which the patient feels perfectly well. No urine or at most 1 or 2 oz. in twenty four hours is passed. The absence of symptoms may mislead both the patient and the doctor neither of whom may appreciate the gravity of the condition.

(B) *Stage of Toxæmia*.—The well being of the stage of tolerance ends abruptly and drowsiness, headache and delirium appear. Nerve reflexes are absent or diminished, movements of the limbs are sluggish, the pulse and respiration are slow and irregular and finally Cheyne-Stokes breathing occurs. Oedema is usually absent but abdominal distension, vomiting, constipation—due to a toxic ileus—and hiccough are common. Death occurs within four days of the onset of this stage.

*Diagnosis*—There should be no doubt as to the diagnosis but the difficulty lies in the localisation of the stone. Certain facts must be appreciated

- 1 No matter how well the patient may appear anuria calls for urgent investigation

2 The period of tolerance gives ample time for investigation if patients present themselves early enough and the number of days of anuria give an idea of the margin of safety left. Under no circumstances whatever should treatment be left until the onset of toxic signs.

3 An X ray will usually but not always define the position of the stone and in skilled hands the wax tipped ureteric bougie will give more sure information.

4 Certain patients will present grave difficulties. The pain may be non-existent or bilateral it may not be possible to localise the stone by any means or the patient may be seen for the first time at the beginning of the stage of toxæmia. The procedure in these cases is fortunately clearly defined.

*Treatment*—The obstruction must be removed without an hour's delay. The stone or stones should be removed from one or both ureters. In those difficult cases where localisation has failed both kidneys must be drained by lumbar nephrostomy. This allows free drainage and the re-establishment of the secretion of urine and after the patient has come safely out of danger further steps can be taken to define and remove the stone.

## OPERATIONS UPON THE KIDNEY

*Exposure of the Kidney* is usually obtained from the side but in the case of very large tumours an anterior transperitoneal approach has certain advantages.

*Oblique Lumbar Method*.—The patient is placed upon his opposite side and the bridge raised so that the loin is opened up as far as possible. The uppermost arm must be supported in a special tray to prevent pressure upon the chest. An oblique incision is made midway between the 12th rib and iliac crest running parallel to the former. It starts at the outer border of erector spinae and proceeds forwards and downwards to the level of the anterior superior spine. When properly placed this incision will be parallel to and half way between the 12th dorsal and 1st lumbar nerves. In those patients who have a very narrow interval between the last rib and iliac crest it is wise to remove the 12th rib thus gives far better exposure. The cut is deepened through the subcutaneous fat and each succeeding layer of muscle is divided, external oblique internal oblique and transversalis in that order. Close to the edge of erector spinae the transversalis fascia will be easily identified, and it is wise to incise it early in the dissection so that a finger may be introduced to sweep away the retroperitoneal fat and the peritoneum itself from contact with the under surface of the transversalis fascia and muscle. A sufficient exposure having thus been obtained, the retroperitoneal fat is displaced forwards and the fascia of Zukerkandl identified in front of the lateral margin of quadratus lumborum. The beginner is apt to forget that this fascia is sufficiently strong and well defined as to need an incision with scissors or scalpel. Until this has been done the perinephric fat cannot be displayed. This fat is now stripped by gauze and finger dissection from every aspect of the kidney. In normal patients this presents no difficulty but perinephritis will lead to adhesions which may offer considerable resistance to easy stripping. The exposure of the kidney is now complete.

*Nephrotomy*—Stones should always be removed from the pelvis and no incision made into the kidney unless absolutely necessary owing to the

size and shape of the calculus. The kidney being exposed, it is gently drawn into the wound and this is usually possible without undue tension. A retractor is inserted to control the posterior margin of the incision and the kidney held forwards thus enabling the surgeon to approach the pelvis from behind. Gauze dissection clears the pelvis of its loosely adherent fat until it is fully visualised. Two stay stitches of No. 0000 catgut are introduced and an incision made from the edge of the renal hilum downwards towards the ureteropelvic junction.

Stones are sought for by external palpation and by stone forceps within the pelvis. They are grasped and extracted. Care must be taken to remove every calculus present the number being checked from an X-ray count and by careful palpation of the pelvis. A ureteric bougie should be passed down the ureter to demonstrate its patency and freedom from stones. The pelvic incision is then sutured with fine interrupted catgut stitches and a flap of perinephric fat brought across the suture line and stitched in position. A drainage tube is inserted into the perinephric space behind the kidney and the wound closed.

**Nephrotomy and Nephrolithotomy**—Should it be essential for any reason to open the pelvis by cutting across the renal parenchyma, an incision is made in the so-called bloodless line of Hyrtl just behind the prominent lateral border and deepened until the pelvis is opened. During this and subsequent manœuvres severe bleeding may be controlled by temporary compression of the renal artery. A staghorn calculus having been removed or other pathology suitably dealt with the incision is closed. This is not so easy as might appear since renal tissue is friable yet we rely upon firm co-adaptation to achieve hæmostasis. Blunt curved needles are used to introduce deep mattress sutures of No. 1 catgut. Finer needles and sutures bring the capsule together. In many cases it will be necessary or at least wise to drain the pelvis by a small soft rubber tube brought out through the incision. The wound of the parietes is closed in the usual manner.

**Nephrectomy**—The kidney having been exposed it is brought up to the surface and its ureter defined and divided as low down as is required. Careful and gentle gauze dissection from both front and back defines the vessels. Care must be taken to ensure that the pedicle is free of contact with the second part of the duodenum or the descending colon on the left before the clamps are applied. Cholecystectomy forceps are useful for this purpose a pair being applied and the vessels divided between them. All vessels are securely ligated and the wound closed with drainage.

**Closure of Wounds**—If the kidney has not been removed, the rent in the fascia of Zuckerkandl should be repaired by three or four catgut stitches. Each layer of muscles is then drawn together by mattress sutures and finally a continuous catgut stitch approximates the well marked fascia which covers the external oblique. In most cases drainage tubes should be removed after forty-eight hours.

**Vertical Lumbar Method**—In an attempt to avoid the serious damage inflicted upon the lateral abdominal muscles by the oblique lumbar route Mayo suggests that the kidney may be approached by an incision along the lateral border of the erector spinae. This just lateral to the former muscle thus affords access to the kidney without dividing muscle fibres. This however is rarely used because the distance between the last rib and iliac crest is so short that a most indifferent exposure is obtained. Interest only.

small fascia is divided to access to the kidney  
however is rarely used  
iliac crest is so short  
reason method

## OPERATIONS UPON THE URETER

**Ureterolithotomy**—From its origin from the renal pelvis to its crossing of the iliac vessels, each ureter is approached from its own side exactly as described above with a probable extension of the incision forwards and downwards. The duct is freed from its fatty and peritoneal attachments and a small incision made in its long axis. The stone having been extracted it is rarely necessary to suture this ureteric incision which closes with little or no leakage of urine. Furthermore sutures might predispose to undue narrowing of the lumen.

The pelvic ureters are best approached by a midline subumbilical incision. The recti muscles being held aside the peritoneum is gently pushed upwards and the dissection carried round the lateral wall of the pelvis. The ureter is identified as it crosses the iliac vessels and traced downwards towards the bladder. An incision is made in its long axis and the stone extracted. No sutures are required and the parietal wound is closed with drainage down to the ureteric incision.

Plastic operations upon the ureteropelvic junction and methods of implanting ureters into bladder or colon will be found in textbooks of operative surgery.

## THE ADRENAL GLANDS

The adrenal glands are situated immediately above the upper pole of each kidney being contained within a separate compartment of the fascia of Zuckerkandl. Each adrenal is a composite gland composed of two sections, medulla and cortex. The former is derived from the ectodermal precursor of the sympathetic nervous system, while the latter develops from the Wolffian ridge from which the gonads also arise.

The medulla remains in close functional relationship with the sympathetic system and secretes adrenalin. It is not essential to life because of the presence of similar chromaffin cells in other glands such as the carotid body and in certain ganglia.

The cortex seems to have many functions and from it certainly many chemical substances have been isolated. These are of a steroid nature related to cholesterol and the sex hormones. According to Vines four functions may be assigned to the adrenal cortex: (1) a controlling action in the electrolytic balance in the blood and body fluids; (2) control of certain aspects of metabolism; (3) a powerful influence upon the normal function and development of the sex organs; and (4) a mechanism for resisting certain toxemias and shock following injury.

## ERRORS IN FUNCTION

**Cortical Insufficiency** may be acute or chronic. Its acute manifestations may be abdominal with acute pain, vomiting and shock; cerebral with coma or convulsions; or asthenic with very rapid and continued wasting. In all the prognosis is extremely grave.

**ADDISON'S DISEASE** is the chronic form of cortical insufficiency. It is most commonly due (in over 80 per cent. of patients) to bilateral destruction of the adrenal glands by tuberculosis. Although the medulla is involved the clinical picture is governed by the damage to the cortex. It is characterised by affecting men rather than women, by its insidious onset, its leading to



weariness wasting and hypotension Pigmentation of the skin is a prominent symptom.

Although modern knowledge of cortical extracts has led to their successful use in many cases of cortical failure this is not so in Addison's disease The tuberculous lesion is persistently advancing and nothing can stop the inevitable fatal result

**Cortical Hyperfunction** is by no means always associated with definite neoplasms in the cortex in which hyperplasia may be found without any localised aggregations comparable with the "adenoma" of the thyroid gland. This hyperplasia may produce grave disturbances of sex development and characteristics.

Briefly these can be grouped under two broad effects: (a) masculinisation of the female and (b) feminisation of the male In the first type which infinitely more common, there may be hermaphroditism, sexual precocity, adolescent virilism and climacteric virilism according to the age at which the hormonal dysfunction appears

In the latter type of which few cases are on record a man will complain of loss of sexual desire and power development of breasts a change in the distribution of the body hair and atrophy of his testes. The condition is closely associated with certain types of pituitary dysfunction e.g. Cushing syndrome

## ADRENAL TUMOURS

Primary tumours may be derived either from the cortex or medulla and are classified as follows —

Cortical	{ Adenoma Carcinoma	Medullary	{ Chromaffinoma Ganglio-neuroma Neuroblastoma
----------	------------------------	-----------	---

### CORTICAL TUMOURS

**Adenoma.**—A true adenoma is exceedingly rare and there is reason to believe that it tends to an early malignant change Pseudo-adenoma or cortical hyperplasia is not uncommon and is likely to be associated with one of the forms of hyperfunction already mentioned.

**Carcinoma** may be either an adenoma-carcinoma or carcinoma simplex They occur in two separate age groups between birth and puberty or from 45 to 60 years They metastasise by venous spread in a manner somewhat similar to hypernephroma of the kidney Some but not all are associated with sexual changes according to the age at which the tumour first appears In the young sexual precocity will be seen in later life there are hetero-sexual changes

### MEDULLARY TUMOURS

**Chromaffinoma**, now known as **Phaeochromocytoma** is very rare occurring late in life and being probably benign Clinically it is the cause of paroxysmal attacks of hypertension, any one of which may prove fatal.

R. M. HANDFIELD-JONES.



that a large number of bladders have some degree of symptomless vesico-urachal sinus either as a minute channel or a wide-mouthed diverticulum. The complete fistula is made obvious either at birth or in infancy by urinary leakage or may be seen in later life in men when prostatic or urethral obstruction forces open the persistent passage and urine appears at the umbilicus the patient not having previously been aware of the defect. The umbilico-urachal sinus varies from a small tumour at the umbilicus to a minute sinus which gets blocked and so gives rise to recurrent attacks of pain tenderness and swelling. The urachal cysts result from closure of the duct above and below with persistence in the middle. They form elongated rounded swellings in the midline between the umbilicus and pubis.

*Treatment* consists in removing any cause of obstruction, e.g. phimosis in infants or enlarged prostate in adults when if the fistula persists the whole urachus should be removed. Urachal remnants at the umbilicus should be removed owing to the possibility of recurrent infections while urachal cysts need removal for fear of malignant change. No operation should be performed in infants until they reach the age of nine months or a year.

**ABSENCE OF THE BLADDER** is a very rare condition and is accompanied by widespread abnormalities of the external genital organs. The ureters open into some unusual structure e.g. vagina bowel or skin.

### ECTOPIA VESICÆ

This is happily also a rare anomaly for it is difficult to picture anything more distressing. It consists in a failure of development of the bladder save for a small basal area which includes the ureteric openings and also in failure of growth of the skin of the anterior abdominal wall in the midline below the umbilicus. There is a small area of posterior bladder wall therefore whose edges are firmly adherent to the margins of the skin defect. The recti muscles are present but widely separated and intra-abdominal pressure forces the bladder forward until it is flush with the surface. The urine trickles away and spouts out on coughing or straining. Associated with the bladder defect is a rudimentary penis in a state of epispadias (p. 830) the urethra being represented by a groove. The testes are retained in the abdomen the pubic bones do not meet in the midline and the pelvis is generally malformed leading to a waddling gait. Although there is no developmental defect in the brain, untreated cases show a poor mentality as they grow up and are backward in every way.

*Treatment*—Attempts to reconstruct the bladder have always failed and the only successful procedure is the transplantation of the ureters into the rectum or pelvic colon. Stiles' operation is done in two stages, the ureters being transplanted at different times six weeks being allowed to elapse between the two operations, at the second of which the small amount of bladder wall is completely removed and the defect in the abdominal wall repaired. In this chemotherapeutic age both ureters may be implanted at the same operation.

### DIVERTICULUM OF THE BLADDER

A diverticulum is a sac lined with vesical mucous membrane protruding from the bladder into the surrounding fat and opening into it by a narrow orifice. It is more frequently recognised since diagnostic methods have improved and is not a rare condition.

*Etiology*—Diverticula may be single or multiple and vary in size from a peanut to a cavity larger than the normal bladder. They are found on the lateral and posterior walls near the ureteric orifices or at the apex. They are very rare in women but in males may be seen either in early childhood or in the later years after middle life when they follow those conditions causing urinary obstruction. The question of their origin remains hotly debated, some writers insisting that all are congenital and others that all are acquired. Similarly the presence or absence of muscle in their walls is disputed. There seems little doubt that they may be either congenital or acquired and many of them have muscle fibres irregularly arranged in their walls.

*Symptoms*—They are symptomless until infection occurs. Stagnation of urine in them makes them prone to this, and stone formation is likely but even so the symptoms are vague and varied. There may be unexplained attacks of frequency or of dysuria. Some patients complain that after a normal emptying of the bladder of clear urine they pass a copious amount of thick cloudy urine a few minutes later. Some can produce the second emptying by pressure from above while others describe a feeling of the tumour moving downwards when the bladder is emptying. It is safe to adopt the attitude in all atypical bladder cases that a diverticulum is a likely explanation.

*Diagnosis*—Cystoscopy and cystography will show the number, size and position of the diverticula, but the photographs must be taken in several planes otherwise some shadows will be masked by that of the bladder itself (Fig. 401).

*Treatment*—Owing to the impossibility of dealing adequately with the infection in a diverticulum and because of the danger of malignant change occurring in it its removal is advisable. Appropriate treatment must be undertaken for the cause of any obstruction which may be present. The diverticulum may be removed either from within the bladder or from without. The ideal method combines the two avenues of approach. The bladder is opened suprapubically and the diverticulum packed with ribbon gauze to make it stand out firmly for subsequent recognition. Extravesical dissection then readily isolates the diverticulum which is removed by division of its neck, the defect in the bladder being closed by sutures in layers. Drainage is maintained by an indwelling catheter for five days.



FIG. 401

Multiple diverticula of bladder revealed by cystography

## ANOMALIES OF FUNCTION

The anomalies of function may be classified thus —

(Modified from Thomson Walker)

- |                                      |   |  |
|--------------------------------------|---|--|
| A Incontinence                       | $\left\{ \begin{array}{l} \text{False} \\ \text{True} \left\{ \begin{array}{l} \text{Passive} \\ \text{Active} \end{array} \right\} \end{array} \right\}$   | $\left\{ \begin{array}{l} \text{Mechanical causes} \\ \text{Nervous disease,} \\ \text{Bladder spasm} \\ \text{Nocturnal enuresis} \end{array} \right\}$ |
| B Acute retention                    | $\left\{ \begin{array}{l} \text{With obstruction} \\ \text{In spinal cord lesions} \\ \text{In acute and chronic intoxications.} \\ \text{From inhibition or spasm} \\ \text{From achalasia of sphincter} \end{array} \right\}$ |  |
| C Chronic retention from obstruction |   |  |

## INCONTINENCE OF URINE

**False Incontinence** or distension with overflow is a condition in which the bladder is distended as a result of mechanical obstruction or of disease of the spinal cord when after the limit of its capacity is reached the urine simply dribbles away.

**True Incontinence** implies an empty bladder. In the *passive* type, the internal sphincter is paralysed and urine flows straight from the ureters to the urethra. In *active* incontinence the sphincter is functioning but so inefficiently that the bladder contractions overcome it and the urine is expelled into the urethra.

**Mechanical Incontinence** is seen in women particularly after child birth and in its mild forms is present only on straining coughing or sneezing. Uterine prolapse with a cystocele is a common cause.

**Nervous Disease** may cause either distension with overflow or true incontinence and symptomless anomalies of bladder function should always lead to an examination of the central nervous system and of the spine to exclude spina bifida occulta.

**Bladder Spasm** may be so severe in acute and chronic cystitis and tuberculous disease that incontinence results.

**Nocturnal Enuresis** of children may be simply a delay in the establishment of voluntary control over the act of micturition which in the first twelve months is automatic and some children learn control later than others. In some cases children between the ages of 4 and 8 years who have had perfect control develop the habit of wetting their beds. Until recently the attitude of all concerned parents, educational authorities and even the medical profession to such nocturnal enuresis was worthy of the Dark Ages the unfortunate children being treated as pariahs. It is now understood that this condition can be cured in early years and no longer should it be necessary to exclude a child from boarding-school because of this complaint.

In the majority of children either a definite urogenital abnormality or an extrinsic lesion (intestinal worms, rectal prolapse, vulvo-vaginitis, phimosis, cystitis or oxaluria) will be found. Any child having reached

the age of five years and not having gained full nocturnal continence must be subjected to complete investigation. All extrinsic causes having been excluded a full urological investigation will be performed including (1) clinical examination of the external genitals of both sexes (2) chemical and bacteriological examination of catheter and twenty four hour specimens of urine (3) intravenous urography and (4) urethroscopy and cystoscopy. Attention must be directed not only to the grosser defects such as phimosis imperfectly descended testis and hydronephrosis but to those rare congenital malformations folds and valvular flaps of mucous membrane in the urethra urethral strictures and narrowing at the bladder neck. Appropriate treatment of any defect that may be found will usually cure the condition.

There will remain a number of children in whom the most searching investigation fails to reveal any abnormality. They will usually be of a highly nervous disposition often an only child spoiled and pampered not infrequently other psychological stigmata may be present *e.g.* stammering. Such children will generally be permanently cured by a full dilatation of the urethra by bougies. Finally in about 0.1 per cent of cases the child will prove resistant to all forms of treatment. Should this be so Millin's corpus spongiosum plication operation should be advised.

### RETENTION OF URINE

#### A Acute.

#### 1 Retention with obstruction is due to lesions in

- A The Penis—phimosis paraphimosis encircling rings or string and growths
- B The Urethra—stricture rupture stone acute urethritis and pressure from without
- C The Prostate—benign enlargement carcinoma and acute prostatitis with or without abscess
- D The Neck of the Bladder—growth or an impacted stone

*Diagnosis*—It is essential to distinguish at once between retention and anuria and then to ascertain the cause of the retention. In anuria the bladder is empty or contains a small quantity of very concentrated urine in retention the tense dull suprapubic swelling is characteristic.

*Treatment*—1 Retention due to Obstruction.—The patient is placed in a hot bath after a suppository of morphia and belladonna has been introduced into the rectum. If this fails a catheter must be passed and a note of warning is necessary. It is dangerous to empty the bladder completely at the first catheterisation, as death from renal hæmorrhage or anuria may occur. Two methods of gradual emptying are in use. In the first a catheter is tied into the bladder and a piece of rubber tubing is attached to it leading to a collecting bottle. An adjustable tap is included in the circuit and the flow of urine so adjusted that the bladder is completely emptied within seventy two hours. A second method entails the passage of a catheter every six hours. On the first occasion it is removed when the bladder can no longer be palpated above the pubis and at the succeeding catheterisations more and more urine is evacuated till the bladder is empty in about

seventy-two hours. Many patients will regain the power of voluntary micturition after one catheterisation.

2 Retention due to Spasm or Inhibition occurs in hysteria and after rectal and vaginal operations and is treated by the application of large hot fomentations over the lower abdomen and the hypodermic injection of Doryl or Carbachol (in 0.001 gram doses). These drugs are so powerful in their action that catheterisation is rarely necessary.

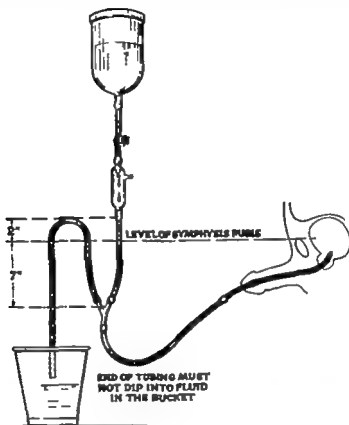

FIG. 402

Tidal drainage apparatus. (*Surgery of Modern Warfare*.)

3 Retention due to Spinal Cord Lesions.—Those diseases and injuries which produce retention of urine raise a grave problem—that of the cord bladder. No matter how carefully catheterisation is performed urinary infection is not only inevitable but usually fulminating. There are two methods of treatment viz. suprapubic cystostomy and tidal drainage. Whichever is chosen it must be adopted at once and not after one or two days' intermittent catheterisation. The former controls infection and prevents many deaths from renal failure; the latter has two great advantages. By rhythmically filling and emptying the bladder its muscles are kept in training for the day when automatic bladder control is taken over by the spinal centres. Further the fluid used for irrigation is a mild antiseptic which assists in controlling infection. The apparatus is shown in Fig. 402.

4 Retention due to Achalasia of the Sphincter.—Retention either complete or with a bladder up to the umbilicus and a regular passage of about 4 oz of urine at frequent intervals is very occasionally due to imbalance of the two sides of the sympathetic system. Although the detrusor muscle is able and willing to empty the bladder the sphincter refuses to give way. Treatment is a pre-sacral neurotomy.

B Chronic retention is a condition in which there is a long standing partial obstruction without actual stoppage. It is seen in all cases of enlarged prostate and urethral stricture. The pathological results are of the utmost importance. In the order of their occurrence they are dilatation of the bladder hypertrophy of its muscle with trabeculation and sacculation, dilatation of the ureters and the renal pelvis producing hydronephrosis. Sooner or later infection supervenes giving rise to cystitis ureteritis pyelitis and pyonephrosis. The lesson to be learned is that benign enlargements of the prostate and urethral strictures are intrinsically of little importance but take on the gravest significance because of their far reaching and destructive effects on renal function.

### INJURIES OF THE BLADDER

**Contusions.**—The mucous membrane may be bruised without an actual tear in the bladder wall. The result depends on the severity of the bleeding and the presence of infection. Slight cases present a transient hæmaturia which clears up rapidly while in others clot retention has been recorded, and in the presence of an infected urine severe sepsis may result.

**Rupture.**—This is more common in men (9/1) and between the ages of 20 and 40 years. It occurs when the bladder is full and often during alcoholic intoxication. The cause is a kick, a blow or some crushing accident and a previously diseased bladder will always be more vulnerable. Spontaneous rupture is seen in carcinoma of the bladder or ulcerative cystitis. Fractures of the pelvis may lead to penetration of the bladder wall by fragments of bone. The tear may be on the postero-superior surface when the peritoneal cavity will be opened, or on the lateral and anterior aspects when the extravasation is extraperitoneal.

**Symptoms.**—Intraperitoneal.—There are two stages in the clinical picture the first or pre-peritonitis stage lasting from twelve to twenty hours and that of peritonitis which becomes gradually established later. Owing to shock and intoxication a reliable account of the accident or of the patient's condition is difficult to obtain.

**First Stage.**—The injury is followed by severe shock and hypogastrio pain with an intense desire to pass urine which results in only a few blood-stained drops. Although no urine has been passed for hours, no bladder dullness can be elicited but shifting dullness in the flank may be present. If a catheter is passed a few drops of blood-stained urine will come away but if by gentle manipulation the catheter passes through the tear into the peritoneal cavity a large quantity of urine



is obtained and this may be increased by having the patient propped up in bed

*Second Stage*—Sterile urine produces an aseptic toxic peritonitis of gradual onset characterized by abdominal pain and tenderness with signs of commencing paralytic ileus viz. distension absence of bowel action and vomiting. If the urine is infected the resulting septic peritonitis is more rapid in onset and more severe in both local and general manifestations

*Extrapertitoneal*.—The introductory story is similar to the above but urine extravasates into the pelvic cellular tissues and slowly a diffuse swelling appears above one or both inguinal ligaments. A grave and widespread pelvic cellulitis results and early drainage is imperative.

*Diagnosis*—The picture may be so typical that the diagnosis is easy but many cases cause anxious doubt. A catheter may be passed once or twice but its use is to be deprecated owing to the grave risk of introducing sepsis. The practice of introducing a known quantity of sterile fluid to see if all or only a portion is returned is permissible only if it is regarded as a preliminary to immediate operation. So disastrous is it to overlook a ruptured bladder that it is wise to adopt the policy of exploring the bladder suprapubically in every case of doubt.

*Treatment* is immediate operation. In the intraperitoneal rupture the peritoneal cavity is opened by a midline subumbilical incision, and a thorough toilet carried out. The rent is then identified and closed by sutures and the bladder drained by an indwelling catheter. If the rent is inaccessible from the peritoneal cavity the bladder is opened the rent sutured from within and both peritoneum and bladder drained.

In extraperitoneal cases a suprapubic cystotomy is performed and the tear sutured. The bladder is drained and tubes inserted wherever urine has extravasated and collected.

Wounds in civilian practice are very rare but comparatively common in war and the latter are frequently complicated by wounds of neighbouring structures. Injury may occur during surgical operations, e.g. on a hernia the vagina or uterus. The treatment consists in suturing the tear in the bladder and drainage.

## CYSTITIS

Inflammation of the bladder as a primary condition is rare, and is usually an expression of or a complication of infection in other parts of the genito-urinary system in both sexes. Indeed, when the relationship of the constituents of the genito-urinary system is considered from the point of view of infection it becomes manifestly misleading to focus the attention too closely upon one component of that group alone. The more rational method is to keep in mind the system as a whole even when discussing infection of the kidney bladder or epididymis in separate detail. The reason for this overall point of view is purely anatomical.

The central point of the male genito-urinary system is a very small

area comprising the bladder trigone and prostatic urethra (Fig 300). Its total length is barely 2½ in. Into this confined space enter both ureters, both ejaculatory ducts, multiple prostatic ducts and the posterior urethra. Concentrated in the submucous plane is a rich

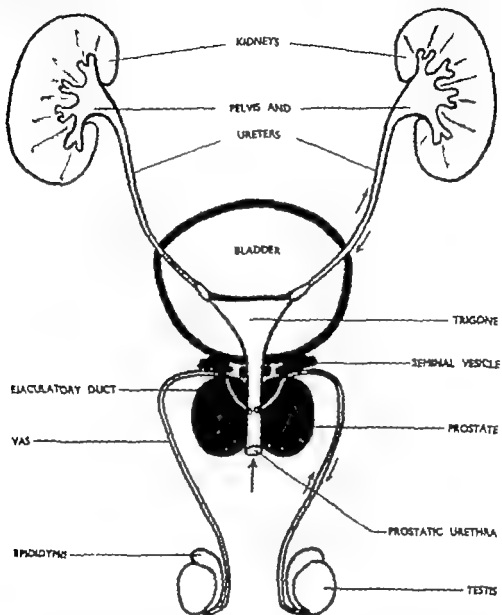

FIG. 403

Diagram illustrating the interrelationship of all component parts of the male genito-urinary system with especial reference to spread of infection (see text).

lymphatic plexus the generous anastomoses of which afford direct shunts from one member of the system to the others.

It will readily be understood that an infection reaching this nodal point is strategically placed to attack with the greatest facility every constituent member of the system.

is obtained and this may be increased by having the patient propped up in bed

*Second Stage*—Sterile urine produces an aseptic toxic peritonitis of gradual onset characterised by abdominal pain and tenderness with signs of commencing paralytic ileus viz distension absence of bowel action and vomiting. If the urine is infected the resulting septic peritonitis is more rapid in onset and more severe in both local and general manifestations

*Extrapertitoneal*—The introductory story is similar to the above but urine extravasates into the pelvic cellular tissues and slowly a diffuse swelling appears above one or both inguinal ligaments. A grave and widespread pelvic cellulitis results and early drainage is imperative.

*Diagnosis*—The picture may be so typical that the diagnosis is easy but many cases cause anxious doubt. A catheter may be passed once or twice but its use is to be deprecated owing to the grave risk of introducing sepsis. The practice of introducing a known quantity of sterile fluid to see if all or only a portion is returned is permissible only if it is regarded as a preliminary to immediate operation. So disastrous is it to overlook a ruptured bladder that it is wise to adopt the policy of exploring the bladder suprapubically in every case of doubt.

*Treatment* is immediate operation. In the intraperitoneal rupture the peritoneal cavity is opened by a midline subumbilical incision, and a thorough toilet carried out. The rent is then identified and closed by sutures and the bladder drained by an indwelling catheter. If the rent is inaccessible from the peritoneal cavity the bladder is opened the rent sutured from within and both peritoneum and bladder drained.

In extraperitoneal cases a suprapubic cystotomy is performed and the tear sutured. The bladder is drained and tubes inserted wherever urine has extravasated and collected.

Wounds in civilian practice are very rare but comparatively common in war and the latter are frequently complicated by wounds of neighbouring structures. Injury may occur during surgical operations e.g. on a hernia the vagina or uterus. The treatment consists in suturing the tear in the bladder and drainage.

## CYSTITIS

Inflammation of the bladder as a primary condition is rare and is usually an expression of or a complication of infection in other parts of the genito-urinary system in both sexes. Indeed when the interrelationship of the constituents of the genito-urinary system is considered from the point of view of infection, it becomes manifestly misleading to focus the attention too closely upon one component of that group alone. The more rational method is to keep in mind the system as a whole even when discussing infection of the kidney bladder or epididymis in separate detail. The reason for this overall point of view is purely anatomical.

The central point of the male genito-urinary system is a very small

area comprising the bladder trigone and prostatic urethra (Fig 300). Its total length is barely  $2\frac{1}{2}$  in. Into this confined space enter both ureters, both ejaculatory ducts, multiple prostatic ducts and the posterior urethra. Concentrated in the submucous plane is a rich

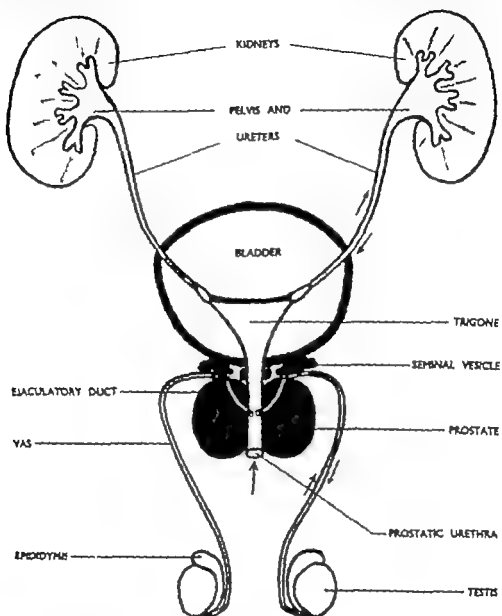

FIG. 403

Diagram illustrating the interrelationship of all component parts of the male genito-urinary system with especial reference to spread of infection (see text).

lymphatic plexus the generous anastomoses of which afford direct shunts from one member of the system to the others.

It will readily be understood that an infection reaching this nodal point is strategically placed to attack with the greatest facility every constituent member of the system.

In the female such interrelationship between urinary and genital systems is not so close. While it is true that the urethra opens into the vulva infections do not flow so readily from one system to the other as in the male. In the female it is often a case of simultaneous involvement of both systems.

Cystitis may be classified as follows —

- |                 |   |             |
|-----------------|---|-------------|
| 1 Non bacterial | { | Mechanical  |
|                 |   | Chemical    |
| 2 Bacterial     |   | Acute       |
|                 |   | Chronic.    |
| 3 Parasitic.    |   | Taberculous |

**NON BACTERIAL CYSTITIS** is recorded as an acute cystitis due to irritation from strong chemicals taken either by the mouth or instilled per urethram and to the mechanical effects of foreign bodies, stones or uterine displacements. The condition is transient and no treatment is needed save the removal of the cause.

**BACTERIAL CYSTITIS**—The bacteria flourishing in an acid urine are *B. coli*, gonococcus and *B. tuberculosis* and those in an alkaline medium are staphylococcus streptococcus *B. proteus* and *B. typhosus* while mixed infections are relatively common. When ammoniacal decomposition occurs as it will in an alkaline urine an additional chemical factor is at work. The normal bladder resists infection even in the presence of a heavily infected urine from the kidneys.

**Predisposing Factors.**—1 Trauma acts by devitalising the mucous membrane. This may result from rough urethral instrumentation fractures of the pelvis complicated obstetric deliveries, and operations for carcinoma of the rectum uterine fibroids or prolapse.

2 Irritation by stones foreign bodies or growths.

3 Chronic retention is the commonest cause as seen in cases of enlarged prostate urethral stricture diverticulum of the bladder retroverted gravid uterus and cystocele.

4 Neuropathic atony and trophic changes. Certain spinal cord lesions cause imperfect emptying combined with a trophic malnutrition of the bladder wall. In such cases no precautions, however exact can save the patient from cystitis if the use of a catheter becomes necessary.

5 Congestion of the bladder by cold excretion of chemical irritants, alcohol sexual excess, and the spread of a neighbouring inflammatory process e.g. diverticulitis of the colon.

**Paths of Infection.**—A Descending from the kidney. This is more important than was previously thought and in stubborn cases ureteric catheter specimens should be examined.

B Ascending from the urethra. Infection may spread from it to the trigone of the bladder either spontaneously or carried by bougies and catheters. In women the short urethra offers no barrier to the passage of infection from the vulva and vagina.

C Contiguity. Infections of neighbouring organs may spread to the bladder e.g. appendix abscess diverticulitis of the colon or salpingitis.

## ACUTE CYSTITIS

The mucous membrane and submucosa alone are affected the changes being either generalised or confined to the trigone. The membrane is red oedematous and plicated. Fibrin may be deposited on the surface and necrosis occur with localised sloughing. Rare cases are reported in which complete casts of the bladder have been shed. The muscle is not infected but may become hypertrophied from over-activity.

*Cystoscopic Appearances*—The essential change is the replacement of the normal delicate branching vascular network by a diffuse bright red capillary congestion. Later oedema causes the mucous membrane to be thrown into ridges on which are small erosions with attached flakes of fibrin. Small greyish ulcers in an angry red background appear and vesicles develop—the so-called bullous oedema.

In encrusted cystitis the slough on an ulcer becomes coated with phosphates and a dead white plaque is seen which can be detached only with difficulty.

*Symptoms*—These are (1) frequency (2) urgency (3) strangury (4) pain (5) abnormal constituents in the urine and (6) rapid disturbance of the general condition.

Frequency is the earliest symptom and is more marked in the daytime. It varies in intensity and may become so severe that micturition occurs every fifteen minutes. The urgency may be such that involuntary micturition occurs unless relief is ready at hand, and in very bad cases the urgent desire to micturate remains unappeased even immediately after the bladder has been emptied, i.e. strangury. Pain varies in degree being exceptionally severe in bad cases. It is constant felt as a burning sensation deep in the pelvis, and referred to the perineum and tip of the penis. It is increased by movement in the upright position and at the end of micturition. These symptoms constitute the Trigonal Syndrome which is due not only to infection but to any cause which irritates the trigone.

*Changes in the Urine* include the presence of pus blood bacteria, fibrin and flakes of necrosed mucous membrane. In alkaline cystitis a very foul-smelling urine may result. In rare cases bleeding may be severe and clot retention has occurred in the author's practice.

The general condition undergoes an alarming deterioration in cases of even moderate severity the key to which is distress and loss of sleep due to pain and frequency. The temperature and toxicity are not unusual, but added to the exhaustion is a mental distress which makes bad cases quite pitiful.

*Diagnosis and Prognosis*—There can be no doubt as to the existence of acute cystitis but it is essential to discover its cause the presence of any predisposing factor and its complications. In the acute stage no cystoscopy is permissible but a complete urinary investigation must be done as soon as the acute symptoms have subsided. Uncomplicated cases will clear up in six weeks those with coexisting disease will not improve till the causative factor is removed, while cystitis in a paralysed bladder is well nigh incurable though susceptible to control.

**Treatment—A Acute Stage.**—Patients must be nursed in bed placed on a milk diet and given very large quantities of bland fluids. Sleep is essential and morphia and atropine will be needed at first. In severe cases where sleep is impossible and the general condition is deteriorating rapidly a suprapubic cystotomy may have to be considered. During the acute stage no attempt at cystoscopy or lavage is justifiable. Many patients will improve rapidly with antibiotics.

**B Post-febrile Stage.**—Investigations are now directed towards the causative or predisposing factor which must receive appropriate treatment. The cystitis and bacilluria should be treated with sulphadiazine which will effect a permanent cure in most cases. Intractable cases will require bladder lavage with silver nitrate (1 in 1000) or mercury oxycyanide (1 in 5000) most usefully given by means of tidal drainage. Patients must remain in bed for ten days after the temperature has become normal.

### CHRONIC CYSTITIS

The changes in chronic cystitis are very varied but essentially the inflammation spreads into the muscle coats with the result that the bladder is no longer capable of normal distension and in advanced cases can hold only 1 or 2 oz. of urine. The mucous membrane shows a variety of appearances. *Granular cystitis* denotes a thickened and plicated mucous membrane. *vegetative cystitis* a more advanced condition and *cystitis cystica* the proliferation of the epithelium into small cyst-like areas. *Pseudomembranous cystitis* is a variety in which sloughs are formed and slowly shed and *gangrenous cystitis* a more advanced stage with widespread necrosis of the bladder wall. In the early stages the muscle is hypertrophied but still capable of re-education to normal extensibility. Later fibrosis occurs making diminished capacity permanent.

**Symptoms** are those of acute cystitis in a mild degree frequency being pronounced and periodic exacerbations common. In the slight cases they may be hardly noticeable. The urine will contain pus or mucopus epithelial debris and organisms.

**Treatment**—Any coexisting disease must be treated, as it is otherwise useless to attempt to cure the cystitis. Bladder washouts are of great service and continuous irrigation through a two-way catheter the most efficient method. The bladder must be gradually distended to normal capacity by daily clamping of the catheter. The urine will become sterile with sulphadiazine. Cystitis due to *B. proteus* will not yield to chemotherapy but responds to silver nitrate irrigations most usefully given by means of tidal drainage.

### TUBERCULOUS CYSTITIS

Tuberculosis of the bladder is invariably secondary to infection in other parts of the genito-urinary system. Primary cases are reported but the evidence is not conclusive. It is more common in men between 20 and 40 years of age.

**Method of Infection**—When secondary to a renal infection the " spreads into the bladder wall from the intramural ureter

and so reaches the bladder just above and external to its orifice. Tuberculosis of the male genital tract reaches the bladder either from the prostatic urethra or from the seminal vesicles.

*Abnormal Anatomy and Cystoscopic Appearance* have been described under renal tuberculosis (p. 775). In protracted cases the bladder wall becomes hypertrophied and contracted and in the presence of a mixed infection undergoes the changes typical of chronic cystitis.

*Symptoms* are those of chronic cystitis viz. frequency and pain, and the urine contains pus, blood and tubercle bacilli.

*Treatment*—If possible the primary cause must be eliminated and it is well recognised that the vesical lesions respond favourably to treatment after nephrectomy and to a lesser extent after orchiectomy. General constitutional treatment in a suitable climate with streptomycin will hasten progress.

Bilharzial cystitis has been described in Chap. IV page 53.

### FISTULA

**Suprapubic Vesical Fistula.**—After a suprapubic drainage of the bladder a fistula may persist usually in the lower part of the wound. Failure of closure may be due to an unrelieved urethral obstruction, severe sepsis, tuberculous or carcinomatous invasion of the track, adherence of the bladder to the wound edge, prolapse of an atonic bladder wall or rarely to trophic changes connected with disease of the central nervous system. The fistula may partially heal and then recur and it may transmit all the urine or only part of it. The treatment is the removal of the cause except in those cases in which a permanent fistula has been made as a method of treatment for inoperable urethral obstruction.

**Vesico-intestinal Fistula.**—This may be traumatic or pathological. The latter is due either to inflammation or new growth of the bladder or neighbouring parts of the intestine. Examples of inflammatory fistula are those due to chronic cystitis with pericystitis, appendicitis with abscess formation, pelvic peritonitis, tuberculous of the cæcum or diverticulitis of the colon, whilst the malignant fistulae are due to growths of the bladder, colon or cæcum.

The symptoms are those of a slowly progressive chronic cystitis which, when the fistula is complete, become more marked bubbles of gas being passed with the urine.

*Treatment*—Some inflammatory fistulae heal spontaneously, but in others a colostomy must be performed to remove as far as possible the source of infection and radical excision of the diseased areas must be considered. (*Vide Diverticulitis of the Colon.*)

**Vesico-vaginal Fistula.**—This type rarely exists except as a result of surgical interference of the injuries of childbirth or as a late result of radium treatment of carcinoma of the cervix. The fistula opens high up on the anterior wall of the vagina. The symptoms are distressing both mentally and from the excoriation of the skin of the vulva and thighs. The fistula must be closed after careful preliminary preparation to clear up the infection of vagina and bladder.



The bladder and vagina are separated by a combined suprapubic and vaginal approach and each is carefully repaired. An indwelling catheter is left *in situ* for ten days. In post-radium cases closure is unlikely to be successful owing to the poor nutrition of the tissues. Transplantation of the ureters must be considered.

### VESICAL CALCULI

**Etiology**—Our present knowledge of the etiology of urinary calculi has already been dealt with (p. 779). It remains to add certain points concerning the bladder. Generally conditions are more favourable to alkaline decomposition so that phosphatic stones are apt to predominate especially during the later years of life in men when obstruction is common. In children vesical calculi are more frequently seen than renal. The number may vary from one to as many as four hundred and when multiple they are faceted. A single stone is spherical unless forming in a diverticulum when it will be dumb-bell in shape. Spontaneous fracture occurs occasionally.

**Symptoms**—*A Silent Stones.*—Stones may form without symptoms, and will always do so if they are prevented from coming into contact with the trigone. Such conditions are present when a stone grows in a diverticulum or in a retroprostatic pouch.

*B Stones Irritating the Trigone.*—There is no characteristic picture produced exclusively by a vesical calculus. Any pathological condition causing irritation of the base of the bladder gives a typical syndrome. The symptoms are—

- (a) Pain is absent in a full bladder with the patient at rest but is felt on movement and particularly on emptying the bladder. At the end of micturition the contracting bladder presses the stone against the trigone and the pain is greatly increased. Referred pain will be felt along the urethra at the tip of the penis rarely in the testes and occasionally in the back foot or heel. Children may be brought for advice as to a prolapsed rectum the result of straining caused by bladder irritability.
- (b) Sudden stoppage of flow during micturition used to be regarded as one of the cardinal symptoms but is not always present, and may be found in other conditions.
- (c) Frequency is usually a symptom.
- (d) Abnormal constituents vary from a few red blood cells with an occasional shed epithelial cell to a foul stinking urine loaded with pus.
- (e) Priapism, more common in the young which may lead to masturbation.

**Diagnosis**—This is certain as stones can so readily be seen through a cystoscope but it is necessary to ensure that no coexisting lesion is overlooked. For this reason though an X-ray photograph will show the stone (Fig. 403) a cystoscopic examination essential before treatment can be planned.

**Treatment**—The solution of a vesical calculus by drugs administered orally remains entirely mythical. Coexisting lesions may require medical treatment but the stone itself must be removed either by *colapaxy* or by *suprapubic lithotomy*.

**Litholapaxy** is the operation of crushing the stone into small fragments by an instrument named a *lithotrite* after which the pieces are removed by a *Bigelow's evacuator*. In this way no incision is made and the patient needs only twenty-four to forty-eight hours to recover from the anæsthetic and can return to full activity at once. There are certain definite contraindications to crushing viz —

- 1 Too small a urethra
- 2 A severe cystitis
- 3 The presence of coexisting conditions the treatment of which demands a suprapubic approach
- 4 Stones in unduly large numbers
- 5 Stones larger than 2 in diameter. No stone is too hard
- 6 Lack of skill in the operator



FIG 404

X-ray photograph of stone in the bladder later successfully treated by litholapaxy

**Lithotomy** is the removal of the stone by opening the bladder. This requires a suprapubic approach, which is easy to perform and certain in result but may mean seven days and often longer in bed with resultant weakening of the patient's general condition.

The contraindications to litholapaxy must be strictly observed but any patient with a stone suitable for crushing should never be submitted to a suprapubic operation. There can be no conceivable justification for a surgeon performing the latter simply because he does not possess the requisite skill to undertake litholapaxy. It is not to be forgotten that the best interests of the patient alone decide the issue.

### FOREIGN BODIES IN THE BLADDER

Foreign bodies may reach the bladder either by introduction along the urethra, gunshot wounds, injuries or operations. The first group is by far the commonest and many curious articles have been introduced into the bladder particularly in the female e.g. hairpins, safety pins, small toys, beads, straw and catheters either whole or in part. In view of an intelligible reluctance it is often some time before such patients seek advice. The symptoms are then those of mild

cytitis with calculus The true nature is revealed by radiography and cystoscopy Many foreign bodies can safely be removed by an operating cystoscope others will require a suprapubic cystotomy

### GROWTHS OF THE BLADDER

These can be classified as follows —

	<i>Epithelial</i>	<i>Connective Tissue</i>
Benign	(Adenoma Papilloma.	{ Fibroma Fibro-angioma Myoma Angioma. Sarcoma.
Malignant	Carcinoma	



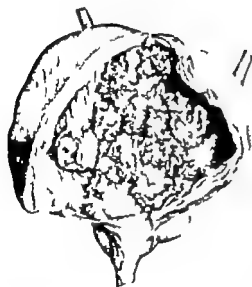

FIG 403

Papilloma of the bladder

The benign growths are all rare except the papilloma an adenoma may be seen at the base of the bladder arising from the glandular elements in the deepest layers of the mucosa. A fibroma occurs as a submucous tumour projecting into the bladder cavity a rhabdomyoma is occasionally seen in children and an angioma may give rise to vesical bleeding

#### PAPILLOMATA

These are the commonest bladder tumours and over 50 per cent are found close to the ureteric orifices. They are more frequent in men (31) and 74 per cent occur between 30 and 60 years they may be either single

or multiple and are known to have a high incidence in aniline dye workers

**Pathology** — Their appearance varies widely and it is impossible to distinguish with certainty the benign from the malignant. Two groups are described. The villous type consists of delicate filaments of varying length with a fine connective tissue core arising from a circumscribed base with a short broad pedicle. The processes can only be appreciated when floating in fluid as on removal they collapse and the tumour appears as a soft spongy mass. They are frequently multiple and are capable of seeding out in the bladder wall and in an operation wound. The second type is coarser with short club like processes and is rarely multiple. The pedicle may vary in length and thickness (Fig 403).

The processes consist of a loose vascular core and a covering of transitional epithelium (Fig 406). They are a precancerous condition

and the microscope alone can reveal their true nature. Invasion of the bladder muscle is not essential to malignancy for in the periphery at the apex of a process cells may be found erupting through the basement membrane.

*Symptoms* — A symptomless spasmodic and often severe hæmaturia is seen. The attacks are transient rarely lasting over five days and the free intervals may be months. The hæmorrhage is profuse in most cases but in others trivial. No satisfactory explanation is forthcoming for this periodicity. There may be



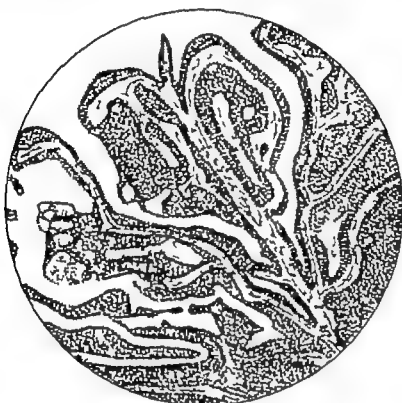

FIG. 406

Microscopic drawing of a papilloma of the bladder

slight pain on micturition, and obstruction to the ureters and urethral orifices producing symptoms of hydronephrosis or difficulty of micturition.

*Diagnosis and Prognosis* — Cystoscopy will reveal the lesion. So difficult is the differentiation between benign and early malignant papillomata that only an expert cystoscopist can hope to attain a high percentage of correct diagnoses. Destruction of a benign papilloma leads to a lasting cure but their multiplicity, ability to seed out and precancerous proclivities make prognosis a difficult matter and a guarded opinion is always wise.

*Treatment* — 1. *Endovesical* — These tumours are easily destroyed by fulguration with the diathermy current applied through a catheterising cystoscope. No anæsthetic is necessary. Every benign

papilloma is suitable for this method size and multiplicity being no contraindication, the tolerance of the patient alone dictating the length of each application.

*B Suprapubic Removal* is sometimes advised for very large or for multiple tumours. If a diathermy instrument is available the endovesical method is to be preferred, unless the patient is unable to tolerate repeated treatments.

## CARCINOMA

This is rare before 40 most frequent between 50 and 70 years of age, and commoner in men. The majority are malignant papillomata.

*Pathology*—1 *Papillary Carcinoma* or malignant papilloma starts as a benign growth, and infiltration of the stroma of the processes pedicle or base occurs. The processes become thickened and tend to fuse an indurated area surrounds the base and the mucous membrane becomes fixed to the underlying muscle. Ulceration phosphatic incrustation and necrosis may occur on the surface.

2 *Scirrhous Carcinoma* is occasionally seen as a hard nodular mass with a broad base. The mucosa may be fissured and ulcerated but this growth spreads in the submucous layer and the mucosa is often little affected.

3 *Malignant Ulcer* is very rare and has the typical appearance of a squamous-celled carcinoma.

4 *Adenocarcinoma* is even rarer occurs at the base and tends to spread outside the bladder often extensively.

The malignant papilloma retains its papillary character while it is still in the processes or pedicle but on infiltrating the bladder wall it assumes a carcinoma simplex form. The scirrhous growth is a carcinoma simplex with a large amount of fibrous tissue. The ulcer is a squamous celled growth and the adenocarcinoma shows gland spaces lined by cubical or columnar cells.

All types of papilloma seed out locally. The malignant tumours are slow to spread outside the bladder wall and to metastasise at a distance. The growth so often obstructs the ureteric orifices that death from renal failure is more common than from general spread.

*Symptoms*—In the malignant papilloma the haematuria becomes less periodic and finally is persistent in varying amounts. Frequently it is so slight that a patient is unaware of any urinary trouble until ulceration occurs as it must inevitably sooner or later. The picture is then that of cystitis with pain frequency and an extremely offensive urine. The scirrhous growth will be symptomless for a time and then there occur pain frequency and bleeding. The ulcerating growth gives pain and symptoms of chronic cystitis. Adenocarcinoma remains silent until bladder ulceration or extravescical spread has occurred.

*Treatment*—A *Radical*.—Small growths may be successfully removed by partial cystectomy one ureter being divided and reimplanted if necessary. Larger tumours—still confined to the bladder—are increasingly being dealt with by total cystectomy preceded by a preliminary course of X rays. As our experience of this operation ————— its results are steadily improving.

**B Palliative.**—Pain hæmaturia and frequency may become very distressing. For a time great improvement will follow intensive deep X ray therapy. Later transplantation of the ureters into the colon is justifiable and at the same time a pro-sacral neurectomy will allay the pain. The use of radio active bromine is still in an experimental stage.

**SARCOMA** is a rare tumour occurring either in the young or in later life. In the young grape-like masses project into the bladder cavity while in the older type the tumour resembles a scirrhus plaque.

### OPERATIONS UPON THE BLADDER

**Suprapubic Puncture.**—A distended bladder consequent upon acute retention can easily be emptied by means of a trocar and cannula. A wheal in the skin 1 in. above the symphysis pubis having been raised with 1 per cent. novocain a small puncture is made with a sharp-pointed tenotome. Through this the trocar and cannula are thrust backwards and downwards on removing the trocar urine will flow freely through the cannula. This procedure is simple and easy but it should be regarded purely as an emergency measure when no other method can be made available at short notice moreover appropriate treatment must be directed to the cause within twenty four hours. It should never be practised in the presence of infection.

**Suprapubic Cystostomy.**—The bladder may be approached either through a midline incision above the symphysis pubis or by a curved cut concave upwards the central point of which is 2 in. above the symphysis. The anterior rectus sheath is opened and the muscles separated and held aside. Subperitoneal fat now comes into view and must be gently swept upwards with the gauze-covered finger. This displays the reflexion of peritoneum from bladder to anterior abdominal wall. Below it will be seen the bladder easily recognisable by its brownish colour coarse muscle bundles and large veins upon its surface. It is important that it should be opened high up just below the peritoneal reflexion. Two stay sutures are introduced  $\frac{1}{2}$  in. apart and the bladder wall incised sufficiently to admit the surgeon's index finger. The condition within is palpated, recognised and suitably dealt with (the last requiring an extension of the incision). Finally the bladder is closed around a rubber catheter of the flanged or self retaining type placed at the upper margin of the incision. Bladder sutures should invariably be of catgut.

Partial and Total Cystectomy and Implantation of Ureters will be found described in textbooks of Operative Surgery.

### THE PROSTATE AND VESICLES

**Anatomy**—The prostate is chestnut-shaped and measures  $1\frac{1}{2}$  in. by  $1\frac{1}{2}$  in. by  $\frac{1}{2}$  in. in its transverse vertical and antero-posterior diameters. The base is concave and surrounds the neck of the bladder being pierced by the urethra and the ejaculatory ducts. The convex anterior surface is separated from the symphysis pubis by a pad of fat and the puboprostatic ligaments. The apex rests on the triangular ligament and the posterior surface is flat and applied to the anterior surface of the rectum. The rounded lateral surfaces are surrounded by the anterior fibres of the levatores ani. It is enclosed in a fibrous capsule and around its lateral and anterior surfaces is a plexus of veins (the prostatic plexus of Santorini) while outside this is a reflection of the rectovesical layer of the pelvic fascia.

The gland is described as having a middle and two lateral lobes, the former lying behind the urethra between the ejaculatory ducts and the base of the bladder. The urethra is crescentic on section the concavity being filled by the verumontanum which projects from the posterior wall of the urethra. On its surface is the opening of the utricle in the midline on either side of which are the orifices of the ejaculatory ducts. The prostatic ducts open into the sinus on either side of the ridge.

The prostate is supplied by branches of the inferior vesical and middle hæmorrhoidal arteries the venous plexus drains into the vesical veins and so into the internal iliac veins. The lymphatics pass to the iliac and sacral glands.

*Anatomy of the Seminal Vesicles*—The vesicles are a pair of glandular reservoirs lying behind the bladder between it and the rectum and above the prostate. On surface view they have a corrugated appearance similar to a bunch of varicose veins. They converge towards the middle line where their ducts join the vasa deferentia to form the ejaculatory ducts. The lumen is a convoluted channel with many small diverticula. The blood supply is from the middle hæmorrhoidal and inferior vesical arteries, and the lymphatics drain into the iliac glands.

*Method of Examination*—*A* Rectal. With the patient in the knee-elbow position the posterior surface can be explored by a finger in the rectum. The lateral lobes are separated by a shallow vertical groove and on either side the finger may be pushed forward to examine the lateral surfaces. Above the prostate a transverse groove separates it from the seminal vesicles. The finger can define the extent of any enlargement the persistence or obliteration of the vertical and transverse grooves, and alterations in consistency and sensation. Changes in the vesicles can be recognised as they are just within reach.

*B* Cystoscopy will reveal any intravesical enlargement and the presence of other pathological conditions in the bladder. It will assist in the differentiation of benign and malignant enlargements.

*Prostatitis*.—Acute prostatitis occurs chiefly in connection with gonorrhoea. It is also a well recognised manifestation of staphylococcal

septicaemia. It is rarely found in other conditions. The symptoms and treatment are described elsewhere (p. 59).

Chronic prostatitis is a very common residual complication of gonorrhoea and is described under that heading.

Tuberculous prostatitis is dealt with under genital tuberculous (p. 848).

*Prostatic Calculi*.—Prostatic calculi are by no means uncommon. They are said to arise by deposition of oxalate and carbonate of lime in the corpora amyloacea and are always small



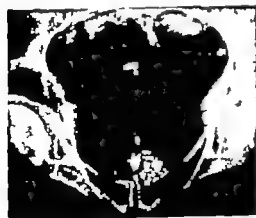

FIG. 407

Prostatic calculi.

and multiple. Many give no symptoms others give perineal pain and disturbances of micturition while a few ulcerate into the urethra and

thereby produce agonising pain especially upon micturition. Diagnosis can often be made by rectal palpation and confirmed by radiography (Fig 407). They are best removed by a perineal exposure without opening the urethra.

### SENILE ENLARGEMENT OF THE PROSTATE

Prostatic enlargement occurs after the age of 55 years, and is one of the most common surgical diseases of men in later life. There are some grounds to believe that an endocrine imbalance is responsible for it.



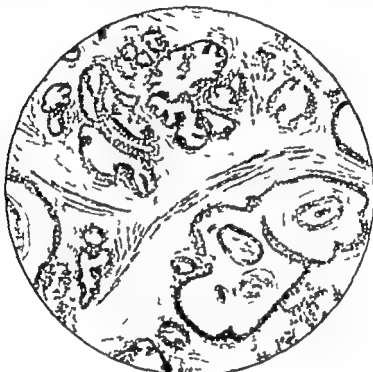

FIG. 408

The microscopic appearance of senile hypertrophy of the prostate

*Pathology*—The enlargement may affect the lateral lobes and remain entirely below the bladder; it may affect the middle lobe and produce an endovesical tumour; or more commonly both types of enlargement coexist. The change may be localised to one lateral lobe, but the anterior part of the gland in front of the urethra rarely suffers to any extent.

The enlargement of the middle lobe follows the path of least resistance viz. upwards beneath the base of the bladder. The part affected is the small area behind the urethra and between the ejaculatory ducts. The growth pushes upwards beneath the vesical mucous membrane, displaces the internal sphincter outwards and projects into the bladder. An endovesical tumour is then formed in the trigone, covered with mucous membrane and behind it lies the postprostatic pouch in the floor of which the ureters open. The bladder shows hypertrophy, trabeculation and possibly sacculation.



The microscopic appearances are those of irregularly shaped alveoli lined by columnar or cubical epithellum, standing on a deeper single layer of flattened cells with well marked nuclei. The acini may contain typical corpora amylacea (Fig 408). Although single small encapsuled adenomata occur the great majority of these senile enlargements are in the nature of a diffuse hypertrophy in which all the elements of the prostate gland take part.

*Its Effects on the Genito-urinary System.*—(1) The urethra is increased in length particularly along its posterior wall, and its crescentic shape on cross-section is converted into an antero-posterior



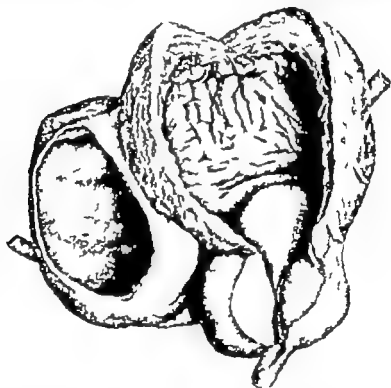

FIG 400

A bladder opened from the front to show the effects of obstruction by an enlarged prostate. The hypertrophy and trabeculation of the bladder wall are well shown. An unusually large diverticulum is present.

slit. This increase in length has an important clinical bearing in that an ordinary rubber catheter may fail to enter the bladder although encountering no difficulty. A coude gum-elastic catheter will therefore be used. (2) The bladder shows an endovesical growth—a postprostatic pouch and all the signs of obstruction. (3) The ureters are dilated and the kidneys are in a condition of hydronephrosis. (4) Pressure on the ejaculatory ducts may obstruct them completely or partially. (5) Compression of the venous plexus leads to engorgement of the veins in the bladder and in some cases a condition of varicosity appears in the middle lobe and may be a source of severe bleeding. (6) Infection may be long delayed but eventually cystitis, ureteritis, pyelitis and pyelonephritis occur with a falling renal function (Fig 400).

*Symptoms*—An enlarged prostate is of no intrinsic importance its great significance being based on the severe damage it may do to renal efficiency. The early symptoms are frequency and difficulty of micturition.

1 *Frequency* is first noticed at night. The early hours of deep sleep are undisturbed but afterwards the patient is awakened two or three times before rising. As time progresses the nocturnal frequency becomes more severe and the day is also affected. It is not due to cystitis as was previously taught for many patients have an enlarged prostate for years without infection, whereas frequency is always the first symptom. It is due to a disturbance of the neuromuscular control brought about by changes at the bladder base.

2 *Difficulty* is in every stage of the act. A minute or more may elapse before the stream starts and straining makes it more difficult. When started, the stream has fair volume but little power and there is a little dribbling at the finish.

Other symptoms may be hæmaturia, acute retention and sexual excitation.

3 *Hæmaturia* may be present and is not necessarily an indication of malignancy. In rare cases severe hæmorrhage occurs in the bladder which fills with clot leading to retention. The source of the bleeding is a ruptured vein on the middle lobe.

4 *Acute Retention* must be the fate of almost all untreated cases and is the symptom which brings many patients to seek advice. Sudden retention is brought about by acute congestion of the mucous membrane at the bladder neck and is precipitated by excesses of food, alcohol, sexual excitement or severe chills.

5 *Sexual Excitation*.—There are grounds to believe that prostatic enlargements may lead to increased sexual excitation and account for some cases of sexual perversions. The condition may thus assume medico-legal importance.

*Diagnosis*—Every man over 55 years of age complaining of frequency and difficulty of micturition will be suspected of having an enlarged prostate. A rectal examination reveals the enlarged lateral lobes, the cystoscope shows a middle lobe in the bladder and establishes the presence or absence of any other condition. The amount of residual urine will be tested. This is the amount withdrawn by catheter from the bladder immediately after voluntary micturition.

*Prognosis*—As far as the prognosis is affected by the urinary tract condition, this can be adequately estimated by renal efficiency tests. Other coexisting lesions will need to be appraised at their own value. Generally speaking the prognosis is good in the absence of renal impairment.

*Treatment*—A *Expectant*. Patients who have (1) an early and a slight enlargement (2) a residual urine of less than 4 oz (3) a sterile urine (4) a normal renal efficiency and (5) a frequency not sufficiently severe to impair their general condition by lack of sleep can safely be watched. They must be warned against chills and intemperance of all kinds and be re-examined every three months to check their residual urine, renal efficiency and general condition.

**B Operative** Patients who have (1) a residual urine exceeding 4 oz (2) infected urine (3) had acute retention and (4) damaged renal efficiency with failing general health should be advised operation.

It must be clearly understood that no removal of the prostate should be attempted until the urea clearance tests have shown a satisfactory renal function. The blood urea must not be above 70 mg per 100 c.c. of blood. If these tests are not satisfactory a single-stage prostatectomy is out of the question and two courses are open to the surgeon. In moderate degrees of renal insufficiency and in the presence of slight infection the bladder may be drained by an indwelling catheter and a course of sulphadiazine begun. After ten days further renal efficiency tests are performed. If these are satisfactory one-stage prostatectomy can be carried out in safety; if unsatisfactory suprapubic drainage should immediately be established.

In more advanced cases of renal damage or in the presence of marked infection no time should be wasted before a suprapubic cystostomy is performed.

No matter how satisfactory renal efficiency tests may be prostatectomy should never be carried out in the presence of pyrexia, and five consecutive days of normal temperature should be allowed to elapse before operation is considered.

This routine is considered too cautious by some surgeons. Hay of Manchester advises immediate prostatectomy regardless of a poor renal function. Infection remains a serious bar to a one-stage operation.

Harris's operation, Milin's retropubic operation and transurethral resection (p. 826) have obviated the use of suprapubic drainage and thereby reduced the complications of prostatectomy. There is no doubt that the prognosis has been greatly improved by these methods. The selection of operation will depend upon the age of the patient, his general condition, the presence of sepsis and the size of the prostate. Under favourable conditions it would be better to remove the whole prostate and resection therefore is to be preferred in those men who are not really suitable for the major procedure.

**PROSTATIC OBSTRUCTION WITHOUT ENLARGEMENT**—There are two conditions which simulate an enlarged prostate. Young's *Median Prostatic Bar* consists in a submucous fibrosis in the base of the bladder just at the entrance of the urethra. It arises in connection with the middle lobe or the subtrigonal glands and is not associated with previous prostatitis. Fibrosis of the prostate due to chronic prostatitis may also deform the urethral opening. These two conditions cause symptoms similar to those of senile enlargement but they can be readily diagnosed with the cystoscope. They are treated by transurethral resection.

### CARCINOMA OF THE PROSTATE

This occurs during the latter part of life from the age of 45 years onwards, being of somewhat earlier incidence than the senile enlargement.

*Pathology*—The tumour is of the hard scirrhus type and only very rarely is a soft growth seen. It spreads by extension to the bladder rectum and pelvic cellular tissues by lymphatics to the iliac glands and by metastases to the liver lungs and especially the bones. Microscopically it is usually spheroidal-celled with much fibrosis but occasionally rapidly growing columnar-celled tumours occur.

*Symptoms* are pain frequency and difficulty of micturition hæmaturia and rectal ulceration. Pain is felt in the perineum, hypogastrium and down the back of the thighs. It is persistent and is not relieved by micturition. Frequency is not so pronounced as in the senile hypertrophy, difficulty may be a prominent feature and will lead eventually to retention. hæmaturia is not a frequent symptom but may become persistent. rectal involvement will cause pain and tenesmus with the passage of blood and mucus in the stools and later if the sphincter is invaded a colostomy may become necessary to relieve intestinal obstruction. These growths have a curious tendency to spread either forwards to involve the urethra and bladder base or backwards into the rectum. The symptoms which predominate therefore will be either urinary or rectal and not until the later stages will both bowel and bladder be involved. Bone metastases may be the first sign and these may take place in the bones of the pelvis by direct spread or in any bone at a distance by vascular embolism. They are characterised by being osteosclerotic in type so that their prostatic origin may be predicted frequently from their X ray appearance. Further these lesions are accompanied by a rise in the serum acid phosphatase.

Rectal examination reveals a very hard nodular and irregular enlargement of one lateral lobe of the prostate which is fixed. The rectal mucosa does not move over it and an extension may be felt spreading upwards and outwards to the lateral pelvic wall. An important sign is the obliteration of the median groove.

*Prognosis*—Many of these growths progress very slowly and patients may live for many months or years. Any expression of opinion should be most guarded.

*Treatment*—Stilbæstrol has been claimed widely to be an infallible remedy even in the presence of multiple bone secondaries. It is given in doses varying between 1 and 8 mg three times a day over a long period and many wonderful results have followed. Its action is somewhat capricious however and a warning is needed against a too optimistic assessment of its value. Whereas many men appear to be permanently cured others are not. Patients should be warned in advance of the breast development which invariably occurs during the first few weeks of treatment.

Obstruction to the prostatic urethra if unrelieved by stilbæstrol should be dealt with by endoscopic resection. Deep X ray therapy has also given many wonderful results in the past and should be combined with other methods.

*Sarcoma of the Prostate* is a very rare condition seen occasionally in children and proves rapidly fatal.

*The Vesiculæ Seminales*.—Infection of the vesicles is either

gonococcal or tuberculous, and these are dealt with in the chapters on venereal infection (p 60) and genital tuberculosis (p 59)

### OPERATIONS ON THE PROSTATE

**Prostatectomy**—Removal of the prostate is performed usually by the suprapubic and only rarely by the perineal route. Certain different methods are available

1 **Enucleation with suprapubic drainage (Freyer's operation)** The bladder being opened by a suprapubic incision the right index finger is inserted into the gaping mouth of the prostatic urethra on the apex of the middle lobe while the left is passed into the rectum, where it steadies the gland against the intravesical manipulation. The right index tears a hole in the mucous membrane over the projecting prostatic lobe and enters the submucous layer. It can now be swept easily around the prostate first the middle lobe and then passing deeper the lateral lobe. Finally the whole gland is free but for the urethra. The enucleation is completed by tearing across the urethra below the gland which can then be brought out through the incision. A large drainage tube is placed in the bladder and the wound sewn up around it. The disadvantages of this procedure are the absence of control of hæmorrhage and the persistence of a suprapubic urinary fistula for periods varying from fourteen to twenty-eight days or even longer. Nevertheless in patients whose renal damage demands a two-stage procedure it will remain with minor modifications the method of removal at the second stage.

2 **Enucleation with bladder closure (Harris's operation)** The prostate having been shelled out as described above its bed is exposed by the use of illuminated retractors and all bleeding points are ligated. A fute-tipped rubber catheter is then introduced via the urethra and made to enter the bladder. The prostatic bed is now obliterated by a number of sutures which pass in front of the catheter. In this way the floor of the bladder is reconstituted and the cavity from which the prostate has been enucleated, closed to a certain extent. The bladder is most meticulously sutured without drainage. The layers of the abdominal wall are brought together and a small rubber tissue drain is placed in the cave of Retzius. Drainage of urine by indwelling catheter is maintained for seven to ten days, by which time the wound has healed and normal micturition is re-established soon after the catheter is removed.

3 **Harris's operation with temporary suprapubic drainage** In the original operation clot retention proved so troublesome to many surgeons that they modify the operation by placing a small flanged catheter in the suprapubic wound of the bladder the walls of which are stitched tightly around it. It is my practice to fix up a continuous saline drip through the suprapubic and out of the urethral catheter. The suprapubic drain is removed after seventy-two hours, the wound remains dry and heals by first intention with the result that ultimate healing is as expeditiously achieved as in the original technique without its attendant anxieties.

4 **Perineal prostatectomy** is rarely practised in this country to-day but the prostate can be approached by this route when required, as for example in the removal of calculi from a fibrous gland. A curved incision is made in the perineum with its concavity towards the anal margin. The dissection is carried down through the central point of the perineum then onwards between the bulb and the rectum, until finally the latter is separated from the posterior aspect of the prostate. Incisions on either side of the middle line enter the lateral lobes.

5 Transurethral Resection MacCarthy's resectoscope comprises an illuminated optical system giving direct vision into the bladder and a platinum loop activated by a current of high oscillation the whole being enclosed in a bakelite sheath. The intravesical projection and that part of each lateral lobe proximal to the ejaculatory ducts are removed piecemeal by a series of cuts with the loop the object being to remove sufficient tissue to restore the calibre of the normal urethra. An indwelling catheter remains *in situ* for seven days, after which normal micturition will be re-established. Some urologists prefer to use a cold cutting blade instead of the electrified loop.

6 Millin's Extravesical Operation. Recently Millin has advocated that the bladder need not be opened but exposed retropubically and mobilised sufficiently for it to be retracted backwards. Dissection is carried along the sides to the base and the prostatic plexus of veins identified. These are doubly ligated and the capsule incised between the ligatures. Each lateral lobe can be enucleated in this way. If it were possible to perform this operation without in any way damaging the mucous membrane of the bladder or urethra it would mark a considerable advance in prostatic surgery. As it is, clot retention seems to follow in a somewhat high percentage of cases and it is doubtful if this procedure has any real advantage over a modified Harris operation.

R. M. HANDFIELD-JONES



transitional respectively. The roof and sides and to a lesser extent the floor are studded with the openings of the glands of Littre. The ducts of Cowper's glands open on the floor of the bulb  $\frac{1}{2}$  in. in front of the triangular ligament. The membranous urethra opens into the roof of the bulb and the cul-de-sac of the bulb extends back  $\frac{1}{2}$  in beyond the opening thus presenting a dangerous area for false passages. This part of the bulb is the most low lying of the whole tract, and it is in this position that pus collects in urethritis. The penis is supplied with blood by the deep internal pudic artery and by the superficial external pudic artery. The lymphatics go to the inguinal and deep femoral glands and to those on the external iliac vessels.

**Clinical Divisions of the Urethra.**—A more useful clinical description is to use the compressor urethrae muscle as the dividing line between an anterior and a posterior urethra. The differences between them can be thus summarised (Barringer) —

#### *Anterior Urethra.*

Surrounded by erectile tissue (corpus spongiosum) for entire length, excepting for  $\frac{1}{2}$  in. in the roof of the bulb.

Many glands of Littre in roof and sides.

Ducts of Cowper's glands enter bulb.

External urinary tract in free communication with the surface of the body and harbours all the micro-organisms that may be thereon.

Fixed at one end only (triangular ligament) therefore can assume any curve (e.g. on passing a sound) without causing pain to the patient.

Fluid may be introduced into anterior urethra and held there by compressing urethral meatus.

The introduction of a foreign body (e.g., fluid or catheter) into the anterior urethra causes only pain or burning.

Inflammation causes simply pain.

There are no voluntary muscles surrounding the anterior urethra which can resist the introduction of a fluid or an instrument.

#### *Posterior Urethra.*

No erectile tissue covering.

Very few glands of Littre.

Ducts of prostatic glands enter prostatic urethra. Verumontanum with ducts of seminal glands in prostatic urethra.

The lowest section of the aseptic internal urinary tract—entirely free from bacteria, harboured by anterior urethra.

Fixed at one end by the triangular ligament and at the other by the prostate so having a fixed U curve which when straightened (for example on introduction of a cystoscope) causes pain to the patient.

Fluid cannot be retained in posterior urethra. The compression of the surrounding muscles drives it either back into the bladder or forward into the anterior urethra.

The introduction of a foreign body (fluid or catheter) into the posterior urethra causes pain plus a desire to micturate.

Inflammation causes pain plus frequency of micturition.

By means of the perineal muscles the introduction of an instrument or fluids can be voluntarily resisted therefore as the sound or catheter approaches the posterior urethra, manipulations must be very gentle.

**Clinical Examination.**—The penis is available for digital examination in its whole length as is the urethra, the prostatic and membranous portions being approached by a finger in the rectum. (For ease and accuracy the presence of a bougie *in situ* is of great assistance.) Bougies of metal or gum elastic of the acorn tipped type demonstrate





difficulties during erection and coitus render treatment necessary. The complications are —

- (a) Difficulty of and pain on micturition due either to a small preputial opening or to this and the meatus being out of alignment
- (b) Retention of urine either in the bladder leading to back pressure and bilateral hydronephrosis or in the preputial sac leading to balanoposthitis and preputial calculi.
- (c) Hernia or prolapse of the anal canal due to excessive straining
- (d) Paraphimosis
- (e) Difficult and painful coitus sexual neurasthenia
- (f) Carcinoma of prepuce or glans

**Acquired Phimosis.**—This may be temporary when inflammatory lesions *e.g.* gonorrhoea, chancre or other sores narrow the opening and retraction is impossible or permanent as a result of scar formation produced by the healing of the foregoing lesions. It is this type which predisposes to carcinoma.

**Treatment.**—In an attack of balanoposthitis treatment is limited to an incision along the dorsum of the prepuce until the infection subsides. Circumcision must be performed as a primary measure in all other cases.

### PARAPHIMOSIS

This is a condition in which the prepuce has been retracted slips into the coronal sulcus and cannot be returned. Interference with the blood supply by the tight ring sets up a vicious circle. The glans becomes oedematous and discoloured and the ring becomes tighter until necrosis may occur and spontaneous relief be obtained.

The constricting ring is always hidden by a swollen cuff of the inner skin layer of the prepuce which overlaps it from in front. Gangrene of the glans is rare.

**Treatment.**—In early cases the prepuce can be reduced by pressure on the glans with the thumb and traction on the skin with the fingers. If this fails an incision into the constricting ring relieves the condition. As soon as any accompanying infection has subsided circumcision should be performed.

**PREPUTIAL CALCULI** are rare and only occur in cases of phimosis with a voluminous prepuce. They may be formed *in situ* from retained urine or from calcification in smegma, or passed into the preputial sac per urethram. Their presence leads to inflammation and they must be removed and the patient circumcised.

### INJURIES

**Ruptured Frenum.**—The frenum may be so short that curvature of the penis occurs during erection making coitus painful or impossible and leading to tearing of the frenum with profuse bleeding from the artery. Simple ligature of the vessel and division of the frenum are required.

**Injuries of the Penis.**—Subcutaneous bruising occurs during erection and usually in connection with coitus. It varies from a slight contusion of the skin to a rupture of the sheath of a corpus cavernosum the so-called fracture of the penis. In the more extensive lesions there is swelling and pain and damage to or pressure on the urethra causes retention of urine.

**Treatment.**—The patient is put to bed and the penis wrapped in dressings of lead and opium lotion. Morphine may be needed for the pain. Usually the blood is absorbed rapidly. In grave cases operation must be considered and becomes imperative if the urethra is torn. Tears in the corpora cavernosa will heal more rapidly if sutured, and will be less likely to cause angulation or defects in erection afterwards.

**Dislocation of the Penis.**—In rare instances the skin of the prepuce is torn away from its junction with the glans and the penis is displaced from its skin covering and comes to lie in the groin or scrotum or in front of the symphysis pubis. The skin hangs down empty in its normal position and blood drips from it or collects in clots inside. Extravasation of urine or retention will follow. In treatment the penis is replaced in its skin covering and sutured and injuries to the urethra sought for and repaired.

**Strangulation by Foreign Bodies.**—Strands of hair thread string and metal rings are used either as a means of sexual excitation to prevent onureals or as a form of perverted humour. The penis swells up distal to the constriction and it is impossible to remove the band except by dividing it which in the case of metallic rings may be difficult.

### INFECTIONS OF THE PENIS

**Balanoposthitis.**—Acute inflammation of the glans penis (balanitis) and of the prepuce (posthitis) can hardly occur separately and the condition should always be described by the combined name.

The essential factor is a lack of personal cleanliness and additionally there may be venereal infection retained smegma diabetes or a chemical irritant as in misguided efforts to prevent infection after illicit intercourse.

**Symptoms.**—Burning and itching usher in a swelling of the prepuce which leads to an acquired phimosis. Pus drips from the opening and inflamed lymphatics may be palpated running up the penis. Later surface ulceration of the glans and prepuce may occur.

**Treatment.**—Adequate drainage and access must be ensured by slitting up the prepuce if necessary. The irritating cause must be identified and dealt with and absolute cleanliness insisted upon. Bathing with potassium permanganate (1/8000) is useful. Circumcision is performed after the infection has subsided.

**Cavernositis.**—Acute cavernositis will be described under Perithymphal Abscess. Diffuse cavernositis is rare is due to pyæmic metastasis or thrombosis and is usually fatal.

Chronic cavernositis may be due to gonorrhœa syphilis gout or tuberculosis. Thickened nodules or plaques appear in one or both

corpora cavernosa and cause great distress as they result in curvature of the penis when erect rendering coitus painful or impossible. They are most common after gonorrhoea. In treatment any residual focus of infection in the prostate or vesicles must be searched for and treated. Injections of penicillin may possibly prevent any extension of the plaque or soften the existing fibrosis. Surgical treatment is valueless.

### NEW GROWTHS OF THE PENIS

There are only two growths worthy of record benign papilloma and malignant carcinoma.

**Papilloma.**—The true papilloma differs in no way from a squamous celled papilloma of the skin elsewhere. It should be regarded at or after middle age as precancerous and removed for microscopy.

An inflammatory wart is seen as a complication of venereal infection and is described under the complications of gonorrhoea (p. 60).

**Carcinoma** is rare before 40 and most common between 55 and 70 years of age. Papillomata and leucoplakia (similar to the lingual) are precancerous conditions. Acquired phimosis with a rigid preputial opening rendering the skin liable to chronic irritation is favourable to malignant change.

**Pathology**—Most penile carcinomata start as malignant papillomata on or behind the glans (Fig. 410) either on the inner surface of the prepuce or at its opening. Infiltration at the base causes a spreading warty growth which does not ulcerate early.

The thick sheaths of the corpora prevent their involvement until late. An ulcer when it occurs has all the characteristics of a squamous celled carcinoma. The growth may erode the prepuce and appear on its outer surface or may open up the urethra with the formation of one or more urinary fistulae.

The vast majority are squamous-celled but a few are adenocarcinomata with cubical or columnar epithelium.

The inguinal glands on both sides are involved and direct spread to neighbouring structures occurs later. As soon as the growth erupts into the corpora cavernosa spread along the erectile tissue is rapid.

**Symptoms**—Irritation and discharge are first seen then painful erections swelling ulceration and fistulae occur. In elderly men irritation and discharge with an area of induration to be felt in a penis of normal appearance call for urgent investigation and circumcision should be urged as a diagnostic measure.

FIG. 410  
Squamous-celled carcinoma  
of penis.

*Treatment*—Two operations are practised partial and radical amputation.

In early cases with growths limited clinically to the glans and with a long penis a partial amputation just in front of the scrotum is performed and the glands cleared from each inguinal region. In more advanced cases the whole penis back to the triangular ligament is removed and some surgeons advise the ablation of the scrotum and testes. The urethra must be slit up before implantation into the skin to prevent a stricture forming at the line of suture.

*Prognosis* is fair as these growths tend to be slow-growing.

## OPERATIONS UPON THE PENIS

*Circumcision*.—In a young child the under surface of the prepuce is adherent to the glans penis by soft areolar tissue and under no circumstances should an incision be made into the foreskin until these soft adhesions have been broken down.

Two mosquito forceps are placed upon the dorsal margin of the preputial opening on either side of the middle line about  $\frac{1}{2}$  in apart. These are gently pulled forwards and outwards thereby steadying and making tense the prepuce. A probe or blunt dissector is introduced within the prepuce and made to pass along the dorsal aspect of the glans until it reaches the coronal sulcus. The probe is then gently swept round one side until it reaches the frenum when it is made to retrace its steps and the other side is cleared in the same way.

An incision is now made with scissors along the mid-dorsal line of the prepuce but it should not be carried farther back than mid way between the preputial opening and coronal sulcus. The scissors are turned through 90 degrees and the incision carried round to the frenum, thus removing this side of the prepuce. Bleeding points are secured and two or three catgut sutures unite skin and mucous membrane. The opposite half of the prepuce is similarly treated. A small dressing soaked in either lotio plumbi cum opio or tulle gras is applied to the suture line. Healing should be complete within a week.

There is a regrettable tendency to remove too much prepuce so that often not only is the glans completely uncovered but there is tension upon the mucocutaneous suture line. It may be contended that this matters little whereas in fact it has a serious heritage of sexual troubles later being one of the causes of premature ejaculation. Surgical circumcision as apart from the religious rite aims at giving a preputial opening which will permit easy retraction of the foreskin during erection. A perfect result should leave the proximal half of the glans penis still covered with a preputial cuff.

Another common and equally regrettable teaching is that circumcision may be performed by gently drawing the prepuce forward and snipping it off in front of the glans. This results too often in a slice of the tip of the glans being removed as well with the result that a pin hole stricture of the external meatus follows.

## THE URETHRA

### URETHRITIS

The vast majority of cases of urethritis both acute and chronic, are gonococcal in origin and are described under that subject. Others

are due to the usual pyogenic cocci and *H. coli*. In the face of denial of the possibility of venereal infection, it is wise to remember that there are other infections of the urethra besides the Neisserian.

The treatment is identical with that of gonorrhoea (see p. 55).

## INJURIES

**Direct Injuries** may occur during the passage of instruments, the extraction or passage of stones or other foreign bodies and as the result of penetrating wounds. The bulbo-penile urethra is most frequently affected, hæmorrhage and occasionally extravasation of urine following. Punctures and linear tears need no treatment but if the urethra is extensively torn or divided and if extravasation threatens the wound must be explored and the edges sutured.

**Indirect Injuries** or ruptures of the urethra vary in extent and position. The mucous membrane only may be contused or split or the tear may spread through the outer sheath and into the corpus spongiosum. The whole or part of the circumference of the canal may be affected. The penile urethra is rarely injured, and then only in erection. Lesions of the bulb occur during falls on the perineum astride a bar or from kicks in this region. The membranous part is lacerated by such injuries as produce fractures and dislocations of the bones of the pelvis. This is one of the gravest injuries a man can suffer.

**Symptoms** vary with the situation. Penile ruptures produce severe hæmorrhage, some pain on micturition but no retention. Bulbous lesions give less bleeding but a swelling appears in the perineum and there is retention. In the membranous urethra the grave general condition of the patient so overshadows the urethral lesion that it may pass unrecognised until retention or extravasation make its presence obvious. Extravasation will not occur until an attempt to micturate is made. Later extensive bruising in the perineum appears.

**Diagnosis**—In the majority of cases the type of injury, perineal swelling and hæmorrhage make the condition obvious but in those complicating fractures of the pelvis the diagnosis may give rise to grave anxiety. So serious is it to leave a ruptured urethra unrecognised that every patient with a fractured pelvis or other similar injury should be suspected of a urethral lesion and immediate steps taken to exclude or treat it. The patient is instructed not to pass his water and an attempt is made with even more than usual gentleness to pass a catheter. If this passes smoothly and painlessly and urine free from blood is obtained, and if no bleeding follows its withdrawal, a ruptured urethra is improbable.

**Prognosis**—If recognised early there is no danger to life but if extravasation has occurred the mortality is 40 per cent. In every case a traumatic stricture will follow unless prevented by treatment.

**Treatment**—Open operation is imperative as the future behaviour of the resulting stricture depends directly on the perfection of apposition of the edges. Access is gained to the bulbous urethra by a median perineal incision and to the membranous by a curved transverse one with the concavity forward. A rubber catheter passed down to the

tear, will define the distal end. All clot is washed away and the proximal end identified. The catheter is then passed into the bladder and the urethra sown over it the perineum being closed with drainage. The catheter remains *in situ* for a week. In complete ruptures the retraction of the proximal end may make its recognition difficult but it must be found even if this needs a suprapubic cystotomy with retrograde catheterisation. If a length of urethra is missing as in gunshot wounds a catheter is passed as before across the gap and the wound lightly packed and drained. In all cases persistent and prolonged instrumentation is needed to prevent the scar contracting down.

### STRICTURE

This may be congenital traumatic spasmodic or inflammatory.

**Congenital Strictures** occur at the external meatus at the junction of the fossa navicularis with the penile urethra and in the membranous and prostatic portions. The narrow external meatus is the most common and may lead to difficulty in micturition in infancy and to imperfect seminal emissions later. The operation of external meotomy consists in an incision in the floor towards the frenum the mucous membrane being stitched to the skin of the glans.

**Traumatic Strictures** follow injuries (see above). Fibrosis occurs between the torn ends and unless coaptation be accurate the scar will be widespread and dense.

**Spasmodic Strictures** follow the so called Saturday night excesses. In every case a moderate degree of organic stricture is present to which is added a congestion of the mucous membrane leading to acute retention.

**Inflammatory Strictures** occur between the ages of 20 and 55 years, and 98 per cent follow gonorrhoea. Tuberculous diabetes and methral chancre account for the remainder.

**Pathology**—In an attack of urethritis the infection spreading to the glands in the urethral wall may be imperfectly drained. As a result the inflammatory process spreads to the submucous coat and finally into the corpus spongiosum. On the subsidence of the resulting periurethritis a scar forms the contraction of which leads to a narrowing of the canal. The majority of strictures occur in the bulbous urethra within an inch of the opening from the membranous. This is the most dependent part of the fixed urethra where drainage is least efficient. Strictures never occur primarily in the prostatic urethra but the fibrotic process may spread backwards from the bulb. Although, clinically strictures may appear multiple the several constrictions are integral parts of a single pathological process.

**Types of Stricture.**—*Annular* affects the whole circumference. *Bridle* affects part of the wall only and stretches across the lumen. *Cartilaginous* *Alasive* and *Palpable* refer to size and consistence. *Resilient* denotes those which contract down again quickly after easy dilatation. *Permeable* when urine can be passed. *Passable* and *Impassable* refer to the passage of catheters. The lumen may be central or eccentric straight or tortuous.

**Pathological Results**—These have been dealt with under Retention

of Urine (p 807) They are hypertrophy trabeculation and sacculation of the bladder with bilateral hydronephrosis and later infection of the kidneys with failing renal function. The urethra proximal to the stricture is dilated and thickened and false passages periurethral abscess and fistula may be seen

*Symptoms* are a history of gonorrhoea probably a slight chronic discharge difficulty in micturition some frequency aggravated by sexual and alcoholic excess and later acute retention Straining is necessary to start the act and the stream is of small volume and slow The act does not end abruptly and cleanly but the last ounce dribbles away often after apparent cessation Alteration in the shape of the stream is of no diagnostic importance

*Complications* are acute retention sepsis throughout the genito-urinary tract extravasation of urine fistula, stone and carcinoma of the urethra

*Diagnosis*—A stricture is identified by passing bougies and by the urethroscope

*Treatment* rests between dilatation and operation—*A Dilatation.*—Most strictures can and should be dealt with by dilatation of which there are three methods viz intermittent continuous and rapid. Intermittent dilatation—the method of choice—consists in a well regulated technique lasting over a period of years At the start of treatment the largest bougie which will comfortably traverse the stricture without undue resistance is passed. Every third day bougies of gradually increasing size are used until 25 to 30 F is reached After this the full-size bougie is passed once a fortnight for three months once a month for the next six months then every third month for a year The patient should then be seen twice yearly Continuous dilatation is used in cases of acute retention complicating a tight stricture A filiform bougie is passed and left *in situ* for twelve hours the urine trickling slowly alongside it The stricture will now admit a larger bougie and this also is left in for twelve hours at the end of which time the stricture is suitable for the commencement of intermittent dilatation Rapid dilatation is performed by a special expanding metal instrument—the Kohlmann dilator Its use should be reserved for selected cases in expert hands as much harm can be done by ill judged rapidity

*B Operative Treatment* should be employed only in cases unsuitable for dilatation Thomson Walker classified these as follows —

- 1 Dilatation has been tried and failed.
  - (a) Cartilaginous resilient or irritable strictures
  - (b) Haemorrhage after dilatation.
  - (c) Recurrent epididymitis or retention after passage of bougies
- 2 Dilatation unsuitable
  - (a) Impassable stricture
  - (b) Urethral complications such as stone, periurethral abscesses extravasation or fistula
  - (c) Other complications demanding treatment e.g enlarged prostate vesical stones infections or growths.



The following operations are practised —

1 **INTERNAL URETHROTOMY** consists in division of the stricture by a specially designed knife working within the urethra. The stricture must be passable as all types of urethrotome depend upon the passage of the leading part of the instrument through it. In the Otis urethrotome the knife is concealed among the blades of a dilator in the Teoran and Maisonneuve instruments a whalebone or gum-elastic guide serves to direct the knife to the stricture. The incision is made in the roof of the urethra because here a too deep cut will merely enter the septum between the two corpora cavernosa and not open up the corpus spongiosum which would lead to abscess formation. Intermittent dilatation follows the operation. In spite of many superficial attractions this operation should be restricted to passable resilient strictures in the penile portion only in which the degree of sepsis is slight of low virulence and confined to the urethra.

2 **EXTERNAL URETHROTOMY WITH A GUIDE** (Syme's operation) This operation also requires that the stricture be passable so that the narrower extremity of the Syme's shouldered staff can be passed through it. The urethra is opened through the perineum just distal to the stricture which is divided by running the knife along the groove in the staff. A No 16 rubber catheter is passed down the urethra guided through the stricture area and on into the bladder and left *in situ* for seven days while the wound granulates around it. The after treatment consists in full intermittent dilatation. This operation is reserved for passable strictures in the bulbous urethra, which have failed to yield to instrumentation.

3 **EXTERNAL URETHROTOMY WITHOUT A GUIDE** (Wheelhouse's operation) is the operation of choice for all impassable strictures. The Wheelhouse grooved staff is passed to the face of the stricture and the urethra opened on the groove. The cut edges are widely retracted and the lumen of the stricture sought for. A filiform bougie is passed through it the fibrous area divided along the bougie and a silver perineal tube introduced into the bladder. The usual after treatment by intermittent dilatation follows the healing of the wound. In some cases the most careful search fails to reveal the proximal opening and retrograde catheterisation through a suprapubic opening is needed to identify the urethra above the stricture.

4 **RESECTION OF THE STRICTURE** is admirable in theory but disappointing in practice and can only be done in very short strictures. Cabot's plastic operation divides the stricture longitudinally and sews it up transversely.

5 **EMERGENCY METHODS** to relieve acute retention. In impassable strictures with retention when circumstances render operation difficult to arrange for some hours the distension of the bladder may be sufficiently great to demand relief. Suprapubic puncture above the pubes with a trocar and cannula is suitable for cases with no urinary infection and can therefore only be used in early cases without cystitis. In all others a suprapubic cystostomy gives adequate drainage prevents the possibility of abscess formation in the abdominal wall, and further permits retrograde catheterisation in difficult cases. Cook's perineal puncture to-day is of historical interest only.

## PERIURETHRAL ABSCESS

The infection is urethral in origin the organisms being the gonococcus staphylococcus streptococcus or bacillus coli and is in many cases mixed. It may occur during an acute attack of gonorrhoea follow infection behind a stricture or a foreign body or be associated with false passages from faulty instrumentation an indwelling catheter or carcinoma of the urethra. It may affect either the penile or bulbous portion.

*Symptoms*—A small hard nodule appears in the floor of the urethra and enlarges towards the surface. The skin becomes red, tender boggy and finally fluctuant. If untreated it may rupture either on to the surface into the urethra or both ways in which last case a urinary fistula is formed. The signs of general toxæmia vary some cases being ill with rigors and a high temperature while in others the onset is more insidious. Complete or partial retention is common.

*Treatment*—The abscess should be opened as soon as diagnosed. A median incision in the line of the urethra will permit of access to break down all pockets and secure adequate drainage thus preventing the danger of urinary fistula formation. The coexisting stricture or urethritis must also be dealt with.

## EXTRAVASATION OF URINE

This is due to rupture of the bladder or urethra. The former has been described (p 807). Rupture of the urethra may be traumatic but in many cases extravasation occurs behind a stricture. Only rarely does it follow a periurethral abscess. The attachments of Colles's fascia to the triangular ligament and of Scarpa's fascia to the deep fascia in the thigh determine the direction of spread of urine; thus, it will track along the perineum into the scrotum along the spermatic cords to the thigh and anterior abdominal wall and between Scarpa's fascia and the muscle sheaths. It may follow the cord along the inguinal canal and enter the subperitoneal planes. Fortunately the incidence of this serious condition has greatly decreased in the last twenty five years and it is now rarely seen.

*Symptoms*—The determining factor is evident in the history. The onset is abrupt being ushered in by a rigor and perineal pain. The temperature rises to 102° F or more and all the signs of toxæmia are early apparent. Urine is passed in small quantities and with difficulty and there may be some urethral bleeding. A swelling appears in the perineum and spreads rapidly to the penis scrotum abdominal wall and thighs. In the early stages it is dull red brawny and indurated while in neglected cases gangrene and sloughing of the skin occur and urine trickles slowly away. A fatal ending is common.

*Treatment* consists in immediate multiple incisions throughout the indurated area. These must be carried through the fasciæ of Scarpa and Colles and adequate drainage obtained. If possible a catheter is passed per urethram into the bladder and if this fails, the urine must be side-tracked by a suprapubic cystotomy.

### URETHRAL FISTULA

This may be congenital traumatic inflammatory or neoplastic. The congenital are associated with hypospadias and epispadias, or combined with other malformations such as an imperforate anus. The traumatic and neoplastic types are very few. The majority are the result of an imperfectly drained periurethral abscess but other inflammatory causes are prostatic and perianal abscesses and gummatous ulceration in the perineum.

The urine is voided only during the act of micturition and as the openings are frequently multiple the discomfort of a spray-like effect can be well imagined. Treatment is difficult and often unsatisfactory. Any co-existing condition must be treated, and after excision of the fibrosed area an attempt is made to close the defect by plastic flaps.

### URETHRAL CALCULI

These may be formed in the urethra or arrested there during transit. Provided the urethra is normal their passage should be certain though painful. If impaction occurs the stone should be pushed back into the bladder and removed with a Bigelow's evacuator. If a stricture is present an external urethrotomy will be necessary.

### FOREIGN BODIES

An oddly assorted collection of foreign bodies may be passed into the urethra. Pain, burning and hæmorrhage are present and aggravated by erection. Later a purulent urethritis probably follows. If allowed to remain phosphatic incrustation and periurethritis occur. They may be removed through a urethroscope or pushed on into the bladder and removed thence.

### URETHRAL GROWTHS

All growths are rare but a benign papilloma and hæmangioma are described. Carcinoma apart from the penile type occurs between 45 and 70 years of age and may be squamous or columnar-celled. It is first noticed by urethral bleeding and some difficulty in micturition. A hard mass can be felt and later invasion of the corpus spongiosum and of the skin leads to urinary fistula. A radical amputation of the penis is required.

R. M. HANDFIELD-JONES.

## CHAPTER XXXVIII

### THE TESTIS AND SPERMATIC CORD

**S**URGICAL ANATOMY.—The testes are a pair of oval glands each measuring  $1\frac{1}{2}$ ,  $1\frac{1}{2}$  and  $\frac{1}{2}$  in in length breadth and thickness hanging each in its own compartment of the scrotum with its long axis directed upward and slightly forward and outward. The left hangs lower than the right and both are loosely attached to the bottom of the scrotum by the fibrous remains of the gubernaculum.

The Epididymis, composed of the convolutions of the excretory duct lies along the posterior border of the testis. Its upper expanded end, which caps the upper pole is named the globus major. The lower smaller end reaches the lower pole and is called the globus minor while the intervening part is the body. The globus major and minor are firmly attached to the testis by fibrous tissue and the former is continuous with the testicular tubules through the efferent ducts. The vas deferens emerges from the globus minor to turn upwards and enter the spermatic cord. On the anterior aspect of the globus major or of the superior pole of the testis are two small bodies, the stalked and the sessile hydatids of Morgagni representing remains of the Müllerian duct. Embedded in the cord just above the testis is a collection of rudimentary tubules, viz. the organ of Giraldus, a remnant of the Wolffian body.

The blood supply is from the spermatic artery and the artery to the vas. The veins enter the cord to form the pampiniform plexus which becomes the spermatic vein at the internal abdominal ring. The spermatic arteries arise from the aorta near the renal arteries. The left spermatic vein enters the left renal vein and the right the inferior vena cava. The lymphatics drain chiefly to the glands on and between the aorta and vena cava. The nerves are derived from the aortic and renal sympathetic plexuses which precedes the descent of the glands on and between the aorta and vena cava. The tunica vaginalis is a closed sac which embraces the greater part of the testis and epididymis. It is derived from the peritoneal diverticulum which precedes the descent of the testis from the abdomen—the processus vaginalis. It is composed of two layers visceral and parietal enclosing a potential cavity. The visceral layer clothes the testis and epididymis and is reflected from them at the posterior border to form the parietal layer which lines the scrotal sac. Between the body of the epididymis and the testis it forms a recess—the digital fossa—and it is prolonged upwards for 1 in. along the cord.

The spermatic cord extends from the internal abdominal ring to the testis, traversing the inguinal canal for the first 2 in. It then passes through the external ring and enters the scrotum. It consists of the vas deferens, the artery to it the spermatic and cremasteric arteries the pampiniform plexus of veins, the testicular lymphatics the spermatic plexus of nerves and the genital branch of the genito-crural nerve. These structures are held together by loose areolar tissue and the whole is contained within the following coverings, from within outwards—

- 1 The subperitoneal fatty layer
- 2 The internal spermatic fascia from the fascia transversalis,
- 3 The cremasteric fascia from the internal oblique muscle
- 4 The external spermatic fascia from the external oblique
- 5 The dartos tissue
- 6 The integument

The testis normally lies behind below and internal to the tunica vaginalis but sometimes the relations are reversed and it lies above in front and external

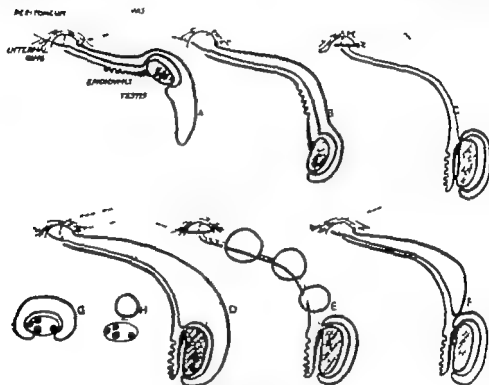

FIG 411

The relation of the peritoneum to the descent of the testis. The potential sites of hernia and hydrocele formation.

A, the preceding peritoneum during testicular descent. B, patent processus vaginalis. C, complete or normal closure with the epididymis applied to the testis. D, potential sites of hernial sac formation. E, potential sites of hydrocele formation. F, common type of infantile hernia. G, a cross-section of the cord in a congenital sac. Note the sac nearly surrounds the cord. In the female the round ligament constantly shows this relationship. H, the relation of the acquired sac to the cord.

**The Descent of the Testis**—The testes develop in the abdominal cavity behind the peritoneum at the level of the 1st lumbar vertebra. During foetal life a slow migration occurs till at birth the testes should be in the scrotum. No convincing explanation of the mechanism which produces this migration has been forthcoming. A brief description of the facts must be given, as without them imperfect descent and certain anomalies leading to congenital hydroceles and hernia cannot be understood. Attached to the lower pole of the testis is a fibromuscular cord named the gubernaculum, which ends on the posterior surface of the anterior abdominal wall at the site of the future internal abdominal ring. At about the sixth month the testis has reached this point. The inguinal canal is then formed by the

gubernaculum which penetrates the muscles taking with it a funnel-shaped diverticulum of peritoneum—the processus vaginalis this lying anteriorly. The trail for the testicular descent is thus blazed by the gubernaculum and processus. The former now gains attachment to the bottom of the scrotum the external ring and the pubic crest. The descent through the canal occurs during the seventh and eighth months and by birth the testis should be in the scrotum. As it penetrates the abdominal wall it takes with it a covering derived from each layer. Later the processus vaginalis is shut off from the peritoneum by closure at the internal ring and finally atrophies and disappears except around the testis and epididymis where it forms the tunica vaginalis. Anomalies of this closure constitute the varieties of inguinal hernia and hydrocele (Fig. 411).

### ERRORS IN DEVELOPMENT

*Polyorchidism* implies the presence of more than two testes. The number of proved cases is less than ten. *Anorchidism* partial or complete is also a very rare condition. *Synorchidism* or fusion between two testes has been recorded on two occasions.

### THE IMPERFECTLY DESCENDED TESTIS

The testis may be arrested at any point in its descent or having passed the external abdominal ring it may come to rest elsewhere than in the scrotum. This latter condition is more correctly designated *ectopia testis*. During the first six months of life incomplete descent can hardly be termed pathological, especially when it is remembered that the cremaster muscle is then so active that the testis can be withdrawn into the inguinal canal. No importance need be attached to this condition during the first year. In definite cases the incidence is 1/1000 each side being equally affected.

The positions occupied by the testis in imperfect descent (1-2 and 3) and in *ectopia* (4-8) are —

- 1 Abdominal or retained testis : i.e. somewhere on the posterior abdominal wall
- 2 Inguinal, lying at any point in the canal
- 3 Just outside the external ring (the commonest of all)
- 4 Interstitial, i.e. related to the abdominal wall either between the peritoneum and the muscles or between or in front of the muscles
- 5 Pubic on the symphysis pubis
- 6 Femoral, in Scarpa's triangle
- 7 Perineal
- 8 Transverse : i.e. both testes in the same canal.

### EFFECT ON THE TESTIS

A On its Function.—Spermatogenesis is usually but not invariably absent but the interstitial cells are said to be present. The author has observed many cases in which a delayed puberty has accompanied imperfect descent.

B On its Vulnerability.—Imperfectly descended testes are more

liable to injury and torsion. There is little real evidence that they are more susceptible to infection and new growth. A retained testis is a source of danger in that it is less accessible to diagnosis and hence liable to unrecognised complications.

A congenital inguinal hernia invariably accompanies varieties (2) and (3) above and often coexists with types (4) to (7).

*Treatment*—Some diversity of opinion exists as to the most suitable age for operation. Should a testis be immediately outside the external abdominal ring its vulnerability in boys at preparatory school playing football and cricket is probably sufficient justification for operation in this age period. Apart from this there appears to be little reason for surgical treatment until the age of puberty for up to this time some prospect of the testes descending normally into the scrotum remains and the chances of this are to some extent increased



FIG 412

Author's method of fixation after operation for imperfectly descended testis.

by the use of Progynon, Pregnyl or some other similar endocrine extract. It must be understood however that these drugs should not be used until puberty is at hand. Their earlier exhibition has led to unfortunate examples of premature development of secondary sexual characteristics at an embarrassingly early age. When the boy has reached the age of 15 years and has not improved after endocrine therapy operation must be advised.

Three operations are possible: orchidopexy, orchidectomy and abdominal replacement. The last should never be practised and removal of the testis is rarely necessary. Orchidopexy which consists in fixation of the testis to the scrotum should be attempted. The shortness of the cord is the one factor leading to difficulty. It is therefore dissected up to the internal ring and each layer of its coverings divided. Traction on the testis will usually suffice to bring it well down into the scrotum. There are many methods of fixing it in its new position, but it is the author's practice to sew the testis to the floor of the scrotum and to leave the sutures sufficiently long to reach the level of the knee. A small metal plate carrying a brass hook is incorporated in a plaster-of-Paris bandage around the thigh immediately above the knee and to this hook the ends of the suture are tied (Fig 412). In this way the testis is prevented from retracting up into the inguinal canal for ten days after which time it will remain in place without difficulty. In those rare cases in

which the testis cannot be brought into the scrotum without undue tension then orchidectomy is preferable to abdominal replacement. In ectopia testis it will be easily realised that there is no shortening of the cord and therefore replacement in the scrotum presents no difficulties.

### TORSION OF THE TESTIS

Torsion may occur at any age but is most frequent in adolescence. Two distinct varieties occur.

**Torsion of the Cord** occurs in association with an imperfect descent of the testis which lies just outside the external abdominal ring. Owing to the shortening of the cord the testis is held somewhat firmly against the pillars of the external ring. Should the testis twist this tension is further increased and as a result the normal testicular mobility is lost and untwisting cannot occur. Some minor strain or injury may precipitate the attack but cases have occurred during sleep.

The cord below the twist is congested and the vessels thrombosed. The testis is intensely congested, develops interstitial hemorrhages and resembles blood clot in appearance. Gangrene and infection are likely to follow in untreated cases (Fig 413).



FIG 413

A specimen illustrating the effects of strangulation of the testis due to torsion of the cord.

#### *Symptoms and Diagnosis*—

There is a sudden onset of severe pain in the testis which becomes swollen and tender. An attack of vomiting is common. When torsion occurs in a testis lying at the external ring the condition is likely to be mistaken for a strangulated inguinal hernia.

**Intravaginal Torsion** of the testis is less common and occurs in association with a normally placed organ in which polar rotation has not taken place. This type of lesion usually occurs during the third decade of life and many patients give a history of strain due to lifting heavy weights and there is never direct trauma to the testis. Its condition is similar to that described above but the cord and tunica vaginalis are unaffected.

*Symptoms and Diagnosis*—Pain is of slow and gradual onset usually awakening the patient during the night following the strain. Within forty-eight hours pain, swelling and tenderness are well marked but the picture is not so severe as in torsion of the cord and as a result acute epididymo-orchitis is likely to be diagnosed.

*Treatment* of both varieties is immediate operation at which the



twist is undone and the testis replaced if viable or removed if too severely damaged to recover

### INJURIES TO THE TESTIS

The testes are by their position peculiarly vulnerable yet their extensive mobility usually protects them from serious damage. Subcutaneous trauma is usually seen as the result of games injuries, or rarely falls from astride beams etc. Two distinct lesions result traumatic orchitis and hæmatocoele (p. 858). The one symptom is severe pain the patient having a distressing feeling that he may faint at any moment. The testis swells up rapidly and the tunica vaginalis fills with blood. Treatment for the hæmatocoele is discussed later but the orchitis needs rest evaporating lotions suspensory bandaging and morphia in the early stages. The most scrupulous attention to cleanliness of the parts must be observed to prevent infection penetrating the skin.

### INFECTIONS OF THE TESTIS

These may be classified as follows —

- |           |  |
|-----------|--|
|           | 1 Pyogenic from direct implantation                  |
|           | 2 Pyogenic from urethra or prostate                  |
| A Acute   | 3 Pyæmic   |
|           | 4 Metastatic in certain specific infectious fevers,  |
|           | 5 Gonococcal   |
|           | 6 Due to <i>Bacillus coli</i>                        |
|           | 1 Following acute cases : i.e. imperfect resolution, |
| B Chronic | 2 Primary chronic pyogenic                           |
|           | 3 Tuberculous,                                       |
|           | 4 Non-specific                                       |
|           | 5 Syphilitic.  |

*Method of Infection* — This question is one of great controversy. Firstly there is the localisation of certain infections to the epididymis and of others to the body of the testis. This is an example of that selective propensity of bacteria which is seen in other parts of the body and for which there is no satisfactory explanation. Secondly there is the problem of the route taken by the infecting organisms—either the blood stream lymphatics or vas deferens.

1 *Hæmatogenous*. Certain infections provide indisputable evidence that blood-stream infection does occur e.g. the orchitis of mumps and of syphilis.

3 *Genito-urinary lymphatic invasion*. The interrelationship between the genital and urinary systems in the male is very intimate. The prostatic urethra is the common meeting ground of all the ducts of both systems. Into it enter the urethra the ejaculatory ducts the multiple prostatic ducts and the base of the bladder with the ureters. In that small area a limited infective process is strategically placed to attack any or all of these ducts and similarly if an infection should reach this area down one duct the remainder are in peril of invasion. The prostate seminal vesicles and both testes are particularly liable to infect each other and these infective lesions assume an importance

out of all proportion to their local significance because of the grave possibility of the process spreading to the bladder base and so reaching both kidneys. If the surgery of genito-urinary infections is to be properly appreciated, this interrelationship must be continuously borne in mind. In this type of spread the transmission is not up the lumen of the vas but along its lymphatics. The infection is carried by the vaginal and perivascular lymphatics from the prostate or vesicles to the testis. Spread along the lumen of the vas by retrograde peristalsis is not possible (p. 800).

#### ACUTE ORCHITIS

This may be seen as the result of penetrating wounds or of injury without breach of scrotal skin. It may occur very rarely in pyæmia from osteomyelitis and other acute infective conditions. It may also complicate gout the attacks corresponding to the exacerbations in the joints.

It is a complication of certain specific fevers, e.g. typhoid, small pox, glanders, scarlet fever, influenza, malaria and most commonly mumps. About the tenth day of the parotitis a swelling of one or both testes occurs with considerable pain. The gland is enlarged, hard and tender and a small flabby hydrocele is present. Suppuration never occurs and the swelling subsides in seven to ten days. Atrophy of the tubules may occur and in bilateral cases sterility is likely to result. The treatment consists in rest in bed, local applications of lead and opium lotion and a suspensory bandage.

#### ACUTE EPIDIDYMO-ORCHITIS

This may be of pyogenic, gonococcal or coliform origin.

*Pathology*—The infection primarily in the urethra or prostate reaches the epididymis by the lymphatic route and settles first in the globus minor from which the whole epididymis is affected, and spread into the testis occurs along the efferent ducts.

*A Pyogenic Cases* follow infection behind a stricture, false passage, penurethral and prostatic abscesses. It is seen also as a complication of prostatectomy. Suppuration usually results and the testis will be destroyed. Early orchidectomy is the correct treatment.

*B Gonococcal Epididymo-orchitis* occurs during the second or third week of an acute attack of gonorrhœa, or more rarely during the chronic stage. The onset is abrupt, slight pain being felt in the globus minor but this rapidly spreads to the entire gland and becomes severe. The swelling attacks first the epididymis then involves the body of the testis and finally the scrotal skin becomes red, glazed and oedematous. A small hydrocele may form. The swelling is exquisitely tender and the patient suffers from fever and malaise. In the early stages examination will reveal no changes in the prostate or vesicles. With the onset of the testicular lesion the urethral discharge ceases and is not re-established until the swelling of the testis has subsided. The diagnosis is rarely in doubt.

*Treatment*—All local treatment to the urethra must cease immediately. The patient is put to bed with local applications of lead and

opium lotion or glycerin and belladonna and the scrotum is supported. Penicillin therapy has superseded all other forms of general treatment. When the swelling subsides a small fibrous nodule is apt to remain in the globus minor. When the urethral discharge reappears its treatment must be resumed. Fibrosis in the epididymis may result and when bilateral sterility may follow.

*C Coliform Infections* are described on p. 830 under the title of Non-Specific Infections.

### TUBERCULOUS EPIDIDYMITIS

This disease occurs at any age, but the third decade is the commonest period. Each side seems equally liable to infection. The method of infection is disputed, some observers declaring that every case is secondary to a focus in the prostate or vesicles, others maintaining that the majority are blood borne. The subacute form is always haematogenous but in chronic cases 60 per cent are lymphatic in origin. The original tuberculous lesion is in the lungs or lymph glands.

Tuberculosis of the epididymis assumes an importance out of all proportion to its local effects owing to the intimate interrelationship between testes, prostate, bladder and kidneys. A lesion in one epididymis may reach both kidneys and effect a fatal result. The pathological changes are —

*A In the Epididymis.*—The histology differs in no way from that of tuberculosis elsewhere. The first nodule starts in the globus major or minor according to the route of infection, and spreads throughout the whole epididymis. This becomes enlarged, thickened and studded with tubercles which eventually coalesce to form large caseous areas.

*B In the Testis.*—The infection later reaches the testis by the efferent ducts. This takes place early and extensively in the subacute type but very late in the chronic type. A small hydrocele may be present.

*C In the Cord.*—The vas becomes thickened, enlarged and hard, the rest of the cord being unaffected.

*D The Seminal Vesicles* become enlarged and nodular and peritonitis obliterates the transverse groove between them and the prostate.

*E The Prostate* becomes slightly enlarged on the affected side irregular, hard and nodular.

In the primary epididymal cases the changes in the vas and prostate follow the testicular lesion whereas in those patients in whom the lesion is secondary to disease in the upper genito-urinary tract, they are present before the epididymis enlarges. In the primary cases it may be possible to feel the uppermost limit of the spread in the vas.

*Clinical Varieties.*—Two distinct varieties occur the subacute and the chronic.

**Subacute Tuberculous Epididymitis** (Fig. 414) is of sudden onset in a man usually known to have pulmonary or other tuberculosis. In a

small percentage of patients there will have been a transient mucopurulent discharge from the urethra at some time during the six weeks preceding the testicular swelling. The pain is moderately severe and the epididymis becomes swollen. The scrotal skin soon becomes adherent and then red and oedematous. Within six weeks an abscess is obvious and may be threatening to break through the skin and this will certainly happen if early treatment is not carried out. The vas may be thickened for a variable distance but no signs of prostatic or vesicular invasion can be felt. On removal the testis is seen to be involved.

**Chronic Tuberculous Epididymitis** (Fig 415) is of such insidious onset that the patient finds it difficult to say when the disease started. Slight aching pain may have been the first symptom or a nodule been felt when bathing. This nodule may be in the globus major or minor and invasion of the whole gland will take months. Fixation to the skin is a late sign. The vas is thickened and nodular but the rest of the cord is normal. Rectal examination reveals the typical signs of prostatic and vesicular invasion.

**Treatment**—In the subacute type orchidectomy must be performed at once because there is a good prospect that the testicular lesion is the only genito-urinary one. Further the abscess will invariably rupture through skin if untreated and a persistent sinus will remain.

In the chronic type the treatment depends on the extent of the spread. There are certain contraindications to operation viz. (a) bilateral epididymitis (b) advanced tuberculosis of the prostate (c) tuberculosis of the urinary tract (d) active and advanced tuberculosis elsewhere. If operation is decided upon there are varied procedures available. Epididymectomy is directed to the removal of the epididymis leaving the body of the testis and its blood supply intact but in practice the blood supply is usually damaged and the testis atrophies while there is no guarantee that a few early tubercles have not already appeared in the testis. Orchidectomy with removal of the cord as far as the internal ring com-

bined with a digital avulsion of the vas as low down in the pelvis as possible is a more satisfactory operation. Some urologists believe that subsequent invasion of the opposite epididymis is so frequent that its vas should be divided between ligatures at the same time. Sterility must necessarily follow and this must be faced as the lesser of two

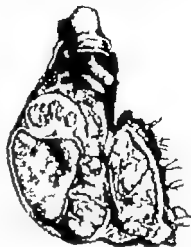

FIG. 414

Subacute tuberculous epididymitis, the caseous abscess having erupted through the lower pole into the dartos fibres beneath the skin. The vas is thickened.



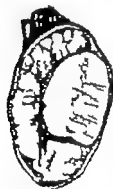

FIG. 415

Chronic tuberculous epididymitis. The epididymis is enlarged throughout and caseous tubercles are seen. The vas is thickened.

evils Early and energetic treatment with streptomycin may bring about a cure without operation in some cases

In operable cases the full rigour of prolonged convalescent treatment must be enforced on the same lines as laid down for operable renal tuberculosis including the use of streptomycin. Even in inoperable cases local measures will be needed in addition to full sanatorium régime if a sinus is established in the scrotum

*Prognosis* in the subacute variety is said to be poor. If the existence of this type were more universally recognised the diagnosis would be made earlier and immediate orchidectomy would produce greatly improved results. In the chronic cases the prognosis depends on the extent of the gonito-urinary spread.

### NON SPECIFIC EPIDIDYMO-ORCHITIS

Prior to 1930 it was recognised that there occurred certain infective processes which bore close resemblance either to acute gonococcal epididymo-orchitis or to a chronic tuberculous epididymitis but the nature and frequency of these lesions were imperfectly understood by the majority of medical men in this and other countries. During the recent war a great number of Service cases were admitted to British hospitals and the pathology of this condition has been placed on a firm basis. To avoid confusion the term non-specific epididymo-orchitis has been applied to this group of cases

*Pathology*—In the majority of patients *B. coli* is the infecting organism which can be isolated from the urine in many cases, although no sign of a urinary infection is present. In others no specific organism can be demonstrated

*Clinical Varieties*—Two distinct types are seen—acute and chronic.

*Acute Non-specific Epididymo-orchitis* simulates the lesion produced by the gonococcus but the inflammation is rather less severe and all previous manifestations are absent

*Chronic Non-specific Epididymitis* mimics a chronic tuberculous lesion so closely that mistakes in diagnosis will continue to be made. As a result orchidectomy will be performed and the error exposed by the pathologist

*Treatment*—Almost all these cases yield rapidly to an intensive course of sulphadiazine or the antibiotics

### SYPHILITIC ORCHITIS

The testis may be affected as follows—

Congenital

Diffuse interstitial orchitis.

Acquired { Secondary stage

Subacute epididymo-orchitis

{ Tertiary stage

{ Localised gumma

{ Diffuse interstitial orchitis

Subacute epididymo-orchitis in the secondary stage is always bilateral and accompanied by hydrocoele. It is usually transient, but may recur if treatment is not adequate

Gumma of the Testis is not very common (Fig. 416). It presents a painless swelling of the body of gradual onset often masked by a

hydrocele The lesion is confined to the testis the epididymus remaining unaffected in most cases. If untreated the gumma will spread to the scrotal skin, which becomes involved with the formation of the typical ulcer and wash leather slough followed by a hernia of the testis. Modern methods of diagnosis should make these latter complications impossible. Gummata are occasionally mistaken for growths but an exact history, careful examination and a Wassermann test should make diagnosis easy.

Diffuse Interstitial Orchitis is more common always bilateral and accompanied by a hydrocele. In the early stages the testes show a rounded firm painless and heavy enlargement in which sensation is abolished. Later fibrosis occurs and they become small hard and heavy out of all proportion to their size.

In all types the treatment is that of the causative syphilis.

#### GROWTHS OF THE TESTIS

These may be classified —

Benign	Adenoma
	Carcinoma
Malignant	Teratoma
	Sarcoma



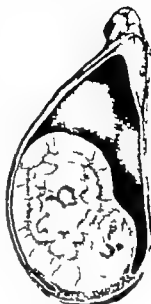

FIG. 416

Two gummata in the body of the testis with a hydrocele of moderate size

Benign growths are practically unknown. Two cases of adenomata have been reported and the many so called benign connective tissue tumours are examples of teratomata in which one tissue predominates.

- skin hair and teeth etc (Fig 417) The number of cases on record is very small
- B The polycystic type or fibrocystic disease, with many small cysts scattered throughout a background of varying structure (Fig 418)
- C The solid type which varies considerably in colour and appearance

All tend to remain within an intact tunica albuginea and many show a flattened strip of testicular tissue spread over the surface of the growth. The spermatic cord becomes thickened owing to vascular hypertrophy but the vas is unchanged

Sarcomata present an appearance similar to the fibroid in the uterus

*Microscopical Detail* — Carcinomata are of two varieties. The Seminoma of Chevreau or the Spermatocytoma of other authors is a polygonal-celled carcinoma simplex with large cells resembling the more deeply placed ones of the seminiferous tubules. The second type is the more embryonic papillary adenocarcinoma with smaller cells arranged in an alveolar formation showing papillary tufts.



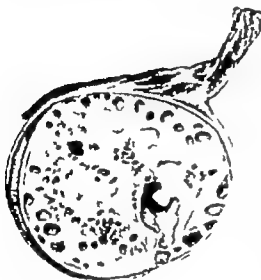

FIG 418

The typical polycystic or fibrocystic teratoma of the testis.

Teratomata contain tissues representing the derivatives of all the three primary germinal layers. Only rarely in testicular teratomata do fully formed adult structures occur. The single cystic dermoid is extremely rare and in it hair teeth and skin are found, but in the others the characteristic feature is the indiscriminate mixture of tissues without any attempt at regular arrangement. Many show also carcinomatous and sarcomatous changes and about 125 cases of chorionic carcinoma are recorded. These tumours are always potentially malignant and usually actively so apart from any such degeneration and metastases in the lungs and glands show the same admixture of cartilage nerve muscle and cysts as the primary growth. Carcinomatous change is apt to destroy the original teratoma, and if left long enough may predominate to such an extent that no trace of recognisable tissue is to be seen.

Sarcoma is of the spindle or round-celled variety

*Nature of these Tumours* — Published results of the Aschheim Zondek reaction make it clear that this test is positive in a proportion of both seminomata and teratomata and negative in others. These findings though inconclusive suggest that Ewing's theory that all

tumours of the testis are of primary embryonic nature may not be far removed from the truth

*Symptoms*—Patients complain of a swelling of insidious onset possibly following a blow in the recent past. There may be slight dragging pain along the cord. Hematocele is not often seen unless the swelling has been explored by needling. Involvement of the scrotal skin—fungus testis—can be seen only in cases of neglect. The vas deferens is not affected but the cord is thickened from hypertrophy of the vessels. The lymph glands along the aorta and vena cava are involved early in the disease. Gynecomastia is a certain sign that a chorionic carcinoma is present.

*Diagnosis*—In early cases tuberculous epididymitis may be suggested and in others a gumma may prove misleading. In over 50 per cent of tumours prostatic is present in the urine and an Aschheim Zondek test will give a positive reaction. To this extent therefore this test is of assistance. It must be clearly understood that a negative result does not exclude malignant disease (see Table below).

*Treatment*—The testis with the cord as far as the internal abdominal ring should be removed. The radical removal of the glands is a procedure which has little support in this country. If enlarged glands are palpable the mass should be exposed through the loin and radon

	EPIDIDYMO-ORCHITIS		TUBERCLE	SYPHILIS	NEW GROWTH
	ACUTE	CHRONIC			
Body	Affected.	Not affected.	Not affected.	Affected.	Affected.
Epididymis	Affected.	Affected.	Affected.	Not affected.	Not affected.
Testis apophysis (hydrocele)	Sometimes.	Occasionally	Rarely	Alw. yr.	Rarer
Skin	Red, oedematous, glazed.	Not affected.	Same.	Hernia testis (in late cases).	Rarely affected (fungus testis).
Vas deferens	Not affected early Thickened late	Thickened.	Thickened.	Not affected.	Not affected.
Spermatic cord	Some oedema.	Not affected.	Not affected.	Thickened.	Thickened.
Genital vesicles	Affected later but not in early stage	Affected.	Always affected sooner or later	Not affected.	Not affected.
Prostate	Affected later but not in early stage	Affected.	Always affected sooner or later	Not affected.	Not affected.
Testicular secretion	Retained.	Retained.	Retained.	Lost early	Retained till quite late.
Testicular weight	Unchanged.	Unchanged.	Unchanged.	Much increased.	Increased.
Glands	Not affected.	Not affected.	Not affected.	Not affected.	Early enlarged.
Other clinical signs	History of gonorrhoea. Duration of discharge	Previous history in rare cases, nothing	Evidence or history of tuberculous elsewhere.	History and all its signs in syphilis.	Nothing. Possibly history of injury





until the child begins to walk. It will then be seen at the end of the day and has disappeared by the morning. This variety is likely to have a congenital hernia co-existent with it and the treatment is directed principally to that. The vaginal and infantile varieties remain constant and have no hernia. These should be tapped and injections of sodium morrhuate seem to give good results.

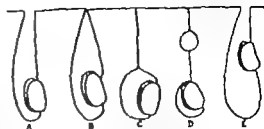

FIG 410

A diagram illustrating the varieties of congenital hydrocele.

A, Congenital; B, Infantile; C, Vaginal; D, Encysted hydrocele of the cord; and E, that associated with an imperfectly descended testis. The straight line at the top represents the peritoneum.

**Encysted Hydrocele of the Cord.**—This is due to the closure of the processus vaginalis both above and below the central part remaining patent. The resulting cystic swelling does not necessarily become evident in infancy and may be seen in the second or third decade. Its treatment is simple dissection from the cord.

**Spermatoceles** are cystic swellings in the epididymis and testis containing a whitish opalescent fluid in which will be found spermatozoa; these may be alive or dead and in varying stages of development. These cysts may be congenital in origin occurring in children and young adults or acquired from fibrosis around the efferent ducts leading to a retention cyst or from rupture of the ducts leading to an extravasation cyst. The majority occur in the globus major and form a well-defined spherical swelling attached to the upper pole of the testis which latter is normal in shape and consistence. Spermatoceles produce symptomless slowly enlarging swellings; they are occasionally bilateral in which case the patient may complain of impotence. They are apt to cause atrophy of the testis after a long period and should therefore be excised. In elderly men whose sexual life has waned tapping at regular intervals will suffice to keep them comfortable.



FIG 420

Bilateral congenital vaginal hydrocele in a boy of 16 years.

#### ACQUIRED HYDROCELE

This may be primary due to disease of the tunica vaginalis alone or secondary to disease of the testis, epididymis or distant structures.

**Acute Hydrocele** as a primary condition is very rarely seen. It is usually secondary to such testicular lesions as acute gonococcal epididymo-orchitis, in which the hydrocele is apt to be overlooked owing to the severity of the testicular lesion. The hydrocele subsides with the primary condition. Rarely suppuration takes place and the tunica vaginalis will have to be opened and drained.

**Chronic Hydrocele** will result from the imperfect resolution of an acute attack or as a complication of chronic testicular disease. It is present in many patients with syphilitic orchitis and occasionally in chronic tuberculous epididymitis. The treatment is directed to the cause.



FIG 421

An idiopathic acquired hydrocele showing the spilling out of the epididymis and the stretching of the digital fossa.

**Idiopathic Hydrocele** is the commonest variety of all. It occurs without apparent cause in men over 30 years of age. The fluid is straw-coloured and may be opalescent from the presence of cholesterol crystals. Its specific gravity is between 1022 and 1030; it contains 6 per cent of albumen and clots solidly on boiling but otherwise remains fluid indefinitely. The tunica vaginalis is distended and thin (Fig 421) but fibrous may occur especially after repeated tapplings. The testis is rarely affected except in old long-standing cases when atrophy may result from pressure. In very large hydroceles, especially when bilateral the penis may be withdrawn into the distended scrotal skin and its position marked only by a puckered dimple.

**Clinical Signs**—In small hydroceles the testis is surrounded by a lax fluid swelling and is capable of exact definition. In the large ones the tunica vaginalis may be so tensely distended that the testis cannot be identified (Fig 422) though pressure from behind may elicit testicular sensation. However large it is its upper limit can be recognised and above it a normal spermatic cord identified passing on into the inguinal canal. If a light is placed behind the scrotum a pink glow is transmitted through the hydrocele a dark shadow marking the position of the testis.

The differential diagnosis rests between hydrocele, inguinal hernia, haematocele, spermatocele and solid enlargements of the testis and epididymis. If the hernia is reducible no difficulty arises; if irreducible its impulse on coughing, absence of translucency and its prolongation into the inguinal canal should serve to distinguish the two conditions. A haematocele corresponds in shape and position but is heavier, less elastic and not translucent. In other conditions the

definition of the testis and epididymis in relation to the swelling should serve to establish the diagnosis.

*Treatment* — In nearly every case the hydrocele should be tapped when first seen in order to allow a complete examination of the testis and epididymis. In secondary hydroceles tapping may be needed as a palliative measure while the exciting cause is being treated.

In idiopathic hydroceles radical cure should always be advised except in old debilitated subjects. Repeated tapping is not otherwise desirable. The technique of tapping demands a preliminary identification of the position of the testis by transillumination. The swelling is then grasped in the hand in such a way that the testis lies in the palm while the thumb and index finger grip the apex of the sac to steady it and prevent it sliding upwards towards the inguinal canal. The thumb also holds the penis aside. Pressure makes the skin taut and an area free of veins on the upper and outer surface is cleansed with surgical spirit. An exploring needle (No 10 or 12) mounted on a large syringe is passed into the sac in an upward direction and the fluid is aspirated until the sac is empty. This method is preferable to the use of a trocar and cannula as being neater, cleaner and less painful. The old methods of injecting tincture of iodine or carbolic acid cannot be too strongly condemned, but injection with sodium morrhuate has a limited field of usefulness in small congenital hydroceles.

The radical operation consists in exposing the testis by a short incision stretching from the external ring towards the scrotum. The distended tunica vaginalis is made to present in the wound and is emptied by a trocar and cannula after which the testis can be brought out of the scrotum. The parietal layer of the tunica vaginalis is removed. The out edge will be underlaid by a continuous interlocking stitch to prevent oozing. Every bleeding point must be secured and a small drain brought out through a stab wound in the scrotum before the testis is replaced. These precautions must never be omitted as the occurrence of a scrotal hæmatoma is of grave significance owing to the danger of its becoming infected. The operation of incising the tunica vaginalis turning it inside out and fixing it around the cord is not to be recommended.



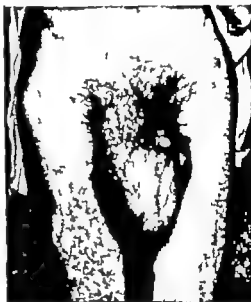

FIG. 422

A large right-sided idiopathic hydrocele in a middle-aged man. The retraction of the penis is well shown.

## HÆMATOCELE

This is a collection of blood in the tunica vaginalis. It is caused by injury either from direct blows e.g. kicks, cricket balls etc., or from surgical trauma in piercing a vein while tapping a hydrocele or in exploratory puncture when a needle is thrust into a growth of the testis. It does not occur as a complication of growth except after tapping or when the growth has penetrated the tunica albuginea and invaded the tunica vaginalis. It is rarely seen in hæmophilia, leukaemia and scurvy. The history of injury, the shape and position of the non-translucent swelling lead to a sure diagnosis. In these cases without injury a blood count should be done and the testis examined for the presence of a growth.

The *treatment* consists in rest in bed and firm strapping of the scrotum. It must not be tapped during the first forty-eight hours for fear of the bleeding recurring, but this should always be done on the fourth day and the scrotum again firmly strapped. This routine tapping will save many patients a tedious convalescence. If the swelling has not absorbed within a fortnight no further time must be lost and the tunica vaginalis should be opened and the clot removed. In later cases the radical cure for a hydrocele should be practised and in still later cases, with great thickening of the tunica and atrophy of the testis, an orchidectomy will be needed to relieve pain. In non-traumatic cases in the absence of any blood disease the testis should be exposed and searched for any sign of growth.

## VARICOCELE

veins are injected with one of the sclerosing solutions used for varicose veins, *e.g.* quinine and urethane or sodium morrhuate. A suspensory bandage can never be anything but a placebo and may do harm by centring a young man's attention on his external genital organs. Operative treatment consists in excision of a length of the varicose veins from the cord, leaving two veins to carry on the circulation.

## THE SCROTUM

The skin of the scrotum is liable to any of the skin diseases which occur elsewhere. Special mention needs to be made only of a few conditions.

**INFECTIONS**—Acute infection is usually due to extravasation of urine (p. 839) or results from acute orchitis, or from an infected scrotal hæmatoma.

Chronic infection will follow the spread of a chronic process in the testis or epididymis, such as tuberculosis or syphilis, or be the result of sebaceous eczema.

Certain specific conditions: primary chancres, molluscum contagiosum and elephantiasis are not uncommon.

**NEW GROWTHS**—Benign growths occur such as sebaceous cysts and dermoids in the median raphe and these need simple excision. Squamous-celled carcinoma of the skin appears to be almost entirely an occupational disease amongst chimney-sweeps, tar and paraffin workers. It may be preceded by an occupational dermatitis in which develops a scaly indurated patch that later breaks down into a typical squamous-celled ulcer. The glands in the groins will become affected but the growth is usually of low malignancy and of slow spread. Treatment is the excision of the affected area with the glands.

## OPERATIONS ON THE TESTIS

**Orchiectomy**—An incision 2 in. long is made over the external abdominal ring curving downward over the spermatic cord as it enters the scrotum. The subcutaneous fascia having been divided, an index finger is introduced into the scrotum and the testis separated from its loose attachments until by traction upon the cord it can be made to prolapse into the wound. Somewhat firmer adhesions at the lower pole representing remains of the gubernaculum will need division, probably between artery forceps. The aponeurosis of the external oblique is now divided and the cord followed up to the internal ring. A crushing clamp is applied, the cord cut across and the stump ligated. The wound is sutured in layers, a small rubber drain being inserted through a stab in the base of the scrotum.

Should it be necessary to trace the vas further, it is separated from the cord which is clamped, ligatured and cut as before. The vas can now be followed downwards in the retroperitoneum and divided low down near its entrance into the seminal vesicle.

**For Hydrocele.**—Several procedures are described for the cure of hydrocele; the method here detailed is believed to be the best available.

The testis having been delivered into the wound as described above the tunica vaginalis is emptied by trocar and cannula and then opened. The redundant part of its parietal layer is removed leaving only a small margin ( $\frac{1}{2}$  in broad) around the line of attachment to the epididymis on either side. By this means the sac of the hydrocele is excised. A continuous haemostatic suture is introduced along the cut edges and the testis replaced in the scrotum which is drained by a small rubber tube for thirty-six hours.

R. M. HANDFIELD-JONES.

## CHAPTER XXXIX

### DISEASES OF THE FEMALE GENITAL ORGANS

**T**HE purpose of this chapter is to draw attention to those gynaecological conditions which are commonly met with in general surgical practice and in particular to such as may give rise to difficulties in diagnosis. Problems of purely gynaecological interest will therefore not be dealt with here. As an example of an omission of this type neither vaginal prolapse nor uterine descent will be described in the following pages.

*Surgical Anatomy*—The female genitalia comprise external and internal organs. The external structures are the vulva with the orifices of the vagina and urethra and the glands and ducts of Bartholin the whole being enclosed by the labia majora and minora. The internal organs are the vagina, cervix and body of the uterus, Fallopian tubes, ovaries and certain vestigial remnants. These structures are supported and held in position by the levatores ani muscles, the broad and round ligaments, the ovarian ligaments and those condensations of cellular tissue in the base of the broad ligament known as the cardinal or transverse ligament of the cervix and the uterosacral ligaments.

### DISEASES OF THE EXTERNAL GENITALIA

#### VULVITIS

Vulvitis is an inflammatory condition of the vulva caused by injury, uncleanliness or more commonly by infection with the gonococcus or other organism. Frequently it is associated with a discharge from the cervix or from the vagina. It is particularly apt to complicate cases of trichomonas vaginitis in which there is a profuse watery slightly greenish highly irritating discharge in which one or two minute gas bubbles may be seen. There is a characteristic odour about the discharge in cases of trichomonas vaginitis and it may be the cause of a highly irritating vulvitis. Vulvitis is characterised by redness, soreness, difficulty and pain in walking and sitting and pain on micturition from an associated urethritis.

*Treatment* consists in rest in bed punctuated by sitting in hip baths of warm mildly alkaline or antiseptic solutions such as dilute dettol lotion for half an hour at a time. If a cervical discharge is present and the parts are not too tender the vagina should be douched daily or more frequently. After each treatment the vulva is dried and a mild ointment e.g. zinc oxide and castor oil is applied. With increased tolerance to manipulations local applications to the affected cervix can be commenced. If a Bartholin's abscess should supervene it must be



incised and drained. Should gonorrhoeal infection be suspected penicillin treatment should be started at once. Alternatively sulphadiazine or a similar drug should be given in moderate dosage e.g. 4 to 5 gm during the first twenty four hours and 1 gm thrice daily during the next three days, this usually suffices. With each dose there should be given also a draught of an alkaline mixture containing about 20 gr of sodium citrate and 20 gr of sodium bicarbonate. Fluids should be taken copiously. Neither this treatment nor penicillin appears to have any value in the treatment of vaginal infections by trichomonas vaginalis or by monilia. But whenever there is a secondary infection of the vagina with pyogenic organisms in cases of vaginitis of these or other types treatment with antibiotics or the sulphur drugs may be beneficial.

Certain special types of vulvitis may occasionally be seen though, with the exception of diabetic vulvitis they are all rare. *Gangrenous vulvitis* may occur in the puerperium and in association with severe venereal infection. A similar condition is seen as a complication of the acute specific fevers e.g. measles and to these types the term *Vom vulva* is applied (p. 181). *Membranous vulvitis* occasionally occurs during diphtheria and is recognised by the greyish appearance of the membrane and by identification of the Klebs-Loeffler bacillus. In like manner *Typhoid vulvitis* may occur with or without ulceration in cases of enteric fever and other still rarer examples are the herpetic and the erysipelatous. *Diabetic vulvitis* is caused by the irritating urine and, frequently a superadded infection by monilia. It is quite commonly observed and often can be recognised by the raw ham colour of the vulval skin which may also exhibit excoriations and perhaps a scaly appearance. Any case with some or all of these features must have the urine tested for sugar. Should this be found, the usual investigations and treatment must follow.

### LEUKOPLAKIA

Leukoplakia is essentially a disease of the outside of the vulva which causes itching (pruritus vulvae). It is in the nature of a chronic inflammation and exhibits superficial proliferation of the skin of the labia majora and perineum so that areas of white thickening are present. In the deeper layers there are hyperaemia and a round-celled infiltration with subsequent fibrosis. Eventually shrinkage of this fibrous tissue leads to the appearance of fissures. Leukoplakia is definitely a precancerous condition.

*Treatment*—Care must be taken to exclude any possible predisposing cause such as vulvitis or vaginitis. When itching is troublesome in the early stages calamine lotion may afford some relief and menthol ointment (1 per cent) is useful. The more severe cases sometimes yield to X-ray treatment though many authorities consider this dangerous and likely to increase the chances of malignant change. Other cases are occasionally treated by cauterin therapy (see below) though this also may well be considered a dangerous line of treatment for a pre-cancerous lesion. It is probably wise to advise that if the

disease is of long-standing and resistant to simple treatment and certainly if fissures are present the affected area must be excised for fear of the development of carcinoma. A superficial excision extending only a slight depth into the subcutaneous tissues is sufficient unless there be any areas of possibly cancerous metaplasia.

### KRAUROSIS VULVÆ

**Kraurosis Vulvæ** is an atrophic condition of the superficial epithelium of the vestibule i.e. of the vulval skin within the labia minora. It is thus to be contrasted with leukoplakia which affects the outside of the vulva and causes itching. Conversely kraurosis is a disease of the inside of the vulva. It affects the more delicate and deeply placed skin and causes pain. It must however be remembered that itching may also be one of the earliest symptoms of kraurosis. Later when the thin vulval skin shows the classical white ironed-out appearance with tiny red spots where the more vascular dermis shows through pain on touching on micturition and during attempts at coitus becomes the predominant symptom.

This condition is always due to ovarian deficiency either post menopausal or as the result of surgical or radiological castration. It responds well to therapy by ovarian hormones or the synthetic oestrogens such as stilboestrol (1 mg. or less twice a day for ten days in each calendar month).

Relief of some of the symptoms of leukoplakia also occasionally follows treatment with the oestrogens. But such treatment is possibly dangerous in view of the pre-cancerous nature of leukoplakia and the chemical similarity between the carcinogenic hydrocarbons and the oestrogens. In short oestrogen therapy is frowned on in cases of leukoplakia but generally approved for kraurosis. Despite this statement it must be admitted that it is still not clear that kraurosis and leukoplakia are really two separate conditions. By some they are regarded as slightly varying responses to the same pathological process. But it must be remembered that it is generally believed that it is only the latter which is liable to lead to carcinoma.

### INFECTIVE GRANULOMA

**Papillomata** occurring in the vulva are frequently due to gonorrhœa (p. 63) or less commonly to uncleanliness. Other patches of sodden thickened skin resembling papillomata may be found on closer examination to be scissile. These are likely to be syphilitic condylomata. Numerous raised sodden patches of almost papillomatous skin must always be suspected of being syphilitic and they are probably very heavily infected with spirochaetae.

### CYSTS

**Cysts** which occur on the labia majora may be due to retention of sebaceous secretion. Bartholin's cysts are usually larger and are due to occlusion of the duct. They appear first as elastic swellings in the

posterior part of one or both labia minora but with increasing size they spread outwards into the labia majora. They should be excised together with the remains of the gland which lies deep to them. The operation is not so simple as one would expect. The dissection often has to extend quite deeply and several large blood vessels are divided. It is unwise to attempt to excise a Bartholin's cyst except under general anaesthesia. A rapidly developing swelling in this position which seems to be a cyst one day but is much bigger and more tender within twenty four hours is a Bartholin's abscess which should at once be incised and drained. Such abscesses used to be considered frequently due to gonococcal infection. It is true to say that nowadays one almost never sees a Bartholin's abscess due to the gonococcus. The usual infective organisms are of the coliform or of the pyogenic groups.

Other types of cysts sometimes met with in the vulva will be found to contain tarry or chocolate-sauce fluid. They are now classified as "endometriomata" and may sometimes be due to the implantation of functioning *s.c.* menstruating fragments of endometrium. They should be excised.

### GROWTHS

Innocent tumours, which are often pedunculated are found growing from the labia majora. If causing inconvenience they should be excised, when they will be found to be fibromata or lipomata.

Carcinoma is usually squamous-celled but occasionally an adenocarcinoma arises in Bartholin's gland. The common type occurs on the labia or near the clitoris, the patient being usually an old woman often in the region of 70 years of age though much younger women are occasionally affected. If the growth is primarily on one labium a tumour may develop upon the other lip. It has been customary to attribute this to implantation by contact but it is now thought that these contra-lateral growths appear as the result of lymphatic spread. Rare cases of squamous-celled carcinoma arise from the region of the urethral orifice. Leukoplakia is often a precursor of these growths which exhibit the typical appearance of such tumours namely an ulcer with raised everted and indurated edges. They are as a rule of rapid growth except in very old women. frequently cause a great deal of pain in the vulva and spread to the inguinal glands is an early complication.

It should be remembered that when a columnar-celled tumour is excised from the vulva it may not be a primary growth. It is much more likely to be a secondary implant from a similar neoplasm higher up in the genital tract *e.g.* the body of the uterus. A true primary columnar-celled carcinoma of the vulva with its origin in Bartholin's gland is a real rarity.

*Symptoms* are pain itching and a blood stained discharge. As a rule they do not appear until well after the menopause. Examination may prove to be difficult as the growths are tender.

*Treatment* has undergone a radical change in the last few years. It is now realised that radium and X rays are of little or no value also that mere excision of the vulva and inguinal glands gives only about 25 per cent five-year cures. Therefore the tendency is to be much more

radical, and the operation that is becoming widely adopted in this country is one of the most extensive in surgery. It consists in a very wide removal of the vulva—so wide that no attempt to close the wound would be possible. It is left open to granulate. At the same time a strip of inguinal skin with the subadjacent inguinal glands is removed and the femoral vessels cleared of adventitia, fat and the contained glands. The inguinal ligaments are deliberately divided and the dissection carried up extraperitoneally so as to remove on both sides the gland of Cloquet, all the external iliac obturator and common iliac glands up to the aortic bifurcation in continuity with the glands in the femoral canal and with the excised vulva. It is worthy of note that vulvectomy wounds are now insufflated with sulphathiazole powder containing 1000 units of penicillin per gramme. This has tremendously improved the healing of such wounds though these extensive denudations must always heal slowly. Inoperable vulval growths are treated with radium needles while in old women, too fragile for radical treatment repeated local excisions may sometimes permit for years a life of reasonable comfort. It is only fair to say however that there are times when a slow-growing tumour in the dried atrophic vulval tissues of an old woman is stirred into rapid growth by a local excision. This is perhaps because of the increased vascularity which follows the trauma of the excision.

**Sarcoma** is a rare disease and when it does occur is more likely to be of the melanotic variety. It is treated by wide excision plus irradiation which seems to be more beneficial for this condition than it is for a vulval carcinoma.

#### DISEASES OF THE URETHRAL ORIFICE

**Prolapse** of the mucous membrane may occur either as a mere pouting of the mucosa just inside the posterior margin or as a protrusion of the entire circumference. The former must be distinguished from a caruncle and indeed is often referred to as a false caruncle. Complete prolapse is painful both on sitting and walking and the mucosal cuff is liable to strangulation. The ring of prolapsed tissue should be completely excised the cut end of the urethra being sutured to skin margin.

A **caruncle** is usually an infective granuloma but rarely is an adenoma arising in the urethral glands. It presents a typical appearance of a miniature cockscomb growing from the posterior margin of the urethra immediately within the meatus. It is in almost half the cases very tender causing pain on micturition and making walking and sitting uncomfortable. It is highly vascular and blood may be seen on the clothing or appear in the urine.

**Treatment**—The most satisfactory method is to excise or destroy by diathermy the caruncle and that area of skin from which it arises. This operation is not easy as the tissues are friable and difficult to handle. Unless they are completely eradicated caruncles tend to recur and these recurrences should be examined histologically to exclude a possible malignant change.

## DYSFUNCTIONS OF THE FEMALE GENITAL ORGANS

These conditions are essentially of gynaecological interest but some description is necessary if only to convey certain warnings of real importance to the general surgeon.

### DYSMENORRHOEA

Premenstrual pain is usually due to pelvic disease and its treatment is that of the cause. Pain during the first twenty four hours of the period is a troublesome symptom which, known as spasmodic or nulliparous dysmenorrhoea occurs in young women. If it fails to respond to antispasmodic and analgesic drugs or to hormone therapy it may demand surgical treatment in the form of dilatation of the cervix and curettage of the uterus. The former needs to be done thoroughly but slowly in order to avoid tearing the internal os. Care must also be taken not to perforate the fundus uteri by a sudden slip of the dilator. Should this occur no harm will be done in a clean case provided all further manipulations are abandoned at once and no foolish attempt is made to explore the rent or disinfect the uterine cavity. The inflexible rule is this: if an operator has perforated the uterus when doing dilatation with or without curettage on a clean case, stop everything, put the patient back to bed and no harm will result. But if the case is septic e.g. a case of carcinoma of the uterine body or a septic incomplete miscarriage hysterectomy is advisable.

Of recent years certain cases which have not benefited by any other form of treatment are being dealt with by presacral neurectomy. This operation can only be recommended with caution for its results are by no means always satisfactory. It is true that only the worst cases are considered suitable and therefore the results achieved are among the least favourable patients. Results show approximately a 50 per cent cure rate despite the claims of some enthusiasts this represents the true figure. The question arises as to whether an abdominal operation of this sort is justifiable in a young woman for a condition which nearly always disappears when she reaches the age of 30 or as a result of marriage and childbirth.

In other intractable cases the production of a temporary menopause by X rays or radium is sometimes suggested. This is a matter for the specialist who is becoming less and less favourably inclined to this form of treatment. It should be regarded as a line of treatment which should only be adopted in desperate cases. Hysterectomy is mentioned only to condemn it as being entirely unjustifiable for dysmenorrhoea.

Pain at the period times which commences in the middle thirties in a woman who has previously been free from menstrual pain is suggestive of endometriosis. If bilateral adnexal swellings are palpable or if a wedge similar to that felt in cases of peritoneal carcinomatous can be palpated in the pouch of Douglas then the diagnosis is highly probable. All cases of pelvic endometriosis should be dealt with by an expert gynaecologist.

### STERILITY

Certain minor gynaecological abnormalities (e.g. retroversion pinhole os) are worthy of treatment in any woman complaining of sterility but if the patient is apparently normal no operative treatment should be considered until her husband shall have had a detailed examination made of a fresh seminal specimen which is produced after at least one week's abstinence from intercourse. The details of the test should be arranged by one who is repeatedly doing such examinations and only the opinion of such an expert as to the degree of fertility of any specimen is of value. The mere recognition of active motile spermatozoa in a specimen in itself carries little weight as a criterion of fertility. Sixty million sperms per cubic centimetre of semen is usually regarded as the minimum for normal fertility and the number of deformed heads and non motile sperms should not exceed 20 per cent of the total.

### MENORRHAGIA

**Menorrhagia**—excessive or too frequent menstruation—may be due to —

1 **PELVIC DISEASE** Fibroids subacute and chronic salpingo-oophoritis, including some cases of tuberculous adnexal disease occasionally cases of uterine displacement appear to cause menorrhagia endometriosis

2 **ENDOCRINE DYSFUNCTION**—This is not uncommon at puberty and occasionally responds to daily intramuscular injections of 5 to 25 mg of progesterone. More commonly it is found that these cases respond to just the opposite kind of endocrine treatment viz. large doses of oestrogens such as stilboestrol, 5 mg three-hourly for two or three days. This usually succeeds in stopping the urgent haemorrhage apparently by raising the blood oestrogen level above a certain critical point. The patient's general condition can then be treated by blood transfusion and curettage if necessary. A less severe oestrin withdrawal bleeding can be expected a few days after the stilboestrol therapy is stopped. Other women may menstruate normally until between 30 and 40 years of age and then have increasing monthly loss. This is no longer regarded as consequent upon endometritis but as due to some hormonal imbalance. In most cases no attempt at a more definite pathological explanation is made. Others are labelled metropathia haemorrhagica if both clinical and histological findings conform to a certain pattern. Progesterone and testosterone have proved disappointing in the treatment of these cases. Urgent haemorrhage can however usually be stopped by large doses of the synthetic oestrogens for two or three days only as mentioned above. A few days later there will be the usual oestrin withdrawal bleeding but by this time arrangements can have been made for a curettage to be done. A beneficial effect from this operation is seen surprisingly often. It may even be permanent though it is usually only temporary. Frequent recurrences of severe bleeding of the metropathia type

in women between 30 and 40 years of age may even require hysterectomy with conservation of the ovaries. The production of an artificial menopause by X rays or radium at this age is quite undefensible.

Yet other cases of menorrhagia do not appear until the time of the menopause, this used to be attributed to metritis or "fibrosis uteri." The fibroids is now recognized as the normal condition for parous women at this age and the disturbance is regarded as being due not to a pathological change in the uterus but to endocrine upset. Diagnostic curettage to exclude carcinoma of the uterus may be followed by the production of an artificial menopause by X ray or radium and is permissible in women of 45 years of age or more. Alternatively hysterectomy may be performed and generally speaking the modern tendency is to prefer hysterectomy to the production of an artificial menopause. In cases associated with prolapse, vaginal hysterectomy combined with a plastic repair operation is clearly the complete treatment.

## INFECTIONS OF THE FALLOPIAN TUBES AND OVARIES

These structures are conveniently described together since involvement of one leads to a spread of infection to the other and also to the opposite tube and ovary to a greater or lesser degree. Approximately 80 per cent of such cases are due to gonococci or one of the pyogenic cocci, the remaining 20 per cent being caused by the tubercle bacillus, pneumococcus or *B. coli*.

### ACUTE SALPINGITIS

Acute Salpingitis (acute salpingo-oophoritis) usually occurs in young women who have had a recent induced miscarriage. Nowadays it is only occasionally that it follows an attack of gonorrhoea. Such cases appear clinically as a localized pelvic peritonitis with low abdominal pain and an attack of vomiting which may precede the pain. The lower abdomen is tender especially just above the inner half of each inguinal ligament and above the pubes. Lower abdominal rigidity appears later. Temperature tends to be somewhat higher than that seen in acute appendicitis. On vaginal examination there is marked tenderness postero-lateral to the cervix on both sides, a discharge is evident and some uterine bleeding may be demonstrated by the presence of blood upon the examining finger. The tenderness is apt to prevent the recognition of a palpable swelling in the pelvis and indeed such a lump may not be felt during the first day or two of the acute attack.

*Differential Diagnosis* from acute appendicitis is the chief difficulty. The points to be noted are (1) the history of a recent abortion or discharge (2) position of the tenderness which is either bilateral or medial both on abdominal and vaginal examination (3) the uterine bleeding and rather high temperature and (4) a purulent or mucopurulent discharge. Urinary infections must be borne in mind and will

be distinguished by frequency of micturition and the presence of pus and organisms in the urine. Twisted ovarian cysts and ectopic gestation can also give difficulty in the differential diagnosis from an acute inflammatory condition.

*Treatment*—If the diagnosis is certain the treatment is palliative—heat to the abdomen by hot-water bottles or an electric pad, morphia to relieve pain and to restrain intestinal peristalsis and the administration of one of the sulphonamide group of drugs combined, if desired, with systemic treatment with penicillin. The intramuscular injection of 800 000 units of procaine-penicillin morning and evening for the next four or five days should suffice. As the acute phase passes off absorption of the residual pelvic mass may be assisted by the use of hot vaginal douches and short-wave therapy. If acute appendicitis cannot be excluded a laparotomy must be done. Should the condition prove to be tubal and the inflammation not too severe it is wise to close the abdomen without damage. It should be emphasised that removal of the ovary from a young woman must always be avoided if possible. Furthermore the healthy ovary with a recently ruptured Graafian follicle can look very abnormal to the untutored eye and vast numbers of healthy ovaries have been removed by operators who are unaware of the variations in the appearances of normal ovaries. The temptation to remove inflamed ovaries in cases of acute salpingo-oöphoritis must be resisted. The removal of inflamed tubes is not so disastrous. Nevertheless the damage would need to be very extensive with tubal destruction nearly to the stage of gangrene before both tubes should be removed. Ablation of the more seriously infected one alone is futile since the other must become involved. Most of these cases clear up reasonably well without the surgical removal of anything, particularly with the newer methods of treatment. Occasionally however cases may lead to dense adhesions in the pelvis and to chronic invalidism possibly calling for more drastic treatment at a later date.

#### SUBACUTE AND CHRONIC SALPINGO-OÖPHORITIS

These may follow an unresolved acute attack or occur primarily as a mild infection or as infection with the tubercle bacillus. Recurrent attacks of pain usually premenstrual and pyrexia punctuate a chronic illness of varying severity which is characterised by backache or other pelvic pain and by menorrhagia, dyspareunia, sterility and discharge. A vaginal examination reveals inflammatory swellings behind and to one or both sides of the cervix. The uterus itself will be fixed.

The differential diagnosis is from pelvic endometriosis (in which the pain is usually menstrual rather than premenstrual and is made worse instead of improved by ultra-short wave diathermy) and from the milder and less dramatic cases of ectopic gestation. In these latter cases the pelvic mass should be unilateral.

Prolonged palliative treatment must always be given a trial and short wave therapy is most valuable in this connection. If the trouble persists and is incapacitating or if recurrent attacks are frequent and disabling surgical treatment is required. Its guiding principle must



be to remove both tubes and to conserve some healthy ovarian tissue if possible

Cases of chronic salpingitis in virgins or in women with a tuberculous history may be found to exhibit a tuberculous pyosalpinx of one or both tubes (Fig 423). It is true that one is only able to guess that adnexal swellings discovered in a patient who has tuberculosis elsewhere are in fact examples of tuberculous salpingo-oophoritis. But it



FIG 423

Bilateral tuberculous pyosalpinx

is found that these cases frequently show tuberculous infiltration of the endometrium and that this can be demonstrated histologically and bacteriologically after curettage. This adds enormously to the certainty of the diagnosis and clearly gives proof of pelvic tuberculosis.

The treatment of pelvic tuberculosis is at present in a state of flux since full assessment of the value of treatment by streptomycin, PAS and iso-nicotinic acid hydrazide has not yet been achieved. The results so far obtained have been very encouraging and it would seem that whenever a case of pelvic tuberculosis is discovered, it should be treated by some or all of the above treatments including a full 80 gm

course of streptomycin if tolerated. The assessment of cure can only be made by histological and bacteriological examination of endometrial fragments removed by curettage on at least three occasions after the completion of treatment. Should evidence of endometrial tuberculosis still persist after a full course of treatment perhaps supplemented by sanatorium treatment it will probably be wise to do total hysterectomy and bilateral salpingo-oophorectomy by a technique similar to that employed for carcinoma of the uterine body. Any lesser surgical procedure is inadvisable and may be followed by persistence of the disease and the formation of fistulae.

One other complication of inflammation is a pelvic abscess. This causes downward bulging of the posterior fornix and an intermittent pyrexia. Such an abscess may burst into the rectum or can be opened and drained through the posterior fornix.

### PARAMETRITIS

Pelvic Cellulitis occasionally complicates salpingitis but more commonly is seen as a post-operative complication or during the second week of the puerperium. It causes pelvic pain, pyrexia and a mass which pushes the uterus towards the opposite side. Under palliative

treatment it usually resolves but may result in an abscess which points just above the inguinal ligament. Rarely it comes to the surface in Scarpa's triangle the buttock or ischiorectal fossa. The treatment is by local application of heat and by penicillin or one of the sulphonamides.

### EXTRA-UTERINE GESTATION

Though ovarian pregnancy is known, the majority of ectopic gestations are tubal. The common sequence of events is (1) a mild tubal infection (2) occlusion of the tubes for a time (3) a period of some years of sterility (4) spontaneous reopening of the tube (5) ascent through this opening of sperms and fertilisation of an ovum (6) the failure of this latter to find its way into the uterus and (7) its impaction in a cul-de-sac of the tube.

The growing ovum embedded in the tube is bound, sooner or later by its trophoblastic erosive action to open into a blood vessel larger than that encountered in its normal habitat, i.e. the endometrium. This leads to the death of the ovum. The resulting hæmorrhage converted into the decidual of pregnancy. The bleeding then continues either through a hole torn in the side of the tube or along the lumen of the tube and out through the abdominal ostium. The severity of the subsequent symptoms is proportionate to the amount of intra abdominal hæmorrhage.

*Symptoms*—An ectopic pregnancy may occasionally be diagnosed before rupture by the discovery of a pulsatile swelling in the position of one tube in a woman with symptoms of pregnancy. This however is very unlikely and for all practical purposes it may be accepted that no ectopic gestation is diagnosed until some symptoms have been produced. These can be described in two groups.

*A. Symptoms of Tubal Rupture*—The history of one missed period is present in the majority of patients although the erosion of a blood vessel may take place so early that the time for the next period has not arrived. The clinical picture is that of severe internal hæmorrhage. It is heralded by a sudden acute abdominal pain which may be precipitated by straining at stool or other effort. The patient may faint. It is usual for there to be slight external bleeding following the onset of pain and a possible error is to assume that the expected period has started. Examination shows all the signs of progressive internal hæmorrhage with some tenderness in the lower abdomen. Blood will be found on the finger examining per vaginam. Slight uterine enlargement may be detected and tenderness in the fornices is well marked. One of the most suggestive diagnostic points is this extreme presence of clotting blood and pulsation may sometimes be felt. The diagnosis in these severe cases of ruptured tubal pregnancy is relatively easy. Far more mistakes in diagnosis are made in cases of the next type now to be described.

*B. Symptoms of Slight Tubal Bleeding*—Not all ectopic gestations end in the above dramatic manner. Others cause a slight hæmorrhage

which kills the ovum and allows a slight trickle of blood into the pelvic peritoneum. This collects around the tube and clots to form a palpable mass known as a *haematocolo*. Clinically some cases present themselves as milder editions of the acute ruptures but others are difficult to diagnose although the history is highly suggestive when a young woman has continuous or intermittent uterine bleeding and periodic attacks of pain. If a period has been missed and a mass can be felt on one or other side of the pelvis the diagnosis is clear. But there is often the greatest difficulty in distinguishing one of these cases from a subacute salpingitis which happens to be more evident on one side of the pelvis only or from a case of pelvic endometriosis.

*Treatment*—The ruptured ectopic gestation with severe internal bleeding demands immediate laparotomy and removal of the affected tube. A transfusion of blood will be needed in many cases but despite the apparent gravity of this condition the prognosis is good. In the other group of cases laparotomy is again required and it may be possible to incise the tube, remove the mole and repair the tube. The wisdom of this is doubtful. Far too many cases treated in this way have had another ectopic gestation in the tube so conserved. It is our opinion that in all cases of ectopic gestation removal of the affected tube with of course preservation of the corresponding ovary is the correct treatment.

## TUMOURS OF THE OVARY AND BROAD LIGAMENT

### OVARIAN CYSTIC TUMOURS

The *Multilocular Pseudomucinous Cystadenoma* is the commonest ovarian cyst forming about 80 per cent of the total number (Fig 424)



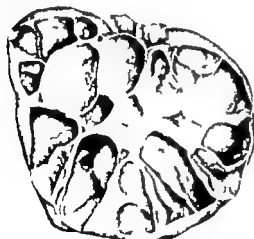

FIG. 424

A multilocular pseudomucinous cyst.

When small it sometimes gives rise to pain and may be recognised as a spherical elastic tumour to one side of and posterior to the uterus (bilateral masses would suggest inflammatory disease). More usually these cysts give rise to no symptoms till they are large enough to cause abdominal distension (Fig 425). They are then to be distinguished from pregnancy by the absence of any menstrual changes or audible uterine souffle or foetal heart sounds or of palpable foetal parts from fibroids by their more elastic consistence from ascites because the cysts are dull to percussion while the flanks are resonant and from a distended bladder by the

passage of a catheter.

*Treatment* consists in removal care being taken to avoid tapping

or rupturing the cyst and to ligate securely the very large vessels in the pedicle. Cystectomy, the enucleation of the cyst while still retaining some normal ovarian tissue in the neighbourhood of the hilum is sometimes possible. The opportunity thus to conserve some healthy ovarian tissue should always be sought at least in cases where the ovarian cystoma is not very large.

The Serous Papillary Cystadenoma will come under the notice of the general surgeon either as a swelling noticed during a rectal examination in a case of ascites or at an exploratory laparotomy in such patients. The condition present comprises bilateral masses in the pelvis postero-lateral to and adherent to the uterus. These tumours will be partly cystic and partly solid with masses of papillary intracystic growths. Histologically they cover a wide range some being innocent and others being active papillary carcinomata while between these limits there exists a group of cases which appear malignant and may even have secondary peritoneal deposits, but in which removal of the primary tumours may be followed by the disappearance of the secondaries.



FIG 423

An elderly patient showing the great abdominal distension due to a very large ovarian cyst.

Owing to this difficulty in recognition of the type of growth these tumours should be removed whenever they can be freed without undue bleeding. At the same time it is desirable also to perform total hysterectomy. Even the most hopeless-looking cases may yield unexpectedly good results. But the reverse is unhappily more common. An apparently innocent ovarian cyst is removed and the appearance of malignant deposits within a year comes as an unpleasant surprise. This points to the necessity for a careful histological examination of every ovarian cyst after its removal.

**Ovarian Dermoid Cysts** are teratomata. They are the second commonest ovarian new growth they occur at all ages, are sometimes bilateral grow slowly and rarely exceed 4 in in diameter. The elements which tend to predominate in these tumours are those derived from epiblast and many are filled with hair and sebaceous material (Figs 426 and 427). They are discovered in the pelvis during a vaginal examination for such symptoms as pain frequency or very occasionally retention of urine.

*Treatment* usually consists in removal of the whole tumour on the

which kills the ovum and allows a slight trickle of blood into the pelvic peritoneum. This collects around the tube and clots to form a palpable mass known as a *hæmatocele*. Clinically some cases present themselves as milder editions of the acute ruptures but others are difficult to diagnose although the history is highly suggestive when a young woman has continuous or intermittent uterine bleeding and periodic attacks of pain. If a period has been missed and a mass can be felt on one or other side of the pelvis, the diagnosis is clear. But there is often the greatest difficulty in distinguishing one of these cases from a subacute salpingitis which happens to be more evident on one side of the pelvis only or from a case of pelvic endometriosis.

**Treatment**—The ruptured ectopic gestation with severe internal bleeding demands immediate laparotomy and removal of the affected tube. A transfusion of blood will be needed in many cases but despite the apparent gravity of this condition the prognosis is good. In the other group of cases laparotomy is again required and it may be possible to incise the tube, remove the mole and repair the tube. The wisdom of this is doubtful. Far too many cases treated in this way have had another ectopic gestation in the tube so conserved. It is our opinion that in all cases of ectopic gestation removal of the affected tube with of course preservation of the corresponding ovary is the correct treatment.

## TUMOURS OF THE OVARY AND BROAD LIGAMENT

### OVARIAN CYSTIC TUMOURS

The *Multilocular Pseudomucinous Cystadenoma* is the commonest ovarian cyst forming about 80 per cent of the total number (Fig 424).

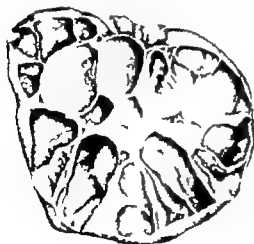

FIG 424

A multilocular pseudomucinous cyst.

When small it sometimes gives rise to pain and may be recognised as a spherical elastic tumour to one side of and posterior to the uterus (bilateral masses would suggest inflammatory disease). More usually these cysts give rise to no symptoms till they are large enough to cause abdominal distension (Fig 425). They are then to be distinguished from pregnancy by the absence of any menstrual changes or audible uterine souffle or foetal heart sounds or of palpable foetal parts from fibroids by their more elastic consistence from ascites because the cysts are dull to percussion

while the flanks are resonant and from a distended bladder by the passage of a catheter.

**Treatment** consists in removal care being taken to avoid tapping

or rupturing the cyst and to ligate securely the very large vessels in the pedicle. Cystectomy the enucleation of the cyst while still retaining some normal ovarian tissue in the neighbourhood of the hilum is sometimes possible. The opportunity thus to conserve some healthy ovarian tissue should always be sought at least in cases where the ovarian cystoma is not very large.

The **Serous Papillary Cystadenoma** will come under the notice of the general surgeon either as a swelling noticed during a rectal examination in a case of ascites or at an exploratory laparotomy in such patients. The condition present comprises bilateral masses in the pelvis postero-lateral to and adherent to the uterus. These tumours will be partly cystic and partly solid with masses of papillary intracystic growths. Histologically they cover a wide range some being innocent and others being active papillary carcinomata while between these limits there exists a group of cases which appear malignant and may even have secondary peritoneal deposits, but in which removal of the primary tumours may be followed by the disappearance of the secondaries.



FIG 423

An elderly patient showing the great abdominal distension due to a very large ovarian cyst.

Owing to this difficulty in recognition of the type of growth these tumours should be removed whenever they can be freed without undue bleeding. At the same time it is desirable also to perform total hysterectomy. Even the most hopeless looking cases may yield unexpectedly good results. But the reverse is unhappily more common. An apparently innocent ovarian cyst is removed and the appearance of malignant deposits within a year comes as an unpleasant surprise. This points to the necessity for a careful histological examination of every ovarian cyst after its removal.

**Ovarian Dermoid Cysts** are teratomata. They are the second commonest ovarian new growth they occur at all ages are sometimes bilateral grow slowly and rarely exceed 4 in in diameter. The elements which tend to predominate in these tumours are those derived from epiblast and many are filled with hair and sebaceous material (Figs 426 and 427). They are discovered in the pelvis during a vaginal examination for such symptoms as pain frequency or very occasionally retention of urine.

*Treatment* usually consists in removal of the whole tumour on the

insufficient grounds that malignant change sometimes though rarely occurs. Most gynaecologists would however perform cystectomy retaining the normal ovarian tissue which can nearly always be found and isolated in cases of ovarian tumours recognised as being dermoid cysts.

Endometrioma or tarry cyst of the ovary is believed to be due either



FIG. 426

A typical example of an ovarian dermoid cyst showing teeth and hair.



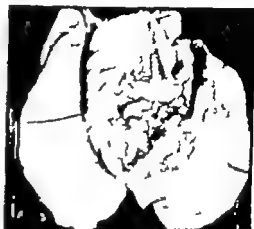

FIG. 427

An ovarian dermoid cyst containing teeth embedded in its wall which has developed a massive squamous-celled carcinoma.

to metaplastic changes or to fragments of endometrium which succeed in implanting themselves upon the ovary. These fragments are then

supposed to burrow deeper and, by taking part in the process of menstruation to distend the ovary into a cyst containing blood which comes to look like liquid tar or chocolate sauce. They occur in women about 30 to 40 years of age and their presence is suggested by menorrhagia and particularly by the onset of dysmenorrhoea at about this age in a woman whose periods have previously been painless.



FIG. 428

A large fimbrial cyst.

A vaginal examination reveals bilateral masses postero-lateral to the uterus. These are probably diagnosed as salpingo-oophoritis and their true nature is recognised only at operation when great difficulty is encountered in separating the adhesions. The realisation that the pain is menstrual in time rather than premenstrual in some cases points to the correct realisation of the condition. Help may also be received from the fact that ultra-short wave diathermy usually benefits cases of chronic salpingo-oophoritis while tending to make cases of pelvic endometriosis rather worse. The diagnosis is clinched

at operation by the flow of typical fluid when the cyst bursts. They should be removed but any healthy ovarian tissue should be conserved if possible. When the diagnosis of pelvic endometriosis seems probable any operative treatment should be undertaken only by one accustomed to pelvic surgery since the technical difficulties are often formidable.

**Broad Ligament Cysts**—Small cysts about the size of a cherry arise in the mesosalpinx from remnants of the Wolffian duct and are of no clinical significance.

Large cysts called **fimbrial cysts**, which may grow to many inches in diameter (Fig. 428) originate in a similar position between the layers of the broad ligament. These are unilocular and have the tube, the ovarian fimbria, the ovary and ovarian ligament spread out over one part of the cyst in the form of an oval ring. They are usually misdiagnosed as ovarian cysts and should be removed by shelling them out of their cavity in the broad ligament.

### SOLID OVARIAN TUMOURS

**Fibroma** is usually mistaken for an uterine fibroid but can sometimes be diagnosed since it is often accompanied by ascites and may be freely movable apart from the uterus. It should be removed.

**Carcinoma**—Primary carcinoma may be a solid tumour or may be papillary and cystic. It is usually bilateral and is discovered on rectal or vaginal examination in a case of ascites. Secondary carcinoma usually follows a primary growth in the breast, the colon or the stomach. It may be discovered as a bilateral mass in the pelvis accompanied by a typical wedge-shaped growth developing from fragments which have fallen to the bottom of the pouch of Douglas, the process known as Transcolomic Implantation (see p. 80). When such secondary deposits are found it is clearly useless to attempt to remove the more obvious ovarian tumours. A special variety of ovarian carcinoma secondary to a gastric neoplasm is described and is seen microscopically to contain curious signet-ring cells. This type of ovarian new growth is known as the Kruckenberg tumour. Such a growth may be found at examination and removed before any symptoms have drawn attention to the primary gastric condition. The recognition of the nature of the growth subsequent to its removal will indicate the very high probability that a leather bottle stomach is present.

**Dysgerminoma**.—This and other rare solid ovarian neoplasms, some of which have hormonal activity, need not be considered here. If they are discovered by a general surgeon they will be removed as a lump and the curious nature of the tumour only discovered if it is examined by an experienced pathologist.

### THE SURGICAL COMPLICATIONS OF OVARIAN TUMOURS

1. Rupture of an ovarian cyst causes few if any symptoms but the signs of internal hæmorrhage may be present if a vessel has been involved in the tear. The rupture may be spontaneous or due to trauma. Surgical treatment is clearly demanded in the few cases in



which attention is drawn to the accident by the occurrence of intra peritoneal bleeding

2 **Suppuration** is not common. It may follow adhesion to the bowel or appendix and gives the signs and symptoms of localised peritonitis over a tender elastic mass. Immediate operation is indicated.

3 **Torsion of the Pedicle**—If the twist is sudden and complete the vessels of the pedicle are occluded and strangulation is followed by necrosis of the tumour and possibly suppuration. More usually the process is slower so that the veins are occluded while the arteries still continue to pump blood into the tumour which becomes tremendously engorged. Some haemorrhage into the peritoneal cavity is possible. The symptoms are a sudden onset of abdominal pain with an initial attack of vomiting temporary paralysis of the bowel and perhaps the symptoms and signs of internal bleeding. The lower abdominal wall will be rigid and tender but the cyst may be palpable on bimanual examination. The swollen pedicle is sometimes felt per vaginam. If the diagnosis is beyond question the shock should be overcome by heat fluids and restoratives and then the cyst removed and the hematoma of the pedicle evacuated.

The torsion may however be only partial and untwisting sometimes occurs. The condition is liable to repeated recurrences and the patient suffers from intermittent attacks of pain vomiting and abdominal tenderness. The cyst should be removed.

## NEW GROWTHS OF THE UTERUS

### FIBROIDS

Fibroids occur in the latter half of menstrual life that is from 30 to 50 years in women who have borne few or no children. They are more common in the body of the uterus than in the cervix in the ratio of 24 to 1. They are usually multiple and vary in size from that of a pin head to a tumour of great size. They form spherical masses consisting of fibrous and muscular fibres in varying proportions and are classified as 'fibro-myomata.' They start in the uterine muscle and are then referred to as *interstitial* in which position they may remain and be symptomless but many move either towards the peritoneum and are then designated as *subserous* or towards the lumen of the uterus, when they become *submucous* and finally *polypoid*. A further variety spreads between the layers of the broad ligament—*intraligamentary*. The subserous and the submucous may both become pedunculated. Fibroids may undergo certain changes e.g. red degeneration atrophy torsion of the pedicle and infection (Fig 429). They are said to become *sarcomatous* but this is denied, such a tumour probably being a sarcoma from its inception.

**Symptoms**—Many fibroids cause no symptoms and need no treatment. On grounds of size alone they need not be removed until they reach that of a fourteen weeks pregnancy. The classical symptom is menorrhagia either alone or in company with pain. Other symptoms are pressure effects such as haemorrhoids sciatica, or

frequency of micturition and complications arising during pregnancy. Retention of urine may be caused by fibroids which grow in the pelvic cavity e.g. cervical or low corporeal tumours and which enlarge until they fill the pelvis. This clearly displaces the bladder up into the abdomen the urethra is considerably stretched and urinary retention follows.

**Treatment**—Treatment by X rays to the ovaries still has its place for women of 45 years of age or more in whom the only symptom is menorrhagia and in which surgery for one reason or another is undecidable. Generally speaking however this line of treatment is falling more and more into disfavour. It is probable that intra uterine radium treatment for fibroids would be frowned on by the vast majority of gynaecologists. Occasionally medicinal treatment by ergot or its derivatives e.g. ergometrine 0.5 mg b.d. is sufficient for a patient whose only symptom is menorrhagia. But when complications or other symptoms coexist various surgical procedures should be adopted. Vaginal myomectomy is suitable for submucous and polypoid fibroids abdominal myomectomy is indicated when it is desired to preserve the uterus e.g. in a married woman under 40 years of age and finally in many cases hysterectomy should be performed. Complete removal of the uterus including the cervix is necessary in all women who have suffered any damage to or infection of the cervix. This operation of total hysterectomy is regarded by most gynaecologists as preferable to sub-total hysterectomy even for multiparous women and virgins. It is probably wise also to remove the ovaries in all women of 45 years of age or more but in younger women they should be conserved if healthy.



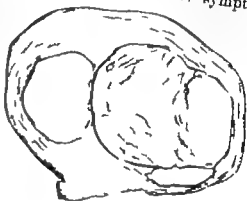

FIG 429  
A cross-section of the uterus showing multiple fibroids, one of which is in a state of red degeneration.

### ADENOMYOMA

This is a form of endometriosis of the uterus and may occur as a localized tumour or as a diffuse invasion of the whole organ. The diagnosis is rarely made until the uterus is examined after operation. It suffices to state that clinically this condition closely resembles fibroids and it is usually upon this diagnosis that hysterectomy is proposed.

### POLYPI

1 Mucous Polypi of the uterine body cause menorrhagia those of the cervix cause discharge and occasional bleeding. Treatment is removal and curettage.

2 Placental Polyp consist of remnants of placenta covered by blood clot and fibrin. They give rise to continued bleeding after childbirth or miscarriage and should be removed by curettage.

3 Fibroid Polyp are submucous fibroids which have gained a pedicle by projecting into the lumen of the uterus. They cause metrorrhagia. The hemorrhage may be so severe that a profound degree of anemia results. Their presence may be diagnosed by continued bleeding from a uterus which is obviously enlarged by one or more fibroids. Alternatively one may be discovered as a hard rounded mass presenting through the cervix. If they have descended into the vagina and have become infected and necrotic they may be friable and possibly mistaken for a cervical carcinoma. They should be removed and the uterine cavity explored with a finger or sponge holder to exclude the presence of a second smaller fibroid polyp.

### CARCINOMA OF THE UTERINE BODY

This growth usually occurs in women well past the menopause who have borne few or no children. It occasionally occurs in younger women and is then discovered as the result of the histological examination of fragments removed by curettage performed because of unexplained uterine bleeding. It causes irregular bleeding sometimes accompanied by pain due to uterine contractions. All cases of post-menopausal bleeding must be suspected of malignancy and curetted so that the diagnosis may rest upon an histological basis.

*Treatment* consists in a panhysterectomy together with removal of both tubes and ovaries. Results of this operation show a 90 per cent cure and surgery should be advised in preference to radiation. But there is an increasing tendency to follow operation by deep X ray therapy.

### CARCINOMA OF THE CERVIX

This occurs at an earlier age often between 45 and 50 years, in women who have borne children. It is predisposed to by injury and infection of the cervix and gives rise to irregular bleeding which shortly changes to a watery blood-stained discharge which later becomes offensive. It is unfortunate that women at this age regard irregular bleeding as a more or less natural phenomenon and by neglecting to seek advice allow the growth to become advanced before they are examined.

On examination the cervix bleeds easily and a rough friable area is felt. A useful test is to press the point of a sound against such a spot. If the point penetrates easily the diagnosis of carcinoma is established. In every case of doubt a piece of suspected tissue must be removed for microscopy.

*Treatment.*—In early cases in women under 55 years of age who are not too fat Wertheim's extended abdominal hysterectomy is still considered the method of choice by a few gynaecologists. But the general trend of opinion is to regard treatment by radium locally (following the Stockholm or Manchester technique) and iliac lymphadenectomy or deep X ray therapy to the gland areas as preferable.

**Differential Diagnosis**—Erosion of the cervix is an inflammatory process in that part of the cervix around the external os which results in this part of the vaginal portion of the cervix becoming covered with columnar and not squamous epithelium. This columnar type of epithelium looks red, bleeds easily when touched and as it is secreting actively produces an excess of discharge which appears per vaginam. On inspection by the inexperienced the appearance may be confused



FIG 430  
A hydatidiform mole after being passed from the uterus.



FIG 431  
A hydatidiform mole in situ. At the right-hand lower corner a chorionic carcinoma has developed.

with carcinoma but it may easily be distinguished by the absence of friability when tested with the sound. This condition is treated by diathermy or the actual cautery.

**Ectropion of the Cervix** results from the splitting of the cervix during labour into an anterior and a posterior lip. These lips then become covered with columnar epithelium. The cervix is seen as a red gaping structure which bleeds easily and produces a profuse discharge. Cervical ectropion may be associated with the symptom of low backache. The sound test for friability serves to distinguish it from carcinoma.

**Treatment** is operative reconstruction of the normal shape of the cervix.

### SARCOMA

Sarcoma of the uterus is rare and occurs in the body rather than the cervix. In the former it is seen as a diffuse growth causing bleeding and uterine enlargement. It shows a marked clinical resemblance to fibroids but the rate of growth is more rapid.

**Treatment** is panhysterectomy with bilateral salpingo-oophorectomy.

*Prognosis is bad. Few cases of definite uterine sarcoma live for more than twelve months after the diagnosis is made*

### CHORIONIC CARCINOMA

This rare and usually fatal disease occasionally occurs in the tubes after an ectopic gestation but is more often found in the uterus. It is apt to follow a hydatidiform mole (Figs 430 and 431) or much more rarely a normal pregnancy. Such cases are suggested by continued bleeding after the passage of a hydatidiform mole. It is probably unwise to explore the uterus with a curette in these patients since this may serve to disseminate the tumour. It is safer to rely upon the Aschheim Zondek reaction which will be found to be positive when the tested urine is diluted 200 or even 500 times if it comes from a patient with either a hydatidiform mole or a chorionic carcinoma. If a hydatidiform mole is diagnosed by this test together with the clinical findings and if the mole is then passed spontaneously or removed by operation the test should give a weakly positive result or even become negative within a month. A return of uterine bleeding together with again a strongly positive test provides a sufficient basis for a diagnosis of chorionic carcinoma. Under such conditions panhysterectomy plus bilateral salpingo-oophorectomy must be performed but the prognosis is poor. These growths are radio-sensitive so that radium and deep X ray therapy may help to improve the results.

LESLIE WILLIAMS.

## CHAPTER XL

### DISEASES OF THE SCALP AND SKULL

#### THE SURGERY OF THE SCALP

**S**URGICAL ANATOMY.—The soft tissues covering the vault of the skull have a highly specialised structure. The skin is thick and profusely supplied with hair follicles while the *subcutaneous tissue* comprises a thin fibrous layer containing lobules of coarse fat. Underlying this is the *occipito-frontalis* (or epicranial) *aponeurosis* a broad sheet of fibrous tissue acting as an intermediate tendon between the occipitalis muscle behind and the frontalis in front. These three strata of the scalp are so closely attached to each other that they enjoy a limited range of movement together through the action of the occipito-frontalis muscle. Beneath the epicranial aponeurosis is a space filled with loose areolar tissue lying directly upon the *pericranium* (i.e. periosteum of the skull). It is this space which permits the movements of the scalp. The epicranial aponeurosis fuses laterally with the fascia covering the temporal muscle while the occipito-frontalis is attached in front to the superciliary ridges and behind to the superior curved line of the occipital bone. These relations are of great surgical importance in that effusions of blood or pus beneath the aponeurosis can spread widely in all directions.

The blood supply of the scalp is derived from the supra-orbital branch of the internal carotid artery in front and from the superficial temporal, posterior auricular and occipital branches of the external carotid behind and laterally. There is a free anastomosis between the two sides. The scalp is particularly richly supplied with vessels which run in the fibrous subcutaneous tissue to this their outer coats are attached, so that they cannot retract when incised or lacerated. It is for this reason that wounds of the scalp bleed so profusely. The venous return also is free and presents one anatomical relation which has a surgical significance of the highest import, viz. the intercommunication between the veins of the scalp and the great venous sinuses of the interior of the skull by means of emissary veins. These are found in the temporal and occipital regions (with the lateral sinus) in the parietal and nasal areas (with the superior longitudinal sinus) and at the inner angle of the orbit where the angular vein effects a communication with the cavernous sinus.

The lymphatics run to the pre-auricular occipital and posterior cervical glands consequently infective lesions of the scalp will usually cause enlargement of the glands in the posterior triangle of the neck.

The nerve supply is from the auriculo-temporal, supratrochlear and supra-orbital branches of the Vth cranial nerve and from the great and small occipital nerves derived from the first and second cervical.

The *pericranium* has a loose attachment to the bones of the skull except at the sutures where it is closely adherent. Inflammatory and hemorrhagic effusions beneath this membrane therefore can spread only to the extent of the bone concerned.

## INJURIES OF THE SCALP

**Hæmatoma** of the scalp is caused by blows of moderate violence, either by blunt instruments or as the result of a fall. It is seen in the heads of newborn babies after a prolonged or difficult labour with or without forceps. Three types are described.

1 **SUPERFICIAL BRUISES** are confined to the fibrous subcutaneous tissue and are therefore small and circumscribed.

2 **SUBAPONEUROTIC** i.e. beneath the epicranial aponeurosis, are often a result of fracture of the vault of the skull. The extravasation is limited only by the attachments of the occipito-frontalis and if the bleeding is severe the scalp appears to be floating on a fluctuating cushion, which may pulsate when a large artery has been torn. The swelling tends to collect at the dependant margins i.e. the eyebrow temporal and occipital regions. In many cases however the effusion remains localised to the zone of trauma.

3 **SUPERIORANIAL** collections are uncommon. The effusion is confined to the extent of the bone involved by the firm attachment of the pericranium to the sutures. They are seen as a result of injury either at birth or at a later age. These cephalohæmatomata appear as soft fluctuating swellings which rapidly achieve a raised and indurated surrounding wall of blood clot and fibrin. The clinical signs are sufficiently misleading to suggest to the inexperienced a depressed fracture. The two conditions should in reality easily be differentiated, for the edge of a hæmatoma is raised above the level of the bone and can be made to pit on firm pressure.

*Treatment* of all hæmatomata of the scalp consists in rest in bed and the application of cooling lotions to the head. It must be remembered that their importance lies in the likelihood of their being associated with far more serious injury to the underlying bone and brain.

**Wounds** are of great frequency and it is fortunate that the scalp with its generous blood supply possesses remarkable powers of healing. These wounds tend to be triangular in shape a flap often being torn down from the skull and even although the pedicle is quite narrow the blood supply will be sufficient to prevent sloughing. If the wound is superficial to the aponeurosis the edges do not gape and little damage is likely but if this is divided the margins retract and there is great danger of sepsis being implanted in the loose areolar tissue in which it may spread far and wide.

*Treatment*—Before suturing the wound the hair around it must be shaved and its depth examined for the presence of bone injury or foreign body. It is then thoroughly cleansed with CTAB lotion and dusted with penicillin (1000 units) and sulphathiazole powder (1 gm.). Chemotherapy is now so effective that scalp wounds should be closely and accurately sutured as for surgical wounds. The epicranial aponeurosis is first sown with fine sutures of waxed or plastic impregnated silk and the scalp closed with similar material. The stitches are cut in forty-eight hours and removed the following day. During these days systemic penicillin is administered by a daily injection of 500 000 units of procaine penicillin.

**Aversion of the Scalp** is produced in women workers by their hair being caught in machinery. The tear occurs above the ears and eyebrows and the scalp is pulled backwards.

**Treatment** consists in thorough cleansing of the area followed by repair. If the scalp has been completely covered it should be secured and if it is unmangled it is worth suturing it in position as a full thickness graft. Even if only a small part survives it assists in the subsequent healing. Large raw areas can be rendered less conspicuous by the method shown in Fig 432. An incision is made on each side and the two strips are slid inwards and sutured together. All uncovered areas will be generously dusted with penicillin powder and covered with Thiersch skin grafts forthwith.

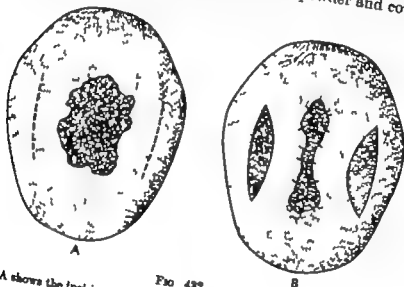

FIG 432  
A shows the incisions made on either side of the central raw area;  
B illustrates the decrease in size of the latter

**Burns of the Scalp** are of three types (1) Mild superficial burns from hair waving machines do not cause much pain but lying coiled under the hair are liable to become septic. (2) More severe burns result from accidents with celluloid combs. They leave intractable ulcers which lead to difficulties in treatment. (3) Deep burns sometimes follow epileptic seizures or alcoholic stupor as a result of the patient falling and resting his head either in the fire or on the hot bars. The bone may be destroyed and septic intracranial complications follow.

#### DISEASES OF THE SCALP

**Sepsis in the Scalp** arises in the spread of infection either from the surface or from the bones of the skull. As in the description of haematomata so in this case three types of abscess are defined.

1. **SUBCUTANEOUS ABSCESSES** are small and circumscribed usually following surface infections such as eczema, impetigo, pediculosis or boils in young patients.

**Treatment** is incision



2 SUBAPONEUROTIC INFECTION is serious owing to the absence of any barrier to its spread over the whole vault. Pus may point at one or more places around the periphery of the epicranial aponeurosis. This type of sepsis is especially common to-day in association with motor accidents

*Treatment* consists in one or more incisions at the margin of the swelling combined with intensive chemotherapy

II SUPRACRANIAL ABSCESS must always be a grave lesion. It is due either to disease of the bone or to tracking of pus through the skull from intracranial suppuration. Early incision and drainage is called for

Cellulitis and Erysipelas are common complications of scalp wounds. They have the same appearance here as in other parts of the body. Their treatment has been greatly simplified since the introduction of the sulphonamides and penicillin (p 105)



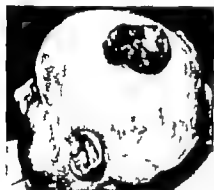

FIG 433

Cock's peculiar tumour

**Cysts of the Scalp** — SEBACEOUS CYSTS (Epidermoids or Wens) are very common and are frequently multiple. They have been described on page 930. They rarely become malignant, giving rise to a Cock's peculiar tumour (Fig 433). *Treatment* is excision under local anaesthesia

DERMOID CYSTS occur only in the neighbourhood of the anterior and posterior fontanelles and in the temporal area. They are described in general on page 117 and those on the face on

page 323. They are not attached to the skin but have a fibrous pedicle to the underlying bone

*Treatment* — The cyst should be removed but it is preferable to postpone operation until after puberty when any possible communication with the meninges will have been closed

**Vascular Swellings.** — Naevi and aneurysms of all types occur in the scalp as elsewhere

CIRSOID ANEURYSM (p 303) is rarely seen except in the scalp and face commencing usually in the temporal region whence it may spread over the whole head and downwards to the face and ear. Large tortuous pulsating vessels are seen and the patient complains of rushing and roaring noises, giddiness and headaches. These aneurysms develop from angiomas generally of the port wine stain type

*Treatment* is not very satisfactory but a recent two-stage operation marks an advance. A flap of scalp including the aneurysm is turned slowly down and all the open vessels at the edge coagulated by diathermy. The flap is replaced with a pack of rubber tissue between it and the bone. Ten days later it is again reflected when the vessels will be found to have thrombosed and can be dissected out. External carotid ligation on one or both sides may help and radium or X rays are sometimes of value in controlling angiomatous outgrowths in inaccessible areas (e.g. the orbit)

**TEMPORAL ARTERITIS** is an acute inflammatory disease and sometimes when affecting the occipital arteries as well can result in sloughing of the scalp. Excision of a length of the artery immediately relieves the severe pain and the microscopical examination reveals the giant cells which characterise this special form of arteritis.

**New Growths.**—**ADENOMATA** of both sebaceous and sweat glands are rarely seen in the scalp and a still more uncommon tumour is the adenoma adenoides cysticum (p. 252).

**PAPILLOMATA** in the form of small warts are common but give little inconvenience. **LIPOMATA**, often arising from the pericranium appear as flattened circular swellings. **NEUROFIBROMATA** are occasionally met with in the scalp usually in the distribution of the supra-orbital nerve. When large they become pedunculated being then known as **PACHYDERMATOOCLES**. All these tumours should be removed if causing symptoms or disfigurement.

A **SQUAMOUS-CELLED CARCINOMA** is far less common in the scalp than on the face but sometimes arises in a wart scar or sebaceous cyst or area previously treated by X rays. It must be removed and the raw area covered, if necessary by skin grafting.

**SARCOMA** rarely occurs except as the result of invasion from the underlying bone or in the form of secondary deposits.

**Cephalæmatocèle (sinus pericranii)** is an exceedingly rare swelling consisting in a collection of venous spaces which communicate with the superior longitudinal sinus through a gap in the suture. It appears as a soft tumour in the midline over the vertex and has an impulse on coughing and is reducible. It must be excised and the communicating channel ligated.

## THE SURGERY OF THE SKULL

Head injuries form a large proportion of the emergency admissions to hospital at the present time. It is of the greatest importance that at the outset students should appreciate the relative significance of fractures of the skull. Intrinsically an uncomplicated fracture of any part of the cranium is of little import and requires no treatment beyond rest in bed. The force however capable of fracturing the skull must be such that the intracranial contents are hardly likely to escape injury. Attention therefore must be directed more critically to the signs and symptoms of damage to both brain and cranial nerves rather than to the diagnosis of fracture. An inexperienced resident so frequently regards an X ray as an urgent necessity in a patient who obviously has a severe contusion or laceration of the brain. Certain complications are more often associated with fractures of different parts of the skull consequently it is customary to describe the latter under separate headings.

A contusion of the skull is usually accompanied by injury to the overlying soft parts. A hæmatoma may collect beneath the pericranium and will have no serious effects provided that it does not become infected. Should this occur osteomyelitis may follow with grave possibilities such as subdural or intradural abscess.

## FRACTURE OF THE CRANIAL VAULT

## FISSURED FRACTURES

A fissured fracture as its name implies is a crack in the skull, usually of the vertex, without displacement. It may consist in one fissure or may assume a star shape with radiating cracks passing in several directions. The length of any one fracture varies greatly; in some cases it may pass downwards until it involves the base of the skull. Care must be taken that the normal sutures and vascular channels are not mistaken for fracture lines. This type of injury is the result of a fall or blow from a blunt instrument. It may be closed or compound but in every case a considerable degree of bruising of the soft tissue will be present.

In the closed fracture there will be no physical signs to reveal its presence and only an X ray will determine the diagnosis. If it is compound it can be felt with a probe and blood and even brain substance may be seen oozing from the line of fracture. While any intracranial complication may follow this type of fracture those regarded as direct results are concussion, middle meningeal hemorrhage and laceration of the longitudinal sinus.

*Treatment*—If the fracture is compound attention should be directed to the toilet of the wound and the prevention of sepsis with both local and general chemotherapy. In every case absolute rest in bed for four weeks is necessary and a close watch kept for intracranial complications. In a small percentage of cases delayed symptoms arise many weeks after injury; these are grouped under the heading of Traumatic Neurasthenia.

## DEPRESSED FRACTURES

A depressed fracture occurs in the vault of the skull as a result of a fall or blow when the injury may be either simple or compound. A punctured fracture is a type of the foregoing being due to a penetrating wound from bullets, shell fragments and the like. In all cases there is considerable comminution of bone and in this type spicules of bone may be driven into the brain. It is usual for both tables to be broken simultaneously but occasionally the outer alone is depressed (e.g. over the frontal sinus) or the inner may yield the outer having sprung back without fracture; this is rare except in children.

Usually the inner table is damaged more extensively than the outer and especially is this marked in penetrating wounds by high velocity missiles. The appearance of the depression is of some clinical importance: a pond fracture is saucer-shaped having gradually shelving walls whereas a gutter fracture has clean-cut margins below which lies the stove-in fragment.

Intracranial complications are less likely to occur in this type of injury presumably because the force has been expended in smashing the bone. The clinical picture will depend upon the shape, size and position of the fragment, the presence of an open wound and the integrity of the dura.

*Clinical Picture.*—A A closed depressed fracture is unlikely to occur except in children (Fig 434). It will be covered by a contusion of the scalp and a subpericranial hematoma the presence of which will tend to obscure the diagnosis of fracture (cf p 882). Careful palpation should enable the clinician to recognize (1) the raised edge of the hematoma, which can be made to pit on pressure (2) the edge of the gap in the skull and (3) in the centre the depressed fragment lying definitely below the level of the skull surface. The associated intracranial lesions vary considerably from mild concussion to extensive laceration of the brain. These are not usual however and the patient rapidly improves. If no treatment is adopted and the fragment allowed to remain depressed, delayed symptoms are likely though not certain to occur. These are headache, giddiness and traumatic epilepsy. All cases of depressed fractures of the forehead require operation for elevation of the fragment for cosmetic reason.



FIG 434

A small boy with a depressed fracture in the right temporo-frontal region. The superficial bruising and the extravasation of blood into the upper eyelid is well shown.

B Compound depressed fracture can hardly escape immediate diagnosis. An open wound is present, the hemorrhage is profuse and the depressed fragment can be felt or seen. If the dura is torn, cerebrospinal fluid and possibly even brain substance appear in the wound. The intracranial lesions associated with this type of injury may be surprisingly slight but its true significance lies in the grave dangers likely to follow the advent of sepsis in the wound.

C Punctured wounds are always compound but differ somewhat from those described above in that the wound of entry is small but the underlying tissues are seriously damaged. A bullet for instance will cause a punctured wound of entry while the bone is fractured and depressed and extensive laceration of the brain by both missile and undriven bone occurs. These wounds are even more sinister in their possibilities and must never be judged by the size of their wound of entry.

*Treatment*—Certain general principles govern all treatment. They are (1) prevention of sepsis (2) elevation of the depressed fragment and (3) appropriate attention to associated intracranial lesions.

Simple depressed fractures in children should not be operated upon at first, because a great many recover spontaneously. If later elevation of the fragment is deemed necessary all bruising of the soft tissues will have subsided and the danger of infection thereby lessened. In adults there is some difference of opinion as to the correct treatment. It is

well to operate when the fracture is over the motor or speech cortex. When over silent brain areas elevation of the bone is not so important.

Compound fractures must invariably be submitted to operation, in order to render the wound as aseptic as possible. The head is shaved and cleansed, the wound excised and the bone exposed by a large curved incision, which allows a flap to be turned down. All loose spicules of bone are removed and the depressed fragment levered up into position. If the dura is intact this will suffice the flap being replaced and firmly sutured with a small wick of rubber tissue drainage the whole area being dusted with penicillin powder.

If the dura has been torn its edges must be trimmed and the exact extent of the damage gently investigated. All foreign material must be removed from the track and damaged cerebral tissue washed out by a stream of warm saline or aspirated through a suction tube. Gentleness of handling and thoroughness of the cleaning up process are equally important if gross sepsis is to be avoided. The "sew up" should be water tight to prevent fistula of cerebrospinal fluid or *hernia cerebri*. A free graft of fascia lata or temporal fascia may be required to replace missing dura. The use of penicillin powder makes this a safe procedure except in exceptionally soiled or late cases when a drain may be required.

In gunshot wounds the internal damage is usually far more serious than the external appearance suggests. They will demand extensive exposure and most thorough exploration together with meticulous care in cleansing and drainage.

The complications of a depressed fracture are primarily concerned with infection and a careful watch must be kept during convalescence for osteitis of the broken bone, extradural abscess, meningitis or cerebral abscess. An uncommon sequela of uninfected closed fracture is known as a traumatic cephalhydrocele. It appears in about a week after injury when the hematoma is subsiding as a soft fluctuating swelling. It is of slow growth, painless, reducible on pressure, has an impulse on coughing and may pulsate. It contains cerebrospinal fluid which has escaped through a rent in the dura and a crack in the bone and has come to lie either beneath the pericranium or more probably in the subaponeurotic space.

Treatment is not necessary for the small ones, but if they continue to enlarge it is wise to expose the pedicle and close the dural defect. Good results are also obtained by repeated aspirations.

### FRACTURES OF THE BASE OF THE SKULL

The base of the skull is considerably weaker than the vertex. The bone itself is thinner in places, especially in the floor of the three fossae, while it is further weakened by a large number of foramina of varying size which afford transit to important vessels and nerves.

Fractures of the base therefore are far more common than those of the vertex. The great majority are due to indirect violence the head coming into violent contact with some object and only a small proportion are the result of direct injury. Examples of this latter are

penetrating wounds of the nasal cavities roof of the mouth or orbit and fractures produced by impact of the vertebral column when a patient falls from a height on to the feet or buttocks. Fractures due to indirect violence follow a force applied to the vertex which, being elastic yields but does not break. The base being rigid gives way either because a fissured fracture from the lower aspects of the vertex radiates into the base (Aran's theory) or from a bursting or compression force. This latter theory is founded on the elasticity of the cranium when a heavy force acts on the skull in one axis a narrowing must occur in it and this is accompanied by a widening or elongation in the opposite plane. If the limit of elasticity is exceeded a bursting fracture will result.

The fracture is usually fissured in type and its line may pass in any direction, so that it affects one or all of the fossae. The great majority are compound although the surface wound is rarely apparent and can be deduced only from the symptoms. Thus a fracture of the anterior fossa opens the nasal cavity via the cribriform plate the ethmoidal or sphenoidal air sinuses that of the middle fossa enters the nasopharynx middle ear or external auditory meatus that in the posterior fossa may communicate with the nasopharynx but is less likely to be compound than any of the others. If the dura also is breached the subdural space is vulnerable to direct spread of infection from the exterior and meningitis may follow.

The intracranial lesions associated with a fracture of the base are usually severe and extensive contusion or laceration of the brain must be expected. The complications directly attributable to the fracture concern injury to those vessels and nerves which pass through the foramina in the base of the skull so that extradural hæmorrhage and lesions of the cranial nerves are commonly seen.

*Clinical Picture*—It must be understood that a fractured base will probably give no signs referable primarily to itself and its presence must be deduced from other evidence. This includes—

- 1 External hæmorrhage from the ear nose and mouth
- 2 Hæmorrhage into the eyelids and beneath the conjunctiva—the anterior fossa black eye
- 3 Escape of cerebrospinal fluid from the nose ear or mouth
- 4 Involvement of cranial nerves of which the VIIth and VIIIth are the most significant

It is convenient to group these fractures under the heading of the fossa implicated. It will be remembered however that more than one is involved in many cases.

*A Anterior Fossa*.—The salient features are a characteristic extravasation of blood into the orbits and external bleeding from the nose and mouth. Some of this blood will be swallowed and appear later in the vomit. Cerebrospinal fluid is likely to escape into the nose and mouth but its presence will probably not be recognised owing to its admixture with blood. The orbital bleeding first appears at the lower and outer part of the conjunctiva spreads forward from the back of the orbit and finally reaches the corneal margin around its



**B Middle Fossa.**—The majority of fractures of the base involve the middle fossa and show a marked tendency to pass through the petrous portion of the temporal bone thereby implicating the tympanic cavity and possibly tearing the tympanic membrane. In these fractures both blood and cerebrospinal fluid will probably escape from the external auditory meatus often in considerable quantities. The blood is dark in colour flows continuously and is apt to persist for several days whereas the bleeding from a simple tear of the tympanic membrane is bright red and of short duration.

In this situation the involvement of cranial nerves constitutes the most important aspect of the picture for the second and third divisions of the Vth nerve the VIth, VIIth and VIIIth nerves are all dangerously placed. The facial and auditory nerves are more frequently injured than all the others and they may be damaged in several ways. Either they are torn across at the time of accident compressed by blood clot in their canals in the temporal bone or later interfered with by subsequent callus formation. The symptoms and signs of facial palsy and of deafness may therefore appear either immediately within the first five days or after a period of some weeks. The deafness may be due to damage to the labyrinth rather than to the nerve itself or to interference with the ossicles in the middle ear. In all cases the prognosis with regard to hearing is poor. The prognosis for recovery of the facial paralysis is better than for hearing.

**C Posterior Fossa.**—External bleeding is unlikely to occur but after a few days bruising will make its appearance behind and below the mastoid process in the neck. The intracranial damage is probably severe but there will be no symptoms directly due to the fracture.

**Prognosis.**—The future of a patient after a head injury depends almost entirely upon the extent and nature of injury to the contents of the skull and the fracture of the cranium has little if anything to add to those data which are being weighed in the balance. Suffice it to say that a simple uncomplicated fracture of the skull is of less significance than that of a long bone in the lower limb.

**Treatment** is devoted to the relief of complications. A simple fracture without associated lesions needs rest in bed for fourteen days a similar injury with concussion demands twenty-eight days in bed and in neither case may the patient return to work before eight weeks have elapsed. Treatment of those fractures accompanied by intracranial lesions is dictated by the requirements of those latter and not by the bony injury.

Bleeding and loss of cerebrospinal fluid from the ear deserve a special word of warning. Once every day the external meatus must be gently swabbed to remove blood clot and debris. Its opening is carefully bathed with a warm solution of mild antiseptic and then lightly plugged with sterile wool. On no account must the ear be syringed and it is wiser to postpone inspection of the drum with a speculum till the seventh day. Dusting a little penicillin and sulphoamide powder into the meatus is of value to prevent infection of the discharges.

Loss of cerebrospinal fluid almost always ceases spontaneously but



entire circumference. Simultaneously bruising becomes apparent in the lower and then the upper eyelid but the typical purple discoloration stops short at the orbital margins and never encroaches either on the face or forehead. In these ways can an anterior fossa black eye be distinguished from one due to local trauma.

Fractures of the accessory sinuses and cribriform plate in addition



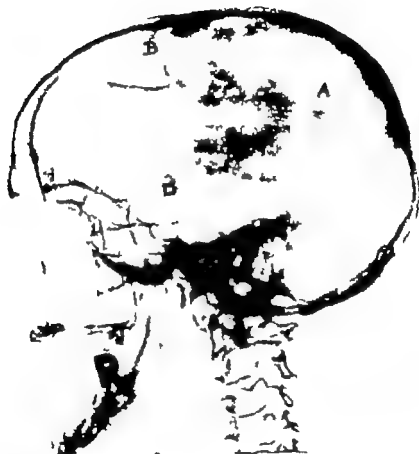

FIG 433

An X ray showing air over the cerebral convolutions A, encysted in the cortex B and in the ventricle C. The hole D marks the site of bone removed to evacuate an extradural haematoma. The fracture can be seen just above the hole and the groove for the middle meningeal artery below it.

to allowing cerebrospinal fluid to escape also permit ingress of air when the patient blows his nose. The air may (1) form a localised pneumatocele (2) spread over the cortex of the brain or (3) even fill the ventricles. Fig 433 is an excellent example of all these three types of air collection after a fractured skull involving the frontal sinus.

The nerves liable to injury are the 1st IIInd, IIIrd IVth first division of the Vth and the VIth occasionally producing anosmia, blindness, ophthalmoplegia or anaesthesia of the forehead.

**B Middle Fossa.**—The majority of fractures of the base involve the middle fossa and show a marked tendency to pass through the petrous portion of the temporal bone thereby implicating the tympanic cavity and possibly tearing the tympanic membrane. In these fractures both blood and cerebrospinal fluid will probably escape from the external auditory meatus often in considerable quantities. The blood is dark in colour flows continuously and is apt to persist for several days whereas the bleeding from a simple tear of the tympanic membrane is bright red and of short duration.

In this situation the involvement of cranial nerves constitutes the most important aspect of the picture for the second and third divisions of the Vth nerve the VIth, VIIth and VIIIth nerves are all dangerously placed. The facial and auditory nerves are more frequently injured than all the others and they may be damaged in several ways. Either they are torn across at the time of accident compressed by blood clot in their canals in the temporal bone or later interfered with by subsequent callus formation. The symptoms and signs of facial palsy and of deafness may therefore appear either immediately within the first five days or after a period of some weeks. The deafness may be due to damage to the labyrinth rather than to the nerve itself or to interference with the ossicles in the middle ear. In all cases the prognosis with regard to hearing is poor. The prognosis for recovery of the facial paralysis is better than for hearing.

**C Posterior Fossa.**—External bleeding is unlikely to occur but after a few days bruising will make its appearance behind and below the mastoid process in the neck. The intracranial damage is probably severe but there will be no symptoms directly due to the fracture.

**Prognosis.**—The future of a patient after a head injury depends almost entirely upon the extent and nature of injury to the contents of the skull and the fracture of the cranium has little if anything to add to those data which are being weighed in the balance. Suffice it to say that a simple uncomplicated fracture of the skull is of less significance than that of a long bone in the lower limb.

**Treatment** is devoted to the relief of complications. A simple fracture without associated lesions needs rest in bed for fourteen days, a similar injury with concussion demands twenty-eight days in bed, and in neither case may the patient return to work before eight weeks have elapsed. Treatment of those fractures accompanied by intra-cranial lesions is dictated by the requirements of these latter and not by the bony injury.

Bleeding and loss of cerebrospinal fluid from the ear deserve a special word of warning. Once every day the external meatus must be gently swabbed to remove blood clot and debris. Its opening is carefully bathed with a warm solution of mild antiseptic and then lightly plugged with sterile wool. On no account must the ear be syringed, and it is wiser to postpone inspection of the drum with a speculum till the seventh day. Dusting a little penicillin and sulphonamide powder into the meatus is of value to prevent infection of the discharges.

Loss of cerebrospinal fluid almost always ceases spontaneously but

certain rare cases of liquorrhoea through the cribiform plate occur in which the loss may be so great and so persistent that an operation must be done to arrest it. The frontal lobe is exposed and raised, the rent in the dura identified and a small muscle or fascial graft inserted after closing the perforation with a stitch.

Facial palsy may call for surgical measures to relieve pressure on the nerve. If there is reason to believe that the nerve is injured in the Fallopian aqueduct muscle weakness is persisting and the reaction of degeneration present the nerve must be exposed and decompressed, the wall of the canal being removed and the fibrous sheath slit up.

## DISEASES OF THE SKULL

### CONGENITAL ANOMALIES

**Congenital Aplasia Cranii** is a condition of incomplete ossification of the skull which may persist into adult life. It is a rare defect seen only in children born to an enfeebled mother. No treatment is of any avail.

**Cephaloceles** are protrusions of the dura mater with or without brain tissue through an opening in the bone being similar in many respects to spina bifida. They are due to the failure of the mesoblast completely to enclose the primary cerebral vesicle so that a small portion of the latter is left outside the skull with a channel of communication to the dura passing through the bone. Cephaloceles are covered by normal skin but this may become thinned and adherent if the swelling reaches a great size. They are seen only in certain situations commonly at the root of the nose and in the occipital region and very rarely in the neighbourhood of the anterior fontanelle, the ear and mastoid process or even in the basisphenoid area, thereby bulging the posterior pharyngeal wall. They indicate an increase in intracranial pressure and are associated with some degree of hydrocephalus. Other congenital anomalies such as spina bifida, cleft palate or hare-lip are often present in these cases. Three varieties are described.

1 **Meningocele** is a protrusion of dura containing only cerebro-spinal fluid and is the commonest form being found in the occipital region. It presents a soft fluctuating swelling which is translucent, reducible on pressure and pulsates with respiration but not with the heart beat. It becomes larger and more tense when the child strains, cries or coughs. Gentle pressure reduces the swelling but causes vomiting and possibly convulsions. The skin and hair are normal over the smaller varieties which tend to remain stationary in size, while the larger ones progressively increase so that the skin becomes thin and finally bursts the child dying from meningitis.

2 **Encephalocele** occurs at the root of the nose. The swelling is less soft, does not transmit light and pulsates synchronously with the heart. Pressure causes convulsions while spastic paralysis and altered reflexes are usually present.

3 **MENINGOCEPHALOCELE** is seen in the occipital region either above or below the level of the tentorium. It is always associated with hydrocephalus and a portion of the posterior cornu of the lateral ventricle may be included in the sac. It is probably incompatible with life.

*Prognosis* is exceedingly poor. Death is likely at an early age and if the child survives it will be subject to fits and of feeble mental development.

*Treatment*—Small simple meningoceles can be excised and the opening in the dura closed, but in nearly every case a hydrocephalus will follow. In other patients aspiration succeeded by firm bandaging may arrest the increase in size.

**Craniosostenosis** is produced by premature fusion of the cranial sutures in childhood. Several deformities result—

- 1 *Microcephaly* when all the sutures are affected. For some reason this does not always produce increased intracranial pressure and blindness does not inevitably result.
- 2 *Oxycephaly* with high forehead and egg shaped skull.
- 3 *Brachycephaly* with broad head.
- 4 *Dolichocephaly* with long head.

The last three are associated with characteristic deformities and are due to premature closures of certain sutures which prevent growth in certain directions and so uneven growth occurs. Increased intracranial pressure, papilloedema and blindness almost invariably result and can be prevented by cutting wide gutters over the fused sutures. There is often no headache and the blindness may be insidious so there should be no hesitation in operating on these cases as soon as they are definitely apparent. *Macrocephaly* on the other hand, is not always a cause of mental deficiency as all the structures of the head are larger than normal. Historical examples of this condition are those of Lord Byron and Bismarck.

## INFLAMMATORY DISEASES OF THE SKULL

**Acute Osteomyelitis** is an inflammatory process due to pyogenic cocci. Its pathology is similar to that in long bones except in certain respects. The infection is rarely carried to the skull by the blood stream but reaches it from a focus of local disease or injury. Thus infected scalp wounds and compound fractures are common causes whilst the bone can be involved by direct spread from the frontal sinus or intracranial suppuration. The inflammation does not necessarily affect both tables at first but later both pericranium and dura are lifted off the bone by the inflammatory exudate. Sequestra form in the same way as in a long bone but take an unduly long time to separate. The pericranium seems unable to produce an involucrum and the defect may be closed only by a thick fibrous membrane although in some cases a new calvarium is regenerated from osteoblasts attached to the dura. The necrosis is limited at first by the sutures to the bone primarily infected but the infection can jump the sutures.

*Symptoms*—The onset is sudden headache local pain and a rigor usher in the disease. The temperature is high (104° to 105° F) and there is a tender swelling over the affected bone. At first tense and

indurated this area softens and fluctuates as pus is formed. A particular type of swelling is seen in certain cases of extradural abscess sometimes associated with a fracture of the skull. It appears some days after the onset of the illness as a localised boggy oedematous tumour to which the name "*Parcival Pott's puffy tumour*" is given.

*Prognosis* in this disease has been completely transformed since the advent of the antibiotics and it is rare to have an infection which will not yield to one of them.

Treatment consists in the aspiration of the abscesses as they appear and the injection of the cavities with the appropriate antibiotic, maintaining all the time a complete readiness to intervene surgically if intracranial suppuration manifests itself.

Treatment should be instituted at the earliest possible moment. The outer table is excised to ensure free drainage to the infected diploe. If signs of extradural abscess are present the inner table also must be removed. The later procedure is a matter of controversy one school advocating radical removal of bone another advising drainage of abscesses as they occur and picking out sequestra when loose. Nafziger's method is ingenious consisting in removing the whole plaque of diseased bone with a generous margin. This removed bone is boiled and kept in safety for six months and restored to its bed after all sepsis has died down. Intensive chemotherapy will be started immediately the diagnosis is made.

Chronic Osteoperiostitis of the skull is usually syphilitic but a number of simple cases occur as a result of a blow or long-continued pressure as for example in Covent Garden porters who carry piles of baskets on their heads. The new bone which takes the form of a node should be chiselled away only if it is causing definite pain.

Tuberculous Disease of the skull is one of the least common manifestations of this infection. It usually occurs within the vault in young people but may be seen in the mastoid process or malar bone. The organisms reach the bone either via the diploic vessels or the meninges. Caries follows the inner table being more extensively diseased than the outer. Headache local pain and tenderness call attention to the condition and an X ray photograph will reveal the caries. It is wise to operate before an abscess makes its appearance for the results of early radical removal are far superior to palliative measures. The disfiguration from radical removal should not deter the surgeon as plastic procedures at a later date will remedy the deformities. The use of streptomycin locally and generally is of great value in obtaining early healing.

Syphilitic Disease of the skull is seen both in the tertiary stage of the acquired form and in congenital syphilis. These manifestations are described in full in Chap XLVII.

### NEW GROWTHS OF THE SKULL

Osteomata of both types occur in the skull their general pathological characters differing in no way from those seen elsewhere. Cancellous osteomata are not common in the skull whereas ivory

*exostoses* are seen only in the bones of the head. They grow from either table projecting inwards towards the brain or outwards beneath the scalp. The ivory osteoma can occur anywhere in the skull but favours the neighbourhood of the organs of special sense and may consequently interfere with their function. These tumours are readily diagnosed by X rays, and their removal is indicated for either pain or deafness. A very peculiar complication of these tumours is cerebrospinal liquororrhoea from the nose when the osteoma involves the accessory sinuses.

*Hæmangiomas* arise in the diploe and cause a characteristic area of destruction of bone.

*Sarcoma* arises either in the pericranium diploe or dura. It is spindle or round-celled and exhibits the utmost rapidity of growth. So true is this that the swelling may be mistaken for an inflammatory process the rapid onset redness heat and softness of the tumour suggesting this type of lesion. Prognosis is hopeless and treatment of no avail.

*Secondary Carcinoma* is commonly met with in malignant disease of the breast thyroid kidney testis and prostate. Frequently a large number of malignant emboli are widely scattered throughout the diploe and X rays show a very typical moth-eaten appearance. The skull may also be involved by direct spread from a squamous celled carcinoma of the face or scalp.

*Osteosarcomatous Metastases* seem to have a special affinity for the skull as does multiple myeloma. *Chloroma* is a peculiar greenish small round-celled tumour having a predilection for the orbit and cranial bones and associated with the blood changes of myeloid leucæmia. *Neurocytoma* of the adrenal medulla tends to metastasise to the orbit and skull bones on the same side of the body as the primary tumour (Hutchinson's syndrome). *Cholesterol deposits* from faulty lipid metabolism occur in the skull in Hand Christian Schuller disease in which blindness may result from pressure on the optic nerve. *Eosinophilic granuloma* is a peculiar bone destroying tumour in the skull bones in the neighbourhood of the orbit. It generally follows trauma and is almost certainly allied to the lipid deposits in the skull bones.

A DICKSON WRIGHT  
R M HANDFIELD-JONES

## CHAPTER XLI

### THE BRAIN AND ITS COVERINGS

**S**URGICAL *Anatomy and Physiology*—So complex is the structure of the brain so diverse and complicated are its functions that it is impossible for lack of space to enter here upon a description of either.

The science of neurology has become a vast specialised subject, and the student must master its essentials before he can aspire to an understanding of the many diseases to which the brain is subject. The intracranial problems which come within the sphere of surgery are concerned chiefly with injury and new growths. Underlying all these lesions is an increase in intracranial pressure which in its turn is dependent on disturbances of the circulation of blood within the skull.

*Physiology of Intracranial Circulation*—It must constantly be borne in mind that (1) the brain and its vessels are enclosed within an unyielding box (the skull) and (2) the vessels inside it are devoid of vaso-motor nerve supply.

Blood enters the rigid box by the internal carotid and vertebral arteries at a pressure equal to that in the extracranial portion of the internal carotid artery viz. about 130 mm. of mercury. It leaves the skull by the internal jugular veins the pressure in which is susceptible to respiratory variations of between minus 5 mm. and 30 mm. of mercury. During its passage through smaller arteries, arterioles, capillaries, venules, veins and venous sinuses, the circulating blood is evidently at successively falling pressures. Nevertheless, the volume of blood leaving the skull under normal conditions must necessarily be equal to that entering. The explanation of these two apparently contradictory facts is that the calibre of the venous outlet greatly exceeds that of the arterial inlet. A large quantity of sluggishly moving blood is contained in soft-walled easily compressible venous sinuses just before leaving the skull. It is evident that these latter can accommodate themselves to a considerable external pressure before their calibre is diminished to the point at which it would approximate to that of the arteries. Up to this moment the only result would be to accelerate the

## EFFECTS OF INCREASING INTRACRANIAL PRESSURE

These can best be illustrated by taking as an example a persistently increasing hæmorrhage from the middle meningeal artery. These effects to which the clinical picture is closely allied will be described in three stages.

**Stage I.**—Since the skull is rigid the escaping blood must displace some of the intracranial contents and the most easily compressible structures will be the first to feel the effects. Thus the thin walled venous sinuses will be slowly pressed upon, so that their capacity diminishes. The process continues until the calibre of the venous outlet has been made equal to that of the arterial inlet. Venous blood will be expelled from the skull at a greater rate than normal but is not impeded in any way. Clinically then, this may aptly be termed the *silent stage*.

**Stage II.**—After this point has been reached further hæmorrhage will compress the venous channels still more with the result that the flow of blood is now definitely obstructed. A condition of venous congestion is established and experimentally this has been demonstrated by the appearance of cyanosis of the brain. Clinically this results in increased excitability in all its areas the *stage of irritative phenomena*.

**Stage III.**—If bleeding still continues the blood can find more space only by compressing the capillaries as the venous sinuses are already collapsed. Within the skull the capillary pressure is synonymous with that of the brain tissue so that in fact the brain itself is being compressed. Experimentally this is demonstrated by the sudden transition from the blue colour of cyanosis to the dead white of anæmia. Clinically this may be translated into the *stage of paralysis*.

**Clinical Picture.**—A The brain regarded as a whole. The following table modified from Wilfred Trotter and Julian Faylor in Choyce's "System of Surgery" gives a concise idea of the leading symptoms

	STAGE II	STAGE III
	<i>Cerebral Hemisphere</i>	
Consciousness	Irritability delirium slowness drowsiness	Coma
Motor cortex	Rigidity Jacksonian fits	Hemiplegia, exaggerated reflexes, positive Babinski's sign absent abdominal reflexes.
	<i>Midbrain</i>	
Oculomotor nerve	Contracted and sluggish pupil.	Dilated and fixed pupil
	<i>Bulb</i>	
Respiratory centre	Deep slow breathing	Slow gasping irregular breathing
Cardiac centre	Slow full pulse	Rapid small, weak pulse
Vasomotor centre	Rising blood pressure	Falling blood pressure



*B* The brain in its component parts. The illustration given assumes that the brain is a solid entity occupying a simple chamber. Such of course is not the case for the falx cerebri and the tentorium subdivide the cavity, so that the two cerebral hemispheres and all brain tissue lying below the tentorium can be regarded as three separate structures. These are not necessarily affected either simultaneously or equally.

In practice the successive stages described above although perfectly correct do not involve the brain as a whole but the effects of increasing pressure are first felt in the neighbourhood of the injury. Symptoms will be primarily irritative and later paralytic and those parts immediately in contact with the hemorrhage must be more seriously affected than those at a distance. Thus in the early stages the cerebral cortex adjacent to the blood clot will be anæmic, *i.e.*, paralysed, whilst the deeper and more distant surface areas in the same hemisphere are cyanotic *sc.* in the irritative phase. Later the whole of one half of the cerebrum will exhibit paralytic phenomena, whereas the opposite half and the mid brain are in a state of irritation. Clearly the whole brain cannot be equally involved unless the patient is past all hope of recovery. The clinical picture of 'Head Injury' must vary greatly according to the site of the blow and the nature of its effects. Nevertheless this general description, if constantly borne in mind, will simplify the student's task in understanding those different lesions, a description of which now follows.

## RESULTS OF HEAD INJURY

### CONCUSSION

Nothing is gained by long discussion of the many theories purporting to explain the cause of concussion the exact nature of which remains unknown.

*Symptoms*—Severe concussion presents a characteristic picture although this is usually seen only by eyewitnesses of the accident and rarely by the surgeon. Its onset immediately follows the blow. The victim having been felled to the ground, lies in a flaccid heap in the exact position into which he has collapsed. There are complete loss of consciousness and absolute muscular relaxation, which latter may lead to incontinence of both urine and feces. Pulse and respiration are barely perceptible the former being either rapid or very slow. The face is pale cold and clammy the pupils are dilated and do not react to light. To the casual onlooker the victim appears to be dead as indeed may be the case in a very small percentage of such accidents. In the majority this near approach to death lasts a few moments (at the most two to three minutes) after which signs of recovery become apparent. The pulse can be felt at the wrist, weak respiratory movements are visible and the pupils now react to light. Almost immediately an attack of vomiting occurs and the physical effort entailed raises the blood pressure. The vital centres are once more

revived with blood consciousness abruptly returns and muscular control is re-established

Concussion is not always of this severe type and many milder degrees occur. A blow may be followed by a momentary attack of unconsciousness or merely of dizziness. A not uncommon example is that of the player knocked out by a heavy tackle at rugby football. After a few moments flat on the ground a somewhat dazed and giddy man resumes his place in the field which he attempts rather ineffectually to keep. If given the ball at an opportune moment he is likely to score even against unexpected odds. In the changing room afterwards and at home that evening he will have no recollection of the game or his part in it.

Between these extremes many variations occur and it is important to review the results which may follow

1 Severe concussion may lead to death which in some cases is instantaneous

2 Severe concussion is almost certainly associated with grave lesions of the brain or of intracranial blood vessels. The unconsciousness of concussion will either merge gradually into the coma of severe brain injury or pass off completely—even if later it reappears

3 Uncomplicated concussion quickly passes into the post-concussive phase. This includes headache, giddiness, nausea, sleeplessness, irritability, restlessness and a feeling of weakness and insecurity. These vary in number and degree in different patients in some of whom complete recovery follows within forty-eight hours whilst in others distressing sequelae may persist for a long time. One of the most characteristic features of all grades of concussion is the complete loss of memory of the actual accident and of the few minutes preceding it as well as the succeeding two to twelve hours.

*Treatment*—There is no indication for strenuous resuscitative measures. The patient is merely kept horizontal and warm until either he recovers consciousness or drifts into the coma of cerebral laceration or compression. A rapid neurological examination should be made at this stage although rarely is any information of value obtained. If there is a laceration of the scalp this should receive attention.

During the next twenty four hours the patient must be kept in bed and watched with the utmost care and attention. The pulse rate is recorded on a special chart every half an hour. During this period repeated examinations by an expert neurologist should be carried out. In favourable cases the patient will improve and give little cause for further anxiety. In others the symptoms and signs of intracranial injury will begin to manifest themselves and it is for the earliest of these that a close watch must be kept in every patient.

### CONTUSION AND LACERATION OF THE BRAIN

*Pathology*—The difference between contusion and laceration is one merely of degree. The pathological processes which result are (1) hæmorrhage which may be either from surface vessels or into the

brain substance, (2) oedema of the brain, and (3) delayed softening of the damaged area. Before defining these more exactly it is necessary to inquire how injuries of the brain occur. Direct Injury is produced immediately beneath the point of application of the force and will obviously vary in extent with the degree of violence, the presence and type of fracture and of foreign bodies. Injury by Contrecoup is less easy though equally important to understand. At the moment when a heavy blow falls upon the skull, the force travels from the point of impact in a definite direction through the brain to reach the skull at a point along this axis opposite to the area primarily struck. At the time of injury the brain is momentarily displaced and comes into violent contact with this zone of bone. This part of the brain therefore may be contused or lacerated with less equal or greater severity than that immediately below the actual point of trauma. This is known as Injury by Contrecoup. In the localisation of intracranial injuries this may produce a most perplexing combination of symptoms and signs and must never be forgotten when a head injury is being examined.

Hæmorrhage follows a rupture of the vessels either in the meninges on the surface of the brain or within its substance. It is evident that it may be of varying degrees of severity. A large vessel rupturing into the subarachnoid space may bleed profusely and cause death within a few moments. Usually it is of slower occurrence and more limited in extent.

Bleeding into the brain itself may occur as one large hæmorrhage or as focal points scattered throughout its substance especially along the axis of the harmful force and at the area of contrecoup.

**Oedema.**—The brain substance in the neighbourhood of the lesion becomes cedematous in the same way as does any other soft tissue after injury. Oedema of the brain however assumes an altogether unusual significance because of the inelastic skull within which it is contained as a result of which the space available is strictly limited. The effusion of fluid causes venous engorgement in the tissues surrounding the contused or lacerated area, but the pressure of the oedema can rarely if ever rise to such an extent that anæmia takes the place of venous congestion. It is clear that the symptoms will be those of irritation and not of paralysis.

In many cases there will be multiple focal lesions of oedema and hæmorrhage along the axis of the causative force together with a possible contusion at the zone of contrecoup. The extent of oedema therefore is not localised to the lacerated area of brain beneath the site of injury and consequently the clinical picture of irritation is likely to be widespread even if not severe.

**Delayed Softening** of the damaged area of brain may occur after several weeks. If a blood vessel of any size is involved in this process a severe hæmorrhage occurs quite suddenly with a fatal result. This condition is known as Sp<sup>h</sup> Apoplexie of Bollinger.

**Clinical Picture**—The widespread diffusion of the oedema makes a clear-cut description impossible. There may be localising signs as a result of interference with the functions of damaged areas of brain.

tissue but chiefly the clinical condition is dominated by the effects of oedema.

**Cerebral Irritation** is the term used to describe the state of a patient after concussion has passed off. It must clearly be understood that it does not imply that the cerebral cortex is being irritated by blood, depressed fragments of bone or other foreign substance but that the brain is in so excitable a state that it responds more easily and more violently to stimuli than it would normally do.

The stage of post-concussive recovery is somewhat protracted signs of shock persist and return to full consciousness is delayed. Within twelve hours oedema is sufficiently advanced to produce the state of irritation. The patient complains of a severe headache, nausea and dizziness all of which are instantly increased by attempted movement for which reason he lies motionless and silent. He will be found curled up on one side with trunk and limbs flexed. The eyelids are kept tightly shut for there is marked photophobia. Temperature is slightly raised to but not exceeding 100° F, pulse rate is slow (between 60 and 70) but the volume remains good, while respiration is usually quiet, regular and normal in rate. Such is the picture as long as the man remains undisturbed, and the true state of affairs is not revealed until an attempt is made to question or examine him. Such interference is bitterly resented and he demands to be left alone. If the interrogation is pressed, he becomes noisy and angry mutters or shouts and throws himself about in the bed. Attempts to examine the pupils are strenuously resisted. Later, especially during the night this irritability may pass into delirium and restlessness so that gentle restraint may be necessary. These are sometimes indications that the intracranial lesion is increasing in extent and severity. As a rule however a patient with typical cerebral irritation will not die from his injuries.

This stage of excitability lasts for periods varying between forty eight hours and fourteen days after which a gradual improvement sets in but a state of mental confusion is apt to persist for a considerable time.

Cases of severe laceration as a rule pass to an early fatal issue with rising pulse and temperature and terminal oedema of the lungs. The onset of bubbling in the trachea is the most ominous of all signs in head injuries and indicates a complete cerebral breakdown rather than a terminal broncho-pneumonia. If a miracle occurs and the cranial condition improves it is amazing to find how quickly the bronchial mucus disappears and the pneumonia clears up.

**Treatment** aims at the avoidance of all exciting stimuli and the reduction of increased intracranial pressure. The patient must be kept completely quiet in a darkened room. Highly nutritious food in fluid form must be given and is fortunately well tolerated. In the unconscious patient feeding has to be done by a fine rubber tube passed through the nostril and reaching the stomach. Careful attention to the action of both bowel and bladder is important. If signs of high intracranial tension appear lumbar puncture helps especially in the relief of headache. It must however be done very carefully. A rubber

tube and glass manometer are attached to the spinal needle and the fluid allowed to run over the top of the manometer which is slowly lowered so that half an hour is spent in reducing the pressure to normal high limits i.e. 100 mm. of water. Together with this it is wise to administer  $\frac{1}{2}$  oz. of magnesium sulphate in 2 oz. of water daily or if the patient is unable to swallow 8 oz. of 50 per cent solution of the same salt is run warm into the rectum. A still stronger method of bringing down the pressure is to inject intravenously (Weed and M Kibben's method) 100 c.c. of certain hypertonic solutions, of which 50 per cent. glucose and 15 per cent. saline are suitable examples. They cause a rapid absorption of oedema fluid into the circulation by osmotic action and, when judiciously used are of the greatest life-saving value.

*Restlessness, noise and excitability* may demand the use of sedatives. Morphine and its derivatives should not be used, but 3 gr. of sodium luminal intramuscularly is the best sedative for these cases and paraldehyde by intravenous injection is also of great value when the patient is endangering his life by his violent behaviour.

### COMPRESSION OF THE BRAIN

This is produced by an increase of intracranial tension, the sequence of events in which has already been described. It may be due to intracranial hæmorrhage increasing oedema of the brain, inflammatory lesions and tumours. Clearly the rapidity with which symptoms appear varies with the cause of the compression: thus those of hæmorrhage will be obvious within a few hours, those of abscess are delayed for some weeks, while a tumour may remain silent for many months or even years.

The term compression is established by long usage but its use is open to grave criticism. Too frequently it is used to describe the later stages of increasing intracranial pressure. These it will be recalled, are due to *anæmia of the brain* and are manifested by paralytic symptoms. Herein lies the danger for this interpretation must result in failure to recognise the earlier signs of increasing tension. It should clearly be understood that the term "compression of the brain" is here used to cover both the pathological changes due to alterations in intracranial circulation and the clinical pictures with which they are associated.

*Symptoms and Signs*—After a severe blow on the head concussion is an immediate result. This is followed by return to consciousness, except in those cases in which death occurs at once. No matter what may happen afterwards be the intracranial injuries grave or trifling, this return to consciousness is almost invariably present. It may be so brief as to be momentary or it may last for many hours before the patient slowly sinks into unconsciousness. If the student will turn to the beginning of this chapter he will understand that this period of consciousness corresponds to Stage I—i.e. the silent stage of increasing intracranial tension. The quantity of blood and the speed with which it is extravasated affect the relative duration of the stages of

irritation and paralysis but every case does pass through these definitely recognisable phases. It will make the description more clear if each system is taken individually.

**A Alterations in Consciousness.**—Middle meningeal hæmorrhage provides a classical picture. The initial concussion is succeeded by normal consciousness for several hours. With the onset of irritation the patient becomes excitable, irritable and violent. His mental condition remains perfectly clear but he is not really responsible for his actions. As the pressure increases he is offensive, pugnacious and resentful and is in fact an exceedingly dangerous automaton. Later consciousness is lost and wild delirium follows. Finally as anæmia of the brain occurs the patient rapidly sinks into coma.

If the hæmorrhage is sub-dural and extensive this sequence of events is greatly accelerated. The period of consciousness is momentary and the stage of excitation passes almost immediately into coma, to which the patient rapidly succumbs.

On the other hand a very slow hæmorrhage will present a delayed and somewhat variable picture until the limit of toleration is reached when coma abruptly appears.

**B Motor Cortex.**—If the injured area includes the motor cortex and pyramidal tract the irritative stage is marked by muscular rigidity and Jacksonian fits. The muscles affected depend upon the site of injury in the brain but the whole length of the motor cortex is frequently involved. The defects are naturally seen on the opposite side of the body to the brain injury. As pressure increases paralysis will occur and it is possible at some stage to find paralysis of the opposite half of the body and irritative phenomena on the same side as the cerebral damage.

**C Changes in the Pupils** are of the greatest value in diagnosis and can be explained in tabular form, thus —

RIGHT-SIDED CRANIAL LESION

	Right Pupil.	Left Pupil.
Early	Contracted and sluggish, i.e., irritative.	Normal.
Medium	Slightly dilated and fixed, i.e., early paralytic.	Contracted and sluggish, i.e., irritative.
Late	Widely dilated and fixed oval, i.e., late paralytic.	Slightly dilated and fixed, i.e., early paralytic.

**D Respiratory Centre.**—In the irritative phase respiration is deep and slow in the paralytic stage stertorous rapid and bubbling. Complete paralysis is an extremely grave sign, but provided the patient can be kept alive by artificial respiration he can still be saved if the pressure on the bulb is relieved.

**E Cardiac Centre.**—The pulse rate is one of the chief indications of changes in the cranial circulation, and a half hourly record must always be kept. In Stage II it is of full volume but slow falling as low as 30 per minute. Later it changes to a rapid small and feeble

wave The falling pulse rate therefore is an early indication of rising tension the importance of which cannot be exaggerated.

*F Vasmotor Centre.*—Cushing's vasomotor reaction is probably the most perfect example of the defence mechanism in the human body It consists in successive elevations of blood pressure designed to preserve the blood supply to the vasomotor centre in face of a steadily increasing intracranial pressure which is threatening to destroy the vitality of the life-centres in the bulb It works in this way the increase in tension will reach a point at which the circulation through the bulb is impeded immediately the vasomotor centre produces a constriction of the splanchnic vessels by which means the blood pressure rises and the bulb is adequately supplied with blood After a time the tension beneath the tentorium has risen still further so that once again the vital centres are imperilled Again the vasomotor centre sends out its SOS message and the blood pressure rises still higher Again and again is this cycle repeated until blood pressures as high as 400 mm of mercury are recorded Cushing's explanation proves that this increase in blood pressure is a life-saving measure, and under no circumstances must misguided steps be taken to reduce it as for example by venesection.

Occasionally this steady rise in blood pressure does not occur but in its place the *Cheyne Stokes phenomenon* is seen. The vasomotor response is periodic and the brain is subjected to alternating phases of activity and inaction In the former the blood pressure is high and there is an adequate circulation throughout the brain, while in the latter the blood pressure is low During the period of inaction the patient lies completely still as if dead even respiratory movements being absent During the phase of activity respiration returns, each succeeding movement gathering strength and depth till a maximum is reached the pulse likewise gains in volume and pressure Muscular movements return and the patient regains semi-consciousness As this phase dies away there is a fading of these functions, until once again the patient lies as if dead.

*G Other Non focal Symptoms*—Headache giddiness and vomiting are present in all brain injuries Interference with speech and all special senses is present but is rarely of value in diagnosis owing to the rapid approach of impaired consciousness.

*Differential Diagnosis*—When the facts of an accident are fully known the diagnosis should not be in doubt Occasionally however an unconscious person is found and no history can be obtained. This type of case may give rise to great difficulty.

The conditions which cause confusion are (a) alcohol and opium poisoning (b) coma due to uræmia and diabetes and (c) other intracranial lesions which produce increased pressure e.g. meningitis cerebral hæmorrhage thrombosis embolism, abscess and tumours.

Most of these diseases should not lead to difficulty in diagnosis since they have certain characteristic features But alcohol poisoning presents so many points of similarity that it has been responsible for many disastrous mistakes The fact that a patient smells strongly of alcohol cannot be considered as conclusive evidence for a drunken

man may fall and sustain a severe head injury while the first impulse of every eyewitness of an accident is to administer brandy to the victim.

During the stage of excitability both the alcoholic and the patient with compression are in a similar state of excitement irritability and aggressiveness and in the more advanced stages both are delirious. Nevertheless there is one point of difference between them. It has been shown that compression of the brain produces a state of dangerous automatism the patient cannot be influenced in any way and is made more violent by even the most gentle and kindly ministrations. The alcoholic on the other hand is nearly always amenable to careful handling and can be persuaded however reluctantly to do what is wanted. Later drunken sleep and compressive coma present such obvious differences that no difficulty should be experienced. There must always be one golden rule in all these cases. If the slightest doubt exists in the observer's mind, the patient must be admitted to hospital and not sent to a police station. It is better that a hundred drunken men should enjoy a night's lodging in hospital than that one case of head injury be found dead in a police cell on the following morning.

*Treatment* is directed towards the cause. In the presence of symptoms of gradually increasing intracranial pressure a decompression and ligature of the bleeding vessel is the ideal procedure. Many patients die before any such treatment is possible whereas a large number never reach that stage at which decompression is necessary.

The *after treatment* is of the greatest possible importance if disastrous sequelæ are to be avoided. Two things need special emphasis. Firstly rest is absolutely essential in all head injuries. Patients quickly become restive in the face of enforced idleness and must be allowed to get up and return to work. Except in mild cases every patient must be kept in bed for at least twenty-eight days. A darkened room absence of noise rigid exclusion of all visitors and prevention of worry are essentials of treatment. After one month's work permitted only after complete cessation of symptoms. Secondly a small percentage of cases require operation in the early stage so important is this decision that the closest co-operation between rologist and surgeon is necessary to yield the best result.

### INTRACRANIAL HÆMORRHAGE

**Extradural Hæmorrhage** is of rare occurrence and is usually from the middle meningeal artery which is torn across during fracture of the temporal fossa. The clinical picture has already been described. The sequence of events is concussion and a lucid interval lasting from thirty minutes to twenty-four hours and a story of prolonged excitability passing eventually into coma. Typical pupillary changes are present and the diagnosis should never be in doubt especially as in the period before deep coma becomes established a hemiplegia with or without aphasia can be readily demonstrated. This together with the position



of the fracture on the X ray and the fixed pupil indicates the side for operation

The condition is easily dealt with. A straight incision (Fig 455) is made which allows the temporal bone to be perforated the clot is then sucked and washed out. If the bleeding point is difficult to discover the foramen spinosum should be exposed and the artery coagulated by diathermy but almost invariably, after the clot has been removed the slight oozing can be dealt with by a small cigarette drain for twenty four hours

The extreme urgency of these cases must be appreciated an hour's delay in operating may make the difference between death and complete recovery

Subarachnoid Hæmorrhage is found in nearly all fatal cases of head injury although death may actually be due to laceration of the brain produced by coup or contrecoup. The hæmorrhage may be extensive and rapidly fatal or small and localized. The clinical picture therefore differs from that of the classical middle meningeal hæmorrhage only in the duration of the various stages. There are other chronic types of subdural hæmorrhage arising from head injuries quite often, but not always of minor degree generally in males after the age of 40 years. In this type the patient after the accident complains of head aches irritability and photophobia this condition slowly passes and about one month later he is alarmed to find symptoms such as hemiplegia, aphasia and drowsiness returning. Progressive mental changes may be severe and finally coma sets in. Exploration should be carried out by multiple trephine holes on the suspected side and the blood clot washed and sucked out from one trephine hole to the next. In certain cases the collection of blood will have formed a loculated cyst to which the name Subdural Hæmorrhagic Cyst is given. Should this be found at operation the trephine holes which have been purposefully placed, can be linked by a Gigli saw and a flap turned down after which the cyst can be removed with its enclosing membrane. The possibility of bilateral hæmatomata should always be kept in mind, and the making of small bore holes on the opposite side carried out if there is the slightest indication. These conditions are usually found close to and on either side of the superior longitudinal sinus. The reason for the long delay between injury and operation in these cases lies in the fact that the blood escapes into the subdural space and does not communicate with the cerebrospinal fluid in the subarachnoid space. It is probable that after lying for a time osmotic processes get to work and the volume of the encapsulated clot increases and pressure symptoms appear.

**Delayed Hæmorrhage :** Spät Apoplexie of Bollinger has already been described (p 300)

**Hæmorrhage from the Venous Sinuses** is not common in civilian practice. The venous blood pressure is so low that little bleeding will occur unless the dura is torn. Even so injuries to the venous sinuses are unlikely to cause serious trouble unless followed by thrombosis or infection.

**Intracranial Hæmorrhage in Newborn Babies.**—During an obstructed labour a subdural hæmorrhage rarely occurs inside the fetal skull

It is caused by moulding of the bones and injury to the superior longitudinal sinus. There will be some difficulty in getting the child to breathe and its general condition gives rise to considerable anxiety. After a few days one of the limbs is found to be paralyzed and later convulsions appear. The recognition of this condition in newborn infants is difficult in the absence of hemiplegia but extremely important. The cyst should be searched for with the needle on both sides of the head and repeatedly aspirated as recommended by Ingraham. After a few weeks when the general condition improves exploration for removal of the fibrous capsule should be carried out. Failure to do this will result in impairment of cerebral growth with resultant hemiplegia and mental retardation.

### SEQUELÆ OF HEAD INJURIES

**Traumatic Neurasthenia** is a common and sometimes very troublesome result of head injury especially when litigation is pending. It includes a change for the worse in the patient's mental outlook and disposition. He complains of headache, giddiness, inability to concentrate, insomnia and phobias of various descriptions. He believes himself unable to work and is consumed with worry and anxiety. Treatment is difficult but consists chiefly in prolonged rest. Operation can do no good, but the favourable settlement of claims for compensation may work wonders.

**Headache** is a very common and distressing sequel to many head injuries. Pain is produced or aggravated by violent exercise, stooping, worry, mental or ocular effort and changes in the weather (barometric headache). Pain localised to a small area is likely to have an organic cause such as scarring and thickening of the meninges or damage to the brain. These latter cases may benefit by decompression.

**Epilepsy** takes the form of either grand mal, petit mal or focal, i.e. Jacksonian type. Encephalography should be carried out in these cases in one of three ways: (a) *réparage* in which 20 c.c. of air are injected by lumbar puncture, no fluid being withdrawn; (b) replacement of 70 to 150 c.c. of cerebrospinal fluid by a slightly less quantity of air or oxygen; or (c) 50 to 70 c.c. injected by external puncture. Skiagrams may show obliteration of the subdural space by adhesions or cyst formation and operative procedures are planned accordingly.

A damaged area of brain, the focus of epileptic seizures, can often be located by electro-encephalography. The Berger waves showing a slowing and increased amplitude over these areas. If good localisation is obtained and increased amplitude over these areas, exploration and excision of the damaged cortex are always worth doing and produce 50 per cent of favourable results in those who do not respond to the usual anticonvulsant drugs (luminal and epanutin). During the course of the operation electrical readings from the exposed surface may be of value as suggested by Earl Walker who maintains that the brain substance adjoining the scar originates the abnormal waves rather than the scar itself, so that excision of the scar alone may be inadequate.

especially on the same side as the lesion. This weakness does not involve the face and the affected muscles are flaccid (Fig. 436).

*Treatment*—In every case energetic chemotherapy is instituted immediately the diagnosis is made. If the abscess is secondary to middle-ear disease or frontal sinusitis these must be treated radically. The abscess itself is aspirated through a small burr hole and injected with a solution containing 100,000 units of penicillin and 0.1 gm. of streptomycin and 2 c.c. of thorotrast. Future injections consist of penicillin or streptomycin alone according to the sensitivity of the organism. This method is so effective that all other methods have been superseded. The thorotrast will outline the cavity of the abscess and if X rays reveal its persistence in any size it may be dissected out like a tumour. If in spite of the aspirations and chemotherapy



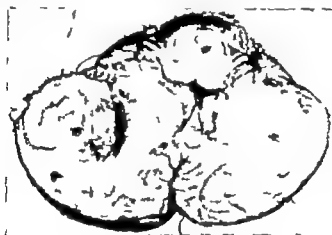

FIG. 436

Cerebellar abscess.

the patient's condition deteriorates there should be no hesitation in opening widely and removing all infected tissue (Lebeau). There need be no fear of meningitis even if the ventricle is opened with adequate chemotherapeutic cover. The disaster of rupture of the abscess into the ventricles (pyocephalus) has lost its inevitably fatal outcome with the help of chemotherapy and ventricular lavage.

### SINUS THROMBOSIS

Thrombosis of the cranial venous sinuses may follow suppuration in the mastoid air cells (lateral sinus) and in the frontal sinus (superior longitudinal sinus). When the lateral sinus thromboses in ear cases rigors occur and the patient becomes very ill, often with a tender swelling in the neck over the jugular vein. Sometimes the nerves which share the foramen lacerum medium with the jugular bulb become involved producing the jugular syndrome of IXth, Xth and XIth cranial nerve palsies. The treatment consists in proximal ligation of the jugular vein after opening the sinus in the mastoid wound. The superior longitudinal sinus thrombosis is more serious and paralysis of both legs may develop and spread to the arms as a result of

infarction of the motor cortex. This syndrome is associated with the names of Sargent and Holmes. Other cases of thrombosis occur as a result of trauma and operations and others in debilitating illnesses such as gastro-enteritis in children chlorosis in young girls typhus etc. This type is known as marantic thrombosis.

The cavernous sinus may thrombose spontaneously and thus being a non-septic process a large number of cases recover. Septic thrombosis follows in the wake of orbital cellulitis facial erysipelas carbuncle of nose or upper lip severe dental sepsis and otitis suppuration. In facial cases the septic process is carried by the ophthalmic vein and in aural cases by the petrosal sinus. The appearance of a case of this condition is unmistakable the lids being terribly swollen the eyeball protruded and fixed the pupil inactive and the eye blind while the fundus if it can be seen through the hazy media of the eye shows hæmorrhages and intense congestion. The patient suffers most agonising pain and, of course has signs of severe septic infection. Penicillin has transformed this situation which always ended fatally previously. After the septic storm has subsided pyæmic abscesses in the lungs and empyema may require drainage as may a residual orbital abscess.

## HYDROCEPHALUS

Hydrocephalus is a condition of dilatation of the ventricular system. In congenital cases it is observed at birth or soon after and because the cranial bones are unfused the head goes on enlarging and the bones never join completely (Fig 437). In acquired adult cases the same enlargement of the head is not permitted and that of the ventricles is at the expense of the compressed brain tissue. The cases due to tumours of the 3rd ventricle and posterior fossa need not be considered as the treatment of the hydrocephalus is the removal of the tumour or a short craniotomy operation such as Dandy or Torkildsen recommend.

There is another group due to post-inflammatory obstructions of the cerebrospinal fluid pathways. Meningococcal meningitis causes a large number of such cases but there are others of unknown etiology. The obstruction occurs at the foramen of Majendie the aqueduct of Sylvius or at the opening in the tentorium at the first two sites the cavity of the hydrocephalus does not communicate with the spinal theca whereas it does so in the third position. The terms closed and communicating hydrocephalus describe the two types. They are easily separated by the injection of 10 c.c. of air into the spinal theca in the sitting position and an X ray of the head will demonstrate obstruction by dividing adhesions or evacuating cystic collections. Some ventriculography and operation should be undertaken to free the obstructing results are obtained but unfortunately in many cases the adhesions re-form after operation and the condition recurs. Tuberculous meningitis cured by streptomycin now causes a number of cases.

Other ingenious operations have been designed for hydrocephalus as for example —

Dandy's operation viz the removal of the lamina terminalis (anterior wall of the 3rd ventricle) by the same route as for pituitary tumour

Cerebellar decompression with removal of the posterior arch of the atlas and axis in cases in which the foramen magnum is occupied by the cerebellar tonsils. These cases mostly occur when spinal meningocoele is present. This peculiar pressure cone produces the Arnold-Chiari syndrome



A



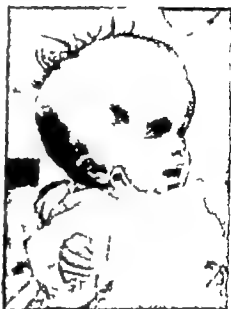

B

FIG 437

A and B, two views of a baby with hydrocephalus.

Another procedure is to coagulate the genu of the choroid plexus through a ventriculoscope hoping to destroy the tele choroides and so connect the ventricle to the cisterna ambiens

Heile's operation consists in anastomosing the pelvis of the kidney to the spinal theca after nephrectomy thus permitting drainage of the cerebrospinal fluid into the bladder (communicating hydrocephalus)

Tracy Putman's suggestion is to diathermize the choroid plexuses through a trephine hole over the convexity of the brain using the ventriculoscope—an instrument somewhat resembling the cystoscope

Torkildsen's operation consists in introducing a plastic polythene tube into the lateral ventricle and carrying the tube down and fixing the other end in position in the cisterna magna by anchoring stitches to the dura. This operation is excellent when the hydrocephalus is due to (1) stenosis of the Sylvius aqueduct (2) Rathke pouch dermoids occluding the third ventricle (3) pineal tumours

A. DICKSON WRIGHT

R. M. HANDFIELD-JONES.

## INTRAORANIAL TUMOURS

The classical triad of headache vomiting and papilloedema are produced by increase of intracranial pressure either from the mass of the tumour and its surrounding oedema or from hydrocephalus in which latter case the growth interferes with the fluid pathways in the 3rd or 4th ventricles. To this triad must be added epilepsy generalised or local which is the initial symptom in a large number of cerebral tumours and even occasionally in cerebellar neoplasms. Change of personality and loss of vision of any type should also be regarded as possible indications of tumour. In children the head is enlarged and gives a cracked pot sound on tapping (MacEwen's sign).

*Methods of Localisation.*—*A Clinical Signs.*—1 Above the tentorium these are generally produced by interference with (a) the motor or sensory cortex shown as hemiplegia or hemianæsthesia and (b) the visual cortex or optic radiation shown as homonymous hemianopia when the whole radiation is affected or a quadrantic homonymous defect when only a portion is affected as occurs for example in tumours of the temporal lobe. Involvement of speech or writing centres is also of value. Epileptic seizures of Jacksonian type may indicate a localisation in the motor cortex while unguate fits with anæmia of smell suggest temporal lobe growths. Incontinence points to frontal tumour as do mental deteriorations such as Witzelsucht (inordinate grinning) or Seelenlahmung (loss of culture). Anæmia is a sign of frontal lobe tumours and may affect one or both sides according to the involvement of the olfactory nerves.

2 Below the tentorium there are special signs which in vermis tumours may be absent even in advanced cases. Vertigo and ataxia are common signs the latter is sometimes shown in the hands by an inability to perform rhythmical co-ordinated movements (dys-diadochokinesia). Involvement of any of the cranial nerves from Vth to VIIIth also points to posterior fossa tumour.

*B X Ray Indications.*—*General Signs* of tumour are those of increased intracranial pressure namely atrophy of the posterior moid processes (Fig 442 2) increase of the indentations of the inner table produced by the convolutions (copper beaten skull or convolutional atrophy) and, in children spreading of the sutures and even increase in size of the foramen magnum. The shadow thrown by pineal calcification visible after the age of 30 years may be shifted to one side or other by the presence of a tumour.

*Localising Signs* are of great importance and are likely to pass unobserved unless specially looked for—

- 1 Erosion rarefaction or hyperostosis of overlying bone
  - 2 Increased vascularity of bone due to the nutrient meningeal vessels of the tumour
  - 3 Calcification in the tumour or its pedicle
  - 4 Enlargement of optic foramen in chiasmal tumours
  - 5 Enlargement of internal auditory meatus in acoustic tumours
- Ventriculography* devised by Dandy is of the greatest value in the localisation of tumours and although it has a definite mortality

rate thousands of lives have been saved by its help in the accurate planning of operations. Air is introduced into the ventricles through burr holes made 4 cm. to each side of the midline on a line 10 cm. above the external occipital tuberosity. After opening the dura a blunt needle on each side is passed between blood vessels in the direction of the inner canthus of the eye and at a depth of about 7.5 cm. the body of the ventricle is entered. The patient's head is then turned on one side and the fluid flows from the bottom needle, air entering the upper one. When the ventricles are empty the needles are removed the wound closed and X rays taken from the

dilatations and deformities of the ventricles the localisation is made. When the lumbar puncture pressure is not high air can be introduced through the needle (encephalography) and frequently good ventricular pictures are obtained by this much simpler method.

The ventricular pattern in normal cases is very constant. The side-view can be well memorised by regarding the lateral ventricles as shaped like an attenuated cap of liberty enclosing Napoleon's hat (3rd ventricle) complete with its cockade (middle commissure) and hanging on from the 3rd ventricle a boy scout's hat (the 4th ventricle) (Fig 438). The anterior horns are filled when the patient lies on his back, and the occipital horns when lying on his face.

In the normal anterior view the ventricular outline resembles a headless butterfly the upper wings are the bodies of the lateral ventricle and the lower ones the frontal horns and the body of the butterfly is the 3rd ventricle.

*Arteriography* is another method of localising aneurysms and tumours of the brain. 15 cc of Diodone 30 per cent are injected rapidly into the common carotid artery exposed under local anaesthesia and, as the injection is finishing a picture is taken which shows the arteries and, two seconds later another shows the cerebral veins. Injection of the vertebral artery has also been done for lesions of the cerebellum. The position of the tumour is determined by the displacements of the main blood vessels or by visualisation of the blood supply of the tumour itself. Filling of an aneurysmal cavity or arteriovenous communication will also give an accurate diagnosis of these conditions (Fig 439). The intra-arterial injection of the opaque media is often done now without exposure of the artery.

*Electro-encephalography* is the latest method of localising brain lesions especially tumours. The minute action currents of the brain are rendered visible by cathode-ray apparatus the amplitude of the waves being increased and their periodicity reduced when the electrode lies over a lesion.



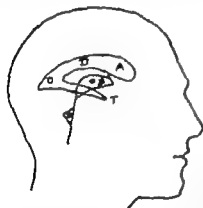

FIG 438

Diagram showing approximate shapes of ventricles. A, D, O, T the lateral ventricle (cap of liberty). B, third ventricle (Napoleon's hat), the dot in the centre of which is the middle commissure. C the fourth ventricle (boy scout's hat).





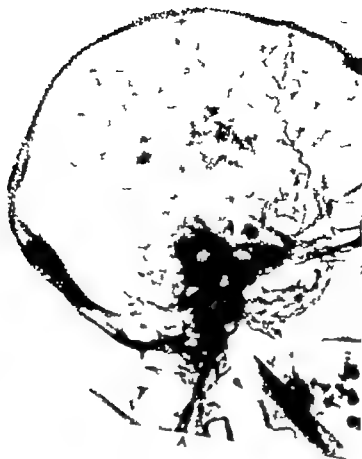

Intracranial tumours of which over 50 per cent are benign provide the bulk of all surgical work of the head. As in few other parts of the body do benign growths preponderate to such a degree the results of this type of surgery are very satisfactory. It is clear however that exact localisation is all important.

### TUMOURS OF THE BASE OF THE BRAIN

Comparatively easy is the diagnosis of many of these growths because they produce such definite syndromes owing to their proximity to the cranial nerves. The *First Group* consists of tumours in the neighbourhood of the optic nerves. These are —

- 1 Pituitary adenomata—with eosinophil basophil or neutrophil cells
- 2 Suprasellar cysts
- 3 Suprasellar meningiomata.
- 4 Gliomata of the optic chiasma.

Pituitary Tumours (Fig. 440) betray their presence by their endocrine

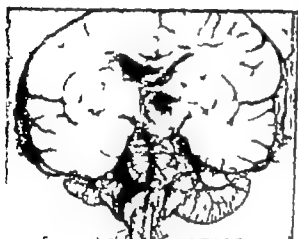

FIG. 440  
A pituitary tumour

effects and by the pressure they exert upon the optic nerves. The visual field changes are characteristic being due to chiasmal pressure. The decussating fibres from the nasal halves suffer and so the temporal fields are lost at first (bilateral temporal hemianopia) but later complete blindness may result and once optic atrophy has supervened all hope of recovery of sight is gone. These pituitary tumours are of the following types —

- (a) Chromophil adenoma causing gigantism or acromegaly often optic nerve changes and sometimes a peculiar cachexia after many years.
- (b) Basophil adenoma causing the syndrome of Cushing—high blood pressure cyanosis hirsuties and adiposity. This disease is generally fatal before the adenoma reaches any size or causes nerve pressure. It may be ameliorated by implanting radon seeds in the pituitary fossa.
- (c) Chromophobe adenoma showing marked optic nerve pressure and less noticeable endocrine changes. It is often cystic. The endocrine changes are those of pituitary inadequacy viz amenorrhoea impotence diabetes insipidus etc and are due to the pressure of the adenoma on the functioning gland.

**Congenital Cysts in the Suprasellar Region** arise in the pharyngeal diverticulum from which the pituitary develops. These cysts are best known in children but they may not produce symptoms till even

as late as 70 years. They are multiloculated and generally have a solid root of characteristic adamantinoma cells. In children they often cause signs of pituitary inadequacy (Fröhlich's fat type or Lorain's infantile type). The visual field changes though often bitemporal. These cysts at times irregular are sometimes very press to such an extent on the floor of the 3rd ventricle that hydrocephalus and papilloedema follow.

**Prognosis** — Operations for pituitary tumour have the lowest mortality of all intracranial procedure which is as it should be since they are usually performed only to save sight and not life. The dangerous cases are those in which there is a large extension of the growth into the mid brain or frontal lobes.

**Treatment** — These tumours are now always exposed through the transfrontal approach preferably on the right side (Fig 441). The tumour is then incised between the optic nerves and its contents emptied if cystic or sucked and

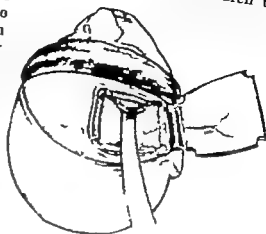

FIG 441

Exposure of pituitary region. Incision of dura along line of sphenoidal wing not shown.



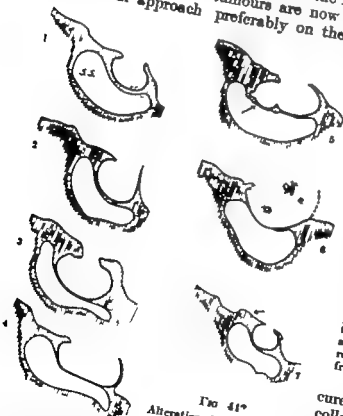

FIG 442

Alterations in sella turcica.

1 normal sella 2 atrophy of posterior clinoid process through increased intra cranial pressure from any cause 3 chromophil adenoma, acromegalic thickening of clinoid processes delays extension of adenoma upwards 4 chromophobe adenoma quickly bursts out of the sella 5 "Goat" sella of glioma of optic chiasma 6 suprasellar cyst, diffuse calcification in solid part of tumour and "comet's tail" in wall of cyst; 7 small hyperostosis marks root of meningioma growing from anterior clinoid process.

to surrounding vessels. If the capsule of an adenoma must be left behind it is a good practice to place a small pledget of wool soaked

cured if solid. After collapse of the neoplasm its wall can often be removed as there are only feeble attachments. A small pledget of wool soaked

in Zenker's solution inside it at the end of the operation for two minutes any remaining adenomatous tissue is destroyed by this powerful fixative

**Suprasellar Meningioma** produces a bi temporal hemianopia without signs of endocrine dysfunction or enlargement of the sella turcica. They declare themselves so early in their career that they are generally small and easily removed. Since they are benign they have a low mortality rate and do not recur if completely removed unfortunately many are not diagnosed till the sight is destroyed.

**Glioma of the Optic Chiasma** gives a syndrome of progressive blindness with optic atrophy and sometimes appearance of a tumour on the optic disc. The glioma can be dissected from the substance of the nerve but a good deal of the sight is usually lost. Apart from the

FIG 443

Auditory nerve tumour

different clinical syndromes of tumours adjacent to the chiasma the separation of the various types can be made from characteristic X ray changes in the region of the sella (Fig 442)

*The Second Group* includes growths in the neighbourhood of the olfactory groove corpora quadrigemina and auditory nerve

**Olfactory Groove Meningiomata** grow to a very large size before declaring themselves because they grow upwards into the silent regions of the frontal lobes. They often produce the characteristic Foster Kennedy syndrome of optic atrophy on the affected side and papilloedema on the other. Anosmia on one or both sides is of course a constant feature of these tumours. A wide exposure is necessary for their removal as they often reach a gigantic size.

**Tumours in the Neighbourhood of the Corpora Quadrigemina** produce changes in eye movements inability to look upwards and ptosis being the main signs. Pineal growths form the main bulk of these cases and occur as either tumours of the pineal cells, cholesteatomata or true dermoid cysts.

**Auditory Nerve Tumour** (acoustic neuroma) (Fig 443) produces a very clear-cut syndrome. Firstly there are the general signs of a

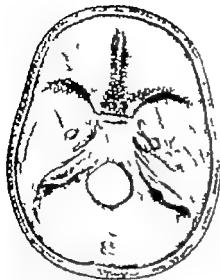

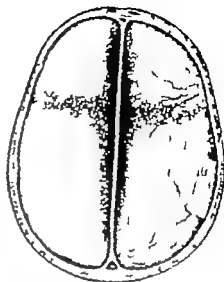

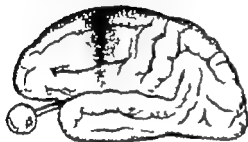

FIG 444  
Favourite regions for meningioma, other sites being very uncommon.



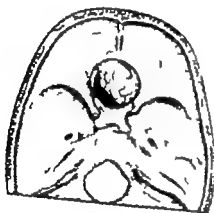

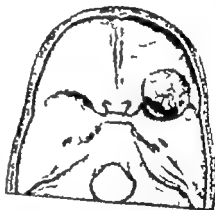

2



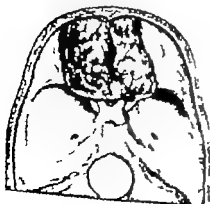

3

FIG 445  
Classical types of meningioma.

1 suprasellar; 2, sphenoidal ridge (note how the tumour riding horseback on the sphenoidal ridge involves both anterior and middle fossae); 3, olfactory groove

cerebellar tumour (ataxia drunken gait vertigo etc) and secondly the localising nerve signs on the affected side (nerve deafness, facial palsy of lower motor neurone type and facial anaesthesia) The combined involvement of the last two nerves causes the corneal reflex to be lost early on the affected side The skin papillomata and pigmentation of von Recklinghausen's disease are sometimes associated with acoustic neuroma The age incidence is from 25 to 50 years and it is interesting that the majority of cases are female

### TUMOURS OF THE MENINGES

Meningiomata constitute about 15 per cent of cerebral tumours and being benign they provide the greatest successes of brain surgery They derive as a rule from the dura, and show a characteristic histology of whorls and columns of endothelial cells with frequent changes such as myxomatous fatty and calcareous degenerations The word *psammoma* is used to indicate a meningioma in which



FIG. 446

Alterations in bone over a meningioma.

1 erosion; 2 erosion and hyperostosis; 3, hyperostosis due to invasion of bone

much calcification has taken place : Meningiomata probably originate from arachnoid villi and cell clusters and therefore have a corresponding localisation as shown in Fig 444 It will be seen that they follow a roughly cruciate distribution both on base and vertex well known types being olfactory groove suprasellar sphenoidal ridge and parasagittal meningiomata (Fig 445)

These tumours reveal themselves sometimes in plain X ray pictures of the skull by increased vascularisation of the adjoining bone calcification of the pedicle of the tumour and various secondary changes in the overlying bone such as rarefaction erosion hyperostosis or combinations of these (Fig 446)

In the absence of these characteristic X ray changes the presence of a meningioma can often be anticipated from the slow march of symptoms and also from the frequent association of epilepsy with these tumours Operative removal is as a rule straightforward but is sometimes rendered dangerous by their great vascularity and situation and one or more blood transfusions may be necessary during the operation Injury of large important vessels adjoining the tumour may cause a fatality as in suprasellar and sphenoidal ridge types. Certain of the tumours grow *en plaque* and are hard to remove completely Fortunately this type is often very sensitive to X ray therapy

## TUMOURS OF THE BRAIN

Gliomata are not uniformly malignant tumours. Careful pathological classification has resulted in four main groups being described. These with their favourite sites of occurrence are —

- 1 Medulloblastoma vermis of cerebellum of young children
- 2 Spongioblastoma multiforme hemispheres of adults from 30 to 60 years
- 3 Oligodendroglioma frontal lobes of young men and women (calcification frequent)
- 4 Astrocytoma vermis of cerebellum of children and hemispheres of adults from 30 to 50 years

Other varieties of gliomata have been described but these are the main types and they only will be described

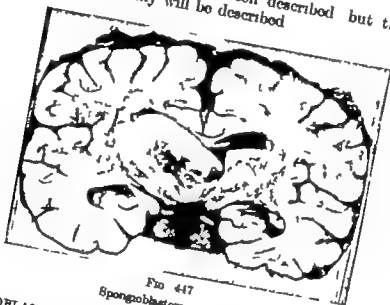

FIG 447  
Spongioblastoma multiforme.

**MEDULLOBLASTOMA** is a very cellular highly malignant tumour of quite young children. The growth either wholly or in part is removed through a vertical incision in the vermis and radium or X ray therapy is applied through the occipital decompression opening after the wound is soundly healed. Response is prompt but unfortunately recurrence is rapid and most cases are dead within two years. This tumour is notable as being the only one metastasising through the cerebrospinal fluid and producing secondary growths of the spinal cord.

**SPONGIOBLASTOMA MULTIFORME** (Fig 447) is an intensely malignant rapidly growing tumour against which no surgery or radio therapy avails. The present custom is not to operate when biopsy by brain needling reveals this tumour. If at operation this typical diffuse hemorrhagic multicystic tumour is found it is customary to remove all the tumour possible and then sew up tightly without a decompression so that the patient will keep well for a few months and then die rapidly thereby the miserable degeneration associated with decompression is avoided. Rarely a lobectomy will accomplish a complete removal of this growth when it occurs in the frontal temporal or occipital lobe.

**OLIGODENDROGLIOMA** is a less common tumour which often lends itself to complete removal of the frontal lobe a condition not incompatible with normal existence and intelligence even when the left lobe is ablated

**ASTROCYTOMA** is to a great extent a midline cerebellar tumour of young children. It shows clear demarcation and frequently has an associated cyst. Removal is not followed by recurrence and the results are good. The astrocytoma of the hemispheres of adults is not so clearly encapsuled and the operative results are correspondingly worse

### VASCULAR AND OTHER TUMOURS

**Angiomata** are a small group and vary from huge racemose arterio-venous aneurysms through compact highly vascular tumours to small growths in the walls of large cysts. These latter occur usually in the cerebellum and when associated with retinal angiomata and a cystic pancreas produce the syndrome known as Lindau's disease. The treatment of these tumours is often difficult because of their vascularity but the compact and cystic varieties can be satisfactorily removed. Large arterio-venous aneurysms are best treated by excision with systematic hæmostasis.

**Cerebral Aneurysms** are generally due to congenital defects in the arterial wall (Fig 430). They are usually basal in association with the circle of Willis and produce characteristic pressure effects on the cranial nerves. These often appear suddenly because of leakage and when in the anterior part of the circle cause sudden complete ophthalmoplegia and facial pain (ophthalmoplegic migraine) when posterior facial paralysis and deafness may appear.

The anterior aneurysms are well treated by carotid ligation. The posterior ones have been occasionally cured by opening them and stuffing the cavity with a muscle graft.

**Tumours of the Choroid Plexuses** are either colloid cysts or papillomata. Cases do well after removal of these lesions.

**Ependymomata** are tumours growing from the lining of the ventricles. The commonest type grows in the 4th ventricle and gives symptoms of cerebellar tumour. A large tail sometimes hangs through the foramen magnum and thus the signs may be those of a spinal tumour. They are benign and of remarkably slow growth.

**Cholesteatomata**, pearly tumours or epidermoids result from inclusion of an area of skin epithelium in the brain during embryonic development. Down the years of life the desquamation of the skin lining slowly expands the tumour till symptoms are produced. If accessible their operative treatment is very satisfactory. The contents are scraped out and the cyst lining removed. The favourite site is the temporal lobe and the midline in the neighbourhood of the pineal gland or the vermis.

### SURGICAL TECHNIQUE FOR INTRACRANIAL OPERATIONS

Intracranial operations in earlier days were conducted at incredible speed and the blood which was shed profusely was washed away with a constant stream of saline playing over the wound. It is now realised that

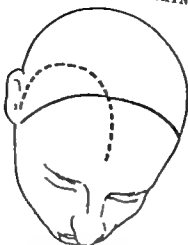

FIG. 448  
Alternative incisions for frontal  
and pituitary operations.



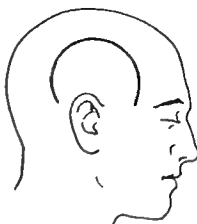

FIG. 440  
Incision for temporal tumours. For  
parietal growths the incision is placed  
a little higher.

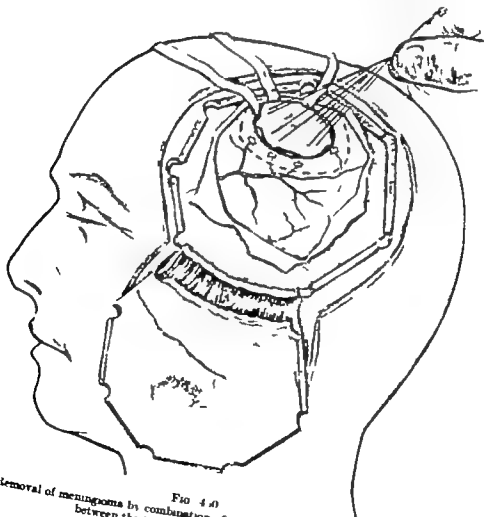

FIG. 441  
Removal of meningioma by combination of traction and cotton-wool strips  
between the tumour and surrounding brain.



speed is not essential and in most quarters has given way to a more deliberate technique with conservation of blood and brain tissue.

**SUPRATENTORIAL OPERATIONS**—The scalp is incised according to the situation of the tumour. In frontal and pituitary tumours the incisions used are shown in Fig. 448 and the scalp is turned down before the bone is drilled whereas in parietal and occipital lesions (Fig. 449) the bone is turned down with the scalp flap. The skin incision is made with pressure applied

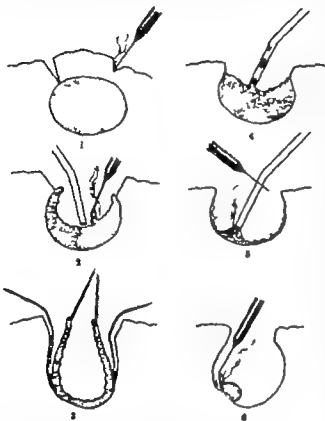

FIG. 451

Methods of removing cerebral tumours.

1. uncovering it 2. scalping it out with cutting diathermy loop 3. removing capsule by traction and cotton-wool dissection; 4. sucking out the soft tumour; 5. coagulating the vascular network, using a metal sucker tube; 6. excising mural nodule from the cyst.

cyst so often associated with tumours, when by withdrawal of fluid the pressure is so reduced that the dura can be safely opened without brain herniation. Sometimes fluid cannot be found and the opening of the dura is fraught with danger of damage to the brain cortex. It may be necessary to inject intravenously 100 c.c. of 15 per cent sodium chloride in such a case and wait half an hour before rapidly incising the dura.

Once the cortex is exposed the tumour may be seen or its presence inferred by the flattened convolutions overlying it. If seen, it is separated by gentle dissection with cotton pledgets from the surrounding brain and by traction with silk stitches inserted through the tumour itself is gently dislodged from its bed (Fig. 450). If the tumour is subcortical its relations are ascertained by inserting a brain needle at several sites and then uncapping the tumour by excising a medallion of cortex over it (Fig. 451).

on each side of the wound and the galea is seized with forceps before the pressure is released, so that when these forceps are angled back over the cut edge all oozing is checked. The pericranium is then incised with the diathermy needle and the periosteum pushed back so as to make room for the burr holes which are generally five in number and made with an electric or hand burr. These holes completed a Demartel's guide is passed from one to the next followed by a Stille's modification of Gigli's saw the holes are then joined up. The bone flap is next broken back on its temporal muscle attachment and the dura exposed. The large dural vessels are tied with silk stitches and smaller bleeding points controlled by touches with the diathermy. If the brain pressure is very high, it should now be reduced by inserting a brain needle into the ventricle or the

Bleeding from the cortex is prevented by putting silk ligatures around or silver clips on the larger vessels and coagulating a track in the cortex before incising with the diathermy needle. The tumour is then removed by gentle cotton-wool dissection. It sometimes happens that the tumour is too large to be removed *in toto* in these cases the centre of the tumour is cored out with the diathermy cutting loop or sucked out and the remaining shell can then be withdrawn from the surrounding brain.

After removal of the tumour the bed is systematically haemostatised. The

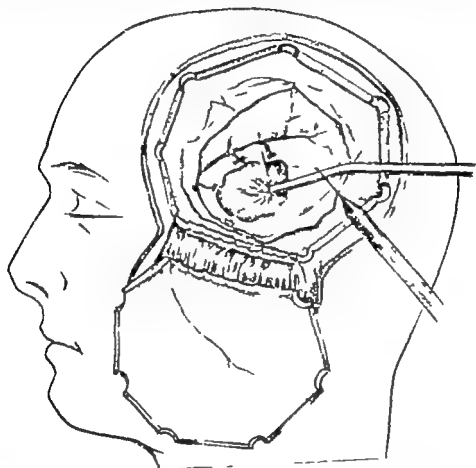

FIG. 452

Method of exposing temporal lobe tumour which has been removed with a metal sucker and vessels coagulated from time to time

vessels are picked up with dissecting forceps and sealed with the coagulation current. Silver artery clips may also be used and a neat way of securing difficult vessels is shown in Fig. 452 the vessels being drawn into the mouth of a metal suction tube and coagulated with the diathermy current. Muscle fibrin or gel foam can also be used for stopping difficult vessels. When all is dry the flap is returned to place and fixed with a silver wire. The muscle and galea are then sutured with fine waterproofed silk and the skin closed with silkworm gut stitches. Twenty-four to seventy-two hours drainage may be used into a large tumour cavity or under an extensive flap.

*After-treatment*—The skin stitches are cut in forty-eight hours and removed in seventy-two hours. The wound does not gape because of the careful silk suturing of the galea aponeurotica. Post-operative increase of

intracranial pressure can be dealt with by ventricular or lumbar punctures and the administration of hypertonic solutions. Progressive post-operative compression should be met by reopening the flap and removal of the fresh blood clot the wound being reclosed meticulously and a small drain left in.

It is sometimes necessary to be discreet and stop the operation before complete removal of a tumour owing to blood loss or shock. In such a case the closure has to be most carefully made because pressure still exists and herniation would be a disaster as would even the mildest wound sepsis because of the danger of a subsequent operation in the presence of infection.

**CEREBELLAR OPERATIONS**—The cerebellum is exposed by a curved incision (Fig. 453) in adults and a straight vertical incision in children. The muscles are stripped off the occipital bones with diathermy and raspatory and the emissary veins plugged with wax. The bone is then drilled and nibbled away the posterior margin of the foramen magnum

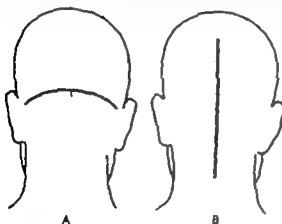

FIG. 453

Incisions for cerebellar operations.

A, for adults—dotted line incision is optional to gain access to upper veristru; B, for children.

and the occipital bones being removed until the lateral sinus is exposed. The posterior border of the atlas and even axis must also be excised if the cerebellum has been forced as a pressure cone through the foramen magnum. In acoustic neuroma the removal of bone is done only on one side. The dura is now incised by a number of radiating incisions but before doing this pressure should be reduced by emptying the lateral ventricles the cisterna magna and the cyst, if this is present.

When the cerebellum is exposed the tumour is attacked if it can be seen. It is some-

times necessary to incise the vermis or cerebellar lobe to expose the tumour which is then removed as previously described. If a cyst is found its wall is carefully examined and in one place a nodule will be found. This mural nodule if carefully removed, will prevent the recurrence of the cyst, since it is the tumour itself an angioma or astrocytoma as a rule (Fig. 454).

After cerebellar operations increase of pressure may be very troublesome and sometimes oedema of the medulla occurs because of the operative disturbance. These complications can be guarded against to some extent by leaving a small catheter in the lateral ventricle for three to four days and by being careful to remove enough bone from the atlas and even axis, to give freedom from pressure.

**THIRD VENTRICLE OPERATIONS** are now frequently performed the great precision of ventriculography enabling tumours here to be diagnosed. When they lie in the anterior part of the ventricle exposure is made by excising a medallion of cortex from the right frontal lobe and widely opening the lateral ventricle when by enlarging the foramen of Monro the tumour can be removed. The common growth in this anterior situation is the colloid cyst arising from the choroid plexus. It is a benign lesion and its removal effects a complete cure. The tumours in the posterior part of the ventricle are exposed by a right-sided occipital flap the right occipital lobe is retracted outwards after emptying the ventricular fluid by needle. The

tentorium and the splenium are now incised and the tumour exposed. Most neoplasms in this region derive from the pineal body and are very malignant but an occasional embryonic tumour in this situation makes exploration worth while. The high death rate from these operations in the pineal region has led to more use of the Torkildsen operation combined with radiotherapy.

**OPERATIONS UPON THE CRANIAL NERVES**—The optic nerves and chiasma are often surrounded by adhesions the result of trauma, syphilis or adjacent sphenoiditis or ethmoiditis. This important disease (chiasmal arachnoiditis)

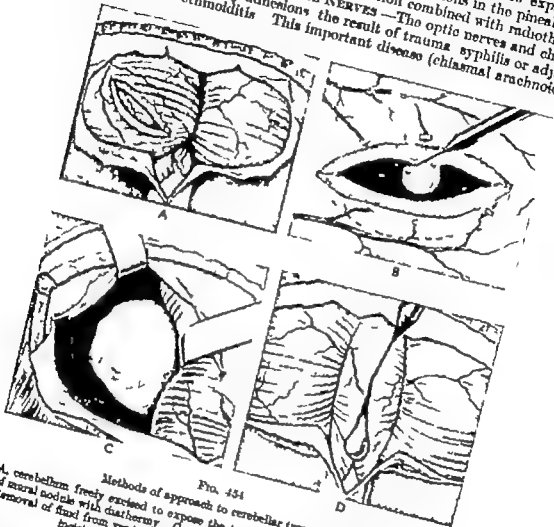

FIG. 454  
Methods of approach to cerebellar tumours.

A, cerebellum freely exposed to expose the tumour in one lobe; B, the removal of mural nodule with diathermy; C, exposure of tumour in cerebello-pontine angle; Removal of fluid from ventricles and basal cisterns gives the necessary room; D, incision of expanded vermis to expose midline tumour.

is often overlooked and complete blindness may supervene generally with the diagnosis of retrobulbar neuritis. The arachnoiditis may take the form of fibrous bands soft granulation tissue cystic collections or dense encapsulating fibrous tissue. Careful stripping of the nerves from this tissue produces most gratifying results.

The Trigeminal Nerve the seat of the common complaint of tic douloureux most frequently requires operation. The injection of the nerve with alcohol is still a favoured procedure although in many quarters it is felt that the division of the sensory route behind the ganglion is a more precise operation.

**Alcohol Injection** is best done by Hartel's route. A long needle is entered 2 cm. outside the angle of the mouth pointing towards the lambda



FIG. 453

Incision and area of bone removed for exposure of gasserian ganglion.

ganglion and its sensory root is raised on a hook and divided taking care to leave the motor root intact (Fig 456). If the neuralgia occurs only in the lower two divisions it is wise to leave the upper one-sixth of the root so as to retain sensation of the eye and forehead a valuable safeguard against injury to the eye as a result of corneal anaesthesia.

The posterior route is favoured by Dandy. A small disc of bone is removed behind the mastoid process and the dura opened. The basal cisterns are then emptied by tearing open the arachnoidal coverings and the fluid sucked away. There is now plenty of room to work. The cerebellar lobe is lifted up the Vth nerve visualised near the apex of the petrous and divided or crushed with a silver clip. Dandy claims that by this method the face still has some sensation left although pain can not be felt. Sjoquist has gone further and suggested a division of the quinto-spinal tract in the medulla and thus achieved a preservation of common sensation in the face but with loss of pain and temperature sense—an ideal result unfortunately not always permanent.

It is inserted to a depth of 8 to 10 cm. when the foramen ovale is reached and signalled by a shoot of pain along the lower jaw. The needle is then advanced 1 cm. through the foramen ovale and the ganglion injected with a few drops of novocain first and then  $\frac{1}{2}$  cc of 100 per cent. alcohol.

**Operation**—A temporal route (Frazier's operation) is the favoured one. The incision and bone removal are shown in Fig 453. The dura covering the middle fossa is then elevated till the middle meningeal artery is seen emerging from its foramen spinosum. The foramen is packed with a tiny wool pack and the artery divided. The foramen ovale can then be exposed by raising the dura further and, working back from this, the ganglion is exposed in its capsule. When well cleared, the cave of Meckel is opened behind the

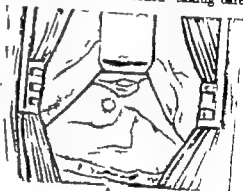

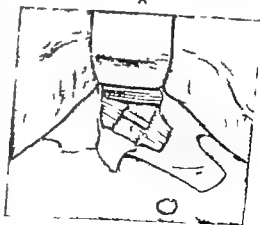

FIG. 456

A, exposure of gasserian ganglion (note foramen spinosum plugged with wool); B, shows preservation of ophthalmic division and the motor root.

The Auditory nerve is now frequently divided for Ménière's disease (paroxysmal aural vertigo). The nerve is divided on the side on which tinnitus and hearing are worst by the same cerebellar route as for the Vth nerve. If the hearing is not much impaired the vestibular (anterior) half of the nerve is divided leaving the cochlear half intact.

The Glossopharyngeal nerve is sometimes divided by the cerebellar route for neuralgia of this nerve. It is also a very great help to divide this nerve together with the Vth in cases of severe pain in carcinoma of tongue and fauces.

### HERNIA CEREBRI

This term should not be applied to those protrusions of brain matter through a deliberately planned decompression opening in which case the scalp is intact over the swelling. Hernia cerebri implies the prolapse of brain substance through an opening in both skull and scalp the actual visible tissue consisting of inflamed cerebral matter such a condition must inevitably be an indication of increased intracranial tension for if this was absent the inflammation of the prolapsed tissue would subside and the brain retire within the skull. It occurs as a result of penetrating injuries which have infected the skull as well as the brain, in which case the prolapsed tissue is largely composed of exuberant granulations rather than the brain itself. It will also be seen as a late result of formal decompressions when either the suture line yields to increasing pressure or the skin is involved in the spread of the growth.

Treatment must be directed towards the underlying increased intracranial tension. In those cases in which sepsis is the main etiological factor the surface should be treated with dehydrating dressings such as absolute alcohol hypertonic saline or glycerin and magnesium sulphate paste. These patients are likely to suffer from various forms of epilepsy and it may be necessary at a later date to excise the scar free the brain from adhesions and repair the defect in both skull and scalp. If the cause of increased intracranial tension is progressive and not amenable to successful removal no treatment is of any avail and the hernia must be regarded as a terminal manifestation. Thiersch skin grafts applied to the surface of the fungus take well. The clean epithelialised surface so obtained is a great advantage and permits further operative treatment in a clear field.

A. DICKSON WRIGHT

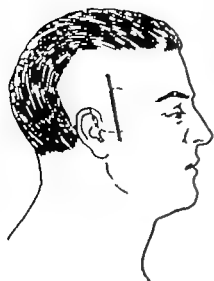

FIG 455

Incision and area of bone removed for exposure of gasserian ganglion.

ganglion and its sensory root is raised on a hook and divided, taking care to leave the motor root intact (Fig 458). If the neuralgia occurs only in the lower two divisions it is wise to leave the upper one-sixth of the root so as to retain sensation of the eye and forehead, a valuable safeguard against injury to the eye as a result of corneal anaesthesia.

The posterior route is favoured by Dandy. A small disc of bone is removed behind the mastoid process and the dura opened. The basal cisterns are then emptied by tearing open the arachnoidal coverings and the fluid sucked away. There is now plenty of room to work: the cerebellar lobe is lifted up the Vth nerve visualised near the apex of the petrous and divided or crushed with a silver clip. Dandy claims that by this method the face still has some sensation left although pain can not be felt. Sjoquist has gone further and suggested a division of the quinto-spinal tract in the medulla and thus achieved a preservation of common sensation in the face but with loss of pain and temperature sense—an ideal result unfortunately not always permanent.

It is inserted to a depth of 8 to 11 cm. when the foramen ovale is reached and signalled by a shoot of pain along the lower jaw. The needle is then advanced 1 cm. through the foramen ovale and the ganglion injected with a few drops of novocain first and then  $\frac{1}{2}$  c.c. of 10 per cent alcohol.

**Operation**—A temporal route (Frazier's operation) is the favoured one. The incision and bone removal are shown in Fig 453. The dura covering the middle fossa is then elevated till the middle meningeal artery is seen emerging from its foramen spinosum. The foramen is packed with a tiny wool pack and the artery divided. The foramen ovale can then be exposed by raising the dura further and working back from this the ganglion is exposed in its capsule. When well cleared, the cave of Meckel is opened behind the



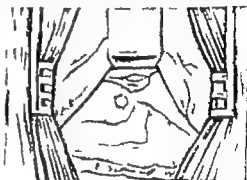

A



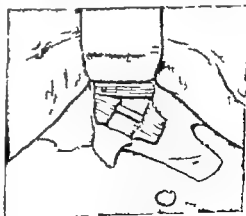

B

FIG 456

A, exposure of gasserian ganglion (note foramen spinosum plugged with wool); B, shows preservation of ophthalmic division and the motor root.

arise a pair of spinal nerves. These nerves, having both anterior and posterior roots leave the bony canal through the intervertebral foramina but since the spinal cord is so much shorter than the vertebral column it must necessarily follow that the nerves run downwards in the canal before reaching their appropriate openings. Further this obliquity of their course increases as the cord passes downwards, until eventually the 3rd 4th and 5th lumbar and all the sacral segments are collected together in the *conus medullaris* which corresponds in level to the 11th and 12th dorsal and 1st and 2nd lumbar vertebrae.

The surface markings of the various spinal segments may be given somewhat roughly as follows —

In the cervical region add one to the number of the vertebra for each cervical segment

In the upper six dorsal add two

In the lower six dorsal add three to the number of the vertebra concerned

*Development*—The spinal cord is developed very early from a median longitudinal groove in the dorsum of the embryo. This epiblastic groove deepens and on either side of it appear lateral ridges of mesoblast and epiblast. The neural groove becomes buried beneath the surface by the fusion of the lateral ridges. It is represented by the central canal of the cord, which is formed from the epiblastic inclusion while the laminae spinosae and post-vertebral muscles are developed in the mesoblast of the lateral ridges.

## CONGENITAL ANOMALIES

### SPINA BIFIDA

Spina bifida as its name implies is a developmental defect in which the spinous processes have not been formed owing to the failure of the laminae to meet and fuse in the midline behind. This bony defect may or may not be accompanied by anomalies of development of varying degrees in the spinal cord. It occurs chiefly in the lumbar region but is occasionally present in the cervical part of the column and with the exception of spina bifida occulta all varieties are recognised at birth. In many infants there will be associated congenital anomalies some the direct result of the spinal cord lesion such as paralytic talipes equinovarus others unconnected with it e.g. cleft palate imperforate anus etc.

The *etiology* is unknown though in a few instances a familial tendency exists. There appears to be a connection between it and hydrocephalus for not only do the two conditions coexist but the successful closure of a meningocele may be ruined some months later by the development of an internal hydrocephalus.

*Varieties of Spina Bifida* (Fig 457) —

*A Spina Bifida Occulta* is the only variety in which there is no external swelling and which frequently is not recognised until the second or third decade of life. The failure of closure of the laminae is present but there is no gross involvement of the cord or of its membranes. On the surface some patients will show a revealing sign such as a pilonidal sinus naevus subcutaneous lipoma or hairy mole. The posterior surface of the spinal membranes may be



attached to the skin by a fibrous cord—the ligamentum reunens. The edges of the bone defect may be palpable but in many patients the gap is so small that an X ray is needed for its recognition.

**B Meningocele.**—The cord is normally developed, but there is a herniation of the membranes through the bony defect. A sac of varying size is covered with skin and contains cerebrospinal fluid.

**C Meningomyelocele.**—A similar protrusion of membrane is present but in this type either the cord itself or some of the spinal nerves pass in and out of the sac. This nerve tissue is either free or adherent to the wall of the sac.

**D Syringomyelocele** is a condition in which the central canal is dilated and the nerve tissue which occupies the sac is that lying posterior to the central canal while the anterior part is normally situated within the vertebral canal.

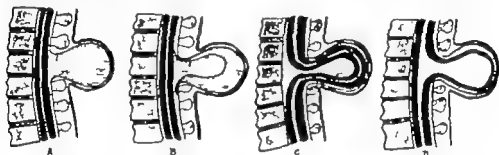

FIG. 457

Varieties of spina bifida.

A, meningocele; B and C, meningomyelocele, the former having a nerve trunk and the latter the whole cord in the sac; and D syringomyelocele.

**E Myelocele.**—This represents a total failure of invagination of the original epiblastic groove so that the central canal opens on the surface being surrounded by an area of neural tissue spread out fanwise and fusing at its periphery with normal skin.

It is probable that the myelocele is the commonest of this rare example of developmental anomalies but the meningomyelocele is most frequently seen in clinical practice.

**Clinical Signs.**—**A Spina Bifida Occulta.**—If the skin over the defect is normal no indication of the presence of the latter will be seen during the first decade. Indeed a great many patients of all ages are shown by X rays to have these bone defects without symptoms. Clinically the conditions associated with it are concerned either with the feet or the urinary bladder. Mild degrees of paralytic talipes or pes cavus should be suspected of being associated with a spina bifida occulta. Similarly lack of bladder control such as nocturnal enuresis in older children, and frequency or actual incontinence in young women, in the absence of urinary disease can often be referred to the bifid spine. These manifestations are due to the drag of the ligamentum reunens on the spinal coverings. In some cases may be relieved by its removal.

**B Myelocele (Fig. 458).**—The soft the midline of  
the back in the lumbar region fusing with the  
at its periphery

and having a central orifice from which leaks cerebrospinal fluid cannot be mistaken. It is incompatible with life

C The other varieties all present a swelling in the midline of the back and differ only in the amount of nerve tissue contained within them (Fig 439) The swelling increases in size when the child coughs strains or moves about it can also be reduced though this is a dangerous proceeding since it may cause convulsions Some idea of the contents of the sac may be gained by transillumination

A meningocele will have no associated nerve lesions but the meningomyelocele and the syringomyelocele are invariably accompanied by spastic paralysis of the muscles of the legs talipes or pes cavus and interference with the function of the bowel and bladder Although sensory loss is not marked trophic lesions are apt to be severe

The clinical picture will be changed immediately for the worse if the surface covering of the sac should become ulcerated The skin



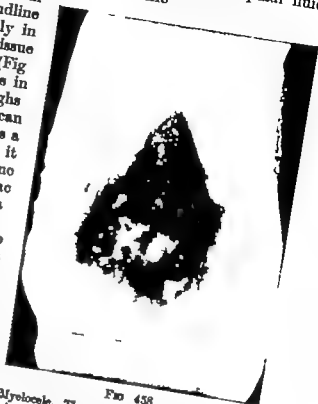

FIG 438  
Myelocele. The central canal may be seen opening on the surface at the apex of the defect.



FIG 439  
Two views of a meningomyelocele in a baby aged 9 months.

is frequently thin and atrophic in these lesions and in such cases it can be only a matter of time before either rupture or infection occurs Death from meningitis is then inevitable

*Treatment* — Meningocele and meningo-myelocele (with spinal nerves and not the whole cord) are alone amenable to surgical treatment and then only if the skin is healthy. The sac is excised, the nerve elements replaced, the dura closed, a muscle flap turned across the gap and the skin sutured. Even when the result seems good at first a secondary hydrocephalus is likely to develop within a few months.

### TUMOURS OF THE SACROCOCCYGEAL REGION

A number of very rare tumours are met with in this area arising either from the neuronteric canal or the post-anal gut. They include the sacral pilonidal sinus, the post-anal dimple, dermoid cysts and lipomata. Certain specialised tumours of great pathological but slight



FIG. 400

A sacrococcygeal tumour. Mr V. Pennell's case.

surgical interest are the chordoma and the congenital sacrococcygeal tumour. The former arises in the remnant of the notochord while the latter is a true teratoma, being regarded by some observers as an example of an included foetus (Fig. 400).

**Pilonidal Sinus** requires special description. It consists of a sinus lined by squamous epithelium leading down to the periosteum on the posterior aspect of the sacrum. Its surface opening is almost always in the middle line in the deep skin groove between the buttocks and at any level between the 1st sacral spine and the coccyx. There seems to be no real reason why so trivial a developmental anomaly should become a surgical problem. It does so however because of its liability to infection. This in itself would not appear a serious matter but frequently such infection is imperfectly resolved in the first occasion and a spreading cellulitis may lead to one or more sinuses in either buttock. The resulting condition may prove resistant to all but the most radical extirpation. In such cases the whole track with its ramifications must be laid open and the more severe examples will need to be left widely open and allowed to granulate from the base. Earlier and less extensive cases must be fully excised and in the final suture care must be taken to leave no dead space beneath the skin.

### INJURIES OF THE SPINAL CORD

Fractures, fracture-dislocations and other injuries of the vertebral column are described in full in Chap. XLVI and here we are concerned only with those lesions of the spinal cord and cauda equina

which result from injury. A perfect understanding of the clinical pictures produced by injury and disease of the spinal cord at various levels can be founded only on an exact knowledge of the anatomy and neurophysiology of the central nervous system. The student is therefore referred to the standard textbooks on these subjects. He will find that he is amply repaid for the time thus spent because he will then appreciate that the clinical picture of all spinal cord lesions is governed exclusively by an anatomical and physiological exactitude.

### CONCUSSION OF THE SPINAL CORD

The physical conditions of environment of the brain and spinal cord are so different that no useful purpose is served by attempting comparisons between them. The brain is encased within the unyielding skull and is subject to variations of intracranial pressure whereas no such conditions are present in the vertebral canal. The pathology of spinal concussion is therefore different to that of the brain, and its occurrence is altogether denied by some neurologists. Nevertheless a condition does occur though very rarely in which widespread loss of function follows an injury to the spinal column complete recovery taking place within thirty-six hours. It is believed that the only pathological changes present in the cord are minute areas of hæmorrhage and oedema.

*The Clinical Picture* varies according to the site and severity of the injury. Usually there is a total cessation of all functions of the cord below the affected segment combined with an advanced degree of general shock. In the upper cervical region death may be instantaneous in the lower cervical segments all four limbs are paralysed, while lower down still the damage is confined to the lower limbs and the sphincters of the bowel and bladder. In general even when motor loss is complete sensation is rarely entirely interrupted and priapism never occurs. In severe cases the picture is that of a complete transverse lesion of the cord while partial injury to this structure may be made to appear more extensive than it actually is by the concussion which accompanies it.

*Diagnosis and Treatment*—It is evident that in the early hours after injury an exact diagnosis is impossible and no one can say whether a total transverse lesion or concussion alone is present. The early treatment therefore must be that of a total lesion the patient being kept absolutely prone and most carefully nursed. Within forty-eight hours either complete recovery has taken place or the residual loss of motor and sensory function will define the extent of the gross injury.

### COMPRESSION OF THE SPINAL CORD

Although injuries to the spinal cord are usually of sudden and dramatic onset and their results both formidable and far reaching it must not be thought that every injury will produce extensive muscular paralysis sphincter dysfunction and sensory loss. Further more the spinal cord and its nerves are damaged more gradually and

more insidiously by other agents than gross trauma. Before describing the grave lesions of the spinal cord associated with injuries of the vertebral column it will be instructive to obtain a general clinical picture of the results both of gradual compression and also of sudden gross destruction of nerve tissue. The effects on the nerves the cord itself and the circulation of the cerebrospinal fluid must be considered separately.

**A The Spinal Nerves.**—A mild degree of pressure on the *posterior nerve roots* causes irritative symptoms in the peripheral distribution of the nerve. Sensations of tingling, pricking and pins and needles will be followed by pain and hyperæsthesia of the skin supplied by the nerve. Later when pressure becomes sufficient to arrest all conduction of nerve impulses, anaesthesia takes the place of hyperæsthesia, but the pain continues (*anaesthesia dolorosa*). Pressure on the *anterior roots* is rarely seen except in conjunction with other and more extensive lesions. In its early stages it leads to spasmodic twitchings and cramps which will later be succeeded by muscular atrophy, flaccid paralysis and loss of deep reflexes. Pressure on the *spinal nerve trunk* as it traverses the intervertebral foramen will provide a picture of combined motor and sensory irritation in the early stages and paralysis and anaesthesia in the later, all of which are confined to the area of distribution of the nerve concerned.

**B The Spinal Cord.**—1 *Gradual Compression*.—(a) *Motor effects*. The earliest signs will be a weakness of voluntary movement in the toes and feet, succeeded by a gradual development of spastic paraplegia with increased reflexes and the presence of an extensor plantar response and ankle clonus. In the next stage the flexor group of muscles atrophy more quickly than the extensors, the legs become still weaker and paraplegia in extension is established. Eventually all power of voluntary movement is lost and the joints of the lower limb are pulled into extreme flexion with the thighs in contact with the abdominal wall—paraplegia in flexion.

(b) *Sensory changes*. At the level of the compression pain is experienced in the distribution of the spinal segment actually compressed. These root pains often precede all other symptoms by many weeks and are of the greatest diagnostic importance as giving a clue to the level of the lesion. Below this a loss of sensation gradually appears simultaneously with the early muscle weakness until finally a complete anaesthesia up to the segmental level of the compression is established. In the area of distribution of the segment immediately above that affected, a zone of hyperæsthesia may be interposed between the areas of normal and abolished sensation.

(c) *Sphincter Control*. In the early stages there will be bladder irritability and some loss of control. Later the behaviour of both bladder and rectal sphincters depends on the level of the lesion. If this is above the centres in the lumbar segments of the cord, there will be retention of urine which passes into the condition of retention with overflow until eventually the bladder adapts itself to an involuntary emptying at definite periods, over which the patient has no control—

the automatic bladder. There is constipation, combined with loss of control after the administration of aperients.

When the lesion is low down in the cord true incontinence of both urine and faeces occurs.

(d) Trophic changes are marked in the area below the level of the lesion and it may be impossible in spite of the most skilful and loyal nursing to prevent the occurrence of bed-sores.

■ *Sudden Compression* is accompanied by the immediate onset of total flaccid paralysis with complete sensory loss below the affected level. If the patient survives the shock, there will be retention of urine, constipation, priapism and trophic changes. The picture varies with the level of the lesion and will be described below.

C *The Cerebrospinal Fluid*.—Should the subarachnoid space be occluded, the cerebrospinal fluid becomes stagnant and certain changes occur in it. These constitute From's syndrome, the fluid being yellow in colour, having a specific gravity far in excess of normal and coagulating spontaneously on standing.

*Methods of Examination*.—A searching neurological investigation will go far to establish both the diagnosis and the level of the lesion, but it is not always possible to be sure on clinical grounds alone. From's syndrome and Queckenstedt's test confirm the presence or absence of a block to the circulation of the cerebrospinal fluid while the exact level of an obstruction within the theca can be demonstrated by radiology after lipiodol injection. The diagnosis and the decision as to operation are so frequently matters of such difficulty that the closest co-operation between neurologist and neuro-surgeon is called for.

### SPINAL HÆMORRHAGE

Hæmorrhage into the vertebral canal is usually associated with injuries to the spinal cord and column, but occurs very rarely apart from injury in young people below the age of 20 years. Every severe injury of this region must be accompanied by intraspinal bleeding, but two types of spinal hæmorrhage are described in which the symptoms are due to the hæmorrhage itself and not to gross injuries of the cord or column.

*Hæmatorrhachis (Extramedullary Hæmorrhage)*.—As a result of an injury to the spinal column which gives no signs of fracture or dislocation, bleeding may occur either between the dura and the bone or within the dural sac. It almost invariably affects the cervical region. After an initial period of spinal concussion the picture is that of spinal irritation, with root pain and muscle twitchings. Later if sufficient blood is extravasated paralysis and anaesthesia will follow. Since the lesion is usually cervical, there is a lower motor neurone type of flaccid paralysis and muscular atrophy in the arms and an upper motor neurone type in the legs with exaggerated reflexes.

A completely different picture is seen when the blood trickles down inside the dura and slowly but in increasing amount collects in the lower part of the thecal space. This leads to Thorburn's gravitation paraplegia, in which first the signs of irritation and then those of

paralysis appear in the areas supplied by the cauda equina and spread gradually higher and higher as the bleeding continues

*Treatment* consists in complete rest the injection of ergotin and adrenalin and careful attention to general nursing. If the bleeding is continuing and the area and extent of the pressure increasing a laminectomy may have to be considered though it can rarely do good.

**Hæmatomyelia (Intramedullary Hæmorrhage)**—In certain injuries the cervical spine may be violently overflexed so that the cervical part of the spinal cord is stretched without there being any injury of the vertebral column. In such cases one or more hæmorrhages may occur in the region of the anterior horn cells of the lower segments of the cervical cord as a result areas of grey matter are permanently destroyed the neighbouring white matter is compressed and, if the bleeding is extensive blood will rupture out of the cord into the subdural space

After the spinal concussion which follows immediately upon the accident has passed off a flaccid paralysis (lower motor neurone type) of the muscles supplied by the damaged anterior horn cells will be found. According to the extent of the lesion either all the muscles of the upper limb or certain groups only are affected. In many patients the small muscles of the hand are the only ones thus paralysed. In addition the pressure of the clot on the descending tracts in the cord leads to a spastic paralysis (upper motor neurone type) of the muscles of the leg. Interference with sensation is variable and irregular and is frequently of that type of dissociated anaesthesia met with in syringomyelia. There is usually priapism and retention of urine and as in other lesions of the cervical region Horner's syndrome is present viz. contraction of the pupil retraction of the eyeball and narrowing of the palpebral fissure.

It will be evident that the future prospects of such patients depend entirely on the extent of the hæmorrhage. In some people the damage will be so severe as to constitute a virtual total transverse division of the cord and little if any recovery can be expected. In the usual type of case the damaged areas in the anterior horn cells are permanently destroyed and the resultant flaccid paralysis and wasting of muscles must persist but the other lesions are due to pressure and may confidently be expected to improve or even recover completely. The final defects are, therefore confined to certain muscles in the arms while the legs recover. There is always the possibility that death may occur in the early stages from respiratory failure while months later secondary spinal cord degenerations may set in.

*Treatment* consists in absolute rest combined with efficient nursing. Laminectomy cannot possibly serve any useful purpose in this type of lesion.

#### COMPLETE TRANSVERSE LESION OF THE CORD

As might be expected from its small size injuries of the cord are more likely to be complete than partial and as no regeneration in the central nervous system is possible such injuries are unhappily

irremediable. The cord is usually crushed by the displacement of bone in fractures or fracture-dislocations of the spine and in many cases the damage is inflicted even though the spontaneous reduction of the dislocation has occurred within a few brief moments. It is with these injuries that we are chiefly concerned in civilian practice but complete lesions are produced by several other means e.g. gunshot wounds of the spine and cord and those conditions in which compression of the spinal cord occurs from spinal tumours, cysts and inflammatory exudates. In the later stages of which a partial compression terminates in a complete transverse lesion.

*General Clinical Picture.*—The exact distribution of the paralysis must depend on the level of the spinal injury and an analysis of the various clinical pictures follows. Nevertheless it is useful to consider the general findings before passing to a detailed neurological description. Two stages have to be discussed.

*A The Stage of Initial Spinal Shock.*—As soon as the patient has recovered from the general physical shock of the accident there will be found below the level of the lesion total flaccid paralysis and complete anaesthesia, absolute absence of all reflexes and retention of urine. Of equal importance though less evident in the first few days are the trophic disturbances. The feet are cold and blue there is some oedema of the ankles and the skin rapidly becomes dry, shiny, thin and almost transparent and tends to crack. Even the most devoted nursing will not always succeed in preventing bed-sores over prominent bony points and the least inattention may result in large sloughing ulcers over the sacrum. The bladder muscles are paralysed, but the sphincter is in tonic spasm so that there is retention of urine and if this is not relieved false incontinence—that is retention with overflow—results. Relief of the retention adds a further element of danger since cystitis can hardly be avoided. Should it occur it tends to be of a fulminating type which spreads rapidly to the kidneys. To a lesser extent the bowel also gives rise to anxiety, constipation is present and incontinence is apt to follow the use of aperients thus increasing the risk of bed-sores. The technique of tidal drainage is described on page 800.

*B The Stage of Spinal Reflex Activity.*—If the patient has survived the formidable dangers outlined above for four weeks a change will be observed. There is no abrupt transition but a slowly progressive alteration in the muscle reactions below the level of the lesion.

The muscles remain paralysed and the limbs are without sensation but the flexor reflexes reappear in a very special way. At first the zone of skin sufficiently receptive to initiate the reflex is confined to a small area on the foot. It then spreads to include the whole of the sole and slowly week by week advances up the lower extremity until it finally embraces the whole area of skin below the level of the cord lesion. Not only does the area of reception thus extend its borders but the field of response gradually spreads both in muscle distribution and in the force of the movement. At first feeble flexion of the toes, ankle and knee joints occurs but later violent contractions of all the



joints of the lower extremity are accompanied by similar movements of the abdominal muscles. In time this mass reflex may follow the most trivial cutaneous stimulation.

During this phase the bladder may regain its power of evacuation although this is independent of the patient's knowledge or volition. It is consequently known as the automatic bladder and after many months a patient may learn to initiate the bladder action by some quite irrational act such as stroking the skin on the inner side of the thigh. Further he may become aware that the involuntary act of micturition is shortly about to occur. During this period the trophic disturbances become progressively less and the danger of bed-sores is diminished until after many months the nutrition of the skin approaches normal and burns or minor septic conditions heal without much difficulty.

*Prognosis*—In some patients (see Upper Cervical Segments) death is instantaneous. Very many others do not survive the phase of spinal shock but a certain number will live for many years. Death is usually due to pulmonary infections, renal failure from an ascending pyelonephritis or septicaemia from sloughing wounds or bed-sores. The lower the level of the lesion the more favourable is the outlook. Providing the arms escape no patient need feel that he or she is a hopeless burden on other people or that life holds no prospects of interest and usefulness.

*Treatment*—*A Prophylactic*.—It must never be forgotten that the spinal cord may be damaged not at the time of the injury but by subsequent movements. No person who has sustained the type of accident likely to injure the spine should be moved until skilled aid is at hand. He must then be gently turned on to his face with the trunk extended and all manipulations such as lifting him on and off a stretcher should be done in that position.

*B The Stage of Spinal Shock*.—Treatment is directed to the prevention of complications and consists almost entirely in devoted nursing. Attention is paid to preserving the integrity of the skin to treatment of the bladder (see p. 806) and to overcoming constipation and gaseous distension.

*C The Later Stage*.—The most dangerous period having been surmounted, treatment during the succeeding months is both physical and psychological. The skin, bladder and bowel still need attentive care but no less important is the treatment of the utter despair of mind and spirit. It is doubtful if any patient can live for any length of time unless he or she can be persuaded that life is not hopelessly futile.

*The Clinical Picture at Different Levels*.—1 **THE UPPER FOUR CERVICAL SEGMENTS**.—Injuries to this area are immediately fatal owing to the paralysis of all muscles of respiration.

2 **THE LOWER CERVICAL AND 1ST DORSAL SEGMENTS**.—The phrenic nerve escapes and a purely diaphragmatic type of respiration remains. Anaesthesia reaches to the second intercostal space. The cervical sympathetic being paralysed Horner's syndrome is present namely contraction of the pupil, recession of the eyeball and narrowing of the

palpebral fissure. There is retention of urine constipation and priapism which is a turgid semi-erect condition of the penis. The extent of the muscular paralysis varies according to the level thus (a) at the 5th cervical segment the arms are totally paralysed and lie beside the body. (b) at the 6th cervical segment the deltoids the flexors and supinators are not involved the arm lying abducted at the shoulder flexed at the elbow and wrist with the forearm supinated (c) at the 7th cervical and 1st dorsal there is the same picture the intrinsic muscles of the hand being paralysed the main d accoucheur resulting

3 THE DORSAL SEGMENTS FROM THE 2ND TO THE 12TH —The lesion is now below the level of the motor supply of the upper extremity and the arms are normal. Respiration is still partly diaphragmatic in type and is somewhat embarrassed by distension of the intestines further feebleness of the act of coughing tends to the retention of sputum so that the onset of hypostatic bronchopneumonia is an ever present danger. According to the level all or part of the intercostal and abdominal musculature is paralysed. Anaesthesia is of the girdle type ending in a sharply demarcated line of hyperaesthesia passing horizontally round the body. The bladder will become automatic after a time. The prognosis is poor but in the lower segments is more favourable.

4 THE LUMBAR SEGMENTS —The paralysis will be confined to the muscles of the lower extremity and pelvic girdle while the upper limit of anaesthesia reaches a level between the symphysis pubis and the umbilicus. The greater part of the abdominal musculature having escaped respiration is free and the forcefulness of coughing is unimpaired so that there should be no anxiety with regard to pulmonary complications. Priapism is not seen at this level. According to the relationship of the injury to the bladder centre there will be either retention of urine with overflow or true incontinence. An automatic bladder is never established in these lesions. The lower bowel is incontinent and constipation and intestinal distension are absent. The prognosis is fair.

5 THE CAUDA EQUINA may escape total injury and the picture is apt to be somewhat complicated. Either all the muscles of the lower extremity and perineum are affected or the quadriceps and adductors of the thigh may escape. Anaesthesia is extensive but confined to the legs. There will be incontinence of both bowel and bladder but priapism does not occur. It must be remembered that the nerves of the cauda equina are peripheral nerves consequently the paralysis will be of a lower motor neurone type and the prognosis as to both life and function is good since peripheral nerves are capable of regeneration and laminectomy with suture may lead to complete recovery.

#### INCOMPLETE LESIONS OF THE CORD

These injuries are not uncommon, small areas of the cord being lacerated or contused while spinal haemorrhage and some injury to the spine will be associated with them. In the early stages the clinical

picture is indistinguishable from that of a complete division, flaccid paralysis loss of sensation and sphincter dysfunction being present. After some days or weeks a return of function will be observed in a small part of the paralysed area. This revelation of the incompleteness of the lesion is followed by a progressive improvement and many weeks or months may elapse before the permanent damage can be estimated. Its distribution must necessarily depend on the level of the lesion as well as its extent in the cord.

*Treatment* in the early weeks will be similar to that of a complete lesion. Later all muscles which show signs of recovery must be energetically assisted by faradism and massage. The same general care and devoted nursing are needed. In these partial lesions the bladder is unlikely to be permanently affected and the return of voluntary control is to be expected.

*Hemisection of the Cord.*—Rarely a penetrating wound by bullet or shell splinter effects an exact division of one lateral half of the cord. As a result the Brown-Séquard syndrome will be seen, viz. (a) on the affected side there is paralysis of the leg of the upper motor neurone type with active reflexes including a plantar extensor response, and a loss of the sense of appreciation of the position of joints and of vibration. (b) on the opposite side there is loss of all sensation of pain and temperature but no muscle paralysis. Control of the bladder is not likely to be lost.

*Lesions involving Nerve Trunks* may occur in any part of the spinal column. Injuries of the lower lumbar vertebrae can involve only the trunks of the cauda equina and in the other parts of the column the nerves may be compressed as they traverse the intervertebral foramina whilst the cord itself remains undamaged. The picture is that of a lower motor neurone type of lesion and depends entirely on the nerve involved and the extent of its injury either temporary compression or complete division. Recovery may be expected after the release of pressure and if necessary suture since regeneration is possible in peripheral nerves.

*Summary of Treatment.*—Each section contains directions as to treatment, but this subject is incomplete without some indication of the value of laminectomy. So insistent is the demand that something should be done in these sad cases that it is important that the limitations of any operation should be clearly defined.

Laminectomy can never be of use in the following conditions (1) spinal concussion (2) complete division (3) hemisection of the cord (apart from the necessary technique of wound treatment) (4) the early stage of partial lesions.

It is indicated (1) in partial lesions when the localised nature of the injury has been revealed and the removal of a displaced fragment of the vertebra is possible (this is sometimes essential in the cervical region when manipulation and extension fail to overcome the signs of compression) (2) when the symptoms appear to be increasing steadily during the first few days in order to control hemorrhage (3) in lesions of the cauda equina to suture one or more nerve trunks (4) after the lapse of some months when symptoms of

compression suggest the presence of callus an arachnoid cyst or scar tissue (5) in penetrating wounds as part of the general technique for wound treatment

### TRAUMATIC SPINAL NEURASTHENIA

This condition traditionally known as *Railway Spine* is seen in these days following many other accidents than those of rare occurrence on the railway systems of this country. The accident is usually of great violence in which the terror and mental shock exceed the physical injury. There is frequently some direct trauma to the back, but it is rarely severe and actual fractures of the spine are never seen. At the time the victim will profess to be unhurt will probably assist in the rescue of others and return home and to work the following day. Within a week symptoms of headache backache inability to concentrate and a feeling of impending disaster appear. The condition is in every respect analogous to 'shell shock,' with its attendant excitability nervous irritability weakness loss of memory dream racked sleep noises in the head and many other subjective symptoms. Atypical areas of tingling in the skin or patchy anaesthesia may be present the bladder is irritable and there may be loss of both sexual power and desire.

Examination reveals a complete absence of any positive evidence of organic disease in either the central or the peripheral nervous system. The most effective treatment consists in the favourable settlement of all legal claims for compensation.

### DISEASES OF THE SPINAL CORD

*Transverse Myelitis* is more usually considered in textbooks of medicine. Its surgical causes are long-continued pressure on the cord by displaced bone fragments tuberculous granulation tissue or abscess callus following a fracture of the spine scar tissue or very rarely by growths. It may therefore occur as a late complication of injury to the spine and cord a localised area of nerve tissue becomes softened and the microscope reveals the death of nerve fibrils and cells. These changes tend to spread up the cord.

*Treatment* is to remove the cause as soon as symptoms are present.

*Acute Spinal Meningitis.*—A leptomeningitis affects the membranes of the spinal cord either as a direct extension from the cranium or as a primary infection resulting from penetrating wounds or a spina bifida. In these latter cases an extension upwards into the skull is only too probable. In spinal meningitis a sudden onset with one or more rigors ushers in a clinical picture of pain and muscular rigidity which is frequently spasmodic in type resembling that of tetanus. When the infection spreads to the brain the prognosis is hopeless but if it remains localised to the spine recovery is possible.

*Treatment* is directed to the relief of symptoms but in effect little can be done unless the infecting organisms are penicillin sensitive in which case full chemotherapy may arrest the infection and lead to a complete cure. Pain is sometimes relieved by repeated lumbar puncture.

**Chronic Spinal Meningitis** (*Meningitis Serosa Circumscripta*) is a pachymeningitis of a chronic type. It may follow the localisation of an acute attack. It may be associated with injury or syphilis and it has been described as a result of the intrathecal injection of lipiodol or percarine. There is a localised thickening of the cord and membranes in which latter cerebrospinal fluid may collect under tension.

The *symptoms* point to a gradual localised compression of the cord pain and muscular weakness being the first indications. The picture is somewhat vague and atypical. Later a spastic paralysis of the legs develops, but the bladder and bowel are not affected until very late in the disease.

*Treatment*—The clinical picture cannot fail to raise the suspicion of a spinal tumour and a laminectomy will be the correct procedure. If the cerebrospinal fluid has formed a localised cyst great improvement may follow its removal.

### TUMOURS OF THE SPINAL CORD AND ITS MENINGES

Tumours which cause symptoms of compression of the spinal cord may be classified as follows—

#### 1 Extradural

(a) Of the bones : chondroma osteoma sarcoma and secondary carcinoma.

(b) Of the soft tissues : lipoma angioma and sarcoma.

#### 2 Intradural but extramedullary

(a) Benign neoplasms : lipoma fibroma psammoma, cavernous haemangioma.

(b) Malignant neoplasms sarcoma and endothelioma (meningioma).

(c) Cysts arachnoid and hydatid.

(d) Inflammatory swellings tuberculoma and gumma.

#### 3 Intramedullary Malignant glioma and endothelioma

*Symptoms and Signs*—If the student will refer to page 935 he will find set out the clinical picture of gradual compression of the spinal cord which is so well exemplified by tumours of the spinal cord and its meninges. The symptoms are of slow onset and depend upon the site of origin of the lesion in the spinal canal and its segmental level in the cord.

In extradural tumours the pressure is likely to be exerted first upon the nerve roots of one side and then upon that half of the cord so that the picture will primarily be that of root pain secondly unilateral cord pressure and finally general cord compression.

Intradural but extramedullary swellings are the commonest of all. They give rise to a prolonged stage of root-pressure symptoms before a slowly progressive compression of the cord makes its appearance.

The intramedullary tumours give no root pain but a partial paraplegia from the outset.

*Localisation*—The localisation of the level of a tumour is obviously of the greatest importance. The clinical picture should provide a

reasonable guide but it is not always clearly defined. Lipiodol (or neohydriol) injections into the spinal theca permit an exact localisation of the obstruction by X rays.

**Diagnosis** is by no means easy for syphilis syringomyelia disseminated sclerosis and chronic spinal myelitis may at times prove most misleading.

**Treatment**—Every patient suspected of a spinal cord tumour should be offered operation. The extradural and extramedullary tumours are usually on the posterior or postero lateral aspect of the cord and can frequently be removed with success. The intramedullary types are probably not amenable to removal but even in these the decompression brought about by laminectomy will give considerable relief for a time.

### DISEASES OF THE SPINAL COLUMN

**Acute Osteomyelitis of the Spine** occurs in children and adolescents but is rare. Its pathology is identical with that in the long bones the causative organism being the *S aureus*. It involves the body or laminae of either a cervical or lumbar vertebra. It is characterised by intense pain in the back, fever and toxæmia. Owing to the danger of spread to the meninges the prognosis is very bad. Rapid destruction of bone occurs and abscesses form.

**Treatment** consists in immediate penicillin therapy early incision to ensure adequate drainage and immobilisation of the spine with extension. If the patient survives one or more sequestra will need to be removed.

**Typhoid Osteitis of the Spine** is also a rare condition occurring during convalescence from typhoid fever. The lower dorsal and lumbar vertebrae are commonly the site of the lesion. The onset is sudden the patient complaining of pain in the back, and on examination the spine will be found to be rigid and tender and there will be a high pyrexia. The history of typhoid fever a positive Widal reaction and the radiographic appearance of necrosis accompanied by the formation of new bone serve to distinguish it from osteomyelitis and tuberculous disease of the spine.

**Treatment**—Pus does not always form and conservative treatment with immobilisation of the spine may lead to recovery. If pus does form, it must be given adequate drainage.

**Tuberculous Disease of the Spine** is described in full in Chap. XLVIII. Syphilis of the Spine is fortunately one of the rarer manifestations of the acquired form of this disease in its tertiary stage. Gummatous lesions and periostitis are met with chiefly in the cervical region and simulate Pott's disease very closely. The history, the positive Wassermann reaction and the sclerosis of bone in an X ray should lead to a correct diagnosis.

**Treatment** is by the usual specific methods.

**Arthritis of the Spine**.—Arthritis deformans affects the spinal column in a manner similar to other joints. RHEUMATOID ARTHRITIS occurs in rheumatic subjects and its clinical picture is similar in many respects

to the manifestations of rheumatism elsewhere. It attacks the cervical segments most commonly and affects the muscles and ligaments so that pain, limitation of movement and even a deformity comparable to torticollis result. The treatment is directed toward the rheumatism.

**OSTEOARTHRITIS** differs in no way from the disease in the larger joints. It is very common in both sexes after the age of forty years, especially among people whose work has entailed a great deal of stooping and exposure. It affects chiefly the lower dorsal and lumbar regions. The cartilages are thinned and fibrillated while osteophytic outgrowths form at the margins of the upper and lower surfaces of the vertebrae. The symptoms are pain and stiffness in the back, made worse by damp cold and unwonted exercise. In early cases manipulation of the spine under general anaesthesia may effect considerable improvement while later treatment is directed to the underlying cause. Locally pain can be relieved—at least temporarily—by heat and short-wave diathermy.

**Spondylitis Deformans** is a disease of uncertain etiology which leads eventually to almost complete rigidity of the spine. Although in many respects similar to simple osteo-arthritis in some details it displays characteristic qualities. Two pathological types are described: (a) the osteo-arthritic type in which there is marked hypertrophy and condensation of the bones with extensive formation of osteophytes from the vertebral bodies while the changes also affect equally the intervertebral articulations; (b) the ligamentous type in which the bones are rarefied and osteophytes are not formed to any extent. The intervertebral discs atrophy and widespread ossification occurs in all the ligaments viz. anterior spinal, interspinous, costo-transverse etc.

*Clinically* also two types are differentiated: (1) The Marie-Strümpell type (spondylitis rhizomelique) affects not only the spine but also the root joints i.e. shoulder and hip. There is no involvement of the central nervous system. It starts in the lumbar region and spreads upwards affecting both sexes equally and being uncommon before 35 years of age. (2) The von Bechterew type (spondylitis heredo-traumatique) occurs in males only and at a much earlier age (after 15 years). It commences in the cervical region and spreads rapidly throughout the spine. A certain number of patients develop a local meningitis in the cervico-dorsal segment of the cord.

The *symptoms* are pain, stiffness and deformity until finally the spine becomes completely rigid (the poker back spine). The prognosis is extremely poor and, until ankylosis has occurred, pain is severe and persistent.

*Treatment* is directed to the relief of pain and the prevention of deformity.

**Osteoarthritis of the Sacro-iliac Joint** is by no means uncommon especially in women. The only symptom is a dull persistent aching pain either in the region of the joint behind or referred to the front in either iliac fossa. Patients frequently come for advice complaining of low abdominal pain and when this occurs on the right side many of them are diagnosed as examples of chronic appendicitis. The

early cases are relieved by a manipulation under anaesthesia and if this fails the injection of procaine sometimes achieves immediate success

**Sacralisation of the Lumbar Spine.**—The 5th lumbar vertebra may either wholly or in part, take part in the formation of the solid sacrum. Usually the changes affect the transverse processes which are greatly enlarged and may form a joint or fuse completely with the ilium or sacrum. These changes may be unilateral or bilateral. A large number of such abnormalities are devoid of all symptoms but in some patients the deformity leads to pressure on the 4th and 5th lumbar nerves scoliosis or localised sacro-iliac pain.

**Treatment** is symptomatic except in very severe cases in which resection of the overgrown transverse process may be required.

**Epiphysitis of the Spine** (Scheuermann's disease).—The lips of the upper and lower surfaces of the vertebrae are developed from secondary centres. These occasionally undergo changes similar to those in the femoral head and tibial tubercle. Symptoms are pain malaise and the gradual development of a kyphosis.

**Treatment** is by immobilisation for three months.

**Coccydynia.**—Pain in the bottom of the spine is a frequent condition in women and in the absence of a fracture or dislocation is invariably a symptom of neurasthenia. There is usually a history of a minor injury to this region in the shape of a fall or blow and the pain is worse by sitting walking and defecation. It is made examination nothing abnormal will be found but manipulation between a finger in the rectum and the thumb externally produces agonising pain.

**Treatment.**—If a fracture or dislocation has resulted in a forward displacement of the lower segments of the coccyx which has not been properly reduced the coccyx must be removed. But in all other cases operation is definitely harmful as the pain persists. A dramatic and lasting recovery is usually obtained by the injection of procaine in front of and behind the coccyx. General treatment is directed towards the underlying neurosis.

**Prolapse of the Nucleus Pulposus** of an intervertebral disc in the lumbar region is a well recognised cause of compression. The anterior surface of the cord, or more probably one or more nerves of the cauda equina suffers most from the compression (Fig 461). This lesion has become more frequent in recent years and in a great many patients causes sciatica. In many patients a narrowing of the space between the vertebral bodies can be seen in X ray films.

**Treatment.**—In the past treatment consisted in laminectomy and removal of the prolapsed tissue. The results have proved to be far from satisfactory and to-day patients are treated in recumbency for

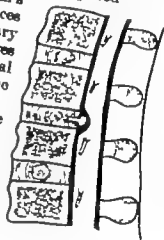

FIG 461  
Diagram illustrating prolapse of the nucleus pulposus.



four weeks with active extension of the spine followed by a plaster or leather brace

This condition is also seen in the cervical spine with equally distressing results. Stiffness and pain on movement are severe and pain is referred down one arm. It is likely to be mistaken for one of the many causes of the costo-cervical syndrome. Treatment is similar to that in the lumbar spine.

**Growths of the Spine**—Benign tumours of the spine are rare; they comprise chondroma and osteoma. The malignant growths are primary and secondary. Primary sarcoma is unusual. The commonest of all spinal tumours are the secondary carcinomata from the breast in the female, the prostate in the male and the thyroid, stomach and kidney in both sexes.

*The Clinical Picture* is very typical. Pain is of sudden onset, becomes increasingly severe and is uninfluenced by rest. At first localised to the vertebra concerned it later spreads to the area supplied by the nerves emerging from the affected segments of the spine. Eventually the spinal canal is invaded and the cord compressed, so that paraplegia follows. A kyphosis is present in a certain percentage of patients and is due to collapse of the vertebral bodies. The condition is rapidly progressive and constitutes one of the more sad endings to malignant disease.

*Treatment* can be directed solely to the relief of pain and in this connection X rays and radium play an important part. The insertion of radon seeds is entirely justified if it results in the cessation of pain.

#### DEFORMITIES OF THE SPINAL COLUMN

All types of deformity of the spine are dealt with in full in Chap. XLIX.

R. M. HANDFIELD-JONES

## CHAPTER XLIII INJURIES AND DISEASES OF THE NERVES

**S**URGICAL ANATOMY—An axis cylinder or nerve fibril is developed from a central nerve cell and its ability to transmit stimuli depends on the integrity of this connection. A number of axis cylinders are bound together by connective tissue to form a nerve fibre bundles of which collected together constitute a nerve. The connective tissue carries blood vessels and lymphatics in medullated nerves each axis cylinder has a medullary or myelin covering enclosed in the neurilemma or sheath of Schwann non medullated nerves have neurilemma but no medullary sheath.

The twelve cranial nerves emerge from the base of the brain and tend to be either purely motor or purely sensory in function. The spinal nerves arise in each spinal segment from the anterior (motor) and posterior (sensory) roots, which unite to form the main nerve trunk, this passing out between the adjacent vertebrae. Spinal nerves may remain single or unite with their neighbours to form plexuses, e.g. the brachial lumbar and sacral but before doing so each trunk receives a branch from the sympathetic nervous system. The peripheral nerves are the result of this fusion, and consist of motor sensory and sympathetic fibres except in the case of a few purely sensory nerves such as the radial, internal cutaneous and long saphenous. The motor fibres which supply the voluntary muscles and long saphenous cells of the anterior horn. The involuntary muscles are supplied by the sympathetic system except those which receive their innervation from certain cranial nerves, such as the vagus.

Three different types of stimuli are conveyed by sensory fibres viz protopathic epicritic and deep sensations.

1 Protopathic sensation is the appreciation of pain and marked differences in temperature. It is not a highly specialised sense and the fibres concerned regenerate more quickly and completely than the others. It is tested for by sharp pin prick and with test tubes of hot and cold water.

2 Epicritic sensation is more highly specialised and consists in the appreciation and accurate localisation of the lightest touch and of small differences of temperature. It is of the greatest importance in the co-ordination of delicate muscular movements and recovery after injury is slow and often imperfect. Wisps of cotton wool and test tubes of water of slightly differing temperatures are used for testing it.

3 Deep sensibility and the appreciation of the position of joints and the movements of muscles and tendons are transmitted by the nerves which supply the muscles and tendons and remain unchanged when cutaneous nerves are injured provided that the muscles and tendons have escaped damage. Deep sensation is tested for by deep pressure while the appreciation of position, shape and texture of objects (stereognosis) is analysed by asking a blindfolded patient to describe the position of a limb and the character of an object held in the hand. There is a certain amount of overlap in the areas supplied by sensory nerves this being more marked in protopathic than

in epicritic sensation and so the loss of sensation is smaller than the area supplied by the damaged nerve.

Sensory nerves have a nutritional influence on the tissues which they serve and trophic changes occur when a nerve is injured.

**Methods of Examination**—When a lesion of a peripheral nerve is suspected the nature of the motor disturbance must be investigated in addition to the tests for sensory loss detailed above. The amount of interference with motor function varies from complete paralysis to a short period of inactivity with rapid recovery according to whether the nerve is divided or merely concussed or contused. When the voluntary control of a muscle is lost its fibres atrophy (wasting) and there is an alteration in the response to electrical stimulation known as the "Reaction of Degeneration," commonly called R.D. Under normal conditions, when the electrode is placed over the motor point of the muscle contraction results from both faradic and galvanic stimulation the response to faradism being greater than to galvanism i.e.  $F > G$ . Moreover on galvanic stimulation the optimum response is obtained when the kathode is placed over the motor point and the current is closed, i.e. the response to the kathodal closing current is greater than to the anodal closing current, or  $K.C.C. > A.C.C.$  In the reaction of degeneration there is no response to faradism and a polar reversal is obtained with the galvanic current for the anodal closing current now elicits a response with a weaker current than kathodal i.e.,  $A.C.C. > K.C.C.$  These changes become evident from five to fifteen days after injury. Assessment of strength duration curves is a more exact method of determining the degree of denervation. Later if the nerve is completely destroyed, the muscle fibres become replaced by fatty and fibrous tissue and lose all power to respond to either faradic or galvanic current. This change takes several months to develop and means that regeneration is no longer possible but as long as there is any response to galvanism the possibility remains that repair of the nerve will give a return to voluntary control. The type of response to galvanism whether brisk or sluggish, also serves as a criterion of the state of the muscle fibres. The reaction to sweating tests is of great value. It is normal in functional cases.

Unless splints are carefully applied to prevent deformity the unbalanced action of the opposing groups of muscles will lead to their contracture while the paralysed muscles may be so stretched that their chances of good functional recovery are considerably lessened. The paralysed muscles should therefore be supported in the position of relaxation.

Alterations in the blood supply or vasomotor changes, are always present in the area supplied by a damaged nerve. The early signs are those of congestion but this later gives place to a marked deficiency of blood supply the skin becoming blue and cold and liable to chilblains. Trophic changes are always present. The subcutaneous fat is absorbed and the skin becomes scaly smooth and shiny and is dry from absence of sweating. It is easily injured and heals very slowly. The nails become grooved and brittle.

### INJURIES TO NERVES

A nerve may be injured in many ways and in some instances may be the only structure damaged. More commonly a lesion is a complication of an open wound, contusion, fracture or dislocation. It may follow manipulation or compression of the nerve due to stretching by any subsequent movement. A nerve completely severed or avulsed from its attachment may be crushed,

stretched or compressed by callus or a tumour. The injury may be complete or incomplete but a complete physiological division does not necessarily imply anatomical division as the nerve may appear to be intact to the naked eye when all function is lost.

**Concussion of a Nerve (Neurapraxia)** is seen in penetrating wounds when the passage of a high velocity missile close to the nerve results in a temporary anaesthesia and paralysis of varying degrees of severity without any physical damage to the nerve itself. Massage and electrical treatment usually bring about a speedy recovery provided sepsis is not present.

**Contusion of a Nerve (Axonotmesis)** is the result either of direct injury or of such indirect trauma as stretching and is usually accompanied by some hæmorrhage into the sheath and in the more severe cases by tearing of a few fibres but the stroma is intact. The symptoms are tingling a sensation of pins and needles in the area supplied and a slight muscular weakness. The condition is transient and complete recovery follows though rest, massage and electrical treatment may be needed.

**Complete Division of a Nerve (Neurotmesis)** is of common occurrence and is usually seen in wounds caused by broken glass, sharp instruments or gun shot. Similar injury without a superficial wound is caused by fractures and dislocations or by attempts to reduce them. In open wounds the ends of the divided nerve tend to separate widely while in gunshot wounds a portion of the nerve may be carried away. In closed wounds the sheath is more resistant than the nerve fibres and may remain intact. These injuries are more common at the wrist, elbow and shoulder. They result in immediate paralysis and anaesthesia in the area supplied by the affected nerve. The early recognition of the nerve lesion is of the utmost importance as early suture gives the best promise of complete recovery. Its possibility must always be kept in mind and every wound, fracture or dislocation carefully examined to exclude nerve injury.

**RESULTS OF DIVISION**—The retracted ends become involved in the scar tissue of the wound and develop a bulbous enlargement known as an end bulb or traumatic neuroma which consists of organised scar tissue and axis cylinders. The swelling is larger at the proximal end, owing to attempts at regeneration and the growth of new axis cylinders. Sepsis greatly increases the size of these end bulbs. They are the cause of pain and tenderness in amputation stumps and may prevent the patient from working or wearing an artificial limb in which case the nerve must be exposed, its swollen part removed and the fresh-cut end injected with 10 per cent formalin.

**DEGENERATION OF A DIVIDED NERVE**—The distal portion degenerates completely from the cut surface throughout its distribution whether an immediate suture is performed or not. The myelin breaks up into fatty particles which are absorbed, the axis cylinders disintegrate and the neurilemma undergoes fibrosis. Eventually the distal portion becomes converted into fibrous tissue. The proximal portion degenerates only up to the next node of Ranvier from which point regeneration takes place.

**REGENERATION**—Axis cylinders grow out from the proximal end seek the degenerating distal end and if successful grow down it. These axis cylinders have no myelin sheath at first but this is developed later. The neurilemma is produced by both portions of the nerve. This downgrowth is slow being estimated at 1 mm a day and regeneration therefore takes many weeks. Satisfactory recovery is more likely in nerves such as the musculospiral which are largely motor and control no fine movements whereas in mixed nerves and in those which control delicate movements full recovery is rarely complete as for example in the median and ulnar nerves. Sepsis is a grave handicap as it destroys the budding fibrils and the resulting scar tissue prevents proper regeneration. When there is a definite gap between the cut ends the new axis cylinders grow into it and failing to find their way into the distal portion curl up in the end bulbs. Early and accurate suture therefore provides the only suitable conditions for satisfactory regeneration of the axis cylinders.

**SIGNS OF RECOVERY**—When a nerve has been sutured the appearance of evidence of recovery must necessarily depend on the site of the injury. For instance regeneration will be more rapidly achieved when the ulnar nerve is divided at the wrist than at the elbow. The first sign is a gradual return of sensation. Three months after suture of the ulnar nerve at the wrist protopathic sensation returns the area of anaesthesia slowly diminishing. Epicritic sensation reappears two months later and motor power begins to return after six months but the maximum degree of recovery must not be expected until two years have elapsed. *Tinel's sign* is useful in determining how far regeneration has progressed. Pressure on the growing but yet unmyelinated axis cylinders causes painful tingling referred to the distribution of the nerve. Gentle tapping over the nerve trunk from the wound downwards will reveal a point at which this sensation is produced and so indicates the limit of regeneration. Motor power returns first to the muscles nearest to the site of injury. Electrically the first sign of muscle power is reaction to galvanism but faradic stimulation will rarely give a response until voluntary control has been regained. Trophic changes in the skin are slow to disappear.

The factors which influence recovery in a complete nerve injury are —

- (1) The interval between injury and suture—the longer the interval the less favourable the prognosis
- (2) The nature of the nerve involved
- (3) The presence of sepsis
- (4) The relaxation of all paralysed muscles by suitable splints and maintenance of their function by anic stimulation.

**Treatment—Primary Suture.**—A clef sutured at the earliest possible moment done during the first 48 hours sought for the wound brought into apposition with the

nerve can be seen that it is cut and C

suture of fine catgut is passed through the nerve  $\frac{1}{2}$  in from the cut surfaces and still finer coaptation stitches unite the margins of the sheath. If there is no tension sutures can be avoided the ends being cemented together by encasing them in specially prepared fibrin. Artificial coverings for the suture line are unnecessary but the nerve should be buried beneath muscle fat or fascia. It must be treated with great care and not stretched or compressed during the operation. For fourteen days after operation the limb is fixed on a light plaster splint in the position of maximum relaxation of the sutured nerve to avoid tension on the stitches after which the position is altered to relax the paralysed muscles. Massage and electrical treatment are begun at once the joints being kept free from adhesions by movement and the limb warm. The objects of subsequent treatment are to prevent contraction of the unopposed and stretching of the paralysed muscles to keep the latter in as good condition as possible and to minimise as far as is feasible the trophic changes so that when the new axis cylinders arrive at their terminal distribution function can be resumed at once.

**Early Secondary Suture**—As a result of experience in World War II surgeons specialising in peripheral nerve injuries have stressed the advantages of delaying the repair until the third week and after the healing of the original wound. In early primary repair the sheath may be too thin for easy suture mobilisation of the nerve to obtain length without tension may spread infection and the extent of the damaged area of the nerve cannot be accurately assessed by the surgeon.

**Secondary Suture.**—If sepsis is present in the wound primary suture should not be attempted but the sepsis treated and the wound allowed to heal. Suture should not be considered till one month after all signs of sepsis have disappeared.<sup>1</sup> Late suture also is needed in those cases in which the nerve damage was not recognised at the time of injury. While waiting for the sepsis to subside or for a definite diagnosis the paralysed muscles are supported in splints and stimulated by galvanism. If the galvanic response steadily improves and faradism begins to produce contractions the nerve is recovering spontaneously and no operation is necessary.

In secondary suture certain difficulties arise in the presence of scar tissue in the identification and freeing of the nerve ends and in overcoming the retraction sufficiently to obtain apposition without tension. Various manoeuvres may have to be adopted to remedy this retraction or close the gap caused by destruction of tissue. First the nerve must be freed for several inches above and below the wound, each branch encountered being similarly dissected. This allows considerable stretching of the nerve and if necessary the neighbouring joints are so manipulated that still further relaxation is obtained or in the case of the ulnar nerve at the elbow joint its transference to the anterior aspect of the internal condyle adds still further to the relief of tension.

<sup>1</sup> A test for latent sepsis is the exposure of the area to radiant heat for fifteen minutes. Latent sepsis is present if hyperaemia and throbbing of the part appear during the following twenty-four hours.

so that apposition becomes possible in most cases. The bulb neuromata are then removed by a clean cut with a scalpel and the suturing done in the same way as in a primary operation. Every effort must be made to obtain end to end union without tension for if this fails the results of alternative operations are most disappointing. The implantation of each cut end into a neighbouring healthy nerve in the hope that the fibrils will grow down it and so gain the distal end, the turning down of flaps of the nerve and the shortening of the bones of a limb have all been tried with poor results.

The treatment after secondary suture is similar to that following primary suture but the time required is very much longer. When a joint has been flexed to obtain apposition the limb must be splinted in that position for three weeks and then slowly and gradually straightened. Relaxation of the paralysed muscles by splinting follows and massage and electrical treatment must be persisted in. The process is a slow one and the prognosis depends to some extent on the interval between injury and suture while in some patients in spite of apparently accurate suture no regeneration occurs. When all hope of recovery has been given up function must be restored as far as possible by carefully planned tendon transplantations.

Long delay in suturing a nerve should be avoided. As a general rule eighteen months after the original injury are considered the limit for hope of recovery of function in the muscles supplied although the sensation may be improved.

The use of autogenous grafts in the closure of large gaps in nerves, where direct end to end suture is unobtainable is now being carried out with success.

**Partial Division of a Nerve** may be either due to penetrating wounds or physiological without any visible tear. The fibres which are severed retract and form a false neuroma which may be centrally or laterally situated, according to the position of the injury. There will be paralysis of the muscles concerned with a modified reaction of degeneration, while those supplied by the uninjured fibres remain normal. Sensory changes will also be more localised. In some cases an irritative lesion of the nerves develops which gives rise to an intense burning pain in the skin supplied. This is known as *causalgia* and may be very severe occurring in *paroxysms* which are brought on by such mild stimuli as warmth or light touch and in severe cases even by mental stimuli such as lights and noise.

In partial lesions after the exact extent of the damage has been determined, the nerve should be exposed if there has been no improvement after three months. The scar tissue and the neuroma are carefully excised the cut ends trimmed and sutured the intact portion of the nerve being disturbed as little as possible. In some cases of *causalgia* this will suffice but in others the symptoms persist and are so severe that it may be necessary to resect the nerve or inject alcohol into it. Sympathectomy has also been employed with considerable success.

**Pressure on Nerves.**—A nerve may be compressed by scar tissue or stretched and pressed on by callus following a fracture. The

symptoms of tingling loss of sensation muscular weakness and wasting will not be noticed for some weeks or months after the original injury. If no improvement is seen after three months observation or if the symptoms are obviously increasing the nerve must be exposed and freed from the contracting scar tissue or displaced so that it can no longer be compressed. It should be buried in muscle or wrapped in amnioplastin. The nerves of the arm are sometimes injured by the pressure of tables chairs or splints for example crutch palsy is due to pressure of a crutch in the axilla on the musculospiral nerve. Saturday night palsy is due to the pressure of the back of a chair upon the brachial nerve trunks in a patient who falls into a drunken sleep in this position. operation table palsy is due to the arm being allowed to hang over the edge of the table during an operation. Tourniquets left on too long or applied over unsuitable points may cause temporary paralysis. The lesions are usually slight and transient but careful splinting massage and electrical treatment will be necessary in the more severe cases. Very rarely reaction of degeneration sets in and an exposure of the nerve will be needed to remove the cause of the pressure.

**Neuritis and Neuralgia.**—These conditions are of medical rather than surgical interest but it is important in their treatment to place the affected part at rest in a position of relaxation by suitable splints or plaster. Care must be taken to prevent deformities as a result of any paralysis which may develop and the tone of the muscles must be maintained by massage and electrical treatment.

**Neuralgia** is a symptom of an irritative lesion of the nerve and this must always be searched for. When the cause cannot be determined the nerve itself will have to be treated to relieve the paroxysms of pain. Sensory nerves are treated by injection of 80 per cent alcohol or by division or resection of their main trunks (trigeminal neuralgia p 928). Motor nerves cannot be treated so drastically and resort must be had to stretching.

**Growths of nerve** arise either from the nerve tissue itself or from the fibrous tissue of the sheath and are called neuromata. The true neuroma is a rare tumour seen only in the posterior abdominal sympathetic system and may contain ganglion cells. The false neuroma is fibromatous in structure and may be single or multiple. In the single form a nodule can be felt in the line of the nerve and can be moved transversely across but not up and down the long axis of the nerve. The tumour may be a fibrosarcoma in which case its rapid growth fixation to surrounding structures and interference with the function of the nerve will determine the diagnosis. Multiple neurofibromatosis of von Recklinghausen occurs in families and is associated with pigmentation of the skin and nodules scattered along both the subcutaneous and deep nerves. A diffuse enlargement due to fibrous changes in the branches of a nerve or of contiguous nerves leads to a condition known as *plexiform neuroma*. Schwannomata (or neurinomata) are benign encapsulated tumours of the Schwann cells and can be enucleated without damage to the nerve.



## AFFECTIONS OF INDIVIDUAL NERVES

## SPINAL NERVES

The Cervical Plexus is injured in association with fractures and dislocations of the cervical vertebrae. The nerve lesion is rare and is greatly overshadowed by the vertebral injury and that of the spinal cord.

The Phrenic Nerve is injured by penetrating wounds or during operations. Irritation causes hiccough. When one phrenic nerve is paralyzed the corresponding half of the diaphragm rises instead of moving downwards during inspiration. When both are paralyzed the abdomen is sucked in during inspiration instead of being protruded.

The operation of crushing or avulsion of the nerve is sometimes practised in cases of early unilateral pulmonary tuberculosis to reduce the lung movements.

## THE NERVES OF THE UPPER EXTREMITY

## The Brachial Plexus

*Anatomy*—The brachial plexus is formed from the anterior primary divisions of the 5th 6th 7th 8th cervical and the 1st dorsal nerves. The root supply of the muscles of the upper extremity can be given as follows—

5th Cervical	Rhomboids, supraspinatus and infraspinatus, deltoid, biceps, brachialis actions and the supinators of the forearm.
6th Cervical	Clavicular head of pectoralis major serratus magnus, the pronators, and the radial extensors of the wrist.
7th Cervical	Sternal head of pectoralis major triceps, extensor carpi ulnaris and the extensors of the fingers.
8th Cervical	The flexors of the wrist and fingers.
1st Dorsal	The intrinsic muscles of the hand.

Injuries are caused by stretching or tearing when the arm is violently pulled away from the body by direct contusion by fracture or dislocation of the spine clavicle or shoulder by penetrating wounds and by the pressure of scar tissue callus tumours or a cervical rib. The injury may be complete or partial, and affect either the spinal nerves the cords trunks or branches of the plexus. It is important that diagnosis should include exact localisation of the injury within the plexus.

**WHOLE PLEXUS TYPE.**—These injuries are rare and are produced by violent wrenching of the arm away from the body e.g. when a workman's hand is trapped in rotating machinery and he is whirled round and round or when a man seeking to board a fast moving vehicle grips the handrail but fails to secure foothold. Flaccid paralysis of all the muscles of the arm, forearm and hand is present and usually the deltoid and pectorals are affected but only in very high lesions will the rhomboids and spinati or serratus magnus be involved. Anæsthesia is present over the whole arm except over the deltoid and inner aspect of the upper two-thirds of the arm. If the 1st dorsal nerve is injured high up the sympathetic fibres will be

torn and contraction of the pupil, enophthalmos and absence of sweating in the face and arm on the side of the lesion are present. Expectant treatment should be adopted, the arm being placed in a light metal splint, the humerus abducted to 90° and externally rotated, the elbow flexed to a right angle, the forearm supinated and the wrist and hand slightly dorsiflexed. Massage and electrical treatment are given to all the paralysed muscles for at least three months. If no improvement is seen and if the reaction of degeneration is present, operative exposure must be considered.

**UPPER ARM TYPE.**—The Erb-Duchenne palsy is by far the most common injury and is due to a lesion of either the 5th or the 6th and 7th cervical anterior primary divisions. It frequently arises from a birth injury, the head being stretched away from the shoulder during a difficult delivery. In later life falls on the side of the head or the point of the shoulder which violently separate them may cause this type of lesion.

**Symptoms.**—The arm hangs uselessly by the side and is internally rotated, the elbow is extended and the palm faces backwards (waiter's arm). Flaccid paralysis is present in the deltoid, supraspinatus, infraspinatus, biceps, coraco-brachialis, brachialis anticus and supinator, and occasionally in the extensors of the wrist. There is a small area of anaesthesia over the outer aspect of the arm.

**Diagnosis.**—The history of a prolonged and difficult labour or of a definite injury makes diagnosis easy and further there is tenderness on deep pressure in the supraclavicular triangle. In adults with an incomplete lesion pressure causes tingling in the distribution of the 5th nerve. A fractured clavicle at birth may cause difficulty because the infant does not move the arm and the root of the neck is tender, but an X-ray and the absence of paralysis will reveal the real lesion. Acute arthritis of the shoulder and syphilitic epiphysitis of the head of the humerus give rise to a pseudoparalysis but there is swelling around the shoulder and signs of true palsy are absent. Long-standing cases of Erb's palsy must be distinguished from anterior poliomyelitis and from muscular dystrophy of the scapulo-humeral type. Infantile paralysis will be recognised by its acute onset in a previously healthy child, while in muscular dystrophy both shoulders are affected and the scapulae will show winging.

**Treatment.**—Erb's palsy is usually incomplete and recovery is good every case if diagnosed at once and treated efficiently. The arm is held in a Fairbank's splint in the position already described, i.e. shoulder abducted and externally rotated, elbow flexed to a right angle, forearm supinated and wrist dorsiflexed. Massage and galvanic stimulation are necessary for a long time. Failure of recovery and development of the reaction of degeneration point to a complete lesion, the results following operation for which are far from satisfactory.

**LOWER ARM TYPE.**—Klumpke's palsy is due to an injury to the 1st dorsal nerve and frequently to the 8th cervical. It may be caused by birth injuries or by the wrench sustained when a falling person attempts to save himself by grasping some support.

**Symptoms**—Flaccid paralysis of all the intrinsic muscles of the hand results from injuries to the 1st dorsal nerve and when the 8th cervical is also injured there will be paralysis of the flexors of the wrist and fingers. The patient will be unable to adduct or abduct the fingers or to oppose the thumb. Later the wasting of the thenar, hypothenar and interosseal muscles leads to a claw hand the fingers being hyperextended at the metacarpophalangeal and flexed at the phalangeal joints. The sensation of the hand is not impaired but *anæsthesia* is present over the inner aspect of the arm and forearm. Injury to the 1st dorsal nerve close to the cord involves the sympathetic fibres, causing *enophthalmos*, narrowing of the palpebral fissure and contraction of the pupil which dilates either very slowly or not at all. The eye symptoms denote an injury so close to the cord that operation is hardly likely to do good but fortunately these brachial plexus lesions are usually incomplete as is shown by the dilation of the pupil when cocaine is instilled.

**Diagnosis**—The history of an injury is as a rule present but the condition has to be distinguished from anterior poliomyelitis and from the cervical rib syndrome.

**Treatment** consists in splinting to relax and support paralysed muscles combined with prolonged massage and electrical stimulation. If the reaction of degeneration sets in operative exposure must be undertaken. The further the nerve lesion is from the cord the more hopeful the prognosis.

**Injuries to the Cords**.—The inner, outer and posterior cords may be injured by fractures of the clavicle, scapula or humerus and by subsequent attempts at reduction. The injury most commonly takes the form of compression and is rarely complete.

THE INNER CORD is most frequently involved and there results a paralysis of all the intrinsic muscles of the hand and those of the forearm supplied by the ulnar nerve, a claw hand being produced. *Anæsthesia* is present over the inner aspect of the arm and forearm and the ulnar area of the hand.

THE OUTER CORD injury is rare and results in paralysis of the biceps, coraco-brachialis, brachialis anticus and those flexors of the wrist and fingers supplied by the median nerve. The intrinsic muscles of the hand derive their innervation from the inner cord and are therefore unaffected. *Anæsthesia* is present over the outer surface of the forearm and the median area of the hand.

THE POSTERIOR CORD is also seldom injured. It results in paralysis of the deltoid, supraspinatus, infraspinatus, triceps, teres major and minor and the muscles supplied by the musculospiral nerve. *Anæsthesia* is limited to a small area on the outer aspect of the arm and forearm.

**Treatment** consists in splinting to relax the muscles and prevent deformity and in massage and galvanism but the onset of the reaction of degeneration will determine the necessity for exploration and repair of the injured cord.

The Long Thoracic Nerve of Bell may be injured in the neck by penetrating wounds, blows and pressure from weights carried on the

**shoulder** It has been damaged in operations on the neck and axilla during the radical treatment of carcinoma of the breast. Uncomplicated injuries of this nerve cause paralysis of the serratus magnus. When it is compressed by heavy weights carried on the shoulder the branches of the 3rd and 4th cervical nerves to the lower part of trapezius and the nerve to the rhomboids are usually involved at the same time.

**Symptoms**—If the serratus magnus alone is paralyzed little deformity is visible when the arm hangs at the side except that the inferior angle of the scapula is more prominent than that of the opposite side. The patient cannot raise the arm forwards in front of the body above the level of the shoulder nor can he push forward against resistance at the level of the shoulder attempts to carry out these movements being accompanied by marked *winging of the scapula*. Similar movements can be performed below the shoulder level unless the lower part of the trapezius is also injured. In these combined nerve lesions winging and tilting of the scapula are marked even when the arm is held at the side and this deformity is increased immediately any pushing movement is attempted.

**Treatment**—These injuries are usually incomplete and support of the paralyzed muscles with massage and galvanic stimulation suffice to bring about a complete recovery. With the onset of the reaction of degeneration the nerve should be exposed and sutured and if this fails the deformity of the scapula may be corrected by transplanting the insertion of the lower part of the pectoralis major into the inferior angle of the scapula.

**The Nerve to the Rhomboids** is rarely injured alone but if this should happen the scapula is on a lower level than its normal fellow its inferior angle is carried away from the midline and its spine lies more obliquely.

**The Suprascapular Nerve**.—Injuries to this nerve cause wasting and paralysis of the supraspinatus and infraspinatus with weakness in abduction and external rotation of the arm. The lesion is incomplete and the usual treatment will suffice.

**The Circumflex Nerve** is injured by direct wounds or blows and fractures of the surgical neck of the humerus dislocations of the shoulder and compression from crutches. The deltoid and teres minor are paralyzed and abduction of the shoulder is lost. Marked wasting of the deltoid is present. There is a small area of anesthesia over the posterior border of the deltoid. Lesions of the 5th cervical nerve give rise to a similar disability but are characterized by paralysis of the spinati and a larger area of anesthesia.

If an injury to the circumflex nerve is suspected the arm should be held in abduction to a right angle on an abduction splint and massage and electrical treatment given to the deltoid. Even when the paralysis of this muscle is complete other muscles will in time overcome the disability and operation is never required.

**The Musculospiral Nerve** may be injured by penetrating wounds but the damage is usually subcutaneous. The dislocated head of the humerus old fashioned crutches and the sharp edge of a chair over which the drunken man hangs his arm are causes of compression lesions in the

axilla in the arm itself the nerve winds round the humerus and is liable to injury in fractures of the middle and lower thirds of the shaft and it may later be involved in the callus. A tourniquet applied too tightly or left on too long will cause damage.



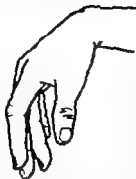

FIG 462

The dropped wrist position resulting from musculospiral nerve palsy

The resultant paralysis involves the extensors of the wrist thumb and fingers causing wrist drop (Fig 462) and pronation of the forearm. Supination of the flexed arm can still be carried out by the biceps but the patient cannot voluntarily extend the wrist or fingers. If the lesion is high up active extension of the elbow will be lost owing to paralysis of the triceps and anconeus. As the wrist is flexed, the grip is weak, since the extensors are unable to extend and stabilize the wrist to assist the action of the flexors. If the wrist and proximal phalanges are held in extension the interossei and lumbricals are

able to straighten the middle and distal phalanges. When the nerve is injured above the origin of the external cutaneous branch there will be anaesthesia over a small area on the back of the radial side of the hand and thumb but injuries below this level cause no sensory loss.

The majority of musculospiral nerve injuries are incomplete but even in complete lesions the prog-



FIG 463

The hand in a Robert Jones's long cock-up splint.

nosis is good. The wrist and fingers are held in hyperextension on a Robert Jones's long cock up splint (Fig 463) and massage and galvanic stimulation given until signs of active extension of the wrist return. If the reaction of degeneration sets in or if there are no signs of improvement in three months the nerve must be exposed and freed. The results of operation on the musculospiral are superior to those on all others except its counterpart in the lower limb—the external popliteal—probably because it is largely a motor nerve. When the nerve lesion is discovered in association with fractures of the humerus operation should always be advised not only to repair the nerve but to restore the fracture. If all treatment



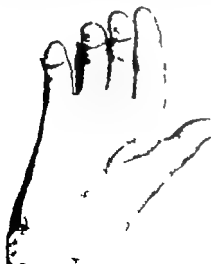

FIG 464

Wasting of the thenar eminence in median nerve palsy

has proved unsuccessful various tendon transplantations can be done to restore the extension of the wrist.

The posterior interosseous nerve is occasionally injured by posterior dislocations or fractures of the head of the radius or by operations in this region. Proper treatment of the dislocation or fracture with support massage and electrotherapy to the paralysed extensors will usually achieve a good recovery. Operation should be performed if no recovery is seen after two months.

*The Median Nerve is commonly injured in any part of its course more especially by incised wounds in front of the wrist and by becoming involved in fractures around the elbow. Such severe disability of the hand results that early recognition and prompt treatment are of paramount importance.*

**INJURY IN FRONT OF THE WRIST**—The abductor opponens and outer half of the flexor brevis pollicis are paralysed, and there is marked wasting of the thenar eminence (Fig 464) and flattening of the hand as the thumb falls back into the same plane as the fingers. Abduction and opposition of the thumb are lost (Fig 465). Attempts to produce opposition of the tip of the thumb to the tip of the little finger result in flexion and adduction of the thumb the patient being unable to bring the thumb forward from the plane of the fingers and swing it across the palm. Abduction to a small extent can be simulated by the extensors but again the thumb remains in the plane of the fingers.



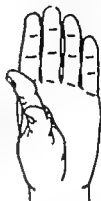

FIG 463

Diagram illustrating the movement of the thumb when the median nerve is undamaged.

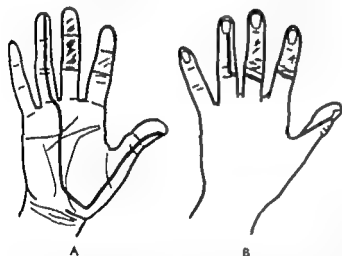

FIG. 466

A, diagram showing the extent of anesthesia on the palmar aspect as the result of division of the median nerve at the wrist; B, the changes on the dorsal aspect of the hand. The heavily shaded area represents the loss of protopathic sensation while the whole area enclosed in the heavy black line shows the extent of the epicritic loss.

**Anæsthesia** is present throughout the anatomical distribution of the nerve. Epicritic sensation is lost over the outer half of the palm over the palmar aspect of the index middle and radial half of the ring fingers and over the dorsal aspect of the distal two-thirds of these fingers. Protopathic loss is much less extensive and is confined to the distal half of the index and middle fingers (Fig 453 A and B).

**INJURY NEAR TO ELBOW**—The follow

ing muscles are paralysed in addition to the above pronator radii teres, flexor carpi radialis flexor longus pollicis pronator quadratus all the flexor sublimis digitorum and the outer half of the flexor profundus

**digitorum** The patient will also lose the power of pronation radial deviation of the wrist and flexion of the index and middle fingers. **Anæsthesia** remains as before with the addition of some loss of deep sensibility over a small part of the area.

Trophic changes are well marked in both lesions, and the skin and nails are seriously affected. **Causalgia** is particularly likely to occur in partial injuries of this nerve.

**Treatment**—Every wound in front of the wrist should be regarded as containing a severed median nerve until exploration has proved the contrary. Immediate primary suture is the best possible treatment. If the injury is unrecognised secondary suture should be undertaken as soon as latent sepsis has disappeared. The prognosis is not altogether satisfactory but so serious is the disability of a complete median injury that operation must be performed in every case.

**THE CARPAL TUNNEL SYNDROME**.—Of recent years symptoms of median nerve compression previously referred to cervical rib or other pressure cause at the thoracic inlet have been shown to be due to pressure upon the nerve in the carpal tunnel. Of this there can be no doubt because in well-defined cases the nerve is flattened antero-posteriorly. The cause is far from clear but presumably may be attributed to collagenosis of the anterior retinaculum. Patients usually women over 40 years of age complain of tingling or shooting pains in the thumb index and middle fingers often combined with inability to carry weights in that hand to drive a car or to do needlework. In advanced cases there will be appreciable wasting of the intrinsic muscles of the thenar eminence.

**Treatment** is division of the anterior retinaculum. The result is so dramatic that the patient is aware of relief as soon as she recovers from the anæsthetic.

**The Ulnar Nerve** is liable to injury in fractures of the internal condyle of the humerus and of the olecranon and in dislocations of the elbow and shoulder. It may be involved at the time of the actual injury during subsequent attempts at reduction or compressed later by callus or scar tissue. It may also be severed in cuts in the front of the wrist or forearm or on inner aspect of upper arm.

**INJURY AT THE WRIST**—The muscles of the hypothenar eminence the adductor transversus and adductor oblique pollicis the deep or long head of the flexor brevis pollicis the two inner lumbricals and all the interossei are paralysed. Marked wasting of the hypothenar muscles and in all the interosseous spaces particularly between the thumb and index finger ensues (Fig 467). The following movements are lost. When the fingers are fully extended the patient cannot abduct or adduct them. Adduction of the thumb is impossible i.e. the thumb cannot be moved from the abducted position into contact with the radial border of the palm. The metacarpophalangeal joints cannot be flexed or the interphalangeal joints extended. The hand is therefore held in the claw hand or *main-en-griffe* position (Fig 468) with the metacarpophalangeal joints hyperextended and the phalangeal joints flexed. The clawing does not affect the index and middle fingers so much as the others as their lumbrical muscles are not affected.

Epicritic sensation is lost over the ulnar portion of the hand the palmar surface of the little and the ulnar half of the ring fingers and the dorsal surface of these two fingers from their tips half way up them. Protopathic sensation is lost over a varying and usually very small area. Trophic changes in the anasthetic area are well marked. When the nerve is divided above the level of origin of the dorsal cutaneous branch there is an extension of the area of epicritic loss over the dorsal area of the hand and of the ring and little fingers



FIG 467

Wasting of muscles between thumb and index finger in ulnar nerve palsy



FIG 468

The *mets-ex-griffe* position of the hand in lesions of the ulnar nerve.

together with a less pronounced increase in protopathic loss (Fig 469 A and B)

**INJURY AT OR ABOVE THE ELBOW —**  
The paralysis now includes the flexor carpi ulnaris and the inner half of the flexor profundus digitorum so that further weakness in the power of flexion of ulnar abduction of the wrist and of the grip follows. The clawing of the hand is still more marked. Loss of deep sensibility will also be present in the ulnar part of the hand.

*Treatment* is exactly similar to that for median nerve injuries and the same principles apply

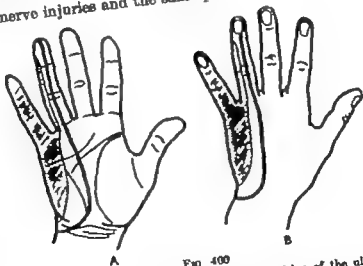

FIG 469

Diagram showing loss of sensation after division of the ulnar nerve. A, palmar and B, dorsal aspect of the hand. Areas of shading as in Fig 468

There is another injury of the ulnar nerve at the elbow which needs description viz recurrent dislocation from the groove behind the



internal condyle when the elbow is flexed. If it is not treated a *traumatic neuritis* will be set up and signs of incomplete physiological division follow. Operative treatment is essential the nerve being either sutured back in the groove or preferably displaced in front of the condyle and buried in the muscles.

The Intercostal Nerves may be injured in fractures of the ribs, and intercostal neuralgia follows pressure on the nerve roots by neoplasms, callus fractures of the spine, spinal caries, aneurysm or osteo-arthritis of the spine. Herpes zoster may cause intense intercostal neuralgia.

### THE NERVES OF THE LOWER EXTREMITY

*Anatomy*—The lumbosacral plexus is formed by the anterior primary divisions of the lumbar and sacral nerves. The root supply of muscles is as follows—

2nd and 3rd Lumbar	Sartorius, iliopsoas, pectineus and adductor longus.
2nd, 3rd and 4th Lumbar	Gracilis and adductor brevis.
3rd and 4th Lumbar	Obturator externus and quadriceps.
3rd, 4th and 5th Lumbar	Adductor magnus.
4th and 5th Lumbar and 1st Sacral	Glietel, semitendinosus, popliteus, quadratus femoris and gemelli inferior.
4th and 5th Lumbar and 1st and 2nd Sacral	Tibialis anticus, peronei.
5th Lumbar and 1st Sacral	Flexors of toes, tibialis posterior and abductor hallucis.
5th Lumbar and 1st and 2nd Sacral	Gemelli superior, obturator internus, semitendinosus and soleus.
1st and 2nd Sacral	Pyriformis, gastrocnemius, interossei and the two adductores hallucis.
1st, 2nd and 3rd Sacral	Biceps and extensors of the toes.

The Obturator Nerve is very rarely injured. It may be involved in dislocations of the hip and in a strangulated obturator hernia. It is more frequently divided intentionally to relieve adductor spasm in severe spastic paralysis. Complete division causes paralysis of all the adductors except part of the adductor magnus.

The Anterior Crural Nerve injuries are rare except in gunshot wounds. Paralysis of the quadriceps results with anaesthesia over the front and inner part of the thigh and on the inner aspect of the lower half of the leg around the internal malleolus. An attempt to suture the nerve should be made.

The Great Sciatic Nerve is commonly involved in gunshot wounds but otherwise only a posterior dislocation of the hip will affect it. The whole nerve, its internal or external popliteal portions may be injured, the last being the most common. The injury is usually below the buttock, and so the hamstrings are not affected as their nerve of supply comes off at a higher level. Complete division leads to complete paralysis of all muscles of the leg below the knee with absolute loss of sensation except in the area of the long saphenous nerve. Flaccid foot drop is present.

*Treatment* consists in the prevention of deformity and accurate suture of the nerve. Great care is taken to ensure that the two main divisions are in correct apposition. Prolonged massage and electro-therapy must be employed. The prognosis is unexpectedly favourable.

especially in respect of the external popliteal division. If nerve suture fails the resulting paralysis can be greatly ameliorated by suitable arthrodeses and leg irons.

SCIATICA is almost always a symptom of pressure on either the great sciatic nerve or the lumbosacral plexus. The causes are —

- 1 Pressure on the nerve roots by subluxations of or osteo-arthritic changes in the spine and sacro-iliac joints by spondylitis deformans by malignant growths or tuberculous disease of the spine by tumours of the cauda equina or the meninges and by herniation backwards of the nucleus pulposus of the intervertebral discs in the lower lumbar spine
- 2 Pressure on the lumbosacral plexus by the pregnant uterus fibroids ovarian tumours and malignant growths of the pelvic bones, prostate rectum or uterus
- 3 Pressure on the nerve trunk below the pelvis by the dislocated head of the femur aneurysms or new growths
- 4 Degenerative diseases of the spinal cord, such as tabes and syringomyelia
- 5 Diseases of the hip joint

True sciatic neuritis is unilateral and comes on in attacks which are precipitated by exposure to damp and cold. The diagnosis of a true sciatica must never be made until an exhaustive examination has eliminated any cause of pressure or tension.

*Symptoms*—Acute sciatica produces severe pain all along the course of the nerve. It may be paroxysmal or continuous and the patient avoids any movement likely to stretch the nerve. If he walks at all he goes on tiptoe with the knee flexed and hip slightly bent and puts as little weight as possible on that leg. The lumbar spine and pelvis are tilted to relax tension on the nerve roots. Examination reveals tenderness on pressure over the nerve in the thigh and, later, some wasting of the muscles of the calf and of the hamstrings. Attempts to straighten the knee when the hip is flexed cause severe pain, and the deep reflexes may be diminished. The condition tends to become chronic but an attack rarely persists for more than ten weeks.

Treatment consists in the discovery and elimination of the cause. The true primary sciatica is treated at first by rest in bed. Sedatives will be needed in the acute stage and so violent is the pain in some cases that morphia is required. The limb is most comfortable if a strapping extension is applied to the thigh to minimise movement and irritation and also to stretch the nerve. Heat, diathermy and short wave therapy are all useful. Later intractable cases may be benefited by injecting saline into the nerve oxygen into its sheath or by stretching the nerve by manipulation or operative exposure.

The External Popliteal Nerve may be injured in the lower part of the thigh or more commonly as it winds round the neck of the fibula. Paralysis has been known to follow the reduction of an intricate congenital dislocation of the hip of some years' duration. In complete division there is paralysis of the tibialis anticus the extensor group of the foot and the peronei. The foot is held in

position of equinovarus and voluntary eversion and dorsiflexion are impossible. Anaesthesia commonly involves the dorsum of the foot and the lower and outer part of the leg if the lesion is above the origin of its cutaneous branch. The nerve is frequently the site of peripheral neuritis in arsenical lead or alcoholic poisoning.

*Treatment* consists in early suture splinting and physiotherapy. If this fails subastragaloid arthrodesis gives good functional results.

The Internal Popliteal Nerve is rarely injured but may be involved in penetrating wounds or in the forced correction of an old-standing flexion deformity of the knee joint. Complete division paralyzes all the calf muscles and all the intrinsic muscles of the foot. There is anaesthesia of the sole of the foot of the plantar surface of the toes and of the distal part of the dorsal aspect of the four outer toes. There is a tendency to a later development of pes cavus or calcaneo valgus.

*Treatment* consists in early suture splinting and physiotherapy. The results are poor but the resulting deformity is not very disabling.

Partial injuries of both internal and external popliteal nerves may cause severe causalgia.

The Anterior and Posterior Tibial Nerves are occasionally injured by penetrating wounds and by fractures of the tibia and fibula. The results are similar to those of injury to the popliteal nerves but the degree of paralysis and the extent of anaesthesia is less and is determined by the level of the injury.

## THE CRANIAL NERVES

The cranial nerves are injured in fractures of the base of the skull and after they have emerged from their respective bony foramina by penetrating wounds or by operative mistake. In fractures the nerves may be torn completely across when the paralysis is complete they may be contused in which case function will return after a period of paralysis or there may be hæmorrhage into the sheath with a gradual loss of function. The nerves may be compressed by scar tissue callus gummata tumours aneurysms or the swelling which follows a chronic meningitis. All the cranial nerves are liable to injury but the Vth VIIth Xth and XIIth are most commonly involved. Although many of these lesions are intracranial it is nevertheless the nerve trunks which are damaged and not the nerve centres so that the paralysis is of the lower neurone type and on the same side as the injury except in certain lesions of the optic nerve.

**Ist or Olfactory Nerve.**—Loss of smell results from lesions of this nerve produced by fractures of the cribriform plate contusion of the anterior lobes and pressure from tumours or chronic meningitis. Tests are carried out with aromatic substances, e.g. peppermint or oil-of-cloves and not by irritant gases. The sense of taste is often impaired when smell is lost.

**IInd or Optic Nerve.**—Lesions of this nerve may be due to fractures intracranial lesions, penetrating wounds and from tumours, aneurysms or the inflammatory exudate. The degree of loss of vision will depend on the extent and site of the damage. A nite optic

chiasma causes bitemporal hemianopia. Pressure on the optic tract or on the occipital centre leads to hemianopia.

Optic neuritis or papilloedema is an oedema of the disc (choked disc) and is generally caused by increased intracranial pressure. Primary optic atrophy results from pressure on the nerve or from general disease and is recognised by the clearly defined white appearance of the disc. Secondary optic atrophy follows increased intracranial pressure the disc being grey white and irregular in outline.

**IIIrd or Oculomotor Nerve**—A partial paralysis of this nerve may occur in fractures involving the sphenoidal fissure or result from the pressure of hæmorrhage aneurysm gumma or new growth. The symptoms of a complete lesion which is uncommon are ptosis of the upper eyelid from paralysis of the levator palpebræ external squint from palsy of all the recti muscles except the external and slight downward rotation of the eye from paralysis of the inferior oblique. Diplopia or double vision is therefore present. As the constrictor of the iris is paralysed the pupil is dilated and there is loss of accommodation and reaction to light. Exophthalmos—protrusion of the eyeball—may be present to a slight degree.

When all the muscles of the eye are paralysed the condition is known as ophthalmoplegia externa and is generally due to a gumma in the floor of the third ventricle.

**IVth or Pathetic Nerve** is very rarely damaged. Its injury results in paralysis of the superior oblique with deficient movement on looking downwards and outwards and so causes double vision.

The treatment of lesions of the first four cranial nerves is the removal of the cause should that be accessible.

**Vth or Trigeminal Nerve** or its branches may be injured in fractures of the base of the skull and compressed by hæmorrhage aneurysm gumma or growth. Complete division results in anæsthesia of the whole area supplied with paralysis of the masseter pterygoid and temporal muscles. Mastication is still possible the opposite muscles being strong enough but the jaw deviates towards the paralysed side owing to the action of the sound external pterygoid. Injury to the ophthalmic division affects the conjunctiva and cornea which become insensitive to foreign bodies and so are liable to infection and ulceration.

The Vth cranial nerve is of peculiar surgical importance because of the frequency with which it is affected by irritative lesions.

**TRIGEMINAL NEURALGIA** may be due to pressure or to an irritation from infective processes of the teeth buccal cavity nose nasal sinuses and middle ear and possibly to a syphilitic neuritis. Only in the absence of all these causes of irritation can true trigeminal neuralgia or tic douloureux be diagnosed. This disease affects middle-aged people especially women and is one of the most painful conditions known. It is always unilateral and attacks the maxillary and mandibular divisions. The pain comes on in paroxysms which at first are moderate in degree and are separated by considerable intervals of weeks or months but later the attacks become more frequent and more severe. They are brought on by trifling stimuli such as

eating washing or a puff of wind. The skin of the affected area of the face and the mucous membrane of the tongue and cheek become hypersensitive. During the attack the muscles of the jaws, and even of the neck, twitch. Eventually the pain is so severe that the patient is left completely prostrated and terrified lest any stimulus should precipitate another attack. The ophthalmic division is much less often affected than the other branches although profuse lachrymation may be present in the attacks.

**Treatment**—Every possible source of irritation must be carefully excluded and the general health of the patient improved as far as possible. The pain in the early stages will be controlled by analgesics but in the later attacks only morphia can give relief. Two methods of operative treatment are possible alcohol injection and section of the sensory root behind the Gasserian ganglion. Injection should always be given a trial first and yields a high percentage of successes. A description of the two procedures is given on page 928.

Neuralgia in some of the terminal branches of the Vth nerve occurs independently of a true *tic douloureux*, the supra-orbital and inferior dental nerves being sometimes affected. If no cause can be found the nerve should be divided and a small portion removed.

**Vth or Abducent Nerve** is injured in penetrating wounds or fractures of the skull and is compressed by a gumma aneurysm or tumour. Its paralysis results in internal strabismus and diplopia.

**VIIth or Facial Nerve**—Lesions of this nerve result in facial paralysis and are due to disease injury or compression of (a) the cerebral motor cortex corona radiata and corpus striatum (b) the nucleus in the floor of the fourth ventricle or (c) the trunk of the nerve. Lesions above the nucleus cause paralysis of the upper neurone type on the opposite side without the reaction of degeneration and in these cases the lower half of the face is chiefly involved and emotional expression is not interfered with as much as voluntary movement. Subcortical lesions are usually merely a part of more widespread damage from which a hemiplegia develops. The lesions of the nerve trunk are caused by hemorrhage thrombosis aneurysm abscess gumma or new growth. In the nuclear and trunk affections the whole face is paralyzed on the same side the muscles atrophy rapidly reaction of degeneration is present and emotional expression and voluntary movement are equally lost.

**LESIONS OF THE NERVE TRUNK**—The nerve is commonly damaged in fractures of the base of the skull which involve the temporal bone and it may be compressed by an acoustic nerve tumour in the internal auditory meatus. As the nerve passes through the aqueduct of Fallopius it may be involved in inflammatory diseases of the middle ear in tuberculous foci and in malignant disease of this region. Here also the nerve may be injured in operations for mastoid disease. Outside the skull the nerve may be involved in infections or growths of the parotid gland or it may be damaged during operations.

**COMPLETE FACIAL PALSY** is characterised by marked asymmetry the affected side of the face being smooth and expressionless and the natural folds absent. The palpebral fissure is widened and the lower

everted with its punctum lacrymale droops away from the eyeball so that tears run down over the cheek. Voluntary and emotional movements are entirely lost and all attempts at smiling cause the face to be drawn to the opposite side. The conjunctival reflex is lost and corneal ulceration ensues. Owing to the paralysis of the orbicularis *oris* the patient cannot show his teeth or whistle and pronunciation of the labials is imperfect. Paralysis of the buccinator allows food to collect between the cheek and the teeth. When the lesion is in the petrosal region the auditory nerve may also be involved. The chorda tympani may be damaged resulting in loss of taste in the anterior part of that side of the tongue with diminished salivary secretion or the petrosal nerve may be injured with paralysis of the same side of the soft palate.

*Treatment*—The cause must be sought for and removed or eliminated if possible. Division of the nerve during operations should be remedied by immediate suture. The muscles of the face should be treated by electrical stimulation. If the nerve injury is due to fracture and compression by blood clot inside the temporal bone if no sign of improvement occurs and if the reaction of degeneration has set in the nerve should be decompressed by removal of the walls of its bony canal. If the injury is inaccessible or if the cause cannot be removed and the reaction of degeneration is present the operation of facio-hypoglossal anastomosis should be performed. The results are distinctly good and facial movements slowly return. The patient moves the tongue and the face together but in time is able to dissociate the two movements. If all these procedures fail certain plastic operations may succeed in improving the deformity of the face even if active movements are still absent.

**BELL'S PALSY** is a condition of facial paresis due to a neuritis of rheumatic nature brought on by exposure to cold and draughts. It generally recovers in a few weeks with the administration of potassium iodide and sodium salicylate accompanied by massage and electrical treatment.

**FACIAL TIC (Histrionic Spasm)** is a painless clonic spasm of the facial muscles affecting either the whole of one side of the face including the platysma or certain muscles only such as the orbicularis *oris*. It may be due to an irritative lesion of the brain or may be reflex from irritation of the Vth nerve endings. The more severe forms are usually due to irritation in the petrous bone and these may cause the patient much distress.

*Treatment* consists in removal of the cause if possible the administration of antispasmodic medicines counter irritation over the nerve and improvement of the general health. The severe cases have been treated by division of the nerve followed by a facio-hypoglossal anastomosis.

**VIIIth or Auditory Nerve**—Nerve deafness results from division of the nerve in fractures of the base of the skull or from compression by tumours either of the nerve itself or of the cerebello pontine angle. Irritation of the nerve causes tinnitus vertigo and nystagmus. Tumours of the nerve or in its neighbourhood can be successfully removed.

**IXth or Glossopharyngeal Nerve.**—This nerve lesions of which cause difficulty in swallowing (dysphagia) and in speaking (dysarthria) is very rarely damaged.

**Xth or Vagus Nerve** may be injured within the skull in the neck or in the thorax. Intracranial conditions such as tumours, gummata or meningitis compress the nerve which is also injured by fractures of the skull. In the neck it may be divided or dragged on during operations involved in new growths or malignant cervical glands or injured in penetrating wounds. Aneurysms and neoplasms may cause pressure lesions in the thorax.

If one vagus nerve is divided completely immediate inhibition of the heart and of respiration will result but this is usually temporary. Prolonged irritation of the nerve however may cause permanent cessation of the heart action and of respiration. If the site of injury is above the origin of the recurrent laryngeal nerve there will be acceleration of the pulse rate with palpitation and slowing of the respiration rate and fear of suffocation in addition to the signs of recurrent laryngeal palsy. In lesions below the origin of the recurrent laryngeal branch these symptoms will be much less severe.

Paralysis of half of the palate will result if the injury is above the origin of the branches to the pharyngeal plexus.

**THE SUPERIOR LARYNGEAL NERVE** may be damaged during operations when there will be hoarseness from paralysis of the cricothyroid muscle and loss of sensation in the larynx which will permit the aspiration of solid particles into the lungs.

**THE RECURRENT LARYNGEAL NERVE** which is the motor nerve to the laryngeal muscles may be damaged during operations, especially on the thyroid gland. The left nerve may be pressed on by aneurysms of the aortic arch, and the right by aneurysms of the subclavian artery. Malignant disease at the root of the neck frequently involves these nerves, especially the left. Incomplete lesions result in an abductor paralysis of the vocal cord on the affected side with hoarseness of the voice while in the complete lesions both abductors and adductors are affected and the cord takes up a midway position. These conditions can only be diagnosed by laryngoscopic methods. Bilateral abduction palsy leads to stridor and urgent dyspnoea. Aphonia results from bilateral adductor palsy but this condition is usually functional.

Division of the vagus or of one of its branches should be treated by immediate suture if recognised at the time.

**XIth or Spinal Accessory Nerve** is involved in intracranial disease in fractures of the base of the skull or in inflamed or malignant glands of the anterior triangle and it is particularly liable to injury during operations in the upper part of the neck. The spinal accessory nerve supplies the trapezius and the sternomastoid but these muscles are also supplied by branches of the cervical plexus so that injury to the spinal accessory does not result in complete paralysis unless these other nerves are damaged at the same time. The sternomastoid and the upper part of the trapezius undergo marked wasting. The shoulder droops and the scapula is rotated so that the inferior angle approaches the midline while the superior angle forms a prominence under the

wasted muscles. In injuries in the posterior triangle the branches of the third and fourth cervical are likely to be affected and the trapezius is completely paralysed when the scapula rotates even more markedly. When the arm has been abducted to a right angle by the deltoid the patient cannot raise it above the head. There is some winging of the scapula but this can be controlled by the serratus magnus in the action of raising the arm in front of the body.

Division of the spinal accessory nerve should be treated by immediate suture if recognised at the time. Late suture has not been attended with much success.

**XIIth or Hypoglossal Nerve**—Lesions of this nerve result from intracranial disease, fractures of the base of the skull, aneurysms, new growths, gummata and operations in the neck. The half of the tongue on that side is paralysed, its muscles undergo wasting and it becomes flaccid and wrinkled. When the tongue is protruded the muscles on the unaffected side push it over to the paralysed side. The disability in mastication, swallowing and speaking is not permanent.

R. Y. PATON

## THE AUTONOMIC NERVOUS SYSTEM

The surgery of the autonomic nervous system has passed beyond its adolescent stage and many of the problems previously awaiting solution have been settled. Our knowledge of its successes and limitations is more clearly defined.

**Surgical Anatomy**—Although surgery of this system is largely that of the sympathetic side yet the full value of this branch of surgery cannot be appreciated unless the influence of the parasympathetic system is carefully studied. Interest centres mainly upon the cervical and lumbar ganglia and the sacral plexus.

**The Sympathetic System** consists of the thoracolumbar outflow from cells situated in the intermediolateral cell column of the spinal cord in all the thoracic and upper two lumbar segments. These spinal filaments are medullated and are known as preganglionic. They connect with cells in the outlying ganglia, whence non-medullated postganglionic fibres are distributed to their varying destinations. There is some evidence of a higher centre in the posterior region of the hypothalamus.

In the neck there are three ganglia—superior, middle and inferior—through which fibres pass to the upper extremity, head and neck. There are ten to twelve ganglia in the thorax, four in the lumbar region and four to five sacral.

**The Parasympathetic System** or craniosacral outflow has a much more limited field of origin arising from cells in the midbrain, bulb and sacral region of the cord. Their medullated preganglionic fibres are of considerable length as they end in ganglia in or close to the viscera which they innervate. The tectal outflow arises in the nucleus of the third nerve in which it leaves the brain. The bulbar outflow is concerned with the facial, glossopharyngeal and vagus nerves. The sacral filaments arise in the 1st, 2nd, 3rd and 4th sacral segments.

**Physiology**—Generally speaking the sympathetic system is vasoconstrictor. In hollow viscera it closes sphincters and relaxes the remainder.



of the muscle of the organ concerned. It also produces glandular activity, dilatation of the pupils and increase in the pulse rate. Parasympathetic nerves are vasodilator and in hollow viscera relax sphincters and activate the peristaltic musculature. These effects are due to a chemical secretion produced by and acting upon the synapses that liberated by sympathetic fibres being adrenalin, that by the parasympathetic acetylcholine.

It will be readily understood that in internal organs these two divisions of the autonomic nervous system must be closely co-ordinated and their proper function demands perfect timing. Imbalance between them is likely to lead to various clinical syndromes calling for surgical relief.

### INDICATIONS FOR AUTONOMIC SURGERY

These can be classified as follows —

#### I *Diseases of the Cardiovascular System*

##### A *Of extremities*

- 1 Raynaud's disease
- 2 Thrombo-angitis obliterans
- 3 Acrocyanosis
- 4 Erythromelalgia.
- 5 Erythrocyanosis
- 6 Cervical rib
- 7 Polomyelitis
- 8 Chronic ulcers
- 9 Arterial spasm
- 10 Threatened gangrene

##### B *Of head*

- 1 Retinitis pigmentosa
- 2 Ménière's syndrome
- 3 Vertigo

##### C *Angina pectoris*

##### D *Essential hypertension*

#### II *Visceral Disease*

- 1 Plummer Vinson syndrome
- 2 Cardiospasm
- 3 Idiopathic dilatation of colon
- 4 Renal sympathetico-tonus
- 5 Cord bladder

#### III *Relief of Intractable Pain*

- 1 Inoperable visceral growths.
- 2 Painful amputation stumps.
- 3 Painful ulcers
- 4 Causalgia

#### IV *Hyperidrosis*

#### V *Intractable Dysmenorrhoea*

## CARDIOVASCULAR DISEASE

Pain in and pallor of peripheral structures e.g. fingers and toes are an indication of some embarrassment of the arterial supply to the parts. In one group of such diseases the changes in the vessel wall are degenerative and fibrosis and calcification lead to loss of elasticity and narrowing of the lumen. In other conditions however the arterial wall is not diseased but is in a state of spasm the calibre of the vessel being so reduced that peripheral ischaemia results. It must be obvious that no operation upon the autonomic system can have any beneficial effect after the arterial wall is permanently damaged by organic changes. It is in the vasospastic diseases and the earliest stages of arterial degeneration that sympathectomy serves a very useful purpose.

*Tests of Susceptibility*—It is right therefore that we should inquire if any reliable tests are available to differentiate spasm from organic narrowing. A number of such tests have been worked out each designed to demonstrate vasodilatation consequent upon temporary sympathetic paralysis. This is measured by the rise in skin temperature as recorded by a sensitive thermometer (thermocouple or oscillograph). Two methods are generally practised first the induction of reflex vasodilatation by immersing one limb in hot water and measuring the temperature of the other and second by paralyzing vasoconstrictor fibres by injecting 2 per cent novocain into the stellate ganglion ulnar nerve at elbow or median at wrist while the sciatic or external popliteal can be similarly treated. With maximum dilatation the skin temperature should rise to  $38^{\circ}\text{C}$ . If under the condition of these tests it fails to reach  $30^{\circ}\text{C}$  then spasm is slight organic constriction marked and sympathetic surgery is unlikely to achieve a favourable result.

*A In the Extremities*.—RAYNAUD'S DISEASE has been described on p 180. In the upper limb the sympathetic trunk is divided below the 3rd thoracic ganglion with section of the white rami of 2nd and 3rd thoracic nerves. That of the first thoracic must be preserved lest Horner's syndrome develop. To prevent regeneration the upper end is dissected up and stitched into the stump of scalenus anticus. In the lower limb a lumbar ganglionectomy will be required. THROMBO-ANGITIS OBLITERANS is described on page 281. Sympathectomy should be performed only if tests reveal a marked spasmodic element. In all cases operation should be bilateral. Prognosis is far from good.

In ACROCYANOSIS the pain, tenderness swelling and cyanosis of the hands together with any trophic changes are usually greatly improved by sympathectomy.

In ERYTHROMELALGIA redness and pain appear to present a picture quite opposed to Raynaud's disease nevertheless lumbar sympathectomy often gives relief. In ERYTHROCYANOSIS a plum-coloured change is seen in the legs in women chiefly upon the antero lateral surfaces. Later nodular patches appear in the subcutaneous tissues and these break down to form indolent ulcers. For these later manifestations lumbar sympathectomy gives brilliant results.

*CERVICAL RIB*—Certain cases of cervical rib and of the so-called

scalene syndrome (p. 375) do not gain relief from rib removal or scalene section. Such patients may improve after cervical sympathectomy.

**POLIOMYELITIS AND CHRONIC ULCERS** both show improvement from sympathetic surgery.

**ARTERIAL SPASM AND THREATENED GANGRENE.**—Apart from thrombo-angitis obliterans ischaemia and threatened gangrene are usually due to organic disease and not to spasm. Sympathectomy cannot be considered unless tests show a marked degree of spasm.

**B Of the Head.**—Resection of the upper cervical ganglion has been performed in an attempt to relieve those most difficult conditions, retinitis pigmentosa, Ménière's syndrome and vertigo. In none can the results be claimed as encouraging.

**C Angina Pectoris.**—Much work is being done on this subject. Although improvement can be expected from removal of the stellate and upper four thoracic ganglia the patient's condition is not conducive to extensive and dangerous surgical procedures especially when paravertebral injections may achieve a similar result.

**D Essential Hypertension.**—Provided that organic cardiac and renal disease can be excluded in patients below the age of 50 years, fair results may be anticipated after section of the splanchnic nerves in the thorax and of the coeliac and upper two lumbar ganglia upon both sides. This is a very drastic procedure with a high mortality but in carefully selected cases great improvement can confidently be expected.

### VISCERAL DISEASE

**Plummer-Vinson Syndrome.**—This disease of women—dysphagia, anaemia and atrophy of the mucous membranes of the tongue and pharynx—has been relieved in certain cases by removal of the upper cervical ganglion.

**Cardiospasm.**—Although section of the left gastric artery has been recommended the periarterial sympathectomy thus performed gives most discouraging results. Regular dilatation is more satisfactory.

**Idiopathic Dilatation of the Colon.**—Since Telford's discovery that spinal anaesthesia cures this condition lumbar ganglionectomy is no longer indicated.

**Renal Sympatheticotonus.**—Certain cases of hydronephrosis in which no cause can be demonstrated are believed to be due to achalasia. Only such cases as show a marked acceleration in emptying time of the pelvis after intramuscular injection of eserine (gr.  $\frac{1}{100}$ ) are suitable for sympathetic denervation. This is performed by a meticulous stripping of the renal pedicle.

**Cord Bladder.**—Retention with overflow or large quantities of residual urine without organic obstruction are sometimes due to loss of power in the parasympathetic. These conditions are associated with changes in the sacral segments of the cord, often so small as to yield no clinical evidence or at most a small area of anaesthesia around the anal orifice. Such patients are greatly improved by resection of the prostatic nerve.

No good results can be expected from this operation in gross lesions of the cord.

### INTRACTABLE PAIN

**Inoperable Visceral Growths.**—Apart from angina pectoris and ~~menorrhoea~~ sympathetic surgery holds out little hope of relief to sufferers from inoperable internal growths.

**Painful Amputation Stumps and Ulcers**—In both these conditions appropriate sympathectomy often leads to dramatic improvement.

**Causalgia** results from an incomplete division of nerves or their involvement in dense scar tissue. As a last resort after all local measures have been tried and failed sympathectomy sometimes brings relief.

### HYPERIDROSIS

Sweating hardly seems to justify operation but excessive sweating may lead to loss of employment and acute mental distress. Sympathectomy is completely successful in curing this embarrassing condition.

### INTRACTABLE DYSMENORRHOEA

The position of sympathetic surgery in this disease is discussed on page 856. Suffice it to say here that presacral neurectomy is to be considered only when other measures have failed.

R. M. HANDFIELD-JONES

## CHAPTER XLIV

### INJURIES OF BONES AND JOINTS

**SURGICAL ANATOMY—Bones.**—The bones of the skeleton are divided for purposes of classification into long bones short bones, flat bones and irregular bones. The long bones are found in the limbs and consist of a shaft and two articular ends. The shaft is a hollow cylinder enclosing a space, the medullary cavity. The walls of the shaft are formed of compact bone lined by a few scattered trabeculae of cancellous bone which towards the ends become more numerous the medullary cavity being correspondingly smaller. The articular ends are expanded, and consist of cancellous bone enclosed in a thin compact layer and capped on their articulating surfaces with hyaline cartilage. The medullary cavity contains yellow marrow a fatty tissue with few cells the interstices of the cancellous tissue are filled with red marrow consisting of blood spaces and groups of large hæmopoietic cells.

During the period of growth the articular ends are separated from the shaft by a plate of cartilage the epiphyseal cartilage. The articular end is then called the epiphysis, the shaft the diaphysis, and the part of the shaft next to the epiphyseal cartilage the metaphysis. Growth in length takes place entirely at the metaphysis growth in thickness is due to the laying down of new bone on the outside of the shaft by a layer of osteoblasts on its surface. The growing bone is more vascular than that of an adult, and contains a greater proportion of organic material. It can be bent considerably without breaking and may be broken in part of its thickness only when broken completely the ends tend to be jagged and serrated.

Bone is covered by periosteum a fibrous limiting membrane which is firmly adherent at the epiphyseal line and at the point of insertion of tendons or ligaments but is elsewhere loosely attached. The periosteum of a growing bone is more vascular and more easily stripped than that of an adult bone and when raised carries with it the superficial layer of osteoblasts.

The blood supply of the superficial layers of compact bone is carried by small vessels in the periosteum derived from those in the neighbourhood. The shaft is supplied by one or more nutrient arteries, which enter through foramina that are constant for each bone and divide into two main branches, whose terminations reach the metaphyses. The articular ends receive their supply from a vascular ring the circulus arteriosus of Loxer which surrounds the bone at the level of the epiphyseal cartilage and gives off branches both to the epiphysis and to the metaphysis.

The short flat and irregular bones consist of cancellous tissue enclosed in a layer of compact bone that is thin except where it transmits stress. The cancellous tissue of flat bones receives the special name of diploë.

**Joints.**—The joints of the body vary considerably in size strength and in the movements they permit. The capsule is a strong fibrous structure enclosing the joint space, and attached to the bones taking part in the joint being blended at the point of attachment with their periosteum. It is reinforced by ligaments which in some cases are thickened parts of its wall, in others separate bands outside its wall, and in others lie inside the joint.



- 3 General bone diseases of unknown origin—*osteitis deformans* (Paget's disease)
- 4 Atrophy (or *osteoporosis*) from old age or wasting diseases.
- 5 Nervous diseases general diseases such as *tubercle* general paralysis of the insane or *syngomyelia* lower motor neurone lesions such as *infantile paralysis*
- 6 Localised atrophy from pressure
- 7 Inflammatory diseases especially localised *gumma*
- 8 Innocent new growths *chondroma* giant-cell tumour or localised fibrocystic disease i.e. *single cysts*
- 9 Malignant new growths *primary sarcoma* *multiple myeloma* or bone metastases of carcinoma arising elsewhere

Many pathological fractures unite readily others slowly while some never join

**TRAUMATIC FRACTURES** are caused by the application to a healthy bone of violence sufficient to break it. Such violence may be *external* either *direct* applied to the bone at the point of injury or *indirect*—bending twisting or compression strains—usually applied in the long axis of the bone or *muscular* the sudden and inco-ordinated contraction of some powerful muscle or group of muscles

#### CLASSIFICATION OF FRACTURES

##### 1 ACCORDING TO THE NATURE OF THE INJURY TO THE BONE

Fractures are divisible into two main groups incomplete and complete

1 **Incomplete Fractures.**—The term should be restricted to those which do not involve the whole thickness of a bone. It is often extended to include fissured fractures which pass right across the bone but in which there is no separation

- (a) *Fissured Fractures* occur chiefly where the shell of compact bone is thin that is in flat bones and the articular ends of the larger long bones
- (b) *Greenstick Fractures* are seen in the long bones of children and are caused by indirect violence. The bone is broken transversely on the convexity of a curve and bent or compressed on the concavity (Fig 470)
- (c) *Cancellous Fractures* are caused by direct or indirect violence applied to the short and irregular cancellous bones and the articular ends of long bones and by indirect violence acting on the metaphysis of a growing bone
- (d) *Depressed Fractures* are usually seen in the skull but may occur in other flat bones or in large cancellous bones. They are due to the application of direct violence over a small area

##### 2 Complete Fractures.

- (a) *Single Fractures* are those in which the bone is broken into two fragments. They may be *transverse* *vertical*, *oblique* or *spiral*.
- (b) *Comminuted Fractures* in which the bone is broken into several pieces

3 **Impacted Fractures** are complete fractures in which one fragment has been driven into the other producing some degree of interlocking. Impacted fractures are usually seen in adults near the articular ends of long bones the shaft being driven into the cancellous tissue of the end.

4 **Separation of Epiphyses** occurs during childhood and adolescence. In the majority the injury is not a pure separation the line of cleavage



FIG 470

Antero-posterior and lateral views of a greenstick fracture of the radius.

passing into the metaphysis juxta-epiphyseal fracture being a more accurate description.

5 **Complicated Fractures** are those in which other important structures such as vessels or nerves are also damaged.

6 **Fracture-dislocations** in which the fracture is into or near a joint and accompanied by a dislocation of that joint e.g. Pott's fracture.

#### B ACCORDING TO THE NATURE OF THE VIOLENCE CAUSING THE FRACTURE

1 **Closed or Simple Fractures** are those in which there is no communication between the surface and the broken ends of the fragments.

2 **Open or Compound Fractures** are those in which a wound on the surface communicates with the site of fracture the presence of a wound does not make the fracture an open one unless it leads to the broken ends of the bone. Direct open fractures are those in which the wound of the soft parts lies over the site of injury to the bone they are usually caused by direct violence and the soft parts are lacerated and soiled by dirt or clothing. Indirect open fractures are due to perforation of the skin by the end of one of the fragments they are commonly caused by indirect violence and the opening is small.



not necessarily contaminated and after reduction of the displacement may lie at some distance from the site of fracture

### REPAIR OF FRACTURES

When a bone is broken the site of fracture is filled with blood clot the extent of which depends on the separation of the fragments and the degree of laceration of the surrounding tissues. The clot is first converted into granulation tissue indistinguishable from that replacing an ordinary hæmatoma. Osteoblasts derived from the bone fragments then invade the granulation tissue and lay down calcium in the intercellular substance. Osteoblasts are most numerous under the periosteum less in the endosteum and scanty in the compact bone therefore calcium is laid down in the outer part of the callus first



FIG. 471

Diagram showing the three types of callus as described in the text

next in the inner part and lastly in the middle zone. As calcium is deposited the tissue assumes a granular appearance under the microscope and stains deeply with hæmatoxylin. This calcified repair tissue is called callus, and the three zones are named external intermediate and internal callus (Fig 471). Calcification commences about the tenth day. After three weeks it is sufficient to throw a shadow on an X ray film and the callus can be felt clinically as a firm rounded mass at the site of fracture. At this time the bone can be bent but the fragments cannot be displaced without some force. After four to eight weeks the time depending upon the size of the bone and the age of the patient the callus is sufficiently firm to prevent any movement and union is said to have occurred.

At the time of union the fragments cannot be displaced without some violence but the fresh callus may be deformed if it is subjected to a more gradual strain. The repair is made strong and permanent

by the gradual replacement of callus by true bone a process called consolidation in the clinical ossification in the pathological sense. The calcified connective tissue is absorbed by osteoclasts, and true bone arranged in Haversian systems is laid down round the blood vessels by osteoblasts. At the same time the callus surrounding the shaft, and that filling the space of the medullary cavity between the fragments is removed so that the bone finally resumes a shape and structure approximating to its former state. If union has occurred in a position of deformity the new bone is laid down in buttresses that tend to correct the mechanical weakness inherent in that deformity. The process of consolidation requires roughly twice the time necessary for union in any bone. It is complete when the site of fracture is no longer palpable or tender and when an X ray shows trabeculation across the site of union.

Large amounts of callus are laid down when there is a large hæmatoma at the fracture line when the fragments are comminuted and

when movement takes place at the site of fracture during union excessive callus formation is common in childhood especially in fractures near the elbow. Little callus is formed when there is scant blood clot and little movement of the fracture as in partial fractures and fractures of bones that are immobilised by others such as those of the skull and pelvis.

**Delayed Union** may be due to local or general causes. Among the first are the conditions described above as leading to diminished callus formation: wide separation of the fragments, the interposition of soft parts, infection of a compound fracture or poor blood supply to one or both fragments. Among general causes may be mentioned diseases of the skeleton especially rickets, osteitis deformans and syphilis and systemic diseases leading to deficiency in all processes of repair. Union is said to be delayed if it has not occurred in three months.

A special warning is needed to emphasise the danger of skeletal traction, which has become so popular a method of treatment. Over-extension of the limb with wide separation of the fragments is very likely to occur unless careful watch is kept on the fracture during the early part of treatment. At the present time this over-extension during skeletal traction is the commonest cause of delayed union.

**Non union** is of two types. In *fibrous union* the ends of the bone are united by scar tissue which however is not converted into callus. The fragments are little altered in shape or structure but in time tend to become dense and avascular on their free surfaces. If the fractured bone is one not subjected to compression or angulation and if the space between the fragments is small and the band of fibrous tissue firm such a result will sometimes cause little disability. In the other type of non union a *false joint* or *pseudarthrosis* (Fig. 472) develops between the fragments. The ends become smooth, dense and avascular and between them a bursal cavity lined by fibrous tissue develops. The formation of a false joint is usually due to excessive movement during the process of union.

**Malunion** is union in a position of deformity with shortening, angulation, rotation or lateral displacement at the site of fracture. Malunion by disturbing the relationship of the joints above and below the fracture to each other interferes with their function and if left uncorrected, may lead in time to osteoarthritic changes.

## DIAGNOSIS OF FRACTURES

### Symptoms and Signs of Fracture

- 1 **History**.—The nature of the accident will often indicate whether a fracture is likely and its probable site. The patient usually knows that he has broken a bone.
- 2 **Impairment of Function**.—In all fractures there is some loss of

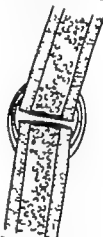

FIG. 472  
Diagram illustrating the formation of a false joint.

function in the injured part this is less in incomplete and impacted fractures and in those of one bone in the leg or forearm

3 Pain is present at the site of fracture and is increased by movement Pain in a bone at some distance from the point of application of violence is especially suggestive of fracture

4 Swelling round the fracture occurs early and is due to the effusion of blood Such swelling is usually visible but in a deep-seated bone may be appreciable only by palpation Later the swelling is increased by oedema which in some fractures notably in those of the lower end of the humerus and the leg and ankle may be extreme

5 Deformity or alteration of the normal alignment of the parts, is present except in incomplete fracture or in fracture of one bone of two The deformity may be one of shortening lengthening angulation rotation or lateral displacement or a combination of two or more of these.

6 Abnormal Mobility—When a bone is broken, movement becomes possible in a place where there is no joint Such abnormal movement may be obvious when the patient attempts to use the limb or may only be discovered on handling the part It is absent in incomplete and impacted fractures and in those of one bone of two or of a bone otherwise supported

7 Tenderness is present at the site of fracture and may be elicited by pressure at this spot or by compressing the injured bone at some distant point

8 Crepitus is produced when the fragments are rubbed together It may occur when the patient attempts to use the part or may be noticed only upon handling *no attempt should be made to produce crepitus* if it is not noticed during the examination necessary to establish a diagnosis The crepitus of fracture is a coarse grating that is easily felt and may be heard A softer crepitus is found in osteoarthritis pleurisy tenosynovitis and surgical emphysema

9 Absence of Transmitted Movements.—The humerus radius and femur are deeply placed in the upper part of their shafts but the head can in each case be felt In fracture movements of rotation applied to the shaft are not transmitted to the head

Of the above symptoms and signs only four—deformity crepitus abnormal mobility and absence of transmitted movement—are absolute evidence of fracture

*Radiographic Examination*—Radiographs in two planes must be taken of every fracture at the earliest opportunity in order to confirm the diagnosis and demonstrate the position of the fragments Another pair of radiographs should be taken after reduction to show whether the position is satisfactory During the course of treatment it may be advisable in many cases to check position and estimate the progress of repair by further examinations Once the fracture has been reduced and apparatus applied it is inadvisable to risk disturbing the position for purposes of examination such confirmatory X rays must in most cases be taken through the splints or plaster and if the patient is being treated by traction with a portable apparatus brought to the bedside After union a final radiograph is advisable to decide whether consolidation is complete

The treatment of a fracture is always a responsible task and its anxiety is increased by the fact that most legal actions for negligence are concerned with these injuries. It is important that adequate radiographic examination be carried out in every case in which fracture is suspected or even possible. The fact that X rays have been taken both before and after reduction of the fracture is accepted in law as evidence that the patient has been treated with reasonable care and skill even if the result is poor.

### TREATMENT OF FRACTURES

The general principles of fracture treatment will be considered under the following headings—

- 1 Reduction the restoration of the fragments to their correct position
- 2 Immobilisation maintenance of correct position till union has taken place
- 3 Preservation of the function of neighbouring muscles and joints during treatment

#### REDUCTION

By reduction is meant the replacement of the fractured bone fragments in correct position—a manoeuvre popularly known as setting the fracture. In many fractures there is no displacement of the fragments and reduction is not required. A displaced fracture should be reduced as soon as circumstances permit because complete replacement is more easily attained before the deformity is fixed by muscular spasm and swelling has obscured the outlines of the parts and because early reduction places the injured parts at rest and therefore lessens shock. Reduction may be performed by one of the following methods—

1 **Manipulation.**—The fragments are replaced by carefully controlled manual force the exact manoeuvre to be employed depending upon the site of fracture and the displacement. In most cases the distal fragment is brought into alignment with the proximal. Manipulation may be performed without anaesthesia if the fracture is easily reduced as when there is a displacement of angulation only and if the patient is not unduly apprehensive. Anaesthesia is usually required. Local anaesthesia by the injection of 10 to 20 c.c. of a 2 per cent solution of procaine between the fragments is sometimes suitable. But general anaesthesia by nitrous oxide or by one of the intravenous anaesthetic solutions is often more appropriate.

2 **Mechanical Traction.**—In fractures of the shaft of the femur the strong elastic pull of the muscles which causes overriding of the fragments cannot be overcome by manual force alone and traction by mechanical means is necessary to extend the bone to full length. The traction is provided by weight and pulley or by a screw device. When the shortening has been overcome the fragments are manipulated into apposition. The same principle is occasionally applied to fractures of other bones when there is marked overriding of the fragments.

**C Operation or Open Reduction** is necessary when replacement by other means has failed or is impossible. The chief indications for open reduction are the interposition of soft parts between the ends, gross displacement of a detached fragment, wide separation in traction fractures, failure to secure reduction by manipulation because of the shape of the bone ends, or severe concomitant damage to nearby important structures.

### IMMOBILISATION

After reduction of displacement a fractured bone must be retained in correct position until union has occurred. Three methods of immobilisation are in general use: (1) Plasters or splints, (2) continuous traction (usually in conjunction with splints), and (3) operative or internal fixation.

**4 Plasters and Splints.**—The use of plaster of Paris or stock splints is the standard method of fixation for most fractures.

**PLASTER OF PARIS**—This is anhydrous calcium sulphate obtained commercially from the mineral gypsum. When mixed with water it undergoes an exothermic chemical reaction to become hydrated calcium sulphate which sets into a solid mass. The powdered plaster used for making splints is encased in muslin which increases the strength of the splint in the same way that steel netting reinforces concrete. The plaster impregnated muslin is supplied by manufacturers in the form of loosely rolled bandages; alternatively it can be home made by rubbing the finely powdered plaster into the appropriate muslin.

After immersion in water for a few seconds the plaster bandages are rolled on to the limb to form a complete encircling plaster case, or they may be rolled back and forth on a table to form a slab of many thicknesses and applied as a splint which is fixed to the limb by soft bandages. A plaster case should be lined with a thin layer of wool or stockinet to prevent the plaster from entangling the hairs.

If swelling of the limb is feared it is unsafe to apply an encircling plaster case unless the state of the peripheral circulation can be watched closely, for the blood flow through the limb may be seriously impeded. In such circumstances it is better to apply a plaster slab to form a non-encircling splint. If necessary this may be replaced by a complete plaster case when the risk of further swelling has passed.

**SPLINTS**—Whereas plaster cases are moulded individually to the patient, splints of metal, wood or plastic are kept in stock sizes. The following splints are in common use:

(a) **Malleable Strip Splints**—These are cut from metal, usually aluminium. They are easily bent. Their main purpose is for the immobilisation of

(b) **Gutter Splints**—These are made out on the side of the limb in assorted sizes. Metal gutter splints are long, axis and have the

are strips of  
in contact  
by 1½ in. to  
splinting  
opposite a  
or range of

s of malleable  
quired shape  
metal hollowed  
and made  
in 1½ in.  
or

be made of iron or aluminium and are usually sold with a covering of felt glued to the concave side. Aluminium splints have the advantage that they are translucent to X rays. Two special varieties of gutter splints are Gooch splinting consisting of parallel wood laths glued to a canvas backing which is sold in sheets and is useful for an emergency outfit since gutter splints of any size and shape can be cut from it, and Cramer's skeleton wire splints made from galvanised wire in the form of a ladder which can either be applied singly or used to form more complex splints by fastening two or more together by twists of wire or strapping.

(c) *Thomas's Knee Splint*—Designed originally for immobilisation of the knee this important splint is now used more often for the fixation of fractures of the shaft of the femur. It consists of two iron side bars united at the lower end by a broad W and welded at their upper ends to an iron ring set obliquely. The ring is padded with felt



FIG. 473  
Thomas's knee splint with flexion piece. (Allen & Hanbury)

ered by basal leather and is designed to bear on the tuberosity of ischium (Fig 473).

A knee flexion attachment is commonly used with the Thomas's splint. This is a replica of the distal half of the splint and is fixed to the side bars by small metal clamps bearing hinges so that the leg and foot which rest in it can be set at different angles to the thigh or knee movements practised.

For the immobilisation of a fractured femur the Thomas's splint is generally used in conjunction with continuous traction on the limb.

(d) *Shoulder Abduction Splint*—Often referred to as an aeroplane splint this is used for cases in which it is necessary to immobilise the shoulder in abduction. It consists of a body piece shaped like a half cylinder which is strapped to the trunk and an upper limb piece for the support of the arm and forearm the elbow being flexed 90 degrees. The upper limb piece is usually set at right angles to the body piece so that the shoulder is held in 90 degrees abduction but in some models the angle is adjustable. Sometimes provision is made for continuous traction upon the limb by a screw device or spring.

(e) *Special Splints*—A large variety of special splints designed each for different parts of the body is available and each hospital favours its own particular patterns.

B *Continuous Traction*—When the line of fracture is such that after reduction there is no mechanical security continuous traction is often used to prevent the fragments from overriding and to maintain

full length. The use of continuous traction with local splintage is almost standard practice in the treatment of fractures of the shaft of the femur. It is also used though far less frequently in certain fractures of the tibia, metacarpals and phalanges.

**METHODS OF APPLYING CONTINUOUS TRACTION TO THE LOWER LIMB**—The pull may be taken from the surface of the limb either by taking advantage of the contour of the part or by means of adhesive substances fixed to the skin or it may be taken from the bone. The first method is known as surface traction the second as skeletal traction.

*Surface Traction*—When there is a change in the diameter of a limb such as occurs at a joint traction may be made from a band which encircles the limb above its widest part. Thus a padded loop may be fixed at the wrist or ankle from which traction is made on the hand or foot. The arm or leg may be pulled upon by flexing the elbow or knee and attaching the extension apparatus to a band passing round the forearm or calf. These methods can usually be employed for short periods only and are therefore of limited value.

Traction by adhesives is more commonly employed the substance commonly used being zinc oxide strapping.

*Application of Strapping Extension to the Leg*—A piece of 3-ply wood 3 in. by 3½ in. with a hole bored in the centre is used as a spreader. This should lie about three fingers breadth below the sole of the foot and a piece of 2½ in. strapping should be cut of such a length that with its centre over the spreader the two ends will extend on each side as far as the knee or in the case of high fractures of the femur to the middle of the thigh. That portion of the strapping which extends from the spreader to just above the malleoli on each side should be rendered non adhesive by fastening strips of calico bandage or strapping over its sticky surface. The limb is shaved the spreader is held below the foot with its hole in the plane of the malleoli and the two bands of strapping are pulled tight and pressed against the skin in the central axis of the limb on each side. The skin bands are kept in position by a crepe bandage. A strong cord knotted at its proximal end is passed through the hole in the spreader and passed over a pulley to take the weights. Finally pads of felt are placed between the malleoli and the side bands to prevent chafing.

*Skeletal Traction*—Several types of apparatus are used for making traction directly on a bone. In each case some part of the instrument must be introduced through punctures in the skin. The bone may be pulled by points pressed against its surface by a band passing over a prominence such as the calcaneum or by a pin or wire passing through its substance. Traction may be made from the distal end of the fractured bone, or the proximal end of the bone immediately distal in which case the force is transmitted through the articular ligaments. In general it may be said that pins or wires passed through the bone are most satisfactory since they cannot slip and they allow not only traction but correction of angulation and rotation and that in most cases traction through a distal bone is the safest method since it avoids the risk of infection in the neighbouring joint.

Pins for traction are made of stainless steel sufficiently stout to be rigid and are pointed at one end and square at the other (Fig 474). They are driven through the bone either by taps with a hammer or by screwing them in with a handle slipped over the squared end. A horse-shoe caliper or stirrup fitted over the projecting points is used for traction.

An alternative method is by the use of Kirschner wires. These are lengths of steel piano wire passed through the bone and stretched taut by special apparatus (Fig 475). The small puncture reduces the risk of infection but there is the disadvantage that the apparatus is rather elaborate. In most hospitals the use of the rigid pins is preferred.

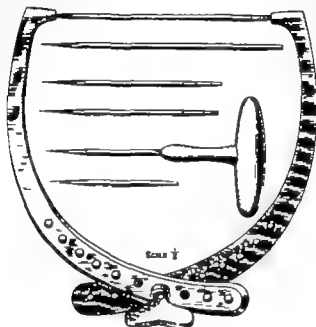

FIG 474

Steinmann's pin apparatus, showing pins, introducer and caliper (Allen & Hanbury)

*Comparison of Surface and Skeletal Traction Methods*—Surface traction is easily applied, simple and safe. It is very effective where a sufficient area of skin is available that is in fractures near the trunk. On the other hand, the apparatus is liable to slip and produce sores on the skin. It is of little use when the area of skin available is small either because the fracture is a distal one or because the skin is already lacerated, and when it is necessary to use powerful extension as in old-standing fractures.

Skeletal traction acts directly on the bone and a given force applied thus is as effective as twice the amount applied to the skin. It allows not only extension but a considerable amount of direct control of the lower fragment. It can be used with equal success in distal fractures and in the presence of lacerated wounds provided that no septic place is near the point selected for traction. The method must be applied under conditions of strict asepsis and is therefore unsuitable where



such do not prevail. When these precautions are observed, and when traction is applied distal to a joint the risks of infection are very small.

*The Use of Traction Methods in Fracture Treatment*—Traction upon any part of the body must be opposed by an equal force of counter traction. This counter traction is obtained from some fixed point on the patient's body usually the axilla or chest wall in the upper limb and the tuber ischii in the lower limb against which the proximal padded end of the splint is pressed. Extension is then made



FIG. 1

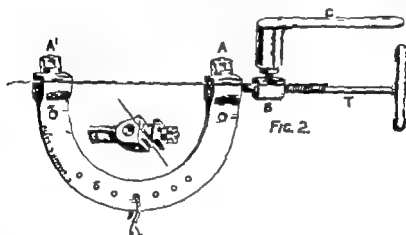

FIG. 2

FIG. 3

Apparatus for the insertion of Kirshner's wire. (Allen & Henderson.)

either by fixed traction that is by pulling on the limb to the required extent and tying the cord to the distal end of the splint or by spring traction the cord being attached to a spring or elastic band fixed to the splint. Alternatively weight traction and counter traction may be used. The extending force is a weight tied to the end of the extension cord which passes over a pulley. The counter force is the weight of the patient's body which is made effective by tilting the foot of the bed.

Fixed or spring traction with counter traction against the body has the advantage that the patient can be moved with the apparatus in position. It is used for the transport of cases of fracture and for the treatment of certain fractures of the upper limb where there is no great displacement. Weight traction necessitates treatment in bed. It has an advantage over the other methods that the extending force is accurately known, and that it cannot vary during treatment provided the pulley is at some distance from the splint and nearly frictionless. It also avoids the pressure of the splint upon the body.

and is therefore preferable where powerful or prolonged extension is necessary

When the patient is confined to bed that is in all cases treated by weight extension and in many where fixed extension is used it is advisable to suspend the splint from a fracture frame (Fig 476). This consists of an overhead bar joining two uprights which are attached to the bed frame, or stand on the floor. The proximal and distal ends of the splint are suspended from this bar by cords passing over pulleys carrying weights which exactly counterbalance the mass of the splint and enclosed limb. With the injured part thus floating the patient can move about in bed or be raised for nursing purposes without disturbing the fixation of his fracture.

FIG. 476

Pearson's modification of the balkan beam allowing suspension as well as extension.  
(Allen & Henshaw.)

**C. Operative or Internal Fixation.**—Certain fractures cannot be treated satisfactorily by external fixation whether it be by plaster splint or continuous traction. Operative or internal fixation is then required. There are three circumstances in which operative fixation may be advisable: (1) when the fracture cannot be held reduced; (2) when the fracture cannot be immobilised rigidly enough to ensure union; and (3) when operation has been necessary in any case to reduce the fracture. The opportunity should then be taken while the bones are exposed to hold it reduced by internal fixation.

**METHODS OF INTERNAL FIXATION.**—Six methods are available for the fixation of bone fragments in apposition.

1 *Sutures through the Soft Tissues*—Avulsed fragments of bone such as a medial epicondyle torn from the humerus can often be retained in position satisfactorily by sutures passed through the periosteum or through the attached muscles.

2 *Wire*—Bone fragments may be held together by stainless steel wire passed either circumferentially round the bone or through drill holes. This method has largely given place in recent years to fixation by screws.

3 *Screws*—Fixation by screws is used widely for retaining avulsed fragments in contact with the main part of the bone. Screws are also used to hold the two fragments of an oblique or spiral fracture, notably in the tibia.

4 *Metal Plate*—Plates are made from stainless steel or other biologically inert metal. They are placed across the fracture and held in position by screws of the same metal.

5 *Bone Graft*—A graft of cortical bone usually cut from the tibia may be used in the same way as a metal plate. It is held in position by screws.

6 *Intramedullary Nail*—A strong metal nail passed across the fracture within the medullary cavity is a common method of internal fixation especially in fractures of the neck or shaft of the femur

### PRESERVATION OF FUNCTION

To preserve the function of muscles and joints is the third fundamental principle of fracture treatment. It is often as important in securing a perfect result as are the first two principles reduction and immobilisation. The whole programme of management that is designed to preserve the function of the injured part during healing and to restore it to normal when healing is complete is covered by the term *rehabilitation*. Whenever possible the programme of rehabilitation should be supervised by a trained physiotherapist who works under the directions of the surgeon.

There are two essential principles in rehabilitation. The first is that the patient must be encouraged to use the injured part so far as the necessary splintage allows during the period of immobilisation. Thus an upper limb though encased in plaster can be used for many of the ordinary activities of everyday life and a fractured lower limb when reduced and immobilised in plaster can often be used for walking within a few days of the injury. The second principle of rehabilitation is the use of special exercises designed to keep the muscles active and to maintain full mobility in joints that are not immobilised. When the claims of splinting and movement are contradictory splinting must take precedence. But in deciding the method of treatment in any case the use of muscles and joints must always be taken into consideration. When it is possible to move the limb without risk of disturbing the position of the fracture supervised voluntary movements should be ordered after the third or fourth day. When the limb must be immobilised it is often possible to remove part of the splint, or one half of a sectioned plaster cast to allow access to the limb for physical treatment. Even when direct access is considered unwise use of the part on its protective apparatus can be encouraged. In fractures treated by traction the apparatus should be so arranged that muscles may be exercised in the injured segment and the joints moved. In this respect skeletal traction has manifest advantages over surface traction.

Active use of the injured part and oft repeated muscle exercises improve the return circulation and thereby help to prevent the troublesome oedema that tends to clog disused tissues. Wasting of muscles and the risk of joint stiffness are greatly reduced. Morale is maintained. In these ways rehabilitation makes an enormous contribution to the restoration of the greatest possible function in the shortest possible time.

### ASSESSMENT OF UNION AND AFTER-CARE OF FRACTURES

Immobilisation of the fracture must continue until union is sound or until there is no further risk of displacement or angulation under the stresses of everyday life. Fractures of the major long bones in

adults require at least twelve weeks, and often longer to reach a state of sound union. Fractures through spongy cancellous bone (for example a Colles' fracture) unite more rapidly and are often safe from redisplacement within four to six weeks. Fractures in young children unite readily and seldom need to be immobilised for more than four weeks.

**Assessment of Union.**—The state of union of a fracture is determined by clinical tests and radiographic examination. Clinical signs of union are (1) Absence of movement at the fracture site and (2) absence of pain on applying stress to the fracture site. Radiographic signs of union are (1) clearly defined and well-calcified callus bridging the fracture and blended with each fragment and (2) bone trabeculae crossing the fracture line.

**After treatment of Fractures.**—When the fracture is united no further external support to protect the bone is needed. The routine use of slings, braces or walking calipers is to be condemned. Only exceptionally—for instance when fracture has occurred through a bone softened by Paget's disease—are such appliances of any value. In straightforward cases they are nothing but an encumbrance.

On the other hand some form of elastic support for the soft tissues is often required after lower limb injuries, especially in elderly patients. The sole purpose of such supports is to reduce gravitational oedema. An ordinary crepe or elastic bandage is generally satisfactory, but some surgeons prefer an adhesive elastic bandage or a cotton bandage impregnated with gelatin and zinc (Unna's) paste.

**Final Rehabilitation.**—At this stage of treatment the patient enters upon the final stage of rehabilitation. After minor fractures active use alone is required. But when the fracture has involved a major bone the patient should be under the supervision of a physiotherapist for several weeks after the splints have been removed. Vigorous active exercises are encouraged to restore normal strength to the muscles and to help the return of movement to joints that have been immobilised.

#### TREATMENT OF DELAYED UNION, NON UNION AND MALUNION

**Delayed Union.**—A search should first be made for the cause of the delay, whether this lies in the general health of the patient or in some local error such as malposition of the fragments, sepsis in a compound fracture or insufficient immobilisation. Any fault discovered should be corrected and it should be remembered that this lies more often in the treatment than in the condition of the patient.

Attention should be paid to improving the general health of the patient and especially to providing in the food those factors that are essential to bone repair. The diet should include liberal amounts of fresh vegetables and animal fats. Calcium in the form of calcium gluconate and preparations such as irradiated ergosterol, which contain vitamin D should also be administered. Fresh air and sunlight stimulate all reparative processes.

The most important local treatment is encouragement of function in the fractured segment while retaining the reduced position of the fragments usually by a close-fitting plaster case.

If despite long continued correct treatment there is still inadequate union operative treatment should be considered. In general this should follow the lines advocated for non union.

**Non union.**—If the gap between the fragments is moderate and there is no pseudarthrosis the above methods should be given a trial. If they fail and in any case where a wide gap or a false joint separates the bone ends union can be obtained only by operation. In the case of certain fractures such as those of the scaphoid bone it is often better to accept the disability imposed by non union than to embark upon an operation that is of uncertain value. But when operation offers a good prospect of securing union as it does in most ununited fractures of long bones it should be undertaken. The usual method is to freshen the ends of the fragments place them in accurate apposition, and apply a bone graft cut from the tibia or ilium to bridge the fracture. Thereafter the part is immobilised continuously until union is sound. Alternative operations are appropriate for special situations. For example an ununited fracture of the patella is usually best treated by excision of the whole bone.

**Malunion.**—The treatment of malunion varies with the nature of the deformity the stage of repair and the age of the patient. In the old the risks of non union after correction and the less urgent need for perfect position should be taken into consideration before active measures are adopted.

Deformities of angulation may be corrected during the period of repair by bending the callus either forcibly under anaesthesia, or gradually by bands attached to the side bars of a traction splint or by a series of plaster cases. After union has occurred alignment should be corrected by dividing the bone with an osteotome at a point immediately above or below the fracture and fixing the limb in correct position.

Deformities of shortening lateral displacement or rotation can be satisfactorily corrected only by operation. The site of fracture must be exposed, callus chiselled away the original fracture planes exposed and the ends brought into correct relationship and the position maintained by the appropriate form of splinting or skeletal traction.

Even small degrees of malposition are of serious import in fractures near or involving joints, where the contour of the joint surfaces and their alignment in relation to the transmission of force along the limb must be correct if function is to be preserved. In recent cases showing malunion the fracture should be reconstructed and the fragments replaced by open operation. After repair has taken place in the deformed position a new articulating surface will have been formed by repair tissue. If the movement in the joint is free and painless but the alignment unsatisfactory the latter should be corrected by osteotomy. If the new joint is painful arthrodesis provides the only remedy.

#### TREATMENT OF COMPOUND FRACTURES

The essential difference between a compound and a simple fracture is that in the former micro-organisms have access to the site of injury.

which in the latter is sterile. In indirect compound fractures caused by perforation of the skin from within by a spike of bone the wound is usually clean-cut and little contaminated. In direct compound fractures in which the wound is inflicted by an object driven through the skin from outside the soft tissues are lacerated often to a severe degree and pieces of cloth earth grease and other foreign matter are carried into the depths of the wound the bone is usually contaminated and fragments may be extruded or even lie loose in the clothing. In road accidents the soiling may be extreme and anaerobic organisms such as the bacilli of gas gangrene and tetanus may be present.

Bone being unable to undergo the ordinary changes of inflammation has little resistance to bacterial invasion. If infection becomes established in a compound fracture loose fragments die and the ends of the shaft and the larger fragments undergo a septic osteitis leading to the death and subsequent separation as sequestra of portions of their substance. Since the element of tension in a closed space does not exist a true osteomyelitis such as occurs in an uninjured bone due to infection by the blood stream is uncommon but may arise leading to wide necrosis of the bone metastatic abscesses or death from pyemia. Apart from its effects upon the injured bone sepsis in a compound fracture leads to the formation of granulation tissue in place of callus so that non union is common and delayed union the rule.

The most important point in the treatment of a compound fracture is therefore the prevention or elimination of sepsis. Immediately after injury the micro-organisms in the wound are in the foreign matter or upon the surface of the tissues and the wound is said to be contaminated. After twenty four hours they have multiplied and established their hold and the wound is infected.

In the case of an indirect compound fracture with a small puncture wound, it is sufficient to shave and cleanse the skin round the wound apply an antiseptic dressing correct the position of the fracture and immobilise the limb on a splint. If a spike of bone is protruding from the wound it should be carefully cleaned before it is reduced by manipulation. Watch should be kept on the clinical condition and on the temperature chart for evidence of infection.

In direct compound fractures immediate operation is always essential. The technique is that for all wounds as laid down in Chapter VII page 127. The use of both parenteral and local penicillin has become routine practice in the treatment of compound fractures. Thanks to its bactericidal powers even completely separated fragments of bone may be left *in situ* if sufficiently large to be of value as a graft between bone ends but small loose pieces of bone are removed and soiled bone surfaces carefully trimmed with sharp bone-cutting forceps. The fracture is reduced and the limb immobilised by appropriate splintage.

The recent advances made in penicillin and sulphonamide therapy have made it possible for much earlier operative interference in fractures which show signs of delayed union. Here again very careful surgical technique is essential and bone grafting or plating can be performed with much less risk of stirring up latent infection.

## INJURIES OF JOINTS

Joints like bones may be injured by *direct violence* applied to the joint itself by *indirect violence*—strains of rotation lateral bending or compression applied to the limb as a whole or by *muscular violence*. Direct violence usually gives rise to penetrating wounds or contusions. Indirect and muscular violence to sprains, internal derangements and dislocations.

**Penetrating Wounds** of joints are usually caused by sharp objects—knives nails cutting tools or broken glass. They may also be caused by motor accidents or bullets and in these cases are usually accompanied by injury to the bones forming the joint. Penetrating wounds commonly involve the larger and more exposed joints, the knee more often than any other. The joint is swollen and glairy synovial fluid may be recognised in the discharge from the wound. Their chief importance is that they present a path by which infection may enter the joint.

**Contusions** are the result of a blow over the joint. The overlying structures capsule and synovial membrane are bruised or torn in varying degrees. Synovial fluid usually mixed with blood, is poured out distending the joint cavity. Local bruising and swelling are seen at the point of injury which is also tender on pressure and painful during movements which stretch the damaged structures. Another type of contusion is caused by strains of compression which jar the opposed articular surfaces against each other. Such injuries are often accompanied by sprains of ligaments but the chief damage is sustained by the articular cartilage which becomes swollen and opaque at the points of impact. There is effusion into the joint but no evidence of injury on the surface.

**Sprains** are caused by indirect violence which forces the joint in some direction beyond its normal limits. The capsule is stretched or torn and ligaments are ruptured partly or completely or in some cases detached at their insertions with a superficial flake of bone. While the damage falls chiefly on the fibrous structures the synovial membrane is usually lacerated to some extent.

The joint becomes distended with fluid and signs of local injury swelling and bruising appear over the damaged ligaments. Tenderness on pressure and pain on movement are accurately localized to the point of injury. Voluntary movements of the joint are impaired and, when important ligaments have been torn across abnormal mobility may be found.

**Internal Derangements**, widely interpreted include the tearing of intra-articular ligaments. The term is usually limited to the displacement of some intra articular structure between the opposing surfaces of the bones forming the joint causing mechanical locking. Since the only structures which can be so displaced in a normal joint are the intra articular menisci and folds of synovial membrane these injuries are limited to the knee sterno-clavicular and temporo-mandibular joints.

During some extreme active or passive movement, a sudden pain

often accompanied by the sensation of a click is felt in the joint. The joint is found to be swollen and its movements in some directions are arrested by a firm but resilient block. By some manipulation the impacted body can usually be dislodged often with a recognisable snapping sound immediately the full range of movement is restored.

**Loose Bodies** which develop in a joint may be caused by pieces of bone or cartilage which have been separated as a result of trauma or they may have been extruded into the joint as a result of the condition known as osteochondritis dissecans. This condition which occurs most commonly in the knee joint and more particularly on the intercondylar aspect of the medial condyle is due to an avascular necrosis of some cases may be associated with trauma but this is not a necessary factor of the condition. Osteochondritis dissecans may affect several joints in the same patient for instance both elbows or both knees and in some cases both the elbows and the knees have been involved. The presence of a loose body in the knee joint gives rise to locking and the patient may even be aware of its presence and may indicate its position. An x-ray examination is essential in determining the exact diagnosis and the appropriate treatment.

**Dislocations.**—A dislocation is a complete disjunction of the articulating surfaces forming a joint. Usually the capsule is torn and the articular end of one of the bones has left the capsule through the rent and lies among the surrounding tissues. Dislocations are as a rule caused by indirect violence and are more common in those joints whose security depends rather on muscular support than on the shape of bones or the strength of ligaments. They are seen in the middle ages of life in childhood a similar injury will cause separation of an epiphysis and in old age a juxta articular fracture.

A dislocation produces notable deformity of the joint itself usually a flattening where one bone is absent from its normal situation and a prominence where it lies in an abnormal one and of the whole region due to the part distal to the joint being out of its normal alignment. In addition there are swelling pain loss of function and limitation of movement in directions that are specific for each dislocation.

**SUBLUXATION** or partial dislocation may also occur. In this the articular surfaces have lost their normal relationship but are still in contact. Stretching or tearing of ligaments is necessary before subluxation can occur but neither articular surface is extruded from the capsule.

**RECURRENT DISLOCATION.**—When the mechanism on which the security of a joint depends is imperfectly reconstituted after reduction dislocation is liable to recur with only moderate violence. Recurrent dislocations of this type are common only in the shoulder and patella and will be discussed with these regions.

**PATHOLOGICAL DISLOCATION.**—A joint may become dislocated without pain or indeed any symptoms when the articular surfaces are completely or partly eroded and the capsule and ligaments softened or destroyed by disease. These dislocations are primarily due to disease of the joint the factor of trauma being slight or absent they cannot therefore be discussed appropriately in the present context.



**The Repair of Joint Injuries.**—The capsule and ligaments consist of bundles of fibrous tissue containing a few elastic fibres. When they are torn the space is filled with blood clot which is replaced first by granulation tissue later by connective tissue. If this connective tissue bridge is short and firm the injured part will regain its former strength but if the gap between the ends is wide or if the repair tissue is stretched during organisation by undue movement faulty position or distension of the joint with fluid permanent weakness will result.

The synovial membrane is richly supplied with blood vessels. These dilate in response to injury so that the membrane becomes swollen and hyperemic and a large amount of synovial fluid richer in fibrin than the normal secretion and containing blood from the torn vessels is poured into the joint. The damage to the synovium is made good by the ordinary process of repair if it is moderate the membrane will regain its normal appearance and structure if considerable an excess of fibrous tissue will be formed leading to adhesions limiting movement, or in the case of free synovial folds to permanent thickening which may cause internal derangement of the joint. Synovial fluid is absorbed by the subsynovial lymphatics, and this absorption is aided by muscular movements and intracapsular tension. It is hindered by complete immobility and by wasting of muscles surrounding the joint.

The hyaline cartilage covering articular surfaces has no recognisable blood supply except at its periphery and possesses no power of repair by its own tissue. When bruised the cartilage first swells and becomes opaque while later its surface layers are disintegrated and cast off. Cartilage so thinned becomes worn away by subsequent use of the joint leading to osteoarthritis. Cells in hyaline cartilage become partly filled in by ordinary fibrous tissue. A severe blow on an exposed surface may lead to the death of the injured portion of cartilage which later becomes separated from the surrounding healthy portions by aseptic necrosis and is finally extruded into the joint as a loose body.

The interarticular menisci consist of fibro-cartilage covered on their free surfaces by synovial membrane. Tears are repaired by connective tissue if the fragments lie in close contact but if there is a gap between them union will never occur. Thus if a torn cartilage in the knee is replaced early and not disturbed during the process of healing a close approximation to the normal is theoretically possible. But in fact healing of a torn cartilage is probably exceptional indeed some surgeons believe that it never occurs.

## PRINCIPLES OF TREATMENT IN JOINT INJURIES

**Penetrating Wounds.**—A penetrating wound of a joint presents the problem of infection or potential infection. The synovial fluid which is poured out in response to any injury has the active bactericidal power of any inflammatory exudate and can deal with an invasion by organisms small in number or of low virulence. When this mechanism fails the infection becomes one in a closed space. The fluid then serves as a culture medium and becomes purulent and till evacuated prevents

the secretion of fresh active fluid the synovial membrane is transformed into granulation tissue. A joint so infected is often destroyed as a joint further toxæmia pyæmia and death may follow.

The treatment of a penetrating joint wound is therefore similar to that of a compound fracture—excision of the track, and of all soiled and lacerated tissues. If penetration of the synovial membrane is doubtful no probing or instrumental exploration which may enter an unopened cavity and carry infection from the surface to the deeper parts should be undertaken. The wound in the skin and capsule is first trimmed and the synovial layer inspected. If an opening is present which will be indicated by the escape of fluid its edges should be excised. The joint cavity may then be inspected any blood clot or foreign matter washed out and the interior well insufflated with penicillin powder. The synovial membrane and capsule are closed with interrupted catgut sutures the skin wound is partly closed and a rubber or gauze drain led down to the capsule. A full course of parenteral penicillin should be instituted and if effusion recurs in the joint this should be aspirated (approximately every second day) and penicillin solution instilled into the synovial cavity. The average dose for a knee joint would be 100 000 units. The limb is immobilised in a splint or plaster till it is evident that infection has not appeared in the joint.

**Non penetrating Injuries.**—Two conflicting claims must be reconciled. On the one hand torn ligaments and intra-articular cartilages require complete relief from strain over a long period. On the other hand, function is necessary for the preservation of movement the avoidance of adhesions the prevention of muscle wasting and the absorption of fluid, which if allowed to remain will stretch the torn and even the intact ligaments and injure the periarthicular muscles.

In all cases complete rest and pressure with a firm bandage is advisable for the first forty-eight hours after injury in order to arrest the effusion and hæmorrhage from torn structures. In the case of contusions and minor sprains use of the joint should be encouraged after this only such movements as stretch the injured parts being discouraged or prevented by apparatus. Firm pressure should be applied by strapping or a crêpe bandage while swelling persists and massage may be given.

When important ligaments have been torn more complete immobilisation is necessary in the early stages and more positive measures to relieve strain afterwards which should be continued in the case of the joints of the lower limb for from four to six months. The first demands splints or a plaster case the position for fixation depending upon the ligament which is injured. Function can often be encouraged even though the joint is completely immobilised thus in the case of dislocation of the knee with rupture of all the important ligaments the whole limb must be immobilised in a plaster case but holes may be cut for daily faradic stimulation of the quadriceps and walking should be encouraged. Later a joint may be used more freely but relieved of strain in certain directions thus after rupture of the medial ligament of the knee the heel of the boot may be raised on the inner-

side to lessen abduction stresses. Internal derangement should be corrected at once by suitable manipulation; thereafter the treatment follows the same lines as that for torn ligaments—maintenance of function combined with relief of strain.

Dislocation should be reduced immediately. Early movement is very desirable to prevent the formation of adhesions, but the extent and direction of this movement will be governed by the joint involved and by the extent of damage to the ligaments and adjacent structures.

A. E. PORRITT

J. CRAWFORD ADAMS

## CHAPTER XLV

### INJURIES OF THE UPPER LIMB

#### THE CLAVICLE

**F**RACTURES of the *shaft* of the clavicle are usually caused by indirect violence *e.g.* blows or falls on the point of the shoulder which compress the bone in its long axis. The bone breaks about the middle or at the junction of the middle and lateral thirds the line of fracture is either transverse or oblique downwards and medially often with some comminution (Fig 477). The displacement is constant the lateral fragment is carried downwards medially and forwards by the weight of the shoulder and the pull of the pectoral muscles, and overlaps the medial fragment which retains its level or is slightly raised by the sternomastoid attachment by about half an inch. The classical signs of fracture—loss of function in the arm and pain swelling tenderness and crepitus at the site of fracture—are present. The appearance of the patient with swelling due to the projecting medial fragment at the base of the posterior triangle and the shoulder on the injured side at a lower level or the elbow held up by the opposite hand the head being inclined to the same side is usually unmistakable.



FIG. 477

Diagram illustrating the two common positions of fracture of the clavicle.

The reduction and fixation of fractures of the clavicle present certain difficulties. Reduction can be effected by the standard method of bringing the distal fragment into line with the proximal one—that is by pulling the shoulder to which the lateral end is attached outwards backwards and upwards. General anaesthesia though facilitating reduction makes the satisfactory application of retentive apparatus almost impossible. Local anaesthesia should therefore be used for any early case. By strong traction on the shoulder followed by downward pressure on the medial fragment it is often possible in the case of a transverse or nearly transverse fracture to obtain complete and stable reduction. It is then sufficient to apply two or three bands of strapping across the shoulder from front to back, crossing over the fracture and place the arm in a sling.

When reduction is incomplete or if complete is unstable the shoulder must be held in the corrected position until union has begun. Whatever the method of immobilisation it must permit use of the shoulder and arm. The figure-of-eight bandage controls the fracture and permits early movements but it requires careful supervision and

must be reapplied every two or three days. The patient sits on a low stool and the shoulder is braced well backwards and upwards. A large pad of wool is placed in each axilla extending well up in front. The bandage which must be at least 4 in wide is passed over the shoulder under the axilla and over to the other shoulder which is similarly bandaged (Fig 478). The arm is supported in a sling and active shoulder movements are begun within a few days. The figure-of-eight bandage is retained for three weeks.

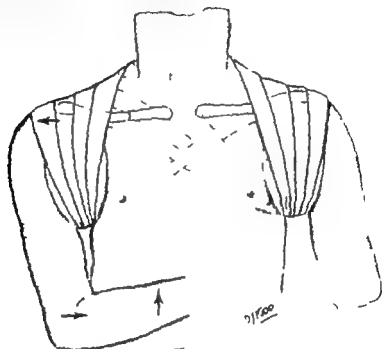

FIG 478

Figure-of-eight bandage for fracture of the clavicle. The bandage pulls the outer fragment backwards and upwards, and the weight of the arm over the axillary pad maintains distraction from the midline. (Foster-Jones.)

In girls who are unwilling to accept a noticeable deformity it is sometimes advisable to treat by complete rest in bed. No pillow is allowed and a vertical sandbag is placed between the shoulder blades.

Fractures of the clavicle unite rapidly and the result as regards function is nearly always good even if some deformity persists. Callus which may form an unsightly swelling after union seldom remains visible after a year.

The shaft is sometimes injured by direct violence in which case the subclavian vessels or brachial plexus may be damaged by displaced fragments. Operation may be necessary in such a case.

Fractures of the lateral end of the clavicle are caused by direct violence (Fig 477). The ligaments which bind this part to the coracoid and acromion processes of the scapula usually prevent displacement unless the line of fracture passes outside the trapezoid ligament in which case the displacement is that of an acromio-clavicular subluxation. A sling till pain and bruising have disappeared is sufficient.

treatment. Fractures of the *medial end* present similar features. They are caused by direct violence. If the rhomboid ligament is uninjured they are accompanied by little displacement but if it is torn the injury resembles a dislocation.

**Dislocations of the Clavicle—A THE LATERAL END**—Dislocations of the acromio-clavicular joint are caused by falls on the point of the shoulder forcing the acromion process downwards. In most cases the acromio-clavicular ligaments only are torn and the lateral end of the clavicle rides upwards but since it is not entirely displaced from contact the condition is really one of subluxation. If the coraco-clavicular ligaments are torn in addition complete dislocation with wide displacement will follow (Fig 479).



FIG. 479

Dislocation of the acromio-clavicular joint.

The joint is swollen and painful and shoulder movements especially abduction are restricted. The deformity is obvious the end of the clavicle forming a visible prominence which can readily be pushed downwards into its normal position. Reduction is therefore easy but retention is more difficult. A pad of wool is placed in the axilla and the wrist is supported by the collar and-cuff method with the forearm horizontal. A thick pad of adhesive felt is placed over the lateral half of the clavicle and another pad is placed below the elbow over the

olecranon and epicondyles. With the humerus pushed fully up broad pieces of strong inelastic strapping are passed round the pads pulling them as tightly together as possible (Fig 480). Several strips are required and will have to be reinforced by others frequently as the weight of the limb stretches the strapping. In subluxations the position must be maintained for at least three weeks in dislocations at least six weeks. It is usual for some displacement to persist in spite of the most careful treatment but there is seldom any permanent disability. Many jockeys and



FIG. 480

Correct method of strapping an acromio-clavicular dislocation. (Watson-Jones.)

acrobats are carrying on their occupation with old unreduced dislocations.

**B THE MEDIAL END**—The clavicle may be displaced forwards backwards or upwards in relation to the manubrium the first being the most common. Forward and upward dislocations are caused by indirect violence the shoulder being forced downwards and backwards and the medial end of the clavicle levered out of position the

first rib acting as the fulcrum. The rhomboid ligament is usually intact in forward dislocations but torn in upward ones. Backward dislocations are due to direct violence on the medial end of the clavicle.

The displacement is obvious the head of the bone forming a visible prominence in the forward and upward varieties and its absence being equally noticeable in the backward type. Pain and inability to use the arm are the main complaints but a backward dislocation may cause urgent symptoms by pressure on the trachea, oesophagus or subclavian vessels. Reduction is effected by pulling the shoulder outwards and backwards and pressing on the head of the bone. The shoulders are then held back by the figure-of-eight bandage with large axillary pads, as for a fractured clavicle and a pad is fixed over the joint with strapping. Such methods fail to maintain complete reduction but the resulting disability is slight.

### THE SCAPULA

The Body of the scapula, lying upon the resilient thorax and covered by muscles is well protected and is fractured only by direct violence of considerable degree. Fractures take the form of irregular fissures involving chiefly the infraspinous fossa but often extending across the scapular spine. There is seldom any gross displacement of the fragments because they are held together by the muscle attachments. Pain, increased by movement, swelling of the whole scapular region, bruising and crepitus are present. If the spinous process is broken the line of fracture can be felt and the fragments may be moved independently.

The only treatment required is to support the arm in a sling and to encourage the resumption of active shoulder movements after seven days.

The Neck of the scapula is fractured by blows or falls on the shoulder. The fracture passes from the scapular notch to the axillary border separating the glenoid and coracoid processes with the capsule of the shoulder joint from the body. If the coraco-acromial and coracoclavicular ligaments remain intact there is little displacement. The fracture is suspected only owing to pain and loss of function and its presence is definitely established by X rays. If these ligaments are torn the lateral fragment is displaced downwards by the weight of the arm causing flattening of the shoulder and prominence of the acromion.

The only treatment required is to support the arm in a sling and to begin early shoulder exercises.

The Glenoid may be fractured in dislocation of the shoulder a small chip being detached from the lower or anterior margin. In most cases no special treatment is necessary.

The Coracoid may be broken by the recoil of a gun by the head of the humerus or by muscular action. A few weeks rest in a sling with early active exercises, is sufficient treatment.

The Acromion is broken by direct violence applied to the shoulder. There is usually little displacement but voluntary abduction causes pain. The arm should be fixed on an abduction splint for four weeks.

## INJURIES TO THE SHOULDER JOINT

**Dislocations of the Shoulder**—The shoulder has a wider range of movement and depends less for its security upon the factors of mechanical coaptation and ligamentous protection than any other joint. It is thus more often dislocated. Most dislocations of the shoulder are caused by indirect violence. The commonest injury is a fall sideways on to the outstretched hand. Since the plane of the gleno-humeral joint is not at right angles to the coronal plane but is angled 45 degrees forwards force transmitted in the axis of the abducted humerus tends to displace the head of the humerus forwards over the anterior margin of the glenoid. The capsule is torn or avulsed from its attachment to the glenoid rim and the humeral head comes to lie anteriorly beneath the coracoid process (subcoracoid type of anterior dislocation) or it may pass further forwards and medially to lie under the clavicle (subclavicular type of anterior dislocation). In a less common mechanism of shoulder dislocation the humeral head is levered out of its socket by hyperabduction of the arm the acromion acting as a fulcrum. The head is forced through the lowest and weakest part of the capsule so that it comes to lie below the glenoid rim on the long head of the triceps. Rarely the arm may remain in this hyperabducted position with the head below the glenoid ( *luxatio erecta* ). But usually the arm falls downwards the head sometimes remaining below the glenoid (inferior or subglenoid dislocation) but usually passing forwards to lie in the common anterior position beneath the coracoid process. The uncommon posterior dislocation is usually caused by direct violence such as a blow on the front of the shoulder. The head of the humerus lies beneath the spine of the scapula.



FIG. 481  
Subcoracoid dislocation of the shoulder.  
Note the avulsion of the greater tuberosity.

These various types of shoulder dislocation may be classified as follows in order of frequency: (1) Anterior dislocation (subcoracoid or subclavicular) (2) posterior dislocation (3) inferior dislocation (4) *luxatio erecta*. The only common variety is the anterior dislocation.

A patient with a dislocated shoulder complains of pain inability to use the arm and sometimes numbness in the fingers. On removing the clothing an obvious deformity is seen the shoulder is flattened and a sharp angle at the edge of the acromion replaces the usual rounded contour. An abnormal prominence appears where the head of the humerus lies under the muscles the elbow is held away.



the axilla of the chest and the line of the upper arm is seen to lead not to the position of the glenoid but further inwards (Fig 482). Several tests may be used to confirm the diagnosis. A ruler laid along the arm can be made to touch the external epicondyle and the acromion. The measurement between these two points is less than on the sound side while that taken round the axilla from a point over the upper surface of the acromion is increased. The anterior fold of the axilla is lower than the posterior. The head of the humerus can be felt in its displaced



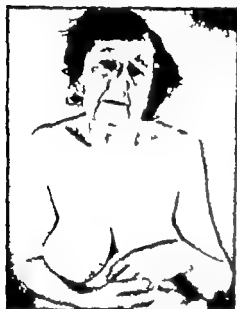

FIG. 482.

Subcoracoid dislocation of the shoulder. Note the flattening of the contour of the left shoulder and the projection of the elbow from the side. (W. Jones-Jones)

position the elbow cannot be brought against the chest wall. In cases of posterior dislocation the arm is held medially rotated and lateral rotation is impossible. In all cases of shoulder dislocation careful examination must be made for nerve involvement for in one in seven dislocations there is paralysis from traction injury to the branches of the brachial plexus. Whenever possible radiographs should be obtained before reduction to exclude any complicating fracture. Dislocation of the shoulder is not always obvious in routine antero-posterior radiographs. This fact has often been responsible for a dislocation being overlooked. Diagnosis of dislocation and confirmation of reduction must be based upon a combination of clinical and X-ray evidence. In cases of doubt lateral radiographs or stereoscopic films must be obtained.

**Treatment.**—Kocher's method of reduction is simple and usually succeeds in uncomplicated anterior dislocations. It depends upon the stretching of the subscapularis muscle spasm of which is the chief obstacle to replacement. There are three steps. Firstly, with the arm abducted to 30 degrees and the elbow at right angles the forearm is used as a lever by which the arm is slowly and steadily rotated laterally until after several minutes a position of full lateral rotation is reached. Secondly, the elbow is slowly brought forwards and upwards across the chest towards the opposite shoulder the arm still being fully everted. Thirdly, the forearm is smartly rotated medially bringing the hand on to the opposite shoulder. Reduction may occur at any part of this third stage (Figs 483 to 486).

If Kocher's method fails reduction by traction should be performed. The patient lies on a couch. While an assistant makes counter traction by means of a roller towel round the chest the surgeon abducts the arm to a right angle and pulls steadily in its long axis until the muscles are felt to relax and the head of the humerus comes to lie opposite the glenoid. One hand is then placed in the axilla to



*Complications*.—Fracture of the upper end of the humerus or the scapula may accompany dislocation of the shoulder. The only common fracture in this connection is that of the greater tuberosity of the humerus which is torn off during the dislocation and remains attached to the capsule (Fig 481). Fractures of the anatomical neck and partial fractures of the head are seen in the aged and of the surgical neck in adults while the glenoid rim or coracoid may also be broken. A fracture may be suspected when any unusual difficulty is encountered in reduction and is certain when in addition crepitus is felt during manipulation. Confirmation and recognition of the exact injury depend on X rays. Traction should be used to reduce a dislocation complicated by fracture. It will succeed in those involving the greater tuberosity and the intracapsular parts of the head. When it fails, reposition by operation should be employed immediately.

Injury to nerves in the axilla is an infrequent but serious complication of shoulder dislocations. The commonest lesion is of the circumflex nerve alone but the posterior or medial cord or even the whole plexus may be damaged. The nerves are in most cases bruised or stretched only and partial or complete recovery may be expected. Operative repair is seldom required.

**UNREDUCED DISLOCATION**.—A dislocation of the shoulder can usually be reduced by manipulation often with difficulty up to six weeks from the time of injury and reduction should therefore be attempted up to this time. After six weeks the head of the humerus is so fixed in its new position and the capsule muscles and even the nerves and vessels have been so altered by the processes of repair that the attempt is dangerous as well as useless. Two alternative methods of treatment can then be considered (1) Open reduction and (2) physiotherapy to improve function in the false joint which has formed. The method selected will depend upon the interval that has elapsed since injury, the age and occupation of the patient and the amount of disability that is present. It must be emphasised that an unreduced dislocation is often compatible with surprisingly good function, and equally that late operation can hardly be expected to produce a first rate result.

**RECURRENT DISLOCATIONS** are usually seen in either healthy young athletes workmen or epileptics. After the first injury dislocation is reproduced by very slight violence and even by muscular action thus debarring the patient from any strenuous activity. In most cases the first dislocation is caused in the usual way by a fall on to the outstretched hand. Recurrences are caused by activities that entail combined abduction and lateral rotation of the arm. The pathological changes that predispose to dislocation are (1) stripping of the capsule from the anterior margin of the glenoid and (2) indentation (probably the result of a depressed fracture) of the antero lateral part of the articular surface of the head of the humerus.

This condition can be cured only by operation. The Nicols operation in which the long head of the biceps was passed through a drill hole in the head of the humerus to form an intra articular ligament, has been found unreliable and is now seldom practised. The most reliable methods are the Bankart and the Putti Platt operations. In

brought into line with the abducted upper fragment by abduction the arm and the reduction must be held by immobilising the limb in an abduction splint for four weeks. Thereafter a sling is worn and active exercises are begun. In *adduction fractures* the upper fragment adducted towards the axilla and the shaft is abducted in relation to

Reduction of the displacement can be obtained by adducting the arm across the chest and by a hand in the axilla pushing the upper fragment outwards until the fractured surfaces engage. The limb is then brought to the side and immobilised for three weeks by a sling with a cotton pad and bandage round the chest.

**SEPARATION OF THE UPPER HUMERAL EPIPHYSIS** is caused by injuries similar to those responsible for fracture of the surgical neck, occasionally by forcible traction on the arm. The injury is usually an extra-epiphyseal fracture, a triangular fragment of shaft being separated with the epiphysis. When separation is complete the displacement of the fragments and the physical signs resemble those of a fracture of the surgical neck except that the crepitus is the soft grating of artilage. In many cases the separation is partial and the injury is recognised only by an X-ray.

*Treatment* follows the lines advocated for fracture of the surgical neck in young adults. Reduction is attempted under general anaesthesia and the arm is supported in a sling for three weeks. Even if reduction is incomplete the final result is usually satisfactory. The end of the growing humerus has a remarkable capacity to remodel itself and a year or two after a severe uncorrected displacement may be little remaining deformity.

**AVULSION FRACTURES OF THE GREATER TUBEROSITY** (Fig. 487 B) may be due to direct violence or to avulsion. Avulsion fracture may occur as an isolated injury or may be a complication of dislocation of the shoulder; there is very slight or no displacement, a sling should be used for three weeks and active movements must be started at once and continued regularly.

If the tuberosity is definitely separated, it is essential in order to avoid grave disability that the humerus should be abducted to a right angle and rotated laterally at least 60 degrees so that the humeral head is brought up to the detached fragment. This position is maintained in an abduction splint or plaster spica for four weeks. Active exercises are started and persisted in for a long time. Full functional recovery is slow and may take six months or more. In dislocations the head is widely displaced but returns to position when the dislocation is reduced.

Injuries of the shaft of the humerus are usually comminuted and may involve it at any level; they are usually comminuted. Fractures from indirect violence are of the middle and lower thirds and are usually comminuted. The signs are obvious and the diagnosis undoubted. Fractures of the upper third tend to show lateral displacement due to the pull of that muscle. Fractures of the lower third show the reverse deformity, but the diagnosis is obvious on the violence causing the injury.

noticed that the head of the humerus does not follow movement of the shaft.

*Treatment*—For this purpose fractures of the surgical neck may be divided into two groups. Impacted fractures and unimpacted fractures. In the first group which includes the majority of these fractures the arm is simply supported in a sling and active shoulder exercises (assisted by the physiotherapist) are begun within the first week. Adequate function is restored within about two months although it may be many months before a full range of shoulder movement is regained.

In the second group in which the fragments are not impacted, treatment depends upon the age of the patient. If the patient is over



FIG. 488

Fracture of the surgical neck (abduction type) A, before; B after reduction.

60 treatment should be strictly conservative and should be directed towards restoring active function regardless of the position of the fragments. In these elderly patients displacement is ignored. The arm is bandaged lightly to the trunk for three weeks, the forearm being supported in a sling. By this time pain will have subsided and the fragments will be glued together by granulation tissue or early callus. The bandage is therefore discarded a sling is worn, and assisted active movements are begun. Better results can be gained by this simple method than by attempting to correct displacement and to hold the reduction by splints. No joint tends to become stiff more quickly or remain stiff longer than the shoulder so the earlier the patient starts voluntary movements the sooner and fuller will be the recovery. Frequently repeated short periods of voluntary movements give much quicker and better results than prolonged periods twice daily.

In patients under 60 the risk of prolonged shoulder stiffness is much less than in the elderly. More attention can therefore be paid to the position of the fragments. If displacement is severe manipulative reduction should be attempted. In adduction fractures the shaft must

## INJURIES OF THE UPPER LIMB

be brought into line with the abducted upper fragment by a reduction of the arm and the reduction must be held by immobilising the limb on an abduction splint for four weeks. Thereafter a sling is worn and active exercises are begun. In *abduction fractures* the upper fragment is adducted towards the axilla and the shaft is abducted in relation to it. Reduction of the displacement can be obtained by adducting the shaft across the chest and by a hand in the axilla pushing the upper end outwards until the fractured surfaces engage. The limb is then brought to the side and immobilised for three weeks by a sling with axillary pad and bandage round the chest.

**SEPARATION OF THE UPPER HUMERAL EPIPHYSIS** is caused by accidents similar to those responsible for fracture of the surgical neck, and occasionally by forcible traction on the arm. The injury is usually a juxta-epiphyseal fracture a triangular fragment of shaft being detached with the epiphysis. When separation is complete the displacement of the fragments and the physical signs resemble those of fracture of the surgical neck except that the crepitus is the soft grating of cartilage. In many cases the separation is partial and the injury can be recognised only by an X ray.

*Reduction* follows the lines advocated for fracture of the surgical neck in young adults. Reduction is attempted under general anaesthesia and the arm is supported in a sling for three weeks. Even if reduction is incomplete the final result is usually satisfactory. The upper end of the growing humerus has a remarkable capacity to remodel itself and a year or two after a severe uncorrected displacement there may be little remaining deformity.

**Fractures of the Greater Tuberosity** (Fig 487 B) may be due to direct violence or to avulsion. Avulsion fracture may occur as an isolated injury or may be a complication of dislocation of the shoulder. When there is very slight or no displacement a sling should be used for two weeks and active movements must be started at once and practised regularly.

When the tuberosity is definitely separated, it is essential in order to avoid grave disability that the humerus should be abducted to a right angle and rotated laterally at least 60 degrees so that the humerus is brought up to the detached fragment. This position is maintained in an abduction splint or plaster spica for four weeks. Active exercises are then started and persisted in for a long time. Full functional recovery is slow and may take six months or more. In dislocations the tuberosity is widely displaced but returns to position when the dislocation has been reduced.

**The Shaft.**—Fractures of the shaft of the humerus are usually caused by direct violence and may involve it at any level. They are transverse (Fig 489) or comminuted. Fractures from indirect violence favour the junction of the middle and lower thirds and are usually oblique. The symptoms and signs are obvious and the diagnosis unmistakable. Fractures above the deltoid insertion tend to show lateral displacement of the lower fragment due to the pull of that muscle whereas those below that level show the reverse deformity but the displacement depends in the main on the violence causing the injury.

Treatment varies with the type of displacement. Transverse fractures may show angulation without other deformity or there may be a considerable overlap. Oblique fractures have the most displacement owing to the fact that their sharp extremities become fixed in the triceps muscle. End-to-end transverse fractures require simple fixation by a light plaster. A long plaster slab is applied from just below the axilla down the inner aspect of the arm round



FIG. 480

Fracture through the middle of the shaft of the humerus.

may prevent a good cosmetic and functional result. The oblique fractures are kept in plaster for five to six weeks, after which active exercises are started.

Although most of these fractures unite readily, delayed union is more common than in any other bone owing to the weight of the arm drawing the fragments apart and possibly to ill-judged traction. When union is delayed, prolonged immobilisation in a shoulder spica plaster down to and including the forearm should be tried for several months before bone grafting is attempted. The most serious complication is injury to one of the main nerves, usually the radial where it lies in its groove at the back of the humerus. The nerve may be contused, contused, torn across or compressed by splints. As the injury is usually temporary, eight weeks should be allowed to elapse before operation is considered. But if at that time no recovery is apparent or if the signs are increasing, operation should be undertaken when the nerve can be freed and sutured if necessary.

**The Lower End**—Fractures of the lower end of the humerus are most commonly seen in children below the age of 10 years and are caused by a fall on the outstretched hand or by violence applied directly to the elbow from a fall. The first type gives rise to a supra

the point of the elbow (flexed to a right angle) and up the outer aspect to the shoulder (Fig. 400). This plaster is fixed firmly by a bandage. A posterior slab from the shoulder down to the back of the wrist may be added. The forearm is supported by a sling. In some cases where the fracture is above the middle of the humerus the plastered limb must be supported in an abduction frame—60 degrees abduction and 30 degrees forward flexion being the optimum position. Transverse fractures heal more slowly than oblique fractures and may require prolonged immobilisation. Oblique fractures, if there is much displacement, should be manipulated into position and put in a plaster as described above. They usually heal very quickly. Traction is usually unnecessary as slight lateral displacements in no

condylar fracture and the latter to intercondylar or T shaped fractures or to isolated fractures of a part of the bone only

**FRACTURES INVOLVING THE WHOLE LOWER END**—A *Supracondylar Fractures* (Fig 487 D) are due to a force transmitted along the forearm which pushes the lower end of the humerus backwards. The line of fracture is roughly transverse at or slightly above the level of



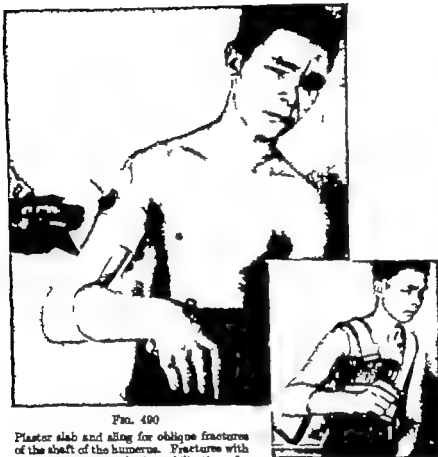

FIG. 490

Plaster slab and sling for oblique fractures of the shaft of the humerus. Fractures with slow union require the immobilisation of a frame (inset). (Watson-Jones.)

the olecranon fossa (Fig 491). The lower fragment is pulled backwards and thereafter carried upwards behind the shaft by the action of the triceps and then tilted backwards by the weight of the forearm. The shaft projects forwards into the substance of the brachialis anterior. Less commonly the fracture may be partial or complete without displacement.

In a typical case the forearm is held at an angle of 135 degrees with the arm; all voluntary movements are lost and the wrist is supported by the other hand. The projection of the shaft in the antecubital fossa and of the lower end posteriorly are obvious before swelling and bruising have appeared. On examination it will be seen that the epicondyles and olecranon maintain their normal relationship and that the measurement from the lateral epicondyle to the styloid



process of the radius is unaltered but that the distance from the acromion to the lateral epicondyle is less than on the sound side. These signs serve to distinguish the injury from a dislocation of the elbow. Later the bony landmarks are obscured by swelling but crepitus may be detected. In fractures without displacement the measurements are unaltered but the swelling and bruising should suffice to suggest an injury to the bone. An X ray must always be taken.

*B Intercondylar or T shaped Fractures* are more often due to violence applied to the point of the elbow and the backward displacement of the lower fragment is not therefore so common. This is a transverse

fracture at or about the olecranon fossa, from which a vertical fissure runs into the joint. The lower end of the shaft is often forced into this fissure thus separating the fragments. The clinical picture is similar to that of supracondylar fracture but the soft parts usually show evidence of injury and bruising is extensive and early. The condylar region is broadened and crepitus occurs with every movement.

*C Separation of the Lower Humeral Epiphysis* may occur before the age of 6 years but is a very rare injury. The displacement is similar to that in supracondylar fracture.



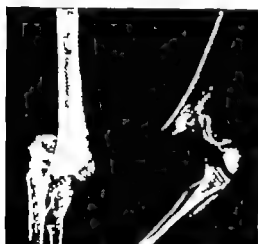

FIG. 401

Supracondylar fracture of the lower end of the humerus in a child showing the classical displacement.

*Treatment of Supracondylar Fractures*—Early reduction of these fractures is particularly important for swelling appears rapidly and interferes considerably with replacement of the fragments. Careful examination for nerve and vascular injuries must always be made before reduction is attempted. A general anæsthetic is always necessary. The fragments are first disengaged by gently extending the elbow and traction is then made on the forearm till shortening is overcome. The lower fragment is then forced forward into line with the upper and the elbow is gradually flexed. When reduction has been effectually performed the fracture feels reasonably secure the bony points round the joint are in their normal relative positions elbow movements are free and the carrying angle is equal to that on the other side. A posterior plaster slab is applied from the axillary level down to the wrist with the elbow flexed to 120 degrees (Figs 402 to 405). If this amount of flexion causes obliteration of the radial pulse it must be reduced until the pulse can be felt. The wrist is supported by a collar and-cuff sling. The circulation must be watched most carefully for the first forty-eight hours and the splints removed if the hand becomes swollen or cold the pulse at the wrist faint or if there is much pain in the forearm or hand. The plaster should be retained for four weeks. It is then removed for X ray examination and if this shows satisfactory



FIG. 402



FIG. 403



FIG. 404



FIG. 405

#### Reduction of supracondylar fracture

Traction is applied and while it is maintained the elbow is flexed to 45 degrees above the right angle. Lateral displacement is corrected by direct pressure and a posterior plaster slab is applied. (Watson-Jones)

callus bridging the fracture active use of the elbow is permitted. Ordinary childhood activities are sufficient to restore movement without the use of special exercises. Attempts to hasten recovery of movement by passive stretching or by carrying weights should never be permitted.

In many cases complete reposition cannot be obtained by one manipulation and further manipulations under general anaesthesia will be necessary. Until the general alignment is reasonably good this treatment should be adopted and the moulding which follows will ensure an ultimate result which is in every way excellent. If the position after several attempts at reduction remains unsatisfactory it is advisable to let the fracture consolidate to wait for six months or a year until the range of movement shows no signs of further improvement and then to consider the advisability of supracondylar osteotomy to correct deformity. The after treatment is similar to that for a fracture reduced by manipulation.

T-shaped fractures should be reduced in a similar way to the above, but after the general alignment has been restored it is necessary to bring the condylar fragments together by lateral compression. Traction combined with manipulation and lateral compression of the fragments followed by a posterior plaster slab with the elbow flexed to about 30 degrees short of a right angle gives much better results than open operation with attempts at internal fixation. In some cases traction on the fully extended elbow combined with lateral compression of the fragments followed by immobilisation in plaster in the extended position gives good reduction the plaster being removed after four weeks. It is not advisable to apply traction by ice-tong callipers on the condyles or by a pin or wire through the olecranon as these methods increase the stiffness in the elbow joint.

**ISOLATED FRACTURES OF THE LOWER END**—Fractures of the condyles are caused by direct violence and by falls on the hand, the lateral condyle being broken more frequently than the medial. In children between the ages of 5 and 15 the separated fragment of the lateral condyle includes the capitulum and an adjacent part of the trochlea together with a part of the metaphysis above the capitulum and lateral condyle carrying the lateral ligament and the common extensor origin. Usually the displacement is slight but sometimes the triangular fragment is displaced outwards with marked rotation. When there is no displacement the elbow should be kept flexed for three weeks after which active exercises should be begun. If displacement is present the fragment may be manipulated back into position should this be unsuccessful open operation is necessary the fragment being guided back into position and sutured with catgut. Nails screws or pegs are unnecessary and should not be used.

*Fractures of the Medial Condyle* may be caused by direct or indirect violence. The former are often comminuted, but there is seldom much displacement. In the latter the condyle is snapped by the pull of the medial ligament and is displaced downwards. It is sometimes drawn

• the joint (Fig. 406). The ulnar nerve is frequently involved in

this injury or it may be interfered with later by constriction in scar tissue or by constant friction within a roughened groove. Open operation gives the most satisfactory result as it permits examination of the ulnar nerve in addition to dealing with the displaced epicondyle. The epicondyle is sutured by two catgut sutures back into position and the ulnar nerve is transposed to the front of the joint if necessary.

**Fractures of the Capitulum** are uncommon injuries caused by direct violence. The fragment usually lies loose in the joint and may be considerably displaced but exact recognition of the fracture is possible only by X-ray examination. The loose fragment should be replaced by operation and the arm is splinted with the elbow at 90 degrees. In late cases it may be necessary to remove the detached piece of bone.

FIG. 496

Fracture of the medial condyle which has been drawn into the joint.

### INJURIES OF THE ELBOW JOINT

**Dislocations**—The bones of the forearm may be dislocated posteriorly, anteriorly or laterally on the humerus.

**Posterior dislocation** the only common one (Fig. 497) is caused by falls on the outstretched hand in a manner similar to that responsible for the supracondylar fractures. Dislocation however occurs chiefly in older children or adults. There is much pain and all movements are limited. The diagnosis presents no difficulty if the case is seen before the appearance of swelling. The olecranon projects behind the lower end of the humerus, and its distance from the two epicondyles is increased. Above the olecranon a hollow can be felt in which the slack triceps tendon is made out. On moving the elbow considerable resistance is encountered but no crepitus is felt unless the coronoid process is fractured. The distance from the lateral epicondyle to the radial styloid process is reduced, but that from the acromion to the lateral epicondyle is unaltered. These signs serve to distinguish



FIG. 497

Posterior dislocation of the elbow

dyle to the radial styloid process is reduced, but that from the acromion to the lateral epicondyle is unaltered. These signs serve to distinguish

a dislocation from a supracondylar fracture. When the elbow is swollen these points cannot always be established but the lower level of the backward projection and the absence of crepitus should favour the diagnosis of dislocation.

Reduction of a backward dislocation is usually easy the lateral ligaments are torn and the forearm bones slip into position with a dull snap when traction is made on the forearm with the elbow flexed to a right angle. It is important to bear in mind that the dislocation is always associated with some degree of injury to the insertion of the brachialis anterior into the coronoid process. This results in stripping of the periosteum (or occasionally a fracture of the coronoid process) with later ossification in the subperiosteal hæmatoma. The elbow should therefore be rested for three weeks in a well padded plaster with the elbow flexed 90 degrees. A ray examination after reduction is essential to confirm that reduction is complete and to exclude fractures of the adjacent bones. The fingers, wrist and shoulder are exercised while the arm remains in the plaster and after the plaster is removed active exercises are started and will gradually but sometimes slowly restore full or nearly full movement to the elbow. Massage and passive or forcible movements of the elbow are absolutely contraindicated, as they will only cause increase of pain and stiffness they may also increase the subperiosteal hæmatoma and consequently the risk of massive subperiosteal new bone formation (myositis ossificans). If the coronoid process is fractured the plaster should be retained for four weeks.

*Anterior Dislocation* is rare and is usually accompanied by fracture of the olecranon. Replacement is easy but the displacement is prone to recur unless the olecranon fracture is secured by operation.

*Lateral Dislocation* is also rare and easily reduced. The after treatment is that of posterior dislocation.

*Dislocation of the Radius Alone* is nearly always anterior and usually accompanies fracture of the upper third of the ulna. The injury is as a rule due to a fall on some projection which forces the head of the radius and lower fragment of the ulna forwards but it is occasionally seen without ulnar fracture after falls on the hand. The annular ligament is torn and the head of the radius lies in the supracapitular fossa. The head can be felt in this situation and a hollow appears at its normal position. The forearm is held at an angle of 130 degrees and pronated and movements of flexion, pronation and supination are considerably limited.

The dislocation can be reduced with little difficulty by traction on the forearm accompanied by pressure over the radial head but recurs immediately unless the elbow is kept fully flexed. The arm should therefore be fixed in plaster with the elbow in a position of full flexion and supination, and kept in this position for four weeks. Extension beyond a right angle should not be attempted till the sixth week.

*Dislocation of Head of Radius with Fracture of the Upper Third of Ulna (Monteggia fracture)*—In the commoner type which usually occurs in children the head of the radius is dislocated forwards with forward

angulation of the ulna. The displacement is reduced by traction combined with strong supination the surgeon manipulating the ulna straight and flexing the elbow to a right angle while pressing the head of the radius back into position. A plaster is applied from the upper arm down to and including the hand in full supination with the elbow flexed to a right angle. If manipulation fails to achieve perfect reduction operation should be undertaken. The ulnar fracture is fixed by a plate, bone graft or intramedullary nail and the radial head is held in position by suture of the annular ligament.

In the other type which usually affects adults the head of the radius is dislocated backwards with backward angulation of the ulna. These fractures can be reduced by traction with the elbow fully extended the head of the radius being pushed forwards and the ulna straightened by pressure from behind. But to prevent redisplacement the limb must be immobilised with the elbow in full extension until union has occurred—usually about twelve weeks. Immobilisation with the elbow straight prevents the use of the hand, encourages oedema and predisposes to stiffness of the joint. Operative reduction and internal fixation are therefore to be preferred. The ulnar fracture is fixed by a plate graft or intramedullary nail and the head of the radius is replaced or excised.

*Subluxation of the Head of the Radius (Pulled Elbow)*—This injury is seen in young children who have been lifted by the wrist. The head of the radius is pulled partly out of the annular ligament which becomes folded in the radio-humeral space. There is considerable pain with limitation of flexion and rotary movements. Reduction is readily effected by flexing the elbow while the forearm is alternately pronated and supinated. The elbow should be kept flexed after reduction for fourteen days by suspending the wrist from the neck with a loop of bandage.

*Tennis Elbow* is a form of sprain affecting the common origin of the extensors of the wrist and fingers. As the name suggests it occurs most commonly in tennis players but is also seen in fly fishers, painters, workmen who use hammers and indeed in any occupation or sport in which quick elbow movements are carried out while the hand is grasping some implement. The characteristic symptom is pain in the region of the lateral epicondyle which occurs whenever the hand is clenched. In severe examples the pain is brought on by any grasping movements so that a tea-cup may be dropped involuntarily. Upon examination a tender spot is found over or just in front of the lateral epicondyle.

*Treatment*—The symptoms subside spontaneously if sufficient time is allowed. Relief may be hastened by physiotherapy in the form of short wave diathermy and deep massage to the tender area. Failing this improvement sometimes follows manipulative stretching of the extensor origin after local infiltration with 2 per cent procaine. If the symptoms resist conservative treatment and cause severe disability operation is justified. The common extensor origin is simply stripped from its attachment to bone. It finds a new attachment within a few weeks and the pain is usually abolished.

## COMPLICATIONS OF INJURIES IN THE REGION OF THE ELBOW JOINT

**1 Injury to Nerves.**—Of the nerves round the elbow the ulnar is most commonly injured. In dislocations and traction fractures of the medial epicondyle it may be torn or crushed between the joint surfaces, as it may in attempts at reduction of dislocation or of supracondylar fractures and in fractures leading to a valgus deformity tension on the nerve in its groove will lead to an ulnar palsy often many years after the accident. Crushing and tearing of the nerve should be treated by suture and transplantation to the front of the joint; compression or late palsy is relieved by transplantation alone the nerve being laid in a bed prepared in the substance of the common flexor origin. The median and radial nerves have also been damaged in injuries in the region of the elbow.

**2 Injury to the Brachial Artery.**—The brachial artery is in a vulnerable position where it lies in front of the lower end of the humerus. It is especially liable to damage in supracondylar fractures of the humerus in children for if there is displacement the artery is angled acutely round the sharp edge of the shaft fragment and may be severed, lacerated or contused. The vessel may also be obstructed by swelling of the limb within a tight plaster or tight encircling bandages. Injury or obstruction of the brachial artery is a grave complication. In the worst cases the consequent ischaemia leads to gangrene of the fingers. Even if the collateral circulation is sufficient to prevent gangrene there may be complete paralysis of the forearm and hand muscles as well as anaesthesia of the hand and fingers, from ischaemia of the nerves. In less severe cases the flexor muscles of the forearm alone are affected. The muscle fibres undergo ischaemic necrosis and are replaced by fibrous tissue which gradually shortens to produce a flexion contracture of the fingers and wrist (*Volkmann's Ischaemic Contracture*).

**Treatment.**—It is important to recognise the circulatory impairment at the earliest moment and to pursue energetic measures for its relief. The possibility of injury to vessels should always be borne in mind when the case is first seen. Later the limb must be carefully watched during the first forty-eight hours for evidence of impaired circulation. Should the patient complain of pain the pulse become feeble, or the hand blue, cold and insensitive all the bandages must be removed immediately and the limb elevated upon a pillow. If these simple measures fail to restore adequate peripheral circulation urgent operation is required. The brachial artery is exposed and the nature of the damage ascertained. If the artery is constricted by spasm resulting from contusion it may be induced to relax by painting its walls with a solution of papaverine. If it is lacerated or severed the damaged section should be excised and continuity restored by a vein graft or preferably an artery graft.

Once the condition of *Volkmann's ischaemic contracture* is established the ultimate function of the wrist and hand will depend upon the amount of undamaged muscle tissue. At an early stage intensive

physiotherapy combined with passive stretching of the shortened flexors and maintenance in an over-corrected position will often achieve more than might be expected. The old claw hand type of case can be improved only by operation. Shortening of the forearm bones by excision of an equal length from the shaft of each is sometimes of value. An alternative procedure is the muscle slide operation of Max Page in which the medial epicondyle of the humerus with its attached common flexor origin is detached and, after forcible over-correction of the deformity, allowed to take up a new position in the forearm.

§ **Limitation of Movement.**—In children limitation of movement after injuries to the elbow is usually due to excess formation of new bone. This complication is

especially liable to occur if early passive or forced movements are practised. masses of bone are thrown out particularly in front of the joint forming a mechanical block to flexion. When the insertion of the brachialis anterior into the coronoid process has been damaged osteoblasts may be liberated beneath the muscle and an increasing bony mass develops (Fig. 498) which if unchecked and untreated will result in grave restriction of movement. This constitutes the pathological



FIG. 498

Well marked myositis ossificans in the brachialis anterior

process known as *Traumatic Myositis Ossificans*. If the development of such a condition is suspected the elbow should be rested in a plaster for six weeks to prevent further extravasation of blood. thereafter active exercises should be practised but passive stretching must be avoided. Operative attempts at removal of this bone only stimulate further bone formation and are therefore contraindicated. The risk of the development of excess bone around the elbow in children would be reduced if the elbow were always rested in a plaster for three weeks after any severe injury to the joint.

In adults overproduction of bone is not so common but movement may be limited by intra articular and peri articular adhesions unless active exercises are practised early.

## THE ULNA

Fractures of the Olecranon may be caused by direct or muscular violence. Those due to direct violence are either transverse through the middle of the trochlear notch or comminuted and the degree of separation of the fragments varies considerably. Those due to muscular violence occur near the tip and separation is the rule. In either case the line of fracture enters the joint. There are pain and bruising and the joint is filled with blood stained fluid and clot.



Voluntary movements of extension cannot be performed. The gap between the fragments can be felt in fractures with separation, and crepitus will usually be detected on movement.

When there is no separation of the fragments the elbow should be immobilised for four weeks in a well padded plaster in right angled flexion. Thereafter active exercises are begun. It is both unnecessary and harmful to immobilise the elbow in full extension in the treatment of this fracture.

In fractures with separation of the fragments perfect reduction cannot be achieved by manipulation and therefore operation should be undertaken. If the olecranon fragment is large the displacement is reduced under direct vision and the fragments are held rigidly together with a long screw. A right-angled plaster is worn for four weeks after which active exercises are encouraged. If the olecranon fragment is small an equally good result can be gained by excision of the fragment and suture of the triceps expansion to the main shaft fragment.

Fractures of the Coronoid Process occur as complications of posterior dislocation of the elbow and favour redislocation. When such an injury is present the elbow should be immobilised in plaster with 90 degrees flexion for four weeks before movements are allowed.

Fractures of the Shaft are usually due to direct violence such as falls on to a projecting surface or blows on the upraised arm. Pain and bruising are marked and the fracture is sometimes compound, but there is commonly little displacement when the radius is intact.

In cases without overlap the general alignment of the arm should be corrected and a light plaster cast applied. When the ends are separated they should be replaced by manipulation under anaesthesia. In many cases operative reduction is required and after such reduction the opportunity should always be taken to secure the fragments by internal fixation with a plate, bone graft or intramedullary nail.

## THE RADIUS

Fractures of the Head of the Radius are usually due to indirect violence applied along the length of the bone such as falls on the hand. The head is splintered against the capitulum and in the commonest type the anterior and outer margin of the head is depressed or slightly detached. The head may be split by irregular cracks without displacement the fragments being held together by the intact annular ligament or there may be comminuted fractures of the whole radial head with separation of the fragments. The pieces may be completely detached and lie loose in the joint cavity.

The head of the radius may also be broken by direct violence in which case deformity and separation of fragments are more common.

The chief symptoms are pain over the site of fracture and limitation of rotary movements and flexion at the elbow. Swelling appears locally, tenderness is present on pressure and irregularity of the bone may be felt when the forearm is rotated. When a fragment lies in the joint the limitation of flexion is more marked.

Cases without displacement should be treated as sprains of the elbow in a sling voluntary movements being started after the third or fourth day. By this means adhesions are prevented and the callus is moulded by the annular ligament. In most cases perfect function will result even when some slight deformity remains. But when the fracture is comminuted or a large fragment is markedly displaced operative excision of the whole radial head should be carried out. After operation the elbow is rested for three weeks in a right-angled plaster before active exercises are begun. In children excision of the head of the radius should be avoided if at all possible and conservative treatment adopted as the epiphyseal line will be removed and so the growth of the bone will be seriously interfered with and thus will later cause disability in the inferior radio ulnar joint.

The Shaft of the radius may be broken by direct violence or by falls on the hand. In most cases when the ulna is intact there is little separation of the fragments owing to the muscular attachments which ensheath the bone and the only deformity is some loss of the natural curve. When the ends are separated the displacement depends upon the nature of the violence and the pull of the muscles particularly the pronators. When the radius is fractured with angulation or overriding with the ulna intact there is always a disturbance of the normal relationship in the inferior radio-ulnar joint. In fractures above the middle of the shaft the upper fragment is flexed and supinated by the biceps and supinator muscles the lower pronated. In fractures below this point both fragments tend to be drawn towards the ulna. The most obvious symptoms of fracture of the shaft are loss of grasping and rotary movements and pain and tenderness at the site of injury. Pain is produced at this point by pressure on the bone throughout its length but crepitus may not be obtained owing to the depth of the bone intervention of muscles and absence of gross separation. It is often difficult to establish the presence of a fracture of the shaft on clinical grounds alone.

In cases without displacement the general alignment of the forearm should be corrected and a plaster applied with the elbow at a right angle and the forearm midway between pronation and supination. Such a plaster should include upper arm and hand. When displacement is present the deformity must be reduced under anaesthesia by traction and manipulation. With properly applied counter traction on the upper arm and strong continued traction on the thumb and fingers the fragments can usually be made to engage in the fully reduced position. After reduction a plaster should be applied. In fractures of the upper third of the bone the elbow is flexed and the forearm fully supinated. In those of the lower half the midway position between supination and pronation is adopted. The plaster must be retained until radiographs show sound union of the fracture. If reduction by this method is unsatisfactory operative reduction and internal fixation are advised. The fragments are accurately reduced and secured by a plate or intramedullary nail. Even after internal fixation protection in plaster is advisable until the fracture is united.

## THE RADIUS AND ULNA

Fractures of the shafts of both bones are commoner than those of either bone alone. In adults they are usually caused by direct violence. In children they may also be due to this cause but can follow a fall on the hand. The level of the fractures is about the middle of the forearm (Fig. 490). The radial fracture however is usually at a lower level than that of the ulna. In children the fractures are frequently of the greenstick variety. In many cases the ends of the fragments remain in contact or are only slightly displaced and the main deformity is one of angulation the forearm being bent with the concavity on the radial side. When separation has occurred the relative position of the fragments depends to a large extent on the direction of the causative violence but in all cases there is a tendency for shortening with overlap to take place and for the two bones to be drawn together, reducing the interosseous space. In fractures of both bones the classical signs will be observed and the diagnosis is evident.



FIG. 490.

Fractures of the shafts of radius and ulna.

When there is no appreciable displacement of the fragments, the general alignment of the forearm should be corrected and a plaster applied from above the elbow to the palm of the hand. An anæsthetic is not always required. When the fragments are displaced it is important that accurate reposition should be obtained for considerable

loss of rotary movements is otherwise to be feared and cross union between radius and ulna entirely abolishing rotation will take place in a number of cases. Reduction should first be attempted under anæsthesia by traction in the long axis of the forearm with strong counter traction on the upper arm the elbow being flexed to a right angle and pressure on the distal fragments in such a direction as will bring them into alignment. Should this manoeuvre succeed a plaster cast is applied (Figs. 500 and 501) and moulded so that the section is oval and not round in this way maintaining separation of the bones from the interosseous space. The plaster must extend from the axilla down to the metacarpal heads, the elbow being at a right angle. Fractures above the middle of the forearm are splinted in elbow flexion and full supination those below in the mid position. Subsequent moulding of the fragments and replaster is often necessary especially after swelling has subsided. The plaster which must not be replaced at any time by a shorter plaster must be retained until both fractures are shown by X ray to be firmly united—usually six to eight weeks.

in children and twelve to fourteen weeks in adults Immediately after the initial reduction a careful watch must be kept on the hand



FIG. 500



FIG. 501

## Fracture of both radius and ulna

Fig. 500.—Strong traction is maintained against the counter pull of a cable sling. After reduction a plaster slab and case are applied. Fig. 501.—Completed plaster for fractures of the forearm bones. The operator is testing for flexion contraction of the fingers, one of the signs of ischemic contracture of the muscles due to a tight plaster (Watson-Jones)

for signs of commencing ischemia Complaints of pain in the hand  
by the patient signs of disturbance of the and fingers

of extension of the fingers are evidence which call for immediate action the plaster being at once split longitudinally and opened out

When a satisfactory reduction cannot be obtained by manipulation operative reduction and internal fixation with plates or intramedullary nails should be undertaken

### FRACTURES ABOUT THE WRIST

The region of the wrist is commonly injured by falls on the outstretched hand. In childhood the force of such an injury is usually transmitted to some point higher up the limb. In adolescence the



FIG. 502

Two views of a Colles' fracture illustrating typical displacement.

lower epiphysis of the radius is most likely to separate. In adults the radius is strong and dislocations or injuries of the carpal bones are relatively common. After middle life the lower end of the radius becomes progressively more brittle and Colles' fracture is the commonest injury.

Colles' Fracture is commonly seen in patients over 50 and is caused by a fall on the outstretched hand. The line of fracture passes through the expanded lower end of the radius, usually  $\frac{1}{2}$  to  $\frac{2}{3}$  in proximal to the wrist joint. The classical fracture is oblique passing upwards and backwards, but the line may be

roughly transverse and varying degrees of comminution are the rule. The fracture is nearly always impacted. The styloid process of the ulna is frequently snapped across at its base or the medial ligament may be torn from its tip. The lower radial fragment remains attached to the ulna by the triangular ligament and is displaced upwards outwards (i.e. radially) and backwards to a varying extent and also rotated outwards and backwards (Fig 502).

There are swelling and pain over the wrist and voluntary movements are lost or much diminished. When viewed from the back, the hand appears deviated to the radial side the whole wrist is broadened and the head of the ulna is abnormally prominent. From the side the lower radial fragment and the wrist are seen to project backwards from the line of the forearm, making with the flexed fingers the dinner fork deformity. Tenderness will be found over the lower end of the radius and tip of the ulnar styloid and the radial styloid process lies at the same level or higher than the ulnar and more posteriorly. Crepitus is absent in most cases. These are the typical signs but displacement and deformity may be slight or absent and the presence of a fracture must be confirmed by an X ray. It must be remembered that the lower articular surface of the radius is normally directed forwards and slightly inwards as well as downwards.

*Treatment* —Exact anatomical restoration is of the utmost importance in Colles's fracture and is possible in the great majority of cases. Impaction should never be allowed to remain except in very old patients. In reduction the points to remember are that the lower fragment must be disimpacted and then pushed downwards and tilted forwards and pushed inwards firmly towards the ulna. The disimpaction is obtained by strong traction on the hand; this should be sufficient but if it is not while strong traction is maintained the wrist may be further but gently extended. The reduction is then carried out by direct pressure on the lower radial fragment which is pushed forwards and inwards and tilted forwards. With strong hands applying regulated pressure it should always be possible to get complete

FIG. 503

Completed plaster for Colles's fracture of radius. It extends over the thumb metacarpal and is closely moulded to the radius.  
(H. Stone-Jones.)

anatomical reduction except in cases in which much comminution is present. The person who reduces the fracture should hold it in position while the plaster is applied. The wrist is slightly flexed in full ulnar deviation. A posterior plaster slab is applied from just below the elbow to the metacarpal heads and this is fixed by plaster bandages so that the thumb and fingers are free but the finger metacarpals are immobilised (Fig. 503). The patient starts immediately to exercise the fingers, elbow and shoulder many times a day. A sling is not required and the patient is encouraged to use the limb for dressing, eating and other daily duties. The plaster is kept on for six weeks. If there was much swelling at the time of reduction the plaster will become loose when the swelling subsides and a new closely fitting plaster must be substituted after ten days. At that time a check X-ray should be obtained to confirm that reduction is maintained.

Unreduced or malunited Colles's fractures can still be reduced by manipulation up to three or four weeks after injury but after that open operation is essential for reduction.

of extension of the fingers are evidence which call for immediate action, the plaster being at once split longitudinally and opened out.

When a satisfactory reduction cannot be obtained by manipulation, operative reduction and internal fixation with plates or intramedullary nails should be undertaken.

### FRACTURES ABOUT THE WRIST

The region of the wrist is commonly injured by falls on the outstretched hand. In childhood the force of such an injury is usually transmitted to some point higher up the limb. In adolescence the



FIG 502

Two views of a Colles's fracture illustrating typical displacement.

lower epiphysis of the radius is most likely to separate. In adults the radius is strong and dislocations or injuries of the carpal bones are relatively common. After middle life the lower end of the radius becomes progressively more brittle, and Colles's fracture is the commonest injury.

Colles's Fracture is commonly seen in patients over 50 and is caused by a fall on the outstretched hand. The line of fracture passes through the expanded lower end of the radius, usually  $\frac{1}{4}$  to  $\frac{3}{4}$  in proximal to the wrist joint. The classical fracture is oblique passing upwards and backwards but the line may be

roughly transverse and varying degrees of comminution are the rule. The fracture is nearly always impacted. The styloid process of the ulna is frequently snapped across at its base or the medial ligament may be torn from its tip. The lower radial fragment remains attached to the ulna by the triangular ligament and is displaced upwards, outwards (i.e. radially) and backwards to a varying extent and also rotated outwards and backwards (Fig 502).

There are swelling and pain over the wrist and voluntary movements are lost or much diminished. When viewed from the back, the hand appears deviated to the radial side the whole wrist is broadened and the head of the ulna is abnormally prominent. From the side the lower radial fragment and the wrist are seen to project backwards from the line of the forearm, making with the flexed fingers, the dinner fork deformity. Tenderness will be found over the lower end of the radius and tip of the ulnar styloid, and the radial styloid process lies at the same level or higher than the ulnar and more posteriorly. Crepitus is absent in most cases. These are the typical signs but displacement and deformity may be slight or absent and the presence of a fracture must be confirmed by an X ray. It must be remembered that the lower articular surface of the radius is normally directed forwards and slightly inwards as well as downwards.

*Treatment*—Exact anatomical restoration is of the utmost importance in Colles's fracture and is possible in the great majority of cases. Impaction should never be allowed to remain except in very old patients. In reduction the points to remember are that the lower fragment must be disimpacted and then pushed downwards and tilted forwards and pushed inwards firmly towards the ulna. The disimpaction is obtained by strong traction on the hand; this should be sufficient but if it is not while strong traction is maintained the wrist may be further but gently extended. The reduction is then carried out by direct pressure on the lower radial fragment which is pushed forwards and inwards and tilted forwards. With strong hands applying regulated pressure it should always be possible to get complete

FIG. 503

Completed plaster for Colles's fracture of radius. It extends over the thumb metacarpal and is closely moulded to the radius.  
(Watson-Jones)

anatomical reduction except in cases in which much comminution is present. The person who reduces the fracture should hold it in position while the plaster is applied. The wrist is slightly flexed in full ulnar deviation. A posterior plaster slab is applied from just below the elbow to the metacarpal heads and this is fixed by plaster bandages so that the thumb and fingers are free but the finger metacarpals are immobilised (Fig. 503). The patient starts immediately to exercise the fingers, elbow and shoulder many times a day. A sling is not required, and the patient is encouraged to use the limb for dressing, eating and other daily duties. The plaster is kept on for six weeks. If there was much swelling at the time of reduction the plaster will become loose when the swelling subsides and a new closely fitting plaster must be substituted after ten days. At that time a check X-ray should be obtained to confirm that reduction is maintained.

Unreduced or malunited Colles's fractures can still be reduced by manipulation up to three or four weeks after injury but after that open operation is essential for reduction.



**Separation of the Lower Radial Epiphysis (juxta-epiphyseal fracture)** occurs in adolescents. The causes are those leading to Colles's fracture in adults and the clinical features are similar except that the displacement of the epiphysis is usually a purely dorsal one without radial deviation or shortening. The displacement must be fully reduced by traction and strong pressure. Thereafter the wrist should be immobilised in plaster for three weeks.

**Reversed Colles's (Smith's) Fracture** is caused by a fall on the back of the hand, with the wrist flexed. The radius is broken at the same level as in Colles's fracture but the line of fracture is usually transverse. The lower fragment carrying the wrist is displaced forwards. The styloid process of the ulna is often fractured in addition. Seen from the back the wrist is broadened and the lower end of the shaft and the head of the ulna form a prominence sloping upwards towards the radial side. The hand and wrist lie on a plane anterior to that of the forearm.

Smith's fracture should be reduced under local or general anaesthesia by a manoeuvre similar to that employed for the reduction of a Colles's except that the lower radial fragment is pressed strongly backwards after it has been disimpacted by traction. When the lower fragment has been fully reduced the wrist is immobilised in a plaster in slight extension. The plaster is kept on for six weeks.

**Chauffeur's Fracture** is caused by the backfire of a car which is being started by hand. The handle is forced violently against the palm of the operator's hand. In most cases a typical Colles's fracture results. When however the hand is medially adducted at the time a chauffeur's fracture may result. The line of fracture passes from the lower articular surface of the radius to a point on the outer side of the shaft 1 to 1½ in. above the joint. The triangular fragment thus detached is displaced upwards to a varying extent. The displacement is reduced by first pulling the hand downwards and then pressing the radial fragment strongly back into position. Plaster is applied from just below the elbow to the metacarpal heads with the wrist in the neutral position.

If the handle slips from the grasp it will swing round and strike the back of the forearm above the wrist producing a transverse fracture of the radial shaft 1½ to 2 in. above the lower end. The lower fragment is displaced forwards. This fracture which has also received the name chauffeur's fracture may be caused by other forms of direct violence or in children by falls. Reduction is obtained by traction and backward pressure on the lower fragment. If as is sometimes the case redisplacement occurs readily the fragment may require fixation by open operation.

**FRACTURES OF THE CARPAL BONES** may be caused by direct or indirect violence. Those due to direct violence vary in extent and severity with the force causing them and do not lend themselves to classification. Fractures due to indirect violence usually involve the

trapezoid or lunate

) **The Scaphoid** is broken in young adults by falls on the hand. The common fracture is transverse across the middle of the bone and there is little displacement. The main symptoms are pain on dorsiflexion

and radial adduction of the wrist but this is so slight that the condition is often looked upon as a sprain. On examination some swelling will be noticed in the anatomical snuff box and direct pressure on the bone is painful. Very careful X-ray examination is required. Radiographs in three different planes are necessary and they may have to be repeated in cases where tenderness on the radial side of the carpus follows an injury (Fig 504).



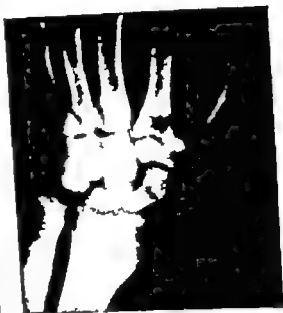

FIG. 504  
Fracture of the scaphoid

If the position is good as it usually is, the wrist should be fixed in plaster in 20 degrees dorsiflexion until the fracture is united. The plaster must ensure complete immobilisation of the fragments of the scaphoid and must grip the thumb metacarpal as well as the other metacarpals (Fig 505). The fracture may heal in six or eight weeks but in some cases immobilisation must be



FIG. 505

Bilateral fracture of the scaphoids showing the type of plaster case used. It extends to the metacarpal heads and includes the whole of the first metacarpal. The hand is tightly gripped so that there cannot be any trace of wrist movement, but the plaster in the palm does not extend beyond the transverse skin creases. (Watson-Jones.)

continued for up to six months. Removal of the plaster and further careful X-ray examination is essential in deciding whether union is

**Separation of the Lower Radial Epiphysis** (juxta-epiphyseal fracture) occurs in adolescents. The causes are those leading to Colles's fracture in adults and the clinical features are similar except that the displacement of the epiphysis is usually a purely dorsal one without radial deviation or shortening. The displacement must be fully reduced by traction and strong pressure. Thereafter the wrist should be immobilised in plaster for three weeks.

**Reversed Colles's (Smith's) Fracture** is caused by a fall on the back of the hand, with the wrist flexed. The radius is broken at the same level as in Colles's fracture but the line of fracture is usually transverse. The lower fragment carrying the wrist is displaced forwards. The styloid process of the ulna is often fractured in addition. Seen from the back the wrist is broadened and the lower end of the shaft and the head of the ulna form a prominence sloping upwards towards the radial side. The hand and wrist lie on a plane anterior to that of the forearm.

Smith's fracture should be reduced under local or general anaesthesia by a manoeuvre similar to that employed for the reduction of a Colles's except that the lower radial fragment is pressed strongly backwards after it has been disimpacted by traction. When the lower fragment has been fully reduced the wrist is immobilised in a plaster in slight extension. The plaster is kept on for six weeks.

**Chauffeur's Fracture** is caused by the backfire of a car which is being started by hand. The handle is forced violently against the palm of the operator's hand. In most cases a typical Colles's fracture results. When however the hand is medially adducted at the time a chauffeur's fracture may result. The line of fracture passes from the lower articular surface of the radius to a point on the outer side of the shaft  $1\frac{1}{2}$  to 2 in. above the joint. The triangular fragment thus detached is displaced upwards to a varying extent. The displacement is reduced by first pulling the hand downwards, and then pressing the radial fragment strongly back into position. Plaster is applied from just below the elbow to the metacarpal heads with the wrist in the neutral position.

If the handle slips from the grasp it will swing round and strike the back of the forearm above the wrist producing a transverse fracture of the radial shaft  $1\frac{1}{2}$  to 2 in. above the lower end. The lower fragment is displaced forwards. This fracture which has also received the name chauffeur's fracture may be caused by other forms of direct violence or in children, by falls. Reduction is obtained by traction and backward pressure on the lower fragment. If as is sometimes the case redisplacement occurs readily the fragment may require fixation by open operation.

**FRACTURES OF THE CARPAL BONES** may be caused by direct or indirect violence. Those due to direct violence vary in extent and severity with the force causing them and do not lend themselves to classification. Fractures due to indirect violence usually involve the scaphoid or lunate.

The **Scaphoid** is broken in young adults by falls on the hand. The common fracture is transverse across the middle of the bone and there is little displacement. The main symptoms are pain on dorsiflexion



round. Patients can often carry out their full work in the plaster provided it can be kept dry.

Fractures of the scaphoid are notoriously prone to slow union or non union. In some cases non union is caused by impairment of the blood supply of the proximal fragment which undergoes avascular necrosis. This is indicated radiologically by relative over-density of the affected fragment. If the avascular fragment is left in position it will cause the development of osteoarthritis of the wrist and the fragment should therefore be excised. The operation cannot restore perfect function but it nevertheless delays the onset of osteoarthritis. In other cases the cause of non union is uncertain. Imperfect immobilisation may be an important factor. If the fracture is still clearly visible after six months continuous immobilisation in plaster a bone grafting operation should be undertaken. An autogenous bone peg is driven through a drill hole across the fracture line. After the operation immobilisation in plaster is continued for a further three months.

When a fracture of the scaphoid has been overlooked for several months treatment is unsatisfactory. Usually the patient should be advised to accept the disability which is often slight. Should disabling osteoarthritis develop later arthrodesis of the wrist is the only satisfactory treatment.

The Lunate Bone may be broken by falls on the hand and in boxing. Symptoms are even less marked than in the case of fractured scaphoid and use of the hand is continued. Under these circumstances the bone may become rarefied and later collapse. Cases seen early should be treated by eight weeks fixation in plaster. It is doubtful whether excision in late cases is of any benefit.

### DISLOCATION OF THE WRIST AND CARPAL BONES

Sprains of the Wrist are caused by twisting strains and by forced extension or flexion. A pure strain is uncommon and should never be diagnosed until an X ray has excluded fracture. The joint is swollen and painful and all movements are limited. A sprained wrist should be strapped firmly for a week with adhesive plaster. Thereafter active exercises should be encouraged.

Dislocation of the Wrist (radio-carpal) Joint is rare and as a rule the result of gross violence. The displacement of the hand may be posterior or anterior; the former is usual. The deformity in wrist dislocation closely resembles that in Colles's or Smith's fracture and because of the severe pain and considerable swelling which appears within a few moments the clinical distinction may be difficult. The normal relation of the two styloid processes in a dislocation should permit its recognition.

Reduction is effected by traction under anaesthesia and is usually easy. A plaster splint well moulded round the wrist and extending to the metacarpo-phalangeal joints, should be applied with the wrist in a position of 45 degrees dorsiflexion. It is kept on for six weeks, after which active exercises are encouraged.

by a dorsal plaster slab extending from the upper forearm to the metacarpal heads. The plaster need be worn only for three weeks. Full finger movements must be practised from the beginning.

If dorsal angulation is severe reduction must be attempted. With the metacarpo-phalangeal joint and the proximal interphalangeal joint each flexed 90 degrees backward pressure is made on the finger in the axis of the proximal phalanx while counter pressure is made over the site of fracture. The finger and metacarpal are immobilised in this position by a plaster or splint (Fig. 509). Immobilisation must not be continued for more than three weeks otherwise there is a serious risk of permanent stiffness of the finger joints.

Fractures of the Phalanges are usually caused by direct violence. The fracture may be transverse or comminuted when displacement is present it takes the form of anterior angulation. When displacement is simply a crack without displacement no treatment is required and full movements of the finger should be allowed from the beginning. When displacement is present it should be corrected under anaesthesia and the finger immobilised by a malleable aluminium splint incorporated in a dorsal forearm slab. Irrespective of the state of union of the fracture the splint must be removed after three weeks and full finger movements must be practised. Union will proceed spontaneously and splintage is required only to prevent redisplacement in the early weeks. If a fractured finger is immobilised for longer than three weeks there is a grave danger of prolonged or permanent joint stiffness. For similar reasons the treatment of hand injuries by continuous elastic traction—recently much in vogue—is generally inadvisable.

**Injuries of the Joints of the Hand.**—Sprains of metacarpo-phalangeal and interphalangeal joints are common. The whole joint and its peri-articular structures are swollen and movements are limited. The chief feature of these sprains is their chronicity and three or four months often elapse before full painless movement is regained. The affected joint should be protected by strapping and voluntary movements encouraged.

**Dislocation of the Metacarpo-phalangeal Joints** is caused by forced hyperextension. The base of the first phalanx is displaced on to the back of the metacarpal and forms an obvious projection. The digit is held semiflexed and movements are limited and painful. Reduction should be attempted by pulling on the finger forwards extending at the same time and then pushing the phalanx forwards while extension is continued. Reduction is by no means easy. The glenoid ligament remains attached to the base of the phalanx and catches behind the neck of the metacarpal. In the case of the thumb the heads of the flexor brevis and the tendon of the flexor pollicis longus, which grip the head of the metacarpal further hinder reposition. When manipulation fails reduction by operation preferably through a postero-lateral incision is necessary.

**Dislocation of the Interphalangeal Joints** is relatively infrequent and the more distal phalanx is always displaced backwards. Reduction is easy. The joint should be protected with strapping for a week, after which active use of the finger should be encouraged.

pressure at these points while it is setting. The plaster should be retained for six weeks.



FIG 807

Fracture of neck of fifth metacarpal with typical displacement.

Another type of fracture of the thumb metacarpal usually due to direct violence is commonly seen in which the fracture is a transverse one of the proximal end of the shaft the carpo-metacarpal joint not being involved. Reduction is usually easy and stable and is maintained in plaster with the thumb extended and abducted and slightly opposed for three to four weeks.

Fractures of the other Metacarpals may follow direct or indirect violence. In the first case the fracture is transverse or comminuted and there is much bruising but little displacement. With indirect violence (blows on the knuckles) the line of fracture is often oblique and deformity is more common being one of shortening and angulation backwards. In either case there are pain and tenderness over the injured bone and if it is grasped by the knuckle abnormal mobility and increased pain will be noticed. When there is displacement the line of the knuckles will be irregular (Fig 807). In most cases displacement is slight and reduction is unnecessary. A little shortening or slight angulation does not

FIG 808

Plaster cast for fractured neck of fifth metacarpal. While the plaster is setting the phalanx is pressed backwards and the displacement is reduced. The plaster over the finger may be replaced by a strip of malleable aluminium incorporated in the plaster wrist-slab. (Watson-Jones.)

lead to noticeable disability and can be accepted. In such cases the only treatment necessary is to protect the bone from further injury.

# CHAPTER XLVI INJURIES OF THE LOWER LIMB AND OF THE SPINE INJURIES OF THE LOWER LIMB

## FRACTURES OF THE PELVIS

**F**RACTURES of the pelvis fall into two groups those which impair the integrity of the pelvic girdle and those which affect outlying portions. The first are serious injuries in themselves but the main importance of both groups lies in the liability to grave complications especially laceration of the bladder or urethra.

**Fractures of the Pelvic Girdle.**—The pelvis is formed by the two innominate bones and the sacrum is a strong ring of bone and ligament which transmit the weight of the trunk to the lower limbs and encloses the lower part of the abdominal cavity. Fracture is due to considerable violence such as motor accidents. Fracture is due or crushing forces. A break at one part of the ring is almost necessarily accompanied by one at the opposite part and fractures usually occur at the two weakest places the obturator foramen in front and the region of the sacro-iliac joint behind. In front the line of fracture passes through the horizontal ramus of the pubis at its outer end and the descending ramus at its lowest part. Behind the sacro-iliac joint itself is only occasionally separated but the typical fracture passes from the iliac crest 1 or 2 in laterally to enter the joint below less commonly it involves the ala and the first two foramina of the sacrum passing entering the lower part of the joint. There is usually little displacement but sometimes the side which is fractured behind is displaced upwards.

Fracture of the pelvis may be accompanied by damage to any of the pelvic viscera nerves or blood vessels but of these structures only the urethra and bladder are commonly injured. The urethra is torn in its membranous part by rupture of the triangular ligament. The base of the bladder which is comparatively fixed, may be injured by a similar mechanism or lacerated by fragments of bone. The fundus of the bladder if it is full at the time may be ruptured by the violence of the injury. The rectum vagina and pelvis blood vessels being less firmly attached are seldom involved and nerves also usually escape injury unless the line of fracture passes through the sacral foramina.

**Disasters of the Symphysis Pubis** may occur during childbirth or follow falls on the perineum. In the latter case injury to the urethra or base of the bladder is common. The pubes sometimes spring together after the violence has ceased so that no displacement remains.



**Mallet Finger** is caused by blows on the tip of the finger and is therefore common in wicket-keepers. The extensor tendon is torn from the base of the distal phalanx or less commonly a small chip of



FIG 509

Mallet finger showing fragment of bone from postero-articular aspect of terminal phalanx.

bone carrying the insertion of the tendon is detached (Fig 509). The terminal phalanx remains semi flexed and full voluntary extension is impossible.

If the injury is recent the finger should be immobilised for four weeks with the proximal interphalangeal joint flexed 90 degrees and the distal joint hyperextended to its limit. This is best done by a plaster (Fig 510) or by a malleable aluminium splint bent to the correct shape and fixed to the dorsum of the finger by bands of



FIG 510

Plaster for fracture of base of terminal phalanx and for mallet finger. (Farquharson.)

adhesive strapping. This simple treatment is successful in about two thirds of all recent cases. When the injury is of many weeks duration splintage is unlikely to succeed. In such a case either the disability must be accepted or operative treatment must be undertaken—either reattachment of the torn tendon or arthrodesis of the terminal interphalangeal joint.

A. E. PORRITT  
J. CRAWFORD ADAMS

reduced easily is accompanied by crepitus and recurs after reduction the diagnosis is confirmed by X rays. A frequent complication is damage to the sciatic nerve by the sharp edges of the displaced fragment. In uncomplicated cases the limb should be rested in a Thomas's splint with weight traction for eight weeks. Thereafter exercises are practised in bed for a further four weeks before weight bearing is permitted. When a large bone fragment cannot be reduced or when the sciatic nerve is damaged operation is required.

The floor of the acetabulum can only be fractured by force transmitted through the femur either along its neck from falls on the trochanter or along the shaft. Depending on the degree of violence the socket may be splintered without displacement or the head of the femur may be driven into the pelvis—so-called *central dislocation of the hip*. Walking is impossible and all voluntary movements of the hip are limited. Pain is felt in the groin and is often referred along the distribution of the obturator nerve. Passive movements especially medial rotation are restricted. The leg is shortened the trochanter raised and nearer the midline than its fellow. On rectal examination a boggy swelling and occasionally crepitus will be felt on the side wall of the pelvis. An X ray will confirm the diagnosis.

Skeletal traction with the limb abducted is the most satisfactory method of obtaining reduction. The traction through a tibial tubercle pin, must be maintained for at least two months after which non-weight bearing exercises are carried out for a further month before walking is begun. When the acetabulum is severely comminuted it is impossible to restore a perfectly smooth articular surface and the later development of osteoarthritis is almost inevitable.

The Crest of the Ilium can be broken by direct violence. There is usually little displacement the attached muscles keeping the fragments in position and in any case only minor disability will follow deformity in this situation. It is usually sufficient to support the injured site with bandages or strapping for three weeks.

The Anterior Superior and Anterior Inferior Spines of the Ilium especially the latter are occasionally avulsed by muscular violence. The accident usually occurs in boys about the age of puberty and leads to localised pain at the site of fracture and limited extension of the hip joint. A good X ray will demonstrate the injury.

There is usually little separation and it is sufficient to keep the patient in bed for four weeks with the thigh flexed over a pillow when the spine is completely detached it may be fixed with a screw or bone peg.

The Ischium is broken by falls in the sitting position and blows on the tuberosity. There is usually little displacement. The chief symptom is pain in the buttock, increased by sitting movement of the limb and defecation. Rest in bed for four to six weeks is sufficient treatment but a prolonged period of pain and disability may ensue.

The Sacrum may be broken in its upper part in conjunction with fractures of the whole pelvis the line of fracture passing through the upper foramina. In this case involvement of the sacral plexus is common.

to indicate the injury which can therefore be recognised only by damage to the urethra and by pain localised to the symphysis when the iliac crests are compressed or movement is attempted.

The clinical diagnosis of fractured pelvis is difficult. Owing to the severity of the accident the patient is usually shocked and severe visceral injuries may distract attention from the fracture. The cardinal symptom is a sense of insecurity with unwillingness to move the legs or trunk. Pain is felt in the pelvis when movement is attempted and is increased by passive movements of the legs or compression of the iliac crests. Tenderness may be found over the fracture of the pubic ramus or near the sacro iliac joint and irregularity of contour may be noticed on palpation of the ischial and pubic rami from the perineum or through the vagina or rectum. There is however no gross deformity unless one side of the pelvis is displaced upwards. In this case the measurement from the umbilicus to the anterior superior spine is decreased on the affected side but other measurements such as Nélaton's line and Bryant's triangle are unaltered. In every case injury to the urethra and bladder should be suspected until it has been excluded and the patient should be warned not to micturate. When the urethra is torn blood trickles from the meatus and a swelling appears in the perineum. If the patient attempts to pass urine none appears at the meatus, but urine extravasates into the perineum. When the bladder is torn, urine cannot be passed but no blood appears. If the rupture is intraperitoneal, the abdomen soon becomes distended. A catheter should always be passed. When the urethra is torn, the catheter is arrested in the perineum and a few drops of blood may be withdrawn. When the bladder is ruptured the catheter passes easily but no urine or at most a few drachms of blood-stained fluid, is obtained.

*Treatment of Fractured Pelvis*—The treatment of accompanying visceral lesions (pp. 807 and 835) is a matter of prime importance and should be dealt with as soon as possible after the injury due allowance being made for allaying shock which is often severe in these cases. In most fractures the displacement is slight and prognosis is little altered by preliminary investigation and treatment of injuries to neighbouring soft parts. Reduction is as a rule unnecessary but occasionally gentle manipulation or a short period of leg traction may effect a definite improvement in position. The majority of cases simply require careful nursing in bed—preferably on a divided mattress—the pelvis being pulled together either by a firm binder adhesive strapping or if necessary a light plaster.

Rest is continued for a minimum of six weeks, although before the end of this time leg movements should be encouraged in the lying position. In all but the worst cases the patient can sit out of bed within two months from the date of injury and should start walking with the aid of crutches. As a rule reasonable walking or return to work is not possible under three months.

*The Acetabulum is fractured by indirect violence*

The upper and back part of the rim is often broken in dislocation of the hip. Such an injury may be suspected when the dislocation is

femur is forced backwards after leaving the joint it may pass above or rupture the tendon of the obturator internus and come to lie over and behind the acetabulum when the dislocation is called gluteal or it may rest below the intact tendon immediately behind the acetabulum when it is called sciatic. In posterior dislocations the leg is flexed adducted and medially rotated the sole of the affected side resting on the dorsum of the sound foot the knee above the sound knee (Fig 511). Real shortening of 1 to  $1\frac{1}{2}$  in is present and apparent shortening in excess of this. The greater trochanter is raised Scarpa's triangle feels empty and the femoral gluteal muscles. All movements are very restricted. There is always considerable pain and shock and there may be evidence of pressure on the sciatic nerve. There is less shortening and inversion in a sciatic than in a gluteal dislocation.

**Anterior Dislocations.**—(a) Obturator (b) pubic. The head of the femur passing forwards may remain at the obturator foramen (obturator dislocation) or come out to rest against the horizontal pubic ramus (pubic dislocation). In anterior dislocations the limb is flexed adducted and rotated laterally. There is apparent lengthening. The femoral head can be felt in Scarpa's triangle and the femoral vessels are displaced medially. Pain may be referred along the distribution of the obturator or femoral nerve.

**Reduction** should be carried out immediately under general anaesthesia, preferably supplemented by a relaxant drug. The patient is placed on his back on a low couch or on the floor and an assistant steadies the pelvis. The head of the femur is in each case made to retrace its course to the lowest part of the joint. In posterior dislocations the thigh is first fully flexed adducted and medially rotated relaxing the Y-shaped ligament. The surgeon then presses firmly downwards on the flexed knee bringing the head below the acetabulum. He then rotates the thigh outwards and finally extends it. In anterior dislocations the thigh is first abducted and rotated laterally then pressed downwards in this position rotated inwards.

FIG. 511  
Traumatic dislocation of the hip joint with typical adduction, medial rotation deformity and shortening. (Watson-Jones.)

while pressure is maintained and finally circumducted inwards and extended. In either case the reduction will occur with an audible snap during the movements of circumduction and extension.

After reduction the leg should be immobilised in a plaster spica for six weeks in a neutral position apart from slight abduction before weight bearing is allowed. When there is also a marginal fracture of the acetabulum traction should be used for four weeks before the plaster spica is applied.

## FRACTURES OF THE FEMUR

### THE UPPER END

Fractures of the Head of the Femur are rare and are usually seen as complications of dislocation of the hip. The head may be indented



FIG. 512

Separation of the upper femoral epiphysis.

or fissured but the displacement is usually so slight that the injury can only be recognised with certainty by X rays. Weight traction in a Thomas's splint is applied for eight weeks, but daily movements of the joint must be practised. Osteoarthritis is an almost unavoidable sequel.

**Separation of the Upper Femoral Epiphysis (Adolescent Coxa Vara)** is a common injury between the ages of 10 and 15 years. It is fully described on page 1188.

**Fractures of the Neck of the Femur (Intracapsular Fractures)** are typically seen in the aged and may follow apparently trivial accidents such as tripping over a carpet. The line of fracture is irregularly transverse through the narrowest part of the neck (Fig. 513). The

amount of separation varies. The deeper reflected fibres of the capsule pass inwards on the front of the neck from the intertrochanteric line towards the head and form strong fibrous bands which may retain some connection between the fragments and prevent displacement. Occasionally the distal fragment is impacted into the head. More commonly there is complete separation and in this case the distal part of the neck is displaced upwards by the force of the accident and the

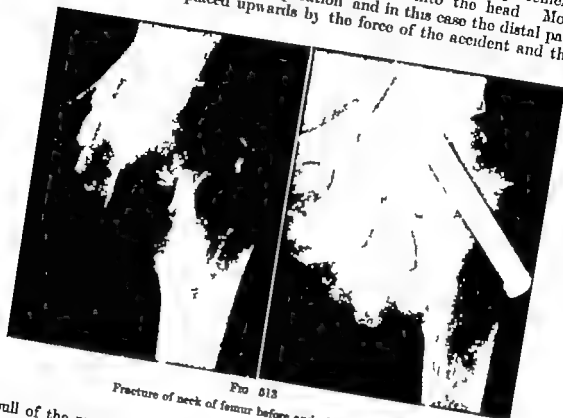

FIG 513  
Fracture of neck of femur before and after nailing

pull of the muscles and rotated outwards by the weight of the limb as the patient lies in bed.

In the rare cases in which the fragments are impacted the clinical signs of fracture are few and diagnosis may be almost impossible without X rays. Pain is minimal and the patient is sometimes able to walk. On examination there is little or no shortening or other deformity and the condition may be thought to be one of osteoarthritis aggravated by injury. In osteoarthritis however there is usually a long history and obvious wasting of the thigh muscles.

In the usual unimpacted type of fracture the patient is helpless unable to walk or move the limb and may be considerably shocked. Pain is felt in the groin and upper thigh and bruising appears further laterally but this is late in appearance and of moderate degree. The limb lies fully everted. Shortening is usually obvious and on measurement may be from  $\frac{1}{2}$  to 2 in. The trochanter is raised to the same extent and the iliotibial band is slack. On moving the limb crepitus is noticed and pain in the groin increased.

Union after fracture of the neck of the femur is always slow and non union is common. In most cases non union is due to impairment

of the blood supply of the proximal fragment. When the femoral neck is fractured the only remaining sources of blood supply to the femoral head are vessels in the ligamentum teres which are often small and the vessels within the soft tissues (capsular fibres and muscle attachments) that are reflected on to the head fragment. The higher up the neck the fracture occurs the fewer are these soft-tissue attachments and the more precarious is the blood supply of the femoral head. When the blood supply is inadequate the bone of the femoral head dies (avascular necrosis). The fracture fails to unite, the articular cartilage over the head degenerates and the bone becomes granular and slowly collapses.

In all unimpacted fractures of the femoral neck the best prospect of bony union is offered by immediate internal fixation of the fragments. After reduction of the deformity by manipulation and if necessary traction antero-posterior and lateral X ray examination is carried out and, if the position is satisfactory, a guide wire is inserted from a point on the lateral aspect of the shaft of the femur  $\frac{1}{2}$  in. below the lower margin of the greater trochanter up along the axis of the neck into the upper fragment. The satisfactory placing of this guide wire having been checked by X ray examination in the two planes a Smith Peterson nail is driven along the wire. The correct length of nail must be carefully calculated. Early movements of the hip are encouraged from the day after operation but weight-bearing is not permitted for three months and not until there is X ray evidence of union. The nail



FIG. 514

Smith Peterson nail showing also cross-section of the blades. (After H. Henderson.)



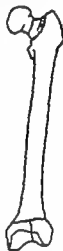

FIG. 515

Drawing of the femur showing the usual lines of fracture of the upper and lower ends.

is about  $\frac{1}{2}$  in in diameter and is three-flanged being Y-shaped in transverse section (Fig. 514) the narrow blades causing very little damage to the cancellous bone of the neck while fixing the fragments firmly.

In cases of non union, or when the nail cuts through the femoral head, further operative treatment is necessary. According to individual circumstances a choice should be made between (1) sub-trochanteric osteotomy with displacement of the shaft medially so that it lies immediately beneath the head (2) excision of the femoral head and replacement by a prosthesis fitted into the stump of the neck or (3) arthrodesis of the hip.

Fractures of the Neck of the Femur in Childhood are uncommon. They are caused by severe violence. Nailing is usually unnecessary for most of these fractures unite readily if the hip is immobilised in a plaster spica for eight weeks.

**Trochanteric Fractures** (Extracapsular Fractures of the Neck) are also commonest in the aged in whom they are easily caused by a fall. In younger patients trochanteric fractures are sustained only as a result of major violence such as a fall from a height on to the region of the greater trochanter. The fracture runs through the greater trochanter downwards and medially to emerge near the lesser



FIG 516  
Trochanteric fracture with typical deformity



FIG 517  
After internal fixation by nail plate

trochanter. It is often comminuted. Clinically the patient is shocked in great pain, and unable to use the limb. The trochanteric region is bruised and swollen. The limb lies in lateral rotation and is shortened by 1 to 2 in.

In trochanteric fractures in contrast to fractures of the neck of the femur the blood supply of the proximal fragment is assured for the base of the femoral neck has numerous soft-tissue attachments through which blood vessels are brought to the bone. Moreover the texture of the bone is spongy and the fractured surfaces are broad. For these reasons trochanteric fractures never fail to unite even if they are not treated at all. The aims of treatment therefore are to ensure that the fragments unite in satisfactory position and that the function of the muscles and joints of the limb are preserved. Treatment may be non-operative or operative. Non-operative treatment is by weight traction in a Thomas's splint until the fracture is united—usually about twelve weeks. Muscle exercises are encouraged from the beginning and active knee movements are begun after four weeks. Operative treatment is by internal fixation by a nail plate (Fig 517).



The nail plate is inserted through a short lateral incision. A guide-wire is first inserted centrally in the femoral neck as in the Smith Petersen nailing operation for fractured femoral neck. When the position of the wire has been checked radiographically the nail part of the nail plate is driven home over it and the plate part is secured to the femoral shaft with screws (Fig 517). After operation the patient is allowed free in bed. Sitting in a chair is allowed after two weeks and walking may often be permitted after four weeks.

The choice between non-operative and operative treatment depends upon the age of the patient and the nature of the fracture. The greater mobility and earlier resumption of walking permitted by nail plate fixation are important advantages in very old patients who do not tolerate prolonged recumbency well. But in younger patients there is no particular advantage in operative treatment except that the time in hospital may be reduced. In occasional cases the fracture is so comminuted that the fragments cannot be held together satisfactorily with a nail plate and weight-traction in a Thomas's splint is then the treatment of choice.

Fractures of the Lesser Trochanter are due to muscular violence and are often seen as a complication of extracapsular and inter trochanteric fractures.

### THE SHAFT

Fractures of the Shaft of the femur may occur at any level and may be caused by direct or indirect violence. Fractures due to direct violence are usually transverse but may be comminuted. Those due to indirect violence are oblique or spiral and usually angle. The displacement depends to some extent upon the direction of the force causing the fracture. In all cases there is a tendency for the lower fragment to be drawn up by muscle spasm causing shortening and to be rotated outwards by the weight of the leg. At the upper end the proximal fragment is flexed, abducted and rotated outwards by the muscles inserted into the trochanters. At the lower end the distal fragment is tilted backwards by the origins of the gastrocnemius.

The patient is helpless and often shocked. Shortening, abnormal mobility and crepitus are usually apparent and make the diagnosis of fracture easy, but the deep situation of the bone and the swelling which is usually extensive and appears early render an exact recognition of the site of fracture and of the displacement difficult. An X ray is required to establish these facts.

*Treatment*—All fractures of the femoral shaft are accompanied by varying degrees of shock which should always receive suitable treatment before more radical measures are attempted. During this stage and as a first aid method the injured limb should be fixed by simple traction (e.g. a clove hitch around the boot) in a Thomas's knee splint. This is preferable to a long Liston splint which does not allow traction.

The standard method of treatment of fractures of the femoral shaft is to reduce them by traction and manipulation and to maintain reduction by continuous weight traction in a Thomas's or other

suitable splint. In exceptional cases operative reduction and internal fixation are required.

**Uppermost Third.**—The situation here is governed by the fact that it is impossible to control the small upper fragment which is flexed by the iliopectus and rotated laterally and abducted by the gluteus medius and obturator internus. Hence reduction requires the bringing of the large lower fragment—the rest of the limb—into line with this displaced upper fragment. Immobilisation alone is not sufficient as the upper fragment is very liable to become redisplaced unless continuous traction is also applied. Traction is applied with the limb in a Thomas's splint which is suspended from the overhead beam in wide abduction and moderate flexion so that the shaft is brought into line with the short upper fragment.

**Lowest Third.**—In these fractures there is a large upper fragment and a small relatively uncontrollable lower fragment usually flexed by the heads of gastrocnemius—sometimes to the extent of producing pressure on or actual damage to the popliteal vessels. Reduction consists in aligning the lower small fragment with the main part of the femoral shaft by manipulation which is often aided by moderate flexion of the knee. The position is maintained by fixing the limb on a Thomas's knee splint or a Braun's splint (fig. 518) traction being maintained either by strapping or by a pin or wire through the tibial tubercle. In either splint the knee is held flexed to a position that is found to give the most satisfactory alignment of the fragments. The foot is supported at a right angle and the lower end of the bed is raised.

**Middle Third.**—Here treatment depends upon the type of fracture and the displacement. Direct violence usually produces transverse fractures with or without displacement. In the former case overlap and shortening occur in the latter only angulation deformity is possible. Indirect violence is responsible for the common oblique or spiral fractures in which both overlap and angulation may occur and in which the sharp ends of the fragments tend to become entangled in surrounding muscle fibres.

Transverse fractures without displacement require no reduction, the limb being fixed by strapping traction in a straight Thomas's knee splint and suitable pads or slings applied to the side bars of this to correct any angulation deformity.

Displaced fractures with overlap may in a few cases be reduced manually if seen early or if they occur in weakly or poorly muscled patients. In this case they are treated as above. In most cases however mechanical traction is necessary to achieve satisfactory reduction. Traction may be applied either through skin strapping or through a Steinmann pin or Kirschner wire in the tibial tubercle. In either case counter traction must be provided by raising the foot of the bed or by applying an upward pull on the Thomas's splint with cord, pulley and weight. Foot-drop must be prevented by the addition of a suitable foot-piece to the splint or by fixing the sole of the foot via a short strip of strapping and a cord to a small weight of about 1 lb from a pulley on the overhead beam.

Once reduction and immobilisation are obtained every effort must

be made to maintain function in the rest of the limb. The knee joint must be held in a slightly flexed position and must never be allowed to become hyperextended. Foot, ankle and when possible knee movements should be encouraged and active exercises for the quadriceps *in situ* in the splint will help to prevent the marked muscle-wasting which often accompanies these fractures. Traction or immobilisation should be maintained for twelve to fourteen weeks, after which if clinical and radiological union are satisfactory the patient is allowed

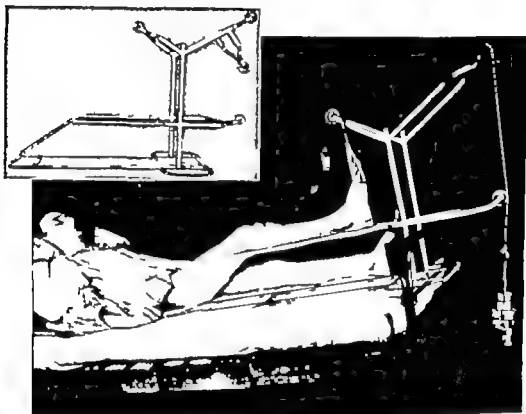

FIG. 518

Böhler Braun splint with tibial skeletal traction for supracondylar fracture of femur. The angle of the splint must be behind the fracture, not behind the knee. An alternative lower line of traction is sometimes necessary in supracondylar fractures and can be secured by the four-pulley splint (inset). (Watson-Jones)

to lie free in bed for a further two weeks before walking is resumed. Further strenuous rehabilitation by active exercises and joint movements is continued for many weeks.

*Operative treatment* is required when acceptable reduction cannot be achieved or maintained by traction, manipulation and splintage. Operation necessarily favours the formation of adhesions between quadriceps muscle and bone and consequently tends to impair knee movement. Therefore it should never be undertaken lightly but only when other methods have failed. The femur is exposed through a lateral or antero-lateral incision and the fracture is reduced under direct vision. Internal fixation is effected either by a plate held by

screws or preferably by a long intra medullary (Kuntscher) nail driven down the centre of the femur through a separate incision over the tip of the greater trochanter. If rigid fixation is secured the patient is allowed to lie free in bed after the operation without splintage otherwise the limb may be supported in a Thomas's splint. Active muscle exercises and knee movements are begun immediately.

**Fractures of the Femoral Shaft in Children** are comparatively common. They are due to the same causes as those of adults and present similar clinical features but partial fractures without displacement are more often seen.

In new born infants fractures of the shaft of the femur produced during delivery are best treated by being left alone. The recommended method of fixing the thigh by flexing it fully on to the baby's abdomen is not necessary. In this type of fracture it is astonishing how the most marked displacement is corrected automatically within a week or two and how rapidly union occurs.

In children under five the gallows method of Bryant gives excellent results and has obvious advantages for nursing purposes over any kind of splint. Adhesive strapping is applied to both legs from groin to ankle and cords from the strapping are tied to a bar fixed transversely above the frame of the cot at such a height that the buttocks are just lifted clear of the mattress. In these young children union occurs rapidly (four or six weeks). Thereafter the child may be allowed to walk as soon as he shows any inclination to do so.

In older children the methods advocated for adults are preferable. Skin traction is well tolerated. When the fracture is a partial one a fissured fracture without displacement or one of the greenstick variety a plaster spica is recommended.

### THE LOWER END

Fractures of the lower end of the femur are caused by direct violence. The line of fracture is either transverse just above the condyles or T-shaped with a vertical fracture running from the transverse one into the intercondylar notch (Fig 515). The upper fragment is usually displaced forwards and engaged in the fibres of the quadriceps. The lower fragment is tilted backwards by the gastrocnemius. In T-shaped fractures the shaft may be driven between the condyles separating them widely.

The region of the fracture is swollen and the knee joint is distended with blood or synovial fluid. Abnormal mobility and crepitus are apparent when the limb is handled. Shortening of from  $\frac{1}{2}$  to 1 in. can be made out and in T-shaped fractures the condylar width is increased. The lower end of the shaft can be felt above the swelling and the tilted lower fragment may be palpable in the popliteal space but swelling usually prevents its recognition. These fractures are often complicated by injury to the popliteal artery which lies close to the bone and may be torn or bruised by a sharp fragment. In some cases the dorsalis pedis and posterior tibial pulses are lost and the circulation in the foot is obviously

*Reduction of transverse or T-shaped supracondylar fractures* should be carried out at the earliest moment in order to relieve possible pressure on the popliteal vessels. Direct control of the lower fragment is obtained by skeletal traction. This is applied from a pin through the tibial tubercle. The knee is flexed to 45 degrees and a Braun's splint is used. Fifteen to 20 lbs traction is used initially, but must be reduced after reduction has been effected. If there is still separation of the condyles after general alignment is restored they are forced together by manual pressure or by a screw clamp the jaws of which are padded with felt. These fractures usually unite in from eight to twelve weeks and after union is radiographically complete active movements of the knee are started.

T-shaped fractures which cannot be brought into satisfactory position by manipulation must be replaced by open operation through a lateral incision.

Fractures of one condyle may be caused by direct violence or by strains of abduction or adduction applied to the leg. When there is no separation the limb is fixed in a plaster case with the leg forced towards the opposite side from the injured condyle. The case is retained for eight weeks but can be hinged to allow gentle knee movements within three to four weeks. If there is separation the condyle should be replaced by operation if the displacement cannot be reduced by traction and manipulation. In fractures complicated by damage to the popliteal artery urgent operation is essential. The injured vessel is explored through a long incision and the nature of the damage is determined. Constriction from spasm alone can usually be relieved by wiping the adventitia with a solution of papaverine. But if the artery is divided or torn the only hope of averting a major vascular catastrophe and preserving a healthy foot lies in restoring the continuity of the artery by excising the damaged section and bridging the defect with an artery graft or if this is not available by a vein graft.

*Separation of the Lower Femoral Epiphysis* is usually due to forced hyperextension of the knee in patients under the age of 20 years. The epiphysis is displaced forwards the patella forming a prominence in front while the end of the shaft projects into the popliteal space. Displacement may however occur in any direction depending on the nature of the violence e.g. in forcible correction of knock knee, when the femur has been insufficiently divided with the osteotome the epiphysis may be displaced outwards. If completely separated it is rotated backwards by the gastrocnemius. Replacement should be attempted by manipulation under anaesthesia or by the method recommended for supracondylar fracture. Operative reposition is seldom necessary.

## THE PATELLA

Fractures of the patella are of two distinct types those caused by a sudden muscular contraction and those caused by direct violence.

*Fractures due to Muscular Contraction* are usually the result of a stumble the full power of the quadriceps being suddenly exerted on the patella while the knee is flexed. The quadriceps tendon or patellar

tendon may in some instances be torn but in the great majority the patella itself suffers being snapped across the convexity of the lower end of the femur. The line of fracture is single and transverse generally about the middle of the bone but sometimes nearer the upper or more commonly the lower end (Fig 519). The quadriceps tendon is ruptured laterally on either side of the patella. The separation may be negligible only a linear crack marking the fracture but in a typical case the muscular pull continuing after the actual fracture pulls the fragments apart a gap of from  $\frac{1}{2}$  to 2 in separates the two parts the torn fringes of the quadriceps aponeurosis hang over the broken edges and the lateral parts of the capsule are torn. The joint cavity becomes distended with blood and synovial fluid.

The patient is unable to walk or extend the leg. The knee is swollen and the gap between the fragments may be felt through the skin.

In those cases in which there is no separation of fragments the knee is immobilised in full extension in plaster for four weeks.

In the more common type of case in which the fragments are separated operation is required. The patella and the quadriceps expansion are exposed by a horse shoe incision. The fragments are brought into perfect apposition and held securely together preferably by screws. The quadriceps fibres at the sides of the patella are sutured with catgut. The knee is immobilised in plaster for



FIG. 519

Fracture of the patella.

four weeks after which active exercises are encouraged. If the patellar fragments cannot be replaced together in perfect position or if the fracture is comminuted it is better to excise the whole patella and to suture the quadriceps expansion securely with catgut.

Fractures from Direct Violence are the result of blows or falls on the patella. The bone is fissured in an irregular manner but unless the patient has attempted to walk after the injury there is usually little separation and the capsule is not torn. The knee joint is distended with fluid, but contains little blood.

If the fracture is no more than a crack, immobilisation in plaster for four weeks is sufficient treatment. But when there is much comminution the correct treatment is to excise the patella reconstituting the quadriceps tendon with strong catgut sutures. The knee is immobilised in plaster for four weeks after which knee exercises are practised in bed. Walking is permitted after six weeks. The results of excision of the patella are good and little if any functional disat.

remains. In cases where one of the two fragments is small excision of this fragment followed by reconstitution of the quadriceps tendon is all that is necessary. Compound fractures call for excision of the patella.

### INJURIES OF THE KNEE JOINT

**Contusions.**—Owing to the size of the knee joint bruises involving articular cartilage or synovial membrane which may lead to considerable effusion of fluid are not necessarily accompanied by damage to the capsule. In the absence of such damage rest is unwise. The joint should be strapped or firmly bound with a crepe bandage to promote absorption of fluid and active use of the limb encouraged from the start. Massage and quadriceps exercises will hasten recovery.

**Sprains** are usually the result of indirect violence movements of rotation or of abduction or adduction beyond the normal range of the joint. Fibres of the capsule are torn to varying degrees, or separated with a flake of bone at their point of attachment and the synovial membrane is inevitably injured at the same time. Sprains are characterised by effusion into the joint, pain on movements which stretch the torn ligament and tenderness at the point of injury.

Forcible abduction of the leg is the form of indirect violence to which the knee is most often subjected and injury to the medial ligament, therefore the most common form of sprain. Abduction may be due to falls or slips, or to blows on the outer side of the knee while it is bearing weight. There is a sudden severe pain at the medial side of the joint and the patient while able to put his foot to the ground can walk only with pain and difficulty. Swelling appears within a few minutes and increases slowly. The knee cannot be fully extended but this limitation only involves the last 20 degrees or so of extension and the movement is arrested not by a sudden block but by pain and muscle spasm. On examination swelling of the joint is apparent and bruising may be seen on its inner side. A point of tenderness will be found over the medial ligament, most commonly at its femoral attachment. This accurate localisation of the tenderness is an important point in the distinction of a sprain from a torn medial cartilage which causes tenderness half way between the patella and the medial ligament. It must however be borne in mind that the medial cartilage is often damaged at the same time as the ligament. A gap may be felt in the course of the ligament on abducting the knee pain is increased and laxity of the joint may be demonstrated.

The treatment of a torn medial ligament is necessarily a compromise between the need for securing sound repair in the ligament and the desire to assist absorption of fluid and maintain the tone of the muscles. The measures to be adopted will depend upon the severity of the ligamentous damage since unsound repair will leave a permanently weak knee. If the ligament appears to be torn across the limb is fixed in a plaster cast from the groin to the ankle with the knee flexed 20 degrees and adducted as much as possible. Quadriceps exercises are ordered from the start and walking is allowed after a week. After

eight weeks the plaster is removed but a shoe raised  $\frac{1}{2}$  in on the inner side of the heel is worn for three months and quadriceps exercises and massage are continued till full functional control of the joint has been regained. The provision of a knee cage should be confined to those cases where a marked lateral rock still exists after prolonged quadriceps rehabilitation. In some cases where the periosteal attachment to the femoral condyle has been separated ossification occurs and this has been called Pollegriini-Stieda's disease—traumatic ossification following a medial ligament injury. In less severe injuries the joint may be strapped over a small felt pad at the site of injury and walking on a wedged shoe commenced after a week.

**Dislocation of the Knee.**—This injury can occur only when the medial and lateral ligaments and both cruciate ligaments have been torn and it is therefore due to gross violence. The displacement of the tibia on the femur may be lateral anterior or posterior the direction depending on that of the violence. Lateral dislocations are more common but anterior and posterior ones are more serious because there is a greater risk of damage to the popliteal vessels. There are great pain considerable swelling and inability to walk. The diagnosis is usually obvious but it is difficult to exclude a concomitant fracture.

The reduction of a dislocation of the knee is easy and it should be performed at once. The limb should be fixed in a position 5 degrees short of full extension in a close-fitting plaster case extending up to the groin and including the foot. Quadriceps exercises may be started at once and walking may be allowed after the fourth week, but the plaster should be retained for three months. Thereafter intensive exercises to redevelop the quadriceps muscle and restore knee movement must be practised.

**Dislocation of the Patella** seldom occurs in a normal joint there usually being some knock knee deformity or laxity of ligaments from previous injury or disease. Dislocation may be caused by direct violence or in the case of faulty alignment by the sudden pull of the quadriceps while the knee is flexed. The displacement is nearly always outwards. Dislocation is accompanied by considerable pain and the knee is fixed in the flexed position. The patella can be seen and felt in its abnormal situation and after straightening the knee can usually be pushed into place without difficulty.

**HABITUAL DISLOCATION** of the patella is seen in women. The first dislocation occurs in knock kneed girls at about the age of puberty and is due to injury or some sudden strain. Thereafter displacement recurs with lessening provocation and increasing frequency and may happen almost daily. In most cases operation is advisable. Any pronounced degree of knock knee should be corrected as a preliminary measure. The most successful method of curing recurrent dislocation is by transplanting the tubercle of the tibia and the patellar tendon to the inner side of the tibial crest. Laxity of the inner side of the capsule may be taken up at the same time. Alternatively the patella may be excised and the quadriceps strongly reconstituted.



### INTERNAL DERANGEMENTS OF THE KNEE

The term *internal derangements* embraces a group of injuries to the knee usually due to twisting or abduction strains in which damage to internal structures predominates. Some lesion of the capsule or more especially of the medial ligament almost necessarily accompanies the intra articular one.

**Nipping of a Synovial Fringe**—In sudden unguarded movements of the knee folds of synovial membrane may be drawn between the articular surfaces and nipped when these latter come into apposition. Synovial thickening or laxity of ligaments from previous injury or disease predispose to the accident.

Upon examination after a recent injury the joint is found distended with fluid. Full extension is impossible but the limitation is indefinite within about 10 degrees of the full range this being in sharp contrast to the firm block to extension at 20 or 30 degrees flexion which is found when the medial semilunar cartilage is engaged between the joint surfaces. A point of tenderness is often found over the pad of fat just to the inner side of the patellar tendon. In injury to the medial ligament the tender point is on the inner side of the joint midway between front and back and in damage to the cartilage it is half way between these places.

It is not always possible in the early stages to distinguish with certainty between a nipped synovial fringe and a torn semilunar cartilage. But the diagnosis will usually become clear if the patient's progress is observed for several weeks or months. Treatment should be by firm bandaging and by active quadriceps and knee exercises. If full function is not restored within four weeks the possibility of a torn cartilage should be suspected.

### INJURIES OF THE SEMILUNAR CARTILAGES

The semilunar cartilages (menisci) of the knee joint are crescentic structures lying on the upper surface of the tibial tuberosities. The medial cartilage is C-shaped broader behind than in front. It is firmly attached to the capsule of the joint posteriorly and medially especially to the medial ligament but the narrow anterior horn is only anchored by its tip to the transverse ligament, and behind this possesses considerable mobility. The lateral cartilage forms three-quarters of a circle, and is broad throughout. Its two horns are attached close to each other in front and behind the tibial spine, and its periphery is only loosely connected to the capsule, being separated from the lateral ligament by the tendon of the popliteus. Both cartilages are wedge-shaped in section, and serve as washers which convert the flat upper surfaces of the tibial tuberosities, to which they are attached by the coronary ligaments into saucer-shaped hollows in which the femoral condyles move. Thus the cartilages form part of the tibial articular surface but they can glide on the tibia to some extent with movements of the femur. There are chiefly hinge movements but some rotation takes place during which the medial condyle moves round an axis formed by the lateral one. The lateral cartilage is thus exposed to hinge and rotary movements only while the medial is also called upon

to follow antero posterior gliding movements. This together with the inward inclination of the femur and the greater liability for force to be applied to the outer side of the knee has been held to account for the greater frequency of injuries to the medial cartilage which exceed those of the lateral in the proportion of 9 to 1.

The Medial Semilunar Cartilage is damaged by being crushed between the medial condyle of the femur and the underlying tibia having immediately prior to this been drawn between them. The cartilage may be brought into this vulnerable position either in movements of abduction when the inner side of the joint is opened up and the cartilage moves into the space thus formed or in movements of forced medial rotation of the femur up the tibia when the mid point of the cartilage is pulled backwards by its attachment to the medial ligament and the anterior half is straightened across the front of the joint. In most cases the causative injury is a combined movement of abduction and medial rotation with the knee slightly flexed as in a drive at golf or a sudden turning movement in football. The knee is straightened in the position of strain and the cartilage is sheared between the articular surfaces. The cartilage injury may be a longitudinal split in which the central portion is displaced towards the intercondylar space (bucket handle type) there may be separation of the peripheral attachment or there may be tears of the central free margin or of the anterior or posterior horn. The more the knee is flexed at the time of the injury the more posterior is the lesion in the cartilage.

The patient is usually adult. During a sudden turning movement he feels a sharp pain on the inner side of the knee which lets him down. On attempting to move he finds he cannot straighten the leg the last 30 degrees (locking) and is usually unable to walk. After several hours the joint becomes distended with synovial fluid. After a variable period and as the result either of manipulation or some sudden movement the leg can again be extended fully. The freeing of the joint is sometimes as sudden as the locking and is accompanied by the sensation of something clicking or slipping into place on its inner side. The effusion subsides and the knee recovers.

If a patient is first seen with the knee locked an attempt should be made to replace the cartilage by manipulation. The medial side of the joint is first opened up to free the cartilage by flexing the knee and abducting the tibia on the femur. In this position the tibia is rotated medially to its fullest extent and the knee is then straightened. It is more usual for the case to be seen after spontaneous reduction of the locking and the diagnosis depends in the main upon the history. Locking however is not an essential clinical feature for some types of cartilage injury do not give rise to locking but do cause attacks of giving way and insecurity of the joint. The points to which importance must be attached are that the movement causing the accident was one of abduction or medial rotation and of some violence that locking was immediate and complete in a position of at least 30 degrees flexion that synovial effusion followed the accident and that a tender point is found about midway between the patellar tendon and the medial

ligament Persistent wasting of the quadriceps muscle is always an important corroborative sign

It is doubtful whether a torn semilunar cartilage ever heals sufficiently to prevent its giving rise to further trouble Therefore once the diagnosis has been made with confidence the correct treatment is to excise the cartilage In many cases however the diagnosis cannot be established after the first injury and observation over a period of several weeks or months is required When the diagnosis is in doubt initial treatment should be by firm bandaging and by active quadriceps and knee exercises If the cartilage is in fact torn further attacks of trouble will occur sooner or later These are brought about by strains similar to those causing the original injury but occur more easily sometimes appearing on any unguarded movement In each case there is typical locking or giving way of the knee with antero medial pain and subsequent effusion These recurrent symptoms strongly support the diagnosis of torn cartilage and justify operation

**Injuries of the Lateral Semilunar Cartilage** are less common They are caused by strains of adduction combined in most cases with rotation and present a similar history and physical signs to those outlined above The pain is usually localised less accurately and may be referred to the back of the joint The treatment is similar to that for lesions of the medial cartilage

**Rupture of Cruciate Ligaments.**—The cruciate ligaments, either both or the anterior alone may be torn (usually incompletely) by violent twisting movements in which the medial ligament is almost necessarily damaged at the same time The immediate symptoms are those of a severe sprain—pain in the joint effusion and inability to walk later when the pain becomes less and the fluid subsides instability of the joint will be noticed On examination the characteristic feature is an increase in the antero posterior movements of the femur on the tibia The knee should be flexed to a right angle and in this position the tibia is pulled forwards and pushed backwards an increase of forward movement indicates injury to the anterior and of backward movement to the posterior ligament Some antero-posterior movement is possible in the normal knee and the sound side should be examined for comparison An X ray may show that a flake of bone in front of the tibial spine has been torn from the tibia with the attachment of the anterior ligament

When rupture of the anterior cruciate ligament is recognised at an early stage the limb should be immobilised in a plaster case for three months with the knee flexed 20 degrees Injury of the posterior cruciate ligament is treated by immobilisation in full extension with the head of the tibia pulled well forwards Injury of both cruciate ligaments demands similar immobilisation but in a position of semi flexion In a long-standing case with excessive movement useful function can usually be restored by redeveloping the wasted muscles, especially the quadriceps which is a most effective stabiliser of the knee If a powerful quadriceps is maintained the disability from rupture of a cruciate ligament is often surprisingly slight Operations



crushed into innumerable tiny fragments which cannot be replaced accurately in position even by operation. Unless the displacement is severe attention should therefore be directed to the restoration of joint and muscle function rather than to vain attempts to restore the articular surface to its normal shape. The limb is rested in a split plaster extending from groin to malleoli the plaster being removed at frequent intervals each day for quadriceps exercises and active extension and flexion movements of the knee. Walking without plaster is allowed after eight weeks. There is no risk of increasing the displacement by this early resumption of activity and movement and surprisingly good function is usually restored.

If displacement of a condyle is marked—and especially if it is displaced as a whole rather than comminuted—operative reposition and fixation of the fragments with a screw should be undertaken. After operation the limb is immobilised in plaster for four weeks. Thereafter active exercises are encouraged but full weight bearing should be avoided for three months.

Fractures of the Tubercle are due to muscular violence and are only seen before the epiphysis has joined. In boys around the age of puberty partial separation of the tongue-like prolongation of the epiphysis which carries the tubercle is comparatively common, and has received the name of Osgood-Schlatter's disease. This partial separation is due to repeated jerks upon the patellar tendon such as occur in school games, rather than one single strain. Swelling and tenderness are found over the tubercle and pain is produced by contraction of the quadriceps and by kneeling. In mild cases it is sufficient to prohibit games until the symptoms have disappeared in severe ones the quadriceps should be protected for six to eight weeks by a plaster case.

In adolescents the tubercle may be completely detached by a single muscular jerk of the type that would produce fracture of the patella in an adult. The fragment should be fixed in place by strong catgut sutures.

Detachment of the Upper Tibial Epiphysis bearing the tubercle is a rare accident usually due to indirect violence and seen between the ages of 6 and 12 years. The epiphysis may be displaced forwards, laterally or backwards on the shaft in the last case the process for the tubercle is necessarily fractured. Replacement can be carried out under anaesthesia without great difficulty. A long plaster case must be applied and retained for eight weeks but it may be bisected after the third week for the practice of knee movements.

Fractures of the Shaft of the tibia alone are less common than combined fractures of the tibia and fibula. They are usually caused by direct violence. The fracture is transverse or comminuted and may involve the shaft at any level. In children such fractures are more frequently oblique or spiral. The fibula serves to maintain alignment so that there is commonly little displacement beyond some angulation.

The general line of the leg should be restored to that of its fellow and a plaster case applied from groin to metatarsal heads, the knee being slightly flexed and the ankle held at 90 degrees. Immobilisation

must be continued until the fracture is soundly united—usually at least twelve weeks in adults. A walking heel described under fractures of the tibia and fibula may be added after the third week.

### FRACTURES OF THE FIBULA

The shaft and upper end of the fibula may be broken by blows on the outer side of the leg. The line of fracture is usually transverse and the separation negligible. Twisting forces applied to the foot may also break the fibula in a spiral manner at its weakest point—the upper third of the shaft.

The disability caused by a fracture of the shaft of the fibula is not great and walking though painful is possible. The diagnosis is usually made by the discovery of bruising and persistent pain at one point in the line of the bone and by tenderness at this point when the fibula is sprung by pressure at some distant point. In fractures near the neck the lateral popliteal nerve may be injured at the time by the agent causing the fracture. There are no forces tending to cause displacement and with rest strapping and, later exercises complete recovery of function can be expected.

### FRACTURES OF THE TIBIA AND FIBULA

Fractures of the tibia and fibula together due both to direct and indirect violence are among the commonest encountered in practice.

In fractures from *direct violence* both bones are broken at the same level. When the violence is moderate the line of fracture is transverse or comminuted to some extent. The displacement is variable and depends on the nature of the injury but is not usually great with comminution however there is a tendency for small portions of tibia to be detached and rotated between the main fragments. Many of these fractures are compound. In those due to severe violence such as motor accidents the soft tissues are often severely lacerated and soiled and the bones comminuted.

Fractures from *indirect violence* are usually the result of falls on the feet or twisting strains while the leg is bearing full weight. The level of fracture is almost constant each bone breaking at its weakest point—the tibia at the junction of the middle and lower thirds the fibula in its upper half. The line of fracture in each is oblique or spiral reaching its lowest level in front and to the inner side (Fig. 520). Since the force continues to act after fracture there is usually displacement the leg being shortened and the upper fragment overriding the lower on its inner side. Indirect fractures are often compound the sharp part of the upper tibial fragment making a punctured hole in the skin.

The diagnosis of fracture of the tibia and fibula is usually obvious all the classical signs of fracture being present. Swelling especially in simple fractures may reach an extreme degree even endangering the vascular supply of the limb.

*Treatment* will depend upon the nature of the fracture and the displacement. Fractures without displacement (usually transverse) which can be brought into good position by manipulation and are reasonably secure after reduction should be immobilized in a plaster case applied over a layer of stockinet or wool. If there is much swelling it is advisable to split the plaster throughout its length and to apply a new plaster when the swelling has subsided. The plaster must extend to the upper part of the thigh with the knee in 10 degrees of flexion. The foot is held at a right angle and the plaster must support the plantar aspect of the toes. After three weeks walking in the plaster should be encouraged. For this purpose a walking heel of plaster, wood or rubber is applied beneath the sole of the plaster. After twelve weeks the plaster is removed for clinical and radiographic tests of union. If union is satisfactory the plaster is discarded and the patient is allowed to walk and to practice exercises for the muscles and joints. If union is not sound a fresh walking plaster is applied.

In unstable fractures the same methods of manipulative reduction and plaster fixation are tried at first but radiographs are taken every few days to check the position. If redisplacement of the fragments occurs within the plaster resort must be had to continuous weight traction or to operation. If weight traction is to be used a Steinmann pin is driven through the lower end of the tibia the fracture is reduced by manipulation and a plaster is applied while manual traction is maintained. The limb is then supported on a Braun's splint with weight traction of 8 to 10 lbs. the foot of the bed being raised on blocks to provide counter traction (Fig. 521). After four weeks the pin is removed and a new plaster is applied. Thereafter the patient is allowed to walk with crutches but weight bearing should be avoided for six or eight weeks.

Operation is often preferable to treatment by continuous traction in cases of unstable oblique or spiral fractures especially if a gap persists between the fragments after attempted reduction. Accurate apposition of the fragments can be ensured and rigid internal fixation provided. The fracture is exposed and reduced accurately under direct vision. In oblique fractures without comminution the fragments



FIG. 520

A, anteroposterior and B, lateral views of fracture of the tibia and fibula due to indirect violence.

## INJURIES OF THE LOWER LIMB AND OF THE KNEE JOINT

can be secured adequately by one or two transfixation screws. Other stable fixation must be maintained by a plate or bone graft held by four screws.



FIG. 521

### Fracture of shaft of tibia

In unstable fractures a transfixation pin is incorporated in the plaster and continuous traction is maintained for four weeks. (Watson-Jones)

In all fractures of the shafts of the tibia and fibula the latter is ignored and treatment is directed solely to the tibia.

## INJURIES INVOLVING THE REGION OF THE ANKLE JOINT

Fractures of the ankle are nearly always the result of indirect violence applied through the foot. Such violence may take the form of strains of abduction or adduction, or of lateral or medial rotation, since a much greater part of the foot projects in front of the ankle than behind it. Abduction is usually accompanied by lateral rotation and adduction by medial rotation. In such strains the talus remains with the foot and is seldom injured, but forms the instrument by which the malleoli are fractured. Fractures due to pure lateral or rotary strain are described, but in the great majority of instances the two are combined. Abduction and lateral rotation account for most of these fractures; violence in the opposite direction is usually less severe and causes a sprain rather than a fracture.



**Abduction Fractures—POTT'S FRACTURE**—These fractures are produced by indirect violence the force being a mixture of abduction eversion and lateral rotation of the talus and foot. The stress falls first on the inner side of the ankle joint and results in either a torn medial ligament or a fracture of the tip of the medial malleolus. This allows the talus to be forced out against the fibular malleolus. In most cases the strong inferior tibio-fibular ligament remains intact and acts as a fulcrum around which the fibula is bent. If the force driving the lateral malleolus outwards is strong enough the fibula gives way at about the level of the joint. The fracture is typically oblique running from behind downwards and forwards. Less often it is nearly transverse. Either of these types constitutes a Pott's fracture.



FIG. 522

A fracture-dislocation of the ankle joint, a. a Dupuytren's fracture.

If the force continues after the fracture has occurred the talus is displaced laterally and carries the lateral malleolus with it (bimalleolar fracture with lateral displacement of the talus). Often the talus is displaced backwards as well as laterally and it may shear off the posterior articular margin of the tibia sometimes referred to as the posterior malleolus (tri-malleolar fracture with postero-lateral displacement of the talus).

In a small proportion of cases the lateral malleolus withstands the initial lateral stress imposed by the talus and the inferior tibio-fibular ligament gives way instead. The fibula then usually fractures higher up its shaft. The lower part of the fibula is forced away from the tibia and the talus is carried laterally with it (inferior tibio-fibular diastasis with lateral displacement of the talus). In the worst examples of this injury the fibula is separated widely from the tibia and the talus is dislocated upwards between the two bones (Dupuytren's fracture-dislocation).

The clinical picture is usually obvious. A typical history of injury, the usual signs of fracture marked and rapid swelling and discoloration and a characteristic deformity—the foot being abducted and everted, plantar flexed and drawn backwards—make diagnosis easy. But radiographs in two planes should always be taken both before and after reduction.

The standard method of treatment for most cases is by manipulative reduction and immobilisation in plaster. General anaesthesia is required for reduction. The patient lies supine with the knee flexed over the end of the table so that the foot rests upon the surgeon's knee as he sits on a low stool. Strong medial and forward pressure is exerted upon the talus to overcome lateral and posterior displacement.

and the lateral and medial malleoli are compressed firmly together between the two hands. A plaster is applied from the tuberosities of the tibia to the metatarsal heads over a thin layer of orthopaedic wool. If reduction is satisfactory the check radiographs will show that the upper surface of the talus is horizontal, that its medial surface is in close contact with the medial malleolus and in the lateral view that the curved articular margins of talus and tibia are parallel. If these criteria are not satisfied a further attempt at reduction should be made forthwith.

When there is much swelling of the ankle the patient should be



A



B

FIG. 523

After manipulative reduction an assistant holds the foot in dorsiflexion while plaster is rapidly applied (Fig. 523, A). During this stage, or while the plaster is setting, backward dislocation may recur. The foot must be pulled strongly forwards and inwards by the surgeon's hands, dorsiflexed with his knee and held while the plaster sets (Fig. 523, B) (Horton-Jones).

kept in bed with the foot well elevated for two weeks to allow the swelling to subside. A fresh closely fitting plaster is then applied. A heel of plaster, wood or rubber is added and the patient is encouraged to walk freely on the limb. If there has been little initial swelling a heel may be applied to the first plaster and walking begun the day after the injury.

The plaster is retained for six to twelve weeks according to the nature and severity of the fracture. If radiographs then show that good position has been maintained and that union is occurring the plaster is discarded and a crepe bandage is applied to control gravitational oedema. Active exercises are practised to mobilise the ankle and tarsal joints. In most cases normal function is regained within three or four months of the injury.

When manipulation fails to restore the fragments in perfect position or when plaster fails to hold the talus accurately within the ankle mortise operation should be advised. In most cases accurate reposition and internal fixation of the medial malleolus with a screw is sufficient to stabilise the reduction but if the inferior tibio-fibular ligament has been torn allowing tibio-fibular diastasis (separation) it is usually necessary to retain the fibula in contact with the tibia by a long screw placed horizontally just above the level of the ankle joint.

In cases seen late in which perfect position of the fragments has not been restored considerable pain and disability are to be feared. Further attempts at reduction by manipulation or operation can be made up to six or eight weeks after injury. If these are unsuccessful or if the injury is already of long standing it will often become necessary to arthrodese the ankle.

#### Adduction Fracture of the Ankle (WAGSTAFF'S FRACTURE)—

*First Degree*—The lateral malleolus is fractured transversely at the joint level and the medial malleolus obliquely at its base the line of fracture passing upwards and inwards. There is no displacement.

*Second Degree*—The foot and talus are displaced inwards the fibular fracture is the same as in that of the first degree, but the tibial fracture usually starts in the lower articular facet and passes upwards and inwards a triangular piece including the malleolus and part of the lower end being detached and displaced upwards.

Adduction fractures should be reduced under general or local anaesthesia by methods similar to those employed for abduction fractures. The plaster cast should be applied with the foot dorsiflexed to 90 degrees and midway between inversion and eversion.

*Separation of the Lower Tibial Epiphysis*.—Separation of this epiphysis is caused in children and adolescents by violence similar to that which produces abduction or adduction fractures in adults. Similar displacements are found but since the injury is at the epiphysal line the displaced fragment of the tibia includes the articular surface as well as the malleolus. The fibular epiphysis may be separated or the bone fractured above the epiphysal line. The treatment is that of ankle fractures in adults. Premature synostosis of the lower tibial epiphysis may result from this injury and give rise to increasing varus deformity at the ankle because of the continued growth at the lower fibular epiphysal line. This must be excised to stop its growth and correct the deformity.

*Fracture of the Talus*.—The talus is rarely injured but it may be broken by falls from a height in the standing position. If the foot is at right angles at the time of impact the body of the bone is crushed the fracture being comminuted and the bone flattened from above downwards and broadened. If the foot is dorsiflexed a transverse fracture of the neck is more common. The head is displaced upwards and the calcaneo-cuboid joint is usually dislocated at the same time.

Fractures of the talus are accompanied by great pain and disability. There is much swelling and bruising round the ankle but the malleoli and calcaneum can be felt in their normal relationship. The diagnosis is therefore made by exclusion and must be confirmed by X rays.

## INJURIES OF THE LOWER LIMB AND OF THE SPINE 1061

Fractures without obvious displacement should be immobilised in an unpadded plaster cast with the foot at right angles. A walking heel can be added in a day or two and walking in the plaster encouraged. The plaster must usually be retained for at least ten or twelve weeks.

Fractures of the body with displacement are restored to approximately correct shape by traction and manipulation. A Steinmann pin is passed through the calcaneum and screw traction applied on a Böhler's frame. When shortening has been overcome the body of the talus is manipulated back into position by manual pressure. A plaster cast is applied and changed to a walking plaster when the swelling has subsided. Immobilisation must be continued for twelve weeks.

Fractures of the neck of the talus which are usually associated with dislocation of the subtalar joint are replaced under anaesthesia by traction and forced plantar flexion of the foot. A plaster splint is applied in the plantar flexed position. After eight weeks a fresh walking plaster is made with the foot at right angles. This plaster is discarded after a month but an arch support should be worn for three months.

**Sprains of the Ankle Joint**—Sprained ankle is a very common accident. It implies rupture of part of the medial or lateral ligaments of the ankle joint by an outward or inward twist of the foot. The only common sprain is that caused by the foot being turned inwards, a force of adduction and medial rotation which throws the greatest strain upon the anterior fasciculus of the lateral ligament. Sudden pain is felt just in front of the lateral malleolus, with a sensation of something tearing. In severe sprains a snap may be heard. The ankle swells rapidly and bruising appears on the outer side. Upon examination it is found that the malleolar measurements are normal here is no crepitus, the bruising is in front of rather than over the lateral malleolus and an area of tenderness is discovered in the hollow immediately in front of this point. X ray examination is always necessary to exclude fracture of the malleoli or of the base of the fifth metatarsal.

The foot should be bandaged firmly and rested completely for forty-eight hours to prevent further effusion. A firm strapping of elastic adhesive bandage is then applied and the patient allowed to walk. After ten days the strapping may be left off and exercises ordered.

**Dislocation of the Ankle**—This is an uncommon injury due to severe violence only forward and backward dislocations are possible without fracture and of these the backward is the less rare. The deformity is usually obvious, the foot appears short and the heel is more prominent than its fellow. A third degree abduction fracture is excluded by the absence of crepitus and the normal abduction of the two malleoli.

Reduction is easily accomplished but an anaesthetic is usually advisable. A walking plaster should be applied with the foot at right angles and retained for eight weeks. If swelling persists after removal of the plaster the ankle should be strapped with an elastic bandage.

## FRACTURES OF THE TARSUS, METATARSUS AND PHALANXES

**Fractures of the Calcaneum.**—Two types of fracture are seen in the calcaneum compression fractures due to falls on the feet in the standing position and fractures of the tuberosity. The former are much the commoner.

**COMPRESSION FRACTURES** are caused by falls from a height on to the feet the bone being crushed against the ground by the weight of the body transmitted through the talus. The resulting fracture is comminuted in an irregular manner and it nearly always involves the subtalar joint. The calcaneum as a whole is flattened and broadened, the front portion compressed from above downwards and expanded in the transverse plane the back portion drawn up. The patient complains of great pain and is unable to walk. The heel is bruised and swollen, the hollows round the tendo calcaneus being obliterated. On examination crepitus may be found lateral movements of the heel are resisted but gentle movements of the ankle joint can be performed.

Fractures of the calcaneum with little or no displacement should be treated in a walking plaster for six weeks. When there is deformity rest in bed for a similar period with active ankle and tarsal movements from the beginning probably gives better ultimate results than attempts at reduction as previously popularised by Böhler. If formal reduction is attempted a Steinmann pin is driven deeply into the body of the calcaneum from behind. By depressing the projecting end of the pin the posterior half of the calcaneum is levered downwards to restore the outline of the bone approximately to normal. The foot and heel are encased in plaster which incorporates the Steinmann pin. After three weeks redisplacement is unlikely to occur the plaster and pin are removed and active ankle and tarsal exercises are begun. The patient should remain in bed for a total of eight weeks from the date of injury.

Compression fractures of the calcaneum even when efficiently treated, often lead to persistent disability from secondary osteoarthritis of the subtalar joint. If pain from this cause is severe arthrodesis of the subtalar joint may be required.

**FRACTURES OF THE TUBEROSITY** are due to direct violence rather than muscular pull. A portion of the tuberosity varying from a flake to a large triangular fragment, is displaced upwards. In young patients the epiphysis may be separated.

When there is no great displacement a plaster case may be applied in the position of slight plantar flexion and retained for six weeks. Walking may then be allowed in a shoe with a raised heel. Even if there is marked displacement it is not difficult to reduce the fragment by manipulation.

**Other Fractures of the Tarsus.**—The remaining bones of the foot are usually injured by direct violence such as crushing or the impact of heavy weights. The fracture may involve the cuboid navicular or cuneiforms and often implicates more than one bone. Pain bruising and disability are always present but deformity and crepitus are seen only in the more severe fractures. While the diagnosis is usually clear

## INJURIES OF THE LOWER LIMB AND OF THE SPINE 1003

the bones affected and the degree of displacement can be established only by X rays

The foot should be moulded back to correct shape under anaesthesia and enclosed in a walking plaster. Weight bearing may be allowed after eight weeks in a shoe fitted with an arch support.

**Fractures of the Metatarsals**—The common fractures of the metatarsals are caused by direct violence such as the impact of a heavy weight on the forefoot. The fracture may affect the base the shaft or the neck of the bone and two or more of the metatarsals are often fractured together. Displacement is usually slight or absent but is sometimes severe in cases of violent injury. Fractures of the base of the fifth metatarsal differ from the above injuries in that they are more often caused by indirect violence such as a twist of the foot. Displacement is never marked. Clinically metatarsal fractures are characterised by pain and diffuse swelling over the dorsum of the forefoot. There is often considerable bruising and tenderness is localised accurately over the site of fracture. Treatment is by manipulative reduction, if required, and by immobilisation of the foot and ankle in a walking plaster for four to eight weeks according to the severity of the injury.

**March Fracture**—The shaft of the second third or fourth metatarsal sometimes fractures as a result of stress or fatigue without its having been injured. In most cases there is a history of an unusual amount of walking preceding the onset of symptoms. There is persistent pain in the forefoot with swelling over the affected metatarsal which is tender on pressure. Radiographs at first show only a hair line crack across the shaft of the metatarsal later the area is surrounded by a collar of callus. Immobilisation in plaster is not essential but protection for two or three weeks is often advisable for relief of pain.

**Fractures of the Phalanges**—Any of the phalanges but especially the terminal phalanx of the great toe may be broken by the fall of weights or by stumbling against hard objects. In most cases there is no gross displacement. If there is deformity the alignment should be corrected and the toe strapped for three weeks to a padded strip splint of aluminium otherwise the foot should be rested until bruising has disappeared.

## INJURIES OF THE SPINE

Injuries of the spine may be caused by indirect or direct violence the latter being responsible for a small proportion only and these the less serious.

**Fractures of the Vertebral Bodies**—The vertebral bodies are fractured by forcible flexion of the spine beyond its normal limits so that the anterior parts of the bodies are compressed. Fractures caused by forcible extension are rare. In the usual type of flexion injury the thin shell of compact bone is first broken in front but when it has yielded the body offers little resistance to further compression.

and consequently it becomes wedge-shaped (Fig. 524). The neural arches are first held together by the interspinous and articular ligaments but with further flexion these rupture and the laminae are torn apart. The part of the spine above the fracture may then be displaced forwards on the lower part. The fracture usually involves one vertebral body only but two or three adjacent ones may be broken. The injury may occur at any level of the vertebral column but the lowest two thoracic vertebrae and the first and second lumbar are those most commonly affected. In the cervical region the bodies are shallow and the intervertebral discs wide and resilient so that a force of flexion



FIG. 521

A compression fracture of a lumbar vertebra without dislocation.



FIG. 522

An old compression fracture of a vertebral body formerly known as *Kummell's disease*.

sufficient to injure the column often produces separation of the neural arches before fracture of the bodies.

**Compression Fracture without Dislocation** is fairly common. The injury may be the result of a fall or some industrial accident and is sometimes seen after violence of quite moderate severity such as sudden stopping of a vehicle. Often there is no deformity and the fracture may be unsuspected at the time. After the accident the patient complains of pain sharply localized to one part of the spine usually the lower thoracic or upper lumbar region and holds his back stiffly. Pain is increased by jolting and by movements of the trunk. On percussion of the spinous processes one is found to be tender and jarring the head produces pain at the same level. In other cases the spinous process of the affected vertebra may form a visible prominence. Girdle pains are sometimes produced by irritation of the spinal nerves. Radiographs should be taken in every case of injury to the spine. It is extremely important that even slight fractures should be recognized

# INJURIES OF THE LOWER LIMB AND OF THE SPINE 1085

early and this requires good films. The antero-posterior view will give little help in the diagnosis of a fissured fracture without displacement. A good lateral film (Fig 524) must always be obtained.

If such fractures are unrecognised and untreated the vertebra even when it is not deformed by the accident will slowly yield to the force of gravity and become compressed in its long axis. The final result is a wedge shaped vertebra a condition which used to be called *Kummell's Disease* (Fig 526) before its traumatic origin was recognised. Weakness and inability to carry out strenuous work, persistent pain at the site of fracture and later osteoarthritic changes and irritation of the spinal roots by osteophytes are the outcome.

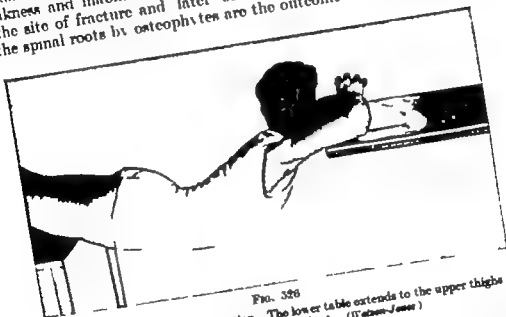

FIG. 526

Correct position for postural reduction. The lower table extends to the upper thighs; the upper table is clear of the chest. (Watson-Jones)

Fracture of a vertebral body should be treated by correction and immobilisation at the earliest opportunity. The deformity has been produced by forced flexion—extension if applied within a week of the accident will restore the length of the vertebra and mould the fragments into approximately normal position. The patient is placed prone between two tables with the thighs resting on one and the arms on another—which latter should be 12 in. higher (Fig 528). A vest is slipped over the trunk and the sternum pubis iliac crests and spinous processes are lightly padded with adhesive felt. When the spine is fully hyperextended a close-fitting plaster jacket is applied. The plaster must extend in front from the episternal notch to the pubis and it must be well moulded round the pelvis (Fig 527). After ten days the plaster is trimmed to free the axillae and thighs. When set recumbency the patient is allowed to walk in the jacket which must be retained for three months. From the very beginning the patient is made to carry out exercises regularly to maintain the tone and efficiency of the posterior spinal muscles and when the plaster is removed mobilising exercises are begun.

Although this is the standard method of treatment recommended for most vertebral body fractures with marked compression in some cases





FIG. 527

Correctly applied plaster extending from the groins and symphysis pubis to the clavicles. The lumbar spine cannot be flexed. (W. Allen-Jones.)

perfect results can be obtained without having recourse to hyperextension and immobilisation in plaster. This is true particularly of fractures of the mid thoracic or upper thoracic region (where the fixation of the ribs ensures reasonable stability) and of relatively minor fractures of the lumbar region with little or no compression. In such cases it is sufficient to keep the patient in bed for four weeks and to order active exercises for the posterior spinal muscles from the beginning. When the patient begins to get up flexion and extension exercises are also practised.

Fracture-dislocation of the Spine is caused by violent flexion of the trunk such as may occur in motor accidents or when a weight falls on the shoulders of a stooping labourer. The body of the vertebra is first fractured (Fig. 528) and the neural arches are then torn apart by rupture of the ligaments and dislocation or fracture of the articular processes. The upper part of the fractured vertebra is displaced forwards on the lower and the cord is compressed between the lamina above and the posterior edge of the lower vertebral

body. In rare instances the cord escapes injury but some interruption of its function is almost inevitable. The patient is usually profoundly shocked and sensation and movement are lost below the level of the cord injury. The neurological disturbance is considered in detail under injuries of the spinal cord (Chap. XIII). Upon examination bruising will be noticed at the site of injury and the spinous process of the fractured vertebra forms an obvious projection. The sternum may be fractured transversely in its upper part the manubrium overriding the body. Great care should be taken in examining any patient who may have sustained a fracture of the spine in order to avoid increasing the displacement and all such patients should be lifted and transported in the prone position.

Whereas paralysis from sudden crushing of the spinal cord is irrecoverable there may be some degree of recovery after injuries of the cauda equina.



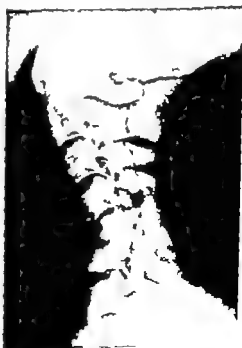

FIG. 528

A fracture-dislocation of the cervical spine

## INJURIES OF THE LOWER LIMB AND OF THE SPINE 1067

The treatment of fracture-dislocations of the spine complicated by paraplegia demands exceptionally careful nursing and it is best carried out at one of the special centres in which these cases are segregated. The main dangers to life are from pressure sores occurring in insensate tissues and urinary infection. Pressure sores can be prevented only by nursing the patient on soft pillows by turning him on to alternate sides every two hours and by scrupulous care of the skin. Immobilisation in a plaster case or on a plaster bed is not advised. If the fracture is unstable and likely to be further displaced by turning the patient there are strong arguments in favour of immediate operation to reduce the displacement and to provide internal fixation with a metal plate until stability is restored by the natural processes of healing. Urinary infection is best prevented by providing for intermittent or continuous bladder drainage under aseptic precautions and by the use of antibiotic drugs when necessary. In the later stages much can be done by re-education and the use of appliances to rehabilitate the patient to the stage of walking with crutches or of leading a useful wheel-chair existence.

**Dislocation of the Spine.**—Pure dislocations are seen only in the cervical region.

**UNILATERAL DISLOCATION** is caused by forced movements of lateral flexion of the neck combined with rotation. The lower articular process of one vertebra usually the third or fourth slips over the upper one of the vertebra below on one side and lies in front of it the articulation of the opposite side remaining normal. The neck is flexed and rotated to the opposite side to that of the injury. Pain is felt at the site of dislocation and all movements of the neck are restricted. On examination an irregularity will be felt in the line of the transverse processes and tenderness found at the level of injury. The body of the upper vertebra may be palpated as a projection in the posterior pharyngeal wall. The cord is not injured but pain may be referred along the dorsal root of the cervical nerve emerging below the displaced articulation.

**BILATERAL DISLOCATION** is due to forced flexion of the neck. The body of the vertebra is usually fractured in addition but this is not invariable. Even with fracture of the body the cord in the cervical region not infrequently escapes damage.

The neck is bent forwards and held stiffly. Very little movement is possible and in sitting or walking the patient thrusts the chin forwards and turns the eyes up. A break in the line of the transverse and spinous processes will be felt and tenderness is found in both situations.

Dislocations of the cervical spine should be reduced immediately under general anaesthesia. Steady traction is applied to the head which is then pulled backwards in bilateral and rotated towards the injured side in unilateral dislocations. Reduction occurs with an audible snap. After reduction a well moulded plaster collar should be applied over a padding of felt this should support the jaw in front and the occiput behind and below should take its bearing on the sternum and clavicle. The plaster should be retained for four months.

**INJURIES OF THE ATLAS AND AXIS**—The only common injury of the upper cervical vertebra is forward displacement of the atlas on the axis due to accidents in which the head is wrenched violently

forwards. The transverse ligament may be ruptured or the odontoid process fractured. In the first case the medulla is impaled on the odontoid process and death is instantaneous. In the second the medulla is protected by the transverse ligament and there may be no neurological symptoms. The head is held stiffly and all its movements are painful. The spinous process of the axis is unduly prominent. Many of these injuries however escape recognition for some time and an X ray is necessary to establish the diagnosis. The displacement should be reduced by traction under anaesthesia and a plaster collar applied as for other cervical dislocations.

**FRACTURES OF THE NEURAL ARCHES**—Fractures of the spinous processes and laminae are caused by direct violence. The former are more commonly injured in the thoracic and the latter in the cervical region. Pain, loss of movement, signs of local injury and occasionally crepitus suggest the diagnosis of fracture which must be confirmed by X rays. The cord is occasionally injured by a depressed fracture of a lamina especially in the cervical region. When there are signs of cord injury operation for removal of the pressure is imperative. In other cases a plaster jacket or collar should be made.

The **TRANSVERSE PROCESSES** are injured in the lumbar region by direct violence. The injury can be demonstrated only by X rays. Rest in bed for four weeks with active exercises for the spinal muscles, is sufficient treatment.

### FRACTURES OF THE STERNUM

The sternum may be broken by indirect violence accompanying fractures of the spine. The fracture is a transverse one at the level of the manubrio-sternal junction and if there is displacement the upper fragment overrides the lower. The deformity disappears when that of the spine is corrected.

Fractures of the sternum due to direct violence are the result of severe accidents such as motor and aeroplane smashes or falls under the wheels of a vehicle. Fractures of the ribs and injury to the intrathoracic viscera commonly accompany the sternal injury. Such fractures involve the upper part of the bone and take the form of irregular fissures without gross separation. The patient is usually shocked and in great pain. Dyspnoea and disordered action of the heart are also characteristic. The pain is increased by movement and local tenderness is found over the site of fracture.

The sternum should be immobilised by crossed bands of adhesive plaster passing from the axillary line on one side to the clavicle on the other. The patient is nursed in the Fowler position which favours diaphragmatic respiration and minimises the risks of pulmonary complications. After three weeks he may be allowed out of bed.

### FRACTURES OF THE RIBS

Fractures due to direct violence are caused by accidents similar to those responsible for fractures of the sternum, and are often accompanied by such a fracture or one of the scapula. Their site and

events naturally vary with the nature of the force causing them. In many cases they are compound and accompanied by injury to the lungs, heart, diaphragm, liver or spleen. Surgical emphysema and intrathoracic hæmorrhage are common.

Fractures which are not compound or accompanied by internal injury should be treated by strapping on the lines laid down for fractures due to indirect violence. Immediate operation is necessary in cases of compound fracture to prevent sepsis and avoid the danger of open pneumothorax. Injuries of the diaphragm, liver or spleen must be treated at the same time. Surgical emphysema though occasionally alarming is usually reabsorbed. Pneumothorax will also in most cases disappear spontaneously if it is causing embarrassment to the heart or increasing in amount. The positive pressure in the pleura may be reduced by inserting a needle through an intercostal space. A hæmothorax should be aspirated as soon as shock has subsided otherwise fibrous and other complications are likely to follow (cf Chap. XXIV p. 491).

*Fractures of the ribs due to indirect violence* are more commonly encountered in practice. They are caused by deformation of the thorax following blows, falls or crushing accidents. The ribs are broken at a point just in front of their angles. The middle ribs the fourth to the eighth are most commonly involved and two or three are usually fractured together. The line of fracture is oblique or transverse and there is rarely any displacement. On this account it may be difficult to demonstrate the injury by X rays.

The patient complains of sudden pain at the point of fracture and of the sensation of something snapping. The pain remains localised at the same spot and is increased by coughing or deep respiratory movements. There may be shock and cyanosis but these are unusual. On examination tenderness will be found at the point of fracture and pain is produced at the same site by compressing the whole thorax or by pressing on the injured ribs at some point distant from the site of injury. These signs serve to distinguish a fracture from a bruise of the chest in which tenderness is noticed only on pressure at the site of injury.

The fractured ribs should be immobilised by fixing the injured side of the chest with bands of adhesive strapping. These bands should pass from the nipple line on the sound side in front to the scapular line on the same side behind and in the vertical direction should extend from below the twelfth rib to as high up as the axillary fold will permit. They should be applied in the position of full expiration. In the absence of any injury to the lungs the patient may be allowed to walk. Union occurs in from four to five weeks.

The first rib is occasionally fractured by forced depression of the shoulders, the clavicle causing the damage. Injury to the nerve to the serratus anterior with consequent paralysis of the muscle may complicate such a fracture. A sling should be worn for three weeks.

## CHAPTER XLVII

### DISEASES OF BONE

**G**ENERAL CONSIDERATIONS.—The skeleton is composed of bones which have two main functions firstly to provide a rigid frame and thus to protect certain organs of the body from injury and secondly to afford attachments for the muscles and their tendons. The bones of the skeleton differ therefore in their shape and size according to the functions they have to perform. Every bone is composed of two types of osseous tissue the outer or compact bone and the inner or cancellous bone. Compact bone is composed of concentric plates or lamellæ which are arranged in relationship to the Haversian canals these latter being occupied by small arterioles derived from the periosteal and medullary arteries. Since hard bone is incapable of expansion when inflammation occurs these canals the vessels within are liable to be obliterated by pressure of the inflammatory products and the blood supply is thus cut off with consequent death of the area of bone affected. Cancellous bone is composed of tissue arranged in the form of trabeculae the direction and strength of which vary according to the strains and stresses to which the particular bone is subjected. Two types of trabeculae are seen pressure and traction depending upon whether they are required to strengthen the bone against either body weight or the pull of muscles. The spaces between these trabeculae are filled with bone marrow in which run blood vessels and lymphatics. Inflammation of the cancellous tissue and medullary tissue or marrow differs from that of compact bone in that the blood vessels are not so readily occluded and the necrosis is less likely to result. The amount of each type of osseous tissue varies in each individual bone. In the flat bones the outer compact layer forms two plates between which lies a small amount of cancellous tissue the best examples being the bones which compose the vault of the skull. In the short bones such as are found in the hands and feet a thin layer of compact bone is found covering or enclosing a disproportionately large amount of cancellous tissue. The long bones are made up of a shaft which is composed of a tube of compact bone known as the *diaphysis* joined on in the middle to two *epiphyses* by a disc of cartilage called the *epiphyseal cartilage*, the thickness of which level increases in length of the bone takes place. The shaft at either end closes to the epiphyseal cartilage contains cancellous bone which diminishes as the middle of the shaft is approached. The cancellous spaces are occupied by a fatty marrow which is continuous with that in the medullary canal. From the medulla extend processes of connective tissue serving to provide a scaffolding by means of which the blood vessels are carried into the Haversian canals. Covering all bones is a vascular fibrous sheath known as the *periosteum* which varies in thickness according to the particular bone and the age of the patient. It can be easily separated from the underlying bone in children but in adults it is more firmly attached. From this membrane pass blood vessels and lymphatics to enter the canals opening upon the surface of the compact bone. The periosteum is generally regarded now as being entirely a limiting membrane.

which has no power of forming bone itself but this is a question upon which there is not universal agreement as some investigators still maintain that the periosteum is osteogenic. This membrane is very firmly attached at the junction of the epiphysis to the diaphysis a matter of considerable importance when any acute inflammatory condition develops in the bone. The vascular supply of a bone comes from two main sources —

1 The Nutrient Artery or main blood supply which passing through the compact bone via the nutrient canal enters the medullary cavity where it proceeds to break up into two main branches which pass to either end of the bone terminating in a plexus at the *metaphysis* (that part of the bone immediately on the diaphyseal side of the epiphyseal cartilage). Besides supplying the medulla and the inner surface of the shaft of the bone branches are given off which enter the Haversian canals where they anastomose with small branches from the periosteal vessels.

2 The Periosteal Vessels supply the outer layers of the compact bone their branches anastomosing with those from the nutrient artery in the Haversian canals. Besides these two main sources the junction of the epiphysis and the metaphysis is supplied with blood from the *circulus vasculosus articuli* which is formed by the various articular arteries supplying the neighbouring joint.

*Development of Bone* takes place either in (1) membrane or (2) cartilage. The growth of a bone developed from cartilage occurs in three directions. The shaft increases in length by growth at the metaphysis, the amount varying at different situations. Thus in the lower limb an increase in length occurs principally on either side of the knee joint at the lower end of the femur and the upper end of the tibia whilst in the upper limb increase in length occurs mainly at the shoulder i.e. the upper end of the humerus and the wrist joint, i.e. the lower ends of the radius and ulna. Increase in breadth or thickness occurs by the deposition of new bone beneath the periosteum although this membrane itself probably does not lay down any new bone. The density of a bone is increased by the deposition of new bone in the Haversian systems and the surrounding lamellae. In bones which have been developed in membrane the power of regeneration should such a bone be destroyed does not exist but in those which are developed from cartilage the possibilities of repair are considerable.

Certain developmental abnormalities occur in which one bone or any part of it may fail to develop. Nothing is known as to the factors which are responsible for such a failure. Abnormal growth may occur producing gigantism, which is the consequence of an imbalance of secretions from certain of the ductless glands.

## INFLAMMATION OF BONE

All inflammation of bone of whatever nature or however produced is properly known as an *osteitis*. When the inflammation begins in or involves chiefly the cancellous or medullary tissue it is called an *osteomyelitis*. Should the infection be limited principally to the periosteum and the underlying cortical bone it is known as a *periostitis* whilst an *epiphysitis* is an inflammation starting in, and in the early stages being confined entirely to the epiphysis itself. Whilst these terms are in themselves useful for many purposes it is impossible owing to the intimate vascular supply to imagine an infection of bo

being limited to any one part without the others being involved in some way

The *phenomena of inflammation* are essentially the same as those which develop in any other tissue except that in bone these are modified by its rigid structure. Acute inflammation of bone produces engorgement exudation of fluid emigration into the surrounding tissue of white cells and finally stasis but owing to the resistance which the rigid structure of the bone offers to their escape these products of inflammation accumulate as they are unable to drain away. The pressure rises very rapidly in the Haversian canals and the



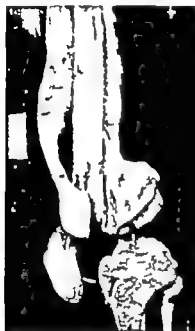

FIG 529

Long-standing acute osteomyelitis of the femur showing a large sequestrum, which has penetrated the knee joint. A strong involucrum has been formed.



FIG 530

A flake sequestrum from the surface of the femur as the result of a subacute periostitis. This can only occur if the endosteal blood supply is unaffected.

cancellous tissue thus obliterating the vessels so that the blood supply to the area of bone concerned is cut off. As a direct result death of a portion of the bone occurs and this is called *necrosis*. Its extent depends upon the degree of congestion in the bone at first it is impossible to define the area which has died but after some days the portion of necrosed bone becomes white in appearance and is gradually separated by granulation tissue from the bone which has survived the acute inflammatory process. This separation is achieved at the expense of the dead bone which when separated from the living is known as a *sequestrum* (Figs 529 and 530). Its presence may be suspected from the existence of a persistent sinus leading from the skin down to the bone. If such a sequestrum is allowed to remain for many months after separation from the healthy

rough instead of smooth. When an acute osteitis occurs the periosteum is separated from the bone first by oedema and then by the formation of an abscess (Fig 531). After this latter has been incised the space left is filled with granulation tissue and a layer of new bone is laid down beneath the periosteum. This new bone which thus forms an ensheathing layer is called the *involucrum* having been formed by osteoblasts stripped off with the periosteum (Fig 532). It is irregular



FIG 531

The femur of a child showing the early stages of osteomyelitis and the wide stripping of the periosteum. The trephine hole was made for drainage which proved inadequate and the child died.



FIG 532

An X ray photograph showing a sequestrum of the tibia lying within the newly formed involucrum.



FIG 533

An enormous exaggeration of the involucrum in an old long-standing case of osteomyelitis of the tibia. At the upper end is a cloaca, through which a sequestrum can be seen.

in formation and may be very thick, depending upon the duration of the inflammatory process. Within it lies the sequestrum surrounded by granulation tissue and perforating it are several openings or *cloacae* (Fig 533) which permit any discharge that may collect within the involucrum to escape to the exterior. When the sequestrum has become completely separated it can be acted by removing part of the involucrum. These changes are illustrated in Fig 532.

When the destruction and absorption of bone keep pace with the inflammatory reaction necrosis does not occur. Absorption of the hard bone permits the exuded serum to escape so that the pressure around the vessels does not rise sufficiently to stop the circulation completely and thus bring about necrosis. The bone is destroyed,



✓ by the products of the inflammation and absorbed by osteoclasts at the same time so that there is a microscopic destruction in contrast to a massive destruction or necrosis this process being known as *caries* or rarefaction. It is seen best in a tuberculous infection when the bone becomes fragmented and absorbed without the formation of a sequestrum. When caries is accompanied by actual pus formation it is known as *caries suppurativa* whilst when it occurs without an abscess it is known as *caries sicca* a condition which is typically and most commonly seen in a tuberculous osteitis of the upper end of the humerus in old people when caries takes place in association with the formation of a well-defined sequestrum it is known as *caries necrotica*. This is sometimes seen in a pure tuberculous osteitis but most often occurs if an acute pyogenic infection is superimposed upon a tuberculous lesion.

When the inflammation in a bone subsides the processes of repair begin and new bone is laid down either to replace that which has been destroyed or to strengthen what has been left undamaged. In an acute pyogenic infection it has already been said that the involucrum, when first formed is large in amount and soft in texture. If the inflammatory process becomes chronic this new bone hardens and ✓ *sclerosis* is now said to have taken place. Sclerosis is best illustrated in an old syphilitic bone which may become as hard as ivory. In ✓ chronic tuberculous conditions of bone sclerosis does not take place and any new bone which is formed is small in amount.

### ACUTE OSTEOMYELITIS

*Etiology*—In nearly every instance acute pyogenic infection of bone is the result of invasion by the *S. aureus* although occasionally the *S. albus* streptococcus or pneumococcus may be responsible. It is essentially a disease of children in the first decade of life though it may occur later or even in an adult. In all such acute disease the infection is not confined to one particular portion of the bone compact and cancellous tissue medulla and periosteum alike being involved but one part may bear the brunt of the infection. It was formerly seen most commonly in children of the poorer members of the population but as the result of the improved social conditions under which they live at the present day its incidence has dropped considerably so that it is now not only an uncommon disease but also a less virulent one. The child who develops acute osteomyelitis is usually not in very good general health or else is recovering from one of the exanthemata but it can occur for no reason in a perfectly healthy child. Direct trauma is seldom the cause of the disease but a mild twisting strain is quite often a contributory factor by producing a hæmatoma in the metaphysis and thus enabling organisms to take hold and develop.

*Pathology*—The infection which is blood borne enters the bone by the nutrient artery in nearly every instance and passes to the metaphysis the source of the infection being a septic lesion of the skin or throat.

In the metaphysis the organism produces an acute osteitis with abscess formation and destruction of cancellous tissue. The pus which is formed at this site may spread in several directions (Fig 534). The line of least resistance is into the medullary canal along which the infection travels for some distance though only exceptionally does the whole canal become affected. As the result of this acute inflammation, a certain amount of cortical bone may be destroyed and absorbed creating thereby a channel by which the pus can escape from the medullary canal to form an abscess beneath the periosteum which is thus lifted up from the underlying bone. In this way pus spreads some distance along the outer surface of the shaft. The epiphyseal cartilage itself is very resistant to infection and prevents direct spread of disease from the metaphysis into the cancellous tissue of the epiphysis except under very exceptional circumstances. When the epiphyseal cartilage lies within the cavity of a joint (as in the hip) an acute infection of the metaphysis is likely to burst through and produce thereby an acute septic arthritis. If the disease starts in the epiphysis itself which is rare an acute epiphyseitis results and the pathological process is exactly similar to that in any other situation, except that necrosis of the whole epiphysis owing to its limited blood supply is more likely and the joint is certain to become involved. Whilst any bone in the body may be the seat of acute osteomyelitis certain bones appear more liable than others. The lower end of the femur upper end of the tibia and of the humerus are situations in which it is most often seen. When it occurs in such bones as the vertebrae or the ilium, the prognosis is more serious as the disease is likely to spread widely in the cancellous tissue before its presence can be recognised and treatment by surgical methods is more difficult.

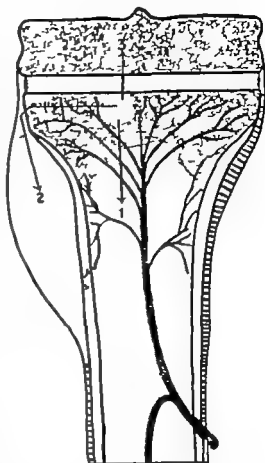

FIG. 534

**Acute osteomyelitis**

The blood supply of a bone is shown in red, viz., the nutrient artery and the many small periosteal vessels. A small abscess forms (green) beneath the epiphyseal cartilage (blue). 1 2 and 3 indicate possible methods of spread. 2 shows a subperiosteal abscess which has destroyed the periosteal blood supply.

**Clinical Signs**—The disease in nearly every instance starts suddenly with an attack of severe pain in the limb which is accompanied by

a rise of temperature. The child very soon is obviously ill having a flushed face no desire for food and resenting any attempts to move or touch the limb. There may be rigors and the temperature remains in the region of 102 to 104 F accompanied by a rapid pulse. The tongue is dirty and if the infection is very virulent other signs of toxæmia soon show themselves the severity of which varies enormously. Beyond pain and tenderness in the limb there is often very little else in the way of physical signs and a diagnosis of acute rheumatism at this stage is liable to be made. When the infective process spreads into the medullary canal, the toxæmia is much more marked than it is when the disease remains more or less localised to the region of the metaphysis. A blood count at this stage will show a leucocytosis up to 25 000 or more and in about 50 per cent of patients a blood culture will reveal the presence of the causative organism. If treatment is not instituted at once the signs of toxæmia become more marked and the temperature will tend to rise to higher levels. It may be possible to palpate an abscess over the end of the bone and the soft tissues around it will be swollen and oedematous, whilst the neighbouring joint may develop a sympathetic effusion. Should the pus which has collected under the periosteum, burst through this membrane the tension for the time being will be relieved and the pain become less acute. The temperature will also fall only to rise again within a few hours as the tension returns. At this stage of the disease an X ray is of no value. Acute osteomyelitis in more than one bone at the same time is seldom seen although it is quite common for the patient subsequently to develop subacute lesions in other bones during the period of convalescence. In the fulminating type of disease the whole shaft may be involved very rapidly so that the diaphysis is filled with and surrounded by pus which strips the periosteum completely off the bone.

The diagnosis of acute infective osteomyelitis may present many difficulties. It is often mistaken in the early stages for acute rheumatism but in this disease it is usual for more than one joint to be involved and in an acute osteitis the disturbance of the patient's general health is more marked. An acute septic arthritis may give rise to difficulty for the signs of the joint lesion may mask those in the underlying bone. This is especially so in acute arthritis of the hip joint combined with osteitis of the neck of the femur. Various acute illnesses such as pneumonia meningitis or any of the infectious fevers may suggest some local disease of a bone during their early stages. An acute cellulitis may look like an osteomyelitis but pain here is never a marked feature. The importance of making an accurate diagnosis is of even greater importance at the present day for the introduction of the antibiotics has reduced the necessity of surgical measures in a great number of patients.

*Treatment.*—Although the discovery of penicillin has influenced the treatment of acute osteomyelitis to such a great extent it must be remembered that if it is to supplant surgical interference entirely the diagnosis must be made at once. Otherwise surgical interference with the addition of penicillin therapy must remain the method of choice.

In those instances where penicillin is used without any operative treatment upon the bone it is wise to start with an intravenous injection following this up with intramuscular injections until all signs of active disease and toxæmia have completely disappeared. Splintage of the affected limb is of course required at the same time. In addition to curing the primary focus of bone infection penicillin may prevent other bones becoming infected. When it is felt that surgical interference is called for the sooner this is carried out the better the quicker the tension within the bone is relieved the earlier will the signs of toxæmia subside and the less necrosis of bone will there be. The affected bone is exposed and the periosteum incised. If pus flows away freely it means that drainage is already established from the medullary cavity through the cortical bone and for the moment nothing further need be done. Should no pus be present but merely an oedematous condition of the periosteum the metaphysis requires drilling with several holes to provide free drainage from the interior of the bone. The only surgical aim in acute osteomyelitis is to provide free drainage for the abscess inside the bone in the same way that an incision through the skin provides drainage for any other abscess. If therefore pus drains away freely when the periosteum is opened it shows that nature has already produced a channel from the infected area and that drilling of the bone is not necessary. Removal of the whole diaphysis should be reserved for those patients in whom the condition does not show any signs of subsiding after the less drastic operation or in the case of such a bone as the clavicle which cannot be drilled satisfactorily. When the bone has been drilled the wound is packed with gauze to prevent hæmorrhage and the limb then splinted. It does not matter what particular form of splint is employed but in most instances plaster of Paris is the most convenient provided it is applied over a sufficient quantity of wool to absorb the discharge which takes place. If the condition of the patient is satisfactory and the pulse and temperature are maintaining a lower level this dressing should not be touched for about ten days. Should it be found that the causative organism is insensitive to one of the antibiotics then another one must be used. Occasionally it will be found that the organism is insensitive to all the antibiotics and then drilling of the bone and splintage is completely vindicated. The plaster must be removed immediately if any of the complications explained on page 130 should occur. Should the neighbouring joint become infected it will require aspiration and perhaps even drainage and fixation in a Thomas's or some other suitable splint. When all signs of acute infection have subsided the limb will be left with one or more discharging sinuses which lead down through the involucrum to the portion of bone which has necrosed and is in the process of separating off as a sequestrum. This separation may take two or three months before it is complete but as soon as it has occurred the sequestrum should be removed by cutting an opening through the involucrum large enough for the purpose. At the same time sufficient of the latter needs to be excised to enable the soft tissues to fall in and fill up the cavity for unless this happens the cavity will continue to discharge in spite of the fact that the sequestrum is no longer there.

Such a limb requires complete rest in the recumbent position after operation if it is to have any chance of healing.

The prognosis of acute osteomyelitis is always serious but the advent of penicillin has served to reduce its terrors and even if the bone has to be explored and drilled the subsequent course of the disease is much more favourable. In the bones of the skull vertebrae and ilium the prognosis both as regards life and ultimate healing is not quite so good for the infection is liable to spread in spite of surgical measures in the loose cancellous tissue which is present. Further none of these bones possess any great power of response to inflammation by the formation of an involucrum and if a portion of one of them is destroyed seldom is any effort made to replace it. Sulphathiazole is still of value in those patients whose infection is not influenced by penicillin.



FIG 535

A "ring sequestrum" removed from an amputation stump.

an arthritis viz pain, loss of function and general illness the joint being held rigidly fixed by muscular spasm in flexion and adduction. The child in after life has a lump which varies according to the amount of destruction of bone but has quite good movement in the false joint which has formed. There will be about an inch or an inch and a half of shortening. Occasionally operative treatment is desirable in later life to stabilise this damaged joint and reduce strain on the lumbar spine.

### ACUTE EPIPHYSITIS

Acute epiphysitis is a disease of infancy and is most commonly seen in the head of the femur being always complicated by an associated acute arthritis of the hip joint. With early penicillin therapy or by efficient drainage combined with fixation and extension the chances of recovery as regards life are excellent. The hip joint is likely to be permanently damaged and the epiphysis is either partially or completely destroyed. The acetabulum is also damaged, but to a less extent than the head of the femur. The stump of the neck sometimes becomes dislocated upwards and posteriorly upon the ilium unless adequate measures are taken to prevent this and these are not easy in an infant. The abscess which generally forms shows itself on the posterior aspect of the joint in most cases. The clinical signs are those of

### ACUTE TRAUMATIC OSTEOMYELITIS

This condition which occurs as the result of a compound fracture should at the present day be seldom seen provided the wound is adequately cleaned out within a few hours the fracture reduced and splinted whilst a course of penicillin is instituted at once. It may occur after an amputation of a severely infected limb and then is likely

to result in the formation of a ring sequestrum (Fig 535) but this is rare at the present day. In all types of acute infection of bone the patient is liable to develop a septicaemia or pyaemia with the risk of other bones being involved.

### CHRONIC INFLAMMATION IN BONE

#### CHRONIC PYOGENIC INFECTION OF BONES

This may follow an acute attack of inflammation and continue for many years (Fig 536) but is likely in the future to be much rarer owing to the treatment of acute osteomyelitis being so much more satisfactory. It also results from a bone infection which was never virulent enough to produce an acute abscess. In any chronic osteomyelitis the amount of discharge will depend upon the size and number of the sequestra present and upon the extent of the cavity which contains them. The longer a chronic inflammation continues the thicker and more sclerosed does the involucrum become. The commonest form of chronic osteomyelitis which develops without any previous acute signs is a



FIG 536

Chronic osteomyelitis of the tibia involving the whole shaft. The raising of the periosteum and the formation of new bone are clearly shown.



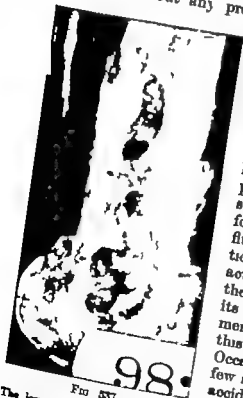

FIG 537

The lower end of the femur containing a Brodie's abscess. The sclerosis is well shown.

Brodie's abscess (Fig 537). Described originally by Brodie as a tuberculous abscess of bone it has since been proved in most instances not to be so though quite often it is impossible to make a definite diagnosis except by bacteriological methods. It is generally caused by a *S. aureus* of low virulence which can be cultured in a pure strain from the pus except in old standing cases when the cavity will be filled with a clear yellowish coloured fluid which on culture is sterile. Absorption of bone has taken place without any active signs of inflammation and around the cavity there is some sclerosis. Lining membrane while in a very chronic pyogenic this lining resembles a serous membrane. Occasionally the cavity will contain a few small sequestra. No history of any accident is usually obtained. In the course of time such a bone abscess if the infection is still active gradually enlarges when the contents become sterile the cavity ceases to increase in size but does

not fill up with new bone formation. A Brodie's abscess begins in children but is quite often not recognised until adolescent life. The site of the abscess like all pyogenic infections of bone is found in the metaphysis of the long bones especially at the lower end of the tibia. A Brodie's abscess by the time it is discovered, may be situated some distance from the metaphysis where it originally began as the result of growth having taken place at the epiphyseal line.

When a chronic osteomyelitis continues for any length of time the presence of this inflammatory process close to the epiphyseal cartilage induces a constant increase of blood supply to the affected bone and thereby produces an increased growth in the bone which becomes longer than the corresponding bone on the other side.

*Clinical History*—Pain of a dull aching nature intermittent in character may be the patient's only complaint. On some days it may be entirely absent and on others especially after use of the limb it may become worse but is never serious. Little may be thought of it at first and its recurrence be the only reason for further investigation. Examination may reveal some tenderness over the affected bone with perhaps a little thickening, but unless the two limbs are very carefully compared it is quite easy to overlook the few signs present. If the condition becomes more acute the pain will increase and some oedema develop which will subside with rest leaving a slight increase in thickening. X-ray examination reveals the true nature of the condition (Fig 538).

*Diagnosis*—In a case of chronic bone abscess it may be very difficult to arrive at a definite diagnosis by clinical examination.

The X-ray picture will in most instances enable a correct diagnosis to be made. If the lesion is tuberculous no scleroses will have taken place around the cavity perhaps some minute sequestra may be seen and a diffuse decalcification of the bone-end is generally present. If the infection is caused by a pyogenic organism the cavity is surrounded with a thin ring of denser bone, whilst if syphilitic the cavity will be encircled by dense bone and the whole circumference of the bone increased in size. A Wassermann test will assist in the diagnosis but in a certain number the differentiation between a pyogenic and a tuberculous infection will not be possible until after the bone abscess has been opened.

*Treatment* of chronic osteomyelitis consists in a wide exploration of the affected bone with removal of any sequestra present combined with a shelving of the sides of the cavity so as to render it shallow and thus enable it to heal up. Provided this is carried out thoroughly there are very few chronic cases which cannot be made to heal although



FIG 538

An X-ray photograph of a Brodie's abscess in the upper end of the tibia.

it may need several months care before this occurs. The prognosis however has improved since the advent of penicillin. The only trouble is that if at a subsequent date the patient's general health is impaired or the limb injured even years afterwards there is always a risk of a recrudescence of the inflammation. Should this happen drainage of the abscess with splintage until the incision has healed is all that is necessary. Treatment of a Brodie's abscess consists in opening the bone to allow the pus to escape. Its contents are cleared out the sides of the bony cavity shelved off and the incision closed, the limb subsequently being fixed in plaster to maintain complete rest until it is soundly healed. Many Brodie's abscesses heal by first intention with this treatment and even if this desirable end is not achieved and a small sinus results it will heal up provided the limb is rested. All patients with chronic osteomyelitis requiring operation should be given penicillin as a protection the original organisms being likely to be made active by surgical measures used to remove sequestra.

### TYPHOID OSTITIS

Infection of bone by the typhoid bacillus is a rare condition which may occur during the period of convalescence or not until many years after the acute attack of fever. The portion of bone affected lies just beneath the periosteum a small abscess forms and sometimes slight destruction of the superficial layers of the compact bone may take place. The bone which is most often the seat of this form of osteitis is the tibia the disease starting on its subcutaneous surface about the middle of its shaft. The ribs also may be the site of a typhoid osteitis. The onset of symptoms is insidious beginning with pain and tenderness in the bone with intervals in which there is a remission of these symptoms. After a time the pain becomes more persistent and oedema with redness of the overlying skin develops. X ray examination may reveal a small cavity upon the surface of the bone just beneath the periosteum.

*Treatment*—In some cases rest alone will suffice for the condition to settle down, but when an abscess has actually formed it requires incision to let the pus out although a sinus is liable to form and may take many months to heal. In typhoid osteitis of a rib it is wiser to resect the diseased rib so that more rapid healing may be obtained.

### TUBERCULOUS DISEASE OF BONE

Infection of bone by the tubercle bacillus which may take several forms is always secondary to disease elsewhere and is only one manifestation of a general infection the primary focus being in most instances either in the mesenteric or bronchial glands in children and in the lungs in adults. The condition develops very slowly and by the time symptoms are complained of it has already been present some time. Tuberculous osteitis is more often than not associated with an arthritis of some nearby joint.



## TUBERCULOUS PERIOSTITIS

The disease starts in the bone just beneath the periosteum and not actually in this membrane itself. The process consists in the development of typical tubercles with formation of granulation tissue and caseous material. As a rule there is little destruction of bone though an abscess with characteristic caseation is likely to form between the bone and the periosteum. This may burst through the periosteum and form a cold abscess which will in time involve the skin and lead to a sinus. The ribs tibia ulna (Fig 539) and lower end of humerus are most commonly involved. Whilst such



FIG 539

Tuberculous periostitis of the ulna forming a small subperiosteal abscess.

a condition may take several months to develop sometimes in young children it may be a matter only of weeks especially if there are multiple lesions. X rays may reveal in the ribs a carious condition of the bone but in the tibia ulna and humerus a good deal of new subperiosteal bone is often formed. The chief clinical sign is the appearance of a swelling which is tender on pressure. When in association with a rib the swelling in most cases rapidly increases in size and a cold abscess is formed.

The diagnosis may be very difficult in children especially in the tibia for an X ray shows a periostitis very similar in many respects to that seen in syphilis. Clinically the swelling may in the early stages feel firm and not unlike a sarcoma but the X ray will differentiate between a growth and tuberculous periostitis. If an abscess is present aspiration of the contents will confirm the diagnosis as the tubercle bacillus can always be found provided sufficient time and trouble are taken in looking for it. If further confirmation is needed the pus may be injected into a guinea pig.

*Treatment*—Beyond aiming at improving the general resistance of the patient and dealing with any abscess which may develop there is little to be done except in disease of a rib. Here the cancellous bone very rapidly becomes infected and treatment should aim at removing all the diseased bone by excising the affected portion of the rib. A sinus will persist for a little time but the prognosis as regards recovery is good.

## TUBERCULOUS OSTITIS

This is the most common form of disease in bone produced by the tubercle bacillus and it develops in the cancellous tissue in either the

metaphysis or the epiphysis itself. Most common in children it is also seen in adults when the diagnosis may be more difficult.

**Pathology**—The bacillus is deposited in most cases in the same soft new bone at the metaphysis close to the epiphyseal cartilage in which an acute infective osteitis commences. The pathology is in all respects similar to the development of a tuberculous lesion in any other tissue and varies of the bone is produced by this process. The formation of sequestra is rare but when they do occur they are small and friable and lie in a mass of tuberculous caseous granulation tissue. Sclerosis of the surrounding bone is limited in degree for the tuberculous process seems to inhibit the formation of bone rather than stimulate it, as do most other chronic infections. Occasionally a large sequestrum is formed lying in a mass of granulations and caseating material. This condition is known as *caries necrotica* and such a sequestrum must be removed before the lesion itself will heal. Whilst a tuberculous osteitis may remain more or less encysted for a considerable length of time it tends slowly to progress and by destroying the surrounding bone reaches the periosteum and forms an abscess which strips this up from the bone. Owing to its close proximity to a joint there is always the liability of the epiphysis becoming involved, thus entailing the danger of infection spreading directly into the joint and producing a tuberculous arthritis. An acute tuberculous osteitis becomes the seat of this form of disease. The outstanding clinical sign of a tuberculous osteitis is similar to that of a Brodie's abscess namely a dull aching pain which is intermittent in character. Unless the diseased bone is superficial no local signs will be detected for there is neither oedema nor redness of the skin and the condition may not become manifest until the adjacent joint shows signs of involvement.

When the phalanges or metacarpals are affected the condition is known as tuberculous dactylitis. A portion of the finger or toe becomes enlarged, fusiform in outline and painful. Within a short period the skin over the affected bone appears smooth and shiny and the pain more constant whilst before long it becomes red and tender and an abscess forms. The disease commences in the cancellous tissue of the phalanx producing a typical erosion or caries and the compact one then becomes involved. As this is destroyed new bone is laid down beneath the periosteum making it appear that the bone has been expanded. In many patients this form of tuberculous osteitis involves more than one bone at the same time and although it may settle down quietly an abscess forms in the majority of cases. Interference with growth commonly occurs leaving the affected finger shorter than the others.

The prognosis as regards this particular lesion is good. Occasionally it may become quiescent without any abscess developing but even if this latter does form and burst it always heals up when the underlying disease in the bone has resolved. Sometimes a fair-sized sequestrum is formed and may require removal. Whilst fixation upon a splint or in plaster is in theory desirable in practice it is difficult to carry out

on account of the size of the child's finger, and the condition does not appear to suffer from failure to immobilise the digit.

After the phalanges the bones of the tarsus are most often the seat of a tuberculous osteitis but here owing to the proximity of the tarsal joints such a focus of disease is more liable to produce serious consequences in that these joints are almost certain to become infected. The scaphoid or calcus or cuboid are the favourite sites of infection. Disease in these bones is always accompanied by an abscess which may discharge through the skin to the exterior or into the joints of the tarsus. A sinus will develop and may continue to discharge for many months but with infants treated under good conditions in the country such a track always heals eventually. The condition of *caries necrotica* is seen most often in the tarsal bones and removal of the sequestrum which is formed becomes necessary before the lesion will heal. Under modern conditions such a tuberculous osteitis usually does well and in the child amputation should hardly ever be necessary though in the adult this must as in disease of the ankle joint often remain the method of choice.

### SYPHILITIC DISEASE OF BONE

Syphilitic disease of bone in all its forms is comparatively rare at the present day in consequence of the much improved methods of treatment, which have been employed in dealing with early syphilis during this century. These lesions vary somewhat in congenital and acquired syphilis.

#### ACQUIRED SYPHILIS

The disease may manifest itself in several ways (1) osteoscopic pains (2) periostitis (3) diffuse osteitis and (4) gummata.

1 *Osteoscopic Pains* occur in secondary syphilis especially in the bones of the lower limbs. They are of little importance and rapidly disappear as the patient comes under the influence of treatment. They are due to a transient subacute periostitis.

2 *Periostitis* occurs in the late secondary and early tertiary stages in which a localised inflammation of the periosteum and bone beneath develops. There is an area of tenderness over the affected portion of the bone which becomes painful at night when the limb gets warm in bed. It is seen most commonly on the subcutaneous surface of the tibia and appears to develop in many instances after some minor injury. Such a periostitis usually clears up leaving little permanent change but sometimes in the process of repair a certain amount of new bone is laid down which becomes sclerosed thus forming a *periosteal node* (Fig 540).

In later tertiary syphilis periostitis instead of being localised in this way to one small portion of the bone may involve the whole shaft, the middle of which is affected more extensively than either end.

3 *Diffuse Osteitis*.—This is the most common type of lesion in the tertiary stage. It may be associated with the formation of gummata.

and a considerable periosteal inflammation or may be a pure diffuse osteitis. The condition starts in the middle of the shaft and spreads to either end. The bone gradually becomes very much thickened and sclerosed and the medullary cavity obliterated. The tibia is the most frequent site the bone becoming bowed anteriorly. In consequence of the sclerosis the vessels in the Haversian canals are constricted and this together with the obliterative endarteritis which is present in all



FIG. 340  
Syphilitic periosteal node at the upper end of the tibia, the rest of the bone being normal.



FIG. 341  
Generalized periostitis of the ulna due to congenital syphilis in a young child.

arterial lesions interferes with the blood supply to such an extent that necrosis of bone is liable to occur. Should a pyogenic infection subsequently be superadded sequestra will form and may take a long time to separate. Such a diffuse osteitis occurs most commonly in children infected with congenital syphilis when the typical sabre tibia is produced.

This diffuse osteitis when it involves the nasal bones in infants is nearly always complicated by a secondary pyogenic infection and the purulent discharge from the nose and the marked damage to bone is due to this as much as to the syphilitic osteitis. In the cranium a diffuse osteitis is often associated with a superficial gumma which is likely to burst on the surface and become secondarily infected after which necrosis occurs in the sclerosed bone.

**Gummata.**—Gummatous changes may show themselves in several ways —  
1 In association with a diffuse osteitis

2 *Subperiosteal*.—These may be either single or multiple and they are seen most often in the sternum the skull and the hard palate. When they burst and discharge their contents they are liable to become secondarily infected and extensive necrosis of bone will occur. Around this necrosed bone the sclerosis which takes place may prevent the sequestrum from separating and the ulcers may continue discharging for several years. In the skull the pericranium surrounding the necrotic area becomes gummatous and at the same time the subjacent bone undergoes sclerosis.

Periosteal gummata are also seen in the hard palate where they reveal themselves as painless soft swellings which after rupture leave an area of necrosing bone. After the sequestrum has separated there remains a perforation of the palate which results in a direct communication between the nasal and buccal cavities.

3 *Central or Localised Gummata* may be seen in acquired syphilis but are most common in children with congenital disease. This central gumma develops quite insidiously in children of about 10 to 12 years of age in the cancellous tissue of the metaphysis at the ends of long bones especially the upper end of the tibia. A curious condition of the bone is produced resembling in many ways a tuberculous osteitis or a Brodie's abscess and, should it be accompanied by new bone formation beneath the periosteum it may closely simulate an osteogenic sarcoma. The site at which such a gumma develops is close to the epiphyseal cartilage and the neighbouring joint is sometimes distended by a painless effusion.

*Clinically* the swelling of the joint may be the only obvious sign and the sole evidence of any osseous disease is that the patient complains of a dull ache in the end of the bone. Often no other sign of congenital syphilis is present. The absence of severe pain and of any characteristic findings in an X ray should raise the suspicion of syphilis. The diagnosis from tuberculous osteitis and Brodie's abscess should be easy as in the latter there is always a certain amount of surrounding sclerosis. An early sarcoma, before any periosteal bone has been formed may give rise to difficulty in diagnosis. If the Wassermann reaction is negative the diagnosis can be decided only by watching the effect of anti-syphilitic treatment. In congenital syphilis other manifestations of the disease may be apparent though this is not always so the central gumma perhaps being the only syphilitic lesion.

### CONGENITAL SYPHILIS

Various other bone lesions due to infection by the *Treponema pallidum* which are peculiar to congenital syphilis are seen though they are very rare at the present day.

1 *Periosteal*.—The formation of bone beneath the periosteum of the frontal and parietal bones occurs producing thereby the so-called Parrot's nodes (Fig 542) and these by their situation around the anterior fontanelle give rise to what is known as the 'hot cross bun' appearance of the skull. In the early stages this new bone formation is soft and if treatment is given will almost entirely disappear but

if left it becomes dense and sclerosed and remains as a persistent deformity.

2 **Craniotabes** consists in absorption of the bony tissue of the cranium, so that the bones are thinner. It occurs during the first six months of life.

3 A **gummatous osteitis** may develop in the phalanges producing **dactylitis** very similar in appearance to that seen in tuberculous osteitis of the fingers. The progress of the disease is often quite free from pain but as often as not it ends with a discharging sinus which may take some time to heal.

4 **Symmetrical Overgrowth** of the tibia occurs together with **enostomal nodes**. The length of the tibia is out of proportion to the length of the femur. This condition was described by Clutton who observed it in association with the painless synovitis of the knee joint which bears his name.

5 **Epiphysitis** or **syphilitic osteochondritis** was at one time a fairly common lesion in infants with congenital syphilis but it is very rare at the present day. It consists in a **gummatous infiltration** of the epiphyseal cartilage with the formation of **osteoid tissue** so that as a result of an **obliterative endarteritis** the **vascular tissue** in this situation becomes replaced with a **yellowish material** and later by **granulation tissue**. In consequence a **separation of the epiphysis** though it rarely happens may take place. When the epiphysis does separate the limb hangs useless in a condition known as **syphilitic pseudo-paralysis**. Under these circumstances **secondary suppuration** has been known to occur. This particular epiphysitis develops about the third month and it is characterised by an enlargement of the epiphysis which in contrast to rickets involves to some extent the diaphysis. It is nearly always symmetrical and, as in rickets the wrists, knees and ankles are the sites most commonly involved.

In addition to the enlargements at the ends of bones there are **tenderness** and **pain** on attempted movement. An X-ray of the affected portion will show **irregularity** and **widening** of the epiphyseal line but no characteristic feature. The diagnosis should usually be easy as the condition develops in an infant at an earlier age than rickets and the **Wassermann reaction** is always positive. Scurvy is likely to occur in a child of about the same age but the absence of **hemorrhage** from the gums and in other situations should simplify the diagnosis.



FIG 542

Congenital syphilis. Gums of frontal bone.

*Treatment*—All syphilitic lesions of bone require a thorough course of treatment such as would be given for any other manifestation of the disease. In a diffuse osteitis with periostitis these measures may fail to relieve the pain and guttering the bone to lay open what remains of the medullary canal thereby relieving the tension within the bone will be necessary.

## DEFICIENCY DISEASES OF BONE

### RICKETS

Rickets is a nutritional disease met with in children in whom it seldom develops before the age of 6 months or after the age of 18 months. It is seen in its worst forms in the slums of great cities though it may develop in children brought up under the best of housing conditions. It is more likely to occur during a severe winter than in the spring or summer. It is produced by a variety of causes the principal of which are the absence from the diet of an adequate amount of fats containing the fat soluble vitamin D a deficiency of calcium salts and a lack of sunshine and fresh air. Breast feeding does not render the child completely free from the risk of rickets but greatly reduces the incidence.



FIG. 543

Femur and tibia from a case of rickets showing the characteristic changes described in the text.

*Clinically* the symptoms may be divided into two groups the general or early and the late or those affecting the osseous system.

*General.*—The onset is gradual. The child with rickets is fat and flabby in most instances though if there has been much interference with its diet it may be thin and emaciated. It becomes irritable cries more than is normal and is liable to attacks of gastro-intestinal disturbance evinced by vomiting and diarrhoea, the stools being green and slimy. Bronchitis is a frequent manifestation. Sweating about the head and throwing off the bed-clothes at night are characteristic. The abdomen is protuberant, the spleen sometimes enlarged and palpable. Any attempts to sit or walk are very much retarded. Eruption of the teeth is delayed and when they do appear they are liable to early decay unless adequate treatment is given.

*Osseous Changes.*—The principal changes take place in the region of the epiphyseal cartilage and newly formed bone in the metaphysis (Fig. 543). The epiphyseal cartilage becomes enlarged and irregular

whilst columns of cells are laid down in an irregular form and ossification around them takes place in a disorderly manner so that masses of cartilage cells may be seen extending into the newly formed bone which is itself poorly calcified and mixed with areas of fibrous tissue. The number of blood vessels running through this area is increased. It is in consequence of these changes that the epiphyseal cartilage on section appears to be wide and irregular instead of a thin line with a clean-cut edge in contact with the metaphysis such as occurs in the normal bone. But in addition to these alterations in the formation of bone at the epiphyseal cartilage the diaphysis becomes softened from the absence of a sufficient amount of calcium salts and as the result of muscular action and weight bearing the bones are liable to bend and develop deformities of various kinds. When the underlying cause is treated ossification becomes normal and the bones harden up again. In certain bones attempts are made to strengthen the weakened areas by the formation of new subperiosteal buttresses and these when the active disease has been cured may remain as a permanent condition. When rickets has persisted for a prolonged period without proper treatment the bones appear to lose completely the power of proper development and the child remains permanently dwarfed. Many mild deformities correct themselves and seldom at the present day are any serious examples seen. The most characteristic clinical sign of rickets is an enlargement of the ends of the bones in the region of the epiphysis and this can be seen most easily at the lower ends of the radius and ulna in which situations there may be some tenderness. Changes in the thorax are visible in the enlargement of the costochondral junctions of the ribs which produces what is called the *rickety rosary*. The softened ribs may be drawn in by the diaphragm so that a groove on each side of the thorax is produced known as *Harrison's sulcus*. At the same time the sternum appears more prominent giving rise to the condition of *pigeon chest*. In the skull the vault may be enlarged owing to thickening of the frontal and parietal bones upon which bosses develop the anterior fontanelle remaining open many months after the eighteenth when it should in the normal way be closed. Deformities of the spine kyphosis and scoliosis seldom develop as the result of rickets but in the pelvis a diminution of the antero-posterior diameter may in after life in women complicate pregnancy.

The tibia is the bone which exhibits deformities in rickets more commonly than any other (Figs 544 and 545). There is an increase of the normal inward curve at the junction of the lower and middle thirds and this may give rise to an appearance of genu varum or bow legs. In the child, in whom active rickets has been allowed to persist for a long time without treatment the tibia may also develop a marked anterior bowing in the same position, with the formation of a large posterior buttress devised to strengthen it. In the femur the normal antero-posterior curve may be increased and a knock knee develop whilst at the upper end the neck may bend and a coxa vara result. Deformities of the upper limb are seldom seen except in children who have been neglected, when the bones will be bent partly by muscular



action and partly by the weight of the body in crawling. When a fracture occurs in rickets the bone is liable to break across only a part of its circumference while the remainder bends. Such a condition is called a *greenstick fracture*.

**Treatment**—The first essential is to cure the active disease by attention to the diet and general hygiene of the child. It requires plenty of fresh air and sunshine whilst its diet needs the addition of cod liver oil or vitoleum cream which contain the vitamins necessary to cure the condition. The only certain evidence that active rickets has been cured is that afforded by an X ray of the epiphyseal line



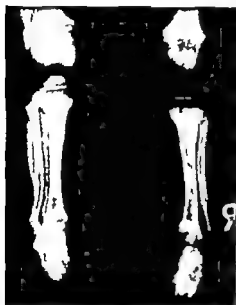

FIG 544

Antero-posterior view of the bones of the lower extremity illustrating the X ray appearances in rickets.



FIG 545

An older child than that in Fig 544 with more advanced changes.

If any operative treatment for the correction of a deformity is contemplated such an X ray examination must always be carried out for no forcible correction is permissible in the presence of active rickets on account of the risk of non union occurring subsequently.

The mild deformities of the bones require no treatment for when the active disease is cured these harden up and gradually resume their normal shape. This is well illustrated by the fact that children with marked deformity of the tibia will in the course of nine to twelve months grow perfectly normal. There is therefore no need to restrict the child's activities by the application of splints to keep it off its feet. If it is necessary to correct a deformed tibia by operation this can be carried out by osteoclasis which consists in the production of a sub periosteal fracture of the bone by forcible manipulation the limb being subsequently fixed in plaster in the corrected position until union has occurred.

Knock knee or genu valgum if of minor severity is corrected

automatically as the child grows when the active signs of rickets have ceased. In older children it may be necessary to provide knock knees by the age of 5 or 6 years if it is then necessary to perform an osteotomy of the femur the limb being subsequently splinted in the corrected position until union has taken place.

### ADOLESCENT RICKETS

This is a disease of which the etiology is at present unknown. The changes which occur in the bones are similar in many respects to those which are seen in rickets in an infant. It develops about the age of 12 to 15 years and the patient is usually brought for advice on account of the development of some deformity such as a genu valgum which has appeared within a few months. The children who develop rickets at this age are mostly pale-faced lethargic individuals with a history of repeated intestinal or pulmonary upsets in earlier life. The diagnosis between adolescent and renal rickets is often very difficult and must depend upon an estimation of the blood urea.

*Treatment* is very unsatisfactory. Fresh air and a good mixed diet with the addition of irradiated ergosterol will often show irregularity of the condition but it takes a long time before there is any noticeable improvement and a skigram will often show irregularity of the epiphyseal line for a year or more. Cod liver oil is very uncertain in its action and cannot be relied upon to cure the disease in the same way that it does in the infant. Any deformity such as genu valgum requires correction by an osteotomy but the limb needs the support of a suitable splint for many months afterwards as the deformity has a tendency to recur.

### RENAL RICKETS

This disease is one in which changes occur in the skeleton with the production of deformities similar to those of ordinary rickets in a child who is suffering from chronic interstitial nephritis. It may develop at any age up to about 15 years. These children are pale in colour, lethargic and have a very dry skin. A history of polyuria with nocturnal frequency is invariably obtained and an examination of the urine reveals a low urea concentration and an examination of the blood shows an increase up to as much as 160 to 200 mg per 100 c.c. of blood. Seldom is any history of an acute attack of nephritis obtained and nothing is known as to the etiology of the renal disease. Enlargement of the epiphyses is the first sign and this is followed by the development of various deformities of which the most common is genu valgum. As the disease progresses separation of the epiphyses gradually occurs so that the child is unable to walk. These separations are seen most commonly at the lower ends of the radius femur and tibia.

*Treatment* is of little avail for the kidney disease slowly progresses until the patient dies of uræmia although it may be many years before this takes place. The lower limbs can be straightened by gradual splintage and then with light calipers the patient may be enabled to

get about for a time. Open operations to cure any deformity are fraught with the risk of death from uræmia brought on by the administration of an anæsthetic.

### OSTEOMALACIA

**Osteomalacia** is a very rare disease met with in pregnant women. There is a slow absorption of calcium from the bones, which become rarefied to such an extent that bending or spontaneous fractures may take place. The medulla is very vascular and hæmorrhages are liable to occur. As these are absorbed clear cystic spaces are left scattered about in the medulla. The bones of the pelvis and the vertebrae are first involved, though in the later stages of the disease any part of the skeleton may show similar changes. In process of time the cortical bone becomes absorbed until it is represented only by a thin shell filled with hæmorrhagic areas alternating with clear spaces scattered amongst fibrous tissue. The condition progresses very slowly and may have intermissions, becoming progressively worse after each pregnancy. As the result of the softening the bones of the pelvis may sink inwards, producing thereby the triradiate pelvis which will prevent any natural delivery. In time the limbs become bent and deformed so that the patient is unable to get about. No treatment has any influence upon the progress of the disease. Removal of the ovaries and abortion both fail to have any influence in checking the gradual softening and bending of the bones.

### SCURVY

**Scurvy** is a nutritional disease resulting from the absence from the diet of vitamin C which is contained in fresh fruit and green vegetables. Its essential features are a general failure of health and hæmorrhages into various tissues especially the gums. It is seen in the infants of well-to-do parents who have been brought up on artificial foods without the addition to their diets of suitable fruit or vegetable juices. Owing to the vast improvement which of recent years has taken place in the knowledge of the public as to how infants should be fed it is rarely seen. In mild cases there may be a tendency for the child which probably shows signs of rickets to have spongy gums that bleed easily. When the disease has fully developed the child is irritable, the gums bleed and hæmorrhages from the bowel may occur. Complaint may be made of vague pains in the limbs. At the situations where pain is complained of tender swellings develop close to the epiphyses. Should hæmorrhage occur into the medullary canal pain may be very severe. The swellings are subperiosteal hæmorrhages which may be large in amount stripping the periosteum from off the shaft for a considerable distance and even leading to a separation of the epiphyses from the diaphyses (Fig. 546). The diagnosis of infantile scurvy is generally very obvious though it may be mistaken for hæmophilia. If the subperiosteal hæmatoma has become organised, the tumour which results is liable to lead to a diagnosis of osteogenic sarcoma though this can always be disproved by an X ray examination.

which in scurvy will show a thin layer of bone beneath the periosteum which has been separated from the main bone (Fig 547). In the days of sailing-ships and among troops in time of war scurvy was quite commonly seen and hæmorrhages both intramedullary and subperiosteal were frequent.

*Treatment*—This disease responds to treatment as soon as fresh fruit and vegetables are added to the diet and it can always be prevented by the routine addition of orange juice in feeding an infant. Any subperiosteal hæmorrhages which occur are absorbed without permanent



FIG. 546

Humérus with a spindle-shaped swelling, the result of a subperiosteal hæmorrhage in scurvy. This has caused a separation of the epiphysis from the head.



FIG. 547

The X ray appearance of a subperiosteal hæmorrhage in scurvy. Note the fine line of ossification beneath the raised periosteum, and a slight anterior shift of the epiphysis.

III effects though the limb requires rest by fixation on a splint during the painful stage

## DISEASES OF UNKNOWN CAUSATION

### ACHONDROPLASIA

Achondroplasia is a not uncommon congenital disease of bone which whilst not always hereditary may occur in more than one member of a family and also in succeeding generations. Nothing is known as to the factors which are responsible for its occurrence. The essential change is one of abnormally premature ossification of cartilage bones whilst membrane bones behave in a normal manner. In consequence of these alterations the achondroplasia is very much dwarfed.

*Clinically* the appearance is characteristic. The vault of the skull develops normally but owing to the abnormal ossification of the base it is very much out of proportion whilst premature synostosis of the sphenoid results in a depression of the bridge of the nose not unlike that seen in congenital syphilis. The limbs are stunted in comparison with the trunk and the epiphyses at the ends of the long bones are enlarged, giving an appearance very similar to that of rickets while the diaphyses are shortened. The fingers are spread widely apart owing to divergence of the metacarpal bones producing the so-called trident-hand. The child stands with a marked lumbar lordosis owing to the presence of a coxa vara. These children are perfectly healthy both bodily and mentally and apart from their diminutive stature develop in a normal fashion. No treatment has any influence upon the development of the bones. Many of these children later in life earn their living in a circus or on the stage as comedians.

### ACROMEGALY

Acromegaly is an uncommon condition which affects principally the bones of the skeleton in young adults. It results from an hyperplasia or adenoma of the anterior lobe of the pituitary body the increased secretion of which produces a symmetrical overgrowth of the skeleton. The hands and feet are enlarged and thickened and the bones hypertrophied. Should the disease commence before the epiphyses have united there may be a great increase in length of the shafts of the bones and many giants are excellent examples of this condition. The forehead and orbital ridges are prominent and the nose is enlarged and broadened. Both the upper and lower jaws become very prominent and the lower lip thickened and overhanging the whole facial expression being most unpleasing.

X rays will reveal an enlargement of the sella turcica and in consequence of the proximity of the optic chiasma, an optic neuritis with partial loss of the visual field is a common complication.

A patient with this disease generally suffers from headaches lassitude and a tendency to sleep excessively; the appetite both for solids and fluids also being above the normal. Loss or diminution of sexual power is usual in men and amenorrhoea develops in women. The progress of the disease is very gradual but by the time it has fully developed the whole aspect of the patient is characteristic.

Treatment is of little value and entirely symptomatic. The removal of the tumour of the anterior lobe of the pituitary will at times produce an improvement at any rate in the field of vision should this be seriously affected, but the mortality of the operation is a deterrent factor.

### OSTEITIS DEFORMANS OR PAGET'S DISEASE

This condition described originally by Sir James Paget is a disease in which there is softening and enlargement of certain portions of the skeleton followed by bending and hardening with which is associated a considerable amount of bone pain. Although it may start in young adults it is most often seen in men of about fifty years of age women

being less often affected. Its etiology is quite unknown but it is generally considered to be a chronic inflammatory condition which at first leads to a decalcification and softening of the bones concerned. This softening is followed by a hypertrophy and thickening of the bones which again become calcified being then very much enlarged and deformed (Figs 548 and 549). Whilst at first this osteitis may be localised to only one portion of the bone it gradually spreads and the medullary cavity eventually becomes entirely obliterated. Any of the bones of the skeleton may be affected but there appears to be a predilection for the tibia, femur, vault of the skull and bones of the



FIG. 548

Early radiographic changes in osteitis deformans.



FIG. 549

Late changes in osteitis deformans.

pelvis. It may begin in one tibia many years before any other bone shows a sign of the disease.

The first change is an alteration of the bony trabeculae which lose their normal arrangement. The compact bone becomes thicker though its density is much diminished, and the periosteum is hypertrophied. As the disease progresses these softened bones bend but later regain their rigidity as they harden up. The tibia is much thickened more especially in the upper part and then bends. The skull bones are also thickened. If a chronic osteitis the nature of which is obscure commences in one bone the diagnosis may often be settled by X raying the skull or pelvis which will reveal the mottled appearance so characteristic of this disease. The enlargement of the skull will result in the patient's need to buy hats of constantly increasing size. When the disease has become fairly general he stands with a rigid kyphosis the head carried well forwards and the lower limbs anteriorly. As the condition progresses he loses height and be-

so bent up that walking is difficult. Although the vault of the skull is so commonly affected in this disease the facial bones seldom show much change. The patient complains as a rule only of pain in a bone or bones. This may get gradually worse and at times be almost intolerable. Fractures seldom occur but should they do so union takes place satisfactorily. An osteogenic sarcoma is peculiarly liable to develop in a patient who has suffered from this disease for many years and such growths which are of the spindle-celled variety have the usual prognosis associated therewith. Death apart from the development of a sarcoma takes place from some other disease and these

patients owing to the rigidity of their chests are very liable to develop pulmonary complications.

*Treatment* — Nothing will stay the progress of osteitis deformans but it may take many years to develop to the stage when

the patient presents the classical appearances. The pain may be relieved by certain measures such as small doses of thyroid and X rays which occasionally give relief. If the pain becomes so bad that the patient is prevented from sleeping at night and from walking about guttering of the shaft to relieve the intramedullary tension will sometimes give considerable relief at any rate for a time whilst if the tibia is much bowed an osteotomy will correct the alignment and at the same time relieve the pain. Fractures if they occur require treatment in the usual manner until union is firm. When a sarcoma develops amputation or treatment by



FIG 550

Osteitis fibrosa in the lower end of the femur

FIG 551 (inset)

Osteitis fibrosa in the inner end of the clavicle.

X ray therapy may be called for to relieve pain. Death takes place as in any other growth of this nature from metastases in the lungs.

### OSTEITIS FIBROSA

Osteitis fibrosa or fibrocytic disease of bone was first described by von Recklinghausen in 1891. It is characterised by the formation of cavities in the bone the cancellous tissue and medulla being absorbed and replaced by a vascular tissue containing giant cells which lines the walls of the cysts (Figs 550 and 551). These are formed by the absorption of blood from the sites in this tissue where hæmorrhages

have taken place. It occurs in children or young adults and two types are seen.

1 **The Solitary Bone Cyst** met with in long bones especially at the upper end of the femur or the upper half of the shaft of the humerus. Slight pain may call attention to its presence and this is revealed by an X ray which shows a clear area in the centre of the affected bone with thinning of the cortex. Again a spontaneous fracture may occur with little or no violence in a bone which has been unsuspected of being in any way abnormal (Fig 552).

**Treatment**—When a fracture occurs through such a cyst union may take place without any trouble and the cyst is thereby cured. If however this does not happen or the cyst is discovered by X ray the bone must be exposed and its contents curetted out. Bone grafting to fill up the cavity may hasten a cure but is not essential.

These cysts may contain blood and be lined by a vascular membrane containing typical giant cells of the osteoclast type or they may be filled with a clear yellow fluid.

2 **Generalised Osteitis Fibrosa**.—This type of disease is very rare. It may affect any of the bones but usually starts in one month or years before any other shows evidence of being affected. It differs from the solitary bone cyst in that it is associated with changes in the parathyroids. In some patients the adenoma of the parathyroid can be palpated, but it is not usually discovered until an exploration is carried out. As the result of its excessive secretion calcium is absorbed from the bones into the blood stream the content of which rises to as much as 16 mg per 100 cc.

Pain in a bone calls attention to the condition which is revealed by X ray. Spontaneous fracture may occur as in the solitary cyst and unites in the same way (Fig 553). Exploration of the cyst shows it to contain a clear yellowish fluid but curettage alone does not cure the lesion which may progress in the surrounding bone. Treatment consists in exploration of the parathyroids and removal of the adenoma after which the disease of the bones will



FIG 552

X ray appearance of a single cyst in the upper end of the humerus, which has successfully united after a pathological fracture.



FIG 553

A radius showing the changes due to osteitis fibrosa in the greater part of its extent, and union after fracture.

removal of the adenoma after which the disease of the bones will



automatically improve. Medical treatment otherwise has no influence upon the disease.

### FRAGILITAS OSSIUM OR OSTEOGENESIS IMPERFECTA

*Fragilitas ossium* is a congenital disease of bone in which there is a liability to the occurrence of fractures on the slightest provocation. It appears to develop in early childhood (Fig 554) but is occasionally present in a newborn infant. There is a defective development of the



FIG 554

A small child with multiple deformities following fractures in *fragilitas ossium*.



FIG 555

An x-ray picture of the child in Fig 554.

compact tissue so that the bones are brittle and shell like. Nothing is known as to its causation. The fractures which occur are painful but similar to others except that they unite very slowly and then in a bad position if they have not been splinted continuously. When first seen these children have usually had many fractures and apart from the fact that their sclerotics are sky blue in colour little else is to be found. The diagnosis of *fragilitas ossium* is not usually made until several fractures have been sustained (Fig 555). Many of these infants die when quite young but others appear to outgrow their tendency although they are liable to be left with distorted and atrophic bones which are quite incapable of fulfilling their normal function.

No treatment beyond that of the fractures is of any value. Many extracts of the ductless glands have been tried but they have no influence upon the condition of the bones.

### OSTEOCHONDRITIS

*Osteochondritis* is a condition affecting certain bones during the period of growth of which little or nothing is known either as to etiology or pathology. It is supposed by some to be a mild chronic infective process whilst others consider it to be a response to some slight trauma, which produces an interference with the blood supply of the affected portion of bone. In none of the variety of conditions which can be grouped under the title of *osteochondritis* does suppuration ever take place and therefore it is probable that the suggestion of trauma as the primary cause is the more likely one.

### PSEUDOCOXALGIA

Pertthes disease is an affection of the hip joint seen in children between the ages of 5 to 10 years. In its signs and symptoms it much

resembles a tuberculous arthritis and up to thirty years ago was always diagnosed and treated as such. Nothing is known as to its etiology or pathology but it is certainly not a tuberculous condition.

The child who is fit and well nourished is found to have developed a limp and to complain of a pain in one hip joint. The onset is insidious and seldom is there any history of an accident even of the most trivial nature such as is common in a child of this age. The patient is a boy more often than a girl.

*Clinical Signs*—Examination shows a perfectly healthy child who walks with a limp. The movements of the hip joint unlike those of a tuberculous arthritis are not limited in every direction. Flexion is nearly full in range whilst abduction in flexion is very much limited, if not entirely abolished (Fig 556). All the other movements are restricted in range as the result of involuntary muscular spasm. The great trochanter is more prominent on the affected than on the sound side and a fullness can usually be felt in Scarpa's triangle over the head of the femur. A positive



FIG. 556

A boy illustrating the limitation of abduction during flexion of the hip which is so characteristic a sign of pseudocoaxalgia.



FIG. 557

X-ray appearance in an early stage of pseudocoaxalgia. Note the increased density in the right femoral head and the commencing flattening.

head of the femur and the acetabulum appear wider than normal (Fig 557). At a later stage the epiphysis is seen to be fragmented whilst the neck of the femur has become thickened. Little difficulty should be experienced in making a correct diagnosis for the whole clinical picture is quite unlike that seen in a tuberculous arthritis.

*Treatment*—If adequate treatment is instituted at an early date completely normal function should be obtained. Rest in recumbency

with a fixed extension is essential. No weight-bearing of any kind must be permitted until the skiagram shows that the bones concerned have recovered their normal density. Such treatment needs to be maintained for a period of twelve months or perhaps longer.

FIG. 558

The late results of poor treatment in pseudo-coxalgia in the left hip. Note the great broadening of the neck of the femur and the bad re-formation of the head.

some extent. It does however maintain a smooth articular surface fitting the acetabulum the upper lip of which grows out a little to accommodate the slightly enlarged head.

### KÖHLER'S DISEASE

This is an osteochondritis affecting the tarsal scaphoid. It commences most commonly in boys about the age of 4 or 5 years. The onset is sudden, the child limping and complaining of pain in the foot. The dorsum of the foot over the scaphoid becomes swollen, hot and tender symptoms which in many ways resemble those of a tuberculous osteitis of this bone. An X ray shows the scaphoid to have a bony outline smaller than that of the other foot. The nucleus is denser, flattened and sometimes fragmented. It can be differentiated from a tuberculous osteitis by the fact that neither is there rarefaction of the bone nor any loss of density in the other bones of the tarsus (Fig. 559).

*Treatment*—If the symptoms are very marked the foot requires fixing in plaster for a month otherwise all that is necessary is to keep the tarsus strapped until symptoms subside and an X ray shows that the bone has recovered its normal outline.



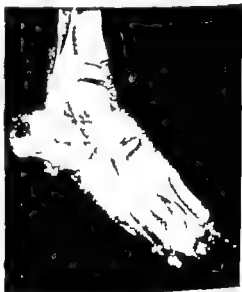

FIG. 559

X-ray appearance in Köhler's disease.

## SCHLATTER'S DISEASE

This condition is seen most often in boys at school and everything points to it being traumatic in origin. The upper portion of the tibial tubercle is lifted up from the underlying shaft of the tibia by the pull of the ligamentum patellæ. Pain, swelling and tenderness are the clinical signs whilst the tubercle itself appears to be enlarged. An X ray will show it lifted up from its base and at times also fragmented (Fig. 500).

*Treatment*—If the tender area is strapped full activity except participation in strenuous games may be permitted. In most patients



FIG. 500

X-ray appearance in Schlatter's disease

FIG. 501

X-ray appearance in Kainboch's disease

the symptoms persist for about six weeks. It is seldom necessary to fix the limb in plaster of Paris.

## SCHEUERMANN'S DISEASE

This condition is an osteochondritis affecting the epiphyses of the vertebrae in young children. It is likely to produce later a kyphosis as the result of disturbed development of the vertebrae unless the child is treated in recumbency during the active stage. Unfortunately many children have already developed a kyphosis before advice is sought.

## KAINBOCH'S DISEASE

This is a condition somewhat similar to Köhler's disease which develops in the semilunar bone of the wrist. It differs however in that it occurs in the adult and not the child. Injury appears to have a close relationship to its occurrence. Pain and limitation of movement with muscular spasm and tenderness over the dorsum of the wrist are complained of. The X ray shows flattening of the semilunar bone with areas of apparent increased density (Fig. 501) in other words an aseptic necrosis of this bone. Treatment consists in fixation in plaster

with a fixed extension is essential. No weight-bearing of any kind must be permitted until the skiagram shows that the bones concerned have recovered their normal density. Such treatment needs to be maintained for a period of twelve months or perhaps longer.

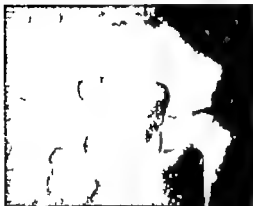

FIG. 558

The late results of poor treatment in pseudo-gonitis in the left hip. Note the great bending of the neck of the femur and the bad reformation of the head.

to some extent. It does however maintain a smooth articular surface meeting the acetabulum the upper lip of which grows out a little to accommodate the slightly enlarged head.

### KOHLER'S DISEASE

This is an osteochondritis affecting the tarsal scaphoid. It commences most commonly in boys about the age of 4 or 5 years. The onset is sudden, the child limping and complaining of pain in the foot. The dorsum of the foot over the scaphoid becomes swollen, hot and tender symptoms which in many ways resemble those of a tuberculous osteitis of this bone. An X ray shows the scaphoid to have a bony outline smaller than that of the other foot. The nucleus is denser, flattened and sometimes fragmented. It can be differentiated from a tuberculous osteitis by the fact that neither is there rarefaction of the bone nor any loss of density in the other bones of the tarsus (Fig. 559).

*Treatment*—If the symptoms are very marked the foot requires fixing in plaster for a month otherwise all that is necessary is to keep the tarsus strapped until symptoms subside and an X ray shows that the bone has recovered its normal outline.



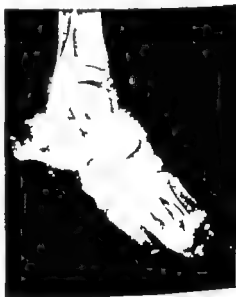

FIG. 559

X ray appearance in Kohler's disease.

## SCHLATTER'S DISEASE

This condition is seen most often in boys at school and everything points to it being traumatic in origin. The upper portion of the tibial tubercle is lifted up from the underlying shaft of the tibia by the pull of the ligamentum patellæ. Pain, swelling and tenderness are the clinical signs, whilst the tubercle itself appears to be enlarged. An X ray will show it lifted up from its base and at times also fragmented (Fig. 560).

*Treatment*—If the tender area is strapped full activity except participation in strenuous games may be permitted. In most patients



FIG. 560

X ray appearance in Schlatter's disease.



FIG. 561

X ray appearance in Keinboch's disease.

the symptoms persist for about six weeks. It is seldom necessary to fix the limb in plaster of Paris.

## SCHEUERMANN'S DISEASE

This condition is an osteochondritis affecting the epiphyses of the vertebræ in young children. It is likely to produce later a kyphosis as the result of disturbed development of the vertebræ unless the child is treated in recumbency during the active stage. Unfortunately many children have already developed a kyphosis before advice is sought.

## KEINBOCH'S DISEASE

This is a condition somewhat similar to Köhler's disease which develops in the semilunar bone of the wrist. It differs however in that it occurs in the adult and not the child. Injury appears to have a close relationship to its occurrence. Pain and limitation of movement with muscular spasm and tenderness over the dorsum of the wrist are complained of. The X ray shows flattening of the semilunar bone with areas of apparent increased density (Fig. 561) in other words an aseptic necrosis of this bone. Treatment consists in fixation in plaster

until the pain and tenderness subside. Excision of the semilunar bone may be necessary to relieve symptoms but restoration of function after operation is very delayed and in the end an arthrodesis of the wrist joint may be necessary to free the patient from a severe disability.

Osteochondritis has been and continues to be described in many bones but those given above are most commonly seen.

### **HYPERTROPHIC PULMONARY OSTEO-ARTHROPATHY**

This is a rare condition which may develop in patients suffering from any chronic pulmonary disease such as bronchiectasis though it is also seen in children with congenital cardiac disease or in adults with a chronic heart lesion. The ends of the fingers become enlarged and swollen or clubbed due to thickening of the soft tissue. Later new bone formation takes place along the shafts of the phalanges. Patients who have suffered from pulmonary or cardiac disease for many years may exhibit similar changes in the bones of the forearm and leg. The condition probably results from some toxic absorption or is produced by an interference with the return of blood from the extremities which are in a condition of constant venous engorgement. Treatment has little influence upon this condition.

### **CLEIDO-CRANIAL DYSOSTOSIS**

This is a rare familial condition in which certain membrane bones fail to undergo proper ossification. Sometimes several members of one family are affected. As the result of imperfect development of the frontal and parietal bones the anterior fontanelle may remain widely open until late adolescence. This is not a hydrocephalic condition though at first sight it may appear to be so and the child is of normal mental development. The clavicles also are only partially developed so that the shoulders can almost be made to touch in front of the thorax. This partial absence produces very little functional disability. No treatment will hasten in any way the ossification of the bones concerned. The portion of the clavicle which is undeveloped in the child remains so throughout life.

## **TUMOURS OF BONE**

Tumours of bone may be simple or malignant the latter being either primary in the bone itself or secondary to some other neoplasm.

### **SIMPLE TUMOURS**

Almost any type of connective tissue can give rise to a tumour in bone but in practice they are few in number chondromata, osteomata and osteoclastomata being the only ones which are commonly met with.

#### **CHONDROMATA**

A chondroma is a tumour composed of a lobulated mass of avascular hyaline cartilage the surface of which is covered with a layer of fibrous tissue forming a limiting membrane. The cartilage which composes it differs from the normal hyaline variety of articular cartilage in that

its cells vary in size and shape and are arranged in an irregular manner. Two types of chondromata occur in bone.

1 **Multiple Chondromata or Enchondromata** are seen in the small bones of the hands and feet although the latter are much less often affected than the former. The cartilaginous tumour begins in the interior of the shaft close to the epiphyseal cartilage and as it increases in size produces an expansion of the bone thus forming a fusiform swelling. After a time these swellings may reach a large size when they are lobulated and irregular in appearance (Fig. 562). The growth of the tumour by its pressure produces an absorption of the osseous tissue surrounding it but while this is occurring new bone is laid down



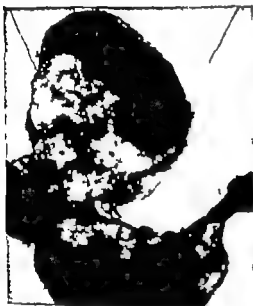

FIG. 562

Multiple enchondromata in the finger



FIG. 563

X ray appearance of multiple enchondromata in the hand.

beneath the periosteum and in this way the bone appears to have been expanded by the development of the growth within. An X ray at an early stage will show only a cyst of the bone together with destruction of the cancellous tissue and thinning of the cortical bone (Fig. 563). These tumours seldom give rise to any symptoms beyond deformity of the finger or if they have been present for a long time advice is sought on account of interference with the function of the hand or for cosmetic reasons. Occasionally a fracture through the bone affected reveals the presence of the cartilaginous tumour. Diagnosis when the tumours are of any size is easy but when the first one appears it is very similar to either a simple cyst or a tuberculous dactylitis. From the former it may be impossible to differentiate until it is explored whilst from the latter it can be distinguished by its slower period of development and the absence of any tenderness or inflammatory involvement of the skin such as is usually seen in a dactylitis.

2 **Solitary Chondromata.**—A solitary chondroma is found most



until the pain and tenderness subside. Excision of the semilunar bone may be necessary to relieve symptoms but restoration of function after operation is very delayed and in the end an arthrodesis of the wrist joint may be necessary to free the patient from a severe disability.

Osteochondritis has been and continues to be described in many bones but those given above are most commonly seen.

### **HYPERTROPHIC PULMONARY OSTEO-ARTHROPATHY**

This is a rare condition which may develop in patients suffering from any chronic pulmonary disease such as bronchiectasis though it is also seen in children with congenital cardiac disease or in adults with a chronic heart lesion. The ends of the fingers become enlarged and swollen or clubbed due to thickening of the soft tissues. Later new bone formation takes place along the shafts of the phalanges. Patients who have suffered from pulmonary or cardiac disease for many years may exhibit similar changes in the bones of the forearm and leg. The condition probably results from some toxic absorption or is produced by an interference with the return of blood from the extremities which are in a condition of constant venous engorgement. Treatment has little influence upon this condition.

### **OLEIDO-URANIAL DYSOSTOSIS**

This is a rare familial condition in which certain membrane bones fail to undergo proper ossification. Sometimes several members of one family are affected. As the result of imperfect development of the frontal and parietal bones the anterior fontanelle may remain widely open until late adolescence. This is not a hydrocephalic condition, though at first sight it may appear to be so and the child is of normal mental development. The clavicles also are only partially developed so that the shoulders can almost be made to touch in front of the thorax. This partial absence produces very little functional disability. No treatment will hasten in any way the ossification of the bones concerned. The portion of the clavicle which is undeveloped in the child remains so throughout life.

## **TUMOURS OF BONE**

Tumours of bone may be simple or malignant the latter being either primary in the bone itself or secondary to some other neoplasm.

### **SIMPLE TUMOURS**

Almost any type of connective tissue can give rise to a tumour in bone but in practice they are few in number chondromata, osteomata and osteoclastomata being the only ones which are commonly met with.

#### **CHONDROMATA**

A chondroma is a tumour composed of a lobulated mass of avascular hyaline cartilage the surface of which is covered with a layer of fibrous tissue forming a limiting membrane. The cartilage which composes it differs from the normal hyaline variety of articular cartilage in that

Its cells vary in size and shape and are arranged in an irregular manner. Two types of chondromata occur in bone.

1 **Multiple Chondromata or Enchondromata** are seen in the small bones of the hands and feet although the latter are much less often affected than the former. The cartilaginous tumour begins in the interior of the shaft close to the epiphyseal cartilage and as it increases in size produces an expansion of the bone thus forming a fusiform swelling. After a time these swellings may reach a large size when they are lobulated and irregular in appearance (Fig 562). The growth of the tumour by its pressure produces an absorption of the osseous tissue surrounding it but while this is occurring new bone is laid down



FIG. 562

Multiple enchondromata in the finger



FIG. 563

X ray appearance of multiple chondromata in the hand.

beneath the periosteum and in this way the bone appears to have been expanded by the development of the growth within. An X ray at an early stage will show only a cyst of the bone together with destruction of the cancellous tissue and thinning of the cortical bone (Fig 563). These tumours seldom give rise to any symptoms beyond deformity of the finger or if they have been present for a long time advice is sought on account of interference with the function of the hand or for cosmetic reasons. Occasionally a fracture through the bone affected reveals the presence of the cartilaginous tumour. Diagnosis when the tumours are of any size is easy but when the first one appears it is very similar to either a simple cyst or a tuberculous dactylitis. From the former it may be impossible to differentiate until it is explored whilst from the latter it can be distinguished by its slower period of development and the absence of any tenderness or inflammatory involvement of the skin such as is usually seen in a dactylitis.

2 **Solitary Chondromata**—A solitary chondroma is found most

commonly at the upper end of the femur or humerus or it may arise from the inner surface of the bones of the pelvis. Whilst this tumour commences close to the epiphyseal cartilage it does not appear to be derived from it. Although it may be present in childhood such a tumour grows very slowly and may not be apparent until adult life when either from its size or from pressure upon surrounding structures it causes symptoms. Although it is a benign tumour and is limited by a capsule it may erode the bone where it is attached. In some



FIG 164

The lower end of the femur showing the characteristic features of a solitary chondroma as described in the text.

small areas of calcification are dotted about in their substance but no true ossification takes place (Fig 557). They may undergo cystic degeneration or in the later stages become sarcomatous. When such a tumour alters its character from a simple to a malignant growth it shows this change clinically by the onset of pain and a rapid increase in size.

*Treatment*—Multiple chondromata require incision the cartilaginous growth being curetted out and if necessary the cavity then filled with a bone graft. Occasionally it may be necessary to amputate a finger if several tumours are present and interfering with the function of the hand.

The large single chondroma in theory requires excision together with the portion of the bone from which it arises. Owing to their situation this is sometimes difficult or impracticable and should they take on malignant characters their removal is certainly impossible. Treatment by amputation, radium or X-rays has then to be relied upon.

### OSTEOMATA

Two varieties occur the cancellous which are seen frequently and the ivory rarely. (For osteoid osteoma see p 98.)

1 **Cancellous Osteomata** arise from the ends of long bones close to the epiphyseal cartilage. They are supposed to be derived from bits of displaced epiphyseal cartilage and thus to be common in children who in infancy have suffered from rickets. A single tumour may develop or several may be present. The single osteoma is found most frequently on the inner side of the lower end of the femur close to the adductor tubercle or at the upper end of the tibia. It is attached by a pedicle to the shaft of the bone and its surface is covered with hyaline cartilage beneath which growth continues so long as the epiphysis remains united to the diaphysis. Such a tumour is discovered generally by accident or

as a result of the overlying adventitious bursa becoming inflamed. Less often a tendon slipping over the tumour may give rise to symptoms and lead to its discovery. The tissues over and around the osteoma are freely movable and are not attached to it though they may be displaced by its increase in size.

Multiple osteomata occur in the condition known as *diaphysal aclasia* in which tumours develop in childhood in relation to the growing ends of any of the bones and on the scapula close to the small epiphysis which appears on the margins of this bone. The condition is often hereditary and may occur in several members of a family. Only one or two tumours may be present or there may be a dozen or more (Fig 565). The development of the diaphysis of the affected bone from which the osteomata arise is abnormal for it is much increased in breadth and the condition is evidently unlike the single osteoma an abnormality of bone growth. It has been suggested that this change is due to failure of the periosteum to exercise its normal restraining influence over the growing bone which fashions it into its normal shape. In consequence the bones of the limbs are at times much altered in appearance. No symptoms occur unless the tumour by its size interferes with the action of tendons or by pressure causes pain.

In the case of both the solitary and multiple osteomata removal becomes necessary only when symptoms develop. 4 *subungual exostosis* is a cancellous osteoma which develops on the inner or outer side of the distal phalanx of the big toe beneath the nail. It pushes the nail up and is liable to become inflamed and septic. When first seen the exostosis is quite commonly covered by thickened skin which is apt to become infected. Such a tumour is considered to follow a chronic septic osteitis of the terminal phalanx of the toe though there is no proof of this.

*Treatment* consists in removing half of the nail and the exostosis beneath it. If there is any active septic process going on this must be treated first.

2 *Ivory Osteomata* are rarely seen. They originate in those bones of the cranium which are ossified from membrane and may develop on either the inner or outer side of these bones. When they grow from the inner table symptoms may arise from pressure upon the cerebrum. They are also known to develop in the orbital cavity or one of the air sinuses. If causing symptoms they require excision. An area of normal bone around is removed as the ivory osteoma is too hard for the tumour itself to be dealt with.



FIG. 565

Multiple exostoses of the tibia and fibula. An example of diaphysal aclasia.

## OSTEOCLASTOMA

This benign giant-cell tumour develops most frequently at the lower end of the femur the upper end of the tibia or the lower end of radius although it can occur in almost any bone. When it begins in the femur it starts as a central growth in one or other condyle and gradually destroys the cancellous tissue. As the tumour enlarges it produces by expansion a thinning of the cortical bone. Only very rarely does it invade the articular cartilage. Its substance is reddish brown in colour and is a mixture of fibrous tissue, blood spaces and cystic areas (Fig. 508). The characteristic feature of the histology of



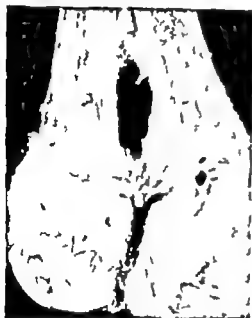

FIG. 366

The lower end of the femur destroyed by an osteolytic sarcoma.



FIG. 367

X-ray appearance of an osteogenic sarcoma.

this tumour is the presence of multinucleated giant cells lying in an openwork stroma of cells with spindle-shaped nuclei. These giant cells are derived from the osteoclasts and the tumour is therefore known as an osteoclastoma. It develops generally in early middle life and the increase in size takes place at a moderate rate. Owing to the absence of pain it has often developed to a considerable size before being recognised. A sympathetic effusion into the neighbouring joint is sometimes present if the tumour is of any size and this may obscure its presence by directing attention to the joint rather than to the growth itself. Pulsation may be elicited but the so-called egg-shell crackling is rarely if ever obtained. A skiagram shows a cystic expansion of the bone with coarse trabeculae running in an irregular manner across the diseased area. Where the growth abuts on to normal bone an attempt at sclerosis is sometimes seen as though an effort was being made to isolate the tumour and prevent its expansion into the normal cancellous tissue.



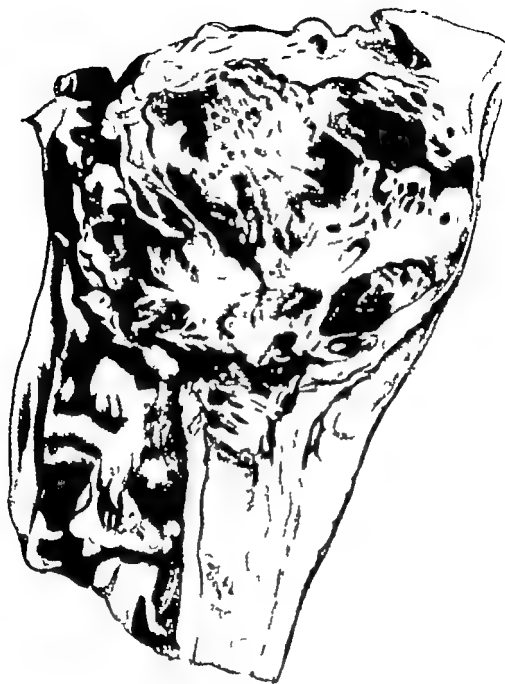

*Treatment*—There are two methods of treatment of these growths



FIG 566

A clavicle showing enormous growth of new bone in an osteogenic sarcoma.

When recognised early they respond very well to treatment by the radium bomb ceasing to grow and the bone being restored to its normal texture. In those which are too large for this treatment under a tourniquet the tumour must be explored and the growth cleared out. The walls of the cavity need to be curetted

very carefully with a sharp spoon. In some situations it will be advisable to excise completely the portion of bone involved and to replace it with a bone graft. If the tumour has destroyed an extensive area of bone or the soft tissues are already involved an amputation of the limb will be necessary as the only means of obtaining a complete cure.

## MALIGNANT DISEASE OF BONE

### OSTEOGENIC SARCOMA

This type of tumour is comparatively rare although it is the most common malignant tumour to commence as a primary growth of bone. It has long been customary to consider two types of sarcoma of bone the periosteal and the endosteal. This is a purely artificial classification. The growth may spread more towards the interior (Fig 566) in one case the so-called osteolytic type whilst in another it may spread beneath the periosteum producing what is regarded as the typical periosteal sarcoma with spicules of bone set at right angles to the shaft (Figs 569 and 570) thus giving the characteristic fan-like or radiating appearance in a skiagram (Fig 567). What influences the direction of spread of the growth is unknown. It needs to be appreciated that in only about 18 per cent of bone sarcomata is this radiating appearance seen, and that therefore it is not a characteristic of the majority of these tumours. The growth is limited by the periosteum so long as this membrane remains intact but once it is destroyed by the growth or opened by an exploratory

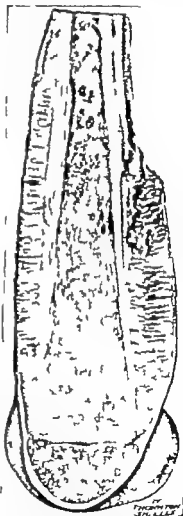

FIG 570

An osteogenic sarcoma of the lower end of the femur with the typical radiating spicules of bone.

incision invasion of the soft tissues takes place very rapidly and the development of secondary growths is hastened. Osteogenic sarcomata occur in the lower end of the femur more often than in any other situation over 50 per cent of all sarcomata of bone developing there. They are essentially seen in the young and seldom develop in an adult over the age of 30 years except in connection with osteitis deformans. Whilst on some occasions they undoubtedly appear to follow upon some minor injury the relationship of trauma to the development of the growth is not clear. The traumatic origin of a sarcoma is denied by many but sometimes the connection between the two seems so close that it is difficult to exclude the possibility.

The characteristic cell in all osteogenic sarcomata is spindle-shaped and whilst giant cells not infrequently occur they are of no importance in so far as the malignancy of the tumour is concerned. Bone sarcomata frequently present mixed constituents, bone and cartilage being commonly found in them. The blood vessels are large and thin walled being lined in some situations by tumour cells alone. In consequence of this close relationship secondary deposits are carried by the blood stream and not by the lymphatic vessels.

*Clinical History*—The development of an osteogenic sarcoma is very insidious and in the ordinary way by the time advice is sought the



FIG. 571

The clinical appearance of the region of the knee showing the swelling produced by a sarcoma of the lower end of the femur. The black marks indicate portals of entry for deep X ray therapy.



FIG. 572

A young man with a sarcoma of the scapula.

growth has already reached an advanced stage. Persistent pain in bone in a young person for no apparent reason should always give rise to the suspicion of a growth. But although this pain may not as far as the patient is concerned be an outstanding symptom there is always some history of pain if care is taken to elicit it. The tumour which is situated at the end of a bone close to the epiphysis has a smooth surface and gives a sensation only of enlargement of the end of the bone (Fig 571). The superficial veins of the limb may be enlarged and distended. Occasionally pulsation can be felt in some portion of the swelling though

it may be difficult to detect and a murmur will be heard on auscultation if pulsation is at all obvious. Effusion into neighbouring joints sometimes occurs and may conceal the presence of a swelling of the



bone The general health of the patient is good and does not show any signs of deterioration until a late stage (Fig 572) when the growth is very large or secondary deposits have begun to appear in the lungs Spontaneous fracture which is common with secondary malignant growths of bone rarely takes place in a primary sarcoma (Fig 573) X ray examination whilst it may reveal the classical radiating appearance in the majority of instances shows only an osteolytic process or destruction of bone without any attempt being made to form new bone (Fig 574) The articular cartilage on the end of the bone is seldom damaged, having a great resistance to the invasion of any malignant growth either primary or secondary

The diagnosis of an osteogenic sarcoma is either a matter of



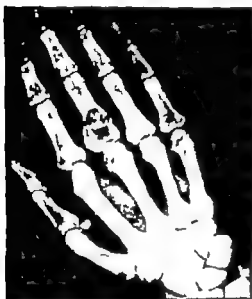

FIG. 573

A pathological fracture through a chondrosarcoma of a phalanx.



FIG. 574

X ray appearance of an osteolytic sarcoma.

considerable ease or great difficulty In infants a subperiosteal hæmorrhage due to scurvy or hæmophilia may clinically be very difficult to differentiate but an X ray examination will settle the diagnosis as in neither of these two conditions do the changes approach those of a sarcoma. In older children a solitary gummatous osteitis starting in the cancellous tissue at the end of a bone may closely resemble an early sarcoma and only after a Wassermann reaction may it be possible to settle the diagnosis The effects of treatment on a gumma will result in an improvement in the X ray appearance within a very short period and thereby prove definitely that the condition is not an osteogenic sarcoma. In adults a syphilitic gummatous periostitis may give rise to doubt but this again responds to treatment very rapidly In any patient over 50 years of age a diagnosis of osteogenic sarcoma should seldom be made unless the tumour develops in a case of osteitis deformans or until the possibility of a secondary growth has

been ruled out. Few primary osteogenic sarcomata have ever been described apart from osteitis deformans in a patient of this age.

If there is any doubt as to the nature of a tumour which is suspected of being a sarcoma, exploration for the purpose of making a histological examination *should be avoided*. In many cases the biopsy has failed to make the diagnosis certain whilst an exploration increases the possibility with which secondary deposits may occur for incision of the osteum removes the only restraining force. An osteogenic sarcoma seldom perforates the skin save through an area of scar tissue. Instead of exploring the tumour it should be subjected to treatment with X rays when if it is an osteogenic sarcoma ossification will commence almost at once in the tumour substance and the diagnosis be settled.

The prognosis of an osteogenic sarcoma is bad. Nearly every patient with such a growth by what ever method it has been treated or however early the correct diagnosis has been made is dead within three years. In every case secondary deposits ultimately develop in the lungs and occasionally elsewhere (Fig. 575). Sometimes they appear within a few weeks of the primary growth being discovered and at other times not for two years. No indication can be given as to the length of time which will elapse between the discovery of the primary growth and the appearance of secondary deposits.

**Treatment**—In view of the almost certain knowledge that amputation of the limb does not save the patient from secondary deposits there is a tendency at the present day to avoid this method of treatment and to employ either radium or deep X ray therapy both of which will stop the growth for a time. An X ray taken subsequently will show a considerable amount of ossification in its substance. Unfortunately the influence of these therapeutic measures does not appear to have a lasting effect and sooner or later the tumour begins again to increase in size. Amputation then becomes a necessity for the relief of persistent pain. Disarticulation through the hip joint in cases of sarcoma of the lower end of the femur or of the tibia is generally considered advisable. Rarely does the growth recur in the amputation stump itself.



FIG. 575  
Widespread osteo-  
sarc metastases from a  
sarcoma of the ilium.

### EWING'S SARCOMA

This growth is a very rare tumour which starts in the middle of the shaft of a long bone (Fig. 576). The clinical signs are similar to those of a subacute or chronic osteomyelitis, there being attacks of pain and tenderness with rises of temperature, which settle down for

an interval only to recur again perhaps several weeks afterwards. The shaft of the affected bone is felt to be thickened and tender. A skiagram shows changes very similar to those seen in a chronic osteomyelitis except that the subperiosteal bone which is laid down, is arranged parallel to the shaft in definite layers like the layers of an onion whilst the surface of the bone is smooth and not rough as it is in a chronic infective osteitis. The cells of the tumour are small and round being arranged in intimate relation to the blood vessels. There are no giant cells in these tumours.



FIG. 576

The middle of the shaft of the femur showing a Ewing's sarcoma.

The *diagnosis* is very difficult for exploration is dangerous as the tumour is liable to become more vigorous in growth afterwards and subsequently to fungate through the incision.

*Treatment*—Radium or X ray therapy will produce a diminution in the size of the tumour and relief of symptoms so that it appears to be cured but after a few months the attacks recur. Secondary deposits eventually occur although amputation is considered to give a better prognosis provided it is performed early than it does in an osteogenic sarcoma.

#### MULTIPLE MYELOMA

Myelomatosis is a rare disease in which multiple growths develop in the marrow with destruction of both the cancellous and cortical bone there being no attempt at the formation of new bone. This condition is seen most commonly in patients of 40 to 50 years of age and is associated with poor general health. It is now believed to be a plasma-celled sarcoma. The most constant symptom is bone pain of a persistent nature. Bence-Jones's protein is found in the urine in only 50 per cent of cases and its absence is of little importance in making a diagnosis. Its presence in the blood is quite frequent. The condition as seen in skiagrams may resemble very closely that of multiple secondary growths. Treatment is of little value but the intense pain may for a time be relieved by X ray therapy.

#### SECONDARY MALIGNANT DISEASE OF BONE

Malignant disease of bone secondary to some other growth is most commonly seen in association with a carcinoma of the breast (Fig. 577) but tumours of the prostate and thyroid often give rise to osseous metastases as also do hypernephromata of the kidneys.

The clinical signs of secondary deposits in bone fall into two main groups. In one class the presence of the deposit is revealed by pain developing for no obvious reason. The characteristic feature of this pain is that it slowly but steadily increases in severity and duration

until it becomes constant both by day and night so that relief is obtained only by the administration of constantly increasing doses of drugs. The second cause is that in which the presence of a carcinomatous deposit in bone is unsuspected until a pathological fracture takes place.

The characteristic X ray feature of secondary deposits is absorption of bone by the growth and absence of new bone formation (Figs 578 and 579) in most but occasionally osteosclerosis is well marked (Fig 580).

Secondary carcinomatous deposits are found more commonly in certain situations than others. Thus metastases from a tumour of the breast are seen most often in the body of a vertebra where they give rise to persistent pain and the development due to destruction and consequent collapse of the vertebra of a sharp kyphosis which is not unlike that seen in a tuberculous spine. They are also not uncommonly found in the femur below the trochanters and this is a common situation for pathological fracture. Secondary deposits from a tumour in the thyroid or from a hypernephroma



FIG 577

Extensive replacement of the humerus by secondary carcinoma.



FIG 578

Secondary deposits in the twelfth dorsal vertebra.

often occur without evidence of the primary growth. The secondary growths from a hypernephroma develop most frequently either in the intertrochanteric region of the femur or in one of the bones of the pelvis. They are very difficult to distinguish from other malignant growths especially as they may pulsate in the same way as does an osteogenic sarcoma, but they occur in older subjects than do primary growths.

**Treatment**—The treatment of a secondary malignant growth of bone is entirely confined to providing relief of symptoms. Usually this means the administration of such drugs as are necessary. X ray therapy or the radium bomb

metimes appears to relieve pain but the general disturbance to the

patient's health often excludes its employment. Pathological fractures require splinting in the same way as any other fracture and in many instances union does take place. Fractures due to the presence of a secondary growth from a hypernephroma do not unite and the patient rapidly becomes gravely ill.



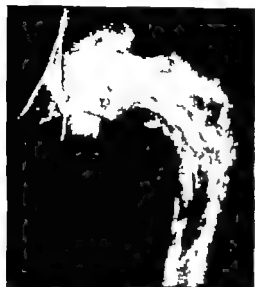

FIG. 579

Secondary carcinoma in the upper end of the femur



FIG. 580

Secondary involvement of both femur and pelvic girdle from carcinoma of prostate, showing marked sclerosis.

### CYSTS OF BONE

Simple cysts of bone are uncommon, but are seen in the neck of the femur the upper end of the humerus and the tibia. They give rise to few symptoms and their presence is often unsuspected until a pathological fracture occurs. X ray examination reveals the presence of a cyst with absorption of the cortical bone through which the fracture has taken place. Exploration of such a cyst reveals a cavity filled with a clear yellow fluid and lined with a thin membrane which often contains giant cells. These cysts are probably a localised osteitis fibrosa and are seen in children or adolescents (cf Fig 552 p 1097).

**Treatment**—When a fracture takes place through such a cyst, union often occurs and the underlying bone lesion is in most instances thereby cured. If the cyst is discovered before fracture it should be explored and curetted out whilst the introduction of a graft to fill up the gap left will at times hasten recovery and obliteration of the cyst.

**Hydatid Cysts.**—The presence of hydatid cysts in bone is rarely seen in this country except in patients who have lived in climates where the *Tænia echinococcus* is met with frequently. In consequence the diagnosis is seldom made correctly. The cysts produce destruction

## DISEASES OF BONE

1116

of the cancellous tissue and then absorption of the cortical bone. Symptoms are rare and the occurrence of a pathological fracture is usually necessary to call attention to disease of the bone. *Treatment*—Exploration of the affected bone and curettage are required and after this the disease seldom recurs. When the bone has been fractured the ends first require removal when if the bone is adequately splinted, union readily occurs.

E P BROCKMAN

## CHAPTER XLVIII

### DISEASES OF JOINTS

**GENERAL CONSIDERATIONS**—Before considering the diseases which affect the joints of the body it is necessary to review briefly certain anatomical points, for upon a proper knowledge of these depends the appreciation of the pathological changes which occur in them. Every joint is a potential space between the ends of the bones which form the articulation. Their surfaces are covered with a layer of hyaline cartilage, which is called the articular cartilage. It is avascular and derives its nutrition from the synovial membrane and from the underlying bone. As long as this articular cartilage remains intact it is very resistant to infection, but once any portion of it has been destroyed the remainder is rapidly undermined by the inflammatory process and a portion having been separated from the bone, it quickly peels off in pieces which disintegrate and disappear. Connecting the two ends of the bones with each other is the capsule, which is strengthened by various ligaments to resist the many strains to which the joint is exposed. The movements of a joint are brought about by muscular action, and if the muscular control of a joint ceases for any reason the capsule and ligaments rapidly stretch. The inner surface of this capsule is lined by synovia, a serous membrane secreting a clear glairy fluid which is normally sufficient only to lubricate the opposing surfaces. The synovial membrane reaches to the edge of the articular cartilage but does not cover its surface. In those joints in which there are intra-articular ligaments such as the knee, these are also covered with a layer of synovia. In joints where spaces exist between the synovial membrane and the capsule, such spaces are filled with fatty tissue which permits an alteration in the normal capacity of the joint to occur. In many instances pouches of synovial membrane protrude from the joint cavity between the muscles controlling its movements and these are liable to become involved and distended in inflammatory conditions of the joint itself. The inner surface of the synovial membrane is covered with a number of small villi, which are not visible to the naked eye under normal circumstances, but which in chronic inflammation of a joint become enlarged and hypertrophied, giving the synovial membrane a shaggy appearance known as a *villous arthritis*. The blood supply of the synovial membrane is derived from the circulus vasculosus which is formed around the joint from the many articular vessels which are present.

In certain joints, e.g., the hip knee elbow and shoulder the epiphyseal cartilage lies partly within the joint cavity and an osteitis or inflammation of the metaphysis is thus more likely in these situations to infect the joint.

The nerve supply of a joint is derived from the muscles controlling its branches from the same nerve * pain to be referred to the which arise from or are	and therefore two cases disease of are bones forming <sup>1</sup>	- the receive cause lesions
---	--	--------------------------------------

over inflammation occurs either as the result of trauma or infection the muscles controlling its movement go into an involuntary spasm to prevent this taking place. Such spasm is protective and entirely independent of the will of the patient. But not only do these muscles go into this protective spasm but they also start rapidly to waste. Thus in the case of disease of the knee joint the vastus internus may waste to an appreciable extent within a few days.

*Methods of Examination*—In all diseases of joints the taking of an accurate and detailed history is essential and in particular the details of how the condition first commenced are all important. Only when this history has been obtained can examination profitably be carried out. In all patients the corresponding joint on the other side of the body must be exposed so that the normal may be used for comparison; otherwise there is no standard by which to judge the affected joint.

Inspection reveals the presence of any deformity of swelling or redness and of wasting of the muscles which control the movements of the joint.

Palpation will demonstrate any tenderness increase of local temperature and the presence or absence of an excess of synovial fluid in the joint cavity. The position where tenderness is found must be accurately defined whether it is over the reflections of the synovial membrane the edges of the articular cartilage the capsule the attachment of ligaments or on the bone-ends themselves. The examination of the range of movement requires great attention. It is first necessary to ascertain whether limitation of movement if any is due solely to an involuntary protective muscular spasm or to any other cause. Very great care should be taken to identify minor degrees of limitation of movement in each direction for these are the early signs of disease and for this reason examination of the corresponding sound joint is all important for only by a comparison of the two can these minor limitations in movement be appreciated. The protective muscle spasm in addition to preventing any movement taking place during the acute disease may at the same time produce certain fixed deformities if it is permitted to act uncontrolled for any length of time. Thus in disease of the hip in the early stages this joint may be fixed in a position of flexion abduction and external rotation. In the later stages the fixed deformity which is present is the result of changes which have taken place in the joint during the progress of the disease and also of secondary contractures which have occurred in the muscles, ligaments and joint capsule.

In the early stages the presence of a protective muscular spasm can be demonstrated by making a short sharp movement when the muscles can be both seen and felt to contract. This protective muscular spasm can be very well demonstrated by forced internal rotation in an early example of disease of the hip joint.

Measurements of joints are of little value with certain exceptions. Any swelling or muscular wasting should be estimated by inspection and palpation the degree of either being judged by a comparison with the sound joint. In the hip measurements are of value in that they reveal the presence of any change in the relationship of the head and neck of the femur to the acetabulum. Damage or destruction of any of the components of the hip joint results in a raising of the great trochanter which can be revealed by measurements. Two particular methods are employed in the examination of all lesions of the hip joint. In one a line is drawn from the anterior superior spine of the ilium to the most prominent part of the tuberosity of the ischium. This, known as *Nelson's line* normally passes through the tip of the great trochanter. When any alteration in the relationship of the head and neck



of the femur to the acetabulum has occurred the great trochanter is raised above this line. The same information can be obtained by the measurement known as *Bryant's triangle* which is formed by dropping a perpendicular line from the anterior superior spine on to the couch on which the patient is lying a second line is drawn from the anterior superior spine of the ilium to the tip of the great trochanter the triangle being completed by a third line which passes from the tip of the trochanter at right angles to the first line. A comparison of the two triangles on either side will reveal whether the trochanter is raised or not and to what extent. Whilst *Bryant's triangle* is strictly speaking a more exact measurement than is *Nélaton's line* latter for all the practical purposes is accurate enough and at the same time is more convenient to employ. Lastly the stability of all joints requires examination especially in the knee and hip. In the latter this can be revealed by the presence or absence of *Trendelenburg's sign*. When the patient is made to stand on a sound leg with the knee on the other side flexed to a right angle the buttock on the latter side is raised to a higher level than that of the limb upon which the patient is standing. When the hip joint has been damaged by any disease standing on the affected limb will result in the buttock of the sound side falling to a lower level. This sign is present in any condition in which there has been an upset of the normal mechanics of the hip joint, e.g. *pseudocoxalgia*, an old tuberculous or infective arthritis not followed by *ankylosis coxa vara* and congenital dislocation.

X-ray examination of all joints suspected of being the site of disease is essential and to be of any value must include for comparison a skiagram of the sound joint on the other side. Both hips should be taken on the same film as only thereby can a true comparison be made.

## INFLAMMATION OF JOINTS

When any inflammation develops in a joint, the changes which occur are identical with those produced in any other structure being modified solely by the structure of the joint. The synovial membrane lining the joint capsule under normal conditions secretes a minute quantity of fluid, which helps to nourish the articular cartilage and provides a lubricant for the joint surfaces. As the result of injury or disease the amount of fluid secreted is increased and an *effusion* is said to have taken place. This increased secretion of fluid is part of the response of synovial membrane to inflammation known as *synovitis*. In this respect the synovial membrane is identical with the peritoneum and pleura both of which when inflamed secrete an excess of fluid. As a result of this effusion the joint outlines are altered in appearance being more easily appreciated in some joints than others, depending upon the amount of muscular tissue which surrounds them. The type of effusion varies according to the cause of the inflammation. Thus, it is called a *serous effusion* if only of lymph and serum, whilst if this becomes infected with organisms and contains leucocytes it is known as a *pusulent effusion* and an *empyema* is said to be present when the joint is distended with such fluid. A blood-stained effusion is known as a *hemarthrosis* and occurs in injuries which either tear the synovial membrane or ligaments, or else fracture the bones entering into the formation of the joint surfaces. A *hemarthrosis* may also be seen in *hemophilia*, *scurvy* and certain blood diseases. Effusion into the *hip joint* which is surrounded by strong muscles, is very difficult to identify unless the collection of fluid is

large in amount. On the other hand in the knee which is not surrounded by large muscles an effusion is readily identified as it causes disappearance of the normal hollows on either side of the patella and ligamentum patellæ whilst the subarticular pouch becomes distended and obvious. When the effusion is considerable in amount no difficulty will be experienced in identifying its presence but when there is only a slight effusion it can be recognised by means of a patellar tap. This consists in pressing the patella backwards with a sharp movement when it can be made to knock up against the articular surface of the anterior aspect of the femur the tap displacing any fluid which lies between the two bones. If only a little fluid is present it can be identified by the same method when pressure is exerted on the subarticular pouch so as to force any effusion which may have collected here into the lower part of the joint.

When an effusion is present in the ankle joint the limb is held by muscular spasm in a position of equinus or equinovarus. The anterior aspect of the joint is distended and the hollows which normally exist on either side of the tendo achillis are obliterated.

At the shoulder the joint appears more rounded and its anterior aspect is filled up so that the hollow below the clavicle disappears. When effusion in this joint is excessive it may track down the bicipital groove along the prolongation of the synovial membrane accompanying the tendon of the biceps thus causing the appearance of a swelling in the upper arm.

At the elbow joint the grooves on either side of the tendon of the triceps are filled up and the prominence of the olecranon disappears.

At the wrist joint swelling appears all round the joint being more marked on the dorsum and laterally. The hand is held in flexion and the condition can be distinguished from a tenosynovitis by the fact that with an effusion of the joint the tendons can move freely whilst the characteristic fine crepitus of a tenosynovitis is absent.

When inflammation spreads from the synovial membrane to the other structures of the joint, the condition is known as an arthritis. Such an inflammatory process may be caused by a variety of infections being either acute or chronic in nature. As the result of any type of arthritis the articular cartilage is liable to become softened and eroded. The bones may become the site of an osteitis and the capsule and ligaments be damaged or destroyed. In the process of healing the damaged structures are replaced by fibrous tissue which forms adhesions between the various parts of the joint. Should the joint be very badly damaged the bone surfaces may be completely exposed and become fused together with osseous tissue. An ankylosis is said to have taken place. When movement is prevented by the formation of fibrous tissue, a fibrous ankylosis is said to have occurred. Such an ankylosis is unsound, there always being present a little movement which, if forced, is likely to give rise to pain and swelling. Deformities often develop in this type of ankylosis owing to the stretching of fibrous tissue from the pull of the more powerful muscles. When all movement has been abolished by osseous union between the two ends of the bones, a bony ankylosis is said to have taken place. In some cases of disease of the joint it is possible to retain movement whilst the inflammation is subsiding but in other conditions such as tuberculous arthritis ankylosis is nature's method of attempting to cure the disease and movement must be prevented by fixation either with some form of external splint or by operation, which aims at removing all the damaged tissue so as to leave two bony surfaces that will fuse together.

**Ankylosis**—The position in which a diseased joint should be maintained if there is any danger of it becoming fixed varies with each individual joint.

for should it become fixed it must do so in the position in which it will ultimately serve the most useful function ("the position of election")

In the hip the deformity of adduction and internal rotation must be avoided and the joint held in slight abduction. Flexion to 30 degrees is desirable to enable the patient to sit down in comfort.

The knee needs to be fixed with a few degrees of flexion as full extension of the joint makes it hard to clear the ground with the foot, whilst any marked degree of flexion gives an ugly gait in walking due to the apparent shortening. Fixation of the ankle must be obtained at a right angle.

In the case of the shoulder an ankylosis is a considerable disability owing to the inability to rotate the limb in any direction. It should be held in about 45 degrees of abduction and slightly in front of the coronal plane of the body. Movements of the arm with the shoulder fixed in this position may be quite good owing to the movement between the thorax and the scapula. Too wide abduction is a disability as it prevents the arm being placed in contact with the side of the trunk. Loss of movement at the elbow is serious and the position in which ankylosis should be allowed to take place must depend upon the work of the patient. For most purposes the forearm supinated and flexed to 90 degrees was said to be the position of choice but such a position is really of little or no value. The forearm should be pronated and the degree of flexion or extension be decided upon in each individual.

The wrist must always be held in moderate extension, for ankylosis in flexion completely destroys the power of the hand.

The type of ankylosis which follows upon an arthritis, depends upon the organism which is responsible for the infection and also upon the severity of the arthritis. Thus a tuberculous arthritis uncomplicated by any secondary pyogenic infection results in a fibrous ankylosis, whilst an acute pyogenic infection which destroys the cartilage of the joint produces a true bony ankylosis. If an arthritis is treated in the proper position it should be possible to prevent the development of deformities, which would later interfere with the patient's activities.

*Operations upon Joints*—Arthrotomy consists in opening the joint cavity to examine the interior or to remove a portion of the synovial membrane for histological examination. This operation is also performed to remove a loose body or a torn cartilage or to let out the purulent fluid in a septic arthritis.

Synovectomy signifies the complete removal of the whole of the synovial membrane of the joint and is sometimes carried out in the knee joint in patients with a villous arthritis, when the articular cartilage is not involved to any appreciable extent.

Arthrodesis, or fixation of a joint, entails the removal of all the synovial membrane and any intra-articular ligaments as well as the cartilage from the bones forming the joint, with the object of allowing the two raw surfaces of bone to come into close apposition so that osseous union may take place between them and thus movement of any kind be permanently abolished.

After this operation the limb needs to be fixed in plaster until fusion has occurred, but in a few weeks the patient must be encouraged in the case of the lower limb to walk on the limb in this plaster as weight-bearing is the best stimulus to encourage a satisfactory bony fusion. The period of time which is necessary before a bony ankylosis occurs depends upon the form of arthritis.

Excision of a joint is similar to an arthrodesis, except that the ends of the bone are widely removed by means of a saw instead of the cartilage being simply removed with a gouge.

Extra-articular Arthrodesis is fixation by means of a graft passing between the two bones concerned without removal of the two surfaces of the joint.

It is most commonly employed in dealing with the hip joint but though called extra-articular it is not truly so as the joint in most instances must be opened in order to enable the graft to be satisfactorily fixed in position

### TRAUMATIC SYNOVITIS

This condition occurs as the result of any injury to a joint either with or without a fracture. In the former the effusion is generally only serous but if a fracture involves the joint surfaces the fluid may contain a variable amount of blood. The effusion develops rapidly and the joint becomes painful, tender and hot.

It is held fixed in a position of flexion by muscular spasm and any attempt at movement gives rise to pain. The synovial membrane is bruised or torn and becomes inflamed. Unassociated with any other injury, a traumatic synovitis should respond well to treatment the objects of which are to allow the injury of the synovial membrane to recover and to promote absorption of fluid as soon as possible whilst at the same time guarding against muscular wasting and the formation of adhesions which later would interfere with the function of the joint.

*Treatment*—In the first few days rest is essential to permit healing of the synovial membrane, promote absorption of fluid and relieve pain. There is a danger of resting the joint for too long a period therefore it is wise not to use any kind of splint. Where possible the joint should be fixed with a pressure pad and bandage which in addition to providing some fixation also by the exercise of pressure promotes the absorption of the fluid within the joint cavity. At the same time the muscles controlling the joint must be kept in condition otherwise if they are permitted to lose their tone and waste recovery may take a long time and the function of the joint subsequently be badly impaired.

It is only necessary to encourage the patient to use the joint through as great a range as possible provided this does not excite muscle spasm or cause pain. Passive movements definitely do harm for they are out of the control of the patient and massage to the joint itself will often delay recovery rather than hasten it. Any massage which may be given must consist simply in stroking the limb to soothe the spasm which may be present.

Should active movement not be maintained in an acute traumatic synovitis the surfaces of the synovial membrane where they are in contact with one another are liable to become stuck together by the formation of fibrous bands and adhesions of varying thickness and strength. However well a traumatic synovitis is treated these adhesions do occasionally form. They may be quite slender but nevertheless interfere with movement and hence cause a loss of function. Even minor limitations of movement may produce an interference with function quite out of proportion to the loss of range. The only treatment for such a condition is a manipulation of the joint under anaesthesia. If movement is only slightly restricted, such a manipulation can at times be carried out without any anaesthetic if the patient can be persuaded to relax the limb completely. The manoeuvre in these patients consists in moving the joint once through its full range in each direction. Great force is not required to do this with complete

satisfaction. The joint having been moved the patient must subsequently be made to use it actively. Little if any reaction follows and the condition is usually cured in a dramatic manner. If movement is very limited with adhesions of long standing it is wiser to move the joint through a limited range and observe how much reaction takes place. If this is considerable further manipulation must be postponed until it has subsided, whilst if there is none the joint can be put through its full range on the second occasion without further delay or risk.

### PYOGENIC INFECTIONS OF JOINTS

The infection of joints by pyogenic organisms in most instances occurs as the result of a blood borne infection from some other focus but occasionally it may be a direct infection from a perforating wound, though this is rare in civil life. Direct extension from a bone the site of an osteitis will produce an arthritis or the joint may be infected by a pyæmic embolus. The organism responsible is usually a staphylococcus or streptococcus other infections being comparatively rare.

Whilst in theory an acute infective synovitis is possible in actual practice any infection of this nature involves the whole joint to some extent although its principal effect may be synovial.

Whatever the source of the infection the onset is usually sudden. The joint becomes distended with fluid is very painful, hot and tender. It is held in a position of flexion by involuntary muscle spasm and any attempts to move it give rise to great pain and are resisted by the patient who is obviously in real distress and quickly begins to show signs of toxæmia and fever and may even in quite an early stage have one or more rigors. If the condition is not treated, or in spite of treatment continues to progress the general state of the patient rapidly deteriorates. He refuses food and becomes more toxic, the temperature and pulse continuing to rise still further. The skin over the joint becomes red and the surrounding tissues œdematous. Pus may burst out of the capsule and invade the overlying muscles whilst as a result of the inflammatory changes the capsule and ligaments may soften or be destroyed and a *pathological dislocation* of the joint take place.

Unless satisfactory treatment is instituted at an early stage of the disease the patient will die either of septicæmia or toxæmia, or will be left with a badly disorganised joint with multiple discharging sinuses and a chronic osteitis which may lead ultimately to the development of lardaceous disease.

*Pathology*—When acute pyogenic infection occurs the synovial membrane rapidly becomes red, swollen and congested. From this inflamed membrane there is exuded a large quantity of fluid containing a few pus cells and organisms. If the joint is aspirated at this stage the fluid drawn off may appear quite clear and slightly yellow but microscopical examination after it has been centrifuged and cultivated will reveal its true contents. This fluid, however rapidly becomes purulent from the addition of polymorphonuclear leucocytes which have migrated thence from the blood vessels of the synovial membrane and the condition is now known as an *empyema* of the joint. If successful

treatment is instituted at this stage permanent damage to the joint may be avoided. Otherwise the synovia is converted into granulation tissue and this spreads very rapidly as a *pannus* on to the edge of the articular cartilage which becomes softened and speedily eroded both at the margins and more especially at those spots where pressure is exerted. It will be stripped up from the underlying bone granulation tissue having spread beneath it and may lie loose in the joint in flakes which are rapidly absorbed. The ligaments and capsule of the joint are oedematous and softened, allowing subluxation or even complete dislocation to take place. The bone beneath the cartilage becomes the site of an acute osteitis with absorption and necrosis of the cancellous tissue which is converted into a mass of granulation tissue exuding quantities of pus (Fig 581).

*Treatment*—As in acute osteomyelitis so in acute infective arthritis of joints the use of the antibiotics has completely changed the outlook.

Treatment has three aims—first to kill the infective organism with one of the antibiotics and this must be given in sufficiently large doses secondly to relieve the tension within the joint and thirdly to fix the limb in an appropriate splint with extension until the disease has subsided. A fixed extension rather than a weight and pulley is desirable. The object of fixation and

extension is to keep the inflamed joint at rest by maintaining surfaces a little distance apart thereby avoiding as far as possible any damage to the softened articular cartilage and at the same time relieving the patient of the acute pain which is so exhausting. In the early stages when the condition has only just started, the tension within the joint can be relieved by aspiration which may be repeated if necessary but once the effusion has become frankly purulent the joint requires opening to permit free drainage. Rubber drainage tubes are unnecessary. If the capsule is freely incised nothing else need be done. The introduction of drainage tubes within the joint itself is certain to lead to ankylosis subsequently and if they are employed at all they must be put down only to the capsule and not into it. When the condition is very acute irrigation may be called for but it is not desirable as a routine. With such treatment a certain number of joints will recover with a useful range of movement, though it may be



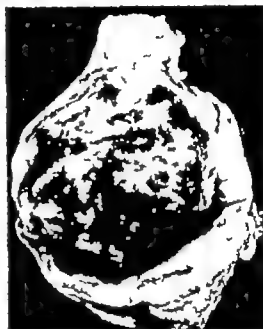

FIG. 581

An acute purulent arthritis of the knee. The joint has been opened from the front, the patella being turned back. The articular cartilages are seen to be eroded by a "pannus" of granulation tissue.

weeks before the inflammatory condition completely subsides and it is impossible to give a prognosis as to the final result when the patient first comes under treatment.

When the articular cartilage has been destroyed and an osteitis of the underlying bone has started fixation will need to be maintained in the position of election until ankylosis has occurred otherwise, deformities will develop. Any sequestra which may form during this stage require removal before the sinuses will heal completely. Should the general condition in spite of adequate drainage continue to get worse an amputation may be needed as a life-saving measure. During the whole time the patient should be given an easily digested diet the bowels being kept well opened and large quantities of fluid drunk. It is all important to emphasise the need of sleep for otherwise a patient's resistance may break down simply from lack of rest, and appropriate measures must be taken at an early stage to attain this end.

*Prognosis*—This is always serious both as regards life for the patient may die of septicaemia or pyaemia and also as regards the final function of the joint, ankylosis resulting in the majority of patients.

Even with the use of one of the antibiotics considerable loss of movement of the joint must be expected.

## ACUTE ARTHRITIS OF SPECIAL JOINTS

### THE KNEE JOINT

Acute pyogenic arthritis of the knee joint is rare in civil life and when it occurs is generally the result of a perforating wound. It may become infected by direct spread from an osteitis of the lower end of the femur or the upper end of the tibia, or in children from septic lesions on the skin in the neighbourhood or from a blood borne infection. The effusion is always marked and the limb is held flexed and lying on its outer side. The joint is swollen, whilst pain is very severe and the patient usually a child will cry out if any attempt is made to move it. A high temperature results and rigors may occur. If left the skin very rapidly becomes hot and red.

The differential diagnosis between an acute osteomyelitis and an acute arthritis of a joint is usually fairly easy. In both the child is obviously ill but in an acute arthritis the pain is much more severe.

*Treatment*—An acute arthritis of the knee joint resulting from a perforating wound should have been guarded against by a preventive course of one of the antibiotics. This may need to be changed when it is found if the causative organism is sensitive or not to the antibiotic already being employed. Once such an arthritis has developed the joint must be aspirated and a full course of penicillin instituted. At the same time the limb must be adequately splinted and remain so until all signs of inflammation have entirely subsided. If there is an osteitis in either the femur or the tibia, which is recognised early it is possible that the effusion into the knee joint is a sympathetic one at first and the bone lesion must be opened to relieve the tension in the bone and provide free drainage. If taken in time it is possible that the knee joint may be saved from infection and that the effusion will be reabsorbed.

Once the effusion is infected the joint must be aspirated with all aseptic precautions in addition to draining the bone abscess. This is done by introducing a needle into the joint on the outer side of the patella. The knee is then fixed with extension in a Thomas's splint. Aspiration may need to be repeated and if the local or general symptoms do not subside the joint must be opened on either side of the patella washed out and left open to provide free drainage the limb being fixed as before.

When free drainage with fixation has been provided the temperature falls to a lower level very rapidly in most instances. However well the condition responds to treatment many acute pyogenic infections of this joint result in a fixed knee after many months of illness but such a result should in the future be a rarity.

### THE HIP JOINT

Acute pyogenic arthritis of this joint is seen generally in young children as the result of an acute osteitis of the epiphysis of the head or neck of the femur. rarely is it seen in older children or adults. The onset is sudden with acute pain and fever the limb being held everted and fixed in flexion and abduction by muscle spasm. There is a rise of temperature with the usual constitutional signs. In the early cases it is difficult to decide whether the condition is an arthritis or a pure osteitis for there is no fullness over the joint abscess formation cannot be detected, and an X ray in this stage will not assist in the diagnosis. If nothing is done the temperature continues to rise and the child becomes obviously more ill. Left to itself the abscess will burst through the capsule and point either anterior to the great trochanter or through the posterior portion of the capsule when it collects in the buttock the head of the femur may dislocate backwards on to the dorsum ili in consequence of softening of the capsule and destruction of a portion of the epiphysis or lip of the acetabulum.

*Treatment*—As soon as it is certain that the joint has been infected a course of one of the antibiotics should be instituted the joint opened and the tension relieved. The anterior approach is the most suitable if the joint needs opening unless an abscess has formed posteriorly when this must be opened as well. Fixation of the patient upon an abduction frame with an extension is necessary. Fixation besides keeping the inflamed joint at rest will prevent dislocation. Once the joint has been opened and tension relieved the general condition will improve.

In infants the epiphysis of the head of the femur is usually damaged to some extent and may be entirely destroyed, whilst the acetabulum always undergoes a certain amount of alteration. When all sepsis has subsided the joint is often partly subluxated and the patient walks with a limp though movement is surprisingly good. In older children or adults the final result is a bony ankylosis and therefore the hip joint must be kept during the active disease in a good position to prevent deformity. Should sequestra form these will subsequently need removal. If the hip has become ankylosed in a bad position the limb can be much improved by an osteotomy below the trochanters the limb being fixed subsequently in plaster in a good position.



Acute infective arthritis of other joints is rare and needs no special description, the same principles of treatment being applicable

### PYEMIC ARTHRITIS

This type of arthritis results from a septic embolus and is seen generally with an osteomyelitis. It is characterised by the joint becoming very rapidly distended with purulent effusion often without any pain. The joint must be aspirated at once and the affected limb fixed in a splint with extension. If necessary the joint may need aspirating a second time or even opening and washing out. It usually recovers with a fair range of movement.

### SPECIFIC TYPES OF ARTHRITIS

#### PNEUMOCOCCAL ARTHRITIS

This type of arthritis is due to a blood borne infection either from the nasopharynx or from the lung in a definite attack of pneumonia. It may occur in a single joint or be part of a general septicæmia. It is usually a disease of infancy and is rarely seen in older children or adults. The larger joints, especially the hip and knee are more often attacked than the smaller. The synovial membrane is affected some time before the other structures of the joint and with adequate treatment the infection may subside.

The effusion is usually thick and purulent but occasionally may be seropurulent or even serous.

The characteristic clinical sign is a sudden painless effusion into the joint the capsule of which becomes greatly distended. In this respect it resembles a pyemic arthritis. The skin is usually unaffected, though at times it may be red. The general condition is not disturbed by this occurrence. The diagnosis is obvious if the child already has pneumonia, but otherwise it may be mistaken for a pyemic arthritis or an early acute rheumatism. In some patients the condition may be so silent as to pass unrecognised until a pathological dislocation has occurred.

*Treatment.*—The joint should be aspirated with penicillin replacement and the limb fixed in a splint with extension. In most instances this is all that is required, the infection settling down and leaving little permanent damage to the joint. Should it however fill up again it will require incision and washing out. Even then complete resolution may occur but ankylosis is more likely to follow.

#### TYPHOID ARTHRITIS

An arthritis caused by the *B. typhosus* occasionally occurs in the course of this disease. The inflammation may be almost entirely confined to the synovial membrane but when it involves other structures of the joint a pathological dislocation is apt to occur. This is free from any great pain and may be discovered by accident. Only very rarely does true suppuration take place but if this should happen the joint must be opened and treated in a similar fashion to any other acute arthritis. Otherwise, aspiration with adequate fixation and splintage

is all that is needed. A persistent effusion is liable to remain which may be very resistant to treatment and leave a certain amount of permanent stiffness.

### DYSENTERIC ARTHRITIS

An arthritis may occur in bacillary dysentery caused by Shiga's bacillus and it is seen towards the end of the acute stage or rarely as a late sequela. It is never found in amoebic dysentery. Many joints may be involved becoming distended and painful so that the patient is of necessity confined to bed. It closely resembles a gonococcal or rheumatoid arthritis when seen in young adults.

*Treatment* consists in rest in bed with such splintage as is necessary to prevent the development of deformities. Anti-dysenteric serum whilst it may prevent the development of arthritis has no influence upon it once the condition has occurred. Aspirin will relieve the pain in the joints. A certain amount of permanent stiffness may result but as a rule there is recovery with normal movement.

### GONORRHOEAL ARTHRITIS

This condition which is very rarely seen at the present day always results from the gonococcus being transmitted from the primary focus through the blood stream to the joint or joints affected. The primary focus is of course the genito urinary tract in nearly every instance. Although this form of arthritis commonly occurs within a few weeks of the original infection which may itself be settling down it is possible for it to start months afterwards when only a chronic gleet is present. The virulence of the acute infection seems to bear no direct relationship to the development of an arthritis, a mild infection being just as likely to cause it as a more severe one. When one of the affected joints is aspirated the gonococcus can usually be cultivated from the fluid obtained. The patient is as a rule a young adult but at times the disease commences in older subjects long after the original infection.

The inflammatory changes in the majority of cases start in the peri articular tissues before the joint itself is involved but when its interior has become affected the pathological changes are similar to those of any other arthritis except that a purulent effusion is very rarely seen. Whilst any joint in the body may be involved, the knee wrist and elbow seem to be particularly liable to develop a gonorrhoeal arthritis.

Two main types of the disease are seen —

1 Monarticular affecting one large joint such as the knee or elbow in which the synovial membrane particularly is attacked, though there may be also a good deal of periarticular inflammation.

2 Polyarticular affecting small and large joints alike. Effusion into the joint is not marked but there is considerable oedema around it with redness heat and pain, and the general health of the patient is impaired. A rise of temperature is frequently present though in both varieties suppuration rarely occurs.

*Clinical Signs*—The history of onset of a gonorrhoeal arthritis is almost diagnostic in itself. The patient is awakened with acute pain

in one or more joints. This becomes rapidly worse and in a few hours the joint may be swollen and so painful that any attempts to examine or move it are resisted by the patient who lies in bed guarding the affected joint from the slightest alteration in position. The skin becomes red and stretched. Left untreated, the pain gradually subsides after several days leaving a stiff joint with a certain amount of effusion and much periarticular thickening. Having been kept fixed during this stage deformities are very likely to remain so that in the case of the knee it may be impossible to extend the leg or in the elbow to flex or extend the forearm. In the polyarticular variety of the disease the joints of the hands and feet are especially liable to become fixed as are those of the spine in young adults where infection around the intervertebral joints and discs may produce a completely rigid spine.

*Diagnosis*—In the presence of a urethral discharge little difficulty arises in making a correct diagnosis. The fact that the patient denies any history of urethritis is of no importance and with a typical history of onset the urogenital tract must always be examined. The polyarticular form of arthritis may be confused with a rheumatoid arthritis which it much resembles though this latter condition starts more insidiously and symptoms may affect first one joint and then another.

The prognosis of a gonococcal arthritis is uncertain as regards the ultimate function of the affected joint. In the polyarticular form a considerable degree of permanent stiffness results especially when the joints of the spine are involved. The polyarticular variety is sometimes only one sign of a general systemic infection with gonococci.

*Treatment*—Immediate treatment of the urethral infection must be instituted, if this has not already commenced. With rest in bed, adequate treatment of the original site of infection and chemotherapy the acute pain in the joint begins to subside. Local treatment, except by splintage to keep the joint at rest and prevent deformities, has little effect. As soon as the acute pain has subsided the joint is treated with short-wave therapy and every effort made to encourage active movement, for only thereby can function be preserved. A fibrous ankylosis, unfortunately is only too common a sequela of gonococcal arthritis.

Should suppuration occur bony ankylosis will result. Any attempts at forcible manipulation to obtain movement after the condition has settled down are to be discouraged for they are likely to be followed by a recurrence of swelling and pain, the joint becoming more stiff than before. Treatment by autogenous vaccines is sometimes of assistance in gonococcal arthritis but their value is difficult to assess.

## TUBERCULOUS DISEASE OF JOINTS

The infection of a joint by the tubercle bacillus whilst not so common as it was fifty years ago is still sufficiently frequent to require very serious attention. Like all other tuberculous lesions it is only one manifestation of a general disease. It is essentially a disease of the young being especially common before the age of five years, but it may develop throughout the period of adolescence. In the adult tuberculous arthritis is very much more common than is usually thought. Both

sexes are about equally affected and whilst it is not hereditary some individuals are certainly more susceptible to infection than others. Bad hygienic conditions may contribute to a lowering of the general resistance of the patient and hence this disease is more common in the less well-to-do members of the population. Whilst injury is not a direct cause trauma may temporarily lower the resistance of the injured part and provide suitable conditions for the bacillus to develop and multiply.

**Pathology.**—The tubercle bacillus which has been lying in the mesenteric or thoracic lymphatic glands passes by the blood stream to the joint having gained entrance originally via the alimentary canal or tonsils. Children with tuberculous disease of a joint have evidence of pulmonary disease much more often than used to be thought if their lungs are traced as a routine. A tuberculous arthritis may commence either in —

1 **The Synovia.**—When infection occurs in this membrane it has usually been present for some time before symptoms commence. The synovia becomes congested thickened and oedematous. Tubercles are scattered over it just below the serous membrane through which they show as small white spots. Some of these fuse together after a short time undergo caseation and ulcerating through the serous membrane leave small ulcers which permit the underlying disease to communicate directly with the joint cavity.

2 **The Bone.**—Infection may enter the joint from a pre-existing tuberculous focus in one of the bones either in the epiphysis or in the metaphysis close to the epiphyseal cartilage (Fig. 382). By whichever route the joint is attacked the prognosis is the same.

Once the joint has been infected the synovial membrane becomes very much thickened, and tiny tuberculous ulcers can be seen scattered over its surface. Granulation tissue forms in it and this begins to invade the other structures of the joint. It slowly spreads on to the articular cartilage which it first softens and then erodes. Once this has occurred at any one place the tuberculous granulation tissue very rapidly spreads beneath the cartilage and, lifting it up, separates it from the underlying bone. A well marked *pannus* can be seen growing over the articular surface of the cartilage in the early stage having read there from the synovial membrane. As a consequence of this tipping up of articular cartilage the underlying bone is exposed and a tuberculous osteitis develops. The cavities in the cancellous bone which result are first filled with granulation tissue and caseous matter and then caries of the bone takes place. When the articular cartilage and ligaments have been destroyed pathological dislocation is apt to occur especially in the hip and knee if these are not adequately splinted in a correct position during the stage of destruction which may last many months or even years.

Should the arthritis progress an abscess is likely to form and either remain within the joint itself or spread outside the capsule and track among the surrounding muscles. Such abscesses are liable ultimately to burst through the skin and form sinuses which are lined with typical tuberculous granulation tissue and which may become secondarily infected with pyogenic organisms. A tuberculous arthritis under ordinary conditions seldom terminates in bony ankylosis.

Repair takes place by the formation of a close fibrous union between the damaged articular surfaces a bony ankylosis being the result of a secondary pyogenic infection superimposed upon the tuberculous arthritis. At any stage in tuberculous arthritis the patient's resistance is liable to break down and a general infection to occur when death takes place from miliary tuberculosis. In children the usual manifestation of such a general infection is meningitis.

In disease of the shoulder joint in adults the bone infection may be a quiet process with few symptoms leading to destruction of part of the upper end of the humerus a condition known as *Osteitis Sica* (Fig 588). Tuberculous periostitis is seen in association with disease of certain joints notably at the lower end of the humerus and upper end of the ulna in an arthritis of the elbow joint.

*Clinical History*—The onset of a tuberculous arthritis save in exceptional cases, is very insidious. Attention may be called to the joint by some aching in it after use or by a limp which is observed by the parents. The child may have been noticed to be off colour for a few weeks without any definite complaint being made. Limitation of movement in all directions the result of an involuntary muscle spasm, is the earliest and most constant sign and the affected joint is held in the position of greatest comfort which varies for each individual articulation. Swelling around the joint is apparent in the knee elbow and wrist at an early stage but in the hip and shoulder it is difficult to observe owing to the greater quantity of surrounding muscular tissue.

This swelling is due to inflammation of the synovial membrane and only in exceptional cases is there sufficient excess of fluid in the joint to be appreciated on clinical examination. The joint will feel hotter than the corresponding one on the other side of the body.

Pain is not an important symptom in the early stages of a tuberculous arthritis though it is often pronounced when an abscess is present under tension, or erosion of the cartilage has occurred rapidly. It may also be present at night in the form of night cries which are explained by the fact that as the patient drops off to sleep the muscles which have been in spasm at once relax and the inflamed surfaces by being rubbed together again stimulate the return of muscle spasm, which wakes the patient with a cry. Muscular wasting is obvious at a very early stage.

The diagnosis is by no means always easy especially in the early stages but as a general working rule any subacute arthritis with an insidious onset in a child should be regarded as tuberculous until the contrary is proved, and if this rule is followed faithfully very few errors will be made. Disease in the bone although not involving the joint may give rise to symptoms which are similar to those of an arthritis. In the knee Clutton's joints may lead to error especially if the second knee has not become swollen. X ray examination of a suspected joint will in the early stages reveal little except that in most joints the synovial membrane is shown to be thickened. It is only when articular cartilage has been destroyed and there is destruction of bone that changes will be shown in an X ray. Thus the diagnosis

desirable to perform an arthrotomy in order that a specimen of the synovial membrane may be removed for histological examination. In adults the diagnosis of a tuberculous arthritis may be very difficult indeed, because the early signs and symptoms are often not in any way characteristic and in fact impossible until the patient has been under close observation for a considerable period of time.

*Prognosis*—As regards life the prognosis depends upon the patient being treated under good conditions and the general resistance to the disease improved but even so there is a mortality whilst under treatment of between 5 and 10 per cent. Patients in whom treatment is commenced early are more likely to respond favourably than others nevertheless early treatment of the local lesion does not prevent the disease in the joint progressing. However early a tuberculous arthritis of the hip or knee is treated the disease under any conditions goes through its cycle of activity with tissue destruction gradual repair and finally quiescence for except in a few instances the disease can never be said to be cured but only rendered quiescent. For all practical purposes this is as good as a cure but there always remains the possibility of a recrudescence of the disease.

Whilst the prognosis of a tuberculous arthritis varies enormously with different patients and different joints in general it is bad if more than one large joint is the site of disease whilst if several small joints are involved the prognosis is usually good. The outlook in senile tuberculosis is extremely poor.

*Complications*—1 *Abscess Formation*.—This is an indication of the activity of the disease. The more virulent the infection and the more active the destruction of bone the more likely is abscess formation to take place. It may develop quietly without any symptoms and not be noticed until of considerable size. There is no heat or redness and the skin is involved over it at a late stage. Such an abscess is painful only if it develops rapidly before the joint capsule has had time to soften and stretch the sudden rise of tension within the capsule being responsible for the pain.

2 *Sinus Formation* results from an abscess either bursting being missed or repeatedly aspirated. In the old days sinus formation was always looked upon as a serious complication, in that it was certain to become infected with pyogenic organisms as a result of which the patient would ultimately die of lardaceous disease. At the present day under proper conditions of treatment this risk is very slight, and when the underlying focus of disease has been rendered quiescent the discharge ceases and the sinus heals up although this may require several months of treatment.

3 *Generalised Tuberculosis*.—At any stage of the disease the resistance of the patient is liable to break down and a general infection to occur. If this should happen a generalised military tuberculosis develops and the patient generally dies from a tuberculous meningitis the onset of which is heralded by a sudden rise of temperature without any obvious cause accompanied by headache and pain in the back.

*Treatment*—1 *General*.—In all patients suffering from surgical tuberculosis it must be remembered that the local lesion is only one

manifestation of the disease. This cannot be emphasised too often. Although there may be no other signs which can be identified infection is present elsewhere either in the mediastinal or abdominal lymphatic glands. The more carefully a patient is examined the more frequently is pulmonary phthisis found either as an old healed lesion or as an active lesion giving rise to no symptoms.

The object of treatment must therefore be to assist patients to build up their general resistance so that they may be able to cope with the local disease.

All patients with surgical tuberculosis should be treated where possible in the fresh air and it has long been generally recognised that they improve when removed to the country. The value of sunlight is difficult to assess. It is probable that it does good principally in that it increases the feeling of well being as it does in the normal individual. It is unlikely that it has any specific action upon the tuberculous process and an excessive exposure to the sun may be definitely harmful.

The diet should be a good mixed one which patients enjoy but there should be no effort to force them to take more than they desire. Living and sleeping in the open air will rapidly develop a good healthy appetite.

The value of streptomycin in the treatment of joint tuberculosis is at present difficult to assess but experience so far seems to show that in early cases of tuberculous arthritis the disease can sometimes be cured without any permanent damage being done to the joint. It has the most striking effects upon discharging sinuses, which have become infected with pyogenic organisms for these heal up often in a few weeks.

**2 Local Treatment—A. Conservative**—The main principle to be observed is rest with fixation of the diseased joint either by splints or plaster until all signs of active disease have completely settled down. The actual length of treatment will vary with each joint and depends very largely on the general condition of the patient. If there is to be any chance of success fixation for a lengthy period is all important and any attempt to reduce the period merely courts a recurrence of activity. During treatment care must be taken to watch for the appearance of an abscess which may develop to a large size without having revealed any sign of its presence.

When the activity of the local lesion is settling down the general condition of the patient will commence to improve. The child will put on weight and take a more lively interest in its toys and life in general.

**B Operative Treatment**—It is now generally recognised that surgical measures are not desirable in the routine treatment of an active tuberculous arthritis especially in children on account of the danger of increasing its virulence. Surgery has nevertheless a useful part to play in treatment provided that its limitations are recognised. It used to be thought that by surgical methods the period of conservative treatment might be shortened, but it is appreciated now that this is not so in practice. In a few instances during the active stage it may be necessary to remove a sequestrum which has formed in the end of a bone before the sinus leading down to it will heal and

the bone disease become quiescent. Before any other kind of operation is performed a prolonged period of conservative treatment must be given a trial. The main principle underlying any operation is the splinting by internal fixation of a joint which has already been damaged by disease.

**Arthrodesis** or fixation of a joint is an operation which aims at the removal of any infected tissue together with the articular surfaces so as to provide two raw bone-ends which will fuse together with osseous tissue and thus prevent any further movement taking place. This operation is chiefly indicated in the hip and knee in children where conservative treatment has failed. In the hip such an arthrodesis is not usually done at the present day, because it generally fails to achieve the desired end namely a bony ankylosis; therefore the operation of so-called *extra-articular* arthrodesis is preferred, the joint being fixed by means of a bone graft placed in close relationship to the joint, a procedure which does not require any interference with the diseased tissue itself or at any rate to only a minimal degree. The older operation of excision of the joint whilst it may still be performed under suitable conditions in adults has been given up in children on account of the danger of damaging the epiphyseal cartilage thereby interfering with the growth of the limb.

Amputation is called for in those patients in whom other measures have failed. Seldom does such a need arise in children but in adults amputation has a definite place in the treatment of tuberculous arthritis. It is impossible to lay down any general rules for deciding when it is called for and each case must be judged on its own merits.

## TUBERCULOUS ARTHRITIS OF SPECIAL JOINTS

### THE HIP

Tuberculous disease of the hip joint commences as frequently in the synovial membrane as in the bone. In the latter it may start either in (1) the upper lip of the acetabulum (2) the epiphysis of the head or (3) the neck of the femur (Fig 582). Wherever it starts the disease sooner or later in spite of treatment involves the other structures of the joint. If not treated adequately progress of the disease is rapid and marked. As with other joints the hip is more commonly affected in children than in adults but in the latter the prognosis is more serious both as regards the local lesion and the general health of the patient.

**Clinical History**—Parents commonly come for advice having noticed that their child has been less active than normally has been observed to limp and tires easily. Pain except in rare instances when



FIG 582

An early tuberculous focus in neck of the right femur which has not yet affected the joint.



abscess formation is early and rapid is not a prominent feature, but when present it may be complained of either in the hip itself or on the inner side of the knee. Whilst the history of some injury can often be elicited rarely do the parents associate the onset of the limp with this until they are questioned.

Tuberculous arthritis of the hip may be divided into two stages —

**First Stage.**—The hip is held with the thigh in flexion, abduction and external rotation and in consequence the leg on the affected side appears to be longer than that on the sound side (Fig. 583). The

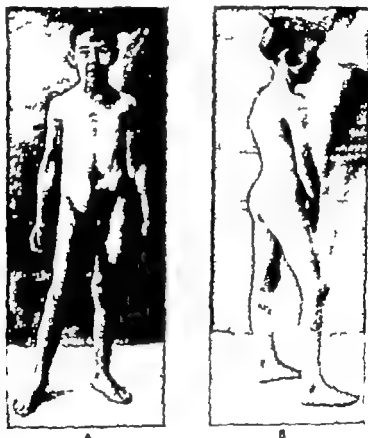

FIG. 583

A, front view of a boy with tuberculous of the right hip. Note the abduction and eversion and the apparent lengthening of the leg.  
B a lateral view of the same child showing the flexion of the hip.

child stands with a lumbar lordosis to compensate for the fixed flexion of the joint. The true position, in which the joint is fixed, can be demonstrated by laying the child on its back and flexing the sound thigh upon the abdomen, thus obliterating the lumbar lordosis when the affected thigh will be raised from the bed and the true angle of fixed flexion of the diseased hip can be demonstrated. The movements of the hip joint are limited in *every direction* and in the really acute stage movement is completely abolished. This is the direct result of an involuntary muscular spasm. Muscular wasting is seen very early and can be demonstrated most easily in the gluteal muscles.

where the buttock is flattened and the normal gluteal fold is lost. Little swelling is to be noticed around the joint and though occasionally an abscess may already be present it is impossible to demonstrate its presence whilst confined within the capsule and until it reaches an appreciable size. In such an early case as this an X ray will reveal either nothing abnormal or at the most only slight decalcification of all the bones entering into the formation of the joint while the obturator foramen looks smaller than its fellow (fig 584). This is the result of muscular pain rotating the pelvic bones and indicates that the disease has been present for some time. As pathological changes progress if the condition remains untreated there may be no other signs but in a number of patients pain increases and there are night cries.



FIG. 584

X ray illustrating the early changes in a tuberculous hip (left), as described in the text.

**Second Stage.**—In this stage damage has been done to the joint and the position of the thigh has altered. The hip is now held in flexion, adduction and internal rotation, the degree of flexion being more marked than before. No very satisfactory explanation to account for this alteration in position can be offered. It is usually supposed to be due to stretching of the capsule with destruction of bone allowing the femoral head to subluxate backwards and upwards and thereby permitting the adductor muscles (which are the strongest) to pull the thigh over into the position of adduction and internal rotation (Fig 585). With the hip in this position the limb will now be found to have apparent shortening in contrast to the apparent lengthening which was present in the first stage. The amount of true shortening will depend upon the degree of bone destruction and, if this is appreciable the great trochanter will be found to be raised above Nélaton's line.



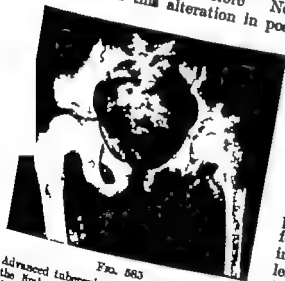

FIG. 585

Advanced tuberculous disease of the left hip, the limb being adducted. There is great destruction of bone and an abscess cavity is well defined by its mottled calcification.

In spite of treatment as has been already stated, this disease of the hip joint is progressive. The likelihood of an abscess forming depends upon the rapidity of progress and the degree of bone destruction. Fixation will not prevent it if the lesion is very active. An

abscess may track and present anteriorly between the anterior-superior spine and the great trochanter it may appear behind in the gluteal region or occasionally it is found on the inner side of the femoral vessels in the adductor region. When the disease commences in the acetabulum, an abscess may form inside the pelvis as a result of perforation of its floor by tuberculous granulations but such an occurrence is rare. The final condition of the joint will depend upon the amount of destruction of bone and the position of the limb whilst under treatment. If no fixation is employed the diseased bone will be damaged by movement for the osteitis so softens it that pressure adds to its destruction and the remnant of the head of the femur becomes completely dislocated backwards upon the dorsum ili. This condition, which should not be allowed to occur leads to great difficulty in treatment.

*Diagnosis*—The diagnosis of a tuberculous hip in the early stages may be most difficult. From its clinical signs the only possible diagnosis is that of an arthritis of the hip joint. Since the commonest form of subacute or chronic arthritis of the hip joint in children is tuberculous such a condition in a child should always be regarded as such until the contrary is proved. A child of the age when surgical tuberculous lesions are common is liable to minor strains or injuries and to develop a limp associated with muscular spasm. This is a mild traumatic synovitis, which clears up within a week or ten days with rest in bed.

There are also a certain number of cases of mild arthritis of unknown origin in children which clear up completely with rest though such treatment may need to be continued for several months. These hip conditions cannot be differentiated from a tuberculous arthritis in the early stages. They all have the same signs and symptoms. The only way to arrive at a correct diagnosis is to treat them as though they were tuberculous until all signs of arthritis have completely subsided. Then, if with increasing activity there is no recurrence of the signs and symptoms, the arthritis is not tuberculous for if it were increased activity would soon bring about a return of muscular spasm with resultant loss of movement, evidence of the persistence of the arthritis. Pseudocoxalgia should be differentiated from a tuberculous arthritis in most cases with ease. It occurs at an age period somewhat later than a tuberculous hip. Also in pseudocoxalgia whilst movement is limited by muscle spasm, it is not limited in all directions. Flexion is nearly full in range whilst abduction in flexion is almost completely absent. So also is muscular wasting while a positive Trendelenburg's sign is usually present. The X-ray pictures in the early stages may be a little difficult to differentiate but in the ordinary way typical changes are present in the head and neck, and the diffuse atrophy of the bones, which is present in a tuberculous arthritis is absent in pseudocoxalgia. The presence of spinal caries, which gives rise to spasm of the psoas muscle producing a flexion deformity of the hip joint, may lead to a mistake in diagnosis.

The prognosis is uncertain as regards both the joint itself and also life. As with any other tuberculous lesion there is a definite mortality but this is very much less than it was twenty years ago. With regard



from time to time. Unfortunately in the majority of patients this does not end the story. The child has been left with an unsound fibrous ankylosis and, although the hip joint at the end of treatment may be apparently fixed in a position which is functionally satisfactory i.e. slightly flexed and abducted within the space of one or two years it becomes more flexed and adducted with some internal rotation, whilst in a certain number a recrudescence of the disease occurs the most common sign being the development of an abscess. In an endeavour to avoid these troublesome sequelæ it is becoming the custom to fix the hip by an extra-articular arthrodesis performed when no signs of active disease are present the graft being taken either from the tibia femur or outer wall of the ilium. The joint is then fixed in a short plaster spica which is kept on until the X ray shows that consolidation has taken place. *It must be clearly understood that this operation is not intended to replace the conservative treatment previously described.* Its sole function is to fix a joint which having been already damaged by disease is no longer capable of standing up to the strains which it may be called upon to bear in the ordinary wear and tear of life.

**Abscess Formation.**—The development of an abscess in a case of tuberculous arthritis is an indication of the activity of the disease. Treatment is necessary as if pus is permitted to track among the muscles of the thigh a tuberculous myositis results and this makes it very difficult to obtain any improvement in the joint condition (Fig 585). If the contents of the abscess are liquid, it may be treated by repeated aspirations under careful aseptic precautions. If, however the abscess is filled with thick caseous material, this will not pass through the needle when aspiration is attempted. It is then necessary to incise the skin over the abscess remove the mass of caseous material under strict aseptic precautions and suture the skin carefully afterwards. Many abscesses treated in this way heal by first intention and do not re-form. Those which do break down form a sinus discharging tuberculous pus and this continues to leak out until all signs of active disease in the joint have entirely settled down, when the sinus will heal up rapidly. Under good conditions in a country hospital these abscesses even if opened do not become infected with pyogenic organisms as was the experience of surgeons in the large general hospitals thirty or more years ago.

When a tuberculous arthritis of the hip has been neglected, or if symptoms have never been serious enough to call for treatment (and this does happen) the joint is found to be fixed in about 90 degrees flexion with marked adduction and internal rotation and a great amount of apparent shortening.

Under these circumstances it is desirable to perform an osteotomy below the trochanters and to fix the limb in the best functional position. About 30 degrees of flexion are necessary to enable the patient to sit down in comfort and a few degrees of abduction to compensate for the true shortening that is present. Too wide an angle of abduction especially if combined with flexion of the hip joint will result in an ugly gait.

Tuberculous disease of this joint in an adult offers quite a different

problem. The diagnosis is very much more difficult. Sometimes the onset is very acute and the patient's power of resistance poor whilst in other instances all that can be diagnosed is a subacute arthritis. The presence of tuberculous lesions in the lungs will be very strong evidence as to the nature of the hip arthritis but even then it may be several months before a certain diagnosis can be made. Treatment by recumbency with fixation is just as important in the adult in the early stage but the disease is seldom likely to settle down except with considerable destruction of bone. The prognosis of an acute tuberculous hip in an adult is uncertain. Some settle down under streptomycin very quickly whilst others do not. Most patients with tuberculous disease of the hip joint finally have an arthrodesis of the joint performed.

### THE KNEE

Tuberculous disease of the knee in the vast majority of patients starts in the synovial membrane and only at a later stage affects the articular cartilage and bone by direct spread. As in the hip treatment does not prevent the spread of the disease although it may delay its progress. When the disease begins in bone it does so generally in the metaphysis and infection spreads to the joint only after an interval. There may be present a sympathetic synovitis which will subside completely if the bone abscess is incised and drained in time.

*Signs and Symptoms*—The patient complains of swelling or stiffness of the joint and also that the knee has become bent so that he is no longer able to straighten the limb and has to walk on his toes. Pain is a variable symptom and is not a prominent feature in most knees. When a young infant a few months old develops a tuberculous knee, pain may be marked so much so that it may appear to be a pyogenic arthritis.

Thickening of the synovial membrane is sometimes very marked and its attachments to the margin of the articular cartilage on the lower end of the femur are tender. In young infants the effusion is often great but in older children and adults there is but little excess of fluid in the joint.

Muscular wasting especially of the vastus internus is present whilst the hamstring muscles are in spasm. In the majority of tuberculous knees the X ray examination reveals nothing except a general decalcification of the bones and thickening of the synovial tissues. Only after the disease has been present for many months or if treated, for some years does it reveal any signs of caries or erosion of bone. In young children the lateral X rays of the two knee joints on comparison in the early stages will show that the patella on the affected side has started to ossify earlier than that on the sound side and that its ossification has proceeded more rapidly. This X ray appearance is practically diagnostic of a tuberculous knee starting in the synovial membrane. When a tuberculous knee has been neglected a triple deformity occurs in consequence of the destruction of the joint surfaces and ligaments and as a result of the spasm of the hamstring muscles. The joint becomes markedly flexed the tibia subluxated backwards

and externally rotated. Such a deformity is seldom seen at the present day but if attention is not paid to the method of fixation during treatment it is possible for the tibia to rotate externally and subluxate backwards unobserved.

**Diagnosis**—Any chronic synovitis of the knee in a child with little pain but muscular wasting should be regarded as tuberculous until the contrary is proved. The absence of pain might lead one to consider the possibility of it being a Clutton's knee a condition which can be

excluded by the absence of muscular spasm, and by the presence of more effusion than is usual in a tuberculous knee, other congenital syphilitic stigmata and a positive Wassermann test. An abscess in the lower end of the femur or upper end of the tibia either tuberculous or pyogenic may be associated with a sympathetic effusion into the joint. An X ray will reveal the presence of such a lesion. There occur in children a few cases of chronic synovitis which clinically are indistinguishable from a tuberculous knee. It is therefore justifiable if no other means will settle the correct diagnosis to do an arthrotomy and remove a specimen of the synovial membrane for histological examination. If the condition is tuberculous the diagnosis can be definitely established whilst it is known that these other cases of chronic synovitis of unknown origin clear up completely after an exploratory arthrotomy. Every now and again a patient will be seen in whom a chronic synovitis is associated with a gummatous osteitis and therefore it is wise in all children with a chronic arthritis of the knee joint to have a Wassermann test done as a routine.



FIG. 557

A Thomas's walking caliper splint.

A chronic effusion into the joint is often the accompaniment of a sarcoma of the lower end of the femur but the history of pain associated with a sarcoma and the X ray appearance should reveal its true nature. In an adult the diagnosis from a villous arthritis may be very difficult especially as it sometimes happens that this joint is the only one affected. An arthrotomy may be the only method by which the diagnosis can be made.

A gummatous synovitis is in many respects similar to an early tuberculous arthritis in the adult and as in the child a Wassermann test as a routine is indicated. Pain is a more prominent symptom in the adult with a tuberculous arthritis than in the child because the destruction of the joint surfaces occurs more rapidly in the former.

**Treatment.**—Rest combined with fixation in a Thomas's knee splint is essential in every patient during the acute stage. Such immobilisation must be combined with a fixed extension for a weight and pulley allow movement at the joint. If pain is a prominent feature it rapidly subsides with adequate extension and fixation. Rest in bed must be continued until all signs of activity have been absent for at least six

months. Then the patient can gradually be allowed up in a walking caliper (Fig 597) and even if no signs of activity return he must retain this for at least two to three years. Abscess formation is rarely seen in a tuberculous knee. The usual history in a child after conservative treatment is that for perhaps a year or more the disease remains quiescent and that then symptoms recur. After a further period of conservative treatment the condition settles down only to recur again at a later date. By this time the X ray which may never have revealed anything definite before except for enlargement of the patella and a diffuse bone atrophy will begin to show erosion of the ends of the bones. It used to be considered that sooner or later all tuberculous knees with very few exceptions require an arthrodesis. The use of streptomycin at any rate in the child seems likely to render this outlook incorrect. If the infection is confined to the synovial membrane it is possible for the child to recover with full range of movement. Arthrodesis should not be done in a child until it has ceased growing.

The treatment of a tuberculous knee in an adult depends very much upon the age of the patient. It is always a more virulent disease than in a child and no surgical methods must be employed which aim at fixation of the joint while this activity persists. In young adults the same treatment as for children is called for until the knee is quiescent and then an arthrodesis or excision of the diseased joint should be done. Fixation in plaster or a splint must be continued until bony ankylosis is firm. If an arthrodesis or excision is performed during the active stage it is probable that the disease will become more active still and multiple sinuses develop a condition which may necessitate amputation as a life-saving measure.

In patients in the later age groups an amputation may need to be considered but such a procedure is much less common than it was previously.

In those cases in which a tuberculous osteitis is associated with a sympathetic synovitis of the knee joint the focus in the bone must be explored and curetted out as soon as it is diagnosed the incision afterwards being closed. It may heal by primary union or at the worst a sinus develops which discharges some thin pus for a few weeks before finally healing up. Left untreated such an osteitis always spreads ultimately to the joint cavity whereas with early drainage of the bone abscess the joint can be saved and the sympathetic effusion will rapidly subside.

### THE ANKLE

Disease of this joint in most instances begins in the synovial membrane very rarely does it originate from an osseous focus. The joint becomes stiff and painful. Swelling which is marked shows itself on the posterior aspect of the joint on either side of the tendo achillis. Muscular spasm holds the foot in a position of equinus and in a child the development of a limp is often the first sign that may be noticed. The joint surfaces become involved more rapidly than they do in the knee and therefore pain is complained of earlier. In the adult an X ray will in most instances reveal destruction of articular cartilage



by the time advice is first sought. Abscess formation is very common both in children and adults.

**Treatment**—In the child fixation in plaster without any weight bearing if continued for a sufficiently long period results in a firm fibrous ankylosis. If an abscess forms in spite of aspiration it usually breaks down with the formation of a sinus which heals in time without any difficulty. Such an ankle joint is liable in young adult life to be a source of further trouble from a recurrence of activity. When a tuberculous arthritis develops in an adult conservative treatment gives very poor results. Excision of the joint is liable to be followed by increased activity of the disease and in most patients the only satisfactory treatment is an amputation through the tibia 7 in below the knee joint.

certainly in any adult over the age of 30 years this is the only treatment of any value though many will hesitate to accept such advice and prefer to try conservative treatment for a year or more.



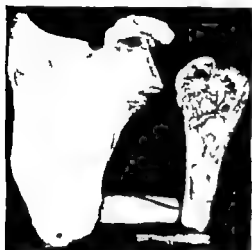

FIG 588

Caries sicca of the left shoulder joint.

### TARSAL JOINTS

Infection of these joints is the result of an osteitis of one of the tarsal bones, which spreads infection direct into the neighbouring joints. This is very rare in adults.

**Treatment** consists in fixation in plaster until all signs of active disease have settled down. In nearly 100 per cent of cases an abscess develops and as long as there is any osseous disease the

sinus which results will continue to discharge. At times a carious sequestrum will form in one of the tarsal bones and necessitate removal by operation before the joint condition will clear up.

### THE SHOULDER

Disease of this joint is seldom seen in children. It is usually secondary to a tuberculous osteitis of the upper end of the humerus from which the joint becomes infected. In young adults it occurs quite often when active pulmonary disease is also present. In these cases pain is not a prominent feature but there is loss of movement and a considerable amount of swelling. Muscular wasting of the deltoid especially is marked. The pain if present may be complained of either in the joint itself or down the front and outer side of the arm leading the patient to believe that he is suffering from a neuritis. In later life a particular form of tubercle known as *caries sicca* is seen in the upper end of the humerus and the joint is generally involved by the time advice is sought (Fig 588). Symptoms

are slight, limitation of movement being the most common with aching down the arm this having often been present for some time. In the young adult in most instances an abscess develops and in the older patient also this may occur. It may reveal itself either at the anterior or posterior fold of the axilla but most often tracks down along the tendon of the biceps and appears in the upper part of the arm below the tendon of the pectoralis major forming a fluctuating swelling above the muscular belly of the biceps. X ray examination in the adult will generally show destruction of bone whilst in the older patient with caries sicca an osteitis is revealed the formation of small sequestra is revealed. Disease beginning in the tuberosity if identified in time may be dealt with by surgical means and the joint saved from infection but this unfortunately is seldom practicable.

Treatment consists in fixation of the shoulder in abduction to 90 degrees and slightly in front of the coronal plane of the body either in plaster or upon an abduction splint. Any abscess which forms must be aspirated repeatedly but many of them burst through the skin and form sinusses which may take several months to heal. If the disease in spite of adequate fixation shows no sign of settling down a formal excision of the joint removing all the diseased tissue may be desirable combined with fixation for a long period afterwards. Disease of this joint in young adults is so often associated with active pulmonary disease that the prognosis is correspondingly poor.



FIG. 589

Bones of the arm showing extreme rarefaction and destruction of the elbow joint. In the actual specimen the bones are translucent.

### THE ELBOW

This joint is principally involved in young children the disease starting either in the synovial membrane or the upper end of the ulna. It seldom arises either in the head or end of the humerus. The joint becomes swollen and painful, while movement is almost entirely abolished by muscle spasm. The grooves on either side of the tendon of the biceps are obliterated and the swelling of the joint is made more obvious by the amount of muscular wasting. Abscess formation occurs in nearly every patient showing itself either on the inner or outer aspect of the joint. Although aspirated repeatedly these abscesses usually break down leaving a sinus which takes a little time to heal. X ray shows destruction of the joint (Fig. 589) combined with periostitis of the lower end of the humerus and upper end of the ulna which latter is especially well marked.

Treatment.—The joint must be fixed in flexion by slinging the forearm in a collar and cuff or if this is not sufficient to relieve symptoms in plaster. Treated thus in children the prognosis is

good both as regards time and function, for a certain amount of movement in the joint is ultimately obtained. In adults excision of the joint may be desirable but it should never be done until conservative treatment has had a good trial and been found wanting.

### THE WRIST

Disease of this joint is much more common in elderly patients than in children or young adults. Starting usually in the synovial membrane the joint slowly becomes puffy swollen and painful. There is also gross limitation of movement in all directions and the carpal bones after a time become extensively diseased. Pain may or may not be a common feature.

*Treatment*—Fixation in plaster for several months is necessary the fingers and thumb being allowed free to move whilst the wrist itself is held in slight dorsiflexion. Treated thus most wrists do very well but if damage to the carpal bones is extensive and does not settle down with fixation alone it may be necessary to explore the joint through a dorsal incision and remove with a gouge any obviously diseased bone.

### THE SACRO ILLAC JOINT

Tuberculous disease of this joint is not uncommon, especially in adults. It commences in the neighbouring bone of the ilium and is characterised by the paucity of symptoms to which it gives rise. The patient may complain only of having had a tired feeling in the lower part of the back for some weeks or months and upon examination may be found to have an abscess forming either on the posterior or anterior aspect of the joint. In the latter case unless it is very large and can be felt through the anterior abdominal wall, its presence is revealed only by rectal examination. The patient may walk with a limp keeping the hip on the affected side flexed but the most outstanding feature of disease of this joint is the entire absence of any pain until a late stage.

X-ray examination will reveal caries of the ilium in the region of the joint by the time symptoms are severe enough to call the attention of the patient to the back.

The prognosis is good in children and uncertain in adults whilst the latter usually recover from the local lesion they appear very liable to develop another bone lesion at a later date.

*Treatment*—Fixation upon a plaster bed in some form of frame is necessary for a long period. In many patients an abscess develops and finally discharges leaving a sinus leading down to a sequestrum which must be removed before the sinus will heal.

Attempts to arthrodesis this joint are not satisfactory and are liable to result in a spread of the disease to the surrounding bone.

## TUBERCULOUS DISEASE OF THE SPINE

### PATHOLOGY

In common with tuberculous infections of bones and joints elsewhere, Pott's disease occurs most often in children under the age of

10 years. Thereafter its frequency diminishes and though it may occur at any age it is a comparatively less rare disease in the adult. The male is rather more prone than is the female. Injury has no more association with the development of a tuberculous focus in the spine than it has elsewhere. The dorsal and dorsi lumbar regions are the most common situations for the disease to develop probably due to the fact that a greater strain falls upon this portion of the spine. The cervical and lumbar regions are involved about equally but taken together disease in these situations is only half as common as in the dorsal region. The infection of the spine is commonly believed to be due to the bovine bacillus more often than to the human.

The tuberculous process is identical in its development with lesions in other parts of the skeleton. Except in rare instances it



FIG. 500

A specimen illustrating the early changes in the body of a vertebra in Pott's disease (see text).



FIG. 501

A small boy showing marked kyphosis in the dorsal region. This is due to the collapse of not more than two vertebrae.



FIG. 502

X ray illustrating kyphosis due to the complete collapse of one vertebra and the partial collapse of another.

commences in the anterior portion of the body of a vertebra close to the epiphysis (Fig. 500). A periosteal site of infection, as opposed

to this endosteal type occurs in the adult but by the time the patient seeks advice it has usually advanced to a stage at which it is impossible to differentiate the two. As the result of the development of the tuberculous focus caries occurs and the portion of the bone affected becomes softened and breaks down into a caseous mass. The disease may very rapidly involve the intervertebral disc and having infiltrated this spread thence to the adjoining vertebra. It may also spread from one vertebra to another beneath the anterior common ligament.

The anterior portions of the two vertebral bodies becoming softened, collapse slowly under the weight of the trunk and the typical deformity of an angular kyphos is produced by the projection backwards of the spinous processes (Figs 591 and 592). The acuteness of this kyphos will depend upon how many vertebrae are involved by the disease. It may spread so that several are affected at more or less the same time and then a more gradual curve results. Especially in children more than one portion of the spine may be affected and this has been more appreciated since routine X ray examinations have been carried out during treatment.



FIG 593

Tuberculous disease of the 7th cervical and 1st dorsal vertebrae.

commencing in the bodies of the vertebrae (Fig 593) the disease occasionally appears in the joints between the atlas and axis, and the bone is affected at a later stage.

An abscess or its remains can be found in all those patients who come to autopsy. When the disease becomes quiescent and repair takes place in the damaged vertebrae it does so in the first place by a fibrous ankylosis. Later this is replaced by a bony union which may take several years before it is complete. Little if any callus is formed in the healing process after caries of the spine. If the patient has been allowed to resume the upright position before such repair has taken place and has not been provided with an adequate support there is a grave risk that the kyphos may increase in extent due not always to progression of the disease but simply as a result of further collapse of the damaged vertebrae.

Although disease may commence in any portion of the neural arch, in practice it is rare for it to develop in the lamina or spinous process.

In the cervical and lumbar regions a kyphos is not so marked as in the dorsal vertebrae. In the cervical region, in addition to

The proximity of the spinal cord to the site of disease leads not infrequently to its becoming involved by pressure from an abscess which has tracked posteriorly or rarely from being stretched over the deformed vertebra in front of it

## CLINICAL PICTURE

The onset of spinal caries may be very gradual or quite acute but the former is the more common. In consequence the history which the parent gives may vary considerably. The child may be brought because it is limping has pain in its back or abdomen or as the result of a hump having been noticed in its back whilst being bathed. Probably the appearance of a kyphos is the commonest early manifestation which is noticed in hospital practice. Very rarely the child will be brought up for examination because of weakness of the lower limbs.

In the adult any of these reasons may bring the patient under observation whilst occasionally a swelling in the abdomen or back, the result of an abscess attracts notice by its size or pain.

It must therefore be realised that the early stages of the disease in many patients give rise to few symptoms and that save in a few instances the disease is already well established before it can be recognised clinically.

Pain is not always an early symptom. It is more common for the patient to complain only of having had an indefinite ache in the back which especially in the adult is apt to be regarded as a mild lumbago or back-strain.

Pain when it is present may be of two kinds. It may be *local* over the site of disease made worse by any kind of movement or it may be *referred* produced by pressure upon or irritation of the nerve trunks as they emerge from the intervertebral foramina. When due to this latter cause pain will vary in distribution according to the portion of the spine affected. In disease of the cervical region it is complained of in one or other arm. In the dorsal sector it will be referred to the abdomen, whilst in the lumbar region it affects the legs and in the adult may be regarded as sciatica.

**Rigidity**—Stiffness always occurs in tuberculous disease of the spine. In the early and active stages before the appearance of a kyphos rigidity is due to a reflex involuntary muscular spasm which is nature's method of splinting the inflamed portion of the spine. This spasm may be of such a nature that it is quite obvious upon examination of the spine that the muscles are contracted and that they are preventing any attempt at movement. In disease of the lumbar and cervical regions the muscles may be seen in spasm more readily than in the dorsal spine whilst in cervical caries the head and neck will be carried a little forwards and held immobile. In children, when muscular spasm is not as marked as this it may be difficult to demonstrate its presence. To invite the child to put the spine through its range of movement may be impossible on account of its age. The existence of muscular spasm can however be elicited by placing the patient on its face upon a couch, then raising the lower

limbs and noticing the degree of extension of the spine which can be obtained and also the lateral mobility. If rigidity of the spine is present movement will be limited.

Alterations of gait are common in spinal caries and are due to the trunk being held rigid by muscular spasm, so that the patient does not twist his spine when looking round or bend it when stooping. Instead he flexes the lower limbs in order to do so. In cervical disease a torticollis may develop or the child may support the chin upon his hand.

In the late stages of the disease rigidity is of course due to the fixation of the damaged vertebrae either by a fibrous or bony ankylosis.

**Deformity**—It has already been stated that the characteristic deformity in a tuberculous spine is an acute angular kyphosis. This is the usual case where only two vertebrae are affected but when several vertebrae are involved the deformity may be angular but more rounded. The deformity is more easily recognised in the dorsal region of the spine owing to the spinous processes being longer and hence protruding relatively further when their bodies have been damaged. In both the lumbar and cervical regions there may be very little actual deformity only a loss of the normal concavity which exists in these portions of the spine. In the cervical region in children the contraction of the spinal muscles will flex the occiput backwards and thus the child will appear to have lost its neck.

In patients in whom many vertebrae in the dorsal region have been damaged and no satisfactory treatment carried out the sternum is likely to be deformed and the ribs crowded together the patient becoming the typical hunchback, a condition seldom seen at the present day.

### ABSCESS

In practically every patient an abscess develops at some stage of the disease but it may never be of sufficient size to be recognised as a clinical entity though it is revealed upon radiographic examination.

An abscess may grow to a large size before it is recognised since its production is often painless and it commonly develops even some long time after treatment has been instituted. This is particularly so in adults and in cases of the lumbar spine the swelling caused by the abscess may as has already been pointed out be the reason for the patient first coming for advice.

In children an abscess does not usually occur until a later stage of the disease. Its size and rapidity of development as in all other tuberculous lesions is an indication of the activity of the disease.

The abscess forms beneath the anterior common ligament and may strip this up for a considerable distance from the bodies of the vertebrae. It may remain localised at the site of disease and be gradually absorbed, or it may increase in size and track in various directions according to the portion of the spine from which it originates and so become a clinical feature of the disease.

In the cervical region a retropharyngeal abscess appears in one of two situations. It may show itself behind the posterior wall of the

pharynx and pushing this forward cause a fluctuating swelling which interferes with swallowing and breathing. In the early stages the posterior wall of the pharynx is freely movable but unless the tension of the abscess is reduced it becomes adherent. Instead of accumulating here the abscess may track laterally behind the carotid artery and jugular vein and appear in the posterior triangle of the neck behind the sternomastoid muscle. Very rarely in cervical disease an abscess may instead of tracking in either of these directions make its way down either into the mediastinum or into the axilla along the trunk of the brachial plexus.

In the dorsal region the abscess commences in the same way and although obvious as a shadow in the X ray of the posterior mediastinum rarely becomes a clinical entity. It does so however when it extends backwards between the vertebral ends of the ribs to form a dorsal abscess. In this region it is more likely than in other situations to track backwards beneath the posterior common ligament and owing to the smallness of the spinal canal to produce pressure upon the cord.

In the lower part of the dorsal and the lumbar regions the pus finds its way into the sheath of the psoas muscle producing a psoas abscess (Fig 594). It tracks down forming first an iliac abscess above Poupart's ligament and then travels on behind the femoral vessels to accumulate in the adductor region. It may even go farther down the thigh or pass with the internal circumflex vessels behind the femur and present on the outer side of the thigh below the great trochanter. In very rare instances the abscess tracks into the pelvis appearing again in the gluteal region, or even rupturing into the rectum. In some patients instead of tracking down the sheath of the psoas muscle it passes backwards between the latissimus dorsi and external oblique muscles presenting then as a lumbar abscess in the triangle of Petit (Fig 593).

The development of a large abscess is of course a serious complication on account of the risk of secondary infection with pyogenic organisms but under modern conditions of treatment this seldom happens.

### NERVOUS SYMPTOMS

Though occasionally weakness of the lower limbs may be the first manifestation this is rare. Nervous symptoms are more likely to develop during very active and extensive disease or when efficient treatment has not been carried out for a sufficient period of time. They result either from an extension backwards of the disease a mass of granulation tissue or an abscess pressing upon the spinal cord or in later stages from stretching of the cord over the posterior aspect of the damaged vertebrae. Owing to the small size of the spinal canal in the dorsal region nervous symptoms are more likely to develop in this situation than in the cervical where there is plenty of room or in the lumbar region where the cord has broken up into the cauda equina. Owing to their anterior position the motor tracts are the most likely to be involved.



The typical nervous symptoms are a true spastic paraplegia with increased knee and ankle jerks ankle clonus and extensor plantar response whilst incontinence of urine and faeces either one or both is usually present.

The onset of these signs of pressure upon the spinal cord is usually very gradual and may develop even whilst the patient is under satisfactory treatment. When this happens the pressure is due to an abscess and for a time the symptoms will get worse before improvement commences.

Such symptoms are very often seen in patients who have a



FIG 504

Extensive dorsi-lumbar tuberculous of the spine. The calcified outline of a large psoas abscess can be seen on the left side and a slight indication of a similar condition on the right.



FIG 505

A large lumbar abscess coming to the surface through Petit's triangle between the erector spinae and latissimus muscles.

recurrence of the disease and these seek advice again not on account of the back but because of inability to walk properly or of bladder trouble.

Occasionally in addition to manifestations of motor involvement, sensory changes even to the extent of anaesthesia, may develop in severe and acute cases. Under these conditions the muscular paralysis is flaccid in type and there are diminished and not increased reflexes.

*X ray Examination*—An X ray of the spine is of course essential in every patient with suspected caries and of the two views the lateral is the more important. In early cases all that can be seen is perhaps a little mottling of one or more vertebrae with a diminution in the width of the intervertebral space showing that some change has taken place in the disc. When the disease is well

established the damage to the vertebra and the disc can be easily seen. The presence of an abscess in the early stages is revealed by a fusiform shadow. Later this can be clearly seen by calcification in its wall.

### PROGNOSIS

Tuberculous disease of the spine is always a serious condition and although the risk as regards life with adequate treatment is favourable there still remains a definite mortality.

As in all other bones or joints even with adequate treatment the process of repair commences. Because a patient begins treatment without any visible destruction of bone there is no certainty that appreciable damage will not occur. In fact some is inevitable. The more acute the onset the more is this likely to occur and it is always wise to be guarded in prognosis.

The patient who has a well marked deformity when first examined often does best. The development of an abscess visible on clinical examination does not of necessity mean a bad prognosis but it indicates that the disease is definitely active. In adults the prognosis is not as good as in children but probably only because they are more liable to lung complications.

Again, the onset of a flaccid paralysis early in the disease is not in itself a bad omen as it ensures the patient having adequate treatment, but the development of a spastic paralysis whilst under treatment means that this will need to be prolonged.

As in all other tuberculous lesions in children there is a risk of a miliary tuberculosis developing and this may occur without warning at any stage of the disease.

### DIAGNOSIS

The diagnosis of spinal caries in a child should be easy because in most patients a deformity has already developed and rigidity is a marked feature. It may however not be possible to make a diagnosis at once if no deformity exists. When this occurs it needs to be remembered that any child with stiffness of the spine with or without pain should be suspected of caries until the contrary is proved. Often the only way of settling the diagnosis is to treat the child as though it had a tuberculous spine and watch its progress. If with rest and fixation the symptoms subside and do not return with increased activity the lesion is almost certainly not a tuberculous spine. Should however the rigidity return with activity even in the presence of a negative X ray treatment must be continued.

Other infections of the spine in children are rare and if they occur give rise to more general disturbance. The differentiation from scoliosis should give rise to no difficulty but it does occasionally happen that the side of a vertebra is destroyed more extensively than its anterior aspect and then it may not be easy without an X ray to differentiate the conditions.

In the adult diagnosis may be much more difficult. If there is an acute kyphos without any history of injury it may be obvious without the assistance of a skiagram, but often in the adult pain and stiffness exist some time before a kyphos is visible. Here the diagnosis may be difficult for these symptoms may be due to muscular strains, osteoarthritis rheumatoid arthritis or to conditions such as growths or aneurysms pressing upon the spine. Malignant growths usually secondary can be differentiated by the history of the primary and by the fact that the pain is more severe and constant being present at night and when the patient is resting. Syphilitic disease of the spine either as a gumma or as a complication of tabes is rare but does occur and can be differentiated by the presence of other signs. A Charcot's spine develops an acute kyphos very similar to that of a tuberculous spine.

### TREATMENT

All patients although they may have no other manifestation of the disease have other foci and therefore the spine must be regarded as only the local manifestation of a general disease.

Treatment must therefore include both general and local measures.

**General.**—Patients must be treated under the conditions which are most favourable for building up the general resistance to the infection. For this reason they should be moved out into the country away from large cities. Plenty of good simple food is necessary and it should be varied in detail so as to tempt the appetite. The value of sunshine is much debated, but its chief value is probably the production of that feeling of well being, which is so essential. Fresh air and cold winds act beneficially by raising the general metabolic rate. Sometimes when a patient is not progressing favourably a change from the country to the seaside will provide the necessary stimulus.

**Local Treatment.**—Rest in recumbency with fixation of the spine is the principle to be followed. There are various means by which this may be achieved, and it does not matter which method is employed provided it is thoroughly understood.

In a child rest is best achieved by some form of frame—either Thomas's or Bradford's or some modification thereof. The child is strapped to the frame which rests on a bed with large wheels or upon a carriage which can be moved about the grounds. In some children it is advisable during the active stage to fit the lower limbs with extensions to make fixation more secure and in the cervical and upper dorsal regions a headpiece must be attached to the frame to enable the head also to be immobilised. At intervals it is necessary to examine the spine and for this purpose a plaster case to fit the front of the child is made (Fig 596) so that the patient may be turned over with the minimum movement of the diseased spine.

In adults fixation may be achieved in the same way or if they will not tolerate the frame a plaster bed is made in which they lie and which is raised upon a low wooden platform, so that no movement occurs during the necessary nursing attention.

In addition to rest and fixation in the child it is desirable to produce by hyperextension of the frame a corrective curve above and below the portion of the spine which is diseased so that when the erect posture is subsequently resumed there shall be less stress upon the damaged vertebrae. This hyperextension is achieved gradually by bending the frame backwards. It is of course not only impossible but also unwise to attempt to straighten out the spine at its diseased segments as their ultimate fusion is the most satisfactory method of curing the disease.

The period of fixation on a frame varies greatly, but in children a minimum of two years is indicated even if no abscess develops to prolong this period considerably. It may be necessary however or, the plaster bed for more than one year whilst in the patient of over 50 years of age a period of recumbency of only a few months is often all that can be achieved.



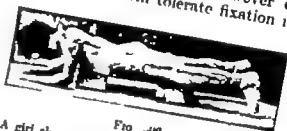

FIG 116  
A girl shown in a carrying or turning plaster having been taken out of her treatment apparatus for inspection of the spine

When the general condition of the patient and the skiagram warrant the period of fixation being terminated some form of support must be supplied. Of these the Jones's brace or a Taylor support is certainly until the skiagram shows that the damaged vertebrae have become ankylosed. The child must when released from its frame have exercises to develop its spinal muscles and until these are re-educated it should not be allowed to assume the erect posture. In all it must be expected that the child will be under treatment for three years even if no complications develop.

In disease of the cervical region a collar must be worn to support the head, one of moulded leather being the most satisfactory. In consequence of further bending of the spine sometimes taking place even after prolonged treatment two operations have been practised the aim of which is to provide a living internal splint. These operations are —

1 Albee's Operation.—The spinous processes of the diseased vertebrae and of two above and below those affected are exposed and split. A large graft is then cut with a motor saw from the tibia and sunk in between the spinous processes. After this operation the patient remains in a plaster bed for at least three months and then gradually gets up with a back brace which must be worn for a further period of at least a year.

2 Hibbs' Operation.—This is more extensive and was particularly devised for children with disease of the dorsal region. The muscles are dissected off the spinous processes and laminae until the intervertebral joints are exposed. These are opened and the cartilaginous surfaces removed whilst the laminae and spinous processes are split.

and turned up and down forming a large number of small grafts which fuse together

Patients upon whom these operations should be performed require very careful selection and in children there is seldom any reason for their employment. They should really be looked upon as operations to splint a spine which has been damaged by disease and which requires some extra permanent support such as cannot be given by a brace.

*Treatment of Abscess*—If this is not increasing in size neither painful nor showing any signs of involving the skin it can safely be watched, as many are spontaneously absorbed. The exception to this is the chronic retropharyngeal abscess which is likely if left to itself to rupture into the pharynx and, even if it cause no other trouble to become infected.

The great danger of all tuberculous abscesses is that they may be secondarily infected with pyogenic organisms and for this reason it is wise to treat them by aspiration rather than by incision. In some few instances the abscess must be incised for a variety of reasons but the skin should always be sutured carefully afterwards. Should a sinus develop after either aspiration or incision the greatest care must be taken to keep it aseptic by cleansing the skin with surgical spirit and then covering it with a sterile dressing. Under the conditions which exist in country hospitals to-day secondary infection of a tuberculous abscess is rare.

A Chronic Retropharyngeal Abscess must be aspirated in the neck behind the sternomastoid, and if this does not provide relief it must be incised by this same route. Should it rupture into the pharynx it will certainly become infected.

*Dorsal Abscess*.—This abscess can be aspirated very easily and this should be repeated when necessary.

*Mediastinal abscesses* seldom cause any trouble.

*Psoas Abscess*.—This abscess should be aspirated above Poupart's ligament just internal to the anterior superior iliac spine. In spite of this it may continue to accumulate in the adductor region and require aspiration there in which case it is likely ultimately to involve the skin and form a sinus.

*Lumbar Abscess*.—Aspiration is also indicated, but in adults if it is of great size it is more satisfactory to incise it and suture the skin.

*Treatment of Paraplegia*—Although the development of paraplegia is a serious complication in a patient with spinal caries it will be found that if and when the disease of the spine gets better the paralysis will likewise improve. This may not be for some months but if rest with fixation is persisted in the majority of cases clear up especially if they are of more or less sudden onset. In children the paraplegia recovers except in those patients in whom there has been a relapse in the local condition or in whom the spine has become bent after walking about for some time. Even in these if nervous symptoms do not clear up completely they seldom persist to the extent of interfering with the patients' ability to walk about.

When it can be established that the paralysis is due to the presence of an abscess and this continues to exert pressure relief can be obtained by performing a costotransversectomy to enable the abscess to be drained.

## DISORDERS OF JOINTS

Lamectomy should be performed only in those patients who show no improvement after six months conservative treatment. Except under these conditions it does harm and when it is done must be combined with a bone graft to splint the spine which has already been damaged anteriorly by disease and is now further weakened by the lamectomy.

## SYPHILITIC DISEASE OF JOINTS

Articular disease produced by syphilis at the present day is uncommon as are all the late manifestations of syphilis in consequence of the intensive treatment which during the last twenty years has been given for this disease in its early stages. In congenital syphilis a diffuse gummatous infiltration of the synovial membrane occurs between the ages of 5 and 15 years. It commonly affects both knees and is known as *Clutton's joints*. One knee generally swells some little time before the other though both are always affected in spite of treatment. The onset is sudden and the characteristic feature is that of a painless synovitis in a child for no apparent reason. The synovial membrane becomes slightly thickened and there is a large effusion into the knee joint without any limitation of movement except such as occurs in consequence of the amount of fluid present. There is no muscular spasm or wasting. Other signs of congenital syphilis are often present in particular an abnormal increase in the length of the bones which is out of proportion to that of the femur. The Wassermann and Kahn tests are usually positive.

Treatment consists in the usual antisyphilitic remedies. Even with these the condition of the joint takes a long time to settle down and if the effusion has been present for a considerable time a certain amount of laxity of the joint may persist due to softening and stretching of the joint capsule and ligaments. Occasionally a child with a syphilitic epiphysitis may develop a synovitis of the neighbouring joint.

In acquired syphilis the following lesions are seen —

1 In the later part of the secondary stage vague pains in the joint accompanied by synovitis and an effusion may occur. The knee is most often the seat of this condition and in spite of treatment it may persist for a long time.

2 In the tertiary stage a gummatous synovitis is occasionally seen the knee again being the site of such a condition more commonly than other joints. The synovial membrane is thickened and may contain firm nodules. The amount of effusion varies greatly. Pain is a rule is not very marked and the chief disability results from the moderate degree of muscular wasting which sooner or later accompanies the swelling. In time the stability of the joint is impaired stretching of the ligaments. The diagnosis is often obscure especially when more than one joint is affected. It may under such conditions be difficult to decide whether the disease is syphilitic or a rheumatoid arthritis. The Wassermann reaction is often negative and the diagnosis may be finally settled only by the improvement which follows administration of antisyphilitic remedies.

and turned up and down, forming a large number of small grafts which fuse together

Patients upon whom these operations should be performed require very careful selection and in children there is seldom any reason for their employment. They should really be looked upon as operations to splint a spine which has been damaged by disease and which requires some extra permanent support such as cannot be given by a brace.

*Treatment of Abscess*—If this is not increasing in size neither painful nor showing any signs of involving the skin it can safely be watched, as many are spontaneously absorbed. The exception to this is the chronic retropharyngeal abscess which is likely if left to itself, to rupture into the pharynx and, even if it cause no other trouble to become infected.

The great danger of all tuberculous abscesses is that they may be secondarily infected with pyogenic organisms and for this reason it is wise to treat them by aspiration rather than by incision. In some few instances the abscess must be incised for a variety of reasons but the skin should always be sutured carefully afterwards. Should a sinus develop after either aspiration or incision the greatest care must be taken to keep it aseptic by cleansing the skin with surgical spirit and then covering it with a sterile dressing. Under the conditions which exist in country hospitals to-day secondary infection of a tuberculous abscess is rare.

A Chronic Retropharyngeal Abscess must be aspirated in the neck behind the sternomastoid and if this does not provide relief it must be incised by this same route. Should it rupture into the pharynx it will certainly become infected.

*Dorsal Abscess.*—This abscess can be aspirated very easily and this should be repeated when necessary.

*Mediastinal abscesses* seldom cause any trouble.

*Psoas Abscess.*—This abscess should be aspirated above Poupart's ligament just internal to the anterior superior iliac spine. In spite of this it may continue to accumulate in the adductor region and require aspiration there in which case it is likely ultimately to involve the skin and form a sinus.

*Lumbar Abscess.*—Aspiration is also indicated, but in adults if it is of great size it is more satisfactory to incise it and suture the skin.

*Treatment of Paraplegia*—Although the development of paraplegia is a serious complication in a patient with spinal cancer it will be found that if and when the disease of the spine gets better the paralysis will likewise improve. This may not be for some months but if rest with fixation is persisted in the majority of cases clear up especially if they are of more or less sudden onset. In children the paraplegia recovers except in those patients in whom there has been a relapse in the local condition or in whom the spine has become bent after walking about for some time. Even in these if nervous symptoms do not clear up completely they seldom persist to the extent of interfering with the patient's ability to walk about.

When it can be established that the paralysis is due to the presence of an abscess and this continues to exert pressure relief can be obtained by performing a costotransversectomy to enable the abscess to be drained.

Laminectomy should be performed only in those patients who how no improvement after six months conservative treatment. Except under these conditions it does harm and when it is done must be combined with a bone graft to splint the spine which has already been damaged anteriorly by disease and is now further weakened by the laminectomy.

### SYPHILITIC DISEASE OF JOINTS

Articular disease produced by syphilis at the present day is uncommon as are all the late manifestations of syphilis in consequence of the intensive treatment which during the last twenty years has been given for this disease in its early stages. In congenital syphilis a diffuse gummatous infiltration of the synovial membrane occurs between the ages of 5 and 15 years. It commonly affects both knees and is known as *Clutton's joints*. One knee generally swells some little time before the other though both are always affected in spite of treatment. The onset is sudden and the characteristic feature is that of a painless synovitis in a child for no apparent reason. The synovial membrane becomes slightly thickened and there is a large fusion into the knee joint without any limitation of movement except such as occurs in consequence of the amount of fluid present. There is no muscular spasm or wasting. Other signs of congenital syphilis are often present in particular an abnormal increase in the length of the tibia which is out of proportion to that of the femur. The Wassermann Kahn tests are usually positive.

Treatment consists in the usual anti-syphilitic remedies. Even with these the condition of the joint takes a long time to settle down and if the effusion has been present for a considerable time a certain amount of laxity of the joint may persist due to softening and stretching of the joint capsule and ligaments. Occasionally a child with a syphilitic epiphysitis may develop a synovitis of the neighbouring joint.

In acquired syphilis the following lesions are seen —

- 1 In the later part of the **secondary stage** vague pains in the joint accompanied by synovitis and an effusion may occur. The knee is most often the seat of this condition and in spite of treatment it may persist for a long time.
- 2 In the **tertiary stage** a gummatous synovitis is occasionally seen the knee again being the site of such a condition more commonly than other joints. The synovial membrane is thickened and may contain firm nodules. The amount of effusion varies greatly. Pain as a rule is not very marked and the chief disability results from the considerable degree of muscular wasting which sooner or later accompanies the swelling. In time the stability of the joint is impaired by stretching of the ligaments. The diagnosis is often obscure especially when more than one joint is affected. It may under such conditions be difficult to decide whether the disease is syphilitic or a rheumatoid arthritis. The Wassermann reaction is often negative and the diagnosis may be finally settled only by the improvement which follows administration of anti-syphilitic remedies.



3 A chondro-arthritis originally described by Virchow is seen very rarely. The synovial membrane is the seat of a gummatous synovitis. The cells of the articular cartilage soften and proliferate and then become eroded. These eroded areas do not correspond to the sites of intra articular pressure. Erosion and eburnation of the bones themselves are not extensive and whilst there may be a little crepitus upon movement, osteophyte formation or lipping of the articular margins does not occur. The pits which are made in the bone-ends are filled with gummatous material or fibrous tissue.

The tertiary manifestations of syphilis so far as they occur in joints improve rapidly with the administration of potassium iodide and bismuth probably more so than with some of the new intravenous preparations.

## ARTHRITIS DEFORMANS

Under the title of arthritis deformans is included a variety of joint diseases of which the etiology remains obscure in spite of innumerable investigations. Whilst such diseases are generally regarded as being produced by either toxic or infective agents little success has been achieved in defining exactly what these are. Many claims have been made concerning the true causes and for appropriate treatment but one after another they have failed to stand up to the test. Although this group of joint diseases is so intermingled it is possible to separate two main classes which differ essentially in their pathology and clinical signs.

## RHEUMATOID ARTHRITIS

Rheumatoid arthritis is the first of these. It is an acute or subacute polyarticular disease of either toxic or metabolic origin which finally becomes chronic. The characteristic feature is a thickening of the synovial membrane and the extra-synovial tissues leading to a chronic fibrosis with the production of contractures and deformities. It is a disease which may have either an acute or an insidious onset. Most commonly it develops in young adults of 20 to 30 years of age who previously have been quite healthy but there is a variety of this disease which commences in later periods of life about the age of 55 to 60. Women are more often affected than the opposite sex in whom it is a rare condition. Little or nothing is known as to its causation but there is a tendency to regard it as being due to metabolic disturbances rather than infection.

*Pathology*—In the early stages the inflammation is confined to the synovial membrane and periarticular structures, the capsule and ligaments of the joint. The synovial membrane becomes much thickened and shows hypertrophy of its villi so that the surface appears shaggy. Whilst there may be an effusion into the joint, this is usually small in amount. Histological examination of the synovia shows a low-grade subacute or chronic inflammation. As the condition progresses the synovial membrane and periarticular structures become more and more fibrotic and the neighbouring muscles atrophied and

contracted. In the early stages the articular cartilages are not involved, but in the process of time their edges are invaded by a pannus of granulation tissue which has spread from the inflamed synovial membrane. This granulation tissue gradually erodes and undermines the articular cartilage so that it becomes softened and necrotic. Its cells are slowly absorbed, being replaced by fibrous tissue and adhesions are likely to form between the opposing articular surfaces. The underlying bone becomes rarefied and the spaces which are thus formed are filled with fat intermingled with fibrous tissue. In this disease, as compared with osteoarthritis no osteophyte formation takes place nor except in rare instances does bony ankylosis result.

*Clinical Signs and Symptoms*—The onset as has already been said may either be acute or insidious but before any joint involvement is noticed or complained of these patients have for some weeks or months before been in indifferent health.

The disease starts most often in the small joints of the hands or feet following which signs appear in the larger joints especially the knees spreading thence to others so that in acute cases the patient must be confined to bed. The degree of pyrexia during the acute stage varies from just above normal up to as high as 103° F. or even higher. The patient is obviously ill and very rapidly the general health becomes impaired the pain in the joints preventing any restful sleep at night. The appetite begins to fail weight is quickly lost and the skin develops a sallow tint. A peculiar odour is associated with such patients probably owing to the fact that their hands and feet are always moist.

The disease tends to exhibit exacerbations and during the intervals the signs of inflammation in the joints settle down but after each remission the amount of permanent thickening is increased and unless steps have been taken to prevent them deformities are more noticeable. X-ray examination during the active stage shows no bone changes. As the acute signs settle down pain diminishes but the patient is left with various contractures or deformities depending upon how successfully the limbs have been splinted during the active process. An X-ray taken of the joints at this stage will show a decalcification of the ends of the bones with some translucent areas close to the articular surfaces and an absence or diminution of the joint space in consequence of damage to the articular cartilage. When all signs of activity have subsided patients begin to put on weight again and owing to their activity being restricted by the joint changes they are liable to become heavier than before.

*Diagnosis*—This is obvious in a typical example of the disease but any polyarthritis of sudden onset in a young male adult in spite of his denials should be very carefully investigated as to the presence of the gonococcus in the urogenital tract for rheumatoid arthritis is seldom seen in males. A gonococcal polyarthritis in the early stages gives rise to more pain than does the true rheumatoid arthritis and it can also be more crippling in its final end results.

*Prognosis*—The prognosis as regards complete recovery without any permanent disability is bad. Rheumatoid arthritis especially in the young adult tends to continue and progress in spite of treat-

though ultimately after many remissions it seems to burn itself out. This may however take several years and the patient will be much crippled from rigidity of many joints if not from actual deformities. In spite of the greatest attention, whilst the disease is active some deformities may develop. There are few chronic diseases which produce so pathetic a result.

**Treatment**—Since it is possible that rheumatoid arthritis is caused by some toxic absorption every endeavour must be made to discover the possible source for which purpose the teeth, tonsils, genito-urinary tract and alimentary canal require a thorough bacteriological examination with a view to isolating the causative organism. The teeth and nasal sinuses need to be X rayed as they may be infected without any symptoms. In few patients is anything found but in spite of this every attempt should be made to locate the cause for should any likely organism be isolated an autogenous vaccine may be of value. The general experience of vaccines is disappointing as they have no influence upon the progress of the arthritis. Complete rest in bed is essential for about two months with such splintage as may be necessary to make the patient comfortable and prevent the development of deformities. Physiotherapy in the acute stage is contra-indicated if it gives rise to any pain or swelling. When the more active signs have subsided and the pyrexia has completely settled treatment at a spa such as Droitwich or Bath, will sometimes produce a marked improvement in the condition of the joints and in the general health of the patient but at the start it is impossible to predict which patient is likely to benefit from these measures. One may improve out of all knowledge within a short period whilst another apparently similar in all respects remains quite stationary. The administration of cortisone for which so much was originally claimed needs to be very carefully controlled. It will relieve the acute signs and symptoms often in a most dramatic manner but when it is stopped the pain returns. Other drugs are employed in the treatment of this disease but it is too early at present to assess their value. Whilst it has to be admitted that treatment appears to have little effect upon the progress of the disease this will certainly settle down sooner or later. Often the inflammatory process in all the joints except one subsides whilst this one remains active and painful in spite of everything that is done. In such a state relief will follow an arthrodesis of the affected joint. In patients in whom deformities have developed, correction of these is necessary either by gradual splintage or by operative measures.

### STILL'S DISEASE

This disease is similar to rheumatoid arthritis. It is a poly arthritis of childhood associated with some enlargement of the spleen. The onset is acute and associated with pyrexia of a swinging nature. The child is seriously ill, loses weight rapidly and develops painful swellings of its joints similar to those seen in rheumatoid arthritis in the adult but the whole condition is much more severe and pain is a more marked feature. Deformities rapidly develop if permitted to do so.

The diagnosis is in doubt at first for the clinical picture is similar to that of acute rheumatism, but enlargement of the spleen and the failure to respond to salicylates leaves very little doubt as to the true nature of the complaint.

*Treatment*—This is very unsatisfactory and such a child is commonly left with the majority of its joints both large and small more or less fixed and rigid from periarthritic fibrosis. The only satisfactory method of splintage is to fix the limbs in the correct position in plaster of Paris under an anæsthetic. When this is done the acuteness of the disease will often subside at once and the temperature rapidly fall to a lower level. Such fixation requires to be continued until the general condition is satisfactory even if this takes several months. Afterwards massage, radiant heat and active movement will restore a surprising range of movement to joints which may appear at one stage to be completely rigid. The muscular wasting which is a very prominent feature of this disease takes many months before it is overcome.

### SPONDYLITIS DEFORMANS

This disease which results in rigidity of the spine is probably one variety of rheumatoid arthritis. It is seen in young adults and starts gradually with pain and stiffness of the lumbar spine. The history given in the early stages is that of stiffness of the back when rising in the morning which stiffness wears off in about half an hour. After some time this persists for longer periods and is associated with backache made worse by any strenuous exercise. Upon examination at this stage very little can be discovered in the way of clinical signs but one feature which is characteristic is limitation of the respiratory excursion. An X ray of the sacro-iliac joints often shows changes in one or both of these joints the joint space being narrowed with the presence of small cavities in the bone in proximity to the articular surfaces. To commence with it is entirely a periarthritic fibrosis with which is associated pain and rigidity. The disease spreads up the spine which in time becomes kyphotic and absolutely rigid being known as the *poker spine*. After a time pain and rigidity may appear in the hip joints and these become gradually stiff. Nothing is known as to its etiology and treatment must aim at the relief of pain and prevention of deformities especially of a kyphosis (see p 946). The progress of this disease is often very slow and indeed it appears quite often to burn itself out or to become quiescent for prolonged periods. X ray therapy would appear to relieve the patient of pain even if it does not render the disease quiescent.

### OSTEOARTHRITIS

This disease usually affects one of the larger joints and is characterised by atrophy, grooving and eburnation of the articular cartilages associated in the advanced stages with osteophytic formation at their edges. Though as a rule one joint only is the site of this disease there is no reason why others should not be involved.

In contrast to rheumatoid arthritis osteoarthritis is a degenerative condition. It is liable to develop in the joints of the lower limb especially the knee and hip as the result of the strain and trauma to which they are exposed. It may be described as the result of unfair wear and tear.

*Pathology*—The synovial membrane is inflamed and thickened as the result of cell proliferation and an effusion of varying amount, while never great may be present. Villous hypertrophy of the synovial membrane occurs and as the result of a fatty degeneration taking place in the synovial fringes a condition of lipoma abortivum may form fatty masses hanging into the joint. The articular cartilage softens then degenerates fibrillation of the matrix takes place and at those places where pressure occurs it is worn away and the bone-ends exposed. The cartilage cells at the edges of the articular surfaces proliferate and, growing out into the soft tissues form cartilaginous masses which undergo ossification and form osteophytes. Some of these may become broken off and form loose bodies (Fig 597). The bone ends first become softened and then in consequence of friction hardened eburnated and grooved. The development of these grooves is best seen in the knee joint. True bony ankylosis as the result of osteoarthritis never occurs.

FIG 597

Multiple loose bodies removed from a hip joint. These formed a small proportion of the whole.

Intra articular cartilages or ligaments are gradually destroyed and disappear. Enlargements of various bursae especially of the

semi membranous (p 1238) in communication with the joint are seen at times and, should one develop in a knee joint which is affected with osteoarthritis it is known as a Baker's cyst.

*Clinical Signs and Symptoms*—The patient is generally past middle life and symptoms may develop quite suddenly after some minor injury or reveal themselves more gradually. The patient complains of stiffness associated with a dull ache which is made worse by changes in the weather. Pain is complained of upon making any movement after a period of rest. Creaking in the joint may or may not be noticed but in the knee it is usually a prominent feature. Upon examination a little swelling may be observed and the temperature compared with the corresponding joint on the other side of the body may be raised. Pressure upon the synovial membrane at its reflection from the edge of the articular cartilage produces tenderness. There is a varying degree of limitation in movement which produces a fine creaking or crepitus.

In some joints especially the knee osteophyte formation can be felt. Muscular wasting in the early stages is not obvious though after a time it may be quite considerable. The symptoms of osteoarthritis are subject to exacerbations and during the intervals the patient may be entirely free from trouble until some minor injury or twist produces further symptoms. These intervals of freedom become less frequent and of shorter duration as the condition progresses.

Whilst many of these patients have septic teeth or are habitually constipated there is no evidence that these conditions cause osteoarthritis though there is no question but that the absorption of toxins from such a focus will intensify symptoms in the degenerated joint.

*X ray Examination* in early osteoarthritis shows no bone changes. After a time the bones will appear closer together the joint line being diminished as the result of damage to the articular cartilage. Later still osteophyte formation with lipping of the edges of the bones is visible. The degree of bone changes in such a joint bears no relationship to the symptoms. It is possible for a joint with very definite osteophyte formation to give rise to little or no pain whilst another with a nearly clear X ray may suffer intensely in this respect.

The treatment of osteoarthritis can only be palliative for it is not possible to prevent the joint getting worse. Any definite septic focus must receive attention and the bowels require regulating. Pain in the affected joint can be relieved in the early stages by radiant heat or diathermy but it must be appreciated that pain is the direct result of limitation in movement and that, if the range can be improved great relief will be given to the symptoms. In the past such a joint would have been treated with rest a splint and Scott's dressing. This only made the patient worse and it is now agreed that mobility of the joint must be improved if relief of symptoms is to be obtained. Therefore after the application of radiant heat the joint requires manipulation if possible without an anæsthetic a little further improvement being obtained upon each occasion. If this is of no value one manipulation under full anæsthesia followed by physical treatment and active use may obtain the desired result.

In those joints which are too much damaged for such means to be adopted, relief can be obtained with any certainty only by fixation of the joint to prohibit any subsequent movement. Provided the patient is in a sufficiently good general condition to stand the operation, such a procedure as arthrodesis gives great satisfaction. In the case of the hip joint some form of arthroplasty is often necessary in those patients who have both hip joints affected.

### OSTEOARTHRITIS IN SPECIAL JOINTS

The hip is quite commonly the site of an osteoarthritis which in old people is known as *morbus coxæ senilis* (Fig. 598). Osteoarthritis of this joint whilst commonly seen in later life may develop at any age. In the young it is apt to follow an unreduced separation of the femoral epiphysis or too forcible attempts at its reduction. It follows an untreated pseudocoxalgia in which the femoral head has become

misshapen sometimes within a period of a few years. It may occur about the age of 30 years in an unreduced congenital subluxation of the hip the arthritis developing between the femoral head and the acetabulum. In patients of about 50 years of age an osteoarthritis will sometimes occur in this joint without any definite reason. They may give a history of an accident many years previously and it is quite often found that in their younger days they were in the habit of taking excessive exercise during which this joint might have sustained injury without symptoms developing at the time.

*Pathology*—The synovial membrane is very much hypertrophied and the capsule of the joint thickened and fibrosed. The head of the



FIG. 508

Advanced osteoarthritis of the hip joint in an elderly patient showing narrowing of joint space, sclerosis of both bones and osteophyte formation.

femur is flattened like a mush room as if its substance had melted and then hardened again at the margin and shows a large amount of osteophyte formation. The head in an old-standing osteoarthritis of the hip may be found partly subluxated out of the acetabulum the upper and back lips of which have melted in the same way as the femoral head and then ossified again. The articular cartilage is almost completely destroyed and the two bone surfaces are composed of sclerotic bone.

*Clinical History*—The patient complains of stiffness upon rising from a chair of the leg becoming shorter or of the hip bone sticking out, whilst difficulty in getting the shoe on to the foot of the affected limb is sometimes noticed. Pain varies enormously. It may occasionally be so severe that life is miserable

by day and at night sleep is impossible but whilst pain is always present to some extent it is usually more of a constant dull ache. Pain along the course of the sciatic nerve is occasionally complained of rather than in the joint itself. Often by the time advice is sought the hip is fixed in adduction, flexion and eversion, so that sometimes the patient complains of pain in the lumbar region and not in the joint. Such pain is due to muscular strain in constantly maintaining a lumbar lordosis to compensate for the fixed flexion deformity of the hip and the patient often has no idea that there is little or no movement in that joint. Marked wasting of the thigh muscles is a prominent feature even in the early stages of this condition. An X ray shows the joint line either diminished or absent as the result of erosion of the cartilage whilst the head has become flattened irregular in outline and often subluxated

backwards and upwards. Large masses of osteophyte formation are usual upon the head of the femur and also on the lips of the acetabulum.

*Prognosis*—Many patients, after a time cease to have much in the way of symptoms and learn to adjust their mode of life to the condition which exists in the hip joint but in others the pain becomes worse and drastic measures may have to be employed to relieve it.

*Treatment* consists in such measures as radiant heat, ionisation, diathermy and massage which give the patient considerable relief if only for a limited period. Spa treatment does not produce as much improvement as it does in rheumatoid arthritis. Manipulation of the hip joint under an anæsthetic often gives temporary relief. The explanation of this is that the pain is due to fibrosis and contracture of the capsule rather than to formation of osteophytes and by manipulation the capsule and ligaments are stretched, physical treatment afterwards preventing them at any rate for a time becoming contracted again. Manipulation is also a therapeutic measure of value as by this means the bad position into which the joint may have got can to some extent be corrected. Under an anæsthetic the thigh is first abducted, the adductor muscles (if these are contracted) being divided with a tenotome so as to obtain as wide abduction as possible. The joint is then fixed in plaster in slight abduction. In this the patient can walk in a few days with freedom from pain for it is not weight-bearing but movement in osteoarthritis which gives rise to symptoms. Such a plaster may be worn for a period of three months and this fixation is often a means of relieving the patient from pain and thus enabling him to sleep in peace. Should all these methods of treatment fail surgical means will have to be employed. While all kinds of operations have been devised and employed for the treatment of a painful osteoarthritic hip there are only three methods which can be advocated with any certainty of success and that is the operation of arthrodesis, some form of arthroplasty or else an intertrochanteric osteotomy of the McMurray type which corrects the deformity of the limb and at the same time alters the thrust upon the joint. The particular method which is used for any patient must be decided upon after consideration of many factors such as the nature of the work done, the age and general condition of the patient and his ability to co-operate in a rather prolonged convalescence. The McMurray operation has the great merit that it is associated with little shock to the patient, a factor of great importance in the more aged. The relief of pain in this operation is only obtained in cases where there is no clinical movement at the joint. Arthrodesis is very difficult to obtain in osteoarthritis of the hip joint because the opposing joint surfaces are hard and eburnated.

At the present time the operation of choice is an arthroplasty. The head of the femur is removed and an artificial head introduced to replace it. There are several varieties of this.

In suitable patients this is a most satisfactory operation as the patient is provided with a mobile joint as well as obtaining relief of pain. It is of course as yet unknown how long such artificial heads will stand up to wear.



## THE KNEE

This joint is affected with osteoarthritis more commonly than any other. Women are peculiarly susceptible to degenerative changes of this nature in this joint. They complain of stiffness, pain and tenderness on movement after resting. Their knees are liable to give way and difficulty is experienced in coming down stairs rather than in ascending them. After any severe injury such as a fracture of any of the bones forming the knee joint osteoarthritis is liable to develop though the onset of symptoms may be delayed for many years. In the common variety in women the X-ray may reveal few changes while at times a joint which has only just begun to give symptoms will be found to show marked lipping and osteophyte formation in the film.

*Treatment*—Rest with a back splint is definitely harmful in the osteoarthritic knee of the middle-aged woman. Movement which is limited, especially as regards flexion, must be increased. For this purpose heat in some form must be employed, and then the masseuse is instructed gradually to increase the range by active and passive movements. The patient must be encouraged to do exercises to maintain movement afterwards. If such methods do not achieve the desired end manipulation under an anæsthetic will often succeed. In some knees the removal of osteophytes and even both cartilages which are so swollen and thickened that they prevent full extension of the joint, will result in great permanent improvement in function. When osteoarthritis follows upon some severe injury these measures may fail to give relief. Pain is too severe and the knee may have developed a fixed flexion which prevents the patient bearing weight upon it. Under these conditions an arthrodesis is necessary to relieve pain and provide a limb capable of bearing weight. The only disadvantages of a stiff knee are that the patient is unable to kneel and the limb is apt to be a nuisance in a bus or train but the relief of pain and the improvement in the general condition more than compensate for these disadvantages. In a few patients where the arthritic changes are principally confined to the patello femoral joint surfaces removal of the patella will cure the symptoms and avoid a stiff knee but the patient will need to be careful in coming downstairs, for there is a tendency for the knee to give way.

## THE ANKLE

Osteoarthritis is wont to develop in this joint after a Pott's fracture which has not been completely reduced, and even sometimes after an apparently perfect reduction. It is a very crippling disability for the patient is unable to walk on account of constant pain, and an arthrodesis is called for as the only means of relieving the condition. Arthrodesis of the ankle although it abolishes the movement of this joint handicaps the patient very little and an active life is perfectly possible as also is hard manual work.

## THE SHOULDER

In this joint osteoarthritis is uncommon but is often diagnosed as neuritis since the patient complains of pain down the front and

outer surfaces of the arm. Examination of the shoulder joint under such circumstances reveals limitation of movement in all directions, internal rotation being restricted more than any other movement. X-ray examination shows little if any osteophyte formation.

Treatment consists in manipulation under an anæsthetic, the arm being subsequently fixed on an abduction splint at an angle of 90 degrees to the trunk. Physical treatment with exercises to maintain the movement obtained by manipulation is employed and the abduction splint is worn until the patient can voluntarily hold the arm abducted at a right angle and can lower and raise it from the trunk to this position.

### LOOSE BODIES IN JOINTS

Loose bodies occur in several joints but it is the knee in which they are most often encountered. A single one may be found or as



FIG. 599

A single loose body in the knee joint.



FIG. 600

Multiple loose bodies in the knee joint.

many as two or three dozen (Figs 599 and 600). They may be either entirely free to wander about within the cavity of the joint or shut off in synovial pouches. Sometimes they are attached by a pedicle to the synovial membrane. Several varieties are found.

1 **Cartilaginous Loose Bodies**, which originate from cartilaginous nodules in the synovial membrane the so called synovial chondromata. To commence with such loose bodies are pedunculated but after a time they may become free and then give rise to symptoms. They have a smooth cartilaginous exterior with a nucleus of ossified bone in the centre and gradually increase in size deriving their nourishment from the synovial fluid. Such a loose body may develop in a joint which is otherwise normal but if they are multiple an osteoarthritis is commonly present (Fig. 601).

2 **Eckondroses** may be broken off and become free in the joint forming irregularly shaped loose bodies.

3 A portion of the articular cartilage may be torn off as the

result of violence and form a loose body. This is seen in the knee joint in the condition known as *osteochoondritis dissecans*. The fragment is separated from the lower end of the femur and leaves a hole at the place whence it came. Such a loose body is composed of articular cartilage covering a portion of bone the other surface of which is smoothed over by a layer of fibrous tissue.

4 **Fibrinous Loose Bodies** occur in joints after a hamarthrosis or in a tuberculous arthritis. In the latter condition there may be many hundreds of them. They are flattened and elongated and from their appearance are called *malon-seed bodies*.

The *symptoms* of a loose body are produced by it becoming caught between the articular surfaces. The joint is locked for a moment with acute pain, the loose body then slips out of the way and freedom of movement is restored to the joint. After the first attack a synovitis results but this becomes less frequent and of minor severity after each attack of locking. The patient can often isolate the loose body especially in the knee joint. Owing to its characteristic habit of wandering from one part of the joint to another such a body is sometimes known as *Gelenkmans* or joint mice.



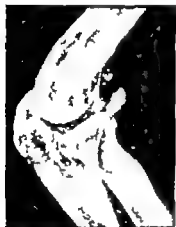

FIG. 601

Two loose bodies in the elbow

The *diagnosis* is usually confirmed by an X ray as these typical loose bodies contain an osseous nucleus. In the knee the diagnosis between a loose body and a torn semilunar cartilage is not always easy unless the former appears in the subarticular pouch, when it can be felt.

The history is all important as locking with a loose body is momentary whilst in the case of a cartilage this will remain out of position until it is reduced either by the patient or his doctor.

*Treatment* consists in removal through a small incision. In the knee if the loose body wanders about very freely after the joint has been opened it may get lost. In such a case the cavity should be flushed out with sterile saline when the loose body will often float out of the incision and obviate the necessity of a wide exposure.

The *prognosis* with a single loose body if no arthritic changes are present is good the joint being capable of full activity. If an osteo arthritis is present the removal of the loose bodies will improve the patient's function but the underlying arthritis may continue to cause trouble though often it ceases to do so when the loose body has been removed.

When resulting from injury it requires removal but the joint takes longer to recover than in other cases.

### HAEMOPHILIAC JOINTS

In the condition known as *haemophilia* any minor injury or twist is likely to result in a sudden effusion of blood into a joint cavity.

The knee is most often affected in this way. The joint becomes suddenly distended, hot and painful for no very obvious reason. After the first attack it may recover its normal function but further attacks are likely to occur and in a very short time the synovial membrane becomes permanently thickened and movements restricted. With repeated attacks of hæmorrhage adhesions develop and ultimately a chronic arthritis with destruction of the articular surfaces follows the joint becoming so lax that its stability is impaired.

*Diagnosis*—At the first attack this may be difficult but the painful and sudden distension of the joint without any serious trauma should always give rise to a suspicion of the true nature of the condition also if careful enquiry is made into the history some information of previous hæmophilia in the family can be obtained.

*Treatment* consists in absolute rest in bed with a pressure pad and bandages to help the absorption of fluid. Later gentle massage and exercises to keep the muscles in condition are desirable. Under no circumstances must the joint be aspirated as this is likely to start the hæmorrhage again.

The *prognosis* as regards the affected joint is not very good in consequence of the disorganisation which ultimately may occur as the result of repeated hæmorrhages. A splint of some kind is necessary to enable the patient to get about.

## NEUROPATHIC ARTHROPATHIES

### CHARCOT'S JOINTS

A neuropathic arthritis is a condition in which the joint undergoes certain degenerative changes the patient being the subject of some disease of the nervous system. It is most commonly seen in tabes dorsalis when such an affection is known as a Charcot's joint. A similar type of arthritis occurs in association with syringomyelia and apart from any other sign if it is present in the upper limb the underlying disease is probably this latter.

Two distinct clinical types are met with—

1 The hypertrophic, in which the joint becomes disorganised and enormous masses of new bone are formed around the edges of the articular surfaces. Bony masses may also form in the synovial membrane or in tendons as for example in that of the quadriceps when the knee is affected.

2 The atrophic type which is not as common as the previous variety. In it the joint becomes distended with fluid there is some thickening of the synovial membrane and the bone-ends become rarefied and absorbed (Fig. 602).

Nothing is known of the pathology of this condition except that it occurs in tabes with degenerative changes in the posterolateral columns of the spinal cord but why in one patient the hypertrophic form is developed and in another the atrophic is unknown. The knee is most often involved though any joint may show these changes.

Occasionally more than one joint may be affected. In both varieties the onset may be quite sudden without any previous history.

*Clinical History*—The patient either seeks advice because the affected joint is unstable or may complain of lightning pains in the limb without having noticed any pain in the joint. This is swollen, with a varying amount of effusion, which in the atrophic type is more marked than in the hypertrophic. Abnormal mobility is present especially in the atrophic type in which, owing to softening of the ligaments, the bones can be moved on each other in all directions. In the hypertrophic variety much creaking may be felt and large masses of bone are palpable in and around the joint. Other signs of tabes are usually present such as an Argyll Robertson pupil, loss of knee-jerks and ataxia, but in a few patients the development of the joint condition is the first sign of any lesion of the central nervous system.

An X-ray examination will reveal the nature of the joint disorder if this has not already been decided by a clinical examination.

The prognosis varies greatly with each individual. In one the condition will remain unchanged often for a year or two whilst in another especially if the lesion is of the atrophic type the absorption of bone may take place very rapidly and the stability of the joint become impaired within a short interval.

FIG. 602

Charcot's disease of the ankle joint.

*Treatment* can aim only at providing some form of splint which will enable the patient to bear weight on the limb by rendering the joint more stable. Great care must be taken to avoid pressure sores whilst using this splint for the sensation of the limb is impaired. Any attempt to render the joint stable by operation is undesirable on account of the danger of its becoming infected.

As has already been pointed out a similar articular condition may develop in syringomyelia, a disease in which there is a glomatous degeneration of the spinal cord. It occurs generally in the cervico-dorsal segment and is characterised by loss of the sensations of pain, heat and cold, together with muscular atrophy. Owing to the site of the cord lesion an arthropathy in syringomyelia is most commonly seen in the upper limb. The atrophic form is nearly always found in this disease. The patients are usually much younger than those who develop the typical Charcot's joint of the lower limb.

*Treatment* is unsatisfactory and the wearing of any apparatus is especially difficult as the danger of trophic ulcers is very great. Joints of this nature may develop in other nervous diseases such as myelitis, disseminated sclerosis, anterior poliomyelitis or spina bifida, but they are so rare as to require mention only.

## HYSTERIC JOINTS

These joints are very much more common than is sometimes realized. No age is immune, even very young children being liable, especially after a minor injury, and often the most unlikely people develop troubles of this nature. The characteristic clinical feature of all of them is that the affected limb and joint are held in a grossly exaggerated position such as is seldom seen in any organic disease. Great pain is complained of and the joint concerned is held rigidly fixed. Any attempt to move the joint, however slight, increases the pain of which the patient complains, and such endeavour is firmly resisted. Clinical examination will fail to reveal any signs of disease in the joint. During sleep the limb may be seen to lie in a normal position, and under an anæsthetic may be moved fully in every direction. The greatest care needs to be taken before a diagnosis of hysteria is made, for to treat a joint with an organic disease as hysterical would be a disaster.

Treatment is always very difficult. In young children, when it follows some minor trauma, if no notice is taken and the child is sent to school and allowed to play games, the condition clears up. But in adults the problem is quite a different one. The patients are usually introspective and surrounded by troublesome relations who in their attempts to be kind often make it harder to obtain a cure. The patients may show every eagerness to be cured and yet at the same time resist treatment. They should be removed from proximity to relations and friends and placed under the care of a psychologist. Unfortunately, even if he is able to cure the particular condition from which they are suffering, there is a great liability for some other manifestation of hysteria to develop, perhaps months or years later, should a favourable emotional state arise.

F. P. BROCKMAN

## CHAPTER XLIX

### DEFORMITIES

**A** DEFORMITY may be defined as a morbid alteration in the form of a part or organ of the body. This does not mean that there is necessarily any visible alteration in the outline of the part but the morbid alteration is such that its presence is revealed by a certain loss of function. Modern orthopaedics are directed towards the study of the form and function of the human frame their attack is trained on those affections which deform the architecture or arrest the balanced mechanism of man's body. Injuries of bones joints muscles nerves and soft structures which result in loss of form or function are thus their legitimate objective.



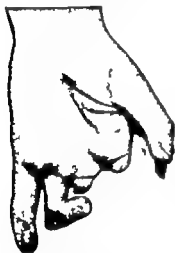

FIG 603

Congenital deformity of the hand.

Prevention is always better than cure and if the principles and practice of preventive orthopaedics were more liberally applied to-day many of the more severe degrees of flat foot scoliosis and like deformities would never occur. It must be realised that many deformities are the end result of postural or static anomalies acquired as a consequence of bad habit rather than the result of a definite pathological lesion. An elaborate mechanism is required to control and maintain the upright position of the body. When

this mechanism fails the body processes are upset and many obscure and distressing maladies may result. In such cases the body posture must be corrected.

*Congenital deformities* are either primary or secondary the latter differing in no way from similar conditions in post natal life. The primary congenital error is due to some inherent defect in the fertilised ovum (Fig 603) which spontaneously influences the development of the embryo while the secondary error arises from some such extraneous cause as the continued fixation of a part in such a position as to give rise to structural moulding or retardation of development from nutritional disturbances or even some maternal infection during the early part of pregnancy. A congenital deformity is not necessarily obvious at birth. The tendency to congenital dislocation of the hip may be present but the actual dislocation may be delayed until the child attempts to walk.

Apart from congenital conditions deformities fall into one of five groups —

- Affections of bones
- Affections of joints
- Affections of muscles tendons and other soft structures
- Affections of the nervous system
- Static deformities

In the production of deformity the earliest factor is usually gravity. Thereafter there is shortening or contracture of muscles and soft tissues and ultimately deformity of bone from alteration of pressure or of growth. It is clear therefore that the subject of deformity is no narrow speciality but a most important branch of surgical science worthy of the closest study.

## DEFORMITIES OF THE UPPER EXTREMITY

### (CONGENITAL ELEVATION OF THE SCAPULA

This is often called Sprengel's shoulder though he was not the first to describe it. The deformity is characterised by an abnormally high and permanent elevation of the shoulder girdle. It is frequently associated with other deformities such as absence of vertebræ fusion of ribs or cervical rib.

The shoulder girdle first appears as a cervical appendage and gradually descends by the end of the third month of intra uterine life to the level of the upper part of the thorax. The failure of the normal descent is the cause of this congenital deformity and it is likely that this is due to a failure of normal lengthening of muscles whose cells remain in the myoblastic stage.

The condition is often bilateral and the scapulae are fixed in an abnormal manner to the vertebral column either by a cartilaginous bridge or by a band of stout fibrous tissue. The muscles which elevate the shoulder girdle are usually deficient.

*Clinical Features* — The scapula may be as much as 4 in. higher than normal and rotated so that its lower angle is nearer the vertebral column. Abduction of the arm is restricted in many cases, since the usual degree of scapular movement is absent. The deformity is usually the chief complaint and only occasionally is there any weakness of the limb. The shoulders are asymmetrical and the neck appears short. Torticollis and scoliosis are present when the case is unilateral. The X-ray appearances are characteristic the unduly high situation, abnormal rotation and small size of the scapula being the principal features.

*Treatment* — Where the scapula is anchored to the spine by means of a bone or fibrous tissue bridge the latter may be removed and any shortened muscles tenotomised at the same time. Removal of a large part of the upper vertebral angle of the scapula is advocated by some in order to permit further abduction but operation is usually disappointing and rarely advisable.



## CONGENITAL ABSENCE OF THE RADIUS

This is a rare developmental error but important because it is the commonest cause of club hand, the hand being permanently deviated from the normal axis of the forearm towards the radial side. In many cases the condition is bilateral. It is often hereditary and may be associated with other forms of congenital anomaly notably harelip and certain forms of club-foot.

It is believed that the cause lies in some inherent abnormality of the developing mesoderm which goes to form the forearm bones.

*Pathology*—Frequently the radius is completely absent. Occasionally however the defect is partial in which case a small part usually at the upper end remains. The ulna is curved short and thick, and sometimes of considerable size. There are further abnormalities to be found in the musculature of the arm. The biceps often finds a new insertion but may be absent or fused with the brachialis anticus. The supinator longus is absent in about half the cases and, even when present is usually short and stout.

*Clinical Features*—The arm as a whole is atrophied and weak. The forearm is short, stubby and bowed posteriorly. The hand is small and atrophic. It is deviated to the radial side and slightly palmar flexed. The thumb is often absent but in spite of these deformities the limb may retain a surprisingly good function, though grasping power is usually impaired.

*Treatment* is rarely profitable. Indeed, most surgeons are pessimistic in their outlook towards this deformity whatever treatment is carried out. This is not surprising since the anatomy of the arm is so profoundly disturbed. The most satisfactory method probably is by an oblique osteotomy of the lower end of the ulna outwards and downwards manipulating the hand to the ulnar side and wedging the lower end of the upper fragment into the carpus. Bone chips round this area increase the healing and hence the stability. Prior to the manipulation it is usually necessary to divide many of the shortened structures.

## MADELUNG'S DEFORMITY

Congenital subluxation of the wrist or Madelung's deformity is in many cases not a true congenital condition but is the result of some occupational strain or even severe injury and may result from a Colles's fracture. It is often found in washerwomen following the continuous rotatory strain to which the wrist is subjected by the wringing of clothes. It is due to a tear or dislocation of the attachment of the triangular disc of fibrocartilage which is responsible for the strength of the inferior radio ulnar joint and as a result of this the lower end of the radius dislocates forward carrying with it the carpus and leaving the lower end of the ulna prominent on the dorsum of the wrist.

*Clinical Features*—The wrist appears enlarged and dorsiflexion of the hand is impaired. In severe cases rotation of the forearm is limited. The wrist is loose insecure and irritable. In older cases the lower extremity of the radius is bent or curved forward. The deformity is

easily reduced but recurs immediately the pressure is released. Not infrequently the condition is bilateral (Fig. 604).

*Treatment*—The symptoms do not always justify operative interference but in cases of long standing with much disability operation

FIG. 604  
Bilateral Madelung's deformity

may be attempted. Milch describes an operation where by means of strips of fascia lata the ulna is held back in position by this artificial ligament. In many cases subperiosteal resection of the lower end of the ulna gives a good result.

#### CONGENITAL CONTRACTURE OF FINGERS

This condition is often hereditary and is most frequently seen in the little finger of one or usually both hands (Fig. 605). The finger is flexed but in contradistinction to Dupuytren's contracture the proximal phalanx may be hyperextended. Extension of the middle and



FIG. 605  
Congenital contracture of little finger. The hyperextension of the metacarpo-phalangeal joint is not as marked as usual.

terminal phalanges is checked by what appears to be a congenital shortening of the soft parts on the flexor side. In some cases several fingers may be similarly affected.

In infancy manipulation and stretching may overcome the deformity by lengthening the contracted tissues. In later life the prospect of cure is slight and there is a tendency to further contraction which may be corrected by shortening the proximal phalanx.

#### TRIGGER FINGER

This is a condition in which some obstacle to full movement is present in the affected finger so that the movement can only be

completed by very considerable effort on the part of the patient or with assistance. When an attempt is made to extend the fingers from the fully flexed position the affected finger lags behind in the flexed position but jerks into extension when the obstruction has been overcome. When passively moved slight resistance is encountered until a certain point is reached, after which movement is free.

It usually affects the middle finger of the right hand, particularly in women. The obstruction is caused by abnormal narrowing of the tendon sheath from thickening of its wall (tenovaginitis stenoseans).

The most satisfactory method of treatment is to expose the tendon sheath and incise it longitudinally leaving it unsutured.

### DEFORMITIES OF THE ELBOW

**Cubitus valgus** is the name given to the deformity in which the forearm is abnormally abducted at the elbow joint, while in **cubitus varus** the inclination is in the other direction. Both of these conditions may occasionally be seen as congenital deformities. They are, however, much more common as a result of a supracondylar fracture of the humerus which has united without being properly reduced. They are usually associated with a considerable degree of laxity of the ligaments of the elbow especially in a third type of case which is associated with rickets.

Normally when the supinated forearm is extended there is an angle of 170 degrees opening outward. This is called the "carrying" angle because the hand is thus held at some distance from the body while the arm is in contact with the trunk. The angle is not apparent when the forearm is pronated. There is thus a certain degree of cubitus valgus which is normal. Among women however this normal angle may be exaggerated to produce a deformity. In cases of extreme deformity the ulnar nerve may be affected and partially paralysed. Each of the deformities may be treated by osteotomy of the humerus just above the articulation after the method used to correct deformities of a similar nature at the knee. After osteotomy the deformity is corrected the position secured by a plate and the arm and thorax fixed in a plaster case. In most cases however the deformity is so slight and the function of the arm so little limited that it is unnecessary to carry out any treatment.

### DEFORMITIES OF THE SPINE

#### SCOLIOSIS

**Scoliosis** is a lateral curve of the spinal column and may be either postural or structural. These two types can be easily differentiated in detail but clinically the most important diagnostic feature is the disappearance of the single postural curve on recumbency or forward flexion of the trunk.

1 **Postural Scoliosis**.—Postural or functional scoliosis is one which (a) can usually be corrected by taking the body weight off the spine : *e.* in the supine position (b) is common in school children and

particularly in girls and (c) may be caused by faulty posture while sitting at a school desk during the period of growth or by any compensatory tilt produced by difference in limb length. It is a disorder in function similar to other postural deformities.

The typical features of a right-sided postural scoliosis are (Fig 608) —

- (1) A general curve concave to the left
- (2) Elevation of the left shoulder
- (3) Backward displacement of the right shoulder girdle and forward displacement of the left
- (4) Exaggeration of the hollow at the waist line on the right side

Functional scoliosis may be associated with other evidences of muscular weakness such as round shoulders, lax abdomen and weak feet.

The prognosis is good and treatment is directed to the cause—that is remedial treatment under a physiotherapist. If due to disparity in limb length this must obviously be corrected. The exercises are such that restore mobility to the spine to allow the deformity to be corrected and thereafter the patient is taught the habit of voluntary control until it becomes an established reflex. The effects of improperly adjusted clothing which pulls unevenly on the shoulders of ill-designed school furniture of bad habits of carrying or reading in poor attitudes and of defects of sight must all be carefully considered and their importance assessed. Where the child is weak and pale the diet may be found to require adjustment, fatigue should be avoided, and an adequate amount of fresh air and sleep prescribed.

Particular attention is paid to re-education of the special muscle groups which hold the body erect and in its normal symmetrical attitude. The type, vigour and duration of the exercises are regulated according to the patient's ability to complete them without fatigue. Where the patient tends to return to the faulty position between the exercises it is advisable to fit a light temporary corset.

**2 Structural Scoliosis.**—In this type in which the lateral curvature is combined with a rotation of the vertebrae voluntary correction, by recumbency or forward flexion of the trunk is impossible as there is alteration in the actual shape of the vertebrae and in more advanced cases, in the thoracic cage.

The best classification from the etiological point of view is that of Cobb —

- (a) Myopathic Muscular dystrophies, torticollis
- (b) Neuropathic Poliomyelitis etc
- (c) Osteopathic Congenital—wedge vertebra thoracogenic—empyema, thoracoplasty
- (d) Idiopathic This accounts for the greatest number of cases

In some cases the cause is self-evident but in the last—idiopathic—group little is known about the cause. It has been suggested that there is some error in the neuromuscular mechanism and a consequent inco-ordination of the small rotator muscles controlling the movements of the individual vertebrae.

*Pathology*—The vertebrae at the apex of the curve are unilaterally compressed to a wedge shape with rotation of these bodies. The spinous processes are deflected towards the convexity of the curve owing to the rotation that takes place. Ligaments and muscles on the convex side are thin and atrophied while on the concave side there is hypertrophy and thickening. The thorax undergoes a twist in a direction opposite to that of the spine so that its horizontal diagonal is altered. Development of the internal organs is modified, with impairment of the functional activity.

*Clinical Features*—In the early stages of this condition the patients are comparatively healthy and suffer little inconvenience. They are able to attend school and their physical development is almost equal to that of a normal child. Usually the mother consults the doctor owing to some outstanding feature in the child, such as a high shoulder, high hip, prominent shoulder blade or a slant in the waist-line. Usually the deformity is well established before treatment is sought. Pain is seldom the complaint under the age of 10 years. It usually takes the form of a mild backache increasing on exertion. At a later stage there is pain as a result of pressure of the lower ribs against the iliac crest. Occasionally too referred or root pains are experienced in the limbs, chest or abdomen. Gastro-intestinal disturbances may occur from pressure on the abdominal organs while similar pressure on the chest causes dyspnoea and tachycardia, especially on exertion. Later in life painful secondary arthritis of the spine arises.



FIG. 606

Adolescent scoliosis.

*Examination*—The curve is usually to the right and some or all of the dorsal vertebrae are involved. There is usually a secondary compensatory curve in the opposite direction above and below the main curve. The shoulder and the scapula are at a higher level on the convex side. The ribs on this side are prominent and project backwards and their angulation is increased. The backward projection is often so prominent as to merit the term *razor back*. The right arm hangs away from the body producing an increased brachio-thoracic angle and is farther from the midline than the left. On the side of the convexity the changes are the reverse of those noted. The asymmetry of the chest is also apparent from the front. The right side is flattened and the left ribs project. The left costal margin is very prominent and frequently everted.

In antero-posterior radiographs when the curve is limited to the thoracic region the shape of the spine can be aptly likened to that of a question mark. The vertebrae at the apex of the curve are wedge-shaped the base being on the convex side. The abnormal position of the spinous processes—pointing to the convexity—is evidence of the rotation of the spine.

*Diagnosis*—A lateral curvature occurring before puberty and not

associated with pain suggests a diagnosis of scoliosis. When scoliosis is present it must be decided whether it is (a) postural or (b) structural and the exact type of curve defined. The cause should be ascertained if possible as this may have some bearing on the treatment.

The amount of curvature can be measured from an antero-posterior radiograph. Lines are drawn from the centre of the body of the vertebra at the apex of the curve to the centres of the bodies at each end. The angle between the two lines determines the amount of deformity and is useful in measuring improvement or otherwise. The X-ray should be taken in the standing position to determine the maximum as it is smaller in sitting and still less on lying.

The condition may be differentiated from Pott's disease which presents pain on movement and loss of spinal mobility with impairment of general health and from arthritis deformans which usually occurs in adults and is characterised by pain and stiffness, a diminution or loss of the lumbar convexity and a gradual curvature showing little or no rotation.

*Treatment*—The treatment of this type is a complicated problem since there are serious and advanced alterations in the shape and internal structure of the various parts of the trunk. An attempt is made to stretch the shortened and contracted tissues to re-establish or increase the spinal mobility and to overcome the malposition and deformity of the vertebrae.

This may be carried out under one of three heads or combinations of them: (1) remedial exercises, (2) corrective jackets and (3) operative treatment.

1. *Remedial Exercises*—Exercises are useful only in the mildest types of structural scoliosis but they play a part in all phases of treatment. If they do not cause any improvement either the exercises are not being properly performed or what is much more likely the spinal error is too exaggerated. Exercises increase the strength of the muscles and the mobility of the spine, improve posture and have a wholesome effect upon the patient's general condition. The essential features of the exercises are the localisation of movements to particular regions of the spine and the development of mobility and poise.

■ *Corrective Jackets*—Before fitting a corrective jacket the spine should be mobilised by some method of passive stretching. Lovett uses a special table on which the patient lies face downwards with the legs hanging over the end. Three canvas straps are fitted to the table and work through pulleys. One strap circles the shoulder girdle and one the pelvis, these being respectively above and below the primary curve. When pulled on they tend to straighten out the spine. A third strap surrounds the chest at or about the level of the deformity and traction on it in the opposite direction enhances the corrective force. The lateral deviation may benefit but the manipulation has little effect on the rotation of the vertebrae. When the maximum correction has been obtained by this method a jacket of the Abbott or the Rueser type is fitted (Fig. 607).

The features of the Abbott method of forcible correction are as follows. The patient is placed in a position of flexion on a spec-

frame. The pelvis and shoulders are fixed by canvas bands and corrective pressure exerted on the deformity by a further canvas band, as on the Lovett table. A jacket is then applied in this position of flexion and is no longer on the side of the concavity. Large windows are cut over the flattened ribs both behind and in front and small oblong gutters over the rib humps. Through these latter openings pads of felt are inserted to exert pressure on the bulging part of the ribs. Additional pads are inserted about a week after the application of the jacket and thereafter at weekly intervals up to the limit of the patient's resistance. During treatment the results are judged by the clinical appearance of the back and chest and especially by the X-ray appearance of the spine.

*Risser Turn-buckle Jacket*—This is a plaster jacket and includes the hip on the convex side of the primary curve, the shoulder on the



FIG. 607

The Risser jacket.

concave side and the head if it is a high dorsal curve. When the jacket is dry it is divided horizontally at the level of the apex of the curve and a turn buckle applied on the concave side and a hinge incorporated in front and behind. Care is taken to avoid pressure sores especially on the convex side where the cut edges of the plaster approximate. The turn buckle is tightened one turn daily.

When maximum correction is obtained the gap between the plaster sections may be filled in with fresh plaster so maintaining the position, and the turn buckle removed. If operative fusion is to be carried out a large window is cut in the plaster for obtaining access to the spine.

An alternative to plaster jackets is the Milwaukee brace. It has to be carefully fitted and requires considerable skill in manufacture. It consists of two sections, one gripping the pelvis and the other the chin and occiput. These are joined and the brace can be lengthened by turn buckles.

**3 Operative Treatment**—The great majority of cases of rigid scoliosis either cannot be completely corrected or tend to recur whenever treatment is stopped. In these spinal fusion is indicated to prevent the deformity increasing. The operation is particularly recommended in patients who seem doomed to wear jackets or some other form of heavy apparatus all their lives. It is also indicated in the few cases who complain of pain and in those where there is undue fatigue and instability.

When the maximum amount of correction has been obtained by passive stretching and by plaster jacket correction a fusion operation is carried out to prevent relapse. The operation may be of either the Hibbs or Albee type. Ordinarily a modification of Albee's method is used, and large quantities of silver bone grafts and cancellous bone are employed and applied along the raw spinous processes and in contact with the laminae and transverse processes on the concave side.

of the curve the ends being embedded between the split segments of the upper and lower spinous processes. The facet articulations are obliterated as completely as possible. The operation is done in stages the first being a long grafting operation on the concave side and a shorter one on the convex and the reverse at the second so avoiding a weak junction point. Blood transfusion and bone from a bank lessen the severity of this formidable operation. After operation the patient is immobilised for about six months by which time ossification should be complete and the vertebrae securely ankylosed. Thereafter a light plaster-of-Paris jacket is applied and the back supported for at least another six months. If no relapse has occurred at the end of this time the patient is given a corset which is worn day and night the day and finally altogether. During this period of treatment gymnastic exercises are unnecessary.

Attempts are in progress to correct the deformity by arresting the epiphyseal growth on the convex side by stapling but this is still in the experimental stage.

It is important to note that increase in the severity of this condition only occurs during the development or growth of the spine which usually ceases between 14 and 16 years of age. Hence it is vital to recognise and treat the progressive form of structural scoliosis early.

### KYPHOSIS

**Adolescent Kyphosis.**—The normal antero posterior curve of the spine is subject to many variations so that it is difficult to say when a borderline has been crossed and a pathological kyphosis produced. The commonest form of adolescent kyphosis is the type known as "round shoulders" (Fig 608). While the error may become apparent any time after the erect position is assumed the majority of cases occur at adolescence and considerable interest centres round the question of their etiology. Some may be due to congenital factors others to conditions associated with muscular weakness and consequent bad posture others again to rickets or vertebral epiphysitis.

Vertebral epiphysitis was described by Scheuermann in 1921 when he found definite radiographic alterations consisting of irregularity and deformity of the epiphyseal discs. Scheuermann considered the process analogous to that of juvenile osteochondritis. X rays demonstrated an epiphyseal irregularity at the anterior edges of the bodies—Schmorl's nodes—together with a definite wedge-shaped deformity of the somewhat atrophied vertebral bodies. The intervertebral space is narrowed and is clouded and mottled (see p 947).

**Clinical Features.**—Adolescent round back is commonest between the ages of 12 and 16 years and usually affects the thoracic region. Symptoms are remarkably few indeed, the only one of note is the deformity. Occasionally however there may be vague backache or a history of easily induced fatigue.

In the type due to epiphysitis there may be pain local and referred to the legs and the spinous processes of the vertebrae may be tender.



In the postural or muscular type the child lacks vigour and is usually much below the average in muscular development. His movements and gait are clumsy and there may be other evidences of defective muscular tone such as prominent belly and flat foot. The attitude is characteristic: the head is flexed, the thoracic curvature and the lumbar lordosis increased, the shoulders droop, the chest is narrow and flat and the scapulae are prominent. If it is possible to undo the deformity such a case is referred to as of the *flexible* type. In many cases however the attitude becomes fixed and permanent when ossification is complete at about 22 years of age and is then the *resistant* type. It is often associated with a degree of scoliosis.



FIG 608

Adolescent kyphosis.

**Treatment—A Postural Type.**—When the deformity can be reduced, either actively or passively treatment should take the form of mild stretching and of supervised exercises designed to develop the spinal and abdominal muscles. Where the condition is resistant, thorough mobilisation of the vertebral column by stretching is necessary. This is most efficiently accomplished by stretching the shoulders over a padded roll. The forcing back of the scapulae tends to stretch the contracted soft tissues. Hospital treatment and a plaster bed are often necessary. The hollow in the plaster opposite the kyphosis may be filled in gradually with padding so extending the spine and reducing the pressure on the front of the bodies and allowing them to grow. When the spine is flexible gymnastic exercises are employed. A certain number of patients will require a corset or brace until their muscles have developed sufficiently to maintain the improvement. Exercises to preserve the muscle tone should be carried on throughout this period. This regime should continue for six to twelve months—thereafter a plaster bed to maintain the reduction.

**B Organic Type.**—In this form the spinal error if untreated is progressive. Treatment follows similar lines to that of early tuberculosis of the spine: *a.* absolute recumbency on a Whitman frame with traction applied to the head or legs or both. After three months of recumbency the child is allowed up but the spine should still be protected by a plaster-of-Paris jacket.

**Adult Round Back (Senile Kyphosis).**—Increasing spinal deformity commonly accompanies advancing years and is associated with a variety of pathological changes in the spinal components. Many of these cases have hitherto been classed as osteoarthritic and certainly the vertebral changes often bear a close resemblance to this condition. Others are ascribed to occupation, the demands of which have led to certain adaptive changes rendered permanent as the years go on. The bowed back of old age has been regarded as almost physiological, and few attempts have been made to separate or classify the varying pathological types.

Various groups may nevertheless be recognised —  
 1 TRUE SENILE KYPHOSIS in which the spinal curvature is the characteristic process the intervertebral discs being the site of degenerative changes so that pressure on the front of the vertebral bodies is increased. The bodies being osteoporotic and soft become wedge shaped and fuse anteriorly.

2 SPONDYLOSIS DEFORMANS in which there is usually some curvature but the intervertebral discs are degenerated and the vertebral bodies profoundly altered while there is a marked tendency to the production of marginal osteophytes and ankylosis. These changes have hitherto labelled such a spinal condition as osteoarthritis or spondylitis deformans.

3 SENILE OSTEOPOROSIS —Here there is a slighter increase in the spinal curvature. The main incidence of the degenerative changes has fallen on the vertebral bodies which are soft and allow the discs to bulge into them producing the typical fish tailed vertebra. The discs are relatively normal at least in the early phases of the disease. Schmorl believes the process is a result of the atrophy of disuse.

4 LÖF BECHTREW'S DISEASE —Here the main change is in the small intervertebral joints along with ossification of the discs with resulting ankylosis of the whole column. There is usually no history of trauma. The patients complain of backache and increasing deformity.

*Diagnosis* —In addition to distinguishing between the different members of this series senile kyphosis must be distinguished from those diseases of the vertebral body which result in deformity. The most important of these are tuberculosis—rare at this age—and Paget's disease.

Senile kyphosis is seldom amenable to treatment but if pain is a prominent feature the use of a spinal brace or a chin support may give some measure of relief by preventing the constant drag produced by the weight of the head.

## LORDOSIS

This is the name given to an abnormal degree of the normal anterior curvature of the spine *so where there is an undue anterior convexity*. It is almost invariably compensatory in nature and is found in association with a kyphosis at another part of the spine as in tuberculosis with a marked posterior gibbus. It occurs above and below the diseased area to correct in part the forward flexion caused by the gibbus. In stout females there is usually a considerable degree of lordosis in the lumbar region as there is also in those who are pregnant or have abdominal tumours of any size. There are instances however where the condition is not compensatory—in such affections as rickets spondylolisthesis and rarely in infantile paralysis. It is sometimes seen in people whose occupations necessitate the carrying of heavy loads suspended from the shoulders as in street hawkers with a heavy tray of goods.

*Treatment* —The treatment of these abnormal anterior convexities is the treatment of the underlying cause or its elimination. Ricket

lordosis demands general treatment of the disease itself—local support for the weakened musculature and massage exercises and electricity to increase muscular tone

## DEFORMITIES OF THE LOWER EXTREMITY

### CONGENITAL DISLOCATION OF THE HIP

Congenital dislocation of the hip joint is one of the commonest and most important of congenital deformities. It is a partial or complete displacement of the head of the femur from the acetabulum probably as a result of some congenital malformation of the parts entering into the formation of the joint. The number of cases in girls exceeds those in boys to the extent of seven to one. It may be hereditary and accompanied by other anomalies of development.

Primarily there is no socket present on the wing of the ilium, but the acetabulum is formed by condensation and growth of cartilage round the head of the femur. In congenital dislocation the growth of this cartilage does not keep pace with the growth of the head. This retardation in the development of the postero-superior quadrant of the acetabular rim may be temporary provided that the area in question is carefully protected from any pressure such as would result if the head of the femur were dislocated from the acetabulum. Congenital dislocation of the hip is therefore a symptom of hypoplasia of the acetabular rim, the latter condition being the primary error.

*Pathology—Changes in the Bones.*—The acetabulum is abnormally shallow owing to the failure of growth of the cartilaginous rim. The cavity is converted from the normal circular contour into a triangular depression with its base in front and below and its apex above and behind. The deficiency in depth is most apparent in its postero-superior quadrant. On examining the pelvis from the front it will be seen that the outer surface of the ilium and the floor of the acetabulum lie practically in a straight line owing to the absence of the usual projecting rim at the upper part of the cavity. Above the acetabulum on the dorsum ili there is a depression, lined with perosteum in which the head of the femur rests insecurely separated by a fold of capsule.

The head of the femur is small, atrophied and flattened on its medial and posterior aspects (Fig 609). In some cases it is absent.

The neck of the femur is short, depressed and sometimes anteverted, so that the normal angle of 120 degrees is increased until in late cases it may be almost 90 degrees; i.e. the neck appears to project straight forwards from the shaft. As a result of this when the dislocation is reduced, the limb is rotated medially and the patella looks directly inwards.

In bilateral cases the pelvis is tilted forwards and the normal lumbosacral lordosis increased. The innominate bone is small and atrophied, and lies more vertically than normally so that the iliac crests are approximated. In unilateral cases the bone on the affected side is imperfectly developed, while the whole pelvis has a lateral inclination and the shape of the inlet is obliquely ovoid.

**Changes in the Soft Parts**—The capsule is said to assume an hour-glass shape one cavity containing the head the other covering the acetabulum the constriction between them being produced by the iliopsoas tendon which crosses the capsule at this level. The capsule forms a suspensory ligament for the pelvis and indeed supports most of the weight of the body. It accordingly becomes hypertrophied particularly at its anterior and inferior aspects.

There is considerable alteration in the muscles. Those running in the same axis as the femur are shortened and form a formidable obstacle to reduction. The transverse muscles (the obturators quadratus femoris and psoas tendon) are stretched and elongated and become functionally incompetent. The gluteal group show little organic change but since they are without their fulcrum their power is considerably diminished.

**The Dislocation**—Since the primary condition is a hypoplasia of the acetabular rim the dislocation is a secondary effect and in certain minor degrees of hypoplasia it may not be present. Nevertheless the mechanism for retention of the head within the acetabulum is insecure and dislocation may take place with the slightest trauma or even without it.

Where the defect in the rim is pronounced the child is born with a dislocation but in the lesser degrees an X-ray will show evidence of the primary error and after birth dislocation may occur when the legs are extended at the hip joints for the first time. In mild degrees of the defect dislocation may not take place until the erect position is assumed. The first attempts at walking are then followed by a gradual upward displacement of the head on the dorsum illi. Thus three types of congenital dislocation may be described: (1) the antenatal type (2) the pre-ambulant type and (3) the post-ambulant type.

**Symptoms**—Advice is seldom sought until the child begins to walk, when the mother notices a slight lump. Every child therefore should be examined for such a condition at an early stage of life by the nurse, midwife or doctor. The presence of dislocation at this early stage might be suspected from broadening of the perineum or an abnormal position of the head of the femur in the gluteal region. In the early stages there is neither pain nor tenderness but movements of abduction and external rotation are limited. The child walks with a distinct dip to the affected side and when the condition is bilateral the double dip is such that it may be described



FIG. 603  
Congenital dislocation of left hip. The head of the femur is displaced upwards and outwards and is less well developed than on the right side.

duck like waddle. The gait is the result of the mechanical disadvantage of the gluteal muscles, the shortening of the femur and the displacement of the head combined with the lordosis and abnormal lateral mobility of the lumbar spine. The lordosis is particularly marked in bilateral cases but is present to a lesser degree in the unilateral.

In bilateral cases the legs appear to be too short for the body, the perineal space is broadened, the trochanters are unduly prominent and the buttocks broad and flat.

*Examination of the Patient*—After the child is stripped the alteration in the figure is at once visible. There is a marked prominence of the great trochanter, increase of the lumbar lordosis, lack of development of the limb on the affected side, asymmetry of the groove between the labia and the thigh and, in bilateral cases, broadening of the perineum.

On palpation the femoral artery is less evident than normal, since the supporting femoral head is absent. Posteriorly the head can be felt in its abnormal situation.

Movements of abduction and external rotation are limited, but pain is absent. In early cases the femur can be moved up and down in its long axis because there is nothing to restrict the movement of the head in an upward direction. The name *telescoping* is given to this abnormal movement.

In unilateral cases the affected leg will be found to be from 1 to  $1\frac{1}{2}$  in shorter than the other. There is a positive Trendelenburg's sign (Fig. 610). This is elicited by asking the child to stand on one leg and then on the other while the buttocks are examined from the back. When the child stands on the sound side the buttock of the opposite side rises as the foot leaves the ground. In other words the pelvis on this side is raised and the weight is tilted over the leg sustaining the body weight. If however the child is asked to raise the normal leg from the ground, the body weight being borne on the affected side the buttock of the sound side drops and remains stationary at a lower level than the other because of the inability of the hip abductors to support the pelvis and body weight when the fulcrum formed by the head of the femur on the ilium is unstable. The Trendelenburg's sign is positive as well in any condition causing dysfunction of the glutei muscles—as seen in poliomyelitis etc.

An X-ray demonstrates the dislocation of the head on to the dorsum ilii. The outline of the femoral head should be noted. The epiphyseal shadow is usually smaller than normal, and displaced outwards in relation to the neck. The neck is foreshortened and may be twisted. This anteversion is investigated by taking two plates, one with the patella pointing forwards, the other with it pointing inwards. Any anteversion is noted by the superimposition of the head on the trochanter in the first plate while the second shows the outline of the head quite distinct from the trochanter. The acetabulum appears less excavated than normally.

*Diagnosis*—Where the patient is a young child the history of a painless limp with no history of injury or disease should suggest a

congenital dislocation of the hip. Examination of the case reveals the dislocation and this is corroborated by an X ray photograph. This shows in addition to the dislocation of the head outward an outward displacement of it, delayed ossification of the head, a poorly developed acetabulum and an increase in the anteversion of the neck of the femur.

The condition must be differentiated from (1) coxa vara, (2) pathological dislocation of the hip and (3) paralytic dislocation of the hip.

A carefully taken history and a thorough examination together with an X ray picture make this differentiation easy.

*Treatment*—The aims of treatment are to reduce the dislocation, maintain the reduction until proper development has taken place and conserve as far as possible while so doing the function of the joint.

The treatment should be initiated as soon as it is discovered before the joint has been subjected to the harmful influences of weight-bearing. The importance of early treatment lies in the fact that in such cases the retarded acetabulum acquires fresh vigour and grows to normal dimensions. In other words a perfect restoration of the acetabular margin is obtained. This region must be carefully examined by a series of X ray photographs at intervals until the complete reformation is visible. Whenever the acetabular margin remains shallow even after successful reduction operative replacement is indicated.

In the early stages reduction is obtained by simple abduction of the hip and traction. Putti's divaricator is a convenient apparatus as is also Forrester Brown's modification. The legs are gradually abducted until they are almost in a straight line with each other. This reduction is controlled by X rays and maintained for nine months. It is then decreased and fixation is changed to plaster of Paris as in the later stages after manipulative reduction.

Where there is difficulty in obtaining reduction it is probable that there is an inturning of the labrum glenoidale or limbus. This can be proved by an arthrogram. In such cases it may not be possible to get accurate reduction without removal of the limbus.

*After-treatment*—After reduction the thigh is kept abducted to a right angle with the body until the inner surface of the knee lies on or behind the plane connecting the anterior superior spines of the ilium. A plaster-of Paris case is now applied from the nipple line to include both legs even in unilateral cases. A large pad of wool is put over the front of the lower end of the thigh and when the plaster is set the area covering the knee may be cut out as shown in Figs. 611 and 612. The pad of wool is re- (and a degree of movement allowed at the hip joint.

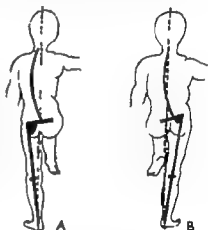

FIG. 610

Trendelenburg's sign. A, patient standing on sound leg, and B, on affected leg. Note the falling of the right buttock when patient stands on left, i.e., the affected side.

The day after the manipulation a radiogram is taken and the position of the hip verified. If the head is not in position, and the case has proved difficult it may be better to leave the plaster on for about a week, in order to stretch the muscles thoroughly and then make a further attempt at reduction. The first plaster is retained for three months. At the end of that time the angle of abduction and flexion is lessened, the thigh rotated inwards and a fresh plaster applied for a further three months. A plaster applied to the two legs from ankle to upper thigh and joined by a cross bar of plaster to maintain abduction and rotation as suggested by Batchelor is useful in the later stages in that it permits active flexion. When the plaster has finally been removed treatment in the form of radiant heat, massage and exercises will accelerate movement at the joint. It usually takes a year after the removal of the plaster before walking is normal.



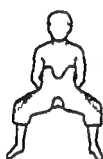

FIG. 611



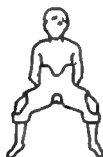

FIG. 612

Fig. 611—Type of plaster used to retain the hip in position after reduction. The shaded area is padded with cotton wool, and the prominence thus formed in the plaster is removed as shown in Fig. 612.

cases require a reconstruction of the acetabular rim.

**The Operation of Open Reduction.**—Weight traction is applied to the leg for a few days to stretch the muscles, though even then tenotomy of the adductors is usually necessary. The joint is approached through a Smith-Petersen antero-lateral incision between tensor fasciae latae and rectus femoris. When the capsule is exposed it is incised parallel with the neck and the narrow constriction is then seen leading downwards and inwards to the shallow acetabulum. The incision is prolonged through the constricted area to allow the femoral head to be levered or lifted into its socket. After that is done the capsule is reefed and sewn at right angles to the incision. The muscles are carefully sutured together and the limb put up in abduction and inversion, in a plaster-of-Paris spica.

The after-treatment is similar to that following manipulation, but the period in plaster may be shorter.

**The Reconstructive Operation.**—The region of the hip joint is approached by the Smith-Petersen incision as in the open operation for reduction. If the hip is not already reduced this is done as the first stage of the operation. It is an advantage to open the capsule thus enabling the exact site of the shelf to be ascertained with precision. An alternative is to introduce a needle to the roof of the acetabulum and take an X-ray to locate the exact site. A gouge is applied to the

ilium a few millimetres above the acetabular margin and an incision made in a crescentic fashion corresponding to the outline of the upper half of the acetabulum. This is then dug out of the ilium with the gouge and levered down over the head of the femur forming a hood. It is quite unnecessary to have any gross projecting ledge rather the normal displacement of the acetabular roof is restored. The outward displacement of the upper half of the acetabulum is maintained by the insertion of a piece of bone removed from the posterior part of the dorsum ili. This piece is cut to form a crescentic plate which will bridge the gap between the ilium and the restored acetabular margin and its position accurately secured by driving a pair of ivory pegs through it into the ilium.

A plaster spica is then applied with the hip abducted to prevent undue pressure by the head on the newly formed roof. The plaster need not be retained as long as after manipulative reduction. The child may be allowed to walk six or nine months after the operation.

**Derotation Osteotomy**—When there is much anteversion an osteotomy below the level of the lesser trochanter is performed and the leg rotated externally the required amount. This may be done before the reconstruction or after and pins inserted into the shaft below and above the osteotomy may be necessary to be sure of the amount of rotation.

**The Treatment of Old Unreduced Cases**—Such cases come to hospital at ages between 20 and 30 years complaining of pain in the lower back and in the dislocated hip shortening limp and with their general endurance and capacity for work greatly reduced.

**A The Treatment of the Old Unilateral Case**—In such cases reduction is usually impossible and the best palliative treatment is the bifurcation osteotomy of McMurray. The femur is exposed from the upper lateral aspect of the thigh and divided obliquely from the outer side upwards and inwards to produce a broad overlapping surface of raw bone. The limb is then abducted and the upper end of the lower fragment approximated to the ischium the position being maintained by a plaster case. After union has taken place the upper end of the femur is Y-shaped or as the name of the operation implies has a bifurcated end upon which the pelvis rests. The abduction diminishes the apparent shortening considerably while the weight of the body is now supported by bone instead of by soft tissue.

**B The Treatment of the Old Bilateral Case**—A bilateral Schantz osteotomy of the femoral shaft is carried out about the level of the tuber ischi. This improves the gait and the weight is carried in a more direct way.

In old unreduced cases Judet's acrylic arthroplasty may be used but the operation requires careful consideration.

### COXA VARA

In the adult femur the neck is set on the shaft at an angle which varies from 120 to 140 degrees. A decrease in this neck-shaft angle is known as coxa vara while if the angle is greater than 140 deg. valga is said to be present. The depression of the neck in



results in obvious mechanical disadvantages as the normal apposition between the joint surfaces is lost abduction is limited from the upward displacement of the trochanter and the limb is shorter than normal

Coxa vara may be congenital or result from fracture of the neck or trochanteric region of the femur destructive arthritis or certain developmental or constitutional diseases Such types will be described under the headings of the various diseases

**Congenital Coxa Vara.**—This is a rare condition in which there is a congenital defect in the development of the neck of the femur Golding has described various degrees of this deformity in which he states the most extreme is the short femur



FIG 613

Adolescent coxa vara due to slipping of the upper femoral epiphysis (right side).

The patient is usually small in stature and limps rather like a case of congenital dislocation There may be some pain and stiffness The great trochanter is on a higher level than normal with consequent shortening of the limb Rotation and abduction are limited while some flexion contracture is often present

The appearance of a radiogram may show some of the following features —

- 1 The angle of the neck is often less than 90 degrees
- 2 The neck is short and may be absent If present it is fragmented through incomplete ossification
- 3 The head is usually translucent and may be fluffy in outline.
- 4 There is a triangular fragment of bone adjacent to the head
- 5 In extreme cases the great trochanter is curved inwardly is beaked, and may articulate with the ilium

The only available treatment is to restore the angle of the neck by an abduction osteotomy

**Epiphyseal Coxa Vara.**—This condition commonly occurs in boys (Fig 613) between the ages of 10 and 17 years when the capital

epiphysis of the femur is actively growing. It is not unusual to find the condition bilateral.

*Symptomatology*—There is usually no history of preceding illness or constitutional disturbance. The onset is gradual and in many cases the earliest symptom is the easy onset of fatigue after walking or standing. In some cases however the patient has had a fall or received a blow some time before and this type is sometimes called traumatic although the history is elicited that the patient had some disturbance infrequently the history is elicited that the patient had some disturbance in the affected hip even before the injury.

Complaint is made of pain which may be confined to the hip but may radiate down to the lower thigh or to the knee joint. The pain is



FIG 614  
Bilateral coxa vara.

evanescent and disappears for a time only to reappear with increased severity. It is relieved by rest and the patient is not troubled at night. There is a limp and as the error progresses this may be present even when pain is absent. The affected leg gradually becomes shorter and smaller than its neighbour and tends to turn outwards while its movements are restricted.

There is no doubt that trauma and static influences are important factors in the development of epiphyseal coxa vara but it is probable that they can act only upon a femur in which the epiphysis is less firmly attached than normally. It is significant that most cases occur in the same physical type—fat children with some endocrine deficiency as in the Fröhlich syndrome which is personified in the Fat Boy of the *Pickwick Papers*. The pathological conditions which cause the loosening of the epiphysis are not definitely known. Key points out that they may be neither in the bone nor in the epiphyseal cartilage but in the periosteum of the femoral neck. In adolescence this periosteum begins to atrophy and to approach the adult type thus tending to produce a point of weakness at the epiphyseal line (Fig 614). Many of the cases give a history of very

rapid growth previous to the epiphyseal disturbance and it is possible that this weak periosteum which normally contributes considerably to the strength of the union between the epiphysis and the neck, is subjected to excessive strain from rapidly increasing body weight.

*Physical Signs*—The patient walks with a waddling gait the body swaying over to the affected side. The pelvis on the sound side tends to drop when weight is borne on the affected extremity. The leg is rotated outwards and somewhat adducted. A slight scoliosis towards the affected side may be present in the lumbar region and towards the sound side in the thoracic region. The buttock is atrophied, and the gluteal fold lower than on the normal side.

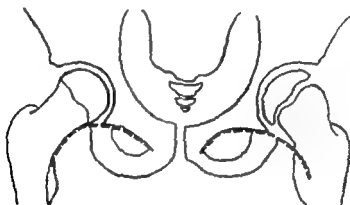

FIG. 618

Showing Shenton's line on the normal side.

On palpation of the groin a hard mass can often be felt, which moves with the femur. It is the thickened head and neck. There may be  $\frac{1}{2}$  to 1 in. of shortening on the affected side.

Flexion is limited to about 90 degrees and, as the thigh is flexed, it passively rotates outwards. Adduction and external rotation are free but abduction, internal rotation and hyperextension are greatly restricted. In very early cases it may be possible to elicit a soft muffled crepitus.

An X ray will show that the head of the femur lies in the acetabulum but is rotated so that its lower and posterior borders are displaced downwards and outwards. The head is slightly displaced in relation to the neck its lower border projecting as a beak like process below the lower margin of the neck. The upper margin of the head is thinned out and separated by a short distance from the prominence made by the upper angle of the metaphysis.

The diagnosis is suggested by the characteristic history, the age of the patient and the adducted, externally rotated position of the limb. In addition the radiographic appearance is so characteristic that in these days the condition should not be misread. Shenton's line is a useful guide to upward displacement of the neck of the femur. Normally the curve of the upper border of the obturator foramen is continuous with that of the lower border of the neck, but this line is broken when the neck is displaced.

COXA VARA is to be distinguished from (1) tuberculosis of the hip (2) Perthes disease and (3) congenital dislocation

*Treatment*—In early cases when there is a minimal displacement traction in a Thomas's splint is applied until the condition appears fixed. If healing is delayed or even primarily two pins may be used to prevent further slipping. Smith Petersen pins are too traumatizing at this age. Where much displacement has occurred the obvious treatment is to reduce the displaced epiphysis and to maintain alignment until a new union takes place. In very early cases it may be possible to reduce the displaced epiphysis by heavy traction with the leg adducted. If of recent origin manipulation may be attempted though it is apt to produce avascular necrosis of the head and in any case it is unusual for it to be successful so most cases have either to be corrected by cervical osteotomy or reduced by open operation. This unfortunately often also produces an avascular necrosis of the head.

In dealing with an advanced case of some months standing but with an obvious line of demarcation still present between the head and the neck, the hip should be exposed through a Smith Petersen incision the head freed from the neck, correct alignment secured and the reduction maintained by the insertion of a trifin nail.

In a healed case in a young adult an osteotomy of the femur just below the trochanter is the operation of choice.

### SNAPPING HIP

During certain movements of the hip joint an audible sound or click may be heard or felt. In some cases the cause is intra articular while in others it is due to factors outside the joint. The former type is not uncommon in children, and results from slight voluntary displacement of the head of the femur over the upper border of the acetabulum.

The more common extra articular type is analogous with the dislocation of the peroneal tendon commonly seen at the ankle joint. The snap is felt and heard when the knee is flexed and the hip rotated inwards. A tight band is sometimes seen to slip backwards and forwards over the great trochanter.

Where the condition is causing distress division of the offending band or tendon is usually sufficient to give a complete cure. The operation should be carried out under local anaesthesia, since it is essential to recognise which band is at fault. To prevent post-operative recurrence the band may be sutured behind the trochanter. After operation, early movement is essential.

### GENU VARUM

Bow leg is an outward bowing through the upper and middle thirds of the shafts of the tibia and fibula. Occasionally the femur is also involved. Where the leg is curved in a forward direction the condition is termed anterior bow leg. The existence of a real deformity is probably due to some degree of floric rickets. It is uncommon in Britain now but is the result of the superincumbent body weight transmitted through soft bones. There is usually an inward rotation

of the lower end of the tibia on the long axis of the femur with the result that the toes are turned in and when the child stands with the feet together the knees are widely separated. On walking an obvious waddle is present. An apparent bow leg from unequal growth of the femoral condyles usually corrects itself.

If the condition is observed while the process is still active correction may be obtained by use of a Knight's brace. This consists of two steel uprights attached to the shoe with a soft leather pad fixed to the upper end of the medial upright to prevent undue pressure on the inner condyle of the femur. The outer upright extends to the head of the fibula and the two are joined by a calf band. The bowed leg is drawn inwards towards the inner bar by a broad leather cuff laced about the leg inside the outer bar. The inner bar may be gradually bent until over-correction is secured.

Operative procedures are carried out only after the active process has subsided and consist in fracture without incision through the medium of an osteoclast or open osteotomy performed at the greatest prominence of the tibia.

### GENU VALGUM

The deformity of knock knee develops as a rule in early childhood and may be due to a temporary defect in the growth of the lower end of the femur or to rickets. There is an inward projection of the knees and the leg deviates from the long axis of the femur at an abnormal outward angle. In walking the feet usually turn in, in a compensatory effort to clear the knees and the gait is unsightly as the knees rub together and the line of gravity is transposed to the outer side of the knee joint. The gait is also lurching with an exaggerated side-sway of the body at each step to preserve balance. The deformity disappears when the knee is flexed, because only the lower ends of the condyles are affected and not the posterior surfaces with which the tibia articulates in full flexion. Laxity of the medial collateral ligaments of the knee is often present and in the more severe degrees there is *pes valgus*. The amount of knock knee is measured by the distance between the malleoli on standing with the knees touching. Laxity of the medial collateral ligaments of the knee is often present, exaggerating the deformity. Abduction deformity of the feet is often also present.

*Treatment*—The type called *idiopathic*—that is, from defective growth of the femoral condyle—usually recovers spontaneously and the only useful measure is a wedge to the inner side of the heel and sole of the shoe.

In the rickety type more active treatment is often required especially if the child is fat and the deformity shows a gap of 3 in. between the malleoli. A mermaid splint is used preferably and consists of two padded aluminium gutters joined together. The legs are bandaged into the gutter with woven bandages so tending to straighten them.

Operative measures used are of two kinds. McEwen's osteotomy carried out about 1½ in. above the epiphyseal line on the outer side followed by correction and plaster is the usual one but Blount has

suggested a method of temporarily stopping epiphyseal growth by the insertion of staples between the metaphysis and the epiphysis on the overgrown side. The staples are removed when the deformity has been corrected.

### GENU RECURVATUM

This deformity develops frequently following paralysis of the quadriceps when the patient fearing that the knee will give way attempts to make the leg stable by locking the joint in hyperextension before bringing weight to bear on it. The posterior part of the capsule is loose and the posterior muscles stretched. A mild degree is so often present in girls that it may be considered almost physiological.

The condition may also be congenital when it is caused by imperfect development of the quadriceps muscle and may be associated with rudimentary development or absence of the patella. In congenital cases the legs bend forwards instead of backwards at the knee joint and there is often a forward displacement of the tibia on the femur. In infants correction may be obtained by gradual flexion of the knee, a malleable posterior splint being applied when the best possible position has been achieved. At weekly intervals the knee is further flexed and the splint bent to conform to the new position. It must be retained until the right angle flexion has been maintained for at least a month.

In older children operative procedures are indicated to lengthen the contracted structures and are followed by prolonged immobilisation and support by braces. Operations upon the knee itself are directed towards elevation of the anterior articular surface of the tibia by some form of wedge osteotomy. A mild degree is advantageous in the presence of a weak or paralysed quadriceps because it gives stability to the knee.

### RECURRENT DISLOCATION OF THE PATELLA

The patella may subluxate as a result of trauma, rickets or congenital anomaly. The displacement is usually lateral. The congenital type is often accompanied by other abnormalities. In the traumatic type the internal part of the capsule is ruptured and the defect is filled in by scar tissue which stretches allowing a gradual increase in laxity of the capsule on the inner side of the joint. This obviously relaxes the inner ligaments to the patella and permits it to be displaced externally. It however is often congenital and may occur from an under-developed lateral condyle of the femur.

*Treatment*—Reduction in most cases is easy. With the knee fully extended the thigh is flexed to relax the quadriceps and the knee-cap manipulated into position by pushing it medially while at the same time correcting any rotation.

Conservative measures are rarely of value. The operative measure which is most successful is the alteration of the insertion of the patellar ligament to a more medial position.

*Transplantation of the Tubercle of the Tibia*—This is the operation of choice. An incision is made vertically downwards from the outer

border of the patella to the outer side of the tubercle of the tibia from which point it deviates medially to end over the inner aspect of the tibia. The ligamentum patellæ is defined and along with the small block of bone into which it is attached, is separated from the tibia. A new bed is now made on the antero-medial aspect of the tibia its shape corresponding to that of the bony block at the end of the ligament. This is inserted into its new bed and secured in position by a screw nail. The operation may with advantage in certain cases be supplemented by a soft tissue operation consisting in division of all the shortened structures on the outer side of the patella.

Albee who believed that the condition was due to a failure of development of the external condyle of the femur corrects this by raising the anterior part of the external condyle forwards and keeping it forwards by inserting a bone graft under it.

FIG. 516

The operation of transplantation of the tibial tubercle

### CONGENITAL TALIPES EQUINOVARUS

Talipes is the term applied to a deformity of the foot and requires a qualifying adjective to denote the particular type. Talipes equinovarus is a deformity in which there is a persistent plantar flexion and inversion of the foot with adduction of the forefoot and internal rotation of the tibia. It occurs usually in healthy boys and is more frequently bilateral than unilateral. The condition is now believed to be a primary developmental anomaly associated with hypoplasia of all the bones and

muscles of the foot. Not infrequently there are abnormalities in the number or development of the bones.

In its early stages the condition is a persistence of the normal foetal position of adduction, inversion and plantar flexion. The muscles are poorly developed and the tendons are delicate. The plantar muscles especially on the inner side are tensely contracted, while the anterior group of leg muscles is elongated.

The ligaments on the medial and inferior surfaces of the joints between the os calcis astragalus and scaphoid are contracted, as is also the internal lateral ligament of the ankle joint. Bone changes occur chiefly in the astragalus. A large portion of its upper surface escapes from between the malleoli and becomes prominent on the dorsum of the foot. This part freed from pressure becomes broadened and in severe cases is an obstacle to passive dorsiflexion of the foot. The neck of the astragalus is longer than normal and is deflected downwards and inwards. The os calcis is plantar flexed and tilted so that the medial process of the tuberosity approaches the medial malleolus. The anterior extremity is deflected inwards following the direction of the neck of the astragalus.

*Clinical Features*—The leg is smaller and less well developed than

that on the healthy side. The skin of the foot is usually stretched and thin on the dorsum and thrown into creases along the inner border and on the sole. There are evidences of external pressure on the dorsum in the shape of callosities and scars. The head of the astragalus is felt on the dorsum of the foot which faces downwards and forwards while the plantar surface is now rotated so that it looks upwards and backwards. The outer border of the foot is convex and the inner concave. The forefoot is plantar flexed upon the hind foot. The heel is rotated inwards and drawn upwards throwing the whole foot into equinus (Fig 617). There is some internal rotation of the tibia on its long axis and in many cases a well marked genu valgum. The child walks with a markedly stumbling gait which lacks elasticity. Bursae and callosities develop over the weight bearing areas in the later stages.

With early and continued treatment all cases should be cured and a useful and properly shaped foot obtained. In older children the shape of the foot cannot be completely restored but the condition should be greatly improved.

**Treatment**—Whatever type of treatment is advocated it is important to remember two cardinal rules—

- 1 The deformity must be over-corrected.
- 2 This over-correction must be maintained until the patient's muscles are sufficiently strong to prevent relapse.

The mode of treatment varies with the age and the extent of the deformity.

**1 Treatment of an Early Case**—The treatment of this type starts in the early days of life and consists in manipulation. This may be carried out by a capable nurse or masseuse who can quickly be trained in the proper method and in the amount of force to be used. It is well to recall that there are three separate deformities which require correction (1) adduction and inversion (2) equinus and (3) internal rotation of the tibia. They are attacked in this order and the maximum result of manipulation is maintained for a few seconds at each sitting. The movements should be carried out after every feed. They should be repeated until the deformity can be easily over-corrected, and until the foot muscles have developed the power of holding it in the corrected position. In all cases manipulation will have to be continued until the child begins to walk.

After the manipulation some form of retentive apparatus may be used. This may be simply adhesive plaster but as soon as possible the bilateral splint of Denis Browne is applied (Fig 618). Both feet are incorporated in the apparatus and a good leverage for maintenance of correction is got from the other foot. After the age of 2 the foot is too rigid and Denis Browne advises a woodworker's vice with a notched block of wood on one side of it and a wedge on the other.



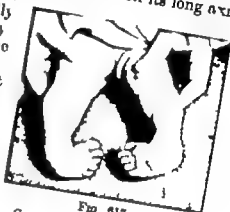

FIG 617  
Congenital talipes equinovarus.



The foot is placed between the two blocks and the deformity reversed by forcing the foot into the notch so that it has a longitudinal bend convex inwards instead of outwards.

At a later stage if the equinus deformity has not been completely overcome it may be necessary to divide the tendo achillis. This is done by subcutaneous tenotomy. While the child is under an anæsthetic the opportunity should be taken to manipulate the foot freely and to over-correct any remaining deformity. The foot is thereafter put up in plaster of Paris in the over-corrected position. The plaster is applied with the knee bent, is carried up to the middle of the thigh and is retained for three or four weeks.

Supervision should be continued until the child has begun to walk. The deformity may be considered as cured when there is no adduction or inversion deformity when there is a hollow on the dorsum of the foot in the position previously occupied by the head of the talus and when the child is able to evert the foot and dorsiflex it to about a right angle.

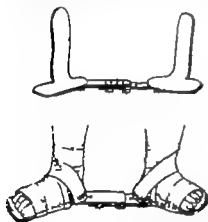

FIG 618

The Denis Browne splint.

**2 Treatment of Older Patients, Previously Untreated.**—At this stage manipulation requires to be carried out under a general anæsthetic. The foot is manipulated with a Thomas's wrench or by the Denis Browne method using a wooden vice. Once the deformity is corrected, physiotherapeutic measures are used to mobilise the joints and to develop the muscles. In the intervals the foot is kept in the corrected position

by means of a Browne's club-foot splint of light aluminium. When the child is allowed to walk, the outer side of the sole of the shoe is raised to maintain the foot in good position. The use of the splint should be continued during the night for many months.

**3 Treatment of Old and Relapsed Cases.**—In many cases manipulative treatment is not sufficient because of rigidity or a constant tendency to relapse. In this type of case an operation is necessary.

Brockman's operation is one on the soft tissues of the inner side of the foot. All the structures including the tendon of the tibialis posterior, are erased from the inner and plantar aspects of the subtaloid and midtarsal regions. When correction is obtained by manipulation it is maintained by a plaster case. Later the tendo achillis may be lengthened subcutaneously. The fibrosis following this operation often detracts from its complete success.

**4 Treatment in an Adult.**—In the adult an operation on bone is necessary in most cases to obtain any satisfactory degree of correction. The best operation is a triple arthrodesis of the subtaloid and midtarsal joints after the manner of Naughton Dunn. Removal of suitable wedges of bone and division of the astragalo-scapoid capsule and the

internal lateral ligament makes it possible to manipulate the foot into the correct position without undue force. The foot is encased in a plaster reaching to the knee for six weeks.

### PES PLANUS

**Congenital Flat-foot.**—In this comparatively rare condition the deformity is obvious. The sole is boat-shaped, being higher in front and behind owing to the abnormal direction of the talus which is more vertical than horizontal. Treatment is rarely satisfactory but consists in repeated correction under anaesthesia, the forefoot being lined up with the hindfoot. Often a midtarsal fusion becomes necessary and this may be carried out quite early in life even at the age of 4 or 5. Another type of congenital flat-foot occurs in the presence of a structural anomaly of the tarsus known as talo-calcanean bridge which may be complete or incomplete and demonstrable by oblique X-ray. This is the type referred to as spastic flat-foot which is accompanied by spasm of the peroneal muscles with loss of inversion of the foot. The condition is seen in the older child. Any treatment short of operation is useless. This consists of separation of the bar with fusion or arthrodesis of the subtalar and midtarsal joints at an appropriate age.



FIG 619

The abduction of the foot in pes planus showing how the os calcis deviates outwards.

**Postural Flat foot.**—This is a condition in which there is a persistence of the passive or resting attitude of pronation during periods of active movement. There is a consequent loss of the longitudinal arch of the foot. The attitude of passive pronation becomes more persistent and movements restricted, until eventually there is a fixed deformity. The foot is not flat because its key-stone has sunk, but because its arch is lowered as a consequence of lateral displacement or so-called abduction. Every grade of severity in the disability and deformity is found.

Flat-foot may be hereditary but it may supervene on any condition associated with weakened muscles. The predisposing causes are ill fitting shoes, bad methods of walking or loose methods of standing while among the intrinsic causes are congenital and acquired abnormalities as in rickets in early childhood and muscular weakness in quickly growing adolescent girls. A common cause is strain of the foot from prolonged standing or walking as is so frequently seen in nurses. Over weight may be caused in two ways either by obesity the common way or by the carrying of excessive weights as is seen sometimes in the brewer's drayman.

If a straight line is prolonged downwards from the centre of the leg most of the astragalus and os calcis will be lateral to it, hence the body weight pressing on the medial side of the foot tends to flatten the arch and cause outward rotation—tendencies which are antagonised by the flexors of the toes and by the tibialis posterior muscle. The os calcis is pronated and pushed laterally. The astragalus moves over the os calcis and the ligaments are stretched (Fig 619).

*Symptoms*—In the lesser degrees of the deformity it will be noticed that the feet are hot and uncomfortable and that they perspire freely after use. Stiffness and lameness follow. After a heavy day's exercise patients are particularly unhappy while they are comfortable after a day of rest. The method of walking becomes inelastic and clumsy. Patients walk with their feet everted and are unable to rise on the toes.

Pain is severe when standing and may be experienced in several places—under the tubercle of the scaphoid, from stretching of the inferior calcaneo-navicular ligament below the internal malleolus along the astragalo-calcanean joint and down the inner surface of the os calcis. In some cases the tip of the external malleolus and the outer surface of the os calcis may be painful as well as the dorsum of



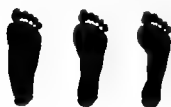

FIG 620

Imprints of various degrees of pes planus.

the foot. Pain is due to stretching of ligaments and compression of the tissues below the external malleolus. Synovitis is not uncommonly present in the tendon sheath of the tibia posterior or of the peroneus longus. Localised swelling of the foot is common and in some cases oedema occurs.

The gait is clumsy since the patient commonly avoids raising the heel so preventing the thrust on the tarsal and metatarsal liga-

ments. Outward rotation of the feet and legs is a favourite method of preventing strain on the plantar ligaments. He shuffles forwards and the foot is turned over its inner border instead of over the balls of the toes thus further flattening the arch.

Muscle spasm is common especially in the peroneal muscles which may be tightly contracted and can be seen standing out under the skin. Attempted correction induces pain along the course of these muscles. Painful corns may form in the distal weight bearing areas i.e. under the heads of the metatarsals.

*Types of Flat foot*—Flat-foot may be divided into three stages although these merge into one another without any sharp line of demarcation (Fig 620).

1 *Foot Strain, or Incipient Flat-foot*.—This is the earliest stage and corresponds to the period when pressure is being exerted upon the ligaments. There is no evident deformity but tenderness and pain may be so severe that the patient is confined to bed.

2 *Mobility Flat-foot*—(a) Due to faulty postural activity of muscles. The foot is the obvious element in a general postural defect. (b) Due to short tendo-calcaneus. The mal alignment disappears on tip-toeing but when the foot is correctly aligned it is in equinus. (c) Due to varus deformity of the forefoot. If the foot is correctly aligned the first metatarsal head is off the ground from the outward torsion of the forefoot.

3 *Permanent Flat-foot*.—In this type no amount of manipulation even under an anæsthetic will restore the arch.

*Principles of General Treatment*—The object of treatment is to correct the abnormal centre of gravity and to remove the pressure symptoms the indications being pain and impaired function.

**Methods of Treatment**—1 The footwear of the patient should be carefully examined and where necessary corrected. The shoe should have a slightly concave inner border an accurately moulded waist and in most cases the body weight should be transferred to the outer border of the foot by means of an inner wedge of leather. Care should be taken in the case of growing children that they do not outgrow rather than outwear their shoes.

2 **Physiotherapeutic Treatment**—Exercises both in the sitting and weight-bearing positions form an important part of treatment. They are performed twice daily and in children may be modified and carried out to music so that they are less tedious than they would otherwise be. The exercises are directed towards the stretching of shortened structures and to the strengthening of weakened muscles. In some cases faradic stimulation of the small muscles of the foot is most effective in increasing their tone. Contrast foot baths of cold and hot water are useful and stimulating.

3 **Supports for the Arch**—Sponge rubber pads afford a resilient support and increase the spring of the gait. They are easily cleaned and retain their resiliency for a long time and are comfortable to wear. In some of the minor degrees adhesive plaster strapping is a desirable means of support. It should be changed every week until the symptoms disappear. The adhesive strapping is carried from the outer side of the foot under the central part of the longitudinal arch and fixed to the antero-internal surface of the leg in such a way that its anterior edge can be made smoothly adherent to the dorsal surface of the instep.

4 **Instruction in Walking**—The patient should be taught to walk with the feet parallel, as the muscles supporting the arch are then more active and produce adduction and inversion of the foot. The heel and toe walk also brings strong muscles into play and should be cultivated.

5 **Manipulation**—Many cases of spastic or rigid flat-foot must be manipulated to produce mobility before other treatment is instituted. In some cases the manipulation has to be carried out forcibly with a Thomas's wrench but in other cases the operator's hand is sufficient. The foot is forced downwards then inwards then upwards into extreme varus and an attempt is made to get the outer border of the inverted foot up to a right angle with the leg. The arch is completely restored and a plaster-of Paris case applied from the toes to the tibial tubercle with the foot in a position of talipes equinovarus. Walking in the plaster case is allowed as soon as the patient wishes.

**Treatment of the Various Types**—1 **Acute Foot-strain, or Incipient Flat-foot**—Any cause that may be operating in the production of the deformity is removed e.g. obesity, strain, faulty attitudes. If there is extreme tenderness and oedema the patient should be put to bed for two or three weeks. Thereafter the footwear may be inspected and properly fitting shoes with an inner wedge to the heel prescribed. He should be taught to walk properly. Physiotherapeutic exercises are ordered and the feet supported for a few weeks by adhesive strapping after which a sponge-rubber arch support may be worn. Contrast baths and exercises to stimulate the muscles after the acute phase are prescribed.

2 The Mobile Flat-foot.—(a) Remedial exercises—principally as Perkins advises outward rotation of the legs while the feet are kept flat on the ground—and supervision to see that the muscles develop are all that is necessary. It is useful to make the child walk and stand pigeon toed. (b) In the equinus deformity it is often necessary to do a subcutaneous tenotomy of the tendo calcaneus. In girls a high heel and acceptance of the deformity is often preferable. (c) Forceful manipulations under anaesthesia to force the medial border of the foot down are usually necessary.

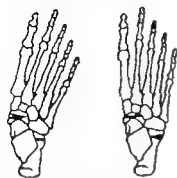

FIG. 621

The corrective operation for pes planus as explained in the text.

removing a wedge from the prominent navicular and inserting it into the region of the calcaneo-cuboid joint so shortening the inner side of the foot and lengthening the outer. The treatment thereafter is on the usual lines (see Fig 621). Jack has pointed out that where the main deformity in a flat foot is at the naviculo-cuneiform joint a fusion of this joint when the mal alignment is corrected will keep the correction permanently.

### CLAW FOOT

The term claw foot or *pes cavus*, is applied to a deformity in which there is clawing of the toes combined with a raising of the longitudinal arch of the foot and shortening of the tendo achillis. It may be either congenital or acquired, but even in the former it is not usually apparent until the child is 6 or 7 years old. It may be associated with *spina bifida occulta*.

Claw foot frequently follows an attack of poliomyelitis or progressive lesions of the central nervous system but most commonly no cause for it can be assigned and in these cases it is called idiopathic claw foot (Fig 622).

In the early stages the principal sign is a relative weakness of the dorsiflexors but as the condition advances the plantar fascia appears to become too short for the bony structure of the foot so that the arch gradually rises. The plantar fascia is felt to be tense and contracted and the deformity becomes visible. All the toes are dorsiflexed at the metatarso-phalangeal and flexed at the interphalangeal joints so producing a well marked hammer toe deformity. The chief complaint is often directed to the painful corns which form on the flexed interphalangeal joints or on the points of the toes. The patient is easily tired.



FIG. 622

*Pes cavus.*

In the minor degrees tenotomy of the plantar fascia and stretching of the tendo achillis followed by the fitting of a metatarsal bar to the

shoe, may give adequate relief (a) *Steindler's Operation*—In more severe degrees the operation of Steindler is used. This is a muscle-slide operation whereby the structures attached to the under aspect of the os calcis are erased or divided as far forward as the calcaneo-cuboid joint on the outer side and the astragalo scaphoid on the inner side where they take up a new insertion. After erosion of the structures the foot is manipulated and the arch flattened. Plaster is then applied.

(b) *Lambrinudi's Operation*—An ingenious operation was devised by Lambrinudi and is very successful. He believes the condition is due to a paralysis of the lumbrical muscles so that the unopposed flexors flex the toes at the interphalangeal joints and the metatarsal phalangeal becomes hyperextended. Lambrinudi arthrodesed the interphalangeal joints and so allowed the flexor to flex the whole toe and act as a

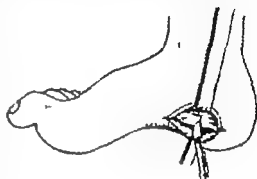

FIG. 623

Steindler's operation for claw foot.

slings to the head of the metatarsal. (c) *Midtarsal Arthrodesis*—In the most severe degrees the high crooked arch can be corrected only by dividing the bones at the level of the midtarsal joint. Sometimes it is essential to remove a wedge of bone with its base at the dorsum of the foot. The wedge includes a considerable part of the head and neck of the talus. If the deformity is very rigid with marked bony deformity, a reconstruction operation after the manner of Naughton Dunn is advisable (p. 1210).

### PAINFUL CONDITIONS OF THE HEEL

Pain in the heel is most frequently found in persons who stand or walk a great deal, hence the term, "policeman's heel." The pain is usually aggravated by use and may be entirely absent during rest. The painful area can always be elicited by digital pressure. The condition may be traumatic in origin, the result of disease, or merely static.

1 *Traumatic Disturbances*.—Pain in the heel resulting from trauma may be situated in the region of the insertion of the tendo achillis or on the plantar aspect. In the first instance it may be due to a tenosynovitis of the tendo achillis in which case there is swelling from effusion and often a fine crepitus.

A bursa situated close to the insertion of the tendo achillis is liable to inflammation from the friction of ill fitting shoes. In this case there is localised tenderness at the site of the bursa and sometimes fluctuation may be detected.

An adventitious bursa may be produced over the prominent part of the os calcis posteriorly, usually on the outer side, often called Haglund's disease. This is common in young girls and is probably a result of bad footwear.

In all these conditions rest is essential. In some instances it may

be sufficient to raise the heel about half an inch more than usual so preventing any strain on the tendon. Bands of adhesive plaster are also useful adjuvants.

In chronic cases further treatment may be required in the way of excision of the bursa and of the prominent bone.

*Calcaneal Spurs*—The plantar fascia arises from the tuberosity of the os calcis. Where there is an undue strain or pull on this fascia slight separation of the periosteum may result. From the stimulation of trauma or infection or both, osteogenesis occurs more actively with the formation of new bone leading to the production of a spur. An adventitious bursa may develop over this spur.

The clinical features are pain tenderness swelling and a limp. Usually the onset is gradual, but it may be sudden as when a spur is broken by violence. An X ray photograph may or may not reveal the spur depending on the duration of the condition and the density of the bone. Many painful heels are seen in which X ray examination fails to reveal any abnormality.

The differential diagnosis usually rests between osteoma, flat-foot and subtalar arthritis but perioostitis, bursitis, epiphysitis and simple injuries (fractures) must also be considered.

Any obvious focal lesion should be dealt with such as gonococcal infection or infected tonsils and teeth. If pain is acute rest in bed and fomentations are prescribed. After pain and tenderness have lessened, proper shoes should be ordered and felt or sponge rubber pads inserted to relieve weight-bearing on painful areas.

In some cases operative removal of the spur may be necessary.

*Traumatic Subtalar Arthritis*—Fractures of the heel bone are usually caused by a fall on the feet from a height and as they may not produce any gross deformity at the time are liable to be overlooked unless the most careful X ray examination is carried out. These undetected fractures and of course the more obvious ones may ultimately give rise to a very troublesome painfulness and weakness of the foot which may constitute a grave and lasting disability for a working man. The pain and weakness are due to a chronic subtalar arthritis for which the only treatment that is likely to be of any benefit is a fusion of the joint.

**2 Painful Heel due to Disease.**—Apart from trauma pain in the heel may have its origin in organic disease of the bone or epiphysis. The infection may be tuberculous, syphilitic, pyogenic or may follow a general gonococcal or rheumatic toxæmia.

*Epiphysitis of the Os Calcis* may occur in boys between the ages of 9 and 18 years and has to be remembered in the differential diagnosis. This condition heals in a few months, but games should be avoided as also should any pressure on the tender heel from the shoes.

**3 Static Disturbances.**—Many static disturbances produce pain on the inferior surface of the heel. Where unilateral, it is frequently caused by taking too much weight on one foot as for example where the limbs differ in length. In a claw foot the posterior part of the os calcis may be painful, due to the fact that the bone is much more perpendicular than usual and acts less as a resilient support for the

arch of the foot and more as a direct continuation of the leg bones. Pain in this region is common in policemen and nurses. It is often found associated with a weak flat foot.

### HALLUX VALGUS

In this deformity there is extreme abduction of the great toe. Moderate degrees are often seen owing to the prevalent use of badly fitting shoes but the condition is not usually considered a deformity until the metatarsophalangeal joint has become greatly enlarged and a bunion has formed. There is then a partial subluxation of the joint. A bursa develops over the prominent head of the metatarsal while a corn or callosity forms in the covering skin. The projecting bone is bursa and the thickened tissues are collectively known as a *bunion*. The other toes are usually displaced outwards the forefoot is widened and the metatarsal arch depressed. The deformity may be combined with a weak foot although in many instances the longitudinal arch is of a normal height.

The chief sign is the outward displacement of the great toe with its prominence of the head of the first metatarsal. The deformity is aggravated by the pull of the tendon of the extensor hallucis which is displaced outwards and lies stretched along the lateral border of the great toe like a bowstring. The symptoms are pain swelling and redness. The pain may be due to bursitis to arthritis or to a digital neuritis.

The condition is often bilateral, although the pain and discomfort are frequently more marked on one side.

*Treatment*—In mild cases relief is obtained by the provision of properly fitting shoes which relieve pressure on the tender joint. None of the devices for holding the toe in an improved position have any curative value nor do they usually relieve the symptoms. If these are at all severe operation should be advised.

Where the joint is moderately healthy and in the absence of arthritis removal of the exostosis and bursa is sufficient to give at least temporary relief but where there is any degree of arthritis an arthroplasty of the joint should be carried out as described by Keller. A resection of the base of the proximal phalanx is done thus preserving the weight bearing part of the tripod of the foot. Osteophytes on the growths on the metatarsal head are removed. The extensor longus hallucis tendon may require to be lengthened. A flap of deep fascia containing the bursa is then turned into the space between the metatarsal and the phalanx and fixed there with catgut. Pulp traction is applied to the toe for about three weeks. Passive movements are begun after the removal of the plaster and the patient is allowed to walk at the end of the fourth week.

### HALLUX RIGIDUS

This is a painful affection of the first metatarsophalangeal joint, characterised by limitation of dorsiflexion. When a flexion contracture of the joint is present as in the advanced case the name



*flexus* is applied. The joint is usually swollen from periarthritis and attempts at passive movement produce pain. Pain is also experienced when standing and more particularly on walking. There is often a history of injury such as stubbing the toe or kicking a hard object.

In the acute case relief is obtained by resting the foot completely in plaster.

In minor degrees of the affection great relief is obtained by restricting the movement of the joint by the insertion of a narrow strip of tempered steel between the two layers of the sole.

Where the condition is associated with a weak foot this deformity may first be corrected under anaesthesia and the foot retained in a corrected position by a plaster bandage. When arthritis is present however an operation on the lines of that used for hallux valgus is necessary where the base of the phalanx is excised and an arthroplasty carried out by turning in a flap of soft tissues between the bone-ends. Traction is applied to the toe for two to three weeks.

### HAMMER TOE

The deformity of hammer toe consists in dorsiflexion of the proximal phalanx, plantar flexion of the second and flexion or extension of the distal. The second toe is usually affected, the head of the first phalanx being subjected to pressure by the toe-cap of the shoe as a result of which it frequently shows a painful corn. Underneath this there is often an inflamed or even suppurating bursa. The condition is in many cases bilateral and may be associated with hallux valgus or pes cavus.



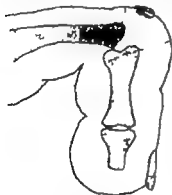

FIG. 624

The operation for hammer toe.

In young children the distortion may be overcome by repeated manipulation the corrected position being maintained by strips of adhesive plaster passing over and under the affected toe and its neighbours. The use of digitated stockings and of wide boots is also beneficial.

In adults operation is indicated in order that recovery may be certain and quick. Amputation is never performed but an excision of the head and neck of the proximal phalanx allows the toe to be straightened. The operation is carried out through an elliptical incision which excises the corn and underlying bursa. It is often necessary to tenotomise the extensor tendon and the dorsal capsule of the metatarsophalangeal joint to obtain correction.

### ANTERIOR METATARSALGIA

This is caused by faulty weight-bearing on the forefoot. If from a short first metatarsal or from a convexity of the metatarsal head in a downward direction an undue amount of weight is taken on the metatarsophalangeal joints these being ill protected are injured. A

badly fitting shoe especially of the woman's type with high heels and narrow toes is the main offender in producing this condition though intrinsic muscle weakness and trauma are often also to blame.

Pain is usually felt over the affected joints at first but may radiate over the foot. It varies in degree but tends to get worse and may even prevent walking. The pain is situated over one of the metatarsal heads and is increased by dorsiflexion of the toe. Occasionally superficial oedema is seen. Callouses occur at a late stage under the metatarsal heads. This type is referred to as a relaxation metatarsalgia.

The object of treatment is to strengthen the arch maintaining it in a corrected position while this is being accomplished. Any coexisting defects in the mechanics of the foot are treated specially a weak foot an abducted foot or shortened tendo achillis. Some support is usually necessary for the arch either a metatarsal bar or a metatarsal crescent (Fig. 5). In some cases a pad of piano-makers or sponge rubber may be inserted under the arch and secured just behind the metatarsal heads by adhesive straps circling the foot.



FIG. 5

Types of metatarsal bar. The crescents should fit under the necks of the metatarsals.

After the symptoms have been relieved regular exercises forced flexion of the toes to elevate the anterior arch and massage and manipulation of the foot and toes should be practised. In cases resisting all other forms of treatment resection of the head and neck of the metatarsal bone has been recommended.

#### MORTON'S METATARSALGIA

This particular form of forefoot pain was described by Morton as due to a nipping of the plantar nerves between the metatarsal heads and is often referred to as a compression metatarsalgia. It has been discovered that there is an enlargement of one of the plantar nerves possibly ischaemic in origin and is due to a primary vascular degeneration (Nissen).

Patients complain of an acute pain radiating to the adjacent sides of two toes. It comes in paroxysms and is described as cramp-like. Relief is obtained by excision of the affected nerve through a small plantar incision. Results are excellent.

#### INFANTILE PARALYSIS

Infantile paralysis is an acute infectious disease due to a filterable virus. Probably the infectious period is four to five days before and after the onset of symptoms with an incubation period of three to ten days. It is seen most frequently in children resulting in many cases in paralysis especially of the extremities abdominal wall and back. It occurs both in epidemics and sporadically and appears to be more common in the summer months than at other times of the year. Although commonly termed anterior poliomyelitis a better term

in view of the cerebral infection which is frequently present is anterior poliomyelitis-encephalitis. The source of this viral infection is now thought to be found in the excreta of the alimentary tract rather than in droplet secretions the point of entry being somewhere in the alimentary tract with blood spread to the spinal cord or brain. There is injury or destruction of the anterior horn cells with necrosis of cells congestion lymphocytic infiltration, and perivascular cuffing.

Pain and tenderness which may be severe are due to lesions of the sensory ganglia.

*Stages of an Attack*—1 *Pre-paralytic Stage*.—During an epidemic a young adolescent may present with general malaise headache and fever or even with some acute abdominal episode of a gastro-enteritis or acute respiratory infection. This stage usually persists for forty eight hours with the appearance of neck pain and rigidity giving a positive Kernig sign. There may be generalised muscular aches and pain with hyperaesthesia muscular tenderness and mental irritability.

2 *Paralytic Stage*.—The pyrexia of the above stage usually subsides leaving a paralysis of certain groups of muscles which is rarely symmetrical. There is now marked muscular tenderness with vasomotor disturbances of cyanosis etc. but no sensory loss although the spinal reflexes may be diminished or absent.

3 *Stage of Permanent Deformity* in which one sees a typical lower motor neurone lesion with flaccidity atrophy of muscles and the appearance of the reaction of degeneration with loss of response to faradism a sluggish worm like response to galvanism which is stronger on the anodal closing current. Trophic changes of the superficial tissues occur.

During the acute stage a lumbar puncture will show a clear colourless fluid under moderately increased pressure. A white cell count in the cerebrospinal fluid above 8 to 10 cells and protein above 35 to 40 mg per cc are suspicious. Occasionally however the fluid is normal even in the paralytic stage. The predominant cell is the polymorph but as the disease progresses the lymphocyte becomes more numerous. No organisms can be identified and the colloidal gold curve is negative.

Numerous varieties of this condition are seen with the clinical picture reflecting the site of the disease e.g. meningeal type or bulbar type with involvement of the brain-stem nuclei etc.

When the infection spreads to the cerebrum spastic paralysis may be present. The reaction of degeneration of nerves and muscles appears usually within a fortnight following the onset of paralysis. The reaction to faradism is absent while that to galvanism is sluggish and is greatest at the closing of the positive pole.

*Differential Diagnosis*—This has to be made between encephalitis peripheral neuritis diphtheritic paralysis cerebral paralysis in childhood and various local conditions such as epiphyseitis osteomyelitis rickets scurvy acute rheumatism etc.

The *prognosis* will depend upon the extent of the area destroyed in the cord, the resistance of the patient and the treatment of the weakened parts.

**Treatment—1 Prophylaxis.**—The condition is now notifiable so that large epidemics may in future be more uncommon. Ordinary care and cleanliness especially as regards human excreta should be observed particularly during the progress of an epidemic. Patients should be isolated and crowds avoided. One attack confers immunity. Although immunity can be achieved by the injection of convalescent serum or gamma globulin it can rarely be given early enough to be of any value to prevent the onset of the paralysis due to the irreversible destruction of the cells. In an epidemic during the stage of general malaise headache muscular aches and pains over-exertion of the child must be avoided. Ritchie Russell has established a definite relationship between the amount of exercise during this critical stage and the degree of resultant paralysis.

**2 Treatment during the Acute Stage.**—Intravenous injections of hypertonic salt solution cause a reduction in volume of the brain and cord and are useful in the acute stage for lessening pressure on important nerve centres. Ten cubic centimetres of a saturated solution of magnesium sulphate may also be used with the same effect. Lumbar puncture is frequently employed to relieve pressure.

Complete rest is enforced during the early part of the paralytic period. Any movements or manipulations prejudice the chances of recovery. The patient lies recumbent and it may be advisable to apply a plaster shell to his body. Pain and tenderness may be relieved by local hot baths. Every effort should be made throughout this stage to prevent deformity and every affected joint or limb is placed in a position of optimum functional utility and splinted to maintain this position, though during the painful phase this may well be left for a few days. Hot fomentations are helpful but massage is harmful.

**3 The Convalescent Stage.**—When the acute symptoms have subsided an attempt is made to restore the greatest amount of efficiency to the atrophied muscles. Many authorities urge that passive movements could be started early—as soon as the parts can be handled without pain—in order to maintain full muscle length and prevent deformity. Here there is any paralysis of the trunk it is wisest to keep the child lying on his back but where the paralysis is limited to one or even limbs the circulation may be favoured by allowing him to get up. Active exercises should be begun about six weeks after onset. The most useful are those performed with slings and springs and in a bathing pool. To avoid deformity however some form of apparatus must be used. It not only prevents deformity but may correct it. It certainly prevents the stretching of paralyzed muscles and in many cases permits of or improves walking. An abduction splint may be used for the shoulder a cock up for the wrist a walking caliper for the hip and knee cases and other splints of similar function for other parts of the body.

The active therapeutic measures which are employed are massage, heat, electrical stimulation of muscles and muscle training. These should be carried out under a trained masseuse who realises that the main essentials of treatment are the maintenance of length and the maintenance of stretching.

fatigue of muscles and the prevention of deformity. Unfortunately the surgeon is often not called in until deformity is present.

Some of the various types of established deformity must now be considered.

**Hip Flexion Contracture.**—This disabling contracture is a result of contraction of the tensor fasciae femoris iliopectas sartorius and rectus femoris. It is usually associated with some adduction of the hip a flexion deformity of the knee and often a shortening of the tendo achillis. In the early stages it may be cured by putting the patient in the prone position for some hours daily but usually an open operation has to be carried out. The operation of choice is that described by Scutlar whereby the flexors of the hip are stripped subperiosteally from their original position and allowed to slip down the side of the pelvis.

The thigh can then be extended and the deformity completely corrected. It may in addition be necessary to divide the iliopectas muscle. Where the anterior spine projects through the wound after the muscle slide has taken place it should be cut off flush with the surface and the wound closed. The patient is afterwards placed in a plaster spica with the hip hyperextended for two or three weeks until the wound has healed and the muscles have become united to their new attachment.



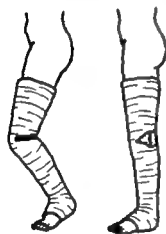

FIG. 626

Flexion deformity of the knee treated by a wedge plaster

**Flexion Contracture of the Knee.**—This occurs commonly in association with flexion contracture of the hip and is often present in paresis of the anterior thigh muscles and over action of the posterior group. The deformity can be prevented by a Thomas's knee splint but when it has become established it is often possible to reduce it by means of a wedge plaster (Fig 626). A circular plaster is applied to the leg from the toes to the groin in the position of the deformity and allowed to harden. Thereafter a transverse section of the plaster is made through the posterior three-quarters at the level of the knee joint. A spreader is then inserted into the slit to force it open, the leverage being so favourable that the knee can be gradually straightened out. A piece of wood can be inserted to hold the position and when completely straight a few turns of plaster are applied to maintain the corrected position for some weeks.

**Deformities of the Ankle Region.**—Many deformities occur in the foot according to the muscle paralyzed and the extent of the paralysis. Where there is complete paralysis of all the leg muscles deformity is unusual and a flail foot remains but if some muscles retain power that group draws the foot into a position of deformity. These deformities of the foot have a generic name—talipes—but this requires an adjective to denote the deformity (Fig 627). Deformities are corrected by tenotomies, tendon transplantations, bone wedge osteo-

tomies or arthrodesing operations on the foot Drop-foot is the commonest deformity and develops in cases of paralysis of the extensors

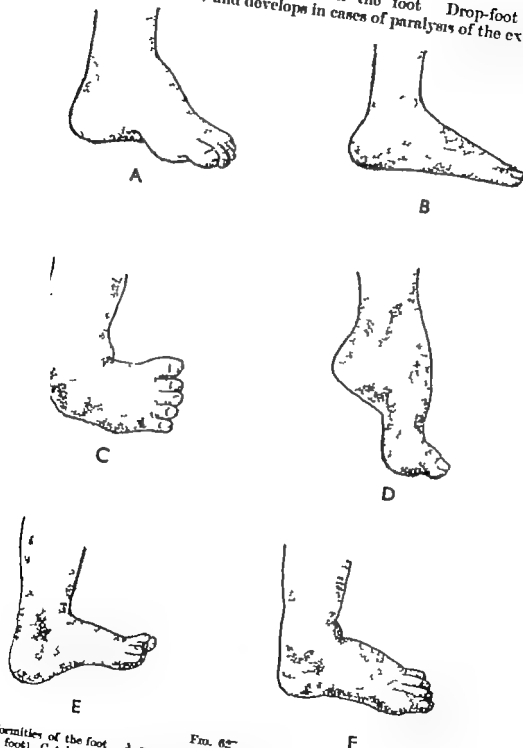

FIG. 62

Deformities of the foot A, pes cavus or claw foot (high arched foot); B pes valgus (flat foot) C, talipes equino-varus; D talipes equinus (drop-foot) E, talipes calcaneus (walking on the heel); F talipes valgus (overted foot).

It has to be remembered however that a slight contracture of the tendo achillis is an advantage in some cases of infantile

paralysis where secondary shortening of the leg has taken place it compensates to some extent for this (Fig 627). The tendo achillis therefore should not be divided without careful consideration lest the stability of the leg be imperilled. The operation of lengthening is carried out through a vertical incision about 6 to 8 in long on the medial aspect of the tendon. The tendon is exposed and divided into anterior and posterior halves by a long lateral vertical splitting incision. The anterior half is detached from its insertion into the os calcis while a transverse incision is made through the posterior half of the tendon at the upper end. In this way two broad flaps are secured. The foot is then brought into a right angled position and the two flaps of the tendon stitched together with chromic catgut. The sheath is stitched over the tendon and the skin incision closed. Immobilisation should be maintained in a plaster-of-Paris case for about six weeks by which time the tendon is united. Thereafter support may be obtained from the use of a strong boot.

**4 Treatment in the Chronic Stage of Infantile Paralysis.**—The object of treatment in this stage is to improve the function of the limb and the operations used are grouped into two main types—those which improve muscle balance and those which secure stability. These operations are not carried out until two years have elapsed from the onset of the disease as there is always a chance of some recovery of muscle power until that date. Muscle balance is improved by tendon transplantation—a normally functioning muscle taking the place of one which has become paralysed. In this way muscle balance is restored, deformity may be corrected or prevented and stability improved. An instance of such transplantation is in the case of quadriceps paralysis, when one of the flexor group is carried forward to take the place of the paralysed extensors.

In addition to using tendon transplantations great improvement may be gained by bone operations—or stabilisation operations as they are called—whereby a flail joint is arthrodesed. In this way the shoulder elbow wrist hip and knee may all be stabilised. There are many stabilising operations in use on the foot which from lack of muscle power has become flail partially or completely. Often these operations are supplemented by tendon transplantation.



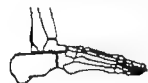

FIG 628

Naughton Dunn reconstruction of the foot.

**The Naughton Dunn Operation.**—This is carried out through a straight oblique lateral incision and consists of an arthrodesis of the subastragaloid and midtarsal joints. A portion of bone with the articular surfaces is removed from between the os calcis and the cuboid.

The head of the talus the whole of the scaphoid and the proximal cartilaginous surfaces of the cuneiform bones are then removed (Fig 628). In this way there is a reconstruction of the forefoot in the nature of a shortening. The foot is displaced backwards at the subastragaloid joint. The foot is put up in plaster for three months. In cases where there is a loss of power in the calf muscles an arthrodesis of the ankle joint may also be done.

## SPASTIC PARALYSIS

Spastic paralysis of infancy and childhood is due to disease of or injury to the cerebral motor centres affecting the upper motor neurones which control the muscles of the extremities. It is also known as *Little's disease* or *infantile cerebral spastic paralysis*. Different names are applied according to the part affected —

One extremity	Monoplegia
Half the body	Hemiplegia
Both legs	Paraplegia
Both legs and arms	Quadriplegia

The two latter types are usually congenital. The hemiplegic type often occurs during the first few years of life and usually follows disease. Various theories are advanced to account for the affection —

Ante natal	Early arrest in development
Natal	Hæmorrhage from a birth injury — probably the commonest cause
Post natal	Thrombosis or meningitis

Frequently the first sign of any serious disturbance following a difficult birth may be a convulsion indicating the cerebral origin of the disease. The mother may notice the child's difficulty in controlling movements of the extremities.

The Paralysis is of the upper neurone or spastic type and is characterized by the hypertonic condition of the affected muscles and the exaggerated reflexes. There is no wasting or reaction of degeneration. Muscular rigidity is marked and leads to spasm particularly of the adductors of the lower limbs when the child begins to walk. Any attempt to straighten the limbs is resisted but they can be gradually stretched if pressure is maintained. Whenever the pressure is released the spasm returns.

The Deformities which result depend upon overaction of the stronger groups of muscles. In the lower limbs the hips are flexed adducted and rotated inwards the knees are flexed and the feet are usually in a position of equino varus. In the upper limb there is flexion of the elbow the forearm is pronated the wrist flexed and the thumb adducted and pressed into the palm by the flexed fingers.

**Athetosis.**—Certain curious involuntary or athetoid movements often develop and interfere greatly with the function of the limb. These are often in the form of rhythmical athetoid movements or may belong to the *perverse movement* group. They are limited to the affected limb and are usually more troublesome in the arms than in the legs.

**Mental Deficiency** varies with the severity of the limb affection but is present in all degrees. Epileptic seizures are commonly associated with hemiplegia. Where there is mental impairment treatment is usually of little avail.

There may be some impairment of growth in the limb.

A diagnosis has to be made between poliomyelitis, idiocy, co-tumour and hydrocephalus.



Without treatment the prognosis is poor but mild cases improve considerably with treatment and even in severe degrees some amelioration may be expected.

**Treatment**—Massage is worse than useless as it increases the tone of the already hypertonic muscles. Muscle re-education is the most important part of the non-operative treatment. The patient is taught to use the weaker muscles. The hand is assisted by passive movements until the maximum of normal voluntary movement is reached, and then gently stretched before the limb is passively replaced in the flexed position. This cycle is repeated frequently. The patient is taught to carry out coarse movements of the limb before attempting the finer movements of the fingers. Movements may be performed to the accompaniment of a metronome or music.

**Operative Treatment.**—One does not usually operate until the age of 5 or 6 years as children are unable to co-operate before that time. Mental enfeeblement, athetoid movements and epileptic seizures to some extent contraindicate operation.

The operations are divided into those on the nervous system and those on muscles and tendons.

The only operation of real value on the nervous system is a modified form of the operation suggested by Stöffel. This relaxes the spasm in a certain number of muscle fibres in each muscle by cutting out part of its nerve supply. Stöffel demonstrated that the various tracts run independently in a large nerve and that the position of any bundle is remarkably constant. Surgeons however do not now operate after this method but prefer to follow the nerve down till its individual branches can be traced. It is then easy to resect a number of the fibres going to any particular muscle.

The operations on muscles and tendons include tenotomy and myotomy, tendon lengthening, excision of portions of tendons and muscles and transplantations.

**Adduction Deformity of the Hip**—Although improvement may be secured by tenotomy of the adductor muscles, better results are obtained



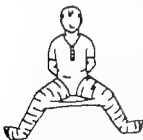

FIG. 629

Type of plaster applied after the operative treatment of adduction deformity of the legs.

by division of the nerves after the method of Stöffel. The obturator nerve is approached through an abdominal incision. The nerves on both sides may be operated on at one time. The type of operation depends upon the extent of the spasticity. After the operation the legs are manipulated into an abducted position and fixed in this position in a plaster of Paris case for some weeks (Fig. 629).

**Flexion of the Knee** may be treated by lengthening of the hamstring tendons when there is a permanent contracture of these muscles and in some cases accompanied by a posterior capsulotomy of the knee joint, but when the contracture is due to spasm alone and can be corrected by pressure a modified Stöffel operation may be carried out on the sciatic nerve.

**Pes Equinus.**—Here one must know the type of muscular shortening

whether it can be overcome by pressure or whether actual adaptive shortening of the tendons has supervened. In cases of organic contracture the tendo achillis must be lengthened but if the deformity is due to spasm alone a Stöckel operation may be carried out on the tibial nerve to paralyse to some extent the gastrocnemius and soleus.

A vertical incision is made down the centre of the popliteal space and the nerve isolated and traced down to the calf. Two branches leave the main trunk to supply the outer and inner heads of the gastrocnemius. There are also the branches to the dorsal portion of the soleus and the plantaris. The ventral portion of the soleus is supplied by a branch coming from the antero lateral aspect of the main nerve while the nerve to the tibialis posterior is found on the postero-lateral aspect. In moderate cases of pes equinus the nerves to the heads of the gastrocnemius should be resected and in more severe cases one-half of the nerve to the dorsal portion of the soleus should also be excised. In severe cases the entire tract may be removed. The knee should be kept extended on a splint with the foot at a right angle for three weeks to allow complete healing of the wound.

### CHRONIC LOW BACK PAIN

Pain in the lower part of the back is so variable in its causes its character and its treatment that it forms quite a problem to the examining surgeon to elucidate which a very comprehensive method of investigation has to be undertaken.

This investigation will start with a careful description of the history of the complaint particulars being recorded of the method of onset the origin of the pain its situation radiation and duration and any method of relief or aggravation. Accompanying complaints in other parts of the body are noted—such as in the feet other joints or the genito-urinary system. Thereafter the patient is stripped and examined in both the erect and recumbent positions. Any abnormalities of posture curves or movement are readily seen. Points of tenderness in the lower part of the back are very helpful in localising the anatomical position of the probable site of the pain. Finally an X ray examination is made of the suspected site and its neighbourhood both an antero-posterior and a lateral view being necessary. In addition, in many cases an examination of the urine blood and the cerebrospinal fluid may disclose significant features.

### LOW BACK PAIN ASSOCIATED WITH CONGENITAL ERRORS

A vertebral body is occasionally the site of some congenital error but it is unusual for this to be associated with low back pain. The error usually results from some deviation from the normal in ossification. The body may develop in two halves as there are two centres of ossification and in some cases one half may entirely fail to grow with the production of a hemivertebra but this is much more common in the upper part of the spine. Sometimes two vertebral bodies fuse together. This condition is usually symptomless. The articular facets of the lumbosacral joints vary in

the plane of their surfaces and when one lateral facet is directed backwards and the other medially it is thought by some that this may be a cause of low back pain.

**The Neural Arch.**—The principal anomaly occurring in this part is a lack of fusion between the two halves of the arch this occurs commonly in the fifth lumbar or the first sacral vertebra constituting the error of *spina bifida occulta*. This is sometimes made clinically evident by the presence of a small tuft of hair or a dimple in the skin at the region. Such a defect may produce instability in the lumbosacral region and low back pain but usually gives no symptoms.

**Spondylolisthesis** is the name given to the condition where one body—usually the fifth occasionally the fourth or even the third lumbar—slips forward on the lower body carrying with it the superincumbent lumbar spine. This is thought to be due primarily to a variation in the ossification of the affected vertebra where instead of one primary centre for each half of the arch, there are two centres in each the two parts being united by a plate of cartilage set obliquely between the superior and inferior articular processes. The apposition of the inferior articular process of the upper vertebra with the articular process of the lower one checks any forward displacement of the vertebra and if there is any solution of continuity between the two articular processes displacement easily occurs. It is quite likely that the slip is initiated by trauma either single or repeated.

The patient complains of backache and pain occasionally in the lower extremities but in a great number of cases no such symptoms are present and indeed the condition is usually symptomless and therefore often discovered by accident. The pain when present is relieved by rest and aggravated by hard work. It is of a dull aching character and the back feels weak and stiff but only a few of the patients are aware of any deformity.

In the fully developed case the trunk is shortened, and transverse skin crosses are seen encircling the body between the ribs and the iliac crest. The lumbar curve is increased and the sacrum is prominent while there is a still greater prominence of the upper lumbar spinous process with a depression above it. Occasionally a slight degree of scoliosis is present owing to the unequal slipping forward of the vertebra and the consequent rotation. Flexion of the spine is restricted in the immediate area but it is a notable feature that such patients are usually able to touch their toes with their hands in the straight-leg bending exercise.

The diagnosis is confirmed by radiographic demonstration of the displacement. This can be seen even in the antero posterior picture which shows a characteristic arc or bow of the anterior border of the slipping body while in the lateral view the vertebra is seen displaced forward on the sacrum or lower vertebra. A further characteristic feature is a break in the lamina which appears as a gap continuing the clear space of the lumbosacral joint backwards above the spinous process of the fifth lumbar. Often there is some bony buttress formation attached to the anterior surface of the sacrum under the projecting portion of the slipping vertebra.

Many cases have few symptoms and accordingly no treatment is indicated. In slight cases a conservative method of treatment is adopted by fitting the patient with a strong lumbosacral corset. Where the symptoms are extreme operation is suggested—either a posterior arthrodesis after the manner of Albee or Hibbs or in some cases where the pain is due to nerve pressure from an extruded disc the latter is removed entirely and the space filled with bone chips so ensuring an ankylosis.

#### Sacralisation of the Transverse Process of the Fifth Lumbar Vertebra.

—This is a developmental anomaly where one or both transverse processes are abnormally large and strong. Occasionally they are so large that they form an intimate connection with either the upper part of the sacrum or even with the iliac crest. The condition is due to an overgrowth of the costal element a centre of ossification additional to the normal one for each lateral process.

Many cases have no complaints but when present the symptoms usually start about the age of 18 to 20 when pain is complained of on the affected side low down in the back. Occasionally there is a history of trauma after which the pain becomes almost continuous and is accompanied by a feeling of tiredness. Acute exacerbations occur. The patient is unable to sit comfortably on the buttock of the affected side and as is usual with such pain it is worse after exercise or when tired but is improved by lying in bed or by the wearing of tight corsets.

Usually a certain amount of flattening of the lumbar curve is seen and occasionally there is a lumbar scoliosis with the convexity to the affected side in unilateral cases. This remains even in the sitting posture. The sacrospinalis is tense. There is tenderness over the sacro-iliac joint on the affected side and occasionally down the sciatic nerve.

An X ray will confirm the enlargement of the transverse process and a stereoscopic examination will show whether this abnormal process is articulating with the first sacral segment or with the ilium. The probable cause of the pain is a distraction of the sacro iliac joint produced by the leverage of the abnormal process in lateral movement of the spine.

Many cases are helped by the fitting of a tight sacro iliac corset but in some cases it is necessary to operate and remove the affected process or at any rate the terminal part of it which is forming the abnormal articulation.

#### LOW BACK PAIN ASSOCIATED WITH TRAUMA

##### SACRO ILIAC STRAIN

The condition to which the term *sacro-iliac strain* is applied occurs when a mechanical force or injury forces the joint to one or other of the extremes of range of movement and the joint then becomes locked. The symptoms vary considerably but pain is usually experienced over the posterior aspect of the joint and may be elicited by digital pressure in that area. It is increased by movements which involve

on the joint and is more severe at night because the normal lumbar lordosis is obliterated and more strain is then thrown on the joint. The pain is increased by the menstrual periods and by standing for long periods. Usually the body is inclined away from the affected joint. In stooping flexion of the trunk is avoided and in walking short steps are taken. Movements of the body on the thighs or of the thighs on the body are limited while straight leg bending is much restricted.

Among the symptoms stated by Albee to be pathognomonic of sacro iliac disturbance are pain in the joint on turning over from the recumbent position, pain while sitting on a hard chair relieved by sitting on the opposite buttock, pain in the affected joint on forward bending, tenderness on deep pressure over the joint and listing of the whole spine to the opposite side.

There are no characteristic X ray changes in sacro iliac strain until the condition has become so chronic that arthritis has set in, when the usual signs of an osteoarthritis may be seen.

The usual treatment for such a condition is manipulation, but care should be taken to exclude the possibility of tuberculosis or other abnormality before this is undertaken. Usually a single manipulation produces a dramatic result in the acute case but in chronic lesions other etiological factors such as postural defects, gross overweight and so forth have also to be considered. In cases where manipulation fails to improve the condition, it may be necessary to arthrodese the joint after the manner of Smith Petersen. A quadrilateral piece of bone is removed from the ilium over the joint and a piece of the underlying sacrum. The latter is discarded and the iliac segment punched home into the sacral defect so arthrodeseing the joint.

### LUMBOSACRAL STRAIN

Lumbosacral strain occurs in both acute and chronic forms. The acute form may be caused by a sudden blow forcing the joint into positions beyond the normal range of movement or by any sudden movement whereby the erector spinae muscles are caught off their guard and the ligaments thus sustain the full force of the injury.

The chronic form is usually slow in onset, but may follow an acute strain which has been unrecognised and untreated.

In acute cases with a history of recent trauma the pain and tenderness are situated at the lumbosacral junction and the movements of the spine are restricted in all directions. A lumbosacral case will bend forward freely whether sitting or standing because he holds the lumbosacral region rigid and flexes chiefly at the hip joints.

In the chronic case the symptoms vary often the patient complaining only of a weak back. Frequently there is a history of intervening periods of comfort lasting several years between attacks of pain but gradually the attacks become more and more frequent and constant as age advances.

In the acute stage rest in bed for a few weeks is essential. The patient lies in a bed fitted with fracture boards with pillows placed

beneath the knees and lumbar spine. When the acute symptoms have subsided massage, radiant heat and diathermy are of assistance. The chronic cases are more difficult to treat and in them it is necessary to seek the underlying cause such as a postural defect, increase of weight or active toxic foci. Thereafter exercises to increase muscle tone and improve the posture form the essential local treatment. Where the abdomen is pendulous it is helpful to fit a support of the lumbosacral belt or strong corset type.

In severe cases of long-standing which may have failed to react to conservative treatment the joint may be arthrodesed in a manner similar to that described for tuberculous disease of the spine (p. 1153).

### LOW BACK PAIN ASSOCIATED WITH PATHOLOGICAL CHANGES SPONDYLOSIS DEFORMANS

In such cases the spine as a whole undergoes progressive deformation and widespread osteophytic formation occurs. There is considerable interference with the mobility of the spinal column and pressure is likely to be enforced on the nerves in relation to it. It occurs principally in men and especially those who have had a strenuous occupation such as outdoor labourers, miners, etc. In the early stages the back is uncomfortable and the patient has difficulty in carrying out certain movements. There is a history of frequent attacks of lumbago, the pain never completely disappearing and one attack merging into the next. With each successive attack the spinal symptoms become more marked and the movements more limited. Pain is worse in the morning when the patient gets out of bed.

If the patient is seen for the first time only after deformity has developed attempts should be made to correct this gradually by rest in bed on appropriate pillows. Frequently manipulation of the spine is helpful in the early stages when there are more adhesions than osteophytes. This is followed by hot basking either by fomentations or radiant heat and exercises. The more the patient exercises the more likely is he to retain movement in the spine. Where the condition is localised as occurs after a crush fracture the affected area may be fused with a gratifying result.

### SPONDYLITIS ANKYLOPOIETICA

This is possibly primarily an infective condition of the small spinal joints which is later characterised by deposition of lime in the ligaments. The condition commonly affects young males but its exact etiology is unknown although apparently active toxic foci in this part of the body may have some relationship.

In the early stages the patient complains of muscle and joint pains. Later his general condition deteriorates and he loses weight and gets increasing stiffness and deformity of the spine. The sacro iliac joints are usually the first affected there being osteoporosis in the early stages and later sclerosis and ankylosis. The whole spine--

fused into a solid bony column and in the late stages the costo vertebral joints are equally affected with the result that only abdominal respiration is possible. The sterno-manubrial joint is often affected and in some cases the condition extends to the hips.

Treatment is directed in the first place to obvious toxic foci which are eradicated. The pain is controlled by means of deep X-ray therapy. This appears to have a very beneficial effect on the disease. At the same time the optimum position for ankylosis is obtained by gradual reduction of the deformity by means of pillows under the dorsal region. When the X ray treatment is finished and the deformity of the spine reduced as much as possible a certain amount of mobility may be preserved by regular exercises directed to the spinal movements. Where the deformity is in severe flexion osteotomies of the spine have been suggested by Smith Petersen.

### FIBROSITIS

Fibrositis or *lumbago* as it is commonly called, is a useful diagnostic term but it is doubtful if it occurs in its acute form. It is more likely to be an articular lesion the location being in one of the intervertebral joints of the spinal column. This may show some of the signs of sciatica—lumbar scoliosis and limitation of trunk flexion. Recurrences are common and the condition may become chronic. When neurological signs are present it is probable that a disc has been protruded.

*Treatment*—In cases in which there is no evidence of root compression reduction of the displacement by manipulation is the obvious method of attack and more than half the cases recover with this method. Rest in bed will alleviate the symptoms in most cases if the time can be spared.

### SCIATICA

Sciatica is not a disease but a symptom produced as a rule by pressure on the roots of the nerve or more rarely on the trunk of the nerve itself. The usual cause of pressure is by the prolapse of an intervertebral disc but other conditions have to be excluded such as tumours, abscesses and collapse of vertebral bodies.

### INTERVERTEBRAL DISC PROTRUSIONS

The commonest type of protrusion is that composed of the nucleus pulposus which bulges postero-laterally and exerts pressure on the spinal nerve roots. Movements of the back or traction on these roots as in straight leg bending then causes increase of pain (Fig. 630).

*Clinical Features*—There is often a history of a definite flexion trauma, but this is not invariable. A typical syndrome consists of low backache followed by referred sciatic pain though in some cases the sciatica precedes the backache. The attacks commence usually fairly rapidly and may incapacitate the victim in a few hours the slightest movement causing excruciating pain. Remission occurs. The pain is in the low lumbar region usually in the midline, and is referred to the sacro-iliac joint, gluteal region or further distally in the

leg. The pain is referred to the dermatome of the involved nerve root (see Fig. 631 and so a detailed note of it should be made). The aggravating factors are as a rule straightening up from a stooping position, lifting weights, coughing or sneezing or straining at defecation. Amelioration of the pain is brought about by complete recumbency.

Pins and needles sensations are experienced frequently and help in localisation. There is some sensory depression in the affected nerve root and some degree of wasting of the affected muscle groups. The tendon reflexes may be depressed. The commonest change in the lumbar spine is flattening of the lumbar curve and there is frequently a tilt of the lumbar apices either towards or away from the affected side. The straight leg raising test produces an aggravation of the pain or reference to the extremity due to a

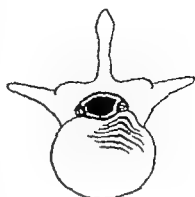

FIG. 630

Cross section showing the bulging of the nuclei pulposi with pressure on the spinal root.



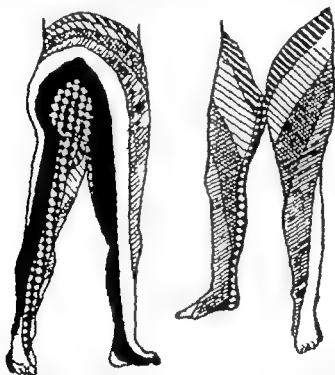

L1



L2



L3



L4



L5



S1



S2

FIG. 631

The dermatomes supplied by the lumbar and sacral nerves.

stretch of the sciatic nerve. This is Lasègue's test and is recorded as say Lasègue plus 30 degrees indicating at which angle pain is



produced. By the same mechanism dorsiflexion of the foot when the straight leg is flexed to its pain free maximum (Bragard's sign) often causes increase of pain and possibly more distal reference.

*Additional Examination*—1 X rays are taken and show some narrowing of the intervertebral disc usually and exclude the presence of other bone pathology.

2 Myelography. Visualisation of disc herniations as a diagnostic procedure by radio-opaque media—lipiodol pantopaque—has many advocates. In positive films shadow defects of the lipiodol column in the thecal sac are seen.

3 Cerebrospinal fluid. Lumbar puncture to test the dynamics of the cerebrospinal fluid as well as its content should be performed in all suspected cases. Total protein content is normal (20 to 40 mg per cent) in about half the cases. In the majority of others it is usually ranging between 40 and 60 though up to 200 is found. Colloidal gold curve and the Wassermann test should be normal.

*Diagnosis*—In the great majority of cases with backache and sciatica or sciatica alone a herniated disc is by far the commonest cause. In low backache alone the differential diagnosis is more complicated and often difficult. A high degree of accuracy may be obtained by a detailed history and careful examination—neurological and orthopaedic—supplemented by X ray and spinal fluid findings though no sign alone is pathognomonic.

*Differential Diagnosis*—Tumours of the cauda equina are not affected by movement as is so typical of disc lesions. Spondylolisthesis is excluded on X ray examination. A diagnosis of primary radiculitis of the nerve is reached by exclusion.

*Treatment*—Conservative treatment is recommended initially in all cases and consists of rest to the lumbar spine. Strict and complete recumbency for a few weeks brings about relief in the most acute cases. Immobilisation of the spine in a plaster-of-Paris jacket follows the recumbency. Heavy dosage with analgesics during the acute period is indicated. Heat is a valuable adjuvant.

Surgical treatment is undertaken if conservative treatment fails. The severity of the pain, its duration and the resulting disability in the economic sense are also considerations for surgical intervention. Operation is usually successful and there are few complete failures. The operation consists of the removal of the protruding part of the disc and as much more as can conveniently be removed. Fusion of the affected area is recommended when there is accompanying osteoarthritis or if there is much malalignment of the vertebrae.

## LOW BACK PAIN ASSOCIATED WITH STATIC OR POSTURAL ERRORS

Postural errors either habitual from occupation or from the presence of such abnormalities as weak feet or excessive weight form a large proportion of the cases of low back pain and as well as being probably the most frequent cause they are the most difficult to treat. Postural strain is precipitated by certain occupations. Surgeons and dentists who have to bend over their work for long periods are specially

liable. Another of the common causes is a sagging or protuberant abdomen which by its weight and its downward and forward pull tires out the muscles and leads to increased tension on the ligaments supporting the lumbar spine. The obvious treatment for such a condition is reduction of weight and therefore of the size of the abdomen by dietetic methods combined with active exercises designed to increase the tone and control of the abdominal muscles. Failing this the strain may to some extent be relieved by supporting the abdomen. In fitting abdominal supports it should be borne in mind that the strain is not diminished if the belt is of equal width at the back and at the front. To be of real benefit the support should extend well above and well below the lumbar spine while its abdominal width must be greater than that at the back.

Many cases of chronic back strain are caused by deformities of the feet or the knee. The feet therefore should be carefully examined and abnormalities such as flat foot or valgoid deformity corrected.

### LOW BACK PAIN REFERRED FROM OTHER REGIONS

Besides local causes backache may be due to errors in different regions. Osgood discusses four types —

- (a) General debility with mental or physical fatigue
- (b) Gynecological and genito-urinary lesions
- (c) Neurological lesions such as spinal cord tumours
- (d) Imperfect mechanical conditions in the lower limbs especially faulty posture of the feet as referred to above

In all cases where the etiology appears to be obscure these conditions have to be considered and eliminated.

### LOW BACK PAIN FROM A COMBINATION OF CAUSES

This is probably the most important feature in difficult and persistent cases. Numerous combinations occur as for example postural strains with susceptible bodily form or with anatomical variations or postural and traumatic strains superimposed on a pre-existing hypertrophic arthritis. Such a combination of errors demands a combination of methods of treatment.

### RUPTURED CERVICAL DISCS

Prolapse of a cervical disc may follow a severe or a series of minor injuries, but many patients give no history of trauma. If the prolapse is situated centrally compression of the cord occurs and this is more likely to be the result of trauma. In the more laterally placed compression causing shoulder and arm pain trauma is less likely.

Pain and stiffness of the neck are usually the first symptoms. Not infrequently after the stiff neck there are no more local symptoms but they complain of pain in the shoulder radiating down the arm into the hand. Any sudden movement of the head sneezing or coughing produces a pins and needles pain in the arm and hand.

after maintaining a position for a time the pain is aggravated so that the patient gets out of bed several times at night to relieve the discomfort. The hand may go to sleep.

**Signs—Sensory**—Although numbness and tingling are often complained of in the hand it is rare to be able to demonstrate sensory deficiency. Paresthesia may sometimes be produced by stroking the skin in the involved dermatome. A knowledge of the appropriate dermatomes is essential (see Fig. 632).

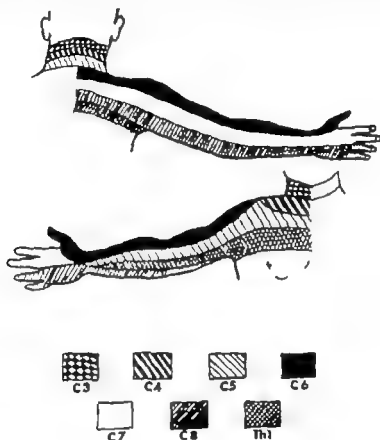

FIG. 632.

The dermatomes supplied by the cervical and first thoracic nerves.

**Motor**—If muscular weakness is obvious it is of considerable diagnostic significance in localising the pressure. Weakness of the biceps is seen in lesions of the sixth root—the disc between the fifth and sixth cervical vertebrae producing the pressure while if the triceps is weak it is one lower down.

**Reflex Changes**—Lesions at the fifth cervical disc are characteristically associated with diminution or absence of the biceps reflex whereas lesions of the sixth cervical disc involve the triceps reflex.

Spinal tenderness at the site of the lesion is a frequent finding while percussion on the painful side of the midline may produce the radicular pain radiating percussion pain. The most important and almost pathognomonic of a cervical intraspinal lesion is the neck

*compression test* Pressure on the top of the head when it is tilted to the affected side reproduces the characteristic pain and radiolar radiation of the lesion

*Diagnosis*—Plain X ray films give invaluable evidence in many cases of prolapsed disc as they show a narrowing of the interspace with loss of the normal lordotic curve. Accurate diagnosis and localization is obtained by observing filling defects after pantopaque myelography.

*Treatment*—If the signs and symptoms suggest a large protrusion the case should be referred at once to a neurological surgeon. In the milder cases bed rest with halter traction may give lasting relief. The patient should have absolute bed rest and from 5 to 10 lbs traction applied continuously. If there is no relief in three to four days further conservative treatment is unlikely to benefit the patient and should be refused. If there is comfort after traction a well fitting cervical collar support is used in the convalescent stage. At the operation the neuro-surgeon exposes the lesion and removes the mass producing the pressure.

WALTER MERCER.

## CHAPTER I

### DISEASES OF THE MUSCLES, TENDON SHEATHS AND BURSEÆ

#### MUSCLES AND TENDONS

##### INJURIES

**SUBCUTANEOUS INJURY**—Contusions and sprains are due to falls, blows or violent muscular effort. They are commonly seen in men who are taking strenuous exercise after a period of inactivity without graduated training and are therefore common among athletes at the beginning of a season or in workmen beginning heavy work after a period of idleness. The muscles chiefly affected are those of the back or lower limb and at the moment of occurrence the patient experiences a sharp stabbing pain. The muscle is bruised or a few of its fibres are torn across and a hemorrhagic effusion of varying amount takes place among the muscle bundles. Active movement brings back the pain, but gentle passive movement is tolerated until the muscle is stretched. There is tenderness over the site of the lesion.

*Treatment* is directed towards relaxation of tension and immobilisation. The limb is placed in that position which will best relax the injured muscle. The whole area is firmly strapped with adhesive plaster and the patient kept at rest for five days. The strapping is then removed, the limb bandaged firmly and massage and electrical treatment given. Sound healing must be obtained before any further strenuous exercise is allowed, as otherwise a weak scar forms which predisposes to a condition of recurrent sprain.

**Hernia of Muscle** results from similar injuries, the sheath being ruptured and the muscle fibres projecting through the gap thus formed. It is occasionally seen in the biceps muscle of the arm and in the adductor muscles of the thigh. The opening is small, causes little interference with function and treatment is rarely needed. If there is any incapacity the gap should be closed with a living suture of fascia lata or by a fascial graft.

**Dislocation of Tendons.**—Tendons which alter their direction on passing over a joint are held in position by bands of fibrous tissue. Dislocation of the tendon from its bony groove will occur when this band is ruptured as the result of a severe strain. The tendons commonly affected are the peroneus longus, the long head of the biceps and the extensors of the thumb. The accident is accompanied by a sharp pain and a sense of weakness in the limb. The tendon can be felt to

slip from its groove when the joint is moved and there is local tenderness over the ruptured band. In long-standing recurrent cases the tendon can be felt or even heard to slip in and out of its groove.

*Treatment* consists in reduction of the dislocation and immobilisation of the joint in the position of relaxation with a light plaster-of-Paris bandage for four weeks. This is followed by massage and graduated exercises and leads to a permanent cure. The recurrent cases require an exposure of the tendon which is retained in its groove by a fascial or a periosteal graft.

**Rupture of a Muscle or Tendon** is produced by a sudden violent contraction of the muscle. The rupture occurs in one of four situations either in the muscle belly at its junction with the tendon in the tendon or at the attachment of the tendon to the bone.

Rupture of a muscle is seen in men engaged in hard manual labour or during some form of athletic exercise. It usually takes place at the junction of tendon and muscle and is due to violent ill balanced action applied suddenly. The muscle belly itself may be torn but in such cases it has previously been weakened by disuse or localised disease e.g. a gumma. The muscle fibres contract and the gap is filled with blood clot. If no operation is performed a broad scar forms which leads to loss of function and subsequently to contracture unless great care is taken to prevent it. On examination the gap between the torn ends can easily be felt and it is increased in width when the muscle is made to contract while the muscle itself becomes rounded and more prominent. Fluctuation may be detected in the gap from the presence of blood.

*Treatment* consists in early operation, when the blood is removed and the tear sutured. The limb is put up in a position allowing maximum relaxation of the affected muscle for seven days after which gentle massage and movements are begun. If operation is refused the results are unsatisfactory as adhesions may form to surrounding structures whereby function is further restricted.

Tendons are either torn from their insertions or ruptured. When the injury occurs the patient often imagines that he has been hit so sharp and so localised is the pain, and if running he may fall down. The condition is recognised by the gap in the normal position of the tendon produced by the retraction of the muscle and by the absence of the movement which it normally produces although the muscle itself can be felt to contract.

*Treatment* is immediate suture the results of which are excellent. The limb must be immobilised for five days after which massage and graduated movements are continued for two weeks. The following muscles and tendons are those most frequently ruptured —

- 1 The biceps muscle is ruptured at the junction with its tendon above the elbow. The tendon itself may be torn from the radial tuberosity and the long head may rupture inside the shoulder joint especially if it is weakened by acting in an osteoarthritic joint.
- 2 The extensor tendons of the fingers are injured close to their-

attachment to the base of the distal phalanges. This condition is essentially associated with ball games and is very common in cricket when a fast moving ball hits the tip of the finger. The base of the phalanx may be fractured at the same time but rupture of the tendon does occur apart from fracture. Unless sound healing takes place the terminal interphalangeal joint is permanently flexed a condition known as *mallet finger* (p 1032). Treatment consists in immobilising the finger so that the metacarpo-phalangeal and proximal interphalangeal joints are flexed and the terminal interphalangeal joint fully extended. This position is maintained for three weeks and care taken to protect the finger from further injury for an additional three weeks.

3 The *sternomastoid* muscle may be torn at childbirth leading to *torticollis* (see p 375).

4 The *rectus abdominis* muscle is occasionally ruptured during the spasms of contraction in tetanus and rarely by severe coughing.

5 The *erector spinae* muscles are torn as the result of a patient attempting to lift heavy weights. The tear usually occurs in the lower dorsal and lumbar segments of the muscle. Pain and stiffness in the back often persist for many months and adhesions may form necessitating manipulation under an anaesthetic before a return to full movement is obtained. This class of injury is a common cause of litigation under the *Workmen's Compensation Act*.

6 The *adductor longus* and *adductor magnus* are occasionally injured during riding and skiing. The former muscle is partially detached from its pubic origin and the latter is torn from its insertion into the femur. The injury to the *adductor longus* is apt to become a chronic recurrent one especially in middle aged people who take short periods of active exercise in the midst of a sedentary life.

7 The *extensor quadriceps* muscle of the thigh is ruptured by a sudden violent contraction of the muscle in an attempt on the part of the patient to regain his balance after a slip or fall. This type of injury may result in a fracture of the patella, a rupture of the muscle just above the patella or a detachment of the patellar ligament from the tibia. The fractured patella is recognised by the presence of two or more fragments. When the muscle is ruptured the patella is intact and is separated from the muscle by a wide gap through which the anterior surface of the femur can be felt. If the ligament is detached from the tibia the patella is drawn up into the thigh and the contours of the bones of the knee joint can be easily identified beneath the skin. Treatment of all these conditions is immediate operation at which the joint is cleansed of blood clot and the tear repaired by careful suturing. The leg is placed in a divided plaster case or on a back splint and massage and faradism started on the third day. Patients should not be allowed to walk for three weeks.

8 The *plantaris tendon* is snapped by a sudden movement and from its close association with games this injury has been termed a "*tennis leg*". The patient often thinks he has been struck by a stone in the back of the calf. The leg becomes painful and swollen active plantar flexion of the ankle increases the pain and within twenty four hours bruising appears in the popliteal space and in the back of the leg.

Firm strapping of the leg for seven days followed by massage rapidly relieves the symptoms. The patient need not be kept in bed.

9 The tendo achillis is sometimes ruptured in athletes and dancers at the beginning of training by sudden sharp movements. Rapid return to function can be obtained only by suture of the tendon.

**Division of Muscles and Tendons in Open Wounds.**—A muscle may be injured in a penetrating wound and if the damage is extensive a cavity is formed by retraction of the muscle fibres. This will be filled by blood clot which is likely to become infected. Such wounds should be carefully explored before the skin is sutured and if the muscle is damaged it should be sutured and the wound closed with drainage.

The division of tendons is usually seen in the front of the wrist and in the fingers being the result of a clean cut with a knife or of falls on pieces of broken glass or china. The condition is diagnosed by the loss of movement normally produced by the tendon in spite of the active contraction of its muscle and by the position in which the parts are held. When one tendon is severed its opposing muscle contracts and pulls the joints into the position of its full action, for example if the flexor tendons of a finger are divided the extensors hold the finger in full extension. After the injury the proximal end of the tendon is retracted for a considerable distance by spasm of the muscle whereas the distal end is lying in the lower surface of the wound or just inside its sheath.

**Treatment** follows the general lines of wound technique. It must always be borne in mind that other important structures such as nerves may be injured and the wound must therefore be explored to discover the exact extent of the injury. If more than one tendon is severed, the corresponding ends of each must be identified and care taken to distinguish the end of tendon from that of a nerve. Apposition is obtained by mattress sutures of silk or catgut introduced some distance from the cut end to prevent them cutting out. The limb is then put up in a position allowing full relaxation of the affected tendon for ten days.

When tendons are divided inside a synovial sheath it is considered unwise to attempt primary suture as the necessary exposure predisposes to infection in the sheath with resultant adhesions and fixation of the tendon. Some weeks later secondary suture is performed and the tendon surrounded with amnioplastin. The results in the past have been extraordinarily bad but recently splendid results are reported from America where a new method of uniting the tendon ends by very fine metallic wire is being tried out.

Tendons are sometimes torn away from their attachment to muscles as the result of an injury in which a part of the body is dismembered. This is exemplified by avulsion of a finger which is produced by the digit being caught in the moving parts of a machine and wrenched from the hand. The flexor tendons are torn away from their muscle attachment and remain attached to the finger. Special attention to the danger of infection is needed, for the tunnels occupied by the tendons in the hand and forearm fill with blood clot and infection may ascend from the wound.



## INFLAMMATORY DISEASES OF MUSCLE

**Simple Myositis** follows minor injuries which bruise the muscle fibres. Pain on movement and localised tenderness persist for a few days.

**Acute Suppurative Myositis.**—Infection may reach the muscle by direct implantation in penetrating wounds, by extension from a neighbouring focus and by metastasis in pyæmia. The muscle becomes painful, swollen and tender and all movements increase the pain. If drainage is not established, pus will track rapidly throughout the limb.

*Treatment* is by incision and drainage.

**Chronic Myositis.**—**Tuberculous Myositis** occurs only as a complication of tuberculosis of neighbouring structures. The pectoras muscle is involved in spinal caries and the sternomastoid is invaded by the spread of infection from cervical glands. In the former case the pus tracks down the whole length of the muscle inside its sheath, but in the latter a localised induration appears and this may break down into a small abscess.

The treatment is directed primarily to the cause.

**Syphilitic Myositis** is of three types. Firstly in the secondary stage transient pain and tenderness may affect one or more muscles. Secondly early in the tertiary stage a diffuse fibrosis may arise insidiously in several members of a group of muscles leading to stiffness and finally to contractures. Thirdly later in the tertiary period localised gummata may occur in any individual muscle, those of the tongue and the sternomastoid being common examples. A gumma forms an indurated rounded swelling which is neither painful nor tender and which eventually involves the surface epithelium and leads to the typical ulcer. The history of the original infection, the Wassermann reaction and the response to treatment establish the diagnosis.

**Actinomycosis** attacks muscles only by invasion from the primary lesion. The masseter, pterygoid muscles and those of the tongue, chest and abdominal walls are chiefly affected.

**Toxic Myositis**—usually called muscular rheumatism—is a common complaint among men and women after thirty years of age and is due to a toxin derived from a focus of infection in the teeth, tonsils, ear passages or intestinal canal. It also affects the muscle sheaths, fasciæ, ligaments and nerves and is probably a neurofibrositis rather than a myositis. The best-known example is "Lumbago," in which the lumbar aponeurosis and the erector spinae muscles are involved. In severe cases the pain is of sudden onset and movement is a painful and laborious process. Exposure to cold draughts gives rise to a stiff neck, which is another common example of this condition.

*Treatment* consists of hot applications followed by radiant heat, short wave diathermy and massage. Every effort should be made to discover and eradicate any focal sepsis that exists.

**Parasitic Myositis** is a painful cedematous swelling of muscles, particularly those of the upper arm, due to the presence of the embryo of the *Trichina spiralis* worm (p. 52).

**Myositis Ossificans** is a rare disease with a familial tendency affecting young males. The pathology is obscure but it is possibly a primary fibrositis leading to atrophy and replacement of the muscle fibres. The condition starts in the muscles of the back and spreads to the bones of the part. It is a slowly progressive disease and spreads to other groups of muscles. The movements of the body become increasingly difficult and death from asphyxia follows the immobilization of the respiratory muscles. Pain is not a prominent symptom. No treatment is of any avail.

**Myositis Ossificans Traumatica** is the result of an injury in the region of joints. A fracture or a tear in the periosteum may be in close proximity to the origin or insertion of a muscle. Under certain conditions the bone forming process spreads up the tendon or aponeurosis into the muscle belly and a bony mass of considerable size may form (Fig 633). The process may be initiated or aggravated by too early attempts at movement. It is met with most frequently in connection with fractures near the elbow joint in children the brachialis anticus being chiefly affected.

The treatment entails complete immobilisation in a plaster-of-Paris case for many weeks until the greater part of the newly formed bone is reabsorbed. If any serious interference with movement remains after one year the bony mass should be removed.

A more chronic type is due to repeated slight trauma and is exemplified by the ossification of the tendon of the adductor longus muscle above the knee—the so-called Rider's bone. No treatment is needed unless symptoms are present which is unusual.

**Myositis Fibrosa**, also known as ischemic paralysis or Volkmann's contracture, is the result of too tight bandaging of pressure from ill-applied splints or of too prolonged use of a tourniquet. It is due to damage to the brachial artery directly at the time of injury. It is usually associated with fractures near the elbow and affects the muscles in the forearm. As the result of pressure the brachial artery is compressed and the muscles are starved of blood undergoing a process of autodigestion termed necrobiosis. The muscle fibres are replaced by fibrous tissue the contraction of which leads to the deformity of the hand. The severity of the damage to the muscles varies considerably in different patients. The symptoms usually pass unnoticed until the splint is removed the complaints of pain and a feeling of tightness in the limb being ascribed to the fracture. When the splint is removed the patient notices that he is unable to use his fingers and it will be seen that they are flexed at the phalangeal and metacarpophal-



FIG 633  
X ray showing myositis ossificans traumatica in the brachialis anticus muscle.

joints. If the wrist is fully palmar flexed the fingers can be straightened, but when the wrist is moved into full dorsiflexion the fingers become progressively more flexed. There is limitation of supination of the forearm owing to contracture of the pronator radii teres. The differential diagnosis rests between Volkmann's and Dupuytren's contractures, lesions of the ulnar median and musculospiral nerves and deformities of the hand due to sepsis. The extension of the fingers when the wrist is flexed, the absence of anaesthesia and of the reaction of degeneration should serve to settle the diagnosis.

*Treatment* is essentially prophylactic. Careful attention to detail in the management of fractures should eliminate this condition and if during the first few days the patient complains of pain and tightness of the bandages the splints must be thoroughly investigated and removed entirely if any doubt exists. The radial pulse beat at the



FIG. 634

A large sarcoma arising in the muscles of the right thigh in a young woman.

wrist is an excellent indicator of arterial obstruction, and if it is of much smaller volume on the injured side the splints should be removed. Established cases are treated by graduated movement on an adjustable splint which has a hinge at the level of the wrist and a ratchet for varying the angle. The forearm, hand and fingers are fixed in the splint in a position of full flexion of the wrist thus allowing the fingers to straighten. The angle of flexion at the wrist is decreased daily by the screw, the fingers being firmly fixed in extension. In this way the muscles can be kept extended even when the wrist is dorsiflexed. The more advanced cases will not respond to this method and Max Page's operation should be performed. This consists of stripping the common origin of the flexors and allowing them to gain fresh attachments lower in the forearm. The results of this condition are deplorable and it must be emphasised that it is preventable.

### TUMOURS OF MUSCLES

**Benign Tumours.**—The only benign tumour which arises from muscle is the rare rhabdomyoma, which has been recorded in the tongue. Leiomyoma is common in the uterus but always contains fibrous tissue. Other benign tumours in muscle are lipoma, angioma, fibroma and fibromyoma.

**Malignant Tumours.**—A pure muscle sarcoma is very rare though it may be a constituent of a teratoma, but a spindle-celled fibrosarcoma arises in the connective tissue of muscle. It shows a marked tendency to spread throughout the muscle and to refrain from infiltrating its sheath and invading neighbouring structures. The muscle becomes enlarged and hard and stands out prominently from its neighbours (Fig. 634). This type of growth is met with not infrequently in

the hamstring muscles. The rate of growth and the consistency of the tumour vary but they are relatively slow-growing. The swelling cannot be moved in the long axis of the muscle fibres but can be from side to side. There is usually little doubt as to the diagnosis and a sarcoma is distinguished from diffuse gummatous infiltration by remaining localised to one muscle instead of affecting several members of the same group.

*Treatment* in the early stages consists of complete excision of the whole muscle but in the later stages amputation will be necessary and it must be so planned as to remove entirely all the affected muscles.

The electrical reactions of muscle and the methods in use for eliciting them are described on page 950.

## DISEASES OF FASCIA

### DUPUYTREN'S CONTRACTURE OF THE PALMAR FASCIA

The middle division of the palmar fascia extends from the distal margin of the anterior annular ligament and spreading out in a fan shaped manner affords a protective covering to the flexor tendons, nerves and vessels in the palm. At the base of each finger a digital prolongation is formed which fuses with the sheath of the flexor tendons and sends a process on each side of the finger to blend with the deep fascia in its lateral aspects.

*Etiology*—Dupuytren's contracture affects this middle division of the palmar fascia and occurs in men in later life as a result of long continued pressure in the palm. It is traditionally reputed to be due to gout but the association lies in the use of a stick as an aid to walking when the big toe is affected by this complaint. It is not uncommon in the hands of skilled craftsmen, carpenters and mechanics, e.g. the line repairer in the telephone and telegraph service is apt to suffer from contracture in his left palm by which he supports himself while working mainly with his right.

*Pathology*—A thickened indurated nodule first makes its appearance in the palm at the level of the distal flexion crease at the base of the ring finger. The skin is also thickened and firmly attached to the fibrous nodule beneath. Very slowly the induration spreads distally in the fascia towards the ring and little fingers and still more gradually proximally up the palm. In many patients the process does not extend across the palm but in others the middle and rarely the index fingers may be affected.

*The Clinical Picture* is unmistakable. The contraction of the fibrous processes leads to flexion of the metacarpo-phalangeal and proximal interphalangeal joints so that slowly the ring and little fingers are flexed into the palm. The terminal phalanx always remains extended. After many years the flexion may become so advanced that the fingers can hardly be separated from contact with the palm.

If treatment is not adopted in the early stages the skin also becomes contracted and hypertrophied across the front of the flexed joints.

*Treatment*—Although a number of operations have been advised nothing short of radical removal of the fascia should be contemplated. So closely adherent is the skin to the underlying fascia that its nutrition may be badly damaged during operation and in many patients a plastic pedicle skin graft will be needed to re-form the covering of the palm. The dissection must be carried into the fingers as it is essential that the digital prolongation should be completely removed as well as the parent fascia in the palm.

It is important that treatment should be undertaken before the contracture has been allowed to advance too far.

Other diseases of fascia are dealt with elsewhere toxic or rheumatic conditions under Toxic Myositis (p 1228) and gonococcal fibrositis and fasciitis in the chapter on Venereal Disease (p 60)

## THE TENDON SHEATHS

### TENOSYNOVITIS

Acute Non suppurative Tenosynovitis commonly occurs in the sheaths of the extensor tendons of the thumb and of the peroneal tendons at the ankle. It is usually the result of over use following a period of inactivity and is therefore met with in men resuming heavy manual work after enforced idleness in seamstresses and in both sexes at the beginning of a season of golf or tennis. The lining membrane becomes swollen and the sheath is filled with a serous effusion. The patient complains of pain during certain movements and a narrow elongated swelling is present in the position of the sheath, which is slightly tender. Movement produces a characteristic fine creaking which disappears if the sheath becomes very distended and reappears as the effusion is absorbed.

*Treatment* consists in firm strapping over the lower part of the forearm and wrist and resting the arm in a sling for one week after which massage and diathermy quickly complete the cure.

Chronic Tenosynovitis follows repeated attacks of the acute condition. The part should be immobilised for fourteen days and then counter irritation, passive congestion, ionisation and massage should be tried. The condition is apt to be resistant to treatment.

Acute Suppurative Tenosynovitis may affect any tendon sheath but is most frequently seen in the hand as a complication of septic fingers. Its results are so crippling if imperfectly treated that the condition is described in full in the chapter devoted to infections of the hand (p 261)

### CHRONIC TUBERCULOUS TENOSYNOVITIS

The sheath may be the primary seat of the condition or it may be involved from a neighbouring joint. It affects either sex occurs at any age after puberty and is usually seen in the sheaths around the wrist and ankle. Two distinct varieties occur the fluid and the dry

The fluid type is the commoner and is characterised by a fluid effusion into the sheath the endothelial lining of which becomes moderately thickened. Fibrin is deposited on its surface and flakes of it are detached by movement of the tendon. These are moulded into small flat elliptical bodies named "melon-seed bodies." At operation the sheath is tightly packed with them and in the fresh state they are pearly white semi-translucent flakes. This type of affection remains confined to the sheath and does not spread into the surrounding skin bones or joints. Clinically there is a narrow elongated swelling in the whole length of the sheath in which fluctuation can be obtained. The melon-seed bodies give a granular feeling and a fine creaking on movement.

This condition affects the sheaths of the flexor tendons at the wrist and spreads throughout the ulnar and radial bursae and into the sheaths of the finger and thumb. It is known as the "compound palmar ganglion," in which the swelling is bi-lobed the anterior annular ligament dividing it into a pouch above the wrist and another in the palm between which cross fluctuation is obtained (Fig 635).



Fig 635

A compound palmar ganglion.

Treatment may be conservative or radical. The former entails immobilisation of the limb in a plaster-of-Paris bandage for three months with streptomycin. If marked improvement is shown at the end of this time general treatment can be continued with confidence in the eventual result; but if little or no improvement is achieved then operation should be performed. Radical operative treatment is advocated by many surgeons at the outset and Kanavel is of the opinion that open operation in compound palmar ganglion yields much superior results. The sheath is opened in its whole length the melon-seed bodies removed, the tendons freed from their fibrous covering and the thickened lining of the sheath dissected away. The wound is closed without drainage and placed in a plaster splint with the wrist in the dorsiflexed position. From a considerable experience I am convinced that operation is definitely the best treatment; furthermore the earlier that operation is performed the more perfect will be the final functional result.

In the dry type the synovial membrane is thickened oedematous and

infiltrated with tuberculous granulation tissue which spreads on to tendons and involves the adjacent bones joints and subcutaneous tissue. Caseous foci develop and coalesce to form abscesses and if the skin becomes involved the pus is evacuated a chronic sinus remaining. In the early stage there is a doughy swelling of the sheath which later becomes more diffuse and fluctuant. Movements are painful and limited.

*Treatment* consists in operation at the earliest possible opportunity but the results are less satisfactory than in the fluid type.

**Syphilitic Tenosynovitis** is rare. In the secondary stage there may be a transient serous effusion and in the tertiary stage a painful gummatous thickening. The history and the Wassermann reaction lead to a correct diagnosis and the condition yields readily to antisyphilitic treatment.

**Gouty Tenosynovitis** is occasionally seen in the fingers and hand and leads to the deposition of large masses of sodium urate (tophi).

### TUMOURS OF TENDON SHEATHS

**A Ganglion** is an encapsulated cystic swelling arising from the synovial membranes of joints and tendon sheaths. Its true pathology is not understood.



FIG 636

A simple ganglion on the back of the hand

In the past it was described as a hernial protrusion of the synovial membrane through the fibrous sheath or capsule. This is certainly incorrect and it is probably a myxomatous degeneration of the subsynovial tissues or a pure myxoma. It consists of a fibrous cyst filled with a glairy jelly like fluid. The commonest situations are the dorsum of the hand and

wrist (Fig 636) the peroneal region of the ankle the anterior surface of the wrist and the bases of the fingers on their flexor aspect. Recurrence after removal is admittedly frequent because it is not recognised that the majority of ganglia arise from the subsynovial tissue of joints and not from the tendon sheaths; this is especially true of those on the dorsum of the wrist. The chief symptom is the appearance of the swelling but for several days before this is apparent some patients complain of dull aching pain and the wrist feels weak. When a ganglion is small it is so tense that it may be mistaken for a solid, even bony tumour but later it is fluctuant and translucent. It is fixed to the deeper structures but the skin moves freely over it.

*Treatment*—It has been observed that accidental rupture has sometimes led to a lasting cure. The ganglion may be ruptured deliberately by pressure a blow or by slitting its capsule with a fine tenotome the fluid being then expressed into the subcutaneous tissues and the part firmly bandaged. A certain number appear to be cured by this method. Aspiration and injection with sodium morrhuate have been given a trial but yield unsatisfactory results and are not devoid of risk. The method of choice is excision and the ganglion must be removed completely or recurrence will follow. The

dissection should be carried down to the joint capsule and the joint capsule should be opened at the tendon sheaths.

The compound palmar ganglion has been described.

**New Growths** are rare. Subsynovial lipoma, hemangioma, endothelioma and sarcoma are described. The xanthoma of the tendon sheaths (Fig. 637) is not infrequently met with in the fingers. It is a soft spherical tumour capsule and in naked-eye appearance and it corresponds closely to the xanthoma.



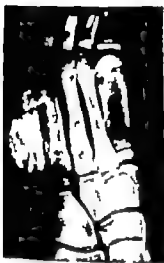

FIG. 637

A large xanthoma of the foot of a man long standing; that calcification is present.



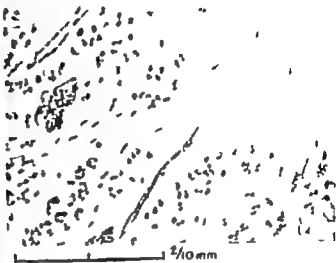

FIG. 638

Section of a xanthoma of tendon sheath (Klein).

colour and containing lipid material (Fig. 638). It is benign and local removal suffices.

## DISEASES OF BURSAE

Bursae are of three varieties. True bursae are interposed between two moving surfaces to reduce friction or are placed over prominent bony points to act as protective cushions (e.g. the ischial and olecranon bursae). Bursal extensions of joints fulfil a similar function but are continuous with the synovial membrane of the joint. Adventitious bursae are developed in situations in which bony prominences are subjected to pressure (e.g. the bursa over the head of the metatarsal in hallux valgus that over an exostosis or those in connection with the carrying of weights on the shoulder). In structure all bursae consist of a fibrous capsule lined with endothelium analogous to the synovial membrane of joints.

## INJURIES TO BURSAE

**Wounds.**—Bursae are opened by incised or punctured wounds or by falls in which the overlying skin is split. The injury is recog-



by the escape of synovial fluid and if this persists—as it sometimes does—the bursa must be removed.

**Acute Traumatic Bursitis** follows a contusion. The bursa becomes distended by a blood-stained serous effusion and is prominently enlarged and tender. The overlying skin may be bruised, but the signs of inflammation are absent. The parts should be kept at rest by firm strapping, the fluid having been first aspirated if the collection is of any size.

**Chronic Traumatic or Serous Bursitis** is the commonest disease of bursae and is the result of repeated slight trauma. A chronic serous effusion occurs as a result of which the walls become thickened by the deposition of layers of fibrin and by fibrosis. At first there is a considerable amount of fluid present but later the progressive thickening of the walls leads to a reduction in the size of the cavity to a mere cleft. The condition is then termed a chronic fibroid bursitis. Excision of the bursa is the only satisfactory treatment.



FIG. 639

An acute suppurative bursitis of the peripatellar bursa, which has been allowed to progress without treatment.

**Hæmorrhagic Bursitis** is an occasional result of injury the bursa being distended with blood. It may be met with in certain blood diseases such as hæmophilia and leukaemia. Treatment consists in firm strapping and rest.

## INFLAMMATORY DISEASES OF BURSAE

**Acute Suppurative Bursitis** follows incised or punctured wounds and is staphylococcal in origin. In some cases the infection is carried to the bursa by the lymphatics from a septic focus in the vicinity when it may be either staphylococcal or streptococcal. Although the infection is primarily limited to the bursa pus readily spreads through the capsule and an acute cellulitis results (Fig. 639). In neglected cases the underlying bone or joint may be involved. Treatment consists in free incision and drainage and if later a sinus persists the bursa must be excised. Chemotherapy should be instituted immediately the diagnosis is made.

**Tuberculous Bursitis** is similar to tuberculous tenosynovitis in being of two types the fluid and the dry. The infection may be primary in the bursa or it may spread from a joint with which the bursa communicates. The fluid type is characterised by an effusion and mutton-seed bodies while the dry tends to caseate and form an abscess. Treatment depends on the anatomy of the affected bursa: those which are unconnected with a joint should be excised whereas the others share in the appropriate treatment for the tuberculous joint.

**Syphilitic Bursitis** is sometimes seen in the secondary stage in the form of a transient effusion. In the tertiary stage it usually affects the ischial and prepatellar bursa, is frequently bilateral and occurs as a diffuse gummatous infiltration. Ulceration through the overlying skin is liable to follow. Chronic bilateral bursitis should always suggest the possibility of syphilis and the history, the Wassermann reaction and the rapid response to specific treatment confirm the diagnosis. Treatment follows the usual antisyphilitic routine.



FIG. 640

Bilateral olecranon bursitis.

**Gonococcal Bursitis** is one of the complications of gonorrhoea (see p. 60).

**Gouty Bursitis** is similar to gouty tenosynovitis sodium biurate being deposited in the wall of the bursa. Large swellings result and the skin may give way leading to a gouty ulcer. The olecranon bursa is commonly affected. The mass should be excised.

### INDIVIDUAL BURSAE

#### Group I.—The True Bursae

1 The subdeltoid bursa lies between the deltoid muscle and the underlying great tuberosity of the humerus. It may be the seat of an acute gonococcal infection particularly in women and of chronic tuberculous disease. It forms a fluctuant swelling beneath the muscle and active abduction is painful and limited.



FIG. 641

A typical example of "housemaid's knee."

2 The olecranon bursa may be acutely infected by wounds or by lymphatic infection from sepsis in the forearm or hand. Chronic serous bursitis (Fig. 640) is common in certain types of people and is termed the *miner's* or *student's elbow*. It is also the seat of gouty deposits.

3 The ischial bursa is met with in people whose work entails prolonged sitting and its enlargement has long been known as the *weaver's bottom*. It may be affected in tertiary syphilis.

4 The gluteal bursa lies between the tendon of the gluteus maximus and the great trochanter of the femur and is occasionally affected by tuberculosis. It appears as a swelling behind the trochanter and causes abduction and eversion at the hip joint.

5 The prepatellar bursa is the most commonly affected by all types of disease particularly as the chronic serous bursitis or housemaid's knee (Fig 641)

6 The bursa between the ligamentum patellæ and the anterior surface of the upper end of the tibia is occasionally the seat of a chronic serous effusion and more rarely of an acute infection. It gives rise to a fluctuant swelling on either side of the ligament and to discomfort when the knee is straightened. If it becomes acutely infected it must be drained immediately lest the knee joint be secondarily infected.

7 The tendo achillis bursa is chronically enlarged as the result of pressure from ill fitting shoes. It presents as a fluctuant swelling on either side of the tendon.



FIG 642

A large adventitious bursa over the left shoulder

#### Group II.—Bursæ Communicating with Joints.

8 The semi membranous bursa lies between the semi membranous tendon and the inner head of the gastrocnemius muscle and has a narrow opening into the postero-internal aspect of the knee joint. Its enlargement therefore may be secondary to disease of that joint and this must be carefully considered and excluded before the removal of the bursa is advised. Chronic serous bursitis is frequent among children

of both sexes and may be bilateral. The swelling is more prominent and more tense in full extension of the joint. Treatment consists in dissection of the sac and ligation of its neck at its entrance to the joint.

9 The popliteus bursa communicates freely with the knee joint and is rarely enlarged except as a result of disease of the knee.

10 The psoas bursa is frequently in communication with the hip joint but in some people is a separate sac. It lies between the psoas tendon and the hip joint. When it opens into the joint it participates in its diseases. In other cases it is occasionally the seat of a chronic serous bursitis which is often bilateral. It forms a swelling in Scarpa's triangle and is tense in extension and flaccid in flexion of the hip.

#### Group III.—Adventitious Bursæ.

These are of new formation over bony prominences subjected to constant pressure for example —

- The deal runner's shoulder (Fig 642)
- The Covent Garden hummy over the 7th cervical vertebra
- The basket carrier's bursa in the scalp
- The tailor's ankle a bursa over the external malleolus
- Those over exostoses hallux valgus and deformed feet.

R. M. HANDFIELD-JONES

## CHAPTER II

### AMPUTATIONS

**A**MPUTATIONS provide at one and the same time some of the most dramatic and some of the most distressingly destructive operations in the whole of surgery. As surgical procedures they date far back into history and for a fascinating description of this aspect of the subject one cannot do better than refer the reader to a delightful article by Gordon Taylor in the *Transactions of the Medical Society of London* (vol. lxiii 1942). Major amputations in civilian life are relatively few and far between but the evil impetus of war especially a so-called modern war produces a veritable host of limbless victims. Luckily for them and to the great benefit of posterity this temporary vast increase in the number of amputations has led to very considerable advances in the technique of and a far more practical appreciation of the principles which should govern amputations. In general the trend has been to simplification combined with much closer co-operation between the surgeon and the artificial limb makers (both limb-making surgeons and technicians). It is worthy of note that the second World War produced something less than half the numbers of limbless that the first World War did. Many interesting factors contribute to this result the chief being probably the mobility of modern warfare and the advent of chemotherapeutic and antibiotic agents preventing dangerous sepsis. On the other side of the ledger should be put the fact that owing to large-scale aerial warfare the numbers of amputations performed on women and children and civilians increased out of all proportion.

Briefly the indications for amputation may be stated as

1 **Trauma** (if excessive and involving the main vascular supply of a limb—including major burns)

2 **Congenital Deformities** (if excessive and irremediable by modern orthopaedic methods)

3 **Infection** (if excessive)

(a) *Acute*—particularly in cases of streptococcal and gas gangrene infection where initial treatment has been delayed

(b) *Chronic*—old-standing or neglected infection (e.g. tubercle of bones and joints trophic ulceration) especially if amyloid disease is threatened or present

(Both these groups thanks to modern surgical methods and chemotherapy should now produce only minimal numbers of amputations)

4 **Vascular Gangrene.**

5 **Malignant Growths.**

The principles governing amputation may be summarised as

1 **The Production of a Sound Stump**—This is the surgeon's responsibility and involves the selection of the optimum site for amputation the careful formation of suitable flaps (both of which demand experience and close liaison with the limb maker) and the judicious treatment of important structures within the stump *e.g.* major nerves vessels and bones. Such methods therefore aim at the production of a lever of optimum length capable of taking a modern artificial limb and a stump closed by a well healed, freely mobile and painless scar and possessed of an adequate blood supply. Few stumps now have to be weight-bearing in those below the knee weight is taken on the tibial tuberosity and above the knee on the ischial tuberosity. Despite this fact the terminal end of all stumps are liable to irritation and infection—complications which may jeopardise the whole result of the amputation. Every case must therefore be treated on its individual merits.

2 **The Manufacture and Fitting of an Artificial Limb**—This is the responsibility of the limb making surgeons and technicians and involves suitable post-operative moulding of the stump the production of a limb the consistency and mechanism of which provides function as nearly normal as possible and the training of the patient both physically and psychologically in the correct use of his prosthesis. It will be seen from this and it cannot be stressed too often how essential is complete co-operation between all concerned—patient surgeon and limb-maker.

### METHODS OF AMPUTATION

For all practical purposes all amputations are to-day performed by one method only—that of *flaps*. This is in fact a very old one an Exeter surgeon in 1679 having the credit of first using the method. The flaps are usually anterior and posterior but can if necessary be lateral or intermediate between these two positions. Again they are to-day as a rule made of equal length, but there is no radical objection to unequal flaps in which case the anterior is usually the longer. In equal flaps the length of the flap should be just slightly greater than the diameter of the limb at the proposed site of bone section. In these days of chemotherapy the cutting of longer flaps to cope with ultimate contraction of the scar from expected secondary infection should be frowned upon—except where circumstances demand amputation in the presence of frank sepsis. Flaps should be rectangular or broad U-shaped and include skin subcutaneous tissue and in certain situations a little muscle.

Other methods which still have a limited application or historical interest are

#### (a) Circular

- (i) "*Guillotine*"—A circular cut around the limb through all tissues including bone. Now entirely given up in this country it was for some reason the routine method in the German Army in the recent war. Results were deplorable.

- (n) *Cuff* —A circular cut through skin and subcutaneous tissue which layers are then pulled up to be followed by a circular cut through muscle at a higher level this in turn being drawn up to allow bone section at a still higher level. This leaves a bulky cumbersome stump with usually a puckered indrawn attached scar and is also practically obsolete

(b) *Transfixion*.—When the knife is plunged through the soft tissue of the limb and drawn from within outwards. This method is still used (after skin flaps have been fashioned) in areas where tendons predominate over muscular tissue—particularly in the forearm

(c) "*Racquet*."—The name is self-descriptive and is used in amputations of digits and to a lesser extent in hip and shoulder amputations (Fig 643)

#### VARIETIES OF AMPUTATIONS

1 *Congenital*.—This is really a misnomer. Originally it was thought that the absence of part of a limb at birth was due to amputation by amniotic bands *in utero*. Nowadays it is realised that these abnormalities are due essentially to an inherent growth defect in the fetus

2 *Disarticulation*.—

Implies the removal of a limb or part of a limb through a joint : e without actual bone section. Except perhaps in the case of the digits disarticulations have become increasingly unpopular. They leave a stump to which it is extremely difficult to fit a suitable artificial limb. In the recent war it was only in cases of dire emergency (e.g. when the major limb injury was accompanied by an abdominal thoracic or cranial wound) that disarticulation was permitted in preference to a planned amputation.

3 *Primary and Secondary*.—In primary amputation the whole operation is planned and completed in one sitting. In the presence of gross sepsis (particularly with gas gangrene organisms present) the flaps after removal of the damaged or diseased limb are left wide open



FIG 643

Disarticulation through the hip joint by means of an anterior asymmetrical racquet.

and either sutured at a later date (delayed or secondary suture) or a further (secondary) amputation is performed with the old flaps and bone suitably trimmed and the former sown up. In the first stage it is wise at the end of the operation to draw the soft tissue down by adhesive plaster strips attached to a ring from which a suitable weight is suspended.

### TECHNIQUE OF AMPUTATION

As has been stated earlier in this chapter the tendency to-day is *all towards simplification and standardisation* of amputations. Certain special amputations require brief description certain historical amputations a mention but the great bulk of amputations can now be classified as either Above or Below Knee and Above or Below Elbow. These will be described in more detail later but the following technique applies to all. The limb should be elevated as perpendicularly as possible in order to drain from it the maximum amount of venous blood. After a few minutes and while still in this position a tourniquet is applied (over a towel) as high as possible in the groin or axilla. The site of operation is prepared and towelled off in the usual manner. Skin flaps are then marked out according to a pre arranged plan and incisions made delineating them through skin and subcutaneous tissues bearing in mind that both too short and too long flaps have obvious drawbacks. The tension of the former and the flabbiness of the latter both offer invitations to sepsis adherence of the scar and subsequent discomfort. The skin flaps are turned back and the muscles cut through slightly obliquely down to the bone at the selected site of section remembering that flexor groups have a greater tendency to retract than extensors. A certain amount of muscle tissue in a stump allows good moulding for the bucket of the artificial limb but excessive soft tissue giving a bulbous end is to be avoided. As muscles are cut through main vessels and nerve trunks will be identified and should be caught in artery forceps. The soft tissues are now retracted up and down and a cuff of periosteum raised for an inch to the proposed site of bone section. The bone or bones are then sawn across and the limb removed. Any sharp edges of bone *e.g.* the anterior border of the tibia and perhaps the linea aspera of the femur are bevelled off either with a saw or bone forceps. In the leg the fibula should be sectioned a good inch proximal to the site of tibial amputation. The stump is inspected and obvious vessels caught. The tourniquet is now released and any further vessels (chiefly muscular) secured. All vessels are ligated main nerves are drawn well down and cut without ligature and without injection of local anæsthetic. A few deep catgut sutures are then inserted to draw the muscle groups together over the bone end, which should already be covered by the periosteal cuff. The skin flaps are approximated by interrupted sutures and a drain placed in the most dependent part of the wound. (This can usually be removed after forty-eight hours.) A generous dressing of gauze and wool is then applied and fixed either by strapping or bandaging. The use of a plaster-of-Paris cap over an amputation dressing is favoured by some surgeons. Its great use was in war when these cases had often to be transported long distances.

FIG. 644  
Amputations through the forearm

FIG. 645  
Amputations through the upper arm.

FIG. 646  
Amputation through thigh. The level may be raised to suit the demands of each individual case.

FIG. 647  
The modern "above knee"  
Point of bone section  
arrows.



after their primary operation and the cap prevented painful trauma whilst in transit

**After treatment.**—(a) *Immediate*—On the return of the patient to bed the stump should be elevated on a pillow or sand bag. Any oozing should be dealt with by the application of further wool firmly bandaged

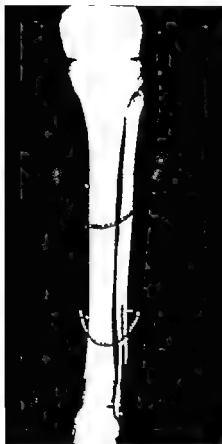

FIG. 648

The modern "below knee" amputation. That at the higher level is the "amputation through the site of election." The lower is not to be recommended as it is a poorly nourished stump with thin covers.



FIG. 649

The classical Syme's amputation.

or strapped over the original dressing. Early movement of the stump should not be encouraged. It tends to produce painful muscle spasms and to intensify that bug bear of the recent amputation case—the phantom limb. Gentle

movements may be started on removal of the stitches (about the eighth to tenth day) and full active movements only when the wound is soundly healed and dressings can be discarded (about the third week).

(b) *Later*—At this stage the limb-maker should be called in and the stump carefully bandaged with crêpe bandage in order to mould it to the correct shape for the artificial limb. Once this bandage is applied the patient should be allowed up and encouraged to walk with crutches. The use of an interim pylon leg between amputation and the fitting of a definitive artificial limb has fallen out of favour except in elderly patients. In a straightforward case it should be possible to-day

to fit an artificial leg within three months and an arm within two months of amputation. This period if properly used is invaluable not only in training the patient to full and correct physical use of his stump but in engendering as far as possible the right mental outlook on his future. The importance of this rehabilitation—both physical and psychological—cannot be overstressed. In this connection two practical points should be noted. Firstly that the younger the patient the better is he likely to adjust himself to his new circumstances and secondly that arm amputees are as a rule much more loath to accept their artificial limb than those who have lost a leg.

### Stump Complications.

- 1 Sepsis
  - (a) Soft tissues
  - (b) Bone necrosis
- 2 Sloughing of flaps
  - (a) From tension (too short)
  - (b) From avascularity (too long)
- 3 Conical stumps arise from the making of too short a stump, from sepsis with subsequent fibrosis and contraction and in children in whom the bone continues to grow. Re amputation is often called for in these cases.
- 4 Pain
  - (a) From stump neuroma of a nerve trunk improperly dealt with at the time of amputation.
  - (b) From an adherent scar with nerves involved
  - (c) From a bone spur
- 5 Adherent scar giving pain, skin irritation dermatitis and even abscess formation
- 6 Phantom limb } Largely avoided by strict post-operative rest
- 7 Muscular spasm }
- 8 Muscular contractions }
- 9 Causalgia }
- 10 Vasomotor disturbances }

### SITES OF AMPUTATIONS

These can be conveniently grouped under the headings

- (a) Standard
- (b) Special
- (c) Historical

(a) **Standard Sites.**—As stated previously these include the great bulk of major amputations and consist simply of Above or Below knee and Above or Below Elbow. In general they are all carried out according to present-day practice by the flap method (equal antero posterior flaps) and by the technique described above.

1 **Above Knee**—The optimum site for bone section is 10 to 12 in below the tip of the great trochanter. Anything lon

the old supracondylar amputations and knee disarticulation) tends to produce a stump which is both an unwieldy lever and prone to circulatory troubles. A satisfactory limb can be fitted to a stump as short as 6 in. but above this a tilting table prosthesis becomes necessary. In this latter class an amputation through the femur at the level of the lesser trochanter is preferable to a disarticulation at the hip.

In these above-knee amputations an anterior flap slightly longer than the posterior is accepted as good technique (Fig. 647).

2 *Below Knee*—The optimum length of tibia is 6 in. measured from the tibial tuberosity, the minimal length allowing a useful limb  $2\frac{1}{2}$  in. It will be remembered that the fibula is sectioned an inch higher than the tibia and that the anterior border of the latter is bevelled off. Flaps are equal antero posterior (Fig. 648).

3 *Above Elbow*—Optimum site for bone section is 8 in. from the tip of the acromion. It is possible to have too long a humerus lower and in general no amputation in this area should be less than 5 in. above the elbow. Flaps are equal antero posterior.

4 *Below Elbow*—Optimum site for bone section is 7 to 8 in. from the tip of the olecranon. An amputation about this level is infinitely preferable from a functional point of view to disarticulation at either wrist or elbow. An artificial arm can be fitted to as short a forearm stump as  $3\frac{1}{2}$  in. but amputations proximal to the insertion of pronator radii teres are not usually satisfactory.

(b) *Special Sites*.—1 *Fingers and Hand*—Methods used in this area are described in a separate chapter (see p. 269).

2 *Toes*—Methods used are in all respects similar to those used for the fingers.

3 *Syme's Amputation*—Syme originally described his method over one hundred years ago. To-day considerable controversy still centres around it. In this country the majority of surgeons and practically all limb-makers prefer the standard below knee amputation but in the United States and in Canada Syme's amputation is still very popular in suitable cases. Its great advantage is that it provides a weight bearing stump on which the patient can get about without the aid either of an artificial limb or of crutches, a most important consideration in the case of such men as agricultural labourers. Its chief disadvantage is that the terminal end of this stump consists of fibro-fatty tissue which at the best of times has not a very good blood supply and which, being subjected to constant wear and tear is prone to vascular trophic changes. It consists of an amputation through the tibia and fibula just above the ankle joint—the pad of the heel being swung up in a plantar flap to form the end of the stump. The incision extends from just below the external malleolus to  $\frac{1}{2}$  in. below the internal malleolus and slopes slightly back towards the point of the heel. The upper ends of this incision are joined by an elliptical incision over the front of the ankle joint (Fig. 649). The incision under the foot is carried right down to the bone and the os calcis is carefully cored out of the fibro-fatty pad of the heel. The foot is then strongly plantar fixed and the soft tissues in front of the ankle cut through and the foot disarticulated. Soft tissues are retracted and the malleoli

and lower articular surface of the tibia sawn off transversely. The heel flap is then swung up and attached to the anterior skin margin.

#### 4 *Amputations at the Hip*

- (i) Disarticulation by external racquet incision (Furneaux Jordan)
- (ii) Disarticulation by posterior flap (Fitzmaurice Kelly)
- (iii) High femoral amputation by anterior racquet (Fig. 043)
- (iv) Hindquarter (or interinnomino-abdominal) amputation

All these are major procedures the hindquarter in fact being described as the biggest operation in the whole of surgery and details are not necessary in a book of this type. Certain technical points will be obvious such as the necessity of preliminary ligature of major vessels and the ultimate use of a tilting table prosthesis. It is perhaps worthy of note that in the last seventy three hindquarter amputations done all over the world the immediate post-operative mortality is under 20 per cent. Naturally such a Herculean operation is only performed for most serious conditions (chiefly malignant neoplasms) and so the ultimate mortality is considerably above this figure.

#### 5 *Amputations at the Shoulder*

- (i) Disarticulation by anterior racquet incision (Spence)
- (ii) Forequarter (interscapulo-thoracic) amputation by either the anterior approach of Berger (1887) or the more modern posterior approach of Littlewood

(c) *Historical Sites*.—1 *Lisfranc's Amputation* which is really a tarso-metatarsal disarticulation.

2 *Hey's Amputation* a modification of Lisfranc's the base of the second metatarsal being sawn across instead of disarticulated like the others.

3 *Chopart's Amputation* a mid tarsal disarticulation.

4 *Pirogoff's Amputation* a modification of Syme's in which the posterior portion of the os calcis is left in the heel flap.

5 *Watson's Amputation* a further modification of Syme's in which the whole of the os calcis (suitably shaped) is left in the heel flap.

6 *Stephen Smith's Amputation* disarticulation at the knee joint using lateral flaps.

7 *Carden's Amputation* a supracondylar amputation of the femur at the level of the adductor tubercle.

8 *Stokes-Griff's Amputation* a modification of Carden's in which the femur is divided at a slightly higher level the patella being left in a long anterior flap.

### KINEPLASTIC STUMPS

By this term is meant an attempt to link normal tendons to mechanical appliances. It was to a small extent popularised after the first World War chiefly by Italian surgeons when some thirty cases were reported but the ultimate results have not to date justified any development of the idea. It was tried chiefly in forearm amputations.

# INDEX

## A

- Abbott's jacket for scoliosis**, 1177
- Abdominal incisions**, 589
- Abdominal injuries**, 558  
non-penetrating, 558  
of abdominal wall, 558  
of intestine, 560  
of liver, 560  
of pancreas, 562  
of spleen, 561  
penetrating, 562  
of large intestine, 564  
of liver, 565  
of small intestine, 564  
of spleen, 566  
of stomach, 564
- Abdominal movements**, mechanism of, 592
- Abdominal rigidity**, 579, 713
- Abdominal wall**, 558  
dilated veins in, 570  
growths of, 569  
hematoma of, 568  
inflammation of, 568  
injuries to, 558
- Abdominal nerve**, 598
- Abdominal renal artery**, 702, 708
- Above-elbow amputation**, 1246
- Above-knee amputation**, 1245
- Abrasion**, 122
- Abscess, acute**, 2, 22  
amoxic, of liver, 729  
appendicular, 716, 723  
clinical picture of, 23  
cross-infection of, 23  
extradural, 409, 908  
intrapertoneal, 564  
ischiorrectal, 691  
of alveolus of jaws, 338  
of axilla, 23  
of Bartholin's gland, 63, 864  
of brain, 411, 412, 900  
of breast, 538  
of Cowper's gland, 89  
of lung, 503  
of middle palmar space, 263  
of nasal septum, 427  
of palm (collar stud), 263  
of prostate, 59  
of scalp, 542  
of spleen, 753  
of thymic space, 264  
pelvic, 566, 870  
perirectal, 690, 692  
perinephric, 773
- Abscess, acute—continued**  
peritonidial, 453  
peritumoral, 58, 830  
retropharyngeal, 453  
solitary, 729  
subphrenic, 581  
treatment of, 23  
tropical, 729
- Abscess, chronic**, 94  
strayoid disease in, 25  
in breast (non-tuberculous), 541  
in tuberculous arthritis, 1131  
ankle joint, 1142  
elbow joint, 1143  
hip joint, 1138  
sacro-iliac joint, 1144  
shoulder joint, 1143  
spine, 1148
- Abscess, formation of**, 2, 23  
pathology of, 2, 23
- Absence of anal canal**, 685
- Absence of radius**, congenital, 1172
- Absence of rectum**, 685
- Acanthosis nigricans**, 571
- A.C.C.**, 960
- Accessory nasal sinuses**. See Nasal Sinuses
- Accessory spleen**, 768
- Acetabulum**, fracture of, 1034
- Achalasia of bladder**, 808  
of oesophagus, 463
- Acholic jaundice**, 754
- Achondroplasia**, 1093  
"trident-hand" in, 1094
- Achromyoma**, 208
- Acid-fast bacilli**, 39
- Actaria**, diaphyseal, 1105
- Acoustic neuroma**, 918
- Acquired hernia**, 595
- Acrocyanosis**, 973
- Acromegaly**, 1094
- Actinomycosis**, 49  
of appendix, 724  
of breast, 542  
of jaw, 331  
of kidney, 775  
of liver, 729
- Actual canyery**, 214
- Accretion**, 216
- Acute ulcer**, 169
- Adenocarcinoma**, 97, 341
- Addison's disease**, 790
- Adductor muscles of thigh**, rupture of, 1226
- Adenoids**, 442
- Adenoma**, 106  
of adrenal, 800  
of breast, 544  
of bronchus, 513  
of kidney, 700  
of large intestine, 64  
of liver, 731  
of pancreas, 731  
of parathyroid, 1007  
of pituitary, 916  
of rectum, 690  
of salivary glands, 3  
of sebaceous gland, 884  
of small intestine, 6  
of sweat glands, 223  
of thyroid, simple, 3  
toxic, 206  
of umbilicus, mucoc
- Adenocarcinoma of uterus**
- Adherent scars**, 12
- Adiposis dolorosa**, 94
- Aditus ad aurum**, 899
- Adolescent kyphosis**, 1
- Adrenal glands**, 799  
anatomy, 709  
errors in function, 7  
tumours, 800
- Adult kyphosis**, 1180
- Adventitious bursa**, 95  
on ankle, 1238  
on scalp, 1238  
on shoulder, 1238  
over cervical vertebrae  
over exostosis, 1238
- Aerocoles**, 297
- Agglutination**, 19
- Agordian colostomy bag**
- Air embolism**, 296
- Air hunger**, 143
- Albee's operation**, 1153
- Albuminuria**, 769
- Alcohol**, 184
- Aleppo boil**, 51
- Allergic oedema**, 427
- Allergy**, 80  
nasal manifestations
- Alopecia**, 69
- Alveolar abscess**, 338
- Amata**, 532
- Amoebic abscess of liver**  
infections, 84
- Amputation**, nervous, 1245
- Amputations**, 292, 1239  
complications in stump  
indications for, 1239

Bone, diseases of—cont used  
Inflammation of—continued  
osteomyelitis, 1074  
osteoporosis formation,  
1072

metaphysis, 1070

nutrient artery of, 1071

osteitis deformans, 1091

Stroma, 1096

osteochondritis, 1099

Keinbock's, 1101

Köhler's, 1100

Perthes, 1099

Scheuermann's, 947 1101

Schlatter's, 1101

osteogenesis imperfecta, 1098

osteomalacia, 1092

Paget's disease, 1094

periosteal blood vessels, 1071

periosteum, 1070

renal rickets, 1091

rickets, 1088

scorbutic, 1094

scurvy, 1094

syphtis of, 1084

congenital manifestations,  
1086

gumma, 1083

osteitis, 1084

periosteitis, 1084

tuberculosis of, 1081

dactylitis, 1083

osteitis, 1082

osteoma of, 1102

osteodroma, 1102

Ewing's tumour, 1111

multiple myeloma, 1111

osteoclastoma, 1106

osteoma, 1104

sarcoma, 1106

secondary growths of, 1112

typical osteitis, 1081

osteoclastoma, 1106

osteoma, 1104

sarcoma, 1106

secondary growths of, 1112

typical osteitis, 1081

osteoclastoma, 1106

osteoma, 1104

sarcoma, 1106

secondary growths of, 1112

typical osteitis, 1081

osteoclastoma, 1106

osteoma, 1104

sarcoma, 1106

secondary growths of, 1112

typical osteitis, 1081

osteoclastoma, 1106

osteoma, 1104

sarcoma, 1106

Branchial carcinoma, 581  
cyst, 117 372  
fistula, 372

Branchiogenic carcinoma, 381

Brasor's ligature for aneurysm,  
285

Braun's splint, 1043, 1056

Brawny arm, 807 650

Breast, 532

abscess, 533 541

acute inflammatory carcin-  
oma, 533

anatomy, 532

anomalies, 533

atrophy scirrhus, 547 532

carcinoma, 546

chronic mastitis, 539

columnar-celled carcinoma,  
534

cysts, 543

duct papilloma, 543

encephaloid carcinoma, 548,  
533

examination of, 532

fat necrosis, 542

fibro-adenoma, 544

inflammation of, 536

mole, diseases of, 534

nipple and areola, 534

operations upon, 533

peripheral carcinoma, 563

pump, 539

sarcoma, 554

tuberculosis of, 541

Breastfeeding carcinoma, 192, 285

Broad ligament, cysts of, 573

Brock's pin, 1021

Brodie's abscess, 1079

Branchial fistula, 500

Branchiactasis, 506

cerebral abscess in, 509

empyema in, 509

examination in, 508

lobectomy for, 511

postural drainage in, 510

Bronchography, 222, 606, 516

Bronchoscope, 470

Bronchoscopy, 505, 506, 516

Bronchus, growths of, 513

Broad capsules, 119

Brown-Sequard syndrome, 848

Bryant's "gallows" method,  
1045

triangle, 1034, 1118

Bubo, 62

Bubonicle, 601

"Buckel-handle" tear of semi-  
lunar cartilage, 1061

Bergier's disease, 281

Bulbar paralysis, progressive,  
456

Bulla ethmoidalis, 419, 433

Buller's shield, 60

Bullous oedema, 795

Bunion, 1203

Burns, 123

classification, 124

clinical picture, 137

Burns—continued  
due to chemicals, 145  
electricity, 144  
frost, 145  
X rays, 145

in special sites, 142

of eyeball, 143

of face, 143

of fingers, 143

of scalp, 143

pathology, 133

treatment, 139

Burns, diseases of, 1235

individual burns, 1237

inflammation of, 1236

injury to, 1233

subpyoid, 1231

tendo achillis, 1238

Burnitis,  
gonococcal, 00, 1237

gouty, 1237

hemorrhagic, 1236

serous, 1236

suppurative, 1236

syphtic, 1237

traumatic, 1236

tuberculous, 1236

Boisier's wart, 844

Butterfly erythema, 245

0

Occlusal spur, 1201

Caliciferol, use of, 542

Calculus in common bile  
duct, 743

in gall bladder, 740

in kidney, 779

in pancreas, 733

in prostate, 820

in salivary glands, 367

in ureter, 764

in urethra, 839

in urinary bladder, 814

Calculus auris, 798

Caldwell-Lee operation, 439

Caliper walking splint, 1138

Callosity, 848

Callus, 880

Calmette's antivenin, 17 184

Canaliculus excretory, 85, 1104

fractures, 978

hematoma, 977

osteoma, 85 1104

subungual, 1103

"Cancer en cuirasse," 580

"Cancer houses," 85

Oncocorn oris, 181

Capillaries, increased perme-  
ability of, 2

Capillary angioma, 114, 807

hemangioma, 303

hemorrhage, 168

lymphangioma, 307

"Caput medusae," 571

Carbuncle, 805

- Carbolic acid, pargone from, 180  
 Carbomycin, 208  
 Caruncle of kidney 774  
 Caruncles, 241  
 Carcinoid tumour 724  
 Carcinoma, 107  
   anal-celled, 100 48  
   glandular 111  
     f adrenal, 800  
     f anal margin, 703  
     f bladder 818  
     f branchial cleft 381  
   of breast female 548  
     male 544  
     f bronchus, 513  
   of cervix uteri, 878  
   of colon, 664  
   of common bile duct 43  
     f duodenum, 616  
   of face 321  
   of floor of mouth, 348, 364  
   of gall-bladder 745  
   of gums, 230  
   of larynx 479  
   of lips, 325  
   of liver 722  
   of lung, 513  
   of oesophagus 464  
   of ovary 63  
   of pancreas, 3  
   of penis 831  
   of pharynx, 458  
   of prostate 823  
   of rectum, 700  
   of renal pelvis, 793  
   of salivary glands, 368  
     f acrotum, 831  
   of skin, 4  
   of stomach, 627  
   of testis, 831  
   of thyroid 306  
     f tongue 360  
     f urethra, 810  
   of uterine body 874  
   of vulva, 861  
   simplex, 111 14  
   spheroidal-celled, 111 847  
   squamous-celled, 104  
   transitional-celled, 104  
 Cardiac "tamponade," 493  
 Cardiospasm, 462, 874  
 Caries of bone, 1074  
   necrotic, 1074  
   sepsis, 1074 1130  
   suppurative, 1074  
 Carotid body tumour, 382  
 Carpal bones,  
   dislocations, 1074  
   fractures, 1078  
 Carpal tunnel syndrome, 378, 892  
 Carpo-pedal spasm, 628  
 Carré-Dakin treatment, 130  
 Carriers of infection, 18  
 Carrying angle of arm, 1174  
 Caruncle, 866  
 Cessation, 40  
 Cerebral reaction, 120  
 Cataract 34  
 Ocular inflammation, 6  
   jaundice 723  
   stomatitis, 347  
 Catgut, 156, 187  
 Cathester fever, 772  
 Cattle, equine, injuries to, 911  
 Cauliflower ear, 403  
 Cavernaria, 854, 962, 874  
 Cavernary actual, 215  
   electric 215  
 Cavernositis, 828  
 Cavernostomy 824  
 Cavernous angioma, 114, 308  
   lymphangioma 114 304, 321  
   344  
 Cavernous sinus thrombosis,  
   242, 911  
 Cell nests, 109  
 Cellulitis, 28  
   clinical picture 76  
   of neck, 27 377  
   of orbit, 27  
   of pelvis 28, 800, 870  
   of scalp, 27 884  
   of acrotum, 27  
 Cementoma, 98, 842  
 Cephalothrombocle, 886  
 Cephalothromboma, 882  
 Cephalhydrocele, traumatic 883  
 Cephalocle, 883  
 Cerebellar abscess, 412  
   tumours, removal of 826  
 Cerebral abscess, 412, 909  
   aneurysm, 409 822  
   hernia, 920  
   irritation, 901  
   tumours, removal of, 874  
 Cerebrospinal fluid, escape of  
   859  
   changes due to compression  
   of cord, 837  
 Cerumen, 404  
 Cervical laceria, 871  
   plexus, 836  
   rib, 373  
   sinus, 372  
 Cervix,  
   carcinoma, 878  
   ectropion, 878  
   erosion, 878  
 Chancre,  
   extragenital, 67 413  
   humeral, 66  
   in men, 66  
   in women, 67  
   intra urethral, 66  
   mental, 66  
 Chancreoid, 81  
 Charcot's disease 71, 1187  
   in syringomyelia, 1168  
   in tabes dorsalis, 1 1167  
 Chauffeur's fracture, 1028  
 Chemical injuries, 145  
 Chemotherapy 194  
 Chest, see Thorax  
 Chevalier Jackson's broncho-  
   scope, 470  
 Laryngoscope, 470  
 Cheyne-Stokes breathing, 161  
   phenomenon, 904  
 Chignon, 54  
 Chills, 245  
 Chimney-sweep's cancer, 859  
 Chloramphenicol, 208  
 Chloroma, 865  
 Chloromycetin, 208  
 Cholangiography 254, 735  
 Cholangitis,  
   acute suppurative 77  
   catarrhal, 735  
   subacute 28  
 Cholecystectomy 45  
 Cholecystogastrostomy 47  
 Cholecystitis, acute 76  
   catarrhal, 735  
   empyema of gall-bladder 735  
   gangrenous, 735  
   suppurative, 735  
 Cholelithiasis, chronic 46  
   "strawberry gall-bladder"  
   in, 740  
 Cholecystography 254, 734  
 Cholecystostomy 46  
 Cholelithotomy, 746  
 Cholelithoma, 408, 822  
 Cholelithic calculi, 741  
 Chloromycetin, 208  
 Chondro-arthritis of Vindex  
   1158  
 Chondroma, 84, 1102  
   cystic 83  
   enchondroma, 84, 1104  
   enchondroma, 83, 1103  
   solitary 83, 1103  
   spinal, 845  
 Chondro-sarcoma, 104  
 Chondre, 84  
 Chordoma, 84, 894  
 Chorionic carcinoma, 116, 82  
   890  
 Choroiditis, 72  
 Choroid plexus, tumours 822  
 Chromaffinoma, 800  
 Chronic acid ulcer, 425  
 Chromophile adenoma, 818  
 Chromophobe adenoma, 818  
 Chronic ulcer, 169  
 Chylous ascites, 305  
   hydrocele 305  
 Chyluria, 305  
 Circulation,  
   collateral, 774  
   retardation of, 1  
   stagnation of, 1  
 Circum vasculosus arteria  
   1071  
 Circumcision, 834  
 Circumflex nerve, 868  
 Cirrhosis of liver, 723  
 Cirrhotic aneurysm, 803, 894  
 Clotted blood, 154





**Cystostomy suprapubic, 819****Cysts, 117**

- hydatid, 118
- mucous retention, 326
- of arachnoid, 122
- of Bartholin's gland, 866
- of bone, 1097 1114
- hydatid, 1114
- spontaneous fracture in, 1114
- of breast, 543
- of broad ligament, 875
- of foregut, 520
- of liver 733
- of kidney 788
- of mediastinum 520
- of mesentery 574
- of neck, 372, 380
- of ovary 872
- of pancreas, 751
- of scalp, 884
- of spleen, 754
- of urachus, 801
- of ureter, 794
- of vulva, 863
- retroperitoneal, 574

**D****Dactylitis,**

- syrphilitic, 1087
- tuberculous, 1063

**Dalrymple's sign, 868****Dapson, 42****Daughter cyst, 116****Deafness, 402**

- due to fractured skull, 891

**"Deer-runner's shoulder," 1238****"Debridement," 128****Deep anesthesia, 949**

- sensibility 949

**therapy 228****Deformed blood, 184****Deformity 1170**

- correction of, 216
- in coxa vara*, 1187
- in tuberculous hip, 1134 1133
- knee, 1140
- infantile paralytic, 1200
- of lower extremity 1182
- congenital dislocation of hip, 1182
- coxa vara*, 1187
- dislocation of patella, 1103
- genu recurvatum*, 1193
- valgum, 1192
- varum, 1191
- hallux rigidus, 1203
- valgum, 1203
- hammer-toe, 1204
- metatarsalgia, 1204
- painful heel, 1201
- pes cavus*, 1200
- pes planus*, 1197
- pes valgus*, 1197
- mapping hip 1191
- talipes equinovarus*, 1194

**Deformity—continued**

- of neck and shoulder
- cervical rib, 373
- spasmodic torticollis, 376
- Sprengel's shoulder 1171
- torticollis, 375
- of spine, 1174
- kyphosis, 1179
- lordosis, 1181
- scolliosis, 1174
- spondylolisthesis, 1214
- of thorax in scolliosis, 1174
- of upper extremities, 1171
- absence of radius, 1172
- contraction of fingers, 1173
- cubitus valgus and varus, 1174
- Madelung's, 1173
- Sprengel's shoulder 1171
- "trigger finger" 1173
- prevention of, 310
- spastic paralytic, 1311

**Degeneration cysts, 118****Degeneration of nerve, 961****Delayed union of fractures, 981****Deltoid ball, 51****Dental cyst, 340**

- infection, 340

**ulcer 336****Dentigerous cyst, 97 942****Depressed fracture, 978**

- of skull, 886

**Depressed seat, 18****Descourt's disease, 94****Dermoid cyst, 117 247**

- of face, 231
- of neck, 370
- of ovary 673
- of scalp, 884
- of skin, 247
- of testis, 851
- of tongue, 358

**Deviation osteotomy 1167****Descent of testis, 601, 942****Desiccation, 80****Desmoid tumour, 82, 509****Deviation of nasal septum, 424****Diabetic arteritis, 290****Diabetic gangrene, 183****Diaminophenylsulphone, 41****Diapedesis, 2****Diaphragm, injury to, 422****Diaphragmatic hernia, 418****Diaphragmatic hernia, 1105****Diarrhoea, sporadic, 666, 701****Diastase index in urine, 749****Diathermy, 218****Dick test, 19****Decompression, 290****Diets' diets, 704****Differential diagnosis table,**

- of infections of hand, 263
- of swellings in breast, 551
- in testis, 853

**of ulcers of tongue, 339****Diffuse suppurative pleurisy 424****Dilatation of stomach,**

- acute, 623
- chronic, 625

**Dilatation of urethral str.****536****Dinner-fork deformity 11****Diphtheria, 43****Discharge from nipple, 5****Dislocation,**

- of ankle, 1061
- of clavicle, 1001
- of elbow 1015
- of hip, 1036
- congenital, 1182
- of interphalangeal 1031
- of knee, 1049
- of metacarpophalangeal joint, 1031
- of patella, 1049
- habitual, 1049
- of penis, 833
- of semilunar 1028
- of shoulder 1003
- of spine 1067
- with fracture 1066
- of temporomandibular 533
- of tendons, 1234
- of ulnar nerve, 963
- of wrist, 1028
- pathological, 993
- recurrent, 993

**Disruption wounds, 126****Dissecting aneurysm, 882****Dissemination, 87****Distal pulp of fingers, 254**

- infection of, 239

**Distension with overflow****Diencephalic atrophy, 11****Diverticulation of rectum 610****Diverticulitis, 659**

- acute, 660

- chronic, 660

- stoma in, 661

- perforation in, 661

- pneumatosis in, 661 7

**Diverticulosis, 659****Diverticulum,**

- Mekel's, 651
- of bladder 803
- of colon, 659
- of duodenum, 643
- of esophagus, 453
- of pharynx, 457
- of small intestine, 659

**Division of a nerve,**

- complete 951

- partial, 961

**Donovan bodies, 82****Dorothy Reid cells, 814****Dorsal abscess, 1149****Doryl, 806****Double penis, 830****Deconoculus medietatis, 5****Dressing wounds, technique 123****Droplet infection, 123****Dropped foot, 1196**

- wrist, 947

**Dry gangrene, 175**



- Erythema**, 47  
 of scalp, 884  
**Erythema done in X-ray therapy**  
 827  
**Erythema induratum**, 943  
 nodosum 244  
 pernio, 245  
**Erythrocyanosis**, 973  
**Erythromelalgia**, 972  
**Erythromycin**, 908  
**Essential hypertension**, 974  
**Essential renal haematuria**, 760,  
 763  
**Essential thrombocytopenia**,  
 766  
**Ethmoidal air cells**,  
 acute infection of, 435  
 chronic infection of 440  
 treatment of, 443  
**Eustachian tube**, 368  
**Evacuator Higlow** 814 839  
**Ewing's sarcoma**, 1111  
**Excision of joints**, 1199  
 of wounds, 128  
**Exercises, remedial**, 312  
**Exomphalos**, 661  
**Exophthalmic goitre**, 888  
**Exophthalmos**, 882  
 pulsating, 201  
**Exostosis**, 98, 1104  
 ivory 98, 1103  
 subungual, 98, 1103  
**Exteriorisation of colon**, 584  
**External auditory meatus**,  
 foreign bodies in 403  
 furunculosis of, 404  
 injuries to, 403  
 osteoma of 403  
 wax in, 404  
**External popliteal nerve**, 906  
**External sphincter muscle**, 983  
**External urethrotomy** 638  
**Extra articular arthrodesis**,  
 1180, 1128  
**Extracapsular fractures of neck**  
 of femur 1041  
**Extraction of teeth**, 943  
**Extrudal abscess**, 408, 908  
 hemorrhage 903  
**Extra-uterine gestation**, 871  
 tubal hemorrhage in 871  
 rupture 871  
**Extravasation of urine**, 808,  
 839  
**Extrinsic carcinoma of larynx**,  
 479  
**Ewing's sarcoma**, 1111  
**Eyeball**, burns of 143
- Facial cleft**, 321  
**Facial nerve**, 968  
 Bell's palsy of, 969  
 facial tic in, 969  
 injury to trunk, 968  
**Facial palsy due to fractured**  
 skull, 890  
**Facies Hippocratica**, 880  
**Facultative aerobes**, 18  
 parasites, 18  
**Facial fistula**, 968  
 vomit, 871  
**Facial impaction**, 688  
**Fallopian aqueduct**, 899  
**Falot, tetralogy of**, 828  
**Faradic current**, 815  
**Faradism**, 815  
**Farcy buds**, 44  
 pipes, 44  
**Fascia**,  
 diseases of, 1231  
*Dupuytren's* contracture,  
 1231  
 of Colles, 830  
 of Scarpa 839  
**Fascial spaces in palm**, 256,  
 253  
 abscesses of, 253  
**Fat embolism**, 186  
**Fat necrosis**, 542  
**Female genital organs**, 861  
**Femoral hernia**,  
 anatomy 603  
 diagnosis, 606  
 treatment, 606, 816  
**Femur fractures of**, 1038  
 extracapsular 1041  
 in children, 1040  
 intracapsular 1038  
 lower end, 1043  
 neck, 1038  
 shaft, 1042  
 trans-trochanteric, 1041  
 trochanters, 1042  
 upper end, 1043  
**Fever**, types of 7  
**Fibrin foam**, 186  
**Fibro-adenoma of breast**, 544  
 cyst-adenoma, 546  
 hard, 544  
 soft, 545  
**Fibro-adenoma of breast**, 539  
**Fibroblasts**, 4  
**Fibrocytic disease**,  
 of bone, 1006  
 of jaw 97 341  
 of testis, 831  
**Fibroid of uterus**, 100, 878  
**Fibroma**, 81  
 of mediastinum, 519  
**Fibrosarcoma**, 103  
**Fibrosis**, 4  
**Fibrositis**, 1218, 1228  
**Fibrous spulis**, 94, 339  
 odontoma, 98, 342  
 union of fractures 961  
**Fibula, fractures of**, 1056  
 and tibia, 1035  
**Figure-of-eight bandage**, 1000
- Filaria sanguinis hominis**, 30  
**Filaria**, 308  
 diurna, 308  
 nocturna, 31, 308  
**Embrical cysts**, 878  
**Fingers**,  
 avulsion of, 1237  
 burns, 142  
 congenital contraction,  
 1173  
 infections, 254  
 rupture of extensor tend  
 1032, 1226  
 trigger, 1173  
**Flanged fractures**, 978  
 of skull, 886  
**Fluoro-benzo**, 867  
**Fluores of tongue**, 866  
**Fistula**, 94  
 biliary 744  
 complicating diverticulitis  
 colon, 661  
 fecal, 663  
 in-ano, 663  
 of duodenum, 623  
 of parotid gland, 398  
 of rectum, 694  
 of Stenson's duct, 366  
 of stomach, 622  
 recto-urogenital, 685  
 renal, 775  
 urethral, 840  
 vesico-intestinal, 813  
 vesico-vaginal, 813  
**Flake sequestrum**, 1078  
**Flat foot**, 1187  
**Flaxen's bacillus**, 47 655  
**Floating kidney** 763  
**Floor of mouth**, carcinoma o  
 318, 364  
**Floetation**, 28  
**Focal lobulation of kidney**, 78  
**Follicular odontoma**, 97 341  
**Footwear for flat foot**, 1180  
**Forearm space**, 865  
**Foregut**, cysts of, 830  
**Foreign bodies**,  
 in appendix, 707  
 in bladder 815  
 in duodenum, 621  
 in ear 403  
 in larynx, 470  
 in nose 427  
 in oesophagus, 447  
 in pharynx, 447  
 in stomach, 621  
 in urethra, 840  
**Forequarter amputation**, 1947  
**Fracture-dislocation of spine**  
 1068  
**Fractures**,  
 classification of, 978  
 callous, 978  
 closed or simple, 979  
 comminuted, 978  
 complete and incomplete,  
 979  
 complicated, 979  
 depressed, 978

# Fractures—continued

- classification of—continued
    - flavored, 978
    - greenstick, 978
    - impacted, 979
    - open or compound 979
  - delayed union, 981
    - treatment of 991
  - fibrous union, 981
  - mal union, 981
  - non-union, 981
    - treatment of 991
  - pathological or spontaneous, 977
  - pseudarthrosis following, 981
  - repair of 990
  - signs of, 981
  - traumatic 978
  - treatment of, 983
    - fixation, 984
    - reduction, 983
    - splints, 984
  - X-ray examination in, 983
- # Fractures of individual bones,
- acetabulum, 1034
  - ankle
    - astragals, 1060
    - Dupuytren's, 1038
    - Pott's, 1038
    - Wagstaff's, 1000
  - anterior spines of ilium 1033
  - base of skull, 888
    - anterior fossa, 889
    - middle fossa, 889
    - posterior fossa, 889
  - carpal scaphoid, 1046
  - clavicle, 999
  - coccyx, 1036
  - Collac's, of radius, 1023
  - cranial vault, 888
  - crest of ilium 1033
  - femur
    - great trochanter 1041
    - in children, 1040
    - lesser trochanter 1041
    - lower end, 1045
    - neck, 1038
    - shaft, 1042
    - upper end, 1038
  - fibula, 1035
  - humerus,
    - lower end, 1010
    - shaft, 1009
    - upper end, 1007
  - ilium, 1035
  - ischium, 1035
  - lunate, 1028
  - mandible, 1027
  - maxilla, 1026
  - metacarpals, 1029
  - metatarsals, 1063
  - neural arches of vertebrae, 1068
  - olecranon, 1019
  - os calcis, 1062
  - patella, 1046
  - pelvic girdle, 1033

# Fractures of individual bones—

- continued
  - phalanges of fingers, 1031
  - of toes 1063
  - radius, 1020 1044
  - and ulna, 1022
  - ribs, 1008
  - scapula, 1033
  - scapoid carpal, 1026
  - scapula, 1002
  - Smith's, 1020
  - sternum 1008
  - tibia, 1033
  - and fibula, 1043
  - tibial spine 1033
  - transverse processes, 1008
  - ulna, 1010
  - vertebral bodies, 1063
- Frankel's sign, 437
- Fragiles ossem., 1098
- Fret's test, 83
- Fremum
  - rupture of, 831
- Freder's prostatectomy 826
- Froehlich's syndrome, 917
- Froin's syndrome, 937
- Frontal sinusitis,
  - acute, 434
  - chronic, 430
  - treatment of, 439
- Frost bite, 143
- Fulguration, 817
- Function,
  - position of 210
  - restoration of, 10 311
- Functional aphonia, 476
- Fungus testis, 833
- Furunculosis, 240, 404
- Furunculoma, 222

# G

- Gait, duck like, 1184
- Galatocela, 543
- Gales aponeurotica, 881
- Gall-bladder,
  - anatomy of, 723
  - anomalies of, 726
  - carcinoma of, 745
  - cholecystectomy 745
  - cholecystitis, acute 736
  - chronic, 740
  - cholecystography 734
  - empyema of, 738
  - istula, 744
  - gall-stones in, 740
  - growths of, 745
  - injuries to, 736
  - investigation of, 224 223
  - mucocoele of, 736
  - "strawberry gall-bladder" 740
- Galle's operation, 618
- "Gallows method" of Bryant, 1045
- Gall-stones, 740
  - attempting to migrate, 740
  - composition of 743
- Gall-stones—continued
  - Courvoisier's law 744
  - hypercholesterinemia in, 741
  - in common bile duct 743
  - in gall-bladder 743
  - intestinal obstruction due to, 670
  - jaundice with, 744
- Galvanic current, 215
- Ganglio-neuroma, 100, 520, 800
- Ganglion, 1234
- Gangrene, 175
  - classification of, 177
  - diabetic, 178, 183
  - dry 175
  - due to carbolic acid, 180
  - to embolism, 180
  - to thrombo-angitis obliterans, 179
  - to thrombosis, 179
  - to trauma, 182
  - infective, 181
  - moist, 175
  - results of 176
  - signs of 175
  - spreading, 182
  - threatened, 175
  - varieties of, 175 177
  - vascular 178
- Gangrenous cystitis, 811
- Gangrenous stomatitis, 181
- Gas gangrene, 35
  - clinical picture, 37
  - pathology 35
  - prognosis, 37
  - treatment, 37
  - antitoxin, 38
  - chemotherapy 38
- Gasserian ganglion, 928, 968
- Gastroctomy 948
  - transpleural, 649
- Gastro fistula, 622
- Gastro pathway 632
- Gastro tetany 626
- Gastric ulcer,
  - acute 634
  - chronic, progressive, 634
  - complications of, 635
  - partial gastrectomy for 635
  - symptoms of, 634
  - treatment of, 635
- erosions, 634
- hemorrhage in, 634, 637
- hour-glass stomach in, 639
- leaking, 637
- malignant change in, 640
- penetration of 635
- perforation of, 638
- pyloric stenosis in, 636

- Gastrectomy, 626
- Gastro-colic fistula, 622
- Gastrojejunal ulcers, 644
- Gastrojejunostomy 647
- Gastroscopy 620
- Gastrostomy, 647
- Gianchi's splenomegaly
- Grider counter, 226
- Gelenkman, 1186

General paralysis of the insane, 71  
 Genu recurvatum, 1193  
   valgum, 1192  
   varum, 1191  
 Geographical tongue, 357  
 Gestation, extra-uterine 871  
 Giant cells, 4  
   in lymphadenoma, 313  
   in osteosarcoma, 90, 1106  
   in tuberculosis, 40  
 Giant-celled sarcoma, 103  
 Giant follicular retentionis, 316  
 Gigantism, 916  
 Gingivitis, 337  
 Girdles, organ of, 117 841  
 Glans, 44  
 Glandular carcinoma, 111  
 Glandular fever, 45, 450  
 Glomangioma, 863  
 Glioma, 100, 921, 944  
 Globus hystericus, 456  
 Glomangioma, 114, 304  
 Glomus,  
   acute superficial, 355  
   chronic superficial, 356  
   paronychymal, 355  
 Glomodynia exhalativa, 357  
 Glomopharyngeal nerve, 970  
 Goltz, edema of 576, 390, 471  
 Goutal burn, 1237  
 Glycocalyx, 759  
 Gout. See Thyroid Gland  
 Gonococcal arthritis, 60, 1187  
   bursitis, 60  
   peritonitis, 583  
 Gonococcus, 56  
 Gonorrhea, female, 62  
   complications of, 63  
   tests of cure, 64  
   treatment, 63  
   vulvo-vaginitis in children, 64  
 Gonorrhea, male, 55  
   complications, 58  
   extra-urethral infections, 60  
   metastatic complications, 60  
   methods of diagnosis, 56  
     of infection, 53  
   tests of cure, 61  
   treatment, 56  
 Gonorrheal ophthalmia, 60  
   proctitis, 60, 63  
 Gouch's spinning, 984  
 Gouty bursitis, 1237  
   tenosynovitis, 1234  
   tophi, 243  
 Granular cystitis, 518  
 Granulation tissue, 4  
 Granuloma inguinale, 83  
 Granuloma venereum, 83  
 Graves's disease, 899  
 Gravitational ulcer, 170  
 Grawitz's tumour, 111, 790  
 Great sciatic nerve, 904  
   sclerosis, 966  
 Greater tuberosity of humerus,  
   fractures of 1000

Greenstick fractures, 978  
 Groups, blood, 18.  
   tests for 163  
 Guinea worm, 53  
 Grumbell, 338  
 Gumma, 70  
   of bone, 1063  
   of kidney 775  
   of larynx, 474  
   of liver 729  
   of pharynx, 456  
   of testis, 845  
   of tongue, 358  
 Gummatous infiltration, diffuse,  
   of larynx, 474  
   of testis, 851  
 Gums,  
   growths of 330  
   hypertrophy of 337  
   infections of, 337  
 Gutter fractures, 886  
 Gutter spina, 984  
 Gye's theory 85  
 Gynæsthetic exercises for scoliosis, 1177  
 Gynæcomastia, 533

## H

"H" substances, 8  
 Hemangioma, 114, 302, 323, 894  
 Hemarthrosis, 146, 894, 1118, 1166  
 Hematoma, 146  
 Hematocoma, 146, 898  
   tubal 871  
 Hematocolpos, 146  
 Hematoma, 152, 146  
   auris, 403  
   of abdominal wall, 366  
   of nasal septum 423  
   pulsating, 175, 888  
 Hematomelia, 147  
 Hematomyelia, 147 938  
 Hematomyelitis, 147 937  
 Hematomyelitis, 147  
 Hematuria, 146, 760  
   essential renal, 760  
 Hemoglobulinuria, 790  
 Hemolysis, 16  
 Hemolytic streptococcus, 26  
 Hemoperitoneum, 146  
 Hemophilia, 186, 1186  
 Hemophilic joints, 1186  
 Hemoptysis, 146  
 Hemorrhage, 146  
   air hunger in, 148  
   arrest of, 148  
   arterial, and its varieties, 187  
   capillary 188  
   external, 146  
   from intracranial venous sinus, 906  
   internal, 146  
   intracranial, 903  
   venous, 187  
 Hemorrhoids,  
   external, 606  
   internal, 603  
     complications of, 607  
     in carcinoma of rectum, 606, 703  
     of three degrees, 603  
     treatment by injection, 606  
     by operation, 607  
 Hemorrhox, 146, 494, 491, 1069  
 Haffkine's vaccine, 18, 46  
 Haglund's disease, 1201  
 "Hair-ball," 681  
 Hair tongue, 357  
 Halux ferus, 1203  
   rigidus, 1203  
   valgus, 1203  
 Halo, melanotic, 113  
 Hammer toe, 1204  
 Hand, infections of, 234  
 Hand Christian Schüller disease, 896  
 Hansen's disease, 41  
 Harlequin, 318  
 Harris's prostatectomy 827  
 Harrison's sickness, 1089  
 Hartmann's pouch, 725  
 Hashimoto's disease, 385  
 Hay fever, 428  
 Headache in head injury 896, 903, 906  
   after concussion, 899  
 Headache of nasal origin, 429  
 Head injury  
   See Fractures of Skull, 888  
   See Injuries to Brain, 900  
   sequelæ of, 907  
 Healing  
   beneath a crust, 5  
   by first intention, 5  
   process of, 3  
   tissue changes in, 3  
 Healing ulcer, 5, 166  
 Hearing, testing, 401  
 Heart,  
   foreign bodies in, 491  
   injury to, 491  
   cardio tamponade in, 491  
   surgery of 526  
 Heat,  
   as a therapeutic agent, 213  
   dry 213  
   moist 213  
 Hætic fever, 25  
 Heel, painful, 1201  
 Hemisection of spinal cord, 843  
   Brown-Sequard's syndrome in, 943  
 Henoch's purpura, 577  
 Heparin, 296  
 Hepatitis, infective, 81  
 Hepatoma, 731  
 Hepato-splenography 234  
 Hernia, 561  
   acquired, 566  
   anatomy of, 564  
   causation, 563

- Hernia—continued  
 complicated by intestinal  
 obstruction, 807  
 complications, 807  
 congenital, 803  
 contents of sac, 803  
 inflammation of, 807  
 medico-legal aspect of, 807  
 operations for, 813  
 reducibility, 807  
 symptoms of, 803  
 treatment of, 809  
   by injection, 809  
   by operation, 809  
   by taxis, 809  
   by truss, 809  
 Hernia testis, 851  
 Hernia, varieties of,  
   cecal, 820  
   diaphragmatic, 810  
   on iliopectineic, 810  
   epigastric, 808  
   esophageal, 808  
   femoral, 808  
   incisional, 807  
   inguinal, 800  
   inguinal, direct, 803  
   indirect, 803  
   interstitial, 803  
   littre's, 835  
   lumbar, 810  
   obturator, 811  
   perineal, 811  
   retroperitoneal—  
     interligament, 814  
     paraesophageal, 814  
     paraumbilical, 814  
   Richter's, 807  
   scrotal, 811  
   supra-umbilical, 809  
   through linea semilunaris, 810  
   umbilical, 810  
 Hernial sac,  
   anatomy, 804  
   contents, 803  
 Hernioplasty, 818  
 Herniorrhaphy, 815  
 Hemiotomy, 815  
 Hemorrhoid, 834  
 Hilde's operation, 1153  
 Hilton's method of opening  
   abscess, 84  
 Hilton's rest and pain, 8  
 Hindquarter amputation, 1237  
 Hip, snapping, 1191  
 Hip joint,  
   acute arthritis of, 1135  
   adduction deformity of, in  
     spastic paraplegia, 1211  
   Bryant's triangle, 1034 1118  
   contracture of, in infantile  
     paralysis, 1208  
   dislocations of, 1030, 1162  
   effusion into, 1119  
   examination of, 1116  
   Nelson's line, 1034 1117  
   osteoarthritis of, 1161  
   position for ankylosis, 1118  
   Trendelenburg's sign, 1118  
   tuberculosis of, See below  
 Hip joint, dislocation of,  
   anterior, 1038  
   central, 1037  
   congenital, 1181  
   changes in bone, 1181  
   soft parts, 1183  
   duck like gait in, 1181  
   telescopic movement in,  
     1181  
   treatment of, 1183  
   Trendelenburg's sign in,  
     1181  
   irregular, 1037  
   posterior, 1036  
 Hip joint, tuberculosis of, 1133  
   abscess formation in, 1139  
   diagnosis, 1136  
   first stage  
     apparent lengthening, 1134  
     deformity, 1131  
     limitation of movement,  
       1131  
     molecular wasting, 1134  
     "night crick," 1133  
     X ray appearances, 1133  
   prognosis, 1136  
   second stage  
     deformity, 1135  
     shortcoming, 1135  
   treatment, 1137  
   of neglected cases, 1138  
   operative, 1138  
 Hirschsprung's disease, 652  
 Erythrocytes, 3  
 Erythemic spasm, 969  
 Hodgkin's disease. See Lymph  
   adenoma  
 Hollow viscera, injury to, 336 to  
   503  
 Horner's syndrome, 478, 515,  
   838  
 Horns—above abscess, 682  
   astula, 693  
   kidney, 782  
 Hot-cross-bun head, 73  
 Hot-glass stomach, 639  
 Hounsfield's knee, 1228  
 Houston, valve of, 684  
 Humerus, fractures of, 1007  
   greater tuberosity, 1009  
   head and anatomical neck,  
     1007  
   lower end, 1010  
   capitulum, 1015  
   intercondylar, 1012  
   internal condyle, 1014  
   separation of lower epi-  
     physe, 1011  
   supracondylar, 1011  
   separation of upper epiphysis,  
     1009  
   shaft, 1009  
   surgical neck, 1007  
 Hunchback, 1148  
 Hunter, pain, 941  
 Hunterian chancre, 66  
   ligature, 283  
 Hutchinson's teeth, 73



- Intestine, large—cont. *see***  
 rupture 314  
 stricture 691  
 tuberculous, 636
- Intestine, small,**  
 constriction, 634  
 enteritis 634  
 larval flukes, 691  
 growths, 643  
 Meckel's diverticulum, 631  
 parallel duplication of 631  
 penetrating wounds 701  
 regional flukes, 634  
 rupture 538  
 structure 661  
 tuberculous, 634  
 typhoid, 631
- Intraocular fibro-adenoma**  
 of breast, 644
- Intraocular fracture of neck**  
 of femur, 1038
- Intraocular haemorrhage,** 965  
 chronic subdural, 944  
 haemorrhagic cyst in, 900  
 delayed, of Bollinger 900  
 extradural, 903  
 from venous sinuses, 906  
 in newborn babies, 906  
 subdural, 906
- Intraocular operations,**  
 technique for 921
- Intraocular tumours,** 913  
 arteriography in, 914  
 at base of brain, 916  
 electro-encephalograph in,  
 914  
 epilepsy 913  
 localization of, 913  
 of brain, 911  
 of meninges, 930  
 surgical technique in, 922  
 vascular 921  
 ventriculography 913
- Intraosseous abscess,** 538
- Intraosseous fracture,** 534
- Intravaginal laceration of testes,**  
 845
- Intravenous urography** 224,  
 780, 87 778, 883, 782
- Intubide carcinoma of larynx,**  
 478
- Intussusception,** 676  
 acute, 676  
 apex of, 673  
 chronic, 677  
 colic, 678  
 overhanging layer 673  
 crater, 676  
 entering layer 678  
 enterocolic, 678  
 ileocolic, 678  
 ileocolic, 678  
 intussusception, 673  
 intussusception, 673  
 Jewett's operation, 677  
 neck of, 675  
 reducibility 677  
 returning layer 673  
 types of, 673
- Involucrum, formation of** 1073
- Iodine,** 181  
 baths, 294  
 deficiency in thyroid disease  
 348  
 Lugol's solution, 343  
 medication, 343  
 salt, 346
- Ionisation,** 215
- Iritis,**  
 gonococcal 61  
 syphilitic 69
- Irritable uterus,** 170
- Isochaemic paralysis,** 1018, 1229
- Ischial horns,** 1237
- Ischiorectal abscess,** 891
- Ischium, fracture of** 1033
- Islets of Langerhans, adenoma**  
 of 113
- Ivory osteoma,** 96, 885, 1105
- J**
- Jackets in scoliosis,** 1170
- Jacksonian fits,** 807 813
- Jamieson,**  
 achroitic, 33  
 catarrhal, 38  
 with gall-stones 43  
 with pancreatitis 31
- Jaws, diseases of** 320  
 fractures of, 326  
 growths, 322  
 infections, 329  
 necrosis, 329
- Jefusal ulcer,** 644
- Jewett's operation,** 677
- Joffroy's sign,** 882
- Joint mice,** 1166
- Joints,**  
 acute infective arthritis, 1124  
 of special joints, 1124  
 anatomy of, 976, 1116  
 ankylosis, 1119  
 architecture of 1118  
 arthritis deformans, 1150  
 diseases of, 1116  
 dislocation, 993  
 recurrent, 993  
 effusion into, 1118  
 empyema of 1118, 1122  
 examination of 1117  
 hemiarthritis, 1118  
 hemiparalysis of, 1160  
 hysterical, 1160  
 inflammation of, 1118  
 injury 994  
 internal derangement of, 994  
 loose bodies in, 993, 1165  
 neuropathic diseases of, 1167  
 osteoarthritis, 1150  
 pathological dislocation, 993  
 1122  
 pyogenic infections of, 1122  
 repair of joint injuries, 996  
 rheumatoid arthritis, 1150  
 specific types of arthritis  
 1170
- Joints—continued**  
 sprains, 991  
 Still's disease 1128  
 subluxation, 991  
 synovitis, 1118, 1121  
 syphilitic, 1123  
 traumatic synovitis 1121  
 treatment of joint injuries  
 996  
 tuberculosis of 1128  
 traumatic arthritis 1118  
 wounds of 991 996
- Judet's arthroplasty** 1187
- Jugular syndrome,** 910
- K**
- Kahn test,** 78
- Kangaroo tendon,** 187
- Kaposi's cancer** 86, 569
- K.C.C.,** 950
- Keinboch's disease,** 1100
- Kelly's proctoscope,** 684
- Keioid scar,** 12, 92
- Keratodermis blepharogica,** 61
- Keratosis of lamell,** 454
- Kernig's sign,** 1206
- Ketner's hypertherm,** 61
- Kidney**  
 actinomycosis, 73  
 additional, 701  
 anatomy 57  
 anomalies, 61  
 bilharzia of, 73  
 calculi, 799  
 carcinoma, 701  
 cystoscopy and ureteric  
 catheterisation, 60  
 cysts, 66  
 examination of urinary tract,  
 38  
 of urine 730  
 fistula, 73  
 foetal lobulation, 63  
 Grawitz's tumour 790  
 growths, 789  
 horse-shoe &  
 hydronephrosis, 789  
 hypernephroma, 790  
 infections of, 780  
 injury to, 64  
 misplaced, 62  
 movable 783  
 oxaluria, 786  
 perinephric abscess, 73  
 pyelonephritis, 77  
 primary renal hypertension  
 783  
 pyelitis, acute, 780  
 chronic, 774  
 in pregnancy 771  
 of children, 771  
 pyonephrosis, 771  
 renal efficiency tests, 790  
 sarcoma, 791  
 syphilis, 775  
 teratoblastoma, 791  
 tuberculosis 771



**Kieselbach's area**, 429  
**Kirschner's wire apparatus**, 988  
   in fractures of femur 1043  
**Klebs-Loeffler bacillus**, 43  
**Klippel's palsy**, 957  
**Knee joint**,  
   acute arthritis, 1124  
   contusion, 1043  
   dislocation, 1049  
     of patella, 1049  
   internal dislocations, 1060  
     fracture of tibial spine,  
       1053  
   injury to external cartilage,  
     1050  
   injury to internal cartilage,  
     1050  
   loose bodies, 1053  
   nipping of a synovial fringe,  
     1050  
   osteoarthritis, 1164  
   rupture of cruciate ligaments,  
     1030  
   sprains, 1048  
   tuberculosis, 1139  
**Koch's bacillus**, 99  
**tuberculin**, 41  
**Kocher's method of reducing**  
   dislocated shoulder, 1004  
**Kohler's disease**, 1100  
**Kohlmann's dilator**, 827  
**Konigsmann's operation**, 908  
**Kranz's vulva**, 863  
**Kronmayer lamp**, 455  
**Kruckenbergs tumour**, 90, 626,  
   876  
**Kummel's disease**, 1005  
**Kypnosis**, 1179  
   adolescent, 1179  
   adult, 1180  
   in tuberculous spine, 1148

## L

**Labyrinthitis**, 409  
**Lacerated wounds**, 125  
**Laceration of brain**, 899  
**Lamina of vertebrae**, fractures  
   of, 1068  
**Laparotomy**—various indications for  
   and against, 943  
   for spinal tumours, 945  
   for tuberculous spine, 1155  
**Langhans' cells**, 116  
**Large round-celled sarcoma**,  
   108  
**Laryngeal mirror**, 446, 469  
**Laryngeal stridor**, 470  
**Laryngotomy**  
   complete, 483  
   partial, 483  
**Laryngismus stridulus**, 471  
**Laryngitis**,  
   acute, 471  
   atrophic, 472  
   chronic, 472  
   stridulous, 471

**Laryngocoele**, 470  
**Laryngofissure**, 482  
**Laryngoscope**, 446, 469  
**Laryngotomy**, 481  
**Larynx**, 467  
   anatomy 467  
   examination, 468  
   foreign bodies in, 470  
   growths, 478  
   infection, acute, 471  
   chronic, 472  
   operations on, 481  
   paralysis, 475  
   syphilis, 474  
   tuberculosis, 473  
**Lasque's test**, 1219  
**Latent infection**, 16  
   test for 953  
**Lateral fistula of neck**, 379  
**Lateral ligaments**  
   of ankle, 1061  
   of knee, 1048  
**Lateral sinus thrombosis**, 408,  
   810  
   jugular syndrome in, 910  
**Leaking gastric ulcer**, 637  
**Leather-bottle stomach**, 627  
**Leiomyoma**, 100, 1220  
**Leiomyosarcoma**, 104  
**Leontide's osse**, 321  
**Leprosy**, 41  
**Leptomeningitis**, 943  
**Leucocidin**, 16  
**Leucocytes**, increase in number  
   of, 23  
   migration of, 2  
**Leukoplakia**, 856  
   vulva, 863  
**Levator ani muscle**, 682  
**Ligament of Cooper**, 532  
**Ligature material**, 187  
**Lightning stroke**, 144  
**Limb**, elevation of, 8  
**Limitation of movement in**  
   tuberculous arthritis, 1130  
**Lincoln's disease**, 928  
**Line of demarcation**, 175  
**Lines scutiformis**, hernia  
   through, 610  
**Linten thread**, 187  
**Lingual cancerophobia**, 364  
   carcinoma, 360  
   thyroid tumour 360  
   ulcers, 367  
**Linitis plastica**, 627  
**Lipoma**, 92  
   arborescent, 1166  
**Lips**, 323  
   growths of 325  
   ulcers of, 324  
**Liquorice**, 892  
**Lithotomy**, 815  
**Lithotrite**, 815  
**Little's area**, 426  
   disease, 1211  
**Littre's gland**, 828  
   infections of, 68  
**Littre's hernia**, 663

**Liver**,  
   anatomy 723  
   anomalies, 728  
   cirrhosis, 723  
   cysts, 732  
   growths, primary 731  
     secondary 732  
   infections,  
     actinomycosis, 729  
     amebic abscess, 729  
     choleangitis acute, 727  
     catarrhal, 728  
     subacute, 728  
     gas gangrene, 729  
     pyrophlebitis, 727  
     syphilis, 729  
     tuberculosis, 729  
   penetrating wounds, 500  
     rupture, 660, 726  
**Lobectomy pulmonary**, 512, 1  
**Localized peritoneal abscess**, 1  
   due to appendicitis, 717  
**"Looking" of joints**, 1050  
**Logan's tension bow**, 860  
**Loose bodies in joints**, 906, 11  
   in knee, 1063  
   joint mice, 1166  
   melon-seed bodies, 1166, 11  
   varieties of, 1165  
**Lordosis**, 1181  
   in tuberculous hip, 1134  
**Lothstein's operation**, 616  
**Low back pain**, 1213  
**Lower motor neurone paralysis**  
   928  
**Ludwig's angina**, 87 347 3.  
   449  
**Lugol's iodine**, 363  
**Lumbago**, 1212, 1228  
**Lumbar abscess**, 1149  
   hernia, 610  
   spine, sacralization of, 94  
     1215  
**Lumbosacral plexus**, 964  
   strain, 1216  
**Lung**,  
   abscess, 502  
   blast injury 498  
   bronchiectasis, 506  
   growths, 512  
   injuries, 485 487  
   tuberculosis, 421  
**Lupus erythematosus**, 244  
   vulgaris, 244 455  
**Luxatio erecta**, 1003  
**Lymphadenitis**,  
   acute, 309  
   chronic, 309  
**Lymphadenoid glands**, 326  
**Lymphadenoma**, 512  
   of mediastinal glands, 520  
   of spleen, 754  
**Lymphangioectasis**, 114  
**Lymphangioma**, 306  
**Lymphangioplasty**, 308  
**Lymphangitis**,  
   acute, 266  
   chronic, 306



Mucomembranous colitis, 653  
 Mucous adenoma of umbilicus, 873  
 Mucous cyst, 826  
 Mucous patches, 98  
 Multilocular pseudomucinous cyst of ovary 872  
 Multiple myelomatosis, 100, 1112  
 Multiple neurofibromatosis, 965  
 Murphy's sign, 762  
 Muscle,  
   drill, 192  
   hernia of, 1234  
   inflammation, 1228  
   injury to, 1234  
   rupture of, 1223  
   tumours, 1230  
   wounds, 1227  
 Musculo-spiral nerve, 969  
   dropped wrist in injury to, 969  
 Myxocoin, 35  
 Myxosarcoma gravis, 519  
 Myxosarcoma, 53  
 Myelitis, transverse, 943  
 Myeloma, spinal, 832  
 Myeloid epith, 90, 859  
 Myeloma of bone. See Osteo-clastoma  
 Myeloma of tendon sheath, 1235  
 Myelomatosis, multiple 100  
   1112  
 Myxosarcoma, 1235  
 Myoma, 100, 1230  
 Myosarcoma, 104  
 Myosarcoma of stomach, 620  
 Myositis,  
   acute suppurative, 1228  
   chronic,  
     actinomycotic, 1228  
     syphilitic, 1228  
     tuberculous, 1228  
   parasitic, 1228  
   simple, 1228  
   toxic, 1228  
 Myositis fibrosa, 1229  
 Myositis ossificans, 1019, 1229  
   traumatic, 1229  
 Myxosarcoma, 283  
 Myxoma, 94  
 Myxosarcoma, 102

## N

Nails, affections of, 233  
   growing toe-nail, 233  
   onychogryphosis, 233  
   paronychia, 260  
 Nail bones, fracture of 476  
 Nasal obstruction, 428  
   polyp, 431  
   septum, 424  
     abscess of, 425  
     deviation of 424  
     hematoma of, 425  
     perforation of, 425

Nasal sinuses, 423  
   growths arising in, 442  
   inflammation, acute, 434  
   catarrhal, 434  
   chronic 436  
 Naughton-Dunn's reconstruction of foot, 1199, 1201, 1210  
 Neck, 871  
   anomalies of development, 372  
   cysts, 372, 380  
   development, 371  
   growths,  
     branchiogenic sarcoma, 381  
     carotid body tumours, 382  
   inflammation, 377  
     Ludwig's angina, 377  
   injury 378  
     cut throat, 378  
 Neuritis, 3  
 Negri bodies, 45  
 Nelson's line, 1094, 1117  
 Nephroparalysis, 79  
 Neomycin, 209  
 Nephropexy 764  
 Nephroptosis, 763  
 Nephrostomy lumbar 708  
 Nephrotomia, 768  
 Nerve, autonomic, 971  
 Nerve, cranial, 968  
   abducent, 968  
   auditory 968  
   facial, 968  
   glossopharyngeal, 970  
   hypoglossal, 971  
   involved in fractures of skull, 680  
   oculomotor 967  
   olfactory 966  
   operations on, 926  
   optic, 966  
   parietal, 967  
   spinal accessory 970  
   trigeminal, 967  
   vagus, 970  
 Nerve, peripheral,  
   anatomy 949  
   anterior crural, 964  
   brachial plexus, 956  
   cervical plexus, 956  
   circumflex, 930  
   deep sensibility in, 949  
   degeneration of divided nerve, 931  
   epicritic sensation, 949  
   external popliteal, 965  
   great sciatic, 964  
   injury to, 950  
     complete division, 931  
     concussion, 931  
     contusion 951  
   intercostal, 964  
   internal popliteal, 966  
   lumbo-sacral plexus, 964  
   median, 961  
   multiple neurofibromatosis, 936

Nerve, peripheral—con-  
   musculospiral, 930  
   neuritis, 935  
   neuroma, 935  
   obstructor 964  
   of Bell 938  
   partial division of a  
     canealgia in, 954  
   phrenic, 923, 935  
   physiology 949  
   pressure on, 934  
   primary suture, 932  
   protopathic sensitive  
     reaction of degene-  
     regeneration, 932  
   secondary suture, 93  
   signs of recovery 93  
   sternocostal, 949  
   suprascapular 958  
   tibial, 964  
   Tinel's signs, 922  
   to rhomboids, 958  
   ulnar 963  
 Nervous lesions in Pott's  
   1149  
 "Nidulo-cystoma," 763  
 Neural anches, fracture  
   Neuritis, 965  
 Neurapraxia, 961  
 Neuresthesia,  
   traumatic, 907 908  
   spinal, 943  
 Neuresthesia, 949  
 Neuresthesia, 965  
 Neuritis, 956  
 Neuroblastoma, 100, 80  
 Neurofibroma of medi-  
   529  
 Neurofibroma of scalp, 1  
 Neurofibromatosis, mal-  
   von Recklinghaus  
   935  
 Neurogenic bladder, 806  
   shock, 159  
 Neuroma, 100, 965  
   plexiform, 94  
   traumatic, 935  
 Neuropathic arthropathy;  
   Neurotisms, 961  
 Neurotrophic ulcers, 17  
 Nicholas-Favre disease,  
   "Night cry," 1185  
 Nighties, 857  
 Nipped synovial lining  
   1048  
 Nipple, 534  
   discharge from, 536  
   eczema, 534  
   Paget's disease, 535  
   retraction, 534  
 Nitrogen-metast-hydro-  
   ids, 317 580  
 Nodular aneurysm, 804  
 Nodular cutaneous sy-  
   70  
 Nodular goitre, 389  
 Noma vulva, 181  
 Non-fibrial elephantiasis

low-medullated nerve, 319  
low-union in fractures, 331  
low,  
  anatomy 410  
  foreign bodies in, 4<sup>th</sup>  
  growth of 41<sup>st</sup>  
  inflammation of,  
    rhinitis acute 430  
    atrophic 431  
    chronic hypertrophic 430  
  injuries to, 4<sup>th</sup>  
  manifestations of allergy  
    asthma, 425  
    hay fever 4<sup>th</sup>  
    spasmodic rhinitis, 4<sup>th</sup>  
  obstruction, 422  
  polypt, 431  
  epithel, disease of 4<sup>th</sup>  
  straw disease of 433  
[otch of Rivini, 338  
otitis palpebris, prolapse of 81  
[ack, canal of, 117  
  hydrocele of, 11<sup>th</sup>  
[arynx of pharynx, 456

## O

lat-celled carcinoma, 514  
lat-celled sarcoma, 103  
[tumor bennia, 511  
  nerve 504  
[tropho-branchitis spongiocystis,  
  521  
[unt blood in stools, 529  
[utator nerve, 537  
[ontoma, 52, 541  
  Edema,  
    of brain, 500  
    of glottis 5<sup>th</sup>, 240 4 1  
[ophthalmos, 461  
[ophthalmoscopy, 448  
[ophthalmos, 461  
  achalasia of 46<sup>th</sup>  
  anatomy of, 443  
  carcinoma of, 464  
  diverticulum of, 48  
  examination of 229 410  
  foreign bodies in, 44  
  growths of, 464  
  rupture of, 487  
  shortening of, 461  
  stricture, 461  
[onchosis, fracture of 1019  
[onchosis burn, 1237  
[actory groove meningioma,  
  520  
[actory nerve, 568  
[icrodendrogloma, 101, 521  
[icuria, 750  
[isenterostomy 753  
[onitum, great,  
  anatomy 575  
  cysts of, 57<sup>th</sup>  
  growths of, 57<sup>th</sup>  
  torion of, 572  
[rychogryphosis, 553  
Open pneumothorax, 434  
Operating theatre, 185  
Operation table palsy 555  
Operative treatment of frac-  
  tures, 330  
Ophthalmia, gonorrheal, 50  
Ophthalmoscopy externa, 567  
Ophthalmoscopy, 33  
Optic chiasma, glioma of, 920  
Optic disc, 568  
  papillaredema of 560  
Optic nerve, 566  
Orbital cellulitis, 2<sup>nd</sup>  
Orchidectomy 539  
Orchidopexy 544  
Orchitis,  
  acute 547  
  syphilitic 530  
Organization of blood clot, 5  
Os calca, fracture of 1012  
Os calca spur, 96  
Os incisum, 319  
Osseous Schlatter's disease,  
  1101  
Osteitis,  
  deformans 1076  
  fibrosa, 1000  
  generalized, 109<sup>th</sup>  
  solitary cyst in, 109<sup>th</sup>  
  spontaneous fracture 100<sup>th</sup>  
  of jaw 33  
  syphilitic diffuse 1094  
  tuberculous 1042  
  typhoid, of spine 941 1081  
Osteoarthritis, 1158  
  of ankle 1104  
  of hip, 1161  
  of knee 1164  
  of shoulder 1164  
  of spine 946  
Osteoarthropathy pulmonary  
  110<sup>th</sup>  
Osteochondritis, 1098  
  Kocher's, 1101  
  Kochler's 1100  
  of spine 947 1101  
  pseudocoxalgia of Perthes  
    1008  
  Schlatter's 1101  
Osteochondritis ossificans, 592,  
  595, 1168  
Osteochondritis, syphilitic, 1087  
Osteoclastoma, 58, 1106  
  of puma, 90 339  
  of jaw, 90 339  
  of long bone 1106  
Osteogenesis imperfecta, 1098  
Osteogenesis in laparotomy  
  scar, 570  
Osteogenic sarcoma, 1108  
Osteolytic sarcoma, 1108  
Osteoma, 95, 1104  
  cancellous, 95 1104  
  multiple 95, 1103  
  single 95, 1104  
  ivory 96, 894, 1104  
  of external auditory meatus,  
    405  
  of jaws, 332

Osteoma—continued  
  of skull, 894  
  of spine 913  
  osteoid, 96  
Osteomalacia, 1092  
Osteomyelitis, acute, 1072  
  cloaca in, 1073  
  involucrum in, 1073  
  necrosis in, 1072  
  of skull, 893  
  Pott's puffy tumour in,  
    894  
  of spine 913  
  pathology 1072  
  sequelae, formation in,  
    1072  
  symptoms 1073  
  traumatic 1078  
  treatment 1078  
Osteomyelitis, chronic 1070  
  Brodie's abscess 1070  
Osteopetrosis, chronic of  
  skull, 894  
Osteophytes, 1158  
Osteoporosis, senile, 1181  
Osteosarcoma, 104, 1108  
Osteoscopy palma, 1084  
Osteotomy  
  for congenital dislocation of  
    hip, 1187  
  for coxa vara, 1191  
  for genu valgum, 119<sup>th</sup>  
  for genu varum, 119<sup>th</sup>  
  for tuberculous hip, 1188  
  in Y 1187  
Otitis urethrotome, 537  
Otitis externa, 406  
Otitis media, acute, 406  
  complications of 408  
  pyemia, 409  
Otitis media, chronic, 407  
  syphilitic, 72  
Otitis media, 410  
  intracranial abscess 411  
Otosclerosis, 416  
Otocyst, 598  
Ovary  
  carcinoma, 573  
  cysts 575  
  dermoid cysts, 114, 873  
  dysembryoma, 575  
  endometrioma, 574  
  fibroma, 575  
  pseudomucinous cyst, 5<sup>th</sup>  
  rupture of cyst, 575  
  serous papillary cyst, 575  
  suppuration in cyst, 576  
  torsion of, 578  
Oxalis salicifolia, 782  
Oxaluria, 786  
Oxycephaly 593  
Oxygen inhalation, 140, 165

## P

Pachydermatocoele, 585  
Pachydermia of larynx, 472  
Pachydermia canthi 215

- Paget**, recurrent fibroid of, 93  
569
- Paget's bodies**, 535
- Paget's disease**,  
of bone, 1094  
of nipple, 535
- Pain**, relief of 9 101 973
- Painful heel**, 1201  
due to disease, 1204  
due to static causes, 1202  
due to trauma 1201
- Painful sores**, 18
- Painful spurs**, 1201
- Palata**, 343  
abscess, 333  
cleft, 348  
development, 343  
growths, 333  
perforation, 353  
ulceration, 333
- Palmar fascia**, contracture of  
1231
- Palmar ganglion**, compound  
1232
- Panosteal tumour**, 515
- Pancreas**,  
anatomy 48  
cancer 73  
carcinoma, 732  
cysts, 751  
examination, 748  
injuries, 562, 748  
"necro-cytoma," 758  
pancreatitis,  
acute, 749  
chronic, 751
- Pancreatic calculi**, 753  
cysts, 751
- Pancreatitis**, acute, 749  
catarrhal, 750  
fulminating, 740  
subacute 750
- Pancreatitis**, chronic, 751  
jaundice in, 751
- Papilla**, 1182, 1189
- Papilloma**, 906
- Papilloma**, 105, 546  
intra-urethral, 106  
of bladder 816  
of breast, 543  
of face 531  
of gums, 339  
of larynx, 478  
of lip, 325  
of mucous membrane, 103  
of penis, 60, 833  
of renal pelvis, 703  
of skin, 106, 246  
of tongue, 360  
of vulva, 63, 863
- Paracoccal hernia**, 614
- Paracoccal hernia**, 614
- Paraffin granuloma**, 700
- Paralysis of larynx**. See Vocal  
Cords
- Paralysis of pharynx**, 456
- Paralytic ileus**, 578, 681
- Parametritis**, 670
- Paraphimosis**, 831
- Paraplegia**,  
in extension, 937  
in flexion, 937  
spastic in tuberculous of  
spine 1150  
Thorburn's gravitation, 937
- Parasitic cysts**, 118  
of kidney 780
- Parasitic myositis**, 1223
- Parasympathetic system**, 971
- Parathyroid**,  
adenoma of, 1097  
hyperparathyroidism, 1097
- Paratyphoid**, 655
- Parenchymatous goitre**, 387
- Paronychia**, 260
- Parotid tumour**, 565
- Parotitis**,  
acute suppurative 366  
epidemic 366  
simple, 366
- Paroxysmal haemoglobinuria**,  
780
- Paroxysmal hypertension**, 800
- Paroxysmal hypoglycaemia**, 743
- Paroxysmal rhinorrhoea**, 427
- Parrot's nodes**, 73, 1086
- Partial division of a nerve**, 954
- Pavani's cushion**, 850
- Pastor's vaccine**, 18, 46
- Pavella**,  
dislocation of 1049  
habitual 1019 1193  
fracture of, 1046  
premature ossification of  
1159
- "Patellar tap"**, 1119
- Patent ductus arteriosus**, 527
- Patent urachus**, 801
- Pathetic nerve**, 867
- Pathogenesis**, 16
- Pathological dislocation**, 965,  
1123
- Pathological fractures**, 977
- Paul-Bunnell test**, 46
- "Peau d'orange"**, 545
- Pedicle skin graft**, 174
- Pellegriani-Rheda's disease**, 1049
- Pelvic abscess**, 506, 509
- Pelvic appendicitis**, 717
- Pelvic cellulitis**, 570
- Pelvic girdle**,  
fractures of, 1033  
injury to bladder and  
urethra in, 1033
- Pelvic peritonitis**, 596
- Pelvic abscess**, 590, 602  
cellulitis, 59, 690
- Pelvis**, fractures of, 1033
- Penetrating wounds**, 125
- Penicillin**, 194, 199  
action, 201  
administration, 202  
pharmacology 201  
properties, 200  
uses, 206
- Penis**,  
anatomy 828  
anomalies, 830
- Penis—cont.** and  
balanoposthitis, 832  
carcinoma, 832  
cavernositis, 832  
dislocation of, 832  
epispadias, 830  
hypospadias, 830  
injuries, 831  
paraphimosis, 831  
phimosis, 830  
preputial calculi, 831
- Peptic ulceration**,  
etiology of, 631  
pathology of, 632
- Perforating ulcers**, 72, 253
- Perforating wounds**, 125
- Perforation of duodenal** :  
642  
of gastric ulcer 635  
of nasal septum, 43  
of palate, 353  
of stercoral ulcer 690  
of typhoid ulcer 631
- Perianal abscess**, 691
- Perianal fibro-adenoma**  
of breast, 544
- Perianthium**, 526
- Pericardium**, 881
- Peripheral carcinoma of** :  
633
- Perigastric abscess**, 625
- Perigastric adhesions**, 635
- Perianal hernia**, 611
- Perinephric abscess**, 773
- Perinephritis**, 773
- Peritoneal node**, 1084
- Peritoneal sarcoma**, 1105
- Peritonitis**, 1070
- Peritonitis**,  
syphilitic, 1084  
tuberculous, 1084
- Peripheral carcinoma of** :  
563
- Peritoneal capsules**, 75"
- Peritoneum**, anatomy 53  
foramen of Winslow 373  
free gas in, 560  
great omentum, 576  
greater and lesser sacs, 3  
mesentery and meso-  
675  
waterbeds, 576
- Peritonism**, 637
- Peritonitis**, 578  
gonococcal, 583  
pelvic 596  
pneumococcal, 582  
streptococcal, 584  
tuberculous, 587
- Peritonitis**, acute, 577  
after treatment, 682  
diffuse, 580  
drainage, 583  
due to appendicitis, 15  
effect upon intestine 578  
localized, 578  
peritoneal toilet, 581  
toxic effects of, 578  
treatment, 581



**Pseudarthrosis**, 961  
**Pseudocystitis**, 1088  
**Pseudomembranous cystitis**, 812  
**Pseudomucinous cyst of ovary**, 872  
**Pseudomyxoma peritonei**, 784  
**Pseudopyralis syphilitic**, 1067  
**Psoas abscess**, 1149  
     bursa, 1233  
**Psoriasis linguae**, 356  
**Psychogenic shock**, 159  
**Pudenda, granuloma of**, 83  
**"Pulled elbow"**, 1017  
**Pulmonary abscess**, 502  
     causation of, 502  
     postural drainage, 503  
     radiological appearances, 504  
**Pulmonary embolism**, 193, 294  
**Pulmonary growths**, 513  
     adenoma of bronchus, 513  
     carcinoma, 513  
     endothelioma, 518  
     sarcoma, 518  
**Pulmonary osteoarthropathy**, 1102  
**Pulmonary stenosis**, 528  
**Pulmonary tuberculosis**, 581  
     adhesion, division of, 522  
     artificial pneumothorax in, 522  
     caseous, 521  
     cavernostomy, 524  
     excision, 523  
     extrapleural pneumothorax, 523  
     fibroes verrucosae, 521  
     fibroid, 521  
     phrenic avulsion, 523  
     thoracoplasty, 524  
**Pulsating exophthalmos**, 291  
     hematoma, 275, 288  
**Pulsion in bone tumours**, 1106  
**Pupils, changes in head injuries**, 903  
**Purpura haemorrhagica**, 755  
**Pus**, 3  
**Putti's divaricator**, 1125  
**Pyemia**, 17, 30  
**Pyemic arthritis**, 1126  
**Pyelitis, acute**, 760  
     accessory factors in, 770  
     aetiology, 760  
     fulminating, 771  
     of children, 771  
     of pregnancy, 771  
     subacute, 771  
**Pyelitis, chronic**, 774  
**Pyelography**, 294, 760  
     in hydronephrosis, 768  
     instrumental, 224, 760  
**Pyelography intravenous**. See Urography  
**Pyelography retrograde**. See Pyelography  
**Pyonephritis**, 772  
**Pyotomomy**, 76  
**Pyrophosphoric acute suppuration**, 31, 777

**Pylorus**,  
     infantile hypertrophic stenosis of, 623  
     Rammstedt operation, 624  
     stenosis of, 639-644  
**Pyogenic membrane**, 8  
**Pyonephrosis**, 772  
**Pyorrhea**, 326  
**Pyosalpinx, tuberculous**, 870  
**Pyuria**, 780

## Q

**Quadriceps drill**, 192, 1049, 1062  
**Quadriceps muscle, rupture of**, 126  
**Queckenstedt's test**, 937  
**Quinidine**, 394  
**Quincy**, 451

## R

**Rabies**, 45  
**Radial bursa**, 265, 268  
**Radial nerve**, 259  
**Radiant heat bath**, 212, 266  
     cradle, 162, 164  
**Radical mastoid operation**, 417  
**Radicular osteoma**, 98, 342  
**Radio-isotopes**, 237  
**Radiotherapy**, 226  
     indications for, 230  
     methods of application, 226  
     reactions from, 227  
**Radium**, 226  
     bomb, 229  
     burns, 145  
**Radium therapy**, 227  
     in carcinoma of breast, 532  
     pharynx, 470  
     rectum, 702  
     thyroid, 396  
     tongue, 220  
     vulva, 304  
     in growths of carotid body, 382  
     nasal sinuses, 44  
     testis, 332  
**Radius**,  
     congenital absence of, 1172  
     fractures of, 1020  
         head, 1020  
         lower end, 1020-1024  
         shaft, 1021  
**Radius and ulna, fractures of**, 1022  
**Railway spine**, 943  
**Rammstedt operation**, 624  
**Ramula**, 308  
     sublingual, 380  
**Resection of bone**, 1000  
**Ray fungus**, 50  
**Raynaud's disease**, 177, 973  
**"Razor back"**, 1176

**Reaction of degeneration**, 950  
**Reactionary haemorrhage**, 157  
**Reception unit**, 163  
**Recto-urogenital fistula**, 685  
**Rectum**, 683  
     absence, 683  
     adenoma, 690  
     anatomy, 683  
     anomalies, 683  
     biliaemia, 700  
     carcinoma, 700  
     dysentery in, 688  
     examination, 684  
     fistula-in-ano, 687  
     fistula-in-ano, 603  
     fistula into other organs, 604  
     growths, 690  
     haemorrhoids, 693  
     inflammation, 687  
     injuries, 686  
     ischiorrectal abscess, 691  
     operations upon, 704  
     pelvirectal abscess, 68  
     perirectal abscess, 691  
     prolapse, 686  
     pruritus ani, 698  
     sinus-in-ano, 693  
     stricture, 680  
     syphilis, 680  
     tuberculosis, 688  
     ulceration, 688  
**Rectus abdominis muscle**,  
     rupture of, 1226  
**Recurrent fibroid of Paret**, 569  
**Recurrent laryngeal nerve**, 971  
**Red glazed tongue**, 356  
**Red lines**, 296  
**Red thrombus**, 294  
**Reduction "en masse"**, 569  
**Reduction of fractures**, 853  
     anesthesia in, 663  
     by gradual traction, 964  
     by manipulation, 963  
     by open operation, 964  
**Referred pain, renal**, 739  
**Regeneration of nerve**, 962  
**Regional ileitis**, 655  
**Rehabilitation**, 211  
**Renal calculi**, 776  
     complications, 783  
     composition, 781  
     irreversible colicoids in, 779  
     stone formation in urinary tract, 779  
     symptoms, 781  
     treatment,  
         bilateral, 784  
         unilateral, 784  
**Renal colic**, 769  
**Renal efficiency**, 780  
     tests of excretion, 761  
         retention, 761  
         urea clearance test, 761  
**Renal growths**. See Kidney  
**Renal pain**  
     colic, 39  
     in opposite kidney, 30  
     local renal, 730  
     referred, 759

- Renal pelvis**,  
anatomy 757  
growths, 703  
renal rickets, 1091  
renal sympathetico-tonus 972  
renal tuberculosis, 778  
after treatment following  
operation, 770  
cystoscopy in, 778  
frequency of micturition, 777  
intravenous urography in,  
778  
involvement of ureter 777  
localisation of, 778  
pathology 776  
pyonephrosis, 776  
pyramidal origin, 776  
treatment, 770  
tubercle bacilli in urine 777  
twenty four hours specimen  
of urine 777  
ultero-carcinoma type 776
- Renner's test**, 363
- Repair**, process of 13
- "Restor" heat-cure**, 161
- Restoration of function**, 10, 211
- Resuscitation unit**, 163
- Retention cysts**, 118
- Retention of urine**, acute  
due to obstruction, 803  
due to spasm, 801  
due to spinal cord lesions  
806  
use of "Doryl" in, 806
- Retention of urine**, chronic 807  
effects on urinary system, 807
- Reticulo-celled sarcoma**, 316
- Reticulosis**, 313
- Rhinitis**, 73
- Rhinitis pigmentosa**, 974
- Retraction of nipple**, 634
- Retromammary abscess**, 538
- Retroperitoneal abscess**, point  
ing at umbilicus, 571
- Retroperitoneal cyst**, 574
- hernia**, 614
- neoplasm**, 574
- Retropharyngeal abscess**, 452,  
1143
- Ravard's skin graft**, 173
- Reversed Colles's fracture**, 1026
- Rhabdomyoma**, 100, 1230
- Rhabdomyosarcoma**, 104, 1231
- Rhagades**, 72, 324
- Rhesus factor**, 153
- Rheumatoid arthritis**, 945, 1156
- Rhinitis**,  
acute, 430  
atrophic, 431  
chronic hypertrophic 430  
spasmodic 427
- Rhinophyma**, 228
- Rhinoblasts**, nerve to, 850
- Ribs**, fracture of, 1009
- Richter's hernia**, 607
- Rickets**, 1083  
adolescent, 1091  
general changes, 1088
- Rickets**—*contin. ed.*  
osseous changes, 1094  
deformity 1090  
green-stick fracture 1090  
Harrison's sulcus, 1089  
"Pigeon chest" 1090  
"Rickets roary" 1080  
renal, 1091  
"Rider's bone," 96, 1229  
Riedel's disease, 284  
Riedel's lobe, 726  
Riggs disease, 338  
Rigidity abdominal, 70, 13  
Rigor 7  
Ring sequestrum, 1078  
Rinna's test, 401  
Risser jacket, 1178  
Risser spondylitis, 33  
Rivini, notch of 398  
Robert Jones's splints,  
abduction frame 1157  
cock up, long and short, 900  
for fractures of humerus, 1000  
shoulder abduction, 1009
- Rodent ulcer**, 109, 237  
of face 232  
of lips, 223  
of skin, 240
- Rose's operation for hare-lip**,  
320
- Rotunda syringe**, 154
- Rubber gloves**, 186
- Ruptia**, 68
- Rupture**. See **Hernia**
- Rupture of**  
arteries, 275  
bladder  
extraperitoneal, 808  
intra-peritoneal, 807  
colon 760  
duodenum, 6, 1  
gangrenous appendix, 711  
jejunum, 530  
ileum, 530  
liver 554 723  
muscle, 1225  
oesophagus, 487  
ovarian cyst, 875  
spleen, 661 566  
stomach, 620  
tendon, 1225  
upper duodenal, 643  
gastric, 636  
urethra, 835
- Ryle's tube**, 661
- 8
- "Sabra tibia,"** 73, 1086
- Sacral aneurysm**, 228
- Sacralisation of lumbar spine**,  
947 1215
- Sacrocoxygeal tumour**, 115, 934
- Sacro-iliac joint**,  
osteoarthritis of, 846  
tuberculosis of, 1144
- Sacro-iliac strain**, 1215
- Sacrum**, fractures of, 1033
- Saddle nose**, 72
- Saint Anthony's fire**, 47
- Saline infusions**, 29 149  
intramuscular 149  
intravenous, 29 149  
rectal, 29 149  
subcutaneous, 29 149
- Salivary calculi**, 367
- Salivary fistula**, 366
- Salivary gland adenoma**, 368
- Salivary glands**, 366  
growths of, 368  
inflammation of, 366  
injury to, 360  
stones in 367
- Salpingitis**, acute, 808
- Salpingo-ophoritis**, 809
- Salvazone**, 78
- Sampson Handley's theory of**  
Paget's disease of nipple,  
520
- Santonin**, 52
- Saphenous varix**, 300
- Sarcoma**, 29
- Sarcoma**, 101  
classification of 107  
of bladder 810  
of breast, 554  
of jaws, 333  
of kidney 701  
of liver 732  
of lung 518  
of pancreas, 75  
of pharynx, 458  
of prostate, 826  
of rectum 703  
of spine, 948  
of stomach, 630  
of testis, 852  
of tongue 304  
of uterus, 879  
varieties of, 102
- Sarcoma of bone**, 1108  
Ewing's, 1111  
osteogenic, 1108  
osteosarcoma, 1108  
periosteal, 1108  
plasma cell, 1112  
pulsating, 1109  
traumatic origin of, 1100 —  
X ray treatment of, 1115
- Saturday-night palsy** 866
- Saw-tooth pattern**, 660
- Scaids**, 183
- Scoliosis syndrome**, 276
- Scalp**, 831  
anatomy of, 881  
blood supply of, 881  
cellulitis of, 884  
cephalhematoma of, 885  
cephalhematoma of, 882  
circled aneurysm of, 884  
cysts of, 884  
erysipelas, 884  
growths of, 883  
infections of, 883  
injury to, 882  
avulsion, 883  
burns, 883



- Scalp**—continued  
injury to—continued  
hematoma, 882  
wounds 883  
lymphatics of, 881  
occipito-frontalis aponeurosis, 881
- Scaphoid**,  
carpal, fractures of, 1036  
tarsal, Kohler's disease of, 1100
- Scapula**, fractures of, 1002  
acromion, 1002  
body 1002  
coracoid, 1002  
glenoid, 1002  
neck, 1002  
winging of 1002
- Scar** 4, 11
- Scarpa**, fascia of 839
- Scheuermann's disease**, 947  
1101
- Schick test**, 19
- Schistosoma haematolum**, 83
- Schlatter's disease**, 1101
- Schlepphake's apparatus**, 816
- Schmorl's nodes**, 1179
- Schneeberg's cancer**, 513
- Schwabach's test**, 401
- Schwannoma**, 966
- Schwartz's operation**, 417
- Sclerotic hernia**, 611
- Sclerotic nerve**. See Great Sclerotic Nerve
- Scleritis**, 965, 1216
- Scleritis carcinoma**, 111, 546
- Sclerotic serum**, 43
- Sclerosis of bone**, 1074
- Senex of hydatid**, 119
- Scoliosis**, 1174  
functional, 1174  
structural, 1173  
changes in thorax, 1176  
in vertebrae, 1176  
"racer-back" in, 1176  
treatment of, 1177  
exercises, 1177  
jackets, 1177  
operative 1178
- S-ott's dressing**, 11
- Serotal hematoma**, 887
- Scrotum**, diseases of, 880
- Scurvy** 1062
- Sebaceous cyst**, 860  
of face, 323  
of scalp, 862
- Sebaceous glands**, 860
- Sebaceous horn**, 861
- Secondary hemorrhage**, 187
- Secondary malignant disease of bone**, 1118
- Secondary suture of nerves**, 933  
of wounds, 123
- Secondary Syriothorax**, 304
- Sella turcica**, alteration in, 917
- Semilunar bone**,  
dislocation of, 1029  
fracture of, 1029
- Semilunar cartilages**, injuries of 1036
- Semimembranous bursa**, 1238
- Seminal vesicles**, 826  
inflammation of 50  
tuberculosis of, 848
- Seminoma**, 868
- Sensile gangrene**, 178
- "Sentinel pile"**, 867
- Separation of dead tissue**, 176
- Separation of epiphysis**, 979  
of femur lower end 1046  
upper end, 1038  
of humerus, lower end, 1012  
upper end, 1000  
of radius, lower end, 1036  
of tibia lower end, 1060  
upper end, 1034
- Sepsis**, latent, 941
- Septicemia**, 17 28
- Squale of head injuries**, 907
- Sequestration dermoid**, 117
- Sequestrum formation**, 1078
- Serous cyst**, 118, 122
- Serous extension into joints**, 1116
- Serum**, 19  
antibacterial 19  
antitoxic, 19  
Serum sickness, 20  
"Setting" of fractures, 983  
Sherrin's line, 1190
- Shiga's bacillus**, 47 656
- Shock**, traumatic 158  
primary 160  
clinical picture, 160  
neurogenic, 158  
psychogenic, 158  
treatment, 168  
secondary 160  
blood pressure in, 161  
clinical picture, 161  
pathology 160  
prevention, 161  
treatment, 161  
varieties of, 168
- Short-wave therapy** 816
- Shortening of esophagus**, 461, 612
- Shoulder joint**,  
contusions of 1007  
dislocations of, 1003  
complications of 1006  
Kocher's reduction, 1004  
recurrent, 1006  
reduction by extension, 1004  
unreduced, 1006  
varieties of 1003  
effusion into 1116  
osteoarthritis, 1164  
position for ankylosis, 1120  
tuberculosis of, 1142  
osseri aloca, 1142
- Shrapnell's membrane**, 386
- Sialo-adenitis**, 366
- Sialo-adenoma**, 368
- Sialogram**, 366
- Siamese twin**, 115
- Siegle's speculum**, 400
- Sigmoidoscope**, 686
- Silk thread**, 187
- Silkworm gut**, 187
- Simple erythema**, 135
- Singer's node**, 478
- Single cyst of kidney** 786
- Sinus**, 84
- Sinus formation in tubercular arthritis**, 1121
- Sinus-in-sinu**, 693
- Sinusal current**, 215
- Skeletal traction**, 986
- Skin**,  
coccal infection of, 240  
cysts of, 246  
growths of 246  
neuropathic affection 252  
pre-operative preparation 168  
tuberculosis of 243  
vascular affections of, 1
- Skin grafting**, 182, 172  
pedicle graft, 174  
Reverdin's method, 17  
Thiersch's method, 173  
Wolfe's graft, 174
- Skin lesions in syphilis**, 6
- Skull**,  
acute osteomyelitis, 86  
anomalies of, 602  
aplasia cranii, 602  
cephalocles, 602  
macrocephaly 603  
microcephaly 603  
oxycephaly 603  
chronic osteomyelitis,  
fractures of base, 608  
anterior fossa, 609  
Aran's theory of, 607  
black ye in, 680  
by bursting, 609  
by radiation, 609  
compound 609  
deafness in, 601  
escape of cerebral fluid, 609  
external hemorrhage 609  
facial palsy in, 601  
involvement of nerves, 609  
middle fossa, 601  
posterior fossa, 601  
prognosis of, 601  
treatment of, 601  
fractures of vault, 606  
compound 607  
depressed, 606  
fractured 606  
gutter 606  
Intracranial complice in, 603  
"pond 606  
punctured, 606  
traumatic cephalhydr in, 608  
treatment of, 607



- Stomach—cont. vwd**  
 complications of ulcer 635  
 dilatation, acute, 625  
 chronic, 626  
 examination, 610  
 fistula, 623  
 foreign bodies, 631  
 growths, 627  
 infantile pyloric stenosis, 623  
 inflammations, 626  
 infarcts, 624-626  
 lymphatic drainage, 617  
 operations upon, 646  
 penetrating wounds, 626  
 peptic ulceration, 630  
 rupture, 620  
 tetany in, 626  
 uncomplicated ulcer 634
- Stomatitis, 647**  
 stored blood, 155  
 stormy clot, 36  
 -"Stove-in" chest, 494  
 strangulated hernia, 697-670  
 Strangulation of intestine, 670  
 Strangury 811  
 Straws reaction, 44  
 "Strawberry" gall-bladder 740  
 Streptococcal peritonitis, 684  
 Streptococcus, 28  
 Streptococci, 41, 194, 208  
 Streptolix pettenovosa, 49  
 Stricture of intestine, 682  
 of oesophagus, 461  
 of rectum, 680  
 of ureter 766  
 of urethra, 58, 836  
 Strons of new growths, 84  
 Ström's elbow 1237  
 Subacromial dislocation of  
 shoulder, 1003  
 Subcoracoid dislocation of  
 shoulder 1003  
 Subdeltoid bursa, 1237  
 Subdural hemorrhage, 908  
 chronic type 906  
 Subdural hemorrhagic cyst,  
 906  
 Subglenoid dislocation of  
 shoulder, 1003  
 Subhyoid bursa, 861  
 Sublingual ramula, 590  
 Subluxation of head of radius,  
 1017  
 Submucous abscess of rectum,  
 661  
 Subperiosteal hematomas, 977  
 Subpyemic abscess, 604  
 Bernard's classification of,  
 684  
 Subpyemic dislocation of  
 shoulder 1003  
 Subungual exostosis, 66, 1106  
 "Sucking" wound of chest,  
 490  
 Suction drainage, 487  
 Sulphonamides, 185  
 action, 193  
 administration, 193  
 complications, 190
- Sulphonamides—continued**  
 reactions, 199  
 resistance, 198  
 sensitivity 198  
 uses, 198  
 varieties of, 196  
 Sulphur yellow granules, 50  
 superficial burns, 134  
 Superior laryngeal nerve, 971  
 Superior longitudinal sinus  
 thrombosis, 910  
 Suppuration, 8, 6, 22  
 Suppurative pleurisy See Em-  
 pyema  
 Supracondylar fracture of  
 humerus, 1011  
 Suprascapular nerve, 969  
 Suprasellar cysts, congenital,  
 916  
 Suprasellar meningiomas, 916  
 Surface traction, 986  
 Surgical emphysema, 498, 1068  
 Surgical neck of humerus,  
 fracture of, 1007  
 Surgical technique, 184  
 Suture,  
 primary of nerve 952  
 secondary of nerve, 933  
 Sutures, varieties of 129  
 Swabs, 157  
 Syme's amputation, 1046  
 Syme's operation, 838  
 Sympathetic nervous system,  
 971  
 Symphysis Pubis, diastasis of,  
 1033  
 Syncytium, 117  
 Synostotic gangrene, 122  
 Synovium, 943  
 Synovial fringes, nipping of  
 1050  
 Synovitis, 1181  
 syphilitic, 1155  
 traumatic, 1121  
 Syphilis, 66  
 aneurysm in, 71  
 bismuth metal in treatment  
 of, 70  
 Charcot's disease, 71  
 clinical manifestations 66  
 condylomata, 68  
 congenital, 72  
 diagnosis, 75  
 diffuse infiltration, 71  
 extragenital infection, 63  
 gumma, 70  
 immunity in, 66  
 iritis, 69  
 Kahn test, 78  
 lymph glands in, 69, 306, 310  
 malignant, 69  
 marriage in, 81  
 mucous patches, 69  
 nodular cutaneous syphilide  
 70  
 pathology 63  
 penicillin, 77  
 perforating ulcer in, 72  
 primary lesions of, 66
- Syphilis—continued**  
 prognosis of, 81  
 rupee, 68  
 subro tibia, 73  
 saddle nose, 73  
 secondary manifestations of,  
 68  
 skin lesions in, 68  
 small-track ulcers, 69  
 spirochæta pallidum 63  
 tertiary manifestations of  
 70  
 transmission of, 63  
 treatment of, 77  
 Wassermann reaction in, 76  
 Syphilis of bone, 1064  
 congenital manifestations of,  
 1066  
 cranio tabes, 73, 1067  
 dactylitis, 73, 1067  
 epiphyseitis, 73, 1087  
 gumma, 1065  
 osteocephalic pains in, 1064  
 periostitis, 1064, 1066  
 skull, 894  
 spine, 945  
 symmetrical overgrowth of  
 tibia, 1067  
 varieties of 1064  
 Syphilis of  
 breast, 542  
 bones, 1237  
 ear 416  
 joints, 1155  
 acquired 1155  
 Clutton's knees, 74, 1153  
 congenital, 1155  
 kidney 778  
 larynx, 474  
 liver 729  
 muscle, 1214  
 pharynx, 455  
 skull, 894  
 tendon sheaths, 1228  
 testis, 850  
 tongue, 357  
 Syphilitic arthritis, 990  
 endarteritis, 590  
 lymphangitis, 306  
 Syringæ, aural, 454  
 Syringobulbia, 456  
 Syringomyelia of joints, 1160  
 Syringomyelocæle, 822
- T
- T.A.B. vaccine, 18  
 Tabes dorsalis,  
 Charcot's joints in, 71  
 juveniles, 74  
 neurogenic bladder in, 790  
 Tabes mesentericæ, 573  
 Tabetic joints, 1167  
 Tachycardia, 363  
 Tania echinococcos, 118  
 solium, 32  
 "Tanner's snail," 1335



- Tonsillitis**,  
acute, 430  
chronic, 453
- Tonsils**, 450  
keratosis of, 454  
removal of, 453
- Tophi**, gouty 243
- Torsion**  
of omentum, 572  
of ovarian cysts, 576  
of spleen, 754  
of testis, 845
- Torticollis**,  
congenital, 375  
spasmodic, 376
- Tumors**, 10
- Toxic gangrene**, 183
- Toxic goitre**, 339
- Toxins**, 16  
elimination of, 9  
endotoxin, 17  
exotoxin, 16
- Toxoid**, 15
- Tracheal tug**, 338
- Tracheotomy** 481  
tube, Durham's, 483
- Traction**,  
skeletal, 386  
surface, 386
- Traction splints**, 385
- Transcolumbic implantation**, 90,  
623, 575
- Transillumination**, 538
- Transitional-celled carcinoma**,  
109
- Transitional ulcer**, 169
- Transpleural gastrectomy** 649
- Transurethral prostatectomy**  
527
- Transverse myelitis**, 943
- Transverse process, fracture of**,  
1063
- Traumatic cephalhydrocele**, 338
- Traumatic gangrene**, 182
- Traumatic neurasthenia**,  
cranial, 586, 907  
spinal, 943
- Traumatic neuroma**, 951
- Treatment, post-operative**, 183
- Trench foot**, 144
- Trendelenburg's sign**, 1116, 1184
- Trendelenburg's test**, 301
- Treponema**,  
carateum, 40  
pallidum, 45  
pertense, 40
- Treponematoses**, 45
- Treves, bloodless fold of**, 706
- Triebman spirals**, 58, 1228
- Triebman's**, 59
- Trichomonas**, 62, 303
- "Trident hand,"** 1064
- Trigeminal nerve**, 967  
alcohol injection of, 927  
removal of ganglionic gan-  
glion, 928  
tic douloureux in, 967  
"Trigger finger," 1173
- Trigonal syndrome**, 811
- Triple displacement of knee**,  
1130
- Trismus**, 33, 336
- Trochanters of femur, fractures**  
of, 1042
- Trophic ulcer**, 263
- Trom, hernial**, 590
- Tubercle of tibia**,  
in Schaller's disease, 1038,  
1093  
transplantation of, 1184
- Tuberculosis**, 30  
generalised, 1191  
lymph glands in, 306  
of bladder, 812  
of bone, 1081  
of breast, 541  
of burn, 1236  
of ear, 415  
of individual joints. See  
under joint concerned  
of intestinal tract, 633  
of joints, 1128  
of kidney, 776  
of larynx, 473  
of liver, 729  
of mesenteric lymph glands,  
572  
of muscle, 1228  
of peritoneum, 587  
of pharynx, 456  
of prostate, 820  
of spine, 1144  
of tendon sheaths, 1233  
of testis, 848  
of tongue, 333  
of ureter, 777  
of vesicles, 848  
pulmonary. See Pulmonary  
Tuberculosis  
skin lesions, 243
- Tuberculosis of bone**, 1081  
caries necrotica in, 1083  
dactylitis, 1083  
of skull, 904  
of spine, 1144  
osteitis, 1082
- Tuberculosis of joints**, 1128  
ankylosis in, 1133  
bone lesions in, 1120  
caries siccæ, 1130  
complications of, 1131  
abscess formation, 1131  
generalised tuberculosis,  
1131  
sinus formation, 1131  
diagnosis of, 1130  
night cries "in, 1130  
physical signs in, 1130  
prognosis, 1131  
synovial lesions in, 1129  
treatment, 1131  
fixation, 1132  
general, 1131  
local, 1132  
operative, 1132
- Tuberculous lymphadenitis**, 311  
in mesentery, 572  
in neck, 312
- Tuberculous lymphangitis**, 31  
**Tuberculous peritonitis**, 567  
acute military 587  
adhesive, 588  
ascitic, 587  
chronic, 587  
encysted, 588  
purulent, 589
- Tubo-ovarian**, 35
- Tubulo-dermoid**, 117
- Tumors**, 85  
classification of, 90  
dissemination of, 87  
embolism in, 90  
etiology, 83  
infiltration in, 87  
innocency and malignant,  
87  
permeation in, 83  
structure and growth of, 8  
theories of formation, 85  
transcolumbic implantation,  
90  
transplantation, 90
- Tumors of**  
abdominal wall, 569  
anal canal, 703  
appendix, 744  
bladder, 816  
blood vessels, 302  
bone, 1103  
brain, 913  
bronchial cleft, 381  
breast, female, 543  
male, 554  
bronchus, 513  
cartilage, 94 1104  
colon, 664  
common bile duct, 743  
duodenum, 848  
face, 321  
floor of mouth, 348, 354  
gall-bladder, 743  
gums, 330  
ileum and jejunum, 663  
jaws, 332  
kidney, 789  
larynx, 478  
lip, 323  
liver, 731  
lung, 512  
lymph glands, 313  
vessels, 306  
meninges, 918  
mesentery, 574  
muscle, 1230  
nerve, 92, 100, 933  
oesophagus, 464  
ovary, 574  
pancreas, 753  
penis, 833  
peripheral nerves, 9, 100, 92  
pharynx, 458  
prostate, 825  
rectum, 669  
renal pelvis, 783  
retroperitoneum, 574  
retroocular region, 934  
salivary glands, 308

**tumors of—continued**  
 scalp, 833  
 scrotum, 839  
 sebaceous and sweat glands,  
 870  
 skin, 16  
 skull, 801  
 spinal cord, 811  
 spleen, 751  
 stomach, 827  
 trachea, 1731  
 testis, 831  
 thyroid, 743  
 tongue, 260  
 umbilicus, 87  
 urethra, 810  
 uterus, 8  
 vagina, 861  
 vulva, 832  
 various, 832  
 various, inferior, 410  
 hypertrophy, 422  
 middle, 419  
 overgrowth, 422  
 back-buckle jacket, 1178  
 bacillary necrosis, 398  
 action of, 407  
 injury to, 403  
 involved in fracture of skull,  
 891  
 perforation of, 409  
 phobid, 48, 658  
 arthritis, 1176  
 osteitis, 813, 1081  
 peritonitis, 848

## U

**Ure,**  
 acute, 160  
 chronic, 160  
 examinations, 170  
 gastrojejunal, 664  
 healing of, 5  
 herpetic, 324  
 irritative, 170  
 Meleny, 173  
 neurotrophic, 171  
 of duodenum, 640  
 of jejunum, 664  
 of lip, 324  
 of palate, 333  
 of rectum, 668  
 of stomach, 633  
 of tongue, 375  
 perforating, 72, 253  
 pressure, 170  
 small tract, 60  
 thermo-electro-chemical, 171  
 treatment, 171  
 trophic, 253  
 tuberculous, of skin, 243  
 various, 170  
 locating granulomas of  
 parietal, 83  
 location, 167  
 classification, 167  
 clinical picture, 167

**Ulceration—continued**  
 complication, 171  
 non-specific, 164  
 treatment, 169  
**Ulcerative colitis, 654**  
**Ulcer-cancer of stomach, 627**  
**Ulex mollis, 81**  
**Ulna, fractures of** 1010  
 coronoid process, 1020  
 olecranon, 1020  
 shaft, 1020  
**Ulnar nerve, 253, 262**  
**Ulnar nerve injury, 682**  
 at elbow, 683  
 at wrist, 681  
 recurrent dislocation of, 683  
**Ultra-violet light, 216**  
**Umbilical hernia, 609**  
**Umbilical polyp, 572**  
**Umbilico-urachal sinus, 801**  
**Umbilicus, 871**  
 acanthosis nigricans, 771  
 affections of, 71  
 caput medusae, 571  
 discoloration of skin, 771  
 endometriosis of, 572  
 exomphalos, 571  
 macromphalos, 572  
 retroperitoneal abscess point  
 ing at, 71  
 secondary carcinoma, 572  
**Undescended testis. See In-**  
**perfect Descent of Testis**  
**Universal donor, 163**  
**Urethra's parts, 172**  
**Upper motor neurone paralysis,**  
**838**  
**Urachal cyst, 801**  
**Urethra, patent, 801**  
**Urethra calculus, 782**  
**Urea clearance test, 781**  
**Urea concentration**  
 in blood, 781  
 in urine, 81  
**Uremia causing ileus, 681**  
**Ureter,**  
 anatomy of, 739  
 anomalies of, 763  
 calculus in, 794  
 cyst of, 784  
 injury to, 783  
**Ureteric calculus, 794**  
 anuria with, 794  
 operative treatment, 793  
 palliative treatment, 793  
 symptoms, 794  
**Ureteric catheterization, 780**  
**Ureterocoele, 794**  
**Ureterolithotomy, 790**  
**Urethra, female, 861**  
 caruncle, 865  
 prolapse, 865  
**Urethra, male,**  
 anatomy of, 838  
 calculus in, 840  
 fistula, 840  
 foreign bodies in, 840  
 growths of, 840

**Urethra, male—continued**  
 injury to, 833  
 complicating fracture of  
 pelvis, 833, 1022  
 occlusion of, 830  
 periurethral abscess, 830  
 rupture of, 833  
 stricture in, 835  
 urethritis, 7, 831  
**Urethral chills, 778**  
**Urethral stricture, 838**  
 acute retention with, 837  
 congenital, 830  
 external urethrotomy, 839  
 inflammatory, 836  
 internal urethrotomy, 839  
 results of, 836  
 spasmodic, 836  
 traumatic, 836  
 treatment, 837  
 by dilatation, 837  
 by operation, 837  
 varieties of, 836  
**Urethritis,**  
 gonococcal, 56, 834  
 non-gonococcal, 56, 61  
**Uric acid calculus, 782**  
**Urinary tract, examination of,**  
**718**  
**Urine,**  
 examination of, 759  
 extravasation of, 750  
 pH of, 77  
**Urography: intravenous, 224,**  
**60**  
 in hydronephrosis, 767  
 in renal calculus, 783  
 tuberculosis, 778  
 tumors, 703  
**Urosclecin, 234**  
**Urticaria, 20**  
 in anaphylaxis, 20  
**Uterus, 878**  
 adenomyoma, 877  
 carcinoma of body, 878  
 of cervix, 878  
 chorionic carcinoma, 880  
 fibroids, 878  
 hydatidiform mole, 880  
 polyp, 877  
 sarcoma, 879  
**Uvula, elongation of, 363**

## V

**Vasectomy, 18**  
**Vagotomy, 645**  
**Vagus nerve, 970**  
**Vaginal's experiment, 408**  
**Valve of Houston, 683**  
**Variocoele, 668**  
**Variocoele aneurysm, 256**  
**Variocoele scrotum, 302**  
**Variocoele ulcer, 170**  
**Variocoele veins, 256**  
 complications of, 302  
 injection of, 300  
 treatment, 300



